

CAMPBELL'S OPERATIVE ORTHOPEDICS

Editor

J S SPEED, M D

Associate Editor

HUGH SMITH, M D

Memphis, Tenn.

SECOND EDITION

WITH 1141 ILLUSTRATIONS
INCLUDING 2 COLOR PLATES

VOLUME I

ST LOUIS
THE C. V. MOSBY COMPANY
1949

COPYRIGHT 1939 1949 BY THE C. V. MOSBY COMPANY

(All rights reserved)

Reprinted April, 1949

(Printed in the United States of America)

Press of
The C. V. Mosby Company
St. Louis

H B BOYD, M D
Chapters IV XVIII, XX, XXI

J F HAMILTON, M.D
Chapters I, XIX

A J INGRAM, M D
Chapter XVI

R. A. KNIGHT, M.D
Chapters XIV XV XXII, XXIII

FRANCIS MURPHEY M.D
Chapter XI, Sections on Neurosurgery In Chapter XIII

D B SLOCUM M.D
Chapter XII

HUGH SMITH, M.D
Chapters V VII VIII, IX, X, XIX

M. N SMITH PETERSEN M.D
Section on Mold Arthroplasty-Chapter XVII

J S. SPEED, M.D
Chapters XIII, XVII

M J STEWART, M.D
Chapter VI

T L. WARING M.D
Chapters II, III, XXIV XXV

All authors are members of the Staff of the Campbell Clinic and faculty of the University of Tennessee except those listed below:

Francis Murphey Memphis, Tennessee; Associate Professor of Neurosurgery University of Tennessee; Formerly Chief Neurosurgical Section, O'Reilly General Hospital, Springfield, Missouri.

D B. Slocum, Eugene, Oregon; Branch Consultant Orthopedic Surgery U S. Veterans Administration, Formerly Chief Amputation Section, Walter Reed General Hospital Washington, D C.

M. N. Smith-Petersen, Boston, Massachusetts; Consultant In Orthopedic Surgery Massachusetts General Hospital.

TO
WILLIS COHOON CAMPBELL
1880 1941

PREFACE TO SECOND EDITION

The primary purpose of this book is to impart pertinent orthopedic information in the light of our present knowledge, by compiling previous and contemporary operative orthopedic techniques infiltrated with personal suggestions variations, and our own original techniques.

We have deviated as much as possible from the concise style in the first edition. There, we wrote in a brief format assuming that the reader could supplement preliminary sketchy discussions with his own personal experience. In this edition however we have written primarily for the fellowship man or resident keeping in mind the limits of his experience and have assiduously set forth preliminary data where we deemed it necessary to apply properly certain surgical techniques. To accomplish this aim less than one-half of the manuscript is preserved in its original form from the first edition. One-third of the illustrations have been eliminated and replaced by twice their number. Three new chapters Preoperative and Postoperative Care Peripheral Nerve Injuries and Amputations have been added. New sections have been written on Mold Arthroplasty Ruptured Intervertebral Discs and Difficult and Unusual Non unions.

Some of our readers may feel that rare or less common lesions occupy too much space and the common operations are treated too lightly. We believe however, that we may rightly presume that the fellows and residents will be well versed in the more common procedures, and will value this book not only for its inclusion of the most recent variations and improvements of these techniques, but even more so as a reference book for these unusual lesions. For it is not so much the deftness in handling the simpler procedures that distinguishes the more competent surgeon, but the ability to diagnose accurately and treat the exceptional cases. In keeping with this merit the index has been carefully prepared to guide the reader to these sections with a minimum of effort. Our addition of an Author's Index should also prove to be of benefit.

If the reader is aware of a current operative technique that he fails to find included in this text he must not hasten to assume that the efficacy of that technique is necessarily unsatisfactory or that we have been negligent. Often several techniques for the same procedure are available with only slight variations and with essentially similar results. Our choice here lay, respectively with those techniques with which we were the most familiar the most recent variation of an old principle those availed with the most detail or in some instances, those accompanied with the best illustrative material.

If we have attributed credit imprudently we shall gladly amend this blunder. We can only add with sincerity that we have tried to recognize and honor our many sources of information. Faced with controversial or contrasting schools of thought we have permitted our amalgamated experiences, and careful consideration to guide us in our selections for this book. Though we have merely acknowledged but not expounded upon opposing views, this was not done with a dogmatic stand rather it was in consideration for the size of this text.

We apologize to our foreign colleagues for the limited and rather incomplete references to their scientific achievements. This is not an intentional slight of the many fine studies and original procedures that undoubtedly have been carried out. The contingencies of war interrupted the flow of literature and information was unobtainable. In our next edition we will make these inclusions.

J S SPEED
HUGH SMITH

Memphis

PREFACE TO FIRST EDITION

The title of this book, "Operative Orthopedics," is not intended to convey the impression that the chief or most important method of treatment of orthopedic affections is open surgery. Although many orthopedic affections are best treated by operative measures alone, the majority are successfully treated by more conservative means. Further, such measures are often essential adjuncts either before or after operation.

This volume has been written to meet the current need for a comprehensive work on operative orthopedics, not only for the specialist, but also for many industrial and general surgeons who are doing excellent work in some branches of orthopedic surgery, and are making valuable contributions to this field.

The evolution of orthopedic surgery has been exceedingly slow as compared to that of surgery in general. Not until aseptic technic had been materially refined was surgery of the bones and joints feasible. The statement is often made that the World War afforded the experience which made possible the rapid development of orthopedic surgery during the past two decades. The surgery of the war, however, was chiefly the surgery of sepsis, there was little of the refined asepsis which is required in reconstruction surgery. Undoubtedly, the demonstration during the war of the necessity and importance of this field led many able men to specialize in orthopedics, and to them considerable credit is due for its subsequent progress.

No classification of orthopedic affections is entirely satisfactory, consequently any arrangement of operative procedures is subject to similar criticism. With the exception of the chapters on Arthroplasty and Arthrodesis *operations described in this text are grouped together according to their applicability to a given affection.* This involves less repetition as to generalities of etiology, pathology and treatment than would be necessary in a classification according to anatomic location. Operative procedures appropriate to two or more affections are described in the discussion of the one wherein they are most commonly employed.

To overcome the too widespread conception of orthopedic surgery as a purely mechanical equation an effort is made in the first chapter of this book to correlate the mechanical, surgical and physiologic principles of orthopedic practice and throughout the book to emphasize the practical application of these physiologic principles. A special chapter has been written on surgical technic, for the purpose of stressing certain details in preparation and after treatment which vary to some extent from those described in works on general surgery. A thorough knowledge of these phases of treatment is a requisite to success. To avoid constant repetition, chapters have been included on apparatus and on surgical approaches, repeated reference is made to these chapters. The after treatment is given in detail for practically all operative techniques. This is a most essential yet too often neglected factor in the success of any surgical treatment.



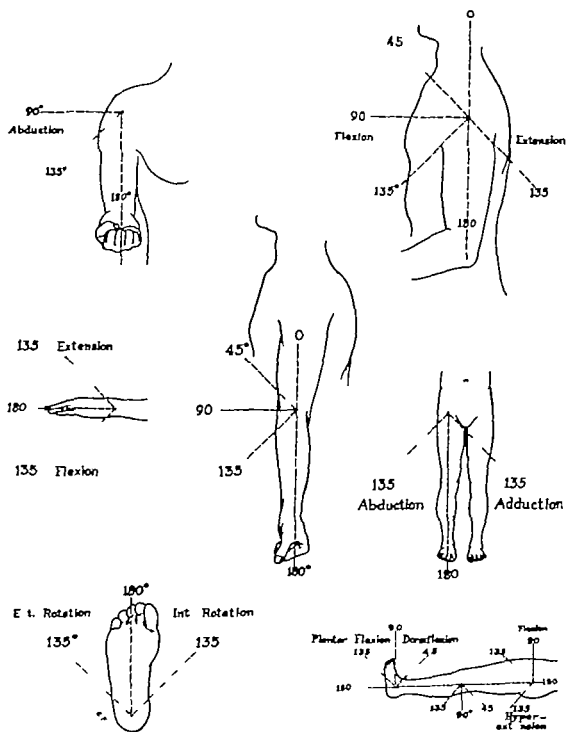

In giving the position or range of motion of a joint, only one system has been followed. With the exception of the ankle and wrist, the joint is in neutral position when parallel with the long axis of the body in the antero-posterior and lateral planes. As the joint proceeds from the neutral position in any direction, the number of degrees in which such movement is recorded decreases progressively from 180 to 170, 160, and so on, to the anatomic limit of motion in that particular direction. To illustrate, complete extension of the knee is 180 degrees, when the joint is flexed 30 degrees, the position is recorded as the angle formed between the component parts of the joint, i.e., the leg and thigh, or 150 degrees. Flexion to a right angle is 90 degrees, and full flexion 30 degrees. In the wrist the joint is at 180 degrees, or in the neutral position when midway between supination and pronation and flexion and extension. In the ankle joint, motion is recorded as follows: the extreme of dorsiflexion 75 degrees, right angle 90 degrees, and the extreme of plantar flexion, 140 degrees.

In some instances the exact end results have been given to the best of our knowledge. So many factors are involved in any one condition that a survey of end results can be of only questionable value unless the minute details of each case are considered. Following arthroplasty of the knee for example, one must consider the etiology, pathology, position of the ankylosed joint, the structure of the bones comprising the joint, the distribution of the ankylosis, and the age of the patient, in estimating the end result in each case. Further a true survey should include the results of *all* patients treated over a period of *many* years, and should be made by the surgeon himself, rather than by a group of assistants, or by correspondence.

In our private clinic and the hospitals with which we are associated, a sufficient amount of material on every phase of orthopedic surgery has been accumulated during the past twenty years or more to justify an evaluation of the various procedures. From this personal experience we also feel that definite conclusions may be drawn in regard to the indications, contraindications, complications and other considerations entering into orthopedic treatment. In all surgical cases, mature judgment is required for the selection of the most appropriate procedure. With this in mind, the techniques which have proved most efficient in the author's experience have been given preference in the text. In addition after a comprehensive search of the literature operative measures have been selected which in the judgment of the author are most practicable.

Although no attempt has been made to produce an atlas of orthopedic surgery an effort has been made to describe those procedures which conform to mechanical and physiologic principles and will meet all individual requirements. In any work of this nature there are sins of omission, also many surgeons in the same field may arrive independently at the same conclusions and devise identical procedures. We have endeavored, however, to give credit where credit was due. If there are errors, correction will gladly be made. In some of the chapters we have drawn heavily from authoritative articles on special subjects: the author gratefully acknowledges his indebtedness for this material. He also wishes to thank those authors who have so graciously granted permission for the reproduction of original drawings.

In conclusion I cannot too deeply express my sincere appreciation and gratitude to my associate Dr Hugh Smith who has untiringly and most efficiently devoted practically all of his time during the past two years to collaboration with me in the compilation and preparation of material, which alone has made this work possible. I also desire to express appreciation to Dr J S Speed for his collaboration on the sections on Spastic Cerebral Paralysis and Peripheral Nerve Injuries to Dr Harold Boyd for anatomic dissections verifying all surgical approaches described, and for his assistance in preparing the chapter on this subject to Dr Don Slocum for his aid in the preparation of the chapter on Physiology and Pathology, to Mrs Allene Jefferson for her efficient editorial services, and to Mr Ivan Summers and Mr Charles Ingram for their excellent illustrations.

WILLIS C CAMPBELL

WE GRATEFULLY ACKNOWLEDGE AND EXPRESS APPRECIATION TO

Our colleagues and contemporaries for their many suggestions constructive criticisms, and contributions of original illustrations and manuscripts

Dr M N Smith Petersen for a valuable section on Mold Arthroplasty

Dr Francis Murphey for an important chapter on Peripheral Nerve Injuries, and a section on Ruptured Intervertebral Discs.

Dr Donald B Slocum for an excellent contribution on Amputations

Dr Winthrop M. Phelps, for reviewing the section on Cerebral Palsy

Dr Herman Fredenhagen, Basle Switzerland, for translations of foreign manuscripts and aid in the preparation of the section on Intramedullary Fixation.

Mrs Allene Jefferson for her excellent editorial services.

Mr C F Ingram, for the preparation of superior illustrative material.

Miss Emily McCurdy librarian of the University of Tennessee

J S S

H. S

CONTENTS

VOLUME I

CHAPTER I

	PAGE
1 PREOPERATIVE AND POSTOPERATIVE CARE - - - - -	1
Preoperative Preparation 1 General Medical Preparation 1 Local Preparation	
4 Postoperative Care 5; General Postoperative Care, 5; Local Postoperative	
Care, 6; Symptoms of Impairment of Circulation from Apparatus, 6, Wound	
Healing 8; Prevention and Treatment of Complications 10 Shock, 10 Sepsis,	
11 Nausea—Vomiting, 12; Anemia, 12 Complications Incident to Prolonged	
Recumbency, 13 Antibiotic Therapy—Sulfonamide Therapy, 16.	

CHAPTER II

APPARATUS - - - - -	18
Casts Routine Plaster of Paris Casts, 18 Skintight Plaster of Paris Casts 20	
Plaster Splints, 21 Plaster Pattern Technic, 21, Walking Casts, 22 Plastic Casts	
and Splints 23 Splints Convalescent Plaster Splints, 23. Braces, 25 Fracture	
Tables, 26. The Foot Casts and Splints, 27 Arch Supports 28 Metatarsal	
Pads, 30 Shoes, 30 Toe Board, 31 The Ankle Casts, 31, Splints, 3° Braces,	
32 T Straps, 34. The Knee Casts, 34; Splints, 35, Braces, 38 Bandages 40	
Skin Traction, 40; Skeletal Traction, 40 The Hip Casts 41 Splints 41	
Braces, 45 Skin Traction, 46; Skeletal Traction, 48 Fixed Traction 48 The	
Spine Sacroiliac Belts, 49 Casts 49 Braces, 53; Traction, 63 The Upper	
Extremity 64. The Shoulder Casts, 64 Splints, 65 Braces, 67 Traction 67	
The Elbow: Casts 67 Splints, 67 Braces 69 The Wrist and Fingers Casts	
70 Splints, 70 Braces, 73. Apparatus for Inducing Motion The Ankle, 73	
The Knee 73 The Hip 77; The Elbow 79	

CHAPTER III

SURGICAL TECHNIQUE - - - - -	80
Operating Rooms 80 Surgical Equipment, 81 Surgical Instruments, 84 Liga-	
tures and Suture Materials, 93 Material for Internal Fixation of Bones 93	
Roentgenograms in the Operating Room 96 Visitors, 98. Aseptic Technic	
Preparation of the Hands 99 Local Preparation of the Patient 99 Draping	
100 Operative Technic, 103 Special Operative Techniques, 107 Tendon Fixation	
and Suture Methods of Tendon Suture 10; Suture of One Tendon to Another	
111 Fixation of Tendon to Bone 112. External Skeletal Fixation, 114 In	
ternal Fixation of Bone, 115. Bone Grafting Indications for Bone Graft 119	
Structure of Grafts, 119 Fate of Grafts 120 Source of Grafts, 122 Bone Bank,	
123 Indications for Various Technics of Bone Grafting 124 Conditions Favor-	
able for Bone Grafting 12; Preparation of Grafts 127 Pneumoroentgenog-	
raphy 133.	

CHAPTER IV

SURGICAL APPROACHES - - - - -	136
The Joints: Toes Approaches to the Interphalangeal Joints, 136 Approaches to	
the Metatarsophalangeal Joint of the Great Toe, 136 Medial Approach, 136	
Dorsomedial Approach, 137; Dorsolateral Approach, 137 Approaches to the Meta-	
atarsophalangeal Joints of the Second, Third Fourth, and Fifth Toes, 137 Tarsus	
and Ankle: Anterolateral Approach, 137; Kocher Approach, 138 Ollier Approach,	
139; Posterior Approach, 139 Medial Approach, 140 Knee Anteromedial Ap-	
proach, 140; Anterolateral Approach, 141 Anterior Approach, 141 'U' Approach	

143 Inverted 'U' Approach 143; Split Patella Approach, 143; Posterolateral and Posteromedial Approaches, 143; Posterior Approach, 144; Jones Approach, 144
 Fisher Anterior Approach, 145 Approaches to the Anterior and Posterior Compartments, 145 Fisher 'U' Approach, 145; Cave Approach, 146. Hip: Anterior Iliofemoral Approach, 146 Lateral 'U' Approach 147 Posterior Approach, 149 Lateral Approach 149 Sacroiliac Joint: Posterior Approach, 151. Spine Approach to the Dorsal Aspect of the Spine, 152. Temporomandibular Joint, 153. Sternoclavicular Joint, 154 Shoulder Anteromedial Approach 154 Anterior Incision Through the Deltoid Muscle 156 Transacromial Approach 15; Saber Cut Approach, 158 Posterior Approach, 159 Approach to Acromioclavicular Joint 162 Elbow Posterolateral Approach 162 Lateral Approach 165 Lateral 'J' Approach 166 Medial Approach With Severance of the Internal Epicondyle 166 Medial and Lateral Approaches, 167 Posterior 'U' Approach, 167 Wrist Dorsal Approaches, 168 Volar Approach, 169; Lateral Approach 169; Medial Approach 170 The Bones Approaches to the Os Calcis: Medial Approach 170 Lateral Approach, 170 'U' Approach, 171; Split Heel Approach, 171; Kocher Approach, 171 Approach to the Tibia, 171. Approach to the Fibula Posterolateral Approach 172. Approaches to the Femur Anterolateral Approach 173 Lateral Approach, 174; Posterolateral Approach, 174; Posterior Approach to the Femur 175 Lateral Approach to the Posterior Surface of the Femur in the Popliteal Space 175 Medial Approach to the Posterior Surface of the Femur in the Popliteal Space 178; Lateral Approach to the Upper Portion of the Femur and Trochanteric Region, 179 Approach to the Ilium 180 Approach to the Ischium, 181 Approach to the Humerus Anterolateral Approach, 181 Approach to Upper and Middle Thirds of the Posterior Surface of the Radius, 182; Approach to the Head of the Radius, 183. Approach to the Ulna: Approach to Upper Third of the Ulna and Proximal Fourth of the Radius 187 Approaches to the Hand and Fingers, 189

CHAPTER V

ACUTE INFECTIOUS (PYOGENIC) ARTHRITIS—WOUNDS OF JOINTS -

191

Operative Measures in Acute Stages: Tarsal Joints Drainage, 194 Ankle: Aspiration, 195; Drainage 195. Knee Aspiration, 198 Drainage, 198 Irrigation, 200; Incision, Irrigation, and Closure 200 Hip: Aspiration, 201; Drainage 201 Complications of Acute Infectious Arthritis of the Hip, 207 Procedures for Residual Stage 212 Arthroplasty 213; Correction of Deformity 213; Stabilization, 214; Equalization of Leg Lengths, 215. Sacroiliac Joint 215. Spine, 215 Sternoclavicular and Acromioclavicular Joints 215. Shoulder: Aspiration 216 Drainage 217 Elbow Aspiration 217; Drainage 218. Wrist: Aspiration, 219; Drainage 219 Wounds of Joints, 220 Subacute or Chronic Infection, 223

CHAPTER VI

TRAUMATIC AFFECTIONS OF JOINTS

227

Internal Derangements of Joints 227 Anatomy and Function of Structures About the Knee Joint, 228 Stability of the Knee Joint, 228 The Mode of Injury of Ligaments of the Knee Joint, 233 Acute Traumatic Synovitis, 235; Lesions of the Semilunar Cartilages Derangements of the Semilunar Cartilages, 237 Conservative Treatment, 243 Excision of Semilunar Cartilages, 245 Regeneration of Cartilage After Excision 251 Discoid External Semilunar Cartilage (Snapping Knee) 253 Cysts of the Semilunar Cartilages, 253 Excision of Cartilage of the Temporomandibular Joint, 254 Ruptures of Ligaments of the Knee 255 Rupture of the Lateral Ligaments, 257; Repair of Acute Ruptures of the Internal Lateral Ligament, 258 Repair of Chronic Rupture of the Internal Lateral Ligament 259 Repair of Acute Rupture of the External Lateral Ligament, 261 Repair of Chronic Ruptures of the External Lateral

Ligament, 261 Rupture of the Cruciate Ligaments, 262 Repair of Acute Rupture of the Cruciate Ligaments 264; Repair of Chronic Rupture of the Anterior Cruciate Ligament 263 Repair of Chronic Rupture of the Posterior Cruciate Ligament, 267 Repair of Chronic Rupture of the Anterior and Posterior Cruciate Ligaments 267 Hypertrophy of Villi and Infrapatellar Fat Pad 210 Loose Bodies in Joints Osteochondritis Dissecans 272 Osteochondromatosis 24; Knee 24; Hip 20 Detached Osteophytes 2 - Loose Bodies Following Fracture - Pellegrini Stieda's Disease, 2 Lesions of the Patella 278. Traumatic Arthritis of the Spine 210 Coccygodynia Painful Coccyx, 230. Traumatic Arthritis of the Shoulder (Baseball Pitcher's Shoulder) 280 Traumatic Arthritis of the Elbow (Baseball Pitcher's Elbow) 281 Traumatic

DISLOCATIONS

CHAPTER VII

CHAPTER VII

Fresh Dislocations 288 Open Reduction of Dislocation of First Metatarsophalan-
geal Joint 288 Open Reduction of Dislocation of Tarsometatarsal Joints 288
Open Reduction of Dislocation of Midtarsal Joints 289 Open Reduction of
Subastragalar Dislocation 289 Dislocations of the Ankle 290 Open Reduction of
Anterior Dislocation of the Knee 290 Open Reduction of Posterior Dislocation
of the Hip 291 Open Reduction of Anterior Dislocation of the Hip 293 Open
Reduction of Posterior Dislocation of the Hip with Fracture of the Acetabulum,
293 Open Reduction of Central Dislocation of the Hip 297 Open Reduction of
Posterior Dislocation of the Hip With Fracture of the Neck, Trochanter or
Shaft 298 Aseptic Necrosis of the Head of the Femur Following Dislocation
or Fracture Dislocation of the Hip 298 Dislocations of the Spine 303.
Upper Extremity Open Reduction of Dislocation of the Head of the Radius
303; Open Reduction of Dislocation of the Head of the Radius With Frac-
ture of the Upper Third of the Ulna (Monteggia Fracture) 304 Open Re-
duction of Anterior Dislocation of Semilunar Bone 304 Dislocation of the
Os Magnum With or Without Fracture of the Scaphoid Bone 307 Open Re-
duction of Dislocation of the Metacarpophalangeal Joint of the Thumb 307
Open Reduction of Finger Joints, 308 Recurrent or Habitual Dislocations
303; Recurrent Dislocation of the Ankle 309 Recurrent Dislocations
Dislocation of the Shoulder 315 Temporomandibular Joint 314 Recurrent
Shoulder 325 Recurrent Dislocation of Elbow 325 Recurrent Dislocation of the
Carpometacarpal Joint of the Thumb 326 Recurrent Dislocation of the
carpophalangeal Joint of the Thumb 327 Unreduced Dislocations Open Re-
duction of Old Unreduced Fracture Dislocation of the Ankle 328 Open Reduc-
tion of Old Unreduced Dislocation of the Knee 328 Open Reduction of Old
Unreduced Dislocation of the Patella, 329 Open Reduction of Old Unreduced
Dislocation of the Hip 329 Open Reduction of Old Unreduced Dislocation of
the Hip With Fracture of the Acetabulum 331; Open Reduction of Old Unre-
duced Dislocation of Temporomandibular Joint 331; Open Reduction of Old Unre-
duced Dislocation of the Shoulder 332 Open Reduction of Old Unreduced
Fracture Dislocation of the Shoulder 335 Open Reduction of Old Unreduced
Dislocation of the Elbow 336 Open Reduction of Malunited Fractures of the
Ulna With Old Unreduced Dislocation of the Head of the Radius (Monteggia
Fracture) 339 Open Reduction of Old Unreduced Posterior Radiocarpal Dis-
location, 339 Unreduced Dislocation of Os Magnum With or Without Fracture
of the Scaphoid Bone 340 Open Reduction or Excision of Old Unreduced An-
terior Dislocation of the Semilunar Bone 340; Open Reduction of Old Unre-
duced Carpometacarpal Dislocation 340 Relaxed Dislocations Dislocation of
the Distal Tibiofibular Joint 343 Dislocation of the Proximal Tibiofibular
Articulation 345 Dislocation of the Sternoclavicular Joint 346; Excision of
the Meral Pad of the Clavicle 348 Dislocation of the Acromioclavicular

Joint 349; Excision of the Outer End of the Clavicle 355	Unreduced Anterior Dislocation of the Head of the Radius 356	Dislocations of the Distal Radio-Ulnar Joint, 355	Pathologic Dislocations, 355.
--	--	---	-------------------------------

CHAPTER VIII

FRACTURES

361

Internal Fixation of Fractures: Plate and Screws, 364; Intramedullary Fixation of Diaphyseal Fractures 367 General Principles of Intramedullary Fixation 371. Fractures in Children, 374. Compound Fractures, 374 Treatment of Gas Gangrene 379 Surgical Treatment of Fractures; Metatarsal Bones, 380. Tarsal Bones 383. Fractures of the Astragalus, 383, Fractures of the Body of the Astragalus 386. Os Calcis 389 Fractures of the Ankle: Bimalleolar or Pott's Fracture, 391 Trimalleolar or Cotton's, Fracture, 393 Fracture of the Anterior Margin of the Tibia at the Ankle Joint, 394 Explosion Fractures of the Ankle 395. Shaft of the Tibia Long Oblique or Spiral Fractures of the Tibia, 397 Short Oblique or Transverse Fractures 398 Segmental Comminuted or Third Fragment Fractures, 399 Condyles of the Tibia Fracture of the Lateral Condyle of the Tibia, 401 Fracture of the Medial Condyle of the Tibia 400, Fractures of Both Condyles of the Tibia, or Inverted Y or T Fractures, 406. Fibula Avulsion Fractures of the Proximal End of the Fibula, 406. Patella Approach and Technic Common to Most Procedures, 409 Transverse Fracture of the Patella, 409; Circumferential Wire Loop 408; Wire Loop Through Both Fragments 410; Comminuted Fractures of the Distal Half of the Patella 410 Complete Excision of Patellar Fragments, 411. Osteochondral Fractures of the Knee 411 Lower Third of the Femur: T Fractures of the Condyles of the Femur 412 Fractures of the Medial Condyle of the Femur 414 Fracture of the Lateral Condyle of the Femur 415 Fracture of the Posterior Condyle of the Femur 415 Separation of the Lower Femoral Epiphysis, 416 Fracture of the Shaft of the Femur With Partial Separation of the Epiphysis, 417 Shaft of the Femur 417 Fractures of the Hip 425. Trochanteric Fractures (Subtrochanteric Peritrochanteric, Intertrochanteric), 426. Technic of Internal Fixation of Trochanteric Fractures, 428. Fractures of the Neck of the Femur 435 Technic of Internal Fixation of Fractures of the Neck of the Femur 439 Infections Following Internal Fixation of Fractures of the Neck of the Femur 449 Fractures of the Neck of the Femur in Children 449 Fractures of the Pelvis, 450 Lumbar and Dorsal Spine 450 Fractures of Lumbar or Dorsal Spine With Physiologic Block of the Cord, 450. Dislocation or Fracture-Dislocation of the Lumbar Spine 453. Cervical Spine Skeletal Traction for Fractures or Fracture-Dislocations of the Cervical Spine 455. Dislocations of the Cervical Spine Reduction of Dislocation by Manipulation 457 Reduction of Dislocation by Skeletal Traction, 457 Open Reduction of Dislocation, 458. Fracture-Dislocation of Cervical Spine 460. Dislocation of the First Cervical Vertebra (Atlas) 463. Sternum, 465. Clavicle 466 Fractures About the Shoulder Fracture of the Glenoid and Neck of the Scapula, 467 Fracture, Epiphyseal Separation or Fracture-Dislocation of the Head of the Humerus, 467 Comminuted Fracture of the Head of the Humerus, 469; Comminuted Fracture-Dislocation of the Shoulder 469 Shaft of the Humerus 472. Lower Extremity of the Humerus: T Fractures, 476 Side-Swipe Fractures, 479 Fractures of the Articular Surface of the Humerus, 480; Fractures of the Humeral Condyles in Children 481 Supracondylar Fractures 483; Fracture of the Medial Condyle of the Humerus, 485; Fracture or Epiphyseal Separation of the Medial Epicondyle of the Humerus 486 Fracture or Epiphyseal Separation of the Medial Epicondyle of the Humerus With Displacement Within the Elbow Joint, 486; Fracture of the Lateral Condyle of the Humerus, 487; Fractures of the Humeral Condyles in Adults 488. Radius and Ulna Fracture of the Olecranon, 489 Excision of the Olecranon 492; Fractures of the Head and Neck of the Radius in Adults 494; Fractures of the Neck of the Radius in Child

dren 403	Fracture of the Upper Third of the Ulna With Anterior Dislocation of the Head of the Radius (Monteggia Fracture), 403; Fractures of the Upper End of the Ulna With Anterior Dislocation of the Head of the Radius in Children 500	Fractures of the Shaft of Radius and Ulna 500; Intramedullary Fixation of Fractures of the Forearm, 502; Colles' Fracture, 507	Carpal and Metacarpal Bones 507	Fracture of the Metacarpal Bones 507
----------	---	--	---------------------------------	--------------------------------------

MALUNITED FRACTURES -

CHAPTER IX

SURGICAL FRACTURES -
 Surgical Treatment of Malunited Fractures -
 tarsal Bones 517 Tarsal Bones 510 Astragalus Malunion of the Neck of the Astragalus 520 Malunion of the Body of the Astragalus 522. Os Calcis Salastagalus Arthrodesis 523 Malunited Fractures About the Angle: Refracture of Bimalleolar or Pott's Fracture 527 Supramalleolar Osteotomy for Pott's Fracture 530 Correction of Diastasis of the Tibia and Fibula With or Without Refracture 531 Refracture of Trimalleolar (Cotton's) Fracture 532 Arthrodesis for Malunited Fracture of the Ankle 533 Correction of Deformities From Injury of the Lower Tibial Epiphysis, 533 Shafts of the Tibia and Fibula, 530. Condyles of the Tibia, 537; Inverted Y Fractures of the Condyles of the Tibia 540 Deformities From Injury of the Upper Tibial Epiphysis Correction of Genu Recurvatum 542. Patella 545. Condyles of the Tibia and Fibula, 530. Lateral Condyle of the Femur 540; Malunion of Medial Condyle of the Tibia 548; Malunion of Lateral Condyle of the Femur 548 Malunion of Tibia With Angulation 550 Malunion With Excessive Overlapping in Good Alignment 552 Malunion With Excessive Overlapping in Good Alignment 552 Upper Third of the Femur 550 Malunited Trochanteric Fractures of the Femur 550 Intertrochanteric Osteotomy for Coxa Vara and Rotation Deformity 553 Intertrochanteric Osteotomy for Coxa Vara and Rotation Deformity 553 Malunion of Cervicoprochanteric Fractures of the Femur in Children and Adults 558. Pelvis Malunion of the Acetabulum With Central Dislocation, 559 Malunion of the Superior Rim of the Acetabulum With Dorsal Dislocation 560 Malunion of the Clavicle 561. Humerus Malunion of the Anatomical Neck of the Humerus 561 Malunion of the Surgical Neck of the Humerus 562 Malunion of the Middle Third of the Humerus, 563 Lower Extremity of the Humerus 564 Condyles of T Fractures or Malunion of Medial Condyle 564 Malunion of Medial Epicondyle 563 Malunion of Lateral Condyle 565 Supracondylar Fractures of the Humerus 568 Malunion With Posterior Displacement 570 Malunion With Loss or Increase of the Carrying Angle 570 Malunion of the Head of the Radius 571 Upper Third of the Radius and Ulna 571 Malunion of the Head of the Radius (Monteggia Fracture) 571; Malunion of the Head of the Radius and Ulna 573 Shafts of the Radius and Ulna 573 Malunion of the Radius and Ulna in Adults, 578 Malunion at the Middle and Lower Thirds of the Radius 578 Malunion of the Shaft of the Ulna 578 Malunion of the Radius and Ulna in Children 574; Malunion of the Radius and Ulna, 580 Osteotomy and Bone Graft 581 Single Onlay Graft—Dual Onlay Graft 58 Resection of the Distal End of the Ulna 590 Arthrodesis 591; Malunion of Reversed Colles' Fracture (Smith's Fracture) 591; Derangement of the Distal Radio-ulnar Joint 591 Repair of the Ligamentous Structures 592 Correction of Malalignment Angulation or Disproportion in Length of the Radius and Ulna, 593 Arthritis, 593. Wrist and Hand Malunion of the Carpal

Bones, 599	Malunion of the Metacarpal Bones, 599	Malunion of Fracture-Dislocation of Carpometacarpal Joint of the Thumb (Bennett's Fracture), 599;
Malunion of the Phalanges of the Fingers	600	

CHAPTER X

DELAYED UNION AND NONUNION OF FRACTURES - - - - -	606
---	-----

Delayed Union of Fractures: Onlay Bone Graft Without Internal Fixation	610
Drilling of Fragments for Delayed Union, 611	Nonunion of Fractures, 613.
Preoperative Considerations	Preoperative Reconditioning of the Extremity 613
The Relation of Active Infection and Skin Defects to Bone Grafting, 614	Status of the Bones Prior to Bone Grafting 615
Nonunion With Healed Infection 616	Technics of Bone Grafting 617
The Onlay Bone Graft 619;	Delayed Onlay Graft, 624;
Onlay Bone Graft Without Internal Fixation, 625.	Dual Onlay Graft 625.
The Inlay Bone Graft; Sliding Inlay Graft, 629	Inlay Graft, 630
Diamond Inlay Graft 630.	Massive Sliding Graft, 630.
Intramullary Bone Graft, 632.	Oblique Ununited Fractures, 634.
Ununited Fractures of the Long Bones and Special Regions 635.	Ununited Fractures of the Metatarsal Bones, 635.
Ununited Fractures of the Internal Malleolus 635.	Ununited Fractures of the Tibia, 637
Ununited Fractures of the Patella, 640	Ununited Fractures of the Femur: Ununited Supracondylar Fractures of the Femur, 640
Ununited Fractures of the Shaft of the Femur 644	Ununited Subtrochanteric Fractures 645
Ununited Peritrochanteric and Intertrochanteric Fractures of the Femur, 646.	Ununited Fractures of the Neck of the Femur 648
Considerations Preliminary to Surgery 651.	Operative Technics 653.
Osteosynthesis for Ununited Fractures of the Neck of the Femur 654	Closed Osteosynthesis, 657
Open Osteosynthesis 658	Brackett Operation, 659
Reconstruction Operation, 661	Whitman Reconstruction Operation 663;
Colonna Reconstruction, 664	Albee Reconstruction, 666
Trochanteric Arthroplasty 668.	Osteotomy 670
High Osteotomy, 672;	Low Osteotomy—Schanz, 676.
Osteotomy Osteosynthesis, 679	Arthrodesis, 683.
Ununited Fractures of the Mandible: Sliding Graft, 684;	Inlay Graft, 684
Ununited Fractures of the Clavicle 685.	Ununited Fractures of the Humerus
Ununited Fractures of the Upper Third of the Humerus 686;	Ununited Fractures of the Shaft of the Humerus, 688
Ununited Fractures of the Condyles of the Humerus 691	Ununited Fractures of the Upper Third of the Ulna With Dislocation of the Head of the Radius (Monteggia Fracture) 691
Ununited Fractures of One or Both Bones of the Forearm, 691	Ununited Fractures of Proximal End of Ulna, 694
Ununited Fractures of the Distal End of the Ulna 696.	Ununited Colles' Fracture 696.
Ununited Fractures of the Carpal Scaphoid	Drilling Operation 697
Excision of One or Both Fragments	Excision of Proximal Row of Carpal Bones, 698;
Bone-Graft Operation, 699	Arthrodesis of the Wrist, 701.
Difficult and Unusual Nonunions	Bridging of Bone Defects, 703.
Bone-Grafting Technics for Defects or Difficult Nonunions: Whole Fibular Transplants, 705;	Dual Onlay Bone Graft, 707;
Hemicylindrical Apposing Massive Grafts 708	Massive Apposing Hemicylindrical Grafts for Defects of the Tibia 710
Massive Apposing Cylindrical Grafts for Defects of the Femur 711.	Defects of the Fibula, 715
Difficult Nonunions or Defects of the Tibia 716	Difficult Nonunions or Defects of the Femur 719
Difficult Nonunions or Defects of the Humerus 19	Difficult Nonunions or Defects of the Radius and Ulna, 723.
Ununited Colles' Fracture, 72	Defects of the Metacarpal Bones 728.
Defects of the Mandible 729	

CHAPTER XI

PERIPHERAL NERVE INJURIES

Effects of Peripheral Nerve Injuries 736	Pathology 3	Diagnosis, 737
General Considerations of Treatment 738.	Surgical Technic	Endoneural Neurolysis 741
Partial Neurotomy 742	Neurotomy 743	Methods of Overcoming

Gaps Between Nerve Ends	744	Technique of Neurosurgery, 740. Sciatic Nerve	
747 Peroneal Nerve	750	The Tibial Nerve	753
Brachial Plexus	755	Operation for Paralysis of the Serratus Magnus Muscle	
61. Radial Nerve	762	Tendon Transplantation for Paralysis of Muscles Supplied by the Radial Nerve	766
Ulnar Nerve	769	Transference of the Ulnar Nerve for Paralysis of Muscles Supplied by the Median and Ulnar Nerves	774
8 Tendon Transference for Paralysis of Muscles Supplied by the Median Nerve	778	Tendon Transference to Restore Opposition	779
Tendon Transference for Paralysis of the Ulnar Nerve	783	Causalgia	783.

CHAPTER XII

AMPUTATIONS

Levels of Amputation in the Upper Extremity		The Fingers, 789; The Wrist	787
90 The Forearm	82	The Elbow, 793; Upper Arm, 793	
Forequarter Amputation	793	Levels of Amputation in the Lower Extremity	794
The Foot	794	The Ankle	795
The Thigh	796	The Hip	797
Closed Amputation: Fingertip Amputations	800	Closed Amputation	797
Amputation Through the Carpus	801	Disarticulation of the Metacarpal Bone	801
Amputation Through the Forearm	802	Amputation Through the Wrist	802
Amputation of the Shoulder	803	Forequarter Amputation	803
The Lower Extremity Amputation Through the Humerus	803	Cineplastic Amputation at the Base of the Proximal Phalanx	810
Amputation of a Single Metatarsal	811	Transmetatarsal Amputation, 811	
Boyd Amputation	814	Amputation Through the Foot, 812	
Amputation Through the Middle Third of the Leg	815	Amputation Through the Upper One-Third of the Leg	818
Disarticulation of the Knee (Hogers), 818.		End Bearing Amputations, 824.	
Disarticulation of the Hip	824	Hindquarter Amputation, 828.	
Open Amputation Principles of Open Amputation, 830		Circular Open Amputation, 831	
Open Amputation of the Forefoot in the Presence of Vascular Disease	832.	Open Disarticulation	
Open Disarticulation of the Knee	833.	Open Disarticulation at the Hip	
Skin Grafts,	834.		

VOLUME I

CHAPTER I

PREOPERATIVE AND POSTOPERATIVE CARE

Much of the following discussion may seem elementary and superfluous. We wish, however, to point out the necessity for the most meticulous observance of every detail of the preoperative preparation, the technic of the surgery, and the postoperative treatment. Since each is vital, not only to the actual execution of the operation, but also to the prevention of subsequent complications, the neglect or careless performance of a single detail may undo all that the most skillful surgeon is able to accomplish.

PREOPERATIVE PREPARATION

The requirements of proper treatment begin with the examination and preoperative care of the patient. Regardless of the nature of the operation to be performed, the patient's general condition should first be thoroughly studied. If this is satisfactory elaborate preparations are unnecessary; the routine measures are sufficient. The preoperative care of patients in poor physical condition must be governed by the demands of the individual case. The subsequent discussion will deal particularly with the latter.

General Medical Preparation

The records of orthopedic patients usually include accurate and complete details of the local condition, yet neglect the past and present history and the findings on examination of the other systems. In considering any patient for surgery, attention is too often centered upon the local condition, with entire disregard of general conditions which may have a tremendous bearing upon the outcome. All factors, both local and general, which may influence the patient's convalescence and ultimate recovery should be carefully evaluated. Fortunately, the latitude of chance has been broadened to some extent during the past few years by improvements in surgical technic, methods and means of internal fixation of fractures, and by progress in the science of anesthesiology.

A common sense appraisal of the patient's attitude and desire to get well is a requisite to successful surgery. Elaborate psychologic studies are unnecessary. Emotional instability, personality deviations, or subconscious or conscious mental reservations regarding surgery however may adversely affect the end result. The majority of orthopedic operations demand the cooperation and the expenditure of considerable effort on the part of the patient during the convalescent period. The benefits of the most skillfully performed reconstruction procedure can be nullified by an uncooperative patient.

An adequate diet is of paramount importance. In the appraisal of the surgical risk in elderly individuals, this is especially true. Many of these pa-

tients suffer from clinical and subclinical avitaminosis incident to poor eating habits or to some more or less minor illness which is accompanied by anorexia. Poor mastication, also often contributes to the state of malnutrition. This vicious cycle frequently results in a state of hypoproteïnemia. Obviously all such physiochemical defects should be corrected if feasible before the patient is subjected to surgery.

A history of allergic reactions, including hay fever, asthma, urticaria, and serum sensitivity may prove invaluable in the selection of certain types of treatment, such as prophylactic serum therapy. Fortunately, most of the manufacturers of biological antisera have treated the sera so as to alter the species (despeciated) and thus have materially reduced the danger of anaphylaxis. Similarly one should determine whether the patient has any drug idiosyncrasies. Many patients will thus be saved considerable annoyance from drug rash or from attacks of nausea and vomiting. Common offenders are the opiates, cinchona derivatives, and one or more of the barbiturates.

Every candidate for surgery should be closely questioned for evidence of a previous cardiovascular renal disease. If such evidence is found, the indicated system or systems should be investigated by appropriate clinical and laboratory tests, and the ability of the affected part to withstand the burden to be imposed upon it by the contemplated surgical procedure, should be weighed. If, in the history or on physical examination, evidence of myocardial disease is found an electrocardiographic tracing should be made. Also if the history leads one to suspect kidney damage, blood chemistry studies, such as blood urea and non-protein nitrogen determinations are indicated. If glycosuria is found, further blood studies should be carried out to establish the presence or absence of diabetes mellitus.

If the occasion demands, special studies, such as roentgenograms of the lungs, or thorough appraisals of the competency of the blood supply to an extremity should be made.

A hemoglobin estimation, total white cell and differential blood counts, Wassermann, Kline, or Kahn tests, and a urinalysis should be made routinely prior to either major or minor operations. The patient's blood should be typed and, if a female in the child-bearing age, the Rh factor should be determined. Blood of an individual with an opposite Rh factor should not be given for example if a female recipient's blood is Rh negative only blood from an Rh negative donor is suitable. In every major operation on the thigh, hip, spine, or shoulder blood which has been cross-matched with that of the patient should be available for use at a moment's notice. We give blood transfusions to all elderly individuals during major operations. The coagulation time and bleeding time should also be investigated routinely before surgery is undertaken, to determine the presence of hemophilia or any disease of a purpuric nature, and if necessary a platelet count should be made.

Preoperative Preparation of Elderly Patients—In rendering an opinion as to the approximate surgical risk in individuals who have passed sixty years of age, it is well among other things, to give a high score to the patient who is mentally alert, with bright facial expression and bright eyes, whose skin has a good turgor, who is well hydrated, and who has a relatively normal blood pres-

sure The patient with hypotension, malnutrition, anemia, fast pulse, loose skin with low turgor, dehydration, and sluggish mental faculties, is a poor surgical risk These patients should receive restorative and supportive measures before any major surgical procedure is undertaken One or more pints of blood should be given, together with amino acids externally or parenterally if blood proteins are low, and 5 per cent glucose intravenously every eight to twelve hours until water balance is restored In the arteriosclerotic, mentally sluggish patient, nicotinamide, given orally, 100 mg three or four times every twenty four hours, with cortical extract (Cortate), 5 mg hypodermically every twelve hours for five doses and then daily for five doses appears to be of definite value



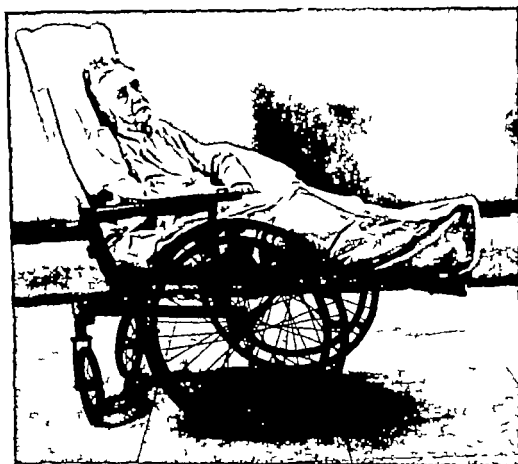

Fig. 1.—As a surgical risk, give a high score to the elderly patient whose skin has a good turgor, who is well hydrated and mentally alert, and who has a relatively normal blood pressure. Patient, aged 91 years, up in wheel chair on first postoperative day after nailing of fracture of hip. Her physiologic age is less than her chronologic age.

To prevent meteorism Prostigmine should be given orally 15 mg every four hours the day before surgery, and hypodermically (ampule form 1:4000 or 1:2000 dilution) for two or three days following surgery If ileus develops despite these measures, 0.5 c.c. of Pitressin followed in 20 minutes by a flatus enema, will bring relief unless intestinal obstruction is present. Lyo B-C is an effective vitamin preparation both before and after operation, particularly in the elderly individuals. The dried material dissolved in 5 c.c. of water may be added to a quart of glucose and given intravenously or may be dissolved in 2 c.c. of water and given intramuscularly once daily The patient seems to have less meteorism while receiving this preparation.

In the presence of impending myocardial failure, the patient should be digitalized prior to operation. Digitoxin (Digitaline Natuelle) 0.8 mg. to 1.2 mg. as an initial dose will digitalize the patient within eight to twelve hours. Thereafter 0.1 mg. tablet daily or every other day will suffice to maintain digitalization.

The preoperative preparation of the average diabetic patient is no longer difficult. If diabetes is first discovered at the time of the patient's admission for surgery, one should take time to study the diabetic condition as to its severity, controllability and intractability, unless emergency surgery is required. If one is in doubt as to which is more important, the diabetes should be studied first and brought under control, the dosage of insulin being standardized and stabilized, before operation. Too much emphasis cannot be placed upon the importance of keeping the diabetic patient well hydrated at all times. If this can not be done orally fluids may be given intravenously. If saline or glucose is given parenterally regular insulin should be given hypodermically in the ratio roughly of one unit of insulin to two grams of dextrose, in order to facilitate metabolism of the excess glucose.

Local Preparation

For the average operation, the skin is thoroughly cleansed twelve hours previously with green soap and water, shaved well above and below the contemplated operative field, and sponged with fat-solvent solutions, such as benzine or gasoline. These solutions are then thoroughly removed with ether to prevent a chemical dermatitis. The operative field is next painted with half-strength tincture of iodine, which in turn is removed with 70 per cent alcohol. In applying antiseptics to the skin of blonde individuals, one must be exceedingly careful to remove all excess solutions, particularly tincture of iodine otherwise, a chemical dermatitis will result and necessitate postponement of the operative procedure. One should also avoid applying tincture of iodine to skin which has previously been covered with an ordinary mercurial preparation. Similar precautions must be observed in the operating room. Sterile towels are applied with careful aseptic technic and firmly affixed with rolled bandages and adhesive tape, to preclude exposure of the prepared area.

For operations about the hands or feet, the skin, including all recesses, must be scrupulously cleansed, and the nails trimmed. Children from rural districts who have been going barefoot should be prepared in this manner for a period of at least two or three days before any operation about the feet is undertaken. As an additional precaution the feet should be soaked in 0.25 per cent chloroxene solution for twenty minutes three times daily. To these patients without exception, an immunizing dose of tetanus antitoxin should be administered the day before operation. We have had three deaths from failure to observe this precaution one of the patients had been prepared for two days, and the other had received preoperative preparations over a period of one week. The use of tetanus toxoid alone is not appropriate the time required to build up an active immunity by toxoids unnecessarily delays the operative procedure.

Patients who have worn casts and splints for a long period of time, and whose skin is therefore dirty and exfoliated, should be prepared for a period of

three to seven days. A green soap poultice is applied to the skin for twenty four to forty-eight hours, and followed by daily gentle cleansing with water until every vestige of loose skin has been removed. After thorough cleansing the skin is exposed to the air and to dry heat at frequent intervals until its texture and appearance are relatively normal. No solutions are applied until one or two days before operation, as half strength antiseptics are used, there should be no irritation.

The various regions are prepared for operation as follows. If the operation is to be on the foot and ankle, the extremity should be prepared to the knee and if on the knee the area of preparation should extend from the ankle to the groin. When a graft is to be removed from the tibia, the entire leg should be prepared from above the knee to well below the ankle.

For operations about the hip preparation should extend from the midline of the abdomen at the level of the umbilicus well around the back, including the buttock on the affected side, and down to the knee. All hair should be shaved from the pubis and the region of the gluteal cleft, as well as from the abdomen, thigh, and back.

The area of preparation for operations on the sacroiliac and lumbosacral regions should cover the back from the proximal end of the gluteal cleft to the level of the middorsal vertebrae. For other areas of the spine the back should be prepared at least five vertebrae above and five below the operative field and laterally well over the chest.

Operations on the shoulder call for preparation from the base of the neck and upper third of the sternum to the elbow, and posteriorly over the scapula, special attention being given to the cleansing of the axilla. Preparations for operations on any area distal to the shoulder should include the arm, forearm wrist, and hand.

In general hospitals preparatory measures are often poorly executed, the chief errors being inadequate shaving irritation of the skin by shaving or scrubbing and failure to prepare a sufficient area. If an additional area must be prepared on the operating table, the preliminary preparation is a waste of time.

POSTOPERATIVE CARE

Efficient after treatment calls for a corps of well trained and intelligent nurses who are familiar with the possible complications attendant upon various orthopedic operations. Much anxiety and apprehension on the part of the surgeon, and many embarrassing and unnecessary complications may be avoided by frequent observations. At no time are the services of an intelligent nurse of more value to a patient than during the immediate postoperative period. She should know and be on the alert for signs of shock or other complications, and should institute nursing measures and notify the surgeon forthwith, the surgeon should include in his postoperative orders sufficient information to give the nurse a comprehensive idea of the proper treatment. The orders should concern first, the patient's general condition and second, the local condition.

General Postoperative Care

Water balance should be maintained by means of 5 per cent glucose, with or without physiologic saline, every eight to twelve hours, depending on the

patient's requirements. If the patient is losing chlorides by emesis or Levine tube, the glucose should be given in physiologic saline otherwise infusions of glucose in saline and water alternately will suffice. In maintaining water balance by parenteral fluids one should check the blood chloride to prevent edema incident to a preponderance of sodium ions. When necessary vitamins, such as Lyo B-C may be added to the glucose solution. If thiamine chloride is given intravenously caution must be exercised to avoid severe and possibly fatal reaction.

Suction should be employed when necessary as a precaution against the aspiration of foreign material into the lungs. A mixture of 95 per cent oxygen and 5 per cent carbon dioxide should be given in amounts sufficient to combat cyanosis, to prevent atelectasis and to facilitate deeper inspiration until the patient reacts from the anesthesia. If the patient is slow in regaining consciousness as is sometimes observed following the administration of sodium pentothal two or three ampules (3 mg each) of pierotoxin in a quart of glucose may be given intravenously. Much larger amounts have been given in divided doses to the deeply narcotized patient, with beneficial effect. Coramine and metrazol are also good analeptic agents. As a safeguard against hypostatic pneumonia, explicit orders should be given to have the patient's position changed every two hours during the day and every three or four hours during the night. This is particularly important in elderly individuals.

In many cases, operations are performed on bones which were formerly the site of an infectious process. Although the disease may not have been active for years, the possibility of relighting a dormant infection and thereby inducing serious complications both locally and generally, is ever present. For these patients antibiotic therapy is routinely administered before and after operation. Antibiotics are also frequently employed to prevent postoperative infection following extensive traumatic surgical procedures.

Local Postoperative Care

Orders relative to the patient's local condition should include adequate information as to the exact position in which the patient and the member should be maintained. While the operation is in progress, preparations should be made in the room for the reception of the patient. Bradford frames, fracture beds, or various types of suspension apparatus should be in readiness for use if needed.

When casts are applied a heat cradle or cast drier should be placed across the cast routinely to insure rapid drying. After twelve to twenty four hours the patient should be turned on the abdomen with care to avoid breaking the cast, and the posterior surface of the cast dried in a similar manner. In operations upon the distal portion of the extremities the elevated position helps to prevent excessive postoperative swelling and reaction.

Symptoms of Impairment of Circulation From Apparatus

After the application of any apparatus, whether splint brace, or cast, for an acute condition or following operation the patient must be carefully watched for signs of constriction of circulation. When splints have been applied to the upper or lower extremity the fingers or toes should be under constant surveillance.

lance until all danger of pressure induced by swelling from an acute reaction has passed. This requires from three to four days, and in some cases a week. There are a few cardinal signs which should be known to every physician nurse or attendant (1) Pain extreme or excruciating, (2) cyanosis or blanching (3) swelling, (4) depressed local temperature, (5) diminished sensation, (6) loss of motion and (7) sudden unexplainable elevation of temperature



Fig. 2.—Method of suspending long leg cast in elevated position. Provides patient with some freedom of movement.

The majority of patients complain of pain, some more than others, but in tense continuous pain in one locality should be investigated that the possibility of a serious complication from pressure may be excluded. Cyanosis is an indication of venous stasis, usually from superficial pressure. Anemia, or sudden blanching indicates impairment of the arterial circulation possibly thrombosis, and may therefore be of grave consequence. Swelling and depressed local temperature are significant only when associated with other signs. Diminished sensation, if slight, is not serious, but complete loss of feeling usually points to damage to the nerves, especially if associated with loss of motion in a previously functioning member

Diligent and constant care should be given by a competent attendant the physician should be notified at once if any of the above signs are observed. In the presence of constriction, a portion of the splint or cast should be removed at once to permit inspection. If no improvement takes place, the entire apparatus must be removed and the position of the limb changed. Undoubtedly by careful observation and postoperative treatment, many limbs may be saved from permanent and unnecessary impairment and many disastrous complications may be averted.

Arterial Obstruction.—Occasionally, obstruction of the arterial blood supply to an extremity occurs as a direct result of trauma. Whether the arterial phenomenon is the result of a laceration of an artery with thrombosis, or severe vasospasm even the exact location of the pathology may be purely relative without the aid of arterial radiograms. In any case, steps should be taken immediately to release the reflex spasm by one of the following methods: (a) paralumbar sympathetic ganglion block by means of a local anesthetic (caine 1 per cent) (b) continuous caudal anesthesia (metycaine 1.5 per cent) (c) continuous regional spinal anesthesia, (d) surgical excision of the involved artery. We relegate the surgery of arterial obstruction to those who are versed in this field.

The efficacy of one of the above methods of therapy was illustrated in a case of a boy aged sixteen, who was admitted to the clinic six days after a ball injury which resulted in an epiphyseal separation of the proximal epiphysis. The injury was followed by loss of function, loss of pulse, severe pain and anesthesia almost to the knee. The skin was cold over the lower fifth of the leg. Continuous caudal anesthesia with metycaine 1.5 per cent was instituted and continued for seven days and nights. Thereafter amputation below the knee was possible.

If the arterial spasm incident to the trauma is not relieved within eight to twelve hours from the time of the accident, one may be certain that a substantial portion of the extremity distal to the site of trauma will be lost. On the contrary if vascular spasm can be released within the first six to ten hours the prospect of preserving the extremity is favorable.

Wound Healing

Primary healing of a wound is dependent upon two factors. The first is the virulence and number of organisms in the wound despite observance of strictly aseptic technic the absolute sterility of the wound is always questionable. The second factor in primary healing is the resistance or defense mechanism of the individual both locally and generally. The repair powers in bone are slowly mobilized and are not comparable to those in the abdomen and soft tissues. For this reason, every effort should be made to follow an aseptic technic which will interfere with the local defense mechanism to the least possible degree. Briefly the following points should be observed:

1. **Trauma.**—The technic should be as atraumatic as possible. Excessive blunt dissection and rough handling or crushing of the tissues adds an unnecessary burden of repair increases the postoperative reaction both systemic

and locally, and leads to fibrous tissue formation in the operative field which may add to the difficulty of subsequent procedures.

2. Hemostasis—Hemostasis should be secured with a minimum amount of suture material. In many cases, needless ligatures and the necrosis incident thereto may be obviated by gentle pressure or packing. When employed, ligatures should be so placed as to strangle the soft tissues as little as possible.

3 Foreign Material—During many operations upon bone wherein drilling is necessary, small particles of bone are scattered through the soft tissues of the wound. Loose fragments of bone, either in the joints or soft tissues, act as foreign bodies and a source of irritation and are not conducive to healing. To prevent dissemination and facilitate complete removal of loose particles of bone, the area may be packed off with small sterile sponges. Regardless of how inert foreign material such as wires, or rustless steel or Vitallium nails may be, these must always be regarded as foreign bodies and their use should be limited. From this standpoint autogenous or absorbable material is preferable in every case when feasible.

4 Operating Time—The rapidity with which an operation is carried out should be commensurate with careful exposure and dissection, hemostasis and efficient performance. Undue prolongation of operating time because of inefficiency of the operating room personnel, unnecessary attention to minor details, or long discourses for teaching purposes, is to be condemned. The possibility of air-contamination of the wound should not be underestimated, the longer the wound remains open the greater the danger of infection. When an operation is necessarily of long duration the tissue should be moistened at frequent intervals with normal saline. When two or more incisions are required, undue exposure to the air may frequently be prevented by temporary closure of a wound with towel clips.

5 Closure of the Wound—Accurate approximation of the edges of the wound by properly placed sutures is of prime importance in healing. When large sections of soft tissue have been resected, an effort should be made to close completely all dead spaces. Although suture material should be used as sparingly as possible, the number and strength of the sutures should be consistent with tension, in order to prevent rupture of the wound.

6 Immobilization—In surgery of the extremities, regardless of the type of procedure, the joints should always be immobilized when the wound is likely to be disturbed by motion. Further healing will take place within a shorter period of time if, when feasible, the joints are immobilized in a position which will release tension on the suture line.

7 Dressings—In many operations on the extremities performed in a bloodless field, wounds are closed prior to the release of the tourniquet. In these cases, a pressure bandage should be applied; this should be sufficiently snug to secure hemostasis, yet not so tight as to obstruct circulation. As a rule the dressings are not removed until healing is adequate to prevent the possibility of contamination. Often the dressings applied in the operating room are left in situ until the skin sutures are removed on the twelfth or fourteenth day. Silk sutures beneath a cast are frequently undisturbed for one or two months, or even longer. Only in the presence of excessive pain, swelling, or a systemic reaction is the wound examined.

Although high fever is regarded by some physicians as a useful method of combatting infection, the consensus is that more harm than good may result from excessively high temperature (104-105 degrees). Fever should therefore be combatted with acetylsalicylic acid (Aspirin), tap water, ice bags and alcohol sponges.

If high temperatures are prevented hyperhidrosis is reduced in the majority though not all patients. Dehydration should be prevented by the oral and parenteral use of fluids.

It has been estimated that a patient who has a continuous high temperature may lose as much as 250 Gm. of protein daily. This loss should be restored by the intravenous administration of amino acids, or by dehydrated proteins (Delcos) by mouth.

The following measures if effectively enforced, provide our best insurance against amyloid degeneration—destruction of the etiologic agent as quickly as possible—administration of fluids to dilute and neutralize toxins—the institution of restorative measures to combat the secondary anemia and loss of weight—and, finally, the maintenance of a proper diet including ample proteins.

Ileus—Vomiting

Formerly, ileus was a common, troublesome and distressing postoperative complication, particularly after long, shocking operations, such as arthroplasty of the hip. It develops in some degree in practically all patients with a fractured vertebra or severe trauma to the dorsolumbar region of the spine, or with any condition wherein the supine position must be more or less enforced.

In the prevention of ileus, the patient should be given prostigmine 15 mg., four doses daily beginning the day before surgery. This is continued by hypodermic (ampules of 1:4,000 dilution) for two or more days postoperatively. If this has no effect, 0.5 c.c. of pitressin, followed in twenty minutes by a flatus enema, will usually relieve the condition. Before resorting to the latter measure, one must be reasonably sure that no intestinal obstruction is present. Diathermy to the back and hot fomentations to the abdomen may be of value in relieving the condition. In obstinate cases, continuous regional spinal anesthesia may be given by means of a Touhy needle and a small catheter. A Levine tube passed through the nose into the stomach, with an attached Wangenstein suction apparatus, is especially valuable in treatment of dilatation of the stomach.

If vomiting persists, the stomach should be washed out through the Levine tube with a warm 2 per cent solution of sodium bicarbonate until the contents are clear. Thereafter 2 c.c. of dilute hydrochloric acid in a glass of water are introduced into the stomach, and the tube is clamped for one hour. This procedure is repeated every two hours until vomiting is controlled. Uncooked foods, fruit juices, or milk, if given within the first forty-eight hours after major surgery are likely to produce distention and initiate vomiting.

Anemia

In a strict sense, we no longer think of anemia as either primary or secondary. In this discussion, we are not interested in the so-called primary anemias, wherein the mean corpuscular volume is greater than 90 cubic microns, and the mean corpuscular hemoglobin concentration is greater than 30 per cent.

We are interested in anemias due to the following causes: (a) loss of blood from surgical procedures (normocytic), (b) acute destruction of blood, as in malaria, (c) anemia incident to destruction of blood cells and depression of hemopoietic centers by septic processes, and (d) anemia from deficiency of iron in the diet, or from failure of assimilation of the iron (microcytic).

The treatment of anemia incident to blood loss, whether acute or chronic, consists of removal of the cause of the depletion of the blood and replacement by whole blood. Thorough hemostasis is of paramount importance in every surgical procedure. If loss of blood during a surgical procedure is unavoidable, the patient should receive blood in adequate amounts during or immediately following operation.

In orthopedic patients, the next most common causes of anemia are acute or chronic inflammatory processes, malignancies, and a lack of iron. The treatment of the microcytic forms of anemia should be directed toward the elimination of the primary process, when possible, and the institution of an ample diet, the use of blood transfusions, and the administration of adequate amounts of iron by mouth. Patients with microcytic anemia which does not respond to iron therapy should be studied for achlorhydria. If necessary dilute hydrochloric acid may be given.

Too often, the amount of iron prescribed is insufficient. Iron and ammonium citrate 15 to 3 Gm., or ferrous sulphate 5 grain tablets, three to eight per day after meals, are usually ample. There are scores of proprietary preparations which combine liver and iron; these may be utilized if the simpler measures are inadequate. In many arthritic patients whose anemia is ascribed to the use of gold therapy the above measures may be augmented by the intramuscular use of concentrated liver extract (1 c.c.—15 units) with definite beneficial effect.

Complications Incident to Prolonged Recumbency

Phlebothrombosis and Thrombophlebitis—The best treatment for these lesions is prophylaxis. Since the exact etiology is frequently obscure, it naturally follows that any preventive measures suggested may be open to question. Assuming that lack of exercise is a factor bicycle exercises (Fig. 4) or so-called four-count exercise is utilized when feasible, i.e., the hip is flexed to 145 degrees with the knee extended with the hip fixed at 145 degrees, the knee is next flexed touching the opposite knee with the heel, then returned to the straight position, and the extremity is lowered to the bed. This is repeated from five to twenty times every two hours through the day. If active exercises are impossible or inadvisable, an attendant may institute the exercises passively, following the same technique.

For the past fifteen years, it has been our practice to institute general passive exercise to the affected limb in the fashion described above, as soon as the diagnosis of thrombophlebitis is made, or even suspected. These exercises are performed every two hours, and are increased in number from five to twenty for two to three days at the end of this time pain, tenderness and swelling usually begin to subside. Thereafter the patient continues active exercise of the extremity. Many patients have been treated by this method with favorable results. The rapidity with which the affected limb returns to normal and the systemic fever subsides is often rather astonishing.

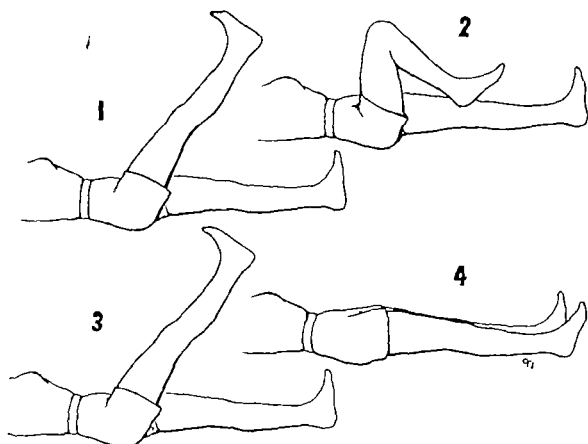

Fig. 3.—Four-count exercise. A useful routine in prophylaxis and treatment of thrombophlebitis.

Fig. 4.—Bicycle exercises for recumbent patient maintain vascular and muscular tone of extremities. A practical means of prophylaxis against thrombophlebitis, and of preventing muscular atrophy of lower extremities.

Parasympathetic lumbar block with Novocain or other anesthetic agents may be applied with profit, especially in exceptionally obstinate cases which respond slowly to exercise. Despite its present popularity, we have not observed a need in our practice for vein ligation. In cases of phlebothrombosis, however, ligation of the vein proximal to the thrombus may be in order.

Genitourinary Complications (Cystitis, Pyelitis, Nephrolithiasis)—Here, again, the best treatment is prevention. A sustained water balance is of primary importance. A frequent change of position is necessary. A change of the reaction of the urine from acid to alkaline, and again to acid, every three to seven days by the alternate administration of ammonium chloride and potassium citrate, is helpful. Highly seasoned foods and allergens, which may irritate the genitourinary tract should be withheld. If the patient is to be confined for several weeks, a mild antiseptic, such as urotropin with ammonium chloride or sulfadiazine with sodium bicarbonate should be given a few days and omitted a few days.



Fig. 5—Simple and comfortable method of maintaining both lower extremities in elevated position by reversing patient in bed.

One should be on the alert to prevent retention of urine since this complication may lead to serious damage of the urinary tract. If the patient can not empty the bladder thoroughly a 'bag catheter' should usually be introduced into the bladder. The catheter should be attached to an irrigator apparatus and the bladder thoroughly lavaged every four to six hours with a mild antiseptic solution such as boric acid or acriflavine 1:5,000 dilution. The same treatment is indicated in elderly individuals who have cystitis, associated with relaxed sphincters and leaky bladders.

Hypostasis.—Changes of position every two or three hours and deep breathing exercises are of paramount importance in preventing and treating hypostasis of the lung. Penicillin, if used early may prevent a pneumonitis; this may be administered intramuscularly or by inhalation through a nebulizer in combination with oxygen.

Decubitus.—Decubitus is ordinarily preventable in a well managed patient. After its development, the treatment should consist of cleanliness, keeping the skin and ulcer dry, the application of dry heat, air baths, and prevention of trauma. If the ulcer is grossly infected, topical applications of antiseptics such as potassium permanganate 1:1500 dilution or some other agent, such as 0.5 per cent cysteine hydrochloride or antibiotics, as penicillin or tyrothricin, may be applied with benefit.

ANTIBIOTIC THERAPY—SULFONAMIDE THERAPY

The patient who has been subjected to a prolonged surgical procedure should receive penicillin 30 000 to 50 000 units, every three hours intramuscularly for four to five days. This is especially true if the field of operation is a large one, as in arthroplasty of the hip. Fever and a leucocytosis is the rule, rather than the exception following operations of even less magnitude upon the extremities and cannot, therefore, be construed as evidence of bacterial infection. A temperature of 103° F., and a leucocyte count of 15 000 may be seen following a simple fracture. For the lack of a better explanation we consider such systemic reactions due to protein absorption and perhaps autolysates, as result of devitalized tissues.

In the presence of an active local staphylococcus or streptococcus infection, penicillin is the antibiotic of choice. This drug is effective in some measure against almost all infections produced by the gram positive bacteria, whether cocci or bacilli. It is also effective against a few of the gram negative strains, such as the gonococcus and meningococcus. A total of 200 000 to 400 000 units should be given daily, being divided into equal doses and administered intramuscularly every three hours. Its use should be continued until the infection is eradicated or until the patient has been free of fever for one week.

If, after four or five days of penicillin therapy, no clinical improvement is apparent, one should consider that the offending bacterium is probably resistant to penicillin; a change in the form of penicillin is then in order. If there is still no improvement, one of the sulfonamides should be given instead of or together with further penicillin.

In severe infections such as acute osteomyelitis or acute infectious arthritis, penicillin therapy should be given in heroic doses. Therapy should be instituted even on the suspicion of the presence of a bone or joint infection. In the majority of these patients, the etiologic agent is the ubiquitous hemolytic staphylococcus; thus, fortunately, resistance to penicillin is the exception rather than the rule.

If treatment in acute hematogenous osteomyelitis is begun sufficiently early, usually one may reasonably predict that chronic osteomyelitis may be prevented. Surgical drainage may be unnecessary. With the aid of penicillin and without surgical interference, we have seen small sequestra disappear, only osteosclerosis

remaining at the site of infection. In the presence of acute osteomyelitis with sepsis and with a positive blood culture, penicillin should be given in the vein almost continuously by adding 500,000 units to 1,000 c.c. saline and allowing it to drop at the rate of 35 to 40 drops per minute. As many as 5,000,000 units, intramuscularly and intravenously, have been administered in 24 hours without harmful effects. In severe infections, as gas gangrene, massive doses are necessary.

One of the chief disadvantages of the use of penicillin therapy is its rapid elimination from the body by the kidneys, it is estimated that 80 per cent is excreted through the tubules and 20 per cent by glomerular filtration. For this reason the patient must be disturbed every three hours by hypodermic injections. Recent experimental work leads one to hope that, in the future, it may be possible to raise the minimal plasma penicillin concentration (0.03 units per c.c.) two to seven times by giving concurrently a new drug Caronamide. Further clinical experiments with this drug are now being carried out.

In addition to penicillin two other antibiotics, i.e., thyrothrylin and streptomycin have been popularized within recent years. They have not received the acclaim of penicillin chiefly because of the expense of production, scarcity of supply and, with regard to streptomycin especially, the unfavorable toxic effects. These antibiotics are most useful in infections caused by gram negative bacilli, whereas penicillin is the drug of choice for infections caused by gram positive cocci and bacilli.

Streptomycin therapy in bone infection produced by the mycobacterium tuberculosis is being enthusiastically received in many quarters. Reports of workers on this subject are sufficiently promising to encourage further and more intensive effort in the therapeutic management of bone tuberculosis as well as tuberculous meningitis. The dosage and duration of treatment has not been definitely determined, the daily dosage recommended by different experimenters varies from one Gm. (1,000,000 units) to 2.5 Gm. (2,500,000 units).

Penicillin Reaction.—We have not observed any serious side effects from the use of penicillin. However many patients with allergic tendencies develop untoward reactions, the most common being fever or dermatitis. If the patient is receiving penicillin prophylactically and the wound looks good and the leucocyte count is low stop the penicillin. The febrile reaction if due to penicillin will gradually subside.

A dermatitis from the administration of penicillin is usually a maculopurpuric rash on the trunk, extremities, or both, and is frequently accompanied by pruritus. Calamine lotion provides temporary relief. The rash disappears in a few days after discontinuance of penicillin.

Reference

- Crossen J. W., Boger W. F., et al. Caronamide for Increasing Penicillin Plasma Concentrations in Man, *J. A. M. A.* 134: 1523, 1947.

CHAPTER II

APPARATUS

In the majority of orthopedic affections, the intelligent application of a constructed and properly fitted apparatus is just as essential to treatment, operatively or postoperatively as the skillful execution of the surgical technique. In many affections, the use of apparatus alone may suffice. When not properly selected and utilized, however, apparatus may not only fail to accomplish desired purpose, but may produce further disability.

To obviate the necessity for repetition in subsequent chapters, the uses and methods of construction and of application of apparatus routinely employed will be described.

Apparatus serves the following purposes:

1. To prevent deformity. As a rule, apparatus for this purpose must be used continuously for a long period of time and therefore must be so constructed as to permit walking when possible.

2. To maintain position, enforce rest, allay muscle spasm, relieve pain, and to separate inflamed or irritated joint surfaces.

3. To correct deformity. This is accomplished by apparatus so constructed as to apply gradual force in such directions as may be necessary to restore a part to the normal anatomic or most useful position.

4. To restore function by gradual cultivation of motion in the joints.

The apparatus commonly employed in the treatment of orthopedic affections consist of plaster or plastic casts, splints, braces, traction devices, and various special apparatus for inducing motion, all of which are adapted to meet the requirements of the individual case. When the extremities are involved, the joints generally are maintained by apparatus in that position which will afford the most useful member in the event of ankylosis or restricted motion. This is called the most serviceable or the optimum position.

CASTS

Routine Plaster of Paris Casts

An efficient cast calls for the use of uniform plaster bandages of good quality. If either plaster or crinoline of poor quality is used, or the bandages are improperly rolled, a soft and grainy cast, or one which is so brittle as to crack on the least strain, may be produced.

Plaster of Paris is anhydrous calcium sulphate. The setting time may vary from three to thirty minutes, depending upon the nature of its manufacture. Proper plaster should set in from five to seven minutes. 'Activators' such as potassium sulphate, borax, zinc sulphate, sugar or sodium chloride may be added to reduce the setting time unless they are mixed in the correct proportions, however the plaster becomes brittle and the cast breaks upon the least provocation. The setting time is best regulated by varying the temperature: the water cold water retards, and warm or hot water facilitates the process.

The period of time the plaster is allowed to soak also has some influence upon the setting time as well as upon the strength of the plaster

The best foundation material for plaster bandages is No 12 mesh crinoline. The crinoline should be sized or stiffened with starch, rather than with glue, since glue may not only retard, but actually prevent consolidation of the plaster. To test the crinoline for starch, a strip of the material is inserted in a weak solution of iodine in water. If starch is present, the reaction to the iodine will cause the crinoline to turn blue. Crinoline may now be purchased in continuous rolls of the desired widths (usually two three and six inches) with serrated borders to prevent fraying at the edges.

Plaster bandages are best made by rubbing plaster into the meshes of the crinoline by hand, filling all the interstices of the fabric. If an excessive amount of plaster is used, or if the bandage is rolled too tightly water will not uniformly permeate the bandage. If the bandage contains too little plaster or is rolled so loosely that the plaster shakes out into the water the cast will not consolidate well, will break easily and dry slowly.

Plaster reinforcements, to increase the strength of casts at necessary points, are made of the same widths as the plaster bandages, i.e., two three, and six inches, and of varying lengths from two to four feet. Reinforcements are prepared in a manner similar to that followed in making plaster bandages, being folded layer upon layer until of six or eight thicknesses. The completed fold is rolled up and held by a rubber band. Both bandages and reinforcements are preserved in large cans in a dry place.

Commercially made plaster bandages are usually more expensive and less well adapted to general use than those made by hand. Their quality however is uniform which is not always true of the handmade type. The hard coated commercial plaster bandages are ideal for the occasional user.

Technic of Application.—Stocknet and a thin layer of padding of outing flannel or sheet wadding are applied, conforming closely to the contour of the part. The bony prominences should be especially protected to prevent pressure. The padding must not bind and must be free from wrinkles and knots, as irregularities of any kind may cause pressure. In applying outing flannel as a padding one should remember that it is not elastic and thus may be a factor in impairment of circulation especially in post traumatic and postoperative cases. If sheet wadding is used, a muslin or gauze bandage is applied snugly over the wadding to insure conformation. One or two gauze or muslin strips are inserted longitudinally beneath the padding and allowed to extend beyond each extremity of the cast. These strips may be caught at each end and pulled to and fro to induce friction and scratch the itching skin.

An amount of water sufficient to saturate all bandages thoroughly should be in readiness in large receptacles otherwise the plaster may be precipitated in the water preventing further wetting of the bandages. If one must wait for water to be brought, the cast may dry in layers and become weak or brittle by the inclusion of air spaces. The bandages must be applied without interruption.

Two or three plaster bandages of the desired dimension are immersed in a pan or bucket of water the temperature having been regulated to conform to the desired setting time. After all bubbles disappear usually from two to three

minutes, the bandage is grasped in both hands, one hand over each end, to prevent the escape of plaster and lifted from the water. By slightly twisting the hands in opposite directions and at the same time bringing them together to form a bulge in the middle of the bandage the excess water is expelled.

The use of Freiberg paper aids in preventing expulsion of the plaster from the bandage. The bandage is wrapped in a porous paper napkin and bandage and paper are immersed in the water. Since the paper is porous, the water passes through and saturates the bandage yet little plaster escapes. The wet paper is then peeled off the bandage which will be found to contain a uniform amount of plaster.

The bandage is applied by circular turns, conforming closely to the bodily contour. Constriction at any one point must be avoided otherwise the bandage will wrinkle and cause pressure upon the skin and perhaps decubital ulcers. Bandages are applied in layers until the cast is of durable thickness. Much time may be saved and the efficiency of the cast increased by the use of longitudinal plaster reinforcements steel, wire, or wood reinforcements and other materials do not adhere adequately to the plaster. As needed, the reinforcements are immersed in water and placed over the points of greatest strain, being retained in position by additional circular bandages. As each layer is applied, the bandage is rubbed strenuously to insure uniform cohesion and thus afford the maximum strength. In the roentgenogram a properly applied cast will appear as a solid mass, whereas in an improperly applied cast many air spaces will be demonstrated. To provide firmer fixation the cast should be molded to the bony prominences as setting occurs, although undue pressure of the cast must be avoided. All molding and rubbing should be done before that time in the setting process when immobility of the plaster is a requisite for the proper setting. If the plaster is disturbed thereafter the crystals fail to interlock properly and the ultimate strength of the cast is impaired. Until the plaster has firmly set the cast must be suspended, or supported on pillows otherwise, the weight may cause indentations and consequent pressure of the skin. The cast is trimmed as desired and the stockinet or padding is cut at the top and bottom turned back over the cast, and fixed in place by means of a plaster bandage. This procedure not only improves the appearance of the cast but prevents particles of plaster from falling into the cast to the discomfort of the patient. *If excessive swelling is likely large windows should be cut or the cast should be bivalved and the segments held together by gauze bandages to permit immediate release of constriction should there be evidence of pressure or interference with the circulation.*

Skintight Plaster of Paris Casts

We occasionally employ a skintight plaster of Paris cast as advocated by Böhler particularly for immobilizing fractures of both bones of the leg. When a skintight cast is indicated however one must usually anticipate considerable reaction in the soft tissues, with consequent swelling. In such cases, the cast must be cut to prevent ischemia and its advantages are therefore partially lost.

Technic (Böhler).—The skin is thoroughly cleansed with green soap and water and alcohol, and a reinforcement or plaster splint is applied longitudinally to the posterior surface of the extremity. For the thigh, the re

reinforcement should be five inches in width and should extend from well above the buttock to the ankle, for the leg the reinforcement should reach from just below the knee to the heads of the metatarsal bones. For the forearm, the reinforcement should be three inches in width and should extend from the upper third of the arm to the dorsum of the hand just proximal to the metacarpal bones. The extremity should not be shaved, by allowing the plaster to solidify and include the hairs, a material advantage in immobilization is secured. The smooth side of the reinforcement should be placed next the skin. One should also take care to prevent wrinkles, also decubital ulcers are inevitable.

The reinforcement should conform to the extremity, especially about the bony prominences. At the ankle knee and elbow this is facilitated by cutting darts in the reinforcement on both sides of the joint. A thin layer of outing flannel or muslin padding is then wound smoothly around the reinforcement and the plaster is allowed to set with the bones and joints in their proper position. A routine circular cast is then applied. Should impairment of circulation appear likely casts on the lower extremity are split down the anterior surface and spread. Böhler warns that this should be practically routine for fractures of both bones of the leg. For fractures of both bones of the forearm the cast is cut on its radial aspect and spread.

Plaster Splints

The plaster splint is made by applying wet plaster reinforcements to the part and fastening these with gauze bandage. If prepared reinforcements are not available, successive lengths of bandage of the desired dimensions are overlapped, each layer being rubbed into the preceding layer. The strength of the splint will depend upon the number of layers of bandage used. Upon completion the splint is applied as described above. The gauze bandage which holds it in place should not cause constriction. Before setting, the splint may be trimmed with scissors or after setting with a cast knife.

The underlying skin should not be shaved before the splint is applied, since the hairs afford a measure of fixation. If the skin is excoriated or otherwise damaged, stockinet or a thin layer of sheet wadding may be first placed over the area this however, is not desirable and should be avoided, if possible.

Plaster Pattern Technic

In this technic, the part to be immobilized must first be measured, usually by making a paper pattern. If an extremity is to be immobilized, the measurement is best taken of the uninjured limb. The measurements are marked on the muslin or crinoline and the pack is cut, the number of layers used being determined by the size of the patient and the desired strength of the cast. To allow for shrinkage the patterned crinoline should be approximately 10 per cent larger than the size of the area to be covered.

Plaster of Paris is sprinkled over the surface of the water the temperature of which may be varied according to the requirements of setting until it is no longer absorbed. The mixture is then stirred until an even cream is produced. The pattern is next immersed into the cream and loosely rolled up. When thoroughly saturated, the pattern is removed from the solution gently squeezed

to remove excess fluid, and immediately spread over the injured part and carefully molded to the surface. The pattern may be placed directly upon the skin or upon padding. Several turns of plaster bandage are applied to hold it in place. Large casts may require reinforcements to insure complete rigidity.

This technic calls for more specialized knowledge of plaster application than the plaster bandage technic but when mastered will be found most useful.

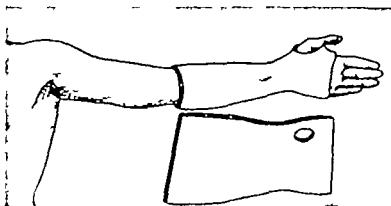

Fig. 6.—Plaster pattern cast for immobilization of wrist. (From Trueta, J. *The Principles and Practice of War Surgery* St. Louis, 1913 The C. V. Mosby Co.)

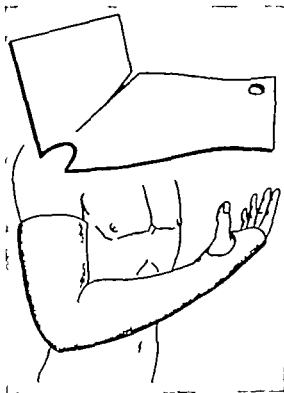

Fig. 7

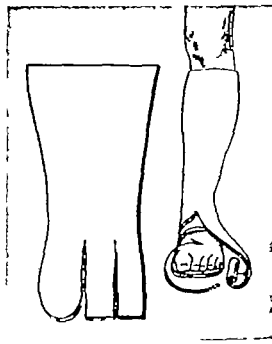

Fig. 8

Fig. 7.—Plaster pattern long-arm cast. (From Trueta, J. *The Principles and Practice of War Surgery*)

Fig. 8.—Plaster pattern technic for immobilization of foot and ankle. The foot is placed between the straight segments, the curved lateral strap being used to cover heel and plantar region. (From Trueta, J. *The Principles and Practice of War Surgery*)

Walking Casts

Walking casts are designed to permit weight bearing with a maximum amount of fixation. This type of cast is particularly useful in delayed union, when weight-bearing may be the deciding factor between nonunion and solid

union. Further early weight bearing in a cast is a means of preventing an undesirable degree of atrophy and osteoporosis in many affections of the lower extremity

Technic.—A routine plaster cast is applied this may be a boot cast, long leg cast, or single spica cast, depending upon the site of the lesion. The weight bearing surface on the sole of the cast may be prepared in a number of ways (1) reinforcements may be folded back and forth to form a flat surface (2) balsa wood a very light substance may be cut in the shape of a foot and incorporated on the bottom of the cast with a few turns of plaster (3) a simple rubber heel may be tacked to a canvas strap and the ends of the canvas included under the last few turns of the plaster, thus fixing the rubber heel to the bottom of the cast according to the method of Stryker, or (4) a walking iron or stirrup may be applied, as advocated by Böhler. The stirrup consists of a U shaped metal piece with a small platform at the base for a weight bearing surface approximately two inches distal to the heel, the lateral bars extend well up on the leg and are incorporated in the plaster

Plastic Casts and Splints

Plastic materials, of which cellulose is the chief component, have been introduced as substitutes for plaster of Paris to provide immobilization. Castex and Aire-lite are examples of these materials. None however, have met with universal approval. Although they possess several advantages over plaster, being waterproof light in weight and permeable to roentgen rays, they also have certain disadvantages, i.e., difficulty of application, slow setting time, inflammability and shrinkage.

Although not well adapted to acute traumatic work, plastic casts may be useful in cases of injury to the upper extremity wherein prolonged immobilization is required, as in fractures of the carpal scaphoid.

SPLINTS

A splint is a temporary apparatus for fixation and support, while a brace may be regarded as an ambulatory splint, designed for permanent or long continued use. Splints are often worn only at night, after the ambulatory brace is removed. Night splints are applied more easily if fitted with pads, and buckles and straps of webbing or leather. An apparatus which is to be subjected to unusual strain should be constructed of tempered steel. Aluminum is often preferred for splints used in the treatment of fractures, being more permeable to roentgen rays than other metals and thus permitting roentgenologic examination without removal of the apparatus.

Convalescent Plaster Splints

When a greater degree of mobilization is desired than is afforded by the routine metal splints, and apparatus must be removed daily from the extremities or trunk for exercises, physical therapy or heliotherapy bivalved plaster splints or casts will be found both efficient and economical. The treatment is carried out while the patient lies in either half of the cast.

Technic.—A routine circular cast of the desired thickness is applied, with only stockinet between the plaster and skin. As a rule, additional support is supplied by an increased number of longitudinal reinforcements. Steel rods may be bent to the proper angles and incorporated in the plaster on the

anterior and posterior surfaces, if desired. When sufficiently dry which usually requires from twenty four to forty-eight hours, the cast is bivalved. Each half is then thoroughly dried in a baker the stockinet is discarded, and the cast is relined with a thin layer of felt which overlaps the edges. To hold the two halves together straps with buckles are affixed by brads to opposing points.

Bennett has devised an excellent plaster splint which is light and inexpensive and is preserved by a celluloid coating

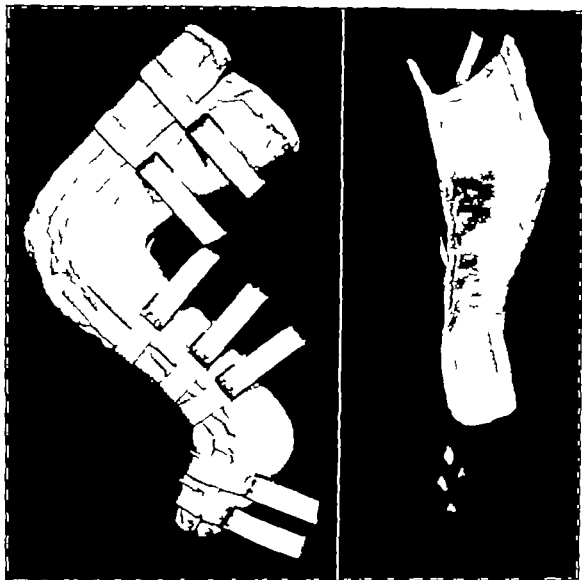

Fig. 8.—Convalescent plaster of Paris splint.

Technic (Bennett) —The skin is protected from the wet plaster by a thin layer of stockinet or talcum powder. The required number of reinforcements are thoroughly moistened applied one upon the other to form a half cast, and rubbed well together. If desired, narrow strips of sheet metal shaped to the proper contour may be incorporated in the plaster. The reinforcements are molded to the part and held in proper position until the plaster sets. This obviates the necessity of plaster bandages or of applying a circular cast.

While the plaster is still moist, the half cast is removed without disturbing the mold, and allowed to dry, baking in an oven will materially expedite drying. The rough edges of the splint are covered with plaster and the inner surface is smoothed with fine sandpaper.

After the cast is thoroughly dry, a waterproof covering is added, made and applied by the following formula. To a two-quart jar two thirds filled with cellulose acetate flakes (viscosity 5), three ounces of dimethyl phthalate 'A' is added, and the jar is filled with acetone sealed, and set aside for three or four hours, the contents being stirred occasionally. When first made, the mixture is clear and of a consistency slightly thicker than ordinary paint. Since the acetone tends to evaporate a further amount must be added to maintain a syrupy consistency. This mixture is highly inflammable and should be kept away from open flames until dry thereafter the danger is slight.

Titanium dioxide a chemically inert compound may be added to this formula for the purpose of making the solution white and opaque. Three to four drams to two quarts of the mixture is sufficient.

The cellulose acetone mixture is applied to the cast or splint with an ordinary paint brush. Usually, three coats are necessary intervals of five to ten minutes being allowed for drying between each application. The cast must be dried thoroughly and the mixture applied on days of low atmospheric humidity as the mixture absorbs moisture and will not adhere to the plaster. This is of the utmost importance.

BRACES

Braces to be used in the treatment of orthopedic affections must conform to the contour of the region to be supported. They must be ordered from the bracemaker with as much care as is exercised in writing a prescription to the druggist.

Technic.—For the routine type of brace, a tracing of the region is made on ordinary strong wrapping paper the pencil being held close to the skin and perpendicular to the paper that the contour may be accurately reproduced. On this tracing should be noted the location and type of the joints, as well as the circumferences about which circular bands and straps are to be applied. By following this pattern, the mechanic can make the apparatus conform to the outline of the part.

When exact conformation is required a plaster of Paris model of the part must be made. The plaster is closely applied over shirting all padding being omitted, and after drying is cut longitudinally and removed. The edges are held together with a roller bandage while the bracemaker fills the shell with plaster of Paris to make a form over which the appliance is to be constructed.

Steel, being extremely durable, is most satisfactory for the construction of braces. When lightness of weight is desired metals such as Duraluminum may be employed. This material is especially adaptable to the fabrication of splints, spinal braces, and braces used in the treatment of spastic cerebral palsy. It is less satisfactory for making joints, the latter are best made of steel the lighter metal being reserved for the other parts of the brace.

FRACTURE TABLES

A most important part of the orthopedic surgeon's armamentarium is a properly constructed fracture table. In the majority of orthopedic clinics this table serves a double purpose, being employed also as an operating table; thus, transfer of the patient from a routine operating table to the fracture

Fig. 10—Comper Albee fracture table. (Courtesy of American Sterilizer Co., Erie, Pa.)

Fig. 11—Hawley-Scanlan fracture table. (Courtesy of Scanlan Morris Co.)

table for the application of a cast following operation is unnecessary. In our experience, the most efficient fracture tables are the simplest. The Hawley, Scamlan, Comper Albee, and Bell tables are well constructed and, although each presents certain individual advantages and disadvantages, all are satisfactory. The Bergamini table is a departure from the ordinary types, presenting many features which make it adaptable to a variety of uses.

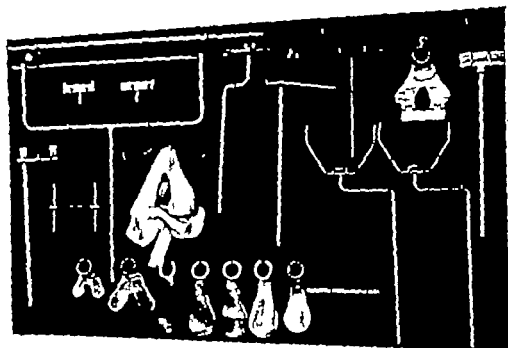

Fig. 12.—Board for display of parts to a fracture table, that they may be readily available and may not be displaced or lost.

THE FOOT

Casts and Splints

In all affections of the toes, fixed hyperextension should be prevented. This may be accomplished by a plaster of Paris cast which is molded to the contour of the flexed toes. The cast should reach to the upper third of the leg and if desired, may be applied in two segments: first, from the upper third of the leg to the base of the toes, holding the ankle joint in 90 degrees flexion; when this has consolidated, the section over the toes is added while the toes are held in flexion. To permit free inspection of the toes, the dorsal surface of the cast should be trimmed back to the base of the nails. A special type of cast is utilized to maintain correction after bunion operations (Fig. 1061).

Flexion of the toes may also be maintained by a splint of aluminum or malleable metal, made from a tracing of the sole of the foot. The splint

is bent to correspond to full plantar flexion of the metatarsophalangeal joints, and is thinly padded by a covering of adhesive plaster or gauze. A strip of adhesive about the foot and heel binds the splint close to the sole of the foot while the toes are held in plantar flexion by a strip of adhesive one-half inch in width. A gauze bandage is then wound snugly around the entire foot and splint. Frequent inspection is necessary as a precaution against slipping of the adhesive and consequent extension or dorsiflexion of the toes.

When weight bearing is instituted after affections of the forefoot and toes, an elevation of the sole of the shoe just posterior to the metatarsophalangeal joints is often required. The width of the elevation should correspond to the number of toes involved. A night splint, consisting of a sole plate with an elastic band attached to hold the toes in plantar flexion, may be necessary. A splint or suitable arch support may be worn in the shoe during the day.

Arch Supports

Arch supports are valuable adjuncts to the treatment of many affections of the foot particularly in the presence of valgus or planus deformity or when slight supination or mild varus of the foot is desirable. The supports must conform to the contour of the foot, therefore, should be made over a plaster of Paris model of the foot, as follows. A plaster cream is prepared and poured into a shallow pan. The foot is immersed in the soft plaster to above the arch, without pressure on the plantar surface. The plaster is molded about the inner border of the foot and heel and allowed to consolidate. The mold is then removed, smeared with petrolatum and filled with fresh plaster cream. By this means, an accurate model of the sole of the foot is obtained.

If a model of the entire foot and ankle is desired this may be made by applying circular plaster bandages directly to the skin. After the plaster partially sets, the model is split over the dorsum of the foot and ankle, carefully withdrawn from the foot and the cut edges are exactly approximated and held by bandages. This mold is then filled with plaster cream reproducing an accurate model of the foot.

Whitman's method is even more accurate. The model is made with the patient seated in a chair. Before him is placed a stool of somewhat less height than the chair with its top inclined at an angle of 45 degrees. A large mass of plaster cream is poured upon a cloth, then, with the patient's knee flexed the leg externally rotated, and the foot in slight equinus, the outer side of the foot is gently pressed into the plaster until more than half is covered. As the plaster rests upon an inclined plane the force of gravity tends to hold the foot in slight adduction. When the plaster has set, its upper surface is coated with petrolatum or talcum powder and the remainder of the foot is covered with plaster. The two halves are then removed and bound together and the mold is filled with plaster cream to produce the model.

Arch supports may be made of steel, Monel metal, or alloys of various kinds. The illustrated arch which is made of leather reinforced with cork, with a triangular metal plate beneath the arch proper has proved satisfactory.

Other types of less rigid supports, such as those made of felt or sponge rubber may also be employed to advantage. Dickson and Diveley use one made of sponge rubber of fairly firm consistency and having two parts, to care for

both the longitudinal and metatarsal arch. These supports are made in three sizes and are ground to fit after the foot has been measured. The technic of sizing and shaping requires care and accuracy but is not difficult.

Metal supports constructed of steel, Monel metal, or aluminum are often necessary in severe deformity. These should be fashioned over a plaster model of the foot and should extend from the heel to the heads of the metatarsal bones, curving upward along the inner border of the arch to the level of the tubercle of the scaphoid bone. The support may be nickel plated, which makes a smooth finish or galvanized, which makes a more durable covering. If necessary a leather covering or an inner sole may be placed on its upper surface.



Fig. 13.—Leather cork arch support in progressive stages of construction. Metatarsal pad attached to completed support.

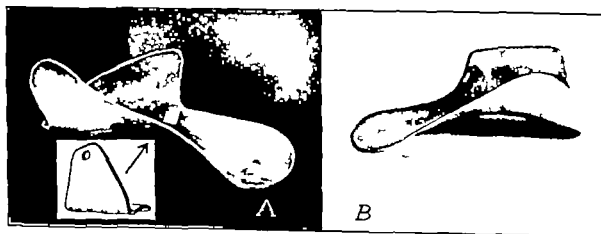

Fig. 14.—A Roberts heel. Metal wedge shown in insert is bradded to support beneath arch.
B Whitman metal support.

Whitman Support.—This brace is made from an outline drawn upon a plaster model, as previously described, and is molded to fit the bottom of the model. The best sheet metal 18 to 20 gauge should be used. The sole part pro-

vides a firm, comfortable support, yet reaches only from the center of the heel to just behind the head of the first metatarsal bone and therefore does not restrain the normal movements of the foot. A broad, internal upright portion rises well above the scaphoid bone, covering and protecting the astragalo-scaphoid joint. An external arm covers the calcaneocuboid junction and the outer aspect of the foot to a height sufficient to hold the foot securely. The weak part of the foot is thus clasped and held by two upright flanges.

Roberts Support.—Metal plates which embrace the heel as devised by Roberts, are designed to maintain the upright position of the os calcis, being based upon the theory that pes planus is caused by outward rotation of the os calcis. These are often used for young children. The support is molded over a plaster impression of the foot and made to extend from the heel to the ball of the foot. The inner border of the foot is raised by tilting the floor of the plate under the os calcis with a small metal lug. A thumb like flange engages and presses upon the inner side of the heel near its posterior extremity.

Metatarsal Pads

For temporary support, metatarsal pads are made of heavy saddler's felt. These are one eighth to five-sixteenths inch thick and are semiovoid in shape. They should be placed immediately behind the head of the affected metatarsal bone and held in situ by adhesive tape.

Metatarsal supports of a more permanent type are constructed of fine mesh semiresilient rubber. The latter are attached to leather arch supports or sewed in proper position on the inner soles of the shoes.

Shoes

The feet must often be properly balanced by shoes modified to meet the requirements of the case. The question of proper shoes is more difficult to solve in adults than in children and in women than in men. Generally speaking laced shoes are preferable for young children, and high shoes are more effective than low quarters. The shoe should be of ample length and width to avoid crowding the toes, the inner border should be straight and the counter should grip the heel firmly to promote stability. Heels should not be placed on children's shoes until they reach the age of five or six years, since heels limit the normal range of motion at the ankle joint. In adults, heels facilitate walking by inclining the body slightly forward when too high however they throw excessive strain on the forefeet and crowd them forward into the narrowed part of the shoes. French heels also afford a very small base for support and cause insecurity of the foot.

Valuable adjuncts to the correction of varus and valgus deformities are especially constructed shoes which hold the foot in partial supination or pronation, yet present a fairly pleasing appearance. The desired effect may be produced by raising the heel with leather taps on the inner or outer sides of the heels or toes, in an endeavor to produce toeing in and supination of the foot, or toeing out and pronation. Neutral or straight last shoes which may be used on either foot are available.

During World War II rigid steel bars were employed successfully in march fractures of the metatarsals in soldiers. A steel bar $\frac{1}{2}$ to $\frac{3}{4}$ inch wide, $\frac{1}{8}$ inch

thick and 6 inches long, was countersunk on the under side or nonweight bearing surface of the sole and fixed in place by four rivets. This bar held the shoe sufficiently rigid to permit continued training. It may be used to advantage in any condition requiring a rigid sole.

Toe Board

The toe board (Fig. 15) provides an excellent means of exercising the flexors of the toes to prevent hyperextension. Further, strengthening of the intrinsic muscles by this apparatus helps to maintain a transverse arch. The board is twelve inches long and eight inches wide and the top is inclined from the center in order to force the foot into slight varus and adduction. A notch anteriorly permits "gripping movements" of the great toe on both flexion and adduction. The toes protrude over the front edge of the board to permit flexion.

FIG. 15.—Board for exercising toes. Slanting surfaces enforce inversion of the feet.

THE ANKLE

Because of the close relation of the ankle and foot, both are often involved in the same pathologic process or are traumatized at the same time. In such an event, the ankle and foot are treated together, according to similar principles. In affections of the ankle, the foot should be maintained at a right angle to the leg if motion becomes limited further movement from this position usually is developed by walking. Should ankylosis ensue 90 degrees is the most useful position. Care should also be taken to prevent ankylosis in dorsal flexion as walking on the heel produces an awkward gait.

Casts

The foot may be maintained at a right angle to the leg by a plaster of Paris cast, when feasible, or by a special splint. The cast, which is more comfortable and effective should extend from the tips of the toes to the tibial tubercle anteriorly and posteriorly two inches below the joint or to a point which will allow easy flexion of the knee.

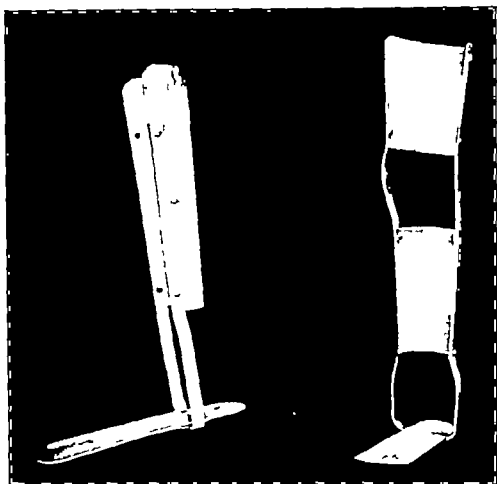

FIG. 16.—Short and long convalescent or night splints.

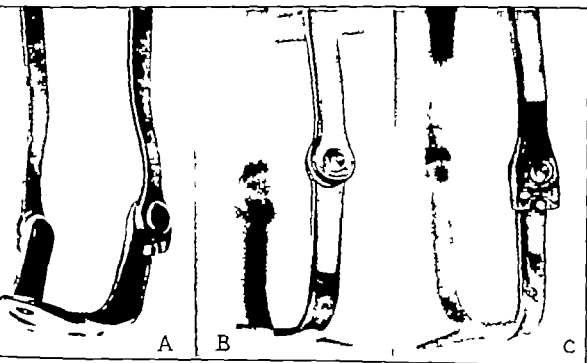

FIG. 17.—Joints for ankle braces. A Joint to permit dorsiflexion but prevent plantar flexion beyond 90 degrees, same joint in reverse is used to prevent dorsiflexion past 90 degrees. B Free motion joint. A band renders the joint rigid if desired. C Limited motion joint.

the same proportions as the ankle splint. The two lateral steel bars are connected above by a metal band posteriorly below the bars are connected to a stirrup which is fastened to the sole of the shoe or to a sole plate inserted into the shoe. Joints, so constructed as to permit movement and function in the proper directions and to the proper degrees, are incorporated in the brace at the level of the ankle joint. No lateral movements are permitted in any type of ankle brace, as only the anteroposterior function, or plantar and dorsal flexion is required. The joints may be constructed according to the indications, as follows: (1) without motion, but so arranged that full motion may be allowed later (2) permitting 10 to 15 degrees' or full dorsiflexion, yet preventing plantar flexion (3) permitting full plantar flexion but limiting dorsiflexion beyond a right angle.

Many excellent mechanical devices have been invented to meet the above requirements. Those which are simplest and most durable are preferable, particularly for long periods of use.

T-Straps

Straps or pads are employed about the ankle to prevent lateral deviations of the foot and ankle by exerting a definite pull or pressure in one direction or the other. There are several types of straps, the most efficient and practical being the so-called varus and valgus T-straps. The varus strap is attached to the shoe with the perpendicular portion on the outer side, while the transverse portion passes about the ankle and the inner bar of the brace pulling the ankle inward and maintaining the foot in the valgus position. The valgus T-strap is exactly the reverse of the varus strap the perpendicular portion is so made as to provide an even pressure upon the inner surface of the ankle and hold the foot in the varus position.

THE KNEE

In affections of the knee, the most feasible and practical position for future function of the extremity should ankylosis take place is 150 degrees flexion. Usually, however complete extension is regarded as the position of choice since, in affections of the knee, there is a constant tendency toward flexion with external rotation and genu valgum or knock knee. This is particularly true of children. If not prevented the deformity may become fixed and materially impair function of the extremity.

Casts

The most efficient means of immobilizing the knee is provided by a plaster cast. This should be of ample length too often, immobilization is attempted by a cast which is too short and therefore fails in its purpose. If the patient is excessively obese, the cast must include the hip extending from the toes to just above the crest of the ilium. Generally however a cast which extends from the toes to the groin is sufficient. The patella and bony prominences must be well padded.

When weight bearing is permissible, the cast should extend from just above the ankle to the groin. To prevent the cast from slipping downward, strips of adhesive two inches in width should be attached to the skin of the

thigh and leg the lower ends being left free for six inches. Stockinet is placed over the limb from the ankle to the groin the padding is applied, and the ends of the adhesive are turned back and incorporated into the cast with the plaster bandage

Splints

Splints should be constructed to meet the requirements of the individual patient, although stocks of various sizes may be kept on hand and each splint trimmed to the proper length and adjusted as necessary

There are many types of posterior splints in current use for immobilization of the knee only three types, however, which are routinely employed, will be described (1) the short knee splint, extending from just above the ankle to the gluteal fold, (2) the long knee splint which includes the foot and (3) the gutter splint The short knee splint consists of a trough like thigh piece and a calf piece of aluminum which conform to the shape of the posterior aspect of the normal thigh and calf and are connected by brads to two steel bars, thus giving firm posterior and partial lateral support. The long knee splint is made by continuing the lateral bar below the heel, forming a loop to which a foot piece is attached by brads at the normal angle of abduction, as described for ankle splints. The ankle and knee joints are efficiently supported by the lateral bars. Since the bars also permit changes in alignment, the splint may be adjusted to the contour of the patient's limb The splint is padded with sheet wadding, particularly at the upper and lower edges of the thigh and leg pieces. The lateral bars should not touch the skin, and therefore should not require padding The splint is applied to the extremity without undue pressure at any point, and is maintained in position by four strips of adhesive which encircle the limb and splint. When the foot piece is employed two strips of adhesive are also passed about the foot and splint A roller bandage of gauze cotton flannel, or muslin is placed around the entire limb and splint

The simple gutter splint extends from the gluteal fold to just above the ankle. For partial support, however the splint may be shorter Aluminum curved to fit the shape of the thigh and calf, is employed for this apparatus.

Thomas Splint.—The knee splint devised by H. O. Thomas, being suitable for use in many affections of the leg thigh, ankle, knee and hip might well be termed the universal splint for the lower extremity Originally intended to maintain traction on the knee, the Thomas splint has been variously modified to fulfill a number of purposes i.e., fixation and fixed traction during the patient's confinement to bed fixation and stiltting with and without traction, for walking and, by the addition of lateral and anterior straps, correction of deformity The three types of Thomas splint in most popular use will be described (1) the recumbency splint, with or without traction (2) the ambulatory splint with stiltting with or without traction and (3) the ambulatory splint for partial stiltting with fixation.

The Thomas splint as originally designed consists of a ring which passes around the upper extremity of the thigh and an inner and outer rod attached vertically to the ring and connected below by a cross bar The ring is made of a cylindrical steel rod while the vertical rods may be of either cylindrical or flat steel The ring extends above the greater trochanter over

the anterior aspect of the thigh passes below Poupart's ligament, and closely conforms to the perineum the gluteal fold, and the tuberosity of the ischium posteriorly. The circumference of the ring is made from a measurement of the thigh at the junction with the trunk, an additional two inches being allowed for padding. The outer bar is measured from a point above the greater trochanter and the inner bar from the perineum both extend four inches below the heel, following the general shape of the extremity, and are joined at the lower end by a bar one inch broader than the transverse diameter of the

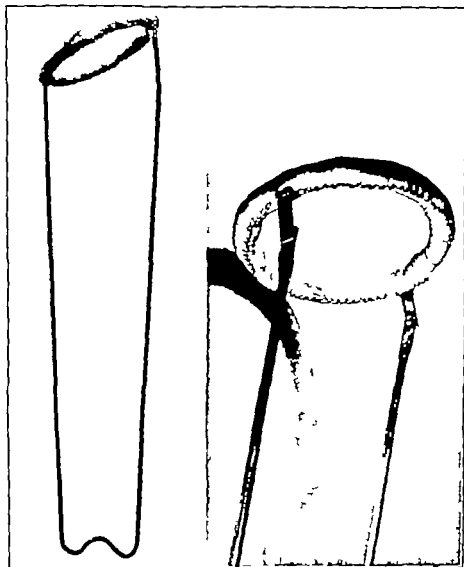

Fig. 18.—Thomas splint for lower extremity and modified Thomas splint with hinge for upper extremity

ankle joint. If preferred one continuous steel rod may be attached to the ring and bent to the proper shape. The ring is well padded with felt and covered with either a cotton flannel bandage or leather. To provide additional support posteriorly slings of heavy cloth are stitched or pinned to the rods.

The leg is prepared by washing with soap and water shaving and sponging with alcohol. Strips of adhesive are attached to the inner and outer aspects of the leg from a point just below the knee, as for Buck's extension,

and are allowed to extend twelve to eighteen inches below the foot. The loose ends of the adhesive are rolled into heavy cords as one would roll a cigaret.

In applying the splint the foot is passed through the ring and the ring is pressed upward to rest upon the perineum, the tuberosity of the ischium and above the greater trochanter. The free ends of the adhesive strips are then tied to the terminal bar and traction is exerted to the desired degree. A cloth or leather legging to which lateral straps are stitched may be used instead of adhesive should the skin become irritated. Slings of outing flannel are passed behind the leg and thigh around the inner and outer bars, and pinned. A bandage is then applied to the splint and limb thus retaining the splint snugly in position and adding to the comfort of the patient. A foot piece should be attached to the lateral bars to hold the foot at a right angle to the leg otherwise the foot must be dorsiflexed at least three times a day to prevent contracture of the tendo achillis and equinus deformity.

The splint for walking with stiltting is of the same proportions as that for recumbency. The terminal bar may be broader and covered with leather to facilitate walking. When stiltting with fixation is desired, a leather strap is fastened to the heel of the shoe and the terminal bar to retain the foot at a right angle to the extremity.

Every physician who is called upon to treat injuries or affections of the lower extremities should thoroughly understand the application of a Thomas splint and should keep in stock three sizes to be used in an emergency as follows: (1) For children from four to eight years of age, the circumference of the ring should be 15 inches, the outer bar 25 inches, the inner bar 23 inches, and the terminal bar 3 inches. (2) For children eight to fourteen years of age the circumference of the ring should be 19 inches, the outer bar 30 inches, the inner bar 28 inches, and the terminal bar $3\frac{1}{2}$ inches. and (3) for those above fourteen years, the circumference of the ring should be $22\frac{1}{2}$ inches, the outer bar 39 inches, the inner bar 36 inches, and the terminal bar 4 inches. These splints are not only a convenience to the physician but also serve to prevent shock and reduce mortality after severe injuries of the extremities, and to permit safe transportation of the patient.

Corrective Splint (Campbell Mitchner)—Flexion deformity of the knee may be corrected gradually by a short splint based upon the Sinclair modification of the Thomas splint. This apparatus permits regulation of extension or flexion of the knee by means of a turnbuckle inserted into inner and outer bars. The tendency to subluxation of the tibia on extension of the contracted knee is prevented by a hinged support to the calf of the leg. The hinge is controlled by a set screw which makes direct pressure upon the calf and indirectly upon the upper extremity of the tibia thus preventing any backward displacement of the tibia. Traction is exerted on the leg by adhesive strips fastened to the cross bar of the splint (Fig. 19).

Corrective Casts—Flexion contracture of the knee may be gradually corrected by plaster casts.

A long leg plaster cast which has been well padded over the heel, tendo achillis, malleoli, crest of the tibia and the patella is applied from groin to toes. Having set sufficiently the cast is partially divided around the knee, a

shelf of plaster from the thigh portion being allowed to project over the patella. Hinges may or may not be incorporated in the cast if so the center of the hinge and the knee should coincide. A steel upright and turnbuckle are then applied and correction is instituted as soon as the cast dries.

If hinges are omitted, a shelf of plaster is left just proximal to the patella and a piece of copper wire is embedded in the cast to prevent the plaster hinge from telescoping. Steel uprights are then incorporated in the cast, as above described, or blocks of wood of increasingly large size may be inserted into the opening at appropriate intervals to straighten the knee.

Correction should be gradual, being limited by the tolerance of the patient. Close observation is necessary for the early detection of complications, such as pressure sores, vascular and nervous disorders, and posterior subluxation of the knee.

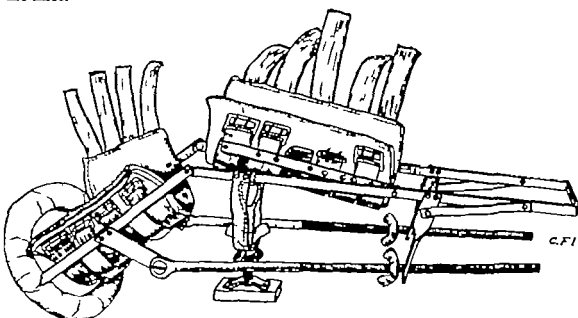

Fig. 18.—Campbell-Mitchner corrective splint for flexion contracture of knee.

Braces

The Thomas splint for walking with partial weight bearing may be attached to the shoe by means of a steel stirrup with a movable joint at the ankle or preferably by a caliper joint. In the latter the rods terminate below in a pair of calipers which fit into a tunnel of steel through the heel of the shoe. The tunnel should be placed obliquely from without inward, to permit normal abduction of the foot. Adjustment of the splint for partial weight bearing is greatly facilitated by a turnbuckle with a lock-nut on both bars below the ring.

Braces now in common use are constructed on the same principles, usually with a joint at the knee and ankle. The two lateral bars for the leg and two lateral thigh bars are joined posteriorly by padded semicircular metal bands which conform to the contours of the leg and thigh. Leather cuffs are laced in front to hold the apparatus in position. When complete fixation is desired, a leather corset, laced in front, and extending from the ankle to the groin, may be fitted. For partial weight-bearing a Thomas ring is attached to the proximal end of the thigh bars otherwise the brace extends as high on the thigh

FIG. 20.—Joints for knee braces. *A* Stop joint prevents hyperextension yet allows full range of flexion. *B* Drop ring catch may be locked in extension for walking or released for flexion on sitting. *C* Control dial joint may be regulated gradually from complete rigidity to full range of motion.

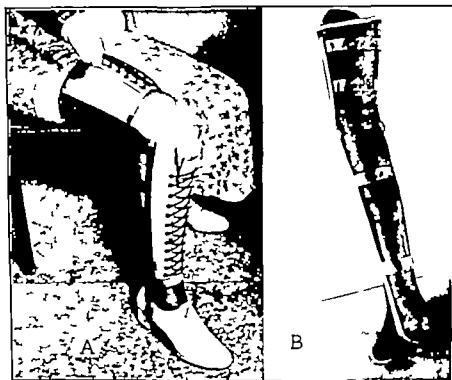

FIG. 21.—*A* Leather lacer brace from ankle to knee, with free motion joints at ankle and knee. *B* Leather lacer brace from groin to toes, reinforced by steel bars. Motion may be permitted at knee when indicated, by removal of brad from metal joint and removal of section of leather which encircles knee.

as is commensurate with comfort. Other than these features, the brace is varied according to the requirements of the individual case, particularly as to the type of joints at the knee and ankle.

If the brace is to be worn constantly a caliper attachment permits removal of the shoe and the application of a foot plate at night to prevent equinus deformity. At the knee, motion may be totally restricted or full motion may be allowed yet hyperextension prevented by a "stop joint" by means of a "drop ring" catch the joint may be locked in extension for walking or released for flexion on sitting. A control dial joint may be adjusted to allow a gradual increase in the range of motion (Figs 20 and 21).

Cage Knee Brace.—A short brace known as the cage knee brace, is suitable when less complete fixation will suffice. This apparatus consists of steel bars which extend from the junction of the upper and middle thirds of the leg to the center of the thigh and are connected by metal bands at their upper and lower ends opposite the knee is a movable joint, which can be held rigid by a screw or brad. A leather lacing encloses the calf below and the thigh above. If the contour of the limb prevents the brace from fitting snugly and the brace slips downward, the steel bar on the inner aspect may be attached to the shoe by a steel stirrup in the heel, and a joint may be placed at the ankle.

Bandages

Following many procedures upon the knee, fixation by a cast or brace is unnecessary yet some support is desirable. For such purposes, a heavy "track" bandage six inches wide and five yards long (similar to those used for binding the ankles of horses), as suggested by F. D. Dickson, serves admirably. Various types of elastic or semielastic bandages may also be utilized. Elastic knee caps with light metal hinges have been found effective.

Skin Traction

Buck's Extension.—This form of apparatus is commonly employed in affections of the knee to correct mild deformities and relieve pain from muscle spasm. The method of applying Buck's extension to the knee is similar to that described for the hip (p 46), with the following exception. Adhesive strips are attached to the inner and outer aspects of the leg below the knee weights are added beginning with four pounds and increasing as indicated.

Skeletal Traction

Skeletal traction for fractures of both bones of the leg or for fracture of the tibia involving the knee is established by a wire inserted transversely through the os calcis at a point in line with the internal malleolus, midway between the superior and inferior surfaces of the os calcis, or through the tibia just above the ankle.

THE HIP

The most serviceable position for the ankylosed hip is 150 degrees flexion, neutral abduction and rotation. Since there is a tendency to malposition in flexion however complete extension should be maintained during the acute stage of all affections of this joint.

Casts

Casts for immobilization of the hip may extend (1) from the nipple line to the toes on the affected side (the long single spica) (2) from the crests of the ilia to the knee (the short single spica) (3) from the nipple line to the toes on the affected side and to the knee on the opposite extremity or (4) from the nipple line to the toes on both sides (the double spica)

For the proper application of a cast, the body and lower extremities must be elevated by supports beneath the shoulders, sacrum and feet to permit access to all sides of the body. An orthopedic table is desirable. The sacrum is raised upon a small triangular pedestal known as the hip rest. Special attention is given to the padding of the bony prominences as the sacrum iliac crests, anterior aspects of the tibiae the malleoli and the heels. In applying the cast, the bandages should be carried well over the anterior and posterior aspects of the hip joint and plaster reinforcements placed over the points of greatest strain otherwise the cast may be expected to break. As consolidation takes place the plaster should be carefully molded to the crests of the ilia. When both legs are included a wooden bar must be incorporated between the thighs to prevent breaking of the cast by leverage.

Casts and Splints to Prevent External Rotation of the Hip—When complete immobilization of the knee and hip is unnecessary a simple apparatus may be utilized to prevent external rotation contractures of the hip.

With the heel and bony prominences of the ankle heavily padded a plaster cast is applied from the toes to just below the knee. Before the plaster sets, a stick twelve inches in length is attached transversely to the posterior surface of the cast at the heel. With the extremity slightly rotated internally the stick should be horizontal to the surface of the bed, the major portion of its length on the outer side of the foot.

A removable rotation splint is constructed by incorporating a steel bar on the posterior portion of the foot plate of a well padded short posterior night splint with straps and buckles.

Splints

Thomas Splint.—The Thomas splint, as previously described for the knee, may also be utilized for immobilizing the hip. By placing a hinge joint at the knee, the extremity may be suspended with the knee and hip in any desired degree of flexion.

Hodgen Splint.—The Hodgen splint is similar to the ordinary Thomas splint, differing in the following respects. At the knee the lateral bars are bent to permit immobilization of this joint in approximately 150 to 140 degrees flexion. For the purpose of suspension, rings are attached to the lateral bars of the splint near the ankle and between the hip and knee. The Thomas ring is intact on the anterior half while posteriorly the two bars are connected by a leather strap. This splint may be used solely for suspending the extremity in an elevated position with or without skin or skeletal traction. Should skeletal traction be desired the wire may be placed through the os calcis, upper portion of the tibia or lower portion of the femur. The lower portion of the splint is fastened to the foot of the bed, to provide a stationary support.

for the extremity. In addition the splint may be utilized for traction purposes, according to the original description of Hodgen, or following the principles of a Russell traction.

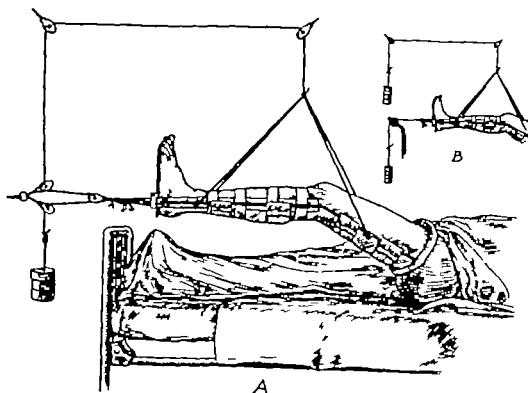

Fig. 12.—Hodgen splint. A Leg supported in Hodgen splint with Russell traction. B Modified Russell traction.

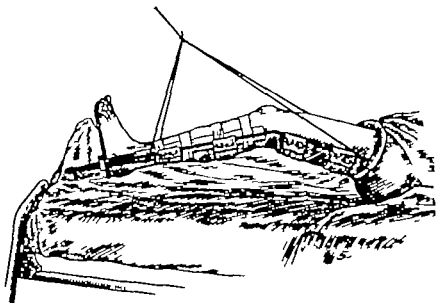

Fig. 13.—Lower extremity suspended in splint, according to original description of Hodgen.

Thomas Splint With Pearson Leg Piece.—The Pearson leg piece is attached to the Thomas splint by special clasps built into the piece proper with this attachment active and passive mobilization of the knee may be instituted as soon as feasible. The apparatus is widely used for the traction suspension treatment of fractures of the femoral shaft

Convalescent Splint.—The convalescent hip splint is a modification of the original Thomas hip splint. This apparatus is constructed upon a steel bar which extends posteriorly from the scapula to the foot on the affected side, conforming to the contour of the posterior aspect of the chest, loins, buttocks, thigh and calf, and terminates in a sole plate. To this bar are attached steel bands with straps which encircle the chest, the pelvis below the iliac crests, and the upper and lower thirds of the thigh and calf, and are fastened with buckles. A sole plate prevents rotation of the lower extremity. In bilateral affections, a double splint of this type may be applied.

Fig. 24.—Hodgen splint rigged for skeletal traction.

Corrective Splint.—Apparatus similar to that described for contractures of the knee may also effectually correct those of the hip. Here contractures usually are observed in three directions: flexion, abduction or adduction, and internal or external rotation. The apparatus, therefore, must be so constructed to apply gradual corrective force in these planes. Since this apparatus is too cumbersome to be practicable, correction usually is secured by traction.

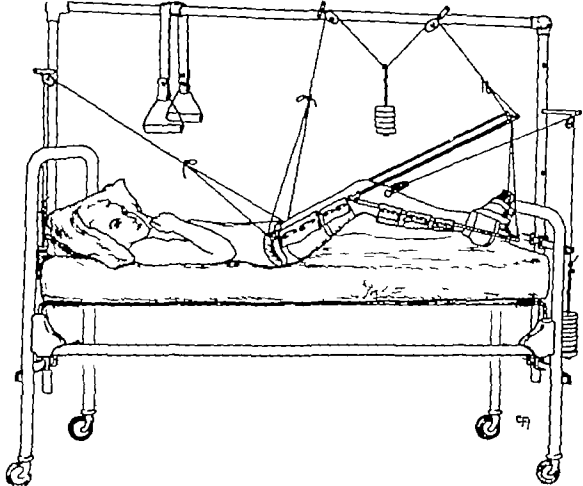

Fig. 23.—Extremity suspended in a Thomas splint, with Pearson leg piece for skeletal traction.

Fig. 24.—Unilateral and bilateral corselet hip splints.

Braces

The Thomas caliper brace is useful as a convalescent measure in many affections of the hip joint when only partial weight bearing is allowed. The abduction hip brace of Bradford, which is a modification of the Thomas knee splint, is also valuable. The anterior half of the perineal ring is omitted, the other half is continued upward over the pubic bone and genitals, then downward to the opposite groin and along the groin to the middle of the

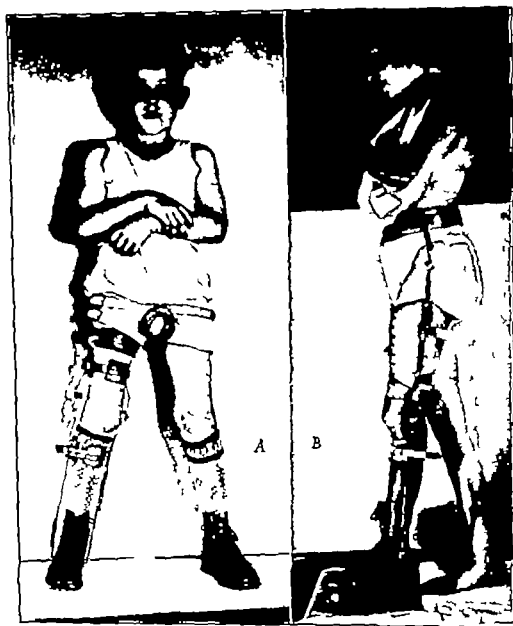

Fig. 27.—A, Bradford abduction hip brace. B, Pelvic band, freely movable hip, drop ring catch at knee, and limited motion ankle joint with three-inch balsam wood elevation.

gluteal fold. The terminal bars are passed through a tunnel in the heel of the shoe. Joints may be incorporated at the knee to permit flexion when the patient is sitting yet hold the knee rigid on walking. When a fair degree of immobilization of the hip is desired, a steel bar is continued up the side of the chest and held in place by semicircular padded bands and straps around the chest and pelvis. A joint is attached to the bar at the hip, this may be held rigid when weight-bearing is begun. For maintenance of abduction, an in

verted V piece with a joint at its apex is fastened by one arm to the thigh bar of the affected side. The opposite arm is fixed to the unaffected thigh by straps.

When weight bearing and absolute immobilization of the hip are desired a leather lacer brace, reinforced by steel bars, is constructed to encase the thigh, and leg from the nipple line to the ankle. Usually, the joint incision at the knee is held rigid in the beginning when motion is permissible, the incision is cut out at the knee and the joint unlocked. A caliper joint at the ankle permits the attachment of a shoe or sole plate.

Skin Traction

Buck's Extension.—Partial immobilization, correction of mild deformities, and relief of pain from muscular spasm are often accomplished with Buck's extension. This measure is one of the simplest and most valuable, and is applicable to a larger number of conditions than any other appliance.

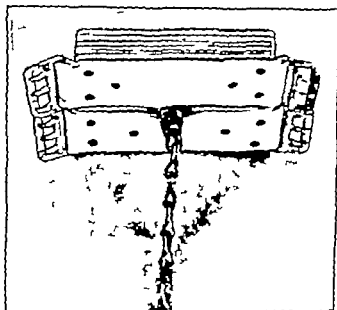

Fig. 22.—Spreader block for Buck's extension. Buckles allow easy adjustment of distance between sole of foot and block.

The patient must remain constantly in the reclining position, at no time being allowed to assume the sitting posture. The entire body should be supported on a firm surface either a Bradford frame may be used, or board placed beneath the mattress to prevent sagging of the bed from the weight of the pelvis.

After the limb has been shaved, strips of adhesive plaster two inches in width are applied longitudinally to the inner and outer aspects of the extremity extending upward to just below the hip and distally eight inches beyond the tip of the foot. These are held in place by circular strips of adhesive which, when turned, are covered with a cotton elastic bandage. The ends of the adhesive strips are folded on themselves and split down the center to form two tails. To prevent undue pressure on the inner and outer malleoli a spreader block is attached being constructed as follows. Two canvas straps, approximately six inches

long with a buckle at each end, are tacked to a block of wood three to four inches long which has a hole in its center. A rope is drawn through the hole and knotted and the block is then well padded. The two tails of the adhesive strips on each side of the malleoli are fastened to the spreader block passing through the four buckles; this facilitates adjustment of the spreader block to the desired distance from the sole of the foot and also maintains equal tension on the inner and outer straps. The block should be sufficiently close to the sole to prevent the foot from dropping into equinus. A pulley is attached to the foot of the bed in a direct line with the affected limb and the free end of the rope is passed through the pulley. Weights are applied beginning as a rule, with four pounds, and gradually increasing to ten or fifteen pounds, as indicated



FIG. 29.—Balanced traction for gradual correction of bilateral flexion contractures of knees and hips.

Extension is begun in the angle of deformity when deformity is present. If the hip or knee is flexed at a right angle, the patient is placed on a firm bed and a support of proper height is inserted beneath the knee. Balanced traction may be employed a sling under the knee providing traction in an upward direction. As the knee and hip extend the limb is lowered until full extension is secured. Traction must always be in a direct line with the leg and adjusted as the deformity is corrected.

When no deformity is present, Buck's extension may be utilized to allay muscle spasm. Traction is instituted with the knee in extension and the hip in the neutral position.

Skeletal Traction

Skeletal traction wherein pull is exerted directly upon the bones, is much more effective and comfortable than skin traction considerably more traction may be secured in this manner than is possible with the ordinary methods of skin traction. The obvious disadvantage of the procedure is the danger of infection around the pins or wires. The number and severity of infections vary according to the size of the wire or pin employed and the type of metal of which they are constructed. With rare exceptions, we prefer a rustless steel 1 mm Kirchner wire for traction as this renders danger from infection practically negligible. The insertion of the wire should not be taken lightly, even though the procedure is a simple one, as infection from a wire can be equally as serious as that from a major operation. Routine aseptic surgical technic, with adequate draping should be carried out invariably.

For affections of the lower third of the femur the wire is inserted by a special drill through the anterior portion of the tibia at the level of the tibial tubercle. For lesions of the upper two-thirds of the femur or for the hip the wire is inserted through the lower metaphyseal region of the femur midway between the anterior and posterior surfaces. In children, the wire should be well proximal to the epiphysis.

After insertion of the wire, small incisions are made distally from the apertures on the skin, to prevent tension on the skin when traction is begun. The incisions are dressed with small circular sponges placed over the ends of the wires and thoroughly saturated with collodion. These dressings are not disturbed until the wires are removed. To preclude danger of infection from undue to-and fro excursion of the wire within the bone, small cork stoppers are placed between the skin and the traction loops. As a further precaution, the traction should be exerted on the loop in a direct line with the leg the wire being as near a right angle to the transverse axis of the leg as possible. This in itself aids materially in prevention of to-and fro excursion.

Fixed Traction

Fixed traction has the advantage of permitting the patient to be turned as often as he desires, thus practically obviating the danger of decubital ulcers.

The Hoke-Martin "plaster traction apparatus affords an excellent means of fixed traction. This apparatus consists of two longitudinal bars joined at the distal end by a transverse rod and a ratchet windlass two inches from the distal end of the rod. The lateral bars conform to the contour of the extremity.

Technic.—Strips of adhesive two inches in width are placed on the thigh as for a Buck's extension, the folded ends of the adhesive extending at least eight inches beyond the heel. Padding is then wound about the extremity as for a double spica cast, from the nipple line to the toes on the normal side and to the knee or ankle on the affected side. When the cast extends to the ankle, cotton or cellulose cotton is added to the usual padding to allow for excursion of the leg inside the cast. Traction apparatus is incorporated in the cast on the affected extremity. The ends of the adhesive strips which extend beyond the heel are engaged on the points of the ratchet windlass and tightened by turning the windlass with a key. Countertraction is exerted by the plaster

cast on the sole of the opposite foot. Traction is increased daily until the desired position is obtained. This is similar in principle to so-called well leg traction.

For traction with the knee and hip in flexion, the apparatus is incorporated in the cast in line with the femur. The leg is supported in a Pierson attachment with a foot plate to maintain the foot at a right angle. Either skin or skeletal traction may be used.

THE SPINE

Immobilization of each region of the spine presents a different mechanical problem. Certain principles however, are applicable to the entire spine.

In destructive or traumatic affections involving the bodies of the vertebrae the spine should be immobilized in hyperextension, as loss in continuity of bone tends to cause flexion of the spine by gravity or muscular pull, resulting in kyphosis. In affections of the upper third of the spine, the weight of the head is an important factor in the development of deformity and in exacerbating the process, apparatus for the purpose of fixation, therefore, must also relieve the spine of this weight. In the lower lumbar spine complete fixation is not possible unless one or both hips are included in the apparatus. In the presence of a progressive destructive lesion, deformity is prevented by immobilization of the spine with the patient in the supine position.

Sacroiliac Belts

Many types of belts have been devised, with numerous minor variations. A description of one will suffice. This type of support is inadequate except for mild affections of the low back region for women properly fitted surgical garments or corsets, are particularly satisfactory.

A simple belt, with removable and adjustable pads extending from the crest of the ilium to the upper extremity of the coccyx, is made of canvas or some other type of resistant cloth. Metal stays and leather straps are incorporated to prevent wrinkling and shoe string lacings anteriorly and posteriorly and on each side permit adjustment of the apparatus for compression of the pelvis. Permeal bands, passed through rubber tubing will prevent upward displacement of the belt. For women suspension garters may be attached to the belt and fastened below to the hose.

Casts

Plaster of Paris casts have the advantage of affording continuous fixation of the spine. For physical therapy and heliotherapy the cast may be bivalved and the anterior and posterior halves used alternately for support.

As a temporary measure, or for the purpose of transportation, a plaster bed may be made which conforms closely to the contour of the spine from the superior aspect of the head to the tip of the sacrum. The patient is placed prone upon a table and a strip of outing cloth or other padding is cut to the desired dimensions and spread over the back. The plaster of Paris bandages are folded, first in a longitudinal direction then transversely covering the posterior half of the body. After setting the cast is removed all rough edges are trimmed, the padding adjusted and held in place by adhesive plaster the cast is then reapplied and bound to the body by adhesive strips and bandages.

When complete rest is desired, the entire spine is immobilized. This may be effected by a cast which includes the thighs below and the head above. Fixation of limited regions may be accomplished by casts of the three following types, all of which may be modified as occasion demands.

1. Plaster jacket for immobilization of the midregion of the spine (from the ninth dorsal to the second lumbar vertebrae)

2. Plaster cast for immobilization of the spine above the ninth dorsal vertebra including the chin and occiput or if necessary, practically all of the head.

3. Plaster cast for immobilization of the lower spine, beginning above at the nipple line and including one or both hips.

An increase in body weight may cause the cast to become uncomfortable, necessitating its removal. More frequently however removal is required because of atrophy of fat beneath the cast and consequent loss of the efficiency of the support. Care should be taken to prevent foreign articles from falling under the cast, as they may cause discomfort and pressure. While the patient is in the cast, a close watch should be kept for decubital ulcers. A cast should be retained no longer than three months at the latest. One patient, however insisted upon retaining a cast for three and one-half years no apparent deleterious effects on the skin were observed.

There are several methods of applying casts for lesions of the spine (1) For applying casts from the nipple line to one or both knees a routine fracture table is used, (2) for jacket casts, or casts which extend from the iliac crest and include the chin and occiput, the Sayre suspension Hibbs frame or a modification of the latter is most efficient (3) for applying hyperextension casts, which extend, as a rule, from well above the nipple line to the iliac crest or to one or both knees, the canvas sling canvas hammock, O'Donoghue jack, Goldthwait frame or portable hyperextension frame is appropriate. Since special apparatus is not always available, improvised supports for the application of body casts will also be described.

Before application of the cast by any method, the skin of the patient is prepared and the region is covered with stockinet. Being elastic, the stockinet conforms closely to the body. Scratchers, or long strips of flannel, may be inserted beneath the stockinet to add to the comfort of the patient. For jacket casts, the iliac crests, which act as a support, must be well padded with sheet wadding outing flannel, or felt. The chin and occiput are similarly padded when the cast is to include this area.

Sayre Suspension.—By the Sayre suspension method traction is exerted on the head, separating the vertebrae and straightening the spine. For jacket casts, a leather halter which conforms to the chin and occiput is employed. Straps are placed on each side and fastened above to a crossbar. A block and tackle are attached to the center of the crossbar and suspended from the ceiling or some other point overhead in orthopedic clinics and hospitals where casts are frequently applied, a rectangular pipe or wooden frame is used. The halter is adjusted to the head of the patient and traction is exerted through the block and tackle until the heels are elevated and only the balls of the feet rest upon the floor. The end of the rope is attached to a cleat at some convenient point. The upper extremities are abducted at a right angle to the body and the patient

lightly grasps the lateral posts or other fixed objects. Plaster of Paris bandages are then applied in layers to a thickness of one-fourth to three-eighths inch, these should be molded over the well padded crests of the ilia and should otherwise conform to the contours of the body. After solidification the halter is removed and the cast trimmed. Anteriorly, the upper edge of the cast should extend to the sternal notch, curving under each axilla to permit free use of the upper extremities. Below, anteriorly, the cast is trimmed to the level of the symphysis pubis and concavities are cut on each side to permit flexion of the thighs in the sitting position. Posteriorly, the cast is trimmed above on a level with or just below the spines of the scapulae, and below to the top of the gluteal cleft. The stockinet at the upper and lower ends is turned outward and fixed by additional bandages, thus retaining the padding in situ and protecting the skin from the rough edges of the cast.



Fig. 20.—Cast for support of upper dorsal or cervical spine extends from chin and occiput to below crests of ilia. Cast must be well padded over body prominences.

For adults, if respiration is difficult or pressure symptoms are present after eating an abdominal window six to eight inches wide may be cut in the cast. Windows are often required in the first casts, though unnecessary in those subsequently applied.

For support to the upper dorsal or cervical portion of the spine shirting or stockinet is applied to include the head, holes being cut for the eyes, nose, and mouth. The patient is suspended by a muslin sling or halter. The first

other, suspending the spine between. A sling of canvas or heavy muslin from three to five inches in width is inserted beneath the affected region and traction is exerted through the block and tackle until the proper degree of hyperextension is secured. The padding and cast are then applied. After consolidation of the cast, the sling is cut on both sides at the surface of the cast and further plaster bandages are laid over the defect. If the cast is to be applied about the shoulders, neck, and head the head may be supported by a second sling beneath the occiput. If the hips must be included in the cast, a hip rest may be substituted for the box which supports the thighs as for the application of a plaster spica. A special table considerably expedites this procedure (Fig 31).

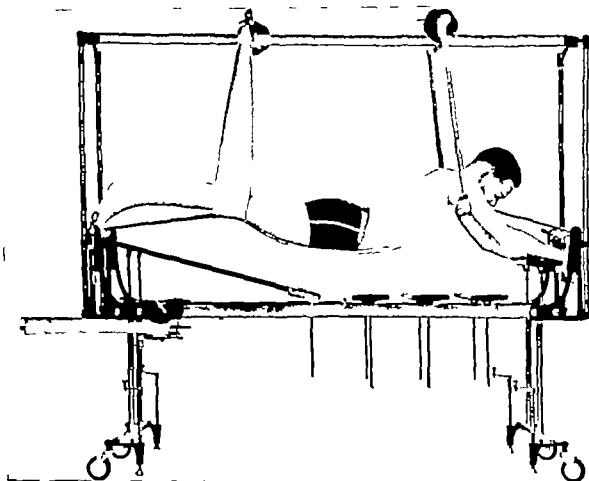

Fig. 32.—Hammock hyperextension of spine on Bell fracture table. (Courtesy of Mr Gilbert Hyde Chick.)

Hammock.—For the application of a cast by the hammock method, a rectangular pipe frame or special table is necessary. A hammock of canvas or heavy muslin is attached at one end to the crossbar of the frame and at the other end to a steel rod. Ropes are fastened to the rod and controlled below by a pulley and ratchet. The patient is placed face downward upon the hammock and tension is released by the ratchet until the desired degree of hyperextension is secured. The cast is then applied about both hammock and patient. After consolidation of the plaster the hammock is removed and the cast trimmed above and below (Fig 32).

O'Donoghue Jack.—The O'Donoghue jack is used principally for the reduction of compression fractures of the dorsolumbar region. This apparatus

consists of an ordinary automobile jack with a detachable metal platform six inches in length and four inches in width. The platform is padded with heavy felt and the patient placed across it in the supine position, the fracture being immediately over the jack. The shoulders are supported on the edge of a fracture table and the legs tied to the foot pieces (or two boxes on a flat surface will suffice to support the hips and shoulders). As the jack is raised, the spine is hyperextended to the desired degree.

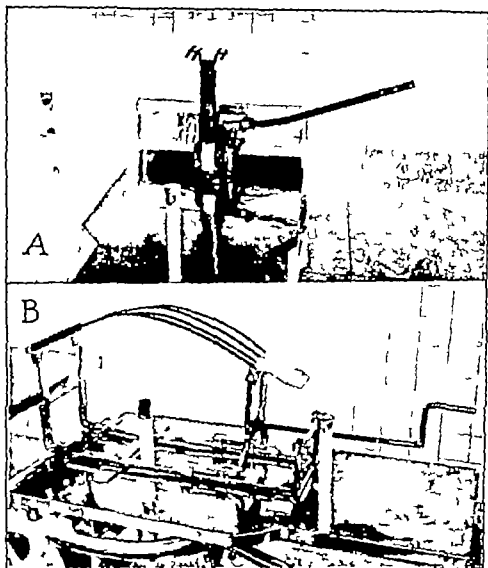

Fig. 32.—Portable apparatus for hyperextension of spine. A. O'Donoghue jack. B. Modification of Goldthwait hyperextension frame.

After the cast is applied the platform is removed from the jack, remaining within the cast. The patient is then turned on his face, the platform with drawn from the cast through a window and the defect filled with additional plaster.

Goldthwait Frame.—Many years ago Goldthwait described an apparatus for applying hyperextension casts. A rectangular gas pipe frame was placed between two saw horses and two adjustable steel slings were suspended from the side bars in the center of the frame. Two prongs were fixed in a vertical

position to the center of each sling, and malleable steel bars of proper length were in turn suspended from these prongs, providing support for the patient's spine in the desired degree of hyperextension. Goldthwait later devised a less cumbersome apparatus which stood on an ordinary table, the frame being omitted.

Portable Hyperextension Frame.—Many improvements, such as stabilization of the malleable rods which are adjusted to the desired degree of hyperextension by a screw attachment, have since been added to the Goldthwait apparatus. We are unable to establish priority for the invention of these features. No originality is claimed for the hyperextension frame illustrated in Fig. 33B.

The Bell fracture table is particularly adaptable to the application of hyperextension casts by either the sling or hammock method. The cast may be applied with the patient suspended in the prone position on a canvas hammock, or hyperextended in the supine position on a sling and hammock. Hyperextension is secured by a transverse steel rod sling at the apex of the desired curve the rod being attached by muslin strips to a windlass above (Figs. 31 and 32).

Watson-Jones Two Table Postural Reduction.—The conscious patient is laid between two tables, the front table being 10 to 12 inches higher than the back table. The upper table is clear of the chest, while the lower table extends to the upper thighs. The trunk is entirely unsupported, the patient supporting himself on the front table by his abducted arms. The plaster cast is applied with the patient in this position. The weight of the body and the additional pressure of rubbing the successive layers of the cast are sufficient to effect a reduction of the fracture.

Corrective Jackets.—The various types of plaster of Paris jackets employed for correction of deformities of the spine are described in detail in the section on Scoliosis.

Braces

Removable jackets of leather or celluloid may be made over a plaster model of the patient's body. For making the leather jacket a piece of leather of suitable dimension is soaked in hot water stretched over the torso and, when completely dry, is removed. This is lined with chamois skin and reinforced with steel bars about the pelvis and up the back. Hooks are placed along the anterior margins for lacing. Fenestra in the leather add to the comfort of the patient in warm climates or during the summer.

Celluloid jackets are made by placing several thicknesses of stockinet over a plaster torso and painting each with a solution of cellulose acetate. The solution should be fresh and of the consistency of thick syrup or molasses. Tincture of ferric chloride may be added to the solution to make the jacket noninflammable. This type of brace gives excellent support but may cause irritation of the skin in warm climates.

The majority of the spinal braces in current use are modifications of the original Taylor brace which consists of two parallel steel bars, one on each side of the spinal column, conforming to the contour of the back, fastened at the lower end to a pelvic band and above to a short crossbar at the level

of the spines of the scapulae. Straps attached to the upper ends of the upright bars pass over the shoulders and backward beneath the arms to the point of origin. A canvas apron covering the chest and abdomen is fastened to the brace by straps and buckles at different levels anteriorly thus holding the brace

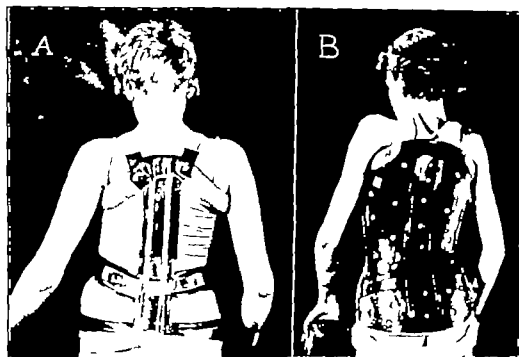

Fig. 34.—A Steindler back brace. B Leather lacer corset reinforced by steel bars curved to maintain correction of scoliosis.

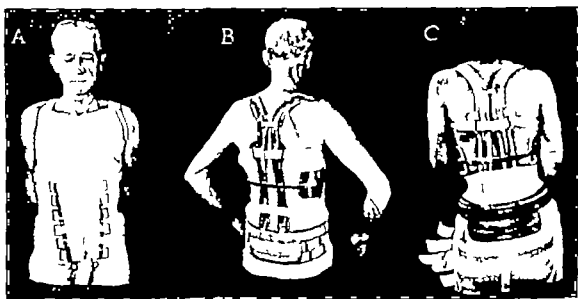

Fig. 35.—A and B modified long Taylor spine brace. C Long Taylor spine brace with sacroiliac attachments.

in close approximation to the body. Lateral support may be added by steel plates which conform to the lateral aspect of the thorax and are connected to the upright bars by another transverse steel bar. The pelvic band should fit snugly below the crests of the ilia and should be fastened anteriorly by buckles.

In affections of the upper dorsal or cervical spine the head is immobilized by an apparatus fastened by a steel rod to the upper transverse bar of the spinal brace. This apparatus consists of a steel plate which supports the occiput, and a strap which passes around the forehead to hold the head in position. The weight of the head may be lifted from the spine by a circular aluminum attachment which conforms to the chin and occiput and is connected to the brace below by a longitudinal bar. The attachment is adjustable, insuring constant support of the head, the chin piece is so constructed as to be removable. With this measure the weight of the head is borne largely by the pelvis through the vertical bars and the pelvic band.

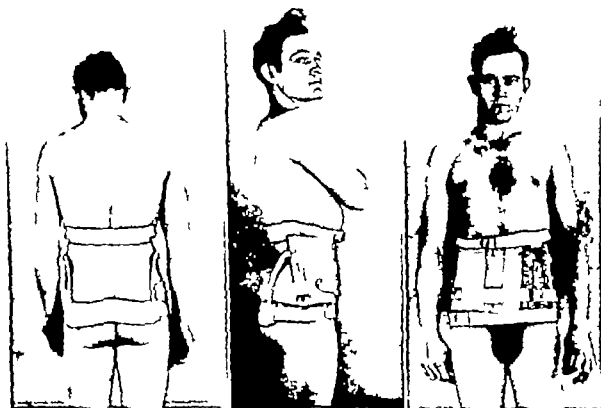

Fig. 34.—Williams back brace.

In children, when complete fixation of the spine is desired, the head also must be immobilized and the brace prolonged below to incorporate both thighs. This is accomplished by two steel bars attached to the pelvic band and extended down the posterior aspect of each thigh to the knee. Two metal bands are fastened to each bar one at the gluteal fold and the other just above the knees, and are held in position by straps and buckles over the anterior aspect of the thigh. Support is thus provided from the occiput to the knees. In destructive lesions, such as tuberculosis, the brace will maintain the maximum fixation and reduce deformity to a minimum.

For adults with affections of the lower lumbar or lumbosacral region a low back Taylor brace is made which extends only from the pelvis to the dorsolumbar region. A sacroiliac belt may be attached to the pelvic band and incorporated within the brace. For the average low back affections, a light brace that covers a minimum of skin surface provides some degree of flexibility and relieves an

increased lumbar lordosis, is desirable. The Williams' back brace (Fig 36) fills these requisites admirably.

A light and efficient jacket, such as the Knight or Steindler brace, is often employed as a convalescent measure in lateral curvature. The apparatus is made over a plaster torso. Two bands of steel, one just above and one just below the crests of the ilia encircle the anterior superior spines, firmly gripping the pelvis. Two strong steel bars are placed up the back. A cross band at the

Fig 37—Brace for complete fixation of entire spine, extending from head to knees. Used almost exclusively for tuberculous of spine in children.

level of the spines of the scapula passes under the axillae supporting the arms the anterior part of the crutch is flattened out to exert pressure backward below the clavicle. In front steel bars extend down to the girdle and, to give the crutches further support, a flat steel stay is run from their center to the girdled band just above the iliac crests. Straps are placed anteriorly to hold the brace in position and, if desired, elastic bands may be attached to provide lateral pressure.

Bradford Frame—For maintaining the patient on a firm surface in the supine position the most efficient apparatus in common use is the rectangular gas pipe frame with canvas cover described by Bradford. This may be made by a plumber, blacksmith, or anyone capable of using a Stilson wrench. For young children, pipe one-fourth inch in diameter is used and for adults, pipe one inch in diameter, four elbows of corresponding size are also necessary. The frame should be slightly wider than the patient's shoulders and the length should be twelve inches longer than the patient's height. For the average adult, the length should be approximately six and one-half feet, or that of the usual bed. Threads are cut by dies on each end of the pipe, in reverse directions at opposite ends, to conform to the threads in the elbows. All parts are

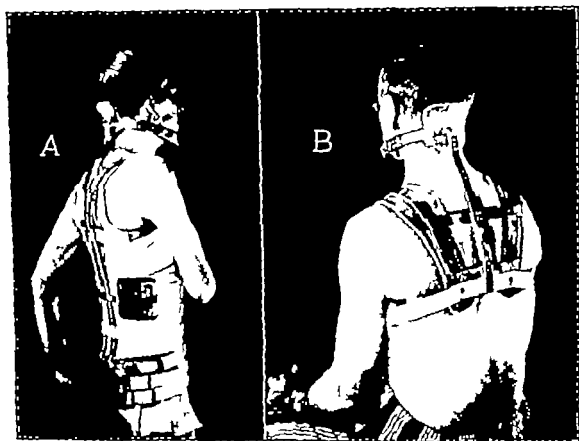

Fig. 38.—A, Long Taylor spine brace with attachment for support of cervical spine. B Cervical spine brace chin piece removable.

joined and tightly screwed together with a Stilson wrench. A heavy canvas cover is made, three-fourths the width of the frame and two inches less in length. Through eyelets one-eighth inch in diameter placed along the edges, the cover is laced to the frame with rope, giving a slightly elastic surface. A blanket is then placed over the frame and held in position by safety pins and a sheet is similarly applied. An oilcloth or rubber sheet is next laid over the midportion of the cover and this in turn is covered by a draw sheet. The cover is best made in three segments: i.e. a long upper and a long lower portion and a narrow central portion. Unless the cover is thus divided, the old fashioned bed pan should be used. The modern douche pan necessitates raising the hips too high and defeats the purpose of immobilization and rest.

The frame may be supported at each end by wooden boxes, although the patient is much more comfortable if the frame lies directly on the bed. The

care of the patient is facilitated by a system of ropes and pulleys with a control ratchet at the foot of the bed which permits elevation of the frame with the patient.



Fig. 30.—A For minimal support, a Thomas collar. B For more efficient fixation, a light cervical brace.

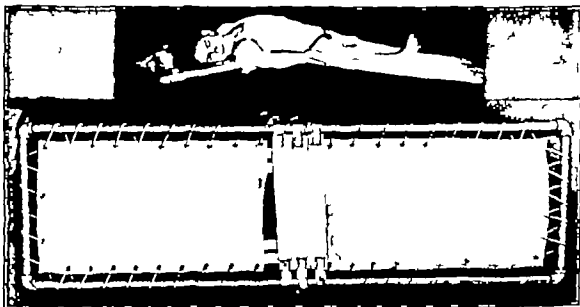

Fig. 40.—Bradford frame, and hyperextension Bradford frame with Carrell attachments.

Hyperextension of the spine may be secured by the use of strips of saddler's felt. These strips, which should be four inches in width for adults and proportionate widths for children, are inserted beneath the spine every few days until the desired degree of hyperextension is obtained. Or the frame may be

Fig. 41.—Use of bed pan facilitated by a system of ropes and pulleys with a control ratchet at foot of bed.

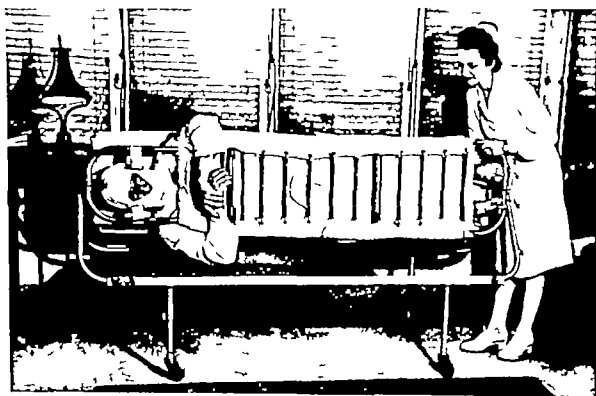

Fig. 4.—Stryker turning frames hold patient firmly permitting one nurse to turn patient with little effort and with a minimum of discomfort. (Courtesy of Orthopedic Frame Co., Kalamazoo Mich.)

bent to the proper degree to form a convex surface, according to the method of Whitman. Wallace attaches a hinge to the frame which permits its adjustment to the requirements of the individual case. The Rogers frame is similar in principle but more efficient.

The patient upon a Bradford frame requires careful nursing, even supposedly well trained attendants must have constant supervision. When in competent nurses or members of the family are in attendance, they must be taught how to bathe and dress the patient. For the bath the patient, with the frame, is turned on the side onto a firm surface and the frame is then removed. Or the head, shoulders, pelvis, and lower extremities may be supported and rotated with the trunk. Unnecessary flexion and side bending of the spine must be prevented. Frequent cleansing of the skin with alcohol and the application of dusting powder to the lower portions of the back and buttocks are necessary to prevent the formation of decubital ulcers.

Children or adults who turn in their sleep should be restrained by bands placed over the chest, pelvis, and thighs. The simple restraining splint devised by Carrell which allows exposure for heliotherapy, is preferable. Two iron rods are bent to conform accurately to the shoulders and thighs. The apparatus is attached to the upper end of the frame by means of a hinge, thence over the shoulders, along the sides of the chest and abdomen, and over the groin to a thumb screw attached to a crossbar on the frame just below the perineum.

The Stryker Turning Device—This apparatus consists of two Bradford frames, one anterior and the other posterior which are connected by turning devices clamped on the ends of the bed. A portable frame with the turning device supported by a base which rests on the bed or on casters is also available. The frames are made of lightweight tubing covered with heavy canvas and properly padded. For the standard hospital bed, they are 6 feet 3 inches long and for the portable unit, they are 6 feet 1 inch long. A 6 inch opening at the center allows toilet service. Attachments are provided for the support of the feet at right angles, and for the arms at the sides of the frame.

The patient is placed on his back on the posterior frame each end of which is attached to the turning device. The anterior frame is placed over the patient, securely anchored to the posterior frame and locked in this position. A spring lock at the end is then released allowing the frames to revolve through an angle of 180 degrees. At this point, the frames automatically lock leaving the patient face downward on the anterior frame. In like manner the patient may be turned again from this position to the posterior frame.

Traction

Head traction, for affections of the upper portion of the spine, may be instituted by the Savre halter. A rope is tied to the center of the crossbar and passed through a pulley fastened to the bed or to the center of the upper crossbar of the frame. Weights are attached to the end of the rope and increased until muscular spasm is relieved. Five pounds usually is sufficient, although ten pounds may be applied if indications demand. If the patient tends to slide upward, causing the bar to approximate the pulley and thus relieve traction, the head of the bed should be elevated.

Crutchfield tongs for skeletal traction on the cervical spine are used almost exclusively for fractures or fracture-dislocations. A description of these tongs and the method of their application will be found in the chapter on Fractures.

Should traction on the spine from below be required, weights may be applied to the legs by means of Buck's extension as described under appliances for the hip joint. The pulleys are attached to the lower crossbar of the frame or to the bed, in alignment with the lower extremities. Direct pelvic traction may be secured by means of a pelvic girdle and straps. Extension to the extremities, however generally is adequate.

THE UPPER EXTREMITY

In applying all apparatus for the upper extremity, except for lesions of the hand the fingers must remain sufficiently free to be doubled into a fist. This is vitally important. Active motion of the fingers should be practiced at frequent intervals.

THE SHOULDER

The most serviceable position of the shoulder usually is 150 degrees flexion, slight internal rotation, and 135 degrees abduction. In affections of this joint the arm tends to become fixed in adduction immobilization, therefore, should be carried out with special attention toward prevention of this deformity.

Casts

The shoulder may be maintained in any position desired by plaster of Paris casts of either of two types. The first type extends well over the iliac crests to insure firm support even then, in obese patients immobilization is not satisfactory as the cast rarely conforms snugly to the contour of the



Fig 45.—The hanging cast. For fractures of lower third of humerus, the forearm is maintained in a pronated position.

shoulder. The second type encases only the upper extremity and thorax and is suspended from the opposite shoulder by a strap or band of plaster. In either the elbow and wrist should also be immobilized, but the cast should not extend beyond the metacarpophalangeal joints, as motion of the fingers should be free.

The Hanging Cast.—This cast first described by Caldwell of Cincinnati in 1933 was designed for the treatment of fractures of the shaft of the humerus though it has also been used successfully for certain fractures of the humeral neck. In principle, the cast converts the forearm into a lever with the wrist as a fulcrum. The force is exerted in the line of the humerus, while the necessary traction is supplied by the cast and the unsupported portion of the arm and forearm.

With the forearm flexed at a right angle the cast is applied from the wrist to the axilla. A loop of wire is incorporated into the cast at the wrist for the suspending sling or if preferred, a plaster loop may be made to serve the same purpose. To correct high abduction fractures of the humerus a pad is placed over the inner aspect of the arm. In certain cases of fracture of the humeral neck with medial angulation, a pad is placed high in the axilla and fixed to the cast. Anterior bowing is corrected by shortening or lengthening of the suspending sling. To prevent a cubitus varus a fracture of the lower portion of the shaft should be immobilized with the forearm in pronation.

Splints

For fixation of the shoulder and shaft of the humerus, a Thomas splint, or Sinclair modification thereof, will suffice as for the lower extremity, or the humerus may be bound to the chest wall by adhesive strips, the forearm being supported in a sling. In the latter event a pad should first be placed in the axilla.

The Campbell traction humerus splint consists of a large metal plate which fits the lateral aspect of the thorax, an upper arm piece extending from the axilla to the elbow and a forearm piece joined to the upper bar at a right angle and continuing to the middle of the palm. The elbow is thus flexed at 90 degrees and the wrist is held in the neutral position. These segments conform to the contour of the inner aspect of the arm and forearm and vary in width from one and one half to three inches according to the size of the arm. The splint is well padded, placed as high as possible in the axilla and slightly to the anterior aspect of the chest, and held in place by straps of webbing passed about the body and opposite shoulder and fastened to the thorax piece. This portion of the splint is used as a convalescent support.

When firmer fixation or fixed traction is desired an attachment for straps is provided by a metal bar fastened to the inner surface of the arm piece and extending three or four inches beyond the elbow then upward at a right angle. Adhesive strips are placed on the inner and outer aspects of the arm and allowed to extend six to eight inches below the elbow. The strips are bound to the arm by loosely applied circular bands of adhesive. Reinforcements of adhesive secure the splint firmly in the axilla. The strips on the arm are then attached to the traction bar under tension. The forearm is bound to the forearm piece by adhesive and thus maintained in midposition as to rotation. A roller bandage of gauze or muslin is wrapped about the entire upper extremity.

The arm, forearm and chest portions of the above described splint were devised by Henderson as a convalescent support following fractures of the upper end of the humerus. The portions for traction were added by Campbell. Modifications have been made for injuries or abnormalities of the lower segments of the humerus, the elbow, and forearm. The forearm piece may be attached to the arm piece so as to permit controlled rotation of the forearm or to fix the forearm in any desired position from extreme supination to extreme pronation.



Fig. 46.—Plaster of Paris cast for immobilization of shoulder and shaft of humerus. A. Cast extends to iliac crest. B. Cast extends to lower margin of thorax and is suspended from opposite shoulder by a band of plaster.

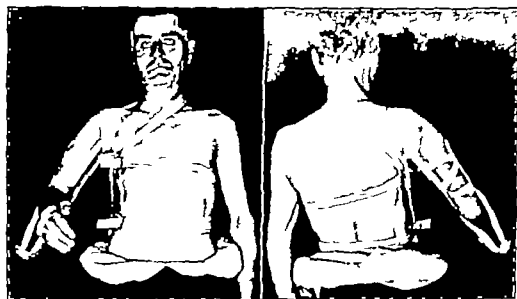

Fig. 47.—Campbell traction humerus splint.

A loop of wire may be fastened to the forearm piece and extended well below the hand to allow attachment of adhesive strips on the forearm for the purpose of traction. When the loop of wire is added a flange is affixed to the arm piece passing over the anterior aspect of the arm to permit a fulcrum for countertraction. By this means, traction is maintained while the patient walks about. If fixation only is necessary the traction bar is removed or omitted.

A modification of the Thomas splint, devised by Jones, consists of an upper ring with lateral bars which conform to the arm and forearm with the elbow flexed at a right angle, and are bent into loops beyond the elbow for the purpose of traction.

The airplane splint for maintaining abduction of the arm is constructed of heavy steel wire or bands curved to the contour of the thorax and upper extremity in the desired degree of abduction, which is generally 90 degrees. Heavy muslin or canvas strips are fastened between the bars of the splint and the apparatus is secured to the body by straps or bandages.

Braces

Leather corsets which include the arm shoulder and chest are employed principally for fractures of the humerus as convalescent supports following open operations for malunion or nonunion. Exact measurements are secured from a plaster model.

Traction

Fixed traction on the arm or shoulder usually is carried out satisfactorily by the traction humerus splint, described above. If traction by weights is necessary the suspension apparatus described for the elbow is readily adaptable. For traction directly on the shoulder joint, as in fractures of the glenoid, the wire is inserted through the humerus in an anterior posterior direction, one inch below the surgical neck. Traction on the arm may be instituted by a wire inserted through the olecranon process.

THE ELBOW

The most serviceable position for the elbow is slightly less than a right angle to the arm with the forearm in supination or midway between supination and pronation.

Casts

A plaster cast for immobilizing the elbow in the above position should extend from the metacarpophalangeal joints to as high in the axilla as is consistent with the comfort of the patient. The forearm may be held in midposition or supination as desired. The cast may be bivalved and the posterior half used as a splint. If necessary hinges may be incorporated at the elbow to permit motion as described for the knee.

Splints

Fixation may be maintained by means of a splint on either the anterior or posterior surfaces of the extremity. The posterior splint, however, is more efficient and more comfortable. This apparatus consists of an arm and forearm piece which conforms to the posterior surfaces of the hand, forearm and arm, from the metacarpophalangeal joints to a point on the arm at a level with the posterior axillary fold. Since the normal position for the forearm as related to the arm is approximately 15 degrees valgus, the forearm piece on the splint must be joined to the arm piece at a corresponding angle.

A right angle elbow splint following the inner aspect of the arm and the volar aspect of the forearm, and terminating at the middle of the palm, is em-

played more often for lesions of the forearm than of the elbow. With this apparatus the forearm is maintained in the midposition between supination and pronation.

A simple splint for enforcing supination of the forearm has been described by Funsten. This consists of a steel bar which extends along the inner side of the arm and forearm from the axilla to the palm, and is bent at the elbow to 90 degrees. At the palm the longitudinal bars end in an oval band, through which the four fingers are thrust. Another band with a strap is applied just above the wrist joint, to steady the brace and prevent rubbing. The arm above the elbow is held securely by two circular bands with straps attached—one at the upper extremity of the splint and the other as close to the elbow joint as possible. In applying the brace, the distal band is first slipped over the fingers onto the palm. The inner bar is then approximated to the arm as the forearm and hand are held in the proper degree of supination. This brace is also useful in pronation contractures and for maintaining the wrist in the hyperextended position.



FIG. 48.—Right angle lateral and posterior splints for elbow and forearm.

The majority of apparatus for either suspension or traction of the upper extremity is extremely cumbersome and considerable time is required for its assembly. A light, simple, and efficient splint has been designed for this purpose. This traction apparatus consists of a Murray splint (a Thomas arm splint with a hinge joint at the ring), to which is attached two U-shaped arms, each with a pulley at the top. One of these arms is fixed at a right angle to the Murray splint and may be adjusted proximally or distally to correspond to the level of the elbow joint. The second arm is attached to the base of the upright piece by a hinge joint which has a range of motion commensurate with complete extension of the elbow or flexion to 90 degrees; thus, traction is permitted with the elbow in full extension, partial flexion, or at a right angle. Both of these arms should be of sufficient length to extend at least six inches beyond the hand. At the distal end of the Murray splint two pulleys are fastened to adjustable transverse bars. An adhesive strip two inches wide is applied to the medial and lateral aspects of the forearm and extended at least three inches beyond the fingers. The loose ends of the strip are attached to a spreader block with a rope through the center. For traction with the elbow at a right angle, the forearm is suspended by a rope

which is passed through the pulley on the upright bar and distally to a pulley on the end of the Murray splint. Counter traction against this force is obtained by passing a loop of cloth around one side of the Murray splint proximal to the elbow and across the anterior surface of the arm to the opposite bar. The second U-shaped arm is utilized for traction with the elbow partially flexed. The desired degree of flexion is obtained by traction on a rope from the first to the second bar.

Traction in a line horizontal to the humerus may be secured by a Kirschner wire through the olecranon process by adhesive strips on the lower third of the arm or by means of a cuff passed around the flexed forearm close to the elbow. A rope for carrying the weights is then extended distally to the second pulley onto the end of the Murray splint. The distal end of the Murray splint is supported across a small bedside table or on a pedestal made of steel rods.

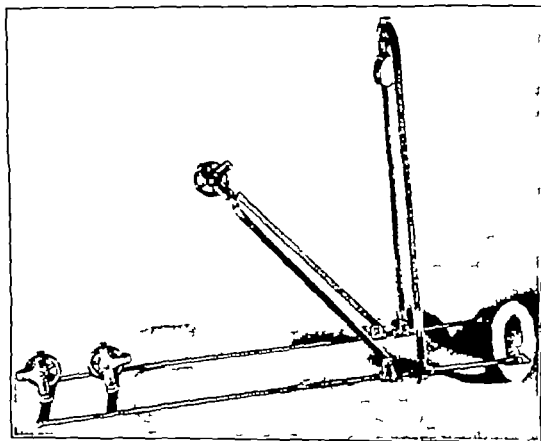

FIG. 49.—Portable splint for suspension or traction of upper extremity. Upright arm for traction with elbow at 90 degrees. Adjustable arm permits traction at any degree of flexion or extension of elbow.

Braces

Braces for the elbow may be made with longitudinal lateral bars of steel connected by metal bands and fastened by straps with buckles as for braces of the lower extremities. The arm and forearm may if desired be encased in corsets of leather attached to the braces. Hinges may be applied at the elbow to limit or restrict flexion and extension.

THE WRIST AND FINGERS

Since, in affections of the wrist there is an ever present tendency toward palmar flexion the most serviceable position is extension or dorsiflexion.

Casts

Immobilization of the wrist may be effected by a cast from the bases of the metacarpal bones to just proximal to the elbow. As a rule, however, when complete fixation is desired, the "sugar tong" splint is employed for less stable fixation, metal splints are preferable.

Splints

The Simpson 'sugar tong' splint provides an excellent means of immobilization for the wrist and forearm. This apparatus firmly fixes the wrist and prevents pronation and supination of the forearm yet is light and inexpensive. The method of application is as follows:

The bony prominences of the elbow are thoroughly padded by circular bandages of outing flannel. The hairs of the forearm are not shaved although the skin is thoroughly cleansed. With a cloth bandage the exact length of the

Fig. 80.—Ball peen, cock up, and Colles splint for wrist joint.

proposed splint is measured from just proximal to the heads of the metacarpal bones along the anterior surface of the forearm, around the elbow and down the posterior surface of the forearm to a point just proximal to the heads of the metacarpal bones on the dorsum of the hand. A plaster reinforcement of equal length and approximately three inches in width is then spread on a table and carefully smoothed, and a circular space is cut out at one end for the thenar eminence. With the forearm in neutral position the reinforcement is first applied to the palm of the hand, thence carried up the forearm anteriorly and around the elbow and down again on the dorsal aspect of the forearm to the heads of the metacarpal bones. The reinforcement is maintained in firm contact with the skin by an ordinary roller bandage. In the event of undue soft tissue reaction, the roller bandage may be split along the radial and ulnar borders, releasing the dorsal portion while the anterior portion is allowed to remain firmly adherent. As the postoperative reaction subsides, the splint is easily tightened by additional turns of the bandage and adhesive tape.

A simple splint made of sheet metal, called the cock up splint, is useful for preventing palmar flexion. This splint should extend from the middle of the palm to the upper third of the forearm, and a notch should be cut over the palm for the thumb and thenar eminence. At the wrist joint, the splint is bent backward or cocked up to hold the hand in the desired degree of dorsiflexion or extension.

The ball peen splint is similarly constructed although the distal end should be hemispherical to conform to the palm of the hand.

Fig. 51



A



B

Fig. 52.

Fig. 51—Bunnell splint. Outrigger with metal roller bent to give desired direction of pull to rubber bands. In upper view the wrist is dorsiflexed, with proximal finger joints in extension. When muscles are relaxed, rubber bands pull wrist into neutral position with flexion of proximal finger joints. (From Bunnell S. *J Bone & Joint Surg* 28 732, 1946.)

Fig. 52—A, Bunnell knuckle-bender splint, designed to flex and exercise proximal joints of fingers. B, Leather loop and rubber bands are used to draw thumb into opposition, outrigger with tube roller draws fingers into extension and corrects claw hand. (From Bunnell, S. *J Bone & Joint Surg* 28 732, 1946.)

Simple splints for immobilization of the separate fingers, or for correction of deformities and contractions of one or more fingers, may be made of aluminum tin wood, or of plastics, such as aceto-butyrate cellulose acetate and vinyl chloride. For the construction of such splints a tracing is made of the forearm, hand, and affected fingers on strong wrapping paper, and this pattern is transferred to sheet aluminum or other metal. The splint is then cut to the desired dimensions. If the affected hand is severely contracted, a tracing of the opposite hand may be used. For correction of hand contractures a system of elastic or spring splinting is necessary to change joints from a nonfunctional to a functional position. By this system, the joints are actually mobilized and are thereby able to rid themselves of the factors which cause stiffness. The wrist is forced into dorsiflexion the joints of the fingers into flexion, the thumb into

Fig. 53.

Fig. 53.—Safety-pin splint, used to straighten the finger. The spring wire is 0.033 inch. Two views show flexion and extension mechanism of splint. (From Bunnell, S.: *J Bone & Joint Surg* 28: 732, 1946.)

Fig. 54.—Splint made from clock spring, for extending and exercising the fingers. (From Bunnell, S.: *J Bone & Joint Surg* 28: 732, 1946.)



Fig. 54.



Fig. 55.

Fig. 55.—Suspension splint for radial palsy (Thomas). Splint provides muscle balance and complete freedom of movement. (From Bunnell, S.: *J Bone & Joint Surg* 28: 732, 1946.)

Fig. 56.—Knuckle-bender splint used in paralysis of median and ulnar nerves. Upper photograph shows typical claw hand. Lower photograph shows position corrected by the pull of rubber bands, which straighten the clawed fingers, flex the proximal joints of the fingers, draw the thumb into opposition, and curve the metacarpal arch. (From Bunnell, S.: *J Bone & Joint Surg* 28: 732, 1946.)

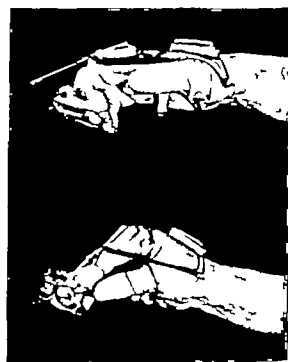

Fig. 56.

opposition, and the curve of the palmar arch is restored Bunnell terms this "Functional Splinting" Under certain circumstances, rigid splinting is necessary, though only that part which requires immobilization should be included in the rigid splint.

Braces

Braces are usually applied to the wrist for the purpose of complete immobilization Joints are practically never affixed Leather corsets, reinforced with steel bars, are the most satisfactory these are constructed over a plaster of Paris model.

APPARATUS FOR INDUCING MOTION

Limited or impaired motion in the ankle knee hip elbow and wrist may be improved or restored by special mobilizing apparatus.

The Ankle

The apparatus for mobilizing the ankle is constructed of a short metal splint with a movable joint The portion of the splint proximal to the ankle consists of two lateral bars connected posteriorly by a padded metal trough. The leg is held in position by anterior straps. Distal to the joint is an upright metal sole plate with straps which pass anteriorly around the foot. Plantar flexion is obtained by weights attached to the heel of the sole plate Dorsiflexion is carried out by means of a rope fastened to the top of the sole plate, thence passed through a pulley on an upright bar at the proximal end of the splint, to the patient's hands. The patient may then accurately regulate the range of motion of the ankle with the rope. This apparatus may be mounted on a metal pedestal or fixed to a small table or stool by means of a carpenter's clamp

The Knee

Every apparatus described herein for restoring motion to the knee joint has the following feature in common With the thigh fixed at the desired angle, the knee is flexed and extended by means of a system of ropes and pulleys extending from the distal portion of the apparatus to an overhead pulley thence to the patient's hand thus, motion is at all times under the control of the patient. If the patient is confined to bed, the apparatus is suspended from a Balkan frame.

A simple form of apparatus for mobilizing the knee embodies the use of cuffs on the thigh and leg A large cuff is fastened to the thigh just proximal to the knee and suspended from an overhead frame by means of an adjustable strap A second cuff is fastened around the leg just proximal to the ankle. A rope is attached to this cuff and passed through a series of pulleys to the head of the bed. By adjustment of the strap and rope the patient may carry out passive motion of the knee to any desired degree.

A slightly more complicated type of apparatus is employed following arthroplasties when immobilization of the knee against lateral motion is desired This device is constructed upon a simple Thomas splint four inches longer than the affected extremity A well padded metal trough which conforms to the posterior surface of the thigh is attached to the lateral bars, and the thigh is firmly bound to the splint by means of straps with buckles Just distal to the knee is a

movable inner splint with a foot plate, which is attached to the Thomas splint with a hinge joint. This inner splint may be adjusted proximally and distally on the Thomas splint, to permit the hinge to conform to the level of the knee joint. The posterior portion of the inner splint also has a metal trough which conforms to the posterior surface of the leg and to which anterior straps with buckles are attached encasing the leg firmly and thus providing thorough immobilization. The plate on the inner splint maintains the foot at a right angle to the leg. For exercises, the distal end of the Thomas splint is suspended from an overhead frame at the proper elevation for the desired range of motion. A rope is tied to the distal end of the inner splint and passed through a system of pulleys on the overhead frame to the head of the bed by this means, the Thomas splint remains stationary during exercises, while the inner splint moves up and down with flexion and extension of the knee, being controlled by the rope in the patient's hands.

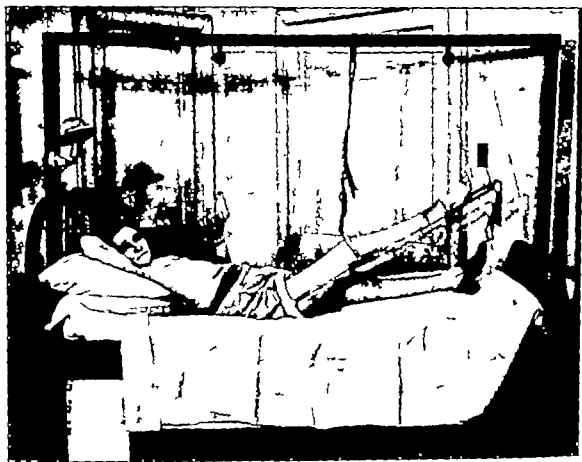

Fig. 57.—System of pulleys and ropes for increasing range of motion in knee. Extremity immobilized in hinged Thomas splint.

When the patient is no longer bedridden the principles of the above apparatus may be incorporated in one which is portable. This appliance consists of a Thomas splint with a foot plate for supporting the ankle at a right angle to the leg. The splint is hinged at the knee, straps and buckles are applied for firm immobilization of the thigh and leg and the portion encircling the thigh is mounted upon a pedestal the height of a chair. Weights are attached to the foot of the splint and a rope is carried from the foot piece through a system of

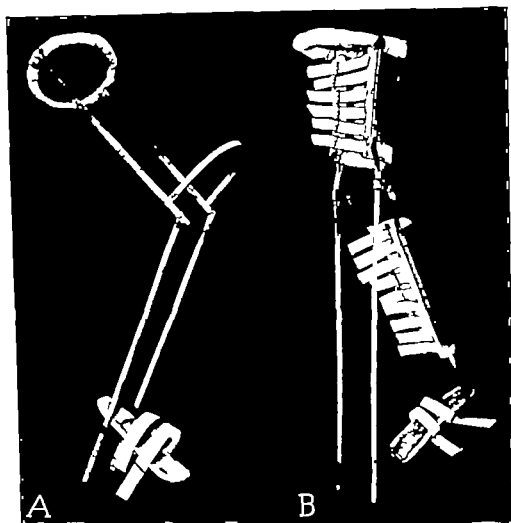

Fig. 52.—A Hinged Thomas splint. Adjustable foot plate maintains foot and ankle in optimum position. B, Arthroplasty exercise splint. Movable portion of splint may be adjusted for extremities of different lengths.

Fig. 89.—Portable apparatus for mobilization of knee.

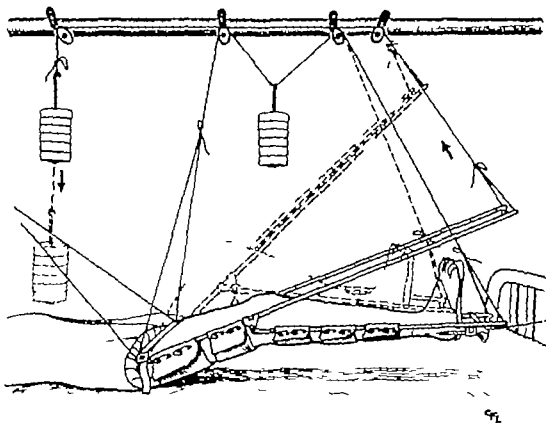

Fig. 90.—Thomas splint with Pearson attachment, rigged for knee and hip exercises.

pulleys fastened to an upright bar to the patient's hand. The weights induce flexion of the knee by gravity and the patient extends the joint by traction on the rope.

The Hip

A simple form of mobilization, described for the knee, is also applicable to the hip. A cuff is fastened around the ankle and a rope passed from this cuff through a series of pulleys to the bed. As the patient pulls on the rope, the hip is flexed while the knee remains extended. If the extended position of the knee is unduly strained from the exercises the leg may be immobilized in a Thomas splint and the rope fastened to the end of the splint.

Fig. 61—Passive motion of hip controlled by patient, the end of the rope being attached to cuff about ankle.

A device similar to the Thomas splint is constructed with a joint at the hip which allows a free range of motion. The trunk and limbs are held securely by straps and buckles. A weight may be fastened to the foot of the splint, or the weight of the limb alone may be sufficient to produce extension and hyperextension of the joint. Flexion is accomplished by pulling on a rope which passes through two pulleys on an overhead frame and is attached to a cuff around the ankle. The extremity may be so suspended that active abduction and adduction are possible.

Portable apparatus for the hip other than that employed for small children is somewhat cumbersome and therefore not practicable.

The Arkin Movable Traction Carrier is a simple overhead frame which carries the traction. Instead of being fixed to the bed, this frame is suspended from another frame attached to the bed by a joint, the latter being so constructed

as to permit motion in flexion, abduction, and adduction. The joint is placed directly above the involved hip allowing the limb to remain parallel with the frame in carrying out the motions. A handle is attached to enable the patient



Fig. 62.—Roller-skate exerciser useful for securing abduction and adduction of hip

Fig. 63.—Apparatus for increasing motion in elbow joint.

to put his legs through the desired range of passive motion. The apparatus is counterweighted to balance the weight of the leg active motion is then possible with little effort on the part of the patient and without the use of the handle.

Roller skates on a double incline plane platform are useful for securing abduction and adduction. The angle of the plane may be regulated according to the requirements of the patient.

The Elbow

The apparatus for mobilization of the elbow consists of two lateral bars extending from just below the level of the axilla to the palm, with a joint at the elbow. The distal ends of the bars are connected by an oval shaped band of metal. Posteriorly the lateral bars are connected by semicircular metal bands with corresponding straps. An upright metal bar provides support for a pulley. This apparatus is clamped to a small table or stool. Weights are placed on the distal end of the splint to produce extension of the elbow and flexion is secured by pulling on a rope which extends from the distal end of the splint through the pulley to the patient's hand.

References

- Arkin, A. M.: Movable Traction Carrier. An Apparatus for Combining Traction With Motion at the Hip, *J. Bone & Joint Surg.* 21: 1032, 1939.
- Bennett, George E., Cobey, Milton C., and Kendall, H. O.: Molded Plaster Shells for the Rest and Protection Treatment of Infantile Paralysis. *J. A. M. A.* 109: 1120, 1937.
- Bernstein, A., and Stone, J. R.: March Fracture. A Report of 307 Cases, and a New Method of Treatment, *J. Bone & Joint Surg.* 26: 743, 1944.
- Böhler, Lorenz: Treatment of Fractures (Translated by M. E. Steinberg), Vienna, 1909. Wilhelm Maundrich, pp. 87, 127, 153.
- Bunnell, S.: Active Splinting of the Hand, *J. Bone & Joint Surg.* 28: 730, 1946.
- Caldwell, J. A.: Treatment of Fractures in the Cincinnati General Hospital. *Ann. Surg.* 97: 161, 1933.
- Caldwell, J. A.: Treatment of Fractures of the Shaft of the Humerus by Hanging Cast. *Surg., Gynec. & Obst.* 70: 491, 1940.
- Campbell, Willis C., and Mitchner, J. M.: An Apparatus for the Correction of Flexion Contracture of the Knee. *J. Bone & Joint Surg.* 8: 416, 1926.
- Carrell, W. B.: Fixation Frame for Pott's Disease in Young Children. *J. Bone & Joint Surg.* 9: 24, 1927.
- Crutchfield, W. G.: Skeletal Traction for Dislocation of the Cervical Spine. Report of a Case, *South. Surgeon* 2: 156, 1933.
- Dickson, F. D., and Direley, Rex L.: Functional Disorders of the Foot, Philadelphia, 1939. J. B. Lippincott Co.
- Funsten, Robert V.: Suggestions From the Brace Shop. *J. Orthop. Surg.* 2: 345, 1920.
- Geckeler, Edwin O.: Plaster of Paris Technique, Baltimore, 1944. The Williams and Wilkins Co.
- Griswold, R. A., Goldberg, H., and Joplin, R.: Fractures of the Humerus. *Am. J. Surg.* 43: 31, 1939.
- Hart, V. L.: Corrective Cast for Flexion Contracture Deformity of the Knee, *J. Bone & Joint Surg.* 16: 970, 1934.
- Hawley, G. W.: Fracture and Orthopedic Table, *J. A. M. A.* 60: 1850, 1918.
- Jordan, Henry H.: Orthopedic Appliances. Oxford Univ. Press, London, 1930.
- Kulowski, J.: Flexion Contracture of the Knee, The Mechanics of the Muscular Contracture and the Turnbuckle Cast Method of Treatment, With a Review of 56 Cases, *J. Bone & Joint Surg.* 14: 618, 1932.
- La Ferte, A. D., and Nuttall, P. D.: Treatment of Fractures of Humerus by Means of Hanging Plaster Case—Hanging Cast. *Ann. Surg.* 114: 919, 1941.
- La Ferte, A. D., and Rosenbaum, M. G.: The 'Hanging Cast' in the Treatment of Fractures of the Humerus. *Surg., Gynec. Obst.* 63: 231, 1937.
- Lowin, Philip: The Foot and Ankle. Their Injuries, Diseases, Deformities and Disabilities, Philadelphia, 1940. Lea and Febiger.
- Luck, J. V.: Plaster of Paris Casts. Experimental and Clinical Analysis. *J. A. M. A.* 124: 23, 1944.
- Roberts, P. W.: Prevention and Treatment of Weakfoot in Children, *J. A. M. A.* 75: 237, 1920.
- Stryker, H.: Walking Cast. (Personal communication.)
- Stryker, H.: A Device for Turning the Frame Patient, *J. A. M. A.* 113: 1,31, 1939.
- Taylor, Charles Fayette: The Spinal Assistant. *Tr. Am. Orthop. A.* 12: 10, 1899.
- Thornton, Lawson: Fractures of Humerus Treated by Means of the Hoke Plaster Traction Apparatus. *J. Bone & Joint Surg.* 12: 911, 1930.
- Trueta, J.: The Principles and Practice of War Surgery With Reference to the Biological Method of the Treatment of War Wounds and Fractures, St. Louis, 1943, C. V. Mosby Co.

CHAPTER III

SURGICAL TECHNIC

The requirements of surgical technic begin with the examination and pre-operative care of the patient. Careful attention to the details elaborated in Chapter I is of immeasurable benefit in the proper execution of the surgery and the prevention of postoperative complications. Confident that the pre-operative preparation has been carefully and thoroughly carried out, the an esthetist is capable and reliable, and that the operating room personnel has all the necessary equipment properly prepared and available, the surgeon can devote his undivided attention to the actual operative procedure. The present chapter deals with the management of orthopedic operating rooms, surgical equipment, and aseptic surgical technic. To avert repetition in subsequent chapters, a few technics common to many procedures, such as tendon suture fixation of tendons to bone, internal fixation of bones and bone grafting are described in this chapter.

OPERATING ROOMS

We realize that ideal conditions as to arrangement and equipment of operating rooms are not possible in every general hospital. In institutions where surgery is limited to orthopedic affections, however one has every reason to expect perfect operative surroundings.

In the Campbell Clinic, the department in which operations are performed on clean cases consists of an anteroom, sterilizing and supply room, doctors dressing room, a small room for developing roentgenograms, a room containing air-conditioning equipment, and two operating rooms. These are in an isolated section of the building. Two sides of the operating rooms are constructed of hollow semitranslucent glass bricks which afford a maximum of light and insulation. There are no open windows in the operating rooms, and the only air which comes into these two rooms enters through the doors. In an endeavor to limit the number of objects which will catch dirt and dust, all cabinets, radiographic view boxes, and overhead lights are recessed into the wall. For the same reason only the absolutely essential operating equipment is kept in the operating rooms proper. All other equipment, as solution basins and clothes hampers, is kept in a separate room. The operating rooms are thoroughly cleansed every day with Lysol solution.

Between the two operating rooms is the air-conditioning equipment. Unquestionably air-conditioning has several advantages. By regulation of the temperature of the operating rooms to 80 degrees during the summer both surgeons and patients are prevented from becoming dehydrated. Further the possibility of infection from perspiration soaked gowns, or from perspiration which might fall into the wound, is reduced to a minimum. Hart has shown conclusively that many infections are the result of contamination from organisms in the air. With this in mind colony counts of exposed blood plates are made routinely. The number of colonies is directly proportionate to the operating

room traffic. The air-conditioning machine is also advantageous in that it maintains a positive pressure with a constant flow of filtered air through and away from the operating room, thus minimizing the danger of air contamination.

To prevent the circulation of glove powder through the operating rooms, excess powder is discarded adjacent to the intake conduit of the air-conditioning apparatus and is immediately whisked out of the room into the filtering apparatus.

In all infected cases, we operate on another floor of the building in an entirely separate and complete operating suite.

SURGICAL EQUIPMENT

No attempt will be made to describe in detail all the surgical equipment essential to the proper execution of orthopedic operations. Good equipment is, of course, one of the first requisites of good surgery. Every orthopedic surgeon appreciates this fact when he attempts to operate in general hospitals where the orthopedic armamentarium is limited to a few outmoded chisels, time worn wooden mallets, and various ancient instruments which have long outlived their usefulness.

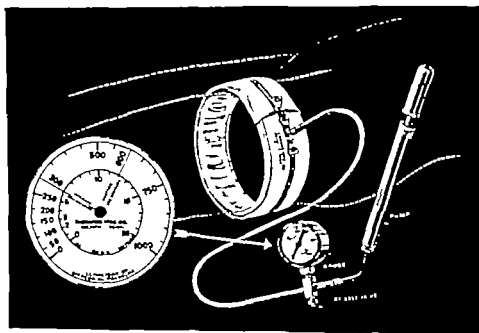

Fig. 64.—Campbell Boyd pneumatic tourniquet. (Courtesy of Richards Manufacturing Co. Memphis, Tenn.)

Operating Tables.—A fracture table frequently serves a double purpose, being utilized also as an operating table. Thus, transference of the patient from the operating table to the fracture table for the application of a cast following operation is unnecessary.

Tourniquets.—In operations upon the extremities, the procedure is materially facilitated by the use of a tourniquet. Under no circumstances, however, should a tourniquet remain *in situ* longer than an hour and a half and preferably not more than an hour.

The tourniquets in common use not infrequently cause serious damage to the nerves and blood vessels and lead to persistent neuritis or tourniquet

paralysis. This is particularly likely in the upper extremity. To preclude such eventualities a pneumatic tourniquet should be employed if at all possible; thus, pressure may be evenly and consistently applied over a large area.

The amount of pressure to be applied depends upon the size of the individual extremity. For an adult of average size, twelve pounds of pressure for the thigh and 250 to 300 mm. of mercury for the upper extremity are the maximum. The pressure for children is proportionately lower. In the upper extremity greater care must be exercised than in the lower.

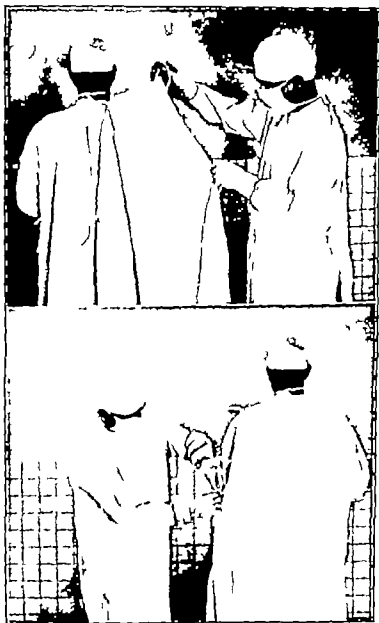

Fig. 66—Double-flap gown, designed by Dr. C. N. Carraway. back as well as front of gown remains sterile.

Prior to the application of a tourniquet, the venous blood is expressed from the limb; the extremity is elevated for two minutes, then bound tightly around with a clean cotton elastic bandage over the preparatory dressings, beginning at the fingers or toes and proceeding proximally to the level at which the

tourniquet is to be applied. The cotton elastic bandage is more durable than the Esmarch rubber bandage and may be sterilized once or twice before losing resilience. For operations on the proximal part of the upper extremity, a pneumatic tourniquet may be impracticable, in this event, a second cotton elastic bandage is applied evenly and smoothly around the shoulder at the level of the axilla. Below the shoulder joint an ordinary blood pressure apparatus is satisfactory for the upper extremity. The Campbell Boyd pneumatic tourniquet or the one devised by Conn are excellent for the lower extremity.

Gowns.—The gown of the surgeon should be made with a double flap down the entire back. We are indebted to Dr C N Carraway, of Birmingham Alabama, for supplying a pattern from which these gowns are made. The circulating nurse should tie the inner flap and a sterile nurse the outer flap. Undoubtedly, there is a possibility of contamination when the gown is open and the back is tied by an unsterile circulating nurse, as the back of the surgeon often comes in contact with sterile instrument stands and with the gowns of sterile nurses and assistants.



Fig. 66.—Mask devised by Dr John Stalge Davis closely conforms to shape of nose and face. Insert shows malleable aluminum strip incorporated in upper seam.

Sponges.—Two types of sponges are commonly employed in orthopedic operations the ordinary square sponge in two sizes, three by three and four by four inches, and long gauze strips. The latter are made in several sizes, the smallest being one and one half by eight inches, and the largest three by thirty six inches. If the wound is deep and in an hemorrhagic area, only the long sponges should be used. Sponges absorb blood and become the color of the wound and a square sponge may easily be left in the wound unnoticed, causing a medico-legal catastrophe. For this reason square sponges should never be used for packing off hemorrhage we do not employ them even for sponging in large wounds. Small strip sponges serve both purposes equally well. One

end of the sponge may be left protruding from the wound with a hemostat attached thus avoiding the possibility of being overlooked when the wound is closed.

Towels.—The towels ordinarily employed for abdominal surgery are too small for surgery of the extremities. Towels should be of sufficient length and width to cover the distal end of either the lower or upper extremity and overlap several inches. Large towels facilitate draping and reduce the danger of contamination of the surgeon.

Gloves.—Routine surgical gloves are employed in the majority of orthopedic operations. In the presence of gas gangrene or pyogenic infections, such as osteomyelitis, however the sense of touch is of little value as the technique usually is rather gross heavy duty seamless industrial rubber gloves are therefore more suitable in that they afford added protection.

Masks.—In an endeavor to reduce the possibility of contamination of the wound from organisms in the air we employ a mask devised by Dr John Staige Davis, which closely conforms to the shape of the nose. A thin, malleable aluminum strip which may easily be bent over the nose and face and serves to hold the mask in place, is incorporated in the upper seam. This feature is particularly advantageous during the season when colds are prevalent. Numerous cases have been reported wherein the organism which caused an operative infection was similar to that isolated from the upper respiratory tract of some member of the operating room personnel.

Surgical Instruments

An ample supply of special instruments, all in good working order is absolutely essential. In our experience the finest surgical instruments obtainable are the most economical.

Scalpels.—A wide variety of sizes and shapes of scalpels should be available to meet the demands of any case. Operating knives with removable razor like blades are suitable only for skin or soft tissue incisions. Knives are frequently used not only for cutting purposes, but for prying inelastic soft structures from the bone and dissection at the junction of soft tissues and bones causes thin blades to break. For this reason ordinary scalpels are preferable. The scalpels should be sharpened after each operation.

Hemostats.—Small and delicate instruments such as the Halstead and Kelly clamps should be reserved for inducing hemostasis. Clamps which are utilized for manipulating bones or exerting tension on nonresilient or nonelastic soft structures must, of course, be of heavier construction.

Chisels and Osteotomes.—These instruments are similar to those employed by a woodworker but usually are made entirely of metal, preferably rustless steel. Nickel or chrome-plated instruments rapidly chip and small fragments of plating may be overlooked and left in the wound, to be demonstrated in postoperative roentgenograms to the embarrassment of the surgeon. The chisel has one cutting edge, whereas the osteotome has two sides which taper equally to a cutting edge. The cutting edges vary in width from three-sixteenths inch to two inches.

Gouges.—A gouge differs from a chisel in that its cutting surface is curved from side to side and frequently also from before backward. Since the sizes

Fig 67—Chisels, osteotomes and gouges. A Smith Petersen gooseneck chisels used in mold arthroplasty of hip

end of the sponge may be left protruding from the wound with a hemostat attached thus avoiding the possibility of being overlooked when the wound is closed.

Towels.—The towels ordinarily employed for abdominal surgery are too small for surgery of the extremities. Towels should be of sufficient length and width to cover the distal end of either the lower or upper extremity and overlap several inches. Large towels facilitate draping and reduce the danger of contamination of the surgeon.

Gloves.—Routine surgical gloves are employed in the majority of orthopedic operations. In the presence of gas gangrene or pyogenic infections, such as osteomyelitis, however, the sense of touch is of little value, as the technic usually is rather gross. Heavy duty, seamless industrial rubber gloves are therefore more suitable in that they afford added protection.

Masks.—In an endeavor to reduce the possibility of contamination of the wound from organisms in the air we employ a mask devised by Dr John Staige Davis, which closely conforms to the shape of the nose. A thin, malleable aluminum strip, which may easily be bent over the nose and face and serves to hold the mask in place, is incorporated in the upper seam. This feature is particularly advantageous during the season when colds are prevalent. Numerous cases have been reported wherein the organism which caused an operative infection was similar to that isolated from the upper respiratory tract of some member of the operating room personnel.

Surgical Instruments

An ample supply of special instruments, all in good working order is absolutely essential. In our experience the finest surgical instruments obtainable are the most economical.

Scalpels.—A wide variety of sizes and shapes of scalpels should be available to meet the demands of any case. Operating knives with removable razor-like blades are suitable only for skin or soft tissue incisions. Knives are frequently used not only for cutting purposes, but for prying inelastic soft structures from the bone and dissection at the junction of soft tissues and bones causes thin blades to break. For this reason, ordinary scalpels are preferable. The scalpels should be sharpened after each operation.

Hemostats.—Small and delicate instruments, such as the Halstead and Kelly clamps, should be reserved for inducing hemostasis. Clamps which are utilized for manipulating bones or exerting tension on nonresilient or nonelastic soft structures must, of course be of heavier construction.

Chisels and Osteotomes.—These instruments are similar to those employed by a woodworker but usually are made entirely of metal, preferably rustless steel. Nickel or chrome-plated instruments rapidly chip and small fragments of plating may be overlooked and left in the wound, to be demonstrated in postoperative roentgenograms to the embarrassment of the surgeon. The chisel has one cutting edge, whereas the osteotome has two sides which taper equally to a cutting edge. The cutting edges vary in width from three-sixteenths inch to two inches.

Gouges.—A gouge differs from a chisel in that its cutting surface is curved from side to side and frequently also from before backward. Since the size

A



B

FIG. 52.—A Drill holders Stille, Chick, and Richards-Lovejoy. B Electric drill, Murphy reamer drill, and Lewis clamp.

and shapes of gonges vary they may be used for cutting grooves of different depths or for curving flat surfaces.

Mallets.—All mallets should be constructed of metal as this material is most durable and most easily sterilized. For heavy duty the Meyering mallet which resembles a potato masher in shape, is preferable. Lighter mallets are suitable for use on the small bones, such as those of the fingers and wrist. Mallets with a lead filled head quickly lose shape and wooden mallets are too light and split or crack after being sterilized a few times.

Drills and Drill Holders—Drill points usually employed vary in size from No 15 to No 32. The larger drills, or reamers, cut holes in sizes from 5 mm. to 8 mm. Those designed by Murphy or Henderson are particularly efficient. When a semicircular hole is desired for passing a suture through bone, the Lewin clamp which is similar to a towel clip with heavy jaws, is most appropriate.

Fig 53.—Meyering mallet, small metal mallet, special drivers with tunnel in center. Freesberg impactor and insizer.

The most satisfactory type of drill holder is that made with a wheel and gear of high ratio. This assures smooth action and diminishes the risk of breaking the drill point flush with the bone by side-to-side motion.

Instruments to Smooth Rough Bony Surfaces.—These instruments are generally employed in arthroplasties. Those designed by Putti and others consist of round, flat, broad, and narrow rasps and files with broad or tapering points. A special device composed of a male and a female instrument, has been invented by Murphy to reproduce the ball and socket of the hip. The female instrument is a cup shaped metal rasp two inches in diameter which conforms to the shape of the normal head of the femur. On rotation, the rasp-like edges inside the cup make the surfaces smooth and round. The male in-

A.



B.

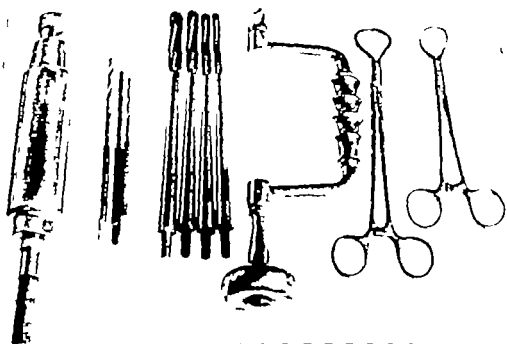

Fig 69—A Drill holders Stille, Chick, and Richards-Lovejoy B Electric drill, Murphy reamer drills, and Lawin clamp.

strument, a hemispherical burr two and one fourth inches in diameter is utilized to smooth the reconstructed surfaces of the acetabulum.

For the mold arthroplasty of the hip special instruments designed by Smith Petersen to shape the femur and acetabulum accurately are mandatory.

Bone-Cutting Forceps and Rongeurs.—Bone-cutting forceps are constructed on the same principles as wire cutters. Compact bone of large circumference is more easily cut with double action forceps, while single action bone cutting forceps are used for smaller and less dense bone. Rongeurs, which are similar in action to bone-cutting forceps with jaws resembling those of curettes, are utilized to cut out small sections of bone the size of the jaws. These also are obtainable with double or single action.

Fig. 70—Instruments for mold arthroplasty. Instruments to smooth rough surfaces. Those in the lower row were designed by Smith-Petersen. Smith-Petersen chisels are illustrated in Fig. 67.

Bone-Holding Instruments.—Instruments used primarily to manipulate bony fragments must be of heavy construction, with jaws of sufficient width to conform to the diameter of the bone. Large Ochsner forceps are suitable for holding the smaller bones, and the larger Lane bone-holding forceps for bones such as the femur and humerus. Rush has devised a particularly effective instrument which is especially adaptable to the onlay bone graft operation.

Electric Saws and Drills.—As is true of other surgical equipment, the simplest electrical apparatus is the most satisfactory. The Luck, Albee, and

Fig. 71.—Single and double action rongeurs and bone-cutting forceps.

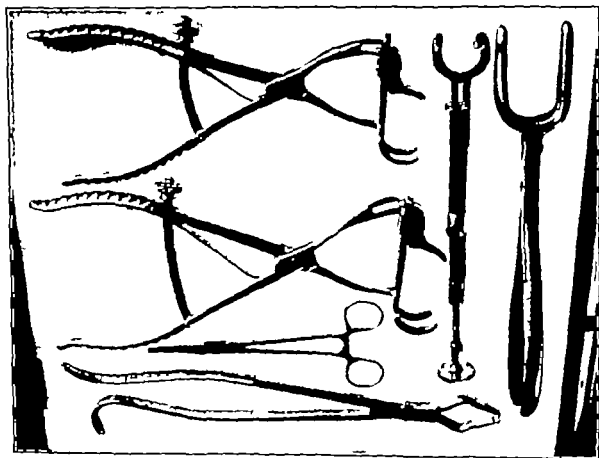

Fig. 72.—Bone-holding instruments of Rush, Lane, and Albee and Ochsner clamp.

Fig. 73.—The Lock saw (Courtesy of Zimmer Manufacturing Co. Warsaw Ind.)

Fig. 74.—Reciprocating unit of Lock saw (Courtesy of Zimmer Manufacturing Co. Warsaw Ind.)

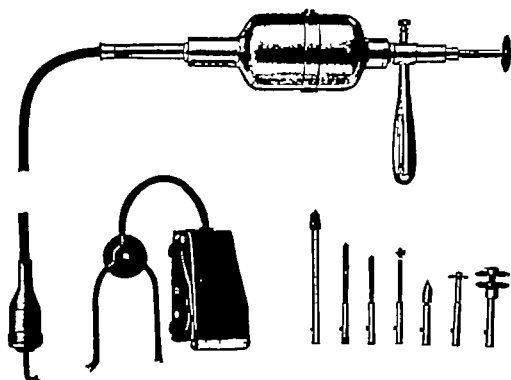

Fig. 75.—Albee electric saw (Courtesy of Kay Scheerer Corp.)

Fig. 76.—Lowe and Breck cartilage knife and Martin clamp.

FIG. 77.—Instruments for skeletal traction.

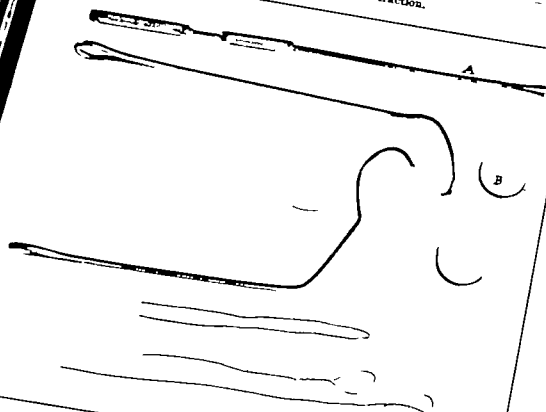

FIG. 78.—Instruments for passing fascia or tendon through or around bone. A Macey tendon carrier. B Galle fascia needle.

Cayo units are efficient. For general use, the Luck saw is an excellent instrument. The motor, gears, and bearings are sealed and enclosed in a Duraluminum case. This unit, together with a segment of electric cord, may be autoclaved, thereby minimizing the danger of contamination. The motor is equipped with an ordinary Jacob's chuck thereby permitting the use of an unlimited number of appliances. The saw is capable of rotating twin saw blades at a maximum speed of 2,200 rotations per minute. Since the number of revolutions per minute may be regulated with a rheostat, it is well adapted to drilling. Cutting burrs may also be inserted for making irregular and curved cuts in the bone and a reciprocating saw attachment is useful in osteotomy. Both the Luck saw and the Albee saw are high speed, direct drive units.

The motor of the Albee saw is encased in a sterile metal shell and is connected directly with the chuck. The electric cable passes from an opening in the rear of the shell to a foot switch. The cable may be sterilized. The high speed of the saw permits rapid cutting but possibly generates more heat, with consequent damage to the bone, than slower units. The complete unit, including the motor is held in the hands; this is not necessarily a disadvantage as the weight is only four pounds.

The Cayo saw presents a new feature in bone-cutting instruments, enabling one to cut sharply curved grafts. An automatic chisel increases its adaptability. These instruments work from a reciprocator driven indirectly through a flexible shaft.

Special Instruments.—Instruments for special operations are illustrated in Figs. 76 77 78, 79 106 317 325 335 753 and 1021.

Ligatures and Suture Materials

The materials used in the closure of wounds should be chosen according to the nature of the tissues to be sutured. All sutures should be inserted with 'cutting' needles. When the tissues are under tension, the deep structures are closed with a continuous stitch of No. 0 chromic catgut and the subcutaneous structures with plain No. 00 or 000 catgut depending upon the depth of the fat. The skin is united with interrupted stitches of medium or fine silk. Running lock stitches of the skin are not satisfactory when considerable tension from postoperative swelling is anticipated, since swelling tightens the stitches and causes ischemia and pressure necrosis of the skin; the wound then spreads and the ultimate appearance is unsightly. When continuous immobilization is desirable we do not hesitate to leave the skin sutures in place beneath a cast for six to eight weeks.

For surgery of the soft tissues, such as tendons, stainless steel wire or fine, medium, or coarse braided or plain silk sutures are employed. When feasible stainless steel sutures are preferable for tendon work, in that they are relatively inert and often may be removed with a minimum of surgery after the tendon has healed (Fig. 96). The stainless wire varies in size from No. 34 for the flexor tendons in the hand to No. 28 or No. 29 for the tendo achilles.

Material for Internal Fixation of Bones

Internal fixation of two osseous surfaces may be accomplished by a variety of apparatus and materials. The technics of internal fixation are described

on pp 115 364 The most popular materials are catgut silk, bone, and metallic appliances of 18-8 S Mo stainless steel or Vitallium.

Chromic catgut and silk have only a limited application they may be sufficiently strong when only slight tension on the sutures is anticipated as in the fixation of tarsal bones.

When osteogenesis and stability are required of the same fixation agent, an autogenous cortical graft and cancellous bone from the tibia, as in the onlay bone graft procedure provide most innocuous and efficient material.

If the use of autogenous bone is impracticable homogenous bone may suffice. Homogenous grafts or pegs afford a convenient form of fixation, particularly since the development of the bone bank (p 123) Assuming that the cellular elements of an autogenous graft die, and that the graft merely provides a framework and scaffold for new bone, theoretically homogenous and autogenous grafts should be equally efficient so far as their osteogenic properties are concerned Much is yet to be learned in this regard.

Being brittle and easily broken, chemically preserved homogenous bone has heretofore had a limited field of usefulness. Further replacement of the graft by viable bone proceeded slowly and sometimes incompletely as compared with autogenous bone. Apparently chemical preparation and preservation of the grafts (Method of Orrell the fat is extracted by acetone, the connective tissue by warm potassium hydroxide, and the protein by salt solution) removes or alters adversely a desirable element in homogenous grafts The bone bank may provide a satisfactory answer to the objections to the use of homogenous grafts, syngeneisoplastic grafts and chemically preserved homogenous bone

Following the introduction of Lane plates metallic fixation became a subject of widespread discussion Because of several undesirable features, i.e. loosening of the screws with loss of fixation infection, collection of fluid about the metal and, often delayed or nonunion, fixation by metal plates, with few exceptions, was not generally accepted This undoubtedly contributed to the widespread use of autogenous materials. Venable, Stuck and Beach, in 1937 proved that, *except for infection all unfavorable reactions about metals in bone were due to electrolysis* In the course of their experiments with metals, they found that Vitallium an alloy of cobalt 65 per cent, chromium 30 per cent, and molybdenum 5 per cent was completely inert in body fluids and caused no electrolytic reaction Their experience with this metal was so satisfactory that they proposed its use in surgery Clinical experience during the past ten years has established their claims that Vitallium provides the maximum of safety in internal fixation of bone The other alloy recommended for internal fixation of fractures is 18-8 S Mo stainless steel (Type 316) This alloy is not entirely inert, as analysis of the surrounding tissues reveals some slight disintegration of the metal for practical purposes, however it is satisfactory

For the complete story of the development of metals in fracture fixation, the reader is referred to a recent book by Venable and Stuck. We feel that their studies represent an epoch in the fixation of bones by metallic appliances and are probably the most important contribution to orthopedic surgery during the past ten years.

Since the advent of the studies by Venable and Stuck, many types of metallic fixations have become both practicable and feasible for example, the

use of screws plates, pins, and wire sutures. The screws should be of the self tapering variety with from 20 to 32 threads to the inch. The style of the plate makes little difference, provided it is long enough and strong enough to provide stability and fixation to a fracture of a degree which is equal to the demand in the individual case. We have had no experience with the slotted plates (Eggers, or Townsend (Gillfillan) which allow telescoping of the fragments and constant contact of the fracture surfaces (Fig 271). In principle, they seem worth while.

Fig 79—Smith-Petersen nail. Knowles' pin. Neufeld nail. Jewett nail, and Blount Moore blade plate.

In general the use of fixation apparatus which has the widest application is desirable. A large number of expensive gadgets with a limited scope of application is unnecessary. The majority of requirements may be met by the following stock: (1) stainless steel wire sizes varying from Nos 30, 32, 34 and 35 (Babcock wire) to Nos 19, 20 and 22 (Krupp wire); (2) Kirschner wires (0.093) and pins (0.125). These may be cut into the desired lengths for use as nails or may be employed for skeletal traction. Smith-Petersen guide pins, or intramedullary pins for the forearm or smaller bones; (3) a variety of standard plates and screws; (4) Knowles pins in lengths from $2\frac{1}{2}$ to $4\frac{1}{2}$ inches. The Knowles pin has a wide application, it may be used as a long screw threaded pin or in lieu of a Webb stove bolt, for fractures of the tibial or femoral condyles, or the neck of the femur; (5) an adequate number of special nails or plates, such as the Smith-Petersen nail, the Neufeld or Jewett nail and the Blount or Moore blade plate. By varying the angle a blade plate may be employed for fractures between the base of the neck and the region of the lesser

trochanter of the femur for high or low osteotomies of the femur (Fig 488), or for supracondylar fractures of the femur (Fig 298)

We wish to point out again that only two metals should be used, 18-8 S Mo stainless steel or Vitallium and even these relatively inert substances should not be used in combination

ROENTGENOGRAMS IN THE OPERATING ROOM

Roentgenograms are often necessary during an orthopedic operation. The technicians, therefore, must have some conception of aseptic surgical technic to avoid contamination of the drapes. The portable x ray unit should be carefully washed before being brought into the operating room. The technicians are capped, masked, and gowned. In many cases, a cassette holder covered with a Lysholm grid is inserted beneath the patient prior to draping in order that the cassette may be properly placed and removed without disturbing the drapes of the patient. The Lysholm grid, used principally for roentgenograms of the hip, reduces secondary radiation sufficiently to produce a picture with excellent contrast and detail



Fig 80.—Method of taking anteroposterior roentgenograms of hip without disturbing position of patient or drapes. Cassette in pan holder is inserted from opposite side. Insert shows plate in place.

Before the tube is placed in position the wound is closed temporarily with towel clips and covered with a sterile towel to obviate the possibility of contamination by dust particles. For roentgenograms of the extremities distal to the shoulder or hip joint, the cassette is placed in a sterile pillow case and this in turn is covered by a sterile towel thus insuring at least two layers of sterile drapes on the cassette

Fig. 81.—Lateral view of hip is made with a curved cassette between legs sandbag obviates unnecessary roentgen-ray exposure of assistant.

Fig. 82.—Dotted line shows outline of metal bar under drape technician has easy access to curved cassette without disturbing sterile field Towel clips are so placed as not to be superimposed on film.

Usually, the demonstration of bone detail is unnecessary in operating room films, the determination of alignment or position is sufficient. In order to save time, the films are frequently overexposed and underdeveloped, or developed in warm solutions. By a new rapid developer a film exposed by the usual technique may be completed within three minutes at a temperature of 65 degrees F. This time may be decreased to approximately one and one-half minutes if the fluid is kept at 72 to 74 degrees, and further decreased by overexposure. The films are left in the hypo only long enough to prevent fogging on exposure to light. Considerable time is saved by having a small developing room adjacent to the operating rooms.

VISITORS

Visitors should change from street clothes to operating room clothing and should be properly capped, masked and gowned. Those who are not familiar with operating room technique should be informed of the possibility of contaminating sterile drapes and kept at a distance from the operative field. Even visitors who are familiar with the routine of the operating room frequently become so interested in the procedure that they unconsciously contaminate the surgeon or his assistants. For this reason, one person, usually the circulating nurse, should be requested to watch the visitors.

ASEPTIC TECHNIC

In the soft tissues, the forces of defense are much stronger and more rapidly mobilized than in the bones and joints. In the lower abdomen, a defense reaction is set up following irritation or infection and often so rapidly encapsulates the involved area as to protect the remainder of the abdominal cavity. A similar situation is observed in other soft tissues. In bone a reaction also takes place, but so slowly that the disease may cause irreparable damage before a practical degree of defense is established. In bone, moreover, a dormant infection is more easily relighted by a surgical procedure than in any other tissue, regardless of the length of time which may have elapsed after the subsidence of all active symptoms. Resistance is materially impaired as the structure of a bone in which there has been an infectious process is condensed and the circulation is deficient. Obviously a virulent infection in bones and joints is a real catastrophe, and a strictly aseptic technique is much more essential than in average general surgery.

Many of the subsequent details of aseptic surgical technique may seem elaborate and unnecessary; we, however, have found that attention to the most commonplace details by the entire personnel of a clinic, from the orderly or nurse who prepares the patient the day before operation to the assistant who applies the final dressing after operation is rewarded by a minimal number of postoperative infections.

In the Campbell Clinic, routine dressings of infected wounds are rarely applied by any of the operating room personnel. If so, rubber gloves are always worn to prevent contamination of the finger nails or hands and obviate the likelihood of carrying the infectious organisms to the operating room.

Aseptic surgical technique is no stronger than its weakest link. In other words, the most minute details of a stated regime must be rigidly enforced. This

begins with the surgeon himself, who must set an example for his assistants by adhering closely to the routine which he prescribes.

Preparation of the Hands

Preparation of the hands for surgery should be just as thorough as any other preparatory measure, and should never be neglected or performed in careless fashion. The forearms, beginning at the finger tips and continuing proximally to well above the elbow should be scrubbed with a sterile brush in generous quantities of soap and water. Special attention should be given to all recesses between the fingers and around the nails. After four minutes of scrubbing the nails should be thoroughly cleaned with a sterile file under running water, then, with a second sterile brush the scrubbing with soap and water should be repeated. During the entire process of washing and drying the arms should be held in a position which will cause the water to run from the fingers to the elbows, if the forearms and hands are allowed to fall in the dependent position at any time contaminated water from the elbow will flow over the clean portions of the forearms and hands, thus defeating the purpose of the procedure. This step should consume ten minutes by the clock.

The choice of solutions for the arms and hands is a matter of individual opinion. A weak Lysol solution sterile water and 70% alcohol, in given order, are effective. This part of the preparation of the hands is much less important than proper scrubbing.

Before putting on the gown and gloves, one should be sure that the arms and hands are thoroughly dry. Undoubtedly, solutions which creep through a gown are potential sources of infection particularly about the elbows, as these regions must always be considered contaminated. If the proper procedure is not followed in drying the arms however the possibility of contamination is perhaps even greater. The process of drying should begin with the fingers and proceed proximally to the elbows. In drying the elbows, the towel is carefully folded so that the water will not soak through the several layers of the towel and contaminate the hands. The hands positively should not come in contact with the solutions removed from about the elbows.

Even after this careful preparation the hands and wrists should not be allowed to touch any of the sterile equipment. If they come in contact with the outer surface of the gloves or an exposed portion of the gown these should be changed.

When the operation is delayed the gloved hands should be covered by a sterile towel, rather than folded across the chest beneath the axillae.

Local Preparation of the Patient

After application of the tourniquet if one is required the sterile preoperative dressings are removed. Care should be taken that the operative field does not become contaminated as the effectiveness of the preparation will then be partially lost. With the patient in the proper position, the solutions used in the preoperative preparation are reapplied in the following order: benzine, ether iodine, and alcohol. Each solution is applied by a separate sterile sponge stick. The immediate operative field is first prepared the area is then gradually enlarged to include an ample portion of the surrounding skin. In

preparing the lumbar spine, for example, sponges are carried toward the gluteal cleft and anus, rather than in the opposite direction. The sponges should not be saturated otherwise, the solutions will extend beyond the operative field, necessitating their removal. An excessive amount of iodine, even in the operative field, should be removed to prevent a chemical dermatitis. If the linen on the table or the sterile drapes become saturated with strong antiseptic solutions, they should be replaced by fresh linen.

Colored proprietary antiseptics commonly used in abdominal surgery are not suitable in surgery of the extremities when preparation of the toes or finger nails is involved. The majority of these solutions are difficult to remove, and the residual red pink, or orange color gives a false impression as to the status of the circulation.

For operations about the upper third of the thighs, pelvis, or lower lumbar spine in males, the genitals should be displaced away from the operative field and held in place by adhesive tape. A long wide strip of adhesive tape similarly aids in covering a potential source of infection the gluteal cleft. In females, the genital area and gluteal cleft are likewise covered longitudinally by strips of adhesive tape. Before preparing the operative field in the region of the lower lumbar spine sacrospinous joint, or buttocks, the gluteal cleft is sponged with alcohol and a sterile dry gauze pad is inserted in the gluteal folds about the anus, that iodine or other solutions may be prevented from running down in this region and causing dermatitis.

In operations on the temporomandibular joint the auditory meatus should be cleansed and plugged with a small piece of sterile cotton.

When these preparations are carried out in haste, the sterile assistant who is preparing the area may unknowingly contaminate his gown or gloves. To obviate such an occurrence, a nurse or the anesthetist should be delegated to watch this stage of the preparation.

Draping

This is a most important step in any surgical procedure and should not be assigned to an uninitiated assistant. Haphazard draping with resultant exposure of unprepared or contaminated areas of skin in the middle of an operation may cause a catastrophe. Considerable experience is required in placing the drapes, not only to prevent their becoming disarranged during operation, but to avoid contamination of both the operator and the drapes. If there is the least doubt as to the sterility of the drapes or the operator when draping is complete, the entire process should be repeated. Unless the operator has well trained assistants, he should drape the patient himself and should see that everything possible is done to insure sterile drapes and a sterile operative field.

In the 'foundation' layer of drapes, towel clips are placed not only through the drapes, but through the skin, as a safeguard against slipping of the drapes and exposure of contaminated skin. In every case, the foundation drapes should be so placed as to overlap the prepared area of skin at least three inches. During this process, the gloved hands should not come in contact with the prepared skin.

Foot and Ankle.—Two full-sized sheets are placed across the lower one-half of the table and the opposite extremity. During this procedure, the

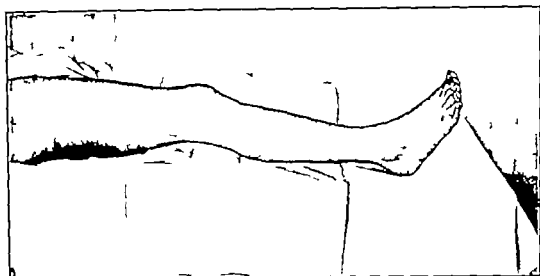

Fig. 33.—Draping of foot and ankle. Skin prepared from toes to just below knee. Foundation sheets and towel in place.

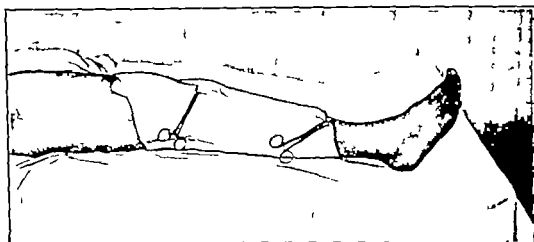

Fig. 34.—Leg enveloped in sterile towel. Towel clips include a portion of skin.

Fig. 35.—Top sheet fastened to drape sheet by towel clips.

nurse should stand with her back toward the head of the table and with outstretched arms, grasp the extremity just below the knee, to prevent the leg from dangling. A towel is then placed transversely across the table with its distal edge level with the middle third of the calf of the leg. The sterile assistant grasps the foot with a sterile towel as the limb is placed upon the table. The towel is folded snugly across the leg and fastened in place with two towel clips. A second double layer of sheets is then placed over the extremity so as to extend from a point just distal to the towel proximally over the body to the

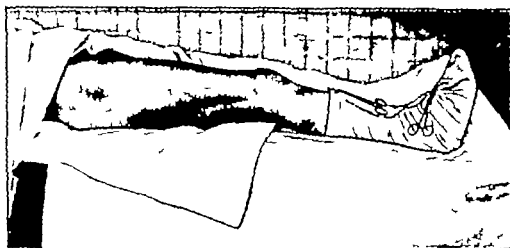

Fig. 56.—Draping of knee. Skin prepared from groin to ankle. Foot and lower leg enveloped in sterile towel. Foundation sheets and towel in place.



Fig. 57.—Foot and lower leg enveloped in sterile pillow case. Upper towel surrounds thigh; fastened in place by towel clips.

chin. A sterile pillow case or double sheet is next slipped transversely beneath the extremity and fastened with towel clips to the top or proximal sheet, drawing the two snugly together around the extremity. The pillow case or double sheet forms a drag which prevents exposure of contaminated areas when the knee and hip are flexed.

Knee.—A double layer of foundation sheets is laid across the lower half of the table and the opposite extremity. They should extend from the level of the gluteal fold distally well over the end of the table. A towel is

placed on the table longitudinally so that its upper end is level with the upper third of the leg and a second towel is laid on the table transversely at the level of the middle of the thigh. The extremity is placed in the center of these two towels. The distal towel is folded about the foot, ankle, and lower half of the leg and fastened in place by two towel clips attached longitudinally. The towel should be of sufficient width to cover the extremity completely and overlap several inches. With the aid of an assistant, the foot is inserted into a pillow

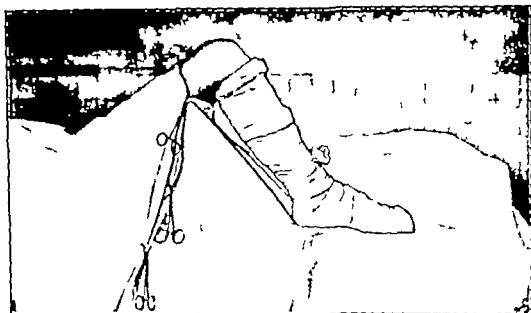

Fig. 22.—Drapings of foot and leg rendered less bulky by snug application of sterile roller bandage. Drag sheet fastened at frequent intervals to top sheet, permitting wide range of motion of knee and hip without exposing unsterile field.

Fig. 23.—Draping the hip. Lower extremity from groin to toes encased in sterile towels and sterile pillow case, these, in turn surrounded by sterile roller bandage. Operative field outlined by four sterile towels held in place by clips through skin at frequent intervals.

case and the edges of the case are held together with a towel clip. In order to make a compact mass of these rather voluminous drapes, a sterile bandage is applied snugly from the toes upward to the proximal edge of the towel and pillow case. The remainder of the drapes are placed as described for the foot.

Hip—The foundation drapes are applied as described for the knee, with the exception that two towels are placed longitudinally to envelop the limb

from well above the knee to the toes. The pillow case and bandage are then applied. The operative area is outlined with four towels laid in a rectangular position and fastened by towel clips at intervals of two inches. The top sheet is placed transversely across the body with its distal edge well below the level of the prepared field. The gap between the foundation sheet and the top sheet is filled with two wide pillow cases fixed in place by numerous towel clips, both at the edge of the operative field and to the distal and proximal sheets.

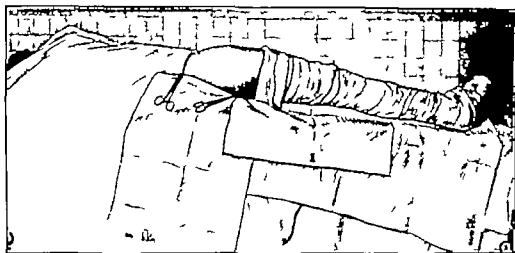

Fig. 90.—Interval between top sheet and foundation drapes covered by sterile pillow cases. Drag sheet on inner aspect of thigh in turn attached to sterile pillow cases with towel clips at frequent intervals, preventing exposure of perineum on abduction of hip.

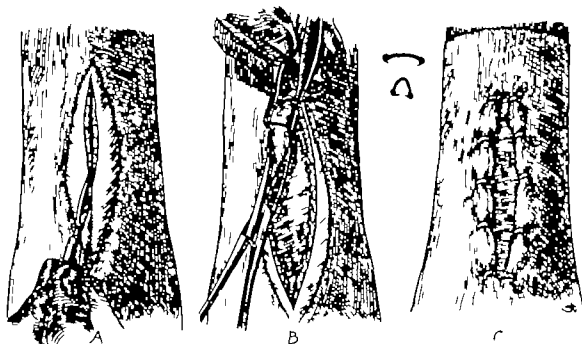

Fig. 91.—Draping of edges of skin incision. A Sterile stockinet incised in line of skin incision. B and C Stocknet overlapped edges of incision and is held in place by skin clips.

When one hip is ankylosed in adduction, the preparation is facilitated considerably by abduction of the unaffected extremity or by separation of the affected extremity from the opposite by compensatory side bending of the lumbar spine and pelvis. When both hips are ankylosed the patient is turned on his

side and the foundation sheets are slipped between the two extremities. Care and dexterity are required to execute this procedure without contaminating the drapes.

Spine—Drapes for the spine are applied in a manner similar to that for abdominal operations, and require no special description.

Upper Extremity—The shoulder, elbow, and hand are draped in a manner similar to that described for the hip, knee and ankle, respectively.

Draping of the Edges of the Incision.—The gloved hand should not come in contact with the skin as the incision is made. For the extremities, a section of sterile stockinet of appropriate size is drawn proximally over the incision. The stockinet is then grasped proximally and distally with hemostats and drawn taut, and with a skin knife an opening is made through the stockinet, of exactly the same length as the incision. The skin knife is wrapped in a sterile sponge and laid aside. The edges of the stockinet are then so placed as to overlap the skin incision and are held in place by skin clips or silk sutures applied at intervals of one inch.

OPERATIVE TECHNIQ

At the Campbell Clinic instrumental or so-called noncontact technic, is employed exclusively except in occasional operations limited to superficial soft structures or for infectious lesions, such as osteomyelitis.

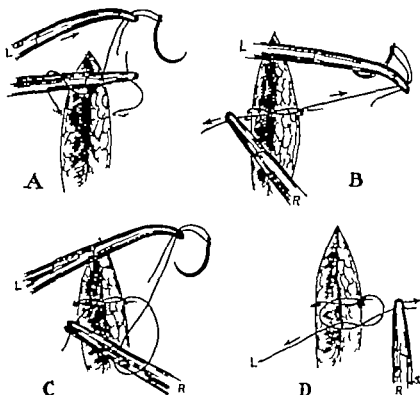

Fig. 92.—Square knot tied by instrumental technic. No assistant necessary.

In noncontact technic, the following points are observed. The table is set up entirely by means of instruments. Surgical needles are similarly threaded with sutures. All instruments are grasped only by the handles. On the surgical table and on the trays, the instruments are kept in order, that the

handles may not contaminate other instruments. In sponging or packing wounds, the sponge is not allowed to come in contact with the gloved hand. If, for any reason palpation is necessary a clean sterile glove is placed over the glove on the hand before the wound is explored. The use of the gloved hand in the open wound, however, is seldom required, as one becomes adept with the 'feel' of a hemostat. Ligatures for hemostasis and all sutures, with the exception of the final skin suture, are tied with forceps.

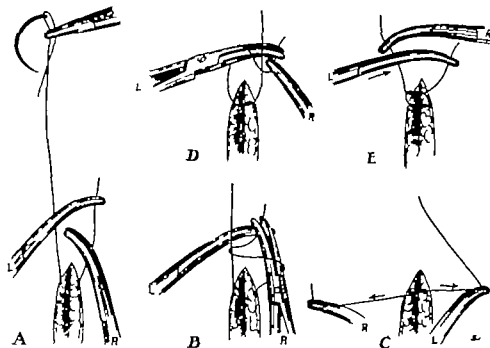

Fig. 93.—Square knot tied by instrumental technic. Assistant necessary

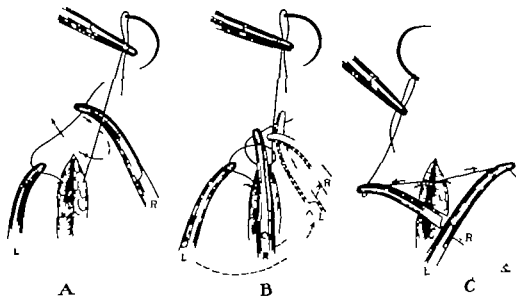

Fig. 94.—Variation of method illustrated in Fig. 93. Second portion of knot is reverse of A, B and C. Assistant necessary

Common sense dictates that there is no rule to which exceptions cannot be made. Undoubtedly many capable surgeons do not take such meticulous precautions, yet apparently obtain excellent results nevertheless, there can be

no argument that an absolutely sterile instrument is safer than the gloved hand in operations upon the bones. Instrumental technic when once practiced consistently, does not prolong the operative procedure.

SPECIAL OPERATIVE TECHNIQS

The following measures are utilized in a variety of procedures and are therefore described herein to obviate the necessity for repetition in subsequent chapters. The methods of tendon fixation and suture, internal fixation of bones, and bone grafting being particularly general in their application, are discussed in detail.

TENDON FIXATION AND SUTURE

The principles of tendon surgery are described in the chapter on Affections of Muscles and Tendons, and under the subject of Tendon Transference in the chapter on Polomyelitis. The following discussion deals only with the actual methods of uniting a severed tendon and of attaching one tendon to another or to bone.

Methods of Tendon Suture

End to End Silk Suture—Bunnell has described a classical method of suturing the severed ends of a tendon, whereby accurate end-to-end apposition is maintained until the continuity of the tendon has been restored by fibrous tissue formation. The procedure is carried out as follows:

A small straight needle is threaded on each end of a silk suture. While the tendon is held taut by means of a Kocher hemostat, the needle on one end of the suture is passed diagonally across the tendon one centimeter from the hemostat. Three similar stitches are taken backward and forward across the tendon, the needle entering the tendon a short distance beyond the immediately preceding point of emergence. The final stitch emerges two to three centimeters from the hemostat, but on the side of the tendon opposite from its first entrance.

The other end of the suture is passed transversely across the tendon and continued toward the hemostat with three diagonal stitches, emerging adjacent to the hemostat on the side opposite from the first suture. The traumatized tip of the tendon is then excised. While the tendon is held taut by the finger over one suture, the other is passed through the substance of the tendon to its cut surface. This procedure is repeated with the second suture. The sutures are drawn taut, removing all slack. The opposite segment of the tendon is similarly sutured and the opposing ends are tied.

The above method is also utilized in bridging defects of the tendons with tendon grafts.

Bunnell has modified this technic by continuing the silk suture first from one tendon end into the other tendon end. The slack is drawn out by pulling each strand separately, the tendon ends are then slipped down over the straightened strand into close contact. A single knot is then tied and buried in the tendon at a distance from the line of juncture of the two ends and at a point which will receive the least strain.

End-to-End Pull Out Wire Sutures (Bunnell)—There are several advantages to this new Bunnell technic. The stainless steel wire provides a suture

of minimum caliber and minimum reaction yet one which has ample strength. Since the suture is removable there are no retained elements to interfere with function of the tendon or to cause irritation.

A stainless steel wire approximately one foot long and of the desired strength is threaded on straight needles, one on each end. The first needle is passed directly through the tendon about $\frac{5}{8}$ inch from its end, then back and forth through the tendon four times, each time crossing just a few tendon fibers and progressing in this manner until it emerges from the tendon end. Care is exercised to prevent kinking or the wire may break or be difficult to remove

FIG. 93.—Bunnell method of suturing tendons with silk. By this technic, there is but one knot the knot sinks into the tendon and is placed at a point where it receives least strain. In order to prevent needle from appearing silk thread, both needles should be inserted simultaneously. (From Bunnell, B. *Surgery of the Hand* Philadelphia, 1944 J. B. Lippincott Co.)

later Before introducing the second needle a seven inch segment of wire is placed across the suture, to be used as a pull-out wire. With the second needle the suture is then passed through the tendon in a manner similar to that of the first the second needle, however is passed through the tendon only three times. All slack is removed from the tendon by pulling the two ends of the wires. The two ends of the pull-out wire are now drawn together to form a loop. Both ends of the pull-out wire are then threaded on a curved needle, passed up through the tendon sheath and out through the skin. The two suture ends are

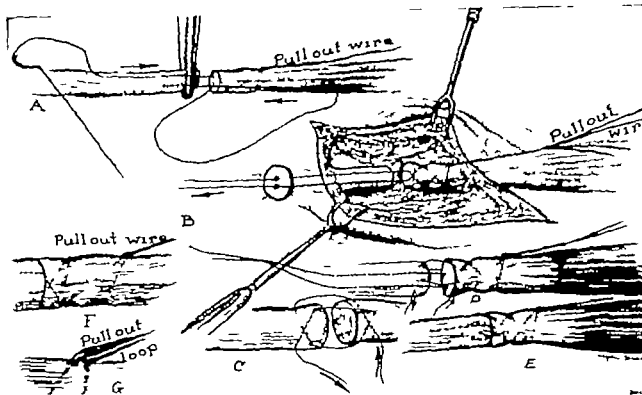

Fig. 96.—Technic of Bunnell stainless steel wire pull-out suture. Pull-out wire should be twisted to avoid catching tissue in loop. The tiny double, right angle silk suture shown in C, D and E is rarely used. If main suture appears longitudinally down other tendon end an approximation suture is unnecessary. (From Bunnell, R. *Surgery of the Hand* Philadelphia, 1944 J. B. Lippincott Co.)

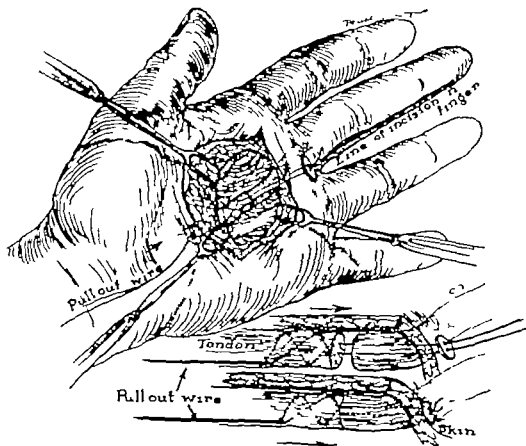

Fig. 97.—Bunnell technic of suturing a tendon in palm by a removable stainless steel wire. (From Bunnell, R. *Surgery of the Hand*, Philadelphia, 1944 J. B. Lippincott Co.)

passed down the center of the distal end of the tendon for at least an inch or more, the tendon being held taut with a Kocher clamp. The traumatized tissues at the ends of the tendons are excised. The sutures are then passed up the sheath a short distance, and then diagonally out through the skin for anchorage on a button crossbar through adhesive tape or through the finger nail as the case may require.

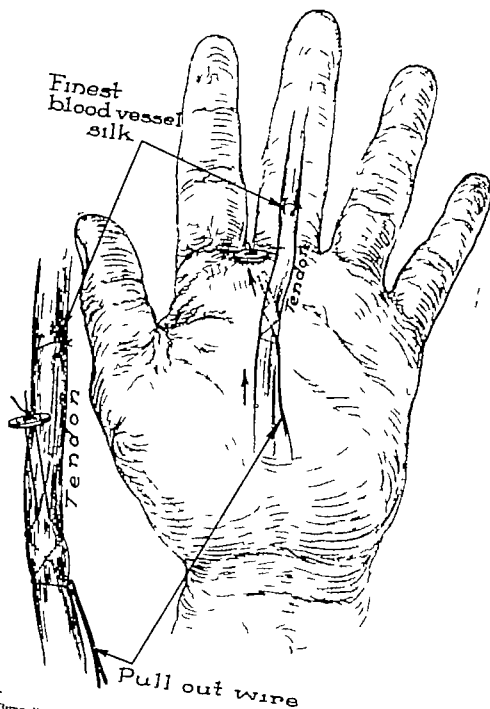

Fig. 88.—Bunnell end-to-end, pull-out suture at a distance. By placing stainless steel wire suture at a distance, adhesions in region of tendon suture are minimized. The method is particularly suitable for primary repair in narrow tunnels.

The sutures are ordinarily removed after three weeks. The distal sutures are cut where they emerge from the skin, a tug is then exerted on the pull-out wire, thus withdrawing the sutures. If any difficulty is encountered, rubber band traction is applied to the pull-out wire for a period of twenty four hours.

End to-End Pull-Out Suture at a Distance (Bunnell)—The technic of this suture is similar to that described above, but is accomplished proximal to the juncture of the cut tendon. Subsequently, the suture is passed down the tendon sheath and out the skin, and anchored distally. The tension is just sufficient to approximate the tendon ends. The ends of the tendon are then maintained in position with a simple right angle stitch of the finest blood vessel silk. The suture is not placed to prevent distraction but simply for approximation. By a "suture at a distance," the reaction of the tissues at the tendon juncture is minimized.

Suture of One Tendon to Another

In uniting one tendon to another as in tendon transference, the apposing surfaces of the tendons should be scarified to insure a rapid fibrous tissue fusion. The simplest method consists of apposing the tendons side to side and uniting

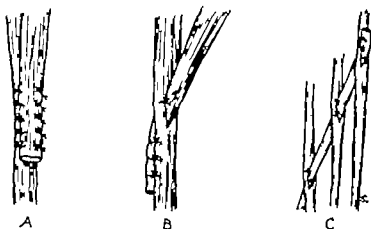

Fig. 99.—Method of uniting two or more tendons by interrupted silk sutures.

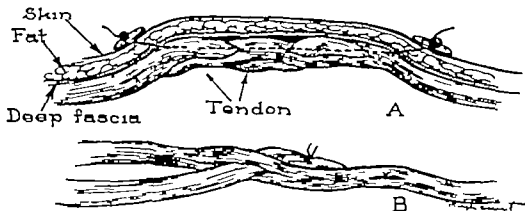

Fig. 100.—Bunnell technic of joining tendons. One tendon entwines through the other. Fixation is secured by a running wire suture. Free tendon ends are buried. (From Bunnell, *Surgery of the Hand*, Philadelphia, 1944 J. B. Lippincott Co.)

their contiguous borders with interrupted sutures (Fig. 99A). A firmer fixation is secured however if the transferred tendon is passed through a longitudinal aperture or slit in the intact tendon and attached distally by a side-

to-side suture (Fig 99B) Such a procedure is always carried out if the transferred tendon must be attached to two or more tendons (Fig 99C)

Removable Running Wire Suture for Side-to-Side Union (Bunnell)—This suture is used for joining lengthening, and shortening tendons. The tendon ends are tapered by a long oblique cut, and approximated. The steel wire suture is introduced through the skin proximal to the tendon juncture, passed back and forth through the overlapping tendon ends, and thence out through the skin distal to the tendon juncture. The two ends of the wire are pulled taut and a shot is placed on each wire.

Side-to-Side Suture by Interweaving the Tendons (Bunnell)—In splicing the tendons by this method, the splice may be held together by a removable running wire suture as described above.

Fixation of Tendon to Bone

In the fixation of a tendon to bone, the apposing surface of both bone and tendon should be scarified to insure rapid attachment. Thus, the periosteum must be incised and elevated for a sufficient distance to expose the osseous surface and permit scarification. After completion of the tendon fixation, an attempt should be made to close the periosteum over the tendon, although, as a rule, this is impossible. Instead, the periosteum may be sutured to the edges of the tendon.

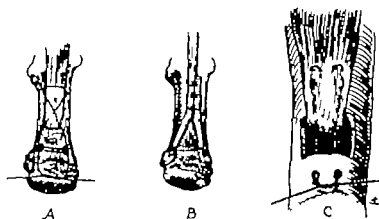

Fig. 101.—Fixation of tendon to bone.

The simplest method of tendon fixation consists of placing a suture in the end of the tendon by one of the techniques described above. By means of this suture, the tendon is pulled distally all slack removed, and the point of its attachment determined. Just distal to this point, a hole is drilled in the bone transversely. The sutures on each side of the tendon are then passed through this hole in opposite directions and tied tightly over the shaft of the bone (Fig 101A). If the tendon is of sufficient length, the end is passed through the hole in the bone and sutured to itself (Fig 101B).

A broad, firm osseous attachment must be assured for the larger muscles, as illustrated in Fig 101C. This method is advantageous in that a transverse drill hole through the shaft of the bone is unnecessary. Such a procedure is sometimes rather difficult in deep wounds and adequate exposure involves consider

able stripping of the soft tissues from the bone. The method of fixing a tendon in the medullary canal is as follows. After placing the suture in the end of the tendon and leaving two long free strands, a trap door is made in the bone, exposing the medullary canal at the predetermined point of attachment. Just distal to the trap door two holes are drilled through the cortex into the medullary canal. The free ends of the suture are then passed through the trap door into the medullary canal and out through the two drill holes. When these sutures are pulled taut the end of the tendon is drawn through the trap door into the medullary canal. The trap door may be partially replaced, or broken into small fragments and packed into the defect in the cortex as minute grafts.

Fixation of Tendon to Bone (Cole) by a Stainless Steel Pull Out Suture—Because of the scarcity of soft tissue and the nature of the bone, this method is particularly applicable to the fixation of tendons into the dorsum of the tarsus, to the os calcis or to the phalangeal bones of the fingers (Fig 103)

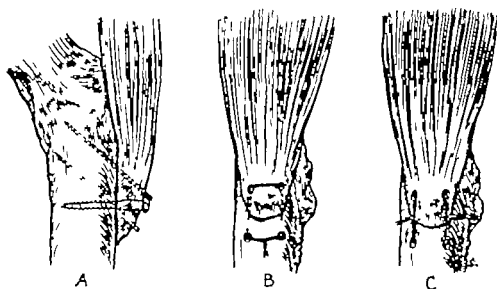

Fig. 102.—Fixation of osseous attachment of a tendon to bone. A, Fixation by Vitallium screw or nail. B, Fixation by mattress suture of stainless steel wire through holes drilled in bone. C, Fixation by wire loops.

The tendon is prepared and a pull-out suture is placed in the end of the tendon, as described for end to-end sutures (p 107). A small flap of bone is reflected with a chisel and, at the apex of the flap, a tunnel is drilled through the bone. Both ends of the wire suture are placed on a long, straight skin needle. The needle is passed through the hole in the bone and out through the skin on the opposite side, drawing the end of the tendon into the tunnel. The wire is then snugly anchored over a loop of gauze or a button. If considerable tension is anticipated, as in the tendo achillis, the skin should be padded with heavy felt and a cast applied with the wires protruding through the bottom of the cast. After the plaster sets, the wire is anchored over a button on the outside of the cast.

Fixation of the Osseous Attachment of a Tendon to Bone.—In transferring larger muscles, such as the quadriceps, or the abductor muscles of the hip a firmer fixation is secured if the tendon is removed with a portion of its bony attachment. Sufficient bone is removed to present a cancellous surface. The bony segment is drawn distally and the location of its reattachment determined

At this point the periosteum is elevated, the osseous surface of the shaft scarified, and the attachment of the tendon fixed to the raw area by two Vitallium nails driven in obliquely or by a Vitallium screw (Fig 102A) Wire loops, passed through holes drilled in the bone (Figs 102B and C), are also efficient. Silk or chromic catgut No 2 sutures are used instead of metal for fixation of tendons of the less powerful muscles. If desired, a trap door may be made in the shaft of the bone and the osseous attachment of the tendon countersunk into the defect and maintained by a suture as illustrated in Fig 101C

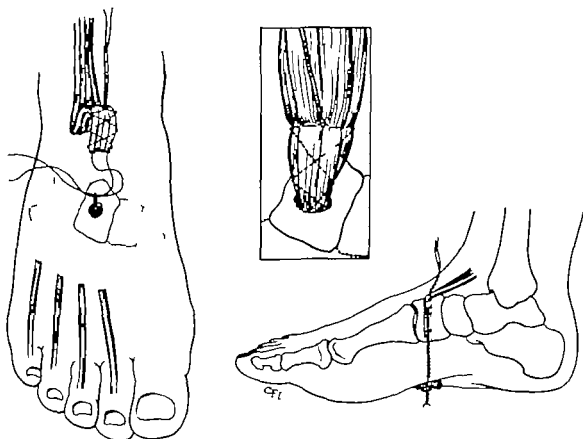

Fig. 101—Cole's method of anchoring tendons to bone. The ends of wire suture are passed on a straight skin needle through a hole drilled in the bone. The needle is drawn through the skin on opposite side. Wire sutures are anchored over a rubber tube or a button. To obviate necrosis of skin when the suture is under considerable tension, the ends of the wire may be passed through bottom of a cast. Subsequently the wire is anchored over a button on outside of cast.

EXTERNAL SKELETAL FIXATION

There are several fairly standard and widely known types of external skeletal fixation apparatus. In the hands of a limited group this method of treatment seems to work satisfactorily. We cannot, however share their enthusiasm. Our experience with a fairly substantial series of consecutive fractures has been most disappointing in a large percentage slow unions or nonunions followed. Perhaps in more adept and experienced hands, these objections are not valid. Regardless of one's dexterity the method has three disadvantages (1) the patient requires a great deal attention and care (2) hospitalization is relatively prolonged (3) the multiple pins which protrude through the skin into the bone present a constant threat of infection

INTERNAL FIXATION OF BONE

The following section deals particularly with methods of internal fixation of fresh, malunited and ununited fractures. The same measures, however, are suitable for maintaining position and alignment subsequent to osteotomy, leg shortening operations and other procedures.

The application of surgical principles to bone surgery embodies the minimum use of foreign material. Internal fixation therefore, should be utilized reservedly. In many fractures, the ends of the fragments may be so placed as to provide relative stability without the introduction of foreign substances, in others, the fragments cannot possibly be maintained in position without some form of internal fixation.

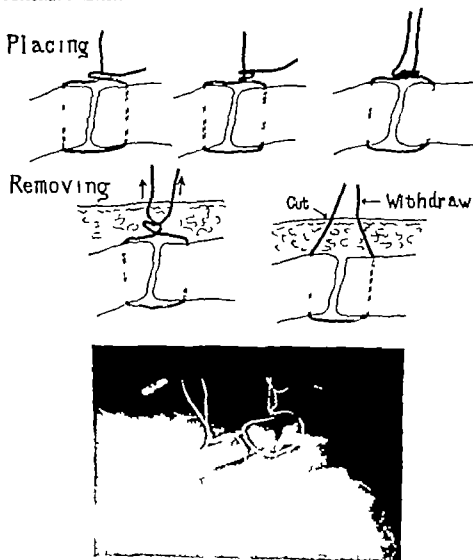

Fig 104.—Bunnell technique of kink wire suture to reinforce fascial repair of acromioclavicular joint. A pull on each wire straightens out the kinks, thus permitting easy removal after three or more weeks. (From Bunnell, B. *Surgery of the Hand*, Philadelphia, 1914, J. B. Lippincott Co.)

The general principles of treatment by open operation and the use of internal fixation as regards exposure, handling of the periosteum, and other details of technique are described elsewhere (p. 361).

Metallic materials should be considered only as temporary means of producing immobilization and stability, not as a substitute for the stability of the

normal anatomic structures. If bones do not unite, the metallic fixation must inevitably bend, break, or pull out.

Sutures.—In the strict sense of the word autogenous materials such as tendon and fascia are seldom used alone as suture material. Because of their tendency to stretch autogenous material must usually be reinforced, at least temporarily by a more rigid form of fixation (Fig 104). Tendons and fascia are most often used in operations for dislocations of the sternoclavicular acromioclavicular or shoulder joints, to provide artificial ligaments, or to reconstruct ruptured ligaments.

If long narrow strips of fascia lata are desired for suture material, an unsightly scar may be prevented by the use of a fascia stripper. A short longitudinal incision is made over the lateral surface of the thigh just distal and anterior to the greater trochanter. A small tongue-like flap of fascia lata of the proper width is dissected up, inserted through the eye of the stripper and grasped at its end with a hemostat. The stripper is then continued subcutaneously until the proper length of the fascia is elevated and the flap is severed and withdrawn.

When a tendon is desired for suture material, a section of the peroneus longus, palmaris longus, or the extensor tendon of the fifth toe provides an excellent source.

The strength of such materials as catgut, silk, or nylon limits their usefulness for fixation of fractures to relatively minor roles.

Stainless steel wire sutures of a size sufficient for the requirements of the case have a wide variety of application, though the limitations of stability by this procedure should be recognized. Sutures placed through holes drilled in bone are not satisfactory for absolute and positive immobilization. Apposition may be maintained, yet angulation may follow.

The drilling of holes in a position which permits the passage of sutures is exceedingly difficult in some locations. Wire, as a rule, may be readily inserted through holes in bone, whereas nonrigid material such as catgut or silk, or fascia lata must be drawn through by means of wire loops or tendon carriers passed through the holes from the opposite direction.

Because of these objections, wire sutures are seldom applicable to diaphyseal fractures; rather their use is limited chiefly to approximation of fractures wherein a segment of bone together with a tendon is avulsed as, for example, the circumferential wire loop employed for fractures of the patella (p 409) and the figure-of-eight wire loop for fractures of the olecranon (p 489).

Bone Pegs, Wire Pins, Transfixion Screws, Bolts.—This group of apparatus is particularly suitable for the following purposes: (a) to fix one or more small fragments together or to a large shaft fragment in the region of a joint, or the metaphyseal portion of a bone (Fig 298); (b) to transfix torsional, long oblique, or butterfly fractures of the shaft of a bone (Fig 273); (c) to transfix an avulsion fracture or to re-establish the bony insertion of a tendon in a new location (Fig 102).

An elaborate array and variety of equipment is unnecessary. For the smaller pins, segments of Kirchner wires or rods the size of a Smith-Petersen guide pin are adequate. If a threaded pin is desirable, the ordinary standard screws employed with Venable plates, Blount plates, or Neufeld nails are satis-

factory. If a lag screw effect is desirable the Knowles' pin is suitable. If additional compression effect is necessary, the Knowles' pin may be converted into a bolt by the addition of a washer and nut.

Bone pegs are now seldom employed primarily for fixation. Intramedullary wires have practically eliminated their use, even as intramedullary bone pegs for metacarpal and metatarsal fractures.

A threadless pin should not be inserted at a right angle to the fractured surface in the event of absorption about the pin, this might lead to displacement of the fragments. Further the introduction of the pin at a slightly oblique angle provides more secure fixation. If more than one pin is necessary these should ordinarily be placed at a slight angle to each other rather than parallel. This type of fixation is chiefly applicable to fractures about the elbow in children.

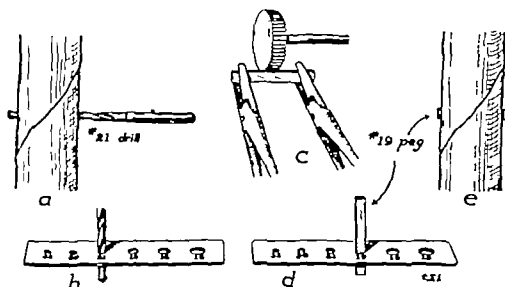

Fig. 10A.—Bone peg would no longer be used for oblique diaphyseal fracture, as illustrated. Method of preparing bone pegs, however, is correct. For a No. 21 hole in the bone, the peg should be milled to fit tightly into a No. 19 hole in the gage.

The technique for insertion of a metal pin or nail requires little description. The pin is grasped by a hemostat and held in position. If the wound is deep an inlay will facilitate the process of insertion. Or if preferred the wire or nail may be drilled into place. If removal of the pin or wire is contemplated at least $\frac{1}{8}$ inch of the end should protrude beyond the surface of the bone; otherwise, the end may be covered by callus and located with difficulty at a later operation.

Threaded pins, screws, or bolts provide a much more stable fixation. Standard screws are inserted in $\frac{1}{8}$ inch holes in hard bone and $\frac{3}{16}$ inch holes in cancellous or osteoporotic bone. For the insertion of the larger threaded pins such as the Knowles pin drill holes are unnecessary.

Plates and Screws.—Plates and screws have a wide application to fractures of the shaft of the long bones (Fig. 270). Their use has become so commonplace that the style of the plates and the size of the screws is relatively standardized. Whether the material is Vitallium or 18-8 S Mo stainless steel makes little difference though the two should not be mixed. The width and length of the plate should be commensurate with the size of the bone and the

stress to be placed on the plate subsequently. In smaller bones, four screws provide ample fixation. Two-screw plates should not be used, as the plate merely serves as a hinge allowing angulation. In the larger bones, such as the femur and, occasionally the tibia, as many as six screws may be required. The two screws nearest the center of the plate should be at least $\frac{1}{2}$ inch from the ends of the fragments. The details of technic of application of a plate and screws to a bone are described on p. 364.

Special Plates and Nails—It is not the purpose of this section to describe in detail all of the ingenious gadgets that have been devised for the purposes of internal fixation. Such a section would indeed be encyclopedic in size.

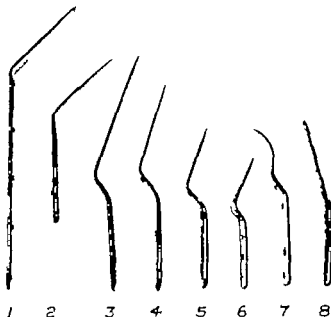

Fig. 168.—Types of blade plates. 1 Moore single angle blade plate for subtrochanteric fracture. 2 Moore single angle blade plate for trochanteric fracture. 3, 4, 5, 6 Blount double-angle blade plate for high femoral osteotomy. 7 Curved-on-the-flat blade plate. 8. Straight blade plate bent for fixation of McMurray osteotomy according to technic of Kenfeld. (Courtesy of Dr. W. P. Blount.)

In addition to the routine orthopedic appliances, special types of nails and plates are a necessary part of an orthopedic armamentarium. Many of these are designed for one particular job—for example, a Smith-Peterson nail is immediately linked with fractures of the neck of the femur. Other appliances originally designed for a particular procedure however may be adapted to a variety of uses. The Blount or Moore blade plate is an example. This appliance may be utilized for any fracture from the base of the neck of the femur through the subtrochanteric region (Moore plate) or for fixation of osteotomies or leg shortening operations in the same region (Blount plate). By changing the angle, one may employ it for high or McMurray type osteotomies (p. 676). On conversion to a right angle the blade provides an excellent means of fixation of supracondylar fractures of the femur (Fig. 298).

Intramedullary Fixation.—Metallic intramedullary fixation of bone is a relatively new procedure, and has not yet been generally adopted in this country. A sufficiently large series of cases have not been reported to permit a true estimate of its value. The method has been variously advised for fresh, mal-

united, ununited or pathologic fractures, or as a means of fixation following osteotomy or leg-shortening procedures. Until we have formed a more definite idea of its limitations, advantages and real value, we expect to limit its use primarily to fresh fractures (p 367)

Bone Grafts—Autogenous or homogenous grafts are used as an ideal means of combining fixation with osteogenesis, and are indicated in preference to other forms of fixation for fractures wherein slow union is likely, for example, in comminuted fractures of the middle and proximal thirds of the ulna and the distal and middle thirds of the radius. The use of grafts in fresh fractures will probably be expanded now that homogenous bone is readily available. For an established nonunion and for malunion in certain locations, a bone graft is ordinarily the best form of fixation.

BONE GRAFTING

The principles, indications, and technic of bone-grafting procedures were well established before the metallurgic age of orthopedic surgery. Because of the necessity of using autogenous materials as bone pegs or, in some cases wire loops, fixation of grafts was at best rather crude. Lane introduced internal fixation, Albee Henderson, Campbell and others added osteogenesis to this principle to develop bone grafting for nonunion into a practical procedure. The two principles, fixation and osteogenesis, were not however efficiently and simply combined until Venable and Stuck initiated fixation by inert metal screws. At this stage, it seemed that bone grafting had more or less reached its peak of efficiency. Now comes the bone bank with its obvious advantages. Who knows what the future may hold?

Indications for Bone Graft

Bone grafts may be utilized for the following purposes

- 1 To eradicate cavities or defects from cysts, tumors, or other causes.
- 2 To bridge joints, and thereby provide arthrodesis
- 3 To bridge major defects or establish the continuity of a long bone.
- 4 To provide bone blocks to joint motion in stabilization procedures.
- 5 To establish union in a pseudarthrosis.
- 6 To promote union provide fixation or fill defects in delayed union mal union fresh fractures, or osteotomies

Structure of Grafts

The structure of grafts may be expressed in an equation, as follows. Cortical bone is to fixation as cancellous bone is to osteogenesis. It is true that fixation and osteogenesis may be combined this is one of the prime advantages in using a bone graft. These two factors, however vary with the structure of the bone. Probably all or most of the cellular elements in grafts (particularly cortical grafts) die and are slowly replaced by creeping substitution the graft merely acting as a scaffold for the formation of new bone. In hard cortical bone this process of replacement is considerably slower than in spongy or cancellous bone. While cancellous bone is more osteogenic on the other hand, it is not strong enough to provide efficient fixation. In selecting the graft or

combination of grafts for any individual case the surgeon must take into account these two fundamental differences in bone structure. Cortical bone, when amalgamated with the host, and is sufficiently strong to permit the use of the part, a metamorphosis of the bone structure takes place to meet the functional demands.



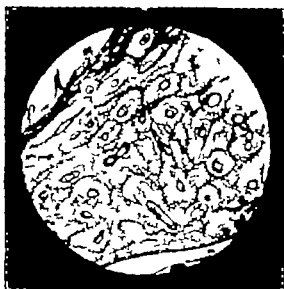

Fig. 107.—Cross section of cortical bone, showing Haversian canals.



Fig. 108.—Cross section of cancellous bone.

tenets to cortical bone grafts, it can be readily understood that little osteogenic power can be expected since this type of graft is composed almost entirely of mature osseous elements which will not survive. Thus, the cortical graft serves as a relatively inert, internal splint which may eventually be replaced by new bone. This process can take place only after the entire mass has undergone revascularization, autolysis of the collagenous scaffolding and a revision of the mineral elements. The relatively compact nature of cortical bone with small Haversian canals provides inadequate pathways for the invasion of capillaries and their accompanying cellular elements. For osteogenesis from the cellular elements of the capillary cuffs, an accommodation space must be available. This space is provided only after the original collagenous elements have been removed. Consequently new bone is likely to be laid down around the graft, incorporating the graft instead of the graft becoming the immediate site of new bone formation. Since the formation of new vessels reaches its peak within a few days after the operation and subsequently declines, penetration of the graft may cease before portions of the graft remote from the vascular bed obtain a vascular supply.

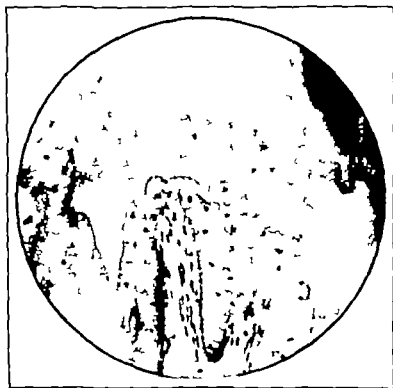

Fig. 109.—Photomicrograph showing reorganization of a bone transplant. (From Pbenister D. B. J. A. M. A. 61 211 1915)

Abbott and others pointed out that in cancellous bone the mature bone elements do not survive, and herein lies the difference from cortical bone transplants each of the trabeculae has an endosteal surface and there are numerous marrow spaces. Pathways for new vessels and the subsequent newly formed bone are provided by the rapid degeneration of bone marrow cells. Rapid revascularization insures survival of the endosteal cells and early osteogenesis. New trabeculae mingle with the old the latter lying in such close relationship to vital elements as to facilitate removal and rapid replacement.

Abbott and others also point out that cancellous bone with a high fat content as that removed from the upper tibial metaphysis and lower femoral metaphysis, has less osteogenic qualities than bone containing red marrow with a minimal of fatty content, such as the ilium. In the final analysis the superior osteogenic qualities of cancellous bone arise from the extensive endosteal surfaces and the numerous accommodation spaces which allow early revascularization and osteogenesis. (For more details as to the fate of the graft, the reader may well refer to the article by Abbott, Schottstaedt, Saunders, and Bost.)

Source of Grafts

Autogenous Grafts.—When a patient is his own bone donor the grafts are usually removed from either the tibia, fibula, or ilium. These three bones provide cortical grafts, whole bone transplants and cancellous bone respectively.

Strength is a necessary requisite in a graft which is to be used for bridging a defect in a long bone, or even for the treatment of a pseudarthrosis. The extensive subcutaneous anteromedial aspect of the tibia provides an excellent source for these grafts. In adults, after removal of a cortical graft, the condyles of the tibia supply a rather substantial amount of cancellous bone. Apparently there is no advantage in leaving the periosteum attached to the graft. There are some definite advantages, however, in suturing the periosteum over the defect. The periosteum seems to serve a useful purpose in the leg as a limiting membrane to prevent an irregular formation of callus when the defect in the tibia fills in with new bone. The few bone cells which are stripped off with the periosteum may assist in the formation of bone to fill the defect.

There are some very real disadvantages to the use of the tibia as a donor area. (1) a normal limb is jeopardized, (2) removal of the graft adds to the length and magnitude of the procedure, (3) hospitalization and convalescence are prolonged, and ambulation must be delayed until the defect in the tibia has partially healed, (4) the tibia must be protected from six months to one year to prevent fracture.

The entire proximal two-thirds of the fibula may be removed without materially disabling the leg. The anatomic configuration of the proximal end of the fibula presents a distinct advantage. The proximal end presents a rather rounded prominence, which is partially covered by hyaline cartilage, and thus forms an ideal transplant to replace the distal third of the radius or the distal third of the fibula. After transplantation, the hyaline cartilage probably degenerates rapidly into a relatively poor fibrocartilaginous surface even so this surface is preferable to raw bone.

Homogenous Grafts.—A homogenous graft is one obtained from a human donor other than the patient. If the graft is removed from an immediate relative the term syngeneioplastic graft is appropriate.

Prior to the development of the bone bank (see below) homogenous grafts were used only when autogenous grafts were not available or there were definite objections to their use. In small children, the ordinary donor sites do not provide cortical grafts of sufficient dimensions for bridging defects, or a sufficient quantity of cancellous bone may not be available to eradicate a large cavity or cyst further the possibility of violating an epiphysis or pro-

ducing deformity or growth disturbances must be taken into consideration. Heretofore, under these circumstances, the grafts were ordinarily removed from the father or mother.

Blood type or Rh factors have no bearing upon the use of homogenous bone. The donor, however, should be in good health, and should be examined for malaria and syphilis.

Heterogenous Bone Grafts—As an answer to some of the undesirable features of autogenous and homogenous bone grafting, heterogenous bone, i.e., that from another species, was tried in the early stages of bone grafting and found to be almost universally unsatisfactory. Beef bone, cow horn and other grafts were tried. The heterogenous material retained, more or less its original form, acting only as an internal splint and did not stimulate bone production any more than catgut or kangaroo tendon sutures. As a matter of fact, these so-called grafts served as foreign bodies, often inciting a reaction and undesirable sequelae.

Bone Bank

Prior to the development of the bone bank it was our opinion that autogenous grafts were more satisfactory than homogenous grafts. We can certainly say that these were general impressions and not based upon facts derived from experimental data. Until recently, orthopedic surgeons had little reason to be particularly interested in any kind of homogenous graft. This was a natural course of events in the premetallurgic era of orthopedic surgery; autogenous materials were widely employed and the technique of autogenous bone grafting was developed to a high state of efficiency. By the onlay bone graft procedure union could be induced in more than 90 per cent of pseudarthroses of the long bones, for this reason it was natural that little interest should be manifested in homogenous grafts.

For other than scientific reasons, the use of homogenous and syngenesio-plastic grafts was unpopular. Removal of massive cortical grafts is a major surgical procedure; the period of disability is long and sometimes may be permanent, hence the supply of fresh homogenous bone is justifiably limited. Fresh homogenous bone is an ideal solution for the recipient, but it is not a comparable experience for the donor.

The use of refrigerated homogenous grafts now offers a practical solution to many difficult reconstruction problems. From a study of both autogenous and homogenous cortical bone transplants, all are agreed that few of the mature elements of the bone survive transplantation. Hence theoretically, there should be little difference in the take of an autogenous, a fresh homogenous or a refrigerated homogenous graft. Our clinical experience would not entirely confirm this assumption.

The supply of homogenous bone is inexhaustible, and apparently grafts will keep indefinitely under proper refrigeration. When thawed for use in an operation they are similar in appearance and physical characteristics to fresh bone.

To the present time technical information regarding the bone bank is at best sketchy. In general our bone bank has been established according to the tenets outlined by L. F. Bush. The reader is referred to his article for details of preparation of the bone and freezing and preserving the grafts. So far we

have had relatively little trouble in maintaining an adequate supply of bone in the bank from excess bone removed in selected, clean, surgical cases, syngenesio-plastic donors, and from amputated specimens. The tibia and fibula have been preserved from specimens amputated for Buerger's and other vascular diseases. Eight months' experience with the bone bank hardly permits us to make a definite statement at present, though the results so far have been sufficiently gratifying to suggest that the method holds great promise for the future.

Massive refrigerated grafts have been used in 30 patients for the following conditions:

Internal Fixation for Fresh Fractures.—The use of metallic internal fixation, particularly in fractures of both bones of the forearm, has been attended by a disappointingly high percentage of nonunions. Refrigerated homogenous cortical grafts, in a measure, eliminate some of the fundamental objections to metallic internal fixation. In addition to being a satisfactory stabilizing agent, an osteogenic factor has been provided; this is a definite advantage in any area where union is slow or nonunion is common.

Filling and Massive Grafts for Defects.—The majority of data which has been accumulated so far refers particularly to the use of small grafts in bone cysts, giant cell tumors, or as a means of reinforcing arthrodeses. With a favorable result from these procedures, we felt justified in expanding the use of refrigerated grafts to massive transplants of homogenous cortical bone, and even whole bone transplants to span gaps in ununited fractures. Clinical or roentgenologic data of a limited number of cases would indicate that there is very little difference in the reaction of homogenous and autogenous grafts. In several instances of dual bone grafts we have utilized a fresh autogenous bone graft on one side and a refrigerated homogenous graft on the other. Subsequent roentgenograms during the first few months postoperatively have revealed no distinguishable difference in their appearance. Sufficient time has not elapsed to make final conclusive statements as to an ultimate comparison between the two types of grafts. Studies are now under way which in the not too distant future should provide answers to these problems.

Spinal Fusion.—For many years two-stage bone grafting procedures have been utilized wherein the graft was removed at the first stage and preserved at ordinary refrigeration temperatures for periods of two weeks or longer prior to fusion of the spine. Clinical experience has proved that this type of grafting procedure has been entirely satisfactory. These grafts have been incorporated and amalgamated with the host bone in the same manner as fresh autogenous material. In a limited number of cases, in lieu of fresh autogenous bone, we have utilized both cortical and iliac grafts from the bank. The number of these cases, the short period of postoperative observation, and the difficulty of proper roentgenologic visualization of the progress of the grafts necessarily limits any conclusive statements as to the efficiency and efficacy of refrigerated homogenous grafts for lumbosacral fusion.

Indications for Various Technics of Bone Grafting

Single Onlay Cortical Graft.—The onlay bone graft (p. 619) is the simplest and most effective means of treating the majority of ununited diaphyseal frac-

tures. Usually, the fixation secured by the cortical graft is supplemented by cancellous bone for osteogenic purposes. The same type of grafting procedure is applicable to a limited group of fresh fractures, malunited fractures, or following osteotomies.

Aside from their use in diaphyseal lesions cortical grafts are also utilized in bridging joints to produce arthrodesis, not only for osteogenesis, but also for fixation. The popularity of a cortical graft, as exemplified by the Albee procedure for use in fusion of the spine has waned during the past few years in favor of the more osteogenic bone from the ilium.

Dual Onlay Bone Graft.—The advantages of a dual onlay bone graft are apparent especially in the treatment of difficult and unusual nonunions or in the bridging of massive defects (p 625). Nonunion of a fracture near a joint is difficult to treat in that the distal fragment is generally osteoporotic. The joint fragment is largely cancellous, having only a thin cortex, and is often so small that fixation with a single graft is impossible. Screw threads will not hold well in the soft bone and wire sutures tend to cut through the bone. With a dual graft, a forcepslike action may be obtained providing relatively good stability. In elderly individuals whose bone is osteoporotic, nonunion of a shaft fracture should be treated by a similar method.

In bridging defects the advantages of the dual graft are as follows: (1) mechanical fixation is better than by the ordinary single onlay bone graft; (2) the two grafts insure added strength and stability; the diameter and dimensions of the graft being proportionate to those of the grafted bone; (3) the two grafts form a trough into which cancellous osteogenic elements may be packed; (4) during the healing process, the tibial grafts prevent the compression of the transplanted cancellous bone by contracting fibrous tissue usually observed following the use of a single graft. After a large defect in the lower extremity is bridged by a dual graft protection from full weight bearing is necessary over a long period of time. Consequently if shortening is not too great a factor the defect should be obliterated and the ends of the fragments opposed before the grafts are applied.

Except in the presence of osteoporotic bone or a nonunion near the joint a whole fibular graft is usually superior in the upper extremity to a dual onlay graft.

Inlay Graft.—By the inlay technic, a slot or rectangular defect is created in the cortex of the host area (p 630) usually by means of a dual saw. A graft of similar or slightly smaller dimensions is then fitted into the defect. In the treatment of diaphyseal nonunion the onlay technic is far simpler and more efficient and in the hands of most surgeons, has replaced the inlay graft. The procedure still has a limited application to arthrodesing procedures particularly the ankle (Chapter XV).

Peg Grafts.—Peg grafts may ordinarily be considered as an innocuous means of internal fixation (p 116) rather than as a means of osteogenesis. Since the strength of the graft is limited in comparison with metallic fixation the method is limited largely to such conditions as nonunion of the internal malleolus of the ankle and to a few fractures of the neck of the femur.

Intramedullary Grafts.—Intramedullary grafts were tried in the early stages of the development of bone-grafting technics for nonunion of diaphyseal

fractures. Mechanical fixation was insecure and, in some cases, led to unusual complications. In one case, a tightly fitting graft interfered with the circulation to the ends of the fragments to such an extent that a complete ring sequestration of the cortex followed. Callus, while exuberant, was generally of poor quality and formed in much the same manner as involucrum about a sequestrum. These peculiar reactions in callus formation and sequestration are observed in some degree following metallic intramedullary fixation (p 367). The use of *intra medullary* grafts is practically limited to the metatarsal and metacarpal bones, and to the distal end of the radius.

Osteoperiosteal Grafts.—The osteoperiosteal graft was designed to provide osteogenesis for an irregularly curved surface as, for example, in the fusion of a scoliotic spine. This type of graft, however is less osteogenic and less efficient than multiple cancellous grafts.

Multiple Chip Grafts.—Cancellous Grafts.—Multiple chip grafts or cancellous grafts have a wide application. Segments of cancellous bone represent the most efficient osteogenic material available. In the ilium, we have practically an inexhaustible source. Cancellous bone is particularly useful in eradicating cavities or defects from cysts, tumors, or other causes, for establishing bone blocks, or for wedging in osteotomy sites. Being rather soft and fragile, this bone is relatively easy to press into any nook cranny or crevice. If slight rigidity and strength are desirable the cortical elements of the ilium are retained.

In practically all bone-grafting procedures wherein cortical bone is utilized for fixation, supplementary cancellous bone or chip grafts are employed to promote union and early healing. Because of the minimal mechanical requirements and the maximal osteogenic requirements, cancellous grafts are particularly applicable to arthrodesis of the spine.

Hemicylindrical Grafts.—These grafts are suitable for obliterating large defects of the tibia and femur. Massive hemicylindrical cortical grafts from the affected bone are apposed across the defect and are supplemented by cancellous iliac bone. A procedure of this magnitude is applicable to only a limited group of cases (p 708).

Whole Bone Transplant.—The fibular graft affords the most practicable means of bridging long defects in the diaphyseal portion of the bones of the upper extremity provided the nonunion is not too close to a joint. Mechanically a fibular graft is stronger than a full thickness tibial graft with an equivalent amount of cortical bone, just as a pipe is stronger than a rod made of the same amount and weight of material. In some cases, when soft tissue is scant, the wound may be closed over a fibular graft when closure over a dual graft of comparable strength would be impossible. The removal of a fibular graft weakens the leg less than the removal of the large tibial grafts.

In children the fibula may also be used to span a long gap in the tibia, ordinarily by a two-stage procedure (p 716). The normal configuration of the upper end of the fibula provides a thoroughly satisfactory substitute when the distal end of the fibula or the distal end of the radius must be resected (Chapter XIX).

Conditions Favorable for Bone Grafting

Certain conditions are necessary requisites to the successful consummation of a bone-grafting procedure. If a high percentage of "takes" is to be secured, moreover, certain principles must be followed in the execution of the operation.

The primary consideration is the provision of a vascular soft tissue investment and a vascular host bone. Avascularity is more than a theoretical contingency. Aside from infection it is the most common cause of failure of bone grafting procedures. Provision of this vascular bed begins with the preoperative treatment. When feasible exercises of the adjacent joints, set up exercises of the muscles, and regular massage of the extremity improve the circulation of the limb as a whole. Extensive scars over the operative site, particularly over superficial bones such as the tibia, must be eliminated by previous plastic repair. At operation, excessive scar tissue about the fracture site must be resected until a soft tissue vascular bed is reached. Similarly the scar tissue should ordinarily be resected from between the ends of the fragments to permit apposition of vascular raw surfaces of bone.

Because of previous sepsis or many operations, sclerosis or avascularity of the bone may extend two or three inches from the fracture site. When the area of avascularity is limited to the immediate ends of the fragments, resection is a practicable solution particularly in the upper extremity. In the tibia and femur however excessive shortening is not desirable. In some cases, we have resected an extensive degree of avascular bone and bridged the defect with a bone transplant rather than attempt an onlay bone-graft procedure with the avascular ends apposed.

The ends of the bone must be cut at exact angles, and the cortices of the fragments must be shaved and flattened so as to provide the maximum contact between the host bone and the graft. In the grafting of long bones with cortical bone, firm fixation is desirable to maintain the contact and alignment of the fragments and maximum contact of the graft to the host bone. Inert metal screws are suitable for this purpose.

During bone-grafting procedures, surgical principles must be observed in detail (p. 613). More than ordinary care is necessary in suturing the wound in order to provide the widest possible contact between the vascular soft tissue and the graft and host bone.

One should not rely too strongly upon the strength and stability of internal fixation by cortical grafts. Casts or other means of external fixations must be maintained until union of the fragments is well advanced and the graft has united with the host.

Preparation of Grafts

Technic of Removal of Tibial Grafts.—To avoid excessive loss of blood from the bone tibial grafts should be removed under a tourniquet, preferably the pneumatic type (p. 81). Following removal of the graft air may be released from the pneumatic tourniquet without disturbing the surgeon or sterile drapes.

A slightly curved longitudinal incision of proper length is made over the anteromedial aspect of the tibia, being placed so as to prevent a painful scar

over the crest. Without reflection of the skin the periosteum is incised to the bone. With a periosteal elevator the periosteum is then reflected medially and laterally, exposing the entire expanse of the tibia between the crest and the medial border. If this procedure is executed carefully the thin friable periosteal membrane may be closed following the operation. To provide better exposure at the extremities of the incision, the periosteum is incised transversely, thus, the incision through the periosteum is shaped like an I

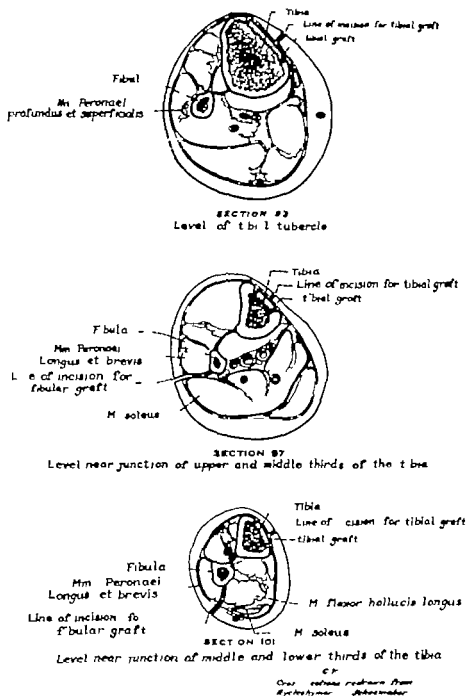

Fig. 110—Cross sections of leg, showing line of approach for removal of whole fibula transplants, or tibial grafts. Shaded segment shows portion of tibia, to be removed. Note that thick, strong angles of tibia are not violated. (From Boyd, H. B.: *Lectures on Reconstruction Surgery* Ann Arbor 1940 J. W. Edwards Publisher. Cross section from Eycleshymer A. C. and Schoemaker D. M., New York, 1938, D. Appleton and Co.)

In cross section, the tibia is more or less triangular in shape, the angles being represented by the anterior, medial and lateral borders. Architecturally, these angles constitute the strongest portion of the tibia, the metallurgist uses the same principle to reinforce metal by crimping. Ordinarily the borders of the tibia should not be violated. The exact length and width of the graft should be determined and outlined on the cortex with an osteotome. This is a necessary requisite to good craftsmanship. An accurate pattern is particularly necessary if a curved graft is to be cut. The outline of the graft is then cut with a motor saw, and a few taps on an osteotome at the extremities of the graft complete the procedure. As the graft is pried from its bed an assistant should grasp it firmly lest it catapult to the floor. Prior to closure of the wound, additional cancellous bone is removed from the proximal end of the tibia with a curette. Care should be taken to avoid the articular surface of the tibia, or, in a child, the epiphyseal line.

If the periosteum is relatively thick and has not been detached so that it rolls on itself suture of the incision may be possible without any defects. As a rule this membrane is thin and friable and closure may not be perfect or exact.

If the graft has been properly cut little shaping or readjustment is necessary. It is our practice to remove the endosteal side of the graft. This is undertaken for two reasons: the thin endosteal portion provides a graft with osteogenic potentialities to be placed across the fracture site parallel to and on the opposite side from the cortical graft; further the endosteal surface being rather rough and irregular should be removed to insure a uniformly smooth cortical surface for contact with a uniformly smooth bed.

Removal of a Fibular Graft.—In the removal of a fibular graft three points should receive particular consideration: (a) care should be exercised to avoid damage to the peroneal nerve; (b) sufficient bone must be left to insure a stable ankle (the lower one-fourth); (c) the graft should be removed without cutting the peroneal muscles.

For the average grafting procedure the middle third or the middle half of the fibula is resected through a Henry approach (p. 172). If the transplant is to substitute for the distal end of the radius or distal end of the fibula, the proximal limb of the Henry approach is utilized after the resection is complete the biceps tendon is sutured to the adjacent soft tissues. Dissection in the middle third of the leg is carried along the anterior surface of a line of cleavage between the peroneus longus muscle and the soleus muscle. Subperiosteal dissection is accomplished by reflection of the peroneal muscles anteriorly. As the oblique origin of the muscle fibers from the bone tend to press the periosteal elevator toward the fibula, the stripping should begin distally and progress proximally. If dissection is carried from the proximal to the distal end of the incision, the reverse is true. Small holes are next drilled through the fibula at the proximal and distal ends of the graft. The bone is then osteotomized by connecting the holes by multiple small bites with bone-biting forceps; otherwise the bone may be crushed. Or a Gigli saw may be employed. An osteotome may split or fracture the graft. Subsequently the subperiosteal dissection of the graft is completed. The nutrient artery enters the bone near the middle of the posterior surface, and is usually sufficiently large to require ligation.

When the proximal end of the bone must be included in the graft, care should be exercised to avoid damage of the peroneal nerve. The nerve should first be exposed at the posteromedial aspect of the lower end of the biceps femoris tendon, and traced downward to where it winds around the neck of the fibula. In this location, the nerve is covered by the origin of the peroneus longus muscle; the origin of this muscle is divided, the back of the knife blade being toward the nerve. The nerve is then displaced from its normal bed into an anterior position. In the subsequent dissection, the anterior tibial vessels which pass between the neck of the fibula and tibia should be protected from injury by subperiosteal dissection. Theoretically when the whole fibula is transplanted it would seem advisable to retain the periosteum. Practically this seems unnecessary.

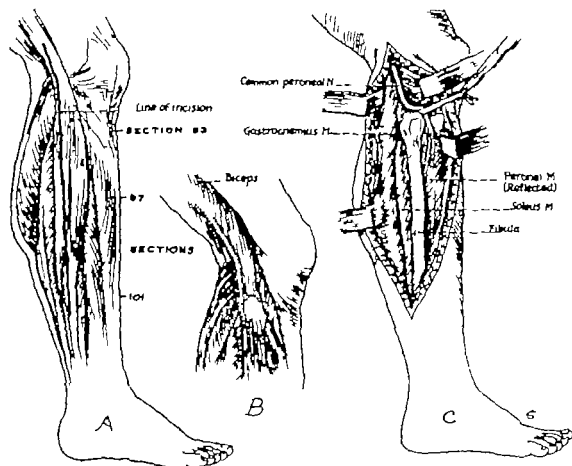

Fig. 111.—A. Line of incision for removal of fibula. Levels of cross sections illustrated in Fig. 110 are indicated. B. Release of peroneal nerve to head and neck of fibula. C. Henry's method of displacing peroneal nerve to expose head and neck of fibula.

Cancellous Grafts.—Unless considerable strength is required, the cancellous graft fulfills almost any requirement. Regardless of whether or not the cells in the graft remain viable, clinical results would indicate that cancellous grafts amalgamate with the host bone much more rapidly than the cortical grafts.

If form and rigidity are unnecessary, multiple sliver or chip grafts may be removed. When preservation of the crest is desirable, the outer cortex of the ilium may be removed with a rather substantial portion of cancellous bone.

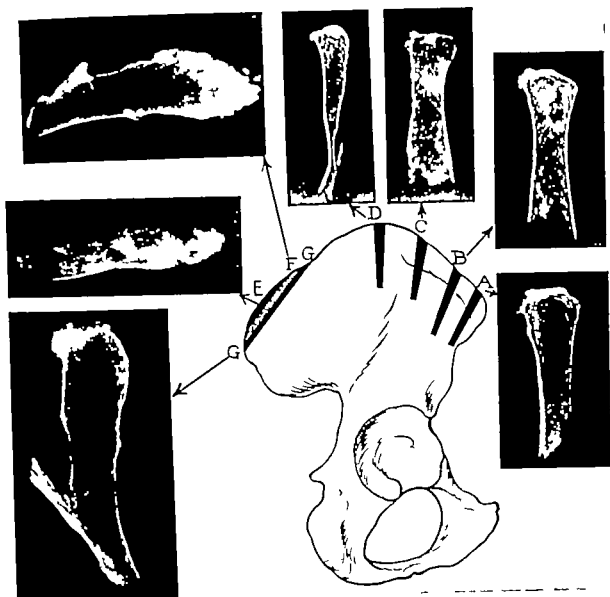

Fig. 112.—Coronal sections (A B C D) from anterior portion of ilium. Accompanying cross sections show width of bone and its cancellous structure. Iliac grafts for fusion of spine are ordinarily moved from posterior third of crest (E F, G). (From Abbott, Leroy C. Lectures on Reconstruction Surgery. Ann Arbor 1944 J. W. Edwards, Publisher.)

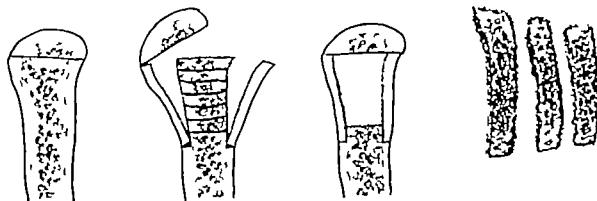

Fig. 113.—Robertson and Barron method of removing purely cancellous bone chips from ilium.

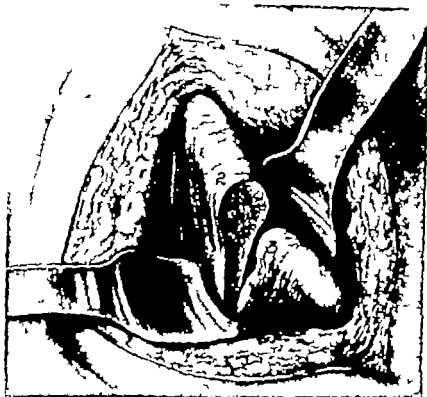

Fig. 114—Method of removing a full-thickness, coronal segment of ilium. (From Abbott, Leroy C. Lectures on Reconstruction Surgery Ann Arbor 1914, J. W. Edwards, Publisher.)



Fig. 115—Technic of removing silver or chip grafts from ilium. Small segments cancellous bone aid in maintaining continuity of grafts. (From Abbott, Leroy C. Lectures on Reconstruction Surgery Ann Arbor 1914, J. W. Edwards, Publisher.)

If a more rigid piece of bone is desirable the posterior one-third of the crest of the ilium or the anterior one third of the ilium is a satisfactory donor site. For wedge grafts, the cuts are made at a right angle to the crest.

If the patient is in a prone position the posterior third of the ilium is utilized. If the patient is in a supine position the anterior third of the crest of the ilium is available. In children the epiphysis of the iliac crest should be preserved together with the attached muscles. To accomplish this, a cut is made parallel to and below the epiphysis and this segment is fractured in a green stick fashion at one extremity. After removal of the necessary bone, the fractured crest along with the epiphysis, is replaced in contact with the remnant of the ilium.

Exposure of the ilium is relatively simple but may be attended by considerable bleeding. An incision is made along the subcutaneous border of the iliac crest, and at the point of contact of the origins of the trunk muscles and the gluteus muscles with the periosteum the incision is carried down to the bone. To avoid hemorrhage all subsequent dissection should be subperiosteal. If a unicortical cancellous graft is desired only the muscles on the outer table of the ilium are elevated. For bicortical or full thickness grafts the iliac muscle must be stripped from the inner table of the ilium. Chip or sliver grafts are removed with an osteotome parallel to the crest of the ilium. After removal of the crest a considerable quantity of cancellous bone may be obtained by the insertion of a curette into the cancellous spaces between the two intact cortices.

In removing an outer table cortical graft, the area is first outlined with an osteotome. The graft may then be peeled up by slight prying motions with a broad osteotome.

The removal of wedge grafts or full thickness grafts may be facilitated by the use of a motor saw. Further this technic produces considerably less trauma. For this purpose, the reciprocating unit of a Luck saw is quite satisfactory.

After removal of the grafts the periosteum together with muscular origins should be accurately apposed and sutured by interrupted stitches of chromic catgut. We ordinarily try to preserve the origin of the rectus femoris and the sartorius muscles although no deleterious effects will necessarily follow if they are reattached at a lower level to the adjacent soft tissues or to a lower location on the ilium.

PNEUMOROENTGENOGRAPHY

The usefulness of pneumoroentgenography is limited chiefly to the knee joint, and especially to cases wherein there is some question as to internal derangement and the ordinary roentgenograms are negative. Bonnin and Boldero have experimented at length with pneumoroentgenographs in normal and pathologic knees and have compared their roentgenographic findings with the surgical findings. They definitely feel that the procedure is of value when clinical evidence is inconclusive, when posterior horn or double lesions are suspected, or if there is a question as to whether an unstable knee or ruptured cartilage is responsible for the symptoms.

Technic (Bonnin and Boldero)—The knee joint is emptied of all effusion and is filled with air preferably with a needle of relatively small caliber

- Cole W H: The Treatment of Claw Foot, *J Bone & Joint Surg* 22 895 1940
- Dick, I. L: Iliac Bone Transplantation Preliminary Observations *J Bone & Joint Surg* 28 1 1946.
- Eggers, G W N: Internal Contact Splint *J Bone & Joint Surg* 30-A 40 1948.
- Freiberg, A H: The Removal of the Meniscus From the Knee Joint *J Bone & Joint Surg* 3 69, 1921
- Ghormley R. K.: Choice of Bone Graft Methods in Bone and Joint Surgery, *Ann. Surg* 115 427, 1942.
- Hart Deryl: Sterilization of the Air in Operating Rooms With Bactericidal Radiation, *J Thoracic Surg* 7 525 1938
- Henderson, M. S.: Nonunion in Fractures; The Massive Bone Graft *J A M. A.* 81 463 1923
- Henry M. O.: Homografts in Orthopedic Surgery *J Bone & Joint Surg* 30-A 70 1948
- Inclan, A.: The Use of Preserved Bone Graft in Orthopedic Surgery, *J Bone & Joint Surg* 24 81 1942.
- Key J A.: Electrolytic Absorption of Bone Due to the Use of Stainless Steels of Different Composition for Internal Fixation *Surg Gynec. & Obst.* 82 319, 1946.
- Key, J A.: Fixation of Tendons, Ligaments and Bone by Bunnell's Pull-Out Wire Suture, *Ann. Surg* 123: 656, 1946.
- Kleinberg Samuel: Pneumarthrosis as a Diagnostic Aid. Report of a Case of Loose Internal Semilunar Cartilage *Arch. Surg* 8 827 1924
- Lewin, Philip: Instruments for Making Curved Holes in Certain Bones, *J Bone & Joint Surg* 11 59, 1929
- Lowe, Frank A., and Breck, Louis W.: A New Knife for Use in Removing Semilunar Cartilages, *J Bone & Joint Surg* 20 220 1938
- Luckey C. A., and Adams, C. O.: The Use of Iliac Bone in Bone-Grafting and Arthrodesis, *J Bone & Joint Surg.* 28 521 1946.
- Mace, Urban: Aseptic Surgical Technic, Practice of Surgery Dean Lewis Hagerstown, 1937, W F Prior Co., Inc., Vol. I, Chap. VII.
- Mitchell, Joe I.: A Rotary Bone File *J Bone & Joint Surg* 13 598 1931
- Murray, O R.: The Principles Underlying All Bone Grafting Procedure, *Am. Acad. Orthop Surgeons*, Lect., Reconstruction Surgery of the Extremities, Ann Arbor Michigan, 1944 J W Edwards.
- Orell, Svante: Studies of Bone Implantation New Bone Formation, Implantation of "Os Purum, and Transplantation of Os Novum, *Acta chir Scandinav* (Supp. 81) 74 1 1934
- Surgical Bone Grafting With Os Purum, Os Novum, and Boiled Bone, *J Bone & Joint Surg* 19 813 1937
- Orson, E.: (Action Currents Induced by Metal Fixation of Bone), 21th Report of Progress in Orth. Surg., p. 28 (Abstracted from *Zentralbl. f. Chir* 52 1014 1925)
- Peterson, L. T.: Fixation of Bones by Plates and Screws, *J Bone & Joint Surg* 29 335, 1947
- Quaintance, Paul A.: Pneumoroentgenography of the Knee Joint *J Bone & Joint Surg* 20 353 1938.
- Reid, Mont R., and Stevenson, Jean: The Treatment of Fresh Wounds *Surg Gynec. Obst.* 68 313, 1938 *Internat. Abst. Surg*
- Riedel Gustav: Haltelochplatte für Schanz'sche Schrauben (Fixation Perforation Plate for Schanz Screws) *Zentralbl. f. Chir* 57 84 1930
- Robertson, Ivor M., and Barron, J N.: A Method of Treatment of Chronic Infective Osteitis, *J Bone & Joint Surg* 28 19, 1946.
- Siegling John A., and Fahey, John J.: The Fate of the Transplanted Cow's Horn *J Bone & Joint Surg* 18 480 1936.
- Steindler Arthur: A Textbook of Operative Orthopedics, New York, 1925 D Appleton Co., pp 18.
- Street, D M., Hansen H. H., and Brewster B J.: The Medullary Nail Presentation of a New Type, *Arch. Surg* 55 423, 1947
- Townsend K., and Gillilan, C.: A New Type of Bone Plate and Screws, *Surg. Gynec. Obst.* 77 595 1943
- Venable Charles S.: Osteosynthesis in the Presence of Metals Studies on Electrolysis *South M J* 31 501, 1938.
- Venable, C. S., and Stuck, W G.: The Internal Fixation of Fractures, Springfield, Ill., 1947 Charles C Thomas, Publishers.
- Venable, Charles S., Stuck, Walter G., and Beach Ann: The Effects on Bone of the Presence of Metals Based Upon Electrolysis an Experimental Study *Ann. Surg* 106 917, 1937

CHAPTER IV

SURGICAL APPROACHES

The determination of priority for a given surgical approach is often difficult, largely because of the fact that the majority of incisions in popular use are variations of incisions which were originated long ago. In this chapter, the more recent modifications of approaches to the bones and joints will be described and, in so far as possible proper credit will be given their originators. The surgical approaches to the joints, beginning below with the foot and continuing upward, will receive first consideration.

THE JOINTS

TOES

Approaches to the Interphalangeal Joints

Technic.—For operations upon the interphalangeal joint of the great toe, an incision one inch long should be made on the medial aspect of the toe. For access to the joints of the fifth toe, a lateral incision is made. The second, third, and fourth toes may be approached through an incision just lateral to the corresponding extensor tendon. Dissection is carried through the subcutaneous tissue and fascia to the capsule of the joint. The edges of the incision are reflected, with care to avoid damage to the dorsal or plantar digital vessels and nerves the former are retracted upward and the latter downward. The capsule is opened transversely or longitudinally, exposing the articular surfaces.

Approaches to the Metatarsophalangeal Joint of the Great Toe

The metatarsophalangeal joint of the first toe may be exposed by several procedures.

Medial Approach

Technic.—A curved incision two inches in length is made on the medial aspect of the joint beginning just proximal to the interphalangeal articulation, curving upward over the dorsum of the first metatarsophalangeal joint internal to the extensor hallucis longus tendon, and terminating on the medial aspect of the first metatarsal bone one inch proximal to the metatarsophalangeal joint. As the deep fascia is incised, the medial branch of the first dorsal metatarsal artery should be retracted laterally. The fascia is dissected from the dorsum down to the bursa over the medial aspect of the head of the first metatarsal bone. A curved incision is then made through the bursa and capsule of the first metatarsophalangeal joint, beginning over the dorsomedial aspect of the joint and continuing proximally dorsal to the head of the first metatarsal bone, thence downward and forward around the joint, ending distally on the medio-plantar aspect of the metatarsophalangeal joint. Thus, an elliptical racquet shaped flap attached at the base of the proximal phalanx, is formed. By reflection of this flap distally the first metatarsophalangeal joint is amply exposed. Since healing of the skin flap may be delayed the dorsomedial approach is better.

Dorsomedial Approach

Technic.—The dorsomedial approach is begun just proximal to the interphalangeal joint and continued for a distance of two inches parallel with and medial to the extensor hallucis longus tendon. The fascia is divided and the tendon retracted, exposing the capsule and periosteum. The capsule may be incised to form a flap with its attachment at the base of the first phalanx as in the preceding approach or the joint may be exposed by continuing the dissection in the plane of the skin incision.

Dorsolateral Approach

McBride uses the dorsolateral approach in operations for hallux valgus (Chapter XXIV)

Technic.—The dorsolateral incision begins at the level of the interphalangeal joint of the great toe and extends proximally three inches through the fascia along the lateral margin of the extensor hallucis longus tendon. Retraction of this tendon brings into view the lateral and dorsal aspects of the capsule of the first metatarsophalangeal joint; the capsule is incised transversely on these surfaces. The joint may now be dislocated by medial and plantar traction on the great toe thus providing exposure of the entire joint for operations on the head of the metatarsal bone, the base of the first phalanx, or the adductor hallucis tendon.

Approaches to the Metatarsophalangeal Joints of the Second, Third, Fourth, and Fifth Toes

The second, third, and fourth metatarsophalangeal joints are reached by a lateral longitudinal incision parallel to and below the corresponding extensor tendon. The joint capsules may be opened transversely or longitudinally as necessary. Exposure of the fifth metatarsophalangeal joint is best accomplished by a straight or curved dorsal or dorsolateral incision.

TARSUS AND ANKLE

Anterolateral Approach

Exposure of the tarsal and ankle joints can best be accomplished by the anterolateral incision. This procedure gives excellent access to the ankle joint, the astragalus, and other tarsal bones and joints, and is by far the most useful approach to this region. Further all important vessels and nerves are avoided.

Technic.—Beginning over the anterolateral aspect of the leg medial to the fibula and two inches proximal to the ankle joint, the incision is carried distally over the joint, the anterolateral aspect of the body of the astragalus and the calcaneocuboid joint, terminating at the base of the fourth metatarsal bone. The incision may begin higher and terminate lower or any part may be used according to the requirements of the case. The fascia and transverse crural and cruciate crural ligaments are incised down to the periosteum of the tibia and capsule of the ankle joint; the anterior lateral malleolar and lateral tarsal arteries usually are divided by this dissection. The extensor digitorum brevis muscle is then divided in the direction of its fibers or detached from its origin.

CHAPTER IV

SURGICAL APPROACHES

The determination of priority for a given surgical approach is often difficult, largely because of the fact that the majority of incisions in popular use are variations of incisions which were originated long ago. In this chapter, the more recent modifications of approaches to the bones and joints will be described and, in so far as possible, proper credit will be given their originators. The surgical approaches to the joints, beginning below with the foot and continuing upward will receive first consideration.

THE JOINTS

TOES

Approaches to the Interphalangeal Joints

Technic.—For operations upon the interphalangeal joint of the great toe, an incision one inch long should be made on the medial aspect of the toe. For access to the joints of the fifth toe a lateral incision is made. The second, third, and fourth toes may be approached through an incision just lateral to the corresponding extensor tendon. Dissection is carried through the subcutaneous tissue and fascia to the capsule of the joint. The edges of the incision are retracted, with care to avoid damage to the dorsal or plantar digital vessels and nerves; the former are retracted upward and the latter downward. The capsule is opened transversely or longitudinally exposing the articular surfaces.

Approaches to the Metatarsophalangeal Joint of the Great Toe

The metatarsophalangeal joint of the first toe may be exposed by several procedures.

Medial Approach

Technic—A curved incision two inches in length is made on the medial aspect of the joint, beginning just proximal to the interphalangeal articulation, curving upward over the dorsum of the first metatarsophalangeal joint internal to the extensor hallucis longus tendon and terminating on the medial aspect of the first metatarsal bone one inch proximal to the metatarsophalangeal joint. As the deep fascia is incised, the medial branch of the first dorsal metatarsal artery should be retracted laterally. The fascia is dissected from the dorsum down to the bursa over the medial aspect of the head of the first metatarsal bone. A curved incision is then made through the bursa and capsule of the first metatarsophalangeal joint beginning over the dorsomedial aspect of the joint and continuing proximally dorsal to the head of the first metatarsal bone, thence downward and forward around the joint, ending distally on the medio-plantar aspect of the metatarsophalangeal joint. Thus, an elliptical racquet-shaped flap attached at the base of the proximal phalanx, is formed. By reflection of this flap distally the first metatarsophalangeal joint is amply exposed. Since healing of the skin flap may be delayed the dorsomedial approach is better.

Dorsomedial Approach

Technic.—The dorsomedial approach is begun just proximal to the interphalangeal joint and continued for a distance of two inches parallel with and medial to the extensor hallucis longus tendon. The fascia is divided and the tendon retracted exposing the capsule and periosteum. The capsule may be incised to form a flap with its attachment at the base of the first phalanx, as in the preceding approach or the joint may be exposed by continuing the dissection in the plane of the skin incision.

Dorsolateral Approach

McBride uses the dorsolateral approach in operations for hallux valgus (Chapter XXIV)

Technic.—The dorsolateral incision begins at the level of the interphalangeal joint of the great toe and extends proximally three inches through the fascia along the lateral margin of the extensor hallucis longus tendon. Retraction of this tendon brings into view the lateral and dorsal aspects of the capsule of the first metatarsophalangeal joint the capsule is incised transversely on these surfaces. The joint may now be dislocated by medial and plantar traction on the great toe, thus providing exposure of the entire joint for operations on the head of the metatarsal bone the base of the first phalanx, or the adductor hallucis tendon.

Approaches to the Metatarsophalangeal Joints of the Second, Third, Fourth, and Fifth Toes

The second third and fourth metatarsophalangeal joints are reached by a lateral longitudinal incision parallel to and below the corresponding extensor tendon. The joint capsules may be opened transversely or longitudinally as necessary. Exposure of the fifth metatarsophalangeal joint is best accomplished by a straight or curved dorsal or dorsolateral incision.

TARSUS AND ANKLE

Anterolateral Approach

Exposure of the tarsal and ankle joints can best be accomplished by the anterolateral incision. This procedure gives excellent access to the ankle joint, the astragalus, and other tarsal bones and joints, and is by far the most useful approach to this region. Further all important vessels and nerves are avoided.

Technic.—Beginning over the anterolateral aspect of the leg medial to the fibula and two inches proximal to the ankle joint the incision is carried distally over the joint, the anterolateral aspect of the body of the astragalus and the calcaneocuboid joint, terminating at the base of the fourth metatarsal bone. The incision may begin higher and terminate lower or any part may be used, according to the requirements of the case. The fascia and transverse crural and cruciate crural ligaments are incised down to the periosteum of the tibia and capsule of the ankle joint the anterior lateral malleolar and lateral tarsal arteries usually are divided by this dissection. The extensor digitorum brevis muscle is then divided in the direction of its fibers or detached from its origin.

and reflected distally. The extensor tendons are retracted medially with the *dorsalis pedis* artery and deep peroneal nerve and the capsule is incised revealing the ankle joint. The articulation of the astragaloscaphoid joint is next exposed by dissection deep to the tendons, and the capsule is incised transversely. Dissection is then continued laterally through the capsule of the calcaneocuboid joint, which lies on the same plane as the astragaloscaphoid joint. A mass of fat lateral to and below the neck of the astragalus is incised bringing the subastragalar joint into view. Access to the articulation between the cuboid bone and the fourth and fifth metatarsal bones, and between the scaphoid and third cuneiform bones may be obtained by prolongation of the dissection distally.

Since so many reconstruction operations and other procedures involve the structures exposed this approach may well be called the "universal incision" for the foot and ankle. By this procedure, the entire astragalus may be excised and the only tarsal joints which cannot be reached are those between the scaphoid and the second and first cuneiform bones.

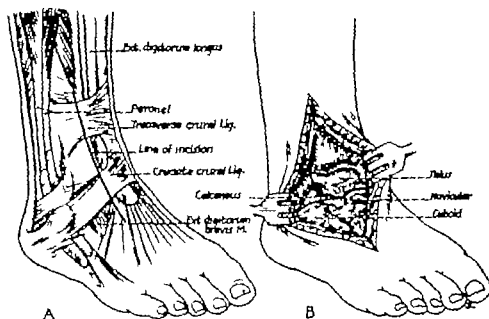

Fig. 117.—Anterolateral incision for exposure of ankle joint and tarsus.

Kocher Approach

This approach gives excellent exposure of the midtarsal, subastragalar and ankle joints.

Technic.—From a point just lateral and distal to the head of the astragalus, the incision is carried in a curved direction one inch below the tip of the external malleolus then backward and upward terminating one inch posterior to the fibula and two inches proximal to the tip of the external malleolus. If desired, the incision may be extended upward two or three inches parallel with and posterior to the fibula. The fascia is incised to the peroneal tendons and these structures are retracted posteriorly if an extensive operative field is necessary, the tendons may be divided in a z-plastic manner and retracted. Dissection is then continued downward and the external lateral ligament is severed at the ankle joint, exposing the subastragalar articulation. The calcaneocuboid articulation may be reached through the distal portion of this incision on the same

plane with the astragaloscaphoid articulation. Dislocation of the ankle by medial traction affords access to the entire articular surface.

The disadvantage of this procedure lies in the fact that there is often sloughing of the skin about the margins of the incision especially if dislocation of the ankle is necessary as in astragalectomy. Further, the peroneal tendons must usually be divided. In the majority of cases, the anterolateral incision is far more satisfactory.

Ollier Approach

Technic.—The skin incision begins over the dorsolateral aspect of the talonavicular joint and extends obliquely downward and backward terminating approximately one inch below the external malleolus. The cruciate crural ligament is divided in the line of the skin incision. The long extensor tendons to the toes are exposed in the upper portion of the incision and retracted medially, preferably without opening the tendon sheath. The peroneal tendons are exposed in the lower portion of the incision and retracted downward. The origin of the extensor digitorum brevis muscle is divided and the muscle retracted distally bringing into view the *sinus tarsi*. From this point the dissection is extended to expose the subtalar, calcaneocuboid and talonavicular joints.

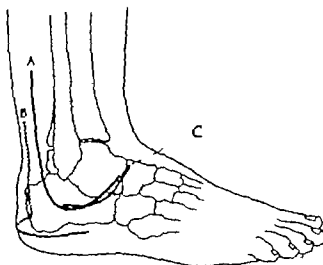

FIG. 113.—A Kocher approach to ankle. B Kocher approach to os calcis. C Ollier approach to midtarsal and subtalar joints.

This is an excellent approach for a triple arthrodesis; the three joints are exposed through a relatively small opening, without excessive retraction and the wound usually heals well.

Posterior Approach

Technic.—An incision five inches in length is made along the posterolateral border of the tendo achillis, down to the insertion of the tendon into the os calcis. The superficial and deep fasciae are divided; the tendo achillis is lengthened by the Z-plastic method or retracted and the fat and areolar tissue are incised to the posterior surface of the tibia in the interval between the flexor hallucis longus and the peroneal tendons. By retraction of the flexor hallucis longus tendon medially one inch of the lower end of the tibia, the

posterior aspect of the ankle joint, the posterior extremity of the astragalus, the subastragalar joint, and the posterior portion of the superior surface of the os calcis may be exposed. If one is careful to carry the dissection lateral to the flexor hallucis longus tendon the posterior tibial artery and nerve will not be damaged since they are protected by this tendon.

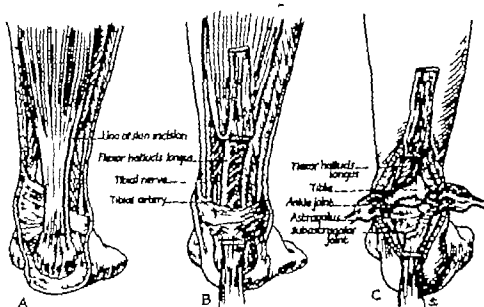

Fig. 118.—Posterior approach to ankle. A, Line of skin incision. B, Z-plastic division and reflection of tendo achillis. C, Exposure of ankle and subastragalar joints after retraction of flexor hallucis longus tendon and posterior capsulotomy.

Medial Approach

Koenig and Schaefer have approached the ankle on the inner aspect by a method similar in principle to the Kocher exposure of the outer side. This is not a popular method as injury to the tibial vessels and nerve is possible despite constant vigilance.

Technic.—The incision curves around the internal malleolus, and the malleolus is divided with an osteotome the attachment of the deltoid ligament being preserved. The talus is then subluxated outward with the malleolus, giving access to the joint surfaces. The malleolus is later replaced and fixed with a screw.

This method may be useful for fracture-dislocations of the talus and other traumatic lesions of the ankle joint.

In addition to the incisions described above, short internal, lateral, and dorsal incisions may be employed to expose limited areas of the tarsal and metatarsal joints. In all the vessels, tendons, and nerves should be protected from injury.

KNEE

Anteromedial Approach

The anteromedial approach was originally described by Langenbeck.

Technic.—The anteromedial incision begins on the medial border of the quadriceps tendon, three or four inches above the knee joint, and extends distally to one-half inch above the patella, thence curves medially around the

For an exhaustive review of approaches to the knee joint, the reader is referred to an article by Abbott and Carpenter.

inner border of the patella and returns toward the midline, terminating at or below the tibial tubercle. The fascia is divided and retracted. Dissection is now carried between the vastus internus muscle and the medial border of the quadriceps tendon and the capsule and synovial membrane are incised along the medial border of this tendon and the patella and patellar tendon. The patella is retracted laterally and the knee flexed giving a good view of the anterior compartment and superior culdesac. When radical surgery is to be undertaken, severance of the crucial ligaments will provide access to the entire joint. If contracture of the quadriceps prevents adequate exposure, the tibial tubercle may be detached and after completion of the operation, re attached and fixed by the insertion of a steel nail or Vitallium screw.

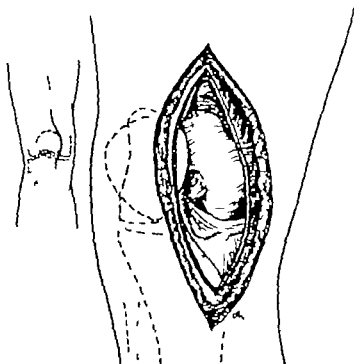

Fig. 120.—Anteromedial approach to the knee joint.

Anterolateral Approach

Technic (Kocher)—The incision begins three inches above the patella at the insertion of the vastus externus muscle into the quadriceps tendon and is continued downward along the lateral border of the quadriceps, the patella and patellar tendon, terminating one inch below the tibial tubercle. Dissection is extended downward through the joint capsule. The patella, with the attached tendons above and below is retracted medially bringing into view the articular surface.

The above procedure is less satisfactory than the anteromedial approach.

Anterior Approach

Technic (Coonse and Adams)—A longitudinal parapatellar incision is made as indicated in the insert Fig. 121 the anterior surfaces of the quadriceps tendon, patella, and patellar tendons are exposed. The quadriceps tendon is incised longitudinally in its center from its musculotendinous junction downward to a point approximately one half inch above the upper margin of the

patella. From this point, the approach swings both medial and lateral to the patella dividing the expansion of the quadriceps tendon together with the capsule of the joint. Below the patella, the approach is extended downward through the capsule of the joint on both sides of the patellar tendon, to the level of the articular surface of the tibia. The synovial membrane is divided parallel with the lines of the capsular incision. The patella, together with the patellar tendon, is reflected distally and the knee is flexed to 90 degrees, thus exposing the lower end of the shaft of the femur and the major portion of the knee joint (Fig 121B). The medial or lateral condyle of the femur is exposed by retraction. In closing the wound, the patellar flap is restored to its normal position and the quadriceps tendon and capsule of the knee joint are closed with interrupted sutures.

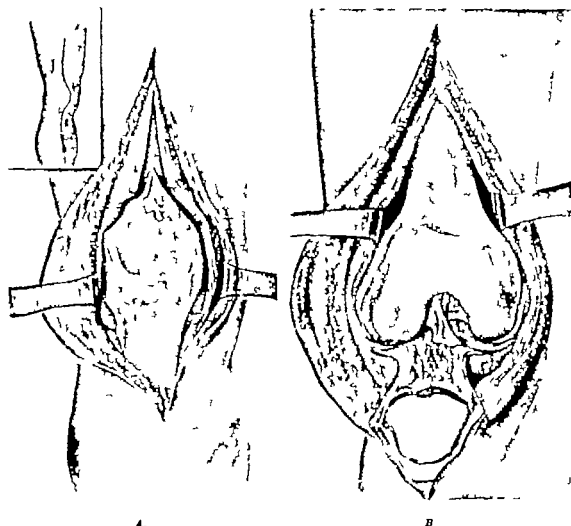

Fig. 121.—Anterior approach to knee joint (Coomes and Adams). A Patella and patellar tendon released by inverted Y-incision. Insert shows line of skin incision. B Exposure completed, with distal reflection of patella and patellar tendon. (From Coomes, E. D., and Adams, J. D. *Surg. Gynec. & Obst.* 77 344 1942.)

In this approach, the division of the quadriceps tendon is a disadvantage however a considerable portion of the expansion of the quadriceps tendon on each side of the patella is left intact. This is an excellent approach for arthrodesis of the knee, since interruption of the quadriceps tendon is not a disadvantage. It is also suitable for fractures of the lower end of the femur

involving the knee joint, being sufficiently extensive to allow accurate replacement of the fragments and visualization of the articular surface.

U' Approach

Technic (Kocher)—The 'U' incision of Kocher begins just medial to the quadriceps tendon one-half inch above its insertion into the patella, passes downward medial to the patella and patellar tendon to the level of the tibial tubercle, thence curves over the tibial tubercle and continues upward along the outer border of the patellar tendon and patella ending lateral to the quadriceps tendon opposite the point of its beginning. The fascia and capsule are divided throughout the extent of the incision. The tibial tubercle, with the insertion of the patellar tendon, is severed with an osteotome, and the entire flap is reflected proximally thus exposing the joint.

This incision affords an excellent field for excision in the knee joint, but has been discarded in favor of the anteromedial approach.

Inverted U' Approach

Technic—The inverted 'U' incision which is the reverse of the Kocher 'U' incision, begins on the medial aspect of the inner condyle of the tibia anterior to the tibial collateral ligament, is carried proximally to a point one inch above the patella, then curved laterally across the quadriceps tendon and continued distally along the anterior border of the fibular collateral ligament to end over the lateral condyle of the tibia. The fascia, capsule, and synovial membrane are incised into the joint. The quadriceps tendon is severed proximal to the patella, or by a Z-plastic incision in the latter event, the lateral portion of the tendon is allowed to remain attached to the patella. The flap is retracted distally.

If the quadriceps tendon is to be lengthened, this may be facilitated by a longitudinal incision over the quadriceps tendon extending upward from the apex of the U. Putti formerly employed such an approach, but discontinued its use, since occasionally the skin margins were found to slough at the juncture of the longitudinal limb with the U.

Split Patella Approach

Technic (Jones and Brackett)—This incision begins two or three inches above the patella and passes downward in the median line to terminate one inch below the tibial tubercle. The quadriceps tendon, patella and patellar tendon are exposed and divided in the same plane, a small saw being used to split the patella.

This approach provides an ample operative field especially in the medial portion of the joint. The division of the patella is an undesirable feature particularly in patients beyond middle age as some irregularity of the joint may persist leading to traumatic arthrosis. We therefore prefer the anteromedial incision which affords satisfactory exposure without division of the patella. This technic however has been adapted to patellectomy.

Posterolateral and Posteromedial Approaches

The posterior compartment of the knee joint may be divided by a mesial septum into internal posterior and external posterior compartments. The

patella. From this point, the approach swings both medial and lateral to the patella dividing the expansion of the quadriceps tendon together with the capsule of the joint. Below the patella the approach is extended downward through the capsule of the joint on both sides of the patellar tendon to the level of the articular surface of the tibia. The synovial membrane is divided parallel with the lines of the capsular incision. The patella, together with the patellar tendon, is reflected distally and the knee is flexed to 90 degrees, thus exposing the lower end of the shaft of the femur and the major portion of the knee joint (Fig 121B). The medial or lateral condyle of the femur is exposed by retraction. In closing the wound, the patellar flap is restored to its normal position, and the quadriceps tendon and capsule of the knee joint are closed with interrupted sutures.

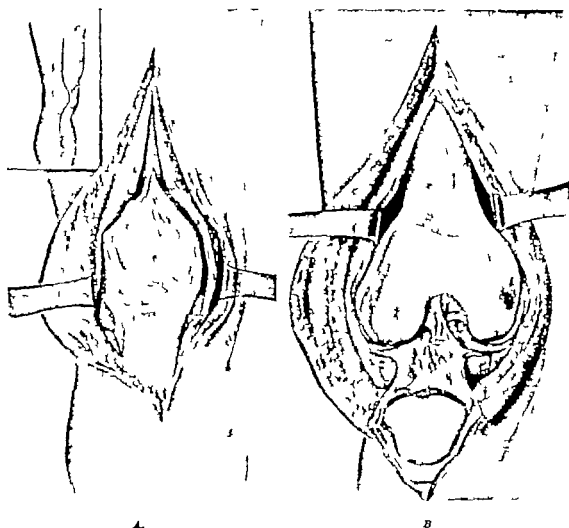

FIG. 121.—Anterior approach to knee joint (Coones and Adams). A. Patella and patellar tendon released by inverted Y incision. Insert shows line of skin incision. B. Exposure completed, with distal reflection of patella and patella tendon. (From Coones, K. D. and Adams, J. D. *Surg., Gynec. & Obst.* 77: 344, 1943.)

In this approach, the division of the quadriceps tendon is a disadvantage however a considerable portion of the expansion of the quadriceps tendon on each side of the patella is left intact. This is an excellent approach for arthrodesis of the knee, since interruption of the quadriceps tendon is not a disadvantage. It is also suitable for fractures of the lower end of the femur

involving the knee joint being sufficiently extensive to allow accurate replacement of the fragments and visualization of the articular surface

U' Approach

Technic (Kocher)—The 'U' incision of Kocher begins just medial to the quadriceps tendon one-half inch above its insertion into the patella, passes downward medial to the patella and patellar tendon to the level of the tibial tubercle, thence curves over the tibial tubercle and continues upward along the outer border of the patellar tendon and patella ending lateral to the quadriceps tendon opposite the point of its beginning. The fascia and capsule are divided throughout the extent of the incision. The tibial tubercle, with the insertion of the patellar tendon, is severed with an osteotome, and the entire flap is reflected proximally thus exposing the joint.

This incision affords an excellent field for excision in the knee joint, but has been discarded in favor of the anteromedial approach.

Inverted U'' Approach

Technic—The inverted 'U'' incision which is the reverse of the Kocher U' incision begins on the medial aspect of the inner condyle of the tibia anterior to the tibial collateral ligament, is carried proximally to a point one inch above the patella then curved laterally across the quadriceps tendon and continued distally along the anterior border of the fibular collateral ligament to end over the lateral condyle of the tibia. The fascia, capsule, and synovial membrane are incised into the joint. The quadriceps tendon is severed proximal to the patella or by a Z-plastic incision in the latter event, the lateral portion of the tendon is allowed to remain attached to the patella. The flap is retracted distally.

If the quadriceps tendon is to be lengthened, this may be facilitated by a longitudinal incision over the quadriceps tendon extending upward from the apex of the U. Putti formerly employed such an approach, but discontinued its use, since occasionally the skin margins were found to slough at the juncture of the longitudinal limb with the U.

Split Patella Approach

Technic (Jones and Brackett)—This incision begins two or three inches above the patella and passes downward in the median line to terminate one inch below the tibial tubercle. The quadriceps tendon, patella and patellar tendon are exposed and divided in the same plane a small saw being used to split the patella.

This approach provides an ample operative field especially in the medial portion of the joint. The division of the patella is an undesirable feature, particularly in patients beyond middle age as some irregularity of the joint may persist, leading to traumatic arthrosis. We therefore prefer the anteromedial incision which affords satisfactory exposure without division of the patella. This technic, however has been adapted to patellectomy.

Posterolateral and Posteromedial Approaches

The posterior compartment of the knee joint may be divided by a mesial septum into internal posterior and external posterior compartments. The

patella From this point, the approach swings both medial and lateral to the patella dividing the expansion of the quadriceps tendon together with the capsule of the joint Below the patella the approach is extended downward through the capsule of the joint on both sides of the patellar tendon to the level of the articular surface of the tibia The synovial membrane is divided parallel with the lines of the capsular incision. The patella, together with the patellar tendon, is reflected distally and the knee is flexed to 90 degrees, thus exposing the lower end of the shaft of the femur and the major portion of the knee joint (Fig 121*B*) The medial or lateral condyle of the femur is exposed by retraction In closing the wound the patellar flap is restored to its normal position and the quadriceps tendon and capsule of the knee joint are closed with interrupted sutures

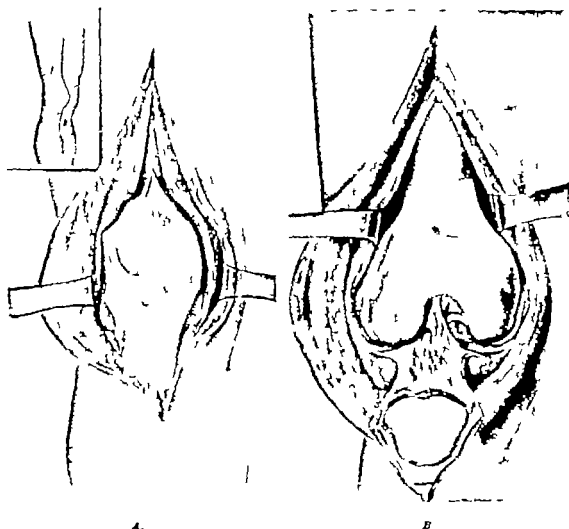

Fig. 121 — Anterior approach to knee joint (Cooms and Adams). *A* Patella and patellar tendon released by inverted Y incision. Insert shows line of this incision. *B* Exposure completed, with distal reflection of patella and patellar tendon. (From Cooms, R. D., and Adams, J. D. *Burg. Gynec. & Obst.* 17: 244, 1913.)

In this approach, the division of the quadriceps tendon is a disadvantage however a considerable portion of the expansion of the quadriceps tendon on each side of the patella is left intact This is an excellent approach for arthrodesis of the knee since interruption of the quadriceps tendon is not a disadvantage It is also suitable for fractures of the lower end of the femur

Fisher Anterior Approach

This incision may be used as an alternative to the Jones incision for removal of the semilunar cartilage

Technic.—Beginning over the internal condyle of the femur at a point level with the upper border of the patella and just anterior to the femoral insertion of the internal lateral ligament the incision is curved downward and laterally and terminated just medial to the patellar tendon one inch below the patella (See Fig 198 B)

Approaches to the Anterior and Posterior Compartments

Rarely the following incisions are employed for removal of the entire semilunar cartilage. Usually an anterior incision as described by Jones or Fisher is large enough for excision of the anterior two-thirds of the cartilage. If, after exposure of the anterior compartment, excision of the entire cartilage seems warranted, a separate Henderson incision will provide exposure of the posterior compartment.

Fisher U Approach

Technic.—The 'U' skin incision is begun at a point midway between the ligamentum patellae and the anterior border of the internal lateral ligament at the level of the midpoint of the patella curved backward across the tibia just below the level of the joint and continued upward over the inner aspect

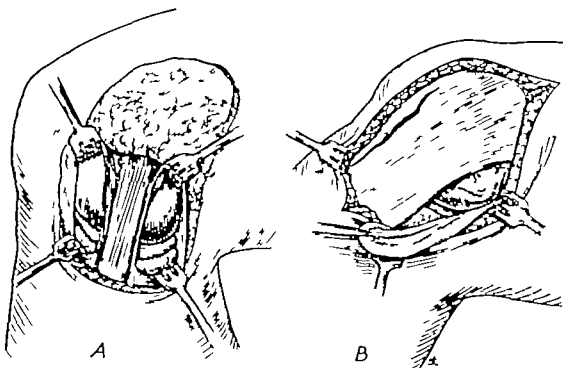

Fig. 123—Incisions for exposure of anterior and posterior compartments of knee. A Fisher U flap incision. B Bosworth incision.

of the posterior compartment of the joint. This flap of skin is reflected proximally exposing the internal lateral ligament, the integrity of the ligament is not disturbed. Two curved incisions are then made through the capsule and the synovial membrane, one anterior to the ligament and the other posterior to the ligament.

posterolateral approach to the external compartment, described by Henderson, may be duplicated for access to the internal compartment. The incision is small and little dissection is needed.

Technic (Henderson)—The knee is flexed and an incision is made on the outer side, just anterior to the tendon of the biceps muscle and the head of the fibula. The common peroneal nerve which passes over the lateral aspect of the head of the fibula, is thus avoided. For exploration of the medial compartment, a second incision may be made on the inner side, anterior to the relaxed tendons of the semimembranosus, semitendinosus, sartorius, and gracilis muscles. The capsule is incised longitudinally revealing the posterior compartment

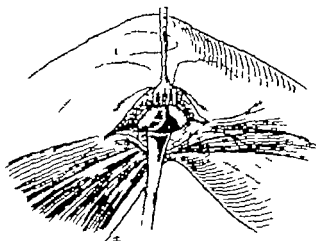

Fig 122—Henderson posteromedial approach to knee joint.

Posterior Approach

The posterior approach involves anatomic structures which if damaged, may produce a permanent, serious disability. A thorough familiarity with the anatomy of the popliteal space is a prerequisite to the use of this approach.

Technic (Brackett and Osgood, and Putti)—If more extensive exposure is required an S-shaped incision four to six inches in length is made in the center of the popliteal space, exposing the tibial nerve. By retraction of the wound margins, the two heads of the gastrocnemius muscle may be seen in the upper portion of the wound these are separated bringing the vessels into view. While retracting the lateral head of the gastrocnemius, care should be taken to avoid damage to the common peroneal nerve, which branches from the sciatic nerve in the upper portion of the incision and parallels the biceps femoris tendon. Several motor branches are also given off from the tibial nerve in the region of the incision. Since the majority of these are on the lateral side, the nerve should be retracted laterally in so doing however the branch which supplies the medial head of the gastrocnemius must be protected from injury. The popliteal artery and vein are likewise retracted laterally. The capsule is then exposed by blunt dissection and incised. If a more extensive field is required, the origins of the heads of the gastrocnemius may be stripped subperiosteally from the bone.

Jones Approach

(See Excision of Internal Semilunar Cartilage Fig 198)

Fisher Anterior Approach

This incision may be used as an alternative to the Jones incision for removal of the semilunar cartilage

Technic.—Beginning over the internal condyle of the femur at a point level with the upper border of the patella and just anterior to the femoral insertion of the internal lateral ligament, the incision is curved downward and laterally and terminated just medial to the patellar tendon one inch below the patella (See Fig 198 B)

Approaches to the Anterior and Posterior Compartments

Rarely the following incisions are employed for removal of the entire semilunar cartilage. Usually an anterior incision as described by Jones or Fisher is large enough for excision of the anterior two-thirds of the cartilage. If, after exposure of the anterior compartment, excision of the entire cartilage seems warranted a separate Henderson incision will provide exposure of the posterior compartment.

Fisher U Approach

Technic.—The 'U' skin incision is begun at a point midway between the ligamentum patellae and the anterior border of the internal lateral ligament, at the level of the midpoint of the patella, curved backward across the tibia just below the level of the joint, and continued upward over the inner aspect

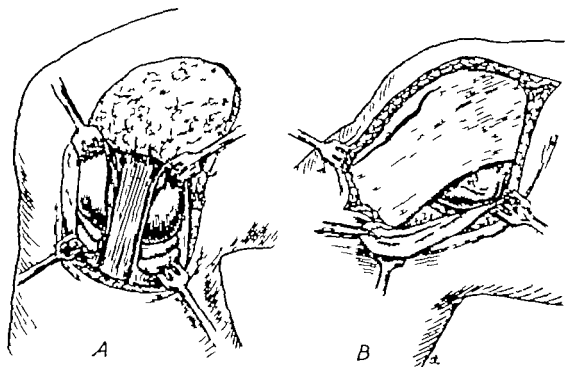

Fig. 122.—Incisions for exposure of anterior and posterior compartments of knee. A Fisher U flap incision. B Bosworth incision.

of the posterior compartment of the joint. This flap of skin is reflected proximally exposing the internal lateral ligament the integrity of the ligament is not disturbed. Two curved incisions are then made through the capsule and the synovial membrane, one anterior to the ligament and the other posterior to the ligament.

Cave Approach

This is a curved incision which allows complete exposure of both the anterior and posterior compartments. Bosworth has recently described a similar exposure.

Technic.—With the knee flexed to a right angle, the internal epicondyle of the femur is identified and the incision begun three-eighths inch behind and on a level with this point, approximately one-half inch above the joint line. The incision is carried distally and anteriorly to a point one fourth inch below the joint line, thence forward to the border of the patellar tendon. After reflection of the subcutaneous tissues, the anterior compartment is exposed through an incision which begins in front of the lateral ligament, continues downward and forward in a curve similar to that of the skin incision, and ends just below the joint line. (See Fig 199)

For exposure of the posterior compartment a second subcutaneous incision is made posterior to the internal lateral ligament, from the level of the epicondyle of the femur straight downward across the joint line

HIP

Anterior Iliofemoral Approach

To Smith Petersen must be given the credit for improving and reviving interest in the anterior iliofemoral incision previously described by Bardenheuer Sprengel, and Larghi. Through his efforts, this has become the most popular approach to the hip joint.

Technic (Smith Petersen)—Beginning at the middle of the crest of the ilium, the incision passes forward to the anterior superior iliac spine, thence distally and slightly laterally four or five inches. For a larger exposure, the incision may begin as far posteriorly on the crest of the ilium as desired. The superficial and deep fasciae are divided and the attachments of the gluteus medius and the tensor fasciae femoris muscles are severed from the iliac crest. By means of a periosteal elevator the periosteum, with the attachment of the gluteus medius and minimus muscles, is stripped from the external surface of the ilium. Packing of the interval between the ilium and the reflected muscles will control bleeding from the nutrient vessels. Dissection is now carried through the deep fascia of the thigh, and between the tensor fasciae femoris laterally and the sartorius and rectus femoris medially. The ascending branch of the lateral femoral circumflex artery which is encountered two inches below the hip joint, should be clamped and ligated. One inch below the anterior superior spine, the lateral femoral cutaneous nerve will be observed as it passes over the sartorius; this should be retracted to the medial side. If the structures at the anterior superior spine are contracted the spine may be freed with an osteotome and permitted to retract, with its muscular attachments, to a lower level. The iliofemoral ligament (or Y ligament of Bigelow) on the anterior portion of the capsule should be preserved. The capsule is exposed and incised transversely revealing the head of the femur and upper margin of the acetabulum. With a curved knife or scissors, the ligamentum teres may be severed and the head of the femur dislocated giving access to all parts of the joint.

Practically all surgery of the hip joint may be carried out through this anterolateral incision, separate portions being employed for different purposes. For example, the anterior femoral incision or that of Hewter, is the femoral portion of the incision this exposes the joint but is inadequate for reconstructive measures. The entire ilium and hip joint may be reached through the iliac portion all structures attached to the iliac crest from the posterior superior iliac spine to the anterior superior iliac spine are severed and are reflected from the external surface of the ilium, dissection is carried downward to the anterior inferior iliac spine.

Smith Petersen has modified and improved this approach for extensive surgery of the hip joint by reflecting the iliacus muscle from the medial surface of the anterior portion of the ilium, and by detaching the rectus femoris muscle from its origin. These additions are especially valuable in performing an arthroplasty of the hip. (Chapter XVII)

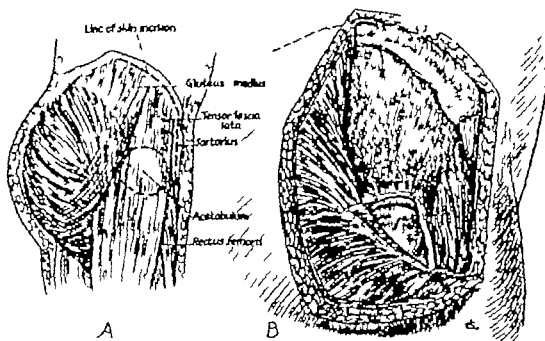

Fig. 124.—Anterior iliofemoral approach to hip. A Line of skin incision. B Exposure of joint after reflection of tensor fasciae latae and division of capsule.

Lateral U Approach

Technic.—Beginning at the anterior superior spine, the incision passes distally below the greater femoral trochanter across the femur, thence proximally and posteriorly terminating midway between the femoral trochanter and posterior superior spine of the ilium. Dissection is carried through the fascia then between the gluteus medius muscle posteriorly and the tensor fasciae femoris anteriorly down to the greater trochanter. With an osteotome, the latter is removed in toto and reflected proximally with the attached *pyriformis*, *obturator gemelli* and gluteal muscles. Dissection is next extended posteriorly separating the fibers of the *gluteus maximus* muscle throughout the extent of the skin incision. The entire flap is retracted proximally and the capsule is incised longitudinally along the superior surface of the neck of the femur exposing the neck and hip joint. Care must be taken

to protect the capsular branch of the medial femoral circumflex artery which enters the neck of the femur by way of the posterior portion of the capsule and supplies the head and neck of the femur. The importance of this vessel has been demonstrated by Wolcott. In closure the trochanter is re-attached by sutures, screws, or nails.

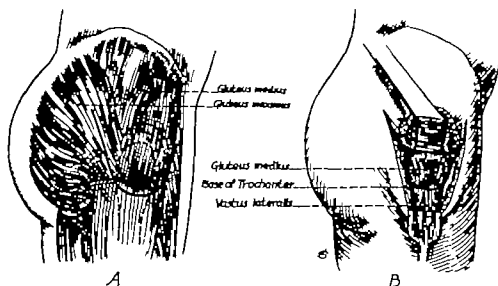

Fig. 133.—Lateral U-approach to hip. A Relation of skin incision to deep structures. B After reflection of skin flap.

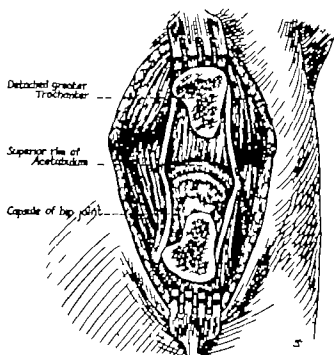

Fig. 134.—Same approach as in Fig. 133. Greater trochanter divided and reflected proximally, with its muscular attachments, capsule incised anteriorly and posteriorly exposing superior surface of neck of femur and hip joint.

This approach was advocated by Murphy and others. Murphy however added to the center of the U a vertical incision, making the entire approach goblet-shaped and thus providing better exposure of the shaft and wide dissection of the soft tissues for plastic procedures, such as arthroplasty

Posterior Approach

Osborne has suggested an approach which combines the features of the posterior incisions of Kocher and Langenbech.

Technic (Osborne)—The incision begins one and three-fourths inches below and lateral to the posterior superior iliac spine, passes laterally and distally parallel with the fibers of the gluteus maximus muscle to the posterior superior angle of the greater trochanter thence down the posterior border of the trochanter for two inches. The fibers of the gluteus maximus muscle are separated parallel with the line of incision. The insertion of the gluteus maximus into the fascia lata is divided for a distance of two inches, corresponding to the vertical limb of the incision. The thigh is rotated internally the tendons of the piriformis and gemelli muscles are detached close to their insertions into the trochanter and the muscles are retracted medially. The gemelli protect the sciatic nerve. The capsule of the joint is now within view and may be incised longitudinally to expose the posterior surface of the femoral neck and posterior border of the acetabulum. Further exposure may be obtained by retraction of the gluteus medius muscle upward and of the quadratus femoris muscle downward. The upper limb of this incision is similar to that described by Ober.

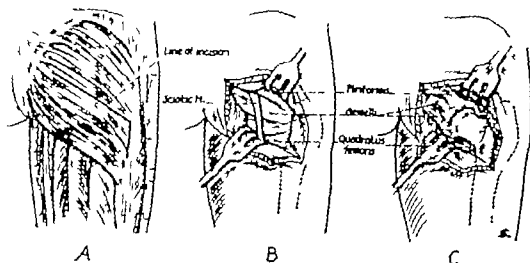

Fig. 127.—Posterior approach to hip. A. Line of skin incision. B. Gluteus maximus muscle divided and retracted, revealing structures deep to this muscle. C. Piriformis, gemelli, and obturator internus muscles divided at insertions and reflected medially, revealing posterior aspect of neck of femur and hip joint.

These approaches are excellent for drainage of infections about the hip joint for fracture-dislocations of the hip (Fig 223) and may be used occasionally for providing access to tumors along the posterior surface of the neck of the femur. In elective procedures about the hip the anterior incisions are superior.

Lateral Approach

Technic (Callahan)—The skin incision begins just distal to the antero-superior spine and extends downward toward the knee to a point approximately one-third the distance from the spine to the knee thence curves posteriorly in hockey-stick fashion (Fig 128A). The interval between the anterior border of the tensor fascia femoris muscle and the sartorius is developed and traced

distally to the insertion of the tensor fascia femoris into the fascia lata. The fascia lata is divided transversely in the lower portion of the incision. The tensor fascia femoris and gluteus medius are retracted posteriorly and the rectus femoris is retracted medially. The branches of the lateral circumflex vessels are isolated clamped and cut. Ligation of these vessels and as a rule, two or three small branches, provides an almost bloodless approach to the neck of the femur. The iliacus and lateral portion of the rectus muscles are retracted medially bringing into view the capsule of the hip joint. The head and neck of the femur are exposed by incision of the capsule parallel with the neck of the femur from the acetabular rim to the intertrochanteric line. If further exposure of the hip is needed the capsule may be divided at its attachment to the acetabular rim.

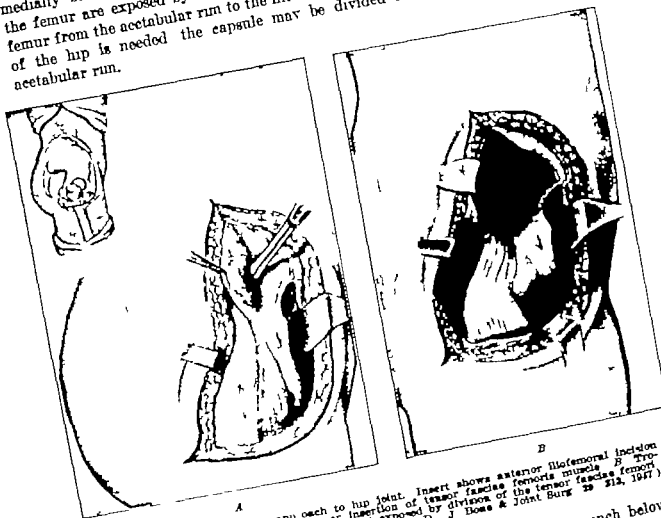

FIG. 123.—A Callahan approach to hip joint. Insert shows anterior iliofemoral incision with distal and curving backward over insertion of tensor fascia femoris muscle. B Trochanter upper portion of shaft, and hip joint exposed by division of the tensor fascia femoris muscle in line with skin incision. (From Willson P. D. J. Bone & Joint Surg. 29: 212, 1947.)

Technic (Watson-Jones)—A curved incision beginning one inch below and lateral to the anterior superior iliac spine, is carried downward and posteriorly over the lateral aspect of the greater trochanter and lateral surface of the shaft of the femur to two inches below the base of the trochanter. The interval between the gluteus medius and tensor fasciae femoris is located just above the insertion of the gluteus medius, and the dissection continued between these muscles the former is retracted backward and the latter forward. The capsule of the joint is incised longitudinally along the anterosuperior surface of the neck of the femur. In the lower portion of the incision the vastus

lateralis origin may be reflected downward or split longitudinally to expose the base of the trochanter and upper end of the shaft of the femur

If a wider field is desired the anterior fibers of the tendon of the gluteus medius may be detached from the trochanter, or the anterior superior portion of the greater trochanter may be reflected upward by means of an osteotome together with the insertion of the gluteus medius muscle

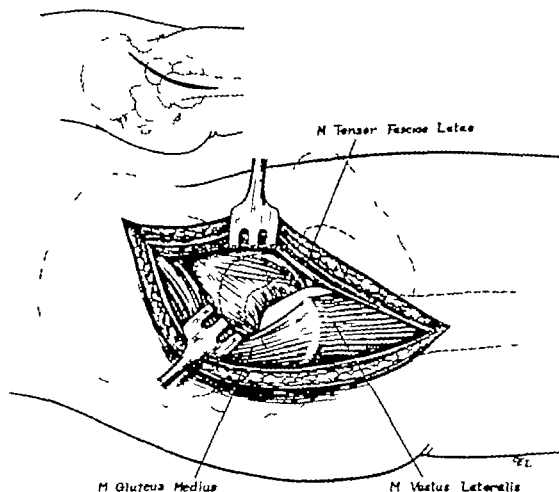

Fig. 129—Watson Jones lateral approach to hip joint. Insert shows line of skin incision.

SACROILIAC JOINT

Posterior Approach

Technic.—An incision is made along the outer lip of the posterior third of the crest of the ilium to the posterior superior spine. Dissection is carried down to the iliac crest, the lumbodorsal fascia is separated from the crest and the aponeurosis of the sacrospinalis muscle together with the periosteum is detached and reflected medially, thus exposing the posterior margin of the sacroiliac joint. This exposure is adequate for extra articular fusion. To expose the articular surfaces of the joint for drainage or intra articular arthrodesis, the skin incision is continued distally and laterally two to three inches from the posterior superior spine. The gluteus maximus muscle is split in line with its fibers, or its origin on the crest of the ilium, aponeurosis of the sacrospinalis and sacrum is incised and reflected laterally and distally exposing the posterior portion of the ilium. A full thickness segment

of the ilium approximately one-half to three-fourths inch wide, is removed with an osteotome, beginning at the posterior border of the ilium between the posterior superior and inferior spines and extending laterally and slightly upward for one and one-half to two inches. The inferior border of this section roughly parallels the superior border of the greater sciatic notch

SPINE

Approach to the Dorsal Aspect of the Spine

This approach has been recommended by Hibbs and others. Wagoner has recently described the technic in elaborate detail

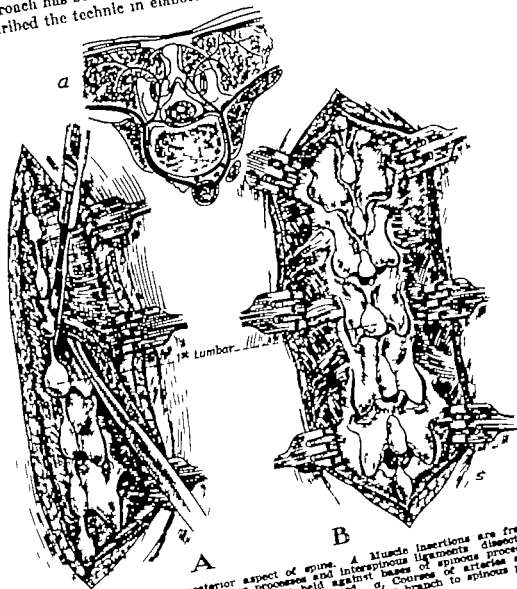

Fig. 139.—Approach to posterior aspect of spine. A Musculo insertions are freed subperiosteally from lateral side of spinous processes and interspinous ligaments dissection proceeds proximally the peristernal elevator being held against bases of spinous processes. B Spinous processes, laminae, and articular facets exposed. C Course of arteries supplying posterior spinal muscles, showing proximity of internal muscular branch to spinous processes. (From Wagoner George J Bone & Joint Surg. 19 449 1937)

Technic (Wagoner)—A longitudinal incision is made over the spinous processes of the vertebrae in the operative region ordinarily not more than eight vertebrae are exposed at one operation. The superficial fascia, the lumbodorsal fascia, and the supraspinous ligaments are incised longitudinally directly over the tips of the spinous processes.

With a scalpel, the ligament between the two spinous processes in the lowermost portion of the wound is divided longitudinally. A small blunt pointed periosteal elevator is placed through this opening so that its point rests on the juncture of the spinous process with the lamina of the upper of the two vertebrae. By rotation of the handle of the elevator upward and laterally the muscles attached to the spinous process are placed under tension. The muscles are then severed subperiosteally from the side of the spinous process, a scalpel being used for this purpose. The elevator is again placed in the wound in such a manner that its point rests on the junction of the spinous process with the lamina of the vertebra above, by rotating the instrument upward and outward the muscles are placed under tension and severed from the lateral surface of the spinous process, as described above. This procedure is repeated until the desired number of vertebrae have been exposed. For operations on both sides of the spine a similar technic is followed on the opposite side.

This incision gives access to the spinous processes and medial portion of the laminae. A wider field may be provided by further subperiosteal reflection along the laminae of the vertebrae. By this process, the dorsal surface of the laminae and the articular facets are brought into view. If each segment is packed with a tape sponge immediately after exposure, hemorrhage will be negligible. The supraspinous ligament must be divided exactly over the tip of the spinous processes, and the sides of the processes must be denuded subperiosteally as this route leads through a relatively avascular field otherwise, one will encounter the arterial supply to the muscles. This fact is illustrated in Wagoner's article from which Fig. 130 was taken. Loss of blood from this incision may be further minimized by the use of the electrocautery and a suction apparatus.

The spinous processes should be exposed from below upward since the fibers of the majority of the muscles extend in this direction. The muscles may thus be stripped from the spinous processes in the acute angle between their insertions and the bone. If the reverse method of exposure is attempted, the knife blade will tend to follow the direction of the fibers into the muscle resulting in division of the arteries and hemorrhage.

TEMPOROMANDIBULAR JOINT

Technic.—An incision one and one-fourth inches in length is made along the zygomatic arch to one-fourth inch anterior to the tragus, from this point, the incision may be extended downward one half inch, upward a distance of one-half to one inch (Murphy) or gently curved upward posteriorly over the base of the pinna of the ear (Burdick).

MacAusland has modified the L incision beginning one inch in front of the ear and one half inch above the zygoma curving downward over the joint, and terminating one inch forward on the ramus of the mandible (Fig. 777). In developing the deeper portions of these incisions, the facial nerve and the superficial temporal and transverse facial arteries must be avoided. The superficial and deep fasciae are divided to the zygomatic arch along the horizontal limb of the incision. The temporomandibular ligament is incised along its attachment to the zygomatic process and the triangular flap of tissue thus exposed, including a portion of the parotid gland, is reflected downward

and forward, bringing the temporomandibular joint into view. Before exposure of the temporomandibular joint the patient should be forewarned of the possibility of injury to the facial nerves. Following the use of the above incision there is usually temporary and occasional permanent weakness or paralysis of the frontalis muscle, which prevents the patient from wrinkling the forehead. The function of the muscles of the eyelids may also be temporarily impaired. In our experience, however, the only permanent weakness or paralysis which has been noted following this procedure has been limited to the frontalis muscle. Weakness of the frontalis muscle is not distressing; the patient rarely complains of inability to wrinkle the forehead. Care should also be taken to avoid incision of any portion of the parotid gland; damage to the glandular structure may result in a salivary fistula.

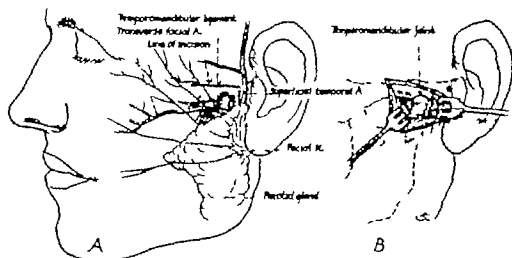

Fig. 131.—A, L-incision for exposure of temporomandibular joint. B, Temporomandibular ligament divided and reflected downward and forward.

STERNOCLAVICULAR JOINT

Technic.—An incision is made along the medial one and one-half inches of the clavicle and extended over the sternoclavicular joint to the midpoint of the sternum. The fascia and periosteum are incised, and the origins of the sternocleidomastoid and pectoralis major muscles are reflected subperiosteally, the former upward the latter downward, thus exposing the sternoclavicular joint. In extensive operations wherein the under surface of the joint is to be exposed, care must be taken to avoid puncture of the pleura or damage to the internal mammary artery.

SHOULDER

Anteromedial Approach

Technic (James E. Thompson, and Henry).—This incision begins over the anterior portion of the acromioclavicular joint, passes medially along the anterior margin of the outer one-third of the clavicle, then turns downward, following the anterior margin of the deltoid muscle to a point two-thirds the distance between its origin and insertion. Or a curved incision may be made through the skin and subcutaneous tissue, extending over the outer third of the clavicle to the tip of the acromion, then downward to a point one and

one-half inches above the insertion of the deltoid. The latter is preferable as the sharp corner (Fig 132) may result in moderate necrosis of the skin margin at the apex of the triangular flap. The medial edge of the wound is reflected to expose the anterior margin of the deltoid and its origin from the clavicle. The interval between the deltoid and pectoralis major muscles is located and the medial border of the deltoid is isolated and retracted. The cephalic vein which lies in the interval between the muscles, should be protected during this procedure. The origin of this muscle is then detached from the clavicle either by severance near the bone by subperiosteal elevation or by removal of a portion of the bone intact with its deltoid origin. The first is preferred, a sufficient amount of soft tissue being left attached to the clavicle to allow resuture of the reflected deltoid to its point of origin when the wound is closed. The anterior portion of the deltoid muscle is now reflected laterally, bringing into view the structures about the coracoid process and the anterior portion of the capsule of the joint.

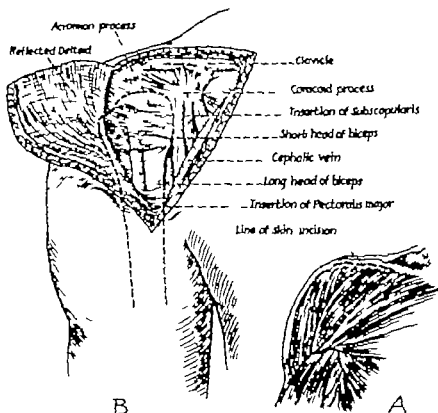

Fig. 132.—Anteromedial approach to shoulder joint. A Vertical arm of incision lies over interval between deltoid and pectoralis major muscles. B Deltoid muscle detached from clavicular origin and retracted laterally exposing anterior aspect of joint.

The above approach affords adequate exposure of the anterior portion of the joint. If a wider field is needed the incision may be extended as suggested by Cubbins.

Technic (Cubbins et al.)—The anterior limb of the Cubbins exposure is similar to the anteromedial incision described above. The skin incision is extended around the lateral end of the acromion process and medially along the lateral half of the spine and the scapula. The origin of the deltoid muscle is further detached from the acromion and from that portion of the spine of the scapula which is exposed by the skin incision. The deltoid is then reflected down

ward and laterally thus revealing the anterior superior and posterior portions of the capsule of the joint. Access to the joint anteriorly or posteriorly may be obtained by a corresponding incision of the capsule, or the articular surface of both humerus and glenoid may be inspected by a continuous incision of the capsule from the anterior aspect of the joint, upward over the head of the humerus, and downward behind the head. In the latter event care should be taken to avoid severance of the tendon of the long head of the biceps muscle. At no point throughout the incision are the fibers of the deltoid divided further the axillary nerve, which supplies the deltoid is undisturbed.

Any part of this incision may be used for operations on limited regions about the shoulder joint. For example, Roberts utilized that portion which exposes the acromioclavicular joint and coracoid process for repair of ruptured ligaments associated with dislocation of the acromioclavicular joint.

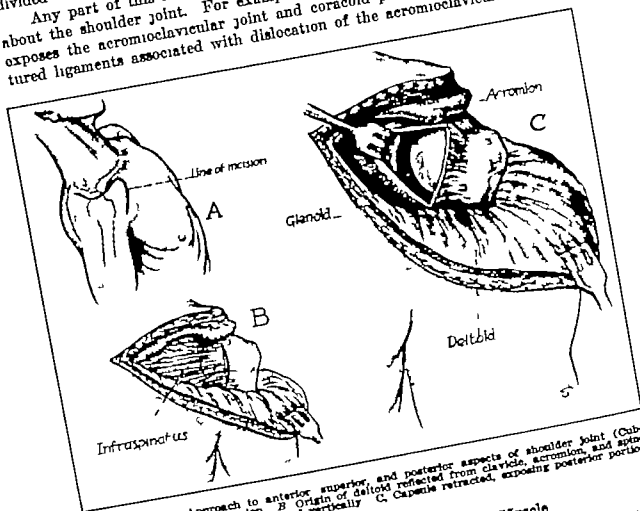

Fig. 122.—Approach to anterior superior, and posterior aspects of shoulder joint (Cobbins et al.) A, Skin incision. B, Origin of deltoid reflected from clavicle, acromion, and spine of scapula. posterior capsule incised vertically. C, Capsule retracted, exposing posterior portion of glenoid and humerus.

Anterior Approach Through the Deltoid Muscle

This approach is employed for operations upon the muscles attached to the greater tuberosity of the humerus and for access to the subdeltoid bursa.

Technic.—Beginning at the acromioclavicular joint, the incision is carried downward for a distance of approximately two inches over the inner third of the deltoid muscle. The fibers of this structure are divided exposing the greater tuberosity and the upper portion of the shaft of the humerus. Unless unavoidable, the deltoid muscle should not be split more than $1\frac{1}{4}$ inches from its origin, as further longitudinal splitting of the muscle will tend to paralyze that portion

which lies anterior to the incision. If further splitting is necessary, one should take care to protect the major branches of the axillary nerve. By internal rotation of the humerus and flexion of the elbow to 90 degrees, the bicipital groove is exposed and the greater tuberosity, with the insertions of the supraspinatus, the infraspinatus, and the teres minor tendons is readily accessible. External rotation of the humerus brings into view the lesser tuberosity with the insertion of the subscapularis tendon. For a more extensive operative field, the deltoid may be stripped from its attachment to the acromion and clavicle. The upper inch of the shaft may be exposed by continuing dissection down to the bone though care should be taken to isolate and retract the anterior circumflex humeral vessels and the anterior branch of the axillary nerve.

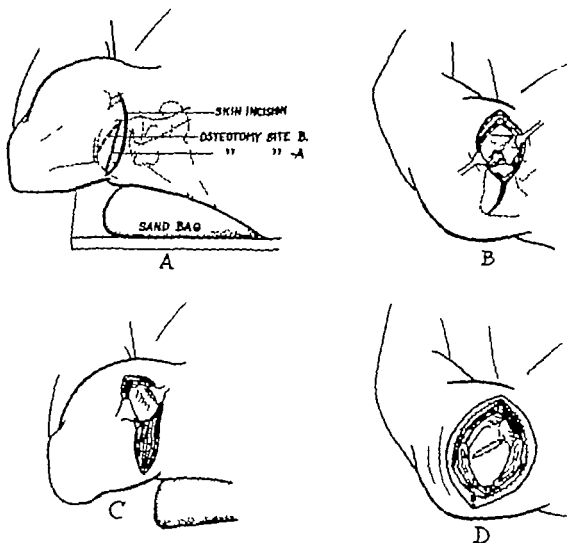

FIG. 134.—Transacromial approach to shoulder joint. A Skin incision. B Fibers of deltoid separated. C Osteotomy of acromion. D Line of incision through coracohumeral ligament. Detached segment of acromion is usually discarded. (From McLaughlin, Harrison L. *J Bone & Joint Surg* 26: 31, 1944.)

Transacromial Approach

The transacromial approach is derived from the Codman saber-cut approach and the Hoehner posterior approach to the shoulder.

Technic (McLaughlin).—The skin is incised along the "suspender line" just lateral to the acromioclavicular joint extending from the posterior aspect of the acromion to a point 3 to 5 cm below the anterior edge of the acromion,

The anterior distal limb of the incision is deepened through the deltoid muscle the latter is detached from the acromion process and the coraco-acromial ligament is divided. When complete exposure of the joint is necessary, the acromion is divided through site A and removed (Fig 134), for repair of the cuff, a more oblique osteotomy (site B) provides adequate exposure and a better cosmetic result.

A view of the joint is provided by dividing any of the cuff tendons in the line of their fibers this is best accomplished by an incision between the subscapularis and supraspinatus tendons, viz., through the coracohumeral ligament.

Closure of the cuff is accomplished by side-to-side suture. The stump of the acromion is beveled, and the edge of the deltoid is sutured to the fascia on the remnant of the acromion.

This is an excellent approach for surgery of the musculotendinous cuff and fracture-dislocations of the shoulder.

Saber-Cut Approach

The saber-cut approach was probably so named because of its similarity to saber wounds, which formerly were encountered in military surgery. The subsequent technique is essentially that described by Codman.

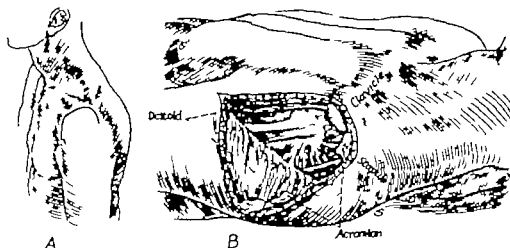

Fig. 135.—Saber-cut incision. A, Skin incision. B, Separation of acromioclavicular joint and division of base of acromion, permitting lateral and posterior reflection of deltoid muscle and acromion process.

Technic.—The incision, which is in the shape of an inverted U is begun three inches below the head of the humerus, carried over the medial third of the deltoid muscle thence above the acromioclavicular joint, and downward over the posterior third of the deltoid muscle, terminating two inches below the level of the acromion. The subcutaneous tissues are divided to the deltoid muscle the fibers of the muscle are separated from above distally the acromioclavicular joint is disarticulated and the acromion process severed from the spine of the scapula by means of a Gigli saw the entire mass is then retracted laterally. Care should be taken to avoid injury to the suprascapular nerve and transverse scapular artery as they wind through the greater scapular notch.

To expose the joint, the capsule is opened across its superior surface. If a broader view is desired, the tendons attached to the greater tuberosity may

be separated at their insertion also, by rotation of the humerus, the insertion of the subscapularis tendon may be detached from the lesser tuberosity.

A disadvantage of this incision, in common with all others which split the deltoid muscle, is the severance of the nerve supply to the muscle anterior to the incision. The axillary nerve which supplies the muscle enters at its posterior margin and passes forward along the deep surface of the deltoid, if the muscle fibers are split too far downward, the main nerve trunk will be severed. Even in incisions which divide the muscle above the main trunk of the nerve, a few fibers anterior to the incision may be deprived of their nerve supply.

Posterior Approach

Similar posterior approaches to the shoulder joint have been described by Kocher, McWhorter, Bennett, Rowe and Lee, Harmon and others.

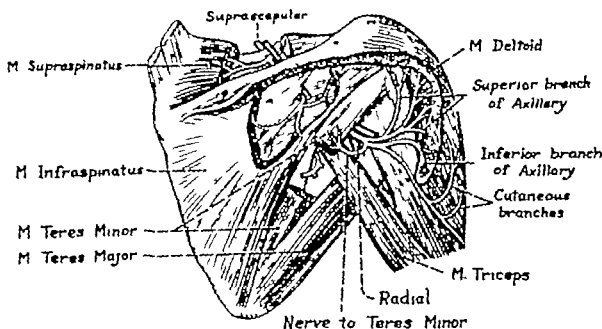

Fig. 136.—Anatomy of the posterior aspect of shoulder joint. (Adapted from Gray's Anatomy of the Human Body Philadelphia, 1938 Lea & Febiger.)

Technic.—The skin incision begins just lateral to the tip of the acromion, passes medially along the outer border of the acromion and continues medially curving slightly downward just below the spine of the scapula, and ending at the base of the spine of the scapula. The skin and fascia are reflected, exposing the origin of the deltoid muscle from the spine of the scapula. That portion of the deltoid which arises from the spine of the scapula is detached from the bone by subperiosteal dissection and is reflected downward and laterally. In reflecting the deltoid, care is taken to avoid injury to the axillary nerve and vessels as they emerge from the quadrangular space and enter the substance of the muscle. As a precaution against injury to this nerve the deltoid is not retracted below the level of the teres minor muscle. Also, one should not enter the infraspinatus muscle, otherwise, the suprascapular nerve may be injured. After reflection of the deltoid muscle the posterior surface of the capsule of the shoulder joint may be exposed by detachment of the upper two-thirds of the infraspinatus tendon near its insertion into the humerus, and reflection of the detached portion of the infraspinatus medially. The posterior surface of the

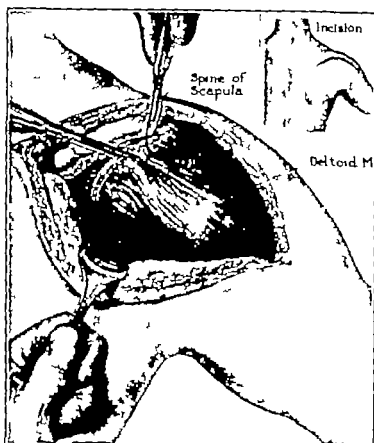

Fig. 137.—Posterior approach to shoulder joint. Deltoid muscle is detached from acromion and spinous process of scapula. Insert shows skin incision. (From Bennett, G. E. *J. A. M. A.* 117: 510, 1941.)

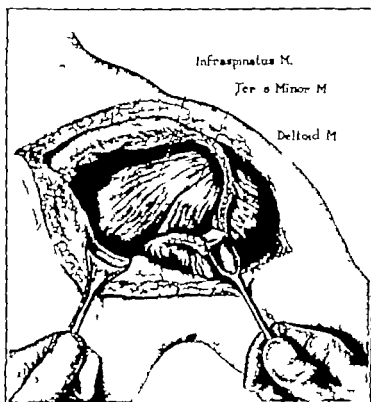

Fig. 138.—Same as Fig. 137. Deltoid muscle retracted to expose interval between infraspinatus and teres minor muscles. (From Bennett, G. E. *J. A. M. A.* 117: 510, 1941.)

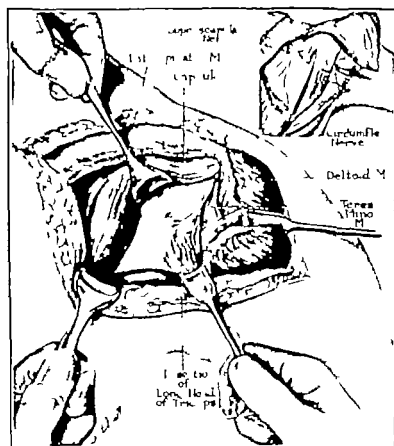

Fig. 139—Same as Fig. 137. Tendons of teres minor and infraspinatus muscles retracted to expose posterior capsule of shoulder joint. Insert shows relation of circumflex nerve and suprascapular nerve to operative field. (From Bennett, G. E.: *J. A. M. A.* 117: 510, 1941.)

shoulder joint may also be exposed by an oblique incision between the *infraspinatus* and *teres minor* muscles. The capsule of the joint may then be opened by either a vertical or a transverse incision, or by a combination of both depending upon the exposure desired. To gain access to the posterior portion of the capsule of the joint, dissection is carried between the *infraspinatus* and *teres minor* muscles. One thus avoids injury to the nerve supply of these muscles, as the *infraspinatus* receives its nerve supply from the *suprascapular* nerve above, while the *teres minor* muscle receives its supply from the *axillary* nerve below (Fig 139)

Approach to Acromioclavicular Joint

Technic (Roberts)—A curved incision is made along the anterior superior margin of the acromion and distal one-fourth of the clavicle. The origin of the *deltoïd* is exposed and severed from the clavicle and anterior margin of the acromion, bringing into view the capsule of the acromioclavicular joint. By retraction of the *deltoïd* downward the *coracoid* also may be exposed.

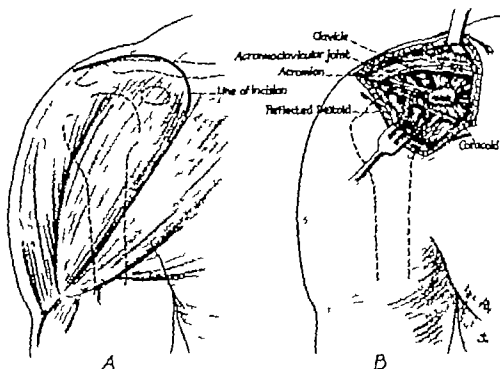

Fig. 146.—Exposure of acromioclavicular joint and coracoid process of scapula. (Roberts) A Skin incision. B *Deltoïd* muscle detached from clavicle and acromion, exposing acromioclavicular joint, and being retracted distally for exposure of coracoid process. (Redrawn from Roberts, Summer M. *Am. J. Surg.* 22: 222, 1924.)

ELBOW

Posterolateral Approach

Campbell employed a posterolateral incision for exposure of the elbow joint, especially for treatment of old posterior dislocations, arthroplasties, fractures of the lower end of the humerus involving the elbow joint, as well as other extensive operations upon the joint

Technic.—The skin incision is begun four inches above the elbow on the posterolateral aspect and continued distally for five inches. Dissection is

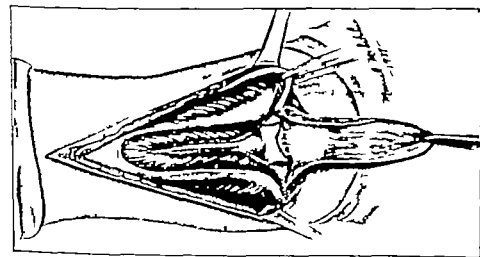

FIG. 141

FIG. 141.—Posterior approach to elbow.
G W J Bone & Joint Surg 21: 78, 1910.

FIG. 142.—Same as FIG. 141.
Elbow joint and lower end of humerus exposed by subperiosteal dissection.

(From Van Gorder & W J Bone & Joint Surg 21: 278, 1910.)

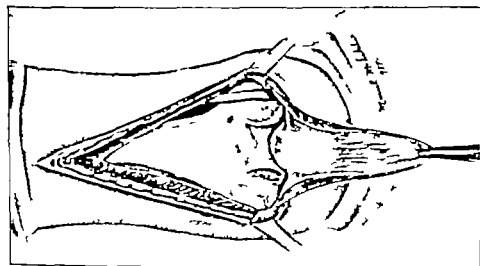

FIG. 142

FIG. 142.—Same as FIG. 141.
Elbow joint and lower end of humerus exposed by subperiosteal dissection.

(From Van Gorder & W J Bone & Joint Surg 21: 278, 1910.)

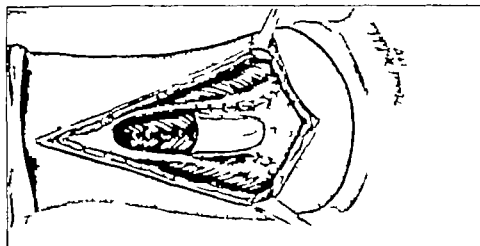

FIG. 143

FIG. 143.—Triceps continuity re-established by layer of deep suture through muscle.

Tongue of triceps aponeurosis sutured into its original position.

(From Van Gorder & W J Bone & Joint Surg 21: 278, 1910.)

OPERATIVE ORTHOPEDICS

carried down through the fascia, exposing the aponeurosis of the triceps muscle to its insertion into the olecranon process of the ulna. In the presence of contracture of the triceps muscle from fixed extension of the elbow the aponeurosis is freed from above downward in a tongue like flap and retracted

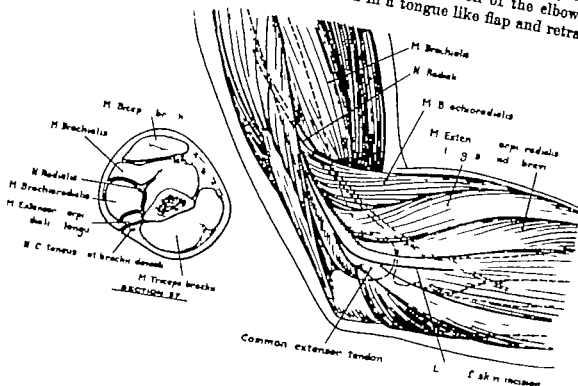

Fig. 144.—Lateral approach to elbow. Cross Section 87 shows relation of surgical dissection to adjacent anatomy at level of proximal portion of incision. Section 88 is through level of arm just above condyles. (Cross sections from Eycleshymer A. C. and Schoemaker D. M. New York, 1930, Appleton-Century-Crofts, Inc.)

distally to its insertion into the olecranon process. The remaining fibers of the muscle are incised to the bone in the midline. If the triceps muscle is not contracted the muscle and aponeurosis may be divided longitudinally in the midline and dissection is continued through the periosteum of the humerus and

through the capsule of the elbow, thence along the external border of the olecranon process. The periosteum, together with the triceps muscle is elevated from the lower extremity of the humerus posteriorly for two inches, exposing the joint. For a more extensive view the subperiosteal stripping may be continued on each side releasing the muscular and capsular attachments to the condyles and exposing the anterior surface. Care must be taken not to injure the ulnar nerve. One should be as conservative as possible in denuding the bone as an excessive amount of subperiosteal dissection may cause serious damage to the blood supply of the bone and subsequent avascular necrosis. The head of the radius is exposed at the distal end of the incision.

In those cases wherein the elbow is fixed in complete extension, the elbow is flexed to 90 degrees following operation. The inverted V shaped portion of the triceps fascia is then used to fill the lower portion of the defect in the triceps tendon while the upper portion is closed by approximation of the two margins of the triceps as shown in Fig. 256.

Lateral Approach

Technic.—The incision begins three to four fingerbreadths* above the lateral epicondyle of the humerus, extends down the lateral surface of the arm to the epicondyle thence down the posterolateral surface of the forearm a distance of two to three fingerbreadths. The tip of the lateral epicondyle is exposed. The interval between the triceps posteriorly and the origin of the extensor carpi radialis longus and brachioradialis anteriorly, is developed from below upward bringing into view the lateral border of the humerus. In the upper angle of the incision one must avoid damage to the radial nerve as it enters the interval between the brachialis and brachioradialis muscles (Fig. 144). With a small osteotome the common origin of the extensor muscles from the lateral epicondyle may be separated from the humerus together with a thin fleck of bone or the common origin may be divided just distal to the medial epicondyle. In either event the common origin is displaced distally revealing the radiohumeral joint. One should be careful to protect the deep branch of the radial nerve as it enters the two planes of the supinator muscle.

The origins of the brachioradialis and extensor carpi radialis longus are elevated subperiosteally and the capsule is divided, exposing the lateral aspect of the elbow joint. In closing the wound, the origin of the extensor muscles is reattached.

This is an ideal approach for fracture of the external condyle of the humerus, as the common extensor origin is attached to the condylar fragment and need not be disturbed.

Lateral J Approach

Technic (Kocher)—This approach begins two inches above the elbow on the lateral supracondylar ridge of the humerus, extends distally along this ridge is continued below the head of the radius a distance of two inches, then curved medially across the posterior surface of the ulna ending at the medial border of the ulna. Dissection is carried down between the triceps posteriorly and the brachioradialis and extensor carpi radialis longus muscles anteriorly,

*Fingerbreadths of patient.

bringing into view the external condyle and the capsule over the lateral surface of the head of the radius. Below the head, the extensor carpi ulnaris and anconeus muscles are separated and the lower fibers of the anconeus are divided in the direction of the curved and transverse portions of the lower end of the skin incision. The periosteum is reflected from the anterior and posterior surfaces of the distal end of the humerus. The entire group of extensor muscles which arises from the external condyle is reflected anteriorly either by subperiosteal dissection or by detachment of the external condyle. The capsule of the joint is incised longitudinally. The anconeus is then reflected subperiosteally from the upper portion of the ulna, permitting dislocation and examination of the joint under direct vision.

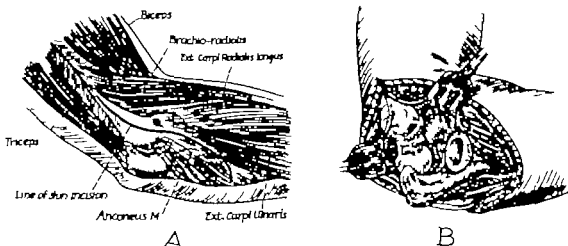

Fig. 145.—Lateral J incision (Kocher). A Relation of skin incision to deep structures. B Exposure of joint after reflection of muscles, incision of joint capsule, and dislocation of elbow.

Medial Approach With Severance of the Internal Epicondyle

This exposure was developed independently by Molesworth and by Campbell. The occasion for both discoveries was an operation for fracture of the internal epicondyle of the humerus. In Campbell's case the fragment had rotated and displaced downward and outward into the joint cavity carrying the attachment of the flexor group of muscles of the forearm and a portion of the internal capsule into the joint. These were interposed between the sigmoid cavity of the ulna and the trochlear surface of the humerus. During the operation it was demonstrated that the radius and ulna could be dislocated outward on the humerus, and that not only could the entire articular surface of the bones be inspected but all portions of the joint as well. Recognizing the advantages of this complete exposure, Campbell on several occasions employed a similar approach to the interior of the joint, for removal of loose bodies or other surgical procedures.

Technic.—With the elbow flexed at 90 degrees, a medial incision is made from two inches below to approximately two inches above the elbow over the tip of the internal epicondyle. The ulnar nerve is isolated in the groove posterior to the condyle dissected free and retracted posteriorly. The soft tissues, with the exception of the common tendinous origin of the flexor muscles of the forearm, are dissected from the epicondyle and with a small osteotome, the epicondyle is detached and reflected downward its tendinous

attachments remain undisturbed. Blunt dissection is next continued downward, reflecting the muscles which originate from the medial condyle. The branches of the median nerve which supply the muscles, entering along their lateral margins, should be protected. The inner aspect of the coronoid process is freed, the capsule incised and the periosteum with the anterior and posterior capsule stripped from the humerus as far as necessary. Care must be taken to avoid injury to the median nerve as it passes over the anterior aspect of the joint. With the external capsule acting as a hinge the joint may now be dislocated outward.

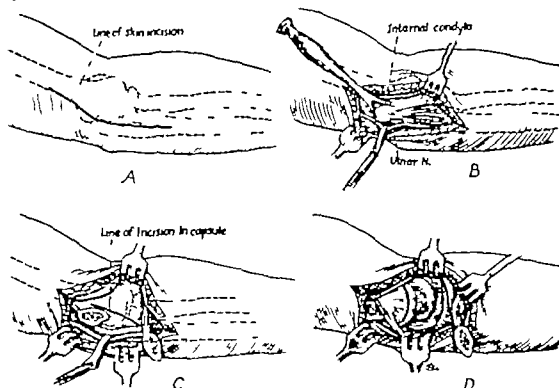

Fig. 146.—Medial approach to elbow joint (Campbell). A Skin incision. B Ulnar nerve retracted posteriorly, internal condyle severed. C Condyle with attached origin of flexor muscles retracted distally, medial capsule incised longitudinally. D Exposure of entire joint after dislocation of elbow.

Medial and Lateral Approaches

Technic.—When extensive exposure is not required incisions of two to three inches in length may be made on either or both sides of the joint, just anterior to the condyles and parallel with the condylar ridges of the humerus. On the medial side the ulnar nerve must be carefully avoided. The capsule is incised from above downward on each side exposing the joint.

Posterior U Approach

A posterior U-approach in which the olecranon is severed, has been described by MacAusland for use in arthroplasty of the elbow.

Technic (MacAusland)—A semicircular incision is begun over the external condyle of the humerus, carried distally two inches, thence upward over the internal condyle. The skin and fascia are dissected up proximally the ulnar nerve being isolated and retracted medially. Following the direction of the skin incision, the subcutaneous structures are divided to the bone. The tip of the olecranon is removed with a saw and retracted proximally together with all soft structures.

tensor pollicis brevis tendons laterally and the radial collateral ligament medially. One must also preserve the superficial branches of the radial nerve which supply the skin over the thumb.

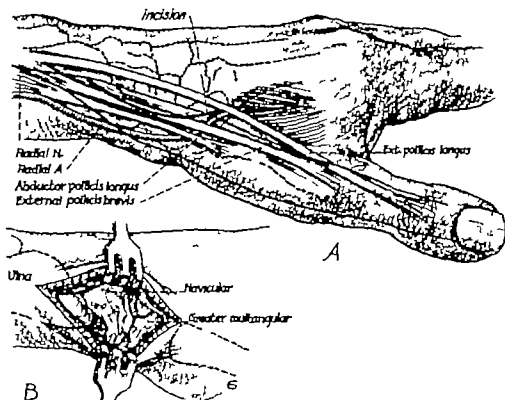

FIG. 149.—Lateral approach to wrist. A Line of skin incision in relation to deep structures. B Exposure of navicular greater multangular and distal end of radius.

Medial Approach

Technic.—The skin incision is made directly over the lower extremity of the ulna and upper extremity of the fifth metacarpal bone. There are no intervening structures except the fasciae. The capsule is opened longitudinally. Care is taken not to injure the intra articular fibrocartilage, which is attached to the styloid process of the ulna.

THE BONES

APPROACHES TO THE OS CALCEO

Medial Approach

Technic.—Beginning at the tendo achillis, this incision is carried along the medial surface of the foot just below the sustentaculum tali to one inch anterior to and one and one-half inches below the medial malleolus. The fat and fascia are divided and the periosteum is incised revealing the calcaneus.

Lateral Approach

Technic.—The lateral incision begins on the lateral margin of the tendo achillis near its insertion and passes forward to a point one and one-half inches below and one inch anterior to the external malleolus. The superficial and

deep fasciae are divided the peroneal tendons isolated, and the periosteum is incised below the tendons and elevated to expose the bone. If necessary and if no infection is present, the tendons may be cut and resutured.

U Approach

Technic.—1 or access to the plantar surface of the calcaneus the above approaches are joined, forming a large 'U' shaped incision about the posterior four fifths of the bone. The flap of skin with the fatty heel pad is retracted from the bone.

Split Heel Approach

The split heel approach is seldom used except for osteomyelitis of the os calcis.

Technic (Gaenslen).—The patient should lie in the prone position and a support should be placed under the ankle. The incision is begun on the plantar surface of the foot opposite the tuberosity at the base of the fifth metatarsal bone on a line bisecting the heel and middle toe and is carried over the heel, splitting the lower end of the tendo achillis one to one and one half inches. The plantar aponeurosis is incised between the abductor muscle of the small toe and the short flexor group to all the toes. The lateral plantar artery and nerve may be seen in the distal angle of the wound these should be retracted medially. Fibers of the quadratus plantae muscle are exposed and split longitudinally with the long plantar ligament. With a broad chisel, the calcaneus is divided from behind forward. Retraction of the two halves gives a full view of the interior of the bone. By further retraction, access to the subastragalar joint is obtained. The plantar scar is so deeply situated after healing that the tissues on each side form two thick cushions, well adapted to weight bearing without pain.

Kocher Approach

This procedure is suitable for complete excision of the calcaneus.

Technic.—The skin over the medial border of the tendo achillis is incised from three inches above the tuberosity of the calcaneus to the lower posterior portion of the tuberosity. The incision is then continued transversely around the posterior aspect of the calcaneus, thence forward along the lateral surface of the foot to the tuberosity of the fifth metatarsal bone. The tendo achillis is severed at its insertion and dissection is carried down to the bone. To reach the superior surface, all tissues beneath the severed tendo achillis are freed. The calcaneus may then be enucleated with or without its periosteal attachments. (See Fig 118.)

APPROACH TO THE TIBIA

The tibia is a superficial bone, and is easily exposed throughout without fear of damage to any structure.

Technic.—A curved incision may be made on either side of the anterior border. The skin is reflected and the periosteum incised and elevated over the desired area. Stripping of the periosteum should be restricted to the minimum requirement as regeneration of the bone is materially influenced by the circulation which comes through this source.

APPROACH TO THE FIBULA

Posterolateral Approach

Technic (Henry).—The skin is incised along the posterior margin of the fibula from five inches above the lateral malleolus, to the posterior margin of the head of the fibula, thence upward along the posterior aspect of the biceps tendon a distance of four inches. The superficial and deep fasciae are divided. The common peroneal nerve is isolated along the posteromedial aspect of the biceps tendon in the upper portion of the wound, and is freed downward to its entrance into the peroneus longus muscle. With the knife blade pointed

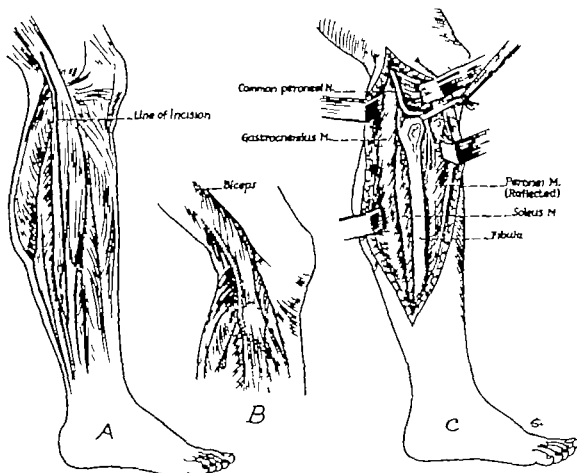

Fig. 150.—Posterolateral approach to fibula (Henry) *A* Skin incision. *B* Course and relationship of common peroneal nerve. *C*, Origin of peroneus longus muscle proximal to peroneal nerve divided and reflected anteriorly; nerve retracted proximal and anterior to head of fibula; shaft of fibula exposed by development of plane between soleus and peroneal muscles.

upward and anteriorly that portion of the peroneus longus muscle which arises from the lateral surface of the head of the fibula above the common peroneal nerve is detached. The nerve may then be retracted over the head of the fibula. The fascial plane between the soleus muscle posteriorly and the peronei anteriorly is located and dissection is carried downward along this plane to the fibula. The bone is exposed by retraction of the peronei anteriorly and incision of the periosteum. In retracting these muscles, one must avoid injury to the branches of the common peroneal nerve which lie on the deep surface of the peroneal muscles and are in close contact with the neck of the fibula and upper two inches of the shaft.

The lower one-fourth of the fibula is subcutaneous on its lateral aspect and may be exposed by a longitudinal incision through the skin, fascia, and periosteum

APPROACHES TO THE FEMUR

Anterolateral Approach

This approach affords access to the middle third of the femur

Technic (Thompson)—The skin is incised over the middle third of the femur in a line between the anterior superior iliac spine and lateral margin of the patella. The superficial and deep fasciae are incised and the rectus femoris and vastus lateralis muscles are separated along their intermuscular septum. The vastus intermedius muscle, which is thus brought into view, is divided in the line of its fibers down to the femur. The anterolateral aspect of the femur may then be exposed by subperiosteal reflection of the incised vastus intermedius muscle.

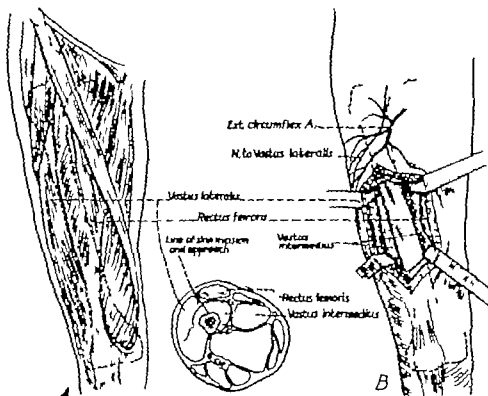

FIG. 151.—Anterolateral approach to femur. *A*, Skin incision. *B*, Femur exposed by separation of rectus femoris and vastus lateralis muscles and division of vastus intermedius muscle. (Cross section from Eycleshymer A. C. and Behrman D. M., New York, 1911; D. Appleton & Co.)

Henry exposes the entire shaft of the femur by prolonging this incision proximally and distally. The procedure is not recommended for operations on the proximal third of the femur, since exposure of the bone in this area is difficult without injury to the external circumflex artery and the nerve to the vastus lateralis muscle. Distally the incision may be prolonged to within five or six inches of the knee joint at this point, however, the insertion of the vastus lateralis muscle into the quadriceps tendon is encountered. Further in attempting to expose the lower five or six inches of the femur one is likely to penetrate the suprapatellar pouch.

Lateral Approach

Technic.—An incision of the desired length is made over the lateral aspect of the thigh along a line extending from the greater trochanter to the external condyle of the femur. The superficial and deep fasciae are incised. The vastus lateralis and vastus intermedius muscles are divided in the direction of their fibers and the periosteum is opened and reflected for the proper distance. A branch of the external circumflex artery is encountered in attempting to reach the upper fourth of the femur and the lateral superior genicular artery is encountered in an approach to the lower fourth; these may be clamped, divided, and ligated without harm.

Anatomically exposure of the entire shaft of the femur is possible through this approach. Since surgical shock may accompany such a procedure, the incision is recommended only for less extensive operations upon the bone.

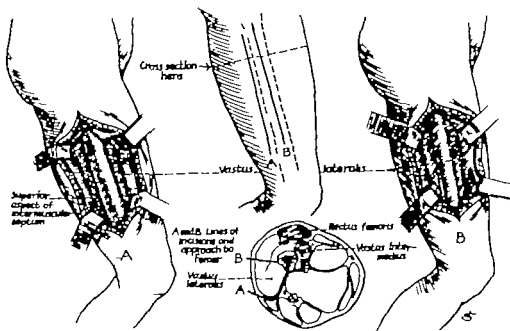

Fig. 152.—Posterolateral and lateral approaches to middle third of femur. A, Posterolateral exposure along lateral intermuscular septum. B, Lateral exposure after incision of vastus lateralis muscle. Insert shows cross sections of skin incisions and line of approach in A and B. (Cross section from Fyfe-Hyams, A. C., and Schoemaker, D. M., New York, 1911, D. Appleton & Co.)

Posterolateral Approach

Access to the entire shaft of the femur may be obtained by an incision on the posterolateral aspect of the thigh.

Technic.—The patient is turned slightly on the unaffected side. The incision is made from the base of the trochanter distally to the external condyle, and the superficial fascia and fascia lata are incised along the anterior border of the iliotibial band, bringing into view the posterior portion of the vastus lateralis muscle. This structure is retracted anteriorly and dissection is continued down to the bone along the anterior surface of the lateral intermuscular septum which is attached to the linea aspera. By retraction of the deep structures anteriorly the periosteum may be split in the line of the incision. With a periosteal elevator the attachment of the vastus intermedius muscle is stripped free as far as necessary.

A disadvantage of this incision lies in the fact that the vastus lateralis muscle is difficult to retract in muscular patients, further, a number of terminal branches from the perforating artery are divided as they pass laterally into the vastus lateralis muscle

Posterior Approach to the Femur

Technic (Bosworth)—With the patient in the prone position the skin and deep fascia are incised longitudinally in the center of the posterior aspect of the thigh from just below the gluteal crest to the upper margin of the popliteal space. The long head of the biceps femoris muscle is used as a guide to this approach. By blunt dissection with the index finger, the posterior surface of the femur may be palpated at the middle of the thigh. The middle three-fifths of the linea aspera which is covered by the attachment of the vastus medialis and lateralis muscles, may be exposed by retraction with the fingers. To expose the upper portion of the middle three-fifths of the femur, the blunt dissection is carried along the lateral border of the long head of the biceps, developing the fascial plane between the long head of the biceps and the vastus lateralis muscle, and the long head of the biceps is reflected medially (Fig 153). To expose the lower portion of the middle three-fifths of the femur dissection is carried out along the medial surface of the long head of the biceps, developing the fascial plane between the long head of the biceps and the semitendinosus, and the long head of the biceps and the sciatic nerve are retracted laterally (Fig 155). If exposure of the entire middle three-fifths of the femur is desired blunt dissection to the linea aspera is carried lateral to the long head of the biceps the latter muscle is divided in the lower portion of the wound and together with the sciatic nerve, is displaced medially (Fig 154). The nerve supply to the short head of the biceps crosses the exposure near its center this branch of the sciatic nerve may be saved or divided, depending upon the requirements of the incision, as it does not comprise the entire nerve supply of the short head of the biceps. After exposure of the linea aspera the muscle attachments are freed by sharp dissection and the femur is exposed by subperiosteal dissection.

Bosworth points out that the middle three-fifths of the femur should *never* be exposed by the lateral retraction of the long head of the biceps and the sciatic nerve as this procedure subjects the sciatic nerve to unnecessary danger. When the lower end of the long head of the biceps is divided, sutures should be placed in the distal fragment of the muscle before the division is carried out. This facilitates suture of the muscle in closure of the wound. The long head of the biceps having been sutured in place, the wound is closed by suture of the skin alone, as the other structures fall into position.

In developing this approach the surgeon must keep in mind the ever present possibility of danger to the sciatic nerve rough handling and prolonged or strenuous retraction may cause distressing postoperative symptoms, or possibly permanent disability in the leg.

Lateral Approach to the Posterior Surface of the Femur in the Popliteal Space

Technic (Henry)—With the knee slightly flexed the skin and superficial fascia are incised for a distance of six inches along the posterior edge of the

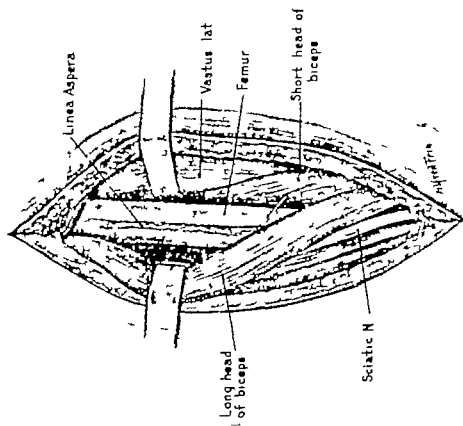

Fig. 133.

Fig. 133.—Howarth posterior approach to femur. No skin incision, see Fig. 134. Exposure of proximal portion of middle three-fifths of femur obtained by medial retraction of long head of biceps. (From Boeswirth, D. M., J. Bone & Joint Surg. 35, 687, 1944.)

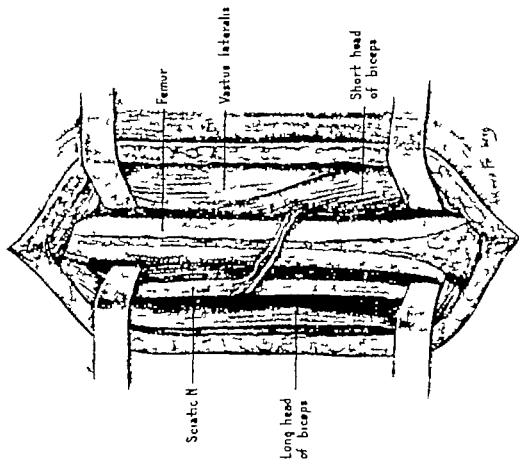

Fig. 134.

Fig. 134.—Same as Fig. 133. For complete exposure of middle three-fifths of femur posteriorly by Howarth approach, lower attachment of long head of biceps must be divided and retracted medially together with sciatic nerve. (From Howarth, D. M., J. Bone & Joint Surg. 35, 687, 1944.)

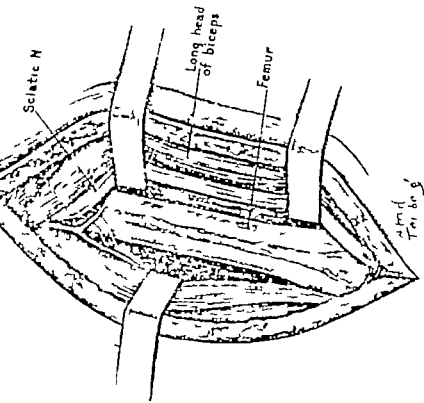

FIG. 153.

(From Bosworth, D. M. J. Bone & Joint Surg. 29: 687 1946.)

FIG. 154.—Same as FIG. 153. The sciatic nerve will be exposed to injury if entire middle three-fifths of femur is exposed by lateral retraction of biceps. This should never be done.

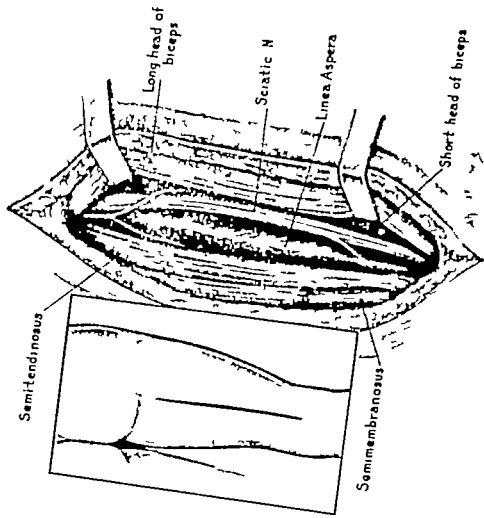

FIG. 154.

(From Bosworth, D. M. J. Bone & Joint Surg. 29: 687 1946.)

FIG. 155.—Same as FIG. 153. Distal portion of middle three-fifths of femur is exposed by lateral retraction of long head of biceps and sciatic nerve. biceps. This should never be done.

iliotibial band, following the angle of the knee to the head of the fibula. The deep fascia is divided immediately behind the iliotibial band. Just above the condyle the attachment of the short head of the biceps is separated from the posterior surface of the lateral intermuscular septum the popliteal space is reached by blunt dissection between these structures. The branches of the perforating vessels are ligated and divided while the popliteal vessels are retracted backward in the posterior wall of the wound. The tibial nerve lies posterior to the popliteal vessels, and the common peroneal nerve follows the medial edge of the biceps. The surface of the femur is exposed by incision and elevation of the periosteum.

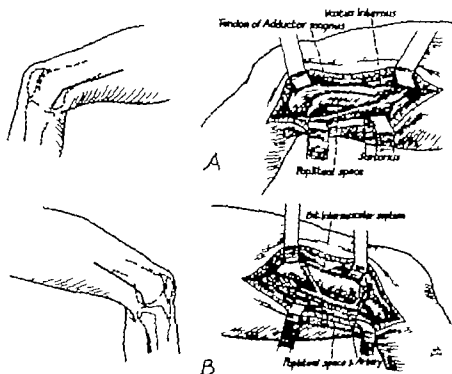

FIG. 187.—Approaches to lower one-fourth of femur (Henry). A Medial incision. B Lateral incision.

Medial Approach to the Posterior Surface of the Femur in the Popliteal Space

Technic (Henry)—Beginning six inches above the adductor tubercle, an incision is made along the adductor tendon, thence distally following the angle of the knee to two inches below the adductor tubercle. In the lower portion of the incision, dissection is carried posteriorly to the anterior edge of the sartorius muscle just proximal to the level of the adductor tubercle. The deep fascia over this muscle is freed upward with care to avoid puncture of the synovial membrane, which is subjacent to the joint is flexed. Following this procedure, the tendon of the adductor magnus is freed from the sartorius muscle when the incision is properly made. The tibial nerve is protected the great vessels are retracted. The large vessels are retracted. The muscles are retracted. The bone is exposed.

magnus tendon and a part of the vastus medialis muscle are retracted anteriorly giving access to the bone. The tibial and common peroneal nerves are not encountered as they lie lateral and posterior to the line of incision.

Lateral Approach to the Upper Portion of the Femur and Trochanteric Region

Technic—The incision begins about two inches above and anterior to the greater trochanter curves downward and posteriorly over the posterolateral

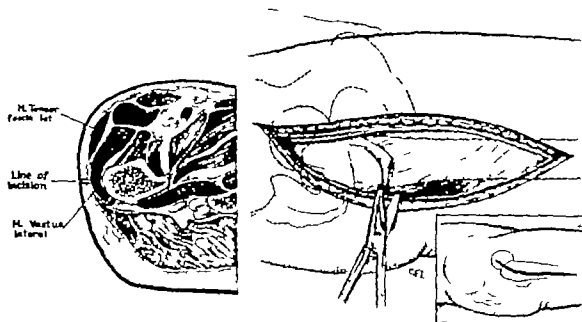

Fig. 158.—Lateral approach to upper portion of femur and trochanteric region. Insert shows line of incision. Vastus lateralis muscle incised transversely just distal to trochanter and separated longitudinally from posterolateral surface of femur one-fourth inch from linea aspera. Cross section shows line of approach at level of lesser trochanter. Cross section drawn from Eycleshymer A. C. and Schoemaker D. M. New York, 1930 Appleton-Century-Crofts, Inc.)

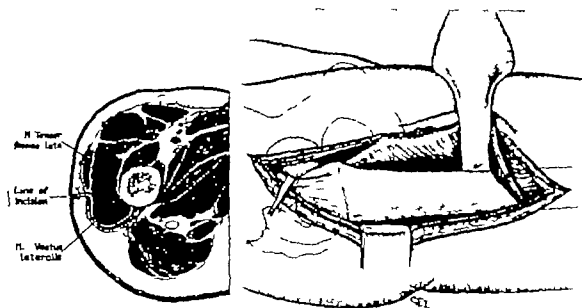

Fig. 159.—Same as Fig. 158. Exposure completed by subperiosteal dissection of vastus lateralis from femur. Cross section of approach at level of distal limb of incision. The hip may be exposed by continuing proximal limb of approach into a Watson-Jones incision. (Cross section drawn from Eycleshymer A. C. and Schoemaker D. M. New York, 1930 Appleton-Century-Crofts, Inc.)

aspect of the trochanter and thence down the lateral surface of the thigh, parallel with the femur for a distance of four inches or more depending upon the amount of femur to be exposed. The dissection is extended in the line of the incision down to the fascia lata. In the lower portion of the wound, the fascia is incised with a scalpel, then split upward with scissors. In the upper portion of the wound the fascia is divided just posterior to the tensor fasciae femoris muscle thus avoiding splitting of this muscle. Retraction brings into view the vastus lateralis muscle and its origin from the inferior border of the greater trochanter. The origin of the muscle is divided transversely along this border down to the posterolateral surface of the femur. Beginning on its posterolateral surface, $\frac{1}{4}$ to $\frac{3}{8}$ inch from its attachment to the linea aspera, the vastus lateralis is now divided with scissors. The muscle is thus divided in its thin portion rather than in its thick portion, as is the case in a direct lateral muscle splitting approach (cross-section Fig 158). Not more than $\frac{1}{4}$ inch of the muscle is sectioned at one time. The body of the vastus is kept retracted anteriorly, by this means, if one of the perforating arteries is divided it may be clamped before becoming loose enough to retract beyond the linea aspera. After division along the femur for the required distance, the muscle is elevated with a periosteal elevator exposing the lateral and anterolateral surfaces of the femoral shaft.

The intertrochanteric line, together with the anterior surface of the femur just below this line is exposed by further subperiosteal elevation of the upper portion of the vastus lateralis and intermedius muscles. The base of the femoral neck may be exposed by division of the capsule of the hip joint at its attachment to the intertrochanteric line. If a wider exposure is desired, the lower portion of the gluteus minimus may be elevated from its insertion into the trochanter.

In closure the vastus lateralis muscle falls over the lateral surface of the femur and is sutured to the portion of this muscle which was left attached to the femur just lateral to the linea aspera. The fascia lata is then sutured and the remainder of the wound closed in routine manner.

This is an excellent approach for reduction and internal fixation of trochanteric fractures, or for subtrochanteric osteotomies under direct vision.

APPROACH TO THE ILIUM

Technic.—The skin is incised along the crest of the ilium from the anterior superior spine to the posterior superior spine. The attachments of the gluteal muscles are reflected subperiosteally from above downward to the superior rim of the acetabulum, bringing into view the outer surface of the ilium. The attachments of the abdominal muscles are next reflected subperiosteally from the crest of the ilium and the iliacus muscle is similarly removed from the inner surface of the ilium. The structures attached to the anterior superior iliac spine and anterior border of the ilium are also divided at their origins. Thus, the greater part of the ilium may be completely denuded.

In this procedure, a nutrient artery on the external surface of the ilium two inches below the crest and near the juncture of the anterior and middle

thirds is severed. Since ligation is impossible the bleeding usually is controlled by the point of a small hemostat. Rarely the use of bone wax may be required to control the hemorrhage.

APPROACH TO THE ISCHIIUM

Technic (Milch) —See Chapter XIX

APPROACH TO THE HUMERUS

Anterolateral Approach

Technic (James E. Thompson, and Henry) —An incision is made in line with the medial border of the deltoid muscle from a point midway between its origin and insertion, downward to the level of the insertion, thence along the lateral border of the biceps muscle to within three inches of the elbow joint. The superficial and deep fasciae are divided. Care should be taken to

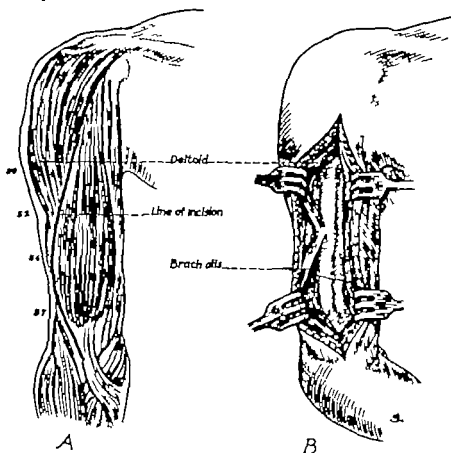

FIG. 160.—Anterolateral approach to shaft of humerus. A, Skin incision. B, Deltoid and biceps muscles retracted, brachialis muscle incised longitudinally exposing shaft.

preserve the cephalic vein, which approximately parallels the incision. In the upper portion of the wound the deltoid muscle is retracted laterally and the biceps medially revealing the shaft of the humerus. Distal to the insertion of the deltoid the brachialis muscle is exposed, split longitudinally to the bone, and displaced subperiosteally the lateral half to the outer side and the medial half to the inner side. This is more easily accomplished by flexion of the elbow to 90 degrees, which relaxes the tendon of the brachialis. The radial nerve as it winds about the shaft of the humerus is protected by the lateral half of the brachialis muscle.

If desired this incision may be prolonged to within two inches of the condyles of the humerus without entering the elbow joint. For further exposure of the proximal portion of the shaft, the incision may be extended upward, as in the anteromedial approach to the shoulder joint.

The advantages of this approach are (1) the brachialis muscle usually receives its nerve supply from both the musculocutaneous and radial nerves and may therefore be divided without causing paralysis of its fibers (2) the radial nerve is protected by the lateral half of the brachialis muscle

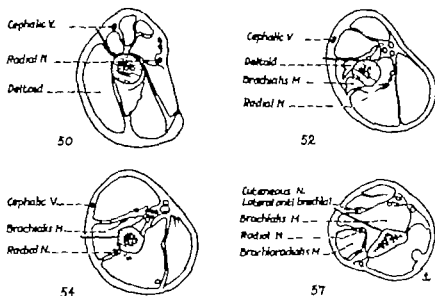

Fig. 161.—Cross sections at various levels on arm (see Fig. 153) showing method of approach through deep structures, to avoid injury to radial nerve. (Redrawn from Eycleshymer Albert C., and Schoemaker Daniel M. New York and London, 1911 D. Appleton & Co.)

Approach to Upper and Middle Thirds of the Posterior Surface of the Radius

The upper third of the radius is covered by the supinator muscle through which the deep branch of the radial nerve passes. Because of these anatomic conditions, exposure of the upper third of the radius is extremely difficult in doing so one must constantly keep in mind the relation of the nerve to the supinator muscle and radius, exercising care to protect the nerve from undue trauma by retraction.

Technic (Thompson)—The incision extends over the upper and middle thirds of the forearm along a line drawn from the center of the dorsum of the wrist to a point one-half inch anterior to the external epicondyle of the humerus this is approximately in a straight line when the wrist is in pronation. The lateral (radial) border of the extensor digitorum communis tendon is exposed in the lower portion of the incision. The interval is developed between the common extensor tendon to the fingers and the extensor carpi radialis brevis, and these structures are retracted toward the ulnar and radial sides respectively. The abductor pollicis longus muscle may then be seen and retracted distally and to the ulnar side to expose a portion of the posterior surface of the radius. Dissection is next continued upward between the extensor digitorum communis and extensor carpi radialis brevis and longus muscles to the lateral epicondyle of the humerus. The extensor digitorum

communis is reflected medially revealing the supinator muscles, or, if a better view is desired the extensor digitorum communis is detached at its origin on the external epicondyle and further retracted medially. The area of the bone covered by the supinator muscle may be exposed by dividing the muscle fibers until the deep branch of the radial nerve is seen. The nerve is carefully retracted. Or the muscle may be freed from the bone subperiosteally and retracted either proximally or distally, this is the better procedure if sufficient exposure can be obtained.

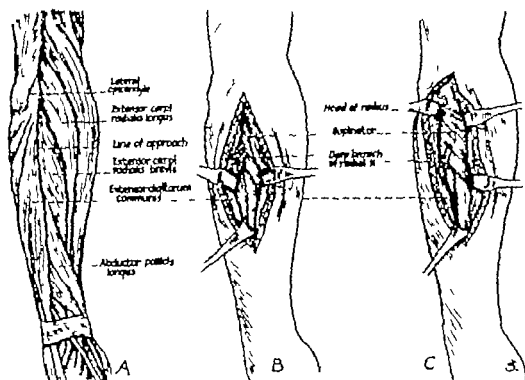

Fig. 162.—Approach to upper and middle thirds of posterior surface of radius (Thompson). A. Skin incision. B and C. Exposure of middle third of radius after retraction of muscles. Note relation of supinator muscle and deep branch of radial nerve to upper third of radius.

Approach to the Head of the Radius

The head and neck of the radius may be safely exposed by a posterolateral longitudinal incision.

Technic.—An oblique incision is begun over the posterior surface of the lateral condyle of the humerus and continued obliquely downward and medially to a point over the posterior border of the ulna approximately three finger breadths below the tip of the olecranon. The subcutaneous tissue and deep fascia are divided along the line of the incision, and the fascial plane between the extensor carpi ulnaris muscle and the anconeus is developed. This plane may be more easily found in the lower portion of the incision than in the upper portion where the two muscles blend together at their origin. The anconeus is retracted toward the ulnar side of the wound and the extensor carpi ulnaris muscle is retracted toward the radial side thus exposing the joint capsule in the depth of the upper portion of the wound. At this point fibers of the supinator muscle may be seen crossing at a right angle to the wound near its center and deep (anterior) to the extensor carpi ulnaris muscle. The upper fibers of the supinator muscles are retracted distally. The joint capsule is now

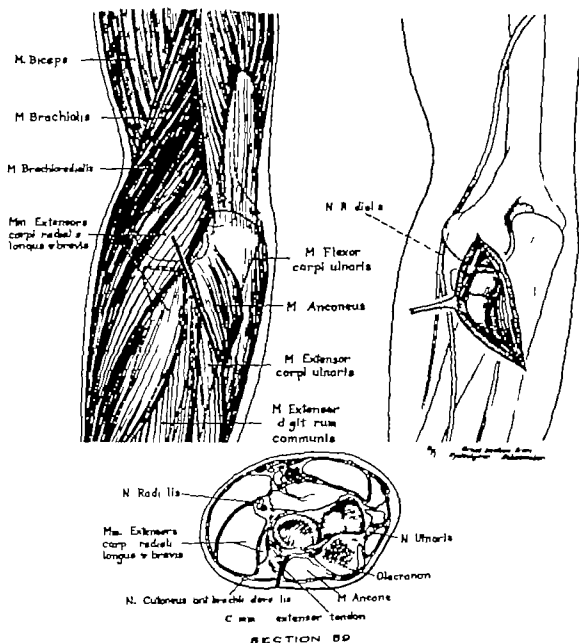

Fig. 163.—Posterolateral approach to head of radius. Cross section shows relation of surgical dissection to adjacent anatomy. (Cross section from Eycleshymer A. C. and Beboemake D. M. New York, 1930 Appleton-Century-Crofts, Inc.)

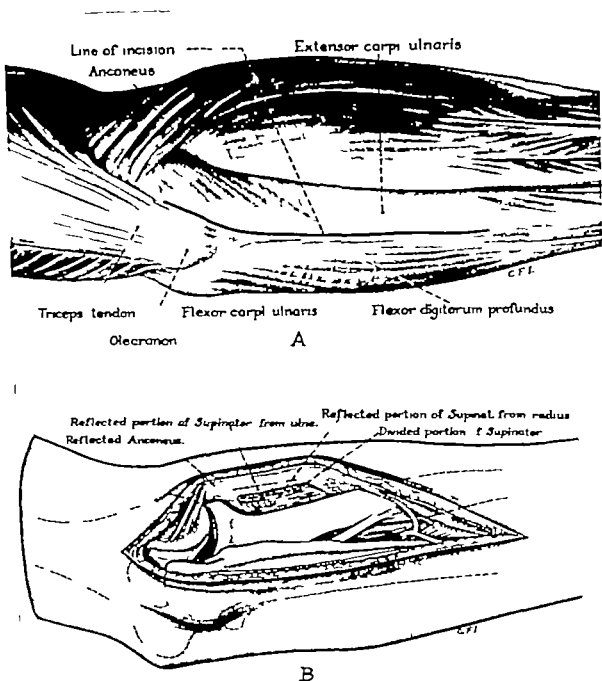

FIG. 164.—Boyd exposure of ulna and proximal third of radius through one incision. A. Skin incised along line of subcutaneous border of ulna. B. Exposure of proximal third of ulna, upper one-fourth of radius, and radiohumeral articulation. (From Boyd, H. B. *Surg. Gynec. & Obst.* 71: 80, 1940.)

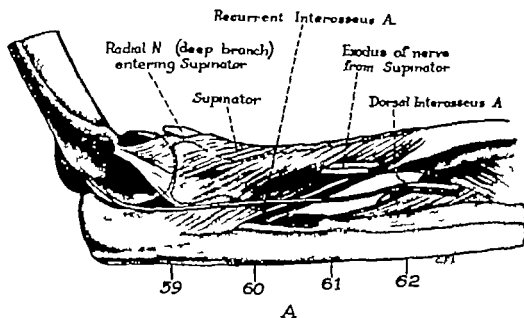

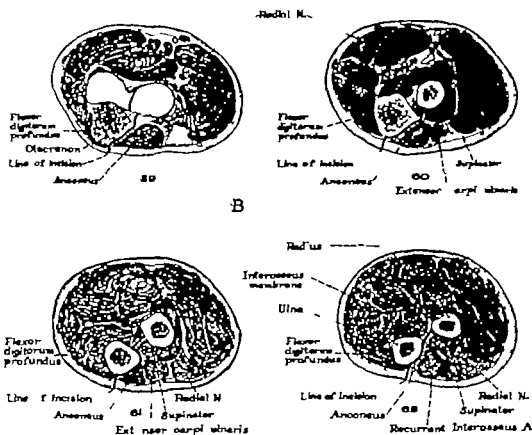

FIG. 162.—Same as Fig. 161. Relation of deep branch of radial nerve to superficial and deep planes of supinator muscle. A Nos. 59, 60, 61 and 62 indicate levels of cross sections illustrated in B. (Cross sections from Cyclohymer A. C., and Schoemaker D. M., New York, 1930 Appleton-Century-Crofts, Inc.)

located in the depth of the wound and incised, exposing the head and neck of the radius (Fig 163). The deep branch of the radial nerve, which lies between the two planes of the supinator muscle is not disturbed.

APPROACH TO THE ULNA

A portion of the posterior surface of the ulna is practically subcutaneous throughout its length. Any desired area of the bone may be approached by incision of the skin, fascia and periosteum along this surface.

Approach to Upper Third of the Ulna and Proximal Fourth of the Radius

Technic (Boyd)—The incision begins at a point about one inch above the elbow joint just lateral to the triceps tendon, thence continues downward over the

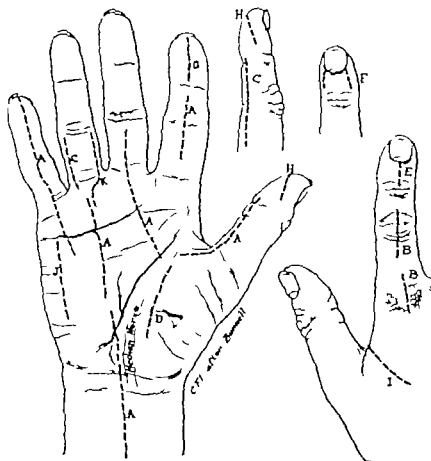

FIG. 166.—(Redrawn and captions quoted from Dunell, Sterling, *J. Bone & Joint Surg.* 14: 27 1932.) "A chart of pernicious or incorrect incisions in the hand, any of which will do harm. A Median longitudinal incisions which cross flexion creases at right angles and result in flexion contractures. These are prevalent but pernicious. B Median incision on dorsum of finger which later leaves a scar that contracts and hinders flexion of the finger. When present, it is impossible to fashion a proper skin flap under which to repair the extensor tendon. C Interlateral incision in finger which is directly over and endangers the vessels and nerve. It is the usual one pictured for draining tendon sheaths, but should instead be mid-lateral. D Incision which thoughtlessly severs the motor thenar nerve and so robs the thumb of the power of opposition. E Median longitudinal incision through matrix will produce a ridged nail. F Incisions for paronychia often pictured, but erroneous, as they do not drain the bottoms of the clefts formed by the borders of the base of the nail which curve strongly forward. G Median longitudinal incision in pulp for drainage of a felon. It will not drain as due to cleavage places the pus progresses in spite of it and points dorsolaterally. Also the scar resulting is in the tactile surface. H Alligator mouth incision wrongly placed too far anteriorly which leaves a scar in the tactile surface. I Incision across a web injures the web which itself has a function of complicated foldings to allow for movements of thumb. J Incision often made for drainage of pus in sheath of tendon to little finger. The tendons, however, converge sharply in palm to pass between the ridge of the trapezium and the unciform process of the unciform bone. K Incision continuous from finger to palm severs nerve, thus rendering half of finger permanently anaesthetic."

lateral side of the tip of the olecranon and along the subcutaneous border of the ulna, ending at the junction of the upper and middle third of this bone. The interval between the ulna on the medial side and the anconeus and extensor carpi ulnaris on the lateral side, is developed. The anconeus is stripped from the bone subperiosteally in the upper portion of the incision the head of the radius may be exposed by reflecting the anconeus laterally. Below the head

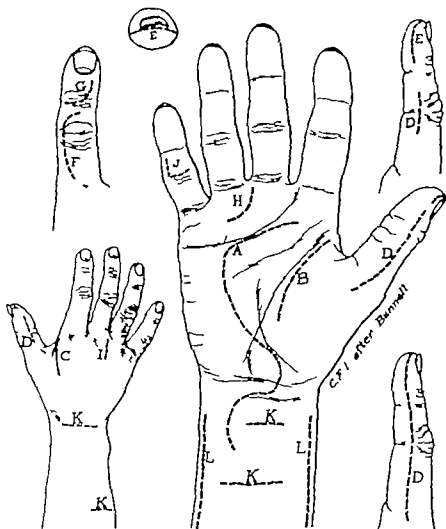

Fig. 167.—(Redrawn and captions quoted from Bunnell, *Sterling J. Bone & Joint Surg.* 16: 27, 1932.) A chart of advisable or correct incisions in the hand which will afford access and will not cause disability. *A* Incision for approach into palm for drainage of middle palmar space. It parallels the flexion crease, except in the immovable part or heel of the hand, at low wide opening by a triangular flap, and can be prolonged so as to separate without severance the branches of the median nerve from those of the ulnar nerve. It may then be extended up through the annular ligament at its ulnar edge and up the forearm, as shown. It crosses the flexion crease in the wrist in a curve so as to avoid resulting in flexion contracture. *B* Incision for draining thenar space. It parallels the thenar crease, must not sever the thenar motor nerve, and must leave pedicle sufficiently wide to nourish area of skin between it and incision for middle palmar space abscess. *C* Incision for part of thenar space dorsal to adductor muscle of thumb. It should be radial to the first interosseous muscle and stop short of cutting the radial artery as it passes through the first dart. *D* Mid-lateral incisions in fingers and thumb which avoid volar nerves and vessels and do not produce flexion contractures. If made intermittently opposite the joints, the annular ligaments or pulleys which are opposite the centers of the phalange will be spared. *E* Incision for draining pulp abscess. One should cut across lateral fat columns, be posterior to tactile surface, and not cause tenosynovitis by nicking the head of the flexor tendon. *F* Flap incision for approach to extensor tendon in finger so that the incision will be remote from the tendon. *G* Incision for approach to insertion of extensor tendon. *H* Palmar approach to collar-button abscess to give open drainage. Avoid cutting nerve to finger. *I* Dorsal approach to posterior part of collar-button abscess. It does not overlap the joint or tendon. *J* Flap incision for subcutaneous abscess. One arm should be median nerve, the other block the upward progress of the infection. If incisions in forearm for reaching tendons should parallel the fine wrinkling of the skin to be inconspicuous eventually and to avoid keloid formation. *L* Incisions for drainage of quadrilateral space in forearm. Entrance should be just anterior to bone and anterior to the radial nerve and posterior to the dorsal branch of the ulnar nerve.

of the radius, dissection is carried down to the interosseous membrane. In order to do this, the portion of the supinator arising from the ulna is reflected subperiosteally. The entire muscle mass, including the anconeus, the upper portion of the extensor carpi ulnaris, and the supinator is then reflected radialward peeling the supinator from the upper fourth of the radius. This allows ample exposure of the lateral surface of the ulna and the upper fourth of the radius. The deep branch of the radial nerve which lies in the substance of the reflected supinator is protected, this point is clarified by reference to the cross sections in Fig 165. In the upper portion of the incision the recurrent interosseous artery is divided. Exposure of the bones may be accomplished without division of the dorsal interosseous artery.

This combined approach to the ulna and radius is especially useful in operative procedures on fractures of the upper third of the ulna associated with dislocation of the head of the radius. The approach may also be used in exposing the upper fourth of the radius alone with less danger of injury to the deep branch of the radial nerve than by other incisions.

APPROACHES TO THE HAND AND FINGERS

Bunnell's illustrations (Figs. 166 and 167) of acceptable and pernicious incisions of the hand and fingers are with their accompanying captions, hereby reproduced and quoted. These are classics of completeness and brevity.

References

- Abbott, L. C., and Carpenter W. F.: Surgical Approaches to the Knee Joint, *J. Bone & Joint Surg.* 27: 277, 1945.
- Bennett, G. E.: Shoulder and Elbow lesions of Professional Baseball Pitcher, *J. A. M. A.* 117: 510, 1941.
- Bosworth, D. M.: Posterior Approach to the Femur, *J. Bone & Joint Surg.* 26: 637, 1944.
- Bosworth, David M.: An Operation for Meniscectomy of the Knee, *J. Bone & Joint Surg.* 11: 1318, 1937.
- Boyd, H. B.: Surgical Exposure of the Ulna and Proximal Third of the Radius Through One Incision, *Surg. Gynec. & Obst.* 71: 86, 1940.
- Brackett, E. G., and Hall, C. L.: Osteochondritis Dissecans, *Am. J. Orth. Surg.* 15: 79, 1917.
- Brackett, E. G., and Osgood, R. B.: The Popliteal Incision for the Removal of Joint Mice in the Posterior Capsule of the Knee-Joint. A Report of Cases, *Boston M. & S. J.* 165: 9-5, 1911.
- Bunnell, Sterling: Contractures of the Hand from Infections and Injuries, *J. Bone & Joint Surg.* 14: 27, 1932.
- Burdick, Quoted from Mayer Leo: *J. Bone & Joint Surg.* 15: 889, 1933.
- Campbell, Willis C.: Incision for Exposure of the Elbow Joint, *Am. J. Surg.* 15: 63, 1932.
- Cave, Edwin F.: Combined Anterior Posterior Approach to the Knee Joint, *J. Bone & Joint Surg.* 17: 427, 1935.
- Coonse, K. D., and Adams J. D.: A New Operative Approach to the Knee Joint, *Surg. Gynec. & Obst.* 77: 344, 1943.
- Cubbins, W. R., Callahan J. J., and Scuderi, C. S.: Fractures of the Neck of the Femur. Open Operation and Pathologic Observations. New Incisions and New Director for Use of Simplified Flange Surg., *Gynec. & Obst.* 68: 87, 1939.
- Cubbins, Wm. R., Callahan James J., and Scuderi, Carlo S.: The Reduction of Old or Irreducible Dislocations of the Shoulder Joint, *Surg. Gynec. & Obst.* 58: 129, 1934.
- Eycleshymer, A. C., and Shoemaker D. M.: A Cross-Section Anatomy, New York 1930, D. Appleton & Co.
- Fisher, A. G., Timbrell: A New Method of Approach to the Scapular Cartilages of the Knee-Joint, *Lancet* 2: 140, 1931.
- Internal Derangement of the Knee-Joint, New York 1924, Macmillan Co., pp. 60, 66 and 67.
- de Frenelle Dupuy (Anterior U. Iliofemoral Incision): La voie d'accès antérieure de l'articulation de la hanche. *Par chirurg.* 16: 1, 1924. (Quoted from Steindler: A Textbook of Operative Orthopedics, New York 1925, D. Appleton & Co.)

- Gaenalen P J: Split Heel Approach in Osteomyelitis of Os Calcis, *J Bone & Joint Surg* 13 780 1931
- Harrison, P H.: A Posterior Approach for Arthrodesis and Other Operations on the Shoulder, *Surg., Gynec. & Obst.* 81 268, 1945.
- Henderson Melvin S.: Posterolateral Incision for the Removal of Loose Bodies from the Posterior Compartment of the Knee Joint *Surg. Gynec. Obst.* 33 693 1921
- Henry Arnold K.: External Exposure Applied to Limb Surgery Edinburgh, 1946 E. & S. Livingstone.
- Henry Arnold K.: Exposures of Long Bones and Other Surgical Methods, Bristol 1927 John Wright and Sons, Ltd.
- : Exposure of the Humerus and Femoral Shaft, *Brit. J Surg* 12 84, 1942.
- Hoffman Phil: An Operation for Severe Grades of Contracted or Clawed Toes, *Am. J Orth. Surg* 9 441 1911
- Jones, Sir Robert: Disabilities of the Knee-Joint, *Brit. M. J* 2 169 1916.
- Kaplan, E B.: Posterior Approach to the Suprolateral Region of the Tibia, *J Bone & Joint Surg.* 28 805, 1946.
- Kocher, Theodor: Textbook of Operative Surgery London 1911, A. & C. Black, Ltd.
- Koenig F., and Schaefer P: Osteoplastic Surgical Exposure of the Ankle Joint. Forty First Report of Progress in Orth. Surg., p 17 (Abstracted from *Ztschr. f. Chir* 215 195 1929)
- MacAusland, W R., and MacAusland, A R.: The Mobilization of Ankylosed Joints by Arthroplasty, Philadelphia 1929 Lea & Febiger pp. 64 and 171
- McLaughlin, H. L.: Lesions of the Musculotendinous Cuff of the Shoulder I. The Exposure and Treatment of Tears With Retraction, *J Bone & Joint Surg* 26 81 1944.
- McWhorter G L.: Fracture of the Greater Tuberosity of the Humerus With Displacement; Report of Two Operated Cases With Author's Technique of Shoulder Incision, *S. Clin. North America* 5 1005 1925.
- McWhorter G L.: Old Posterior Dislocation of the Shoulder With Complete Disability Reduction by the Author's Posterior Shoulder Incision Technique of Applying Shoulder Spica *S. Clin. North America* 12 1239 1932.
- Molesworth, W H. L.: Operation for Complete Exposure of the Elbow Joint, *Brit. J Surg.* 18 303 1930
- Ober Frank R.: Posterior Arthroscopy of the Hip Joint, *J. A. M. A.* 83 1800 1924.
- Ollier P: *Traité des Résections*, Paris, 1892. (Quoted from Steindler Arthur: A Textbook of Operative Orthopedics, New York, 1923 C. Appleton & Co.)
- Osborne, R. P.: The Approach to the Hip-Joint A Critical Review and a Suggested New Route, *Brit. J Surg* 18 49 1930-31
- Roberts, S. M.: Acromioclavicular Dislocation, *Am. J Surg* 25 532, 1934
- Rowe C. R. and Yee, L. B. Jr.: A Posterior Approach to the Shoulder Joint *J Bone & Joint Surg.* 26 580 1944.
- Smith Petersen, M. N.: A New Supra Articular Subperiosteal Approach to the Hip Joint *Am. J Orth. Surg* 15 589 1917
- Sutherland, R., and Howe, M. J., Jr.: Arthroscopy Approaches in the Lower Extremity *Am. J Surg* 71 330, 1946.
- Sutherland, R., and Rowe M. J. Jr.: Simplified Surgical Approach to the Hip, *Arch. Surg* 48: 144 1944.
- Thompson James E.: Anatomical Methods of Approach in Operations on the Long Bones of the Extremities, *Ann. Surg* 68 309 1918.
- Van Gorder G W.: Surgical Approach in Supracondylar T Fractures of the Humerus Requiring Open Reduction, *J Bone & Joint Surg* 22 278, 1940
- Wagoner George: A Technique for Lessening Hemorrhage in Operations on the Spine *J Bone & Joint Surg* 19 409, 1937
- Watson-Jones, R.: Fractures of the Neck of the Femur *Brit. J Surg* 23 787, 1935-36.
- Wilson, Philip D.: Complete Rupture of the Supraspinatus Tendon *J. A. M. A.* 96 433, 1931

CHAPTER V

ACUTE INFECTIOUS (PYOGENIC) ARTHRITIS WOUNDS OF JOINTS

Acute infectious arthritis is one of the common destructive lesions affecting the joints. The infectious organisms may be conveyed to the joints by the blood stream from distant foci, may be introduced directly through wounds or lacerations, or may extend from an adjacent osteomyelitis. In the majority of cases, the disease is monoarticular or confined to one joint. In the multiple infections, the process is generally acute in one or more joints and subacute or mild in others. Cultures of the exudate should be made in every case to determine the causative agent, this may be any one of the ordinary pyogenic bacteria such as staphylococcus, streptococcus, gonococcus, or pneumococcus. The subsequent section deals primarily with lesions of hematogenous origin. Wounds of joints are discussed separately.

Clinically the disease is often classified according to the infectious agent. The pathologic process, symptoms and physical signs are so similar however regardless of the organism present or the mode of infection that the same general principles of treatment are applicable to every type.

Acute infectious arthritis may be divided into three stages (1) acute, (2) subacute, and (3) residual. In the *acute stage* the object of treatment is arrest of the infection by conservative measures, alone or combined with surgical drainage. Seriously ill patients should be treated systemically as outlined in the chapter on Preoperative and Postoperative care. This treatment consists briefly of maintenance of a proper fluid balance, relief of pain by adequate sedation, the administration of transfusions and finally chemotherapy and antibiotic therapy.

Conservative local treatment consists of aspiration and immobilization of the joint and the instillation of antibiotics. Aspiration, which is the process of removing fluid from the joint, is employed for several reasons: (1) to decrease tension in the joint and relieve pain, (2) to permit one to determine the nature of the fluid and the type of the organism, (3) for the purpose of irrigation, (4) for instillation of a therapeutic agent, and (5) to act as a temporary evacuator of purulent material from the joint. The procedure is carried out with observance of rigid rules of asepsis, as though it were a clean joint. The skin surfaces should be thoroughly prepared and draped before the needle is introduced.

Aspiration every 24 to 48 hours, supplemented by the introduction of an antibiotic agent into the joint frequently obviates the necessity for incision and drainage. In addition it may prevent considerable damage to the joint structures until the chemotherapeutic agent has reduced the toxicity of the organism and fluid within the joint no longer causes tension. Key notes that, by parenteral and local administration of chemotherapeutic agents, many joints may be saved and function promptly restored. He suggests that large amounts

of penicillin be injected directly into the joint, the penicillin being combined with a sufficient amount of saline to distend the joint cavity slightly. The aspiration and injection of penicillin is repeated daily until the disease has subsided, or the indication for surgical intervention is presented.

Rest is one of the first principles of treatment of an inflammatory lesion; thus, immobilization plays an important part in allaying and combating the infection, as well as in the relief of pain. In the proximal joints, such as the knee and hip, immobilization is preferably carried out by means of traction. This not only provides adequate immobilization, but also assists in relieving muscle spasm and correcting or preventing contracture. Subsequent examinations or dressings of the joint moreover are carried out with comparative ease, whereas a splint or cast adds to the difficulty.

The continuous use of hot wet packs is probably of little value in combating infections or stimulating defensive mechanisms which are already active. The packs, however, seem to afford some relief of pain, and the dressing if sufficiently bulky provides further immobilization of the inflamed and tender joint.

Since anatomy does not change, the approaches for incision and drainage of the joints have remained essentially unchanged from year to year. The indications for the use of these approaches, however, have altered materially since the introduction of chemotherapeutic and antibiotic agents. Now one may safely and properly be more conservative. The factors which must be taken into consideration prior to incision and drainage are the origin of the infection, the type of organism, the location of the lesion, the intensity of the infection, and finally the response to the conservative measures outlined above.

Arthritis induced by organisms from without is often more difficult of management than infections of hematogenous origin. The prognosis, also, is less favorable. The disease process may not be localized to the articulation; rather it may have spread from the original wound to the fascial planes, giving rise to diffuse cellulitis or abscess. Following any subsequent surgical or manipulative procedure, exacerbations of the infection are more likely, as is also scar contracture and consequent impairment of function. Several strains of the same bacterial organism or numerous types of pathogens may be present. Gas-forming bacilli may complicate the infection.

Among the ordinary pathogenic organisms the staphylococcus seems to be most resistant to chemotherapeutic and antibiotic agents, as well as to other conservative measures. In proved staphylococcal infections with a frank, purulent exudate, drainage is indicated earlier than for other infections. It should not be delayed until the cartilaginous surfaces have been absorbed, and this may be only a matter of days.

Under conservative treatment moderately or mildly virulent infections of the deep-seated joints, such as the spine and hip, may heal oftener than more superficial ones, without abscess formation and draining sinuses. Unless osteomyelitis is associated, operative measures on joints of the fingers and toes are seldom required.

In the last analysis, the intensity of the infection, as determined by the constitutional and local symptoms, the character of the joint fluid, and the response

to conservative treatment, should be the criteria for incision and drainage. As an emergency procedure incision and drainage of a joint is a thing of the past other than under the most extraordinary circumstances. Although virulent, if the infection is observed from its inception, one is justified in waiting several days to observe the effects of conservative treatment. Under no circumstances should a gonorrheal joint be drained and many streptococci and even staphylococci infections may now be treated successfully by conservative means. Incision and drainage are indicated only in the presence of severe constitutional and local symptoms. Even though soft tissue abscesses may have formed a twenty-four hour period of preparation should be enforced to allow for improving the patient's general condition and establishing an adequate level of a chemotherapeutic or antibiotic agent in the blood.

Whether the infection is arrested by conservative measures, or by surgical drainage, apparatus should be applied to maintain the joint in the position which will permit maximum function in the event of ankylosis. Active motion of the joint during the acute stage is not permissible yet active contraction of the muscles assists in maintaining the tone of the extremity.

In the *subacute stage* the process is one of resolution and organization. If surgery has been necessary adequate drainage is continued. As the symptoms subside treatment should be directed toward the prevention of deformity and re-establishment of function. Acutely inflamed joints are not fit subjects for either active or passive exercise as this only exacerbates the infection and delays healing. On the contrary to wait until adhesions are well formed, or ankylosis is established is also an error. The time to begin passive and active motion is between these two extremes. There are no definite criteria for determining just when this time arrives, each patient is an individual problem. In general however the constitutional manifestations of the disease especially fever should have been quiescent for three to five days, and the local reaction from the inflammatory lesion should have subsided. Passive motion must be given without inducing a local reaction. As a rule the patient will not voluntarily move the joint with sufficient violence to incite a severe reaction. In the intervals between exercises, the joint is immobilized in the optimum position until a satisfactory range of strong active motion has been acquired. The services of a well trained physical therapist who is capable of understanding the physical and mental status of the patient and can follow instructions explicitly are desirable.

In weight bearing joints, ankylosis in the most advantageous position is preferable to a few degrees of painful motion particularly if the patient is a laborer. Virulent infections with extensive destruction of the joint surfaces may be permanently crippling. If this outcome seems inevitable efforts to mobilize the joint should be abandoned in favor of continued immobilization thereby promoting ankylosis.

Except in the hip joint osteomyelitis is ordinarily only superficial sequestration of bone is rare. For this reason operative measures are confined to the articulation. When the joint is invaded by infection from an adjacent bone or vice versa the treatment should be that employed for osteomyelitis (Chapter XVIII).

In late cases where previous conservative treatment or surgery has failed to eradicate the infectious process, wide incision and drainage may be indicated. In some instances, resection and fusion, or even amputation may be warranted.

Neglected or improperly treated patients frequently are first observed during the subacute stage with varying degrees of deformity. Forceful correction of deformity or brisement forcé, is contraindicated, as the pyogenic infection may be relighted and become more virulent, causing increased destruction. More conservative measures, described in Chapter II accomplish the desired result with less likelihood of unpleasant complications.

The residual stage is characterized by complete subsidence of the infection and partial or complete limitation of motion. When subsequent operations are undertaken one must bear in mind the possibility of reactivating a dormant infection. Treatment should consist of surgical correction of the deformity and measures to restore a useful range of motion (see chapters on Ankylosis and Deformity, and Arthroplasty).

OPERATIVE MEASURES IN ACUTE STAGE

TARSAL JOINTS

Drainage

Technic.—An uncontrolled infection in the tarsal joints calls for liberal drainage. A lateral or medial incision, depending upon the joint affected is made for a distance of two or three inches parallel with the long axis of the foot. The superficial and deep fasciae are divided, the capsule is opened wide and the purulent material evacuated. A specimen of the contents should be taken and cultures made and examined to identify the infective microorganism. Petrolatum gauze is inserted down to but not within, the joint cavity.

After Treatment.—The foot is supported at a right angle to the leg and the tarsal joints are immobilized in a posterior splint or cast. Continuous dressings saturated with warm boric acid or other mildly antiseptic solutions may be applied. If immobilization is effected by a plaster of Paris cast, the vaseline gauze may be allowed to remain in situ, according to Orr's method of treating osteomyelitis. Complete healing of the wound may be expected within three to six months. During this time, dorsal contraction of the toes, from an associated tenosynovitis, must be prevented by frequent active plantar and dorsal flexion, or by the application of a splint to hold the toes in plantar flexion. Not until all evidence of acute infection has subsided and the wound is healing is walking permitted.

After any acute inflammatory process there is usually a decrease in tensile strength of the ligaments and fasciae, as well as an extensive osteoporosis of the bony structures from loss of calcium salts, as indicated by the decrease in density of the bones observed in the roentgenogram. Further destruction may have produced a loss in continuity of the bone. Unsupported weight bearing may cause overstretching of the ligaments or compression of the softened bone or both with a resultant flattened arch. This eventuality may be avoided when walking is instituted by having an efficient support fitted to the longitudinal and anterior metatarsal arches (p. 128). When the roent-

roentgenogram shows that the structure of the bone is approximately normal which generally requires from three to six months, the arch support may be discarded.

ANKLE

Aspiration

Fluctuation about the ankle joint is often imperceptible on account of swelling of the periarticular tissues. Obliteration of the malleoli and other bony prominences, incident to swelling also contributes to the difficulties of aspiration. A sympathetic effusion into the tendon sheaths, which is often associated with suppurative arthritis, may be responsible in some measure for the swelling. A suppurative tenosynovitis should not be confused with purulent arthritis.

To avoid injury to important structures, the needle should be inserted on the anterolateral aspect of the joint approximately one inch above and one half inch medial to the external malleolus.

Drainage

Drainage of the ankle joint may be effected through any one of five different incisions, as follows: anterolateral, posterolateral, anteromedial, posteromedial and anteromedian.

Anterolateral Incision—Technic.—The skin over the joint is incised for a distance of two or three inches at a site one half to one inch medial to the external malleolus. Dissection is carried through the fascia just lateral to the sheath of the extensor tendons, thence into the capsule of the joint.

Posterolateral Incision—Technic (David).—According to David the posterolateral approach has been proved experimentally to be safer and more effective than any other.

The foot should be dorsiflexed as this position tends to obliterate the anterior compartment and correspondingly to enlarge the posterior compartment, permitting more thorough evacuation of the purulent material. The incision begins two inches above the external malleolus and just lateral to the tendo achillis, extends down to the os calcis, and follows its superior border for a distance of one inch. The external saphenous nerve and vein are retracted posteriorly. The thick pad of fat encountered over the posterior ligament is pressed downward against the entrance to the subastragalar joint for protection. The flexor hallucis longus tendon is retracted medially and the joint is entered above the shining cord like posterior fasciculus of the external lateral ligament. Care must be taken to open the posterior capsule under direct vision.

This incision likewise affords an excellent approach for drainage of the subastragalar joint.

Anteromedial Incision—Technic.—An incision three inches in length is made on the anterior aspect of the ankle along the medial border of the tibialis anticus tendon and carried directly into the capsule of the joint. The tendon sheaths should not be disturbed.

Posteromedial Incision—Technic.—When the infection is severe, posterior medial drainage may be effected through an incision three or four inches in

length medial to and parallel with the tendo achillis. This exposes a mass of adipose tissue covering the posterior capsule. The flexor hallucis longus tendon, which traverses the posterior capsule of the joint from above downward and inward, must be retracted medially before the capsule is incised. The tibial nerve posterior tibial vessels, and the tendons which lie on the posterior aspect of the internal malleolus should be avoided.

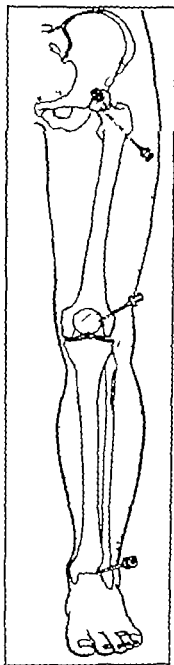

Fig. 148.—Aspiration of ankle, knee, and hip joints.

Anteromedian Incision.—Technic.—An incision in the midline anteriorly is employed to drain the anterior compartment of the joint. This approach is advisable only when an acute pyogenic infection is complicated by an infection of the tendon sheaths. Even so the procedure is not recommended, as the extensor tendons, deep peroneal nerve and dorsalis pedis artery must be dissected out and retracted in order to expose the anterior capsule.

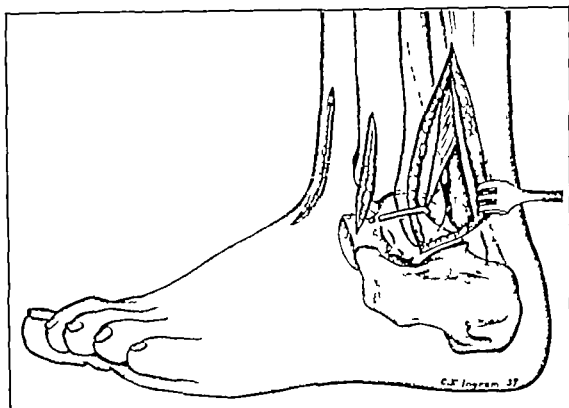

Fig. 169.—Posterolateral, anterolateral, and anteromedian incisions for drainage of ankle.

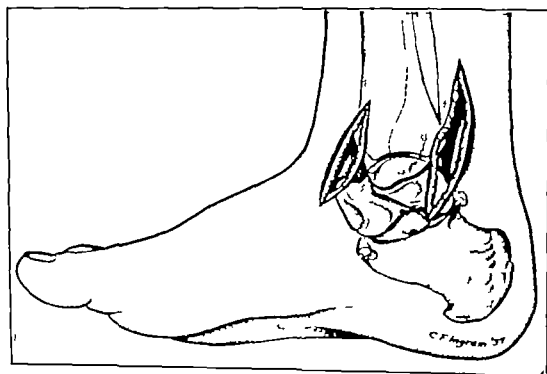

Fig. 170.—Posteromedial and anteromedial incisions for drainage of ankle.

Following incision of the capsule by any of the foregoing techniques, drainage should be maintained by the insertion of vaselined gauze or a small rubber tube down to but not within the joint.

After Treatment.—The prevention of equinus deformity should be a part of any treatment for infections of the ankle. Since the foot falls by gravity into equinus the tendo achillis and posterior capsule of the joint rapidly become contracted. A simple splint which holds the foot at a right angle to the leg will preclude this development.

Active and passive motion are instituted in the ankle immediately following subsidence of acute symptoms. Apparatus devised especially for this purpose facilitates movement. When walking is permitted a brace, so constructed as to support and limit ankle joint motion (Fig. 17) is recommended until a sufficient degree of painless voluntary motion is recovered. Deformity may be corrected during the subacute or residual stages by apparatus which gradually flexes the foot in the dorsal position. If the foot is fixed in equinus however surgical correction is indicated in the residual stage.

KNEE

Aspiration

The knee, being a superficial joint, may be aspirated with comparatively little difficulty. The needle is inserted at the level of the upper extremity of the patella on the outer side of the joint. (See Fig. 168.)

Drainage

Unless the posterior compartment is distended and a popliteal or posterior abscess is well established, parallel anterior incisions combined with Henderson incisions are usually the procedure of choice. If possible, posterior drainage should be avoided, as the infection may extend through the fascial planes of the thigh and leg.

Anterior Incision—Technic.—The skin is incised for a distance of three or four inches on both the inner and outer aspects, sufficiently medial and lateral to each side of the patella and patellar ligament to prevent pocketing. The structures encountered are the superficial and deep fasciae, the capsule and synovium. The deep fascia is well developed and should not be mistaken for the true capsule. The synovial membrane is stitched to the skin with plain catgut, to prevent cellulitis between the fascial planes. A petrolatum gauze drain is inserted down to but not within, the joint. In the majority of cases, this is sufficient to promote healing within two to four months.

Persistence of symptoms, or a palpable fluctuation posteriorly indicates a pocket in the posterior compartment of the joint. Posteriorly the knee may be divided by a median septum into medial and lateral compartment. Either or both of these will require drainage, which may be accomplished by the Henderson or the Osgood, Brackett, Putti technic.

Lateral Incision—Technic (Henderson)—With the knee in flexion, a three inch incision is made on the lateral aspect of the knee just anterior to the head of the fibula and biceps tendon. This approach avoids the common

peroneal nerve which parallels the posteromedial border of the biceps tendon and passes around the head of the fibula. The incision is continued through the iliotibial band to the bone thence by subperiosteal dissection into the posterior compartment.

Medial Incision—The skin is incised anterior to the relaxed tendons of the semimembranosus, semitendinosus, sartorius, and gracilis muscles (Fig. 122). Dissection is carried down to the bone and subperiosteally into the posterior compartment.

Posterior Midline Incision—Technic (Osgood, Brackett, Putti)—A posterior linear incision ten centimeters long is made over the popliteal space, centering over the joint line, and slightly medial to the midline. The tibial nerve is practically superimposed upon the popliteal vessels in the center of the popliteal space, these structures are identified and retracted outward. The posterior ligament and capsule of the knee are exposed by blunt dissection and incised transversely.

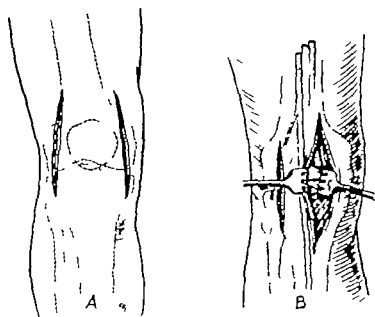

Fig. 121—A Parallel incisions on each side of patella for anterior drainage of knee. B Parallel posterior incision for drainage of posterior compartment of joint.

Posterior Lateral and Medial Incisions—Technic—The popliteal space is approached laterally by an incision three inches in length through the skin and deep fascia. The peroneal nerve and biceps femoris tendon are identified and retracted laterally and the popliteal vessels and tibial nerve which are in the midline are retracted medially. By blunt dissection, the lateral head of the gastrocnemius and the popliteus muscles are defined on the outer side. A transverse incision is then made over the external condyles of the femur into the lateral portion of the posterior capsule.

A second incision of the same length is made on the medial side of the popliteal space, parallel and just lateral to the medial hamstring muscles. These muscles are retracted inward and the popliteal vessels and tibial nerve are retracted to the outer side. The medial head of the gastrocnemius is exposed a transverse incision is made over the internal condyle of the femur

and the medial portion of the posterior capsule is incised. Drainage is maintained by lining the wounds with petrolatum gauze.

Although dependent drainage is established by this procedure infection may be carried down between the gastrocnemius and soleus muscles, leading to the formation of deep-seated abscesses which will require further drainage.

Irrigation

In subacute or mild infections of joints, particularly the knee, irrigation may serve as a satisfactory adjunct to other conservative forms of treatment. In the light of present knowledge, the Cotton technic should be supplemented by the introduction of a chemotherapeutic agent into the joint after the irrigation is complete.

Technic (Cotton)—Under local anesthesia, a small trocar or cannula is inserted on each side of the joint. Through a tube attached to a douche, from three to five gallons of normal saline solution are introduced into the affected area. This is repeated on alternate days until constitutional symptoms have subsided.

After Treatment.—Following drainage or irrigation, the joint must be held in extension by some type of traction. Buck's extension is most comfortable and usually is efficient. When the acute symptoms subside, passive and active motion should be instituted and practiced every three hours, beginning cautiously. For this purpose, a Thomas splint with a joint at the knee may be fitted (Fig 60). The patient is taught first, voluntary movement of the patella by contraction of the quadriceps muscle on the normal side and then to apply this to the affected extremity. Active movement of the knee may be accomplished with the patient lying on the normal side and on the abdomen as this position removes the force of gravity from quadriceps action. Special exercises should be practiced to restore the quadriceps muscle to normal power as rapidly as possible, regardless of the causative organism. When walking is permitted, a control dial or drop ring catch knee brace (Fig 20) should be applied so that the range of motion may be gradually increased. Even after a fair range of active motion has been established, there is a tendency toward flexion deformity; this may be overcome by the use of a long night splint for several months after the symptoms subside. An apparatus constructed on the same principles as the hinge Thomas splint (p 76) will enable the patient to carry out systematic exercises. The night splint and brace are not discarded until a satisfactory range of active motion is restored, particularly as to extension.

Function cannot be coerced, but must be induced slowly; otherwise, the result will be a reaction which may cause an exacerbation of the infection and defeat the purpose of the treatment.

Incision, Irrigation, and Closure

Cotton, H. T. Jones, and others have advised irrigation and cleaning of the joint under direct vision through a surgical exposure of the joint. By this technic, fibrin, devitalized tissue, and other debris may be removed more thoroughly than by aspiration and irrigation. This procedure is particularly applicable to sepsis secondary to wounds (p 220).

HIP

Treatment of pyogenic infections of the hip in children and adults is somewhat dissimilar because of the difference in anatomy and physiology of the joint. The capsule of the hip joint encircles a large portion of the neck of the femur, which is invested only by synovial membrane. Since no real periosteum is present the infection often extends from the joint directly into the adjacent bone. In children extension is more likely, as the capsular and epiphyseal arteries pass through the infected region before reaching the neck and epiphysis. During the period of active epiphyseal growth, the arterial circulation in the metaphysis is commensurately active and extensive invasion of the epiphysis and osseous neck is the usual course except in very mild or attenuated infections. In fact the infection probably begins in the epiphysis, in many instances, and is carried into the joint. For these reasons, drainage may be necessary in infants and children. The tissues of adults are more resistant and osteomyelitis of the neck is a less common complication. In most cases, therefore conservative measures are adequate.

Bilateral pyogenic infection is observed in the hip more often than in any other joint and not infrequently is associated with infection in the spine. The treatment of multiple infections should be conducted upon the principles employed for single lesions; the problem however is far more difficult and the disability much greater.

Aspiration

For aspiration of the hip joint the lateral posterior or anterior approach is suitable.

In the lateral approach the needle is inserted just below and anterior to the greater trochanter forming an angle of 45 degrees with the surface of the thigh. To prevent forward angulation, the needle should closely approximate the bone in passing inward and upward into the joint—a distance of two to four inches, according to the size of the patient. The needle should not be allowed to pierce the articular surfaces, as this might instigate infection of the head of the femur or pelvic bone.

To aspirate posteriorly the needle is inserted at the juncture of the outer and middle thirds of a line drawn from the center of the trochanter to the posterior inferior spine of the ilium.

Aspiration is accomplished anteriorly by insertion of the needle perpendicularly to the skin at a point one inch below and one inch lateral to the center of Poupert's ligament. Usually the femoral artery is at the center of this ligament and may be used as a guide in determining the point of entrance of the needle (see Fig 168).

If the diagnosis cannot be confirmed by aspiration as happens occasionally when the joint contains a small amount of fluid or extremely purulent material exploration is indicated if local and constitutional symptoms are uncontrolled by conservative treatment.

Drainage

Drainage of the hip is best carried out by the posterior incision of Ober although the anterior lateral, and medial approaches may also be employed. Occasionally the infection invades the soft tissues producing a fluctuant

abscess, which may point posteriorly laterally anteriorly or in the adductor region. Anterior or adductor abscesses may develop following infection direct from the hip joint or from an associated pelvic abscess. In any event, both the Ober incision and an anterior, lateral, or medial approach may be necessary in order to effect thorough evacuation of the hip joint and associated soft tissue abscesses.

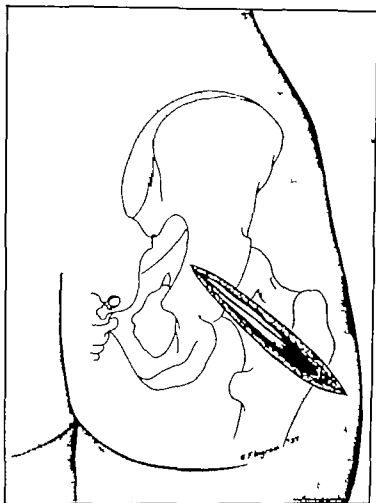

Fig. 172.—Ober posterior incision for drainage of hip joint. Line of skin incision.

Posterior Incision.—Technic (Ober)—An incision is made in line with the neck of the femur beginning on the posterolateral aspect of the greater trochanter thence extended upward and medially toward the posterior superior spine, and the gluteus maximus muscle is divided in line with the incision. The branches of the gluteal artery should be clamped as exposed, to prevent their retraction and embarrassing hemorrhage. Division of the muscle fibers reveals a layer of fat by gentle blunt dissection the sciatic nerve should be located in this fat in the medial angle of the incision and protected from injury. The obturator internus, quadratus femoris, inferior and superior gemelli, and the piriformis muscles, which lie beneath the fatty layer are divided parallel to the neck of the femur also by blunt dissection. If a larger operative field is desired these muscles may be freed at their attachments to the trochanter. The capsule, which is easily recognized when distended with fluid,

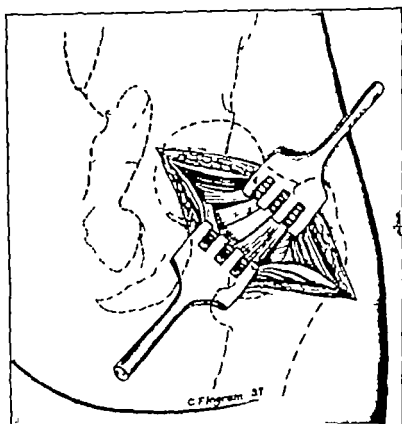

Fig. 173.—Same as in Fig. 172. Fibers of gluteus maximus separated, revealing gemelli, piriformis, and obturator internus muscles. Sciatic nerve exposed in upper end of incision.

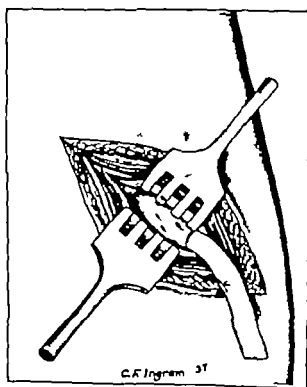

Fig. 174.—Same as in Fig. 172 after incision of capsule. Complete exposure of posterior aspect of hip joint. Rubber tube drain inserted down to but not within joint.

is split throughout its length, thus exposing the acetabulum and neck if necessary, the capsule may also be incised in a transverse direction. Two cigaret drains are sutured to the lateral portion of the capsule. Being posterior and dependent, they drag the capsule into funnel shape, which promotes rapid drainage. If one prefers, the capsule may be sutured to the gluteal fascia in this event, the drains are not used. Since drainage is established at the most dependent point, rarely is an additional incision required.

Anterior Incision—Technic.—A longitudinal incision three to four inches in length is made just below the anterior superior spine of the ilium and passed through the superficial and deep fasciae, exposing the sartorius muscle on the inner side and the tensor fasciae femoris and vastus lateralis muscles on the outer side. These structures are separated by blunt dissection down to the capsule of the joint. Should a wider view be required, the incision may be extended upward, separating the attachments of the tensor fasciae femoris, gluteus minimus, and gluteus medius muscles from the crest of the ilium subperiosteally after the manner of Smith Petersen and Sprengel. The lateral femoral cutaneous nerve in the upper extremity of the wound should be avoided, if possible. Also care should be taken to protect the branches of the lateral femoral circumflex artery which pass into the vastus lateralis muscle, although no apparent harm results from ligation of these vessels.

Following incision of the capsule a rubber tube, Dakin's tube or vaseline wick should be inserted for drainage. The extremities of the wound may be closed with silkworm gut suture.

Lateral Incision—Technic.—A longitudinal incision three to five inches in length, depending upon the patient's size is made parallel to the anterior border of the greater trochanter. The superficial and deep fasciae and fascia lata are incised exposing the fibrous investment of the vastus lateralis muscle. The latter is detached, thereby exposing the anterior surface of the trochanter. Following the anterior aspect of the neck of the femur the bone and periosteum are separated to the capsule of the joint. The capsule is opened and, if necessary spread wide with a large hemostat. Drainage is established and maintained by a rubber tube.

Medial Incision—Technic (Ludloff).—A three-inch longitudinal incision is made on the medial aspect, exposing the upper one-fourth of the gracilis and adductor longus muscles. The line of cleavage between the adductor longus and adductor brevis muscles is defined. Blunt dissection is carried posterior to the adductor longus and pectineus muscles into the abscess cavity which is connected directly with the hip joint behind the iliopsoas muscle. To maintain drainage, a rubber tube is inserted behind the iliopsoas muscle adjacent to the joint. Supplementary drainage by the Ober technic may be required for the infection within the joint.

After Treatment.—The patient is placed on either a Bradford frame or a mattress supported by boards. Adhesive strips are applied from just below the hip to the ankle and traction is instituted by Buck's extension, with five to ten pounds of weight to the extremity. A Thomas splint, also is a convenient form of immobilization.

In certain cases, particularly if there is an associated severe osteomyelitis of the femur, with impending pathological fracture, adhesion is offered

as for Buck's extension and the patient is placed in a plaster of Paris cast from the ankle to the nipple line. Traction is carried out by weights attached to the ends of the adhesive protruding from the end of the cast. The Hoke-Martin apparatus (p. 48) is particularly useful. The joint should be immobilized in the most serviceable position for future function which is 160 degrees abduction and neutral extension and rotation.



Fig. 176.—Minimum arthritic changes: slight narrowing of joint space, and moderate incongruity of head of femur twenty-one years after pathologic dislocation of hip. This represents the best that can be expected, and is relatively uncommon. End results are more likely to be less favorable than in this patient, yet more favorable than those illustrated in Fig. 177.

As soon as the acute symptoms have entirely subsided roentgenograms should be made to determine the contour of the joint. If this is found to be relatively normal, passive and active motion are instituted by means of overhead pulleys (Fig. 62). To maintain the elective position, the use of apparatus is continued until a satisfactory range of voluntary control is restored. If the bone is only mildly affected, healing may take place within a few weeks, with a good functional result. If destruction is extensive, the use of apparatus must be continued for one to two years in children and for six months to one year in adults, until there is solid osseous ankylosis.

In children with advanced osseous destruction, some degree of abduction and flexion deformity may develop after the apparatus has been discarded. The younger the child the greater the likelihood of deformity. This is a



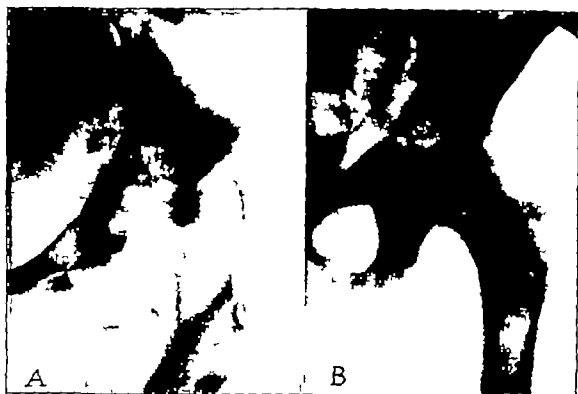

Fig. 176.—Pathologic dislocation of hip. *A* Hip joint injected with air showing distention and stretching of capsule. *B* After reduction drainage of hip by Ober technic.



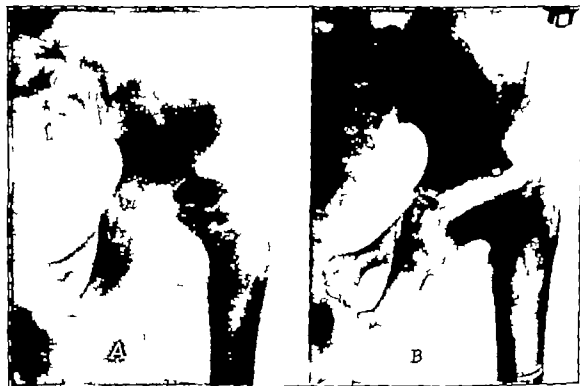

Fig. 177.—Pathologic dislocation of hip. *A* Beginning sequestration of head, as evidenced by increased density. *B* Sixteen months later head and portion of neck have been completely absorbed.

natural evolutionary process which must be anticipated. As a consequence correction by subtrochanteric osteotomy (Chapter XVI) may be required later and the parents should be so informed.

Complications of Acute Infectious Arthritis of the Hip

Pathologic Dislocation.—This occurs only in children. If the dislocation is of recent occurrence and is recognized before extensive organic changes have taken place, reduction may be effected without difficulty when the joint is drained. In some cases, normal function may be thus restored.

Fig. 173.—A. Acute infectious arthritis and pathologic dislocation of hip, secondary to osteomyelitis of ilium. B. Reduction accomplished without difficulty after drainage by Ober technic.

When the head of the bone has been widely invaded by the destructive process following a dislocation of the hip forceful reduction should not be attempted as this will cause crushing or fracture of the bone. Rather, skeletal traction should be applied to the lower extremity of the femur until the head of the bone approximates the acetabulum. Reduction is then effected by abduction and rotation of the leg and a cast is applied which holds the extremity in the position for optimum function. To prevent adduction deformity fixation is maintained by a cast or brace until the hip is stable or solid ankylosis has occurred. After extensive destruction osseous ankylosis is desirable.

Osteomyelitis.—If infection is confined primarily to the hip early and adequate drainage may be indicated. This offers an opportunity to prevent osteomyelitis of the neck or if the osteomyelitis is primary it may relieve some of the processes of repair and prevent sequestration of the epiphysis. If se

questration occurs and the patient is under twelve years of age the sequestered disc may be replaced by new bone, since circulation is restored through the attachment of the capsule near the inferior portion of the epiphysis, or the disc may be completely absorbed rarely does it remain as an infected sequestrum. After the age of twelve to fourteen years, the disc contains a large proportion of bone and may remain as an infected sequestrum requiring operative removal. This may be accomplished by any of the incisions employed for drainage, although the anterior incision is preferable in that better exposure is provided. If the infection has not been severe and the response to chemotherapy has been favorable one may close the anterior incision and dispense with drainage. Otherwise, through and through drainage is established by an additional Ober incision and the limb is fixed in the most serviceable position.

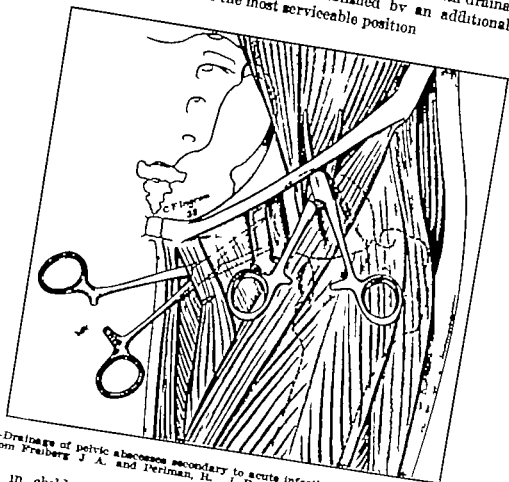

Fig. 178.—Drainage of pelvic abscess secondary to acute infectious arthritis of hip. (Redrawn from Freiberg J. A. and Periman, R. *J. Bone & Joint Surg.* 18: 417 1925.)

Also in children there may be an extensive osteomyelitis of the ilium secondary to infection of the hip joint or the infection of the hip may arise from osteomyelitis of the ilium. In such cases drainage of both the hip joint and the ilium is necessary. In adults, an associated osteomyelitis of the ilium is much less common complication however interference with circulation to the head of the femur may lead to pathologic fracture of the neck with sequestration of the head.

Pelvic Abscess.—Pelvic abscess associated with acute infectious arthritis of the hip joint develops as a result of a suppurative lymphadenitis of the lymph glands which drain the hip joint and lie adjacent to the course of the external iliac artery. The abscess lies retroperitoneally and tends to gravitate

along the course of the iliopsoas muscle to Poupart's ligament, pointing subcutaneously over the pectineus muscle or between the adductor longus and adductor brevis muscles. If unusually large, the iliac abscess may gravitate upward along the iliopsoas sheath and present as a fluctuating mass above the posterior crest of the ilium.

Joseph Freiberg advocates drainage by the following procedures. If there is definite fluctuation in the adductor region a longitudinal incision is made on the inner aspect of the thigh between the adductor longus and gracilis muscles (Ludloff). By blunt dissection between the adductor longus and adductor brevis muscles, the abscess is located either behind or in front of the pectineus muscle. If the mass presents subcutaneously over the pectineus muscle, the incision may be made at this site. Since this area contains many large vessels, hemorrhage may be somewhat extensive.

Drainage should not be attempted above Poupart's ligament as thorough evacuation is impossible further a fecal fistula may be induced.

In the presence of an unusually large iliac abscess the adductor drainage may be supplemented by a three-inch oblique incision beginning one inch above and parallel to the posterior crest of the ilium lateral to the erector spinae muscles. The incision is carried through the insertion of the obliquus internus abdominis muscle, and then by blunt dissection directly into the abscess. Adequate drainage is maintained by a rubber tube drain. The associated pyogenic infection of the hip is treated by the posterior technic of Ober.

Persistent Infection.—Persistent deep-seated infection in and about the hip joint with recurrent exacerbations and all the local and general effects of a chronic sepsis, presents a difficult therapeutic problem. Fortunately, with the use of chemotherapy fewer cases may be expected in the future.

As a rule, fairly extensive drainage incisions have been made, followed by the establishment of draining sinuses. Frequently the sinuses have become blocked, giving rise to severe systemic reactions. Further drainage is then required, yet seems to be inadequate. Unless a more radical procedure is performed, some of these patients will die of chronic sepsis and amyloid degeneration of the viscera. This is particularly true of those having a secondarily infected tuberculous hip (Chapter XIV).

Girdlestone briefly described a radical resection of the hip joint for the foregoing type of case and, in 1941 he described the procedure in detail as applied to pyogenic infections about this joint. His technic is unusual in that the approach is made through an incision transverse to the muscle plane. Further in addition to all the infected bone a sufficient mass of muscle tissue is resected to insure adequate drainage over a long period of time, i.e. virtually a complete saucerization of the infected area in and about the hip joint is carried out. Girdlestone recommends this procedure for any pyogenic infection of the hip whether hematogenous in origin or incident to a compound fracture, if sepsis and fever have not responded to conservative measures. He believes that in the presence of a persistent infection an extremely radical operation, such as the one described, is necessary in order to insure drainage. With this, we can not agree it is our opinion that an ordinary pyogenic infection of the hip will respond to conservative treatment or to more moderate surgery. He mentions the type of case however in which a procedure of this magnitude might be in

dicated that wherein the infection has deeply and extensively involved the muscle planes as well as the acetabulum and ilium, though the joint itself may or may not be ankylosed. Septic necrosis of the head of the femur may further complicate the picture, perhaps with intrapelvic abscesses or abscesses in the adductor region. He advises that, prior to operation any deep-seated abscesses

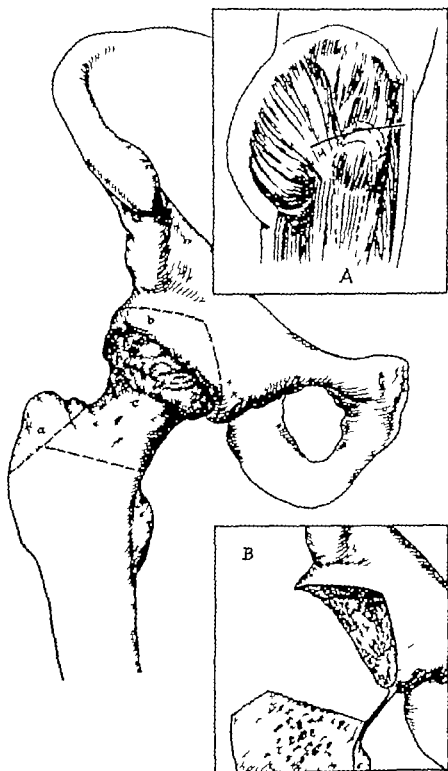

FIG. 180—Osteotomy resection of hip for chronic or persistent deep-seated sepsis. A. Line of incision. Amount of bone to be resected is represented by a b a. B. Procedure completed.

be located by roentgenograms following the injection of radiopaque substances into the sinuses. To utilize Girdlestone's procedure only as a last resort or life-saving measure, however, misplaces his emphasis on early, rather than late operation.

As a preparatory measure, Girdlestone recommends that the patient be immobilized on a traction frame or in a body cast, if the latter, the operation should be performed through a large window in the cast. The preoperative treatment, both constitutional and local, should otherwise be thorough in every respect and an ample supply of blood for transfusions during and after operation should be available.

Resection of Hip (Girdlestone).—The skin incision is made in an antero-posterior plane, beginning one inch posterior and distal to the anterior superior spine, and extending posteriorly to a point which places the center of the incision approximately one inch proximal to the greater trochanter. With the skin edges retracted, the fascia overlying the gluteus medius and a portion of the gluteus maximus is exposed. Two incisions are then made in line with the edges of the retracted skin incision: the proximal incision divides the glutei down to the ilium just above the acetabulum. The sweep of the scalpel along the distal edge of the skin incision exposes the lateral aspect of the greater trochanter. By means of a chisel directed proximally and obliquely toward the superior aspect of the base of the neck of the femur, the trochanter is divided and removed with the incised gluteal mass. Upon completion of this procedure the entire anterior and superior aspects of the capsule of the joint are in the open. The femoral nerve anteriorly and the sciatic nerve posteriorly are not approached. The capsule and synovium are next excised, thereby exposing the head and neck of the femur, the rim of the acetabulum and the remnant of the trochanteric region. If the head of the femur is not necrotic, the procedure is terminated here. If the joint is ankylosed the head and neck of the femur are undisturbed.

In other cases, the neck of the femur is divided at its base with a $1\frac{1}{2}$ inch chisel and the head and neck are removed thus providing complete saucerization and insuring effective drainage. Removal of the head of the femur is facilitated by excision of a portion of the acetabular rim. All necrotic and infected bone is curetted from the acetabulum in the presence of an intrapelvic abscess, sufficient bone is removed from the acetabular wall and the ilium to permit free drainage. The excision should be as complete as possible leaving only raw surfaces of vascular cancellous bone.

Should an abscess be found extending along the lesser trochanter into the adductor region an additional incision is made on the inner proximal aspect of the thigh and a sufficient amount of the pectineus, adductor longus and adductor brevis muscles is resected to provide adequate and continuous drainage.

To maintain drainage the side of the wound is lined with petrolatum gauze. The remainder of the wound is filled with two or three strips of corrugated rubber tissue and gauze. These strips are placed from the outside to the depths of the wound in such a way as not to become wrinkled or to block drainage.

After Treatment.—The hip is immobilized by a cast or by traction, usually in 160 or 150 degrees flexion. Girdlestone notes that it is particularly impor-

tant that upward displacement of the femur be prevented, otherwise, the purpose of the procedure, saucerization of the area, will be defeated and drainage from the acetabulum will be blocked.

Such an extensive operation will produce one of two conditions: ankylosis, or a rather useless type of pseudarthrosis, wherein weight bearing is almost, if not entirely impossible. The degree of shortening which follows is alone materially disabling. For these reasons, such a radical procedure should be undertaken only after serious study and deliberation.

PROCEDURES FOR RESIDUAL STAGE

Following treatment of acute infectious arthritis of the hip joint, the ideal result is a normal range of motion with little or no residual arthritic changes. Prior to the introduction of the antibiotics such an end result would have been unique, to say the least. It is now a distinct possibility, provided treatment is instituted early and is adequate. Even with the best of treatment, however, a number of patients will have a residual disability. Those treated too late or too little may be expected to present themselves with the complications which have previously been expected in association with this disease.

Disability following acute infectious arthritis of the hip may present itself in one or more of the following forms:

(a) *Pain.* If of sufficient degree to preclude weight bearing, pain may be secondary to incongruous articular surfaces and arthritic changes, or it may be induced by an abnormal weight bearing position and instability secondary to a pathologic dislocation.

(b) *Loss of function from partial or complete ankylosis.* Function is proportionate to the degree of limitation and the direction of the range of motion. Even a few degrees of painless motion in a useful position, is preferable to a considerable range of motion in a functionless position.

(c) *Deformity.* The common deformity is flexion and adduction. In growing children, the hip joint has a tendency to assume the position of adduction and flexion, even though ankylosis took place originally with the joint in the optimum position. Preventive treatment should be carried out during the acute stage, after subsidence of the acute symptoms, deformity alone, without other complications, may be extremely disabling.

(d) *Instability.* This may vary in degree with loss of bone substance. With the remnant of the neck and head in the acetabulum, instability may consist only of a mild or moderate hip limp. Following complete loss of the head and neck of the femur and upper displacement of the trochanter and shaft onto the wing of the ilium, instability may be so extreme as to prevent any weight bearing on the affected side.

(e) *Shortening of the affected extremity.* Shortening may be the result of loss of bone separation of the upper femoral epiphysis, or a pathologic dislocation. Harmon has called attention to the fact that cessation of growth in the upper femoral epiphysis contributes little to the loss in length of the extremity over a period of years; rather the degree of shortening depends largely upon the other factors mentioned above.

To cover every contingency which might arise following acute infectious arthritis of the hip joint, and to give in detail the indications and contraindications

tions for all the appropriate procedures would necessitate an extensive chapter in itself. For brevity's sake, various operations are listed below, with a brief outline of their applicability to each of these disabilities.

Months, or even years, may elapse after the acute process has subsided before a reconstruction operation should be undertaken. There are a number of reasons for delaying reconstruction of the hip. First, the danger of relighting an old infection is reduced if osteomyelitis has been associated, an exacerbation of the infection is a distinct possibility. Further with the elapse of time, evolutionary changes may take place in the bone which favor success, namely, the density and growth of the bone may become relatively normal abscesses or cavities may be eradicated and necrotic bone may become revascularized. On the other hand to permit a fixed deformity to persist indefinitely over a number of years or a pathologic dislocation or unstable hip to remain untreated during the growth period is highly undesirable.

Many factors must be taken into consideration before any of the following operative procedures are carried out. For example a roentgenogram of the hip made during the early stage of the disease may show an apparently complete septic necrosis of the head of the femur and possibly an impending or partial separation of the upper femoral epiphysis. With the continued use of traction while the patient remains in bed, and subsequent prevention of weight bearing over a period of months, the head may be revascularized and the head and neck may unite in a fairly functional position. Precipitate surgery, before the status of viability of the head is definite, is to be avoided.

The operations commonly employed for reconstruction of the hip are the following arthroplasty correction of deformity stabilization and equalization of leg lengths.

Arthroplasty

Arthroplasty is performed for either of two particular types of disability a mobile but painful hip or an ankylosis. In the presence of excessive pain and disability in a mobile hip arthroplasty with the use of a Vitallium cup may provide a satisfactorily functioning member. Under these circumstances, the indications for arthroplasty closely parallel those for hypertrophic arthritis of the hip. Both the indications and contraindications for arthroplasty for ankylosis of the hip following acute infectious arthritis are described in detail in Chapter XVII.

Correction of Deformity

As a rule, deformity should be corrected as soon as feasible after the acute infection has subsided. In the presence of flexion and adduction, transference of the crest of the ilium perhaps with adductor tenotomy may produce a satisfactorily functioning extremity with a material decrease in disability. If the hip is solidly ankylosed in a position of flexion and adduction subtrochanteric osteotomy (Ch. XVI) will place the hip in a desirable weight bearing position despite the ankylosis. In young children the most advantageous position is 150 degrees abduction. Parents of young children who undergo this procedure should be advised that a second osteotomy may be necessary as the deformity may recur before the child reaches maturity.

Stabilization

Four types of stabilizing operations may be utilized for acute infectious arthritis (1) arthrodesis, (2) shelf operation (3) Schanz osteotomy, and (4) the Harmon, or L'Episcopo reconstruction type of osteotomy

Arthrodesis (Ch. XV) most often employed in adults, promises a more certain end result than the majority of the other types of reconstruction procedures. The disadvantages of elimination of motion are obvious. On the contrary, arthrodesis does provide a stable and painless member and in many cases is the most practicable type of reconstruction for either pain or instability. This is particularly true if the patient's occupation involves manual labor or standing for long periods of time.

Shelf operations similar to those for congenital dislocation of the hip (Ch. XXV) may be utilized for loss of the upper end of the neck and the head of the femur. These procedures are seldom applicable to adults. A bony support being provided for the upper end of the femur the hip lurch is less pronounced and mobility is preserved. Pain however may eventually necessitate an arthrodesis.

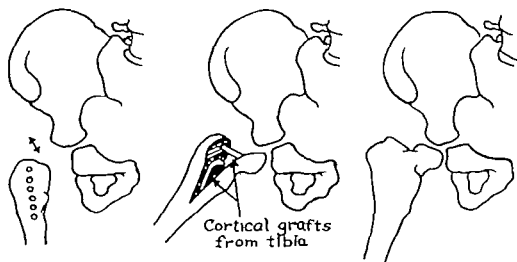

Fig. 181—Harmon reconstruction procedure for loss of head and neck of femur in a young child, following acute infectious arthritis. After a period of growth, and weight bearing functional adaptation produces a rather substantial structure. (Harmon, Paul H. *J Bone & Joint Surg* 24: 878, 1942.)

Subtrochanteric osteotomy (Schanz) may be employed if the remnant of the neck in the acetabulum is adequate. In these cases a lurching gait may be materially improved. Function is also improved by an apparent increase in the length of the extremities, provided by the abducted position of the extremity. Such a procedure is ordinarily not indicated unless some portion of the femur articulates with the acetabulum.

In the L'Episcopo and the Harmon reconstructions a new neck of the femur is reconstructed which articulates with the acetabulum. Harmon has described a longitudinal type of osteotomy which is particularly applicable to young children following absorption of the head and neck of the femur by pyogenic infection. He observed that, in most cases of pyogenic infection despite the absorption of the head and neck, the contour of the acetabulum remains relatively undamaged.

Harmon points out that this longitudinal osteotomy is a procedure designed primarily for very young children. Because of the extended period of growth which may be anticipated, function will produce through stress and strain a comparatively substantial neck and trochanter.

Technic (Harmon).—Through an anterior iliofemoral incision the hip joint and the upper one fourth of the femur are exposed. The periosteum is stripped from the anterior aspect of the upper portion of the femur and four to six holes are drilled through the femur in an anteroposterior direction. During this procedure, the extremity should be in a neutral position as to rotation. The acetabulum is denuded of all fibrous tissue, with care to avoid injury to the cartilaginous surface. Utilizing the holes drilled in the shaft as a guide, the femur is osteotomized longitudinally, it is then fractured in greenstick fashion and the medial fragment is pried medially. Bone grafts from the tibia of the opposite extremity are placed in the osteotomy site to serve as struts or props to support the medial angulation of the medial fragment. The medial fragment is then brought into the acetabulum. The muscles attached to the trochanter are not disturbed during any of this procedure.

After Treatment.—A plaster cast is applied from the nipple line to the toes on the affected side and to the knee on the opposite side, maintaining the affected hip in neutral rotation and slight abduction. Immobilization is continued for three months. Thereafter, the patient is allowed to walk with crutches and gradually, over a period of months, to bear weight on the extremity.

Equalization of Leg Lengths

A procedure for equalization of a discrepancy in length is carried out only after reconstruction operations are completed on the affected side. Equalization may be accomplished by shortening the long extremity by osteotomy (Chapter XXII) or by arresting epiphyseal growth (Chapter XXII).

SACROILIAC JOINT

Acute infectious arthritis seldom involves the sacroiliac joint. Infections of this region are practically limited to osteomyelitis of the ilium or sacrum adjacent to the joint. The treatment may therefore be found under that subject.

SPINE

As a rule, infectious lesions of the articulations of the vertebrae are not sufficiently acute to give rise to large pyogenic abscesses requiring drainage unless associated with osteomyelitis. When abscesses do develop, however, drainage may be instituted as described in the section on Complications of Tuberculosis of Joints.

STERNOCLAVICULAR AND ACROMIOCLAVICULAR JOINTS

Acute pyogenic infection of these joints usually is associated with an infectious process in other joints. Because of their superficial location, incision and drainage present no more difficulties than similar treatment of superficial soft tissue abscesses. As in the hip, healing may take place without drainage. Extensive destructive changes in the bone are rarely observed and ankylosis is

uncommon. Residual limitation of motion produces relatively little disability. Pathologic dislocation of either joint may occur occasionally but usually is not sufficiently disabling to warrant surgical intervention.

SHOULDER

Distention of the capsule of the shoulder joint with stretching of the periarticular surfaces may cause a subluxation, which is too often regarded as of traumatic origin. Such displacement is of no significance as symptoms subside and muscle tone returns, the head gradually approximates the glenoid cavity.

Aspiration

The shoulder lends itself readily to aspiration anteriorly, posteriorly or laterally. As the fluctuant area is most often palpated over the anterior surface, the needle usually is inserted at this point. Treatment by irrigation, according to the Cotton technic as described for the knee, may be advantageous.

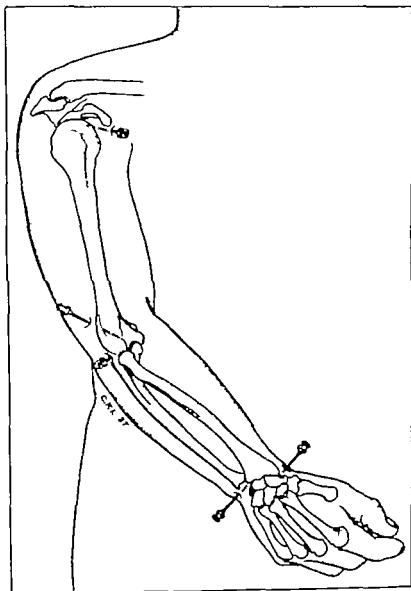

Fig. 182.—Aspiration of wrist, elbow and shoulder joints.

Drainage

Drainage may be accomplished through either the anterior or posterior approach though preferably the former

Anterior Incision—Technic—A straight incision two or three inches in length is made over the center of the anterior aspect of the head of the humerus, beginning at the anterior border of the acromion. The superficial and deep fasciae are incised the fibers of the deltoid muscle separated, and the capsule is opened under direct vision. A tube is inserted down to the joint and fixed to the skin incision by silkworm gut sutures.

Posterior Incision—Technic.—This incision begins at the base of the spine of the scapula and extends for a distance of three inches downward and outward in line with the fibers of the deltoid muscle. The muscle is divided longitudinally revealing the short external rotators of the shoulder joint. Dissection is carried between the infraspinatus and teres minor muscles just medial to the greater tubercle of the humerus. The capsule is exposed incised, and treated in the same manner as following the anterior incision.

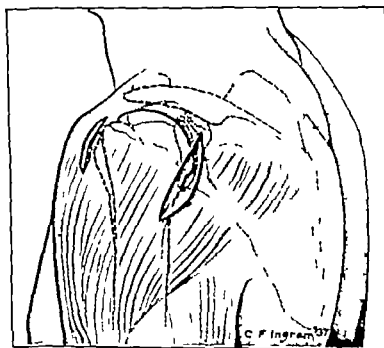

Fig. 182.—Anterior and posterior drainage of shoulder

After Treatment.—The shoulder is supported by a splint which holds the joint in 135 degrees' abduction. When acute symptoms have subsided, physical therapy should be instituted.

ELBOW

Aspiration

To aspirate the elbow the joint should be held in acute flexion and the needle inserted on the posterior aspect immediately lateral to the olecranon. In attenuated infections the joint may be effectively treated by irrigation.

Drainage

Drainage is accomplished preferably by either the medial or lateral approaches, or by both

Medial Incision—Technic.—An incision is made directly over the internal condyle, from two inches above to one inch below the joint. By this approach the ulnar nerve, which lies behind the internal condyle is avoided. The superficial and deep fasciae are incised and the space between the triceps muscle posteriorly and brachialis anteriorly is developed. The periosteum is elevated downward and laterally to the joint. The capsule is opened and spread wide with forceps, and a tube of petrolatum gauze is inserted for drainage

Lateral Incision—Technic.—This incision extends from two inches above to one inch below the external condyle. The triceps and extensor carpi radialis longus muscles are separated and raised subperiosteally exposing the capsule. Injury to the radial nerve as it curves anteriorly is avoided by dissection close to the bone. The capsule is incised freely and a petrolatum wick is inserted to maintain drainage

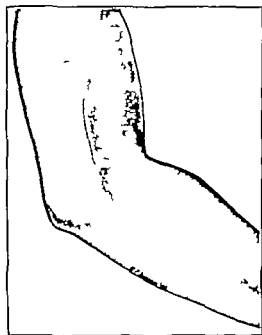

Fig. 184.

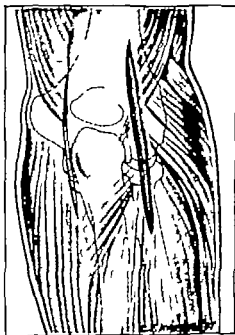

Fig. 185.

Fig. 184.—Line of skin incision for lateral drainage of elbow

Fig. 185.—Incision on each side of triceps aponeurosis for posterior drainage of elbow

The posterior compartment also may be drained through this incision by dissection posteriorly along the humerus and elevation of the attachment of the triceps from the lateral surface of the humerus.

Posterior Incision—Technic.—Parallel longitudinal incisions are begun on each side of the olecranon process and continued proximally for three inches. The incisions are extended through the medial and lateral borders of the triceps aponeurosis into the posterior compartment of the elbow joint. Care should be exercised to avoid injury to the ulnar nerve as it passes across the posterior aspect of the medial condyle of the humerus.

After Treatment.—A simple splint is applied, holding the joint at an angle of 90 degrees, with the forearm in supination. If the process is acute, hot wet dressings may give material relief and reduce or prevent cellulitis. As the articular surfaces are closely approximated, permanently restricted motion from fibrous ankylosis, extra-articular contracture, or bony ankylosis may result.

WRIST

Aspiration

For aspiration of the wrist, the needle is inserted into the joint from the dorsal aspect just medial to the anatomic snuffbox (See Fig 182)

Drainage

Drainage is accomplished by a medial lateral or posterior incision. Caution should be exercised to avoid opening the tendon sheaths, as teno-synovitis may be a serious complication.

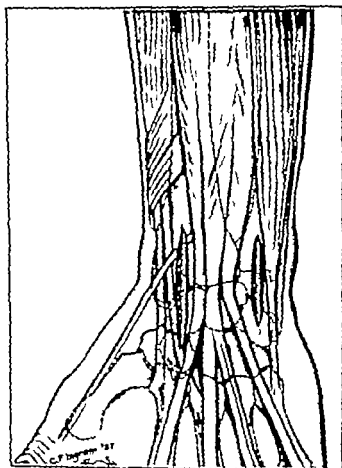

FIG. 183.—Incisions for dorsal drainage of wrist joint.

Lateral Incision—Technic.—A lateral incision two inches in length is made between the tendons of the abductor pollicis longus and extensor pollicis brevis, and the extensor pollicis longus muscle, into the anatomic snuffbox. The radial artery which passes to the dorsum of the wrist, is retracted. The radial collateral ligament and synovium are incised longitudinally. A petrolatum wick is inserted for drainage.

Medial Incision—Technic.—A two-inch incision is made over the head of the ulna on the medial aspect of the wrist, between the flexor and extensor carpi ulnaris tendons. The ulnar collateral ligament and synovium are exposed and incised just distal to the styloid process. The attachment of the triangular intra articular cartilage to the styloid process of the ulna must not be disturbed.

Dorsal Incision—Technic.—This incision, two inches long passes through the dorsal carpal ligament, thence between the tendons of the extensor pollicis longus and the extensor indicis proprius, or on the inner side, between the extensor carpi ulnaris and extensor digiti quinti proprius.

After Treatment.—The wrist is held in dorsiflexion or extension by a cock up splint to permit free motion of the fingers and metacarpophalangeal joints. Hot wet dressings are applied continuously for several days. Active motion is instituted as soon as the process subsides and is practiced consistently until function becomes relatively normal.

WOUNDS OF JOINTS

Wars provide the impetus for a tremendous advancement in the treatment of contaminated or septic wounds. World War II was no exception, and the treatment of wounds of joints shared in this progress in no small measure. The present discussion will deal largely with the newer concepts of treatment with particular reference to wounds of the knee. In most other joints, such as the foot and ankle, elbow or wrist the problem is chiefly that of a compound fracture.

Following World War I, Willems described a treatment of gunshot wounds of joints which, in cases observed early, consisted of debridement of the wound, removal of foreign bodies and devitalized tissue and, finally lavage of the joint and closure of the wound. In late cases, the wound was packed open. Upon these points, there was little disagreement among the majority of orthopedic surgeons. The after treatment which Willems recommended however was less widely accepted. He advocated immediate mobilization of the joint, with active motion every one or two hours during both day and night. Even in the presence of extensively draining wounds and sinuses, motion was encouraged in an endeavor to force the infectious material out of the joint. We mention Willems' treatment here only to condemn it and record it as a thing of the past.

Joints, particularly the knee joint with its extensive synovial lining possess considerably more immunity to infection than do bones, tendons, or perarticular structures. Wounds of the joint have been observed wherein the synovial membrane and capsule have been closed tightly without infection, only to have an extra-articular abscess form in the subcutaneous structures. Formerly primary closure of wounds of joints was followed by a disappointing number of infections. Chemotherapy and antibiotic therapy have now made it possible to close the majority of wounds of joints provided early and adequate surgery is carried out.

Burns, Young and Muller observed a remarkable lack of gram positive infections in an extensive series of war wounds of the knee joint which were treated by penicillin. Rather the majority of infections were caused by gram

negative organisms of the coli group and by *B. proteus*. Even suppurative infections were considerably less severe than one might expect, usually being of a subacute nature.

Hampton obtained very satisfactory results even in potential or established infections of war wounds of knee joints by debridement, introduction of antibiotics and closure of the synovium. Adapting Hampton's war experiences to civilian life, we have drawn heavily from this source in the preparation of the subsequent section.

The choice of treatment for wounds of joints depends upon two factors—the time element and the type of the wound. The time element assumes far less importance in wounds of joints in determining the advisability of surgery and closure of wounds, than in injuries elsewhere, if one anticipates preserving motion the synovium should be closed. Exposed joints are certain to develop mixed infections and the exposed cartilage degenerates rapidly. With the exceptions to be mentioned later the duration of the wound plays a relatively minor role.

Wounds of joints may be classified as Type I, II, and III. In a Type I wound injury of the soft tissues is of minor degree and for practical purposes, injury to bone or joint surfaces is nil. A puncture wound from falling on a nail, cotton stalk, or other jagged object, might cause a Type I injury. An other common example is a through-and-through bullet wound.

In Type II wounds, the soft tissue damage may be relatively extensive, though maceration and necrosis is only slight and little foreign material is present in the joint or soft structures. Common examples of this type of wound are the average compound fracture of the patella, and a bullet wound involving the bone to a moderate or extensive degree, the bullet being lodged in or near the joint.

Type III wounds are those wherein the soft tissue damage is severe, foreign material is present in the wound, there is considerable necrosis of tissue and the synovial membrane and capsule are widely lacerated. In addition the bone injury is frequently extensive. A close range shotgun wound is an example of this type of injury. For a wound to fall in this category damage must be sufficiently severe to conclude that preservation of a functional or movable joint is improbable.

Treatment of Type I Wounds.—In most Type I injuries, treatment may be relatively conservative. Small puncture wounds, such as those made from a nail, need not be explored if one is fairly certain that foreign material does not remain in the soft tissue or in the joint. This is also true of through and through bullet wounds. If loose particles of bone or foreign material are free in the joint, treatment should be carried out as for a Type II wound.

A chemotherapeutic or antibiotic agent should be administered both locally and parenterally and the joint should be immobilized. A distended joint should be aspirated to permit one to determine the type of fluid and whether any pathogenic organisms are present. Aspiration should be repeated as often as necessary to evacuate the fluid from the joint. If the fluid is kept at a minimum pain is materially relieved and flexion contracture is less likely. To allow a hemarthrosis to persist indefinitely is to invite a residual and stubborn synovitis which may prolong recovery.

After Treatment.—(See below)

Treatment of Type II Wounds—The external wound is treated by the usual methods of preparation and debridement (p 374) While the damaged tissues are being excised, the gloved hand should not come in contact with the joint and, prior to entering the joint, the instruments should be changed. With closure in mind the contused edges of the synovial membrane and capsule are trimmed away as conservatively as possible The joint is thoroughly explored and debrided of blood clots, loose particles of cartilage, comminuted fragments of bone and foreign bodies. Metallic bodies buried in the bone, if readily accessible, are removed with the adjacent devitalized bony tissue if exposure is difficult or must be extensive foreign bodies may be left in situ and removed later, if necessary Metallic bodies lodged in the condyles of the femur or tibia some distance from the joint should not be disturbed their removal would necessitate an extensive exposure of cancellous bone, materially increase the operative trauma and perhaps tip the scales in favor of an infected joint.

The joint should be carefully examined with a view to ultimate restoration of function. All bone edges are smoothed and the joint is then irrigated with copious quantities of normal saline solution to remove minute fragments of debris Prior to closure the vessels are ligated. The synovial membrane should be closed with a plain catgut suture preferably so inserted that none of the suture material enters the joint Antibiotics are introduced with a needle through the closed synovium into the joint. If introduced prior to closure, most of the fluid will escape If loss of tissue precludes closure of the synovial membrane or capsule, a flap of fascia or skin should be shifted to eradicate the defect. In many cases, the skin may also be closed. If the superficial portion of the wound is left open secondary closure may be possible on the fourth or fifth day

After Treatment.—The joint is immobilized and maintained in the optimum position by means of a Buck's extension. In addition systemic treatment is carried out as for a septic patient (p 11)

The presence or absence of infection is determined by the constitutional reaction of the patient, with particular reference to the temperature and pulse, by the local manifestations of inflammation in the joint, and by cultures from the fluid aspirated from the joint. In order to maintain the fluid in the knee at a minimum level, aspiration every twenty four to forty-eight hours may be necessary On these occasions chemotherapeutic or antibiotic agents may be introduced into the joint.

Even though the reaction may be of slight degree, restoration of motion in the joint should not begin prior to two weeks, and usually not before three weeks. Convalescence, however may be materially facilitated by active contraction to maintain muscle tone This may be accomplished without moving the joint. The patient is first taught to move the patella voluntarily by contraction of the quadriceps muscle on the normal side, and then to apply this to the affected extremity Passive and active motion may be instituted after all acute symptoms have subsided

Function cannot be coerced, but must be induced slowly otherwise, a reaction will take place which may cause an exacerbation of the infection or a residual synovitis, and defeat the purpose of treatment. Exercise is practiced

three hours, beginning cautiously. For this purpose, the extremity may need in a Thomas splint with a hinge at the knee (Fig 60), and an over apparatus utilized, as in the postoperative treatment of arthroplasty of knee. Special exercises should be carried out to restore the normal power of quadriceps muscles as rapidly as possible. When walking is permitted, a vol d'al or drop ring catch knee brace (Fig 20) should be applied to permit gradual increase of the range of motion. A tendency toward flexion deformity exists even following the establishment of a functional range of motion. This may be overcome through the use of a long night splint for several weeks after symptoms subside. The night splint and brace are not discarded until a satisfactory range of active motion, particularly extension, is restored.

Treatment of Type III Wounds.—In the majority of Type III wounds, infection is a distinct possibility, or even a probability and restoration of a movable joint is a remote possibility. To the point of care, the treatment is identical to that described for a Type II wound. If the wound is fresh and the joint surfaces are irreparably damaged, primary closure may be considered.

After completion of surgery, three alternatives are then available. First, the synovium may be closed, without closure of the subcutaneous structures and

Second the original wound may be drained by means of a loosely packed petrolatum gauze. On the fourth or fifth day the wound is dressed aseptically upon clinical observation only; it appears clean; it may be closed secondarily. Third, the joint may be drained through parallel anterior incisions and posterolateral and posterolateral incisions. All wounds are kept open with petrolatum gauze down to but not within the joint.

The choice between these procedures depends less upon the time element than the type of the wound also upon the thoroughness with which surgery has been carried out. In close range shotgun wounds, for example, adequate débridement may be anatomically impracticable or impossible; thus, infection of some degree is inevitable and incision and drainage are in order. The possibility of gas gangrene must be considered. If one is in doubt as to the proper treatment, temporary drainage followed on the fourth or fifth day by a secondary closure is a safe alternative. Severe wounds should be closed completely if less than six hours old and thorough debridement is possible.

In the presence of actual or potential infection of a Type III wound, every attempt should be made to remove metallic fragments imbedded in the bone near the joint. Otherwise these bodies will serve as a constant source of irritation, maintaining drainage and leading to the formation of sinuses.

After Treatment.—(See above)

Subacute or Chronic Infection

Hampton employed essentially the technic outlined above for Type II infections, for war wounds of knee joints with potential or established sepsis, namely, exposure, thorough removal of devitalized tissue and blood clot, closure of the synovium or capsule, instillation of antibiotics and immobilization of the joint. This management was applied regardless of the time interval between injury and the initial treatment. Closure of the synovium and the success of the procedure was, of course, predicated on adequate excisional surgery and on



Fig. 187.—A Infected joint with purulent material draining from open granulating wound fifteen days after injury. B Joint visualized through anteromedial incision. Quadriceps pouch filled with debris and fibrinous exudate. Comminuted fracture of patella with degenerated cartilage poorly visualized. Small piece of cloth, removed from joint, is shown on gauze at left of incision. (From Hampton, O. P. Jr. *J. Bone & Joint Surg.* 28: 600 1946.)



Fig. 188.—Same as Fig. 187. A Patella has been removed joint cleaned and synovial membrane sutured and joint is being filled with penicillin. B Fragments of patella, a bit of cloth, and some of the fibrinous exudate. (From Hampton, O. P. Jr. *J. Bone & Joint Surg.* 28: 600 1946.)



Fig. 189.—Same as Fig. 187. A Parallel incisions in skin closed. B Wounds healed, satisfactory range of motion three and one-half weeks after operation. (From Hampton, O. P. Jr. *J. Bone & Joint Surg.* 28: 600 1946.)



Fig. 100.—A Suppurative arthritis of the knee joint of three weeks' duration, superimposed on a comminuted fracture of condyles and supracondylar region of femur. Patient also had a laceration of patellar tendon. Knee ready for surgery. B, Hopelessly destroyed joint surfaces. C Resected portions of articular surfaces of femoral and tibial condyles. (From Hampton, O. P., Jr. J Bone & Joint Surg. 23: 650 1941.)

Fig. 101.—Same as Fig. 100. Roentgenograms of resected knee. Patient obtained a firm fusion. The object of above technic, however, was control of sepsis with wound healing not primarily arthrodesis. Osteomyelitis of tibia and femur.

a sufficiently well preserved joint to anticipate motion. Wounds were left open only when all hope of a functional joint were abandoned.

In order to eradicate or prevent continued drainage and sepsis, or in joints that were hopelessly destroyed, Hampton resorted to resection and fusion, in most instances, thereby promoting early healing. The extent of the bone loss or destruction determined the extent of excision and the resultant shortening ordinarily about one and one-half inches.

In civilian practice, resection, we believe is indicated for chronic sepsis of the knee only in lieu of amputation. Certainly with a partially ankylosed joint in a poor position, destruction of joint surfaces, and persistent drainage from a low grade infection, the procedure would be worth while. Unless shortening is extreme (more than 2 or 2½ inches) the function would be superior to a mid thigh amputation and an artificial limb.

References

- Badgley C. E., et al.: Study of the End Results in 113 Cases of Septic Hips, *J Bone & Joint Surg* 18 1047 1936.
- Brackett, E. G. and Osgood, R. B. The Popliteal Incision for the Removal of Joint Mice in the Posterior Capsule of the Knee Joint: a Report of Cases, *Boston M. & S. J* 185 975 1911.
- Burns, R. H., Young R. H., and Muller G. M. Wounds of the Knee-Joint, *Lancet* 1 551 1945.
- Buxton, St. J. D. Gunshot Wounds of the Knee-Joint (Hunterian Lecture) *Lancet* 1 681, 1944.
- Carney P. W., Fitts, W. T. Jr., and Kirby C. K. Gunshot Wounds of the Major Joints, *J Bone & Joint Surg* 28 607 1946.
- Cotton F. J. Disinfection of Septic Joints, *J Bone & Joint Surg* 8: 595 1926.
- David, S. D. Experimental Incision on the Cadaver for Drainage of the Ankle Joint, *J Bone & Joint Surg* 5 480 1923.
- Freiberg J. A., and Perlman Robert. Pelvic Abscesses Associated with Acute Purulent Infection of the Hip Joint, *J Bone & Joint Surg* 18 417 1936.
- Girdlestone G. R. Acute Pyogenic Arthritis of the Hip. Operation Giving Free Access and Effective Drainage *Lancet* 1 419 1943.
- Hamilton J. F. Diagnosis and Management of Gonococcal Arthritis, With Emphasis on the Use of Ammonium O-Iodoxybenzoate *South. M. J* 29 791, 1936.
- Hampton, O. P. Jr. Observations on the Management of Suppurative Arthritis of the Knee Joint *Am. J Surg* 74 631 1941.
- Hampton O. P. Jr. The Management of Penetrating Wounds and Suppurative Arthritis of the Knee Joint in the Mediterranean Theater of Operations, *J Bone & Joint Surg* 28 659 1946.
- Harmon, P. H. Surgical Treatment of the Residual Deformity from Suppurative Arthritis of the Hip Occurring in Young Children, *J Bone & Joint Surg* 24 576, 1942.
- Harmon, P. H., and Adams, O. O.: Pyogenic Cystitis. End Results and Considerations of Diagnosis and Treatment *Surg., Gynec. & Obst.* 78 371, 1944.
- Henderson, Melvin B. Posterolateral Incision for the Removal of Loose Bodies from the Posterior Compartment of the Knee-Joint, *Surg. Gynec. Obst.* 33 698, 1921.
- Jones, Hugh Toland. The Treatment of Acute Purulent Arthritis by Joint Washing and Closure, *J Bone & Joint Surg* 17 559 1935.
- Jones, H. T. The Treatment of Acute Purulent Arthritis by Joint Washing and Closure *J Bone & Joint Surg* 17 559 1935.
- Key J. A. Joint Infection and Arthritis (Except Tuberculosis) *Bancroft & Murray Surgical Treatment*, Philadelphia, 1945 J. B. Lippincott Co.
- Key J. A. Penicillin and Sulfonamides in the Treatment of Osteomyelitis and Pyogenic Arthritis, *Bull. New York Acad. Med.* 21 87 1945.
- Ober Frank B. Posterior Arthrotomy of the Hip Joint. Report of Five Cases, *J. A. M. A.* 83 1500 1924.
- Putti, V. La capsulotomia Poplitea. Mella. Cura Della Retrazioni Fles. Serie del Ginocchio *Chir. d. org. di movimento* 5 1, 1921.
- Willems, C. Immediate Active Mobilization in the Treatment of Gunshot Wounds of the Joints, *M. Rec.* 25 9.3 1919.
- Treatment of Purulent Arthritis by Wide Arthrotomy Followed by Immediate Active Mobilization, *Surg. Gynec. Obst.* 29 546, 1919.

CHAPTER VI

TRAUMATIC AFFECTIONS OF JOINTS

Lesions of joints in which trauma plays a part constitute a large group of joint affections. These lesions may be classified as follows

1 Acute traumatic arthritis or synovitis with progressive pathologic changes induced solely by trauma as sprained ankle or ruptured internal semilunar cartilage

2 Arthritis associated with other clinical entities in which trauma may have been the instigating agent although symptoms referable to the primary injury have subsided as in Kummell's disease or Kienboeck's disease

3 Arthritis in which trauma is a definite factor in exaggerating or producing symptoms of other pathologic entities already present as low grade infectious arthritis, gout, hypertrophic arthritis or osteoarthritis and syphilis.

Only those lesions of the first and second groups which require surgery will be discussed herein. The third group of affections is described in Chapter VIII.

INTERNAL DERANGEMENTS OF JOINTS

'Internal derangement' is now loosely applied categorically to a variety of intra-articular and extra-articular disturbances, usually of traumatic origin, which interfere with the mechanics or function of a joint. The term is also utilized as a diagnosis to indicate a mechanical impediment whose exact origin is obscure. Although symptoms similar to those produced by derangements of traumatic origin may arise from intra-articular tumors or other lesions, the latter are not regarded as strictly internal derangements.

Internal derangements are by far most common in the knee, although they are also observed in the hip, elbow, temporomandibular and other joints. Because of their preponderance those of the knee will receive detailed attention.

In order that the rationale of treatment may be better understood, in the subsequent section we shall discuss in detail the anatomy and function of the knee. Heretofore, a great deal of confusion has existed even as to the anatomy of the joint. This difference has been reflected in the variety of opinions regarding the proper therapy. The standard text descriptions of internal derangements which antedate World War II are likely to be incomplete, inadequate and even erroneous.

Certain fundamental postulates of the anatomy and function of the structures about the knee were set forth in 1940 by Brantigan and Voshell. Abbott and his associates in 1944 contributed to this subject. These basic concepts, correlated with the vast amount of the information gleaned from surgery of the knee during World War II, provide a background for some changes in our ideas of proper therapy. A particularly large series of cases are reported in 'Orthopaedic Surgery in the Army Air Forces During World War II,' by Shands, Luck, Smith, and Lacey. Smillie has written an excellent treatise on 'Injuries to the Knee Joint,' drawn from his vast military experience. The reader may

well refer to this last work for up-to-date details. We have drawn heavily from the above sources in the preparation of the subsequent section interspersing our own war experiences and a fairly substantial series of cases from civilian life. For pedagogic reasons we will try to avoid the extremes of controversy and make our statements as specific and dogmatic as possible.

Anatomy and Function of Structures About the Knee Joint

To prevent repetition in subsequent sections of this chapter the basic concepts of the anatomy of the knee joint promulgated by Brantigan and Voeshell, and by Abbott and associates, will be presented. Their observations would seem to settle most of the major points of difference regarding this subject.

Motion of a Normal Joint—The architecture of the bones and the arrangement of the ligaments provide a rotary locking of the knee on complete extension. At this point, all of the ligaments are taut, the cartilages being snugly compressed between the condyles of the femur and tibia; neither rotation, anteroposterior gliding nor lateral motion can be elicited. With the first few degrees of flexion the tibia rotates 1 to 3 degrees on the femur and the fibular collateral ligament relaxes, remaining relaxed as the joint is flexed. The other ligaments remain taut, though not tense, throughout flexion. With the joint flexed, rotation varies from 6 to 24 degrees. The degree of lateral motion is greatest between 150 and 180 degrees. At 90 degrees, 4 to 9 degrees of lateral motion is present. In normal joints, there is a certain amount of abduction and adduction rocking of the tibia on the femur, some anteroposterior movement, and a very minimal degree of mediolateral motion. Only when the integrity of the ligaments is violated do these nonfunctional movements assume importance in crease in degree and assume clinical and pathologic stature.

The bony architecture as well as the arrangement of the ligamentous structures, provides for rotation of the femur on the tibia. In the beginning of flexion, the femoral condyles roll backward on the tibial condyles, together with the semilunar cartilages. The amount of displacement is considerably more on the lateral side than on the medial side; the relaxation of the lateral ligament permits this greater excursion. This discrepancy in displacement indicates the rotation of the femur on the tibia, thus, the medial femoral condyle must be considered the axis of rotation of the knee joint.

Hyperextension is prevented by both collateral ligaments, both cruciate ligaments, the posterior aspect of the articular capsule, the oblique popliteal ligament, the anterior aspect of the semilunar cartilages, and particularly the architecture of the condyles of the femur.

Hyperflexion is prevented by the cruciate ligaments, the posterior portions of the semilunar cartilages, the femoral attachment of the posterior aspect of the capsule, the femoral attachments of the gastrocnemius muscle, and the architecture of the femur. The cruciate ligaments play a particularly important role in both hyperextension and hyperflexion. The action of all of the muscles which pass across the knee joint likewise assumes special significance.

Stability of the Knee Joint

To assign a superlative role to any of the structures which stabilize the knee joint would be to disregard the emphasis which Brantigan and Voeshell place

upon the inter relation and importance of all structures. A normal functioning knee joint calls for complete function of the muscles and tendons, the articular capsule, the cruciate ligaments, the lateral ligaments, and normal contour and relationships of the femur and tibia.

Muscles and Tendons—The muscles and tendons which pass across the knee joint provide a stabilizing agent susceptible to some active control. In this regard the quadriceps muscle is paramount, though the three more frail members of this group of four (medial and lateral hamstring muscles, and gastrocnemius) should not be overlooked.

Smillie particularly stresses the importance of the quadriceps muscle in its relation to disability and rehabilitation. The extremely rapid loss of tone strength, and voluntary control of the quadriceps group, commonly observed, is out of proportion to muscle atrophy observed in other portions of the body and is unexplainable. Atrophy of this structure leads to a vicious cycle of pathologic changes. Following injury and subsequent effusion a reflex activity inhibits the quadriceps and produces quadriceps atrophy. With weight bearing the active protection of the muscles is lost thereby subjecting the passive stabilizing elements of the joint to trauma and stretching. This irritation increases the effusion, the effusion demands further immobilization and inactivity which in turn produces further atrophy of the muscles, and another round through the vicious cycle. A reversal of this process can be anticipated only when the muscular action, tone, and coordination are returned to normal by nonweight bearing weight resisting exercises. This is a logical explanation of the emphasis placed on quadriceps exercises in the rehabilitation following injuries to the knee.

In estimating the regression of a quadriceps muscle, or its progress and recovery, the key portion of the quadriceps muscle is the vastus medialis. Consequently, measurements of the circumference of the middle third of the thigh provide a less accurate check than an inspection of the thigh muscles with the knee joint actively extended. The vastus medialis plays a particularly important role in the restoration of the last few degrees of extension of the joint, i.e. that portion of the active motion which returns last and requires such sedulous efforts on the part of the patient to regain.

Contour of the Bones—For the other stabilizing elements of the knee joint, particularly the passive elements to function properly, the contour of the articular surfaces must be normal and the variations from normal alignment of the extremity as a whole must be minimal. The clinical entities of the articular surfaces responsible for instability such as malunited fractures of the tibial plateau or femoral condyles and anterior tilting of the tibial plateau secondary to growth disturbances, are discussed elsewhere.

Ligaments and Capsule.—The articular capsule and the ligaments of the knee joint play an important, but passive role in controlling the stability of the joint. The results of experiments by Brantigan and Voshell may be summarized as follows:

Lateral and rotary motion of the knee joint in extension is controlled by the capsule, collateral ligaments, and cruciate ligaments; in flexion, by the same structures minus the fibular collateral ligament.

' Forward gliding of the tibia on the femur is controlled by the anterior cruciate ligament

Backward gliding of the tibia on the femur is controlled by the posterior cruciate ligament

The role of these structures in controlling hyperextension and hyperflexion has been previously noted

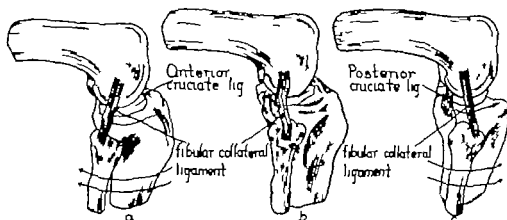

Fig. 192.—Bony architecture and arrangement of ligaments permit rotation of tibia on femur. *A*, *O* External lateral ligament is taut on both external and internal rotation of tibia on femur. *B* With neutral rotation in flexed position, external lateral ligament is relaxed but becomes taut on complete extension. (From Brantigan, O. C. and Voshell, A. P. *J Bone & Joint Surg.* 33 44 1941.)

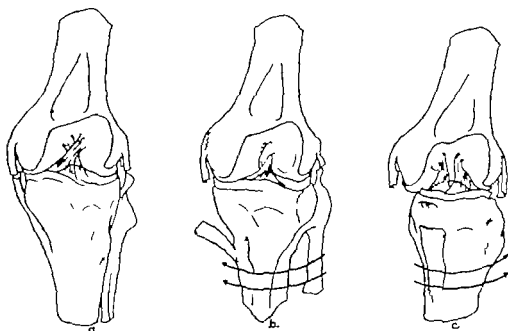

Fig. 193.—Stripped joint with both lateral ligaments divided. *A*, There is little or no abnormal lateral motion. *B* Twisting of cruciate ligaments on themselves limits internal rotation of tibia on femur. *C* Free lateral rotation of tibia on femur as cruciate ligaments untwist. (From Brantigan, O. C. and Voshell, A. P. *J Bone & Joint Surg.* 33 44, 1941.)

It should be pointed out that the cruciate ligaments in their crossed positions prevent abnormal medial rotation of the tibia on the femur by twisting on themselves. Despite the loss in continuity of the collateral ligaments, abnormal medial rotation of the tibia on the femur is prevented by this anatomy; however, external rotation, wherein the cruciate ligaments are untwisted, is

possible to 180 degrees. Since some portion of the medial collateral ligament is taut in all phases of motion, this structure, together with the cruciate ligaments, has an active part in the control of rotation.

Inter relation of these two sets of ligaments is again demonstrated by their experiments on lateral motion of the knee joint. Contrary to previous opinion, the cruciate ligaments have a highly important function. Even though both collateral ligaments are cut, if the cruciate ligaments are intact, the joint is laterally stable. If, however, both cruciate ligaments are divided, while the collateral ligaments remain intact, lateral instability is rather marked.

In general, the experiments of Brantigan and Voshell show that the tibial collateral and the anterior cruciate ligaments probably add more stability to the knee joint than do the other two, it should be emphasized, however, that the close inter relationship of all the ligaments and the capsule is the chief factor in stability rather than any one ligament.

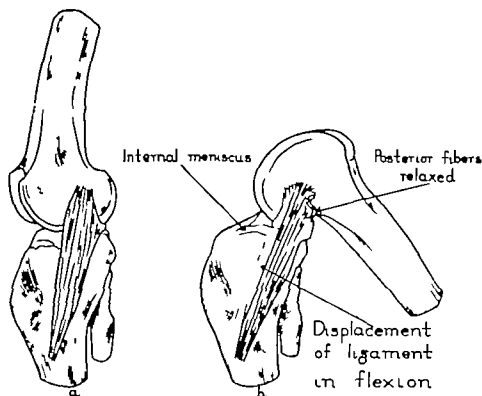

Fig. 191.—Joint stripped to reveal internal lateral ligament. A, Anterior, postero-superior, and postero-inferior portions of ligaments are tense with joint in extension. B, On flexion and extension, ligament slides backward and forward on tibia. In flexion, posterior oblique portions are relaxed. Note that ligament attaches 4.5 cm. distal to joint. (From Brantigan O. C., and Voshell A. F. *J Bone & Joint Surg.* 23: 44, 1941.)

Abbott and associates point out that standard textbook descriptions of the internal lateral ligament are usually inadequate. They ordinarily illustrate only the anterior superficial portion of the ligament and do not emphasize the posterosuperior and posteroinferior oblique portions of the ligaments that are attached to the rear of the tibia and play such an important part in controlling rotation. These posterior segments form a more or less hemispherical pouch that grasps the posterior half of the medial femoral condyle in an accurately fitting half bucket. This portion being tense on extension, if ruptured can be expected to produce considerable instability to the extended knee. In addition they call attention to an anterior deep portion of the internal lateral

ligament which, though definitely blended to the superficial part, is a distinct entity. This ligament is shorter than the superficial one and, contrary to the findings of Brantigan and Voshell, does blend with the margin of the semilunar cartilage. These deep fibers stabilize the medial meniscus and prevent its being trapped between the condyles on motion. Even though the fibular collateral ligament is relaxed in flexion it is an important factor in preventing medial and lateral rotation of the knee joint. While this ligament must be relaxed to permit the normal degree of rotation it does become tight beyond the normal range of rotation and, consequently in a degree contributes its portion to the stability of the joint.

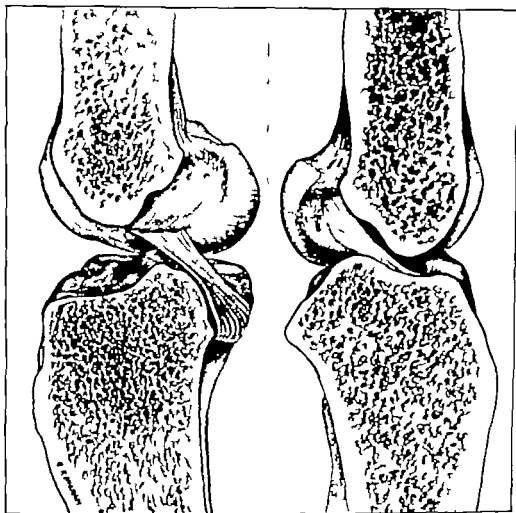

Fig. 195.—Cross section showing anatomy of posterior and anterior cruciate ligaments, respectively.

The fact that the cruciate ligaments are set in the joint in both an anteroposterior and a mediolateral, oblique plane, accounts for their importance in stabilizing the joint, not only in an anteroposterior plane, but also as to lateral stability and rotation. Abbott differs with Brantigan and Voshell as to the tautness of the anterior cruciate ligament, maintaining that it is slightly relaxed after the first degrees of flexion and that otherwise rotation of the femoral condyle would not be possible. It does, however act as the anchor chain which prevents undue freedom of the lateral condyle. The laxity allows a normal

amount of rotation and some degree of adduction. On extension the taut anterior cruciate ligament anchors the lateral condyle anteriorly such that hyperextension is only possible by a simultaneous medial rotation of the femur on the tibia. This last movement is accomplished by a backward displacement of the medial femoral condyle and therewith the final tightening of all the ligaments. The posterior cruciate ligament assumes importance in that it stabilizes the medial femoral condyle throughout flexion limiting the degree of rotation of the femur on the tibia and the amount of abduction of the tibia on the femur. Both cruciate ligaments, of course, stabilize the anteroposterior elements of the joint.

In injured knees there is again some difference among anatomists as to the value of isolated ligaments in stabilizing the joint. Abbott and associates agree with Palmer that section of the tibial collateral ligament does allow some abduction movement of the tibia in contrast with the statements made by Brantigan and Voshell. This occurs only after the joint is flexed a few degrees. The division of this ligament also permits some increase in rotation (approximately 15 degrees).

If only the anterior cruciate ligament is ruptured, there is a slight increase in the anterior drawer sign and an increase in extension past 180 degrees, also a slight increase of lateral rotation of the tibia on the femur. The anterior drawer sign becomes maximal if the tibial collateral ligament is stretched or ruptured, and with this increase abduction rocking is markedly increased to as much as 30 degrees on marked flexion and to even 10 or 15 degrees with the knee fully extended.

The Mode of Injury of Ligaments of the Knee Joint

The more common mechanisms, according to Abbott are as follows:

Hyperextension—this stretches the posterior capsule and perhaps even ruptures a few fibers of the posterior cruciate ligament. The major injury is a rupture of the anterior cruciate ligament.

Abduction flexion external rotation—most commonly this produces in minimal injuries, a tear of the superficial portion of the tibial collateral ligament, particularly its attachment to the femur. Further tearing may produce a complete rupture of both superficial and deep fibers, and secondarily a fraying of the anterior cruciate ligament particularly at its superior insertion. The mechanism of this latter injury is a matter of rotation. As the lateral femoral condyle rotates medially the anterior cruciate ligament is stretched over the medial edge of the condyle and it must bow medially stretch, or rupture. From this same injury we get medial tears of the semilunar cartilage and, in elderly people, fracture of the tibial condyle.

Adduction internal rotation and flexion—in this injury the fibular collateral ligament and the anterior cruciate ligament and perhaps even the tendon of the popliteus muscle sustain the injury.

Anteroposterior displacement—on forceful posterior displacement of the tibia with the joint flexed the posterior cruciate ligament is torn on anterior displacement the anterior ligament is involved.

Anatomy and Function of the Semilunar Cartilages—Voshell and Brantigan point out reasons why the medial semilunar cartilage is injured so

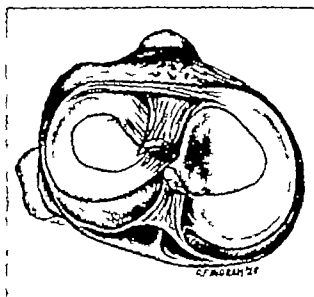

Fig. 190.—Superior view of tibial plateau. The lateral semilunar cartilage is smaller in diameter thicker about the periphery wider in body and is more mobile than the medial meniscus.

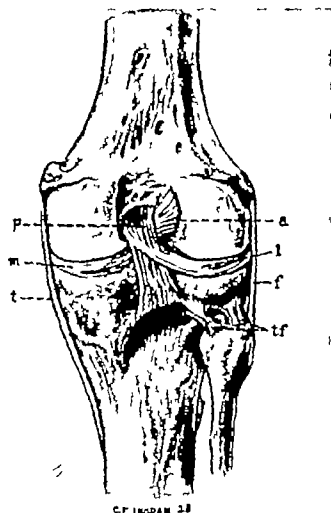

Fig. 197.—Posterior view of stripped knee joint. Internal lateral ligament (t) attaches well distally on the tibia. Ligament of Wrisberg (l) attaches to posterior aspect of external semilunar cartilage, passes behind posterior cruciate ligament, and inserts into medial femoral condyle, thereby stabilizing the lateral cartilage. Ligament of Humphry occupies a somewhat similar position in front of posterior cruciate ligament (p). m, Internal semilunar cartilage. a, Anterior cruciate ligament. f, External lateral ligament. tf, Tibial fibular ligament.

much more often than the lateral. The lateral cartilage is smaller in diameter, thicker about the periphery, wider in body, and is more mobile than the medial, it is attached to the anterior cruciate ligament, the posterior cruciate ligament, and, if present, posteriorly to the medial condyle of the femur by the ligaments of Humphry and Wrisberg. It is separated from the fibular collateral ligament by the popliteus tendon.

The medial semilunar cartilage is much larger in diameter, thinner about the periphery, narrower in body, and has no fibrous tissue attachment to either cruciate ligament. It is closely related by areolar tissue to the tibial collateral ligament, though Brantigan and Voshell do not admit the existence of any strong, fibrous tissue attachment to the internal lateral ligament. (This is still a point of controversy.) The area enclosed by the medial meniscus is several times larger than the circle enclosed by the lateral cartilage. The cartilages are blended intimately with both the synovial membrane and the true capsule, other than where the lateral meniscus is separated from the capsule by the popliteus tendon.

Various functions have been ascribed to the semilunar cartilages, these functions are not too important, however as the knee functions fairly well without them. Their functions are variously described as follows: (1) to serve as shock absorbers between the condyles of the femur and tibia on hyperflexion and hyperextension; (2) to prevent impingement of the adjacent soft tissues (capsule and synovium) between the femoral and tibial condyles, i.e., filling the space between the periphery of the two bones. (Brantigan and Voshell in roentgenograms of 100 knees noted the average as follows: medial side 0.53 mm. lateral side 3.48 mm.) (3) to distribute the synovial fluid evenly over the articular surface (Walsley and Bruce).

Brantigan and Voshell note that the articular contact between the tibia and femur is always present, thus the menisci do not cushion a blow from above or from below. We would add, however, that the cartilages do in a measure, serve as cushions to the peripheral edges of the femur and tibia on abduction and adduction movements.

ACUTE TRAUMATIC SYNOVITIS

The term 'acute traumatic synovitis' is herein used categorically in much the same manner as the term 'internal derangement of joints' is employed. Acute traumatic synovitis should not be construed as a diagnosis, but rather as a clinical manifestation of some form of joint trauma caused by one of the lesions classed as internal derangements. The pathologic changes which take place in the knee immediately after trauma depend upon the nature, location, and severity of the injury. In view of its function and its vast expanse in the knee joint, the reaction of the synovial membrane assumes particular clinical significance. Following trauma, fluid consisting primarily of large quantities of mucin, forms in the joint from irritation and reaction in the synovial lining cells. This, together with a transudate comprises the fluid elements of the joint effusion. The absence of gross blood in the fluid is evidence that the injury was not sustained by a vascular structure, but is limited to avascular areas, such as the articular cartilage or the avascular portion of a semilunar cartilage.

The presence of gross blood i.e., a hemarthrosis, indicates a rent or injury to the vascular components of the joint i.e. the bone, the cruciate ligaments, the periphery of the cartilage, or the synovial membrane and capsule. Unless damage to the soft structures or bone is extensive, blood inside the joint usually does not coagulate but remains relatively fluid, and may be aspirated without difficulty. The presence of rather gross clots and excessively large globules of fat is indicative though not pathognomonic of a fracture through the joint surface.

With severe distention the normal absorptive and phagocytic action of the synovial lining is impaired. The elements of blood, being foreign to the knee joint, particularly irritate the synovial lining. The normal alkaline reaction of the fluid in the joint changes to acid. With the precipitation of blood colloids and fibrin formation, a situation favorable to the formation of fibrous tissue and adhesions is created. If the synovial membrane is too greatly burdened in cleaning up an overwhelming amount of debris, particularly the blood elements, a chronic synovitis may develop with hypertrophy and proliferation of the synovial folds, and eventual fibrosis.

Rehabilitation of a knee joint depends upon a rapid cessation of this reaction. From an understanding of the above pathology the rationale of the therapy described below is apparent.

It should here again be emphasized that acute synovitis is merely a manifestation of trauma. Every effort should be exerted to establish the primary diagnosis, ascertain the extent of injury to the structure or structures involved, and institute treatment accordingly.

Assuming that roentgenograms are negative and that the history and clinical examination, in the presence of an acute traumatic reaction, make a definite primary diagnosis, the following initial treatment is carried out.

1. A Buck's extension is applied with five to seven pounds of traction. This apparatus is utilized to enforce a degree of immobilization, to allay muscle spasm, and to apply gradual force until the knee is straight. To a degree this is also a diagnostic test in the presence of a classical bucket handle tear which does not become unlocked, complete extension will be impossible.

2. After proper sterile preparation, the contents of the joint are evacuated by aspiration, (a) to relieve pain from a distended capsule, (b) to prevent undue stretching and tension of the synovium capsule and ligaments, (c) to permit one to determine the nature of the fluid contents of the knee, and (d) as a therapeutic measure to relieve the already overburdened synovial membrane of some of its absorptive and scavenger duties. As stated above, this assumes a special significance in the presence of hemorrhage.

3. Hot wet packs are applied. Although their physiologic benefit may be questioned, the packs do provide a measure of comfort and relief and further enforce rest to the joint.

After Treatment—More or less constant pressure is maintained on the joint by means of a pressure bandage. If fluid redistends the joint to a marked degree, aspiration is repeated. As a rule, within one to four days, unless the joint is locked, definite progress as to regression of the reaction is manifested, pain and muscle spasm subside and the joint is in a relatively functional position. At this time, a more definite diagnosis may be possible. The treatment of specific, traumatic entities is described subsequently in this chapter.

Once the acute reaction is under control and if there are no contraindications to rigorous rehabilitation, quadriceps set up exercises are instituted, together with nonweight bearing weight resisting exercises. This is a most important part of the rehabilitation of the joint. Luck divides this convalescent period into three stages (1) the muscle set up or power stage, wherein emphasis is placed upon the maintenance or restoration of muscle power, (2) the mobility stage wherein emphasis is placed upon maintenance or restoration of joint motion, and (3) the coordination stage, during which emphasis is placed upon the restoration of precise, smooth function. Most of the first two stages are carried out while the patient remains in bed, or at best is allowed up on crutches. *The mobility stage should not be started, nor should weight bearing be instituted until the excess synovial fluid has disappeared, and the quadriceps muscle manifests sufficient strength to control the joint adequately.* To do otherwise, invites a recurrence of the synovitis and a vicious cycle of adverse events which lead to a prolonged period of convalescence and rehabilitation (p 249). In the event of a recurrent synovitis, immobilization of the joint and bed rest should be enforced only for a sufficient period to allow subsidence of the fluid in the joint, during this period muscle restoration should be carried out diligently with the knee completely extended. The first two stages of this rehabilitation may require from two to three weeks.

If incomplete tears of the ligaments or indefinite ruptures of the menisci are suspected treatment is carried out as described above with this exception immobilization is enforced by a suspender cast (p 34) as soon as the reaction to trauma subsides. The patient is allowed to bear full weight on the extremity at two weeks. The second and third stages are not begun for six to eight weeks after injury.

LESIONS OF THE SEMILUNAR CARTILAGES

Derangements of the Semilunar Cartilages

Though the semilunar cartilage may be a relatively insignificant structure so far as function is concerned, it assumes paramount importance from a pathologic and clinical standpoint. During World War II, meniscectomy was the most common major operation in orthopedic surgery. In fact, exclusive of minor lesions, damage to the semilunar cartilages was more often incurred by military personnel than any other type of noncombatant joint injury. From this vast source of information newer concepts as to the predisposing factors, the mechanism of tears, the classification of tears and their incidence, the diagnosis of posterior lesions, the value of conservative treatment, the indications for surgery and postoperative care and complications have evolved.

Factors Predisposing to Injury—A relatively high percentage of individuals who sustain injuries to the semilunar cartilages will present one or more of the following closely related predisposing factors:

- 1 Poor knee mechanics. Almost without exception, genu recurvatum is associated with a relatively unstable knee after the first few degrees of flexion. The rotary locking of the knee takes place beyond the normal straight position. Consequently if the recurvatum is as much as 5 or 10 degrees, the knee is unstable to a pronounced degree, even at 180 degrees. This instability manifests itself both in a lateral and a rotary direction. A genu varus or genu valgus

deformity or a tibia vara deformity presents essentially the same amount of instability at 170 to 185 degrees. Disturbed mechanics of other parts of the extremity, as an internal torsion of the tibia or deformities of the feet, do not contribute to the local instability though they do create a certain amount of awkwardness which is not compatible with rigorous athletics, and renders the knee susceptible to injury. Instability secondary to genu valgus is caused by stretching and relaxation of the ligaments. Discrepancies in leg length also present a disturbed mechanics which predisposes knee injuries.

2 Degenerative or congenital abnormalities of the semilunar cartilages. Obviously many semilunar cartilages are subjected to trauma which does not necessarily produce a rent or tear, but is of sufficient magnitude to interfere with the nutrition of the avascular portion of the cartilage. These lesions may be easily recognized from a section of the gross specimen. In cross section the cartilage contains isolated and spotted areas of yellowish tissue intermingled with white fibrocartilage. Obviously such degenerated areas cannot withstand the same degree of trauma as a healthy semilunar cartilage. This is also true of a discoid cartilage.

3 Unstable ligamentous support. Ruptures of the anterior cruciate ligament or internal lateral ligament frequently heal with sufficient instability to predispose an intact cartilage to subsequent injury.

4. Inadequate musculature does not necessarily indicate muscle atrophy. In many young women and in some obese and elderly individuals, joint laxity occurs secondary to loss of muscle tone without superimposed trauma. Unquestionably this renders the knee susceptible to injury and internal derangement.

Normal muscles may be inadequate for a particular situation. Rigorous athletics performed without a proper warm up or without an adequate development of the muscle for the intended sport, or the performance of athletic endeavors in cold weather may be responsible for a momentary quadriceps insufficiency. In an extremely obese individual who has never indulged in athletics the quadriceps may be relatively normal yet still be inadequate for unusual athletic effort. The effect of quadriceps insufficiency secondary to injury has been previously pointed out (p 235).

Mechanism and Classification of Tears.—A rupture or tear of a semilunar cartilage is produced by a torsional or rotational strain while the joint is in partial flexion. Smillie explains this mechanism with particular lucidity since the natural shape, elasticity and attachments of the semilunar cartilages tend to inhibit their entrance into the center of the joint, it is unlikely that simple abduction or adduction movements which decrease the pressure on the semilunar cartilages could force the cartilages over into the center of the joint, where they could be trapped or pinched. This is particularly true of the lateral cartilage. On the contrary internal or external rotation strains, together with flexion, impose a changed relationship between the femoral condyles and the menisci, eliminating the normal backward and forward excursion of the cartilages. On internal rotation, the femur forces the cartilage to the rear and center of the joint. An intact and strong peripheral attachment posteriorly may preclude the subsequent events in the presence of a stretch or tear of the peripheral attachment, however the posterior limb of the cartilage is forced toward the

center of the joint and caught between the femur and the tibia. Extension produces a longitudinal rent. If this longitudinal rent extends forward beyond the collateral ligament, the mesial limb is caught between the tibia and femur in the intercondylar notch and cannot return to its former position, thus producing the classical bucket handle tear, with locking.

Smillie attributes incomplete transverse rents at the junction of the anterior and middle third of the medial cartilage to this same mechanism. This mechanism tends to straighten out the normally concave, mesial portion of the cartilage and the elasticity of the cartilage permits a certain amount of flattening out of the circle, though beyond this point the mesial edge tears at the apex of the angulation. This type of tear occurs most often on the lateral side, in that the lateral cartilage represents a smaller circle. Consequently, even a less pronounced tendency to straighten out its concave edge would produce a transverse rent. Because of its anatomy and mobility, the lateral cartilage is not as susceptible to bucket handle tears from external rotation-adduction forces. The combination of cystic degeneration with a transverse tear suggests to Smillie that a direct blow against the periphery of the cartilage may tend to straighten out its concave edge and thus produce both a transverse rent and degeneration.

Smillie suggests that the same internal rotation-abduction forces which produce a rent in the medial cartilage might also produce a posterior peripheral rent or if caught, a longitudinal rent of the lateral cartilage. Under these circumstances, the external condyle would have to exert an anterior and central force on the anterior limb of the lateral cartilage.

With only a little flight of the imagination, these theories would explain some of the more weird and bizarre tears of the anterior third of the medial cartilage and posterior portion of the lateral cartilage.

The L-shaped or pedunculated tears are longitudinal rents wherein one limb of the mesial segment is ruptured or absorbed, thereby allowing free excursion.

Hyperextension injuries do not produce true rents or ruptures. The tibial and femoral condyles grip the anterior mesial portion in a nutcracker manner and fray or shred the narrow concave edge of the cartilage. A 'kissing' counterpart of the pathologic change in the semilunar cartilage is imprinted in the articular surface of the femoral condyle as an area of degenerated articular cartilage.

The injuries produced by these mechanisms are classified as follows:

- 1 Rupture or tear (a) longitudinal, or classical bucket handle, (b) transverse, (c) oblique
- 2 Tear of the peripheral attachment (a) posterior horn (b) middle attachment, (c) anterior horn
- 3 Combined tears of the periphery and of the body of the meniscus
- 4 L-shaped or pedunculated tears of the semilunar cartilage
- 5 Frayed, or shredded concave edge

Incidence.—The incidence of traumatic derangement of the internal semilunar cartilage is five to seven times that of the external cartilage. An analysis of the location and type of tear in various series of cases merely leads to confusion. 'Whole' cartilage enthusiasts report a high percentage of posterior

third lesions and usually a higher percentage of no lesion found. The more conservative surgeons report a higher percentage of classical bucket-handle tears and lesions of the anterior one-third. The question also arises as to how extensive the tear or peripheral lesion must be to be regarded as a real lesion. Should a rent of the under surface of the posterior third of the cartilage be considered an indication for resection? Does hemorrhage into the synovial membrane adjacent to a small posterior segment rent of the periphery justify meniscectomy? Is hypermobile meniscus a valid diagnosis? Obviously there can be no unanimity of opinion in regard to these questions for this reason, the findings reported from studies of any long series of cases reflect, in general the surgeon's opinions both as to the presence of a pathologic process and indications for surgery.

We freely admit that a perusal of our cases in civilian practice in the past would not reflect the true incidence of lesions of the posterior one-half of the cartilage, and that lesions in this area occupy a more important place than we have previously ascribed to them.

In some series the incidence of the hypermobile meniscus is reported as high as 9 per cent. Although we recognize the existence of such a lesion, we feel that this figure is far too high and is a subterfuge diagnosis which should be changed, in many instances to no pathology found.

The statistics of military surgery present still another picture. Patients were frequently operated upon during the first episode thus, the pathologic process was likely to be less advanced and extensive than in those cases wherein numerous recurrences over a period of months or years had produced proportionately more severe changes in the cartilage and in the joint itself. In civilian practice, many patients will not consider surgery until a classical bucket handle tear with locking develops.

In view of these considerations, statistics are obviously worthless unless definitely qualified. In civilian practice, our conservatism in the past is demonstrated by the fact that 60 per cent of these patients exhibited a classical bucket handle tear or a lesion which could be easily visualized through an anteromedial incision.

Diagnosis—Even the most experienced orthopedic surgeon must admit that the differential diagnosis of various types of internal derangements of the knee presents many pitfalls. The surgeon who can keep his diagnostic error within the limits of 10 to 20 per cent is a particularly astute diagnostician. It does not necessarily follow however that surgery for suspected lesions of the semilunar cartilages should accomplish little or nothing in 10 to 20 per cent of the cases. On exploration of a knee joint with the expectation of finding a classical bucket handle tear one need not have regret on finding a normal cartilage if the existing changes are sufficient to indicate arthrotoomy. One should feel chagrined, however following a diagnosis of ruptured cartilage, to expose a relatively normal joint, or pathologic changes of such minor degree that surgery has not been worth while. Under these circumstances, a diagnosis of hypermobile cartilage, or hypertrophy of the fat pad is frequently resorted to as a subterfuge to cover an inadequate preoperative history and examination. On occasion even the most conscientious and expert surgeon will find himself in this predicament. Such errors repeated too often however are inexcusable.

The status of the ligaments and the presence or absence of other bone and joint changes must be determined and one must be aware of the periarthral lesions which may produce the symptoms of a disturbance of a semilunar cartilage. To avoid errors in diagnosis, one should reverse the usual process of concentrating the diagnostic studies on the most likely lesion, i.e., a semilunar cartilage. A patient with indefinite symptoms of internal derangement should be first examined with the idea of eliminating all of the other causes of internal derangement. By this process, fewer errors in diagnosis will be made.

In the presence of a definitely locked cartilage, the history reveals a series of episodes of relatively minor significance and frequently without any previous episodes of true locking. Thus, it is apparent that meniscal lesions may be progressive. The initial trauma probably is confined to the rear compartment, causing a small rent, with successive injuries, this gradually extends to the central or anterior portion eventually producing a typical bucket handle tear. A degeneration in the meniscus secondary to the previous trauma probably is related to this pattern and to the ease of occurrence of the final lesion. Peripheral posterior tears may create a mobility of this portion of the cartilage which makes it more susceptible to impingement between the tibia and femur.

The reverse of this process can be true, viz. the first episode may be the most severe, the symptoms becoming less severe and the reaction less with each recurrence of locking. Some of these are complete bucket handle tears displaced into the intercondylar notch with each episode, the rent anteriorly and posteriorly lengthens out until there is little or no impingement of the cartilage between the femur and the tibia. In others, flap tears are absorbed. The extreme anterior tears are locked in less flexion than those near the collateral ligaments.

Presuming that all of the related lesions have been eliminated the syndromes associated with lesions of the semilunar cartilages may be divided into two large groups, namely those clearly diagnostic with locking, and those of a more indefinite nature. These two groups are approximately equal. The first group requires little discussion, the classical textbook description holds true. Real locking, however should not be considered pathognomonic of a classical bucket handle tear. Other disturbances (intra-articular tumors, a pedunculated flap from the anterior cruciate ligament interposed between the condyles, or pedunculated loose bodies) may give rise to these same symptoms. In the presence of true locking however even though the diagnosis has not been correct, surgery is certainly advisable. The error lies in failure to distinguish true locking from pseudolocking. This error is most likely in the presence of acute lesions, wherein hemorrhages about the posterior capsule or about the internal lateral ligament may preclude complete extension until the reaction has partially subsided. This explains the necessity of the preliminary treatment for synovitis (p 230) in acute lesions. Moreover true locking may be unrecognized unless the injured knee is compared with the opposite knee. With 5 or 10 degrees of recurvatum a locking at 160 degrees represents a 5- or 10-degree deficit in normal extension.

Military experience added materially to our knowledge of the group of indefinite semilunar syndromes, as exemplified by the patient who presents himself with a series of numerous episodes referable to the knee, frequently asso-

dated with brief periods of disability and increase in synovial fluid, without definite evidence of locking. The patient often describes a sense of 'giving away' or reports having noticed snaps, clicks, catches, or jerks. Or, the symptoms may be even more vague namely recurrent episodes of pain and slight swelling of the knee following excessive activity associated with anterior joint tenderness but no true locking nor temporary joint symptoms of a snapping or clicking nature. In this group even the most astute diagnostician may resort to exploration under the diagnosis of 'internal derangement type undetermined.'

Smillie points out the more predominant symptomatic and clinical features which should be of value in the differential diagnosis: a sense of 'giving away' effusion, status of the quadriceps muscle, areas of tenderness, reproduction of the click or catch.

A sensation of 'giving away' alone has little diagnostic significance, since it may accompany a number of disturbances of the knee joint, particularly loose bodies, chondromalacia of the patella and laxity of the joint from injury or from quadriceps insufficiency. Smillie observes that this symptom is most often experienced on simple flexion movements of the knee, as on walking up and down the stairs, whereas the lesions of the posterior portion of the cartilage are more likely to manifest themselves on rotary movements of the knee. In the latter group, the patient frequently volunteers the information that the sensation of 'giving away' was associated with a feeling of subluxation of the joint.

Effusion is primarily a finding of negative diagnostic value i.e., the presence of effusion merely means that some irritative lesion exists in the joint. The absence of effusion during all of a series of indefinite episodes however practically eliminates the semilunar cartilages as the source of the pathologic process.

Quadriceps atrophy is of no particular diagnostic importance aside from the fact that it points to a chronically recurrent disability the most common cause among the more indefinite entities being lesions of the cartilage.

The finding of points of tenderness in the anterior compartment and in the region of the internal lateral ligament is of some value. This tenderness is of more significance if confined to the region of the attachment of the posterior horn.

Palpation of a suspected joint during motion may elicit more definite information. Inaudible clicks, snaps, or catches may be detected by palpation. The exact area of the clicking sensation should be determined. The clicking sensations are most often associated with the patella or the quadriceps mechanism. In the majority the clicks are located by having the patient do a full knee bend, the clicks usually being elicited as the knee is extended between 110 and 160 degrees. In contrast, in the McMurray test, the clicks associated with lesions of the posterior rim of the cartilage occur between complete flexion and 90 degrees. *The McMurray sign* With the patient in the supine position and the knee and hip acutely flexed, one hand palpates the posteromedial margin of the joint, while the other grasps the foot. While the knee remains completely flexed, the leg is externally rotated to the limit then slowly extended. Conversely the lateral cartilage is checked by acute internal rotation of the leg. As the femur passes over the rent in the cartilage, the click may be audible or palpable.

For examination of the anterior segment, Smillie varies the McMurray test by having the patient stand and perform essentially the same rotary movements of the joint through a range of 180 degrees to 90 degrees, thus bringing the anterior portion of the cartilage under pressure

An additional test, called the "grinding test" has been described by Apley. With the patient lying on his face, the affected knee is flexed to 90 degrees, and the thigh is fixed against the examining table. The foot and leg are then pulled upward distracting the joint. Next, the knee is rotated, placing a torsion strain upon the ligaments. If ligamentous tears are present, pain is produced. Next, with the knee and leg in the same position, pressure and rotary motion are made downward upon the leg and foot as the joint is slowly flexed and extended. Pain will be elicited if the meniscus is torn or any loose body lies across the joint line. Although these tests cannot be considered pathognomonic they are sufficiently useful to include in a routine examination of the knee, and may perhaps add considerable evidence to the diagnosis of posterior lesions

A diagnosis of rupture of the external semilunar cartilage presents the same difficulties as the more indefinite lesions of the medial cartilage except that these features are relatively constant for all lesions of the external semilunar cartilage. True locking seldom occurs from lesions on the lateral side. If locking does occur it usually represents practically a complete avulsion of the entire lateral cartilage. The smaller longitudinal rents are relatively silent. Peripheral tears are usually restricted to the posterior third more common is a transverse rent at the anterior and middle third (p 238). Obviously this latter group would be expected to produce rather indefinite symptoms. Curiously the symptoms of lesions of the lateral cartilage frequently lead one to believe that the tear is on the medial side. Tenderness and pain immediately adjacent to the patellar tendon on its medial aspect are often associated. In general, however much the same diagnostic routine is carried out

In our experience, pneumoroentgenography as a means of diagnosis has been of little value. We have found that, ordinarily lesions which can be visualized by pneumoroentgenography can be diagnosed clinically i.e., those with a gross or obvious classical bucket handle tear. In the remainder we have never been able to arrive at a proper interpretation of the roentgenograms with any measure of accuracy. The technic of this procedure is described on p 133

Conservative Treatment

Whether healing of the semilunar cartilages will or will not take place depends upon the type of tear in the cartilage and the subsequent treatment. In a series of experiments on healing of peripheral attachments and longitudinal or transverse incisions in the internal semilunar cartilages, King made the following observations

' 1 Tears which are limited to the semilunar cartilage probably never heal

' 2. A torn meniscus can be healed by connective tissue if the tear communicates with the synovial membrane laterally

3 A complete transverse or oblique tear results in some separation of the fragments, but the intervening space fills in with connective tissue arising

from the synovial membrane. This connective tissue is quite firm in three weeks, which suggests the length of time necessary for complete fixation in these cases.

' 4. If the meniscus is partially torn from its peripheral attachment, it heals in normal anatomical position without difficulty '

These experiments correspond to clinical observations regarding healing. Unfortunately the vast majority of tears take place in an area wherein spontaneous healing cannot be expected. Unquestionably some of the minor rips in the periphery adjacent to the synovium in the capsule will heal. Oblique or transverse tears seldom heal since the tear rarely extends from the concave through the convex side for a sufficient distance to invade an area of adequate vascularity. As a rule, conservative measures are of only temporary value and the derangement may be expected to recur. Rarely the symptoms may eventually be relieved if the defect in the cartilage or the displaced fragment is absorbed. On the other hand, the joint may be irreparably damaged if surgical removal is indefinitely delayed.

Conservative treatment is justified under two circumstances:

1 In the first acute episode wherein the diagnosis of ruptured cartilage is obscured by the secondary manifestations of the trauma even after the acute reaction subsides, the diagnosis still may be in doubt.

2 When the associated lesions, such as tears of the internal lateral ligament or the cruciate ligament, necessitate immobilization and the joint is not locked. In these cases, surgery should be delayed until the acute reaction subsides and the rehabilitation of the extremity is complete. Thereafter the cartilage may be removed if this procedure is still indicated.

Conservative treatment is essentially the same as that outlined for acute synovitis (p. 235) with one exception. After the acute reaction subsides, the knee is extended (not hyperextended) and immobilized in an ambulatory plaster cast from the ankle to the groin (p. 34). To prevent the lower end of the cast from impinging upon the tendo achillis, a two-inch strip of adhesive tape is placed longitudinally on each side of the upper third of the thigh and allowed to extend six inches below the ankle. As the plaster bandages are applied, the free ends are turned proximally and incorporated in the cast. The extremity should remain in the cast for a period of four to six weeks. During this time, walking is encouraged, and the patient is instructed in straight leg raising exercises, as well as other quadriceps exercises to maintain the strength of the quadriceps mechanism.

Manual Reduction of Semilunar Cartilages—This procedure is employed as a palliative measure after the primary injury or following repeated displacements with locking of the joint. If the patient will cooperate, an anesthetic is unnecessary. Once true locking recurs, obviously healing cannot be expected. Consequently the manual reduction of a dislocated semilunar cartilage is only a temporary measure to relieve pain and allow the reaction of the joint to subside prior to surgery.

TECHNIC OF MANUAL REDUCTION—With the knee fully flexed the tibia is grasped at the ankle and rocked laterally on the femur in an attempt to free the cartilage from its impingement. For reduction of a medial cartilage, the tibia is next abducted and internally rotated or for an external semilunar

cartilage it is adducted and externally rotated. The joint is then slowly extended, though extension should not be forced. The patient's ability to extend the knee voluntarily and completely is usually regarded as an indication of reduction; this is not an infallible sign, however, as the cartilage may be displaced into the intercondylar notch, the rent in the cartilage being extended anteriorly so that impingement between the condyles is slight. After reduction is accomplished or the cartilage has been displaced the operator usually will feel a definite slipping or snapping within the joint. The most dependable sign of reduction, however, is still the patient's ability to extend the knee and the relief of symptoms.

AFTER TREATMENT—Rest is enforced for a sufficient number of days to allow the reaction in the joint to subside to some extent. In most cases continued conservative therapy is not warranted.

Excision of Semilunar Cartilages

Indication for Excision—Arthrotomy of the knee and removal of the semilunar cartilage is warranted under these conditions:

- 1 Initial lesions which present all the signs and symptoms of a classical bucket handle tear, the mesial section being impinged between the condyles. The remainder of the initial lesions, whether the first episode is of a minor consequence or is attended by an acute hemarthrosis, should be given the benefit of conservative therapy. Further, in a large proportion of this group the diagnosis is obscure.

- 2 After the first recurrent episode following an initial lesion surgery is warranted, whether locking is or is not present, provided one is relatively certain of the diagnosis.

Exploratory arthrotomy is indicated if the diagnosis of internal semilunar cartilage is obscure yet is the most probable and likely cause of the disability. Even if the most likely diagnosis is rupture of the semilunar cartilage, a surgeon should not open the joint with the preconceived idea that, regardless, he is going to remove an internal semilunar cartilage; that if the anterior compartment does not contain sufficient pathologic change, probably the posterior portion will do so. It is true that some of the posterior lesions cannot be visualized until the posterior limb of the cartilage is mobilized or actually removed, and the under surface is examined. We believe that the routine practice of removing the entire semilunar cartilage through an anterior incision alone is likely to lead to removal of too many normal cartilages. We have no quarrel with the experts who have had vast military experience and consequently have acquired both diagnostic acumen and surgical skill in excision of the entire cartilage through one anterior incision. From our experience in the last war, however, this was bad teaching for the younger group of orthopedic surgeons. One of us, who had an opportunity of reviewing a rather extensive series of meniscectomies in the Army Air Force, observed that this practice among the less experienced young orthopedic surgeons led to the removal of a number of practically normal semilunar cartilages. Exploration of the anterior compartment is probably a better procedure; if no lesion is found, the posterior compartment may be explored through a Henderson incision.

After being unable to locate any definite pathologic change in either the anterior or posteromedial compartments, we have resorted to an incision on the opposite side, before the true nature of the lesion was determined. An experience of this sort gives one a slightly red face but a clear conscience.

Theoretically, there is some contraindication to operating upon a knee during an acute episode. Practically, even despite an extensive hemarthrosis, we have noticed no particular deleterious effects or prolongation of convalescence. The majority of ruptured semilunar cartilages observed in civilian life have already reached the state wherein the most recent episode will produce only a slight reaction. Ordinarily, in the first acute episodes attended by hemarthrosis, at least two to four days elapse before the diagnosis is definitely established. In the presence of an unusual reaction, surgery should be delayed.

Whole versus Partial Excision.—With rare exception, the orthopedic surgeons who read this book will subscribe in general to its contents. Herein we depart from the consensus, but we do not stand entirely alone. In military surgery it was more or less mandatory that the entire semilunar cartilage be removed. With this, we agree. In civilian practice, we depart from this rule under the following conditions: (a) only the mesial segment of a classical bucket handle tear is removed; (b) local excision suffices for the small pedunculated flaps, or L-shaped tears, or for a localized area wherein the concave edge of the cartilage is frayed or shedded. The advantages of such a procedure are as follows:

1. A minimum amount of surgery and consequently a minimum amount of trauma to the joint is necessary.
2. With the exception of the exposure, surgery is carried out through an avascular portion of the knee joint; consequently postoperative hemarthrosis and reaction are slight, and only a small number of raw edges remain to heal.
3. Convalescence is rapid and attended by fewer complications, such as prolonged synovitis and effusion.

It is possible also that the residual peripheral portion of the cartilage may serve some future function. This, however, is not a particular advantage.

The principal disadvantage of this method lies in the fact that more than one rent may be present in the cartilage. If so the second rent will be in the posterior residual peripheral portion and cannot be visualized. Advocates of resection of the whole cartilage make much of this point, i.e., they report having removed a substantial number of residual posterior horns at a second operation. Actually when statistics are cited these constitute only a small percentage of internal derangements. We recognize this prime disadvantage, but we feel that it is often outweighed by the advantages listed above.

We feel that the entire semilunar cartilage should be removed for all other forms of traumatic lesions of the cartilages, i.e., for those of the posterior or middle portion of the cartilage, and for all peripheral separations or avulsions.

We can see no justification for any halfway measures between excision of the torn segment and excision of the whole cartilage. Excision of only the anterior two-thirds of the cartilage combines the worst disadvantages of both methods, and adds a few special ones. The posterior segment represents one-third of the peripheral attachment; consequently it will probably move around,

eventually becoming trapped between the condyles of the tibia and femur. At the junction of the resected peripheral portion with the intact posterior third, attempts at regeneration will present an irregular weak point.

Associated pathology may cause as much or more disability than the meniscal lesion. Of 1,132 cases reviewed in the Army Air Forces' report, localized areas of chondromalacia of the patella or femur were present in 10 per cent, diffuse traumatic arthritis in 43 per cent, osteochondritis dissecans in 2.4 per cent, loose bodies of ideopathic origin in 2.2 per cent, and ruptures of the ligamentous structures in 4.3 per cent.

A sufficient exposure should be made to visualize the following structures: anterior two-thirds of the medial semilunar cartilage, the anterior third of the lateral cartilage, anterior portion and attachment of the cruciate ligaments, the under surface of the patella, and the articular surface of the femoral condyles. A two-inch anteromedial incision is adequate.

In making incisions for removal of the internal semilunar cartilages, one should keep in mind the saphenous nerve, which passes along the medial aspect of the knee behind the sartorius muscle, then pierces the fascia lata between the tendons of the sartorius and gracilis muscles, becoming subcutaneous on the medial aspect of the leg. On the inner aspect of the knee, a large infra-patellar branch is given off from the nerve and distributed to the skin over the anteromedial aspect. Although severance of this nerve is not of serious consequence, it should, nevertheless, be protected by close adherence to the line of the incision to be described subsequently.

Meniscectomy should be performed under a tourniquet so that pathology can be properly visualized. Constant sponging in the joint not only slows up the operation but unnecessarily bruises the joint surfaces. Prior to closure however the tourniquet should be released and hemorrhage controlled.

If desired, the technic described below may be carried out through one skin incision (Bosworth, or Cave incisions), and thereafter by essentially the same deep dissection through two incisions in the capsule.

Special instruments which aid in resection of the semilunar cartilages are the Martin clamp and one of the cartilage knives devised by Freiberg, Lowe and Breck, or Smillie.

Excision of the Entire Medial Cartilage.—The skin, fascia, and capsule are incised, beginning just medial to the middle of the patella, and passing downward and parallel with the lower half of the patella and patellar tendon a distance of two inches. At the proximal end of the wound the synovial membrane is grasped by two small hemostats, one of which is held by the operator and the other by an assistant while traction is maintained on these structures, a small opening is made into the joint with a scalpel. If there is irritation within the joint, fluid will escape immediately. The opening in the capsule and synovium are enlarged distally and all excess fluid is gently sponged from the joint. The entire joint is systematically examined in the following order: the medial semilunar cartilage, the articular surface of the patella, femur and tibia, the cruciate ligaments, the anterior tibial spine, the anterior third of the lateral cartilage, and finally, the suprapatellar pouch is examined for loose bodies. Through a relatively small incision much of the suprapatellar pouch cannot be visualized, particularly the lateral portion. For this reason, a digital exam

ination is made a fresh sterile glove being worn. If a classical bucket-handle tear is present, the technic is carried out as described below otherwise the entire cartilage is removed.

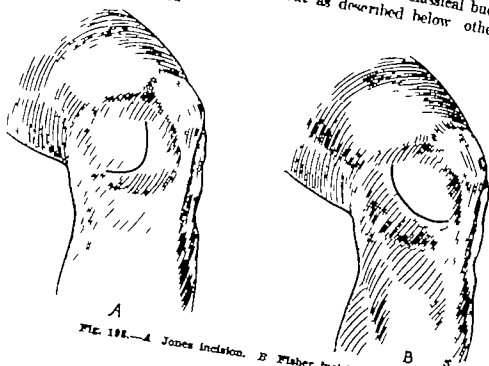

FIG. 198.—A Jones incision. B Fisher incision.



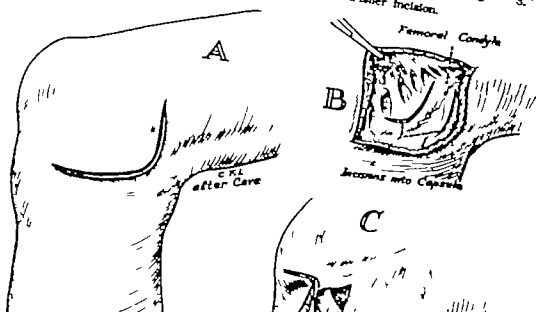

The central portion of the periphery of the cartilage is next dissected free with a straight cartilage knife or an old fashioned single unit scalpel (scalpels with removable blades should never be used in the depths of the knee joint, the brittle, removable blade may snap in two, and the fragment may be rather difficult to retrieve) In freeing the central, peripheral portion of the cartilage, care should, of course be exercised to avoid cutting the internal lateral ligament. This portion of the dissection is not particularly difficult, although the space is limited. A small hemostat is inserted through the anterior incision between the medial condyle and the internal lateral ligament, pointing posteromedially, to facilitate the location of the posteromedial (Henderson) incision. The latter is approximately two inches long and parallel and slightly posterior to the internal lateral ligament. The fascia, capsule, and synovium are incised in line with the skin incision. After mobilization of the posterocentral portion, the anterior and central portions of the semilunar cartilages may be withdrawn to the posterior incision. After mobilization of the posterior limb and severance of the mesial attachment, the entire cartilage is delivered from the posterior incision. The joint is thoroughly cleansed and inspected, and small tags or remnants of the cartilage are excised. In suturing the incisions, the raw edges of the synovium are everted by running mattress stitches thus, the amount of catgut within the joint is minimized.

After Treatment.—Pads are compressed about the knee with an elastic bandage. The latter is snugly wrapped from the base of the toes to well above the knee. The temporary use of a posterior gutter splint for three or four days is optional. The entire limb should be elevated for the first few days. Quadriceps muscle exercises should be commenced on the first postoperative day, the technic having been taught the patient prior to the operation. As soon as the patient has mastered this exercise, straight leg raising should be encouraged. This method of retaining and strengthening the quadriceps mechanism should be carried out in a systematic manner every hour on the hour when the patient is awake. At the end of ten days, if there is no effusion or undue reaction mobilization of the joint is begun. The return of function in the joint is in direct proportion to the return of strength and tone of the quadriceps and hamstring muscles. An accurate check should be kept on the musculature of the leg and weight-bearing begun only after good tone and strength have been restored in the quadriceps and effusion in the joint has entirely disappeared. This is usually two weeks. The stitches may be withdrawn from the tenth to the fourteenth day. The patient should be encouraged to continue weight resistant exercises of the extremity until recovery is complete. Weights and pulleys are ideal or a sandbag hung across the dorsum of the foot in the manner of a saddle bag may suffice for these exercises. In the beginning about two pounds of weight should be used and this should be increased concomitantly with the number of times the weight is lifted, until eventually the patient can extend the knee fifty times against ten pounds of resistance. A full return of muscle power is evident when, on complete active extension of the knee, the vastus medialis muscle stands up prominently and compares favorably with the muscle on the opposite extremity.

Excision of Medial Segment of Bucket-Handle Tear.—The knee joint is exposed by the same anteromedial incision described above. The nature of the

defect in the cartilage is obvious if a classical bucket handle tear is displaced into the intercondylar notch. Only the detached or mesial segment is removed. The latter is severed transversely at its junction with the peripheral segment anteriorly, grasped with a Martin clamp, and pulled forward. With a cartilage knife directed posteriorly in the intercondylar notch, the posterior segment is severed at its attachment to the posterior horn of the cartilage, under direct vision. As the displaced segment usually consists of less than one-half the width of the cartilage, the peripheral portion may remain with impunity, and perhaps continue to serve some function. Small, flat tears, frayed edges, or incomplete rents may be treated by local excision.

After Treatment.—See above.

Excision of the Entire Cartilage Through Anterior Incision.—The joint is exposed by the anteromedial incision described above. Similarly, the anterior limb of the cartilage is mobilized with a scalpel, grasped with a Martin clamp and retracted toward the center of the joint. With a straight or slightly curved cartilage knife, the central portion of the periphery of the cartilage is dissected free. Mobilization of the posterior limb is the most difficult portion of the dissection, and requires a cartilage knife with the proper concavity (Fig 76). While the surgeon maintains constant but gentle traction on the cartilage in the midline of the joint, the curved cartilage knife is worked around the peripheral portion of the posterior horn. Excessive traction may rupture the cartilage and allow it to retract posteriorly, thus necessitating a posteromedial incision. Considerable patience, experience, and dexterity is necessary to accomplish this portion of the dissection cleanly and completely. As dissection progresses, the cartilage may be displaced into the intercondylar notch. In this event, the division is completed by passing the cartilage knife in the intercondylar notch and finally dividing the mesial attachment of the posterior horn under direct vision.

Smillie states that if the posterior horn of the cartilage is practically intact, this portion of the dissection may be difficult. In these cases, he suggests a reversal of the final two steps in the procedure, namely, the mesial segment of the posterior horn is divided through the intercondylar notch under direct vision, followed by mobilization of the posterior periphery. If the joint is relatively tight, it may be rather difficult to pass the cartilage knife around the medial edge of the condyle and satisfactorily accomplish dissection. In this case, one always has recourse to a separate incision.

After Treatment.—See above.

Excision of the Lateral Cartilage.—As mentioned above, the signs and symptoms of injury to the lateral cartilage are less definite, locking is less common, and clicking or snapping is frequently more audible or palpable on the lateral side than on the medial side.

The external cartilage may be more easily resected in its entirety through an anterior incision than the medial cartilage. The technic is the same. In excision of the lateral cartilage, the popliteus tendon as well as the ligaments must be protected.

The majority of patients who have an offending cartilage of the knee resected before secondary changes have taken place within the joint may anticipate excellent results. In a series of 664 meniscectomies, Lupscomb and Henderson

reported that 75 per cent of their patients obtained relatively normal joints. This is in considerable contrast to the military figures where so many extraneous considerations complicated a proper appraisal.

Postoperative Complications.—The two most common immediate postoperative complications which affect the end result are an extensive hemarthrosis and postoperative chronic synovitis. The first requires evacuation by aspiration until the hemarthrosis is reduced to a point which permits the synovial lining to eliminate the residual debris.

The mild, transient, chronic synovitis incident to too early and too much knee motion, an inadequate quadriceps and too early weight bearing has been previously discussed (p 235). This type of synovitis should not be confused with a more persistent type which does not yield readily to ordinary therapy. Apparently factors other than the trauma of surgery enter into the etiology. Because of the relatively routine practice of administering penicillin or the sulfa drugs prophylactically in most major surgery, true pyogenic postoperative infections of the joint are rare. There appears to be, however, a group of infections which are maintained at a low grade by the administration of the penicillin. Frequently, these patients have a mild fever and signs of local inflammation which continue during the postoperative period and are attributed to postoperative reaction. A low-grade infection persists leading to a chronic synovitis before the true pathology is recognized. In this chronic stage the sedimentation rate is usually increased, and a relatively cloudy synovial fluid may be aspirated, perhaps with some of the elements of the blood in the transudate and effusion. A comparison of the two knees merely shows a rather boggy, proliferative synovitis associated with considerable fluid in the joint on the affected side. Repeated aspirations are only followed by reformation of the fluid until the joint remains more or less moderately distended. Enforced rest has no effect on the synovitis. During the war, one of us worked out a satisfactory form of conservative treatment for this condition (Chapter XIII).

Regeneration of Cartilage After Excision

In an endeavor to ascertain the functional roles of the semilunar cartilages, King conducted experiments on the knees of dogs, removing the cartilages partially or completely and examining these joints at intervals thereafter. His conclusions were as follows. When the internal semilunar cartilage of a dog's knee is removed, the defect is filled by an ingrowth of fibrous tissue from the synovial membrane which is grossly indistinguishable from normal fibrocartilage. Despite this replacement, articular hyaline cartilage degenerates to a degree roughly proportionate to the size of the segment removed. These changes are more pronounced in older dogs than in puppies.

Bazzocchi carried out similar experiments on rabbits and found that regeneration of the semilunar cartilage was almost complete, both grossly and microscopically. He states, however, that regeneration of the semilunar cartilages in man is not so well advanced as in animals, being more fibrous than cartilaginous. He found arthritic changes even five months after removal of the cartilages.

FIG. 261.—Same as in FIG. 260 Exposure of cyst by curved incision.

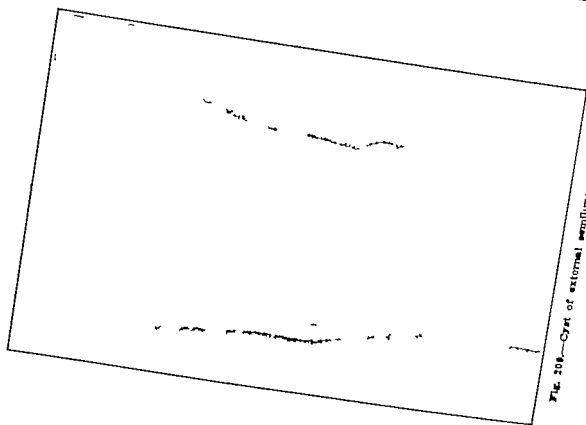

FIG. 260.—Cyst of external semilunar cartilage

Bruce and Walsley observed that four days after excision of the meniscus a proliferation of fibroblasts takes place beneath the surface of the synovial membrane at the level of the joint. At the end of the third week the proliferation from the tibia fused with a similar proliferation from the femur to form a new meniscus.

Smillie in 1944 reported five cases wherein at subsequent operations complete regeneration of a totally excised meniscus had taken place. He found seven recorded cases. The fibrocartilaginous meniscus was replaced by a glistening, fibrous tissue ring which was whiter than the normal meniscus but in gross appearance and shape had much the same form as the normal structure. The attachment to the capsule however was dense and no definite line of cleavage was present. On cross section, the new meniscus was thinner and narrower lacking the normal wedge or triangular shape. Microscopic examination showed only fibrous tissue cells; no fibrocartilage was found.

He further reports cases of regeneration of an anterior half or two-thirds of a partially removed meniscus, the union of the new to the old portion of the meniscus being a point of weakness and potential injury. He therefore believes that total excision is always preferable to partial excision in that the reproduction and regeneration of the cartilage is more perfect and thus it is better able to perform its original function.

We too have observed these attempts at regeneration. In our experience, however, the replica is rather frail as compared with the robust original meniscus, and its functions are probably proportionate.

Discoid External Semilunar Cartilage (Snapping Knee)

The fetal status of the semilunar cartilage is represented by a fibrocartilaginous expansion which completely covers the area from the periphery of the joint to the mesial portion and consequently interposes between the articular surfaces of the tibia and femur. Some developmental error precludes the absorption of the central expansion which characterizes the normal, anatomic adult structure. Probably this lesion is more common than clinical statistics indicate. Undoubtedly many discoid lesions cause no symptoms unless subjected to trauma, which leads to symptoms of internal derangement. Usually this lesion is discovered quite by accident, and is not anticipated preoperatively. On occasion however the diagnosis may be made preoperatively. The chief manifestation is a loud snap on flexion and extension of the knee, perhaps attended by minor sensations of catching on flexion and extension of the joint. This phenomenon is unaccompanied by any of the secondary manifestations of internal derangement such as effusion. Ordinarily the disability is not sufficiently severe to warrant surgery unless a traumatic lesion is superimposed. We have removed the external semilunar cartilage bilaterally from one patient wherein the snapping sound was sufficiently loud to cause him extreme embarrassment. The treatment consists of excision of the entire cartilage. The technic is similar to that described for traumatic lesions of the semilunar cartilages. Recovery should be uneventful.

Cysts of the Semilunar Cartilages

Cysts of the semilunar cartilages develop far more frequently in the external cartilage usually following injury and are manifested by tumefaction

and pain. The tumor is always palpable on the lateral aspect of the joint, immediately anterior to and above the head of the fibula, and is fixed to the tibia, moving only when the tibia moves. The cyst of average size is characteristically most prominent on extension and less prominent on flexion; the smaller lesions may disappear within the joint on flexion. On incision, the mass will be found to contain a clear viscid, gelatinous material. In some cases, the cyst is multilocular. Treatment consists of removal. We have employed aspiration only once, in a patient who refused operation. The contents of the cyst were evacuated with a large gauge needle; symptoms subsided and have not recurred. Such a procedure is not likely to be uniformly successful.

The cyst and cartilage are exposed by an anterior and a posterolateral (Henderson) incision (p. 144) or by the Cave or Bosworth incision. The entire cartilage and cyst are removed according to the technic described above for traumatic lesions of the menisci (p. 245).



Fig. 202.—Gross specimen of a cyst of semilunar cartilage.

Excision of Cartilage of the Temporomandibular Joint

Aside from the knee, the only joint wherein a fibrocartilaginous derangement occurs is the temporomandibular articulation. On motion, there is a snapping or popping sound. Excision of the cartilage is not warranted unless pain as a result of traumatic arthritis is severe.

Technic.—An incision is made one-half inch anterior to the external auditory meatus and extended along the zygomatic process for one and one-half inches. Dissection is carried down to the zygoma, thence to the capsule of the temporomandibular joint. If this does not afford an adequate operative field, the skin incision is prolonged downward one inch at a right angle from its beginning. The ascending branch of the facial nerve which lies just anterior to the external auditory meatus must be carefully avoided. (Fig. 203)

The capsule is incised transversely, and the articular disc is dissected free from its attachments to the capsule and to the tendon of the pterygoideus externus muscle anteriorly. The fibrocartilage is removed in toto, with a small scalpel. In closure of the skin the cosmetic result should be borne in mind.

RUPTURES OF LIGAMENTS OF THE KNEE

The status of operative repair of the ligamentous structures of the knee would seem to be controversial. The results of these procedures, interpreted in the light of their efficiency in the military services, are conducive to an attitude of pessimism. The military statistics are apparently contradictory to previous reports of a fairly high percentage of stable knees, and even a few brilliant results in athletes who were able to return to their careers as football players. An analysis of both the enthusiastic and the pessimistic reports reveals a lack of sufficient qualifications of the end results in the first group, and a lack of understanding of the scope and limits of ligamentous repair in the second group. Somewhere between these two extremes, the truth must lie. Campbell's early reports from this clinic, of excellent, good, fair, or poor results, would be interpreted in the military services as fair, poor or failures. From our own military and civilian experience we shall try to interpret both sides of this picture properly and impartially.

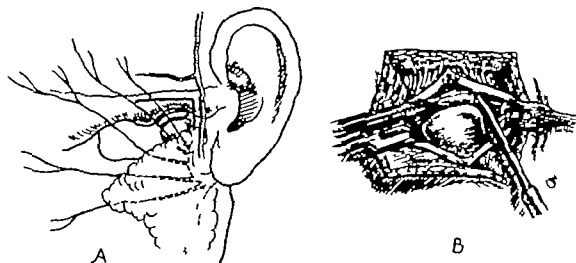

Fig. 903.—Removal of articular disc, or meniscus from temporomandibular joint. A Line of skin incision. The posterior end of longitudinal incision along zygoma is extended downward with care to avoid facial nerve and parotid gland. B Exposure of joint and removal of disc.

A consideration of the indications, limitations, and end results of any ligamentous repair necessitates detailed discussion. The normal function of a joint, the average stability, the mechanism of injury and the inter relation of the stabilizing structures have been previously discussed (p 228).

The muscles are the one active element which provides a means of increase in stability of the joint without resorting to surgery. Proper stability and function of the joint are impossible without adequate quadriceps, hamstring and gastrocnemius control. No operative reconstruction should be undertaken in an old ligamentous injury until a prolonged and sedulous effort has been made to restore normal muscle power. Nonweight bearing and weight resisting exer

cases should be carried out for several months. Frequently, it will be found that surgery is no longer necessary. The joint still may be subjected to injuries, however when the patient is not on guard during momentary periods of relaxation of the muscles. Following surgery it is equally as important that the muscle power for control of the knee be properly revived.

The stability which follows complete disruption of all the ligaments and the capsule in dislocation of the knee attests the possibility of satisfactory end results from efficient conservative treatment of an acute ligamentous injury. To a degree this also applies to less dramatic and isolated injuries. Herein lies the 'joker'. Many of these ruptures are unrecognized and are diagnosed as sprains or strains of the knee joint, or acute synovitis. Since repair of a ligament takes place rather slowly, over-enthusiastic attempts to obtain mobility and function may be expected to lead to chronically unstable knees in a fairly large number of these cases. In the presence of acute, complete disruption of the collateral ligaments, a high percentage of satisfactory knees may be anticipated following operative repair. This is not true of acute ruptures of the cruciate ligaments here for reasons explained below surgical repair is usually neither practicable nor feasible.

Chronic ruptures of ligaments are frequently attended by a vicious cycle of disabling developments. The joint becomes unstable, allowing frequent recurrent injuries usually of relatively minor consequence but associated with increased stretching of the ligaments. Effusion and muscle atrophy may follow, thereby making the knee more susceptible to another turn around the vicious cycle. With each episode, the articular surfaces and other joint structures are damaged to some extent, thus leading to a degenerative arthritis, the latter in itself being capable of producing major disability. Other forms of internal derangement may be associated with the primary or subsequent injuries. If such a chain of events is allowed to persist over a period of months or years, the mere reconstruction of the ligamentous structures cannot be expected to produce a satisfactory knee. In contemplating reconstruction of the ligaments for old tears, all of these factors must be taken into consideration and the prognosis should be guarded. In reviewing the end result the function of the joint must be interpreted accordingly.

Even after eliminating all the extraneous factors and considering only the mechanics of the joint after ligamentous reconstruction, one must recognize the limits of the operative procedures. Neither the normal anatomy nor function of the original set of ligaments can be restored by surgical reconstruction. This is particularly true of the cruciate ligaments. Their function is far more complex than the single, isolated functions heretofore assigned to them. Even their anatomy is relatively complex. Consequently any structure which is utilized to replace their function is likely to be inadequate in size and strength. It is surgically impossible to duplicate their rather broad, flat attachments to the condyles of the femur. The mechanism by which these ligaments maintain their tension throughout the range of flexion is dependent upon this normal attachment and the ability of these attachments to roll the ligaments, thereby keeping one edge of the ligament continuously tense. It can be readily demonstrated at the operating table that a reconstructed anterior cruciate ligament which is attached to the condyles of the femur yet loose in its tunnel through

the tibia, has considerable excursion as the knee is flexed and extended. The newly reconstructed ligament is certain to stretch to the limits visualized at the operating table. Improper placement of the attachments of the new ligament exaggerates this effect. It can be safely stated that although some of the ligamentous reconstructions of the cruciate ligaments improve stability they can not restore the functions of the original ligaments. To a certain extent, these fundamental points are true of the lateral ligaments, though to a far less degree.

In considering the indications as well as the end results, the future activities and occupation of the individual are of paramount importance. One should recognize from the beginning that the newly reconstructed ligaments are capable of withstanding average activity, but are entirely inadequate, as a rule, for athletics or similar rigorous activities. The end results of the ligamentous operation must be interpreted as good, fair, or bad in the light of the ability of the individual to earn a living in an average occupation not as an athlete.

Rupture of the Lateral Ligaments

In the presence of lateral instability, roentgenograms should be made to demonstrate the status of the condyles of the femur and tibia particularly in elderly individuals. Not infrequently, this lateral instability may be caused by a depressed fracture usually of the external condyle of the tibia in association with ligamentous injury. In this situation the bones assume primary importance in the re-establishment of function.

Abbott notes the following important points in the diagnosis of acute injuries of the lateral ligaments: the patient complains of pain, not too severe immediately after injury; symptoms gradually increase and eventually the knee cannot be fully extended because of muscle spasm. Tenderness is marked in the region of the tear. To complete the examination local or general anesthesia may be necessary. The classical test for lateral instability is carried out with the knee in complete extension; this same test should be performed with the joint slightly flexed. Abduction rocking with the joint extended suggests a combined rupture of the anterior cruciate and internal lateral ligaments; a stable knee in extension with abduction rocking on slight flexion isolates the injury to the internal lateral ligament. The reverse of these findings, adduction rocking indicates rupture of the external lateral ligament. Combined injuries, involving the anterior cruciate ligament are further corroborated by the presence of an anterior drawer sign.

In differentiating minor rents from complete rupture roentgenograms should be made with the knee slightly flexed while an abduction or adduction force is exerted. Thereby the degree of separation of the condyles can be accurately ascertained. Further if the rent does not involve intra-articular structures (synovium or cruciate ligaments), swelling and hematoma are superficial. With complete rents, these findings are accompanied by a hemarthrosis.

The diagnosis of chronic tears of the lateral ligaments follows the same pattern described above but is far simpler; the reactions to the acute trauma are absent.

The most common injury to the ligaments of the knee joint is a minor interruption of the anterior fibers of the internal lateral ligament at its attach-

ment to the femoral condyle (see also Pellegrini-Stieda's disease, p 277) This lesion and rents associated only with instability in the flexed position may well be treated conservatively

In the presence of complete avulsion or tear of the ligament attended by hematoma, swelling marked lateral instability in extension, and a palpable defect or roll of ligament, exploration and repair is warranted. An associated cruciate ligament injury is ordinarily not repaired. Surgery may be necessary for an injured semilunar cartilage

Complete tears or ruptures of the lateral ligaments may assume many bizarre forms, large flaps of ligament may be interposed between joint surfaces, precluding proper coaptation of the condyles (p 290) A standard technic of repair consequently is not possible Most contingencies will be met by the operative technic described below

Instability from chronic ruptures or elongation associated with recurring episodes of internal derangement, warrant repair All of the preliminary considerations previously mentioned must be properly appraised before arriving at this decision. Certainly, repair of the lateral ligaments can be undertaken with fewer mental reservations than the cruciate ligaments. With a properly selected case, adequate surgery and good muscular development, the joint should be stable in extension since the cruciate ligament is usually stretched or has been torn at the time of the original injury the joint can be expected in most instances to manifest a varying degree of lateral instability in a flexed position

Repair of Acute Ruptures of the Internal Lateral Ligament

Technic.—A longitudinal incision is made over the medial aspect of the joint, being so placed as to allow exposure of the most proximal and distal portion of the internal lateral ligament. Oblique or transverse ruptures are frequently sufficiently extensive to allow a rather thorough inspection and, if necessary excision of the internal semilunar cartilage Subsequent repair of the ruptured ligaments depends upon the nature of the rupture. Avulsions of the ligament, accompanied by a fair-sized fragment of bone, are simply repaired by reduction of the loose fragment of bone and fixation with a screw A completely detached ligament may be reattached to the bone by means of stainless steel staples, the apposing bony surfaces being first scarified. Though seldom presented, these two situations are ideal for repair More often, the tear is represented by a rather irregular shredded and frayed component on each end In this event, the repair is hardly comparable to the suture of a clean laceration of a tendon. Particular attention should be directed toward the establishment of the anterior portion of the ligament This portion normally remains relatively tense throughout the complete range of flexion. Bunnell pull-out sutures, or permanent mattress sutures of braided silk are particularly suitable During the repair trimming the edges of the ruptured ligaments to any material degree is inadvisable, as re-establishment of the continuity of the tendon may be difficult or impossible. One need not be disturbed by the rather disorderly appearance of small tags of ligaments after repair Subsequent absorption and scar tissue will smooth out the defects.

After Treatment.—The extremity is immobilized in a gutter splint, in a position slightly less than complete extension. The ligament is relatively tense

in this position and will be mechanically tight on subsequent complete extension or hyperextension. Two weeks postoperatively (three weeks postoperatively for the steel Bunnell pull-out sutures) the stitches are removed, a cast is applied from the groin to the toes, and, with the exception of early mobilization muscle re-education is carried out as previously described (p 249). The patient is then permitted to walk on crutches, the knee remaining in a fixed position of slight flexion. Four weeks postoperatively, walking is permitted with the extremity in a cage knee brace, muscle re-education being continued. Protection is enforced for an additional two months.

Repair of Chronic Rupture of the Internal Lateral Ligament

Numerous operations have been devised for the repair of this ligament. Many of these are extensive and too often sacrifice the support of other structures as tendons or fascia. Others create a rather small and inadequate replica of the original ligament. This is true of an operation previously reported from this clinic, wherein the fascia on the inner side of the thigh was utilized to replace the ligament; this structure is not well developed and is usually too weak to serve as a ligament.

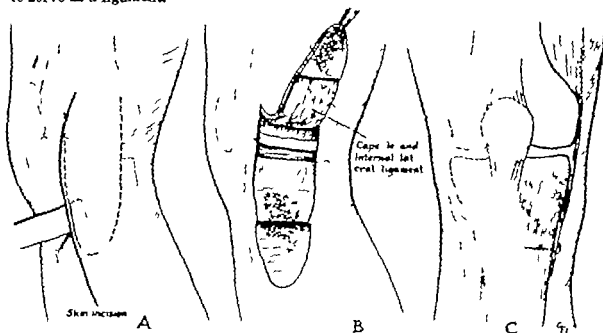

FIG. 204.—Modified Mauck operation for repair of chronic rupture of internal lateral ligament. A, After elevation of internal lateral ligament with its body attachment, B, the ligamentous bone flap is drawn distally as far as possible, and C anchored to tibia with a screw. End of internal lateral ligament is 4-5 cm. distal to joint. Short ligament, obtained in original Mauck procedure eliminates gliding possibilities. Bone immediately distal to joint is not scarified.

In our hands, the Mauck operation has proved satisfactory. Assuming that the rent or rupture has filled in with scar tissue, but that the ligament is elongated or relaxed, the distal attachment of the ligament is replaced at the lower level to take up the slack. This is a simple procedure in contrast to some of the more complicated repairs of the internal lateral ligament.

According to Voshell, When a tibial ligament has been stretched and relaxed, I would be inclined to use one of two methods: Mauck's tibial ligament attachment transplant, or a criss-cross fascial lacing after scarification or plication of the longitudinal fibers. In using Mauck's operation the end of the

ligament is not where Mauck described it in his original article but is 4-5 centimeters distal to the joint. The short ligament obtained according to Mauck's earlier description would seriously handicap or prevent much knee rotation and flexion by eliminating the gliding possibilities of the ligament which are dependent upon proper length.

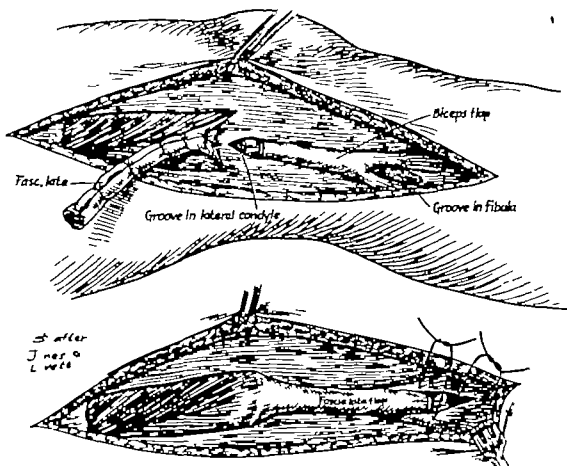

Fig. 208—Repair of external lateral ligament (Edwards) (Redrawn from Jones and Lovett Orthopedic Surgery New York, 1924, William Wood and Company)

Technic (Mauck)—A slightly curved incision, its convexity anteriorly is made on the medial aspect of the knee from the adductor tubercle of the femur to four inches below the articular surface of the tibia. The distal attachment of the internal lateral ligament is removed with a triangular section of bone, the latter being two inches long and one-half inch thick at its proximal end. At the joint surface, the capsule is split upward for one inch at both the anterior and posterior margins of the bone flap providing ample exposure for removal of the internal semilunar cartilage, if necessary or the correction of any other internal derangement. The ligament and bone flap are drawn downward and the point to which the articular surface of the flap reaches is marked by a chisel cut. At this point a notch is made in the side of the tibia, forming an overhanging shelf of bone beneath which the lower end of the bone flap is mortised. The inner surface of the ligament is scarified and placed in contact with the denuded area of the tibia that the ligament may be firmly adherent to the bone when healing is complete. (Fixation is firm if a screw is inserted through the bony attachment of the distal end of the ligament.)

After Treatment.—The extremity is immobilized by a long leg cast at 150 degrees. Quadriceps setup exercises are enforced after the postoperative reaction subsides. Mobilization of the joint is begun three weeks postoperatively. Weight bearing in a cage knee brace is permissible. After the quadriceps is well developed, the knee can be extended to 180 degrees. Cultivation of muscle function by special exercises is of the utmost importance. Motion should not be forced but cultivated gradually.

Repair of Acute Rupture of the External Lateral Ligament

An isolated acute injury of the external lateral ligament, or an avulsion of the iliotibial tract from the lateral condyle of the tibia is a rather rare lesion. The technic of repair follows the same technic as outlined above for the internal lateral ligament (p 258). A proximal extension of the Henry approach to the fibula provides adequate exposure.

Platt calls attention to the fact that adduction forces, or adduction forces associated with rotation and hyperextension may produce a definite series of findings: (1) rupture of the lateral ligament and capsule close to the tibial margin; (2) avulsion of the distal end of the lateral ligament together with the styloid process of the fibula; (3) avulsion of the biceps tendon; (4) rupture or stretching of the peroneal nerve; (5) If the injury is excessively violent, a complete dislocation of the knee joint.

Obviously in these conditions, the status of the ligaments assumes a secondary role. Of the nine cases which Platt reports the peroneal nerve was completely ruptured in five. A peculiar finding at operation is the location of the ends of the nerve. The proximal fragment retracts together with the avulsed biceps tendon, while the distal portion of the nerve loops upward into the knee joint through a gap in the lateral capsule. The technic of repair of the peroneal nerve is described in Chapter XI. Suture of the biceps tendon follows the technics previously described in Chapter III.

Repair of Chronic Ruptures of the External Lateral Ligament

The majority of technics for repair of the internal lateral ligament are readily adaptable to the external lateral ligament. Only the Edwards procedure will be described in detail.

Technic (Edwards).—The fascia lata, the tendon of the biceps, the lateral condyle of the femur and the head of the fibula are exposed through a longitudinal lateral incision. The peroneal nerve should be carefully avoided. A rectangular flap three inches long is raised from the fascia lata, its base over the femoral condyle and is folded and sutured to form a narrow tube. A flap also three inches in length, is dissected up from the biceps tendon. The area on the external condyle of the femur to which the ligament is normally attached is exposed and a cavity one-fourth inch deep and one half inch long is made in the vertical axis of the bone. A similar cavity is excavated on the head of the fibula. The biceps flap is inserted into the groove on the external condyle and held with a small staple. The flap of fascia lata is turned down, inserted into the cavity on the head of the fibula, and also maintained in position by a staple. Both flaps are fixed in position while under strong tension. A few stitches are added to assist in supporting these attachments.

After Treatment.—(See p 258.)

RUPTURE OF THE CRUCIATE LIGAMENTS

Rupture or impairment of function of the cruciate ligaments is uncommon, as compared with that of other internal derangements of the knee. The anterior cruciate ligament is injured more often than the posterior. The anterior and posterior drawer signs are diagnostic. In association with injuries of the other ligaments, these signs are exaggerated.

Impairment of the cruciate ligaments is evidenced by anterior posterior instability. The test of their integrity is made with the knee flexed to 90 degrees. If the anterior ligament is ruptured or stretched, the tibia will glide forward on the femur, if the posterior ligament is elongated or torn, the tibia may be made to slide backward on the femur. The stability should be compared with that of the unaffected knee.

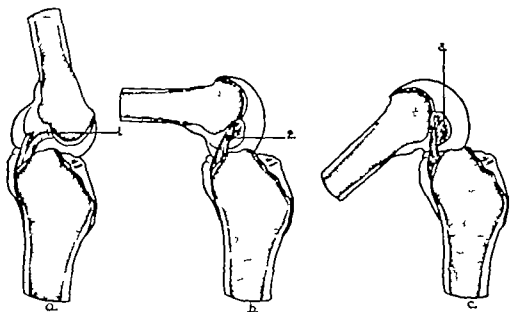

Fig. 203.—Cross section through middle of stripped joint. Note manner of attachment of posterior cruciate ligament. Some portion of ligament is taut in all positions of extension and flexion by twisting and rolling of ligament. a, Femoral attachment of ligament parallel with joint in extension. b, With partial flexion, the tension changes smoothly from posterior to anterior fibers. c, In flexed position, femoral attachment of cruciate ligament is perpendicular to joint surface; anterior cruciate ligament presents essentially same features. (From Brantigan, O. C. and Voshell, A. F. *J. Bone & Joint Surg.* 23: 44, 1941.)

Isolated injuries of the anterior cruciate ligament are far less common than those of the internal lateral ligament. Hyperextension can produce such an injury. Usually however if the cruciate ligament is torn there is more than likely a partial tear or stretching of other structures. A hematoma of the popliteal space should suggest a rupture of the posterior cruciate ligament if a forceful blow was struck on the upper end of the tibia of a flexed knee. Hyperextension injuries may injure both cruciate ligaments. A blow from the inner side may rupture both cruciates and the fibular collateral and vice versa, for lateral injuries. More commonly the anterior cruciate and internal lateral ligaments are injured simultaneously. We have observed fresh, incomplete avulsions of the posterior and anterior cruciate ligaments in connection with first episode injuries of the internal semilunar cartilage. In the majority of cases, by the time the knee is explored the area of rupture is partially replaced by an area of granulation tissue and pannus. The incomplete rents are not worthy of attempts at surgical repair.

In civilian practice, a complete, acute rupture of an anterior or posterior cruciate ligament is not often recognized unless associated with a locking lesion of the semilunar cartilage. During military service some of us had an opportunity to explore a large number of acute injuries of the knee primarily for cartilaginous injuries, though also for ligamentous injuries. It would seem that, in many cases, suture of an acute rupture of a cruciate ligament would be possible. Unfortunately the ligaments usually tear in a manner which precludes suture. Complete ruptures of the ligaments, ordinarily, are not clean transverse tears, or avulsions at their attachments. Rather, the ligament is frayed, shredded, and presents a Z- or sleeve-type of rupture and elongation. If arthrotomy is delayed for as long as two weeks, the ends undergo retraction and absorption precluding primary suture. Further many of the complete ruptures of the cruciate ligaments are associated with complete tears of the internal collateral ligament and lesions of the medial meniscus. The internal lateral ligament is usually repaired to the exclusion of the anterior cruciate ligament. Operation upon all three at one time would indeed be a major undertaking.

There is, however, one injury wherein the interruption of continuity of the cruciate ligaments may be easily recognized and efficiently repaired during the acute stage, i.e. avulsion of a bony attachment. Surgery is indicated if the attachment is displaced. These injuries are visualized in the roentgenograms as fractures of the tibial spine for the anterior ligament, and an avulsion fracture of the posterior rim of the tibial condyle for the posterior ligament. Avulsions of the ligaments from their femoral attachments do occur but without a substantial segment of bone.

An isolated repair of a chronic rupture of the cruciate ligaments is seldom indicated. An increased drawer sign and symptoms associated with moderate anteroposterior instability are ordinarily not sufficient indication for a procedure of this magnitude. The relationship of the various ligaments of the knee is demonstrated by this example: at arthrotomy a complete chronic rupture of an anterior cruciate ligament may be demonstrated in a knee which preoperatively manifested little or no clinical findings indicative of this pathology. Thus, it becomes apparent that if the remainder of the ligamentous structures are relatively intact and the muscles controlling the joint are well developed, the loss of one cruciate ligament is often compatible with relatively normal function of the joint. The formulation of the indication for an isolated repair of a cruciate ligament is difficult and even questionable. Voshell makes the following statement:

In the presence of a good tibial collateral ligament and well trained muscular structures the anterior cruciate ligament need not be repaired except under unusual economic or athletic situations even then there would be some query as to whether the after results would almost equally interfere with the knee function. The tibial collateral ligament is the most important single ligament but even it is dependent upon the efficiency of one or both cruciates, and of the posterior

A marked anterior drawer sign, associated with severe lateral instability of the joint and recurrent traumatic episodes, does suggest repair in certain proportions. Frequently there is a marked excursion with subluxation of the joint which the patient can voluntarily perform. Should the anterior cruciate ligament or the internal lateral ligament, or both, be repaired? The evidence favors repair of the internal lateral ligament alone provided the posterior

cruciate ligament is intact. From this type of repair however one should not expect complete stabilization of the joint particularly in flexion with the muscles relaxed. If, after a reasonable period of convalescence stability of the joint is still inadequate to prevent excessive motion repair of the anterior cruciate ligament may be undertaken. This is about the only circumstance wherein reconstruction of the anterior cruciate ligament is indicated.

Repair of Acute Rupture of the Cruciate Ligaments

Successful suture of the central portion of a cruciate ligament has been reported, but ordinarily it is not possible. When the femoral attachments are avulsed, it may be possible to place a suture in the end of the ligament; anchorage is obtained by passing the suture through a hole drilled in the condyle at the original site of attachment.

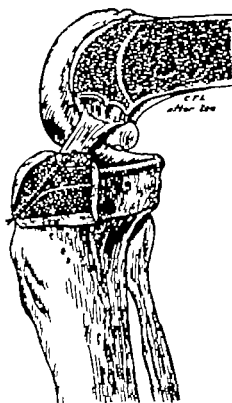

Fig. 207.—Reduction of avulsion fracture of attachment of anterior cruciate ligament. (Redrawn from Lee, Harold G. *J Bone & Joint Surg* 19: 460 1937)

Open Reduction of Avulsion Fractures of the Tibial Attachment of the Anterior Cruciate Ligament.—Technic (Lee)—An anteromedial incision is made over the knee and the quadriceps tendon, patella and patellar tendon are displaced laterally completely exposing the joint. The semilunar cartilages, if damaged, are removed in their entirety. Two holes are drilled from the anterior surface of the tibia to the fracture cavity beginning medial to the attachment of the patellar tendon and three-fourths inch below the margin of the tibia, and converging slightly at the lower end. The drills should emerge at the edges, or immediately outside the edges of the cavity in order that the fragment may be fitted snugly into its normal position. If the fragment is large, a hole may also be drilled through the fragment, although caution should be exercised to prevent splitting of the bone. A double suture is passed upward

through one hole in the tibia, thence through the hole in the fragment, or, if the fragment is small, the suture is passed through the anterior cruciate ligament at its attachment to the bone. Finally the suture is brought distally through the second drill hole in the tibia and the two ends are drawn tight and tied. If the cruciate ligament is too lax following this procedure, the cavity is enlarged anteriorly and the fragment moved forward.

After Treatment.—The knee is placed at 15 degrees' flexion and immobilized in a plaster shell. Immobilization is continued for five or six weeks then followed by routine physical therapy and exercise. Extension should not be forced.

Posterior Cruciate Ligament—Technic (Abbott, et al)—The posterior aspect of the knee is exposed by a midline curvilinear or bayonet incision in the popliteal space. The posterior cutaneous nerve is identified and traced to the posterior tibial nerve. This structure along with the popliteal artery and vein, are retracted to one side. The lateral head of the gastrocnemius is divided transversely above the femoral condyle and retracted medially with the vessels and nerves, thereby exposing the posterior capsule of the joint. The posterior segment of the posterior cruciate ligament along with the fragment of bone is located through the defect in the capsule. With the knee in slight flexion the bony attachment is accurately fitted into the defect on the posterior rim of the tibia and fixed by a screw or suture.

After Treatment.—The extremity is immobilized in a long leg cast with the knee at 160 degrees. Quadriceps set-up exercises are begun on the second day. Active motion of the knee may be instituted at the third postoperative week, with protected weight bearing at the end of the fifth week.

Repair of Chronic Rupture of the Anterior Cruciate Ligament

In the first edition of this book, the criticism was offered that the Hey Groves procedure was formidable and extensive that the procedure should be used with reserve unless disability was extreme. That tenet still holds good. We have employed simpler operations (Campbell technic) which followed essentially the same mechanical principles, yet seemed less traumatic. Following a rather devious route however we have returned to the original of all cruciate ligament operations, the Hey Groves technic. This procedure was originally described in 1917. In 1920 Hey Groves modified the technic according to a suggestion by Alwyn Smith. The combined operation is described below.

Combined Repair of the Anterior Cruciate and Internal Lateral Ligaments (Hey Groves)—A long J or reversed J incision is made along the lateral aspect of the thigh and across the anterior aspect of the knee the most distal portion of the incision being just below the tubercle of the tibia. The tibial tubercle is resected and after incision of the capsule and synovial membrane on each side the patella and capsule are turned proximally. (Preferably this procedure should be carried out through an anteromedial utility incision [p 140] combined with a second lateral incision along the thigh function of the quadriceps muscle returns earlier than is possible following the use of the Hey Groves incision.) The knee is now flexed and the joint explored. A strip of fascia lata 8 inches long and $1\frac{1}{2}$ inches wide is next dissected downward to the lateral incision its attachment at the head of the fibula being retained. A $\frac{1}{8}$ inch hole is drilled through the external condyle of the femur the opening being

placed as far back as possible on the outer aspect of the intercondylar notch. Another hole is drilled in the tibia, so placed that the inner orifice lies just in front of the tibial spine, and the external orifice presents over the anteromedial or most prominent part of the medial condyle of the tibia. Thus, the new ligament is as oblique as possible in a sagittal plane. A strand of gauze is passed through each hole to remove bone dust or debris. The edges of the orifice on the outer aspect of the femur and of that on the articular surface of the tibia are beveled so as to form a smooth funnel-shaped opening. Using a piece of gauze as a pilot, the strip of fascia lata is drawn through the hole in the femur, thence through the hole in the tibia, and pulled taut in flexion. The residual three inches of the fascia are passed up along the medial aspect of the joint and fixed to the internal condyle of the femur. In general the fascial strip is in line with the anterior border of the internal lateral ligament. Fixation may be secured by sutures or stainless steel staples.

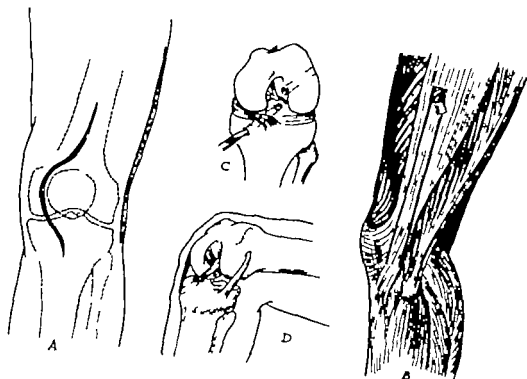

Fig. 206.—Hey Groves' technique of combined repair of anterior cruciate and internal lateral ligaments. *A* Operative field may be exposed by anteromedial incision for knee joint, and longitudinal lateral incision for fascia, or entire field may be exposed by one long J or reversed J incision. *B* Pedunculated strip of fascia obtained from thigh, attachment at distal end being preserved. *C* Tunnels reamed through lateral condyle of femur and medial condyle of tibia for passage of new ligament. *D* New ligament drawn through tunnels in tibia and femur, end of fascia attached to internal condyle of femur to reinforce internal lateral ligament.

After Treatment.—The extremity is immobilized in a long leg cast with the joint at 160 degrees, the cast being substantially windowed to allow for swelling. Suspension in an elevated position will reduce postoperative reaction. Quadriceps setups are begun five or six days after the operation. At three weeks the cast is removed, the extremity suspended in a mobilization splint (p. 73) and graduated exercises instituted. Weight bearing in a locked brace is permissible when the quadriceps is well developed and the joint is extended. Unprotected weight bearing is not resumed for another three months.

Repair of Chronic Rupture of the Posterior Cruciate Ligament

Technic (Gallie and Le Mesurier)—Through an incision on the inner side of the midline posteriorly, extending from the middle of the thigh to the upper portion of the calf the semitendinosus tendon is detached from the muscle as high as possible in the thigh and stripped downward to its insertion. A split patellar skin incision is made (p 143) and its medial edge retracted exposing the insertion of the semitendinosus tendon. The end of this structure is drawn under the sartorius muscle to the front of the leg. The posterior medial incision is then carried down through the deep tissues, the vessels and nerves being retracted laterally, bringing into view the space between the heads of the gastrocnemius muscle. This space is widened to expose the posterior capsule of the knee. A hole one fourth inch in diameter is drilled from the posterior aspect of the tibia just below the articular surface to a point close to the insertion of the semitendinosus tendon. By means of a bodkin, the tendon is drawn through the drill hole into the popliteal space (Fig 209).

The patient is placed in the supine position and the patella and patellar tendon are split longitudinally, exposing the interior of the joint. With the knee flexed the bodkin, with the tendon attached, is pushed from behind forward through the posterior capsule at a point just above the hole in the tibia posteriorly and in the normal line of the posterior cruciate ligament. The bodkin is then pushed forward within the synovial sheath of the posterior cruciate ligament, its point emerging at the most anterior attachment of the ligament to the internal condyle of the femur. A third small incision exposes the subcutaneous surface of the internal condyle of the femur, and a one-fourth inch hole is drilled through this structure to appear at the normal insertion of the posterior cruciate ligament. The tendon is then drawn through the internal condyle tightened with the knee in extension and sutured to the internal lateral ligament.

After Treatment.—See above.

Repair of Chronic Rupture of the Anterior and Posterior Cruciate Ligaments

Cubbins and his associates have devised a technic whereby repair of both the anterior and posterior cruciate ligaments may be accomplished at one operation.

Technic (Cubbins et al.)—An incision thirteen inches in length is begun ten inches above the knee joint on the lateral aspect of the thigh and carried distally to a point just posterior to and below the head of the fibula. Two strips of fascia lata, each one inch in width, are dissected downward, one to a base at the level of the lateral femoral condyle the other remaining attached to the lateral condyle of the tibia. These strips are utilized to reconstruct the anterior and posterior cruciate ligaments, respectively.

The knee joint is exposed by an anteromedial incision (p 140). The synovial membrane and periosteum of the medial condyle of the femur are incised for a distance of two and one-half inches and elevated three-fourths inch. A similar incision is made longitudinally over the anterior medial surface of the internal condyle of the tibia, and the periosteum is again dissected up three fourths inch. With a drill $13/32$ inch in diameter three holes

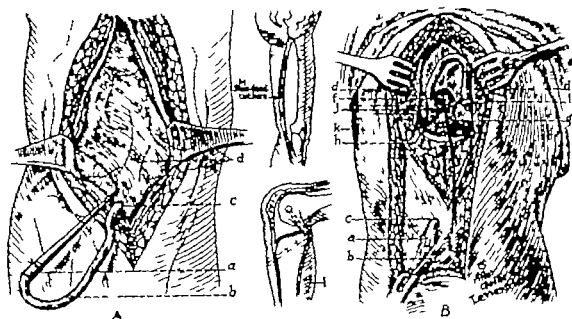

FIG. 209.—Repair of posterior cruciate ligament (Gallie). **A** Steps of procedure through posterior incision. Semitendinosus tendon has been detached from muscle, freed to its insertion on tibia, and passed from before backward through a hole drilled in condyle of tibia. **a**, Sharp pointed bodkin; **b**, semitendinosus tendon; **c**, drill hole through condyle of tibia; **d**, dotted lines outline the bones and posterior cruciate ligament. **B** Steps of procedure through anterior incision. Bodkin has been passed through posterior capsule and along posterior cruciate ligament, beneath synovial membrane, to point of attachment of posterior cruciate ligament to femur. New ligament anchored by means of a hole drilled through internal condyle of femur. **a**, Semitendinosus tendon; **b**, insertion of suture; **c**, hole through condyle; **d**, split patella retracted; **e**, posterior cruciate ligament; **f**, anterior cruciate ligament. A hole in synovial membrane; **g**, end of semitendinosus tendon; **h**, wire loop through hole in internal condyle of femur; **i**, small medial incision. Insert shows sagittal section through joint and operation completed. (Redrawn from Gallie and LeJeune, *Ann. Surg.* 85: 593, 1927.)

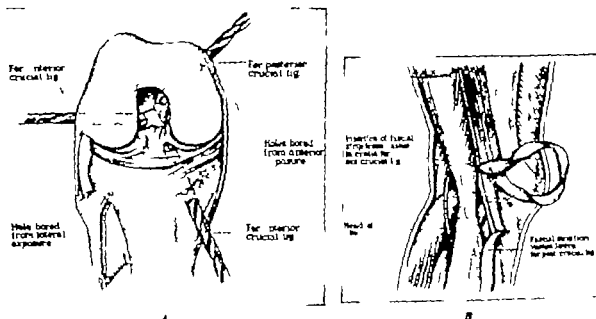

FIG. 210.—Combined repair of anterior and posterior cruciate ligaments. (Cuthbert et al.) **A**, Holes made for insertion of new ligaments. **B**, Dissection of strips of fascia for new anterior and posterior cruciate ligaments. (From Cuthbert, W. R., Callahan, J. J. and Scuderi, C. E. *Surg., Gynec. & Obst.* 64: 221, 1937.)

are made in the condyles for insertion of the new ligaments. The first hole is drilled through the medial condyle of the femur obliquely downward and anteriorly from without inward (Fig. 210A). The other two holes are to serve for the passage of the anterior cruciate ligament. For the first of these the drill

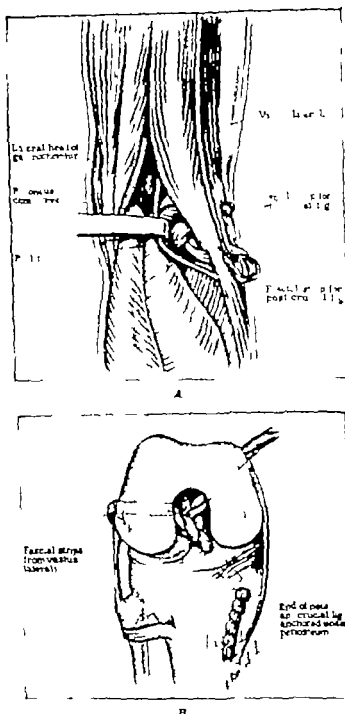

Fig. 211.—Same as Fig. 210. A. Y-shaped posterior cruciate ligament being drawn through fascia over head of fibula and beneath gastrocnemius, peroneal nerve, and popliteal tendon. B. Repair of ligaments completed. (From Cubbins, et al. *Surg. Gynec. Obst.* 64: 221, 222, 1937.)

point is placed in the osteoperiosteal bed which has been prepared on the internal condyle of the tibia, and passed obliquely upward and forward to emerge just anterior to the spine of the tibia. The remaining hole is drilled horizontally through the posterior portion of the lateral condyle of the femur. The new

ments are slightly twisted and the strip for the anterior cruciate ligament drawn through the hole in the external condyle of the femur into the knee joint. The new posterior cruciate ligament is then carried through the fascia covering the head of the fibula and inserted beneath the lateral head of the peroneus muscle, peroneal nerve and the popliteus tendon thence through the posterior capsule into the knee joint, and on through the medial condyle of the femur. The new anterior cruciate ligament is next drawn through the hole in the internal condyle of the tibia. Both ligaments are pulled taut with the knee flexed 135 to 145 degrees, and sutured in their respective osteo-osseal beds. In closure of the deep structures, which is accomplished with continuous catgut sutures, one from below and one from above, a small opening is left in the midportion of the incision to permit the escape of hemorrhage. The skin is closed loosely with clips.

After Treatment.—(See above.)

HYPERTROPHY OF VILLI AND INFRAPATELLAR FAT PAD

The symptoms of hypertrophic villi and enlargement of the infrapatellar fat pad are similar to those produced by derangement of the cartilage, although much less severe and much more rare. In fact, symptoms so seldom arise from villi or fat pads that the indication for operation usually is questionable. Not infrequently however a diagnosis of these lesions is made to condone operation wherein little or no abnormality is found.

We have no quarrel with those who would excise a few fibrotic tips or folds of the infrapatellar fat pad in conjunction with procedures on the knee joint. In rare exception, there is little reason to remove the entire fat pad.

LOOSE BODIES IN JOINTS

There are four different types of loose bodies for which operative measures are indicated: (1) osteochondritis dissecans, (2) osteochondromatosis or synovial osteochondromatosis, (3) detached osteophytes and (4) fragments from fractures of the articular surfaces or segments of the articular cartilage or iliac cartilages.

A perusal of the statistics of the Army Air Forces Orthopedic Service affords some interesting information as to the incidence and source of loose bodies. The number of arthrotomies carried out for loose bodies was second only to those for lesions of the menisci. In slightly more than one-half of 186 cases, the loose bodies were incident to osteochondritis dissecans. In one-third of the cases, the origins of the loose bodies could not be determined. Fractures of the articular surface represented approximately 11 per cent, and osteochondromatosis 2 per cent. In 18 per cent of the cases, loose bodies were located in the posterolateral or posteromedial compartments of the knee.

Even though the loose bodies apparently are limited to the posterior compartment, a generous anteromedial incision should be made to permit thorough inspection of the anterior compartment. The loose bodies in the posterior compartment are readily accessible through a Henderson incision (p. 144).

More than one loose body is present in approximately one-third of the cases. Roentgenograms may give an erroneous impression in this regard; they do disclose the presence of cartilaginous loose bodies. Without exception, roent-

genograms should always be made prior to closure of the wound. In one Army Air Force case, the preoperative films revealed the presence of three large loose bodies. At operation, three were found and removed. Roentgenograms were



Fig. 212.—Large, loose body in lateral portion of suprapatellar pouch, smaller body in posterolateral compartment. Small fragment of bone opposite posterior surface of external condyle of femur is a sesamoid bone in lateral head of gastrocnemius muscle, not a loose body.

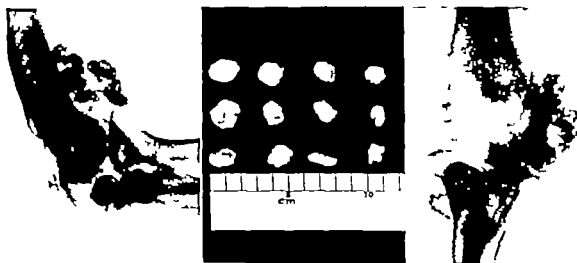

Fig. 213.—Multiple loose bodies in elbow. Eleven osteocartilaginous bodies can be counted in roentgenograms, twelve loose bodies were removed. Roentgenograms should always be made prior to closure of joint.

not made in the operating room. Two weeks postoperatively one of the three loose bodies visualized in the original roentgenogram was still present in the intercondylar notch. Obviously there were four loose bodies, one without a bony center.

Osteochondritis Dissecans

This condition is observed chiefly in the knee joint. Less frequently loose bodies are found in the elbow ankle shoulder and hip. Only operative treatment as applied to the knee will be described the surgical procedures followed in other joints being essentially similar.

Symptoms from loose bodies in the knee joint are, as a rule, less severe than those induced by derangement of the semilunar cartilages. The patient complains of a dull, aching pain in the joint and often states that he can palpate a loose body. Palpation of such a body or bodies by the surgeon and roentgenographic studies will substantiate the patient's statement. Surgery may be undertaken while the loose body is still retained in a cavity on the articular surface before extrusion into the joint takes place this condition is, of course, confirmed only by a roentgenogram. Although advised by some authors, watchful waiting until the body is extruded into the joint is neither necessary nor desirable.

Unless loose bodies are retained in situ locking is frequently the predominant symptom and in contrast to the locking incident to lesions of the semilunar cartilage is often only momentary being followed by spontaneous relief with a snap of the loose fragment as it passes from between the joint surfaces. A pedunculated loose fragment may also pass in and out spontaneously causing frequent episodes of momentary locking. Usually, only a slight reaction is associated. The patient rapidly becomes adept at disengaging the loose body with a little maneuvering.

If the symptoms have been of short duration, a single loose body may be expelled into the joint whereas, if the affection is of long standing three or more may be found. The number and location of those containing bone may be determined by the roentgenogram cartilaginous bodies, however may not be visible. Rarely the body may be partially detached one portion acting as a hinge, and move back and forth into and out of the cavity causing irritation and reaction. Or a loose body from a distant portion of the joint may adhere to the joint surface and become attached secondarily by a pedicle.

As a rule, these lesions are confined to the lateral aspect of the internal condyle adjacent to the intercondylar notch, although they may be found on the posterior aspect of the patella in the lower medial quadrant and, in a few cases, on the external condyle of the femur. Whatever the location, the operative principles are the same.

Technic.—The joint is exposed by a three-inch anteromedial incision. In a large number of cases this incision will give access to the entire disease process, although occasionally a body may have become attached to some portion of the joint, such as the posterior compartment necessitating a separate incision. If irritation is pronounced, a straw-colored serous fluid will escape when the synovium is incised. The joint is thoroughly searched for all loose bodies and any other mechanical derangement, especially of the semilunar cartilages. The knee is then slowly flexed and extended, bringing into view a cavity usually one-half to one inch in diameter on the intercondylar portion of the medial condyle. All detached and loosely attached particles are enucleated from the cavity and the overhanging edges of cartilage trimmed away. When the loose body is attached by a hinge, this is excised intact.

Occasionally, the hyaline cartilage remains attached over the loose body and the only evidence of its presence on inspection is a small elevated area on the articular surface of the internal condyle of the femur, slightly lateral to the main weight bearing surface i.e., near the attachment of the posterior cruciate ligament to the medial condyle. The edges of this elevated area are usually slightly depressed or indented. The cartilage over the nonviable area of bone usually presents a yellowish discoloration in contrast to the white, glistening, normal articular cartilage and may show more advanced signs of degeneration. In relatively recent osteochondritis dissecans, and particularly in young individuals, the cartilage may present an entirely normal appearance. In this event, a heavy straight skin needle may be used as a probe. Whereas normal cartilage is rubbery and resistant in consistency, the cartilage over the area of necrosis is less resistant and doughy. The nonviable body having been located an incision is made in the cartilage around this area and the loose body is removed with its cartilaginous covering or if not completely detached, the pathologic bone is removed with a curette to normal bleeding bone.

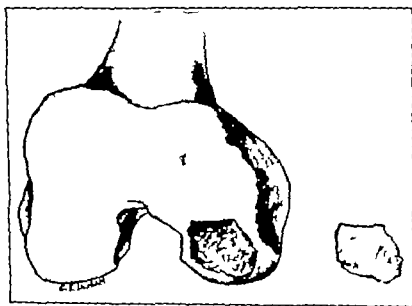

Fig. 214.—Osteochondritis dissecans with defect in condyle of femur. Insert shows loose body.

One should then review the roentgenograms made prior to operation, to see that all particles are removed. The joint is now flexed, extended, and massaged in every direction to extrude any remaining bodies. The suprapatellar pouch in particular should be inspected. Should there be any question of a persistent body a careful digital examination should be made a fresh sterile glove being worn for the purpose a small loose cartilaginous body which is not visible in the roentgenogram may be found. Following this procedure roentgenograms are made in both planes to insure removal of all loose bodies shown on the preoperative film. Finally the joint is thoroughly lavaged with sterile saline solution to float out any particles of bone dust or small fragments of cartilage.

After Treatment.—Postoperative care and rehabilitation of the joint are carried out along essentially the same lines as those for other types of internal derangement (p. 249) with the following exceptions hemorrhage from the raw

surface of the condyle of the femur is frequently sufficient to warrant aspiration. The mobilization stage of rehabilitation should be delayed until fourteen days following operation, or even perhaps three weeks, depending upon the reaction. The weight-bearing period is commensurately delayed, as the raw surface usually involves a portion of the weight bearing surface of the femoral condyle.

Defects which involve a major segment of the weight bearing surface of the femoral condyle will eventually produce some degree of disability from degenerative arthritis. The minor lesions, particularly those primarily located in the periphery of the weight-bearing surface and involving the intercondylar notch produce little or no disability. Persistent disability may also arise from retained loose bodies or from secondary changes already present incident to an irritating lesion of long duration.

Osteochondromatosis

This is a rare pathologic process characterized by the formation of synovial osteochondromata. The symptoms consist principally of pain and limitation of motion. Any joint may be involved though primarily the large joints are affected, the majority of cases having been reported in the knee and, less commonly the hip and shoulder.

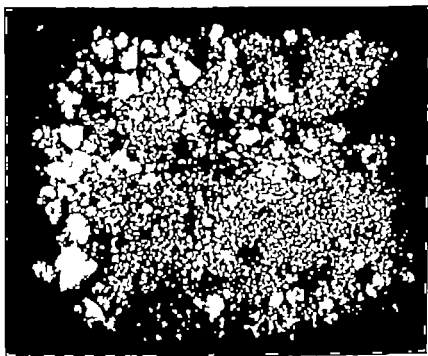

Fig. 215.—Loose bodies removed from knee joint. Diagnosis: osteochondromatosis.

Knee

The bodies are formed from the synovial membrane. In many cases they are present in large numbers; often a hundred or more are found, and even thousands have been reported. The pathologic process varies considerably. There may be multiple loose bodies in the joint while the synovial membrane remains apparently normal, or there may be extensive changes of the entire



Fig. 216.—Extensive osteochondromatosis of knee. Removal of loose bodies required complete synovectomy of posterior compartment and partial synovectomy of anterior compartment.



Fig. 217.—Osteochondromatosis of hip before and after surgery

synovium or a portion thereof. Small cartilaginous titlike projections of the villi may be observed in the process of forming multiple loose bodies; this type is usually associated with a thickened synovium. Because of the constant irritation, the pathologic changes may resemble those of traumatic arthritis or localized osteoarthritis.

Treatment consists of removal of the loose bodies and a complete or partial synovectomy (Ch. XIII). The extent of the synovectomy is dependent upon the extent of the pathologic process. The following procedure was utilized in one case, as illustrated in Fig. 216.

With the patient in a prone position a curved posterior longitudinal incision was made across the knee joint, the nerves and vessels being retracted to expose the posterior aspect of the joint. The capsule was distorted by numerous groups of irregularly sized tumors, which in turn were composed of innumerable small loose bodies, matted together. These masses occupied practically the entire posterior compartment of the joint, even protruding into the posterior portion of the intercondylar notch of the femur. A large circular area over the lateral surface of the medial condyle was eroded and occupied by one of these tumor masses. All of the masses were friable, and broke easily when dissected away. In addition discrete small cartilaginous and osteocartilaginous bodies were found growing from the synovium. Thorough eradication of the small tumor masses necessitated an almost complete posterior synovectomy. The attachment of the posterior cruciate ligament to the tibia had been almost wholly destroyed by pressure necrosis from a tumor growth. The remainder of the posterior portion of the cruciate ligament was destroyed in removal of the intimately attached cartilaginous bodies. The posterior incision was then loosely closed, the patient placed in a supine position and the anterior compartment of the knee exposed by an anteromedial incision. The same process was found in the anterior portion of the joint, the synovium and the semilunar cartilages being widely involved. Eradication of the tumor masses necessitated a rather extensive synovectomy and meniscectomy. Postoperative roentgenograms were made to verify complete excision of the osteocartilaginous bodies. The patient regained normal function of the knee and no evidence of recurrence of the growths was present two years postoperatively.

After Treatment.—(See Synovectomy, Chapter XIII.)

In a few cases the condition recurs repeatedly although the synovial membrane may be apparently normal on inspection. Generally, however, relief is permanent.

Hip

In the hip removal of all loose bodies from the capsule of the joint is considerably more difficult than in the knee.

Technic.—Through an anterior iliofemoral incision (p. 146) the capsule is incised longitudinally throughout its length. Usually the synovial fluid will be materially increased. Irrigation of the cavity with saline solution will facilitate removal of the loose osteocartilaginous bodies. With a fresh glove, a thorough digital examination is made. The findings on inspection should be confirmed by a roentgenogram. A complete synovectomy as may be performed in the knee joint is of course not feasible.

Detached Osteophytes

Osteoarthritis may give rise to loose bodies from osteophytes detached from the margin of the joint. After remaining loose in the joint, they undergo changes similar to those of other loose bodies and impinge upon the joint surfaces. Symptoms of impingement, palpable bodies, and roentgenographic demonstration are indications for operation.

Loose Bodies Following Fracture

Loose bodies associated with fractures involving the articular surface usually are removed at the time of open reduction of the fractures. If discovered subsequently, the treatment is similar to that described for other loose bodies.

PELLEGRINI-STIEDA'S DISEASE

This term is a misnomer, "ligamentum ossificans" might be more applicable. The characteristic lesion consists of a semilunar shaped bony mass in the anterior fibers of the internal lateral ligaments near the femoral condyle. The more proliferative lesions may present relatively large irregular areas of ossification. We have observed the same process in the external lateral ligament.

The process of development is similar to that of lesions on the medial aspect of an elbow in baseball pitchers, and of *myositis ossificans*, i. e. injury hematoma calcification and ossification.

The therapy of most of these heterotopic lesions follows a relatively common pattern. If the initial injury receives proper treatment, chiefly immobilization, the lesion will not develop or will be of slight degree. The ligamentous injuries of the knee are regarded as simple sprains and the patient ordinarily does not seek the aid or advice of a doctor. When first observed the process of ossification is usually fairly well advanced, the patient complains of pain over the region of the adductor tubercle and limitation of motion of the knee, and an area of tenderness and tumefaction may be elicited. At this stage of immaturity, overzealous attempts at treatment, particularly mobilization and massage, merely stimulate and prolong the evolution of the process. Surgery is definitely contraindicated during the formative period. Kulowski reports one case wherein removal of the bony mass was followed by a recurrence of bone formation which was more extensive than the original mass. Conservative measures must be carried out until the bony mass manifests a regular, rounded, circumscribed and relatively dense lesion. Premature ossification exhibits a fluffy less dense irregular pattern.

The evolutionary process of the heterotopic bone formation from injury to complete maturity requires from nine to twelve months. During this time one must observe a policy of "skillful neglect." By the end of this period many of these areas will have been partially or occasionally wholly absorbed, and will no longer cause symptoms or interfere with function of the knee. On the other hand, the mass may be sufficiently large and the symptoms sufficiently severe to warrant excision.

Technic.—A longitudinal incision three inches in length is made over the internal condyle of the femur on the medial aspect of the knee. Exposure is not difficult, in that the mass is relatively subcutaneous at the adductor tubercle.

Discrete masses are removed by sharp dissection. The more extensive lesions may intimately involve the proximal end of the ligament, the attachment of the adductor magnus muscle and adjacent portions of the vastus medialis muscle. Or the mass may be an intimate part of the femur and require removal with an osteotome in much the same manner as an osteochondroma.

After Treatment.—The extremity should be immobilized for a period of ten days. Weight-bearing is then instituted, the joint being supported by a cage knee brace. No motion is allowed for an additional month, and free use of the knee is not encouraged until the lapse of three months. The after treatment of the less extensive lesions may be less cautious.

Ossification may partially recur in the area of resection, though recurrence will be minimized if surgery is reserved for those cases which present definitely mature lesions.



Fig. 318.—Ossification of internal lateral ligament secondary to injury. Typical so-called Pellegrini-Stieda's disease, represented by half-moon ossification, region of adductor tubercle of femur.

LESIONS OF THE PATELLA

During the latter part of World War II, lesions of the patella were recognized as a common source of internal derangements of the knee, capable of producing rather considerable disability without other pathologic processes. Earlier their existence frequently was not suspected until the joint was visualized at arthrotomy for other internal derangements. Gradually this source of disability assumed more and more importance and was recognized more often. Luck classifies these lesions as follows

- 1 Chondromalacia of the patella of idiopathic origin, or from acute trauma (contusion or twist) or a valgus quadriceps mechanism

- 2 Osteochondritis dissecans
- 3 Recurrent dislocation or subluxation of the patella
- 4 Bipartite patella
- 5 Hypertrophic arthritis
- 6 Fractures of the patella (malunited ununited, marginal, or tangential)

The predominant symptoms in this group of lesions consists of a catching or "giving away" on flexion and extension of the knee, such as going up and down steps, pain on motion, and a sensation of grating and grinding. Crepitus between the patella and the femur particularly on full flexion, is the most predominant finding. Some of the patellar lesions may be associated with mild effusion in the joint following excessive activity or rotary strains of the knee.

Roentgenograms are of little value in determining the extent of damage to the articular cartilage. An osteochondritis dissecans of the patella is best visualized in a slightly overexposed lateral view. The bipartite patella, or marginal fractures may be visualized in the anteroposterior view, and in the Waters position.

For details as to treatment, we refer the reader to the following sections: chondromalacia of the patella (Chapter XIII), recurrent dislocation of the patella (p 310) hypertrophic arthritis of the knee (Chapter XIII) osteochondritis dissecans (p 272) ununited fractures of the patella (p 640) and tangential fractures of the patella (p 411).

A word or so about the remainder. Osteochondritis dissecans of the patella is usually associated with a chondromalacia which is considerably more extensive than the peripheral margins of the avascular portions of the bone. In general treatment is carried out as described above for osteochondritis dissecans of the femur. Residual disability is more or less directly proportionate to the size of the chondromalacic changes. The latter are rarely so extensive as to warrant patellectomy. Almost without exception the patella should be given the benefit of the doubt. If necessary patellectomy may be carried out later.

The treatment of bipartite patella and marginal fractures of the patella is essentially the same. If the roentgenograms reveal sufficient incongruity and irregularity of the articular surface of the patella, the small marginal fragment is excised. These two lesions assume some medicolegal importance, in that the former is of congenital origin and may be confused with the latter.

TRAUMATIC ARTHRITIS OF THE SPINE

Uncomplicated acute traumatic spondylitis usually responds well to conservative treatment. There is, however, one clinical entity Kummell's disease which is supposedly a sequel to spinal injury, wherein operative measures may be necessary. The symptoms and signs are not manifested until weeks or months after injury. The kyphos, which develops gradually, may simulate that of tuberculosis of the spine.

The treatment consists of immobilization of the spine in slight hyperextension until the symptoms have disappeared. This may be accomplished by plaster casts or braces. If these measures do not prove successful, fusion of the affected region may be indicated.

Coccygodynia Painful Coccyx

Coccygodynia should be differentiated into two types, traumatic and functional. Surgery is positively contraindicated in the latter, as many of these cases improve or are exacerbated by any form of therapy or no therapy. The functional type of coccygodynia is usually observed in a highly nervous woman the onset is insidious and there is no history of trauma. It is a local manifestation of a general nervous instability.

There are two types of surgical sacrococcygeal joints (1) the rigid coccyx with pain on pressure in a sitting position (2) traumatic arthritis in a movable sacrococcygeal joint with prominence of the lower end of the sacrum and the coccyx to the degree that it is subjected to constant trauma. Pain should be localized to the joint and not invade adjacent soft tissue structures such as the buttocks or thighs. Symptoms referable to the low back region definitely contraindicate surgery. Even in the presence of severe angulation surgical intervention is not warranted in acute injuries of the sacrococcygeal articulation. Conservative measures should be carried out for at least six months.

To distinguish patients who are not likely to be benefited by surgery Steindler advocates infiltration of the coccygeal region with novocaine if relief is obtained temporarily excision of the coccyx will probably alleviate the symptoms.

Despite careful selection of cases, a few patients may have persistent pain. The operation consists of excision of the coccyx.

Technic.—The skin and subcutaneous tissue are incised in the midline over the lower portion of the sacrum and coccyx. The sacrococcygeal articulation is separated, the proximal end of the coccyx is grasped with an Ochsner forceps, and the bone is removed from above downward dissection being made close to the bone. As an added precaution, the left hand may be placed beneath the drapes and the gloved index finger inserted into the rectum to serve as a guide during the dissection of the deep surface of the coccyx. An assistant closes the wound, or the surgeon may redress, if he is to continue the operation.

After Treatment.—Care should be exercised to prevent infection by feces and urine for this purpose a commode rather than a bedpan should be employed. Collodion dressings will aid in preventing contamination of the wound. The patient should be instructed to use a horseshoe-shaped pillow, or a rubber cushion for two or three months to prevent contusion or pressure of the coccygeal area.

TRAUMATIC ARTHRITIS OF THE SHOULDER

(Baseball Pitcher's Shoulder)

Traumatic injuries about the shoulder are frequently of occupational origin i.e. the result of repeated severe strains on the joint structures. The disability may arise from a pathologic process in a single structure or tissue, or as is more often the case, a combination of injuries to the tendons, bursae, synovium, and cartilaginous surfaces of the joint perhaps eventuating in a true osteoarthritis with loose bodies.

Bennett in discussing injuries of this nature in baseball players, points out a variety of entities. Frequently the lesion is similar to the supraspinatus

syndrome (Ch XX). In baseball pitchers, particularly there are two groups of lesions which differ from those routinely observed. The anterior group are caused by trauma to the soft tissue structures as the head of the humerus presses against the coracoid process on the finish of the follow through of the pitch. These usually respond to conservative treatment. Lesions of the posterior compartment are due to the severe strain and pull on the posterior capsule and synovial membrane, together with the direct repeated trauma to the posterior inferior border of the glenoid, the latter produces an arthritis in the form of an ordinary osteoarthritic spur. The irritation of the capsule and synovium may lead to an irritation of the circumflex nerve with radiating pains referred to the deltoid region. The extent of the pathologic process in the bone and joint is demonstrable by two view roentgenograms of the shoulder. Surgical treatment consists of posterior exposure of the shoulder joint and removal of the exostosis.

Technic (Bennett)—The incision is made along the spine of the scapula the deltoid muscle being detached and retracted laterally (p 159). Dissection is then continued between the teres minor and infraspinatus muscles, thus avoiding damage to the suprascapular nerve which supplies the infraspinatus from above and the nerve supply to the teres minor from the circumflex nerve below. Retraction of the two muscles at the level of the shoulder joint reveals the posterior capsule and posterior inferior aspect of the glenoid. (The variation of Rowe and Lee wherein the infraspinatus tendon is incised transversely may facilitate this exposure.) The exostosis is then excised.

After Treatment.—No special measures are required in the after treatment of this lesion other than a routine care of the wound and the exercises and physical therapy necessary to rehabilitation of the joint.

TRAUMATIC ARTHRITIS OF THE ELBOW

(Baseball Pitcher's Elbow)

The lesions commonly associated with the elbow in veteran pitchers are characteristic traumatic arthritis with thickening of the synovial membrane fibrillation of cartilage and mild hypertrophic changes about the junction of the cartilage and bone. Loose bodies usually are present in the joint. Small calcified bodies possibly chip fractures, or metaplastic bone as observed in Pellegrini-Stieda's disease are also encountered in the common origin of the flexor muscles. Kirby has observed a chip fracture on the posterior inner surface of the radius in two baseball pitchers. Both obtained a satisfactory result following removal of the loose fragment.

Treatment consists of removal of calcifications from the region of the internal condyle of the humerus and if present loose bodies from the elbow joint. In traumatic arthritis of long standing the osteophytes are trimmed from the olecranon and olecranon fossa when the elbow reaches this status of degeneration the patient's pitching days are numbered.

TRAUMATIC ARTHRITIS OF THE WRIST

Traumatic arthritis or sprain of the wrist may be followed by a slowly progressive degenerative lesion of the semilunar bone known as Kienboeck's disease, or a similar lesion of the scaphoid bone known as Preiser's disease.

Fig. 219.—Traumatic arthritis of elbow (baseball pitcher' elbow). Loose body in anterior compartment, calcification in attachment of flexor muscles to internal condyle and hypertrophic changes of olecranon and head of radius.

The condition is caused, presumably by interference with the vasomotor equilibrium which may be in the form of hyperemia, with decalcification of the bone, or the opposite, partial or complete obstruction of the circulation, and an apparent increase in density of the bone as compared with the other carpal bones. In the latter event the lesion is supposedly induced by partial dislocation and spontaneous replacement of the bone. The rarefaction is similar to that of Kummell's disease and the absorption that may be observed in central fractures of the neck of the femur. In some cases, eburnation of the bone suggests a low grade inflammatory process, in others, the bone is apparently an aseptic sequestrum from inadequate blood supply. The treatment consists of prolonged immobilization of the wrist and if this proves ineffectual, excision of the bone.

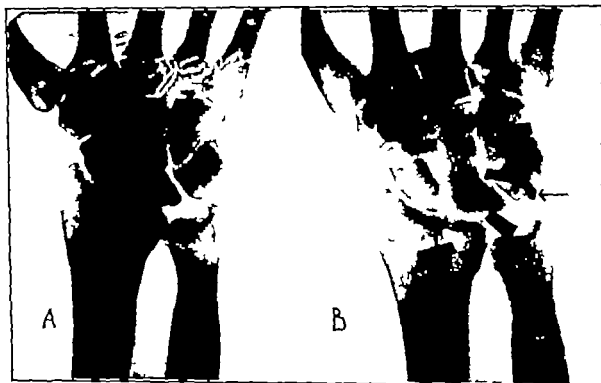

FIG. 220.—Kienbock's disease. A Aseptic necrosis of semilunar bone secondary to fracture. B Operating room roentgenogram. To identify semilunar bone prior to removal, skin clip as indicated attached to triangular bone.

References

- Abbott, L. C., Saunders, J. B. deC. M., Bost, F. C., and Anderson, C. E.: Injuries to the Ligaments of the Knee Joint, *J. Bone & Joint Surg.* 26: 503 1944.
 Albee, Fred H.: Sixty Four Joint Mice in the Shoulder, *J. Bone & Joint Surg.* 9: 601, 1927.
 Apley, A. G.: The Diagnosis of Meniscus Injuries. Some New Clinical Methods, *J. Bone & Joint Surg.* 29: 78 1947.
 Bazzocchi, Giovanni: The Regenerative Power of the Semilunar Cartilages in Relation to Therapy. *Ann. ital. di chir.* 14: 1237 1935.
 Bennett, G. E.: The Use of Fascia for the Reinforcement of Relaxed Joints, *Arch. Surg.* 13: 655 1906.
 Bennett, G. E.: Shoulder and Elbow Lesions of Professional Baseball Pitcher. *J. A. M. A.* 117: 510, 1941.
 Bennett, G. E., and Shaw, M. B.: Cysts of the Semilunar Cartilages, *Arch. Surg.* 33: 92, 1936.
 Boppe, Marcel, et al.: The Operative Treatment of Fractured or Displaced Semilunar Cartilage, *J. Bone & Joint Surg.* 14: 229 1932.
 Bosworth, D. M.: An Operation for Meniscectomy of the Knee. *J. Bone & Joint Surg.* 19: 1113, 1937.

- Boyd, H. B. and Hawkins, B. L. Patellectomy A Simplified Technique, Surg., Gynec. & Obst. 68 357, 1948
- Brackett, E. G., and Hall, C. L. Osteochondritis Dissecans, Am. J. Orthop. Surg. 15 79 1917
- Brantigan, O. C., and Voshell, A. F. Ligaments of the Knee Joint J Bone & Joint Surg. 23 66 1946.
- Brantigan, O. C., and Voshell, A. F. The Mechanics of the Ligaments and Menisci of the Knee Joint, J Bone & Joint Surg. 23 44, 1941.
- Brantigan, O. C., and Voshell, A. F. The Tibial Collateral Ligament Its Function Its Bursa, and Its Relation to the Medial Meniscus J Bone & Joint Surg. 23 1st, 1945
- Bristow, W. B. Internal Derangement of the Knee Joint, J Bone & Joint Surg. 17 606, 1935.
- Bristow, W. B. Internal Derangement of the Knee Joint, Am. J. Surg. 43 468 1939
- Bristow, W. B. Anatomical Variation of the Semilunar Cartilage Proc. Roy Soc. Med., Vol. 21 Part 1 Section of Orthopedics, p. 241 1927 28
- Cysts of the Semilunar Cartilages of the Knee, Robert Jones Birthday Volume, London, 1928 Oxford University Press, p. 209
- Internal Derangement of the Knee-Joint, J Bone & Joint Surg. 7 413 1925
- Internal Derangement of the Knee Joint, J Bone & Joint Surg. 17 605 1935.
- Bruce, J., and Walsley, R. Replacement of Semilunar Cartilages of Knee After Operative Excision, Brit. J. Surg. 25 17, 1937
- Buckley, E. J. Pellegrini-Stieda Disease U. S. Nav. M. Bull. 44 947 1945.
- Burman, M., and Sinberg, S. E. Condylar Movement in the Study of Internal Derangement of the Temporomandibular Joint, J Bone & Joint Surg. 28 251, 1946.
- Campbell, Willis C. An Operation for Repair of the Internal and External Lateral Ligaments of the Knee Joint, Surg. Gynec. Obst. 60 214, 1935.
- Differential Diagnosis of Traumatic Arthritis J Lab. & Clin. Med. 22. 30 1936.
- Internal Derangement of the Knee Surg. Gynec. Obst. 52 563, 1931
- Injuries and Surgical Diseases of Joints. Dean Lewis Practice of Surgery Vol. II Chap. V Hagerstown 1927 W. F. Prior Co., Inc.
- Repair of the Ligaments of the Knee, Surg. Gynec. Obst. 62 964 1936.
- Reconstruction of the Ligaments of the Knee Am. J. Surg. 43 473, 1939
- Campbell, W. C., and Mitchell, J. L. Loose Bodies in Joints, Indianapolis M. J. 32 521, 1929
- Semilunar Cartilage Cysts, Am. J. Surg. 6 330 1929
- Carroll, W. B. Use of Fascia Lata in Knee-Joint Instability J Bone & Joint Surg. 19 1018 1937
- Cave, E. F. Rowe, C. R., and Yee, L. B. K. Selection of Cases for Arthrotomy of the Knee in an Overseas General Hospital A Two-Year Follow Up Study J Bone & Joint Surg. 27: 603 1945
- Cave, E. F., and Staples, O. S. Congenital Discoid Meniscus Cause of Internal Derangement of Knee Am. J. Surg. 54 371 1941.
- Charney, J. Exposure of Posterior Horn of Medial Meniscus Lancet 2 71 1944.
- Cleveland, M., Willett, L. J., and Doran, P. O. Surgical Treatment of Internal Derangement of the Knee Joint Among Troops in Training at Fort Jackson, South Carolina, J Bone & Joint Surg. 26 829, 1944.
- Colonna, P. O. Osteochondromatosis of the Knee Joint, Surg. Gynec. Obst. 53 698 1931
- Cubbins, Wm. B., Conley, A. H., Callahan, J. J., and Seuder, C. S. A New Method of Operating for the Repair of Ruptured Cruciate Ligaments of the Knee Joint, Surg. Gynec. Obst. 54 299 1932.
- Cubbins, Wm. B., Callahan, J. J., and Seuder, C. S. Cruciate Ligament Injuries, Surg. Gynec. Obst. 64 218 1937
- Dathie, J. J. R., and MacLeod, J. G. Rehabilitation After Meniscectomy; Experience at Army Convalescent Depot, Lancet 1 197 1943
- Edwards, A. H. Operative Procedure Suggested for the Repair of Collateral Ligaments of the Knee-Joint, Brit. J. Surg. 8 66, 1921
- Fairbank, H. A. T. Internal Derangement of Knee in Children and Adolescents, Proc. Roy Soc. Med. 30 427, 1937
- Finder, J. G. Calcification of the Tibial Collateral Ligament A Report of Forty Two Cases, J. A. M. A. 102 13/3, 1934.
- Discoid External Semilunar Cartilage. A Cause of Internal Derangement of the Knee Joint J Bone & Joint Surg. 16 304 1934
- Flaker, A. G. T. Internal Derangements of the Knee-Joint ed. 2, London W. C. L., 1933 H. K. Lewis & Co.
- Freiberg, A. H. Osteochondritis Dissecans, J Bone & Joint Surg. 5 3, 1923
- The Removal of the Meniscus From the Knee Joint J Orthop. Surg. 3 607 1921.
- Gallie, W. E., and Lemesurier, A. B. The Repair of Injuries to the Posterior Crucial Ligament of the Knee-Joint Ann. Surg. 25 692, 1927
- Geschickter, C. F., and Copeland, M. M. Tumors of Bone New York, 1931 The American Journal of Cancer

- Groves, E. W. Hey: Operation for Repair of the Crucial Ligaments, *Lancet* 2 674 1917
- The Crucial Ligaments of the Knee-Joint Their Function, Rupture, and the Operative Treatment of the Same *Brit. J Surg* 7 50, 1920.
- Haggart, G. E.: Synovial Cysts of the Popliteal Space; *Clinical Significance and Treatment* *Ann. Surg.* 118 438, 1913.
- Hanser E. D. W. Loose Body of the Knee Derived from the Meniscus, *J Bone & Joint Surg.* 24 307, 1942.
- Hedrick, Donald W., and Jones, Horace C.: Pellegrini-Stieda's Disease Clinical and Roentgenologic Considerations, *Radiology* 23 180 1934
- Henderson, Melvin S.: Bucket Handle Fractures of the Semilunar Cartilages, *J. A. M. A.* 90 1350, 1928.
- Chronic Osteitis of the Semilunar Bone (Klenböck's Disease), *J Bone & Joint Surg* 8 504, 1926.
- Injuries to the Semilunar Cartilages of the Knee Joint, *Surg Gynec. Obst.* 51 720, 1930
- Henderson, M. R., and Jones, H. T.: Loose Bodies in Joints and Bursae Due to Synovial Osteochondromatosis, *J Bone & Joint Surg* 5 400 1923
- Jones, Hugh T. Loose Body Formation in Synovial Osteochondromatosis With Special Reference to the Etiology and Pathology *J Bone & Joint Surg* 6 407 1924.
- Jones, R., and Lovett, R. W. Orthopedic Surgery, New York, 1924, Wm. Wood & Co., p. 23
- Jones, R., and Smith, S. A.: On Rupture of the Crucial Ligament of the Knee, and on Fractures of the Spine of the Tibia, *Brit J Surg.* 1 70 1913
- Key J. A. Operative Treatment of Coercygodynia, *J Bone & Joint Surg* 19 750 1937
- Klenböck, Robert: Ueber traumatische Malazie des Kniegelenks und ihre Folgezustände Entartungsformen und Kompressionsfrakturen, *Fortschr. a. d. Geb. d. Röntgenstrahlen.* 16 77, 1910.
- King Don The Function of Semilunar Cartilages, *J Bone & Joint Surg* 18 1060 1936.
- The Healing of Semilunar Cartilages, *J Bone & Joint Surg* 18 335, 1936.
- Kirby F. J. Foreign Bodies in the Elbow Joints: 'Baseball Pitchers Elbow,' *J A. M. A.* 95 404, 1930.
- Kleinberg Samuel Cyst of the External Semilunar Cartilage With Report of a Case, *J Bone & Joint Surg* 9 323 1927
- Kleinberg, S. Cysts of External Semilunar Cartilage Report of Three Cases *Arch. Surg* 57 827 1938
- Kniowski, Jacob Pellegrini-Stieda's Disease Report of One Case Surgically Treated, *J A. M. A.* 100 1014, 1933
- Kümmell, H.: Ueber die traumatischen Erkrankungen der Wirbelsäule *Deutsche med. Wchnschr* 21 180 1893
- Lee, Harold G.: Avulsion Fracture of the Tibial Attachments of the Crucial Ligaments, *J Bone & Joint Surg.* 19 460, 1937
- Lipscamp, P. R., and Henderson, M. S.: Internal Derangements of the Knee, *J A. M. A.* 135: 827 1947
- Lock, J. V.: Orthopedic Rehabilitation, *Air Surgeon's Bull.* 2 431, 1945.
- McMurray T. P.: The Diagnosis of Internal Derangements of the Knee The Robert Jones' Birthday Vol. London, 1928.
- McMurray, T. P. The Semilunar Cartilages, *Brit. J Surg* 29 407, 1942.
- McReynolds, L. R.: Cysts of the Semilunar Cartilages, *South M. J* 32 571, 1939
- Mauck, H. Page A New Operative Procedure for Instability of the Knee *J Bone & Joint Surg* 18 934 1936.
- Middleton D. S.: Congenital Disc-Shaped Lateral Meniscus With Snapping Knee *Brit. J Surg* 24 246, 1936
- Milch H. Injuries to the Crucial Ligaments *Arch. Surg.* 30 803 1935
- Milch, H. Fascial Reconstruction of the Tibial Collateral Ligament Surgery 10 811 1941.
- Murray C. R. Treatment of Injuries to the Knee Joint *New England J Med* 236 263 1947
- Nachlas, I. W., and Olpp J. L. Para Articular Calcification (Pellegrini Stieda) in Affections of the Knee Surg., Gynec. & Obst. 51 206, 1945.
- Odessky I. M. Post Traumatic Para Articular Ossification of the Knee Joint ('Köhler Pellegrini-Stieda Shadow') *Radiology* 22 701 1934.
- Palmer Ivar Ten Operated Cases of Injuries to the Crucial Ligaments in the Knee Joint, *Acta chir Scandinav* 79 301 1937
- Palmer Ivar On the Injuries to the Ligaments of the Knee Joint Clinical Study *Acta chir Scandinav* (supp 53) 81 3, 1938.
- Ihemister D. B.: The Causes of and Changes in Loose Bodies Arising From the Articular Surface of the Joint *J Bone & Joint Surg* 6 278, 1924.
- Platt H. Traction Lesions of the External Popliteal Nerve *Lancet* 2: 612, 1940
- Platt, H.: On the Peripheral Nerve Complications of Certain Fractures *J Bone & Joint Surg.* 10 403 1923
- Polacco, E. Free Bodies in the Hip Joint *Internat. Abstr Surg* 50 456, 1930. (Abstracted from *Arch. Ital. di chir* 24 671, 1929)
- Rachlin, Nathan H. Pellegrini-Stieda Disease *J Bone & Joint Surg* 16 716, 1934

- Shands, A. R., Jr., Hutchison, J. L., and Ziv, L. Derangements of the Semilunar Cartilages of the Knee. A Clinical and Experimental Study. *South. M. J.* 29: 1045, 1936.
- Shands, A. R., Luck, J. V., Smith, H., and Lacey, H. B. *Orthopedic Surgery in the Army Air Forces During World War II.* To be published.
- Slocum, D. B., and Moore, D. E.: Posterior Horn Lesions in Meniscal Injury. *Surg., Gynec. & Obst.* 77: 87, 1943.
- Smillie, I. S.: *Injuries of the Knee Joint*. Baltimore, 1946, Williams & Wilkins Co.
- Smillie, I. S.: Observations on the Regeneration of the Semilunar Cartilages in Man. *Brit. J. Surg.* 31: 398, 1944.
- Smith, A. DeF., and King, B. B. Injury to Femoral Articular Cartilage by the Medial Meniscus. *Surg., Gynec. & Obst.* 71: 679, 1940.
- Smith, S. Alwyn: The Diagnosis and Treatment of Injuries to the Crucial Ligaments. *Brit. J. Surg.* 6: 176, 1918.
- Soto-Hall, E.: Traumatic Degeneration of the Articular Cartilage of the Patella. *J. Bone & Joint Surg.* 27: 426, 1945.
- Sutro, C. J.: Fissures of the Articular Cartilage of the Patella. Occurrence in Multipartite Patella. *Surgery* 19: 251, 1946.
- Taylor, H.: Cysts of the Fibrocartilages of the Knee Joint. *J. Bone & Joint Surg.* 17: 588, 1935.
- Terhune, B. R., Eddleman, T. S., Thompson, S. B., and Read, B. S.: The Care of the Knee Following Excision of a Meniscus. *J. Bone & Joint Surg.* 25: 663, 1943.
- Vosbell, A. F., and Brantigan, O. C.: Bursitis in the Region of the Tibial Collateral Ligament. *J. Bone & Joint Surg.* 26: 793, 1944.
- Walmsley, R., and Bruce, J.: Early Stages of Replacement of Semilunar Cartilages of Knee Joint in Rabbits After Operative Excision. *J. Anat.* 72: 260, 1938.
- Watson Jones, R.: *Fractures and Joint Injuries*, ed. 3. Edinburgh, 1948. E. & S. Livingstone.
- Zadek, I., and Jaffe, H. L.: Cysts of the Semilunar Cartilages of the Knee. *Arch. Surg.* 115: 677, 1927.

CHAPTER VII

DISLOCATIONS

For the purpose of description dislocations will be classified as (1) fresh or acute (2) recurrent or habitual (3) old unreduced (4) relaxed, and (5) pathologic. The methods of manual reduction, employed in the majority of fresh dislocations are not pertinent to this subject, discussion will be limited to the technique of open reduction.

FRESH DISLOCATIONS

Fresh dislocations, like fractures, rarely necessitate open reduction. Operation should never be undertaken in uncomplicated fresh injuries until conservative treatment has been given a thorough trial. Even though one may anticipate open reduction, an effort should be made to reduce the dislocation by manual force under no circumstances, however, should undue violence be used. In the event such measures prove ineffectual, everything should be in readiness for immediate operation. Tissue is occasionally interposed between the articular surfaces, preventing manual reduction, and must be displaced surgically before proper relations of the joint surfaces can be restored.

Whether the open or closed method is employed reduction should not be delayed. pathologic changes take place rapidly increasing the difficulty of the operation and diminishing the prospect of a successful outcome. The immediate reduction of a dislocation by manual or surgical means, however, does not insure a satisfactory end result. Trauma sufficiently violent to dislocate a joint may also damage the articular cartilage so severely or interfere with the blood supply to the bones to such an extent that subsequent degenerative changes and a typical traumatic arthritis develop with incongruity of the joint surfaces and a commensurately painful joint. The patient should always be informed of the possibility of traumatic arthritis following open reduction, particularly of the hip joint. This complication is not induced by open reduction per se. In the majority of cases wherein open reduction is required, the dislocation and the complication which prevented closed reduction were produced by excessive trauma further the trauma incident to previous attempts to effect closed reduction, and to open reduction, add to the original injury sufficiently to account for the latent degenerative changes which may be observed.

Dislocation is often complicated by fracture. This may vary from a small avulsion fracture of the insertion of a tendon or ligament to gross fractures with or without comminution of the bone and extreme displacement of the fragments. Frequently either the fracture or dislocation alone might be reduced easily by manual force, whereas together they necessitate operation because of the impossibility of securing proper traction and leverage. The most common injury of this type is dislocation of the shoulder with fracture of the surgical neck of the humerus.

Nerve injury associated with dislocation is not uncommon, and may manifest itself as a complete physiologic block of a peripheral nerve or as a persistent neuritis. The injury to the nerve usually is in the form of a "stretch

- Shands, A. R., Jr., Hutchison, J. L., and Ziv, L.: Derangements of the Semilunar Cartilage of the Knee. A Clinical and Experimental Study. *South. M. J.* 29: 1046, 1936.
- Shands, A. R., Luck, J. V., Smith, H., and Lacey H. R.: Orthopedic Surgery in the Air Forces During World War II. To be published.
- Stocum, D. B., and Moore, D. E.: Posterior Horn Lesions in Meniscal Injury. *Surg., G. & Obst.* 77: 87, 1943.
- Smillie, I. S.: Injuries of the Knee Joint. Baltimore 1946, Williams & Wilkins Co.
- Smillie, I. S.: Observations on the Regeneration of the Semilunar Cartilages in. *Brit. J. Surg.* 31: 398, 1944.
- Smith A. DeF., and King B. B.: Injury to Femoral Articular Cartilage by the M. Meniscus. *Surg., Gynec & Obst.* 71: 679 1940
- Smith, S. Alwyn: The Diagnosis and Treatment of Injuries to the Crucial Ligament. *Brit. J. Surg.* 6: 176 1918
- Soto-Hall, R.: Traumatic Degeneration of the Articular Cartilage of the Patella, *J. Bone & Joint Surg.* 27: 426 1945
- Sutro C. J.: Fissures of the Articular Cartilage of the Patella. Occurrence in Multiple Patella. *Surgery* 19: 251, 1946
- Taylor Hermon: Cysts of the Fibrocartilages of the Knee Joint, *J. Bone & Joint Surg.* 588 1935.
- Terhune, S. R., Eddleman, T. S., Thompson, S. B., and Read B. S.: The Care of the Knee Following Excision of a Meniscus. *J. Bone & Joint Surg.* 25: 663, 1943.
- Vosbell, A. F., and Brantigan, O. C.: Bursitis in the Region of the Tibial Collateral Ligament, *J. Bone & Joint Surg.* 26: 793 1944.
- Walmsley R., and Bruce J.: Early Stages of Replacement of Semilunar Cartilage in Knee Joint in Rabbits After Operative Excision, *J. Anat.* 72: 260 1938
- Watson-Jones, R.: Fractures and Joint Injuries, ed 8 Edinburgh, 1943 E. & S. Livingstone
- Zadek, L., and Jaffe, H. L.: Cysts of the Semilunar Cartilages of the Knee. *Arch. Surg.* 15: 677 1907

dislocation, the cuneiform bones are prominent, lying on the dorsal surfaces of the metatarsal bones a periosteal elevator is inserted between the bones and the plantar displacement of the metatarsal bones corrected. Roentgenograms should be made to verify the position.

If the joint, or joints, are unstable, fixation may be accomplished by the use of pins, wires, or screws. The ends of the metal should protrude into the subcutaneous tissues in order to facilitate their removal after six or eight weeks.

After Treatment.—A plaster cast is applied from the tip of the toes to the tibial tubercle, the arch being well molded and the toes maintained in a flexed position. A window may be cut to allow for swelling. This cast is retained for three weeks. A walking plaster cast which is well molded into the longitudinal arch and maintains the toes in flexion is then applied. After four weeks the cast is removed and an arch support is fitted to be worn for three months.

Open Reduction of Dislocation of Midtarsal Joints

In dislocations of themidtarsal joints, the forefoot may be displaced toward the dorsal or plantar surface plantar displacement being observed more often.

Technic.—An incision three inches in length is made over the anterolateral aspect of the foot. If the forefoot is displaced downward the head of the astragalus is prominent on the dorsum and is easily exposed. Frequently the extensor tendons, and at times the capsule and ligaments of the astragaloscaphoid joint are interposed between the scaphoid and head of the astragalus. The tendons are retracted and a bone skid or elevator is introduced between the astragalus and scaphoid. With traction on the forefoot, the bones are pried into proper articulation. Simultaneously normal relations are restored between the os calcis and cuboid.

After Treatment.—A short night splint is applied, holding the ankle at a right angle. The extremity is elevated and hot wet dressings are instituted to allay soft tissue reaction. At the end of three weeks the foot is placed in a walking cast which elevates the longitudinal arch and weight bearing is permitted. Eight weeks postoperatively the cast is discarded and weight bearing is continued aided for three months by a metal arch support.

Open Reduction of Subastragalar Dislocation

In subastragalar dislocation there is complete displacement of all the tarsal bones from the astragalus, not only at the subastragalar joint, but also at the astragaloscaphoid joint. The displacement may be medial lateral, forward or backward the medial type being more common than the remaining three combined. In extreme lateral or medial displacement, the extensor tendons of the toes, the posterior and anterior tibialis tendons, and the capsule of the ligaments adjacent to the astragalus in such a manner as to prevent manual reduction and necessitate open reduction.

Technic.—An anterolateral incision three inches in length is made from just above the ankle joint to the cuboid bone. After subperiosteal exposure of the subastragalar andmidtarsal joints, the head of the astragalus is cleared

paralysis, or the result of direct trauma to the nerve, rather than to complete rupture. In the majority of cases function of the nerve is recovered with time; no attempt is made to explore the nerve at operation, therefore, *unless it should be in the immediate operative field*. If, however, function does not begin to return after a reasonable period of time, the nerve should be explored at the site of the physiologic block. This procedure is described in the chapter on *Peripheral Nerve Injuries* (Chapter XI).

Open Reduction of Dislocation of First Metatarsophalangeal Joint

Dislocation of the first metatarsophalangeal joint is a comparatively rare occurrence. Usually the proximal phalanx is displaced onto the dorsal aspect of the metatarsal bone. The head of the metatarsal bone may penetrate the capsule ventrally and be caught in the fibrous tissue of the capsule or the tendons of the flexor muscles, preventing reduction.

Technic.—An incision two inches in length is made through the skin and fascia over the medial aspect of the first metatarsophalangeal joint; thus, the head will be exposed if the ventral aspect of the capsule has been penetrated. The tendons are retracted laterally and, with a small elevator the head of the bone is guided through the rent in the capsule as reduction is accomplished by slight traction and hyperextension, followed by flexion of the toe. It may be necessary to enlarge the rent in the capsule longitudinally or by a T-cut before reduction can be accomplished. The opening in the capsule does not require closure, as the edges fall together after reduction.

After Treatment.—The joint is immobilized in slight flexion for two weeks, by means of a longitudinal malleable metal toe splint. Walking may then be permitted, plantar flexion being maintained by a felt pad placed under the foot behind the head of the first metatarsal bone. Use of the splint should be continued at night for a period of four to six weeks, to prevent dorsal contracture of the toe.

Open Reduction of Dislocation of Tarsometatarsal Joints

Any one or all of the metatarsal bones may be dislocated at the tarsometatarsal joints. The bases of the bones are usually displaced dorsally although occasionally displacement occurs toward the plantar surface of the foot. In dislocation of the first and fifth metatarsal bones the displacement may in addition be medial and lateral respectively. Proper reduction of these two joints is especially necessary as they are important mechanical factors in weight bearing. The following procedure is appropriate in both plantar and dorsal dislocations.

Technic.—An incision three inches in length is made on the dorsal aspect of the foot parallel with the extensor tendon of the third toe extending one inch over each side of the articulation. If several of the tarsometatarsal joints are dislocated one incision may not be adequate; in this event, additional parallel incisions are made as required. The deep tissues are dissected close to the bone. When the dislocation is on the dorsal aspect, the proximal extremities of the metatarsal bones are prominent, lying on top of the cuboid and cuneiform bones; a blunt elevator is placed in the articulation and the bones are forced into normal position by leverage and traction. In plantar

dislocation, the cuneiform bones are prominent, lying on the dorsal surfaces of the metatarsal bones a periosteal elevator is inserted between the bones and the plantar displacement of the metatarsal bones corrected. Roentgenograms should be made to verify the position.

If the joint or joints, are unstable, fixation may be accomplished by the use of pins, wires, or screws. The ends of the metal should protrude into the subcutaneous tissues, in order to facilitate their removal after six or eight weeks.

After Treatment.—A plaster cast is applied from the tip of the toes to the tibial tubercle, the arch being well molded and the toes maintained in a flexed position. A window may be cut to allow for swelling. This cast is retained for three weeks. A walking plaster cast which is well molded into the longitudinal arch and maintains the toes in flexion is then applied. After four weeks the cast is removed and an arch support is fitted, to be worn for three months.

Open Reduction of Dislocation of Midtarsal Joints

In dislocations of themidtarsal joints, the forefoot may be displaced toward the dorsal or plantar surface plantar displacement being observed more often.

Technic.—An incision three inches in length is made over the anterolateral aspect of the foot. If the forefoot is displaced downward the head of the astragalus is prominent on the dorsum and is easily exposed. Frequently the extensor tendons, and at times the capsule and ligaments of the astragaloscaphoid joint, are interposed between the scaphoid and head of the astragalus. The tendons are retracted and a bone skid or elevator is introduced between the astragalus and scaphoid. With traction on the forefoot, the bones are pried into proper articulation. Simultaneously normal relations are restored between the os calcis and cuboid.

After Treatment.—A short night splint is applied holding the ankle at a right angle. The extremity is elevated and hot wet dressings are instituted to allay soft tissue reaction. At the end of three weeks the foot is placed in a walking cast which elevates the longitudinal arch, and weight bearing is permitted. Eight weeks postoperatively the cast is discarded and weight bearing is continued aided for three months by a metal arch support.

Open Reduction of Subastragalar Dislocation

In subastragalar dislocation there is complete displacement of all the tarsal bones from the astragalus, not only at the subastragalar joint, but also at the astragaloscaphoid joint. The displacement may be medial, lateral forward or backward the medial type being more common than the remaining three combined. In extreme lateral or medial displacement, the extensor tendons of the toes, the posterior and anterior tibialis tendons, and the capsule of the ligaments adjacent to the astragaloscaphoid joint may become looped over the head and neck of the astragalus in such a manner as to prevent manual reduction and necessitate open reduction.

Technic.—An anterolateral incision three inches in length is made from just above the ankle joint to the cuboid bone. After subperiosteal exposure of the subastragalar and multatarsal joints, the head of the astragalus is cleared

of all soft tissue obstructions. A bone skid is inserted into the subastragalar joint and the normal anatomic relationship between the os calcis and astragalus, and scaphoid and astragalus, is restored by leverage and traction. If the dislocation is medial, an assistant simultaneously abducts and everts the foot in lateral displacement the foot is adducted and inverted.

After Treatment.—A boot cast is applied and bivalved to allow for post operative swelling. After three weeks, a walking boot cast is fitted to be retained for eight weeks. During this period weight bearing is gradually resumed. Arch supports should be worn for three months after removal of the cast.



Fig. 221.—A Subastragalar dislocation. B After open reduction.

Dislocations of the Ankle

True dislocations of the ankle without fracture of the internal or external malleolus or of the anterior or posterior lip of the articular surface of the tibia are extremely rare. Reduction, as a rule, can be accomplished by conservative means. Lateral dislocations may be associated with diastasis of the tibia and fibula, which may require surgical intervention. [See Fresh Fractures (p 391) and Malunited Fractures of the Ankle (p 526)]

Open Reduction of Anterior Dislocation of the Knee

Traumatic dislocation of the knee is observed far less often than other lesions of this point, though not as seldom as the literature would lead one to assume. In Conwell's series of 300 dislocations of the major joints, seven, or approximately 2.3 per cent, involved the knee.

In anterior dislocation, the tibia is displaced upward and anterior to the condyle of the femur. Any of the ligaments may be partially lacerated or severed; the anterior cruciate ligament is always ruptured, and often the posterior ligament as well. Not infrequently injuries to the popliteal vessels and nerves are associated.

Regardless of the type of displacement, whether anterior posterior lateral medial or rotary dislocations of the knee may usually be reduced without difficulty by manipulative measures. Rarely the dislocation is of the button hole

type, necessitating open operation. If a dislocation of the knee cannot be readily reduced, the attempt should be abandoned as soft tissue structures will be found interposed between the tibia and the femur, prohibiting removal of the obstruction by closed methods. The structures which act as impediments to reduction vary according to the degree and type of displacement. Watson-Jones and Anderson report a case wherein a fold of capsule was caught between the tibial and femoral condyles, preventing complete reduction. In one of our cases, open reduction was required for posterior displacement of the tibia on the femur with internal rotation of the leg on the thigh. The technic employed for this case is described below. The same principles may be followed for reduction of other dislocations of the knee, according to the position of the articular surfaces.

Technic.—The knee joint was exposed through an anteromedial incision. The failure of closed reduction was explained by the fact that the internal ligament was completely torn from the internal condyle of the femur, the medial condyle of the femur had protruded through the medial capsule of the knee joint in a button hole fashion also a large segment of the vastus medialis muscle and the posterior portion of the internal lateral ligament and capsule had been displaced posteriorly around the internal condyle of the femur and lay in the intercondylar notch. Forward traction on the leg at this stage produced a typical button hole like arrangement whereby the structures caught in the intercondylar notch were merely placed on increased tension. Following anatomic restoration of the vastus medialis muscle and other structures which were caught in the intercondylar notch, reduction was easily accomplished. The internal lateral ligament was fixed to the internal condyle of the femur by means of a staple.

Repair of the cruciate ligament is seldom necessary. Following the intense periarticular reaction and intra-articular fibrous tissue formation, the joint is usually stable.

After Treatment.—Fixation is maintained by means of a cast or splint from the groin to the toes, the knee being held in complete extension. After three weeks, active and passive motion and physical therapy are instituted and walking allowed, with the joint supported by a knee brace. No motion is permitted in the brace until one month after weight bearing is resumed.

Open Reduction of Posterior Dislocation of the Hip

In posterior dislocations of the hip the head is extruded through the capsule at the lower posterior portion and ascends upon the dorsum of the ilium. Closed reduction is successful in the majority of cases. Failure usually indicates that soft tissue structures are looped over the neck, or that the rent in the capsule has contracted around the neck, prohibiting reinsertion of the head into the capsule and acetabulum without surgical intervention.

Before undertaking operation, a careful examination should be made to determine the status of the sciatic nerve, as a complete or partial physiologic block of this nerve is a frequent complication of the dislocation.

Technic.—The anterior iliofemoral incision (p 146) or a curved lateral approach (p 150) between the tensor fasciae femoris and gluteus medius muscles are both efficient for reduction of dislocations of the hip. A straight

lateral, lateral U or posterior Kocher incision is also applicable although by their use hemorrhage is likely to be excessive and an adequate view of the acetabulum is obtained with difficulty. In the presence of fractures of the posterior rim of the acetabulum associated with posterior dislocation of the hip, the approach and technic as advocated by King is preferable (see below).

The acetabulum is first exposed by a T-shaped incision and sponged out. By manual movement of the femur the head is located just above and posterior to the acetabulum. The head may penetrate the abductor or short external rotator muscles, and occasionally the sciatic nerve is looped across the anterior surface of the head and neck. With care to protect this nerve, the muscular structures must be maneuvered or dissected from about the head to permit release of the head and neck. Also examination usually reveals a mass of capsule and ligament wrapped about the neck of the femur. The rent in the capsule may be contracted about the neck in such a manner that reduction even under direct vision is impossible without enlarging the opening. After these obstructions are removed, the head usually may be replaced into the capsule and reduced by upward traction with the hip flexed to a right angle and adducted.

Fig. 222.—A Complete posterior dislocation of hip with fracture of portion of head of femur. B, Two months after open reduction. The loose fragment of bone from the head was removed, but defect not apparent, due to rotation.

After Treatment.—A Thomas splint or the ordinary Buck's extension generally provides adequate immobilization in uncomplicated dislocations. No effort is made to immobilize the hip completely unless the joint is unstable after reduction in the latter event, a long spica cast which holds the hip in abduction may be required. After two weeks, active and passive motion and physical therapy are instituted. Walking is permitted at the end of four weeks, and weight-bearing is gradually resumed with the support of crutches.

Stack and Vaughan feel that in uncomplicated dislocations, patients should remain recumbent until the soft tissue damage is repaired. Subsequently the

patient should walk with crutches for from six to twelve months, or until the roentgenogram demonstrates normal anatomy. During this follow up period roentgenograms should be made every two to three months for at least twelve months after the injury.

The end results are excellent if circulation to the head of the bone is not seriously impaired. As the ligamentum teres is always ruptured, circulation from this source is destroyed, and if the main vessel in the posterior capsule is also severed or obstructed secondary degenerative changes may take place in the head. These changes cause gross irregularities from sequestration and absorption. The constant irritation may result in persistent pain and loss of function. Surgical procedures applicable to this condition are arthroplasty (Chapter XVII) and arthrodesis (Chapter XV). The operation should be chosen according to the contour and state of viability of the head.

Neuritis from injury to the sciatic nerve at the time of the dislocation, is not an uncommon sequela and may persist from one to two years. No treatment is of lasting benefit.

Open Reduction of Anterior Dislocation of the Hip

Anterior dislocations are classified as pubic obturator and perineal, according to the position assumed by the head of the femur. Reduction usually is accomplished by traction in the axis of the deformity and pressure on the head of the femur in the direction of the joint. A canvas sling is placed about the upper part of the thigh for exerting lateral traction. If reduction by this means is impossible, the anterior dislocation may be converted manually into a posterior dislocation. Through an anterior iliofemoral incision, open reduction is then carried out by the technic for posterior dislocations of the hip.

Campbell reported one case of perineal dislocation treated by open reduction. Roentgenograms revealed the head of the femur displaced into the perineum and the greater trochanter avulsed. Manual force succeeded only in changing the position of the head of the femur from the perineal region onto the dorsum of the ilium. On the twelfth day following injury open reduction was carried out. The short external rotator and abductor muscles were coiled about the neck and head of the femur and the acetabulum was obscured by a dense fascial band. After removal of these obstructions, reduction was effected without difficulty.

Open Reduction of Posterior Dislocation of the Hip with Fracture of the Acetabulum

In fresh fracture-dislocations of the hip joint the dislocation may ordinarily be reduced by conservative measures the manipulative procedure being identical to that for uncomplicated dislocations. Reduction of the dislocation and fracture should be accomplished as soon as the patient's condition will permit. Roentgenographic studies, including stereoscopic anteroposterior views and a lateral view of the acetabulum should then be made to determine the relationship of the head of the femur with the intact acetabulum as well as the accuracy with which the displaced acetabular fragment has been reduced. Occasionally the subluxation or upward and backward displacement of the head of

the femur may be so slight as to be unrecognizable without close inspection and a comparison of the roentgenograms with those of the normal hip

It is essential that the normal anatomy of the hip be restored as nearly as possible. Even the slightest subluxation of the joint or incongruity of the weight bearing surface of the acetabulum is not compatible with good function. Further, any incongruity in the acetabular wall or in the head of the femur is certain to produce a degree of traumatic arthritis, regardless of the viability of the head, and any displacement of the head of the femur is soon followed by degenerative changes in the joint.



Fig. 223.—Reduction of fracture-dislocation of hip through posterior approach (King and Richards). Skin incised from posterior superior iliac spine to trochanter. Gluteus maximus muscle (A, A) divided in line of fibers, and retracted. Hemostats under piriformis (C) and biceps femoris and gemelli (D). posterior superior iliac spine (S), sciatic nerve (F), quadratus femoris (H) trochanter (T). (From King D., and Richards, V. *J Bone & Joint Surg* 23: 633 1941.)

King and Richards have listed the indications for open reduction as follows: (1) if the hip fragment is large and is not accurately replaced, (2) if the hip fragment is in the acetabulum, (3) if a fragment from the head of the femur lies in the acetabulum in a manner which prevents reduction, (4) if a transverse fracture through the acetabular floor allows rotation of the distal fragment of the innominate bone thereby preventing proper reduction of the head of the femur and presenting an incongruous acetabulum. In reduction of dislocation by manipulation, the hip fragment falls naturally into relatively

normal position as the head enters the acetabulum. If the fragment of the acetabulum is relatively small and narrow little if any of the articular surface is involved and restoration of the anatomic position is unnecessary.

Technic (King and Richards)—The patient is placed in a prone position, as near the edge of the table as possible, so that the hip joint may be flexed if necessary, during the operation. The joint is approached by a posterior incision (p. 149). An excellent exposure of the posterior wall of the acetabulum is provided by division and retraction of the common tendon of the piriformis, obturator internus and gemelli muscles. The retracted muscles protect the



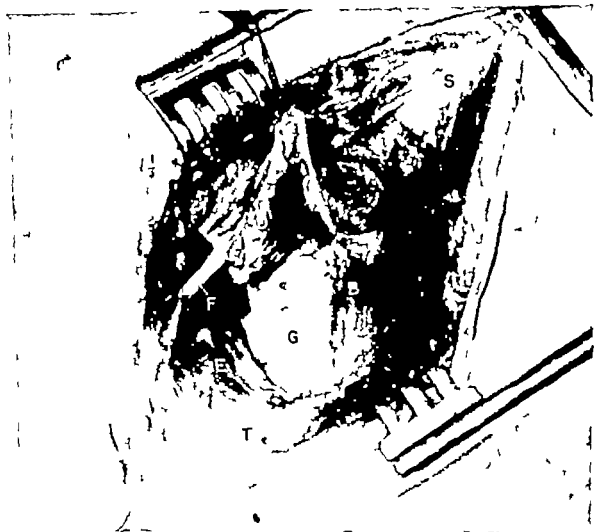

Fig. 224—Same as Fig. 223. Tendon of piriformis, obturator and gemelli (O, D) divided and retracted medially exposing posterior wall of acetabulum (G). Sciatic nerve (F) protected by muscle bellies (C, D). Gluteus minimus (B) quadratus femoris (H) trochanter (T) (From King D., and Richards V. J Bone & Joint Surg. 23 633, 1941.)

sciatic nerve. A right-angle retractor is placed in the pelvis between the greater sciatic notch and the ischial spine, the end of the retractor resting on the intra pelvic surface of the acetabular floor. If required, further exposure is easily obtained by a subperiosteal dissection of the gluteus minimus muscle superiorly. The procedure thereafter depends upon the abnormalities present. As a rule a large triangular segment of bone consisting of the posterior-superior lip of the acetabulum will be found rotated and displaced laterally and forward. This fragment is easily replaced in its anatomic position and fixed with a metal screw. To avoid penetrating the joint the screw is inserted at an oblique angle.

upward, roughly toward the middle of the iliac crest. The bone in this area is of sufficient thickness to insure good fixation.

If small, and displaced into the acetabulum, the lip fragment is removed. If more extensive including a fairly large segment of the articular surface, the fragment is replaced as described above. Chip fractures from the head of the femur which interfere with reduction usually necessitate redislocation of the head of the femur from the acetabulum before removal can be accomplished.



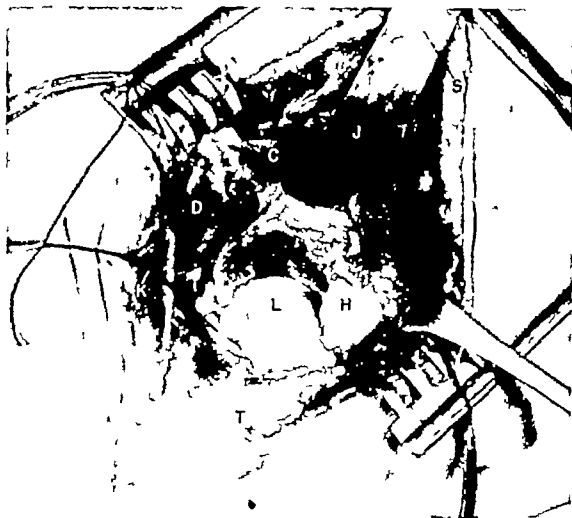

Fig. 223.—Same as Fig. 222. Retractor (J) in the pelvis against infrapelvic surface of acetabular floor. Fractured posterior rim of acetabulum (H) in characteristic position. Head of femur (L) silk suture through capsule (K). (From Kloss D. and Richards, *V. J. Bone & Joint Surg.* 23: 533, 1941.)

Chip fractures are frequently attached to the ligamentum teres. Fortunately the corresponding defect in the head of the femur is not on the weight-bearing surface and will not be attended by particularly severe arthritic changes. Large fragments from the weight bearing surface of the head are removed and discarded, rather than replaced in position. Otherwise, such fragments would certainly undergo aseptic necrosis, would probably not unite with the head of the femur and would be a source of constant irritation in the hip joint.

Fracture through the floor of the acetabulum allows rotation of the distal half of the innominate bone thus producing a definite jog in the articular surface and preventing reduction. To correct this discrepancy a periosteal elevator is inserted into the fracture line and the superior end of the distal

fragment is pried back into position. In some cases the loose acetabular fragments may be fixed to both the superior and inferior fragments by two screws.

After Treatment.—Immobilization may be maintained by traction a hip spica cast, or by Wilkie boots. Active exercises are begun eight to ten weeks postoperatively the time depending upon the size of the acetabular fragment. If the head of the femur has been fractured full immobilization is maintained for at least eight weeks. Weight-bearing is permitted after ten to twelve weeks.



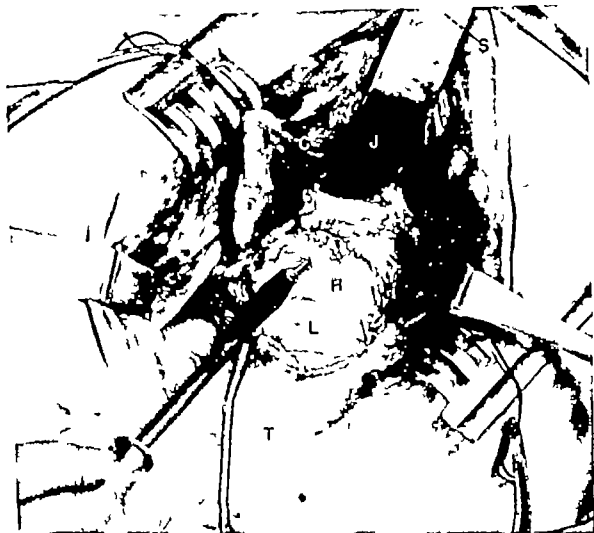

Fig. 220.—Same as Fig. 221. Fragment of acetabulum (*H*) replaced in anatomic position and held by a screw (From King D. and Richards, *N. J. Bone & Joint Surg.* 23: 632, 1941.)

Open Reduction of Central Dislocation of the Hip

Central dislocation of the hip is produced by the transmission of a force through the head of the femur and consists of a fracture of the acetabulum with intrapelvic protrusion of the head. Injuries to the pelvic viscera are serious complications and may lead to a fatal termination.

In fresh dislocations, reduction is usually accomplished by closed methods. Open operation might be indicated, however under two circumstances (1) when the head of the femur becomes caught by the jagged fragments about the osseous aperture in the acetabulum in a manner which prevents disengagement of the head by manipulation and traction and (2) in the presence of a more or less transverse fracture of the acetabulum, without comminution, which fails to fall into place after the dislocation is reduced.

The acetabulum is usually so incongruous and the articular surfaces of the hip joint so traumatized that a traumatic arthritis is inevitable. In the majority of these cases, arthrodesis will eventually be required.

Levine reports one case of central fracture of the acetabulum wherein the head of the femur protruded into the pelvis. The femoral head was withdrawn from the pelvis by manipulation and traction, though the inner floor of the fragments of the acetabulum retained to some extent its former position. Seven days after the injury an open reduction was performed to improve the position of the acetabular fragments.

Technic (Levine)—A Smith Petersen incision was made over the anterior half of the crest of the ilium and down over the thigh for a distance of five inches. The soft tissues were detached from the crest of the ilium subperiosteally from the lateral toward the medial side. This dissection was carried downward into the anterior iliac fossa the iliopectas and iliac muscles being retracted medially likewise the viscera were retracted toward the opposite side of the pelvis. The larger fragments of the inner table were replaced manually and when the inner table was tapped with a bone set, the entire area fell into the normal position. As two large fragments tended to become lodged medially a stainless steel plate was bent to conform to the contour of the pelvis and inserted over the fragments, spanning the fracture site obliquely from the anterior to the posterior edges and from above downward.

After Treatment.—(See above.)

Open Reduction of Posterior Dislocation of the Hip With Fracture of the Neck, Trochanter or Shaft

Posterior dislocations of the hip associated with fractures of the neck of the femur the trochanter or the shaft, are relatively uncommon. If one wishes to delve into this subject in detail, he may well read the article by Henry and Bavumi these authors collected all of the cases from the literature up to 1933 and reported 16 dislocations of the hip associated with fractures of the neck of the femur and a similar number associated with fractures of the upper half of the shaft of the femur. Subsequently King and Richards, Hart, and others have reported cases.

In view of the rare incidence of this lesion, a detailed discussion of the operative measures which might be applicable to the various types is not warranted the proposed treatment will be merely outlined. In fracture of the femoral neck associated with dislocation, the head lying as a loose fragment posterior to the hip joint, the consensus seems to be that the head of the femur should be removed and a reconstruction operation, such as the Whitman procedure should be performed. At first glance reduction of the dislocation followed by internal fixation with a Smith Petersen nail, might seem justified. Since a nonviable head and arthritic changes appear inevitable, however one may as well proceed at once to deal with this problem by removing the head.

Hart reports a dislocation of the hip associated with a fracture of the neck of the femur wherein open reduction was of necessity delayed because of concurrent injuries. Following reconstruction of the hip by the Whitman method ossification and calcification developed in the hematoma to such an extent that a solid bony ankylosis with excellent function ensued.

In dislocations of the head of the femur, associated with comminuted trochanteric fractures open reduction is essential. One of us (Boyd) has observed such a case. Because of associated injuries, open reduction could not be carried out for six weeks. The head, neck and trochanteric fragment were reduced with considerable difficulty. The trochanteric fracture was fixed by means of three Knowles' pins and two wire loops passed around the oblique portion of the fracture.



Fig. 33.—A. Dislocation of head of femur with comminuted fracture of trochanter. Open reduction delayed 6 weeks because of severe chest injury. B. Eight months postoperatively fracture is solid. So far no evidence of aseptic necrosis or marked arthritic change.

Watson-Jones is of the opinion that in dislocations of the hip associated with fractures of the upper half of the shaft of the femur, every conservative means should be utilized to accomplish reduction of the hip by closed methods. He recommends the Stimson type of maneuver wherein the patient lies prone on the table, with the limbs hanging over the edge. The head of the bone is forced back into the acetabulum by gravity together with direct pressure. Watson-Jones suggests that a Steinman pin or spike be driven into the trochanteric region to aid in reducing the proximal fragment. If these procedures are not successful both the dislocation of the hip and the fracture of the shaft may be reduced by open operation. After exposure of the fracture of the shaft, instrumental manipulation of the proximal fragment may serve to reduce the dislocation as well as the fracture. If actual exposure of the hip can be avoided the danger of the aseptic necrosis of the head will be reduced.

ASEPTIC NECROSIS OF THE HEAD OF THE FEMUR FOLLOWING DISLOCATION OR FRACTURE-DISLOCATION OF THE HIP

The end results of dislocations of the hip are usually excellent, provided circulation to the head of the bone is preserved. In fracture-dislocations, the added trauma or incongruity of articular surfaces affects adversely the end result. Since the ligamentum teres is always ruptured, circulation from this



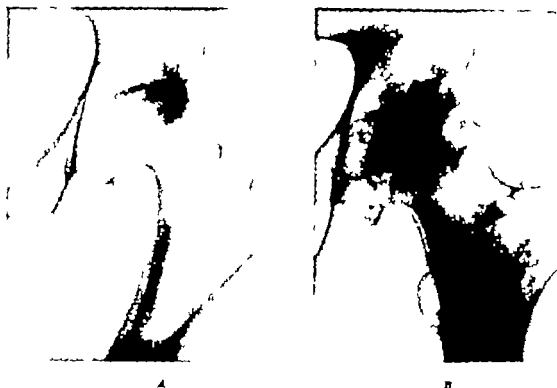

Fig 228.—A Dislocation of hip. B Aseptic necrosis of head of femur eight months after reduction, as evidenced by sclerosis and increased density of head narrowing of joint space and incongruity of articular surfaces.

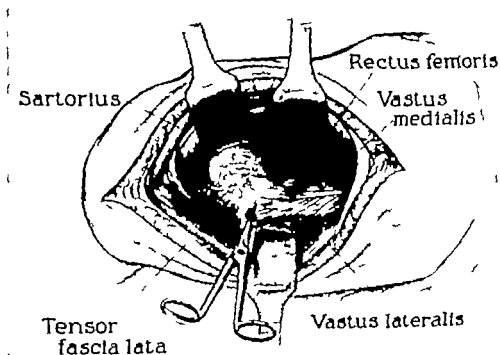

Fig 229.—Muscle flap operation to improve circulation to head of femur. Hip joint exposed by anterior iliofemoral incision. Flap of vastus lateralis muscle being freed for transplantation. (From Stuck, W. G. and Hildebey, J. J. Surg. Gynec. & Obst. 78: 180, 1944.)

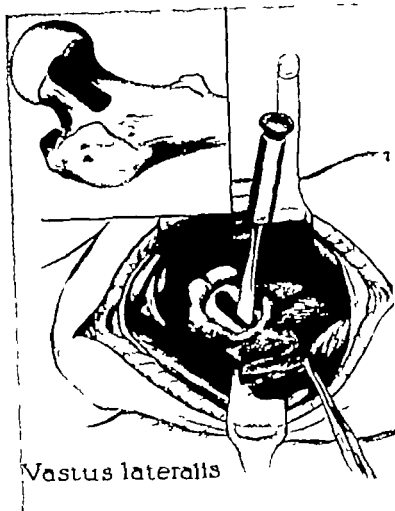

FIG. 220.—Same as FIG. 219. Slot prepared on anterior surface of neck of femur to receive muscle transplant. (From Stuck, W. G. and Hinchey J. J. *Surg., Gynec. & Obst.* 73: 190, 1941.)

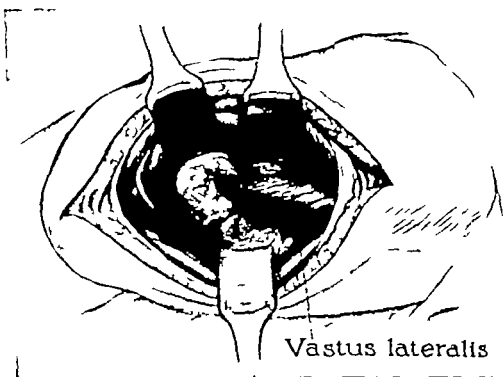

FIG. 231.—Same as FIG. 220. Flap of vastus lateralis muscle sutured into slot in neck of femur. Position maintained by sutures through capsule and adjacent ligaments. (From Stuck, W. G., and Hinchey J. J. *Surg., Gynec. & Obst.* 73: 190, 1941.)

source is destroyed. If the main vessel in the posterior capsule is destroyed or obstructed revascularization may be incomplete and secondary degenerative changes may take place in the head of the femur. These changes cause gross irregularities from sequestration and absorption, and the consequent irritation may lead to persistent pain and loss of function.

Less commonly these same changes are observed from trauma or idiopathic origin without fracture or dislocation of the hip. Consequently, it is possible that the gross necrosis following dislocation is not always due to interruption of the posterior capsular vessels alone, but to an indeterminate traumatic vascular disturbance of some or all of the vessels supplying the head.

Theoretically, it would be desirable for patients to avoid bearing full weight for perhaps six months to a year following dislocation, or until the viability of the head of the femur can be determined. This, however is not feasible, especially in adults. Few patients would be willing to walk on crutches for so long. Further it has not been proved to our satisfaction that a lack of weight bearing will be effective in preventing an aseptic necrosis of the head of the femur. Also even if aseptic necrosis of the head of the femur were anticipated beforehand, three to five years might be required for complete revascularization of the head. After the lapse of this time, it is extremely doubtful whether a satisfactory joint would be preserved. Prevention of weight bearing with crutches, therefore cannot be considered a practicable prophylactic measure in adults. In children, rest in bed for an indefinite time i.e. one or two years might reasonably be enforced, as the prospect of regeneration of the head of the femur in these patients is fairly favorable.

The two procedures most often employed for coxa malum deformity, namely mold arthroplasty and arthrodesis, are applicable to aseptic necrosis of the head of the femur following dislocation. Since the entire head is usually involved and must be excised the technic combines the principles of the Whitman reconstruction operation with mold arthroplasty. Transplantation of the greater trochanter provides increased stability and obviates impingement by the cup.

Arthrodesis provides a stable, painless member, but with the obvious disadvantages attendant upon a stiff hip. A modification of the Watson-Jones technic is preferable. Because of the avascularity of the head, at least a year will be required for solid bony ankylosis of the hip after operation. In order to preserve function in the knee joint, some form of internal fixation must be utilized. It is particularly desirable that the relatively vascular ilium and trochanter be bridged by an iliac graft. A fibrous ankylosis is not adequate, even though a three-flanged nail is inserted. Stress and strain will eventually loosen the nail and deformity will recur when motion is resumed. Only after bony ankylosis is complete may one consider the case successfully concluded.

Potts and Oblatz have suggested that if the aseptic necrosis of the head of the femur is discovered early multiple drilling may be of some value in that the normal process of revascularization is thus facilitated. Clinical experience has shown that this procedure is of no real or lasting value.

Stuck has described a muscle-flap type transplant which he has used in 27 patients. In all but one, the relief of pain was striking. He has applied this procedure to aseptic necrosis following dislocations, Perthes' disease slipped femoral epiphyses, old malunited fractures, coxa malum, and any condition of

the hip wherein chronic arthritis is associated with an ischemia of the head of the femur. This procedure might be worth a trial. It has not been generally adopted however and we have had no experience with it (Figs 229-231).

Technic (Stuck).—The hip joint is exposed through an anterior iliofemoral incision. The capsule is incised longitudinally bringing into view the head, trochanter, and neck. A slot about 1 x 4 cm. is then cut in the neck of the femur from the base of the head to the trochanteric region. The medial half of the vastus lateralis muscle is next dissected free, its end is transplanted into the slot in the neck of the femur, and the flap is fixed in this position by several wire sutures. The vastus lateralis should be inserted into the slot without tension to accomplish this, the flap must be dissected free for at least five or six inches.

DISLOCATIONS OF THE SPINE

The technics of reduction of dislocations of the spine are described in the section on Fracture-Dislocations (pp 453, 458).

UPPER EXTREMITY

Only the surgical technic for reduction of dislocations of the head of the radius, semilunar bone, finger joints and metacarpophalangeal joint of the thumb will be described. Uncomplicated dislocations of the shoulder and elbow require open reduction in a negligible number of cases; the operations, however, resemble those for unreduced dislocations of these respective joints, but are much less difficult. Fracture-dislocations of the shoulder are described in the chapter on Fractures.

Open Reduction of Dislocation of the Head of the Radius

In simple dislocation of the head of the radius, the displacement is always anterior and manual reduction is easily effected as the orbicular ligament is ruptured or displaced; however the spasmodic contracture of the biceps muscle interferes with maintenance of the normal position, and the dislocation may recur habitually on extension of the elbow. Unless reduced, the head of the radius mechanically limits flexion of the joint.

Technic.—An incision is made over the posterior aspect of the head of the radius (p 183) the head is exposed, and the orbicular ligament identified. The dislocation is reduced and the ligament united with No. 0 catgut suture. If suture is impossible a fascial transplant, one-half inch in width and four inches in length is taken from the outer aspect of the thigh. The posterior surface of the ulna is next exposed through an additional incision two inches in length and a hole is then drilled transversely through the ulna one-half inch distal to the level of the head of the radius. The strip of fascia lata is passed through this tunnel and around the neck of the radius, and sutured together at the ends. In this manner a new orbicular ligament is created.

After Treatment.—To prevent recurrence of the dislocation, the joint is immobilized in a right angle elbow splint midway between supination and pronation and so maintained for a period of three weeks. Active and passive motion and physical therapy are then instituted.

Although partial recurrence is not uncommon even with care, normal function is compatible with slight displacement.

Open Reduction of Dislocation of the Head of the Radius with Fracture of the Upper Third of the Ulna (Monteggia Fracture)

The technic of reduction of this fracture-dislocation is described in the chapter on Fractures.

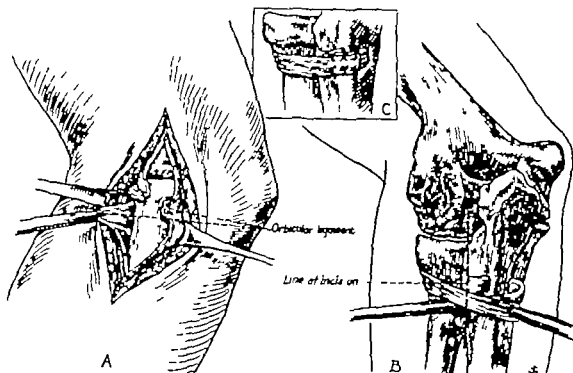

Fig. 222.—Dislocation of head of radius. *A*, Rupture of orbicular ligament. In some cases, suture of this ligament is sufficient. *B*, Construction of an artificial orbicular ligament with strip of fascia lata. *C*, Operation completed.

Open Reduction of Anterior Dislocation of Semilunar Bone

MacAusland gives the following indications for open reduction in perilunar dislocations of the carpus on the lunate bone or in the volar dislocations of the lunate bone from the carpus: (1) dislocation associated with extensive damage to the joint structure or to the median nerve; (2) dislocations which have been treated by manipulation; (3) dislocations of more than two weeks duration. Where reduction of the lunate bone appears possible, he prefers a dorsal incision to the anterior exposure for the following reasons: (1) the dorsal approach leads directly to the lunate bone, avoiding tendons, vessels, and nerves; (2) the division of a ligament is unnecessary; (3) healing takes place more readily and the formation of a keloid on the wrist is less likely than in an anterior incision.

If the dislocation is of more than two weeks duration, or if some difficulty in mobilizing and reducing the semilunar bone is anticipated, or if there is a possibility that excision of the bone may be necessary, the anterior approach as described by Mahorner and Mead, should be used.

Technic (MacAusland)—An incision approximately two inches in length is made on the dorsum of the wrist; the fascia is divided, and the cavity of the lunate bone is exposed. Traction is applied on the hand and the cavity cleaned for reception of the bone. A blunt dissector is then inserted on each side of the os capitate and the lunate bone being used as a fulcrum of leverage the

carpal bones are brought into position. This maneuver is combined with manipulation of the wrist in much the same manner as reduction of a Colles' fracture. The remnants of the dorsal radiocarpal ligaments are sutured.

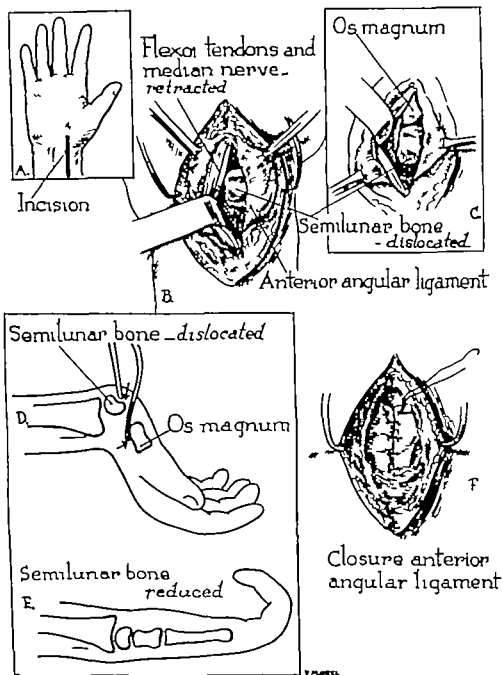

Fig. 233.—Reduction of dislocation of semilunar bone through anterior incision (From Mahorner H. R., and Mead W. H. *Surgery* 5: 219 1930)

Technic (Mahorner and Mead)—A two-inch incision is made on the anterior aspect of the wrist between the tendons of the palmaris longus and flexor carpi radialis muscle. The anterior annular ligament is incised, and the flexor sublimus and profundus tendons together with the undiscovered median nerve are retracted to the ulnar aspect of the wrist. This brings into view the glistening articular surface of the dislocated semilunar bone. The proximal end of the os magnum bone is exposed by longitudinal incision of the ligamentous

Technic.—An incision two inches in length is made over the radial aspect of the joint, exposing the articular surfaces of the phalanx and metacarpal bone. The base of the phalanx lies on the dorsal aspect of the head and neck of the metacarpal bone and the latter protrudes through the anterior capsule. The tendons of the flexor pollicis brevis muscle are disengaged and retracted forward releasing the head of the metacarpal bone. As traction is applied and the thumb flexed the head is pushed through the rent in the capsule and reduction completed.

After Treatment.—The thumb is held in moderate flexion by a metal splint. After ten days, the splint is removed and active and passive motion begun.

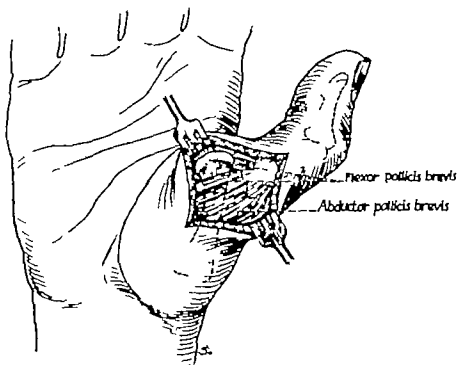

Fig. 225.—Dislocation of metacarpophalangeal joint of thumb. Displacement of head of metacarpal bone through flexor muscle frequently necessitates open reduction.

Open Reduction of Finger Joints

The middle and distal finger joints of the second to fifth fingers, inclusive, may be the site of a button hole type of dislocation which is irreducible by closed methods. The injury is similar to the button hole type of dislocation which takes place in the metacarpophalangeal joint of the thumb. If one is unable to reduce the dislocation of the finger joint with little effort on the first or second attempt, further manipulative procedures should be abandoned otherwise, the structures will be unduly traumatized. A longitudinal tear through the anterior capsule of the joint will usually be found. The distal end of the proximal bone protrudes through this button hole slit the hole encompassing the base of the neck of the bone thus, traction and manipulation only increase the grip of the capsule on the bone. In some cases, a redundant fold of the posterior capsule of the joint may be interspersed between the bones, giving the impression that reduction is adequate. After traction is relieved however the dislocation recurs.

Selig and Schein report one case wherein closed reduction was prevented by an engagement of the flexor digitorum profundus tendon between the dislocated bones.

Technic.—The dislocation is exposed through a lateral incision. The button hole type rent in the anterior capsule which encompasses the distal end of the proximal bone is enlarged by further extensions of its length or by a short transverse incision of the capsule. The head of the bone may then be guided through the capsule without difficulty by the use of the ordinary maneuvers. Repair of the rent in the anterior capsule is unnecessary.

After Treatment.—The joint should be maintained in moderate flexion by a dorsal plaster splint for a minimum period of three weeks. Thereafter, active exercises are begun. There is little danger of recurrence of the dislocation. Roentgenograms should be made at the end of one week to check the position of the bones.

Following open reduction of any dislocation of a finger joint, limitation of motion is a distinct possibility and should be explained to the patient before operation. The success of the procedure will be proportionate to the degree and number of preoperative manipulative methods attempted and to the time which elapsed between injury and operation.

RECURRENT OR HABITUAL DISLOCATIONS

Recurrent or habitual dislocations of any joint may follow one or more acute traumatic dislocations, the immediate cause being defective repair of the defect by fibrous tissue. Deranged anatomic contour or alignment of congenital, traumatic or other origin, congenital laxity of the joint, and deficiency of muscle power may be predisposing factors. Rupture of the attachments of muscles and ligaments and their reattachment at abnormal points impair the function of the muscles and the integrity of the ligaments. Also the separation of a portion of the articular surface may alter the plane of the joint to such an extent that slight force may cause recurrence of the dislocation. The tendency to displacement may be so great as to permit only a limited range and the patient will protect the joint by unconsciously controlling motion beyond this range.

Recurrent Dislocation of the Ankle

When the foot is forcefully inverted the anterior and middle bands of the external lateral ligament of the ankle joint maintain the astragalus in its normal relationship with the ankle mortise. When these structures are avulsed and the foot and ankle forcefully inverted, a definite sulcus may be palpated at the anterolateral aspect of the ankle joint. The clinical findings may be corroborated by roentgenograms. If the avulsed external lateral ligament does not heal properly the ankle mortise may become unstable. In this event, inversion of the foot will give rise to a recurrent luxation of the astragalus on the ankle mortise. With few exceptions, this condition may be controlled by conservative measures. Watson-Jones however states that in a large series of cases, he has found reconstruction of the external lateral ligament of the ankle joint necessary and satisfactory.

Technic (Watson-Jones)—A lateral incision is made over the posterior border of the lower third of the shaft of the fibula, around the tip of the external malleolus and forward onto the lateral aspect of the foot. The peroneus brevis tendon is freed from its muscular attachment proximally, the muscle fibers being sutured to the peroneus longus tendon. Distally, the peroneus brevis tendon is released as far as the external malleolus. The annular fibers are not disturbed. A tunnel of appropriate size for the tendon is created through the fibula in an anteroposterior direction approximately one inch above the tip of the malleolus. With the drill in a vertical position, a hole is drilled through the outer margin of the neck of the astragalus immediately in front of the articular surface, the drill emerging in the roof of the sinus tarsi. A third hole is then drilled in the extreme tip of the external malleolus from the anterior aspect in an upward and backward direction. Thereafter, the tendon is guided through the first hole in the external malleolus from posteriorly forward, thence through the second set of holes in the astragalus from above downward and, finally, backward through the hole in the tip of the malleolus. The end of the tendon is then sutured to the periosteum on the posterior aspect of the external malleolus.

After Treatment.—The foot is immobilized in a cast from the toes to the tibial tubercle for a period of eight weeks. After the second or third week, weight-bearing is permitted in a walking cast.

Two difficulties may be encountered in this procedure in the process of drilling the roof of the tunnel may be cracked the tendon may be too short.

Recurrent Dislocation of the Patella

Dislocation of the patella practically always is lateral. Trauma superimposed upon some abnormality of the structures about the knee is responsible for recurrence of the dislocation. Congenital laxity of the medial capsule, knock knee abnormal flattening of the articular surface of the outer condyle of the femur and the opposing articular surface of the patella or the insertion of the patellar tendon farther lateral on the tibia than normal are contributing factors.

Surgery is always advisable after repeated recurrences. Not only does the patient become apprehensive, fearing to use the knee but permanent damage will accrue to the joint if the dislocation continues to recur. A typical osteo-arthritis with extensive scarring of the articular cartilage and consequent progressive impairment of function will eventuate.

The majority of operations for recurrent dislocations of the patella are based upon two principles (1) the establishment of a straight quadriceps mechanism (2) the creation of a check ligament, either at the level of the patella medially or from the patella distally and medially. For the sake of brevity older technics still in common usage have been eliminated from the present discussion.

No one particular surgical procedure is applicable to all types of recurrent dislocations of the patella. In middle-aged individuals with a straight quadriceps mechanism and a patella which rarely becomes dislocated the Campbell operation is suitable. The advantage of this procedure lies in its simplicity.

all material utilized is available through the one incision. Since the bony attachment of the patella is not disturbed motion may be instituted early. Prolonged immobilization is unnecessary and convalescence is relatively short. In adults who have a minor degree of valgus, the Goldthwait operation may be combined with the Campbell procedure thus creating a check ligament at the level of the patella and correcting any mild discrepancy in the alignment of the quadriceps mechanism, as well as creating a check ligament distally. In the presence of more or less constant mild subluxation and an occasional complete dislocation in an adult chondritis of the patella may be associated, and may necessitate patellectomy together with the above procedure, or in combination with a Hauser operation as described below.

For a moderate or marked valgus quadriceps mechanism the Hauser operation, whereby the tibial tubercle is transplanted medially and distally, provides satisfactory correction. Occasionally, the Campbell and Hauser procedures are combined. The Hauser operation is applicable to a large group of recurrent dislocations of the patella. The rather prolonged immobilization and convalescence are of little consequence in the adolescent and younger adult groups.

For recurrent dislocations of the patella associated with a valgus deformity of the knee, some authors advise osteotomy alone. Unless the valgus is extreme this is unnecessary and in any case, its use should ordinarily be limited to children or adolescents.

Dislocations, either congenital or secondary to transplantation of the biceps femoris tendon to the patella are not pertinent to this chapter (see Congenital Dislocations of the Patella Chapter XXV).

Technic (Campbell)—A five inch medial incision is made parallel to the quadriceps muscle, the patella and patellar tendon down to the capsule of the knee joint. Beginning at a level with the articular surface of the tibia, a strip of capsule five inches in length and one-half to one inch in width is removed and left attached above. In all operations for recurrent dislocation of the patella, the joint should be exposed sufficiently for thorough inspection in order that any loose bodies not visible in the roentgenogram may be found. After inspection a digital examination should be made if necessary.

The cut margins of the capsule are closed, thus taking up all undue slack and tightening the internal portion of the capsule, the pedicled flap being left free. A scalpel is passed from side to side through the quadriceps tendon just above the patella. Through this tunnel a hemostat is inserted from without inward and the end of the flap is grasped and carried through the tendon to the outer side. The flap is then reflected medially over the anterior surface of the quadriceps tendon and the free end is stitched to the soft tissues in the region of the adductor tubercle of the femur primarily the attachment of the adductor magnus tendon.

After Treatment.—The extremity is immobilized in a gutter splint. At the end of two weeks active and passive exercises and physical therapy are begun. In the majority of cases, weight bearing is begun three weeks after operation, with the aid of crutches.

Technic (Goldthwait)—An incision is made over the patellar tendon and carried to one inch below the insertion. The tendon is split longitudinally and the outer half detached from the tibia the detached portion is passed beneath

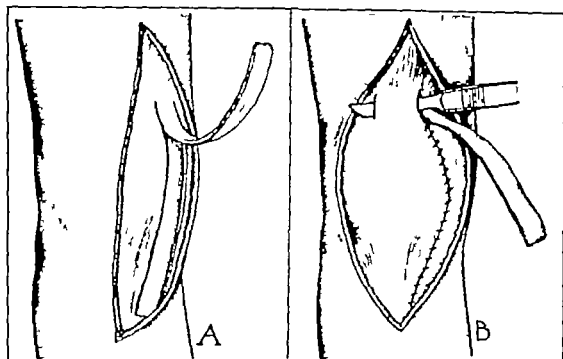

Fig. 226.—Operation for recurrent dislocation of patella (Campbell). *A* Dissection of strip of capsule and tendon, leaving base attached proximally. *B* Defect in capsule closed. Tunnel created transversely through quadriceps tendon.

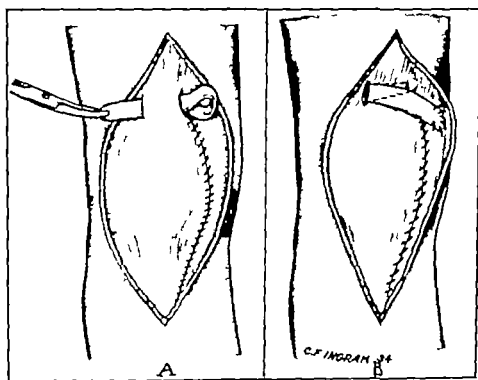

Fig. 227.—Same as Fig. 226. *A*, Strip passed through quadriceps tendon from within outward. *B* Reflected medially and anchored to soft tissue in region of adductor tubercle.

the inner half and inserted into the inner aspect of the tibia preferably into the insertion of the sartorius muscle

The Goldthwait procedure established a precedent, namely transplantation of the patellar tendon. Davis, Parker, MacAusland, Sir Robert Jones, and many others have devised techniques based upon this operation. The most recent addition to the list is a procedure described by Hauser wherein the attachment of the patellar tendon is severed and is transplanted to a point lower and more medial on the tibia. Hauser states that by this means the normal pull of the quadriceps muscle from origin to insertion is re-established and the patella is replaced into its normal groove and in normal relation to the knee. The tibial tubercle should not be transplanted so far distally as to be placed under tension. This adds immeasurably to the possibility of displacement of the tibial tubercle before healing is complete and prolongs the period of convalescence.

For fixation of the transplanted tibial tubercle, Bosworth and Thompson suggested a three-hole plate. Two screws are passed through the transplanted tibial tubercle and the distal end of the plate is anchored to the tibial shaft by a third screw.

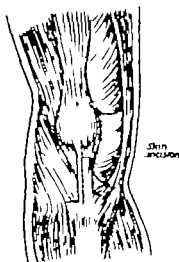

Fig. 223.—Goldthwait operation for recurrent dislocation of patella. Patellar tendon split; lateral half transplanted medially.

Technic (Hauser)—An incision is made along the anterolateral aspect of the knee joint extending to a point in the midline one half inch below the tibial tubercle. The patellar tendon is dissected free to its insertion and removed intact with a block of bone one half inch square. The entire lateral side of the patella is then freed by division of the fascia down to the capsule. Dissection is carried proximally along the lateral border of the quadriceps tendon well up into the area of the fascia lateral to the vastus muscle and the fascia is divided to the synovial membrane. The joint is not opened; the patella may now be drawn medially. The patellar tendon is pulled distally and to the medial aspect of the tibia until the patella lies in its normal position between the condyles of the femur. A bony block one half inch square is removed at this point and the attachment of the patellar tendon is counter-sunk into the space thus created. Fixation is secured by sutures through the

periosteum The second graft is fitted into the space at the tibial tubercle. Three sutures of chromic catgut are placed into the periosteum and the inner side of the patellar tendon to insure further its medial position. (Fixation by sutures through the periosteum only is insecure. A Vitallium nail or screw would provide a firmer fixation of the transplanted tendon and perhaps permit earlier active motion.)

After Treatment.—Fixation is maintained by a plaster cast for ten to fourteen days. Four weeks postoperatively walking is permitted with the knee extended. At the same time, gentle motion is instituted, but free flexion is not allowed for six weeks.

Hauser states that a technic similar to this has been employed by Henderson though not published.

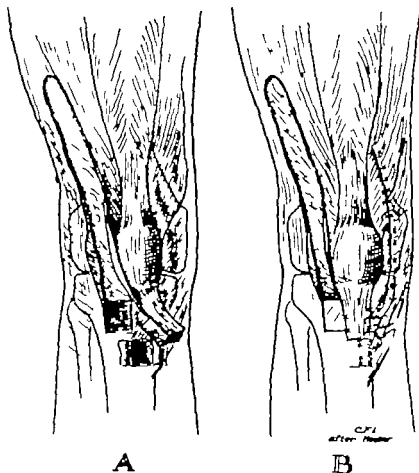

Fig 229.—Hauser operation for recurrent dislocation of patella. A, Incision of lateral fascia and astus lateralis muscle. Tendon freed and bony attachment removed. B, Attachment of patellar tendon countersunk in corresponding defect distal and medial to original attachment. Medial fascia and capsule reefed. (Redrawn from Hauser *Lancet Surg. Gynec. Obst.* 89: 199, 1928.)

Recurrent Dislocation of the Temporomandibular Joint

Mayer states that one should distinguish between two lesions which occur in the temporomandibular joint (1) true dislocation and (2) abnormality or internal derangement of fibrocartilage. He has observed five patients with recurrent slipping of the temporomandibular joint and has operated upon four of these. Three had a genuine recurrent dislocation, the condyle having slipped forward over the eminentia articularis; the temporal fossa was ex-

tremely shallow. To correct this situation a bone block operation similar in principle to that used in genu recurvatum and drop foot was employed.

Technic (Mayer)—Under local anesthesia, a two-inch horizontal incision is made along the zygomatic process almost to the external auditory meatus, thence continued upward and backward over the base of the pinna of the ear (Burdick incision). The pinna of the ear is turned downward to expose the zygomatic process from its base posteriorly to a point anterior to the temporomandibular joint. The superior temporal vessels, which run vertically just anterior to the ear are divided the superficial nerve being retracted. The joint is exposed by removal of one inch of the zygomatic process. After incision of the capsule the patient is instructed to open his mouth in order that the true lesion may be accurately observed. The resected portion of the zygomatic process is utilized as a bone block being inserted into a groove just anterior to the eminentia articularis. The groove should be approximately one-eighth inch in depth and in order that one half the graft may project downward should be only one half inch in length. The edges of the groove are made slightly oblique that the graft may be morticed into position.

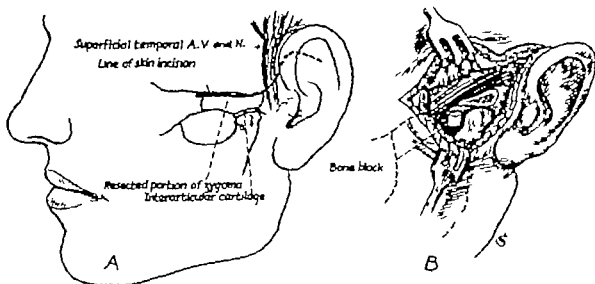

FIG. 216.—Mayer operation for recurrent dislocation of temporomandibular joint. A, Exposure by Burdick incision. B, Bone graft from zygoma mortised into temporal bone just anterior to eminentia articularis. (Redrawn from Mayer Leo *J Bone & Joint Surg.* 13: 889 1933)

After Treatment.—A plaster helmet is applied and retained to prevent motion of the jaw until the graft is healed in position. This usually requires four to six weeks.

Recurrent Dislocation of the Shoulder

The shoulder more than any other joint, is subject to recurrent dislocation. With a few exceptions, the displacement occurs anteriorly and is of the subcoracoid type. The most important treatment of course, is prophylaxis, i.e. reduction of the first dislocation immediately after the injury, followed by an adequate period of immobilization. After repeated dislocations, operative treatment is necessary.

The surgical procedures may be classified according to their mechanical objectives, as follows: (1) insertion of accessory ligaments by plastic pro-

cedures or by free transplants, (2) plastic procedures on the capsule ligaments and tendons (3) transplantation of bone for the purpose of increasing the efficiency of the glenoid cavity

Until the development of the Henderson and similar technics, many of the operations described for recurrent dislocation of the shoulder were unsuccessful in a relatively high percentage of cases. Subsequently Nicola described a procedure which has also proved successful

In 1938 Bankart published a classic article on recurrent dislocation of the shoulder which established an epoch so far as the true understanding of this lesion and its treatment is concerned. In this article Bankart contended that all previously described operations were based upon erroneous ideas that they were attempts to deal empirically with the shoulder and ignored the actual pathology which was the basis of this lesion



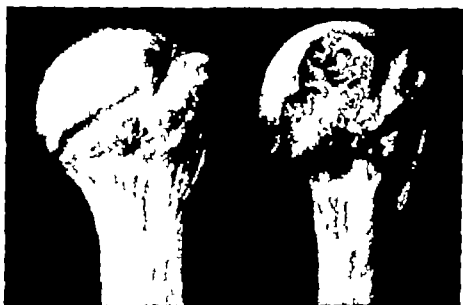

Fig. 241—Defect in posterior articular surface of humeral head approximates glenoid fossa on abduction and external rotation of arm, thus, normal locking effect of convex surface of head is lost. (From Boast, F. C. and Inman, V. T. *J Bone & Joint Surg.*, 24: 506, 1942.)

Bankart recognized two types of dislocations. He pointed out that the ordinary traumatic dislocation produced by a fall on the abducted arm merely forced the head of the humerus by leverage to the lowest and weakest point of the capsule between the *subscapularis* and *triceps* muscles. In these cases, the capsule always healed readily and no further trouble could be anticipated. On the contrary in recurrent dislocations of the shoulder it was his contention that the injury was of an entirely different character namely that by a fall either directly on the back of the shoulder or on the elbow the head of the humerus is forced forward out of the joint by direct force thereby shearing off the fibrous or fibrocartilaginous glenoid ligament from its attachment to the glenoid this detachment involves practically the whole of the anterior half of the glenoid margin. Since the capsular attachment, does not heal readily or at all, a permanent defect remains through which the head of the humerus can pass forward over the anterior margin of the glenoid cavity with little difficulty

Bankart provided the key to the present concept of the pathologic changes associated with recurrent dislocation of the shoulder when he observed the detachment of the labrum glenoidale from the anterior aspect of the glenoid rim. This, however, is not the sole essential lesion associated with recurrent dislocation of the shoulder. Bost and Inman have admirably summed up the pathologic picture from anatomic studies and from clinical experience gained in performing Bankart operations: (1) the labrum glenoidale and the anterior capsule of the shoulder joint are detached; (2) a defect is present in the posterior lateral portion of the head of the humerus, and (3) the glenoid rim is either eroded or fractured. Under these circumstances, the head of the humerus is supported only by the shallow concavity of the glenoid fossa, the detached labrum and capsule offering no resistance to any dislocating force. The normal locking effect of the convex surface of the head is lost as the defect in the humeral head approximates the glenoid fossa on abduction and external rotation of the arm.

Recent statistics would indicate that in cases with a defect in the posterolateral surface of the humeral head, recurrent dislocation of the shoulder may occur in the absence of a lesion in the glenoid labrum. Adams states that such a defect was present in all cases in which at operation no defect in the glenoid labrum was found. He further points out that the defect in the humeral head is not visible in the roentgenograms unless the films are taken with the humerus internally rotated 60 to 70 degrees. To visualize the defect it may be necessary to take several roentgenograms with the humerus internally rotated between 50 to 80 degrees. Contemporary literature stresses the importance of this defect. We are unaware of any surgical method for primary repair of this pathology. As long as it exists, dislocation may recur following repair of the capsule and labrum unless external rotation is partially and permanently restricted.

Of the more than 150 techniques devised for recurrent dislocation of the shoulder there is not an operation that measures up to all of the requirements, or is universally satisfactory.

Henderson in 1943 reviewed the results of 55 operations performed at the Mayo Clinic, wherein the technic originally described by him and entitled 'Tenosuspension' as described below was utilized. He has summed up the pros and cons in regard to the Bankart operation versus other, simpler procedures as follows: that, if Bankart were correct (and his observations seemed to have been made carefully and to have been substantiated by others) a general adoption of the operation would be the logical course, since the primary and fundamental pathologic condition responsible for recurrent dislocation is attacked; he points out, however, that the Bankart procedure is more or less formidable and that good results may be obtained following other, simpler operations which do not attack the primary pathology. Of his series of operations, the results were good in 94 per cent. The same logic may be applied to the Nicola operation which is likewise a simpler procedure than the Bankart operation.

Bost and Inman point out certain technical disadvantages of the Bankart procedure: namely, first, the labrum glenoidale is sometimes frayed or relatively nonexistent, and its replacement is not always possible; second, the capsule and

labrum are sutured to the deeply placed glenoid rim with considerable difficulty finally, the structure are sometimes poor or thinned out, forming a relatively large defect which is not easily eradicated.

In reviewing the literature in 1938 Hobart observed the following end results of a substantial series of cases With 132 Nicola operations, there were 8 recurrences with 41 tenosuspensions, there was one recurrence with 17 fascial suspensions, no recurrence 9 Roberts' operations, no recurrence 7 bone block operations, no recurrence 27 anterior capsule repairs, i.e., Bankart operations, no recurrence 2 combination operations, without recurrence and with 43 Clairmont Ehrlich operations 14 recurrences.

Adams in a review of 159 operations for recurrent dislocation of the shoulder among members of the Royal Air Force offers the following end result study With 59 Nicola operations, there were 21 recurrences with 18 Bankart operations, one recurrence 37 Putti Platt operations, two recurrences.

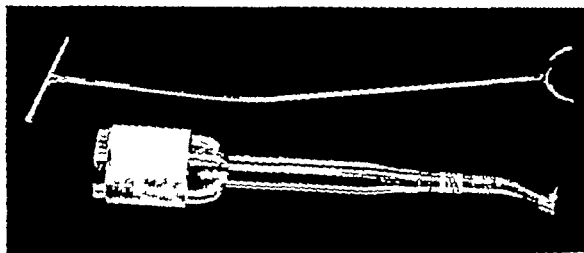

Fig. 212.—Special instruments for Bankart operation. Contra-angle dental drill designed to fit a Lock saw. Special retractor facilitates exposure of glenoid.

In the subsequent section four operative techniques will be described the Bankart and Putti Platt operations, and the Nicola and Henderson operations. These procedures are representative of the more or less opposing schools of thought. The first group represents a more fundamental attack on the pathology is a more difficult technical procedure, and leaves the patient with a slight restriction of motion. The second group is simpler to perform ordinarily provides a normal range of motion, but is attended by a higher percentage of recurrence of the dislocation.

The Nicola operation is the simplest of the four for recurrent dislocation of the shoulder and in our hands has been relatively satisfactory for civilians. Until some of the technical details of the Bankart procedure are modified, we feel that the Nicola operation is preferable for adults engaged in sedentary occupations. In view of the statistics of the results of the Nicola operation in patients in the military services, however it seems probable that despite the rather more exacting technique of the Bankart (or Putti Platt) operation, it is preferable for young patients and for those who may wish to engage in strenuous activities or athletics.

In carrying out the Bankart procedure it is necessary that proper instruments be available particularly a soup ladle type of retractor and a contra angle dental drill

As an alternative to make the holes through the glenoid the capsule may be approximated to the raw surface by means of staples nails or short screws.

If one encounters difficulty in repairing the defect in the capsule by the Bankart procedure several alternatives are available (1) the capsule may be phleated over the soft tissue on the front of the glenoid and the subscapularis also overlapped and phleated with the joint in moderate internal rotation (Putti Platt) (2) the defect may be covered with fascia lata (3) a Nicola operation may be carried out, or (4) a bone graft may be inserted into the anterior edge of the neck of the glenoid

Bankart Operation (Technic of Cave and Rowe)—The skin is incised along the outer third of the clavicle in a medial direction to the level of the coracoid thence distally along the medial border of the deltoid muscle. The interval between the pectoralis major and the deltoid muscles is developed the cephalic vein being retracted toward the midline. The origin of the deltoid muscle is reflected from the clavicle and retracted laterally. This exposes the coracoid process with the attachments of the short head of the biceps, the pectoralis minor and the coracobrachialis muscles. A hole one-eighth inch in diameter is drilled into the longitudinal axis of the coracoid process for a distance of one inch. This facilitates final reattachment of the bony tip with its attached muscles. The coracoid process is then divided with an osteotome, and the tip with its muscle attachments retracted medially and downward, thereby eliminating the excessive tension that is necessary for exposure without division of the coracoid. Further the possibility of injury to the musculocutaneous nerve from retraction is eliminated. With the shoulder in external rotation the subscapularis tendon is identified. The process of separating the tendon from the capsule and dividing it must be carried out carefully. The lower border of the tendon is first identified by a plexus of veins. The latter are divided and ligated. With a periosteal elevator or blunt dissector the interval between the tendon and capsule is defined and developed. Blunt dissection is carried laterally to the musculotendinous junction of the subscapularis with the capsule. The mesial portion of the tendon is secured with two heavy silk sutures, the tendon divided and allowed to retract. By palpation the anterior rim of the glenoid can be felt through the capsule. Usually a defect in the capsule presents itself. For exposure of the joint the capsule is incised vertically about one-fourth inch lateral to the glenoid rim. This incision is approximately two inches in length. By this procedure the mesial segment of the capsule is sufficiently long to overlap and provide for capsular repair. Subsequently the margin of the glenoid is scarified with an osteotome or curette. Holes are then made in the bony rim of the glenoid by means of a pointed, curved spike (or dental drill). With the shoulder at 130 degrees abduction and in 10 degrees of external rotation the lateral segment of the capsule is sutured to the freshened surface of the glenoid the mesial segment overlapping the area of repair. The final steps in the procedure consists of resuturing the subscapularis tendon and reattaching the coracoid process with silk sutures.

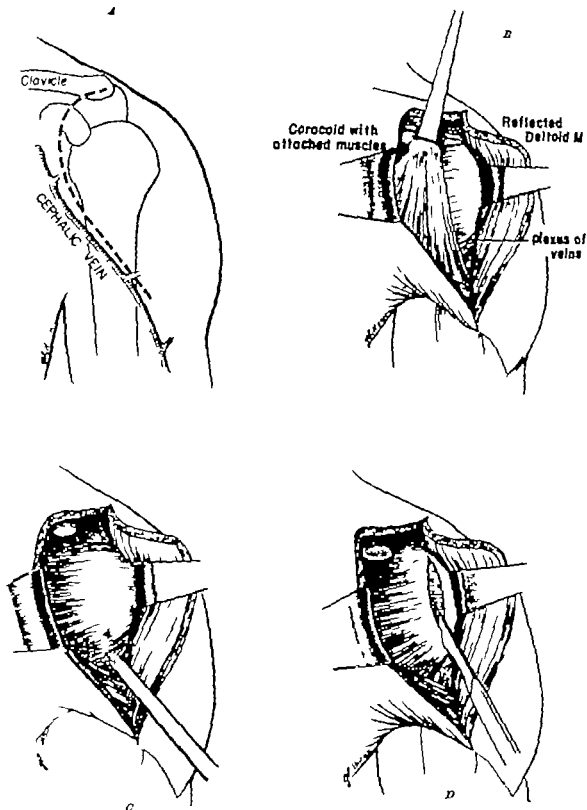

FIG. 243.—Bankart operation for recurrent dislocation of shoulder (technic Cave and Rowe). *A*, Skin incision. *B*, Osteotomy of coracoid process. *C*, Muscles to coracoid reflected medially—blunt instrument identifies lower border of subscapularis muscle. *D*, Dissection of subscapularis from lower tuberosity and capsule. (From Cave, E. F., and Rowe, C. R. *B. Clin. North America* 31: 1259, 1947.)

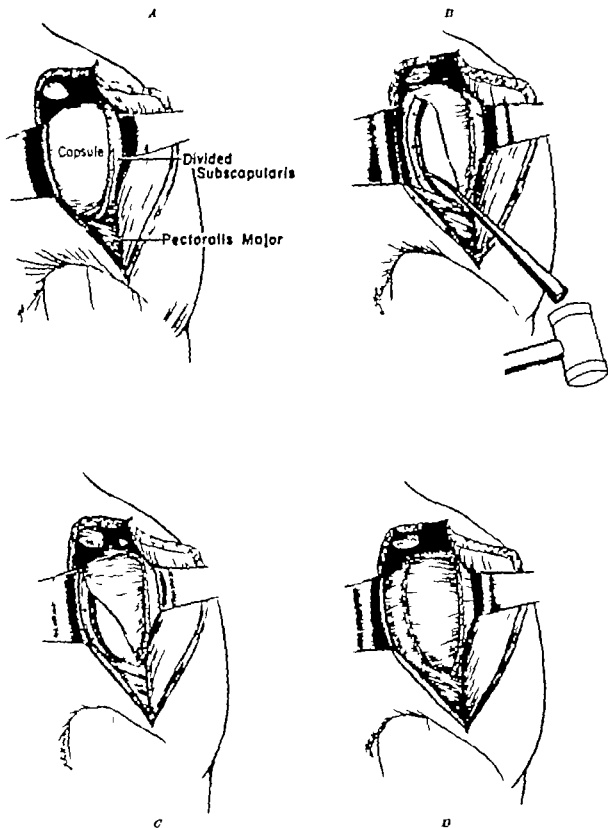

Fig. 244.—Same as Fig. 243. Bankart operation continued. *A*, Subscapularis reflected medially. *B*, Holes through rim of glenoid. *C*, Securing lateral capsular flap with heavy silk suture. *D*, Fixation of proximal flap over lateral capsular flap. (From Cave E. F., and Rowe C. R. *B. Clin. North America* 51 1950 1917)

After Treatment—The shoulder is immobilized by a Velpeau dressing for a period of ten days to two weeks. The arm is supported for an additional two weeks with a sling. Motion is allowed to the horizontal plane in approximately six weeks. Eight weeks postoperatively motion should have been regained, with the possible exception of slight limitation in abduction and external rotation and this is desirable.

In patients with a defect in the labrum the Bankart operation is usually sufficient. If there is a substantial defect in the humeral head with or without a lesion of the labrum, a procedure which limits external rotation such as the Putti Platt operation described by H. Osmond Clarke, may be necessary. This procedure shortens the subscapularis tendon by overlapping it in conjunction with plication of the capsule thereby producing a rather substantial barrier to redislocation and in most cases, a permanent limitation of external rotation of the shoulder.

Putti Platt Technic (H. Osmond-Clarke)—Exposure of the shoulder joint is obtained essentially by the same procedure as described above for the Bankart procedure. The subscapularis tendon is divided one inch medial to its insertion. In this process, frequently the capsule which is adherent to the deep surface of the tendon is opened. Having examined the joint for the common pathology (Osmond Clarke notes this as being a tear of greater or lesser degree in the gleno-labral attachment, a defect in the head of the humerus and an extensive stretching and enlargement of the anterior capsule) the lateral edge of the subscapularis tendon is sutured to the soft tissue, sometimes the labrum itself, along the anterior rim of the glenoid cavity or as an alternative, to the deep surface of the stripped capsule and subscapularis muscle. Under these latter circumstances, the anterior surface of the neck of the scapula is scarified thereby providing a stout attachment for the sutured tendo-capsule. The sutures are tied with the shoulder in internal rotation. Subsequently the medial portion of the capsule is sutured over the lateral segment of the subscapularis tendon, finally the medial portion of the subscapularis is attached to the tendinous cuff over the greater tuberosity or to the bicipital groove thereby overlapping all of the previous plications. After the procedure is complete, the structures should be sufficiently taut to limit external rotation of the shoulder at the neutral position. (Osmond Clarke cautions against excessive shortening of the subscapularis thereby a stubborn internal rotation contracture may persist for some time after the operation.) Final steps in the procedure consists of resuturing the conjoined tendon to the coracoid process, the deltoid to the clavicle and pectoralis major and closure of the wound.

After Treatment.—With a Velpeau dressing the upper extremity is bandaged to the trunk with the forearm across the chest. This position of internal rotation is maintained for three or four weeks. Subsequently muscle power and motion are redeveloped, a rather rigorous regime being instituted six weeks postoperatively.

Technic (Henderson)—A curved incision is made just in front of the head of the humerus to the acromioclavicular joint. The flap is reflected upward and exposing the joint. A 10 mm in diameter incision is made in the deltoid muscle and the joint is exposed. The incision is made from the acromioclavicular joint and the deltoid muscle is reflected upward and the joint is exposed.

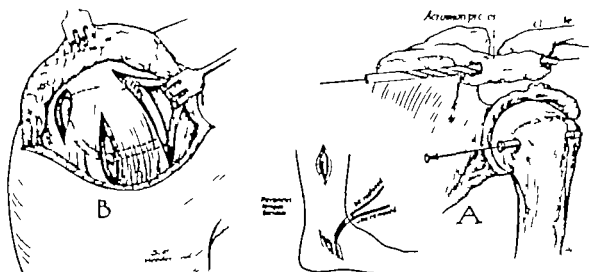

Fig. 243.—Hendren operation for recurrent dislocation of shoulder. A. Kirschner wire through acromion process used as a guide for cannulated drill. Trocar and cannula in hole through humerus facilitate passage of tendon through prepared channel. One-half of peroneus longus tendon used for suspensory ligament. B. Operation completed.

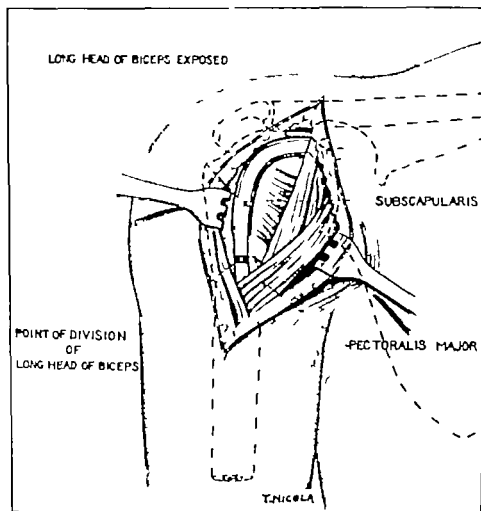

Fig. 244.—Nicola operation for recurrent dislocation of shoulder. Exposure of shoulder joint and long head of biceps. (From Nicola, T. J Bone & Joint Surg 18: 603 1934)

teriorly the tendinous insertions of the supraspinatus and infraspinatus muscles are detached, and the capsule of the shoulder exposed. The drill is then passed through the greater tuberosity of the humerus. A section of the tendon of the peroneus longus muscle, ten inches in length and consisting of one-half of the thickness of the tendon, is removed from the leg on the same side. This segment is passed through the drill holes, drawn taut, and its ends are sutured together with silk.

After Treatment.—The arm is strapped securely to the patient's side and so maintained for ten days. Physical therapy is then instituted.



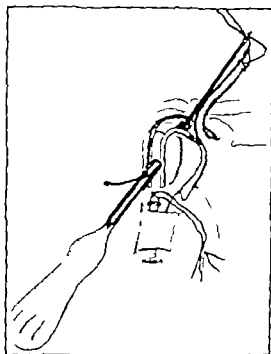

A.



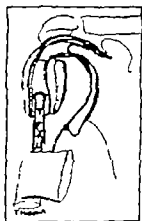

B.

Fig. 247—Same as Fig. 246. *A* Proximal end of long head of biceps passed distally through a channel extending from articular surface of head of humerus to bicipital group. *B* Cut ends of long head of biceps united. Transverse humeral ligament is sutured to biceps at bicipital groove. (From Nicola, T. *J. Bone & Joint Surg.* 16: 553 1934.)

Technic (Nicola)—The incision is begun on the clavicle above the coracoid process and is carried down along the anterior border of the deltoid muscle a distance of four inches. The upper and anterior fibers of the deltoid are divided at their attachment to the clavicle, and the muscle is retracted outward. The pectoralis major muscle and the cephalic vein are retracted inward. The tendon of the long head of the biceps is exposed by division of the transverse humeral ligament which holds the tendon in the bicipital groove and by incision of the joint capsule in the line of the muscle fibers. Two stay sutures of black silk are placed in the biceps tendon one fourth inch apart and one inch below the cut margin of the transverse humeral ligament, and the tendon is divided between. If a suture is not placed in the distal end of the tendon before its division, a long unnecessary incision and considerable dissection may be required before this portion of the tendon can be recovered. The synovial sheath of the proximal portion of the tendon is removed. A hole one fourth inch in diameter is drilled through the head of the humerus from just below the transverse ligament to the center of the articular surface of the

head of the humerus. A Mayo tendon carrier probe or wire loop is passed through the tunnel from below upward and the silk suture in the proximal portion of the tendon is drawn through the tunnel pulling the tendon thereafter. The bicipital groove is scarified and the distal and proximal ends of the tendon united. With the arm abducted to a right angle the tendon is sutured to the transverse humeral ligament.

When the biceps tendon is very small or appears to be inadequate, and the patient is the muscular athletic type of individual the tendon may be reinforced with a one half inch strip of the coracohumeral ligament. The latter is passed through the hole in the head of the humerus with the biceps tendon.

After Treatment.—The shoulder is immobilized in a Velpeau dressing for a period of two or three weeks. Physical therapy although not essential will hasten convalescence.

Roberts and von Baeyer's technique are similar in principle to that of Nicola. The long head of the biceps is freed and the bicipital groove deepened and extended upward and inward across the articular surface of the head of the humerus when transplanted into this groove the tendon should sink below the level of the articular cartilage. This procedure is perhaps less desirable than the Nicola operation in that a considerable portion of the articular surface of the head is destroyed leading to the possibility of a subsequent traumatic arthritis.

Posterior Recurrent Dislocation of the Shoulder

Posterior dislocation of the shoulder is a relatively uncommon lesion. The diagnosis should be verified by lateral roentgenograms before surgery is undertaken.

May reports three cases of habitual posterior dislocation of the shoulder wherein the Nicola operation was performed. In two of these the outcome was successful. In the third recurrence necessitated a second operation apparently the biceps tendon had stretched though it had not been torn in two. The second procedure was carried out by a technic similar to that described by Henderson. The dislocation had not recurred after several months.

The Bankart operation has also been employed for posterior dislocations of the shoulder joint. The pathologic findings and the technic of repair of posterior dislocations are essentially the same as those of the anterior dislocation. The exposure of the posterior aspect of the shoulder is described on p 159.

Recurrent Dislocation of Elbow

In recurrent dislocation of the elbow an exceedingly rare lesion the roentgenogram shows an excessively shallow semilunar notch. Milch describes a technic which he employed in a case wherein the ulna was repeatedly dislocated beginning at fourteen months of age. The operation was designed to increase the convexity as well as the length of the semilunar notch.

Technic (Milch)—A four inch incision was made on the anteromedial aspect of the elbow joint, following the course of the brachial artery. After tying the median cephalic vein and incising the lacertus fibrosus, the biceps tendon was exposed and retracted laterally together with the brachial artery.

teriorly, the tendinous insertions of the supraspinatus and infraspinatus muscles are detached and the capsule of the shoulder exposed. The drill is then passed through the greater tuberosity of the humerus. A section of the tendon of the peroneus longus muscle ten inches in length and consisting of one half of the thickness of the tendon, is removed from the leg on the same side. This segment is passed through the drill holes, drawn taut, and its ends are sutured together with silk.

After Treatment.—The arm is strapped securely to the patient's side and so maintained for ten days. Physical therapy is then instituted.

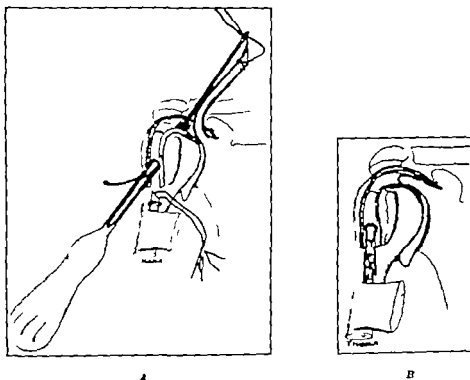

FIG. 247.—Same as Fig. 246. *A* Proximal end of long head of biceps passed distally through a channel extending from articular surface of head of humerus to bicipital groove. *B* Cut ends of long head of biceps united. Transverse humeral ligament is sutured to biceps at bicipital groove. (From Nicola, T. *J. Bone & Joint Surg.* 19: 683 1934.)

Technic (Nicola).—The incision is begun on the clavicle above the coracoid process and is carried down along the anterior border of the deltoid muscle a distance of four inches. The upper and anterior fibers of the deltoid are divided at their attachment to the clavicle, and the muscle is retracted outward. The pectoralis major muscle and the cephalic vein are retracted inward. The tendon of the long head of the biceps is exposed by division of the transverse humeral ligament which holds the tendon in the bicipital groove, and by incision of the joint capsule in the line of the muscle fibers. Two stay sutures of black silk are placed in the biceps tendon one-fourth inch apart and one inch below the cut margin of the transverse humeral ligament, and the tendon is divided between. If a suture is not placed in the distal end of the tendon before its division, a long unnecessary incision and considerable dissection may be required before this portion of the tendon can be recovered. The synovial sheath of the proximal portion of the tendon is removed. A hole one-fourth inch in diameter is drilled through the head of the humerus from just below the transverse ligament to the center of the articular surface of the

head of the humerus. A Macev tendon carrier probe, or wire loop is passed through the tunnel from below upward and the silk suture in the proximal portion of the tendon is drawn through the tunnel pulling the tendon there after. The bicipital groove is scarified and the distal and proximal ends of the tendon united. With the arm abducted to a right angle the tendon is sutured to the transverse humeral ligament.

When the biceps tendon is very small or appears to be inadequate, and the patient is the muscular athletic type of individual the tendon may be reinforced with a one half inch strip of the coracohumeral ligament. The latter is passed through the hole in the head of the humerus with the biceps tendon.

After Treatment.—The shoulder is immobilized in a Velpau dressing for a period of two or three weeks. Physical therapy although not essential will hasten convalescence.

Roberts and von Baeyer's technique are similar in principle to that of Nicola. The long head of the biceps is freed and the bicipital groove deepened and extended upward and inward across the articular surface of the head of the humerus. When transplanted into this groove the tendon should sink below the level of the articular cartilage. This procedure is perhaps less desirable than the Nicola operation in that a considerable portion of the articular surface of the head is destroyed leading to the possibility of a subsequent traumatic arthritis.

Posterior Recurrent Dislocation of the Shoulder

Posterior dislocation of the shoulder is a relatively uncommon lesion. The diagnosis should be verified by lateral roentgenograms before surgery is undertaken.

May reports three cases of habitual posterior dislocation of the shoulder wherein the Nicola operation was performed. In two of these the outcome was successful. In the third recurrence necessitated a second operation apparently the biceps tendon had stretched though it had not been torn in two. The second procedure was carried out by a technique similar to that described by Henderson. The dislocation had not recurred after several months.

The Bankart operation has also been employed for posterior dislocations of the shoulder joint. The pathologic findings and the technique of repair of posterior dislocations are essentially the same as those of the anterior dislocation. The exposure of the posterior aspect of the shoulder is described on p 159.

Recurrent Dislocation of Elbow

In recurrent dislocation of the elbow an exceedingly rare lesion the roentgenogram shows an excessively shallow semilunar notch. Milch describes a technique which he employed in a case wherein the ulna was repeatedly dislocated, beginning at fourteen months of age. The operation was designed to increase the convexity as well as the length of the semilunar notch.

Technic (Milch)—A four inch incision was made on the anteromedial aspect of the elbow joint, following the course of the brachial artery. After tying the median cephalic vein and incising the lacertus fibrosus, the biceps tendon was exposed and retracted laterally together with the brachial artery.

and vein. The median nerve was then identified and retracted medially. Division of the brachialis anticus in the line of its fibers, and a similar incision through the capsule, exposed the blunt tip of the coronoid process. A hole one fourth inch in diameter was then drilled in the ulna, beginning at the tip of the coronoid and extending obliquely backward and downward into the body of the ulna. A bone graft shaped like a boomerang and about one and one-half inches long was removed from the anterior ridge of the tibia and placed in the previously prepared hole in the ulna so that the graft curved upward, continuing the contour of the semilunar notch. Following insertion of the graft the elbow could still be completely flexed.

After Treatment.—The elbow was immobilized in flexion for a period of two weeks. The immobilization was removed and the arm was allowed to straighten out by gravity. There was no evidence of recurrence five months after operation.

Gosman reports a similar case of dislocation in a girl fifteen years of age. The surgical procedure was essentially the same as that outlined by Milleh, although an ordinary rectangular peg was used because of its simplicity. In the course of time, the natural absorptive processes rounded off this bony process. In Gosman's case the semilunar notch of the ulna appeared relatively normal; the dislocation recurred apparently because of a congenital laxity of the soft tissues on the anterior surface of the elbow joint.

Reichenheim successfully treated his case (a soldier aged 25 years) by transplanting the tendon of the biceps into the coronoid of the ulna. The elbow was exposed by a Henry approach, and the brachialis muscle split to expose the coronoid process of the ulna. The biceps tendon was then detached and reinserted in the ulna with two wire sutures. The split in the brachialis was closed in front of the biceps tendon.

Recurrent Dislocation of Carpometacarpal Joint of the Thumb

For chronic dislocation of the carpometacarpal joint of the thumb Slooem creates a so-called ligamentum torus utilizing Nicola's principle in operations on the shoulder. In addition he reinforces the posterior capsule of the joint.

Technic (Slooem).—An incision one and one half inches in length is made parallel to the extensor pollicis longus tendon at the distal end of the anatomic snuffbox, exposing the base of the first metacarpal bone and the greater multangular bone. From a point approximately one-half inch distal to the joint, a hole is drilled obliquely downward through the metacarpal bone to the center of the articulation to coincide with a similar hole drilled from the dorsal lateral aspect of the greater multangular to the center of its articular surface. Through a separate incision, a section of the palmaris longus tendon is removed. This tendon is then threaded through the holes in the two bones and while the thumb is held in moderate opposition, is sutured on itself to form a loop. The ends of the tendon are plicated backward and forward across the joint to reinforce the posterior capsular ligament.

After Treatment.—A cast is applied, holding the thumb in the neutral position. At the end of three weeks, the cast is removed and physical therapy and exercises begun.

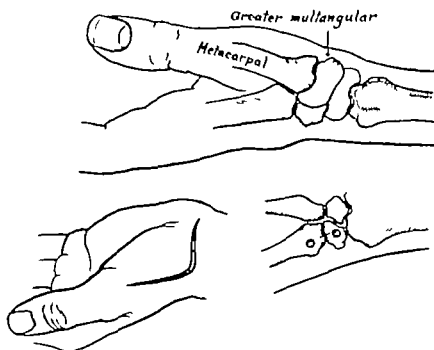

FIG. 718.—Blicum procedure for recurrent dislocation of carpometacarpal joint of thumb. Section of palmaris longus tendon is threaded through tunnels in greater multangular and base of metacarpal bone, and sutured to itself to form a loop ends are plicated across back of joint to reinforce posterior capsular ligament.

Recurrent Dislocation of the Metacarpophalangeal Joint of the Thumb

Recurrent dislocations of this joint are exceedingly rare. Milch reported one case wherein a dorsal dislocation occurred repeatedly upon hyperextension of the thumb. Although the luxation was easily reduced, considerable disability resulted, as the patient was a manual laborer. Open reduction was carried out by the following technic.

Technic (Milch)—After exposure of the joint the capsule is opened by a cruciform incision plicated in two directions, then further reefed and narrowed by a purse-string suture passed around the entire incision. The lower edge of the first dorsal interosseous muscle is sutured to the metacarpal bone just above the metacarpophalangeal articulation.

After Treatment.—A small molded plaster splint is applied to prevent excessive extension of the thumb. At the end of two weeks, physical therapy and gentle active motion are begun. Use of the thumb is gradually resumed after three weeks.

UNREDUCED DISLOCATIONS

Failure to reduce a dislocation immediately after injury leads rapidly to disaster. The articular cartilage when no longer bathed in synovial fluid and partially or completely deprived of circulation, degenerates after a few weeks and often becomes detached from the bone. As a consequence pain and limitation of motion may persist even after open reduction. In the hip elbow and ankle particularly the question often arises as to whether an arthroplasty or a fusion of the joint may not be advisable at the time of operation for an old unreduced dislocation. This depends upon the condition of the articular surface and to some extent upon the social status of the patient.

Old unreduced dislocations can be replaced only by open operation. There is no arbitrary time when a dislocation may be regarded as irreducible by closed measures. With the newer methods of skeletal traction closed reduction often may be accomplished much later than formerly and when apparently possible, should be given a trial.

After the lapse of three weeks, and in some cases less, manual reduction should be undertaken with caution and excessive force avoided because of the danger of fracture of one or more of the bones. Nor should undue force be exerted during the course of an operation for reduction. Osteoporosis and bone atrophy begin early and progress rapidly and the bone may be so soft that even the slight pressure of an instrument used for leverage may cause permanent damage by grossly compressing the articular surfaces. Before reduction is attempted the joint should be widely exposed and the soft tissues elevated subperiosteally until the bony structures are freed.

The prospect of securing good function diminishes with the lapse of time. The age of the patient also has a bearing upon the ultimate result. In all young adults, the procedure is well justified as material improvement in function can be assured but the prognosis is less favorable in middle aged or elderly individuals. In some cases, reduction is impossible or may necessitate so much surgery or force as to be unsafe.

Although an unreduced dislocation is possible in any joint only those more frequently encountered will be discussed.

Open Reduction of Old Unreduced Fracture-Dislocation of the Ankle

Unreduced dislocations of the ankle uncomplicated by fractures are extremely rare. Practically always, the type and degree of dislocation of the ankle are dependent upon an associated fracture. Anterior dislocations are complicated by fractures of the anterior margin of the articular surface of the tibia, posterior dislocations by fractures of the posterior lip and a portion of the shaft of the tibia or Cotton's fracture and lateral displacements by bimalleolar fractures of the tibia and fibula. A full discussion of this subject therefore is found in the chapter on Malunited Fractures.

Following a dislocation of long duration, whether or not associated with a fracture traumatic arthritis, with pain and disability may persist even after reduction. For this reason, fusion of the ankle after reduction will often permit far better function nevertheless, the majority of patients, rather than forego the possibility of obtaining motion, prefer to take the risk of a painful joint with the option of fusion later.

Open Reduction of Old Unreduced Dislocation of the Knee

A functional degree of motion is seldom restored after open reduction of old dislocations of the knee. Even though the cartilage may apparently be in normal condition, exfoliation and adhesions of the articular surfaces usually follow. If reduction cannot be accomplished without extensive dissection and sacrifice of important structures, an arthroplasty (Ch. XVII) or arthrodesis (Ch. XV) of the knee is the procedure of choice. If the patient is a young adult, arthroplasty is preferable, in an elderly person, fusion will give a better result.

Technic.—The joint may be approached through the anteromedial incision (p 140) If the patella is displaced to either side, the incision should be made to correspond to the normal situation of the internal border of the quadriceps tendon If necessary, the soft structures, together with the periosteum may be dissected from the posterior aspect of the femur and tibia All fibrous tissue is excised and the articular surfaces exposed If the cartilago is unimpaired reduction may be effected by the technic described for fresh dislocations of the knee

After Treatment—(See p 291)

Open Reduction of Old Unreduced Dislocation of the Patella

Unreduced dislocations of the patella occasionally are compatible with satisfactory function of the knee In neglected cases, there may be a valgus deformity of the knee with lateral rotation of the tibia on the femur A traumatic arthritis develops, motion is limited and pain and disability persist In young adults, if the contour of the joint can be restored an arthroplasty is preferable In those above thirty five or forty years of age, or those who are engaged in laborious occupations, osseous fusion will afford a more useful member

When the tibiofemoral articulation is relatively normal in contour and alignment, the following procedure may be employed even so the prognosis as to adequate function is doubtful

Technic.—A three inch longitudinal incision is made in the midline The lateral border of the incision is dissected subcutaneously and the capsule and synovium opened parallel with the lateral border of the quadriceps tendon and patella The quadriceps tendon and patella are dissected free and replaced in normal position The redundant internal capsule may be excised and the opening in the capsule closed or the flap may be transferred from the inner to the outer side of the knee A transference of the tibial tubercle to realign the quadriceps mechanism (Hauser operation) must supplement the above procedure If the patella has undergone degenerative changes, a patellectomy will be necessary

After Treatment.—(See p 314.)

Open Reduction of Old Unreduced Dislocation of the Hip

If dislocation of the hip is not reduced within three weeks, and in some cases earlier skeletal traction or open reduction will be imperative The acetabulum will have become rapidly filled with fibrous tissue and fat, the rent in the capsule closed with scar tissue, and the head of the femur adherent to the surrounding structures atrophic changes will have taken place in the osseous structures of the head and neck of the femur When these changes are present manual reduction is impossible and if attempted, may further complicate the situation by causing fracture of the head or neck of the femur or excessive fibrosis from trauma and tearing of the soft tissues.

As dorsal dislocations are of more frequent occurrence the technic of their reduction alone will be described in detail

In dislocations of three to eight weeks duration a Kirschner wire may be inserted through the condyles of the femur and twenty to thirty five pounds

of skeletal traction applied to the extremity. This may stretch the contracted structures sufficiently to allow the head to descend partially or completely to the acetabulum and thus facilitate or obviate the operative procedure.

In young adults or children with a dislocation of long duration, a two-stage procedure may be advisable. At the first stage the head and neck of the femur are freed and fibrous tissue is removed from the acetabulum, as described below. If reduction cannot be effected without considerable trauma to the head of the femur and extensive dissection of the soft tissues, the wound is closed and skeletal traction instituted. Roentgenograms are made at frequent intervals to determine the position of the head. When the head is opposite the acetabulum, the extremity is abducted and reduction attempted, if the attempt is unsuccessful, open reduction is carried out.

Technic.—The joint is approached through the anterior iliofemoral incision (p 146), the attachments of the gluteal muscles being stripped from the anterior two thirds of the ilium. The head of the femur is located on the dorsum of the ilium and dissected free from scar tissue or fibrotic muscles, which may completely encircle the head and neck. Soft tissue attachments to the femur and the Y ligament are conserved as much as possible. After incision of the capsule the acetabulum is cleared of all fibrous tissue, then, with the hip flexed to a right angle and adducted an attempt is made to reduce the head into the acetabulum by means of a bone skid while traction is exerted in line with the thigh by an assistant. In dislocations of relatively short duration reduction may be complete.

If the dislocation has been present for several years, even though the articular cartilage is apparently well preserved, open reduction alone is not sufficient. The soft tissues will be so severely contracted that only by extensive dissection of the attachments to the head and neck, and even to the lesser and greater trochanters, can the head be reduced into the acetabulum. Such a procedure leads to impairment of circulation and subsequent degenerative changes. Instead, the head of the femur may be trimmed to a smaller size and the acetabulum enlarged proximally with a chisel. The head of the femur may even then be under such tension that a pressure necrosis will ensue. The degenerative and proliferative changes may become so extensive that motion will be limited and painful. In young individuals, a complete arthroplasty may be advisable, and in the middle aged the joint should be fused provided arthritic changes in the spine are not excessive.

After Treatment.—Strips of adhesive tape are applied on each side of the thigh, and the leg is well padded with several layers of flannel bandage. With the joint extended, abducted 170 degrees, and in a position midway between internal and external rotation, the hip is immobilized in a plaster cast extending from the ankle to the nipple line. Buck's extension is applied with ten pounds of traction. After three weeks the cast is bivalved and active and passive exercises of the hip are instituted. Between exercise periods, the patient should lie in the back half of the cast while traction is continued. Six weeks postoperatively a Thomas caliper brace is fitted and weight bearing allowed. The brace is worn for six months, or until function is well established and the structure of the bone approaches normal.

The end result of procedures wherein the head is replaced in the acetabulum and motion preserved is always doubtful until the lapse of at least one

year, as degenerative changes of the head may occur, necessitating an arthroplasty or arthrodesis for relief of symptoms.

An external rotation contracture of the hip is a common sequela of open reduction. To restore alignment and permit flexion of the knee in a normal plane, a supracondylar osteotomy is performed and the lower portion rotated internally.

After long continued dislocation, an accessory or compensatory socket occasionally is formed upon the dorsum of the ilium by functional adaptation. The patient walks with a peculiar limp as the new articulation is on a plane posterior to the acetabulum; the relations of the muscular attachments are altered and the actual length of the limb is decreased. In these cases, a Lorenz bifurcation operation or a Schanz osteotomy (Chapter XXV) might be most appropriate.

Open Reduction of Old Unreduced Dislocation of the Hip With Fracture of the Acetabulum

In the presence of an old dislocation of the hip with a fracture of the acetabulum, wherein the head of the femur is completely out of the acetabulum and displaced upward on the side of the wing of the ilium, the principles described above, for open reduction of old unreduced dislocations of the hip apply. If the head of the femur has remained in a relatively normal position, or is only slightly displaced, the treatment is similar to that of any traumatic arthritis of the hip, and the prospect of restoring a movable hip is good. The prospect of restoring motion decreases in proportion to the extent of disassociation of the acetabulum and head, and the displacement and comminution of the acetabulum. Obviously the longer treatment is delayed, the less promising the outcome.

Two alternatives as to treatment are available—arthroplasty or arthrodesis. If the head can be introduced into the acetabulum with minimal tension, a routine mold arthroplasty is performed. In some instances, the process may be facilitated by enlarging the acetabulum proximally. If the head of the femur is necrotic the mold arthroplasty and Whitman reconstruction operation may be combined.

Arthrodesis is indicated in the presence of pronounced incongruity and distortion of the acetabulum, particularly if the head of the femur and acetabulum partially or completely protrude into the pelvis. If the patient engages in an occupation which requires considerable walking or standing or is a manual laborer arthrodesis is the only means of providing a stable, painless, weight bearing member.

Open Reduction of Old Unreduced Dislocation of Temporomandibular Joint

Unreduced dislocations of the jaw are seldom encountered. The condition is so disabling and the diagnosis so apparent that reduction is usually effected at once. As the dislocation is practically always bilateral, the following procedure must be carried out on both sides.

Technic.—A skin incision is begun one half inch anterior to the external auditory meatus, extended forward along the zygomatic process for one and one half inches, thence upward one and one-half inches at a right angle to the

beginning of the first incision thus forming an L or reverse L. Dissection is carried down to the zygoma, and to the dislocated temporomandibular joint. The articular disk and all scar tissue are removed from the mandibular fossa. The condyle of the mandible is then located anterior to the articular tubercle and freed of adhesions. A similar procedure is then carried out on the opposite side. The incisions are covered while an assistant exerts backward and downward pressure upon the lower molars with the thumbs, and at the same time lifts the chin forward and upward with the fingers.

When the articular surfaces are beyond repair an arthroplasty (Ch. XVII) or excision of both condyles of the mandible should be carried out after reduction.

After Treatment.—Mobilization should be instituted immediately and continued at intervals of one or two hours until the patient can open the mouth to a normal degree. Restoration of motion may be cultivated by the insertion of wedges between the teeth and by physical therapy. Chewing gum is a convenient form of exercise.

Open Reduction of Old Unreduced Dislocation of the Shoulder

Open reduction of dislocations of the shoulder is indicated in practically all cases after the lapse of four to six weeks or when manual reduction is possible only by the use of excessive force. Undoubtedly manual reduction succeeds occasionally at a comparatively late date osteoporosis develops so rapidly however that there is grave danger of fracture of the surgical neck of the humerus or damage to the joint surfaces.

Technic.—An incision is made on the anterior aspect of the shoulder extending from the outer third of the clavicle downward on the arm a distance of four or five inches. The deltoid and pectoralis major muscles are separated, and the short head of the biceps and the coracobrachialis muscles are retracted. The head of the humerus may then be observed or felt with a blunt instrument beneath the coracoid process. Reduction cannot be accomplished until the capsule is opened, the coracohumeral ligament completely severed and the glenoid fossa freed of fibrous tissue. To reduce the dislocation without undue force the attachments of the subscapularis and of the pectoralis major muscle must often be severed, and the upper extremity of the humerus freed of all fibrous adhesions. The head of the humerus may then be easily replaced within the glenoid. The soft tissues must be stretched to provide sufficient space for free motion of the head of the humerus. Repair of the capsule usually is impossible on account of its constricted state.

During operation force, both manual and instrumental, should be exerted reservedly as irreparable damage may be inflicted by compression of the soft, osteoporotic bone.

After Treatment.—The shoulder is immobilized in a humerus splint or cast preferably in the position of slight abduction and flexion and neutral rotation. At the end of ten days, if the wound has healed active and passive motion and physical therapy are instituted. The shoulder should be supported by the splint at night for several months, until a fair degree of strong active abduction is restored.

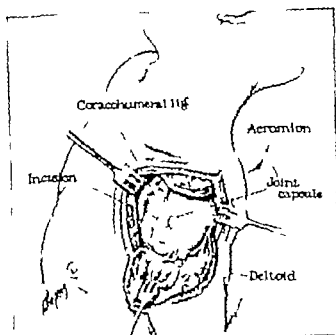

Fig. 248—Reduction of old or irreducible dislocation of shoulder. Exposure by Cubbins in incision. (From Cubbins et al. *Burg., Gynaec., Obst.* 22: 1-9 1934.)

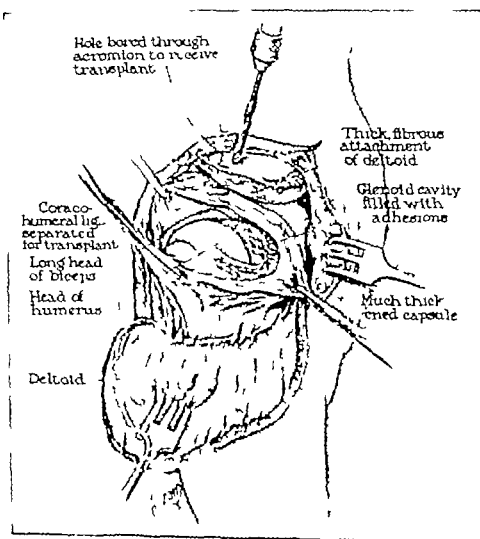

Fig. 249—Same as Fig. 248. Capsule incised, Coracohumeral ligament dissected free, Biceps tendon in ant. pos. (From Cubbins et al. *Burg., Gynaec., Obst.* 22: 122 1934.)

Full function rarely follows this procedure, motion being limited principally in abduction and external rotation. Further because of periarticular changes and arthritis, motion may be painful.

Technic (Cubbins et al.)—The joint is exposed by a Cubbins incision (p 155), the capsule is incised along the course of the biceps tendon, and the latter is freed from the bicipital groove. The head may be returned to the glenoid by one of two methods. In the first, the capsule and accompanying tendons from the greater tubercle are freed well down on the posterior surface of the humerus and the joint is denuded of fibrous tissue. The head is then

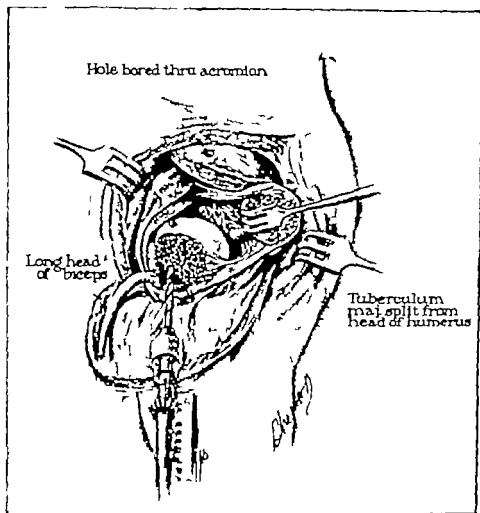

Fig. 251.—Same as Fig. 249. Coracohumeral ligament passed through hole in acromion for fixation. Insert shows position of postoperative fixation. (From Cubbins et al. *Surg. Gynec. Obst.* 58: 129, 1934.)

reduced and the capsule, with its tendons, sutured to the tuberosity with chromic catgut. If the needle cannot be forced through the atrophic bone, one or two holes are drilled through the tuberosity for passage of the suture. In the second method, the greater tuberosity is removed with a chisel and the entire mass reflected. The capsule is incised transversely one-fourth inch from the greater tubercle and reduction is accomplished as described above. For fixation the Nicola procedure (p 324) may be carried out, or the long head of the biceps may be fixed through a tunnel in the acromion process, or a slip of

the coraco humeral ligament may be passed upward through the hole in the acromion and utilized as a suspensory ligament

After Treatment.—The arm is dressed in the position of salute and so maintained for four to six weeks by means of a cast. The cast is carefully removed at this time and utilized as a convalescent splint until active and passive motion are adequate to warrant removal of support.

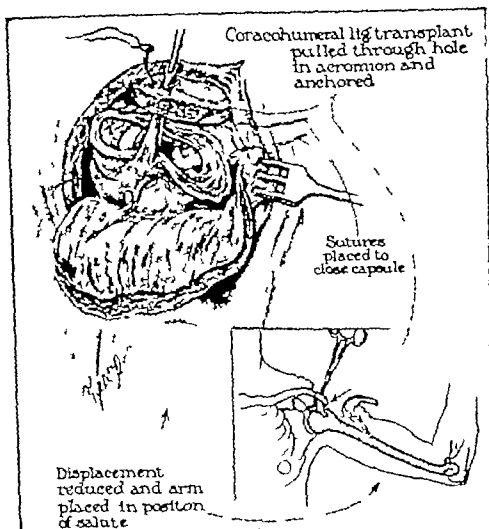

FIG. 252.—Same as FIG. 249. Alternate method of internal fixation. Greater tubercle removed and reflected posteriorly with capsule to expose joint cavity. Long head of biceps passed upward through drill holes and attached to acromion. (From Cubbins et al. *Surg. Gynec. Obst.* 54: 129 1934)

Open Reduction of Old Unreduced Fracture-Dislocation of the Shoulder

The disability incident to fracture-dislocations of the shoulder is so extreme as to warrant surgical intervention, regardless of the duration of the injury. Treatment, however, becomes increasingly difficult with the passage of time. If the patient is elderly or if the fracture-dislocation is of many years' duration with extensive degenerative changes of the articular surfaces, the head of the bone is excised and the shaft of the humerus replaced within the glenoid, according to Jones' tenoplastic procedure (p. 472).

In young patients the head of the humerus should be reduced and the fragments placed in proper apposition and alignment. The end results of this operation are proportionate to the duration of the fracture-dislocation. Even in rela-

tively early cases, there may be considerable residual pain and limitation of abduction and external rotation. If pain and disability persist to an extreme degree one always has recourse to fusion.

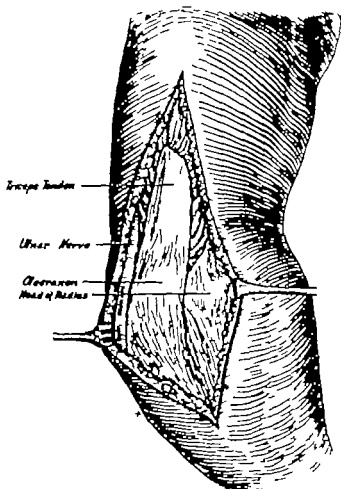

Fig. 262.—Operation for unreduced posterior dislocation of elbow (Campbell). Exposure of triceps aponeurosis and isolation of ulnar nerve.

Open Reduction of Old Unreduced Dislocation of the Elbow

As unreduced dislocations of the elbow are usually posterior the treatment of this type alone will be described. Old dislocations of other types may be reduced by techniques similar in principle.

The dislocation may be regarded as irreducible within three weeks following trauma. Adhesions are then formed which materially restrict function; the elbow may be held in a position of complete extension or in approximately 160 degrees flexion. After the lapse of months, a new joint with a few degrees of motion may be formed by functional adaptation. A serviceable joint, however, is not possible; the semilunar notch and the olecranon fossa become filled with dense fibrous tissue; the displaced joint capsule adheres to the articular surfaces; adhesions form about the lower extremity of the humerus, the upper end of the ulna, and the head of the radius, and the muscles and bones become atrophic. Masses of callus may unite the ulna to the humerus or the radius to the humerus, or may fuse the entire articulation.

Technic (Campbell).—An incision is made over the posterolateral aspect of the arm beginning in the midline four inches above the olecranon process and ex-

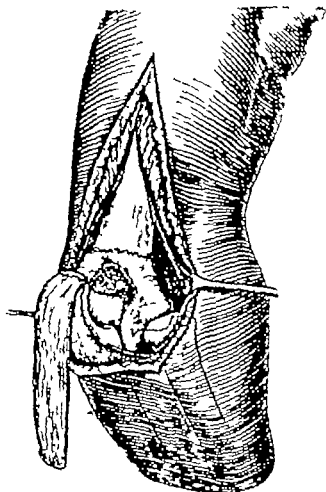

Fig. 234.—Triceps tendon dissected free and reflected distally. Incision through muscle fibers to humerus. Muscle stripped subperiosteally from shaft and both condyles of humerus, completely mobilizing this part of bone.

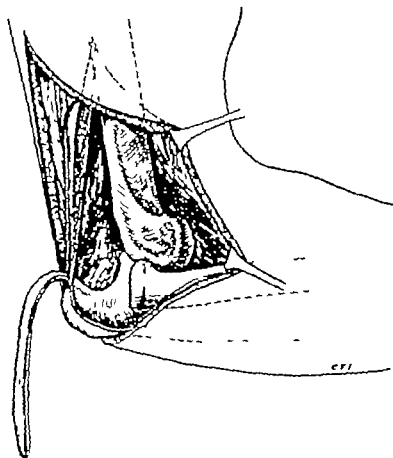

Fig. 235.—Lateral view shows extreme limits of mobilization occasionally necessary for reduction.

tending down to just above the tip of the olecranon, thence slightly outward over the external condyle of the humerus, the head of the radius, and continuing two inches on the forearm. The edges of the incision are elevated and retracted exposing the tendinous insertion of the triceps muscle and the posterior surface of the elbow joint.

The tendinous sponerosus of the triceps muscle is dissected out at its proximal end and turned downward as a tongue-like flap remaining attached to the olecranon. An incision is next made directly in the midline through the fibers of the triceps muscle down to the humerus, extending from three inches upon the shaft to the reflection of the joint capsule around the articular surfaces.

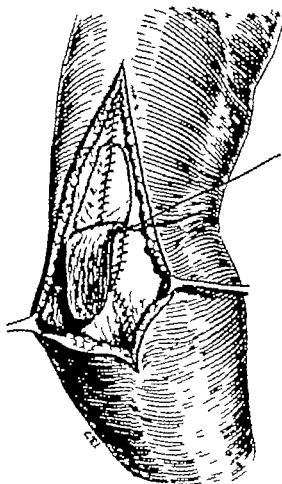

Fig. 236.—Fiber of triceps muscle sutured. Aponeurosis of triceps being sutured.

All the muscular attachments over the lower end of the humerus, both anteriorly and posteriorly are stripped free together with the periosteum. The attachments of the joint capsule around the condyles of the humerus are then separated close to the bone. If dissection is carried close to the bone the ulnar nerve rarely comes into view but may be located and detached from its bed along the groove in the internal condyle and retracted out of danger. Often there is considerable callus formation over the posterior surface of the humerus around the olecranon fossa, from stripping up of the periosteum at the time of the original injury. This callus with the scar tissue in the olecranon fossa is thoroughly removed.

Having completely freed the lower end of the humerus and exposed the capitulum and head of the radius, the forearm is twisted with gentle pressure

over the capitellum causing the head of the radius to glide forward into the normal position. If this is not readily accomplished, the soft tissues should be dissected more widely to obviate the necessity for the use of force and consequent danger of injury to the articular surfaces. After the radius is reduced, the coronoid process may be slipped forward over the trochlea and reduction completed. The joint is then carried through the full range of motion. The periosteum and muscles are closed along the posterior surface of the humerus, and the fascia is sutured over the head of the radius. The aponeurosis of the triceps muscle is sutured into its normal position or at a slightly lower level.

After Treatment.—The arm is immobilized in a right angle posterior splint for seven to ten days, depending upon the amount of operative reaction. The splint is fitted with straps and buckles, and the arm is removed several times a day for the practice of gentle active and passive motion and physical therapy. When a fair range of strong active motion has been re-established the splint may be discarded during the day but should be worn at night for an additional two to three months, to prevent contractures. If the dislocation has been present for a long time the best functional result can be obtained only by continuing the after treatment indefinitely. Children, of course, respond more quickly than adults.

The prognosis is in direct proportion to the time which has intervened between the fresh dislocation and the operation. In children with dislocations of long standing open reduction should always be carried out, as a more normal contour is formed for future reconstruction, even though motion is not secured. In adults with old dislocation an arthroplasty is preferable at the time of reduction since satisfactory function can rarely be restored after a lapse of eight weeks.

Open Reduction of Malunited Fractures of the Ulna With Old Unreduced Dislocation of the Head of the Radius (Monteggia Fracture)

See chapter on Malunited Fractures (p 571)

Open Reduction of Old Unreduced Posterior Radiocarpal Dislocation

For dislocation of only three to four weeks' duration, open reduction may be undertaken provided the cartilaginous surfaces are well preserved.

Technic.—A three-inch longitudinal incision is made over the dorsum of the wrist between the extensor indicis proprius and the extensor pollicis longus tendons. All scar tissue is removed exposing the carpal bones and lower extremity of the radius and ulna. A periosteal elevator is then inserted between the carpus and radius and the bones pried into normal relationship.

After Treatment.—The wrist is placed in dorsiflexion and immobilized in a cock up splint for ten days. At that time passive and active motion are begun and practiced at regular intervals, the splint being retained until active dorsiflexion of at least 150 degrees is possible.

Anterior dislocations may be treated in the same manner through an anterior incision (p 169). In approaching the joint the median nerve should be isolated and retracted.

If the dislocation has been present for several months the soft tissues will have become so contracted that excessive stripping will be necessary before

reduction can be effected further the articular surfaces will have so degenerated that adequate function will not be possible following open reduction. In this event, excision of the scaphoid semilunar and triquetrum may restore 50 per cent or more of normal motion. If the articular surfaces of the wrist are seriously affected however a complete arthroplasty (Chapter XVII) or arthrodesis (Chapter XV) is the procedure of choice

Unreduced Dislocation of Os Magnum With or Without Fracture of the Scaphoid Bone

Neglected cases of this type are usually occasioned by a misinterpretation of the original roentgenograms. In relatively recent injuries an attempt may be made to secure reduction by the methods described for a fresh injury of this type (p 307). Cave notes that if this form of therapy fails, there are two alternatives (1) excision of the semilunar and scaphoid bone, (2) arthrodesis of the wrist. In most instances the latter procedure will be preferable.

Open Reduction or Excision of Old Unreduced Anterior Dislocation of the Semilunar Bone

In dislocation of several weeks' duration, open reduction of the semilunar bone is feasible but may be followed by Kienboeck's disease. Excision is regarded by some authors as more suitable than reduction and when there is some question as to whether excision or reduction is advisable, should be given preference. Excision may be accomplished with little difficulty through the anterior approach described below.

Technic.—An incision three inches in length is made over the anterior aspect of the wrist exposing the palmaris longus tendon and the median nerve. Dissection is carried down lateral to these structures between the flexor sublimis and profundus digitorum tendons. The semilunar bone usually is found just distal to the pronator quadratus muscle. Fibrous tissue between the scaphoid and cuneiform bones should be removed and all adhesions detached from the semilunar bone. With a small skid the bone is slipped into this space as the hand is brought from extreme extension to extreme flexion or the bone may be removed.

After Treatment.—Following open reduction, the wrist is maintained in acute flexion to prevent recurrence of the dislocation. If the semilunar bone has been excised the wrist is immobilized in dorsiflexion. In either event, passive and active exercises are begun at the end of fourteen days. Motion must be instituted cautiously after open reduction. The splint is discarded when a fair degree of dorsiflexion is restored.

Open Reduction of Old Unreduced Carpometacarpal Dislocation

Shorbe states that old dislocations of these joints are serious problems and reduction should be attempted only after due consideration. Only the appearance of the hand is improved. Function usually is satisfactory prior to operation and may even be diminished subsequently.

One or all of the carpometacarpal joints may be dislocated that of the thumb being most subject to injury and most disabling. The displacement as a rule, is posterior. (See Recurrent Dislocation p 326 and Malunited Bennett's Fracture, p 599.)

Fig 317.—A Old posterior dislocation of carpus with semilunar bone in normal position. B Satisfactorily functioning wrist after open reduction and resection of semilunar bone and portion of scaphoid.

Technic.—A longitudinal incision is made over the dorsal prominence of the dislocated metacarpal bone the extensor tendons are retracted, and the scar tissue is excised from around the base of the bone. If the dislocation is



Fig. 212.—A Old anterior dislocation of semilunar bone. B After removal of semilunar bone.

of relatively short duration, the bone may be levered back into position by a periosteal elevator. If reduction cannot be accomplished, a sufficient amount of the bases of the metacarpal and carpal bones is excised to allow reduction. In the

event the reduction is unstable the joint surfaces are fixed by the insertion of a small Kirschner wire through the carpus across the joint surface and into the base of the metacarpal bone, engaging the anterior cortex. The end of the wire should be allowed to extend subcutaneously to facilitate its removal after four to six weeks.

After Treatment.—The hand is immobilized on an anterior plaster molded splint extending from just proximal to the metacarpal head to well up on the forearm. The wrist is held in a neutral position. Four weeks of immobilization is usually adequate.

Since changes in the articular cartilage are so extensive that restoration of normal and painless motion is impossible, the joint is allowed to fuse. Satisfactory compensatory motion is usually obtained in the other joints.

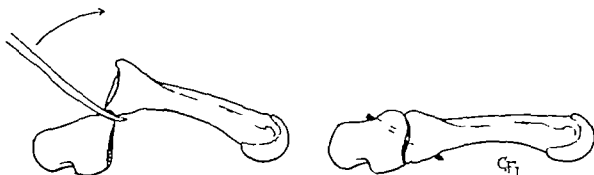

FIG. 220.—Open reduction of carpometacarpal dislocation. Fixation maintained by interosseous pin passed across joint.

RELAXED DISLOCATIONS

This term describes a type of dislocation which is easily reduced but cannot ordinarily be maintained satisfactorily by external fixation. The joints in which this condition occurs are distal and proximal tibiofibular, sternoclavicular, acromioclavicular and proximal and distal radio-ulnar. The normal anatomy permits a constant state of dislocation or subluxation if the ligaments are stretched or torn.

Dislocation of the Distal Tibiofibular Joint

Dislocation of the distal tibiofibular joint usually is accompanied by a fracture of the internal malleolus. Occasionally, however, a complete separation of the distal tibiofibular joint is associated with a rupture of the deltoid or internal lateral ligament of the ankle joint. In the majority of cases, conservative treatment is adequate. If on the contrary, check up roentgenograms at the end of a week or ten days still show separation of the two bones, operative interference is justified, otherwise the ankle joint will be unstable and a traumatic arthritis will ensue from widening of the ankle mortise.

Technic.—A two-inch incision is made parallel to the anterior border of the lower end of the fibula. Through this incision, the distal tibiofibular joint may be exposed with a minimum of dissection. The dislocation is reduced by pressure on the lateral aspect of the fibula. No attempt is made to reanesthetize or reattach the ligaments. With the joint in dorsiflexion and without disturbance of the tibiofibular articulation, a stainless steel screw is then

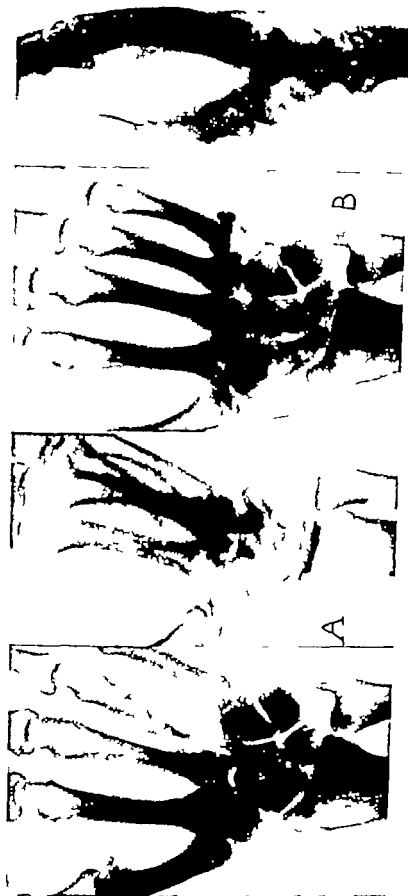

FIG. 240—A Unreduced dislocation of fourth carpometacarpal joint. B After reduction and fixation by screw

inserted transversely across the joint from the fibula into the tibia. If the foot is held in equinus at this time the narrowest portion of the astragalus will be in the ankle mortise; thus, when the foot is later dorsiflexed, the wide portion of the astragalus will be wedged between the malleoli preventing complete dorsiflexion. Roentgenograms should be made in the operating room to determine whether the normal ankle mortise has been restored and the screw is in proper position.

After Treatment.—The foot is immobilized for a period of three weeks, a walking cast is then applied and worn for a period of four weeks. The stainless steel screw should be removed from the ankle at the end of eight weeks, since the screw is subcutaneous, this is a relatively simple procedure. Normally, little motion is present in the tibiofibular joint. If possible, this motion should be preserved in order to provide elasticity to the joint on abduction or external rotation strains of the ankle mortise. If the patient should later develop a painful arthritis of the distal tibiofibular joint, one may resort to fusion.

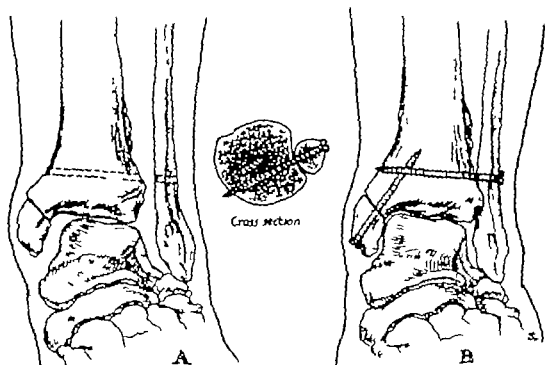

FIG. 281.—Dislocation of distal tibiofibular articulation with fracture of internal malleolus. *B*, Internal malleolus and tibiofibular joint fixed in position by screws. Cross section shows proper angles and relations of screws.

Dislocation of the Proximal Tibiofibular Articulation

In old dislocations of this joint, function may be unimpaired. No treatment is indicated unless there is a strain upon the knee joint, pain and tenderness from frequent injury of the prominent head of the fibula, or symptoms of pressure on the peroneal nerve. Treatment consists of open reduction and arthrodesis of the joint to maintain the normal position of the tibia and fibula.

Technic.—The superior tibiofibular articulation is exposed through a three inch longitudinal incision just medial to the head of the fibula. The peroneal nerve is isolated. The articular surfaces are denuded and the head of the fibula forced into approximation with the denuded area on the tibia. Internal fixation is seldom necessary, as the head generally remains in close

apposition with the tibia. If this position cannot be satisfactorily maintained however, a rustless steel nail or screw may be inserted.

After Treatment.—(See p 291)

Dislocation of the Sternoclavicular Joint

With ordinary usage, dislocation of the sternoclavicular joint is not particularly disabling. The proximal end of the clavicle frequently is displaced downward and forward overlapping the first rib to some extent, and becomes relatively well fixed in this position. If however the end of the clavicle is sufficiently unstable to luxate in and out of its position with movements of the shoulder girdle, reconstruction procedures may be advisable. This is particularly true for patients in certain occupations and for athletes. The latter are disabled especially on throwing motions.

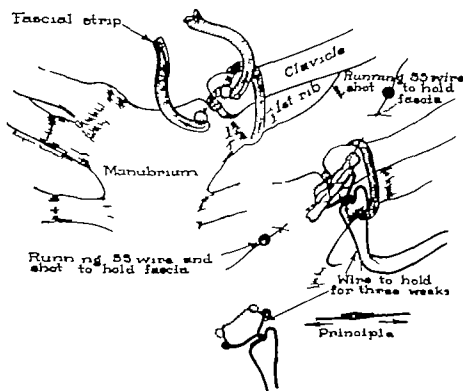

Fig. 62.—Bunnell operation for dislocation of sternoclavicular joint. Fascial repair is reinforced by a kinked, removable stainless steel wire fastened outside the skin with two shot. After healing of fascia is complete (three weeks) kink is released by pulling on each end, and wire is removed. (From Bunnell, R. *Surgery of the Hand*, Philadelphia, 1944 J. B. Lippincott Co.)

In 1924 Allen described a repair of the sternoclavicular articulation wherein stabilization was accomplished by means of a fascial loop. The fascia was passed vertically through a hole drilled in the proximal end of the clavicle, thence through a hole drilled in the second rib. The J. S. Speed technique, described below is a modification of the Allen operation.

Lowman and Bankart have also developed methods of repair of sternoclavicular dislocation. The Lowman procedure embodies the creation of a ligamentum teres across the sternoclavicular joint and reinforcement of the capsular structures. This, however has technical disadvantages. It is assumed that a hole can be drilled across the sternal end of the articulation and that the

roof of this tunnel will still be sufficiently strong to provide firm fixation. We have not found this to be true. The anterior wall of the sternum is relatively thin and fragile and little strength remains in the roof of the tunnel following the drilling of a large hole.

In the Bankart procedure an osteoperiosteal flap is turned down from both sides of the joint. Two holes are drilled in an anteroposterior direction through the posterior portion of the sternum and clavicle. Through these holes a fascial strip is looped in a modified mattress suture arrangement. The osteoperiosteal flaps are then sutured in place. This method does not provide firm fixation.

Bunnell has described a technic wherein a continuous strip of fascia is utilized to loop the joint as well as to form a loop around the clavicle and the first rib. The loop is reinforced by removable stainless steel wire to provide rigid fixation while the fascia heals.

All of the operations for recurrent dislocation of the sternoclavicular joint are rather involved and difficult. Because of the important structures which lie in the immediate vicinity of the operative field, the technic must be meticulous and slow. One will best avoid trouble in the region of the sternoclavicular joint by dissecting close to the bone. Holes drilled through bone in this region should be placed so that the point of entrance and exit may be visualized.

Technic (Bunnell)—The clavicle and sternum are exposed through a transverse incision immediately below the sternoclavicular joint. The tissues are dissected back from the clavicle and the manubrium after carefully clearing it subperiosteally to avoid the pleura. A carrier is passed around the first costal cartilage. A hole five millimeters in diameter is drilled anteroposteriorly through the manubrium and clavicle on each side of the sternoclavicular joint and a No. 22 stainless steel wire is threaded through these holes. A strip of fascia lata, twelve inches by one-half inch, is next passed through the hole in the manubrium brought out from behind, carried over the top of the clavicle to the anterior surface of the operative field, thence down under and up from behind the first costal cartilage behind the clavicle. It is looped over the first strand and brought out through the hole drilled in the clavicle. The fascia is then drawn taut, crossed tightly over the front of the joint and fastened together by running suture of No. 30 stainless steel wire. The ends of the latter wire are brought out through the skin and fastened by a suture on each end.

After Treatment.—The loop of adhesive about the elbow is fastened to a belt of adhesive plaster. This is the only immobilization used and should be continued for a period of approximately three weeks. The kinked wire is then removed and graduating exercises and active resumption of the use of the arm are begun.

Technic (J. B. Speed)—Beginning at a point about one-half inch lateral to the midline of the sternum, an incision two and one-half inches in length is made parallel to the lower border of the medial portion of the clavicle. The clavicle is completely denuded of all soft tissue attachments over an area of approximately two inches. A portion of the pectoralis major muscle is next detached and retracted laterally and distally in order to expose the first and second ribs. By subperiosteal dissection preferably with a rib stripper the first rib and rib cartilage are exposed roughly over an area comparable to the denuded area of the clavicle. This step in the procedure must be carried out slowly.

apposition with the tibia. If this position cannot be satisfactorily maintained, however, a rustless steel nail or screw may be inserted.

After Treatment.—(See p 291)

Dislocation of the Sternoclavicular Joint

With ordinary usage dislocation of the sternoclavicular joint is not particularly disabling. The proximal end of the clavicle frequently is displaced downward and forward, overlapping the first rib to some extent, and becomes relatively well fixed in this position. If however the end of the clavicle is sufficiently unstable to luxate in and out of its position with movements of the shoulder girdle, reconstruction procedures may be advisable. This is particularly true for patients in certain occupations and for athletes. The latter are disabled especially on throwing motions.

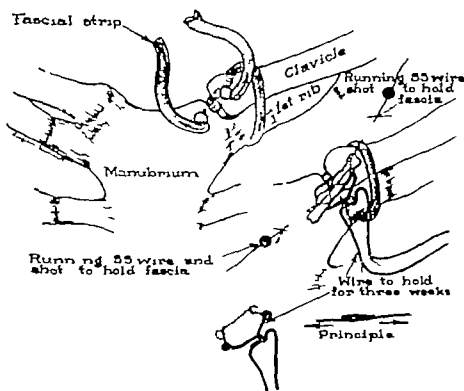

Fig. 4.—Bunnell operation for dislocation of sternoclavicular joint. Fascial repair is reinforced by a kinked, removable stainless steel wire fastened outside the skin with two shot. After healing of fascia is complete (three weeks) kink is released by pulling on each end, and wire is removed. (From Bunnell, S. *Surgery of the Hand*, Philadelphia, 1944 J. B. Lippincott Co.)

In 1924 Allen described a repair of the sternoclavicular articulation wherein stabilization was accomplished by means of a fascial loop. The fascia was passed vertically through a hole drilled in the proximal end of the clavicle, thence through a hole drilled in the second rib. The J. S. Speed technique, described below is a modification of the Allen operation.

Lowman and Bankart have also developed methods of repair of sternoclavicular dislocation. The Lowman procedure embodies the creation of a ligamentum teres across the sternoclavicular joint and reinforcement of the capsular structures. This, however has technical disadvantages. It is assumed that a hole can be drilled across the sternal end of the articulation and that the

roof of this tunnel will still be sufficiently strong to provide firm fixation. We have not found this to be true. The anterior wall of the sternum is relatively thin and fragile, and little strength remains in the roof of the tunnel following the drilling of a large hole.

In the Bankart procedure an osteoperiosteal flap is turned down from both sides of the joint two holes are drilled in an anteroposterior direction through the posterior portion of the sternum and clavicle. Through these holes a fascial strip is looped in a modified mattress suture arrangement. The osteoperiosteal flaps are then sutured in place. This method does not provide firm fixation.

Bunnell has described a technic wherein a continuous strip of fascia is utilized to loop the joint as well as to form a loop around the clavicle and the first rib. The loop is reinforced by removable stainless steel wire to provide rigid fixation while the fascia heals.

All of the operations for recurrent dislocation of the sternoclavicular joint are rather involved and difficult. Because of the important structures which lie in the immediate vicinity of the operative field, the technic must be meticulous and slow. One will best avoid trouble in the region of the sternoclavicular joint by dissecting close to the bone. Holes drilled through bone in this region should be placed so that the point of entrance and exit may be visualized.

Technic (Bunnell)—The clavicle and sternum are exposed through a transverse incision immediately below the sternoclavicular joint. The tissues are dissected back from the clavicle and the manubrium after carefully clearing it subperichondrally to avoid the pleura a carrier is passed around the first costal cartilage. A hole five millimeters in diameter is drilled anteroposteriorly through the manubrium and clavicle on each side of the sternoclavicular joint and a No. 22 stainless steel wire is threaded through these holes. A strip of fascia lata twelve inches by one half inch is next passed through the hole in the manubrium brought out from behind, carried over the top of the clavicle to the anterior surface of the operative field, thence down under and up from behind the first costal cartilage behind the clavicle it is looped over the first strand and brought out through the hole drilled in the clavicle. The fascia is then drawn taut crossed tightly over the front of the joint and fastened together by running stitch of No. 30 stainless steel wire. The ends of the latter wire are brought out through the skin and fastened by a shot on each end.

After Treatment.—The loop of adhesive about the elbow is fastened to a belt of adhesive plaster. This is the only immobilization used and should be continued for a period of approximately three weeks. The kinked wire is then removed and graduating exercises and active resumption of the use of the arm are begun.

Technic (J. S. Speed)—Beginning at a point about one half inch lateral to the midline of the sternum an incision two and one-half inches in length is made parallel to the lower border of the medial portion of the clavicle. The clavicle is completely denuded of all soft tissue attachments over an area of approximately two inches. A portion of the pectoralis major muscle is next detached and retracted laterally and distally in order to expose the first and second ribs. By subperiosteal dissection preferably with a rib stripper the first rib and rib cartilage are exposed roughly over an area comparable to the denuded area of the clavicle. This step in the procedure must be carried out slowly.

and the dissection must be close to the bone. An aneurysm needle is now passed around the first rib and a piece of silk, to which is attached a strip of fascia lata approximately one-half inch wide and eight inches long is threaded through the eye of the aneurysm needle. The loop of fascia is drawn around the rib and, in a similar manner looped around the clavicle at the approximate level of the costoclavicular ligament. The procedure is then repeated to form a double loop of fascia about the clavicle and first rib. The ends of the fascia are then tied together and reinforced with silk sutures. At this stage, the joint will seem fairly secure. For additional stability a second loop is passed around the first rib. A hole is then drilled in a vertical plane through the clavicle being so placed that the site of entrance and exit of the drill may be seen; this should be approximately one-half inch lateral to the medial tip of the clavicle. Finally the end of the second loop of fascia is threaded through the hole in the clavicle and tied on itself.

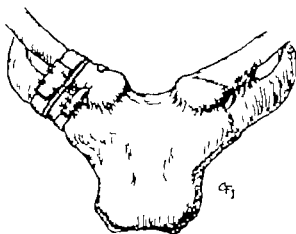

Fig. 283.—Repair of dislocation of sternoclavicular joint (J. H. Speed). Fascia looped through hole drilled in clavicle and around first rib supplemented by double loop of fascia one-inch lateral to joint.

If the proximal end of the clavicle is displaced distally so as to overlap the first rib completely and make its exposure difficult Allen's operation, wherein the clavicle is anchored to the second rib may be employed. The fascial strip is looped through a hole drilled in the clavicle as in the second part of the above procedure. The end of the fascial loop is then passed around the second rib or through a hole drilled in the second rib. There are two disadvantages, however to the Allen operation. The second rib frequently is not sufficiently close to the clavicle in this event a long piece of fascia is required to traverse the distance between the clavicle and the second rib. Being unduly long the fascia may stretch and expand. Further the general plane of this check ligament is more vertical than anteroposterior and the latter is preferable.

After Treatment.—The arm is immobilized in a Velpau dressing for a period of three weeks. Subsequently physical therapy and graduated exercises are instituted.

Excision of the Medial End of the Clavicle

If reconstruction procedures for dislocation fail, excision of the medial end (one to one and one-half inches) of the clavicle provides a satisfactory func-

tional result. With degenerative lesions of the sternoclavicular joint secondary to trauma or inflammation resection is the only practical means of relieving symptoms, arthrodesis is not practicable.

Technic.—The mesial end of the clavicle is exposed subperiosteally through an incision two and one-half inches in length. After freeing its mesial end at the sternoclavicular joint the clavicle is grasped with forceps, lifted upward and cleared of soft tissue investments posteriorly. After resection of the mesial end of the bone the periosteal envelope is reefed and closed, as in Darrach's resection of the ulna (Fig. 431).

After Treatment.—The shoulder girdle is immobilized by a Velpeau dressing for three weeks.



Fig. 264.—Before and after operation for dislocation of sternoclavicular joints.

Dislocation of the Acromioclavicular Joint

Unless the coracoclavicular ligament is severed, upward displacement of the lateral end of the clavicle is slight; thus, symptoms are seldom so severe as to warrant surgical interference. If the dislocation is complete some form of surgical intervention is warranted as conservative measures can be relatively impracticable and their results uncertain. From a study of 41 patients Urist made the following two important diagnostic and prognostic observations: an increase in width of the joint space in an anteroposterior roentgenogram indicates posterior displacement of the clavicle, even though the superior and inferior relationships of the acromion and clavicle are established; that if posterior displacement and abnormal mobility of the clavicle is present three weeks after injury, conservative treatment will probably fail. It was his observation that the chief obstacle to conservative treatment was the interposition of the meniscus, frayed capsular ligaments, or flakes of articular cartilage.

Fundamental requisites for a satisfactory repair of complete dislocation of the acromioclavicular joint are (1) a ligament must be re-established be-

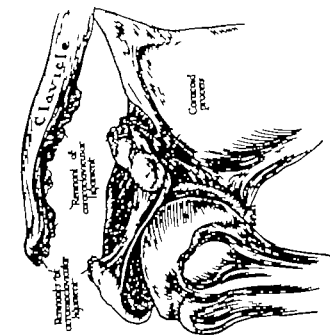

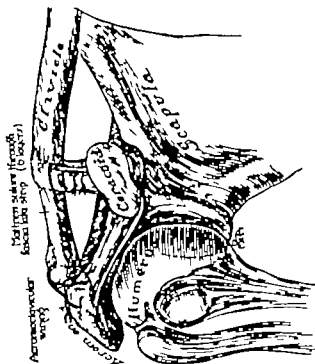

Fig. 206.—A Separation of acromioclavicular joint, with rupture of stabilizing ligaments. B Repair by fascial loop over clavicle and around coracoid process. View across acromioclavicular joint is principal stabilizing factor until ligaments heal. (From Henry M. O., Minnesota Med. 12 431 1929)

serted vertically through the clavicle into the coracoid process. Urist points out that arthrodesis of the acromioclavicular joint is unacceptable since the clavicle rotates on its longitudinal axis during certain motions of the shoulder and arthrodesis interferes with motion above 90 degrees. The same objections are offered to fixation by a lag screw inserted through the clavicle into the coracoid process.

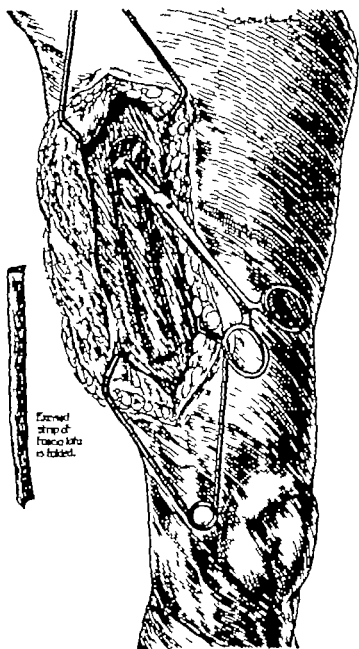

FIG. 167.—Fascial strip for new coracoclavicular ligament obtained from thigh. (From Henry M. O. *Minnesota Med.* 19: 431, 1929.)

We utilize two operative procedures: reconstruction of the ligaments, or excision of the outer end of the clavicle. Henry's operation has been objected to for the reason that it does not reconstruct the capsular ligaments, which apparently are so important. Theoretically this is a valid objection. Practically, however, after reconstruction of the coracoclavicular ligaments, and wiring of

the acromioclavicular joint fibrous tissue forms across this joint, uniting the frayed ends of the acromioclavicular ligaments and capsule. Other than a firm fixation the use of wire instead of fascia across the acromioclavicular joint has another advantage—a bulky structure is not inserted in the tight subacromial space thereby decreasing the amount of residual postoperative stiffness reported by some surgeons. The Henry procedure, we feel is applicable to young athletes, particularly football players. Excision of the outer end of the clavicle is preferred if the dislocation is of more than one month's duration or if the lesion occurs in a middle-aged or elderly individual. Reduction of old dislocations, particularly in manual laborers or athletes, does not relieve pain and a residual arthritis is inevitable. The symptoms from this lesion may be more disabling than from an unreduced dislocation.

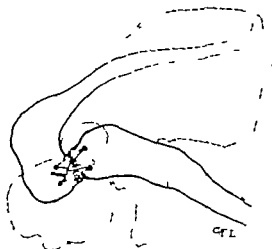

Fig. 265.—Method of placing wire loop across acromioclavicular joint for stable fixation after ligaments heal (4 to 6 weeks) wire should be removed.

Much has been written recently on the portions of the skeleton which are dispensable. While it is true that the clavicle or portions of the clavicle may be dispensed with we need not assume that the clavicle has no function whatever. In fact, after resection of the outer end of the clavicle particularly in young athletes there is little question that some minor degree of disability is present. Urist observed that the cosmetic result is satisfactory but that neither the function nor the appearance can be described as normal. His studies indicate that the clavicle acts as a yard arm (this is contrary to Gurd's contentions) which prevents the shoulder from falling anteriorly and inferiorly on the chest wall while the musculature about the shoulder compensates to a degree for the instability incident to loss of the end of the clavicle. Practically all patients who subject their shoulders to hard, manual labor or prolonged vigorous exercise will note some weakness or easier fatigue as compared with the normal shoulder.

Technic (Henry).—An incision is made over the coracoid process curving upward and laterally along the clavicle and over the acromioclavicular joint. The periosteum is elevated from the clavicle in the approximate region of the coracoid tuberosity and the coracoid process is exposed and stripped of the remnants of the coracoclavicular ligaments. A strip of fascia lata, 2 cm in width and 14 cm in length is removed from the thigh. The fascia is folded upon itself to form a double-thickness ligament (Fig. 266) then passed beneath the bone to the coracoid process and up over the clavicle but beneath the peri-

teum The dislocation having been reduced, the ends of the fascial band are overlapped and held taut while being fastened in place with mattress sutures. The acromioclavicular joint is fixed by a stainless steel wire loop (Fig 268)

After Treatment—Immobilization is maintained for a period of four weeks, and is followed by graduated exercises and physical therapy The stainless steel wire loop is removed ten weeks after operation

Technic (Bunnell)—The acromioclavicular joint, the outer three inches of the clavicle and the coracoid process are exposed by an L-shaped incision with its apex one inch anterolateral to the joint and the long arm extending proximally along the lower border of the clavicle. Three holes, each 5 mm. in diameter are drilled as follows: the first through the tip of the acromion slightly anterior to the center of the joint, the second, through the clavicle lateral and slightly posterior to the center of the joint, and the third, through the clavicle at the outer border of the coracoclavicular ligament. A segment of

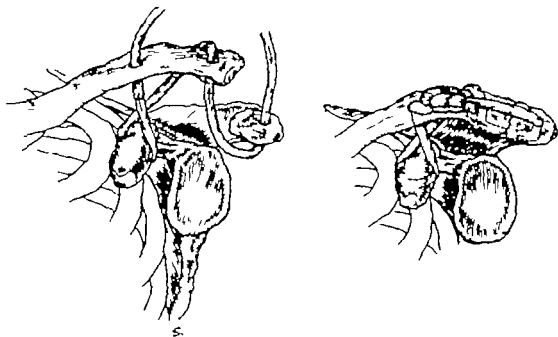

Fig 200.—Bunnell technic of repair of acromioclavicular dislocation. Fascia is reinforced by kinked wires (see Fig 104)

No 22 stainless steel wire is threaded through holes one and two. Another loop encircles the clavicle and coracoid. A strip of fascia lata ten inches long and 1 cm wide is threaded down through the hole in the acromion (No 1) and up through the lateral hole in the clavicle (No 2). The strip is then carried over and behind the clavicle beneath the coracoid process from within outward, and up through the proximal hole (No 3) in the clavicle. The dislocation is then reduced and the position maintained by kinking the wire loops (Fig 104). The ends of the wire are brought out through the skin. The ends of the fascial strip are drawn tightly and sutured in place over the joint with a running removable suture.

After Treatment.—The joint is fixed in a Sayre strapping for one month. The patient is confined to bed during the first two weeks following operation. After removal of the dressing function is cultivated by active and passive exercises. The wire loops that hold the bones in place are removed one month postoperatively.

Excision of the Outer End of the Clavicle

Mumford and Gurd independently and simultaneously arrived at the same conclusions in chronic dislocations of the acromioclavicular joint, function may be improved and convalescence shortened by resection of the outer end of the clavicle loss in continuity in the shaft of the clavicle is still consistent with a stable painless shoulder and a normal range of motion

If the coracoclavicular ligament is intact the end of the clavicle lateral to this ligament is resected if, however the upward displacement of the clavicle is complete, incident to a rupture of the coracoclavicular ligament, the Mumford and Gurd procedure should be combined with a fascial repair of the coracoclavicular ligament

Technic (Mumford and Gurd)—The outer end of the clavicle is exposed through a small curved incision The distal inch or one and one half inches, of the clavicle is freed from all soft tissue attachments by subperiosteal dissection, and with bone-cutting forceps the distal end is removed The cartilaginous surface of the acromion is left undisturbed The raw surface on the end of the clavicle is covered by reefing and suture of the periosteal envelope and soft tissues over its end

After Treatment.—The shoulder is immobilized by a Velpeau dressing for a period of one week Active use is then encouraged. Under ordinary conditions, a return of full function may be expected within four weeks.

Unreduced Anterior Dislocation of the Head of the Radius

Old dislocations of the head of the radius occasionally are compatible with a moderate degree of function of the elbow although the joint is weak and the carrying angle of the elbow is increased. Further, adhesions form about the displaced head scar tissue may be present between the head of the radius and the articular surface of the ulna and the head may become elongated making reduction impossible This condition is observed in adults following dislocations which have occurred in childhood If these changes are of a minor degree reduction is accomplished and the orbicular ligament reconstructed as described for acute dislocation of this joint (p 303)

Excision of the head of the radius is preferable if the displacement cannot be satisfactorily corrected (p 494) After excision, attachment of the upper extremity of the shaft of the radius to the ulna by transplants of fascia lata may be necessary These operations never adversely affect the strength or function of the arm and usually increase its usefulness.

Dislocations of the Distal Radio-Ulnar Joint

Milch notes that prominence of the ulnar head, associated with weakness of the grip and weakness of the wrist pain or tenderness over the distal radio-ulnar joint, or a clicking sensation in this region on rotation of the forearm may be caused by a number of factors

- 1 Injury to the triangular fibrocartilage
- 2 Injury to the ulnar collateral ligament
- 3 Rupture of the radio-ulnar ligaments
- 4 Axial deviation of either of the forearm bones
- 5 Disproportion in length of the forearm bones
- 6 Enlargement or disease of the head of the ulna

Indiscriminate resection of the distal end of the ulna for derangement of the wrist does not take into account the various etiologic factors that may produce this condition, nor the importance of the ulnar head. Milch stresses that the ulnar head should be spared, when possible and attention directed toward the repair or reconstruction of the primary lesion. To undertake repair of the soft tissues alone, however without correction of axial deviation or disproportions in length of the forearm bone, would be misplacing Milch's emphasis upon the multiple factors which may be responsible for dorsal prominence of the distal end of the ulna (see malunited Colles' fracture, Madelung's deformity, cessation of growth of the distal radial epiphysis, atrophic arthritis of the wrist).

Milch describes the repair utilized in one case wherein the ulnar collateral ligament and the triangular fibrocartilage were apparently involved. Repair consisted of suture of a fractured styloid and a torn triangular cartilage to the ulna.

In addition to the above described injury Milch states that the inferior radio-ulnar ligament may also be ruptured. Disabilities from this source are somewhat similar to those mentioned above, although the roentgenograms usually disclose diastasis of the distal radio-ulnar joint with normal length of the bone. This, he states, is a pathognomonic sign and is an indication for repair of the radio-ulnar ligament. Fascial loop operations are designed to accomplish this purpose. In 1926 Milch described a technic of fascial repair which was later modified by Eliason and Lowman. Milch emphasizes the fact that the fascial loop operations are designed only to reconstruct abnormal ligament structures, and cannot be successful unless normal bony relationships are previously established.

Primary repair of the ligaments about the radio-ulnar joint is indicated in few cases, and reconstruction of the ligaments (p. 592) in even fewer. Rupture of these ligaments without an associated fracture is ordinarily dismissed as of sprain of no consequence. Unless fractures are visualized in the roentgenograms, inadequate immobilization is usually employed. If the ligaments of the wrist do not heal properly this is seldom discovered before the elapse of six weeks; by this time, arthritic change will generally be sufficiently marked and the degeneration of the articular cartilages so far advanced that re-establishment of the normal radio-ulnar relationships would not be particularly desirable. The pain and disability attendant upon the traumatic arthritis would exceed that produced by a resection of the distal end of the ulna. Only rarely therefore, is reconstruction of the ligaments advisable.

PATHOLOGIC DISLOCATIONS

The term pathologic dislocation is applied to all dislocations wherein trauma is not the primary factor. [Congenital and paralytic dislocations (Chs. XXV and XXII) are not herein considered as pathologic dislocations.] A variety of affections may be the cause.

1 Stretching of the capsule and ligaments by exudates associated with pyogenic arthritis.

2 Destruction of articular surfaces from neoplasms, osteomyelitis, tuberculosis, or trophic arthropathies (Charcot joints).

The reader will find a concise presentation of procedures applicable to pathologic dislocation under Acute Infectious Arthritis of the Hip (p 212), which is one of the more common offenders

References

- Adams, J. C.: Review of 180 Cases of Recurrent Dislocation of the Shoulder, *J Bone & Joint Surg* 30-B 26 1918
- Adams, John D.: Displacement of the Semilunar Carpal Bone. An Analysis of 12 Cases, *J Bone & Joint Surg* 7 665 1915
- Allbee Fred H.: The Bone Graft Wedge in the Treatment of Habitual Dislocations of the Patella. *M Rec.* 68 917, 191
- Allen W.: Living Suture Graft in Repair of Fractures and Dislocations. *Arch Surg* 16 100, 1918
- Anderson, R. L.: Dislocations of the Knee. Report of Four Cases, *Arch. Surg* 46 598 1917
- Ashhurst A. I. C.: Recurrent Unilateral Subluxation of the Mandible. Excision of the Interarticular Cartilage in Cases of Snapping Jaw. *Ann Surg* 73 712 1921
- von Baeyer H.: Transection of Tendons. Forty-Ninth Report of Progress in Orthopedic Surgery. p. 1. (Abst from *Zentralbl. f. Chir* 58 3140 1932.)
- Bankart A. S. B.: An Operation for Recurrent Dislocation (Subluxation) of the Sternoclavicular Joint. *Brit J Surg* 20 340 1938
- The Pathology and Treatment of Recurrent Dislocation of the Shoulder-Joint, *Brit. J Surg* 20 23 1933.
- Bankart A. S. B.: The Pathology and Treatment of Recurrent Dislocation of the Shoulder Joint. *Brit J Surg* 20 23 1933
- Banks S. W.: Aseptic Necrosis of the Femoral Head Following Traumatic Dislocation of the Hip. A Report of Nine Cases. *J Bone & Joint Surg* 23 783 1941
- Bennett G. L.: Old Dislocations of the Shoulder. *J Bone & Joint Surg* 18 504 1936
- Bloom F. A.: Wire Fixation in Acromioclavicular Dislocation. *J Bone & Joint Surg* 27 273 1945.
- Bost Frederick C., and Inman Verne T.: The Pathological Changes in Recurrent Dislocation of the Shoulder. A Report of Bankart's Operative Procedure, *J Bone, Joint Surg* 24 505 1942.
- Boxworth, Boardman M.: Acromioclavicular Separation; New Method of Repair, *Surg., Gynec. & Obst.* 73 866, 1941
- Brackett, E. G.: Operation for Habitual Dislocation of the Patella. Third Report of Progress in Orth. Surg., p. 25, and Ninth Report of Progress in Orth Surg., p. 18
- Bunnell Sterling: Fascial Graft for Dislocation of Acromioclavicular Joint. *Surg Gynec Obst* 46 563 1928
- Bunnell Sterling: Surgery of the Hand. Philadelphia 1944 J. B. Lippincott Co.
- Burman M. S.: Subluxation of the Head of the Fibula. *Am J Surg* 11 108 1931
- Campbell, Willis C.: A Textbook of Orthopedic Surgery. Philadelphia, 1930 W. B. Saunders Co.
- Dean Lewis Practice of Surgery Vol. 3 Chap. 3 Hagerstown 1927 W. F. Prior Co., Inc.
- : Perineal Dislocation of the Hip. *J. A. M. A.* 78 1115 1922.
- : Posterior Dislocation of the Hip Joint With Fracture of the Acetabulum, *J Bone & Joint Surg* 18 842, 1936.
- Campbell, W. C., and Smith, H.: Dean Lewis Practice of Surgery Hagerstown, Md., 1940 W. F. Prior Co., Inc.
- Cave, E. F.: Retrolunar Dislocation of the Capitulum With Fracture or Subluxation of the Navicular Bone, *J Bone & Joint Surg.* 23 830, 1941
- Cave E. F. and Rowe, C. R.: Capsular Repair for Recurrent Dislocation of Shoulder. Pathologic Findings and Operative Technique, *S. Clin. North America* 27 1289, 1947
- Chairmont, P.: Ueber neue Operationsmethoden bei habitueller Schulterluxation, *Wien klin. Wchnschr* 30 1507 1917
- Conwell, H. E.: Dislocations of the Knee Joint, *Am. J Surg.* 43 492, 1939
- Conwell, H. E., and Alldredge R. H.: Dislocations of the Knee Joint, *J. A. M. A.* 106 1232 1936.
- Cotton, F. J.: Dislocations and Joint Fractures, Philadelphia 1910 W. B. Saunders Co., p. 534
- Cox, F. J.: Anterior Dislocation of the Distal Extremity of the Ulna, Report of Case. *Surgery* 12 41, 1942
- Cubbins, Wm. H., Callahan, J. J., and Scuderi, C. S.: The Reduction of Old or Irreducible Dislocations of the Shoulder Joint. *Surg. Gynec. Obst.* 58 129 1934
- Darrach, W.: Anterior Dislocation of the Head of the Ulna. *Ann. Surg.* 56 806 1912
- Darrach, W.: Habitual Forward Dislocation of the Head of the Ulna. *Ann. Surg* 57 928 1913.
- Davis, Carl B.: Recurrent Dislocation of the Patella, *S. Clin. Chicago* 3 291 1919

- Davis, Geo. G: Treatment of Dislocated Semilunar Carpal Bones, Surg. Gynec. Obst. 37 225 1923.
- Dessaint, J J Sur l adaptation fonctionnelle dans les luxations anclennes antéro-interne de l'épaule Rev d orthop 15 508, 1928.
- Dollinger, J The Reposition of Inveterate Traumatic Luxation of the Hip-Joint, Ann. Surg. 55 176 1914
- Downing F Harold A Simplification of Bankart's Capsulorrhaphy for Recurrent Dislocation of the Shoulder J Bone & Joint Surg 28 230, 1948.
- Eden R. T Operative Treatment of Habitual Dislocation of the Shoulder Zentralbl. f. Chir 47 1002, 1920
- Gallie, W E., and LeMesurier A. B: Habitual Dislocation of the Patella, J Bone & Joint Surg. 6 575 1924
- Goldthwait, Joel E: Permanent Dislocation of the Patella, Ann Surg. 29 62, 1890
- Slipping or Recurrent Dislocation of the Patella. With the Report of Eleven Cases, Boston M. & S. J 150 169 1904
- Gosman, Joseph A. Recurrent Dislocation of the Ulna at the Elbow J Bone & Joint Surg 25 448, 1943
- Gurd, F B: The Treatment of Complete Dislocation of the Outer End of the Clavicle, Ann. Surg. 113 1094, 1941
- Hart, Vernon L. Fracture-Dislocation of the Hip J Bone & Joint Surg. 24 458, 1942.
- Hanser Emil D W Total Tendon Transplant for Slipping Patella. New Operation for Recurrent Dislocation of the Patella Surg. Gynec. Obst. 66 199 1938.
- Henderson, Melvin S. Habitual Dislocation of the Shoulder J. A. M. A. 85 1633 1930.
- Results Following Tenosuspension Operations for Habitual Dislocation of the Shoulder J Bone & Joint Surg 17 918 1935
- Tenosuspension for Habitual Dislocation of the Shoulder Surg. Gynec. Obst. 43 18 1946.
- Henderson, M. S. Tenosuspension Operation for Recurrent or Habitual Dislocation of the Shoulder, S. Clin North America 23 997 1943.
- Henry A. K., and Bayumi, M Fracture of the Femur With Luxation of the Ipsilateral Hip Brit. J Surg 22 204 1934.
- Henry M. O Acromio-Clavicular Dislocations, Minnesota Med. 12 431 1929
- Hindenach, J C. R.: Recurrent Posterior Dislocation of the Shoulder J Bone & Joint Surg 29 582, 1947
- Hobart, M. H. Recurrent Dislocation of the Shoulder, Am. J Surg 43 279 1939
- Hobart, M. H., and Garrison M. Open Reduction of Old Dislocation of the Head of the Humerus: Importance of Complete Mobilization of the Head J Bone & Joint Surg 17 199 1935.
- Hofmann K.: Surgery of Habitual Shoulder Luxation, Zentralbl. f. Chir 51 388, 1924
- Jones, Sir Robert, and Lovett, Robert W Orthopedic Surgery New York, 1924, Wm. Wood & Co
- Kapel O The Operative Treatment of Recurrent and Chronic Dislocation of the Patella With Especial Reference to the Operations of Kroggius and Goldthwait Acta chir Scandinav 77 201 1935
- Key John Albert, and Conwell, H. Earle The Management of Fractures Dislocations and Sprains, ed 3 St. Louis, 1942, The C. V. Mosby Co.
- King Don, and Richards, Victor Fracture-Dislocations of the Hip Joint J Bone & Joint Surg 23 533 1941
- Kroggius, A. Zur operative Behandlung der habituellen Luxation der Kniegelenke, Zentralbl. f. Chir 31 234 1904
- Lovine, Max A. A Treatment of Central Fractures of the Acetabulum, J Bone & Joint Surg 25 903 1943
- Lowman C. L.: The Use of Fascia Lata in the Repair of Disability at the Wrist J Bone & Joint Surg 12 400 1930.
- Lowman, C. L. Operative Correction of Old Sternoclavicular Dislocation J Bone & Joint Surg. 10 740, 1928
- MacAusland W R Perilunar Dislocation of the Carpal Bone and Dislocation of the Lunate Bone, Surg., Gynec. & Obst. 78 236 1944.
- MacAusland, W R. Recurrent Dislocation of the Shoulder Surg. Gynec. Obst. 38 739 1924
- MacAusland, W R and Sargent, A. F Recurrent Dislocation of the Patella, Surg. Gynec. Obst. 35 35, 1922
- Mahorne, H. R. and Mead, W H. Operation for Dislocated Semilunar Bone of the Wrist, Surgery 5 249 1939
- May H. Nicola Operation for Posterior Subacromial Dislocation of the Humerus, J Bone & Joint Surg 25 78, 1943
- Mayer Leo Recurrent Dislocation of the Jaw J Bone & Joint Surg 15 889 1933.
- McBride, Earl D Dislocation of the Semilunar Bone, Arch. Surg 14 684, 1927
- McCarroll, H. R. and Schwartzmann John R. Lateral Dislocation of the Patella, Correction by Simultaneous Transplantation of the Tibial Tubercle and Semitendinosus Tendon. J Bone & Joint Surg 27 446 1945.

- McWhorter G. L.: Old Posterior Dislocation of the Shoulder with Complete Disability. Reduction by Author a Posterior Shoulder Incision. *Technic of Applying Shoulder Splint*, R. Clin North America 12 1939 1932.
- Meyerding H. W.: The Treatment of Acromioclavicular Dislocation. *R. Clin North America* 17 1189 1931.
- Milch, Henry: Bilateral Recurrent Dislocation of the Ulna at the Elbow, *J Bone & Joint Surg.* 18 777, 1936.
- Milch, H.: Cast Resection of the Ulna for Malunited Colles' Fracture. *J Bone & Joint Surg.* 23 311, 1911.
- Milch, H.: Dislocation of the Inferior End of the Ulna. Suggestions for New Operative Procedure. *Am. J Surg.* 1 141, 1908.
- Milch, H.: So-Called Dislocation of the Lower End of the Ulna, *Ann. Surg.* 116 282, 1942.
- Milch, Henry: Recurrent Dislocation of the Thumb. Capsulorrhaphy. *Am. J Surg.* 8 237 1929.
- Miltner Leo J., and Wan F. J.: Old Traumatic Dislocation of the Hip, *Surg., Gynec. Obst.* 56 84 1933.
- Mitchell Jos. I.: Dislocation of the Knee, *J Bone & Joint Surg.* 12 610 1930.
- : Total Dislocation of the Astragalus. *J Bone & Joint Surg.* 18 212, 1936.
- Moroney, P. B.: A Technic of Drilling the Glenoid in Bankart's Operation for Recurrent Dislocation of the Shoulder, *Brit. M. J.* 2 322 1945.
- Morris, J. H.: Chronic Recurring Temporomaxillary Subluxation, *Surg. Gynec. Obst.* 50 483, 1930.
- Mumford, E. B.: Acromioclavicular Dislocation, A New Operative Treatment, *J Bone & Joint Surg.* 23 90 1941.
- Murray Gordon: Fixation of Dislocations of the Acromioclavicular Joints and Rupture of Coracoclavicular Ligaments, *Canad. M. A. J.* 43 270, 1940.
- Nicola T.: Personal communication, 1948.
- Nicola, Tonick: Recurrent Anterior Dislocation of the Shoulder, *J Bone & Joint Surg.* 11 128, 1929.
- : Recurrent Dislocation of the Shoulder. *J Bone & Joint Surg.* 16 663 1924.
- Osmond-Clarke H.: Dislocation of the Knee-Joint With Capsular Interposition. *Proc. Roy Soc. Med.* 35 139 1941.
- Osmond-Clarke, H.: Habitual Dislocation of the Shoulder. *J Bone & Joint Surg.* 30-B 19 1945.
- Parker Chas. A.: Congenital Dislocation of the Patella, *R. Clin Chicago* 4 359 1920.
- Phemister Dallas B.: The Treatment of Dislocation of the Acromioclavicular Joint by Open Reduction and Threaded Wire Fixation. *J Bone & Joint Surg.* 24 165, 1942.
- Platt, H.: Traction Lesions of the External Popliteal Nerve. *Lancet* 2 612, 1940.
- Platt H.: On the Peripheral Nerve Complications of Certain Fractures, *J Bone & Joint Surg.* 10 403, 1928.
- Potts, F. N., and Obetz, B. E.: Aseptic Necrosis of Head of Femur Following Traumatic Dislocation, *J Bone & Joint Surg.* 21 101, 1939.
- Pringle, J. H.: Displacement of the Mandibular Meniscus and Its Treatment, *Brit. J Surg.* 6 385 1918 19.
- Putti, V.: The Treatment of Central Luxation of the Femur. *Internat. Abst. Surg.* 46 184 1928. (Abstracted from *Chir. d. org. di movimento* 11 630 1927.)
- Reichenheim, P. P.: Transplantation of the Biceps Tendon as a Treatment for Recurrent Dislocation of the Elbow. *Brit. J Surg.* 35 201 1947.
- Reiss, George L.: An Instrument for Use in the Bankart Operation for Recurrent Dislocation of the Shoulder. *J Bone & Joint Surg.* 29 812, 1947.
- Rieh, E. A.: The Check Ligament Operation for Recurrent Dislocation of the Shoulder, *Northwest Med.* 16 114 1917.
- Ritter Henry H.: Dislocation of the Knee Joint. With Report of a Case, *J Bone & Joint Surg.* 14 391 1932.
- Roberts, P. W.: An Operation for Recurrent Dislocation of the Shoulder. *J Bone & Joint Surg.* 15 233 1933.
- Roberts, R. M.: Acromio-Clavicular Dislocation. *Am. J Surg.* 23 322 1934.
- Robertson G.: A Method of Treatment for Habitual Dislocation (Congenital) of the Patellae, *Surg. Gynec. Obst.* 14 378 1912.
- Robertson, Ross, and Stark, W. J.: Dislocation and Treatment of Recurrent Dislocation of the Shoulder. *J Bone & Joint Surg.* 29 97 1917.
- Reig Beth, and Rhein, Albert: Irreducible Buttonhole Dislocations of the Finger. *J Bone & Joint Surg.* 22 438, 1940.
- Rhorbe, Howard B.: Carpometacarpal Dislocations. Report of a Case. *J Bone & Joint Surg.* 20 454 1938.
- Shoem, Donald R.: Malunion of the Articulation of the Greater Multangular and the First Metacarpal, *J Bone & Joint Surg.* 25 626 1943.
- Smith, Hugh: Subacromial Dislocation. *J Bone & Joint Surg.* 19 213 1937.
- Speed, J. B.: An Operation for Unreduced Posterior Dislocation of the Elbow. *Southern M. J.* 18 193 1905.

- Speed, Kellogg: Recurrent Anterior Dislocation of the Shoulder Operative Cure by a Bone Graft, *Surg. Gynec. Obst.* 44 468 1927
- Stanger, J. Kenneth: Fracture-Dislocation of the Thoracolumbar Spine, With Special Reference to Reduction by Open and Closed Operations, *J. Bone & Joint Surg.* 29 107 1947
- Stuck, W. G., and Hiney, J. J.: Experimentally Increased Blood Supply to the Head and Neck of the Femur, *Surg. Gynec. Obst.* 78 160 1944.
- Stuck, W. G., and Vaughan, W. H.: The Prevention of Disability After Traumatic Dislocation of the Hip, To be published. (Presented before the Southern Surgical Association, Hollywood, Florida, December 10 1947)
- Thomas, T. Turner: Habitual or Recurrent Dislocation of the Shoulder; Forty Four Shoulders Operated on in Forty Two Patients, *Surg. Gynec. Obst.* 32 291 1921
- Urist, Marshall R.: Complete Dislocations of the Acromioclavicular Joint. The Nature of the Traumatic Lesion and Effective Methods of Treatment With an Analysis of Forty-One Cases, *J. Bone & Joint Surg.* 28 813 1946.
- Venable, Charles S., and Stuck, W. G.: The Muscle-Flap Transplant for the Relief of Painful Monarticular Arthritis (Aseptic Necrosis) of the Hip, *Ann. Surg.* 123 641 1946.
- Vere-Hodge, N.: Coraco-Clavicular Fixation by Screw, recorded in *Fractures and Joint Injuries* Sir Reginald Watson-Jones, Baltimore 1946 The Williams & Wilkins Co.
- Watkins, Jas. T.: An Operation for the Relief of Acromio-Clavicular Luxations, *J. Bone & Joint Surg.* 7 700 1925.
- : Obturator Dislocations, *J. Bone & Joint Surg.* 5 243 1923
- Watson-Jones, Sir Reginald: *Fractures and Joint Injuries*, Baltimore, 1946, The Williams & Wilkins Co.
- Wittberger, B. R., Mitchell, O. L., and Hedrick, D. W.: Fracture of the Femoral Shaft Complicated by Hip Dislocation. A Method of Treatment *J. Bone & Joint Surg.* 30-A 225 1948.

CHAPTER VIII

FRACTURES

The indiscriminate practice of open reduction and internal fixation without proper indications is a violation of well understood physiologic principles in the treatment of fractures. The majority of fractures may be reduced by closed measures, surgery should never be recommended unless definitely warranted. The advantages to be gained by open reduction must outweigh those of closed methods. Extraneous considerations such as the financial condition of the patient, must not be allowed to influence sound scientific judgment. All factors must be weighed at their true value if one is to arrive at the proper treatment for any individual case.

Developments in metallurgy surgical technic and antibiotic therapy within the past fifteen years have made open reduction with internal fixation the most practicable solution to many previously difficult or unsolved fractures. Progress in open methods has not simplified this general picture. Now that a wide variety of treatment is available, indications and contraindications must be more definite and detailed. In many cases, the open method is now the conservative method.

The early overenthusiastic uses and applications of open reduction and internal fixation reflected considerable discredit upon the procedure. Published data of the end results of this form of treatment are now ample however to permit a definite estimate of its true value. In succeeding pages, we shall try to be as definite as possible in outlining the indications for various procedures, and endeavor not to present open methods with prejudice.

Principles of Treatment of Fractures by Open Methods.—A knowledge of the anatomic and physiologic factors involved in the healing of a fracture is a necessary requisite to treatment. Such knowledge assumes special significance in open methods of treatment. Even with due regard for atraumatic technic there is some disturbance of the healing process and injury of the periosteum and soft structures through which the fragments receive their blood supply. Although removal of the periosteum with its accompanying circulation may be restricted to a minimum a commensurate area of necrosis in the ends of the fragments often ensues. Before healing is complete the circulation must be restored in the avascular area above and below the fracture, and osseous regeneration of the necrotic portion must be fairly well established. In regions wherein union of a fracture is notoriously slow one might better be content in some cases, with partial end-to-end engagement and preservation of the circulation rather than sacrifice or interfere with healing by open restoration of perfect anatomic contour.

In contemplating the ultimate outcome of the treatment of any fracture the following considerations must be constantly kept in mind. (1) the primary object of the treatment of a fracture is to secure union. Function of the adjacent soft parts and joints is predicated upon union. (2) Functional results are non-

portionate to the alignment and position of the bones after healing is complete. A certain amount of variation from the normal anatomy is compatible with good function or even normal function. The limit of error decreases, however, in fractures that involve joint surfaces, or are near to joints. (3) mobilization of soft parts or adjacent joints is a requisite for early return of function of the entire extremity. Any method of treatment for fractures must be weighed in the light of these three considerations, with emphasis on the one or all three factors, however, are of paramount importance in determining the final results. In certain cases, a fourth factor must be considered, namely, maintenance or re-establishment of the local circulation, as in fracture of scaphoid bone or neck of the femur.

By ordinary methods, immobilization of the fracture is not compatible with early mobilization of the soft parts and adjacent joints. It is difficult to achieve these two requisites simultaneously. In selected cases, however, intramedullary fixation may be the solution to this difficulty.

Indications for Open Reduction.—To assume that one who is not well versed in the treatment of fractures by conservative means can readily adapt himself to operative measures is a fallacy. To assume that the open method is an alternative to closed treatment and, perhaps, an easier one, is to disregard our emphasis upon definite indications. There are many cases wherein either closed or open reduction may be considered proper. For the majority of fractures, however, either the one or the other is recognized as being the best means to a satisfactory end.

The failure of a closed reduction may be occasioned by (1) interposition of tissue between the fragments, (2) displacement of fragments by reflex contraction of muscles, (3) constant motion from inability to fix the fragments firmly, (4) or failure of reduction by mechanical forces such as leverage, traction, and pressure. Open methods are advantageous in that the fragments may be reduced more perfectly under direct vision, and if necessary, internal fixation may be applied to maintain the reduction. In fractures wherein early union or delayed union is likely, reduction and fixation may be supplemented by the addition of osteogenic factors, such as bone grafts, thus increasing the possibilities of union.

The purposes of open reduction, and the indications for the procedure, are as follows:

1. To promote union. For example, fractures of the neck of the femur.
2. To reduce mortality and morbidity as in internal fixation of trochanteric fractures.
3. When adequate reduction by closed methods is impossible. Example—depressed, comminuted fracture of the tibial condyle.
4. When displacement, angulation or deformity are likely following closed reduction. Example—fracture of the patella, Monteggia fracture.
5. When closed methods, ordinarily successful, have been tried and failed, as in fracture of the internal malleolus.

Disadvantages of Open Reduction.—By open reduction, a closed fracture, in a manner, changed to a compound fracture in a favorable environment. It must be assumed that anyone who utilizes open methods on fractures already developed a technique which reduces the danger of infection to a minimum.

Consequently, while every conscientious surgeon will consider this complication in performing any open operation, it must assume a relatively minor role. Antibiotic therapy has provided an added safety factor in this regard. Antibiotics, however, should be considered as merely adjuncts to scrupulous surgical technique and sterile surroundings, rather than as a substitute.

The stripping of soft tissues away from the bone incident to exposure of the fragments, and possibly the insertion of internal fixation is a definite deterrent to union as opposed to nonoperative interference. This fact assumes major importance in the diaphyseal portion of a bone. Disturbance of the vascularity of the fragments may be sufficient to tip the scales in favor of a non union. This cannot be avoided though it may be minimized by the use of a careful technique and by limiting dissection strictly to essential requirements.

Another disadvantage in open reduction lies in the amount of scar tissue subsequently produced. This disadvantage is particularly evident if dissection must be carried through large muscular areas, such as the thigh, and around the hip. Scar tissue formed in the thigh may be so extensive as to interfere with muscle function and limit motion in adjacent joints. The formation of scar tissue may be largely prevented, however by properly placing skin incisions, limiting dissection of the deep structures to planes of cleavage, and when possible, avoiding muscle splitting incisions.

Materials introduced into wounds which are foreign to the normal anatomic structures also have a deleterious effect on the healing of bone, and induce foreign body reaction. Undue pressure upon bones by metallic appliances is not desirable. These factors have assumed less and less importance with use of the newer relatively inert metals and improved types of fixation.

It cannot be denied that some of the more formidable procedures, such as open reductions of the femur and operations about the hip carry a little graver outlook at the moment than a closed method might entail. The danger is materially reduced, however by adequate preoperative examination and preparation, and the administration of blood and plasma.

Time for Open Reduction.—When open reduction is necessary for a fresh fracture, the procedure should be carried out as soon as feasible. As a precaution against infection, the extremity should be prepared as for a selective orthopedic operation. Fracture blisters, undue swelling, excoriations, or lacerations of the skin must receive attention. Two weeks may be allowed for this purpose, if necessary, without ill effect.

Murray is convinced that fracture healing follows a relative time schedule. Since interference with this process is undesirable, reduction should be carried out within the first few hours if it is practical or possible. It is a common observation that following open reduction three or more weeks after the fracture, healing is likely to take place more slowly than following earlier operation. If open reduction must be delayed for more than three weeks, the use of bone-grafting procedures as for nonunion may be advisable, provided the fracture is located in an area wherein slow union or nonunion is prone to ensue.

Regardless of the theoretical advantages of early open reduction i.e., within the first eight to twelve hours, there are certain practical advantages to operation before swelling, jutting and distention of the soft tissues have reached a maximum. Lines of cleavage are more easily identified, dissection and exposure

are simpler, and reduction may be accomplished more easily than if one waits until the infiltration process has more or less fixed the soft tissues into an inelastic mass. It is also probable that the danger of infection is less in early reduction than in the delayed reduction. Unfortunately, there are many cases wherein early open reduction is not feasible because of adverse local or general conditions.

INTERNAL FIXATION OF FRACTURES

The discussion in the following section will be limited to the use of plates and screws and to intramedullary fixation. Since internal fixation of bones may also be necessary in malunited and ununited fractures, in leg-shortening operations, or following osteotomy, the various other methods are described in detail in the chapter on Surgical Technic.

Plate and Screws

Murray has admirably summed up the details of open reduction and internal fixation of fractures of the long bones by a plate and screws, as follows:

The Skin Incision—Exposure should be sufficiently long to provide adequate exposure with the least possible retraction. Adequate exposure facilitates reduction and internal fixation. Incisions heal from side to side and not from end to end. When possible, the skin incision should not be placed directly over a bone or bony prominence.

The Deep Structures—When possible, the bone should be approached through intermuscular planes rather than through muscle bodies. Sharp dissection is preferable to blunt dissection. To avoid trauma, the deep structures should be handled with the utmost gentleness. Meticulous hemostasis is essential, but the use of ligatures should be restricted.

The Periosteum—The bone should be exposed by subperiosteal stripping. Prior to this procedure, the soft tissue should not be dissected away from the periosteum. Unnecessary stripping of the periosteum should be avoided, only those areas of the fracture being exposed which are necessary for accurate reduction and for the application of internal fixation. Every attempt is made to preserve soft tissue attachments to loose fragments.

The Bone—After exposure, reduction is accomplished by bone skids or periosteal elevators and maintained by the use of a holding clamp. At least two or three types of clamps, such as the Lambotte clamp, Lane clamp or forceps, Rush clamp or large Oschner clamp (Fig. 72), should be available in order to cover every possible situation. The bone plate chosen should be sufficiently heavy for the bone involved and its length should be approximately five times the diameter of the bone at the fracture site. For the larger bones, a six-screw plate is preferable to a four-screw plate. The plate is bent to fit the contour of the bone and is held firmly against the bone by proper clamps. A drill which is just a little smaller than the shank of the screw, minus its threads, is then selected. A hole that is too small may cause the screw to shear off or the excessive strain on the screw may cause it to break later. For screws of ordinary size, a $\frac{1}{8}$ inch drill is used for cortical bone, and a $\frac{1}{16}$ inch for soft bone.

Holes are drilled through the bone at a right angle to the plate surface, every effort being made to hold the drill steady during the drilling process. A

self tapping screw is inserted in the line of the hole, while the screw is held in the line of the hole with a minimum of side-to-side motion. The screw should protrude through the distal cortex by the length of its tap. To determine accurately the proper length of the screw, the length of the drill is measured when resistance is encountered from the distal cortex. The drill is then continued

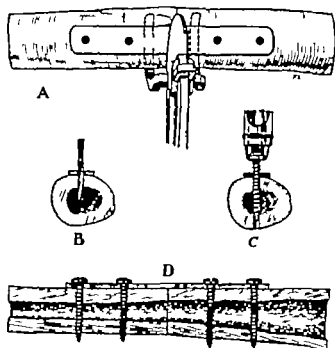

Fig. 270.—Internal fixation of a fracture with plate and screws. The screws must be snugly seated in the bone and must engage both cortices.



Fig. 271.—Eggert slotted plate, designed to allow telescoping of the fragments. (Courtesy of Zimmer Manufacturing Co., Warsaw Ind.)

slowly until the resistance ceases and is again measured at this point. This is the simplest method. A crochet hook is also commonly employed for measuring the depth of the hole. As each hole is drilled, a screw is inserted before proceeding to the next hole in the plate. In short oblique fractures a screw is inserted at a right angle to the plane of the fracture to add further fixation. After this procedure, fixation of the fracture should be relatively rigid. The soft

parts particularly the periosteum, are then sutured carefully over the bone and fracture site. If difficulty is encountered in holding the fracture in satisfactory position by a clamp, the plate may be inserted on one fragment and held by one screw, the fracture is then reduced and the plate fixed by a screw placed in the opposite fragment. When a loose or third fragment is present, it should be accurately reduced and fixed into one of the shaft fragments. Thereafter the two shaft fragments are stabilized by a plate (Fig. 273D)



FIG. 273.—Appearance of femur after dual plates. Note hourglass constriction of bone with excessive callus of poor quality

Dual Plates and Screws—Dual metallic fixation has little place in the treatment of fresh fractures of the shaft of the long bones. To apply the plate, a maximum amount of stripping of the periosteum is necessary. This adversely affects the circulation to the two fragments. In addition, the pressure of the two plates on the bone appears to have some deleterious effects upon union and callus formation. A dual plate may occasionally be indicated if the distal or proximal

fragment is relatively small and can be grasped by only one screw. In this case the small fragment can be stabilized in the more or less clamp-like action of two plates.

Transfixion Screws—In long oblique or long torsional fractures, plates are usually unnecessary. The fragments are properly apposed and transfixed by two or more screws at a right angle to the longitudinal axis of the bone. In the presence of a butterfly fragment, whose two oblique surfaces are more or less equally distributed over both the proximal and distal fragment, two screws placed at a right angle to each other and obliquely to the longitudinal axis of the shaft may provide satisfactory fixation without a plate (Fig 273B).

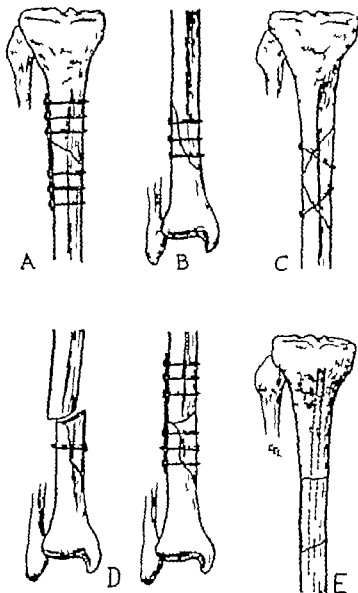

Fig. 272.—Technique of internal fixation. A Plate and six screws for transverse or short oblique fracture. B Transfixion screws. C Transfixion screws for long butterfly fragment. D Fixation of fracture with short butterfly fragment. E Intramedullary fixation.

Intramedullary Fixation of Diaphyseal Fractures*

Intramedullary fixation is not a standard therapy in this country. In Europe, however, this procedure is well established beyond the experimental stage.

We acknowledge the assistance of Dr. Hermann Fiedenhagen of Basel, Switzerland, in the preparation of this section, and in the translation of the books written by Böhrer and by Fiebler.

and is an accepted form of therapy. In 1940 Gerhardt Küntscher reported a method of stable osteosynthesis by the insertion of pins in the intramedullary portion of long bones. He designed efficient pins for the tibia, femur, humerus, radius, and ulna, and despite early theoretical criticisms, firmly established and popularized the method. Thus, although the principle of the intramedullary fixation was evolved by Lambotte, Küntscher should receive major recognition and credit for the procedure. The early work of L. V. and H. L. Rush of Mississippi, should be acknowledged.

During World War II, Küntscher's technic apparently became the standard operation in the German Army. English, French and American surgeons observed some of the results in prisoners of war despite an appalling incidence of infection the method was viewed in a favorable light, particularly as applied to the femur. After the war the procedure filtered into this country but it has been viewed with some reserve. It must go through some years of mellowing the pendulum of popularity will probably swing from side to side until (a) substantial series of cases by responsible investigators establish firmly the indications and contraindications for its use (b) the best methods of insertion and extraction of the pins are devised (c) surgical instruments and pins are improved (d) experiments are carried out to determine the reason for its effect on endosteal and periosteal callus and finally (e) a substantial series is compared with previous methods as to functional results.

Many authors have published data relative to this method though these have not been sufficient to provide answers to the above problems. Häbler writes from an experience in 250 cases. Böhler has had wide experience with the method and has written a third volume to his previous well known treatise on fractures. Since he was working without the benefit of antibiotics, however his indications for its use may be modified accordingly. Böhler recognized the adverse effects of intramedullary pinning on callus formation and the possible complications following poor technic in the insertion of the pin. He did not quote comparative statistical studies. In addition to these two substantial series, further information regarding the operation has been provided in reports by Soeur of Belgium, Mondor and Nardi of France, Westerborn, of Sweden, and others.

The perfect form of fracture therapy is one whereby the fracture is so firmly fixed in good position and alignment that the soft tissue structures and adjacent joints may be mobilized continuously during the process of healing. There is no such form of therapy. In selected cases, however a close approach may be found in intramedullary fixation.

Advantages of Intramedullary Fixation.—Intramedullary fixation offers a really excellent mechanical fixation which prevents displacement of the fragments. The method presents several possible advantages over other forms of fixation, such as plates or screws immobilization in plaster, or the use of skeletal traction. In properly selected cases, fixation will be sufficiently rigid and strong to dispense with external immobilization. Thus, muscle atrophy and restriction of joint motion will be less, convalescence will be shorter, and residual disability less. A substantial series of cases treated by intramedullary fixation may show that nonunion from internal fixation will be less than by previous

methods. This is based upon the presumption that with intramedullary fixation absorption at the ends of the fragments at the fracture site will present a less serious complication than following the use in many rigid forms of fixation. It is anticipated that weight bearing will cause the fragments to telescope on the intramedullary pin, thereby taking up the slack at the fracture site as rapidly as the ends absorb. Normal muscle tonicity will have the same effect on the bones of the upper extremity.

If it should prove efficient, the use of intramedullary fixation will provide advantages over the use of present forms of therapy from a military stand point. To be able to dispense with casts or splints in tropical or frigid zones will be an obvious advantage. The ability to get about in an emergency would be an advantage in transporting patients, either by ship or by air. Obviously, a larger number of patients could be transported in the same amount of space with a minimum amount of cumbersome apparatus. There would be a maximum efficiency in the event of a dire emergency, such as the torpedoing of a ship or crash landing of an airplane. Further, it is possible that the convalescent period could be reduced by half. This, of course, would save many hospital days and much expense. These same advantages apply, with variations, to civilians.

Disadvantages of Intramedullary Fixation.—Inasmuch as epiphyses and joint surfaces must not be violated by the transfixion pin, the use of intramedullary fixation is naturally limited to fractures of the shaft of the long bones at a sufficient distance from the extremity of the bone to insure adequate stability after insertion of the pin.

The possibilities of complications subsequent to insertion of intramedullary pins are those attendant upon the open reduction of any fracture. Obviously, aseptic technic must be scrupulously maintained. A high incidence of infection would more than outweigh the advantages. Because of the grave probability of infection, Häbeler and Böhler employed blind nailing and advised against opening the fracture site when possible. This is not considered a valid reason. With the use of proper surgical technic and antibiotics, infection should assume a relatively minor role.

Approximately twenty years ago intramedullary bone grafts were tried at this clinic as a means of producing union in ununited fractures. The method rapidly fell into disrepute. It was a common observation in the roentgenograms of these cases that intense exuberant periosteal callus developed which was of poor form and quality, whereas endosteal callus formation or union at the junction of the cortices of the opposed fragments might or might not take place. In other words, intramedullary bone grafts apparently had an adverse effect upon the type, quality and location of the callus. Whether intramedullary pins will be a deterrent to union remains to be proved or disproved. Böhler states that callus formation is definitely disturbed by the presence of this foreign body in that the time of final maturity or consolidation is always longer with it than without it in the intramedullary canal. Even with the most rigid fixation from the intramedullary pin if the extremity is mobilized early, there is slight motion of the two surfaces at the fracture site which stimulates the formation of abundant periosteal callus but retards union of opposing cortices. In some cases of fracture of the humerus, which are treated by a hanging cast, this same

phenomenon is observed. Because endosteal callus formation is retarded by the nail, Böhler has even observed secondary nonunion when the intramedullary pin was extracted too early. In general however he feels that, since both fragments remain in good contact, the eventual union is much better than following other forms of therapy particularly where traction appliances are utilized, and too often the fragments do not remain in close contact. Certainly, intramedullary fixation will be no substitute for union. It has been our observation that if union does not take place any form of metallic fixation will eventually bend, break, or pull out of the bone.

We propose the following hypothesis to explain the reactions at the fracture site, namely excessive periosteal callus, minimal callus at point of contact of the fragments, minimal endosteal callus, and irregular areas of absorption of the ends of the fragments. The intramedullary pins, particularly if tightly fitting undoubtedly destroy endosteal bone from pressure and interfere with the blood supply of the inner two-thirds of the cortex. The larger the diameter of the intramedullary pin in proportion to the intramedullary canal, the greater the likelihood of necrosis. The smaller the pin, the less the periosteal callus the larger the pin the more the periosteal callus. Regardless of the size of the intramedullary pin if an extremity is mobilized early lateral stresses and strains at the fracture site press the intramedullary pin against one side of the cortex more than the other. These areas, being thereafter devoid of blood supply from the pressure, account for the irregularity in the type of absorption of the ends of the fragment, the constant shearing force, vibration, and tendency toward angulation at the fracture site from mobilization exaggerates the amount of necrosis in a local portion of the cortex and endosteum. These forces may not always interfere with the outer portion of the cortex which is supplied by periosteal blood supply. In the pressure areas, the periosteal callus is laid down in abundance, in reaction to the partial or incomplete necrosis of the endosteum and the inner portion of the cortex, in much the same manner as the involucrum responds to a sequestrum in osteomyelitis. The periosteal callus is probably not a reaction per se to a foreign body but it is a secondary effect of pressure necrosis of the bone. Knowledge of the physiology and physiologic chemistry of fracture healing will have to be more extensive before all of these phenomena can be adequately explained.

In some cases, the bridging of the fracture site by periosteal bone, rather than complete end-to-end union of the cortices of the fragments by endosteal callus, assumes practical importance from the fact that intramedullary pins must be left in situ for a sufficiently long period to permit consolidation and maturity of the callus otherwise the fracture is likely to recur. This is particularly true in the lower extremity.

The question of interference with the hemopoietic structure of the bone marrow is of academic interest but of little practical importance otherwise, amputations would not be feasible procedures. The possibility of fat emboli, however presents a problem of considerable importance. To the present time, several authors have reported the development of fat emboli following the use of intramedullary pins. Whether this constitutes a real objection to the use of intramedullary pins can only be established with further experience. In animal experiments, Maatz showed that fat emboli could be demonstrated rou

tinely in the lungs after intramedullary pinning the fat emboli were not manifested clinically, however, when he nailed as many as four long bones in the same animal. Böhler states that the clinical manifestations of a fat embolus have presented themselves in relatively few cases. In 700 cases of intramedullary pinning reviewed by Hübner, autopsies of seven patients revealed distinct microscopic evidence of fat emboli in two of the seven the embolism was massive and definitely contributed to the fatal outcome. These deaths all followed repeated and unduly traumatic and shocking closed manipulations, principally of the femur.

It is probable that trauma, incident to the introduction of an intramedullary nail, opens up venous spaces, allowing the entrance of fat droplets into the blood stream. A pin which is sufficiently large to obliterate the intramedullary space acts as a piston in the canal, the pressure increases as the nail is driven into the distal end of a bone. A smaller intramedullary pin with a less stable fixation is probably preferable.

There are also certain mechanical disadvantages to the use of the intramedullary pin which cannot be lightly dismissed, namely, bending breaking or migration of the pin, extraction of the pin under these circumstances, particularly in the femur, can be quite a major undertaking.

General Principles of Intramedullary Fixation

In Europe, intramedullary nails are as a rule, inserted by a blind type of nailing under roentgenographic control. The ends of the fragments are apposed in proper position and alignment by a closed procedure. A guide pin is then inserted through a small incision at one extremity of the bone and passed across the fracture site. The position of the pin is verified by roentgenograms. Thereafter the intramedullary pin is introduced. Many rather cumbersome forms of apparatus have been designed to maintain position during this process.

In view of our experiences with 50 cases of intramedullary pinning, we see no reason for blind nailing. In many fractures, particularly spiral or comminuted fractures, proper reduction and maintenance of the fracture for a sufficiently long time to insert the guide pin across the fracture site is extremely difficult. An undue number of manipulations are necessary thus contributing to the shock of the procedure. Successive roentgenograms must be made which subjects the patient and the surgeon if he uses fluoroscopy to an excessive amount of roentgen exposure. Blind nailing obviously requires considerably more prolonged anesthesia than the introduction of the pin across the fracture site under direct vision. For intramedullary pinning the exposure of the fracture site may be relatively small. The exposure is only sufficient to bring the fracture site into view and to permit the ends of the bone to be grasped with bone-holding forceps. When the pin is introduced in a retrograde fashion the incision must be sufficiently large to allow one fragment to be brought up out of the wound. Even so only a small amount of soft tissue dissection is necessary. Extensive stripping of the periosteum is unnecessary. As a routine practice, we have found this open method more satisfactory than blind nailing. The procedure can be carried out more rapidly than the average open reduction wherein screws and plates are applied.

Various types and designs of pins have been utilized for intramedullary fixation. The Küntscher pin for the tibia, ulna, humerus, and radius are simple V or U-shaped rods made of stainless steel, those for the tibia and radius being slightly curved and flexible. The Küntscher pin for the femur is an incomplete tube, more or less triangular in cross section, which is creased longitudinally to increase its strength against lateral stresses and strains. For the forearm, we have used simple Kirschner wires or rods of slightly larger caliber. Hansen and Street have utilized a diamond shaped solid steel rod for femoral fixations.

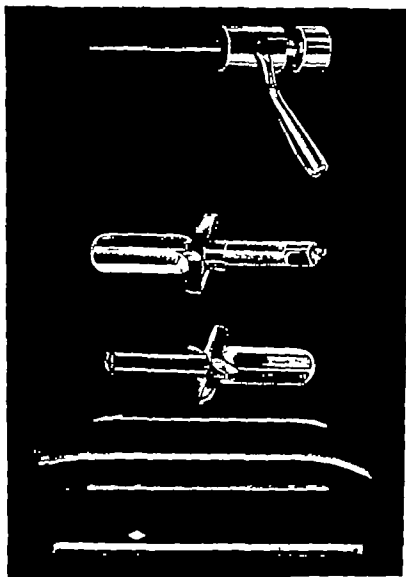

Fig. 374.—Instruments for extraction and insertion of intramedullary pins. The Küntscher pins in order are for radius, tibia, and ulna. Hansen-Street diamond-shaped pin is for femur (Courtesy of Richards Manufacturing Company, Memphis, Tenn.)

For the femur and ulna rods or pins are satisfactory. Since the pins may be introduced directly into the intramedullary canal in a straight line, the femur and ulna lend themselves readily to intramedullary fixation. The retrograde method of insertion, particularly in the ulna is a relatively simple procedure. Insertion into the tibia and radius is more difficult in that the pin must be introduced at a relatively flat angle, rather than directly into and in a straight line with the intramedullary canal.

The indications and contraindications as applied to each long bone will be given in a subsequent section of this chapter. On the whole, fractures treated by intramedullary fixation must be a sufficiently long distance from the extremity of the bone to insure adequate fixation by the pin. Stability is obviously better in transverse or short oblique fractures of the middle third of the shaft of a long bone. The presence of comminution does not contraindicate the procedure, however, nor a large segmental or so-called third fragment fracture. In fact, in this latter group the method appears to offer far more advantages than any other form of fixation, the three fragments being literally strung on the intramedullary pin like beads on a string. The method is applicable to a limited group of compound fractures, i.e., those wherein the wound may be closed tightly and primary healing may be anticipated (p. 374).

Before intramedullary pinning is undertaken Küntscher pins of a wide variety of sizes and lengths must be available. In forearm fractures, if simple, round, flexible rods are chosen these can be used in maximum lengths and nipped off to the desired length during the operation. Proper instruments must be available, not only for the insertion of the pins and rods but especially for their extraction.

Most of the errors in technic may be avoided by careful study preoperatively to determine the proper length and diameter of the pin. The use of pins which are too short or too long is a common error. If the diameter of the pin is too large the cortex may be split. If the point of a pin engages the cortex or meets undue resistance, the pin is best withdrawn and reinserted in a slightly different direction rather than forced, with the risk of fracture of the shaft, or, a pin of smaller caliber may be utilized. If the pin is driven forcibly into the cortex, extraction may be difficult, even with a well designed, strong and complete set of extraction instruments. Postoperative roentgenograms should always be made prior to closure of any wound. In two cases of fracture of the ulna, wherein a Kirschner wire was employed for fixation the wire met little resistance and protruded through the distal end of the ulna.

Soeur feels that as a rule, roentgenograms are unnecessary for making calculations for length. For the femur the distance is measured on the sound side from the top of the trochanter to the knee joint. A constant four centimeters is deducted from this figure. Any discrepancy in length of the pin selected for the femur may be compensated for by allowing a slight amount of the pin to project above the trochanter. For the tibia, the measurement is made from the tip of the internal malleolus to the knee joint. From this is deducted four centimeters, or three centimeters if the fracture is situated in the distal third of the tibia. For the humerus, the measurement is made from the tip of the acromion to the olecranon, with the elbow flexed to 90 degrees. From this length five centimeters is deducted.

After union has been unquestionably demonstrated (this will be longer following intramedullary fixation than by the usual closed methods), the intramedullary pin should be removed. If the pin is not bent, extraction ordinarily will be relatively simple. Sufficient necrosis takes place around the pin to make it fairly loose in the canal.

Our experience with intramedullary pinning has been limited to fresh fractures. Its use however has been recommended as a means of fixation in

leg-shortening operations for pathologic fractures secondary to metastatic or benign tumors, and for fixation following operations for malunion and non union.

FRACTURES IN CHILDREN

Fractures of the shaft of long bones in children seldom require open reduction. Growth of bone in proportion to the age of the patient will compensate for errors in apposition and to a degree, for malalignment, and even for shortening. Fractures of the femur particularly, may stimulate an overgrowth of the extremity. In babies, fractures of the shaft of the humerus and femur are relatively common. Most of these are followed by normal growth, regardless of the alignment and position of the fragments. The degree of compensation obviously decreases as the patient approaches adolescence.

Bisgard, in a study of fractures of the long bones in children, observed that, in children 20 per cent of fractures involve an epiphyseal cartilage. Further fractures complicated by infection, open operation, or excessive trauma from manipulation are more likely to be followed by growth disturbances. Since the deformity is secondary to growth, several months or even a year may elapse before any material degree of deformity may be detected clinically. This deformity will usually progress until the end of the normal growth period. Deformities will recur even after osteotomy until growth of the individual ceases. In addition to shortening there will be a deviation deformity of the extremity unless growth ceases simultaneously throughout the entire epiphysis. Bisgard estimates that, in 25 per cent of fractures involving an epiphyseal cartilage, the residual deformity secondary to disturbance in growth, will be of some clinical significance.

In order to minimize growth disturbances in fractures involving epiphyseal cartilage the anatomic position of the fragments should be restored as nearly as possible. The vast majority of these are best treated by closed methods. The most common exception to this rule are fractures about the elbow in children. Here vascular disturbances or growth disturbances will develop from poor position. Open reduction, often with internal fixation, will be necessary because the fragment cannot be reduced or cannot be maintained by external fixation. The indications for open operation for fractures of the elbow in children are described in detail on pp 476-489.

COMPOUND FRACTURES

As previously stated the object of treatment of fractures is the establishment of union in good position, and the restoration of maximum function to the injured parts. In the accomplishment of this purpose in compound fractures, the treatment of the wound and the prevention of pyogenic and clostridial infection assumes primary importance. The object of emergency treatment is the conversion of a contaminated wound to a clean wound, thereby promoting early healing of the soft tissues, and the conversion of a potentially infected open fracture to a healed closed one. Treatment of the fractured bone is secondary to the prevention of infection.

The first consideration is the patient's general condition. Emergency measures (Chapter I) are frequently necessary to combat pain hemorrhage and

shock, thereafter, attention is directed to the local condition. From the time of injury until the patient is ready for the local preparation, the wound should be protected by a dressing and the extremity splinted.

In taking the history, one should note how, when, and where the injury occurred, in the examination, one should determine the extent and type of soft tissue wound, the existence of any vascular or neurologic damage, and should have roentgenograms made to show the extent and type of injury to the bone. In many cases, the true extent of soft tissue damage cannot be ascertained until surgical exploration is possible. Time, and the type and extent of soft tissue damage are two factors which have a direct bearing on the method of treatment.

Surgery should be carried out as soon as the patient's general condition will permit. Compound fractures are emergencies. With the passage of time, the probability of infection increases rapidly. An elapse of twelve hours is usually considered the limit between a contaminated and an infected wound. The time limit is less in more extensive and severe wounds. In order to provide some yardstick to parallel the time rule, wounds may be classified as follows:

Type 1—Small puncture wounds caused by a protrusion of bone from within out, or by a bullet passing from without in, i.e., minimum damage to soft tissue.

Type 2.—Wounds extensive in length and breadth, but with little or no avascular, or devitalized soft tissues and relatively little foreign material.

Type 3.—Wounds of moderate or massive size, with considerable necrosis of the soft tissues. The presence of foreign material increases the degree of severity.

It should be noted that the differentiation of wounds in the three types is based principally on the amount of avascular or devitalized tissue.

A proper evaluation of the wound, the time factor and the efficiency of the debridement will determine the extent of bone surgery, the feasibility and extent of internal fixation, and whether primary closure or drainage of the wound is preferable.

The following treatment is based upon the premise that conditions for treatment are ideal, i.e. that adequate splinting will be utilized to minimize the trauma of transportation, that patients will ordinarily arrive within twelve hours after the injury at a hospital equipped to provide adequate emergency treatment, that surgery will be effectually carried out, and that constant observation by a well trained personnel can be assured during the postoperative period.

Local Preparation.—The area surrounding the wound is thoroughly cleansed with green soap and water, the wound remaining covered with a sterile dressing. With a sterile razor the field is then shaved and the skin cleansed with benzine and ether. To prevent further contamination all solutions must be applied in an ever widening circle from the edges of the wound. The wound is thoroughly irrigated with copious quantities of saline solution. During irrigation, all portions of the wound including the ends of the fragments are exposed and gently massaged to remove as much extraneous material as possible. Mechanical washing of the wound is of far more importance in the prevention of sepsis than the application of antiseptic solutions. In fact, the majority of anti

septic solutions irritate the tissues and do actual harm. After application of the routine operating room antiseptics to the skin around the wound, the field is draped.

Treatment of the Soft Tissues.—For small puncture wounds induced by indirect violence, the preliminary cleansing is usually sufficient. The serrated borders of the skin are excised, and the wound loosely closed. Probing in the wound, and the injection of antiseptic solutions are contraindicated, since these measures induce additional organisms into the wound and disseminate those already present. If a fragment of bone protrudes from the skin the end is cleansed with ether and washed with saline solution. In such cases, the wound must frequently be enlarged to permit reduction of the fracture. The wound may also be enlarged to permit the use of internal fixation, if this is indicated.

Debridement is a term rather loosely applied in the American literature to cover the following procedure: exploration of the wound, excision of devitalized tissue, eradication and elimination of foreign material, repair of damaged structures. This procedure is applicable to the wound of type 2 and type 3 compound fractures, and must be carried out systematically and thoroughly. The superficial wound must be extended sufficiently for complete exposure of all of the involved deeper structures. On the other hand, dissection should be limited to the minimum requirements to prevent dissemination of the contamination and an unnecessary addition to pre-existing trauma. Beginning superficially with the skin excision of devitalized structures should proceed layer by layer to the depths of the wound, with due regard for essential anatomic structures, such as vessels, nerves, and tendons. The skin should be excised sparingly, keeping in mind the possibility of closure. All foreign material must be eradicated either by washing and lavage, or by excision of the adjacent tissue to which it clings.

Lacerations of tendons or nerves are repaired efficiently, but with less detail and precision than is observed in selective operative procedures. The necessity for care in handling of the soft tissues cannot be over-emphasized, however, as necrosis incident to excessive trauma provides an excellent medium for growth of bacteria. A minimal amount of catgut should be introduced into the wound. As a final step in the handling of the soft tissues, the wound is again thoroughly washed with copious quantities of saline solution.

Antibiotics are not a substitute for careful debridement. Hampton's observations of battle casualties support this view. He observed that penicillin will protect living tissue against the invasion of infection; that penicillin will not sterilize devitalized infected tissue which inadvisedly or of necessity remains in the wound; that it will not prevent septic decomposition of a contaminated hematoma, nor will it neutralize locally necrotizing enzymes in undrained parts. Wounds which are free of devitalized tissue, foreign material, and large hematomas are likely to heal without sepsis.

Treatment of the Bones.—The principles of proper handling of the periosteum and bones in selective surgical cases are outlined in the first of this chapter. Their application is even more important in compound fractures. Loose particles of bone are left in situ, as large defects between the fragments impair the progress of union. Small particles with their periosteum and soft tissue attachments intact may even act as small grafts and may possibly stimulate os

teogenesis. Fragments of bone filled with foreign material, grease, or dirt, which cannot be thoroughly cleansed provide an exception to this rule. Small fragments are removed in toto the ends of the larger fragments are excised to clean bone.

The fracture must be reduced and immobilized. The method whereby this is accomplished will depend upon the bone involved, the type of the fracture, the efficiency of the debridement, and the patient's general condition. If it seems desirable to limit the trauma from surgery to a minimum, and the fracture is transverse, reduction may be accomplished manually, and a cast applied as for a closed fracture. The cast is then bivalved to allow inspection of the extremity. Compound fractures of the shaft of the humerus may be temporarily immobilized on an abduction humerus splint, to be followed by a hanging cast.

For the femur skeletal traction with the extremity supported in a splint is often advantageous in maintaining proper alignment of the fracture, while providing for inspection of the wound. Before inserting the wires, the operator should change his gown and gloves, and completely redrape the field.

After the introduction of the sulfa drugs, and particularly the antibiotics, we advocated the use of metallic internal fixation in compound fractures, based upon essentially the same indications as observed in closed fractures, provided primary healing might reasonably be expected following closure of the wound. The use of metallic internal fixation is by no means a routine procedure in a relatively large series of cases; however the number of infections has been no larger than previously. Reductions have been relatively anatomic, and in the majority union has taken place at practically the same rate as in selective surgical cases. If infection or sepsis develops and external fixation must be partially removed to permit inspection and dressing of the wound, internal fixation maintains the reduction. Though drainage may persist and union progress slowly because of infection one troublesome factor in the management of these cases is eliminated. In utilizing metallic internal fixation, one must be cognizant of its disadvantages. In the majority of cases, additional trauma will be created by exposure and stripping incident to the application of the fixation material. Regardless of how inert it may be the metal must be considered a material foreign to the normal anatomic structures. If sepsis ensues, draining sinuses will probably continue until the metal is removed. The use of internal fixation under unfavorable conditions is likely to lead to undesirable sequelae.

In compound comminuted fractures of the lower third of the tibia, with a fracture of the fibula at the same level, the plate and screws may be applied through a separate incision to the fibula, with care to prevent contamination from the compound wound. In fractures of both bones of the forearm the same principle may be applied, i.e. stabilization of one bone may obviate the necessity of metallic fixation of the other fracture through a more contaminated wound.

Primary or Secondary Closure, Closed Plaster Method.—With the completion of debridement and reduction of the fracture, the question immediately arises as to the advisability of closing the wound, i.e., whether or not partial closure with drainage should be instituted, or whether the wound should be left completely open and early healing prevented by the use of petrolatum gauze. Although no rule can be rigidly applied, the following suggestions are offered. In type 1 and type 2 wounds of less than twelve hours' duration, the wound

is usually loosely sutured with silk and drains are omitted. The same procedure is applicable to a few of the less severe type 3 wounds. As so aptly put by Hampton, complete closure of the wound is justified only when the "pabulum of wound sepsis is nil. As an added safety factor, in the more severe injuries, drainage may be established by a cigarette drain or petrolatum gauze, either in the most dependent portion of the wound or through counter incisions. When the wound is of more than twelve hours' duration, or the soft tissues are so extensively damaged that devitalized tissue must, of necessity, be left in the wound, continuous drainage from the depths of the wound should be insured with petrolatum gauze. As a rule, type 3 wounds, or those of more than twelve hours duration, should not be closed.

If surgical judgment dictates that there is some doubt about the feasibility of closing the wound, it is better to follow a conservative course by allowing unimpeded drainage from an open wound. Statistics from battle casualties of World War II have conclusively proved that with the use of antibiotics, secondary closure of open wounds on the tenth to fourteenth day is practicable. Secondary healing of the wound should take place in 80 per cent of properly selected cases. By this method, the hazards of a continuously draining open wound, namely, sequestration of exposed bone cortex, sloughing of tendons, muscle, and fascia, reinfection of the wound with a mixed bacterial flora at dressings, and prolonged healing of the wound attended by excessive scar formation, are obviated. In doubtful wounds, continuous drainage should provide a tremendous safety factor against pyogenic or clostridial infection. If the wound is clinically clean after ten to fourteen days, secondary closure may be instituted.

In civilian practice, the closed plaster method of treating compound fractures has a limited application, namely, severe type 3 wounds, usually of the hip and upper third of the thigh or shoulder. Shotgun wounds are notorious examples of this group. Because of the excessive amount of foreign material in the wound the anatomic restrictions imposed upon surgery, and the excessive damage to the soft tissue structures some degree of sloughing and sepsis is inevitable. Even without infection, the natural reparative and absorptive powers would hardly be able to cope with the foreign material and the devitalized soft tissue. This type of injury also presents a fertile field for anaerobic infection. In these cases, continuous drainage must ordinarily be maintained for a period of weeks or months.

After Treatment.—The extremity must be thoroughly immobilized to insure rest for the injured tissues. Edema is minimized by elevation of the extremity and the provision of dependent drainage. A removable pressure dressing also facilitates the healing of the wound. Constant observation should be maintained that any disturbances or impairment in circulation or the onset of pyogenic or gas infection may be promptly discovered.

Mixed antigas and antitetanus sera are routinely administered. As a precaution against anaphylactic reactions prior to injection, a small amount of the antitoxin should be introduced intradermally to determine whether the patient is sensitive to the sera. The value of prophylactic roentgen therapy or antigas serum is questionable. In massive type 3 wounds, the administration of a second dose of antitetanus serum after ten days may be advisable.

Penicillin is invariably administered in rather massive doses (p 16) until all danger of sepsis has passed. For the reasons stated above penicillin alone is not insurance against a pyogenic or gas infection. In combination with good surgery and surgical judgment however penicillin provides a tremendous safety factor in the prevention of stormy inflammatory processes.

Treatment of Gas Gangrene

In ordinary civilian practice gas gangrene develops so seldom that a sufficiently large number of cases have not been collected to provide any authoritative data as to its treatment. Usually ideas regarding treatment are based on general impressions gleaned from a small series of cases. We find that our former ideas were erroneous. An analysis of 139 cases of gas gangrene by the War Wounded Committee of the Medical Research Council, of England, was reported by M G MacFarlane. Anyone particularly interested in this subject may well read this report as well as another by Jeffrey and Thomson. In many previous reports, the seriousness of gas gangrene has been obscured by the inclusion of mild anaerobic cellulitis, saprophytic infection, or lesser clostridial infection. In the above reports, only true cases of gas gangrene in the full sense of the word, were included, namely cases wherein extreme toxemia with all the classical signs and symptoms of gas gangrene were exhibited.

These studies have established certain fundamental principles of treatment i.e. the early and combined use of appropriate surgery effective antibiotic therapy and polyvalent antitoxin. All three measures are essential, and the omission of either surgery or antitoxin has an adverse effect upon the end result.

In patients with gas gangrene who did not receive a composite treatment the mortality rate was 87 per cent. Of those who received adequate treatment early the mortality rate was 45 per cent. The percentage of deaths in this series was materially higher in cases of gas gangrene involving the thigh, buttock or abdomen than those limited to the distal portion of the extremities.

Antitoxin.—To be effective, gas gangrene antitoxin must be administered intravenously in adequate dosage (50 000 units) and as soon after the diagnosis as possible. (The division of the polyvalent serum used by the British was as follows: 7 500 units of *Cl. welchii*, 3 750 units of *Cl. septicum* antitoxin, 2 500 units of *Cl. oedematiens* antitoxin.) The antitoxin should be administered pre-operatively or during the course of the operation. Thereafter additional doses of antitoxin are administered if the patient's toxic condition does not improve.

MacFarlane's statistics show rather conclusively that, to be effective, the antitoxin must be given early. The administration of antitoxin as a last hope of saving life was almost universally ineffectual since the damage by toxin was already irreparable. The delay in rapid neutralization of the toxin is not compensated for by an enormous dosage of antitoxin at a late date.

Surgery.—The mortality rate of patients who received no major surgical treatment was practically 100 per cent. On the other hand, the rapid elimination of the whole site of infection was not in itself sufficient treatment in toxic cases. Unless the gangrene was limited to one group of muscles, such as the anterior tibial group or the adductor group amputation was commonly employed. Amputation was generally performed as much for removal of a useless

limb as for the eradication of a primary focus. The anatomic restrictions imposed on surgery for gangrene in the region of the thigh, hip and abdomen were reflected in the mortality rate.

Antibiotics—Jeffrey and Thomson believe that penicillin adds considerably to the other two requisites of the treatment surgery and antisera. Penicillin has a definite inhibiting effect upon spread of the disease if the amputation does not eradicate all of the original focus, or if amputation cannot be performed well proximal to the gangrenous area.

Altmeier and Furste recommend 1,000 000 units of penicillin every three hours if the infection is established. In a recent case with a gas infection that extended over the chest, we administered 500 000 units intravenously every hour for 5 doses. Subsequently intramuscular administration brought the total to 8 000 000 units in the first twenty four hours and 12,000 000 units in forty-eight hours. The patient survived with no apparent harmful effects from the large doses of penicillin.

Our experience with gas gangrene has impressed us with the seriousness of this type of infection. Heroic measures are more than justified. The careful analyses of MacFarlane, Altmeier and Furste, and Jeffrey and Thomson present convincing evidence of the necessity for a combination of surgery, antitoxin, and antibiotics.

SURGICAL TREATMENT OF FRACTURES METATARSAL BONES

Surgery for fractures of the metatarsal bones is indicated when displacement is so extreme that manual reduction is not feasible or maintenance of reduction is impossible. Usually the fragments are grossly displaced only if several of the metatarsal bones are fractured.

Fractures of the metatarsal bones lend themselves well to intramedullary fixation. Because of the small diameter of these bones, plates or screws are not applicable. Fixation by wire loops is relatively unstable. Heretofore, intramedullary fixation by the use of a small autogenous or homogenous bone peg was quite satisfactory. Intramedullary wire fixation however is simpler and the prospect of union seems to be equally as good. There are few fractures near the bases or proximal ends of the metatarsal bones which cannot be treated adequately by conservative measures. An isolated fracture of the midportion of a shaft, particularly if the adjoining metatarsal bones are intact, usually will cause little difficulty. The more distal the fracture, the more definite is the indication for open reduction. Fractures through the metatarsal just proximal to the head are difficult to hold in proper position by conservative measures. With intramedullary fixation, the position may be easily maintained. The type of intramedullary fixation to be described has one fundamental disadvantage: the end of the wire is left protruding through the skin for a period of three weeks, and the wire crosses the articular surface of the head of the metatarsal bone. Since the wire is left intact only for a period of three weeks, we have had no complications from infection, and no stiffness or rigidity of the metatarsophalangeal joints. We recognize these two factors, however as definite objections to the method.

Technic.—The metatarsal fractures are exposed through an appropriate incision. The incision should be relatively small. Dissection of the soft tissues is limited to a minimum. The proximal end of the distal fragment is lifted out of the wound and with the toes in dorsiflexion, the pointed end of a small Kirschner wire is drilled into the intramedullary portion of the distal fragment, the wire being drilled distally until its point emerges from the skin. The drill is then removed from the wire and reversed. The wire is withdrawn through the skin until the blunt end is level with the fracture site. The ends of the fragments are next apposed and the wire is drilled proximally, until the blunt end of the wire meets resistance at the base of the metatarsal bone. One-fourth inch of the wire is left protruding through the skin. This is dressed and sealed off with a collodion dressing.

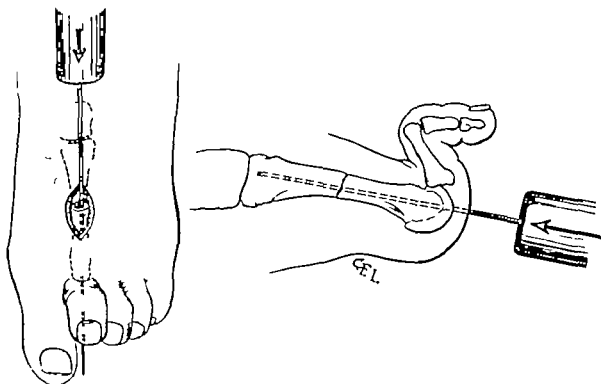

Fig. 278.—Retrograde insertion of intramedullary pin for fixation of metatarsal bone.

As an alternative to the above technic reduction may be maintained by inserting an especially prepared homogenous or autogenous bone peg (p 116) of appropriate size into the medullary cavity of the proximal fragment, and leaving a small protruding portion to be placed into the intramedullary cavity of the distal fragment as reduction is effected.

After Treatment.—The foot is immobilized in a cast from the tibial tubercle to the toes. Sufficient dressings are placed around the ends of the wires to prevent their coming in contact with the plaster. The patient is kept in bed for a period of three weeks with the foot elevated. At the end of this time the intramedullary pins are extracted and a walking boot cast is applied, the plaster being well molded to the transverse and longitudinal arches. By the end of six to eight weeks postoperatively healing is sufficiently solid to permit walking in a stiff soled shoe, with an arch support and metatarsal pad.

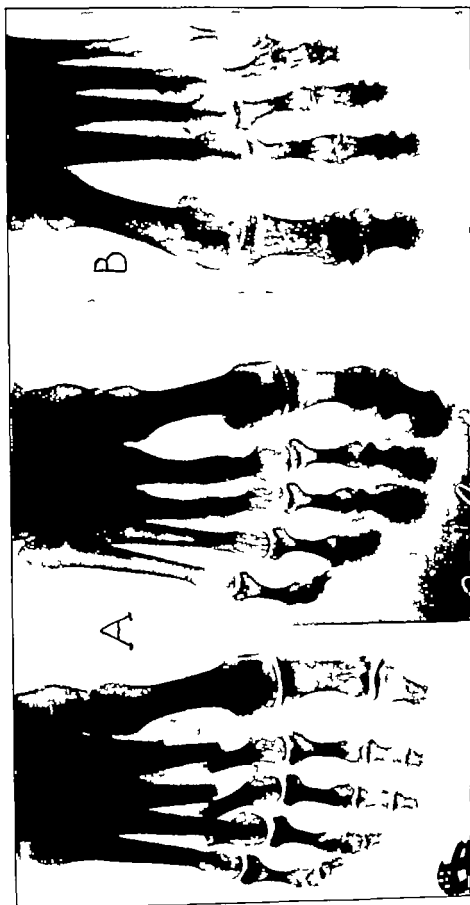

Fig. 374.—A Fractures of shafts of metatarsal bones before, and three months after fixation by intramedullary bone pegs. B Fractures adjacent to heads of metatarsal bones; fixation with intramedullary and intramedullary homogeneous bone pegs.

TARSAL BONES

With the exception of the astragalus, open operation for reduction of fractures of the tarsal bones is seldom necessary unless the bones are also dislocated and cannot be reduced manually. When surgery is required, usually replacement or excision of the fragments suffices. If extensive comminution necessitates wide resection of bone from one side of the foot, a similar amount is removed from the opposite side to restore proper alignment.

FRACTURES OF THE ASTRAGALUS

Fractures of the astragalus present many problems peculiar to this bone. The blood supply of the astragalus is analogous to that of the neck of the femur in that the astragalus receives the majority of its blood supply from a branch of the dorsalis pedis artery which enters the neck. McKeever observes that the circulation of the astragalus is not well understood. From injected specimens he demonstrated that the blood is carried into the astragalus in the dense astragaloscaphoid ligament, the latter extends from the dorsal surface of the neck of the astragalus to the dorsal periphery of the scaphoid. Other than the branches through the neck, McKeever could not demonstrate any other source of blood supply. Following fracture of the neck of the astragalus proximal to these small vessels, the blood supply to the body of the astragalus is impaired or interrupted; thus the body of the astragalus may be subjected to the hazards of aseptic necrosis following fractures or fracture-dislocations.

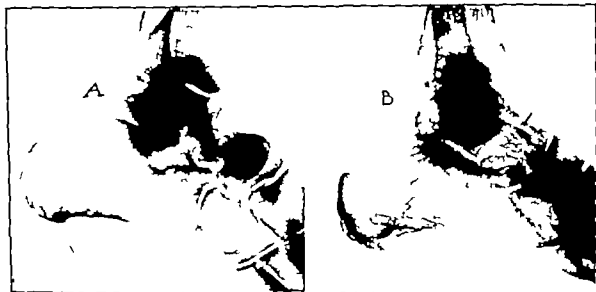

Fig. 277.—A, Fracture through neck of astragalus with dislocation of astragaloscaphoid joint and subluxation of subastragalar joint. B, Solid union with viable fragments after open reduction and fixation with homologous bone peg.

Any fracture which involves a joint is a difficult problem, and this is particularly true of a weight bearing joint. As pointed out by Miller and Baker, the major portion of the surface of the astragalus is covered by articular cartilage. For this reason practically any fracture of the astragalus will in one way or another involve a joint surface. More weight per unit of area is borne by the superior surface of the astragalus than by any other bone in the body. Consequently even though the viability of the body of the astragalus is maintained, there is a grave possibility of an eventual traumatic arthritis.

In fractures of the astragalus, accurate reduction is essential in order to re-establish the anatomic position of the various articular surfaces and facilitate revascularization of the body. Any irregularities which may persist in the joint surfaces produce arthritic changes upon motion and weight-bearing.

The following indications for treatment of fractures of the astragalus are based upon a study made by Boyd and Knight, of 58 patients who were treated at the Campbell Clinic up to 1942. Of these 58 fractures, 20 required only conservative treatment, namely minor fractures of the head, neck and body including chip fractures and fractures of the posterior tubercle (Stieda's process). Impacted fractures of the head usually associated with compression fractures of the scaphoid, respond satisfactorily to conservative measures. Because of the incongruity of the astragaloscaphoid joint, arthrodesis may eventually be necessary for relief of pain.

Incomplete fractures of the neck, or fractures of the distal portion of the neck without displacement, may well be treated conservatively. Fractures of the neck with displacement should be treated by open reduction and internal fixation. This is best accomplished by the insertion of a screw obliquely across the neck fragment into the body of the astragalus.

Fractures of the neck associated with even a minimal subluxation of the body of the astragalus require more formidable treatment. In the presence of dislocation of the body, the avascularity of the body of the astragalus is unquestionable. Attention is therefore directed toward the re-establishment of vascularity to the body of the astragalus. This is accomplished by removal of the articular surfaces of the subastragalar joint, i.e. subastragalar arthrodesis. The neck is anatomically apposed to the body of the astragalus and fixed in place by a screw. Thus there are two routes whereby new capillaries may grow into the body of the astragalus, i.e. from the neck and from the os calcis.

Technic of Open Reduction.—The head and neck of the astragalus are exposed by an incision three inches in length, beginning above and just anterior to the internal malleolus, curving forward and downward toward the sole of the foot, and ending on the medial aspect of the body of the scaphoid. The posterior tibial tendon must not be incised. The fracture site, the anteromedial aspect of the neck and the body of the astragalus are exposed. Soft tissues about the head and neck of the astragalus should be preserved intact, so far as possible. Reduction is accomplished with little difficulty. Beginning just posterior to the articular surface of the head on the medial aspect of the neck, a hole is drilled obliquely, posteriorly and laterally through the neck and body. A screw of proper length is inserted into the hole and its final position is checked by roentgenograms.

In elderly individuals with a rather fragile cortex, or in relatively distal fractures, firm fixation cannot be secured by an obliquely placed screw. The head of the astragalus is partially dislocated from the astragaloscaphoid joint. The screw is inserted in a longitudinal plane, directly through the articular surface of the head of the astragalus, and is countersunk below the level of the articular cartilage.

After Treatment.—The foot is held in the neutral position and the ankle immobilized in a cast extending from the knee to the toes. The cast should

be well molded into the arch of the foot. After eight weeks, the extremity is placed in a walking boot cast and weight bearing is allowed. Three months postoperatively, if union has progressed satisfactorily the cast is removed and an arch support and orthopedic shoe are fitted to be worn for an additional three months.



Fig. 8.—Comminuted fracture of neck of astragalus with subluxation of subastragalar joint treated by subastragalar fusion and internal fixation.

Fig. 278.—A Old comminuted compound fracture of body of astragalus. Remaining fragment an infected sequestrum. B After astragalectomy. Infection precluded dissection necessary for complete backward displacement of foot.

Technic of Open Reduction and Subastragalar Fusion.—The operative field is exposed by an anterolateral incision (p 137). In fractures through the neck of the astragalus complete exposure of the subastragalar joint is accomplished with little difficulty. With an osteotome, the articular surfaces of the subastragalar joint are removed and the cancellous surfaces of the astragalus and os calcis apposed with maximum contact. Additional cancellous bone may be obtained from the anterior end of the os calcis to fill any defect. The head and

neck of the astragalus are then approximated to the body and fixation is accomplished through a medial incision as described above.

After Treatment.—(See p 384)

Fractures of the Body of the Astragalus

Simple fractures of the body of the astragalus without displacement, are treated by immobilization in plaster. In some of these cases, sufficient traumatic arthritis of the subastragalar joint may develop later to necessitate fusion. Simple fractures of the body with displacement should be treated by open reduction, and by as nearly an anatomic replacement of the fragments as possible. When the posterior fragment is large and completely dislocated, and thus is deprived of its blood supply, reduction and internal fixation should be accompanied a subastragalar fusion (pp 523 385 524)



Fig. 280.—Calcaneotibial fusion following comminuted fracture of body of astragalus.

Comminuted fractures of the body of the astragalus with gross displacement present the most difficult therapeutic problem. Accurate replacement of the fragments is impossible or impracticable. Removal of the astragalus is the only logical course. The end results of astralectomy in adults are usually poor because of pain on weight bearing instability and lack of endurance. The end results of calcaneotibial fusion are superior to those of astralectomy as the foot is painless the stability is good, and sufficient compensatory motion usually develops in the midtarsal joints to enable the patient to walk with a fairly elastic gait and only a slight limp.

Another possible treatment of this lesion is an immediate panastragalar arthrodesis. Because of the avascularity of the body of the astragalus, however this is difficult to secure and to wait for revascularity to be followed by an arthrodesis unduly prolongs the convalescence and period of disability.

Calcaneotibial Fusion—The operative field is exposed through an antero-lateral incision. The comminuted fragments of the body of the astragalus are removed. With gross comminution this is a relatively simple procedure. In comminuted fractures of the astragalus of several months' duration, or if the junction of the body and neck of the astragalus is intact, an osteotome is utilized to divide the astragalus into as many portions as necessary to facilitate removal. An osteotome is then driven through the proximal portion of the scaphoid bone, and the proximal segment of the scaphoid, together with the head and neck of the astragalus, is removed. The articular surfaces of the tibia and os calcis are next excised. The medial surface of the external malleolus is then scarified.

Fig. 281.—Ten years after fractures of the astragal. The astragaloctomized foot has been a continual source of pain. Patient relies for major portion of weight bearing on opposite foot wherein a calcaneotibial fusion was performed.

The soft tissue attachments about both malleoli are now stripped sufficiently to allow backward displacement of the foot until the scaphoid bone will come in contact with the tibia. The soft tissues will collapse like an accordion and resist efforts to approximate the os calcis properly with the tibia. Thus it may be necessary to resect a portion of the internal and external malleoli. The tibia is denuded at the point of contact with the scaphoid bone. While the foot is held at a right angle to the leg a Steinmann pin is passed through the ventral surface of the foot, through the os calcis and upward into the intramedullary canal of the tibia. With a screw the scaphoid is fixed to the tibia. Excessive bone chips from the operation are denuded of their cartilage and packed about the junction of the os calcis scaphoid bone and the tibia.

After Treatment.—With the foot at a right angle to the leg and the knee flexed to 135 degrees, the extremity is immobilized by a cast from the groin to the toes. The Steinmann pin which protrudes from the bottom of the foot, is incorporated in the cast. A large window is cut in the cast to allow for swelling. At the end of four weeks, the cast is changed the Steinmann pin removed and immobilization is continued for another six weeks. If union appears to be solid after four weeks in a short walking cast, a brace with no joint at the ankle may be substituted. The ankle should be protected for at least eight to twelve months.

In view of the decrease in height, and stiffness and inelasticity of the ankle joint incident to calcaneotibial fusion, Blair has suggested a new approach to this problem. The comminuted fragments of the body of the astragalus are removed and a sliding graft is brought from the anterior surface of the tibia into the remnant of the head and neck, in an attempt to obtain fusion across this area. An insufficient number of cases has been reported from which to draw definite conclusions as to the practicability of this procedure. Blair points out the advantages of the method as follows: the outward appearance of the foot is not changed; backward displacement is not necessary, there is no



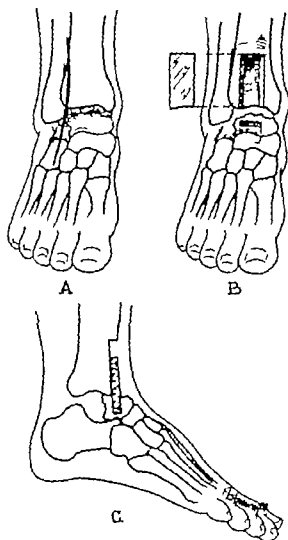

Figs. 282.—Blair fusion operation for comminuted fractures and fracture-dislocations of body of astragalus. *A*, Line of skin incision. *B*, Sliding graft removed from distal anterior surface of tibia. Comminuted fragments excised. *C*, Graft embedded in slot in neck of astragalus. (From Blair H. C. *Ann. J. Surg.* 26: 27, 1913.)

shortening of the extremity the relationship of the foot and ankle remain more or less normal and the weight-bearing thrust is placed on more or less normal, undisturbed joint tissue. Further he states that there is no tendency toward the development of any lateral deformity of the foot on the leg. Following this operation, there is still some slight flexion and extension of the foot on the leg, the two subastragalar facets and the astragaloscaphoid joint allowing a rocking motion of greater or less degree.

Technic (Blair).—The ankle is exposed through an anterolateral incision (p. 187). The fragments of the fractured astragalus body are removed

though the head and neck fragment is left undisturbed. A sliding graft one inch wide and two inches long is then removed from the anterior aspect of the tibia, and the cartilaginous tip on the end of the graft is removed. The graft is then introduced into a previously prepared hole in the neck of the astragalus. The hole is about three-fourths inch deep and is sufficiently large to admit the end of the graft. With the ankle at 100 degrees' equinus, the upper end of the graft is fixed to the tibia. Cancellous chips of bone are packed about the distal end of the graft.



Fig. 282.—Ten years after Blair fusion. (Courtesy of Dr. Harry Blair.)

After Treatment.—A cast is applied from the groin to the toes, with the knee in extension. After ten to fifteen days, the cast is removed and a new non-padded walking cast is applied. The patient is encouraged to walk as soon as he is able to bear weight.

OS CALCEI

The treatment of fractures of the os calcis is predicated upon the types of the fractures. For practical purposes, these may be classified as follows:

Type I—Isolated or single fractures, located in the body or tuberosity, with little displacement, and without extension into the articular surfaces. The simple application of a plaster case, with early weight bearing is adequate, with one exception—avulsion fractures of the tuberosity which include the attachment of the tendo achillis should be replaced and fixed with a Vitallium screw under direct vision. Avulsion fractures of the tuberosity should not be confused with

the small triangular V fractures which take place at the posterior superior border of the os calcis, these do not include the attachment of the tendo achillis. The tendon is inserted into the os calcis at a lower level.

Type II—Linear, or comminuted fractures of the body or tuberosity of the os calcis with displacement of the fragments, but without extension into the articular surfaces of the subastragalar joint. In this group, manipulative reduction, with or without pin fixation, is necessary. The disability however, is usually not prolonged and the end result is relatively satisfactory.

Type III—Severe crushing injury to the os calcis, with impaction and displacement of the subastragalar articular surfaces. Usually the tuber angle of the os calcis is lost the body of the os calcis is shortened and broadened and portions of the articular surface may be deprived of blood supply leading to aseptic necrosis. In this group there are two courses of procedure (a) early arthrodesis, as advocated by Conn and Harris, and (b) treatment by the Böhler Cotton, or other conservative measures, to be followed by late arthrodesis (p 523) if necessary. We pursue the latter course.

Harris observes that fractures through the joint surface, and aseptic necrosis in one or more of the fragments are so certain to produce permanent disability that these cases should be treated early by subastragalar fusion. Before undertaking fusion however one should be certain that no varus deformity is present. The operation is carried out ten days after the primary reduction by Gallie's method (p 524) through a posterior window in the cast the transfixing wires are left intact. He uses a graft from the posterior surface of the tibia, just above the ankle joint. Following the most severely comminuted fractures of the os calcis a painless, useful foot has been restored within a period of six months by this procedure.

J S Speed and Stewart have recently analyzed the fractures of the os calcis in this clinic. From these results they believe that most surgeons are unduly pessimistic regardless of the type of treatment given if the functional results are evaluated after four or five years, they are surprisingly good. The majority of patients are able to pursue any type of work. Many of those who had considerable residual deformity either obtained spontaneous subtalar fusion or had a relatively painless subtalar joint despite traumatic arthritis.

In view of the surprisingly good functional results which have been observed in patients who were treated conservatively and followed over a period of five years or longer it is difficult to formulate the indications for surgical fusion. Neither the type of fracture nor the period of time during which disability is persistent following injury determines the exact indication for surgical fusion. It would seem advisable that, so long as the functional capacity of the foot is improving and the patient can engage in reasonable physical activities, surgical fusion may be postponed indefinitely. The indications for surgical fusion, even in late cases, is influenced materially by the patient's financial and psychological condition. When the condition of the foot becomes static, the patient is definitely disabled, and is financially dependent, surgical fusion offers a positive and quick solution to the problem. Certain minor fractures involving the articulation, with persistent astragalar pain and limited motion, also should be fused after careful study. Many of these injuries are more disabling than would appear from the physical and roentgenologic examination.

FRACTURES OF THE ANKLE

In fractures of the ankle only the slightest variations from normal anatomy are compatible with good function of the joint. Post reduction roentgenograms should be studied with the following considerations in mind (a) whether the normal relations of the ankle mortise are restored, (b) whether the weight bearing alignment of the ankle is at a right angle to the longitudinal axis of the leg, and (c) whether the contours of the articular surface are as smooth and regular as possible. Surgery is warranted if closed procedures have failed to satisfy these requisites and the desired end results may reasonably be expected by open reduction. With a few exceptions, surgery will not be in order until conservative measures have been tried and have failed either to secure or maintain reduction.

Bimalleolar, or Pott's Fracture

If bimalleolar fractures cannot be reduced satisfactorily the internal malleolus is usually the fragment which should be stabilized by internal fixation, thereafter the fibular fracture may be easily reduced by maneuvers against the stable and fixed internal malleolus. Conservative procedures fail most often when both malleoli are fractured transversely at the approximate level of the articular surface of the tibia.

Internal Fixation of the Medial Malleolus—A longitudinal incision two inches in length is made over the medial aspect of the ankle joint. If the incision is carelessly made, the sheath of the posterior tibial tendon will be opened unnecessarily or the tendon may even be lacerated. Usually the distal fragment of the internal malleolus is in a forward or anterior position frequently, a small fold of periosteum is interposed between the fracture surfaces. With a towel clip the detached malleolus is brought into normal position and maintained while a hole is drilled in a proximal and lateral direction into the metaphyseal region of the tibia. Thereafter a screw of proper length is inserted. Roentgenograms should be made to verify the position of the screw and both malleolar fragments before the wound is closed.

Fractures of the internal malleolus associated with diastasis of the distal tibiofibular joint may require additional fixation by a screw placed transversely across the distal tibiofibular joint (p 343).

After Treatment.—(See p 394.)

Internal Fixation of the Lateral Malleolus—The external malleolus and lower end of the fibula are exposed through an anterolateral longitudinal incision. The distal end of the external malleolus is exposed by splitting the fibers of the external lateral ligament of the ankle joint longitudinally. With the foot in marked inversion a large Kirschner wire is introduced directly into the distal fragment, in line with the longitudinal axis of the intramedullary canal of the fibula. When the point of the guide wire emerges at the fracture site, the distal and proximal fragments are properly apposed and the pin is introduced for a distance of four inches up the proximal fragment. The position of the fragments should be verified by roentgenograms. The excessive wire is

nipped off with a wirecutting instrument, one-fourth inch of the wire allowed to protrude. The protruding portion of the wire is then bent angle to prevent migration of the wire up the intramedullary canal, a facilitate its removal at a later date

After Treatment.—(See p 394.)

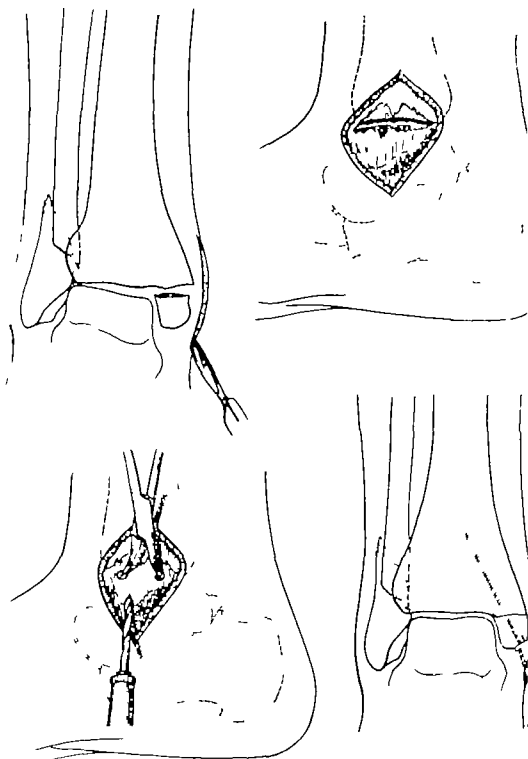

Fig. 284.—Bimalleolar fracture with lateral displacement and eversion of foot. Re-
 ment of internal malleolus and fixation with screw provides stable point for inversion of
 and ankle, to correct fracture of external malleolus.

Trimalleolar, or Cotton's, Fracture

In fractures about the ankle joint a larger number of trimalleolar (Cotton type) fractures will require open operation than any other. In addition to the fractures of the internal malleolus and fibula, the posterior lip of the articular surface of the tibia is fractured and displaced allowing backward and lateral displacement and eversion of the foot occasionally the internal malleolus may be intact.

The indications for open reduction depend chiefly upon the size of the posterior tibial fragment. If the posterior fragment consists of less than one third of the articular surface, reduction may ordinarily be accomplished and maintained. Frequently the posterior fragment will remain in a slightly proximal position. This is of no consequence if the anterior segment of the tibia is sufficiently large to provide a stable weight bearing surface and the astragalus can be maintained in proper relation with the anterior portion of the tibial articular surface. Even a slight degree of posterior subluxation, however, is not acceptable.



FIG. 215.—Cotton's fracture. The tibial fragment involves approximately one-half of articular surface held in anatomic position by one wire nail. Excellent functional result.

If the posterior fragment consists of one third or more of the articular surface, open reduction and internal fixation will usually be necessary. Otherwise, posterior subluxation is likely to recur. The posterior and proximal displacement of the tibial fragment creates an offset, or step-cut arrangement at the fracture site. With the foot displaced posteriorly, this irregularity in the articular surface of the tibia is brought to bear upon the weight bearing surface of the astragalus, shaving and creasing it with motion and weight-bearing until sooner or later a severe traumatic arthritis develops.

Internal Fixation of Posterior Malleolus.—The skin and superficial fat are incised medial to the tendo achillis for a distance of three inches. The tendon is retracted laterally and dissection continued in the midline down to the posterior capsule of the joint. The flexor hallucis longus tendon which traverses the

posterior capsule from without inward, is retracted medially. The normal articular relation between the astragalus and tibia is established by forward traction on the foot, followed by adduction and inversion. The upward displacement of the posterior lip of the tibia is then corrected by traction with a towel clip, and the correction maintained by the insertion of two rustless steel nails or a screw from below upward and forward through the fragment and shaft of the tibia. Thereafter satisfactory alignment of the external and internal malleoli can generally be effected by manual force. To insure proper relationship between all surfaces, roentgenograms are made while the patient is on the table. If restoration is unsatisfactory, further operative procedures may be employed as described above for bimalleolar fractures. An unstable internal malleolus is usually responsible. Rather than extend the posterior incision around to the internal malleolus, a separate small longitudinal incision should be utilized. Healing of the incision is more likely to take place primarily.

After Treatment.—With the knee in flexion and the foot in mild equinus and inversion, the extremity is immobilized in a cast from the mid thigh to the toes. To allow for postoperative swelling a window is cut in the cast over the dorsum of the foot and ankle. Roentgenograms are made immediately and again after the elapse of one week to verify the position of the fragments in the cast. Six weeks postoperatively a walking boot cast is applied and slight weight bearing permitted with the aid of crutches. Ten weeks after operation, if union has progressed satisfactorily an ankle brace, with an inner T strap to prevent eversion of the foot is fitted. An arch support of leather and cork, or steel, is also worn to insure further slight inversion of the foot. The brace should hold the joint rigid for one month before motion is allowed in the ankle, and should be worn thereafter for an additional three months. The use of the arch support should be continued for six months.

Fracture of the Anterior Margin of the Tibia at the Ankle Joint

Fractures of the anterior margin of the tibia present essentially the same problems as those of the posterior margin though in reverse. They differ however in one respect: fractures of the anterior margin usually are produced by a fall from a height, wherein the foot and ankle are forcibly dorsiflexed. As a consequence comminution, compression or crushing of the articular surface of the tibia is likely to be more severe. Thus, anatomic restoration of the articular surface of the tibia may not be possible. When necessary associated fractures of the internal malleolus are treated as described above.

Technic.—The fracture site is exposed through an anterolateral incision three to four inches in length (p. 137). The extensor tendons are retracted medially and dissection is continued until the entire anterior surface of the ankle joint is adequately exposed. Small, loose fragments of bone are removed, as much as possible of the articular surface intact being preserved. The anterior subluxation of the ankle having been reduced, the large anterior triangular fragment is apposed to the shaft of the tibia in anatomic position and transfixed with a screw.

After Treatment.—A boot cast is applied with the foot and ankle in the neutral position. Four weeks postoperatively a boot cast is applied and weight bearing begun. A brace with a rigid joint at the ankle is fitted eight weeks after operation, free motion being permitted four weeks later.

Explosion Fractures of the Ankle

Explosion fracture of the ankle usually is produced by a fall from a height and consists of a comminuted fracture of the ankle joint, as well as a fracture of the lower third of the tibia. If comminution is excessive open reduc

Fig. 288.—A Comminuted fracture of anterior margin of ankle joint with fracture of internal malleolus. B After open reduction and internal fixation. Comminution is usually so extensive that a perfect anatomic restoration is impossible.

tion is impractical. The small fragments resemble the pieces of a jigsaw puzzle, and although they may be assembled fairly well they are too small for transfixion with any type of fixation. The fragments are lined up anatomically as possible by closed methods. Fusion of the ankle joint will probably be necessary later.

Frequently the pattern as seen in the lateral view assumes a T-shape. If re-establishment of the continuity of the ankle joint is possible, open reduction is indicated. Reduction and fixation, as described previously for fractures of the ankle and for fractures of the shaft of the tibia, are applicable. Exposure of the entire fracture site is best obtained by an incision beginning on the anteromedial aspect of the tibia at the middle or lower third, and extending distally to a point just below the internal malleolus. Through this incision, usually the two main fragments of the tibial metaphysis may be apposed and transfixed and the internal malleolus or other small fragments may be reattached. If necessary, additional exposure of the ankle joint may be obtained by a short anterolateral incision.

Even though a fairly satisfactory anatomic reconstruction is accomplished, in many of these cases fusion will eventually be required because of severe contusion and bruising of the articular surfaces, and consequent degeneration and traumatic arthritis.

SHAFT OF THE TIBIA

Fractures of the shaft of the tibia cannot be treated by any definite rule. All factors discussed in the introduction to this chapter must be considered in each case. Closed methods are preferred in transverse fractures if they can be hooked in a stable position. Many oblique fractures heal quite satisfactorily by conservative measures. However they must be observed regularly displacement and shortening may occur with a commensurately poor result. If maintenance of position is improbable oblique or spiral fractures are treated by open reduction and internal fixation in preference to skeletal traction or extra skeletal fixation. Thereby anatomic reposition is assured, the period of hospitalization is minimized and the results are uniformly good. If an oblique fracture is short, allowing only one transfixion screw fixation is improved by the addition of a plate. If two or more screws can be placed across an oblique or spiral fracture, fixation is usually adequate. Fractures with a single large butterfly fragment i.e. two long oblique surfaces, may be treated in a similar manner.

The tibia lends itself less readily to intramedullary fixation than some of the other long bones one of the principal advantages is lost namely early mobilization. Fixation of a fractured tibia with an intramedullary pin is seldom firm enough to prevent rotational or torsional movements. Thus, some form of external fixation should augment the intramedullary pinning. For the pin to extend sufficiently beyond the fracture site to produce stability the indication for this method must be limited to those fractures of the middle and upper thirds, the middle and lower thirds, or between these two limits. There is little reason for using the method for an ordinary long oblique or spiral type of fracture. These respond too well to transfixion with screws. The desirability of intramedullary pinning of transverse fractures of the middle third may be

questioned. Usually, these may be treated successfully by conservative measures, or by fixation with a plate and screws. In segmental or third segment fractures of the tibia, however, an intramedullary pin provides a more efficient form of fixation than any other. In this group, the use of plates and screws are notoriously attended by a relatively high percentage of nonunion particularly those of the distal segment. By use of the intramedullary pin, alignment and position may be maintained, yet the normal tonicity of the muscles will still telescope the fragments as absorption occurs.

In fractures of the tibia of more than three or four weeks' duration, especially in the middle and lower thirds, open reduction and internal fixation must be supplemented by an osteogenic factor. This may be accomplished by the use of a routine onlay bone-graft procedure or if a metal plate and screws are utilized, cancellous bone from the ilium may be added.

Long Oblique or Spiral Fractures of the Tibia

Transfixion by Screws.—An incision five inches in length is made just lateral to the crest of the tibia the line of fracture is thus avoided. Dissection is carried down to the crest and the periosteum is incised longitudinally. The anterior group of muscles is displaced from the lateral aspect of the tibia

Fig. 17.—A Long spiral fracture of tibia. B and C Anatomic position maintained by two Vitallium screws.

tion is impractical. The small fragments resemble the pieces of a jigsaw puzzle, and although they may be assembled fairly well, they are too small for transfixion with any type of fixation. The fragments are lined up anatomically as possible by closed methods. Fusion of the ankle joint will probably be necessary later.

Frequently the pattern as seen in the lateral view assumes a T-shape. If re-establishment of the continuity of the ankle joint is possible, open reduction is indicated. Reduction and fixation, as described previously for fractures of the ankle and for fractures of the shaft of the tibia, are applicable. Exposure of the entire fracture site is best obtained by an incision beginning on the anteromedial aspect of the tibia at the middle or lower third and extending distally to a point just below the internal malleolus. Through this incision usually the two main fragments of the tibia metaphysis may be apposed and transfixed and the internal malleolus or other small fragments may be reattached. If necessary additional exposure of the ankle joint may be obtained by a short anterolateral incision.

Even though a fairly satisfactory anatomic reconstruction is accomplished, in many of these cases fusion will eventually be required because of severe contusion and bruising of the articular surfaces, and consequent degeneration and traumatic arthritis.

SHAFT OF THE TIBIA

Fractures of the shaft of the tibia cannot be treated by any definite rule. All factors discussed in the introduction to this chapter must be considered in each case. Closed methods are preferred in transverse fractures if they can be hooked in a stable position. Many oblique fractures heal quite satisfactorily by conservative measures. However they must be observed regularly. Displacement and shortening may occur with a commensurately poor result. If maintenance of position is improbable oblique or spiral fractures are treated by open reduction and internal fixation in preference to skeletal traction or extra skeletal fixation. Thereby anatomic reposition is assured, the period of hospitalization is minimized, and the results are uniformly good. If an oblique fracture is short allowing only one transfixion screw fixation is improved by the addition of a plate. If two or more screws can be placed across an oblique or spiral fracture fixation is usually adequate. Fractures with a single large butterfly fragment i.e., two long oblique surfaces, may be treated in a similar manner.

The tibia lends itself less readily to intramedullary fixation than some of the other long bones. One of the principal advantages is lost, namely early mobilization. Fixation of a fractured tibia with an intramedullary pin is seldom firm enough to prevent rotational or torsional movements. Thus, some form of external fixation should augment the intramedullary pinning. For the pin to extend sufficiently beyond the fracture site to produce stability the indication for this method must be limited to those fractures of the middle and upper thirds, the middle and lower thirds, or between these two limits. There is little reason for using the method for an ordinary long oblique or spiral type of fracture. These respond too well to transfixion with screws. The desirability of intramedullary pinning of transverse fractures of the middle third may be

questioned. Usually, these may be treated successfully by conservative measures, or by fixation with a plate and screws. In segmental or third segment fractures of the tibia however, an intramedullary pin provides a more efficient form of fixation than any other. In this group, the use of plates and screws are notoriously attended by a relatively high percentage of nonunion, particularly those of the distal segment. By use of the intramedullary pin, alignment and position may be maintained, yet the normal tonicity of the muscles will still telescope the fragments as absorption occurs.

In fractures of the tibia of more than three or four weeks' duration, especially in the middle and lower thirds, open reduction and internal fixation must be supplemented by an osteogenic factor. This may be accomplished by the use of a routine onlay bone-graft procedure or, if a metal plate and screws are utilized, cancellous bone from the ilium may be added.

Long Oblique or Spiral Fractures of the Tibia

Transfixion by Screws—An incision five inches in length is made just lateral to the crest of the tibia, the line of fracture is thus avoided. Dissection is carried down to the crest and the periosteum is incised longitudinally. The anterior group of muscles is displaced from the lateral aspect of the tibia.

FIG. 237.—A Long spiral fracture of tibia. B and C Anatomical position maintained by two transfixing screws.

tion is impractical. The small fragments resemble the pieces of a jigsaw puzzle, and although they may be assembled fairly well they are too small for transfixion with any type of fixation. The fragments are lined up as anatomically as possible by closed methods. Fusion of the ankle joint will probably be necessary later.

Frequently the pattern as seen in the lateral view assumes a T-shape. If re-establishment of the continuity of the ankle joint is possible, open reduction is indicated. Reduction and fixation, as described previously for fractures of the ankle and for fractures of the shaft of the tibia, are applicable. Exposure of the entire fracture site is best obtained by an incision beginning on the anteromedial aspect of the tibia at the middle or lower third, and extending distally to a point just below the internal malleolus. Through this incision usually the two main fragments of the tibial metaphysis may be apposed and transfixed and the internal malleolus or other small fragments may be reattached. If necessary additional exposure of the ankle joint may be obtained by a short anterolateral incision.

Even though a fairly satisfactory anatomic reconstruction is accomplished, in many of these cases fusion will eventually be required because of severe contusion and bruising of the articular surfaces and consequent degeneration and traumatic arthritis.

SHAFT OF THE TIBIA

Fractures of the shaft of the tibia cannot be treated by any definite rule. All factors discussed in the introduction to this chapter must be considered in each case. Closed methods are preferred in transverse fractures if they can be hooked in a stable position. Many oblique fractures heal quite satisfactorily by conservative measures. However they must be observed regularly. Displacement and shortening may occur with a commensurately poor result. If maintenance of position is improbable oblique or spiral fractures are treated by open reduction and internal fixation in preference to skeletal traction or external skeletal fixation. Thereby anatomic reposition is assured, the period of hospitalization is minimized, and the results are uniformly good. If an oblique fracture is short allowing only one transfixion screw fixation is improved by the addition of a plate. If two or more screws can be placed across an oblique or spiral fracture fixation is usually adequate. Fractures with a single large butterfly fragment i.e. two long oblique surfaces may be treated in a similar manner.

The tibia lends itself less readily to intramedullary fixation than some of the other long bones one of the principal advantages is lost, namely early mobilization. Fixation of a fractured tibia with an intramedullary pin is seldom firm enough to prevent rotational or torsional movements. Thus, some form of external fixation should augment the intramedullary pinning. For the pin to extend sufficiently beyond the fracture site to produce stability the indication for this method must be limited to those fractures of the middle and upper thirds, the middle and lower thirds, or between these two limits. There is little reason for using the method for an ordinary long oblique or spiral type of fracture. These respond too well to transfixion with screws. The desirability of intramedullary pinning of transverse fractures of the middle third may be

fragment and proximal fragments are then aligned with each other and with the plate and screws are inserted into the distal fragment

After Treatment.—(See p 398)

Segmental, Comminuted, or Third Fragment Fractures

For these fractures, intramedullary pins provide efficient fixation. For the tibia Küntscher intramedullary pins should be available in diameters of 7 to 8 millimeters, and in lengths from 24 to 36 centimeters. The most commonly used lengths are from 28 to 34 centimeters



Fig. 282.—Compound segmented fracture of tibia treated by intramedullary fixation. Wound became infected. Intramedullary pin left in place. Proximal fracture united. Intramedullary pin removed. Bone graft of distal fracture was required before union was obtained.

Technic.—Following exposure of the fracture site (p 397) a two-inch longitudinal incision is made over the upper end of the tibia just medial to the tibial tubercle. The bone is exposed subperiosteally. Three or four holes are then drilled in the anterior cortex of the tibia. With a chisel a slot of sufficient width to allow introduction of the intramedullary nail is created. The nail is then directed at a flat angle, directly into the intramedullary canal down the length of the proximal fragment until it emerges at the fracture site. The fracture is then reduced and the nail is driven into the distal fragment within

exposing the fracture site. So far as possible, the periosteal attachments on the anteromedial surface of the bone are preserved. With the aid of bone forceps, and traction the tibial fragments are rotated until accurately approximated, then held in position by Lane bone-holding forceps. Screws of appropriate length are inserted at a right angle to the longitudinal axis of the leg across both fragments (Fig 273). One should be certain that the screws transfix both fragments.

After Treatment.—With the knee in slight flexion and the ankle in slight equinus a cast is applied from the groin to the toes. After ten days, the position of the fragments is confirmed by roentgenograms. At the end of three to four weeks, the cast is removed to permit examination of the extremity and removal of the stitches. Further roentgenograms are then made to determine whether the alignment has been altered. Thereafter immobilization is continued by means of a new snugly fitting cast. At eight weeks, if the degree of union warrants, the extremity is fitted with a brace which has a drop ring catch at the knee to permit flexion on sitting and active exercise and the patient is allowed to begin walking. The brace generally includes a leather lacer corset from the ankle to the knee, to provide adequate immobilization and to prevent bowing at the fracture site from weight bearing. After another month, free motion of the ankle is permitted in the brace. The extremity should be supported for an additional four to six weeks.

If union of the fractured tibia is not completely solid at the end of eight weeks postoperatively, the extremity should be placed in a third cast with the knee as straight as possible. A rubber sole is incorporated on the bottom of the cast and weight-bearing is gradually resumed. As a rule after one month of weight-bearing in the cast, union is sufficiently advanced to justify the application of a brace. If, after four to five months, union is not completely solid, the institution of surgical measures for delayed union or nonunion may be considered (Chapter X).

Short Oblique or Transverse Fractures

Fixation by a Plate and Screws.—The fracture site is exposed as described above. The periosteum is stripped from the ends of the fragments sufficiently on the lateral and medial aspects to permit the application of bone holding forceps. By traction and angulation, the fragments are apposed in proper alignment. For transverse fractures, a four hole metal plate is placed on the lateral aspect of the tibia and fixed by screws (Fig 273). Before the screws are inserted the fragments are impacted for maximum contact and apposition. The insertion of a screw obliquely across a transverse fracture is neither necessary nor desirable.

It is difficult to get a sufficient grasp on short oblique fragments to hold them in position while a plate and screws are applied. To obviate this difficulty a single transfixion screw is inserted across the oblique fracture the fracture being held absolutely immobile until the screw has been inserted. If the hole must be drilled at a slightly oblique angle to the axis of the tibia, care must be exercised to avoid breaking the drill.

If the oblique fragments are too short for a single transfixion screw the plate should be applied to the proximal fragment with one screw. The distal

From this study, Knight made the following classification

1 External condyle

a Depression of the entire condyle, often associated with a fracture of the neck of the fibula. Complete tears of the medial collateral ligament may be associated with this injury, not infrequently, there are tears of the cruciate ligaments or avulsions of their bony tibial attachment. The tibial plateau is usually less comminuted than those in group (b)

b Lateral displacement of the rim of the tibial plateau with depression and comminution of the central portion of the condyle. This type may also be associated with ligamentous injury

2. Internal condyle

a Depression of the internal condyle, usually without medial displacement of the peripheral rim

3 Inverted T fractures of both condyles

a Comminuted crushing fractures of the entire tibial condyle.

b More severe injury of one condyle than of the other. In this type, the depression and displacement of the most severely injured condyle is more important. the transverse fracture may be ignored so long as the axial alignment of the bone is maintained.

Ordinarily, the damage to the articular surfaces is considerably more extensive than the preoperative roentgenograms would lead one to believe. The bony attachment of one or both cruciate ligaments may be avulsed, lying as free fragments in the joint. Comminuted fragments of the articular surface often lie at angles to their normal plane and may be upside down. The semilunar cartilage is usually torn peripherally and a portion or all of the cartilage may lie between the comminuted fragments.

It is axiomatic that function following fractures involving the surfaces of joints, particularly weight bearing joints, is directly proportionate to the accuracy of restoration of the joint surfaces and re-establishment of length alignment and position. Open reduction of fractures of the condyle of the tibia is indicated when the displacement or depression is so severe as to give rise to varus or valgus deformities, instability, or gross incongruity of the articular surfaces. In all open reductions, regardless of the degree of comminution, the interior of the joint must be exposed and visualized in the roentgenogram.

The trauma which produces the injury is generally sufficient to induce an extreme reaction, accompanied by hemarthrosis of the knee. Contusions and excoriations of the skin are common. Aspiration of the knee joint, skin traction and fixation, with wet dressings about the joint may be necessary for a period of ten days or longer before the reaction subsides to a degree which permits open operation.

Fracture of the Lateral Condyle of the Tibia

An understanding of the mechanism of fractures of the lateral tibial condyle is a necessary requisite to reconstruction. Barr has excellently described this as follows. The cause of fracture of the external condyle is a valgus type of strain on the knee, the ligamentous structures and the muscles on the medial side tending to resist any separation of the medial, tibial and femoral condyles.

one inch of the ankle joint. Roentgenograms are made to ascertain the position of the pin. Prior to closure any rotational deformity or distraction at the fracture site is corrected.

After Treatment.—With the knee slightly flexed, the extremity is immobilized by a cast from the groin to the toes. The cast is bivalved to allow for swelling. Weight-bearing in a walking cast is not allowed until four to six weeks have elapsed. The intramedullary pin should not be removed from the tibia until definite maturity of the callus can be demonstrated and the fracture is solid. This will vary from four to six months.

Böhler permits active exercises, beginning at the second week, but no weight bearing for four weeks. He applies walking casts only following fractures of the lower half of the tibia.

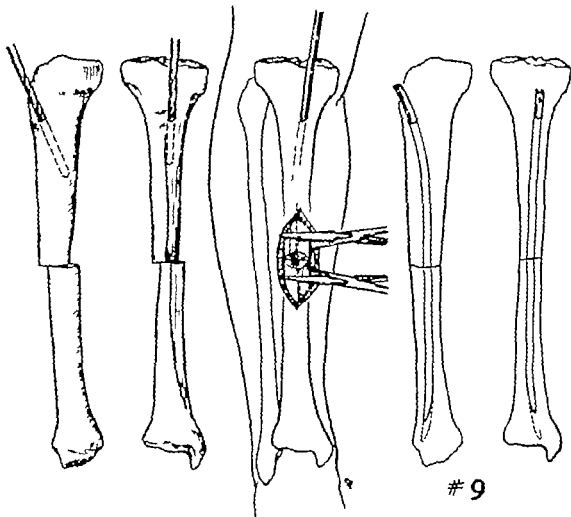

Fig. 290.—Technic of intramedullary fixation of tibia with Kuntze pin.

CONDYLES OF THE TIBIA

Knight, in 1945 reviewed the fractures of the tibial condyles which had been treated at Campbell Clinic. The series consisted of 134 patients, 81 of whom were treated by conservative measures and 53 by operations. The majority were injured either from a high fall or from ordinary torsional or lateral strain on the knee joint; a few had so-called bumper fractures from a blow by an automobile fender or bumper. In elderly individuals, the severity of the fracture was always far out of proportion to the amount of trauma sustained.

The following operative procedure is a combination of the techniques described by Barr and by Knight.

Technic—The incision is begun approximately one inch lateral to the superior pole of the patella, carried distally just lateral to the tibial tubercle thence downward and outward, to end about four inches below the joint line just anterior to the fibula. The lateral edge of the skin flap is reflected until the head of the fibula comes into view. The capsule is then incised usually, the cartilage is torn traumatized or displaced to the degree that meniscectomy is in order. The articular surface of the tibial condyle may then be inspected with relative ease. On the contrary, a well preserved semilunar cartilage need not be indiscriminately removed merely for exposure. The cartilage on the lateral side covers a rather substantial portion of the external condyle and, therefore, acts as a pad between the joint surfaces. Removal of the cartilage increases the gap between the edges of the condyle. If visualization of the articular surface of the condyle is difficult, the cartilage may be divided through its anterior and mesial synovial attachments. Therefore, it can be retracted and later replaced and carefully resutured. In our experience, subsequent derangement has not occurred.

To expose the longitudinal fracture of the lateral condyle, the origin of the extensor muscles is stripped from the anterolateral aspect of the outer condyle through an upside down L-shaped incision. The base of the incision extends laterally from the tibial tubercle for approximately one inch while the vertical limb passes downward two to three inches, just lateral to the crest of the tibia. The muscular origin is then reflected laterally until the fracture line is brought into view. Muscular attachments to the lateral fragment are left intact. Retraction of the lateral fragment affords excellent access to the central portion of the tibial condyle. The loose central fragments are replaced by means of a periosteal elevator or by grasping forceps. After the surface is elevated a defect remains which must be filled with autogenous bone unless this is done. Redisplacement and setting-down may take place. Until recently match stick tibial grafts were utilized being interlaced as a lattice work to form a supporting framework. The condyle of the corresponding femur or the bone bank, however, is an excellent source of cancellous bone. The synovium and subsynovial tissues of the lateral or medial condyle, as the case may be, are split longitudinally and elevated and a lateral cortical window is removed. The required amount of cancellous bone may then be obtained. The window is replaced in the defect in the femoral condyle and the wound is closed. With an inset the cancellous bone is packed snugly in the defect in the tibial condyle. The lateral fragment is then replaced snugly to lock the articular fragments in a jigsaw puzzle fashion.

Either the Webb type stove bolt or Knowles pins may be utilized for fixation. A Knowles pin being threaded throughout the terminal one inch of its length, and thus serving as in a lag-screw has been found more satisfactory. Moreover the insertion of a Knowles pin may be better controlled than that of a wood screw or a stove bolt. The pin is also easily removed at a later date. The pins must be sufficiently long however to engage the opposite condyle securely. If the cortical bone is unduly fragile and osteoporotic a nut and washer may be inserted on the end of the Knowles pin. Fixation is inserted from the

The lateral femoral condyle drives downward into the weight bearing surface of the lateral tibial condyle depressing the central portion of the articular cortex well below its normal level, into the cancellous diaphyseal portion. In addition, the lateral margin of the articular cortex of the tibia bursts laterally and is associated with a fracture which runs longitudinally down into the shaft of the tibia. This lateral fragment usually is of fairly good size and, if seen from the lateral view is rather triangular in shape, the base of the triangle being proximal. As a rule, this lateral fragment does not displace downward with the comminuted central portion. Instead, the intact fibula tends to serve as a buttress, holding the fragment at the joint level. Less often, the lateral condyle may fracture the fibula at its neck. In this event the lateral condyle may be displaced as one relatively large fragment, with only a slight central depression and comminution.

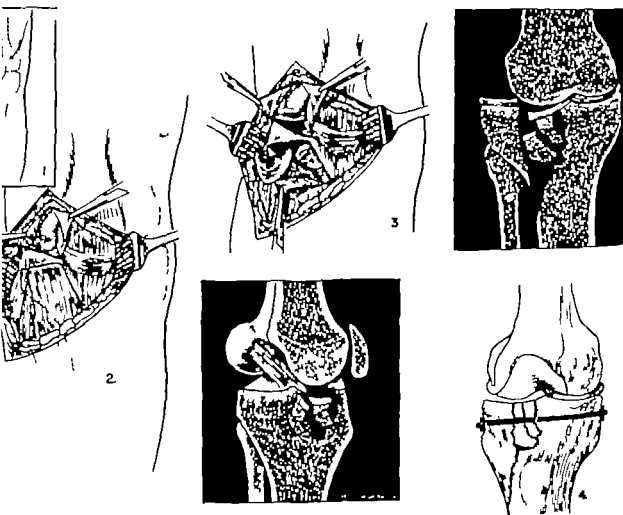

Fig. 290.—Open reduction and internal fixation of fracture of external condyle of tibia (Barr). 1, Skin incision. 2, Capsule of joint incised to permit inspection. L-shaped incision releases origin of extensor muscles. 3, Central portion of articular cortex, usually displaced below normal level of tibial plateau. Lateral margin of articular cortex bursts laterally. 4, After elevation of central portion and fixation with bolt. (From Barr J. R. J. A. M. A. 115: 1622, 1940.)

Barr is of the opinion that conservative treatment may suffice if the displacement is less than one-fourth inch. If displacement is more than one-fourth inch we believe open reduction should be employed.

The end results are commensurate with the age of the patient and the accuracy of the reduction. Although the comminution may prevent exact restoration of the joint surface, function is satisfactory if the plateau is restored. Roentgenograms seldom reveal perfect restoration of the contour of the tibial condyle. In a large number of patients, particularly young individuals, a stable joint with a serviceable range of motion may be anticipated.



Fig. 292.—A, Fracture of condyles of tibia. Displaced fragment includes all of medial condyle and a portion of lateral condyle. B, Reduction maintained by Vitallium nail and Webb store bolt.

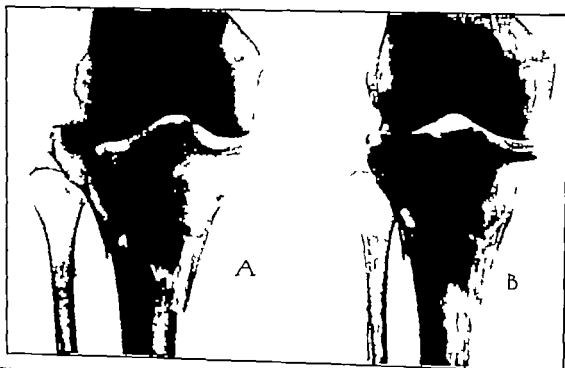

Fig. 293.—A, Comminuted, inverted Y fracture of condyles of tibia. B, After open reduction.

lateral aspect of the lateral fragment, directly transverse to the longitudinal axis of the leg and in a posterior and medial direction, emerging through the medial tibial cortex just posterior to its subcutaneous surface

If the fracture consists of only one large triangular segment, with slight or no comminution and little central depression, mere replacement of the fragment and fixation is adequate. If there is little displacement of the peripheral rim, the central depression of the condyle being the predominating deformity, an anterior cortical window its upper edge about one-half inch below the articular surface, is removed. A small thin-bladed osteotome is then introduced through the window into the cancellous sub-chondral bone and the depressed portions of the articular surface are elevated to their normal level. Thereafter, the defect is filled with cancellous bone, as described above



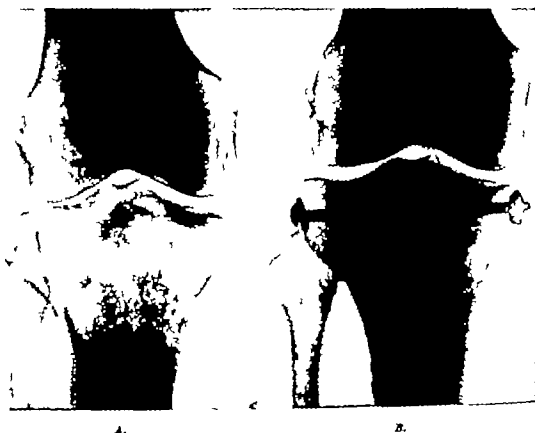

Fig. 181.—A. Typical fracture of external condyle of tibia. B. After open reduction and fixation, tibial plateau has been restored.

After Treatment.—The knee is immobilized and a cast is applied from the groin to the toes maintaining the joint in slight flexion and in a varus position. After two weeks, the cast is bivalved and the stitches are removed. Physical therapy and quadriceps set-up exercises are then begun. Gentle passive motion of the knee may usually be instituted at three weeks. Four to six weeks post-operatively if union progresses satisfactorily, the patient is allowed to walk with crutches, the leg being maintained in a drop-ring knee brace. Weight bearing is not permitted for from ten to twelve weeks following operation. A night splint should be worn to hold the knee in full extension until the quadriceps muscle regains sufficient power to extend the knee fully and there is no tendency toward flexion contracture.

of the humerus with displacement of the loose fragment between the humerus and ulna. At operation, the capsule of the knee joint was found to be coiled up and pinched between the outer condyles of the femur and tibia. On displacing the capsule laterally the fragment appeared still attached to the external lateral ligament and a part of the biceps tendon. The fragment was replaced and sutured with braided silk. Immobilization was continued for a period of ten weeks. An associated paralysis of the peroneal nerve cleared up during this period.

PATELLA

A review of the literature reveals a wide diversity of opinion as to the proper treatment of a fractured patella, particularly with reference to patellectomy.

In 1937, Brooke presented a revolutionary idea in suggesting that the patella was a phylogenetic inheritance and not a functional organ. He stated that although the patella was a sesamoid bone there was no evidence that it developed in the quadriceps tendon in response to function; that the extensor mechanism was more efficient and had more power if the patella was excised. More recently, however, Haxton has made complete studies which refute all of these claims. He delved into the function of the patella from a standpoint of comparative anatomy, human embryology, human anatomy, experimental anatomy, and the clinical results of patellectomy. Haxton reported that any one who had removed a patella could certify that the patella actually gave attachment to the vast majority of the fibers of the quadriceps and patellar tendon; that the bone actually transmitted tension produced by the quadriceps. In experimental studies of patients with and without patellae, he demonstrated that the powers of extension of the knee increased as the joint extends; in other words, more force could be produced with the knee at 150 degrees than at 60, 90, or 120 degrees. This was true despite the law of von Schwann, i.e., that the tension of contraction diminishes as muscle fibers shorten. By comparison of normal subjects with patients who had had patellectomies, it was shown that patellectomy is followed by a loss of a greater part of this increase as the knee is extended. Since the extended position of the knee is the most important, one may conclude that patellectomy definitely impairs the efficiency of the quadriceps mechanism. This decrease, however, may not be sufficient to interfere with ordinary activities.

There are other objections to the indiscriminate use of patellectomy for all fractures of the patella. Although motion in the knee may be regained fairly rapidly, the strength of the quadriceps mechanism returns slowly. The obvious atrophy of the quadriceps muscle as compared with the normal side persists for months after patellectomy, despite diligent efforts to restore this muscle group to normal. An additional disadvantage is the loss of the protective action of the patella to the knee joint. Wess and Davies call attention to a complication following patellectomy which has received relatively little attention, namely, pathologic ossification. Thus, they believe accounts for some of the pain and limited motion which follows excision of the patella. These observers state that the smaller ossifications are probably of no clinical significance. In two of their cases, however, the new bone formation was sufficient to cause a loss of elasticity of the quadriceps tendon and thus a loss of flexion in the knee joint. In these, return of function was prolonged.

Fracture of the Medial Condyle of the Tibia

The principles of treatment of fractures of the internal condyle are similar to those followed in reduction of fractures of the lateral condyle.

Fractures of Both Condyles of the Tibia, or Inverted Y or T Fractures

Reduction of this fracture is extremely difficult. Even with a satisfactory reduction there may be considerable residual traumatic arthritis as a result of incongruity of the articular surfaces. If one condyle is displaced more severely than the other the transverse fracture and the least displaced fragment are disregarded, and treatment is carried out as described for fractures of the lateral condyle of the tibia. If the axial alignment of the least displaced fragment is not satisfactory, open reduction and fixation must be carried out as described below. A rather extensive exposure of the knee joint is necessary.

Technic.—Two skin incisions are made as follows: the lateral incision begins one inch lateral to the inferior pole of the patella and extends distally just lateral to the tibial tubercle thence downward and outward, ending approximately four inches below the joint line just anterior to the fibula. The lateral edge of the skin flap is reflected until the head of the fibula comes into view. A second incision is next made on the anteromedial aspect of the knee, beginning at the level of the superior pole of the patella extending distally for three inches beyond the knee joint, and ending on the medial aspect of the leg. The medial aspect of the skin flap is dissected back until the medial condyle of the tibia is readily accessible. The capsule of the joint is then incised both medially and laterally to permit thorough inspection of the joint, and removal of the articular cartilages, if necessary. By retraction of the fragments outward, the joint may be completely exposed. The damage to the internal structures of the knee is handled in much the same manner as that described for fractures of the lateral condyle of the tibia (p. 401). Reduction is accomplished by traction on the leg while the condylar fragments are rotated into position. This procedure may be expedited by the insertion of two Knowles pins into the large fragments on each side the pins being used as levers to rotate the fragments into proper position. Thereafter a carpenter's clamp such as the Böhler clamp for the os calcis, may be utilized to maintain position of the fragments and the necessary counterpressure for insertion of the internal fixation. An adequate number of Knowles pins or stainless steel nails are inserted from cortex to cortex to provide fixation or if preferred, a stove bolt as suggested by Webb may be utilized. The fixation material must be of sufficient length to traverse both fragments completely. Roentgenograms should be made prior to closure of the wound to insure proper apposition of the fractured surfaces and proper placement of the internal fixation.

After Treatment.—The after treatment is similar to that for fractures of the external condyle of the tibia (p. 404), although the initial immobilization in the cast must be maintained for at least six to eight weeks.

FIBULA

Avalulsion Fractures of the Proximal End of the Fibula

Watson-Jones reports one case of rupture of the lateral ligament and an avulsion fracture of the fibula wherein the loose fragment was displaced between the joint surfaces, an injury analogous to fracture of the internal epicondyle

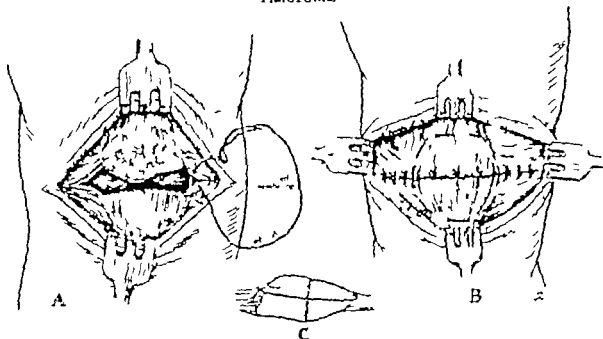

Fig. 234.—Open reduction of fracture of patella. Fixation of fragments by circumferential wire loop. Lateral tears in capsule and synovial membrane repaired with catgut.

Technic (Martin).—A 0.5 mm rustless steel wire is threaded upon a large Gallie needle and inserted transversely from the lateral to the medial side through the quadriceps tendon just above the proximal border of the patella, then passed along the medial border of both fragments midway between the anterior and posterior surfaces. The needle and wire are next passed transversely through the patellar tendon from the medial to the lateral side, in close proximity to the lower border of the patella, thence upward along the lateral aspect of the patella to its proximal and lateral border. The wire *must* be placed close to the patella, particularly above and below, if inserted through the tendons at a distance from the fragments, perfect fixation is lost as the wires may cut the tendons when under tension, permitting separation of the fragments. The fragments are approximated and held in position by a small towel clip as both ends of the wire are drawn tight and twisted together. Approximation and reduction of the fragments, particularly the relation of the articular surfaces, should be confirmed by roentgenograms of the knee in both the anteroposterior and lateral planes. In some cases, the approximation is so complete that the fracture is recognized with difficulty. The redundant wire is then severed and the twisted ends depressed into the quadriceps tendon.

After Treatment.—A posterior gutter splint extending from the groin to the ankle provides sufficient immobilization. After ten days the stitches are removed, and if the condition of the wound will permit, active and passive exercises are begun with the aid of an overhead pulley. Physical therapy is advisable if the patient is beyond forty years of age. On the fourteenth day walking is allowed with crutches as muscle power returns, the crutches are discarded. Ninety degrees of motion usually is present by the end of eight weeks.

Removal of the wire is necessary in a few cases. This is a negligible disadvantage as the loop may usually be located through a small stab wound under local anesthesia the wire is cut at the loop and withdrawn with little difficulty.

In view of the above observations, we subscribe to a middle of the road course in the treatment of fractures of the patella in simple transverse fractures without comminution, the tendon and fractured patella are apposed by a circumferential wire loop as originally described by Denegre Martin if the lower pole of the patella is comminuted, the fragments are removed, though the large fragment is preserved (Thomson) in the presence of excessive comminution of the patella all fragments are excised (Brooke)

If the skin is in normal condition, the operation should be carried out as early as possible. Delay is not only unnecessary but materially impedes recovery and to some extent affects the end results adversely. If contusion or laceration of the skin is excessive special preoperative measures must be carried out. The extremity is placed in a posterior splint with the knee extended, and warm wet dressings of some bland solution, as boric acid or penicillin packs, are applied for a week or ten days, or until the danger of postoperative infection is minimized.

Approach and Technic Common to Most Procedures

A transverse curved incision approximately three inches in length, the apex of the curve over the distal fragment, will give an adequate exposure for reduction of the fracture and repair of the ruptured capsule and synovium. If there is severe contusion of the skin, this area must be avoided by placing the incision either proximal or distal to the routine curve, or a lateral or medial longitudinal approach may be necessary.

The line of fracture is exposed and the extent of the tears in the capsule and synovium on each side is determined. All completely detached particles of bone are removed from the fracture site. The interior of the joint is cleared of sanguineous fluid or blood clots and meticulously inspected for particles of bone. Routine roentgenograms made during the course of the operation will reveal those undiagnosable by inspection.

The ruptured capsule and synovium are released from tension by fixation of the quadriceps and patellar tendons, and are then repaired from the lateral edges toward the midline of the joint with interrupted or mattress stitches of No. 1 chrome catgut.

Transverse Fracture of the Patella

The fragments of a transverse fracture may be fixed by either of the following technics

- (1) circumferential wire loop (Denegre Martin)
- (2) wire loop through both fragments (Magnuson)

Excellent results are obtained by any procedure wherein the articular surface of the patella is accurately apposed and internal fixation is adequate. For uncomplicated transverse fractures, we prefer the circumferential wire loop.

Circumferential Wire Loop

A suture which circumscribes the patella is a particularly effective means of fixation. The technic is relatively atraumatic and may be rapidly carried out. Fixation of the fragments is sufficiently secure to permit early mobilization of the knee.

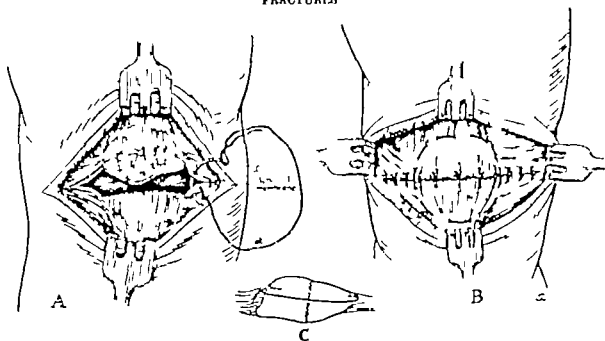

Fig. 294—Open reduction of fracture of patella. Fixation of fragments by circumferential wire loop. Lateral tears in capsule and synovial membrane repaired with catgut.

Technic (Martin)—A 0.5 mm rustless steel wire is threaded upon a large Galie needle and inserted transversely from the lateral to the medial side through the quadriceps tendon just above the proximal border of the patella, then passed along the medial border of both fragments midway between the anterior and posterior surfaces. The needle and wire are next passed transversely through the patellar tendon from the medial to the lateral side, in close proximity to the lower border of the patella thence upward along the lateral aspect of the patella to its proximal and lateral border. The wire *must* be placed close to the patella, particularly, above and below, if inserted through the tendons at a distance from the fragments, perfect fixation is lost, as the wires may cut the tendons when under tension permitting separation of the fragments. The fragments are approximated and held in position by a small towel clip as both ends of the wire are drawn tight and twisted together. Approximation and reduction of the fragments, particularly the relation of the articular surfaces, should be confirmed by roentgenograms of the knee in both the antero-posterior and lateral planes. In some cases, the approximation is so complete that the fracture is recognized with difficulty. The redundant wire is then severed and the twisted ends depressed into the quadriceps tendon.

After Treatment.—A posterior gutter splint extending from the groin to the ankle provides sufficient immobilization. After ten days the stitches are removed, and if the condition of the wound will permit, active and passive exercises are begun with the aid of an overhead pulley. Physical therapy is advisable if the patient is beyond forty years of age. On the fourteenth day walking is allowed with crutches as muscle power returns, the crutches are discarded. Ninety degrees of motion usually is present by the end of eight weeks.

Removal of the wire is necessary in a few cases. This is a negligible disadvantage as the loop may usually be located through a small stab wound under local anesthesia the wire is cut at the loop and withdrawn with little difficulty.

Wire Loop Through Both Fragments

Technic (Magnuson)—With a No 19 drill two holes are made in the proximal fragment, beginning at the medial and lateral borders of the quadriceps tendon, and carried obliquely downward to open on the fractured surface of the patella posterior to a point midway between the anterior and posterior surfaces of the patella. Two corresponding holes are drilled in the distal fragment, their apertures being opposite those in the proximal fragment. A stainless steel 0.5 mm wire is then threaded down through the medial holes and up through the lateral holes. After proper approximation of the patellar fragments, the ends of the wire are drawn taut, twisted together and embedded in soft tissue.

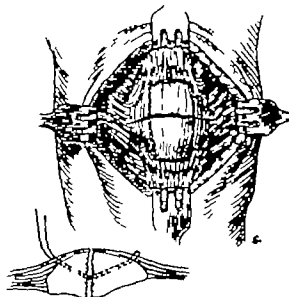

Fig. 294.—Magnuson method of open reduction of fracture of patella.

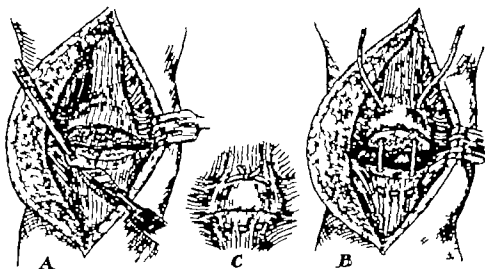

Fig. 295.—Open operation for fracture of patella according to Thomson. Smaller distal fragment of patella is removed. Continuity of patellar tendon restored by strip of fascia lata. (Redrawn from Thomson, J. E. M. *J. Bone & Joint Surg.* 17: 431, 1935.)

Comminuted Fractures of the Distal Half of the Patella

Technic (Thomson)—The comminuted portion of the patella and torn shreds of tendon are removed. Two holes are drilled vertically in the large fragment, opening on the fractured surface just anterior to the articular

cartilage. A strip of fascia lata is excised from the thigh and sutured through the patellar tendon. Each end of the strip is passed upward through its respective drill hole in the large fragment and drawn taut above, and the ends are sutured together. (Stainless steel wire may be substituted for the fascia lata.)

Complete Excision of Patellar Fragments

In the presence of gross comminution, patellectomy, or complete excision of the patella is indicated.

Technic.—The fracture is exposed by a transverse incision as described above (p. 408). The comminuted fragments of the patella are removed from the quadriceps and patellar tendons by sharp dissection. The shredded edges of the tendon are trimmed; the joint is thoroughly inspected for loose fragments, and finally the quadriceps and patellar tendons are approximated by a mattress suture of 0.5 mm. stainless steel wire. The tendon and capsule should be overlapped and pliated to take up the slack from loss of the patella.

After Treatment.—(See p. 409.)

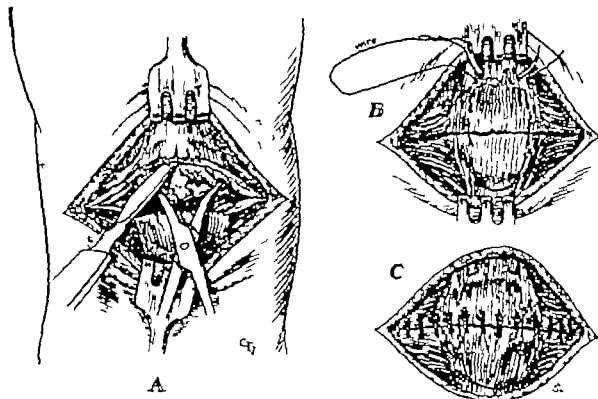

Fig. 29.—Patellectomy for comminuted fracture of patella. A, Fragments exposed and excised through transverse incision. B, Quadriceps and patellar tendons joined by mattress suture of wire. C, Repair completed.

OSTEOCHONDRAL FRACTURES OF THE KNEE

During World War II, attention was called to a lesion which had previously been reported but had received little notice. In a survey by the Army Air Force, approximately 186 cases of loose bodies in the knee joint were studied. In 21 of these, the loose bodies were produced by osteochondral fractures of either the femur or of the patella. Loose bodies from the femoral condyle were usually produced by a direct sharp blow on the margin of the joint. In 15 cases, the fragments originated from the patella, a piece of the articular surface having been sheared off together with a small segment of cancellous bone.

According to Milgram, the mechanism of the injury to the patella is as follows. The patella momentarily subluxates over the outer condyle with sufficient force to score the articular surfaces of the patella and femur. The medial border of the patella is then caught against the prominent edge of the femoral condyle. As the quadriceps muscle snaps the patella back into line, the edge of the femoral condyle rips an osteochondral layer off the inferior and medial edge.

Treatment of osteochondral fractures consists of exposure of the joint, and the location and removal of the loose body. Raw cancellous surfaces on the patella or the femur are smoothed down, and any detached or frayed edges of the cartilage are excised.

Since the area involved is usually relatively small, slight, if any disability will ensue.

LOWER THIRD OF THE FEMUR

In fractures of the lower third of the femur a fairly perfect anatomic reduction is necessary for a successful functional result. This is particularly true if the condyles and the articular surfaces are involved. In contrast to the tibial condyles, compression or depression fractures of the femoral condyles are rare unless a pathologic process with osteoporosis is present. Open reduction is required most often for T fractures, condylar fractures, and epiphyseal separations.

T Fractures of the Condyles of the Femur

Technic.—A lateral incision is made parallel to the shaft of the femur beginning at the knee joint and extending proximally four inches. The distal portion of the iliotibial band and of the vastus lateralis muscle are incised longitudinally. By dissection close to the bone the anterior surface of the femur at the fracture site is exposed, the anterior portion of the vastus lateralis muscle being retracted forward. The suprapatellar pouch is avoided as far as possible. Frequently the shaft of the femur is wedged between the two condyles; in this event, traction on the leg with the knee flexed will displace the shaft. The shaft fragment is temporarily ignored. A six hole stainless steel plate, previously bent to conform to the lateral contour of the lower third of the femur (Fig. 298A) is applied to the lateral surface of the femoral condyle. A Knowles pin of proper length is inserted in the distal hole and drilled into the lateral condyle. Through another incision on the medial side a second Knowles pin is drilled into the medial femoral condyle. Both pins are then used as levers to maneuver the two condyles into proper approximation, reduction being verified by direct visualization. The lateral Knowles pin is next drilled across the fracture site and through the medial condyle. Over its protruding end on the medial side, a nut and washer are applied to further compress and approximate the fragments. This procedure converts the T fracture into a supracondylar fracture. The shaft is now approximated to the condyles and the plate is properly applied to the shaft and fixed by three screws. If possible, a second screw or Knowles pin is introduced at an oblique angle into the condylar fragment.

After Treatment.—The knee is held in 135 degrees flexion and a plaster cast is applied from the toes of the affected side to the crest of the ilium. After four weeks, the cast is bivalved, the stitches are removed and the general align-

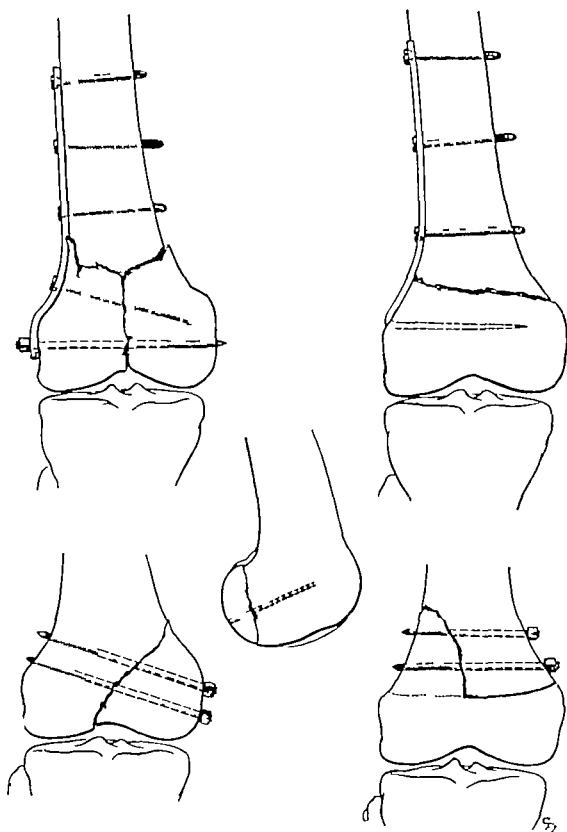

Fig. 288.—Methods of fixation of fractures of lower end of femur. *A* T fracture fixed by bolt, plate, and screws. *B* Supracondylar fracture held in position by a Blount blade plate and screws. *C*, Internal condyle immobilized by two Knowles pins. *D* Partial separation of lower femoral epiphysis immobilized by Knowles pins through metaphyseal portion of bone. *E* Fracture of posterior condyle fixed with one wire nail.

ment of the extremity is observed. Roentgenograms are made to verify maintenance of the position of the fragments. A spica cast is then reapplied, to be worn for an additional six weeks. At the end of ten weeks postoperatively, union is usually sufficiently solid to permit active and passive motion and physical therapy. Convalescence is likely to proceed slowly. In young patients, walking with crutches may be permitted as soon as the knee can be extended sufficiently for the application of a long leg brace with a drop ring catch at the knee. Because of its subcutaneous location at the condyle the metallic fixation must eventually be removed.

The end results depend much upon the age of the patient. Rarely is normal function secured although motion ranging from full extension (180 degrees) to 130-90 degrees flexion is obtained in the majority of cases. Unfortunately movements cannot, as a rule, be instituted early. After long fixation, moreover permanent contractures of the anterior structures or adhesions between the quadriceps tendon and femur may necessitate further operative procedures (Chapter XVI)

Fig. 382.—A. T fracture of condyles of femur. B. Open reduction condyles maintained in position by two wire nails. Shaft placed in apposition with condyles and maintained by cast.

Fractures of the Medial Condyle of the Femur

When only one condyle is fractured, the operation is relatively simple as the shaft of the bone is not involved and internal fixation is sufficiently effective to permit fairly early movement.

Technic.—A longitudinal incision is begun at the knee joint well anterior to the relaxed internal hamstring tendons and extended proximally four inches. The vastus medialis muscle is incised longitudinally and the loose fragment, which may consist of the entire condyle or only the posterior one-half is exposed. Two rustless steel nails or Knowles pins are drilled into the fragments so placed that they may serve as levers for proper reduction. When

anatomic apposition is apparent on direct examination, the pins are drilled across the fracture line at a slight angle to each other for four fifths of their length. Roentgenograms are then made in two planes to verify the correct approximation. If the alignment and position are correct, fixation is completed. The stud on the end of the Knowles pin should be snugly approximated to the medial cortex, while the distal end of the pin should protrude through the opposite cortex by one-eighth to one-fourth inch. The lag screw effect of the Knowles pin produces snug fixation.

After Treatment.—A plaster cast is applied from the toes to the crest of the ilium. After four weeks, the cast is bivalved and active and passive motion and physical therapy are begun. At six weeks postoperatively, walking with crutches is permissible, the knee being protected by a long leg brace. At the end of eight weeks, partial weight bearing in the brace is allowed, and one month later full weight bearing is resumed, the brace being discarded if union is sufficiently firm.

Isolated fractures of the femoral condyle are not often attended by a material degree of residual disability.

When reduction has been accurate, a wide range of motion is regained by this method.

Fig. 269.—A. Fracture of lateral condyle of femur. B. Reduction maintained by two wire nails.

Fracture of the Lateral Condyle of the Femur

For exposure of the lateral condyle of the femur see p. 175. The technique is similar to that followed in reduction of fractures of the medial condyle.

Fracture of the Posterior Condyle of the Femur

The relatively innocuous appearance of this fracture in the roentgenogram belies its importance. As seen in the lateral view, the loose fragment consists of approximately the posterior one-half inch of a condyle, usually the medial

one The loose fragment is devoid of blood supply, and practically its entire surface is covered with articular cartilage. The amount of displacement is minimal (Fig 397)

If the loose fragment is not properly apposed to the main fragment of the condyle, incongruity of the articular surface and aseptic necrosis of the loose fragment follows, with considerable pain and disability. Since the loose fragment is an important part of the articular surface when the knee is flexed to 90 degrees, its removal is not desirable. Treatment consists of exposure and fixation of the fracture in proper position

Technic.—Exposure may be obtained by either the Henderson medial incision (p 144) or by an approach from the posteromedial aspect of the joint in much the same manner as for a cyst or semimembranous bursa. The former is preferable. After exposure of the joint a portion of the origin of the medial head of the gastrocnemius must be incised and the muscle retracted toward the midline for ready access to the posterior aspect of the loose fragment. The loose fragment is properly apposed to the medial condyle and held in position while a stainless steel nail is driven in a posterior anterior direction. After the position has been checked by roentgenograms, the nail is countersunk below the level of the articular surface

After Treatment.—Immobilization is continued only long enough for the wound to heal thereafter active and passive exercises are instituted. Unprotected weight bearing may usually be allowed eight weeks postoperatively

Separation of the Lower Femoral Epiphysis

Operation is seldom necessary for replacement of a displaced lower femoral epiphysis unless the displacement is perfectly reduced, however, there will be pronounced irregularity or cessation of growth on either or both sides of the epiphysis, with subsequent deformity or shortening. The entire epiphysis may be separated, or only a portion may be displaced in connection with an oblique fracture of the lower third of the shaft of the femur. The epiphysis usually is displaced anteriorly

Technic.—The epiphysis is exposed through the lateral incision described above for T fractures of the condyles. The fracture is reduced as nearly as possible by manual traction and leverage, if the use of instruments is necessary to reduction, trauma to the epiphyseal cartilage should be avoided. In terposed soft tissue is removed and the epiphysis gently maneuvered into proper position. Internal fixation is, as a rule inadvisable, since this in itself damages the epiphysis and promotes early fusion of the joint and cessation of growth

After Treatment.—A plaster cast is applied from the toes to the crest of the ilium on the affected side, holding the knee and hip in 135 degrees flexion. As union is generally firm by the end of four to six weeks, active and passive motion and physical therapy may then be instituted. Weight bearing is permitted after eight weeks.

Even though perfect reduction is secured by manual force, there may be some loss of length in the affected extremity when full growth is attained. The amount of shortening will depend upon the age and growth of the patient at the time of injury and whether or not reduction is accomplished immedi-

ately For example, if the patient is twelve years of age and the displacement is corrected promptly, the ultimate loss of length may be one half to one inch If growth is arrested at six to eight years of age, the ultimate difference in length of the limbs may be as great as three inches

Fracture of the Shaft of the Femur With Partial Separation of the Epiphysis

When an oblique fracture of the lower third of the femur extends downward into the epiphysis, the latter is displaced anteriorly remaining attached to a triangular fragment of the metaphysis. The dimensions of the metaphyseal fragments are as a rule ample for efficient internal fixation



Fig. 391.—A, Separation of lower femoral epiphysis. The distal fragment includes a portion of the shaft on the lateral aspect. B Anatomical reduction maintained by two wire nails.

Technic.—The fracture is exposed through a longitudinal lateral incision (p 178) the bony fragment connected with the epiphysis usually being on this side. Reduction is effected by traction and manual force, and the fragments are held in place while two Knowles pins are drilled across the line of fracture proximal to the epiphyseal line.

After Treatment.—(p 416)

Even though perfect reduction is accomplished, development of the epiphysis may be altered as following complete separation of the epiphysis.

SHAFT OF THE FEMUR

The majority of fractures of the shaft of the femur may be treated conservatively Anatomical apposition of the ends of the fragments is not required with even slight contact, nonunion is relatively uncommon a fair margin of er

ror so far as alignment and shortening are concerned, is compatible with good function. The principal disadvantages of conservative treatment are the secondary effects incident to prolonged immobilization, namely, limitation and restriction of motion in the knee joint, or at least a prolonged convalescence before motion in the knee joint is regained and the function of the soft parts approaches normal. Following a fracture of the femur the average period of convalescence is approximately one year. Perhaps this problem in the treatment of fractures of the femur may be solved by the use of intramedullary pins. This method seems to hold great promise for the future.

Open methods may be necessary because of an inability to appose or maintain the fragments properly. The indications for open methods increase with fractures near either extremity of the shaft. Oblique fractures of the shaft may be the occasion for electing open reduction and transfixion screws in preference to more prolonged and less certain technics.

The poor results from the indiscriminate use of plates and screws manifest themselves particularly following application of this procedure to fractures of the shaft of the femur. The inexperienced are prone to make the following mechanical errors: (a) apply plates which are too weak or too short for adequate fixation; (b) insert screws through only one cortex; (c) utilize drills which are too large or drill the holes improperly so the screws are not snugly seated in the bone; (d) apply the fixation so as to permit slight distraction of the fragments.

A common error is the assumption that internal fixation is so stable that one may dispense with external fixation. This leads to bending or breaking of the plate or screws, and a loss of fixation. Frequently this process takes place so gradually that rather marked deformity or malunion of the fracture takes place before the gravity of the situation is realized. The addition of a low-grade infection incident to poor technic creates a major reconstruction problem. Thereafter removal of the plates and screws may be extremely difficult and the bone develops an avascular sclerotic quality for several inches on each side of the fracture site. Also a flare up of infection following subsequent operation is common. Altogether the picture is rather dismal. In summation, we would say that a more conservative attitude should be adopted toward the treatment of fractures of the shaft of the femur than of fractures of any other long bone. Open reduction and internal fixation should never be undertaken unless the surgical environment and technic are ideal.

The methods of fixation for the shaft of the femur are essentially those employed for the other bones, namely: (a) for long oblique or torsional fractures, transfixion by screws; (b) for short oblique or transverse fractures, a plate and screws; (c) for fractures of four or more weeks' duration, particularly if associated with comminution, onlay bone graft; (d) the use of the intra-medullary pin as described below.

The detailed technic of open reduction and internal fixation by the various methods will not be included in this discussion. The approaches to the shaft of the femur are described elsewhere: for the middle third of the shaft, the anterior incision (p. 173) provides the best exposure; for the upper third and lower third, lateral approaches are utilized (pp. 179 and 176). Details as to the application of plates and screws are described on p. 374.

Fig 302.—Torsional, or long oblique fractures of lower third of femur may be adequately immobilized by transverse screws.

Fig. 30A.—Common errors in utilizing plates and screws for internal fixation. A Loss of fixation from inadequate both as to length and strength. Screws inserted through only one cortex. B Plate in

After Treatment.—Immobilization is instituted by a cast extending from the nipple line to the toes on the affected side and to the knee on the opposite side, the hip and knee being maintained in 150 degrees flexion. The position relaxes the pull of the gastrocnemius muscle below and the iliopsoas muscle above. Roentgenograms are made at one, four, eight, and twelve weeks postoperatively to demonstrate the position of the fragments and the progress of union. In adults consolidation is usually not sufficiently advanced to permit active motion and walking until twelve weeks have elapsed. As a rule when walking is permitted, the fracture site is protected for an additional three months by an appropriate brace which extends from the nipple line to the ankle. As soon as plaster immobilization is discontinued physical therapy is instituted, with special attention to the knee. Usually function of the hip and ankle is rapidly restored.

Fig. 204.—External fixation may not be dispensed with until union is solid, also the plate and screw must inevitably bend, break, or pull out of bone. In this case, nonunion, multiple pieces of metal, and a low grade of infection create a serious reconstruction problem.

Skeletal traction in a balanced splint (Fig. 25) also provides a very satisfactory form of after treatment.

Intramedullary Fixation of Fractures of the Femur—A transverse fracture of the middle third of the femur is most favorable for intramedullary fixation. In this fracture, all of the obvious advantages of the intramedullary

method accrue. The femur is relatively straight and the fixation may be introduced in the supratrochanteric region in a direct line with the intramedullary canal. The intramedullary canal is ample to accommodate a large, strong pin. In fractures of the middle third, the pin passes for a sufficient distance above and below the fracture site to provide firm, stable fixation. External fixation is unnecessary and supervised exercises may be begun as soon as the pain and soreness subside. This situation does not exist, however, if the fragments are severely comminuted or if the fracture is not in the middle third. Under the latter conditions, intramedullary pinning must be supplemented by a balanced

Fig. 30A.—Plate of proper dimensions extends well below and above fracture site. Screws traverse both cortices. Internal fixation by plates and screws must invariably be supplemented by some form of external fixation.

splint and by skeletal traction. Unless the pin can extend beyond the fracture site at least four inches on the short side, it should not be used. Fractures in the proximal or distal third which meet these requirements must be supplemented by some form of external fixation. Thereby some of the advantages of the method are obviated.

If the Küntschner femoral pin is utilized it should be available in lengths from a minimum of 28 cm. to a maximum of 52 cm. the intervening lengths varying 2 cm. lengths from 38 to 46 cm. are most widely used. In diameter the pins should be 9, 10, or 11 mm., the small diameters being in the shorter lengths and the larger diameters in the longer lengths. The proper size and length of the

nail should be determined before operation (p 367) If the Hansen-Street diamond-shaped rod is utilized only one diameter is available

In elderly individuals if the femur frequently shows considerable lateral and anterior bowing intramedullary pinning is not applicable

Technic.—The patient is placed on the table in a supine position with a large sandbag beneath the buttock on the affected side Traction is maintained by an assistant while the extremity is draped The entire field should be draped so as to permit easy maneuvering of the entire extremity while preserving a sterile field from the trochanter distally to below the knee throughout the operation, a Kirschner wire through the femoral condyles facilitates the procedure. The

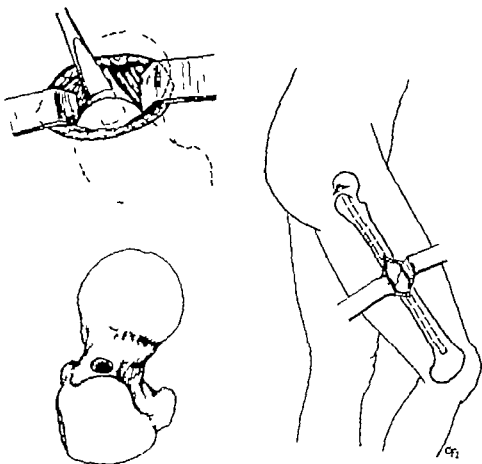

Fig. 308.—Intramedullary fixation of femur with Hansen-Street pins. Diamond-shaped pins inserted in hole in supratrochanteric region. Fracture site exposed and pins driven into distal fragment under direct vision.

fractures of the middle third of the femur are best exposed through an anterior incision (p 173) which is limited to a length just sufficient to expose the ends of the fragments With the hip flexed 45 degrees and the thigh adducted as far as possible, a small incision is made over the trochanter the fascia is incised, and the fibers of the tendinous insertion of the gluteus muscle are divided longitudinally The supratrochanteric portion of the femur is exposed at the junction of the neck and the medial border of the trochanter A hole is created in this area by means of a drill and a gouge The Hansen-Street pin is then introduced in the line of the femur through this hole into the intramedullary portion of the proximal fragment, and driven with a mallet as far as the fracture site With the fragments in their proper rotary relation and in proper align-

ment, the pin is then driven farther into the proximal fragment. Roentgenograms are then made to determine whether the length of the pin is proper before it is driven into the distal diaphysis.

FIG 267.—A, Fracture of femur in a paretic patient. B, Five months after insertion of intramedullary pin. (Courtesy of Dr. D. Street.)

Prior to closure of the wound, any distraction is corrected by a force applied to the flexed knee.

Retrograde Insertion of Künischer Pins for Fractures of the Femur—The preliminaries are carried out as described above. After exposure of the frac-

ture site the distal end of the proximal fragment is lifted out of the wound. The size of the pin is determined by the diameter of the bone at the fracture site. The pin should fit snugly (not too tightly, nor too loosely). A guide pin is then introduced into the intramedullary canal of the proximal fragment and passed through the supertrochanteric region of the femur and out through the skin. A skin incision sufficiently long to allow the insertion of a Küntscher intramedullary pin is next made adjacent to the exit of the pin. The Küntscher pin is superimposed upon the guide pin until it comes into contact with the supertrochanteric region, thereafter, it is driven through the trochanteric region down through the intramedullary canal of the proximal fragment, and out at the fracture site. The guide wire is then removed the fracture reduced, and the intramedullary pin driven into the distal intramedullary canal.

After Treatment.—The extremity is immobilized in a suspended splint for at least two weeks. If the fracture is comminuted or fixation is not stable, this is supplemented by skeletal traction. Exercises are begun at the end of two weeks. The patient is not allowed out of bed, however, until the elapse of six weeks. If callus is adequate, weight-bearing with crutches is allowed at the end of ten to twelve weeks. Intramedullary pins should not be removed until functional changes are evident in the callus and union is definitely established which is usually from six months to one year.

FRACTURES OF THE HIP

Fractures of the hip are divided into two general types: those of the trochanteric region, and those involving the intracapsular portion of the neck of the femur. (Fracture-dislocations of the hip and fractures of the acetabulum are discussed in Chapter VII.) Approximately 80 per cent of both types of fractures takes place in individuals over 60 years of age and both are more common in women than in men (80 to 85 per cent). This is probably due to several factors. Women have a slightly wider pelvis with a tendency to *coxa vara*; they are usually less active and more prone to senile osteoporosis and the life expectancy of a woman aged 60 is five years longer than that of the average man.

The prognosis of the two fractures is entirely different. Fractures of the trochanteric region practically always unite if reduction and fixation are properly carried out and late complications are exceedingly uncommon. A wide area of bone is involved, the major portion of which is cancellous, and both fragments have an adequate blood supply. The question in regard to fractures of the trochanteric region is primarily one of survival. With rare exceptions, if the patient survives the long period of convalescence, the end result will be satisfactory. Fractures of the neck of the femur involve a constricted area wherein there is comparatively little cancellous bone; the periosteum is thin and there is no cambium layer. The blood supply to the distal fragment is usually adequate, though the blood supply to the proximal fragment may be impaired or may be entirely lacking. Because of the impaired blood supply, aseptic necrosis of the head of the femur and late degenerative changes often follow, basilar fractures of the neck are seldom associated with this complication but nonunion is not uncommon.

Our experience with internal fixation has been so gratifying that this procedure is routinely employed for practically all fractures of the hip in adults.

Unless the patient is moribund the indication for internal fixation is inversely proportionate to the general condition of the patient. In fact, internal fixation may offer the only hope of survival. Other than an occasional fracture without displacement, internal fixation should be performed under general anesthesia. The newer methods, such as pentothal work out quite well with a minimum of complications.

TROCHANTERIC FRACTURES

(Subtrochanteric, Peritrochanteric, Intertrochanteric)

The term, trochanteric fracture, is used herein to include any fracture from the extracapsular portion of the neck to a point two inches below the lesser trochanter. In general the type of treatment and internal fixation is practically the same for this entire group though there are little refinements of technic applicable to each region which facilitate reduction and fixation.

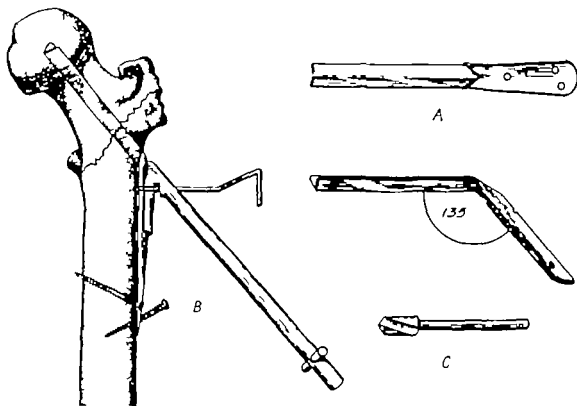

Fig. 108.—Fixation of intertrochanteric fracture by Neufeld nail. A Design of nail. B Relation of pin to fracture inserter in place. C Burr provides hole in cortex for easy insertion of pin. (Courtesy of Dr. A. J. Neufeld.)

The results of closed methods of treatment are satisfactory so far as the fracture itself is concerned. The mortality rate, however, is relatively high. Further following prolonged immobilization, function of the extremity particularly motion in the knee, is regained slowly. In fact, permanent limitation of motion is not uncommon.

J. S. Speed and Boyd have recently studied a comprehensive group of trochanteric fractures treated at the Campbell Clinic by internal fixation with special reference to the mortality and morbidity rates. The mortality rate for trochanteric fractures was 18.7 per cent, approximately 4 per cent higher than for central fractures of the neck of the femur. They attribute this to the fol-

lowing the average patient is slightly older (45 years), trauma required to produce the fracture, is more severe and, finally, the operative treatment is considerably more extensive than for fractures of the neck of the femur.

Internal fixation of trochanteric fractures has undoubtedly reduced the mortality rate and, certainly the morbidity rate. Cleveland has estimated that senile psychosis will develop five times as often if the patient is treated by the use of a cast. Medical complications following internal fixation are materially fewer and less serious than those incident to continuous rest in bed in a body cast. Unquestionably the disadvantages of internal fixation of trochanteric fractures are far outweighed by its advantages.

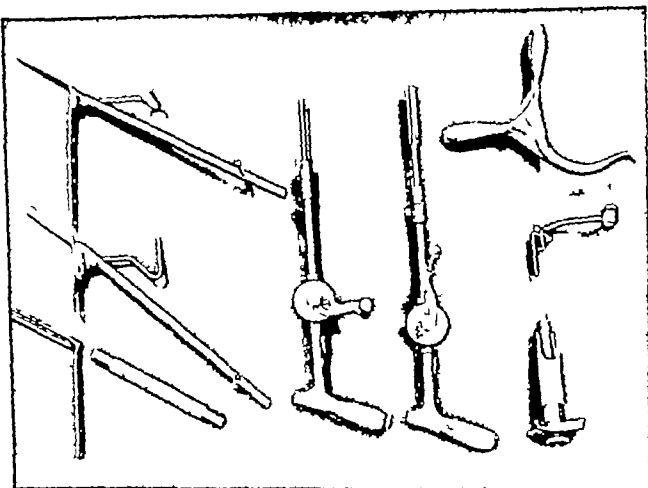

Fig. 103.—Special instruments for fixation of trochanteric fractures; Moore blade plate and inserter Neufeld nail and inserter Jowett nail and impactor drill and guide pin, drill and cannulated reamer. Blunt anvil retractor guide and extractor for Jowett nail.

Various types of nails and pins have been devised to fix trochanteric fractures. One of the early types was devised by Lawson Thornton in 1937. This consisted of a plate one end of which fitted over the head of a Smith Petersen nail and was fixed thereto by means of a screw. Jewett varied this method by welding the blade to a Smith Petersen nail. Moore suggested a blade-type plate. Neufeld devised a V-shaped nail, bent at 135 degrees to conform to the angle of the neck and shaft. In the majority of cases, we have employed either a Neufeld or a Jewett nail. The latter is considerably stronger and will undergo more stress and strain, and thus is preferred for fractures in the region of the

lesser trochanter. Regardless of the location of the fracture the upper portion of the nail must be sufficiently long to be well embedded in the neck and head fragments the distal end of the blade must extend down the shaft well beyond the level of the fracture in order to provide sufficient stability and fixation and obviate the use of external supportive measures.

Many features of treatment are common to this group of fractures. As we proceed, variations in approach and technic will be described for each fracture. Since a great amount of maneuvering is unnecessary there are several advantages to immobilization on a fracture table, in contrast to draping the extremity and hip into the sterile field. Fewer assistants are required, manipulation being reduced to a minimum, the amount of trauma and shock is decreased, maintenance of a more or less constant position means less variables, and facilitates the insertion of the guide pin. Roentgenograms may be made without disturbing or changing the position of the hip, without exposing the surgeon or his assistant to roentgen rays, and without contamination of the sterile field (Fig 80).

Careful preoperative preparation pays special dividends in this group of patients. The operation, particularly on the more distal and comminuted fractures of this group is of considerable magnitude. In obese or muscular individuals, exposure alone is rather traumatic, as the vastus lateralis muscle is split throughout the length of the incision, extensive periosteal stripping is necessary to expose fractures at the level of the lesser trochanter. Retraction of muscles incident to exposure creates considerable trauma. In comminuted fractures of this region, considerable maneuvering and traction may be required to restore all the fragments to their proper position. In young individuals, hemorrhage incident to the muscle-splitting incision and the stripping of the periosteum may be rather excessive and difficult to control. In the more proximal fractures, these problems are less serious, the conditions here being similar to those encountered in nailing of central fractures of the neck of the femur. Chapter I deals with most of the features of the preoperative and postoperative care of these patients. Fractures of the hip should be nailed as soon as the patient's condition will permit, usually twelve to twenty-four hours after injury.

Technic of Internal Fixation of Trochanteric Fractures

Reduction of Fracture—The patient is placed in the supine position with the buttocks resting on a cassette holder (Fig 80). Most of the intertrochanteric or basilar fractures of the neck of the femur may be anatomically replaced by the Whitman or Leadbetter maneuvers. In peritrochanter or subtrochanteric fractures, both extremities are fastened to the foot pieces of the table and sufficient traction exerted to restore length and the normal neck-shaft angle. The affected hip should be abducted to only 150 or 160 degrees; abduction beyond this degree will only cause angulation at the fracture site.

Anteroposterior and lateral roentgenograms are then made to ascertain the degree of reduction. Ordinarily the anteroposterior view will show a quite satisfactory reduction; if not, relatively minor adjustments of the amount of traction and the degree of abduction will correct any discrepancy. The lateral view, however, frequently shows the proximal fragment in a posterior or externally rotated position and in relatively poor contact with the distal frag-

ment. This separation of the fragments takes place as the extremity is rotated. In comminuted peritrochanteric fractures and subtrochanteric fractures, it is usually impossible to lock the surfaces sufficiently to bring the fragments anteriorly as one component. I.e., the distal fragment rotates in and brings the proximal end of the distal fragment into a rather proximal subcutaneous position the proximal fragment retaining its external or posterior position. Aside from basilar fractures of the neck of the femur the poor position as seen in the lateral view does not necessitate reaming of the fracture. Ordinarily, the same position would be reproduced. If any discrepancies in position are corrected under direct vision after exposure of the fracture.

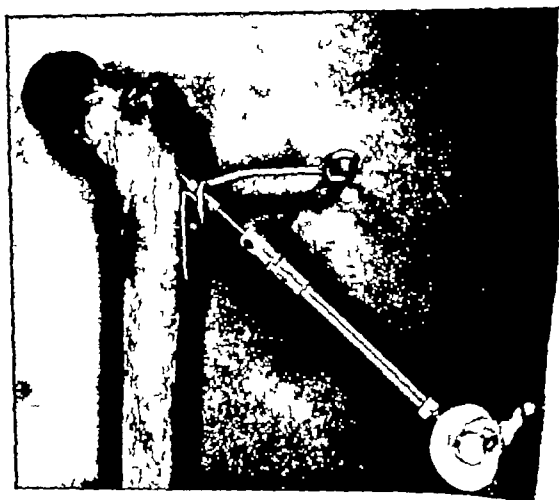

Fig. 218.—Nails for intertrochanteric fracture should be introduced at an angle so that distal portion of blade will be flush with shaft. This is particularly true of Jewett nail. Guide set at same angle as nail facilitates exact insertion.

Exposure—An incision is made over the lateral aspect of the femur at the distal edge of the greater trochanter (p 179). The incision should be approximately one inch longer than the shaft portion of the nail. It is then carried down through the tensor fascia lata and vastus muscles to expose the trochanter and upper portion of the shaft. Because the nail is inserted the skin incision is usually about one inch proximal to the exposure through the vastus lateralis muscle, i.e., the vastus one inch proximal to the skin incision in its upper limb and the skin incision at the distal limb.

In basilar fractures of the neck if the fragments have not been restored to their anatomic position the upper end of the incision may be extended into the lower limb of a Watson-Jones exposure (Fig 321). Through this exposure, the distal end of the proximal fragment may be lifted up into proper apposition with the trochanter with relatively little difficulty. To expose the fractures properly at the level of the lesser trochanter the periosteum must be stripped from the shaft, and the anterior muscles must be retracted toward the midline. Maintenance of exposure is materially facilitated by the use of a Blount anvil retractor its edge being hooked around the shaft of the femur just below the lesser trochanter. The distal limb of this incision may be extended as far as necessary for proper exposure.

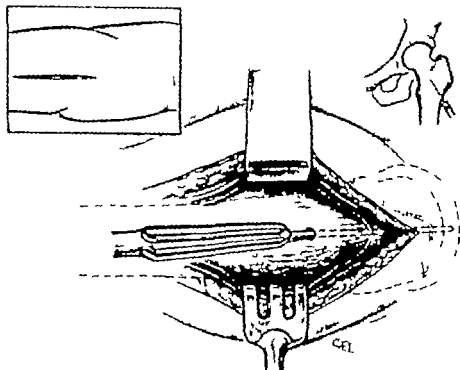

Fig 311.—Internal fixation of trochanteric fracture. Guide pin inserted through lateral aspect of femur position of pin and fracture checked by roentgenogram. Cannulated Henderson retractor inserted over guide pin provides hole in cortex for easy insertion of nail. Inserts show line of skin incision and position of pin in anteroposterior view.

Insertion of Guide Pin.—Prior to the insertion of the guide pin, the following conditions should be fulfilled, as demonstrated in the roentgenogram: (a) the normal angle between the head and neck in the shaft should be restored; (b) as seen in the lateral view roentgenogram the head, neck, and trochanter should lie in a horizontal or near horizontal plane with the fracture reduced. (In subtrochanteric fractures, the position of the fracture itself may be temporarily ignored.) A horizontal, or near horizontal position is desirable for two reasons: first, if the extremity is externally rotated, the trochanter drifts so far backward into the buttocks that one finds himself working practically under the table; second, one of the variables in inserting the guide pin is partially eliminated. An assistant at the foot of the table may readily ascertain whether the drill and guide pin are parallel with the floor if the guide pin is inserted mid-



Fig. 315—Peritrochanteric fracture of femur. Eight months after internal fixation with Neufeld nail, fracture line is solid and lines of stress and strain have been re-established from function and weight bearing.

One might ask, 'Why use a guide pin?' In a large percentage of cases, internal fixation could probably be secured without the insertion of a guide pin. If the position of the nail is not correct, however the trouble incident to its removal and reinsertion will convince one of the desirability of more exact craftsmanship. Removal and reinsertion of a guide pin which is improperly inserted is relatively simple repeated insertions of a nail, however, unnecessarily destroy bone in the neck and head as well as the cortex. This means less secure fixation. The use of a guide pin for trochanteric fractures is just as important as for central fractures of the neck of the femur and perhaps more so in that an additional factor has been added, i.e. the fixed angle of the nail requires that the angle of the guide pin be more exact.



Fig. 314—Comminuted subtrochanteric fracture. Medial fragment with lesser trochanter fixed to shaft by transfixion screws thereafter with only two fragments remaining fracture reduced and fixed with Jewett nail.

The guide pin eliminates a lot of guesswork. From the anteroposterior and lateral roentgenograms made after insertion of a guide pin, one can (1) determine the proper length for the head and neck portion of the nail, (2) locate the nail in the proper position in the head, neck, and trochanter (3) determine whether the pin has been inserted at the same angle with the shaft as the fixed angulation of the nail, (4) stabilize the fracture site during the insertion of the nail. The last is not entirely necessary but, none the less, is desirable.

The technic of insertion of the guide pin is as follows: a point is selected on the lateral aspect of the shaft of the femur midway between the anterior and posterior cortices of the femur and three-fourths to one inch distal to the bony excrescence of the greater trochanter from which the vastus lateralis muscle

the third fragment to either the proximal or distal fragment with a screw inserted in an anteroposterior or oblique direction followed by immobilization of the two main fragments by the blade portion of the nail (Fig 314) Fractures of the lesser trochanter are disregarded. The bony attachment of the iliopsoas muscle may remain in a retracted position. Later, sufficient scar forms between the detached fragment and the shaft of the femur to provide efficient action of this muscle.

After Treatment.—The postoperative care of patients with intertrochanteric fractures without comminution or fractures of the basilar portion of the neck of the femur is essentially the same as for those with central fractures of the neck of the femur (p 448). As a rule the fracture is sufficiently solid at twelve weeks to permit partial weight bearing with crutches. All restrictions are generally removed at sixteen weeks.

In comminuted peritrochanteric fractures and particularly comminuted subtrochanteric fractures, considerably more caution is necessary, depending upon the degree of fixation. Because of the extensive soft tissue surgery, active exercises are not begun until the wound is rather thoroughly healed. In the majority of cases, no external immobilization apparatus is utilized for the sake of comfort, however the extremity is frequently suspended in a balanced Hodgen's splint. Rarely in the more distal and comminuted fractures, a cast is applied from the crest of the ilium to the toes.

FRACTURES OF THE NECK OF THE FEMUR

Internal fixation of this fracture by nail screws, and pegs is by no means a new procedure. The first report of this method of treatment was made by Langenbeck, in 1850. Successful results were reported by Nicolaysen and others prior to development of the roentgenogram. Thomas, in 1921, and Martin and King in 1922 reported excellent results following the use of steel wood screws for internal fixation. At this time internal fixation was not uniformly successful nonelectrolytic metals were not available and, consequently absorption of bone and loss of fixation ensued. Inadequate roentgenographic control, inaccurate reduction or lack of dexterity on the part of the surgeon in introducing the material, rapidly brought the method into disrepute. Smith Petersen is responsible for reviving and popularizing the procedure. The present treatment of fractures of the neck of the femur was made practicable and efficient by the following: (a) the development of efficient apparatus for internal fixation, particularly the Smith Petersen nail. (b) the development of relatively inert non electrolytic metals subsequent to the experimental work of Venable, Stuck and Beech and (c) the perfection of efficient roentgenographic technic.

In the early stages the line of fracture in the neck of the femur was exposed and reduction and internal fixation were accomplished under direct vision (Fig 321). Since efficiency in nailing under roentgenographic control has been acquired, exposure of the neck of the femur in fresh fracture is not indicated unless the reduction is inadequate. Internal fixation under roentgenographic control may be accomplished with a minimum amount of surgery and with minimum injury to the blood supply of the neck and head of the femur.

Many types of apparatus have been devised for the purpose of internal fixation including the Smith Petersen nail the Johansson modification of the

arises. With a $\frac{3}{16}$ inch drill a hole is created at this point beginning at a right angle to the shaft and gradually angling the drill to a position of approximately 45 degrees. If the hole through the outer cortex is made considerably larger than the guide pin, fine adjustments of direction are possible with a minimum of effort. Further there is considerable 'feel' as the guide pin is inserted. Little or no resistance is encountered if the pin is properly directed. A guide pin is inserted into the drill $3\frac{3}{4}$ inches of the pin being allowed to protrude beyond the tip of the drill. The point of the guide pin is introduced through the hole in the outer cortex and directed so the plane in an anteroposterior direction is exactly 45 degrees with the shaft of the femur. A small guide may be simply constructed to provide this angle (Fig 310). An assistant at the foot of the table directs the surgeon to raise or lower the drill until the pin is parallel with the floor. The pin is then drilled into the head, neck, and trochanter until the tip of the drill approximates the cortex of the femur. Thereafter the drill is removed from the guide pin and roentgenograms are made to verify its position, length, and angle.

Insertion of the Nail.—Since $3\frac{3}{4}$ inches of the guide pin engages the neck and head, a study of the anteroposterior and lateral roentgenograms will quickly demonstrate whether a longer or shorter nail is necessary. Since some impaction occurs, it is more common to err on the long side. If the angle and the location of the guide pin are not relatively close to the desired position, the pin should be removed and reinserted. If a Jewett nail is used the guide pin should be relatively exact as the nail follows the course of the wire. If a Neufeld nail is employed a slight degree of correction in angulation is possible, since the V portion of the nail approximates the guide pin, but does not necessarily follow its exact course. In subtrochanteric fractures, an additional measurement is necessary to determine the length of the shaft portion of the nail. The shaft segment of the nail should project sufficiently distal to the fracture site to allow the insertion of at least three screws and preferably four screws into the shaft.

Assuming that the fracture and the guide pin are in proper position, one more thing must be done prior to the insertion of the nail. The lateral cortex of the femur is relatively fragile and brittle. To prevent splitting of the cortex, particularly in peritrochanteric fractures, a hole slightly smaller than the nail should be created in the lateral cortex. This is accomplished by the insertion of a cannulated Henderson reamer over the end of the guide pin. As the nail is driven into place, an assistant should steady the shaft portion so it will exactly parallel the shaft of the femur. When the nail is properly seated, the blade portion of the nail should be flush and in exact contact with the shaft. The blade portion of the nail is then affixed to the shaft of the femur by three or more screws. Usually these screws are relatively larger than those used for other long bones; thus, a drill of proportionate size must be selected.

In subtrochanteric fractures, the position of the fragments may often be ignored until the nail has been driven into the neck trochanter fragment thereafter the distal fragment is properly aligned with the proximal one and the blade portion of the nail and held snugly in this relationship by the use of bone-holding forceps until the shaft has been transfixed with screws. If the shaft has been split obliquely producing a third fragment, rather than try to assemble all of these pieces at one time, the procedure is usually facilitated by fixation of

the third fragment to either the proximal or distal fragment with a screw inserted in an anteroposterior or oblique direction followed by immobilization of the two main fragments by the blade portion of the nail (Fig 314). Fractures of the lesser trochanter are disregarded. The bony attachment of the iliopsoas muscle may remain in a retracted position, later, sufficient scar forms between the detached fragment and the shaft of the femur to provide efficient action of this muscle.

After Treatment.—The postoperative care of patients with intertrochanteric fractures without comminution or fractures of the basilar portion of the neck of the femur is essentially the same as for those with central fractures of the neck of the femur (p 448). As a rule the fracture is sufficiently solid at twelve weeks to permit partial weight bearing with crutches. All restrictions are generally removed at sixteen weeks.

In comminuted peritrochanteric fractures, and particularly comminuted subtrochanteric fractures, considerably more caution is necessary, depending upon the degree of fixation. Because of the extensive soft tissue surgery, active exercises are not begun until the wound is rather thoroughly healed. In the majority of cases, no external immobilization apparatus is utilized for the sake of comfort however the extremity is frequently suspended in a balanced Hodgson's splint. Rarely in the more distal and comminuted fractures, a cast is applied from the crest of the ilium to the toes.

FRACTURES OF THE NECK OF THE FEMUR

Internal fixation of this fracture by nail screws and pegs is by no means a new procedure. The first report of this method of treatment was made by Langenbeck, in 1850. Successful results were reported by Nicolaysen and others prior to development of the roentgenogram. Thomas, in 1921 and Martin and King in 1922 reported excellent results following the use of steel wood screws for internal fixation. At this time internal fixation was not uniformly successful nonelectrolytic metals were not available and, consequently absorption of bone and loss of fixation ensued. Inadequate roentgenographic control inaccurate reduction, or lack of dexterity on the part of the surgeon in introducing the material, rapidly brought the method into disrepute. Smith Petersen is responsible for reviving and popularizing the procedure. The present treatment of fractures of the neck of the femur was made practicable and efficient by the following: (a) the development of efficient apparatus for internal fixation, particularly the Smith Petersen nail; (b) the development of relatively inert non-electrolytic metals subsequent to the experimental work of Venable, Stuck and Beech; and (c) the perfection of efficient roentgenographic technic.

In the early stages, the line of fracture in the neck of the femur was exposed and reduction and internal fixation were accomplished under direct vision (Fig 321). Since efficiency in nailing under roentgenographic control has been acquired exposure of the neck of the femur in fresh fracture is not indicated unless the reduction is inadequate. Internal fixation under roentgenographic control may be accomplished with a minimum amount of surgery, and with minimum injury to the blood supply of the neck and head of the femur.

Many types of apparatus have been devised for the purpose of internal fixation including the Smith Petersen nail the Johansson modification of the

Smith Petersen nail, the Austin Moore pin, the Knowles pin, the Henry screw and the Henderson lag screw. Valls, Cabbins, Lippman and Thomson have also devised pins, nails and screws for fixation purposes. In the hands of the originators of these pins and nails, each seems efficient. In the vast majority of cases, we have found the Smith Petersen nail to be eminently satisfactory. The multiple pin method however, is at times preferable. The indications for the use of multiple pins will be described later.

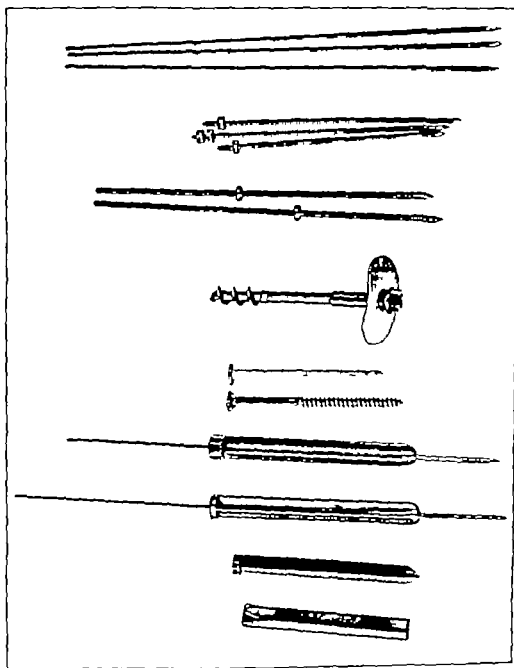

FIG. 314.—Materials for internal fixation of fractures of neck of femur. In order: Original Smith-Petersen nail, Vrhallum nail, Johanson modification of Smith-Petersen nail, Smith-Petersen nail with internal thread, Henderson lag screw, Martin screw, plain, Vrhallum nail, Smith-Petersen nail, Knowles pins, Moore pins, and Gustafson spikes.

Numerous variations of technic and many mechanical gadgets for directing the guide wire have been suggested. In our early experience, we utilized the Engel May device, but soon found that this was unnecessary and even undesirable. No originality is claimed for the technic to be described. It evolved over a period of ten years and contains features common to several technics.

In fractures of the neck of the femur, many questions arise in which both the patient and doctor are mutually interested (1) What are the chances of survival? (2) Will the bone grow back together? (3) What are the chances of walking again? (4) Will there always be some pain in the hip?

Accurate answers to these questions can be obtained only by a careful analysis of a long series of cases. Boyd and George, in 1947, surveyed approximately 300 consecutive fractures of the neck of the femur which were treated by the staff at the Campbell Clinic. The total mortality of the 300 patients was 9.3 per cent. 28 deaths occurred 21 within the first four weeks and 7 between one and six months. All the patients who died were sixty years of age or over. The mortality increased rapidly with each decade, reaching 25 per cent in patients in the ninth or tenth decade.

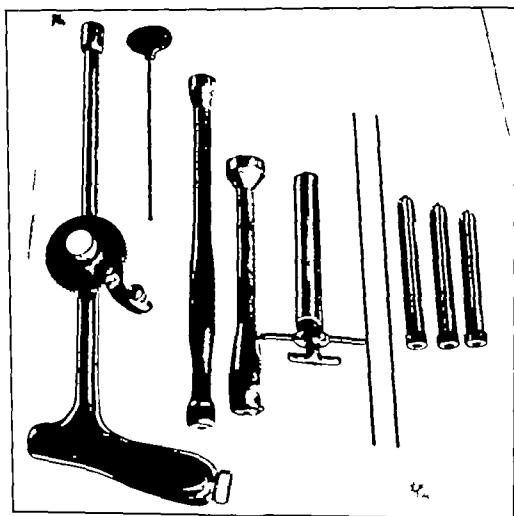

Fig. 317.—Instruments for insertion of Smith-Petersen nail; Drill, special drivers, extractor guide pins, and three sizes of Smith-Petersen nails, differing $\frac{1}{4}$ inch in length, i.e., 3 $\frac{1}{4}$ to 4 inches.

One hundred thirty-one patients were followed less than a year. One hundred forty-one were followed for one year or longer. Bony union took place in 86.5 per cent of the hips. In this study and the study of aseptic necrosis and arthritic changes only the patients who were followed for at least one year were included. Of the 19 fractures which failed to unite poor reduction inadequate mechanical fixation, premature removal of the nail or a combination of these

factors contributed to the nonunion. Nine of the ununited fractures followed satisfactory reduction and nailing. Two of these were patients with Paget's disease involving the head and neck of the femur. Thirty three and six tenths per cent of the patients developed aseptic necrosis, this complication being apparent in roentgenograms before the lapse of two years in every case. Most of the patients with aseptic necrosis had arthritic changes, a small number did not have aseptic necrosis, yet had varying degrees of arthritic change in the hip. According to these figures, the average fracture of the neck of the femur has the following prognosis: mortality 9.3 per cent, poor end result incident to nonunion and severe arthritic change 28.1 per cent, a fair end result based on moderate arthritic change, 19 per cent, a good end result 43.6 per cent. From this study in 86.5 per cent of the cases, the prospect of obtaining union is favorable.

In the above review, Boyd and George did not include impacted fractures of the neck and head (Pauwel's type I fractures) or basilar fractures of the neck. The prognosis in these fractures is much more favorable than that of Pauwel's types II and III fractures.

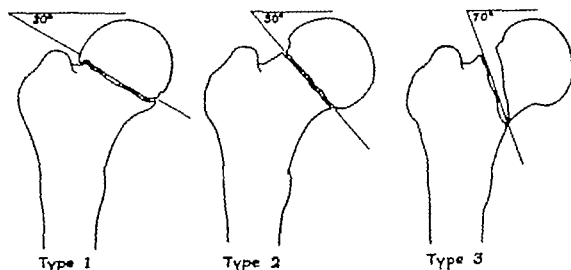

FIG. 118.—Pauwel's classification of fractures of neck of femur according to angle of inclination.

A great deal has been written about the high incidence of nonunion in Pauwel's type III fractures. This is attributed to the shearing force at the fracture site because of the angle at which the fracture occurred. The percentage of nonunion in Pauwel's type II was 16.5 per cent. The percentage of nonunion in Pauwel's type III was 10.8 per cent. The latter group of course, was considerably smaller than the first group. The difference in these percentages suggests that, with adequate internal fixation, the shearing force at the fracture site is probably eliminated. The broader fracture surfaces tend to unite more readily.

The incidence of aseptic necrosis was higher in our patients with nonunion than those with union having been 60 per cent in the former and 33 per cent in the latter. Although aseptic necrosis of the head of the femur is a definite factor in nonunion it does not necessarily preclude union. Of approximately

149 hips wherein union was obtained 15 or 10.1 per cent showed absorption of the neck of the femur to the extent of 1 cm. or more. This indicates that absorption of the neck itself does not preclude union provided the type of fixation employed will allow the nail to extrude gradually, thus maintaining contact between the head and neck at the fracture site. This is a definite argument against the use of pins which are threaded throughout their entire length or the use of transfixion screws at the base of a Smith-Petersen nail to prevent its extrusion. A fixation instrument which will allow this settling to take place is obviously advantageous; otherwise, the fragments will be held apart.

Prior to the development of internal fixation, the mortality rate was high. Fewer patients obtained union; a study of the complications which might eventually arise with union received little attention. These problems, which are concerned largely with arthritic changes following bony union, now come to the forefront. We do not attribute arthritic changes to the use of internal fixation itself, but to the fact that a larger number of patients survive and obtain union. It is obvious that arthritic changes following bony union gradually increase in number and severity with time and use; thus, severe arthritic changes develop in approximately one-third of the patients followed two years or longer. In fact, the number of patients who develop severe arthritic changes will now exceed the number with nonunion. In the future, therefore, the development of methods of treatment for the severe arthritic changes will constitute the problem associated with this fracture. The problem of nonunion will assume less and less importance, so far as the number is concerned.

Although the above figures may appear discouraging, the advantages of internal fixation lie in the fact that the mortality is lower, the patient is more comfortable, medical complications are less common, the incidence of senile psychosis is materially reduced, the cost of hospitalization is less, and the prospects of bony union are far better than those of methods previously employed.

Aside from incomplete fractures, internal fixation is indicated in all fractures of the neck of the femur. Impacted fractures are nailed without disturbance of the impaction, provided the position of the fragments is satisfactory; a neutral or valgus relationship of the head and neck is acceptable. With a varus position, the impaction is broken up completely and the position changed by manipulation. Basilar fractures of the neck are treated as intertrochanteric fractures (p. 426).

Technic of Internal Fixation of Fractures of the Neck of the Femur

Method of Reduction.—With the patient in a supine position on a fracture table and the normal extremity affixed to the foot stirrup, an assistant steadies the pelvis. The hip and knee are flexed to 90 degrees, and the hip is rotated to break up any slight degree of impaction. Traction is exerted in a vertical plane until the normal length is regained and the neck engages the head. At the same time, the extremity is abducted, extended, and internally rotated, locking the head in position with the neck. The foot is then affixed to the foot stirrup with the extremity in 160 degrees of abduction, a neutral position so far as extension and flexion are concerned, and sufficient internal rotation to bring the patella to an upright position. This amount of internal rotation usually places the head, neck, and trochanter in a horizontal plane. Roentgenograms

Fig. 219.—Aseptic necrosis of head and arthritis changes in joint are most common postoperative complications of fractures of neck of femur. Pauwels' Type-I fracture at right trochanter union is solid and head apparently viable.



2 yr.



2 $\frac{3}{4}$ yr.



3 $\frac{1}{2}$ yr.

FIG. 320.—Same as FIG. 319 Increasing irregularity of articular surface of head of femur with a view of head at 2 years, 2 $\frac{3}{4}$ years, and 3 $\frac{1}{2}$ years
crosses of head at 2 years, 2 $\frac{3}{4}$ years, and 3 $\frac{1}{2}$ years
arthritic changes secondary to aseptic de-

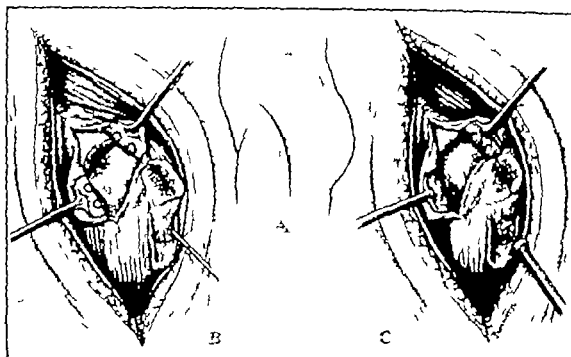

Fig. 321.—Open method of insertion of Smith-Petersen nail, Watson-Jones technic. *A*, Watson-Jones incision. *B*, Exposure of fracture site and insertion of guide pin through proximal fragment to center of fractured surface. *C*, Reduction completed, guide wire inserted into proximal fragment, nail inserted over guide wire.

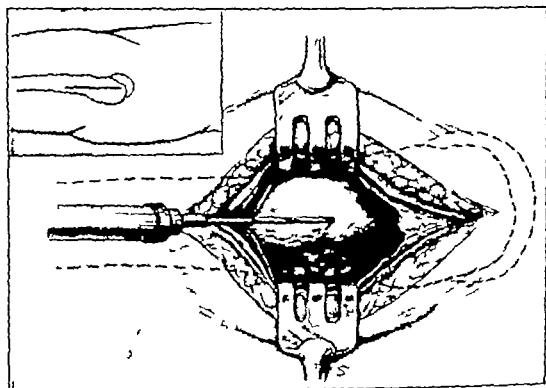

Fig. 322.—Insertion of Smith-Petersen nail by blind method. Insert shows line of incision over trochanter and upper portion of shaft. Drill hole through femur $\frac{1}{4}$ inch distal to trochanter or astus externus line, in anticipated direction of guide pin.

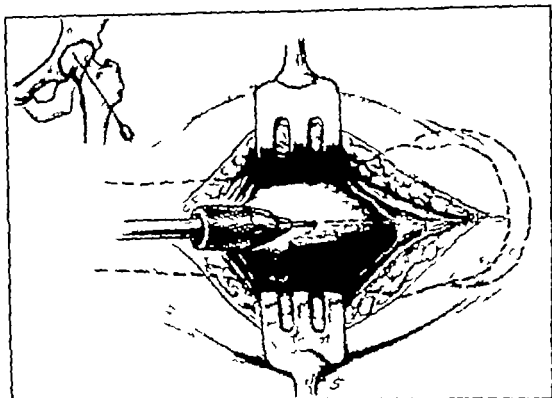

Fig. 322.—Same as Fig. 321. Guide pin inserted to within $\frac{1}{2}$ inch of articular surface of head of femur. Checked by roentgenograms in both lateral and anteroposterior planes.

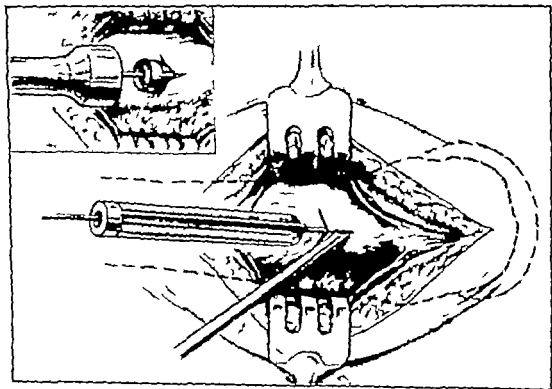

Fig. 324.—Same as Fig. 322. Small cuts with chisel expeditious insertion of nail through outer cortex. Nail of proper length inserted over guide pin and driven into position with special driver.

are then made in the anteroposterior and lateral planes. While the films are being developed, the operative field is prepared but not draped.

The first requisite to a satisfactory operation is restoration of the anatomic position of the fragments as nearly as possible. In the lateral view only the slightest variation from the normal is permissible. In the anteroposterior view a neutral position, or a slight valgus relation of the head and neck is necessary. Any variation from these rather rigid requirements demands that the hip be manipulated until the position is satisfactory. In the vast majority of cases, the first maneuver will be successful. The necessity for remanipulation of a fracture of the hip need not be embarrassing occasionally a fracture plagues even the most dextrous operator.

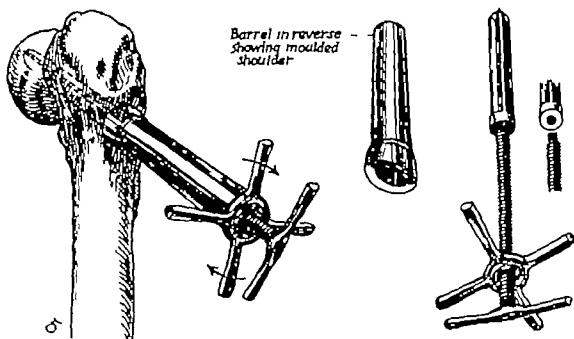

Fig. 326.—Special extractor for removal of Smith-Petersen nail.

If the position is not adequate after the second attempt, reduction must be accomplished under direct visualization through a Watson-Jones approach (Fig 321). Frequently this possibility can be anticipated preoperatively. comminuted fractures, Pauwel's type III or fractures with a goose-neck, Z-step, or serrated edges may cause difficulty. Inability to fit a ledge or serrated margin into its contiguous defect may be due to interposed soft tissue. Instead of a pedunculated flap the sharp edge of the anterior or superior margin of the neck may engage the intact capsule. With manipulative measures, the capsule becomes more tightly impaled and impinges between the fracture surfaces, precluding proper apposition.

Method of Taking Roentgenograms.—The use of a cassette holder for the anteroposterior view (Fig 80) and a curved cassette for the lateral view obviates many difficulties. Roentgenograms may be made in both planes without disturbing the condition of the extremity or contaminating or disturbing the drapes. The surgical team is not exposed to the roentgen rays. Three sets of roentgenograms are necessary. The first is made immediately after the reduction but prior to preparation of the hip. the second, after insertion of the

guide pin, and the third after insertion of the nail. Additional sets are made as required. (Twelve or fourteen sets of routine exposures may be made without inducing any roentgen ray changes in the skin.) The first and third set of roentgenograms do not prolong the operative time, the hip may be prepared before operation and the wound sutured after operation while the films are being developed. For the second set, there is a five-minute delay. The time required for developing the films is contingent upon the use of a concentrated developer and hypo at a temperature of 70 to 72 degrees. The developing room should be close to the operating room. Since bone detail is unnecessary, the films may be slightly overshot and underdeveloped. The success of internal fixation by roentgenographic control is dependent upon the efficiency of a well trained roentgen ray technician.

Draping—On the lateral aspect of the hip, the operative field is "squared" by the proper number and thicknesses of drapes. Towel-clips are placed so as not to be superimposed on the fracture in the roentgenograms. For the same reason, stockinet is sutured to the edges of the skin wound in preference to the use of metal skin-clips. An L-shaped frame over the lower end of the table permits easy access to the curved cassette (Fig 82).

Exposure—Through a lateral incision three to four inches in length, the lower edge of the greater trochanter and the upper two inches of the shaft of the femur are exposed (p 179).

The Use of the Guide-Wire—A point is selected on the lateral aspect of the shaft of the femur, midway between the anterior and posterior cortices and three-fourths to one inch distal to the bony excrescence of the lower edge of the greater trochanter from which the vastus lateralis muscle originates. At this point a hole $\frac{3}{16}$ inch in diameter is drilled in the lateral cortex of the femur in a slightly oblique direction. The hole is considerably larger than the guide pin, thus permitting fine adjustments in direction of the guide pin and allowing a sense of 'feel' as the guide pin penetrates the neck and head. A guide pin is then inserted into a chuck drill a predetermined amount of the wire, usually $3\frac{1}{2}$ or $3\frac{3}{4}$ inches, being allowed to protrude from the end of the drill. The guide pins are highly tempered steel rods 2.5 mm. in diameter and 8 inches in length. Scored or bent guide pins should be discarded, otherwise, the nail may engage and drive the wire into the pelvis. The pointed end of guide pin is inserted into the hole as the operator places the drill at a 45-degree angle with the shaft of the femur. If the lateral view shows a horizontal position of the head neck and trochanter, an assistant at the foot of the table directs the surgeon to raise or lower the drill until the guide wire is parallel with the floor. The wire is then drilled into the neck and head until the tip of the drill touches the cortex. The guide pin should encounter little resistance as it traverses the neck, and slight resistance as it traverses the fracture site and the cancellous center of the head of the femur. Undue resistance usually means that the end of the wire is traversing either the cortex of the medial portion of the shaft of the femur or one of the cortices of the neck of the femur. Roentgenograms are made in the anteroposterior and lateral planes to confirm the position of the pin. The ideal position is the exact center of the neck and head. The guide pin should be drilled in slowly, rather than pushed into position otherwise, when the pin is off line particularly if reduction is unstable the head may be forced into an un

desirable position. A slightly off-center position in a posterior or distal direction may be acceptable. If the guide pin is in a proximal position in the neck, the head may be tilted into an undesirable varus position when the nail engages the head or, postoperatively, the nail may gradually be forced out of the head on adduction movements. In the lateral plane, if the wire is anterior to the central point, only a slight quadrant of the head is engaged by the nail and external rotation movements may disengage the nail from the head, with subsequent loss of fixation. Slight variations in angulations of the guide pin from the normal neck shaft angle are permissible provided the pointed end of the guide pin is in the exact center of the head of the femur.



Fig. 326.—If reduction is unstable, multiple pins are used in preference to a Smith-Petersen nail; their removal, incident to poor position of the pins, or tilting or displacement of the head, is easier than removal and insertion of a Smith-Petersen nail. *A* Unsatisfactory reduction after first attempt, corrected by second maneuvers. Reduction in lateral view satisfactory after both attempts. *B* Guide pin purposely inserted through head into ilium. Satisfactory position of pin in A-P view but distraction at fracture. In lateral view pin is satisfactory position in neck fragment, but engages head in anterior quadrant, tilting it posteriorly.

Since a predetermined length of the guide pin is engaged in the head and neck, it is a simple matter to determine whether the proper length nail is more or less than this predetermined length. If inadvertently, the pin should slip in the chuck and one is in doubt as to its length, the amount of pin which protrudes from the shaft of the femur may be measured with a ruler. This is subtracted

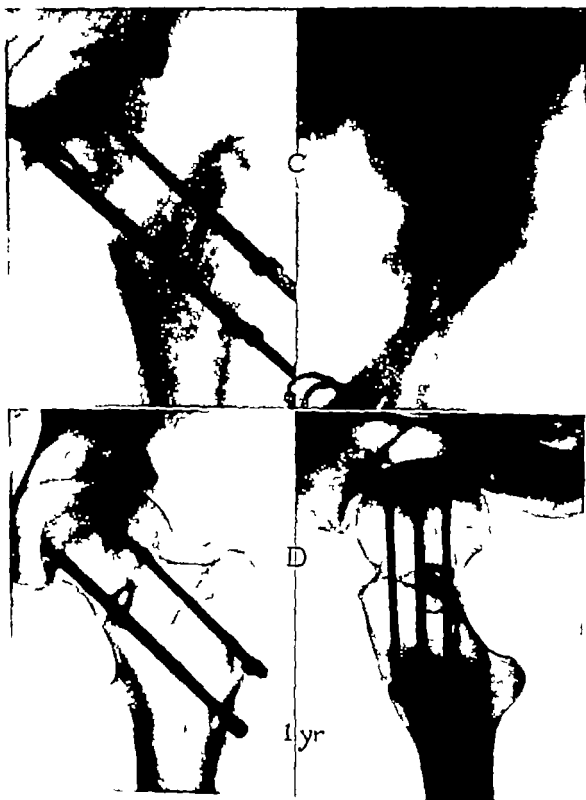

Fig. 317—Same as Fig. 316. C Fracture adequately stabilized by four parallel Knowles pins. Angling or fanning of pins to increase stability is undesirable. With absorption of neck, parallel pins allow telescoping of fragments. D Solid union, good position one year after fracture.

from the total length of the pin (eight inches) and, thereby determines the amount in the head and neck

If the fracture is unstable, a second guide pin may be inserted one-fourth inch distal and parallel with the first guide pin, to steady the head and prevent displacement as the nail is driven into place. In Pauwel's type III fractures, wherein a long, pointed spicule of bone is present on the inferior aspect of the neck fragments, angulation of the neck is likely for this reason, multiple pinning may be preferable.

If open reduction is necessary because of inability to reduce the fracture, or loss of reduction on insertion of the guide pin control of the head fragment may be difficult. Boyd drills a Knowles pin into the head, using this as a lever to maintain proper rotation and apposition until one or more guide pins have been inserted from the lateral aspect of the trochanter across the fracture.

Insertion of the Nail.—The nail should be of sufficient length to penetrate the head of the femur within one-eighth to one-fourth inch of the articular surface, while the base of the nail thoroughly engages the lateral cortex of the shaft. The cannulated portion of the nail should be checked by running a guide pin through it before it is driven into the femur. The cannulated portion of the nail is threaded on the guide pin and approximated to the cortex of the femur. If the cortex is particularly dense necessitating an added precaution, small grooves corresponding with the flanges of the nail may be cut in the cortex with a chisel. A driver with a tunnel in the center is next threaded over the wire and the nail is driven into the femur by means of a heavy mallet (Fig 324). The driver must be parallel with the nail and must be struck direct blows with the mallet otherwise the cortex may be split. With each half inch progression of the nail the relation of the nail and guide pin should be checked as a precaution against penetration of the guide pin into the pelvis. After removal of the wire, the driver is placed over the trochanter and tapped a few times with a mallet in order to impact the fragments. A final set of roentgenograms is made to check the position of the nail. If, by mistake, the nail is inserted through the articular surface, a special instrument is applied (Fig 325) and the nail is withdrawn to the desired position or a shorter nail inserted.

Insertion of Multiple Pins.—For fixation of an impacted fracture under local anesthesia, three Knowles pins are preferable to a Smith Petersen nail. The noise and violence attendant upon the insertion of a Smith Petersen nail is likely to be rather terrifying to a conscious patient.

In an extremely oblique or unstable fracture, multiple pins, as Knowles pins, are desirable in that their removal and insertion incident to any tilting or displacement of the head is far more simple than removal and insertion of a Smith Petersen nail. The pins are inserted in much the same manner as the guide pin as a rule, three or four are required. They are inserted in a more or less quadrangular pattern the proximal end of the quadrangle being in the region of the center of the head of the femur.

After Treatment.—Immobilization by any form of external fixation apparatus is unnecessary and in fact undesirable. Passive flexion and extension of the hip and knee are undertaken on the second day. Elderly patients are usually allowed up in a wheel chair on the second postoperative day. Frequent changes in position are encouraged. As soon as the pain and soreness of the in

cision subsides, active movement, particularly quadriceps set up exercises is instituted. By the end of the second week, the patient should be able to raise the heel off the bed unassisted while the knee is held straight. Extremes of adduction and abduction movement are to be avoided. Patients who are relatively agile are allowed to get out of bed and into a wheel chair unassisted, bearing the weight on the unaffected extremity. Walking with crutches is not encouraged until twelve weeks have elapsed from the date of the fracture, this depends upon the status of the hip as determined by roentgenograms at that time. Partial weight bearing is usually allowed at sixteen weeks. In the majority of cases, union is sufficiently firm at six months to permit walking without support.

Infections Following Internal Fixation of Fractures of the Neck of the Femur

Infections following the insertion of internal fixation for fractures of the neck of the femur present many problems peculiar to this condition. The common practice of giving penicillin to elderly patients postoperatively as a prophylactic measure or its use in any febrile condition of undetermined origin adequately controls the systemic manifestations of a low-grade infection in the hip joint. On the contrary the local infection may summer at a low ebb in definitely and produce considerable damage before the gravity of the situation is realized. We have observed two cases wherein a low grade osteomyelitis had eroded the edge of the acetabulum, permitting a subluxation of the head from the hip joint. Roentgenographically, these cases resemble congenital subluxation of the hip. Late stages of infection are exhibited by multiple draining sinuses about the trochanter, septic sequestration of the head of the femur with nonunion, and a fixed adduction contracture. As a consequence of the chronic sepsis, the patient loses weight, becomes anemic and, if the chronic sepsis persists, may die of a generalized amyloidosis.

Kellogg Speed has summarized the treatment as follows: (1) early recognition of the infection and identification of the organism, (2) institution of measures to improve the patient's general condition in preparation for a rather extensive surgical procedure, (3) the insertion of skeletal traction into the tibia for comfort's sake, to prevent deformity, and to facilitate the handling of the patient. The metallic fixation should be extracted, the head of the femur removed from the acetabulum and the neck replaced in the acetabulum in a manner similar to that of the Whitman reconstruction procedure. Continuous drainage should be insured by the insertion of a petrolatum gauze drain. Thereafter the hip should be immobilized in a plaster cast until sinuses are healed.

FRACTURES OF THE NECK OF THE FEMUR IN CHILDREN

Fractures of the neck of the femur in children carry a poor prognosis. Avascular changes in the head of the femur, deformity, nonunion, limited motion, or growth disturbances may follow. In the majority of cases reported in the literature the Whitman abduction method with traction was employed.

Of Wilson's series of ten patients, eight of whom were followed for a sufficiently long time to determine the end results, only two had good function

Of twelve patients treated by Carrell and Carrell, one-third developed an aseptic necrosis of the head of the femur

It seems probable that treatment similar to that described for slipped upper femoral epiphysis might offer some improvement over these rather discouraging results, particularly of the cervicotrochanteric type of fracture. Multiple pins of proper length may be inserted across the fracture site to provide relatively stable fixation without violating the epiphyseal cartilage. We have treated one such fracture successfully. Reports of the use of internal fixation are too few to permit any definite conclusions. Certainly the prognosis should be guarded, regardless of the location of the fracture or the method of treatment.

Carrell and Carrell suggest that fractures observed in a coxa vara position after four weeks should be permitted to unite in an effort to prevent a rather certain aseptic necrosis. The deformity may be corrected later by osteotomy.

FRACTURES OF THE PELVIS

With the exception of fractures of the acetabulum associated with central dislocation of the hip (p 298) fractures of the pelvis may be treated successfully by closed methods. Even in the presence of such extensive injuries as separation of the symphysis pubis, with a fracture of the ilium or a dislocation of the sacroiliac joint, an adequate relationship is ordinarily restored. In rather gross displacement or even in nonunion of one or more rami of the pubis disability is usually relatively slight. A rare case may necessitate surgery and replacement and realignment of a segment of the pelvis (Figs. 328-329)

LUMBAR AND DORSAL SPINE

The vast majority of fractures of the lumbar and dorsal spine are treated simply by routine hyperextension methods. Exceptions are (1) fracture or fracture-dislocation, associated with cord injury (2) fracture-dislocation or dislocation with interlocked articular facets (3) fracture of the posterior wall of the body of the vertebra, the central portion bulging into the vertebral canal (4) fracture of the pedicles or pars interarticularis, with spondylolisthesis (5) hyperextension fracture

The details of surgical treatment of the first two of this group will be described. For fractures of the posterior wall of the body of the vertebra Rogers advises fixation by plaster without hyperextension until union is complete at approximately four months. He describes one case wherein a late neurologic complication necessitated laminectomy and fusion. Fractures which interrupt the posterior neural arch particularly the pedicles, may at times require fusion if bony union is not complete. Hyperextension fractures are treated by conservative methods.

FRACTURES OF LUMBAR OR DORSAL SPINE WITH PHYSIOLOGIC BLOCK OF THE CORD

In this condition all treatment is directed toward relief of pressure on the spinal cord. Correction of angulation and displacement of the vertebra may suffice. In the presence of a complete or partial physiologic block, and a fluid block, as indicated by a positive Queckenstedt test laminectomy should be under-



Fig. 328.—Separation of symphysis pubis with 1½ inch displacement, associated with fracture of the ilium just above acetabulum with one inch medial displacement and rotation. Reduction unsuccessful by all conservative means.



Fig. 329.—Same as Fig. 328. Four years after open reduction and wiring of symphysis pubis, patient has no disability except slight discrepancy in length.

taken, even though roentgenograms demonstrate an apparent displacement of the vertebra, indicating severe compression or severance of the cord. The efficiency of laminectomy is debatable, however if the injury is followed immediately by a physiologic block. Preferably, the operation was performed at once, since the patient is practically never in surgical shock unless other injuries are associated.

The Queckenstedt test is not infallible, since the response may be normal if only a small fragment of bone is pressing on one portion of the cord. Further the roentgenogram may show only moderate displacement of the vertebra, while the cord is completely severed or, the cord may remain intact in the presence of severe angulation of the vertebrae. Despite these possible sources of error few unnecessary operations will be performed if the results of the Queckenstedt test and the roentgenograms are properly evaluated.

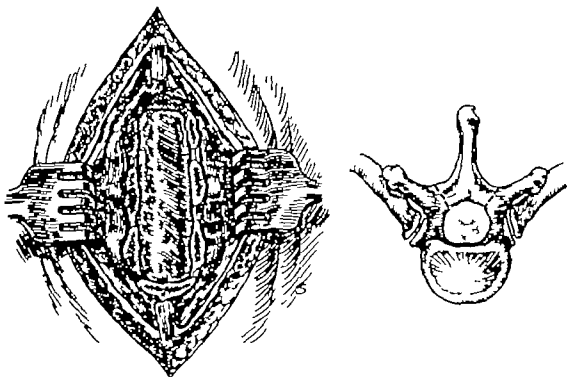

Fig. 330—Laminectomy for fracture of the spine with physiologic block of the cord. Insert shows amount of bone removed.

Technic of Laminectomy—A curved incision five inches in length is so placed that its center will be over the affected vertebra. Two spinous processes proximal and distal to this vertebra should be exposed. To prevent hemorrhage, the soft tissues are stripped subperiosteally from the spines and laminae. On the fractured process, sharp dissection is used rather than blunt dissection in addition the fragment should be grasped with an instrument and constant traction applied in such direction as to protect the cord. The spine and laminae are removed with rongeurs to within a short distance of the articular facets. The lamina above or the one below or both, are also resected if pressing on the cord. Adequate exposure and perfect hemostasis should be obtained before the dura is opened. After incising the dura, subdural hemorrhagic clots are removed and the cord is inspected through the arachnoid. If amply justified, the cord may be opened. Dislocations or displacement may be reduced at this time by traction and manual force.

After Treatment.—The patient is placed on a Bradford frame covered with an air mattress. The utmost care must be enforced to prevent respiratory, abdominal and urinary complications, and expert nursing attention is necessary to prevent the development of decubital ulcers.

The prognosis of spinal cord injuries is always doubtful and frequently discouraging. As the operative risk from laminectomy is negligible, however, particularly in the lower portion of the spine, the procedure is worthy of trial if there is the slightest possibility of material relief.

DISLOCATION OR FRACTURE-DISLOCATION OF THE LUMBAR SPINE

Rogers, Adams, and Munro and Irwin report cases of fracture-dislocation treated by open reduction. Rogers sums up the treatment as follows. Prior to any treatment, roentgenograms must be made to demonstrate whether or not the articular facets are fractured. If the processes are intact, their relationship must be determined. Open reduction is indicated if the processes are overlapped or are likely to lock on hyperextension. If the forward displacement of the superior vertebra is associated with lateral or rotary displacement of the articular facets, open operation unquestionably offers the safest means of reduction.

This is a dangerous group of injuries. Treatment must therefore be carried out cautiously, otherwise the cord or cauda equina may be damaged or the existing injury may be aggravated.

Spanger points out that, if a dislocation is in the lower thoracic region, displacement is likely to be only minimal as the obliquity of the spinous process limits the amount of displacement unless it is fractured. Ordinarily the articular facets will be found tip to tip, and reduction may be accomplished with relatively little manipulation and trauma. In the lumbar region however true interlocking occurs.

Technic of Open Reduction.—Through a three-inch curved incision, its center over the area of the dislocation the spinous processes are exposed. The muscles are separated subperiosteally from the spinous processes and laminae, and the extravasated blood is removed. If necessary the superior spinous process may be excised at its base to provide better access to the two superior articular facets. In a case of complete separation of the articular facets and a rotary and lateral deformity Rogers succeeded in reducing the dislocation by the following means. After freeing the articular facets, the spine was carefully flexed by lowering the ends of the operating table. The vertebra was then rotated into alignment with a periosteal elevator and hyperextension accomplished the reduction. If the articular facets are overlapped, Munro and Irwin employ the following procedure: one of the superior articular facets of the inferior vertebra is removed thereafter an assistant attempts reduction by hyperextension of the spine. Should this fail, facetectomy is carried out on the opposite side (in such a case it would seem advisable to augment this procedure by a rather heavy fusion and a Rogers-type wiring).

After Treatment.—To maintain the hyperextended position, the patient is placed in a previously prepared plaster bed. Each leg is supported on a Braun splint. Subsequent treatment depends upon the presence or absence of damage to the cord.



FIG. 321.—Open reduction of dislocation of lumbar spine (case of W. A. Rogers). Appearance of lateral articulations after exposure. (From Rogers, W. A. *J. Bone & Joint Surg.* 20: 639 1932.)



FIG. 322.—Same as FIG. 321. Flexion disengages articular processes. (From Rogers, W. A. *J. Bone & Joint Surg.* 20: 639 1932.)

FIG. 323.

FIG. 324.

FIG. 323.—Same as FIG. 321. Rotation realigns displaced articular processes. (From Rogers, W. A. *J. Bone & Joint Surg.* 20: 639 1932.)

FIG. 324.—Same as FIG. 321. Reduction completed by extension. (From Rogers, W. A. *J. Bone & Joint Surg.* 20: 639 1932.)

CERVICAL SPINE

Trauma of the cervical spine may produce a wide variety of lesions varying from dislocations without fracture to massive fractures without dislocation. Frequently, both a fracture and a dislocation are sustained. Dislocations vary from mild degrees of spontaneously reduced subluxation to complete overlapping of the articular processes. Fractures associated with dislocation vary from small chip fractures of the inferior border of a vertebra to complete separation of the pedicles, fractures of the articular processes, or marked compression fractures of the body. The milder lesions, such as crush fractures or compression fractures of the bodies of the vertebrae or subluxation of the articular processes, respond satisfactorily to simple measures, namely, traction, hyperextension, and immobilization in plaster followed by a brace. In more severe injuries the treatment becomes correspondingly complicated, difficult, and perhaps dangerous. For the purposes of discussion operative treatment will be applied to dislocations as one group and to fracture-dislocations as another group.

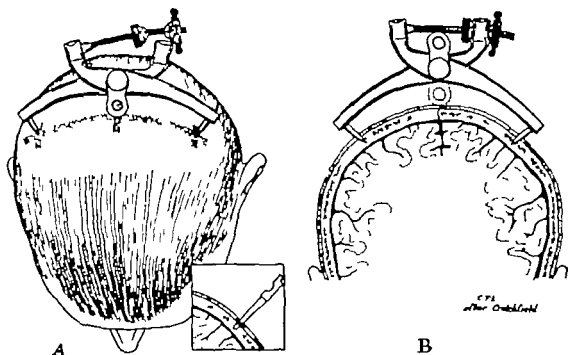

FIG. 335.—Crutchfield tongs for skeletal traction of cervical spine following fracture-dislocations. Insert shows special drill with flange to prevent penetration of inner table of skull. A, Proper position for application of tongs; center of tongs in midline in lateral plane; tongs are in line with mastoid tips. B, Application of tongs completed. (Redrawn from Crutchfield, W. G. *Am. J. Surg.* 28, 692, 1927.)

As a rule following dislocations of the cervical spine and the attendant injury to the intervertebral disc, the intervertebral space between the involved vertebrae will become narrowed over a period of years with the formation of osteophytes or spurs anteriorly and posteriorly. In some cases, fortunately, the intervertebral space may be completely bridged fusing the bodies of the vertebrae.

Skeletal Traction for Fractures or Fracture-Dislocations of the Cervical Spine

In many lesions, the application of skeletal traction followed by conservative measures may be the only treatment necessary. For the more severe lesions, skeletal traction is practically always an integral part of the more radical treatment.

Crutchfield has described the use of skeletal traction in both recent and old fracture-dislocations of the cervical spine. For this purpose, he devised a special type of tongs, which are extremely efficient, particularly from a nursing standpoint. The tongs are applied to the vertex of the skull.

Everyone recognizes the potential complications from the institution of skeletal traction to the skull, yet the condition for which such traction is applied justifies the risk. Skeletal traction may be employed not only in fresh fracture-dislocations with or without cord injury but is also applicable to a group of cases which are difficult to treat, namely, old fractures or fracture-dislocations of the cervical spine wherein inefficient treatment or none at all was given at the time of the original injury. Crutchfield states that in this latter group even after bone-productive changes are demonstrated, relief of symptoms through partial reduction or disimpaction of the fracture may be obtained by the use of skeletal traction, thus eliminating the necessity for open reduction or section of the sensory roots. The tongs are inserted by the following procedure.

Technic (Crutchfield)—After proper preparation of the patient's head, lines are painted on the scalp in the midline of the skull and the approximate plane of the cervical articulations (in line with the mastoid tips). These lines will aid in the proper placement of the tongs. With the traction bar resting on the midline the tongs are bent down upon the transverse line and the points of contact marked for the placement of stab wounds. After injection of novocain, stab wounds just large enough to admit a drill are made down to the skull. A special drill point with a flange at the distal end allows the drill to penetrate only the outer table of the skull. In children, the depth is 3 mm. in adults 4 mm. The points are now fitted into the bony perforations and held in position until the tongs have been locked. The stab wounds are dressed with a collodion dressing. Each morning the skull tongs must be checked and usually, tightened. Even so the tongs may pull out of the skull after traction has been constantly in force for as long as two weeks.

DISLOCATIONS OF THE CERVICAL SPINE

The most common site of dislocation is between the fifth and sixth cervical vertebrae. If the articular processes are overlapped and locked on both sides, a partial or a complete physiologic block of the cord is usually associated and the prognosis is grave. In unilateral dislocations, wherein the inferior articular process of the superior vertebra rides upward, over and forward upon the superior articular facet of the inferior vertebra, neurologic manifestations, such as a partial paralysis of the arm and sensory deficits, may be associated. These changes, however, are usually temporary and recovery may be anticipated.

Prior to any manipulative procedure, it is essential that roentgenograms be made and studied to ascertain the presence of any fracture. The discovery of a small chip fracture of the anterosuperior border of the inferior vertebra is the rule, rather than the exception. This lesion is not significant and has no bearing upon the treatment. The presence of even fine linear cracks through the pedicles, articular processes, or the pars interarticularis, or the presence of a crushing injury to the body of the inferior vertebra, however, should cause one to proceed cautiously.

In the presence of a dislocation uncomplicated by a fracture of any consequence one may employ either of two closed methods of treatment (a) immediate manipulative reduction of the dislocation under general anesthesia, (b) immediate or gradual reduction of the dislocation by means of skeletal traction. Ordinarily it is our policy to adhere to the slower more conservative, and less dangerous method of skeletal traction without general anesthesia.

Reduction of Dislocation by Manipulation

Many orthopedic surgeons prefer general anesthesia with immediate reduction. Ordinarily, this maneuver consists of the Walton technic, or some modification thereof. Eastwood observes that reports in the literature do not bear out the contention that catastrophic neurologic complications are common with this maneuver. It is his opinion that if one uses reasonable care, no serious neurologic complications will arise. Conwell also states that, in simple unilateral and bilateral dislocations of the cervical spine, immediate reduction by manipulation is the procedure of choice. In unilateral cases he prefers the method of Walton, whereas in bilateral cases, he believes the Taylor method is probably safer.

Technic (Walton)—The patient is placed on the table with the head extending over the upper end of the table and being supported by the operator's hands. Under moderate traction and hyperextension, the deformity is increased by rotation of the head away from the lesion. (If the unilateral dislocation is complete the head is usually held in the position which simulates a contracture of the sternocleidomastoid muscle on the affected side; if the lesion is incomplete the head is rotated to the opposite side and the neck is also bent away from the lesion.) In the second maneuver the neck is bent or flexed laterally away from the dislocated side, while the increased deformity attained in the first maneuver is maintained. In the third maneuver the chin is returned to the midline and the cervical spine hyperextended.

Technic (Taylor)—With the patient on the table in a supine position and the head over the end of the table a chin and occiput sling is placed on the patient's head and the ends are passed around the operator's hips. Traction is slowly exerted through this sling, while the assistant exerts counter traction on the shoulder. After the articular facets are disengaged, the spine is gently hyperextended.

Reduction of Dislocation by Skeletal Traction

Following the application of skeletal tongs to the skull (p. 455) reduction may be undertaken immediately under intratracheal anesthesia or the patient may be returned to bed and reduction accomplished gradually over a period of 24 to 48 hours without the benefit of anesthesia. Gallie advocates the first method.

With the patient on a fracture table a special support is placed beneath the head and 20 to 30 pounds of traction is applied for 10 to 15 minutes. A roentgenogram is then made and, if correction is satisfactory traction is continued while the patient's spine is immobilized in a jacket cast from the chin and occiput to the pelvis. If the patient is observed soon after injury gentle manual force may be employed in addition to the traction.

By the slower method, the patient is placed on a firm bed in a horizontal position, and 15 to 18 pounds of traction are applied to the skull tong for a

period of twenty four hours. Roentgenograms are then made to determine the status of the articular processes. If necessary, additional weight is added and the process is continued for another twenty four hours. If the lateral view roentgenograms demonstrate lengthening of the more proximal articular facet to a point level with the superior border of the distal facet the head may be gradually hyperextended and the skeletal traction commensurately decreased. If reduction is complete, a plaster jacket is applied the head being maintained in hyperextension.

Open Reduction of Dislocation

Frequently, the closed methods described above fail to accomplish reduction. Disengagement of the articular processes progresses until reduction is almost possible the addition of further weight, however does not materially improve the situation. In one case, we applied as much as 45 pounds of skeletal traction with the patient under general anesthesia. This, together with general manipulative measures was unsuccessful in disengaging the locked articular facets. After failure of the closed method, one's only recourse is open reduction.

In preparing the cervical spine and the base of the occiput for surgery the patient should be turned on his side and the surgeon should maintain the head, chin, and cervical spine in proper alignment. Careless handling of the head and neck during preparation may produce a most undesirable neurologic complication. The operation should be carried out under local anesthesia.

Technic.—The patient is placed in a prone position, the head being supported in a well padded horse-shoe-shaped head rest. Assuming the lesion is a dislocation of the fifth or the sixth cervical vertebra the area is exposed through a longitudinal midline incision three inches in length (Fig 337). Usually the proper level may be easily determined in that the fifth cervical vertebra is the last bifid spinous process. This anatomy however is not constant nor is the spinous process of the seventh cervical vertebra necessarily the most prominent. The first dorsal may be more prominent. The only infallible method of determining the location consists of the insertion of a needle or pin in an exposed spinous process, followed by a lateral view roentgenogram. After exposing the dislocated articular processes, the anesthetist gently flexes the neck by lowering the headstand until the head and cervical spine are in a horizontal position. With the head slightly bent to the opposite side, a curved periosteal elevator is carefully hooked under the proximal articular processes while traction is constantly exerted on the head, the processes are levered into normal position. The head is then returned to a slightly hyperextended position. If reduction cannot be accomplished by this maneuver facetectomy of the distal process is necessary. If either of the articular processes do not appear well developed or facetectomy has been necessary or if the reduction appears to be unstable, the above procedure should be augmented by a Rogers type of wiring of the spinous processes of the fifth and sixth cervical spinous processes. This, in turn, is supplemented by a bone graft which extends across the laminae of the involved vertebrae. Grafts from the ilium are most suitable.

After Treatment.—Cervical spine traction is continued until the wound is healed, the slightly hyperextended position of the neck being maintained. Thereafter a jacket cast is applied from the chin and occiput to the pelvis.



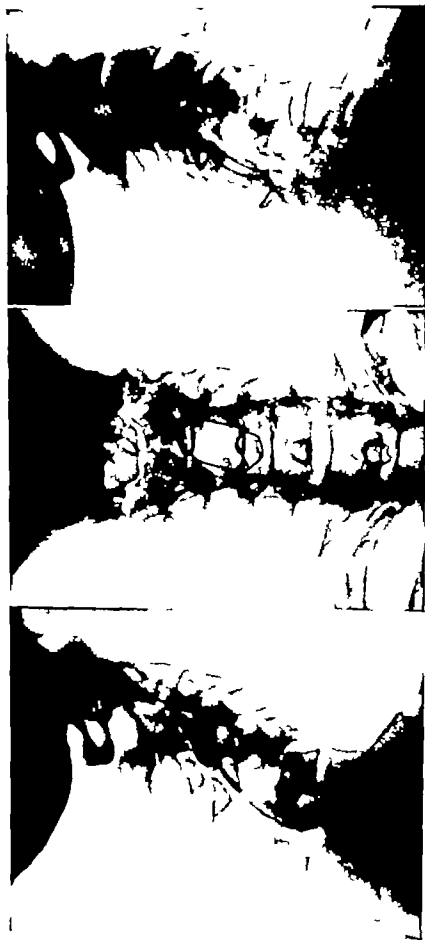

Fig. 224.—Dislocation of fifth on sixth cervical vertebra. Neurologic symptoms were temporary. Two and one-half years after open reduction and Rogers' wiring and fusion, there is a solid bony bridge from the fourth through the sixth spinous processes. The bodies of the fifth and sixth cervical vertebrae subsequently fused.

Walking in the cast is not allowed for a minimum period of eight weeks post operatively. At twelve to sixteen weeks following operation a cervical spine brace is applied and worn for at least three months.

FRACTURE-DISLOCATION OF CERVICAL SPINE

As a rule, fracture-dislocations are even more serious than uncomplicated dislocations. In early cases, alignment and position may usually be restored by skeletal traction. Maintenance of this position is a far more difficult problem.

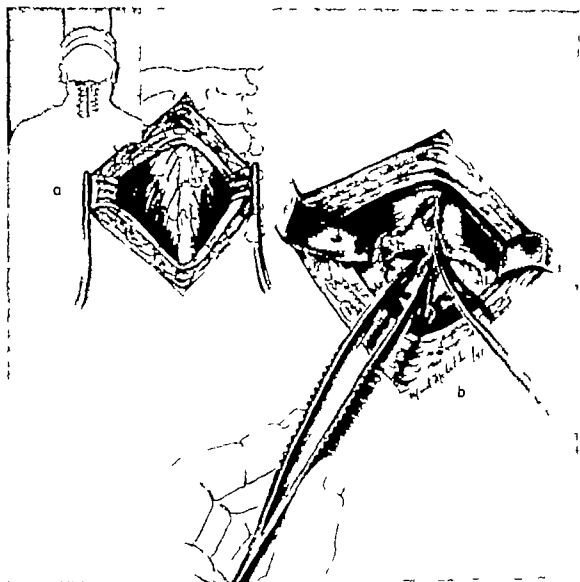

Fig. 227—Rogers technic of open reduction of fracture-dislocation of cervical spine. Subperiosteal approach, exposing posterior aspect of cervical vertebrae, spinous process of dislocated vertebra having first been identified. (From Rogers, W. A. *J Bone & Joint Surg* 25: 245 1942.)

Many fractures of the pedicles or articular processes do not heal well. As soon as the patient assumes an upright position, the deformity recurs slowly over a period of weeks or months, as the fibrous tissue stretches. Even if cord symptoms do not develop from this progressive deformity nerve root symptoms and muscle spasm with limited motion are materially incapacitating. Gallie has been so

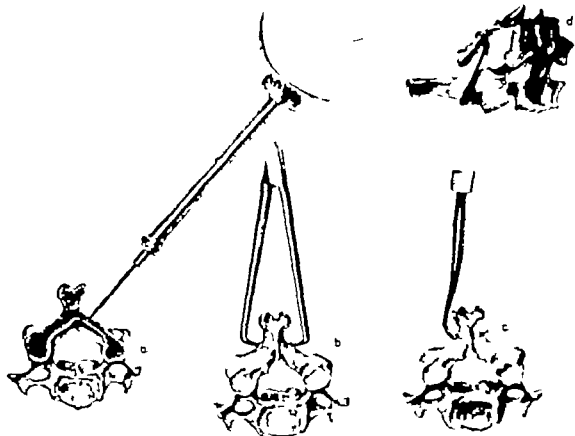

Fig. 338.—Same as Fig. 33. After reduction, fixation secured by wire loop. Hole is drilled on each side of base of spinous process and completed by Volkmann forceps and a small hook. For firm fixation, both ends of wire are passed through hole in opposite direction to form loop around spinous process. Procedure repeated in reverse through distal spinous process. (From Rogers W. A. *J Bone & Joint Surg* 24: 245, 1942.)

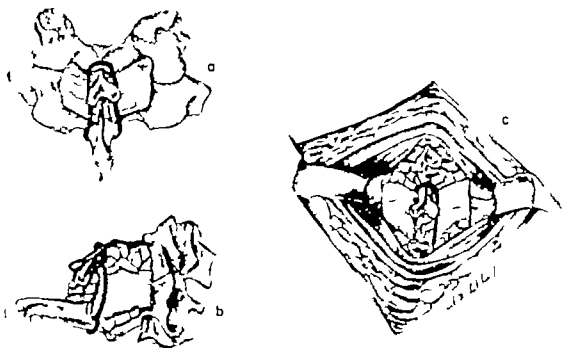

Fig. 339.—Same as Fig. 337. Wire-loop fixation supplemented by fusion with chip or iliac grafts. Note manner of applying and fixing bone graft. (From Rogers, W. *Bone & Joint Surg.* 24: 245, 1942.)

impressed with this tendency to recurrence, he now seriously considers the possibility of operation in every case of fracture-dislocation. The trend at this clinic follows a similar line.

Rogers observes that there are three cardinal points in the treatment of fracture-dislocations of the cervical spine namely the cord must be protected at all times, reductions must be complete or pain may ensue, and fixation must be adequate or recurrence will follow. Rogers has found that closed manipulative procedures for reduction of fracture-dislocations of the spine are dangerous that incomplete closed reduction is likely to be followed by recurrence of pain deformity or cord injury. By open operation, reduction may be accomplished under direct vision with minimal danger. In the presence of fragmentation of the neural arch skeletal traction is a necessary part of the procedure. Even if reduction is not accomplished by skeletal traction alone this measure is usually necessary to overcome muscle spasm to align the fragments, and to protect the cord roots during open reduction. Exceptions to the following treatment consist of bursting fractures of the atlas (Jefferson's) and the extension fracture-dislocations wherein one must rely chiefly upon skeletal traction.

Local anesthesia is decidedly preferable to other forms. The patient is placed upon the operating table in the prone position with the head supported by a cerebellar head rest. In doubtful cases, skeletal traction is maintained during the operation.

Technic of Open Reduction and Fusion (Rogers)—An incision is made in the midline from the prominent spinous process of the seventh cervical vertebra to the easily palpated second cervical spinous process. If the first, second, or third vertebra is involved, the incision is extended toward the occiput. The spinous processes are identified in preparation for subperiosteal exposure of the posterior aspect of the vertebra above and below the involved vertebra. If one is in doubt as to the location of the involved vertebra a needle or pin may be inserted in the spinous process and a lateral view roentgenogram made. The spinous processes lamina and posterior articulations are exposed by subperiosteal dissection. If the neural arch has been fractured, exposure must be carefully carried out to prevent cord damage. The spinous process is steadied by forceps during the subperiosteal stripping. Reduction is then accomplished by light and gentle traction with forceps. If articular processes are dislocated, these may be manipulated into position by the procedure described on page 457. If reduction has been effected preoperatively roentgenograms should be made in the operating room for identification of the involved vertebra. Other wise the wrong vertebrae may be fused.

Internal fixation of the fracture should be accomplished as follows. Usually two and sometimes three vertebrae are included in the internal fixation and fusion. If dislocated, the involved vertebra is fixed to the one below. In cases of fracture the fractured vertebra is fixed to the one above, provided there is continuity between the body and spinous process of each. If continuity of bone is lacking in either the next intact arch on the same end is substituted. In some cases, the vertebrae above and below are included in the fusion.

A small hole is drilled in the outer cortex of the base of the spinous process on each side. By means of a Volkmann forceps, the holes are completed to the base of the spinous process, and are then enlarged with a small hook. A wire is looped through these holes in the manner illustrated in Fig. 339. The wire is passed around the superior border of the upper process, and the ends are inserted

through the hole in the process in opposite directions. The ends of the wire are then passed distally and parallel along the spinous processes to the last spinous process to be fused thence through the hole in this spinous process in opposite directions, and looped around the distal border or inferior border of this process. Before the wire is tightened a pair of periosteal or iliac grafts is laid transversely bridging each interspace. The edges of these grafts are forced beneath the parallel borders of the wire fixation to insure maintenance of the position. Multiple pieces of cancellous bone are then packed wherever possible to reinforce the main grafts.

After Treatment.—Skeletal traction is reduced to about five pounds and is continued during the period of bed rest. Ordinarily if the cord has not been damaged the patient should remain in bed three to five weeks. After the patient is allowed up internal fixation should be augmented by the use of a neck brace. This prevents any undue motion of the neck which might break the wires or interrupt the process of fusion. The brace is worn until fusion is complete which usually is from four to six months.

DISLOCATION OF THE FIRST CERVICAL VERTEBRA (ATLAS)

Dislocations of the first cervical vertebra are generally associated with a fracture of the odontoid process. Willard and Nicholson report a series of six dislocations of the first cervical vertebra, one posterior the others anterior. Three of these were traumatic in origin while the others were spontaneous dislocations, incident to infections of the cervical region. All were reduced spontaneously by the weight of the head following hyperextension. In one case, an anterior dislocation recurred six months after reduction. Conservative treatment was repeated, with the same result. One year after the dislocation, an open reduction was carried out. Traction was applied to the posterior arch of the first cervical vertebra and reduction was accomplished without difficulty. The arches were bound together with a strip of fascia lata, in a manner similar to that described by Mixter and Osgood (Fig 340). Following this procedure the dislocation again recurred. At the second operation, the fascial strip was found to have pulled free from its silk suture. Two wire sutures were then passed around the posterior arches of the first and second cervical vertebrae and the vertebrae fused by a modified Hibbs procedure.

In two cases of dislocation of the atlas on the axis, with fracture of the base of the odontoid process, Bonnet attempted reduction by suspension and the application of a plaster cast. Because of the possibility of sudden death from slipping of the bones, and injury to the cord and medulla, he employed an Albee graft to fix the occiput to the spine. This author states that the operation should not be performed immediately after the accident. Instead, fixation in plaster should be continued for two to three months to permit fibrous attachment of the fragments, thereby minimizing the possibility of displacement of the bones during the operation. In the cases reported by Cone and Turner fusion was performed early.

The majority of cases reported in the literature which were treated by open operative methods, were old cases wherein the deformity occurred in association with neurologic symptoms. This is certainly understandable in view of the magnitude of operative procedures in this region. The exposure is rather difficult and hemorrhagic. Edema of the medulla or pressure upon the cord from subsequent hemorrhage may terminate the procedure fatally. If a progressive

increase in deformity and neurologic symptoms suggests an impending quadriplegia, or even death, correction of the deformity followed by fusion of the occiput to the cervical spine is justified. In one case wherein reduction could not be accomplished Boyd and Murphy, a neurosurgeon, enlarged the foramen magnum and performed a laminectomy on the first cervical vertebra before the medulla was relieved of bony pressure. The occiput was then fused to the cervical spine. Rogers reports a similar case. In a fresh dislocation Cone and Turner decompressed the cord by a laminectomy of the first cervical vertebra. They called attention to an almost identical case which was reported by Kahn and Yglesias.

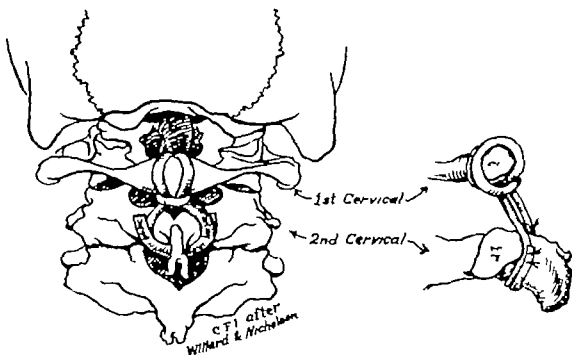

Fig 246—Mixer and Osgood procedure for stabilizing first cervical vertebra with fascial loop. A wire loop utilized in this manner supplemented by fusion, would be a more definite and permanent means of fixation. (From Willard, D. P., and Nicholson, J. T.: *Ann. Surg.* 113: 464, 1941.)

As is usual with regard to relatively rare conditions, there is a lack of unanimity of opinion as to the proper treatment for dislocations of the first cervical vertebra. For a rather complete review of the literature, the reader may refer to the bibliography recorded by Rogers. The technic to be described contains features of the procedures utilized by Cone and Turner, Rogers, and Willard and Nicholson. Because of the danger of a fatal termination from edema of the medulla or pressure upon the cord incident to hemorrhage, the procedure is inadvisable for fresh fracture-dislocations.

Technic of Open Reduction and Fusion.—The base of the occiput and the spinous processes of the second, third, fourth and fifth cervical vertebrae are approached by a longitudinal incision, and the entire field is exposed subperiosteally. If reduction has not been previously effected, manipulative procedures and traction on the first cervical vertebra are carried out to accomplish reduction if possible. If a laminectomy is necessary for relief of pressure on the cord, the graft must extend from the occiput to the third cervical vertebra. With a Hudson burr openings are made in the occipital bone on each side of the midline approximately one inch above the posterior arch of the foramen

magnum. Through these openings, the dura is separated from the skull and protected while the holes are being drilled. Holes are drilled in the pedicles of the first cervical and the spinous processes of the second, third and fourth cervical vertebrae. Short lengths of wire are next passed through these holes. Two iliac grafts are now laid parallel on the laminae extending from the occiput to the third cervical vertebra, and are fastened in place by stainless steel wire loops. If laminectomy of the second cervical vertebra is not required, the first cervical vertebra is bound to the second cervical vertebra with a loop of stainless steel wire to insure stabilization, as described by Mixer and Osgood (Fig 340). Parallel iliac grafts are then laid from the lamina of the first cervical vertebra to the third cervical vertebra.

After Treatment.—(See p 463)



Fig. 341.—Patient gradually developed severe neurologic symptoms from progressive displacement of first on second cervical vertebra. Complete muscle power regained after enlargement of foramen magnum, laminectomy of first cervical vertebra, and fusion of occiput to cervical spine.

STERNUM

Fractures of the sternum generally occur at the junction of the manubrium and body, the former being displaced anteriorly. Even though the fracture cannot be reduced manually and a definite deformity can be palpated, open reduction is seldom indicated. The appearance of the bony prominence constitutes the chief reason for operation, union of the fracture in malposition has no serious consequence.

CLAVICLE

Many fractures of the clavicle cannot be perfectly reduced by conservative measures or after reduction, cannot be maintained in perfect anatomic alignment, nevertheless, the cosmetic and functional results usually are satisfactory. Nonunion is rare. Even in young women or girls who are particularly anxious that there be no apparent deformity the fracture should usually be treated by rest in bed with the shoulder girdle hyperextended, with or without traction.

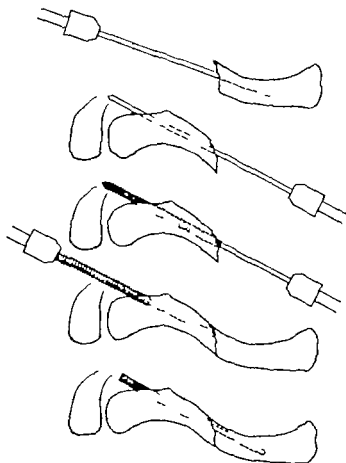

Fig. 312.—Intramedullary fixation of clavicle (D. McKeever). Intramedullary pin must be of heavy construction and stiffly tempered to withstand unsupported weight of upper extremity without bending or breaking. Threaded portion prevents pin from wandering.

Intramedullary fixation is adaptable to fractures of the clavicle. The pin must be of rather heavy construction stiffly tempered to withstand the unsupported weight of the upper extremity without bending or breaking and threaded through one half of its length this latter feature prevents the wire from wandering. This method of fixation is preferable to more rigid forms of fixation such as plates.

Technic (D McKeever)—A linear incision about one inch in length for transverse fractures, and as long as necessary for comminuted fractures, is made over the site of the fracture. Dissection is carried down to the clavicle but the periosteum is not stripped. A Steinman pin one-eighth inch in diameter is passed into the medullary canal of the proximal fragment, a distance of one and one-half to three inches, then distally in the medullary canal of the lateral frag

ment to emerge near the coracoid tuberosity of the clavicle. The skin is lightly retracted to one side a small stab wound is made and the pin is permitted to emerge through the wound. This pin is then removed. A one-eighth inch Steinman pin which is threaded throughout half its length is then selected. The unthreaded end is cut off so that the remaining part is approximately one-half inch shorter than the depth of the hole drilled in the proximal fragment of the clavicle. This end is then placed in the chuck of the hand drill and passed in a retrograde fashion into the lateral fragment of the clavicle. When it emerges through the skin the drill is reversed withdrawing the pin until the tip of the unthreaded end is at the fracture site. The fracture is reduced and the pin is drilled into the proximal fragment until the beginning of the threaded portion reaches the fracture line. The threaded portion must not cross the fracture line as this might produce distraction. Final roentgenograms verify position. The redundant portion of the pin is then cut off beneath the skin.

After Treatment.—After the wound heals, the patient is ambulatory with the arm supported by a sling for one to two weeks. Callus and union should be adequate in eight to twelve weeks. Thereafter the wire is removed.

FRACTURES ABOUT THE SHOULDER

Fracture of the Glenoid and Neck of the Scapula

Open reduction and internal fixation of fractures of the glenoid or neck of the scapula are not only difficult but the reduction is usually disappointing. The same is true for skeletal traction or conservative measures. Fortunately despite medial displacement the end results are usually satisfactory. If the acromion should present an obstacle to abduction an acromioplasty will provide relief.

Technic.—The posterior aspect of the shoulder joint and the glenoid are exposed by a posterior approach (p. 159). If exposure is limited the tendon of the infraspinatus muscle may be incised by a U shaped incision and turned back a short distance taking care not to injure the suprascapular nerve and the accompanying vessels. After exposure of the fracture the lateral fragment is grasped with forceps and with manipulation of the shoulder aligned with the main segment of the scapula. Internal fixation to meet the individual demands may consist of screws, wires or an intracapsular pin passed through the head of the humerus, across the joint into the scapula. Fixation is difficult because of the limited exposure.

After Treatment.—An abduction traction humerus splint is applied and worn for a period of three weeks. Thereafter physical therapy is instituted the brace being worn between exercise periods for an additional three weeks.

Fracture Epiphyseal Separation, or Fracture-Dislocation of the Head of the Humerus

Fractures of the surgical or anatomic neck, or separation of the upper humeral epiphysis seldom require open reduction. Manipulation or traction is usually adequate unless the head is severely rotated or soft tissue interposes between the fragments, preventing proper position. A mild degree of displacement, angulation or rotation is of no consequence. Union takes place rapidly

and function is satisfactory. If an operation seems necessary reduction usually is not difficult. Fixation is secured by wire loops, screws, or by pins inserted from above downward. If possible the epiphyses in children should not be violated. Usually a small triangular segment of the upper humeral metaphysis attached to the proximal fragment affords a ready means of fixing the epiphysis to the shaft.

An isolated avulsion of the greater tuberosity is most commonly observed in connection with anterior dislocation of the shoulder. These also may be treated conservatively unless the bony fragment retracts under the acromion. In this case, prompt replacement and fixation by sutures or wire loops is indicated to re-establish function in the short shoulder muscles. Exposure is accomplished through the posterior limb of a Cubbins approach (p 155) or a transacromial approach (p 157). (See also Supraspinatus Syndrome.)

Fig. 242.—A. Fracture through surgical neck of humerus, with dislocation of head and fracture of greater tuberosity. B. After open reduction and internal fixation with wire loops.

Fractures of the surgical or anatomic neck of the humerus with dislocation of the head usually require surgery. If observed early conservative methods may occasionally succeed. Repeated, forceful attempts at closed reduction are unwarranted. Rather open reduction with re-establishment of anatomy to as near normal as possible is proper therapy. While there may be limitation of motion and some pain the result is satisfactory if comminution is not too extreme. Only the technic for fracture-dislocation without comminution will be described in detail. In the presence of severe comminution of the head of the humerus and the tuberosities, an assembly of the fragments may be relatively impossible. Here, the Jones reconstruction procedure (p 472) is applicable, particularly in middle-aged or elderly individuals.

Technic.—The shoulder is exposed by a Cubbins incision (p 165) The deltoid is reflected backward and laterally to provide adequate exposure. Usually, the head of the bone is entirely extra articular and without soft tissue attachments. The rent in the capsule is enlarged, the head replaced in the joint and apposed to the shaft. A small, proximal fragment may be fixed by a technic similar to Nicola's operation for recurrent dislocation the long head of the biceps is divided at the bicipital groove and the proximal end drawn through a hole drilled in the distal fragment and the head of the humerus.

If the proximal fragment is large fixation may be secured with wire loops or screws, or a pin may be inserted vertically through the lateral border of the head into the shaft. Avulsion fractures of the tuberosities are fixed to the head by loops of stainless steel wire. Removal of the lateral two-thirds of the acromion process permits a better range of motion and a less prolonged convalescence.

After Treatment.—The Campbell traction humerus splint (p 65) is applied with only sufficient traction to maintain fixation. Active and passive motion and physical therapy are begun at the end of three weeks.

The end results of this procedure depend upon the rapidity of revascularization of the loose fragment. The head of the bone is in reality a free graft as the upper fragment is completely detached and a new blood supply must be established for regeneration and union. As the normal contour is rarely maintained, in adults some incongruity of the head of the bone with a commensurate loss of function may be anticipated. In young individuals perfect function may be restored.

Comminuted Fracture of the Head of the Humerus

Comminuted Fracture-Dislocation of the Shoulder

Heretofore, the surgical treatment of these traumatic lesions has been more or less ignored in that no satisfactory method has been available. Many of these injuries take place in elderly individuals thus any extensive operation on the shoulder is likely to be followed by pain and considerable limitation of motion. The head of the humerus being in several pieces, and the tuberosities usually being avulsed, fixation of all pieces and restoration of any semblance of normal anatomy is practically impossible. Mere excision of the head of the humerus and its comminuted fragments has long been recognized as entirely inadequate, since voluntary muscle control of the shoulder postoperatively is essentially nil or the function of the shoulder is extremely impaired because of stiffness.

Laurence Jones has devised a tendoplastic reconstruction for any traumatic entity wherein the head of the humerus must be removed this procedure solves many of the difficulties attendant upon reconstruction of a fairly serviceable extremity. We have employed the method in a relatively small series of cases, with gratifying results. Jones' operation is based upon sound anatomic and physiologic principles (1) that movement of the shoulder demands fixation of both the glenoid and the head of the humerus, two distinct muscle systems being involved (2) that the major function of the capsular or 'short rotator' muscles is stabilization of the head of the humerus in the glenoid cavity (3) that the anterior and posterior groups of the short muscles are of approximately the same weight and muscle volume, and are symmetrically placed opposite each

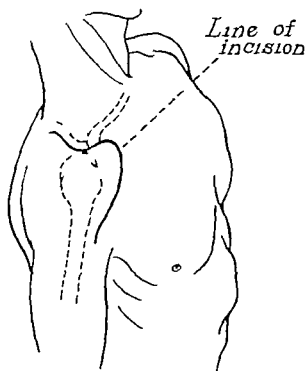

FIG. 344.—Laurence Jones' tendoplasty procedure for comminuted fractures of head of humerus, or comminuted fracture-dislocations of shoulder. Skin incision for Cubbins approach to shoulder. (From Jones, Laurence: *Surg. Gynec. & Obst.* 73: 433 1942.)

Acromial capsular incision (optional)

Coracoid capsular incision (optional)

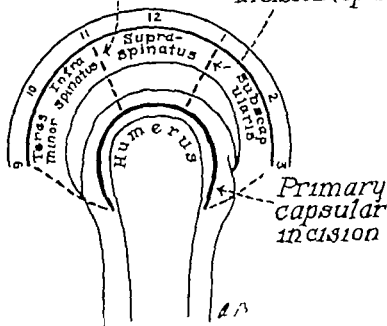

FIG. 345.—Same as FIG. 344. Diagram of "Borseahoe" and shoulder clock aids in proper localization of capsular flaps. See also Figs. 346, 347 (From Jones, Laurence: *Surg. Gynec. & Obst.* 73: 433 1942.)

other, they pull not only against their bony insertion but against each other through the supraspinatus tendon (Ch. XX). In the technic described below this relationship is re-established and gives the muscles the added purchase of a lower insertion.

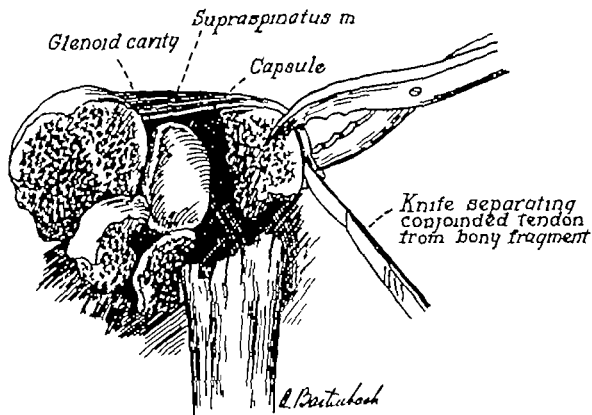

Fig. 346.—Same as Fig. 344. Head of humerus and comminuted fragments removed from joint. Bony fragments adherent to conjoined tendon separated by sharp dissection. (From Jones, Laurence Burn, *Gynec. & Obst.* 73: 483 1942.)

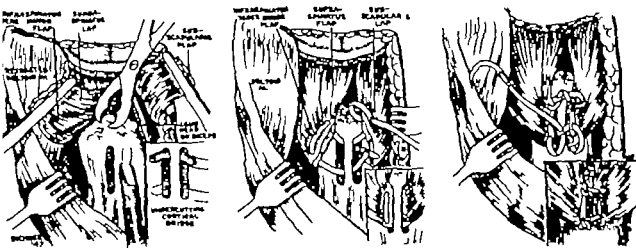

FIG. 317.—Upper end of humeral shaft reshaped and two grooves created for reception of capsular components. Posterior flap (supraspinatus-infraspinatus-teres minor) and anterior flap (subscapularis) laced into grooves with a strip of fascia lata. (From Jones, Laurence Surg., Gynec. & Obst. 73 433 1942.)

The preoperative requirements are as follows (1) A properly fitting abduction humerus splint which will maintain the shoulder in neutral rotation and at a position of 135 degrees abduction must be available (2) The patient

must be placed on his side with the injured shoulder uppermost adequate posterior exposure is impossible with the patient in the supine or a semiroated position. (3) An assistant must be available to hold the hand and semiflexed forearm, manipulate the extremity through a wide range of rotary movements, and, finally, to maintain the shoulder in a fixed position of neutral rotation and 135 degrees abduction during the implantation and fixation of the flap. This position must be maintained continuously until the arm is immobilized on the abduction humerus splint.

Tendoplastic Repair (Laurence Jones)—The shoulder is exposed by a complete Cubbins incision (p 155). A fringe of muscle and fascia is left attached to the clavicle, acromion and spinous process of the scapula to facilitate final closure and resuture of the deltoid muscle. The anterior two-thirds of the deltoid is separated bluntly from the underlying structures, and retracted laterally and downward. A horseshoe shaped incision is made from before backward along the margin of the bicipital groove the lesser tuberosity and the margin of the greater tuberosity, detaching the capsule and conjoined tendons from the humerus. If this mobilization has been accomplished wholly or in part by fragmentation of the tuberosity and the head each capsular attachment is removed from the comminuted bony fragments. From a lateral view of a right shoulder the short shoulder tendons are attached to the humerus clockwise as follows: the subscapularis tendon is situated between one and three o'clock, the supraspinatus tendon is between one and eleven o'clock, and the conjoined tendon of the infraspinatus and teres minor is situated between nine and eleven o'clock. An incision which begins at the margin of the greater tuberosity at one o'clock, and extends toward the coracoid process affords an excellent exposure of the shoulder joint and mobilization of the tendons. The subscapularis flap is completely mobilized by detachment from the lesser tuberosity and, below by sharp dissection along the bicipital groove. If fractured, the lesser tuberosity is dissected away from the subscapularis flap. Similarly a superior and posterior flap consisting of the conjoined tendons of the supraspinatus, infraspinatus, and teres minor is created. Mobilization of all flaps is completed by transverse incisions at the base of the horseshoe. Thereafter all comminuted fragments of the head of the humerus are removed, together with any segments of the tuberosities. The upper end of the humerus is rounded off with bone-biting forceps. Two inches below the rounded end of the bone, two longitudinal slots of appropriate size to receive the two flaps are formed in the shaft of the humerus. The medullary under-cut converts these into a bony tunnel, as illustrated. A strip of fascia lata from the lateral surface of the thigh is affixed to a Galilei fascia needle and utilized to suture the anterior (subscapularis) flap and the posterior (infraspinatus teres minor supraspinatus) flap in their respective slots and to each other by a reinforcing outside buttress suture. All flaps should be taut with the arm abducted to 135 degrees. Finally, the deltoid muscle is resutured to the acromioclavicular fringe.

After Treatment.—The upper extremity which has been maintained continuously in neutral rotation and at 135 degrees abduction is immobilized on an abduction humerus splint. Physical therapy and abductive exercises, beginning with shrugging of the shoulders, are instituted as soon as the sutures are

removed. With the return of muscle power, complete abduction with the arm still supported on the splint is carried out, followed finally by rotary exercises. The splint is usually removed four weeks postoperatively, but is worn at night for an additional two to four weeks.

The end result of this reconstruction procedure is not a normal shoulder, any more than a Whitman reconstruction of the hip produces a normal member. It is, however, the best course in any situation wherein the head of the humerus must be removed and provides a stable shoulder with relatively excellent muscular function and a most satisfactory range of motion.

Fig. 342.—A Short oblique fracture of shaft of humerus. B Fixation with Vitalium plate and four screws.

SHAFT OF THE HUMERUS

Since the introduction of hanging casts we seldom resort to open reduction of fractures of the shaft of the humerus. This treatment has been eminently more satisfactory and easier for us and for the patient than the older closed methods or the newer, surgical procedures.

Briefly open reduction and internal fixation are indicated when the hanging cast, and occasionally, other closed methods, are either not applicable or less efficient, as, for example, (1) associated injuries which necessitate bed rest, (2) fracture of the lower metaphyseal region of the humerus (3) segmental, or third fragment fractures, and (4) associated injuries of the elbow which require early mobilization.

Fig 349.—Comminuted segmental fracture of shaft, we believe, is essentially only indication for use of intramedullary pin in humerus.

The ordinary methods of fixation described earlier in this chapter (p. 374) are applicable to the humerus, namely, transfixion screws for long oblique butterfly, or torsional fractures, and plates and screws for short oblique, or transverse fractures. Intramedullary pins may also be used for the latter group, but are particularly suitable for comminuted or segmental third fragment fractures, or for associated injuries which require early mobilization of the elbow wrist and fingers. The approaches to the shaft of the humerus are described in Chapter IV.

Intramedullary Fixation of Fractures of the Humerus—Küntscher nails must be available in lengths from 20 to 28 cm., and in diameters of 5, 6, and 7 mm. A round rod a little larger than the ordinary Smith Petersen guide pin will also serve quite satisfactorily.

The humerus may be pinned from either end. If pinned from the distal end, the nail must be sufficiently long to engage the cancellous portion of the head of the humerus. The wide intramedullary portion of the upper third of the shaft does not give the pin sufficient stability and purchase. The distal end of the pin must be relatively flush with the bone otherwise the triceps tendon may be irritated.

The approach from the proximal end of the bone has these advantages: the pin is always engaged in the cancellous portion of the head; the length of the pin does not have to be as exact; if the pin traverses the fracture distally by four inches, fixation ordinarily will be stable.

Technic for Distal End of the Humerus—A two-inch incision is made over the posterior surface of the lower end of the humerus, approximately two inches above the olecranon fossa. The bone is exposed through a longitudinal incision in the triceps tendon. With a drill and chisel, a slot is created in the posterior cortex of the humerus, of sufficient size to allow introduction of the pin into the intramedullary portion of the lower fragment as far as the fracture site. The position of the pin is then changed so the humerus may be exposed on its anterior surface. After exposure of the fracture site and reduction of the ends of the fragments, the nail is introduced into the proximal fragment, and thence up to the head of the humerus. Roentgenograms should be made before driving the nail home that one may be certain the nail is of proper length. The end of the nail should be approximately one half inch from the articular surface of the shoulder joint.

Technic for Proximal End of the Humerus—The patient is placed in a prone position with a large sandbag beneath the shoulder. With the arm adducted and in internal rotation a small longitudinal incision is made over the lateral aspect of the acromion. The deltoid muscle is split and detached from the acromion over a short area sufficient to expose the greater tubercle. Dissection too far distal endangers the axillary nerve. A hole is then drilled through the humerus at a point directly behind the greater tubercle and the pin is introduced through this hole across the fracture as described above. The distal end of the pin should traverse the fracture site by at least four inches.

After Treatment—The arm is immobilized on an abduction humerus splint until the soft tissue wound is healed. Thereafter only a sling is necessary and active exercises may be begun immediately.

LOWER EXTREMITY OF THE HUMERUS

Operations will be described for reduction of the following fractures (1) T fractures (2) side-swipe fractures, (3) fractures of the articular surface (4) fractures of the humeral condyles in children, i.e. (a) supracondylar fractures, (b) fractures of the medial condyle, (c) separation of the medial epicondyle of the humerus, (d) fractures of the lateral condyle, (5) fractures of the humeral condyles in adults

T Fractures

In the adult, the most common type of fracture involving the lower end of the humerus is the T fracture, in which the fracture line starts in the groove on the articular surface of the trochlea and extends upward between the condyles for varying distances, then transversely across the shaft, separating the condyles from each other and from the shaft itself. The muscle tension exerted on the outer edges of the condylar fragments pulls them distally tilting the central portion of the articular surface proximally and resulting in a V shaped deformity. These fractures are caused by considerable violence and are frequently associated with compound wounds. Closed reduction or skeletal traction usually is followed by tilting and rotation of the fragments resulting in narrowing of the humeral articular surface from the V-shaped deformity. As the olecranon cannot fit properly into this narrowed surface full extension of the joint is inhibited. If the fracture is not compound, open reduction, with some type of internal fixation is usually preferable to conservative methods.

Van Gorder has stressed the fact that restoration of the articular surface of the humerus must be relatively anatomic if the end result is to be satisfactory. The secret of success in proper apposition of the fragments and the insertion of metal fixation is an adequate exposure. Van Gorder points out the advantages of the Campbell posterior approach to the elbow as follows (1) it is preferable to other forms of approach as the fracture is adequately exposed (2) because of the wide exposure, more freedom in the selection of the type of internal fixation is allowed (3) there are no large blood vessels or nerves in the area of the incision the ulnar nerve being previously identified and retracted medially (4) it is the only approach to the elbow which affords a clear view of all of the involved articular surfaces of the joint line.

Another proposal by Van Gorder facilitates the operation. The patient is placed in a prone position on the table with the arm resting over the edge of an armboard, the elbow being at a right angle. The preoperative roentgenograms of supracondylar T fractures of the humerus should be studied carefully before the operation and the exact type of fixation should be selected so the plate may be bent to conform to the general contour of the area to which it is to be applied. A proper assortment of screws, wires, Knowles pins, and butterfly plates should be available.

Technic.—The elbow joint is exposed by the Campbell posterior approach (p 162). The condylar fragments are manipulated into satisfactory alignment and the contour of the humeral articulation is restored to as near normal anatomy

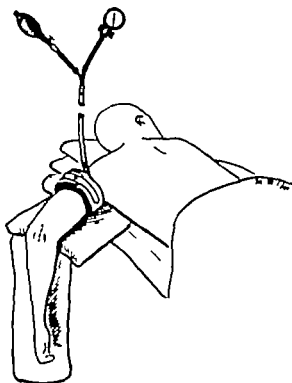

Fig. 350.—Prone position with elbow flexed over arm board facilitates open reduction of fractures involving elbow joint and lower metaphyseal region of humerus. (From Van Gorder G. W. *J Bone & Joint Surg.* 23: 23 1940.)

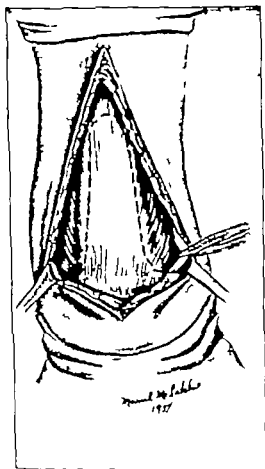

Fig. 351

Fig. 352.

Fig. 351.—Campbell posterior approach to elbow joint provides wide exposure for open reduction of T fractures on condyles. (From Van Gorder G. W. *J Bone & Joint Surg.* 23: 278 1940.)

Fig. 352.—Open reduction and internal fixation of T fracture of condyles of humerus. (From Van Gorder G. W. *J Bone & Joint Surg.* 23: 278 1940.)

as possible. Loose fragments of the articular surface which cannot be replaced must be removed, as the small particles of bone probably will not unite, but will become loose bodies and give rise to traumatic arthritis. In this event, perfect approximation and restoration of the articular contour is of course impossible.

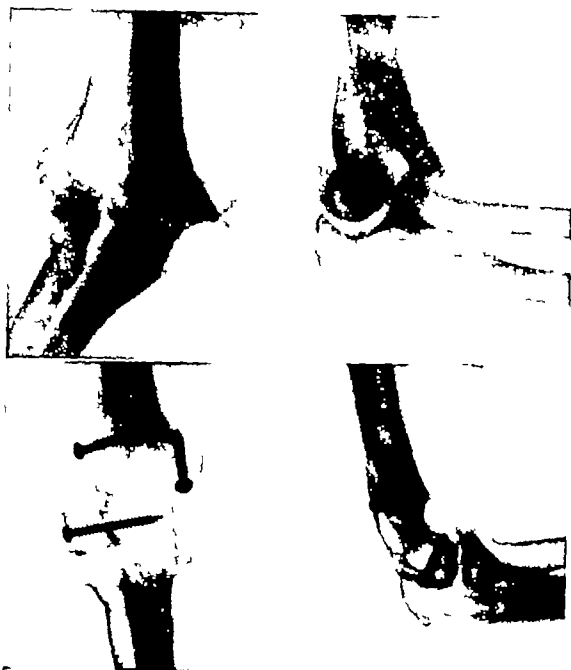

Fig. 252.—T fracture of condyles of humerus fixed by three transverse screws.

The alignment is maintained by means of forceps, while a Knowles pin or screw is inserted transversely from one fragment into the other. This converts the T fracture into a supracondylar fracture. Fixation of the supracondylar fracture may then be completed by the application of a plate to the posterior aspect of the humerus or by the insertion of two long screws in an X fashion across the fracture site. If a Y plate is used the order of procedures is as follows: one limb of the Y is fixed to a condylar fragment. The two condyles are next

apposed and their fixation is completed by a screw inserted through the opposite limb of the Y. The supracondylar portion of the fracture is then reduced and the longitudinal limb of the Y affixed to the metaphyseal portion of the humerus by a screw.

After Treatment.—The arm is immobilized in an abduction humerus splint. Unfortunately, the elbow cannot be mobilized at an early date on account of the transverse fracture above. Six to eight weeks may elapse before union is sufficiently solid to permit any movement. This fact usually accounts for the poor results secured; seldom if ever, is normal function restored. A range of flexion to 80 degrees and extension to 150 degrees with relatively normal rotation of the forearm is regarded as an excellent result. Fibrous ankylosis of the elbow is not infrequently encountered, and occasionally osseous ankylosis develops. Should ankylosis be present to a degree which prevents a practical range of motion, restoration of the contour by open operation will facilitate subsequent arthroplasty.

Side-Swipe Fractures

Side-swipe fractures are clinical entities only so far as the mode of injury is concerned; namely, an elbow which is allowed to protrude from a car window is struck by an automobile passing in the opposite direction. Here, aside from the gravity of the injury, all similarity ceases; bizarre and grotesque combinations of fractures may be produced by this type of injury. Associated soft tissue injuries vary from minor lacerations and excoriations to massive Type III compound wounds.



Fig. 264.—Compound comminuted fracture of olecranon with anterior dislocation and displacement of head of radius and shaft of ulna, sustained by "side-swipe" injury. Alignment of multiple fragments maintained and recurrence of dislocation prevented by intramedullary pin and circumferential wire loop.

The most common combination consists of a comminuted fracture of the olecranon at the level of the coronoid process, associated with anterior dislocation of the head of the radius and the distal fragment of the ulna. Fracture of the middle and lower third of the shaft of the humerus is usually associated.

Treatment consists of reduction of the anterior dislocation and fixation of the comminuted fracture of the olecranon by the use of an intramedullary wire. A hanging cast is applied usually by the tenth day for the fracture of the humerus.

To this basic combination any or all of the following fractures may be added (1) Fracture of the shaft of the ulna. The intramedullary wire employed to fix the comminuted fracture of the olecranon also serves to immobilize the fracture of the shaft of the ulna. The wire should be inserted in a retrograde manner from the shaft fracture (p 504) however, as in this manner a minimum amount of contaminated material is carried down the intramedullary canal. (2) Comminuted fracture of the head of the radius. The Boyd approach (p 187) affords adequate exposure of the fracture of the olecranon and the comminuted fracture of the radius. Treatment of the latter consists of removal of the radius to the proximal edge of the orbicular ligament. (3) Fracture of the shaft of the radius. This fracture is immobilized by the use of an intramedullary wire (p 506) or other means. (4) T fracture of the condyle of the humerus. Fixation of this injury is secured as described above (p 476).

Every fracture cannot receive complete attention immediately following the injury. Attention is particularly directed toward the care of the compound wound and toward the restoration of the elbow joint. If necessary fractures of the shafts of the long bones may be neglected until a later date. In the presence of so many injuries in the same extremity, nonunion of one or more fractures of the shaft of the long bones may be anticipated for these, an onlay bone-graft procedure will be required. Trauma to the elbow joint is usually so severe that residual disability is certain. Results vary from a complete ankylosis to a fairly serviceable range of motion. Frequently, fibrosis or callus formation in the soft tissues and about the joints is so extensive that only a few degrees of motion remain. Even so restoration of contour of the elbow to as nearly normal as possible creates conditions favorable to future restoration of motion by an arthroplasty.

In elderly people, or with comminution so extensive that assembly of the pieces is impossible, conservative treatment is in order. While the roentgenographic and cosmetic appearance of the elbow may not be pleasing many patients will do fairly well.

Fractures of the Articular Surface of the Humerus

Treatment should be selected according to the degree of displacement of the fragments and the extent of damage to the articular surfaces. Surgical intervention is always warranted unless the fracture is incomplete, or there is only slight or no displacement. The most common injury is a fracture of the articular surface of the capitellum. Roentgenograms may be misleading as to the size of the fragments. Frequently a large segment of articular cartilage is sheared off with a minimal amount of cancellous bone. The fragment is thus considerably larger than the roentgenogram would lead one to believe. In this respect, the injury is somewhat comparable to tangential fractures of the patella. More extensive trauma may produce a fracture of the anterior half of the capitellum, or a fracture of the entire capitellum together with a small piece of the trochlea.

If the fragments are small (Fig 407) treatment is carried out as for a loose body. Usually a lateral approach is adequate (p. 165). The loose fragment of bone is removed, the joint is thoroughly inspected for small pieces of cartilage or bone and the fractured surface of the condyle treated so as to present as smooth an articular surface as possible.

If the fragments are large replacement and internal fixation may be possible in a manner similar to that employed for fractures of the external or internal condyle (p 485)

In more extensively involved articular surfaces in adults, replacement of the fragments may be impossible. Another alternative excision of the fragments, may leave such an incongruous and irregular surface as to be incompatible with function. If the dimensions of the expanded lower end of the humerus are adequate to permit the construction of a new condyle, a modified arthroplasty should restore excellent function.

Technic.—A posterolateral incision (p 162), beginning five inches above the elbow and terminating one inch below, is made parallel with the external border of the aponeurosis of the triceps muscle. Dissection is continued through the outer edge of the aponeurosis to the humerus thence distally through the posterior capsule of the joint to just below the head of the radius. With a periosteal elevator the periosteum is stripped from the lower two inches of the posterior surface of the humerus. The ulnar nerve just posterior to the internal condyle is avoided by dissection close to the bone. The ligamentous and muscular attachments of the external condyle are separated subperiosteally and the joint is dislocated. One should be particularly careful to preserve the capsule and the periosteum intact on the anterior surface if there is excessive stripping of the soft tissues, through which a large portion of the circulation is derived, sequestration of the reconstructed articular surfaces may take place later. The fracture site is then thoroughly examined and all loose particles are removed. The damage to the bone and cartilage is always much more extensive than is apparent in the roentgenogram.

The radius and ulna are displaced backward and rotated outward in order to permit adequate exposure of the articular surface of the humerus. With a chisel and osteotome, the lower extremity of the humerus is now made into one convex condyle the internal side being slightly longer than the carrying angle may be preserved if possible. The contour is then rounded and smoothed with a file and reduction is effected. The periosteum over the posterior surface of the humerus, and the posterior capsule are closed with No. 0 plain catgut, and the aponeurosis of the triceps, and the deep fascia are similarly sutured.

After Treatment.—The elbow is immobilized in a posterior metal right angle splint. If a modified arthroplasty has been employed active and passive movements and physical therapy are instituted after ten days.

Motion ranging from 50 degrees' flexion to full extension is restored. Function returns rather rapidly permitting the patient to resume his occupation after six weeks unless engaged in manual labor. The interposition of fascia lata as in arthroplasty seems to be unnecessary because of the wide joint space provided by excision of the small fragments of bone and the presence of normal articular cartilage in the semilunar notch of the ulna.

Fractures of the Humeral Condyles in Children

Each of the numerous fractures observed about the humeral condyles in children present so many factors that are peculiar to themselves that a detailed description of each is warranted. In the subsequent sections it is assumed that we are dealing with complete and displaced fractures incomplete fractures of

the humeral condyles without displacement may be treated by conservative measures, with uniformly perfect anatomic and functional results. A substantial number of supracondylar fractures will require open reduction and internal fixation. Condylar fractures, almost without exception, should be opened and stabilized by some form of internal fixation, otherwise, in almost every case, nonunion or malunion of the external condyle, or malunion of the internal condyle followed by a sequence of complications, will be the outcome.

Certain features of condylar fractures are common to all. The impression gained from the roentgenogram at the time of fracture may be misleading since the fragment, which consists chiefly of cartilage in the younger age group does not appear large and the displacement, although in reality pronounced, may not seem appreciable. Attached to the internal and external condyles are the strong flexor and extensor groups of forearm muscles, respectively. After fracture, the condyles are displaced by the pull of these muscles and often turned end over end and rotated. Although free access to the fracture site is obtained at operation difficulty may be encountered in accurately fitting the fractured surfaces together. After reduction is accomplished, the necessity for some form of internal fixation is easily demonstrated if the attached muscles are placed under slight tension, the most gentle traction will displace the fragment. A rustless steel wire nail fulfills all the requirements. In many cases, the nail must be driven through the line of epiphyseal attachments, although this is a theoretical objection no irregularity in growth or premature ossification from this source has been observed following this procedure. Ordinarily, the wire fixation may be removed six to eight weeks after insertion.

In 1945 Boyd and Altenberg made a survey of all of the fractures about the elbow in children treated at the Campbell Clinic. They studied 713 fractures in children of twelve years of age or younger distributed according to the following table

		NO. CASES	PERCENTAGE
Supracondylar fractures		465	65.4
Condylar fractures		180	25.3
Lateral condyle	124		
Medial epicondyle	33		
Medial condyle	23		
Fractures of the neck of the radius		34	4.7
Monteggia fractures		16	2.3
Olecranon fractures		12	1.6
T condylar fractures		6	0.8
Total		713	100.0

This study has substantiated our ideas in regard to the indications and the type of treatment for these fractures. The subsequent sections deal only with the fractures of the lower end of the humerus in children. Fractures of the neck of the radius, Monteggia fractures, olecranon fractures, and T condylar fractures are discussed elsewhere.

In all fractures about the elbow in children, the question arises as to damage to the nerves and impairment of circulation. The surgeon is spared considerable embarrassment by ascertaining the existence of injury to nerves or vessels before rather than after treatment this is particularly true in supracondylar fractures. If the patient can fan the fingers with the metacarpophalangeal joints extended and can oppose the thumb to the little finger the

three major nerve trunks are intact. The sensory distribution of these nerves should also be tested. Impairment of circulation is manifested by a diminution or absence of the radial pulse and the presence of swelling, cyanosis and paresthesia or anesthesia of the hand and fingers. The same examination should be repeated following treatment.

Ischemic or Volkmann's contracture is a common complication following fractures about the elbow, particularly, supracondylar fractures. This complication may be unavoidable. Observation of the circulation of the hand however is an essential part of the after treatment. If open reduction and internal fixation have been employed circulatory disturbances are less likely to arise apparatus may be loosely applied or may be temporarily discarded if indicated, without fear of losing the reduction. Further actively flexed positions of the elbow are neither necessary nor desirable. To prevent tourniquet paralysis, care should be exercised in their application and use. Pneumatic tourniquets are preferable in that the exact amount of pressure is known and is distributed evenly over the upper portion of the arm. A definite time limit should be rigidly observed.

Supracondylar Fractures

In the study made by Boyd and Altenberg supracondylar fractures represented well over one-half of the fractures of the elbow in children being most common in those between the ages of five and eight years. In this series of 460 cases, the radial nerve was damaged in 2.4 per cent and the median nerve in 1.5 per cent. Ulnar nerve lesions were manifested in only two patients. In practically every case the damage to the nerves was of a transient nature. In only two was exposure and suture of the nerve necessary, the radial nerve being involved in both.

In the majority of cases, a satisfactory anatomic restoration may be accomplished by closed measures. If the fracture is observed relatively early immediate manipulation and reduction are indicated. If swelling of the soft tissue precludes the Jones position, conservative measures, such as those described by Dunlop and by Hart may be instituted. Occasionally, all of these methods fail. This is particularly true in the presence of oblique fractures in the supracondylar region which end in a thin, pointed spicule of bone as viewed in the anteroposterior roentgenogram. Fishtail or staghorn type supracondylar fractures, and transcondylar fractures, are also maintained in position with difficulty. We have found open reduction necessary in approximately one in every ten supracondylar fractures. This is a little higher than the average series, since many of these patients were referred to us after manipulative procedures had failed elsewhere. Approximately one-half of this number were so old that a considerable amount of callus was present at the fracture site the other half were fresh fractures which we were unable to reduce or to maintain in a satisfactory position by closed methods.

Technic.—Both the medial and lateral surfaces of the elbow are incised for an appropriate distance beginning just distal to the elbow joint and extending proximally to the fracture site. By posterior retraction of the ulnar nerve and dissection close to the bone no important structures are injured. The lateral incision is well posterior and lateral to the radial nerve nevertheless, the

tissues should be dissected subperiosteally. If both fragments are under direct vision, reduction and alignment are not difficult.

Internal fixation of one side alone is inadequate. On the medial side, a rustless steel wire nail is inserted through the internal condyle and drilled upward and laterally. On the lateral side the nail is inserted through the ex-

Fig. 353.—*A* Supracondylar fracture of humerus. Reduction or maintenance of reduction by conservative means frequently impossible in oblique fractures involving olecranon fossa, with extreme displacement. *B* After open reduction and fixation by two wire nails.

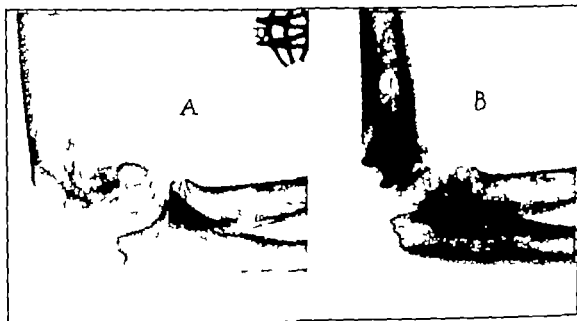

Fig. 354.—*A* Supracondylar fracture with anterior displacement of condyles. *B* Treated by open reduction and internal fixation.

ternal condyle and drilled in an upward and medial direction. Both nails should be parallel to the longitudinal axis of the humerus in the lateral view and at an angle of 35 to 45 degrees to the shaft of the humerus in the anteroposterior view. The tips of the nails should engage the opposite cortex. Roentgenograms are

made to verify the position of the fracture and the position of the wire nails. At the conclusion of the operation the excess length of the wire nail is clipped off, a sufficient amount being left to facilitate identification and removal at a later date.

After Treatment.—The arm is placed in a right angle elbow splint. After two weeks active and passive motion and physical therapy are begun, while some form of support is maintained for an additional three weeks. The end results of open reduction of this fracture are uniformly excellent, with the possible exception of some slight limitation of motion in a small number of patients.

Fracture of the Medial Condyle of the Humerus

Almost invariably, fractures of the medial condyle of the humerus in children should be reduced under direct vision and maintained in position by internal fixation. Anatomic position is necessary to prevent disturbances in growth. Even though such a position could be achieved by manipulative measures the muscular pull by the common origin of the flexor muscles would lead to displacement. If the medial condyle is in malposition the lateral condyle will usually grow faster than the medial condyle thus producing a cubitus varus deformity and perhaps eventuating in a severe traumatic arthritis. Malunion and growth disturbances are preventable by early anatomic reduction and internal fixation.

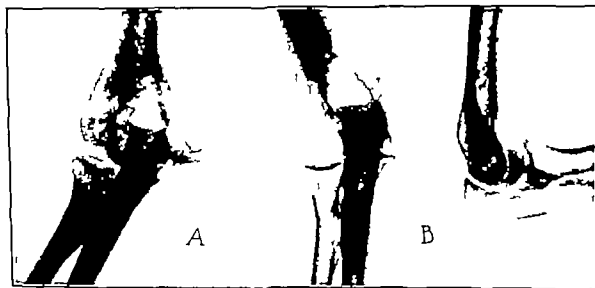

Fig. 35 — A Fracture of medial condyle of humerus. B Eleven years after open reduction and internal fixation, complete range of motion.

Technic.—A medial incision is begun just distal to the fractured condyle and extended proximally three inches parallel with the humerus. Dissection is carried down to the bone, the ulnar nerve being isolated and retracted posteriorly. The capsule of the joint usually is widely ruptured and need not be incised for exposure of the fracture site. The detached condyle is carefully examined and all loose particles of bone are removed. One may be surprised by the size of the fragment as frequently a large portion of the trochlea is included. The fractured surfaces are brought into apposition by means of towel clips or Ochsner clamps, the soft tissue attachments of the

fragment remaining undisturbed If there are no loose fragments, the normal contour of the articular surfaces should be restored. A rustless steel 1.5 mm. nail is drilled through the fragment into the humerus in an upward and outward direction. Fixation should be firm. Before closure of the wound roentgenograms should be made to insure perfect apposition.

After Treatment.—The arm is immobilized in a right-angle elbow splint for a period of three weeks. At that time roentgenograms are again made to determine whether the position remains accurate. Exercises are begun, the elbow being supported in a splint between exercise periods. After an additional two weeks, active use of the elbow may be gradually resumed.

Although no ill effects may be produced by leaving the nail in situ, six weeks following operation a small portion of the incision may be reopened under local anesthesia and the nail withdrawn.

Fracture or Epiphyseal Separation of the Medial Epicondyle of the Humerus

Avulsion of the internal epicondyle is in reality an epiphyseal separation caused by tension of the flexor group of muscles. From the standpoint of treatment, the condition is comparable to fractures of the humeral condyles. To obtain union and prevent arrest of growth in the epicondyle the separated surfaces must be placed in close coaptation and so maintained until union occurs. Although excellent function has followed conservative measures in the majority of cases, delayed ulnar palsy occasionally results from adhesions about the nerve and deformity in the ulnar groove. Open reduction and fixation with a wire nail is a relatively simple procedure and has proved the most efficient form of treatment. The technic is similar to that described below.

Fracture or Epiphyseal Separation of the Medial Epicondyle of the Humerus With Displacement Within the Elbow Joint

Frequently the nature of this fracture is undiscovered until the joint is irreparably damaged. Because of the difference in density between the cartilage of the epicondyle and the bones of the joint, the exact location of the displaced epicondyle may be difficult to determine by roentgenograms. The loose fragment is carried into the joint with a portion of the capsule.

Technic.—A medial incision three inches in length is begun just distal to the elbow joint and carried proximally parallel with the medial surface of the humerus. When the normal location of the epicondyle is exposed only the raw surface of the condyle is seen. No loose fragment is visible. The ulnar nerve lies posteriorly and apparently is uninjured. Inspection reveals the medial capsule the musculotendinous origin of the flexor muscles and the epicondyle folded within the joint covering the lower portion of the coronoid fossa and the coronoid process. With a small tenaculum the epicondyle with its soft tissue attachments are extracted from within the joint the epicondyle is then approximated accurately to the fractured surface of the humerus, and the rent in the capsule sutured. Should this not effectually maintain apposition a small wire nail may be inserted.

Astken and Childress believe that in every case the ulnar nerve should be transplanted anteriorly to prevent further damage by rubbing over the rough

epicondylar bed of the humerus, or by being caught in the fibrous tissue during healing of the fracture. We have not found this necessary.

After Treatment.—A right angle elbow splint is applied and worn for three weeks. At that time, active motion of the elbow is gradually resumed. Subsequently the nail may or may not be removed, as desired.

This is a far more extensive lesion than simple separation or fracture of the internal epicondyle, hence, recovery is slow. Results are excellent if operation is carried out at the time of fracture. The outcome is less successful if treatment is delayed.

Fig. 338.—Fracture of medial epicondyle of humerus with bony fragment displaced into joint. After open reduction, fragment replaced and fixed with screw.

Fracture of the Lateral Condyle of the Humerus

Fractures of the lateral condyle are far more common than those of the medial condyle or medial epicondyle. The normal carrying angle of the elbow predisposes a valgus strain when forces are transmitted through the forearm to the elbow. Unless perfect apposition and relationship to the fracture surfaces are secured and maintained, the loose fragment is frequently rotated through 180 degrees from its normal position. The ultimate disability is even more severe than that which follows unreduced fractures of the internal condyle, i.e. nonunion with impairment in growth, cubitus valgus deformity and delayed ulnar palsy. In the presence of even the slightest displacement early open reduction and internal fixation are necessary. With delay fibrous tissues and callus develop rapidly making accurate replacement difficult. If as much as four weeks elapse between time of the fracture and open reduction, growth disturbances will be the rule rather than the exception.

Technic.—Beginning one inch distal to the elbow joint, the incision is extended proximally three inches on the external aspect of the joint. Dissection is carried down to the external condyle of the humerus. By separating the structures close to the bone an adequate exposure of both the posterior and anterior surfaces of the joint may be obtained. As with the internal condyle the displacement is more pronounced and the fragment usually larger than is apparent in the roentgenogram. The fragment also is rotated from above downward. Without detachment of the soft tissues, the fracture is reduced and the fractured surfaces accurately apposed by means of a small

tenaculum or towel clip. The normal contour of the articular surface of the humerus should be restored. The fragment is held in proper position and a rustless steel nail 1.5 mm. in diameter is drilled from below the external condyle upward and inward at an angle of 40 to 60 degrees. To insure an exact approximation and determine the position of the nail roentgenograms should be made prior to closure of the wound.

After Treatment.—(See p 486)

Normal function is restored, with only slight if any disturbance in epiphyseal growth. Poor results usually are occasioned by acceptance of a reduction which is less than perfect.



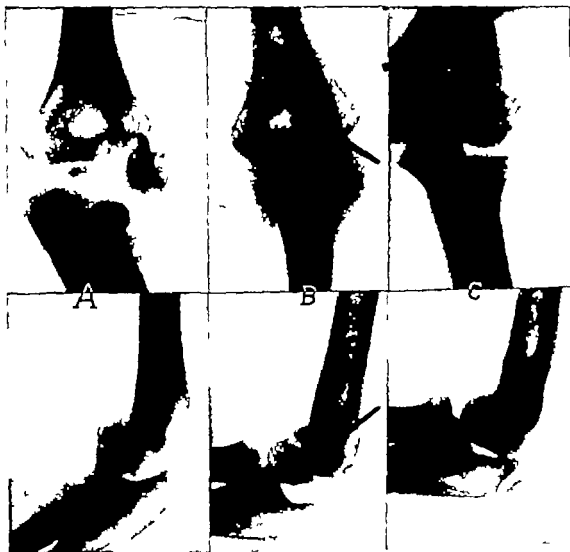

Fig. 389.—A Fracture of external condyle of humerus with typical rotation of loose fragment by common origin of extensor tendons. B treated by open reduction and fixation with one wire nail. C Four years later no evidence of growth disturbance.

Fractures of the Humeral Condyles in Adults

Although the problem of growth disturbance does not arise in adults, the normal architecture of the joint should be restored as accurately as possible. Incongruity of the articular surfaces following closed reduction frequently leads to limitation of motion, pain, disability, and eventually to osteoarthritis.

In many cases, open reduction and internal fixation will afford more satisfactory apposition with better functional results than closed reduction. The technic of operation is similar to that employed for children.

RADIUS AND ULNA

Fractures of the bones of the forearm in which operative measures may be indicated are as follows: (1) fractures of the olecranon, (2) fractures of the head of the radius, (3) fractures of the upper third of the ulna with dislocation of the head of the radius, (4) fractures of the shaft of the ulna, (5) fractures of the shaft of the radius, and (6) fractures of both bones of the forearm.

Fracture of the Olecranon

In fractures of the olecranon with separation of the fragments, the internal fixation should be sufficiently secure to permit early resumption of motion. The type of treatment depends upon the location and degree of comminution of the fracture, and upon the age of the patient. Three methods are available, each, in our opinion, being indicated under different conditions.

1. Fixation by a circumferential wire loop or figure-of-eight wire loop. This method is applicable to isolated injuries of the olecranon process which are not comminuted and are well proximal to the level of the coronoid process.

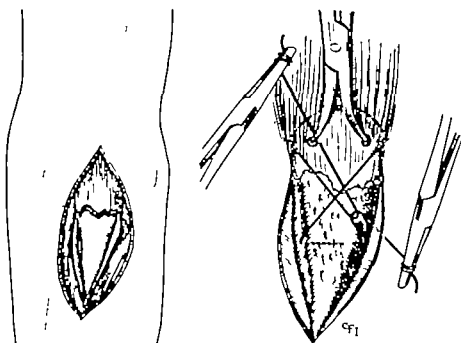

Fig. 360.—Repair of fracture of olecranon by wire loop. Wire passed through hole drilled in distal fragment and through triceps aponeurosis adjacent to bone. Figure-of-eight loop adds stability to fracture and prevents distraction and posterior bowing.

By this technic, the olecranon process is restored to its normal position. We feel that, under favorable conditions, the olecranon should not be discarded. In comminuted fractures, or if treatment must be delayed and the ends of the fragments have absorbed, the procedure is not applicable. Under these circumstances, if the wire loop approximates the fragments snugly the trochlea is pinched between. Further incongruity of the articular surface is likely to lead to a traumatic arthritis. A loosely applied loop may be followed by nonunion.

2. Intramedullary fixation This method is particularly applicable to extensively comminuted fractures of the olecranon, such as those produced in side-swipe fractures, wherein the distal fragment and the head of the radius are dislocated anteriorly, rigid fixation is necessary to prevent recurrence of the dislocation. Because of the extreme comminution, a plate and screws are not suitable. If a fracture of the shaft of the ulna is associated intramedullary fixation may be applied both to the fracture of the shaft and to the olecranon process.

3. Excision of the proximal fragment or fragments This form of treatment possesses two advantages. Since the comminuted fragments are removed, the question of nonunion is obviated only the question of union of the tendon to the distal fragment remains. For the same reason the question of traumatic arthritis from incongruity of the articular surface is obviated to some extent. The use of the procedure is entirely contingent upon whether a sufficiently large portion of the olecranon can be left to form a stable base with the trochlea. Thus, it is not applicable to comminuted fractures which extend as far distally as the coronoid process. Within the limits of its applicability the criticism may be offered that the proximal end of the olecranon process has considerable function and that the elbow is less efficient further the protection offered by the olecranon process to the posterior aspect of the elbow joint is lost. Our experience with this procedure is so limited that we are not prepared to argue effectively for or against its use. To the present time, we have employed the method only for isolated comminuted fractures of the proximal half of the olecranon, and fractures wherein treatment is either delayed or nonunion is already established. It is particularly appropriate for patients 50 years of age or more, who do not require a 'heavy duty' elbow. As our experience with this procedure increases, these indications may change. In elderly individuals, a fibrous union following conservative measures may provide sufficient function.

Technic of Circumferential Wire Loop—The incision is begun one inch above the olecranon process parallel with the outer border and carried downward a distance of three inches close to the outer border of the shaft of the ulna. After exposure of the line of fracture a hole is drilled in the lower fragment from side to side. A rustless steel wire is passed through the hole in the lower fragment, then, by means of a curved needle, beneath the aponeurosis of the triceps muscle and around the tip of the olecranon. An assistant grasps the olecranon with towel clips or Ochsner forceps and exerts downward traction while the loop is twisted tightly. Thus the same mechanical principle is applied in fractures of the olecranon as in the patella, i.e. a circumferential loop is placed about the olecranon. For the more distal fractures, this type of fixation may not provide adequate stability this can be easily determined by acute flexion of the elbow. If the proximal fragment tends to angulate posteriorly, the wire loop may be quickly changed to form a figure-of-eight suture across the posterior aspect of the fracture site (Fig 360). This places the wire loop sufficiently subcutaneous to necessitate its removal at a later date.

After Treatment.—A right-angle posterior elbow splint is applied. Gentle active and passive motion and physical therapy are instituted after two weeks, the elbow being supported between exercises by a right-angle removable splint. Ordinarily all apparatus may be discarded at four weeks.



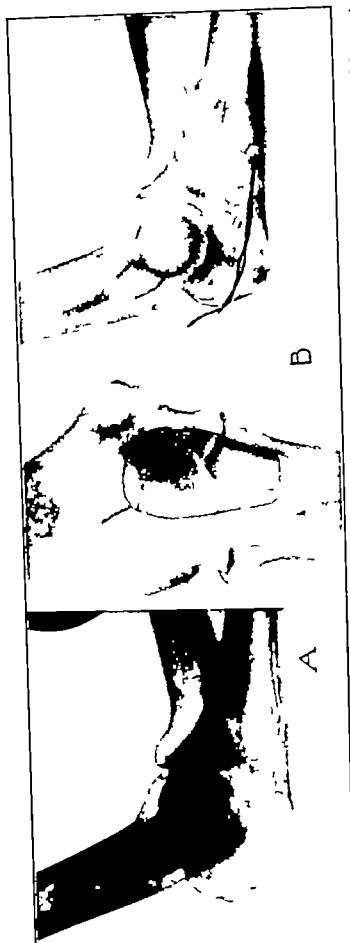

FIG 361.—1 Fracture of olecranon process. B Fragments maintained in anatomic position by wire loop passed through drill holes in distal fragment and around olecranon process, through triceps aponeurosis.

If operation is carried out early and there are no complications, the end results are excellent. Six months or even a year may elapse however before the maximum degree of function returns. Pronation and supination are seldom diminished to an appreciable extent, though flexion and extension may be limited. The rapidity with which motion increases, as well as the ultimate range secured depends upon the extent of injury to the joint surfaces and whether or not traumatic arthritis develops.

Technic of Intramedullary Fixation.—The fracture site is exposed as described above. For isolated fractures of the olecranon process, a five-inch Knowles pin provides excellent fixation. With the forearm across the chest and the elbow at a right angle, the Knowles pin is introduced into the olecranon process until its point emerges at the fracture site in line with the intramedullary canal of the ulna. The fracture is then reduced and the pin is drilled down the intramedullary canal of the distal fragment. Comminuted fractures should not be approximated too snugly otherwise the olecranon process will pinch the trochlea.

If the comminuted fracture of the olecranon is associated with a fracture of the shaft of the ulna, the intramedullary pin is introduced in a retrograde manner (p 504) an assistant meanwhile maintaining reduction of the olecranon fracture.

Excision of the Olecranon

McKeever and Buck note that the stability of the elbow joint is quite satisfactory as long as the coronoid process and the vertical distal face of the trochlear notch are preserved, that a fragment which constitutes as much as 80 per cent of the semilunar notch may be excised without deleterious effects.

Because some of their patients noted that the ulnar nerve could be traumatized more easily after excision of the olecranon these authors advised that the nerve should be isolated at the time of the excision and transplanted forward.

Technic (McKeever and Buck)—A longitudinal incision that extends 10 cm above and below the tip of the olecranon is made through the skin and fascia. Subsequently the ulnar nerve is exposed and isolated. A U shaped incision is then made in the triceps aponeurosis with the base of the U slightly distal to the fracture (Fig 362). The olecranon, along with the triceps flap is turned proximally, by sharp dissection, the bone is removed from the tendon and the proximal end of the shaft of the ulna is smoothed and shaped. With the aponeurosis under slight tension and the elbow extended, a few sutures of chromic catgut are passed through the sides of the tongue into the medial and lateral fascial structures from which it was freed. Subsequently the distal end of the aponeurosis is sutured to overlapping flaps of the periosteum and fascia from the ulna. Interrupted sutures of chromic catgut, with overlapping and imbrication of the distal end of the aponeurosis, completes the procedure on the fracture. The ulnar nerve is transposed to the volar aspect of the medial condyle, if desired. Before the skin is closed, the tension on the tongue of fascia is noted as the elbow is flexed. Ordinarily tension will not be extreme at 70 degrees.

After Treatment.—The joint is immobilized in a posterior molded plaster splint, with the elbow at 110 degrees. Mobilization is begun at three weeks, the arm being carried in a sling for an additional ten days.

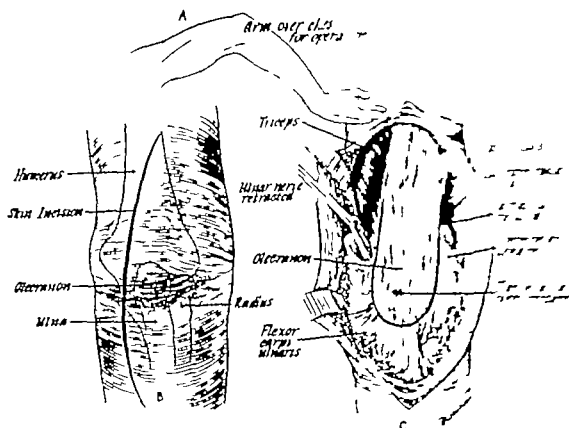

FIG. 362.—A Excision of fragment for fracture of olecranon *proxa* incision. C, U-shaped flap of triceps aponeurosis turned proximally (From McKeever F. M., and Buck, R. M. J. A. M. A. 1931; 1 1947)

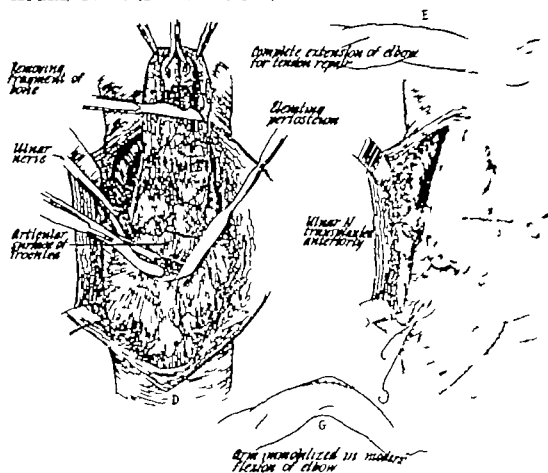

FIG. 363.—Same as FIG. 362. D Fragment of bone removed sharp dissection. Distal fragment reshaped. G Ulnar nerve is aponeurotic repaired. (From McKeever F. M., and Buck, R. M.

Fractures of the Head and Neck of the Radius in Adults

The majority of fractures of the head of the radius may be treated successfully by conservative methods. Slight degrees of displacement are compatible with excellent function. Key states that any fracture which causes the head of the radius to become egg shaped, or interferes with the regular smooth contour of the inner half of the circumference will be followed by limitation of rotation of the forearm, pain incident to motion and eventually a traumatic arthritis of the proximal radio-ulnar and radiohumeral joints. A similar outcome may be expected if fractures of the neck of the radius are allowed to unite in malposition, i.e., oblique to the longitudinal axis. In general, the following types of fractures are not compatible with good function and thus necessitate surgical intervention: gross comminution of the head and neck; marginal fractures involving more than one-third of the articular surface; particularly if the fracture is adjacent to the radio-ulnar joint; loose fragments of the bone in the elbow joint; fractures of the neck of the radius with sufficient angulation to interfere with rotation. The last type is observed most often in children (p. 495).

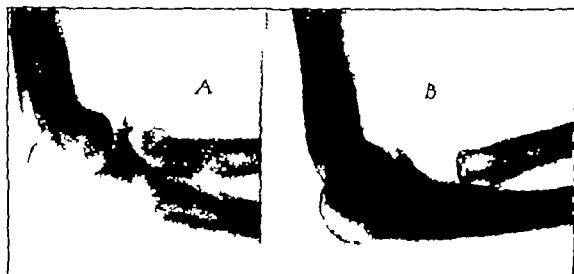

Fig. 244.—A. Comminuted fracture of head of radius involving articular surface. B. Six months after excision. Many fractures of this type are followed by proliferative changes with subsequent limitation of motion, particularly if excision of the head of the radius is delayed.

As a rule surgical treatment consists of total excision of the head and neck. The procedure should be carried out early. In adults, the head of the radius is not a particularly important structure, so far as the elbow joint is concerned the joint will be relatively stable without this structure. This, however is not true in children. It is the general opinion that the results of partial excision of the head of the radius are poorer than those of total excision. On rare occasions, partial excision may be indicated in the presence of a small chip fracture which is loose in the elbow joint and if more than two-thirds of the head of the radius is undamaged.

Excision of Head of Radius.—The incision (p. 183) is made along the posterolateral aspect of the shaft of the radius, beginning two inches below the head and extending upward over the head and external condyle of the humerus. In

the distal portion of the incision dissection is carried down between the extensor carpi ulnaris and extensor digitorum communis muscles to the periosteum, thence continued upward over the remains of the head, through the posterior capsule of the joint to the posterior surface of the external condyle. All loose particles of bone are removed. The periosteum is next reflected from the shaft down to the level of the bicipital tuberosity. At this point, the shaft is divided transversely with a Gigli saw or chisel and the upper extremity of the radius is removed. The remains of the orbicular ligament are resected and every particle of periosteum is excised with painstaking care to restrict subsequent formation of new bone to a minimum. The adjacent soft tissues are sutured over the raw end of the bone. If the fracture is limited essentially to the head of the radius and the immediate portion of the neck, excision of the head of the radius proximal to the orbicular ligament may be possible.

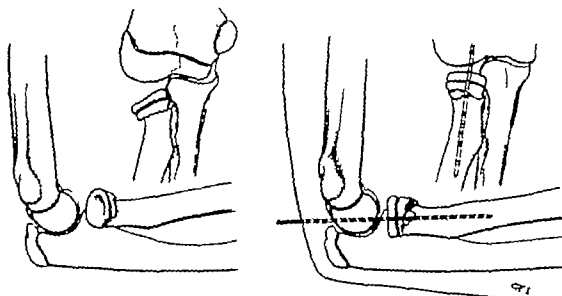

Fig. 381.—Typical deformity of fracture of neck of radius in a child. By ordinary means, internal fixation is quite difficult. Kirschner wire passed through external condyle of humerus, head of radius, and into shaft of radius simply and effectually immobilizes fragment. The wire is removed 14 to 18 days postoperatively.

After Treatment.—The arm is placed in a right angle posterior elbow splint. On the tenth day postoperatively the stitches are removed and active and passive motion and physical therapy are instituted.

When this procedure is carried out early relatively normal function may be restored in a high percentage of cases, only a slight relaxation on the outer side of the elbow joint will remain. Regardless of how carefully the operation is executed the results will not be entirely satisfactory in many cases as rotation is often limited by excess bone formation or scar tissue. If an insufficient amount of bone is removed, or if the operation is delayed until osseous proliferation is well advanced, a poor result is more likely, motion in the elbow may be extremely limited or there may be synostosis between the radius and ulna.

Fractures of the Neck of the Radius in Children

In the survey of fractures about the elbow by Boyd and Altenberg those of the neck of the radius represented less than 5 per cent of the group. The head of the radius was involved in only 2 of the 34 patients. Usually the neck

Fractures of the Head and Neck of the Radius in Adults

The majority of fractures of the head of the radius may be treated successfully by conservative methods. Slight degrees of displacement are compatible with excellent function. Key states that any fracture which causes the head of the radius to become egg-shaped, or interferes with the regular smooth contour of the inner half of the circumference, will be followed by limitation of rotation of the forearm pain incident to motion and eventually a traumatic arthritis of the proximal radio-ulnar and radiohumeral joints. A similar outcome may be expected if fractures of the neck of the radius are allowed to unite in malposition, i.e. oblique to the longitudinal axis. In general the following types of fractures are not compatible with good function and thus necessitate surgical intervention: gross comminution of the head and neck; marginal fractures involving more than one-third of the articular surface, particularly if the fracture is adjacent to the radio-ulnar joint; loose fragments of the bone in the elbow joint; fractures of the neck of the radius with sufficient angulation to interfere with rotation. The last type is observed most often in children (p. 495).

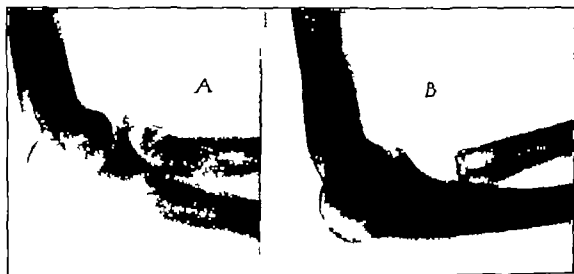

Fig. 364.—A. Comminuted fracture of head of radius involving articular surface. B. Six months after excision. Many fractures of this type are followed by proliferative changes with subsequent limitation of motion, particularly if excision of the head of the radius is delayed.

As a rule, surgical treatment consists of total excision of the head and neck. The procedure should be carried out early. In adults, the head of the radius is not a particularly important structure, so far as the elbow joint is concerned; the joint will be relatively stable without this structure. This, however, is not true in children. It is the general opinion that the results of partial excision of the head of the radius are poorer than those of total excision. On rare occasions, partial excision may be indicated in the presence of a small chip fracture which is loose in the elbow joint, and if more than two-thirds of the head of the radius is undamaged.

Excision of Head of Radius—The incision (p. 183) is made along the posterolateral aspect of the shaft of the radius, beginning two inches below the head and extending upward over the head and external condyle of the humerus. In

the distal portion of the incision dissection is carried down between the extensor carpi ulnaris and extensor digitorum communis muscles to the periosteum thence continued upward over the remains of the head through the posterior capsule of the joint to the posterior surface of the external condyle. All loose particles of bone are removed. The periosteum is next reflected from the shaft down to the level of the bicipital tuberosity. At this point the shaft is divided transversely with a Gigli saw or chisel and the upper extremity of the radius is removed. The remains of the orbicular ligament are resected and every particle of periosteum is excised with painstaking care to restrict subsequent formation of new bone to a minimum. The adjacent soft tissues are sutured over the raw end of the bone. If the fracture is limited essentially to the head of the radius and the immediate portion of the neck excision of the head of the radius proximal to the orbicular ligament may be possible.

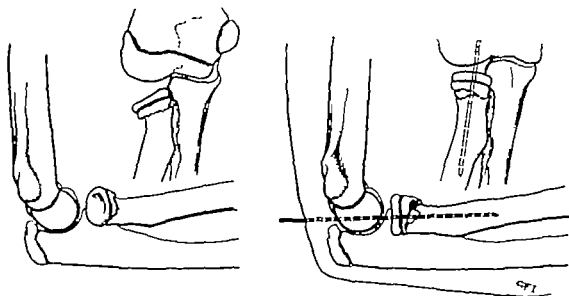

Fig 345.—Typical deformity of fracture of neck of radius in a child. By ordinary means, internal fixation is quite difficult. Kirschner wire passed through external condyle of humerus, head of radius, and into shaft of radius simply and effectually immobilizes fragment. The wire is removed 14 to 18 days postoperatively.

After Treatment.—The arm is placed in a right angle posterior elbow splint. On the tenth day postoperatively the stitches are removed and active and passive motion and physical therapy are instituted.

When this procedure is carried out early relatively normal function may be restored in a high percentage of cases; only a slight relaxation on the outer side of the elbow joint will remain. Regardless of how carefully the operation is executed, the results will not be entirely satisfactory in many cases as rotation is often limited by excess bone formation or scar tissue. If an insufficient amount of bone is removed, or if the operation is delayed until osseous proliferation is well advanced a poor result is more likely; motion in the elbow may be extremely limited or there may be synostosis between the radius and ulna.

Fractures of the Neck of the Radius in Children

In the survey of fractures about the elbow by Boyd and Altenberg those of the neck of the radius represented less than 5 per cent of the group. The head of the radius was involved in only 2 of the 34 patients. Usually the neck

was fractured just distal to the epiphyseal line of the head, the proximal fragment being displaced laterally and anteriorly or laterally and posteriorly.

If the head of the radius is materially displaced and reduction cannot be accomplished by closed methods, open reduction is indicated. Removal of the head of the radius in a child is contraindicated, as a cubitus valgus deformity with disturbance in function of both elbow and wrist will ensue.

Technic.—The fracture of the head of the radius is exposed by a posterolateral incision (p 183). The fracture is simply reduced by the use of Ochsner forceps. Frequently one of the cortices is either 'greensticked,' or the fracture is partially impacted. In the majority of cases, mere replacement of the fragments, with a slight impaction to maintain their position, is sufficient. Prior to closure, the most stable position of the fracture should be established or dimarily this will be a position of midpronation and supination with the elbow rather acutely flexed to 45 degrees. If necessary, internal fixation by means of an intramedullary wire (Fig 365) may be employed. The metallic fixation should be removed 14 to 18 days later.

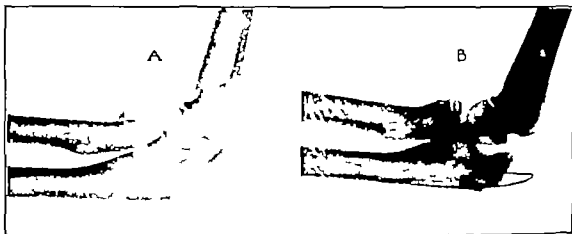

Fig. 366.—A. Fracture of head of radius and of olecranon. B, After open reduction and mere replacement of head of radius in normal position, no internal fixation used. Olecranon fixed by wire loop united in satisfactory position.

After Treatment.—The elbow is immobilized in the most advantageous position by a posterior molded plaster splint. After three weeks, a sling is substituted, and gradual active and passive exercises are begun.

Occasionally motion of the elbow joint, particularly pronation and supination may be limited though, as a rule the results are quite satisfactory.

Fracture of the Upper Third of the Ulna, With Anterior Dislocation of the Head of the Radius (Monteggia Fracture)

This combination, known as Monteggia fracture, presents a most difficult mechanical problem. The subsequent discussion of this entity will be limited to fractures in adults. The problem in children is slightly different, both as to treatment and prognosis (p 500).

Even with the most effectual treatment, some degree of residual disability is likely. With ineffectual treatment, the list of complications becomes formidable. The ulna is usually fractured at the junction of the middle and upper third; fractures in this region are notorious for either slow union or malunion.

or nonunion the fragments generally bowing toward the radial aspect of the forearm. This deviation from the normal axial alignment of the ulna prevents accurate articulation between the trochlear surface of the humerus and the articular surface of the ulna. The consequent incongruity will eventually lead

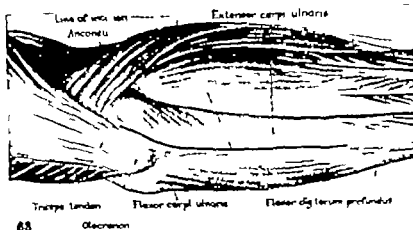

Fig. 367

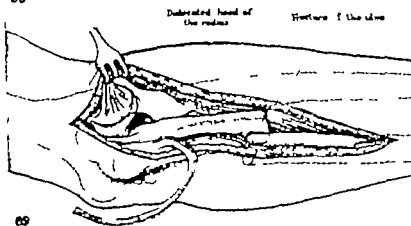

Fig. 368

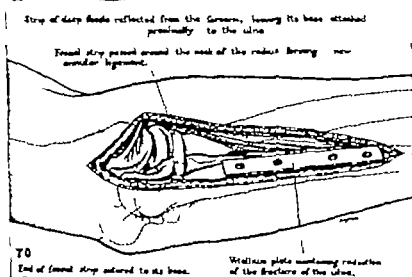

Fig. 369

Fig. 367—Speed and Boyd procedure for Monteggia fractures. Dislocation of head of radius and fracture of ulna exposed through one incision (Boyd). (From Campbell, W. C., and Smith, H. Dean Lewis' Practice of Surgery Hagerstown, Md., 1940 W. F. Prior Co., Inc.)

Fig. 368—Same as Fig. 367. Operative field exposed. Strip of fascia dissected free with its base at level of neck of radius. (From Campbell, W. C., and Smith, H. Dean Lewis' Practice of Surgery Hagerstown, Md., 1940 W. F. Prior Co., Inc.)

Fig. 369—Same as Fig. 367. Dislocation reduced and new orbicular ligament formed from fascial strip. Fracture of ulna immobilized by a plate. A bone graft would be preferable, as union takes place slowly in this location. (From Campbell, W. C., and Smith, H. Dean Lewis' Practice of Surgery Hagerstown, Md., 1940 W. F. Prior Co., Inc.)

to restricted motion and a progressive traumatic arthritis. Changes of less importance may occur at the distal radio-ulnar joint. If the fragments of the ulna overlap producing shortening the dislocation of the head of the radius will recur. Because of this list of probable complications from closed methods, a primary onlay bone graft to the fracture is the surest and most effectual therapy. If the fracture involves the olecranon or the middle or distal third of the shaft of the ulna, metallic forms of fixation may be utilized.

The forces which produce the dislocation of the head of the radius, more commonly produce a fracture of the shaft of the radius. Instead, the capsular structures and the orbicular ligament are torn or avulsed, allowing anterior displacement of the head of the radius from its normal articulation with the capitellum. Less often the dislocation may be posterior or lateral rarely the head of the radius may be pulled out of an intact annular ligament. Unless the trauma is excessive the dislocation usually prevents fracture of the shaft of the radius. Occasionally the head of the radius is fractured as well as dislocated.

Most of the controversy over the treatment of this entity centers on the proper handling of the dislocation or fracture-dislocation of the head of the radius. Either of two courses may be pursued. (1) Reduction of the dislocation by closed measures followed by immobilization of the elbow in a rather semiflexed position for ten to twelve weeks. Later if indicated, the orbicular ligament may be reconstructed or the radial head excised. (2) The alternative consists of reconstruction of the orbicular ligament or excision of the radial head at the time of the fixation of the ulna. We prefer the latter course. We can not subscribe to the Watson-Jones contention that this will almost inevitably lead to ankylosis. In our experience, reconstruction of the orbicular ligament with early mobilization produces a far more satisfactory result than the prolonged immobilization incident to a more conservative approach.

Smith notes that in ten cases of Monteggia fractures, the orbicular ligament was either intact, or a torn ligament or capsule was interposed between the radial head and the capitellum or lesser sigmoid notch. Either of these two contingencies would prevent closed reduction of the dislocation of the head of the radius. This is contrary to the statement by Böhler that all Monteggia fractures can be treated by conservative methods.

Technic (J S Speed and Boyd)—The fracture of the ulna and the dislocation of the head of the radius may be adequately exposed by the Boyd approach (p 187). The status of the orbicular ligament is first determined. Ordinarily the ligament is frayed and ruptured or avulsed so as to preclude suture. Rarely in children, the ligament may remain partially intact in this event it may be slipped back over the head of the radius. As a rule reconstruction of a new ligament will be necessary. A strip of deep fascia one half inch wide and approximately four and one-half inches long is dissected from the muscles of the forearm. The proximal end of the strip is left attached to the proximal end of the ulna where the deep fascia blends with the periosteum at the lower end of the subcutaneous triangular space which forms the dorsal portion of the olecranon. The fascial strip is passed between the radial arch of the ulna and the tuberosity of the radius and thence around the neck of the radius. This step in the procedure will be accomplished with more facility and

Fig. 370.—4. Monteggia fracture. *B* Treated by intramedullary fixation of ulna. Recurrence of dislocation of head of radius prevented by Kirschner wire inserted through external condyle of humerus, across the joint into radius. *C* Three and one-half months postoperatively normal radiohumeral articulation and solid union of fracture of ulna. Patient was eighteen years of age. This technic is too new to permit an estimate of its value.

less trauma if undertaken early in this procedure. The fragments of the ulna are then approximated and aligned, and fixed by means of an onlay bone graft. Finally, the new orbicular ligament is sutured snugly about the neck of the radius.

After Treatment.—With the forearm in midposition and the elbow at a right angle, a cast is applied from the axilla to the palm. The cast is bivalved to allow for swelling. After four weeks, gentle active and passive exercises may be instituted and carried out every three hours. In the interval between exercise periods, the arm is supported in a removable metal splint. External fixation is not discarded until the fracture of the ulna is firmly healed.

In 1940 Speed and Boyd surveyed 52 injuries of this type, 30 of which were relatively acute. Some of the patients have attained almost perfect function in the elbow; the majority however have some limitation of motion particularly, supination and pronation. The operative management advocated above has effectually prevented angulation of the ulna and maintained reduction of the radial head. The results have been gratifying from both an anatomic and functional point of view.

Fractures of the Upper End of the Ulna With Anterior Dislocation of the Head of the Radius in Children

In children, the alignment and position of the ulna may be restored and the dislocation of the head of the radius reduced by manipulation. The extremity is then immobilized with the elbow at 45 degrees. The ulna angulates toward the radius, though this is not itself considered sufficient indication for surgical intervention. The angulation of the ulna will eventually be compensated by growth. If the dislocation of the head of the radius recurs, surgical intervention is warranted; the orbicular ligament is reconstructed, as described above for adults, and the fracture of the ulna immobilized by some form of metallic fixation.

Fractures of the Shaft of Radius and Ulna

If satisfactory alignment or fixation of fractures of either the radius or ulna or fractures of both bones of the forearm, is not possible by conservative measures, open reduction is required. Frequently this cannot be determined until conservative measures have failed.

Although the rules concerning alignment, length, and position are less rigid than those for fractures involving joint surfaces or fractures adjacent to joints, they are certainly more exacting than for fractures of the humerus, femur or tibia. Preservation of the interosseous space between the radius and ulna is necessary to rotary movement. Contact of the radius with the ulna may be followed by a complete synostosis of the bone. In fractures of the middle half of the shaft of either bone nonunion is often an additional complicating factor.

The intact bone frequently has an adverse effect upon a fracture of the other. The intact bone does not allow any settling or telescoping of the fragment; rather it tends to hold them apart with slight angulation and with the natural absorption of the ends of the fragment, contact may be lost entirely and a nonunion may ensue. This is particularly true of isolated fractures of

FRACTURES

the middle and distal third of the radius and the proximal and middle third of the ulna. In fractures of both bones of the forearm, both fractures are frequently unstable and proper alignment and position are maintained with difficulty.

It is impossible to establish any definite rules regarding the indications for open reduction of fractures of the forearm. Consequently, we shall have to confine ourselves to the statement that assuming the displacement is complete, open reduction is usually indicated in the following fractures: (1) isolated fractures of the middle half of the shaft of the radius, particularly the middle and distal third; (2) isolated fractures of the shaft of the ulna in the region of the middle and proximal third; (3) oblique torsional comminuted or segmental fractures of both bones of the forearm.

Fig. 371.—Fracture of both bones of forearm treated by autogenous onlay bone graft to ulna and transfixion screw through oblique fracture of radius. At ten weeks, there is beginning amalgamation of the graft with the ulna. Note absorption of ends of fragments with fixation by a metal plate and screws, such a fracture might fail to unite.

Because of the strong possibility of nonunion, the choice of internal fixation material must be given more than ordinary study. For torsional or long oblique fractures, transfixion by screws are quite satisfactory (p. 367). For short oblique fractures, a plate and screws may serve the purpose. In comminuted or transverse fractures, we have found that the use of plates and screws is frequently followed by nonunion. Under these circumstances, the use of a primary onlay bone graft should be seriously considered. As time goes on, we are employing fewer metal plates and more bone grafts. By this method, a high percentage of fresh fractures will unite primarily. Were it not for the magnitude of the procedure, the prolonged convalescence incident to removal

of a graft from the tibia, and the jeopardy to a normal extremity we would probably utilize this measure routinely for many fractures of the forearm. The bone bank may obviate some of these disadvantages. Primary bone-graft procedures, of course, should be limited to closed fractures.

We are not at present in a position either to approve or disapprove of the use of intramedullary fixation for the radius and ulna. We have used it sufficiently, for compound fractures, to know that it provides a relatively simple and efficient means of fixation with minimum trauma (Fig 375). Our series, however, is too small to permit us to determine the percentages of union and non union.

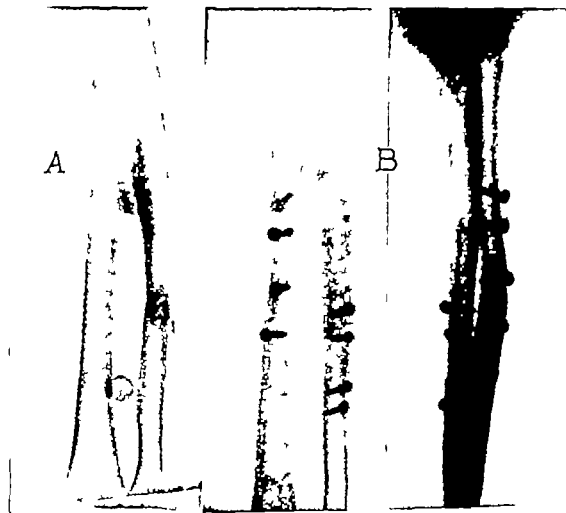

Fig. 372.—A. Fracture of both bones of forearm treated by bone grafts from bone bank in lieu of metal plates. B. Ten weeks postoperative. By this technic, a high percentage of forearm fractures may be expected to unite.

The ulna may be exposed by an incision along the subcutaneous border. Exposure of the radius is considerably more difficult (p 182). Care must be exercised to avoid injury to the radial nerve in exposure of the upper third of the radius.

Intramedullary Fixation of Fractures of the Forearm

Fractures of either the radius or ulna or both bones are amenable to intramedullary fixation, particularly the ulna. Intramedullary fixation may be used

in any fracture of the latter bone from the level of the coronoid process to the distal three inches, and in the radius, in an area between the proximal end or head and the distal three inches. When both bones are fractured, the ulna should be stabilized first. Fixation of the ulna may provide sufficient stability to obviate the necessity of fixation of the fractured radius, particularly if the radial fracture is in good position and in the proximal third. If the Küntschner



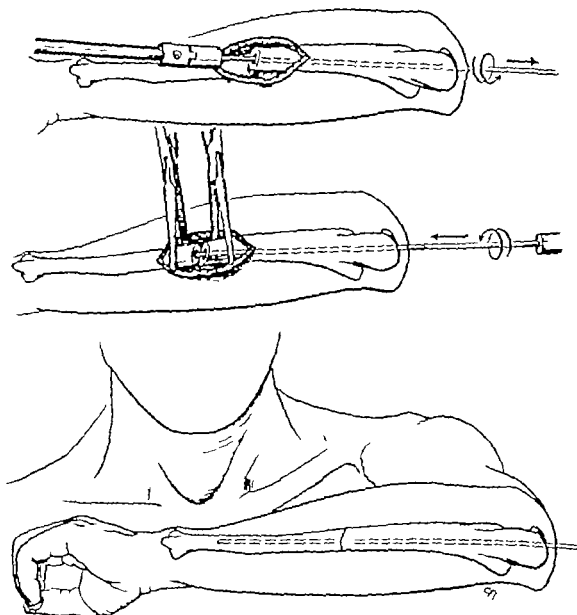

11

Fig. 371.—Intramedullary fixation of ulna. Note retrograde method of insertion. Küntschner U shaped pin may be inserted in the same manner.

pins are used for the radius, the minimum length should be 16 cm. and the maximum length 22 cm., and the diameters from 4 mm. to 5 mm. For the ulna, the minimum length is 14 cm. and maximum length 20 cm., and the diameters should be 3.5 mm and 4 mm. The exact length of the pins should be determined preoperatively. If Hirschner wires are chosen, a standard length may be employed, the excess being snipped off after the operation is completed. For the

ulna, a relatively large sized wire, similar to a Smith Petersen guide pin is satisfactory. For the radius a slightly smaller wire is sufficient.

Technic (For the Ulna)—With the forearm resting across the chest, an incision is made over the fracture site and the fracture exposed. A round rod is best used in a retrograde fashion the distal end of the proximal fragment

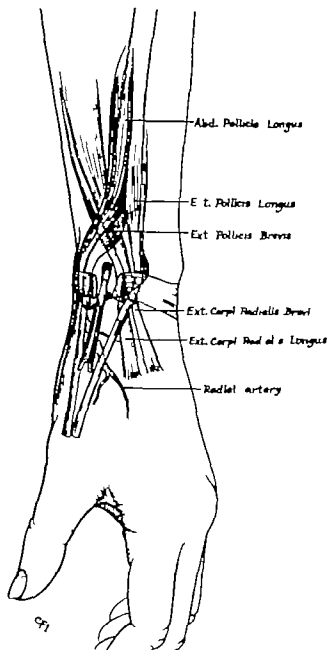

Fig. 374.—Intramedullary fixation of fractures of radius. Pin enters bone just proximal to anatomical snuff box.

is raised out of the wound the pointed end of the rod is drilled into the intramedullary canal of the proximal fragment and through the olecranon process until the end pierces the skin. The drill is then reversed and the rod withdrawn until the blunt end of the rod is level with the fracture site. The fracture is then reduced and the rod drilled into the intramedullary canal. The end of the rod is nipped off short so that its end is buried in the triceps tendon of the distal portion of the bone.

Fig. 375.—A, Segmental comminuted compound fracture of radius and comminuted fracture of shaft of ulna sustained when forearm was caught in belt. Soft tissue injuries precluded primary bone graft procedures. B, Fragments of radius strung like beads on a Kirschner wire. 1 cm. of heavier construction passed down medullary canal of ulna. C, Proximal fracture of radius and fracture of ulna united at 1 week. D, Distal fracture of radius ununited, treated by bone graft at 16 weeks.

If the Küntscher pin is utilized, a small incision is made over the olecranon process. With a drill the intramedullary canal is opened. A straight Küntscher pin is introduced into the intramedullary canal of the proximal fragment, the fracture is reduced and the pin is then continued into the distal intramedullary canal.

After Treatment.—Isolated fractures of the ulna which do not involve the olecranon process require immobilization only until the surgical wound heals. Thereafter a splint is applied and the patient is allowed to resume restricted intermittent exercises and use of the extremity.



Fig. 376.—Simple fracture middle third of radius, treated by intramedullary pin.

Technic (For the Radius)—An incision two inches long is made longitudinally over the distal aspect of the radius and the bone is exposed at the styloid process between the extensor carpi radialis longus and the extensor pollicis brevis, i.e. the anatomic snuff box. With a drill and chisel, a slot one inch long is made in the radius. The slot must be sufficiently large to allow a very flat angle. If a Kirschner wire is used, the distal two inches should be bent to an angle of 10 or 20 degrees. Either the guide wire or a Küntscher pin should be introduced at an angle as flat as possible. Considerable difficulty may be experienced in introducing the wires through the intramedullary portion of the distal fragment. The fracture site is next exposed, the fracture reduced and the intramedullary pin introduced across the fracture site into the proximal fragment. In order to prevent interference with tendons at the wrist joint,

a Kùntschcr pin must be driven in practically flush with the bone. A Kirschner wire may be bent on itself to form a small circle the end of the wire being embedded in the slot.

In a limited number of cases we have recently inserted the fixation through a slot in the cortex just proximal to Lister's tubercle.

After Treatment.—Fixation of a fractured radius by an intramedullary pin is seldom so stable that one may entirely dispense with immobilization. As a rule, a cast is applied from the axilla to the palm and maintained intact for a period of eight weeks. Active exercises may usually be instituted at this time. The pin should not be removed until the fragments are solidly united as demonstrated by roentgenograms, which is generally from four to six months.

Colles Fracture

Open reduction is indicated only in the presence of excessive crushing of the bone with extreme radial shortening. Moreover, the patient should be less than forty five years of age. Crushing of cancellous bone at the line of fracture is commonly seen in individuals beyond this age. A satisfactory reduction practically always can be secured by manual force but frequently cannot be maintained the usual result is a restoration of the normal angle to the articular surface though a slight radial shortening. The operative procedure is identical to that described for malunited Colles fractures (p 578) fixation being secured by an obliquely placed metal pin that passes from the styloid process across the fracture into the opposite cortex.

CARPAL AND METACARPAL BONES

Fractures of the Carpal Bones

Fracture of the scaphoid is observed more often than of any other of the carpal bones. If immobilization is instituted immediately and prolonged sufficiently a satisfactory result usually may be secured. Essentially the only occasions for open reduction of the scaphoid bone occur (1) when the fragments are so extensively comminuted that a traumatic arthritis of the wrist joint is a certainty. In this event, the ulnar fragments should be excised (p 698) (2) when reduction is inadequate, a bone-graft procedure (p 699) as for nonunion, is indicated.

FRACTURE OF THE METACARPAL BONES

Fractures of the neck or shaft of a metacarpal bone should be reduced by operation only when the fragments are grossly displaced and more conservative measures, such as skeletal traction or pulp or skin traction are likely to be inadequate.

Intramedullary fixation provides a satisfactory form of immobilization. In view of the danger of infection and interference with finger exercises incident to protrusion of a wire through the skin the wires are not inserted in a retrograde manner as for the metatarsal bone. In a few cases, we have allowed the pin to protrude from the lateral or medial side of the neck of the metacarpal and thence through the skin. The technic described below is preferable. A transarticular introduction of the wire is not advisable.



Fig. 311.—Fracture of styloid process of radius with dorsal extension of wrist joint, treated by open reduction and two intramedullary bone pegs.

Technic.—Through a longitudinal curved incision, the fracture site and base of the affected metacarpal bone are exposed. A hole is made in the base of the bone into the intramedullary canal, the drill being inserted at a perpendicular angle to the bone and gradually flattened out to an obtuse angle. Two or three holes drilled in this manner make a satisfactory slot. A Kirschner wire is then introduced into the proximal fragment at a rather flat angle, until it emerges at the fracture site. Thereafter, the fracture is reduced and the intramedullary pin drilled into the distal fragment. In fractures involving only the neck of the bone, the wire should approach the articular surface of the head, otherwise, fixation will be insecure. The ends of the wire may be embedded into the slot or may be curved on themselves, the pointed end penetrating the slot. The ends must not protrude sufficiently above the bone to cause irritation of the adjacent tendons or slough through the skin. Since the wire should be removed later (usually at 8 to 10 weeks) the end should be left sufficiently prominent to permit its removal without difficulty.

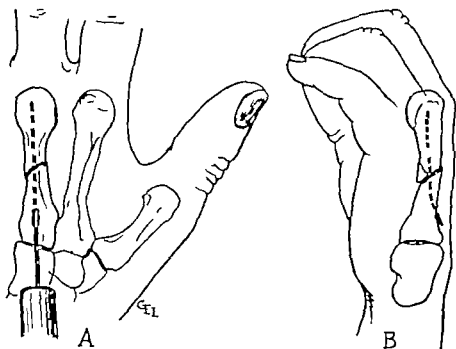

Fig. 378.—A Intramedullary metallic pin fixation of metacarpal bone is inserted through slot at base, rather than violate the proximal finger joint. B Small segment of wire left subcutaneous to facilitate removal at four weeks.

In lieu of the above technic, a small homogenous peg may be inserted into the intramedullary canal of the proximal fragment and the distal fragment placed over the protruding end of the peg. This also provides efficient fixation.

After Treatment.—In isolated fractures of a single metacarpal bone in the middle half of the shaft, immobilization may be omitted. In fractures of the distal third of the metacarpal bone a molded plaster splint should be worn for three weeks.

References

- Adams, A. W. Fractured Lumbar Spine with Unilateral Dislocation. *Brit. J. Surg.* 25: 632, 1938.
 Aitken, A. P., and Childress, H. M. Intra Articular Displacement of the Internal Epicondyle Following Dislocation. *J. Bone & Joint Surg.* 20: 161, 1938.
 Albee, Fred H.: *Injuries and Diseases of the Hip. Surgery and Conservative Treatment*, New York, 1937. Paul B. Hoeber Inc.

- Treatment of Fracture of the Neck of the Femur *Am. J. Orth. Surg.* 16 493 1918.
- Bone Graft Surgery, Philadelphia, 1916 W B Saunders Co
- Bone-Graft Peg Operation, *Surg. Clin. John B. Murphy* 2 465, 1918
- Altmeier W A., and Furste, W L. Gas Gangrene, *Internat. Abstr. Surg.* 84 607, 1947
- Arnold I. A. Different Methods of Internal Fixation of Fractures, *Southern M. J.* 25 971 1932
- Barr J B. The Treatment of Fracture of the External Tibial Condyle (Bumper Fracture) *J. A. M. A.* 115 1683, 1940.
- Bentley F H. and others Treatment of Compound Fractures by Early Wound Suture and Penicillin, *Lancet* 1 232, 1945.
- Berkman, E. S. and Milles, G H.: Internal Fixation of Metacarpal Fractures Exclusive of the Thumb *J. Bone & Joint Surg.* 25 816, 1943.
- Blissard, J D. Fractures Involving the Epiphyseal Cartilage *West. J. Surg.* 46 412, 1938.
- Blair H. C. Communited Fracture and Fracture-Dislocations of the Body of the Astragalus Operative Treatment, *Am. J. Surg.* 58: 27 1943.
- Blodgett, W E., and Fairchild, R. D. Fractures of the Patella, Result of Total and Partial Excisions of the Patella for Acute Fractures, *J. A. M. A.* 106 2121 1936
- Blount W P. Blade Plate Internal Fixation for High Femoral Osteotomies, *J. Bone & Joint Surg.* 25 319 1943.
- Böhler L.: Diagnosis, Pathology, and Treatment of Fractures of the Os Calcis, *J. Bone & Joint Surg.* 13 75 1931
- The Treatment of Fractures, Wien 1929 Wilhelm Maudrich.
- Böhler L. Die Technik der Knochenbruchbehandlung im Frieden und im Kriege, vol. 2, Vienna, 1945 Wilhelm Maudrich
- Bonnet G. Two Cases of Atlanto-Axial Dislocation Without Spinal or Medullary Symptoms Failure of Orthopedic Treatment Bolting With an Albee Graft as a Precaution, *Internat. Abstr. Surg.* 58 358 1934 (Abstracted from *Bull. et mém. Soc. nat. de chir.* 59 1296, 1933)
- Bosworth, D M.: Fracture-Dislocation of the Ankle with Fixed Displacement of the Fibula Behind the Tibia, *J. Bone & Joint Surg.* 29 130 1947
- Boyd H. B., and Altenberg A. R. Fractures About the Elbow in Children, *Arch. Surg.* 49 213, 1944.
- Boyd H. B., and George I L. Complications of Fractures of the Neck of the Femur *J. Bone & Joint Surg.* 29 13 1947
- Boyd, H. B. and Knight, R. A. Fractures of the Astragalus, *South. M. J.* 35 160 1941.
- Boyd J. B. K. Tetanus in the African and European Theaters of War 1939-1945, *Lancet* 1 113 1946.
- Breck L. W., and Basom, W C.: The Dual Plate No Cast, Internal Fixation of Shaft Fractures, *South. M. J.* 37 582 1944
- Brewster W R. Internal Fixation in Fractures of the Hip *Am. J. Surg.* 30 420, 1935.
- Brooke R. The Treatment of Fractured Patella by Excision A Study of Morphology and Function *Brit. J. Surg.* 24 733 1936-37
- Burgess E.: Fractures of the Ankle, *J. Bone & Joint Surg.* 26 721 1944
- Burns B H. and Young R. H. Compound Fractures of the Femur Treated with the Aid of Penicillin, *Lancet* 1 236 1945
- Campbell Willis C. Fractures in and about the Neck of the Femur *Minnesota Med.* 15 654, 1932.
- Fractures of the Patella, *South. M. J.* 28 401, 1935.
- The Practical Application of Physiological Principles in Treatment of Fractures, *J. M. A. Alabama* 6 125 1936.
- Internal Fixation in Fractures of the Neck of the Femur *Ann. Surg.* 105 930 1937
- Campbell, W C. Arthroplasty of the Elbow *Ann. Surg.* 76 615 1922.
- Campbell, Willis C., Orr, H. Winnett, and Osgood, Robert B.: Report of a Commission Appointed by the American Orthopaedic Association to Study End Results of Intraosseous Fractures of the Neck of the Femur *J. Bone & Joint Surg.* 12 966 1930.
- Campbell, W C., and Smith, H. Dean Lewis Practice of Surgery Hagerstown, Md., 1941 W F Prior Co, Inc.
- Carrell, W B. End Results in 100 Fractures Treated by Internal Removable Fixation *J. Bone & Joint Surg.* 18 408 1936.
- Carrell B., and Carrell, W B. Fractures in the Neck of the Femur in Children with Particular Reference to Aseptic Necrosis, *J. Bone & Joint Surg.* 23 225 1941.
- Christopher, F. Indications for Open Reduction of Fractures, *Western J. Surg.* 40 110, 1932.
- Cleveland, M., Bosworth D M., and Thompson, F R. Intertrochanteric Fractures of the Femur A Survey of Treatment in Traction and by Internal Fixation, *J. Bone & Joint Surg.* 29 1049 1947

- Cleveland, M., and Grove J. A. Delayed Primary Closure of Wounds With Compound Fractures, *J Bone & Joint Surg* 27 432 1945
- Cone W., and Turner W. G.: The Treatment of Fracture-Dislocation of the Cervical Vertebrae by Skeletal Traction and Fusion *J Bone & Joint Surg* 19 531 1937
- Conn, H. R.: The Treatment of Fractures of the Os Calcis *J Bone & Joint Surg* 17: 302 1935
- Cotton Frederic J.: Dislocations and Joint Fractures, Philadelphia 1910, W. B. Saunders Co.
- Crutchfield W. G. Skeletal Traction for Dislocation of the Cervical Spine *South. Surgeon* 2 156, 1933
- Further Observations on the Treatment of Fracture Dislocations of the Cervical Spine With Skeletal Traction, *Surg. Gynec. Obst.* 63 513 1936.
- Treatment of Injuries of the Cervical Spine, *J Bone & Joint Surg* 20 606 1938
- Cobbins, W. R., et al.: Fractures of the Lateral Condyle of the Tibia. Classification, Pathology and Treatment, *Surg. Gynec. Obst.* 59 461 1934
- Daland, L. M.: A Study of Two Hundred and Thirty-Six Compound Fractures Treated at the Massachusetts General Hospital New England *J Med.* 210 933 1934
- Darrach Wm. Disasters Following Operative Treatment of Fractures, *Ann. Surg* 90 593 1920
- : Open Treatment of Fractures, *S Clin North America* 11 577, 1931
- Darrach, W.: Compound Fractures, *Arch. Surg.* 40 821 1940
- Davis, A. G., and Fortune, C. W. Compound Fractures, *J Bone & Joint Surg* 25 97 1943.
- Dobbie R. P. and Ryerson, S.: The Treatment of Fractured Patella by Excision, *Am. J Surg* 55 339 1942.
- Dunlop, J.: Transcondylar Fractures of the Humerus in Childhood *J Bone & Joint Surg* 21 59 1939
- Eastwood, W. J., and Jefferson, G. Discussion on Fractures and Dislocation of the Cervical Vertebrae, *Proc. Roy. Soc. Med.* 33 651 1939
- Eastwood, W. J. Fracture of the Os Calcis, *Brit. J Surg* 25 636 1938.
- Eltorre, M. Results of the Treatment of Recent Fractures of the Neck of the Femur With Subtrochanteric Osteotomy, Third Congress Internat. Soc. Orthop. Surg., 1936, p. 573
- Fitcher W. R. Fracture of the Scapula Requiring Open Reduction. Report of a Case *J Bone & Joint Surg* 21 459 1939
- Gaenslen, F. J.: Subcutaneous Spike Fixation of Fresh Fractures of the Neck of the Femur *J Bone & Joint Surg.* 17 739 1935.
- Fracture of the Neck of the Femur Sir Robert Jones Lecture in Orthopedic Surgery *J A M. A.* 107 103 1936
- Gallie Wm E. Skeletal Traction in the Treatment of Fractures and Dislocations of the Cervical Spine *Ann. Surg* 106 770 1937
- Gallie, W. E. Fractures and Dislocations of the Cervical Spine *Am J Surg* 46 495 1939
- Gallie, Wm. E., and Leblesurier, A. B.: The Transplantation of the Fibrous Tissues in the Repair of Anatomical Defects, *Brit. J Surg* 12 280 1924.
- Garlock, J. H. The Treatment of Compound Injuries of the Extremities, *Ann. Surg* 87 3-1 1925
- Glenn, F. Tetanus, A Preventable Disease Including an Experience With Civilian Casualties in the Battle for Manila (1945) *Ann. Surg* 124 1030 1946
- Graham, W. T., and Faulkner D. M. Astragalectomy for Fractures of the Astragalus, *Ann. Surg* 89 435 1929
- Gurd, F. B.: The Treatment of Compound Fractures, *J Bone & Joint Surg* 15 327 1933.
- Häbler C. Die Stabile Osteosynthese, Munich Berlin 1944, J. F. Lehmann.
- Hampton, O. P., Jr. Reporative Surgery of Compound Battle Fractures in the Mediterranean Theater of Operations *Ann. Surg* 122 189, 1945
- Harmon, P. H., and Baker D. R.: Fracture of the Scapula with Displacement, *J Bone & Joint Surg* 25 834 1943.
- Harper S. B. A Report of 64 Cases of Tetanus Complicating War Wounds, *Wisconsin M J* 46 900 1941
- Harris R. L.: War Wounds The Present Status of Their Treatment, *Canad. M. A. J* 52 450, 1945.
- Harris, R. I. Fractures of the Os Calcis; Their Treatment by Tri Radial Traction and Subastragalar Fusion, *Ann. Surg* 124 1082, 1946.
- Hart, V. L. Reduction of Supracondylar Fracture in Children, *Surgery* 11 23 1942.
- Harton, H. A. The Function of the Patella and the Effects of its Excision, *Surg., Obst. & Gynec.* 20 389 1945
- Hedrick, D. W., Hawkins, F. B., and Townley C. O. Primary Arterial Injury Complicating Extremity Fractures, *J Bone & Joint Surg* 29 738, 1947
- Henderson, M. B. Fractures From an Operative Viewpoint *Radiology* 12 214, 1929
- : Internal Fixation of Fractures of the Neck of the Femur *Arch. Surg* 33 419, 1937
- Henry M. O. Intracapsular Fractures of the Hip. A New Device for Lateral Osteosynthesis *J Bone & Joint Surg* 16 163 1934.

- Hermann, O J: Conservative Therapy for Fracture of the Os Calcis, *J Bone & Joint Surg* 19 700 1937
- Hermann, O J: The McMurray Osteotomy for Nonunited Hip Fractures, *New England J Med* 233 186 1945.
- Horwitz, T., and Lambert, R. G. Patellectomy in the Military Service. Report of 19 Cases, *Surg., Gynec. & Obst.* 82 423, 1946
- Inclan, A. Fracturas de Monteggia, *Cir ortop. y traumatol* 2 203 1934
- Fracturas de Monteggia, *Cultural S. A., Habana*, 1935
- Jewitt, E. L. One-Piece Angle Nail for Trochanteric Fractures, *J Bone & Joint Surg* 23 803 1941.
- Jeffrey J B., and Thomson S. Gas Gangrene in Italy Study of 33 Cases Treated With Penicillin, *Brit. J Surg (supp.)* 32 159 1944.
- Jones, L.: The Shoulder Joint—Observations on the Anatomy and Physiology, With Analysis of Reconstructive Operation Following Extensive Injury *Surg., Gynec. & Obst.* 75 423 1942.
- Johansson, Sven Zur Technik der Osteosynthese der Fract. coll. femoris, *Zentralbl. f Chir* 50 2010 1932.
- : On the Operative Treatment of Medial Fractures of the Neck of the Femur *Acta orthop Scandinav* 3 362 1932.
- Operative Treatment and Results in Fracture of Neck of Femur *Brit. M. J* 2 361 1937
- Kahn, E. A., and Yglesias, L. Progressive Athanto-Axial Dislocation, *J. A. M. A.* 105 348, 1935
- Key J A. Wire Fixation of Fractures of the Proximal Third of the Humerus, *Arch. Surg.* 48 618 1913.
- Key J A. Treatment of Fractures of the Head and Neck of the Radius, *J. A. M. A.* 96 101, 1931.
- Key John Albert, and Conwell, H. Earle. The Management of Fractures, Dislocations, and Sprains, ed. 4, St. Louis, 1946 The C. V. Mosby Co.
- King B. R. Resection of the Radial Head and Neck An End Result Study of Thirteen Cases, *J Bone & Joint Surg* 21 839 1939
- Knight R. A. Treatment of Fractures of the Tibial Condyles, *South. M. J* 38 246, 1945.
- Knapp, E. L. Fractures at the Neck of the Femur Wisconsin *M. J* 35 100, 1936.
- Personal communication.
- Kolodny A. The Periosteal Blood Supply and Healing of Fractures. Experimental Study *J Bone & Joint Surg* 5 608, 1923.
- The Architecture and the Blood Supply of the Head and Neck of the Femur and Their Importance in the Pathology of Fractures of the Neck, *J Bone & Joint Surg* 7 575 1925
- Koch, S. L.: The Primary Treatment of Wounds, *Minnesota Med.* 24 747 1941.
- Klntscher, G. Die Marknagelung von Knochenbrüchen. Tierexperimenteller Teil, *Klin. Wchnschr* 19 6 1940
- Lambotte, A.: *Chirurgie Opératoire des Fractures*, Paris, 1913 Masson & Co.
- Lapidus, P. W. Longitudinal Fractures of the Patella, *J Bone & Joint Surg* 14 361 1932.
- Leadbetter G. W. A Treatment for Fracture of the Neck of the Femur *J Bone & Joint Surg* 15 931 1933.
- Leadbetter G. W. Fractures of the Pelvis, *South. M. J* 25 42, 1932.
- Lee, H. G. Treatment of Fracture of the Clavicle by Internal Nail Fixation; Report of Case, *New England J Med.* 234 222 1946.
- Lee, H. G.: Fractures of the Tuberosities of the Tibia, *New England J Med.* 204 563 1931
- Lowin Philip. Fractures and Dislocations, New York, 1937 National Medical Book Co., Inc., Vols. I & II.
- MacAusland, W. R. The Treatment of Fractures of the Olecranon by a Longitudinal Screw or Nail Fixation, *Ann. Surg* 116 298 1942.
- MacAusland, W. R. Total Excision of the Patella for Fractures Report of 14 Cases, *Am. J Surg* 72 510 1946
- MacFarlane, M. G. The Therapeutic Value of Strychnine Antitoxin, *Brit. J Surg* 1943.
- McElvenny Robert T. Personal Communication
- McKeever D. O. Unpublished data.
- McKeever F. M. Fracture of the Neck of the Femur, *Arch. Surg* 46 1000 1916
- McKeever F. M., and Buck, R. M.: Fracture of the Neck of the Femur, Treatment by Excision of Fragment and Fixation of the Proximal End, *Arch. Surg* 46 1000 1916
- McWhorter G. L. Fracture of the Greater Trochanter of the Humerus, *Arch. Surg* 46 1000 1916
- Magnuson, J. Treatment of Compound Fractures, Philadelphia, 1946
- Mannheimer, J. Treatment of Compound Fractures, Philadelphia, 1946

- Marrin M M: Multiple Metatarsal Fractures: The Method of Fixation *Mill Surgeon* 83: 81, 1943.
- Martin E. D., and King A. C.: Preliminary Report of a New Method of Treating Fractures of the Neck of the Femur New Orleans *M & S J* 75 710, 1922 23
- Michaelis L. S.: Comminuted Fracture-Dislocation of the Shoulder *J Bone & Joint Surg* 26 303 1944.
- Milgram J E.: Tangential Osteochondral Fracture of the Patella, *J Bone & Joint Surg* 25 271, 1943
- Miller, O L., and Baker L. D.: Fractures and Fracture Dislocations of the Astragalus, *South M J* 32 125 1939
- Mitchell, Jos. I.: Fracture of the Neck of the Femur in Children, *J A M A.* 107: 1603 1936.
- Mixter S J., and Orsgood, R. B.: Traumatic Lesion of the Atlas and Axis, *Ann. Surg* 51: 193 1910
- Mondor H., and Nardi C.: The Metallic Intratibial Prosthesis for Fractures of the Leg *Mem. Acad. de Chir* 68 326, 1942.
- Monteggia, G. B.: *Instituzioni Chirurgiche*, ed. 2, Milan, 1813 1815 G Maspero. (From *J Bone & Joint Surg* 16 334 1934.)
- Moore Austin T.: Fracture of the Hip Joint—A New Method of Treatment, *Internat. S. Digest* 19 3-3, 1935.
- Fracture of the Hip Joint *Surg Gynec Obst.* 64 420 1937.
- Moore A. T.: Blade-Plate Internal Fixation for Intertrochanteric Fractures, *J Bone & Joint Surg* 26 52, 1944
- Morris, H. D.: Tenon & Mortise Grafts for Bridging Metacarpal Defects Due to Gunshot Wounds *Surgery* 20 364 1946.
- Munro A. H. G., and Irwin, C. G.: Interlocked Articular Processes Complicating Fracture-Dislocation of the Spine *Brit J Surg* 25 621 1938
- Murray C. R.: The Timing of the Fracture-Healing Process. Its Influence on the Choice and Application of Treatment Methods *J Bone & Joint Surg* 23 598 1941
- Murray C. R.: The Detailed Operative Technic for Open Reduction and Internal Fixation of Fractures of the Long Bones *J Bone & Joint Surg.* 26 307 1944.
- Murray G.: A Method of Fixation for Fracture of the Clavicle, *J Bone & Joint Surg.* 22 610 1940
- Murray, R. C.: Fractures of the Head and Neck of the Radius, *Brit J Surg* 28 106, 1940
- Neufeld A. J., Janzen J., and Taylor G M.: Internal Fixation for Intertrochanteric Fractures, *J Bone & Joint Surg* 26 707 1944.
- Nicolaysen J.: Lidt om Diagnosen og Behandlingen af Fr. colli femoris, *Nord. med Ark.*, Stockholm 8 1 1897
- Ober F R.: Fracture of the Patella. A New Operation, *J Bone & Joint Surg.* 14 640 1932.
- Patrick J.: Fracture of the Medial Epicondyle with Displacement into the Elbow Joint *J Bone & Joint Surg* 28 145 1946.
- Pauwels, F.: Der Schenkelhalsbruch ein Mechanisches Problem. Grundlagen d. Heilungsvorganges Prognose und Kausale Therapie. Zeitschrift für Orthopädische Chirurgie Hasenbergsche Stuttgart, 1935 Ferdinand Enke.
- Poyner H. F., and Hucherson, D. C.: Open Reduction for Fractures of the Pelvic Girdle, *Arch. Surg.* 55 339 1947
- Reich, R. S.: Posterior Dislocation of the First Cervical Vertebra with Fracture of the Odontoid Process, *Surgery* 3 416 1938.
- Rogers, W. A.: Treatment of Fracture-Dislocation of the Cervical Spine *J Bone & Joint Surg* 24 245, 1942.
- Rogers, W. A.: Cord Injury During Reduction of Thoracic and Lumbar Vertebral-Body Fracture and Dislocation, *J Bone & Joint Surg* 20 689 1938.
- Rowe, M. J., Jr., and Sutherland, R.: Fracture Fixation by Transarticular Pin: A Technic for Control of Severe Ankle Fractures, *Am. J Surg* 74 24, 1947
- Rowlette, A., Haslem J. R., Siepert, R. B., Morris, H. D., and Key J. A.: Results Obtained by Subcutaneous Pinning of Fractures Through the Neck of the Femur *J A M A* 107 1010 1936.
- Rush, L. V., and Rush, H. L.: A Technic for Longitudinal Pin Fixation of Certain Fractures of the Ulna and of the Femur *J Bone & Joint Surg* 21 619 1939
- Rush, L. V., and Rush, H. L.: A Reconstruction Operation for Comminuted Fracture of the Upper Third of the Ulna, *Am. J Surg* 38 332, 1937
- Santos, J. V.: Changes Which the Articular Cartilage of the Hip Joint May Undergo *Surg Gynec Obst.* 54 650 1932
- Schrock, R. D., Johnson, H. S., and Waters, C. H., Jr.: Fractures and Fracture-Dislocation of the Astragalus (Talus) *J Bone & Joint Surg* 24 560 1942.
- Seudder Charles Locke: The Treatment of Fractures, Philadelphia, 1926, W. B. Saunders Co.
- The Treatment of Recent Fractures of the Long Bones by Operation *Ann Surg.* 90 559 1929

- Shands, A. R., Luck, J. V., Smith, H. M. A., and Lacey H. B.: *Orthopedic Surgery in the Army Air Force during World War II*, (To be published)
- Sherman Wm. O'N. Vanadium Steel Bone Plates and Screws, *Surg. Gynec. Obst.* 14, 629 1912.
- Operative Treatment of Fractures of the Shaft of the Femur With Maximum Fixation *J Bone & Joint Surg* 8 404 1926.
- : Operative Treatment of Fractures, Nelson Loose Leaf Living Surgery, New York, 1927. Thos. Nelson & Sons, Vol. III.
- Smith, F. M. Monteggia Fractures; An Analysis of 25 Consecutive Fresh Injuries, *Surg. Gynec. Obst.* 85 630, 1917
- Smith Peterson, M. N.: Treatment of Fractures of the Neck of the Femur by Internal Fixation *Surg. Gynec. Obst.* 84: 237, 1937
- Smith Peterson, M. N., Cave, E. F., and Van Gorder G. W.: Intracapsular Fractures of the Neck of the Femur *Arch. Surg.* 23 715, 1931
- Socur R.: Intramedullary Pinning of Diaphyseal Fractures, *J Bone & Joint Surg* 23 303, 1946.
- Speed, J. B. An Operation for Unreduced Posterior Dislocation of the Elbow *South. M. J.* 18 193 1925
- Speed J. B., and Boyd, H. D. Treatment of Fractures of the Ulna with Dislocation of Head of Radius (Monteggia Fracture), *J. A. M. A.* 115 1900, 1940.
- Speed, J. B.: Central Fractures of the Neck of the Femur *J. A. M. A.* 104 2069 1935.
- Speed, J. B., and Boyd, H. D.: Fractures About the Elbow *Am. J. Surg.* 38 727, 1937
- Speed, J. B. and Lacey H. B. Fractures of the Humeral Condyles in Children, *J Bone & Joint Surg.* 15 903 1933
- Speed Kellogg: A Text Book of Fractures and Dislocations, Philadelphia, 1923, Lea & Febiger
- Speed, K.: Treatment of Postoperative Infections Following Internal Fixations for Fracture of the Neck of the Femur *Surg., Gynec. & Obst.* 80 479, 1945.
- Steel Bone Plates and Screws, Commercial Standard CS 37 31, U. S. Dept. of Commerce Bureau of Standards, Washington, 1932.
- Stimson, Barbara B.: A Review of the 1933 and 1934 Literature on Fractures, *Internat. Abstr. Surg.* 62 1 1936.
- Street, D. M., Hansen, H. H., and Brewer, B. J. The Medullary Nail, Presentation of a New Type and Report of a Case *Arch. Surg.* 56 423, 1947
- Stuck, W. G. The Treatment of Intertrochanteric Fractures of the Femur, *Surgery* 15 275, 1944.
- Taylor A. B. Fracture Dislocation of Cervical Spine, *Ann. Surg.* 90 321 1929
- Taylor G. M., Neufeld, A. J., and Jansen, J. Internal Fixation for Intertrochanteric Fractures, *J Bone & Joint Surg* 26 707, 1944
- Thomas, T. T.: Fixation by a Wood Screw Without Arthrotomy in Certain Fractures of the Neck of the Femur, *Am. J. Surg.* 35 203 1941
- Thomson, J. E. M.: Comminuted Fractures of the Patella, *J Bone & Joint Surg* 17 481, 1935.
- Thomson, J. E. M. Fracture of the Patella Treated by Removal of the Loose Fragments and Plastic Repair of the Tendon Study of 554 Cases, *Surg., Gynec. & Obst.* 74 860 1942.
- Thornton, L., and Sandison C.: Fractures of the Knee *Am. J. Surg.* 41 173, 1929
- Thornton, L., and Sandison, C. Recognition of Modern Treatment of Broken Hips, *South. M. J.* 29 456 1936.
- Van Gorder, G. W. Surgical Approach in Old Posterior Dislocation of the Elbow *J Bone & Joint Surg.* 14 127 1932.
- Van Gorder G. W.: Surgical Approach in Supracondylar T. Fractures of the Humerus Requiring Open Reduction, *J Bone & Joint Surg* 22 278, 1940
- Venable, C. B., and Stuck, W. G.: The Internal Fixation of Fractures, Springfield, Ill., 1947 Charles C. Thomas.
- Von Langenbeck. *Verhandl. d. deutsch. Gesellsch. f. Chir.*, Berlin 7: 40, 1878.
- Wainwright, D. Fractures of the Olecranon Process, *Brit. J. Surg.* 29: 403 1942.
- Walton, G. L. Further Observations on Cervical Dislocation and Its Reduction, *Boston M. & S. J.* 149 445 1903
- Wass, B. H., and Davies, E. R.: Excision of the Patella for a Fracture with Remarks on Ossification in Quadriceps Tendon Following Operation, *Guy's Hosp. Rep.* 91 35 1942.
- Watson Jones, R. Dislocations and Fracture-Dislocations of the Pelvis, *Brit. J. Surg.* 25 773, 1938
- Watson Jones, R. Styloid Process of the Fibula in the Knee Joint With Peroneal Palsy *J Bone & Joint Surg* 13 258, 1931
- Fractures of the Neck of the Femur *Brit. J. Surg.* 23 787, 1935-36.
- Well, H. C. Fractures of the Upper End of the Tibia Involving the Knee Joint *Minnesota Med.* 18 180, 1945

- Wescott H. Heyward A Method for the Internal Fixation of Transcervical Fractures of the Femur *J Bone & Joint Surg* 18 7, 1931
- Westerborn, A.: Nailing in the Marrow Cavity in Cases of Recent Fracture and Pseudarthrosis. Report of 28 Cases, *Acta Chir Scandinav* 90 89 1944
- Willard DeF P., and Nicholson, J. T. Dislocation of the First Cervical Vertebra, *Ann. Surg* 113 464 1941
- Wilson, J. C. Fractures of the Neck of the Femur in Childhood *J Bone & Joint Surg* 22 531, 1940
- Wilson I. D. Treatment of Fractures of the Os Calcis by Arthrodesis of the Subastragalar Joint: A Report on Twenty-Six Cases, *J A M A* 89 1676 1927
- Fracture of the Lateral Condyle of the Humerus in Childhood *J Bone & Joint Surg* 18 301, 1936
- Wilson Philip D., and Cochrane William A. Fractures and Dislocations, Philadelphia, 1923 J. B. Lippincott Co.

CHAPTER IX MALUNITED FRACTURES

Malunited fractures are those wherein union has taken place with the fragments in an abnormal position. The result often is an unsightly deformity of sufficient degree to impair function in one of several ways by blocking of a neighboring joint uneven distribution of weight or incongruity of joint contours with subsequent traumatic arthritis angulation and rotation of the fragments which interfere with proper balance or gait and over riding of the fragments, with material shortening

Malunion is attributable to (1) failure to secure accurate reduction, (2) improper immobilization during the process of healing or (3) negligence in protecting a recent fracture when consolidation is not actually complete. Practically all malunited fractures are preventable by efficient treatment of the fresh fracture. In a small number of cases, however malunion will occur despite the most skillful and thorough treatment

There are certain salient facts regarding malunited fractures with which one must be familiar in order to judge the advisability of operation, or to select the most suitable method of correction. These may be enumerated as follows

1. The roentgenogram frequently demonstrates gross abnormalities of contour which are commensurate with good function. For example, in fractures of the shafts of the long bones, only a fairly good alignment and engagement of the fragments may be followed by a satisfactorily functioning member. Further slight internal irregularity although disabling to a minor degree often cannot be improved upon sufficiently to warrant surgery. Roentgenograms should be made well above and below the fracture, that the degree of malalignment may be properly evaluated.

2. On the other hand a slight variation from the anatomic contour may be seriously disabling when a fracture involves or is adjacent to a joint.
3. A rotation deformity may not be grossly apparent in the roentgenogram, yet may in itself cause sufficient disability to necessitate operative correction.

4. Gross deformities in young children may be overcome during the process of growth, provided an epiphysis is not involved.
5. The object of operation for malunited fracture is restoration of function although to the patient the cosmetic appearance may be equally important, surgery is rarely justifiable for cosmetic reasons alone

6. In some fractures, six months to one year should elapse from the time of the original injury before operative treatment is undertaken. For example, in the presence of severe comminution and displacement of a tarsal bone fusion may take place spontaneously during a period of weight-bearing with the foot supported by a cast or brace permitting painless function.

7 Operation is not indicated until measures have been instituted to combat osteoporosis and atrophy of the soft tissues. If the fracture is in the lower extremity, this may be accomplished by two or three months of weight bearing the extremity being supported by a brace or cast. In the upper extremity, and in the lower extremity if the deformity precludes weight bearing, several months of physical therapy with active motion of the adjacent joints may be necessary before the osseous structure approaches normal.

8 Refracture and resetting of the bone is not always feasible. In certain cases, a compensatory procedure may be employed for restoration of function. In others, pain may be the predominating symptom, requiring fusion of a joint before complete relief is obtained.

SURGICAL TREATMENT OF MALUNITED FRACTURES PHALANGES OF THE TOES

Malunion of fractures of the phalanges of the foot is rarely accompanied by disability sufficiently severe to warrant operation. If the deformity causes pain, however, correction may be easily accomplished through a lateral or dorsal incision which does not injure the tendons. Osteotomy with alignment of the fragments, may be adequate. To insure complete correction, however, wide resection may be required, this may be carried out with impunity, since skillful movements are not necessary in the toes.

METATARSAL BONES

Fractures of the head or neck of the metatarsal bones may be followed by fixed dorsal contractures of the toes, thus, the operative treatment described for clawtoes is appropriate (Chapter XXII).

In disabling malunited fractures of the shafts, the fragments are practically always angulated toward the plantar surface of the foot, presenting an osseous mass on the sole of the foot. If the fracture is severely comminuted, the mass may simulate a tumor. Operation is not designed to restore perfect apposition and alignment but to correct the angulation so that weight bearing may be possible without undue osseous pressure on the sole of the foot.

Technic.—An incision is made on the dorsal surface of the forefoot parallel with the shaft of the affected bone or bones, often one skin incision will provide access to two bones. The line of fracture is exposed and, with a small osteotome, each bone is refractured. In some cases, a wedge of bone must be removed to permit elevation of the fragments, but under no circumstances should resection be so extensive that nonunion can possibly follow. By pressure from below and forcible flexion of the toes, the fragments may be raised into a slightly overcorrected position. The fragments are fixed in position by an intramedullary pin as described for fresh fractures (p. 380).

After Treatment.—A cast is applied from the tibial tubercle to the toes, the bottom of the cast being well molded to maintain the corrected position. Three weeks later the intramedullary pin and the cast are removed, and the foot placed in a plaster walking cast which holds the toes in plantar flexion, a felt pad being inserted beneath the line of fracture. At the end of six weeks the cast is discarded and an orthopedic shoe and an arch support with an anterior pad are fitted.



FIG. 279.—A. Malunited fracture of metatarsal bone treated by open reduction and internal fixation with intramedullary bone pegs. B. At nine weeks, union progressing satisfactorily. A year later, more is required for reorganization and replacement of intramedullary bone pegs.

TARSAL BONES

Malunion of the tarsus with the exception of the astragalus and os calcis, may be discussed as a single entity. As fractures of this region are occasioned by violent trauma, several bones may be involved and perhaps severely comminuted, in addition one or more of the tarsal joints may be dislocated. The distal fragment or fragments usually are displaced toward the dorsum of the foot, and in some cases the bones may slightly overlap. In the latter event, the distal fragment produces a prominence on the dorsal aspect, while the proximal fragment lies beneath and forms a mass on the sole of the foot. Occasionally some lateral movements of the foot may be conserved by osteotomy through the site of fracture and reduction of the fragments. As a rule, however even though resection of the articular surfaces is unnecessary lateral movement is lost. Partial or total resection of one or more of the tarsal joints, followed by arthrodesis, is frequently required not only to correct the malposition of the tarsal bones, but to relieve pain and prevent traumatic arthritis from incongruity of the articular surfaces. Since lateral movements are often partially or completely lost, the malunited bones being practically a solid mass, arthrodesis, which obliterates lateral motion entirely does not add materially to the disability particularly in young individuals. Dorsal and plantar flexion are not disturbed. If the subastragalar joint is not involved, only the midtarsal joints need be fused thus conserving motion.

Unless deformity is severe and pain excessive, operative procedures for malunion are not advisable until weight bearing is tried for a period of six months to one year.

Technic.—Through an incision lateral to the extensor tendons on the dorsal aspect of the foot (p 137) or through a mid-dorsal incision in line with the third metatarsal bone, the periosteum is reflected exposing the fracture site. In injuries of only a few months' duration the bone is divided with an osteotome at the point of union and if the fragments overlap excessively a small section is removed from each. By means of a bone skid or periosteal elevator the fragments are levered into position. Usually, reduction is stable if desired however holes may be drilled in each fragment and chromic catgut sutures passed through the holes and tied to maintain apposition and stability.

When malunion has been present for several months or years, the tarsus may be completely fused and the original site may not be discernible. The osteotomy is then carried out through the area of deformity, without regard to the joints or the fracture site. If the deformity is pronounced, reduction cannot be accomplished without wide resection of the bone.

If there is an associated tenosynovitis of the extensor tendons, with dorsal contracture of the toes, the deformity may be corrected subsequently by an operation for clawtoes (Chapter XXII).

After Treatment.—With the foot held at a right angle to the leg a plaster cast is applied from the toes to just below the knee. At the end of one week, a roentgenogram is made through the cast to confirm the position of the bones. Four weeks after operation the cast is removed the foot inspected, and any irregularity corrected. The foot is then placed in a walking cast and weight bearing is permitted with the aid of crutches. Eight weeks postoperatively



FIG. 379—A Malunited fractures of metatarsal bones treated by open reduction and internal fixation with intramedullary bone pegs. B At nine weeks union progressing satisfactorily. C A year or more required for reorganization and replacement of preserved bone pegs.

TARSAL BONES

Malunion of the tarsus with the exception of the astragalus and os calcis, may be discussed as a single entity. As fractures of this region are occasioned by violent trauma several bones may be involved and perhaps severely comminuted, in addition one or more of the tarsal joints may be dislocated. The distal fragment or fragments usually are displaced toward the dorsum of the foot and in some cases the bones may slightly overlap. In the latter event, the distal fragment produces a prominence on the dorsal aspect, while the proximal fragment lies beneath and forms a mass on the sole of the foot. Occasionally some lateral movements of the foot may be conserved by osteotomy through the site of fracture and reduction of the fragments. As a rule, however even though resection of the articular surfaces is unnecessary lateral movement is lost. Partial or total resection of one or more of the tarsal joints, followed by arthrodesis, is frequently required, not only to correct the malposition of the tarsal bones, but to relieve pain and prevent traumatic arthritis from incongruity of the articular surfaces. Since lateral movements are often partially or completely lost the malunited bones being practically a solid mass, arthrodesis, which obliterates lateral motion entirely does not add materially to the disability particularly in young individuals. Dorsal and plantar flexion are not disturbed. If the subastragalar joint is not involved only the midtarsal joints need be fused thus conserving motion.

Unless deformity is severe and pain excessive, operative procedures for malunion are not advisable until weight bearing is tried for a period of six months to one year.

Technic.—Through an incision lateral to the extensor tendons on the dorsal aspect of the foot (p 137) or through a mid-dorsal incision in line with the third metatarsal bone, the periosteum is reflected exposing the fracture site. In injuries of only a few months duration the bone is divided with an osteotome at the point of union and, if the fragments overlap excessively a small section is removed from each. By means of a bone skid or periosteal elevator the fragments are levered into position. Usually reduction is stable if desired however holes may be drilled in each fragment and chromic catgut sutures passed through the holes and tied to maintain apposition and stability.

When malunion has been present for several months or years, the tarsus may be completely fused and the original site may not be discernible, the osteotomy is then carried out through the area of deformity without regard to the joints or the fracture site. If the deformity is pronounced, reduction cannot be accomplished without wide resection of the bone.

If there is an associated tenosynovitis of the extensor tendons, with dorsal contracture of the toes, the deformity may be corrected subsequently by an operation for clawtoes (Chapter XXII).

After Treatment.—With the foot held at a right angle to the leg a plaster cast is applied from the toes to just below the knee. At the end of one week, a roentgenogram is made through the cast to confirm the position of the bones. Four weeks after operation the cast is removed the foot inspected and any irregularity corrected. The foot is then placed in a walking cast, and weight bearing is permitted with the aid of crutches. Eight weeks postoperatively

an orthopedic shoe and steel arch support are fitted and worn for three to six months, or until function is normal. In some cases, swelling and pain may persist for a year and may require the use of a lighter arch support, as the leather cork type (p 28) as well as a leather corset to the foot and ankle.

ASTRAGALUS

Malunion of fractures of this bone always causes serious disability and impairment of function. The neck or body, or both together, may be involved in the malunion, with consequent incongruity of the ankle, subastragalar, or astragaloscaphoid joints.

Malunion of the Neck of the Astragalus

Malunited fracture of the neck of the astragalus is analogous to intra capsular or central fractures of the neck of the femur in that circulation is often impaired and some degree of degeneration or sequestration of the head



Fig. 220—Old comminuted compound fracture of body of astragalus, with excellent result six years after pan-astragalar arthrodesis.

or body may be present, causing irregularity of the articular surfaces. Union may take place with the distal fragment in rotation, or there may be varying degrees of lateral deviation of the neck with accompanying varus or valgus deformity. Since the head is rotated upward and inward, the deformity generally is varus. No attempt is made to correct malunion by osteotomy or refracture of the neck, as nonunion may follow. Triple arthrodesis with resection of suitable wedges of bone is necessary for correction of the inversion of the heel and the varus deformity of the forefoot (Ch. XXII). If the body of the astragalus is avascular treatment is carried out as described below.

Fracture of the base of the neck, or of the anterior portion of the body with upward displacement of the distal fragment, may result in a painful anterior block of the ankle joint. Excision of the protruding portion of bone may restore motion in the ankle, though traumatic arthritis may later develop and necessitate fusion of the ankle.



Fig. 321.—A Compound fracture-dislocation of astragalus. B Good result after conservative treatment. C Continued conservative treatment followed by spontaneous fusion of subastragalar joint two years after injury with cessation of symptoms.

Malunion of the Body of the Astragalus

Fractures of the body of the astragalus, although exceedingly rare, frequently unite in malposition. Disability is extreme if the fracture involves either the subastragalar or ankle joint, or both

Either arthrodesis or astragalectomy is the proper operative treatment. When the contour of the articular surface of the astragalus is grossly distorted and the bone is viable and not infected, fusion is the procedure of choice. When both the superior and inferior articular surfaces are incongruous, posterior arthrodesis of the ankle (Ch. XV), including the subastragalar joint, is preferable. Panastragalar arthrodesis may be applicable to a few cases of malunited comminuted fractures of the body and neck of the astragalus for this same group with an aviable body calcaneotibial fusion (p 387) is preferable as motion may thus be preserved in the midtarsal joint. Both panastragalar arthrodesis and calcaneotibial fusion are rather difficult and extensive procedures.

In isolated cases, traumatic arthritis may be limited to the ankle joint or to the subastragalar joint. In this event, anterior fusion of the ankle (Fig 388) or subastragalar fusion (p 523), respectively is applicable. Good results have been obtained by subastragalar fusion without arthrodesis of the midtarsal joints.

If the original injury was a compound fracture followed by infection and draining sinuses and sequestration of the astragalus, astragalectomy is more suitable. Following removal of the astragalus, a spontaneous fibrous or bony ankylosis between the os calcis and tibia usually takes place. If motion persists and is accompanied by pain calcaneotibial fusion may be necessary to provide a painless, stable, weight bearing member. The technic of removal of the astragalus is similar to that described for tuberculosis of the astragalus (Chapter XIV)

OS CALCIS

In a large proportion of fractures of the os calcis, even though efficient treatment has been carried out at the time of the original injury pain and disability may persist. This is particularly true if the occupation of the individual necessitates his walking over rough ground. As a rule, disability arises from incongruity of the subastragalar joint and consequent traumatic arthritis. Excessive bone formation may be present below and behind the external malleolus. If the lateral deviation or eversion of the os calcis is pronounced, there is a tendency to valgus deformity and foot strain.

With a few exceptions, a fair trial of weight bearing aided by arch supports should precede operative treatment (see Fresh Fractures of the Os Calcis, p 389). The surgical procedure consists of resection of a sufficient amount of bone from the subastragalar joint to correct the abnormal weight bearing alignment, followed by arthrodesis. In the presence of an associated traumatic arthritis of the midtarsal joints, a triple arthrodesis (subastragalar astragalo-scaphoid, and calcaneocuboid) is advisable.

In severe squash fractures, Conn recommends triple arthrodesis as the only means of securing a painless weight bearing foot in both fresh and malunited fractures, having found that there is not only a derangement of the subastragalar joint but also a subluxation of the calcaneocuboid and astragalo-

scaphoid joints subsequent to depression and fracture of the sustentaculum tali. According to Conn, subastragalar fusion is illogical in that the head and neck of the astragalus is left projecting forward without support, and a constant weight bearing lever is thus produced, which tends to prevent fusion. He contends that since the astragaloscaphoid calcaneocuboid and subastragalar joints have a reciprocal action, triple arthrodesis is preferable to subastragalar fusion. Moreover, triple arthrodesis does not add to the disability in that the majority of motion is lost following the original injury.

Our studies would indicate that, unless the midtarsal joints are involved at the time of the fracture, arthrodesis should be limited to the subastragalar joint. The slight amount of motion in the midtarsal joints increases with activity and is definitely beneficial.

Subastragalar Arthrodesis

Technic.—A short Kocher U incision, beginning above and posterior to the external malleolus and extending below the malleolus onto the antero-lateral surface of the foot gives an excellent exposure of the subastragalar joint. The peroneal tendons are displaced from behind the external malleolus and retracted forward. Excess bone on the lateral surface of the os calcis

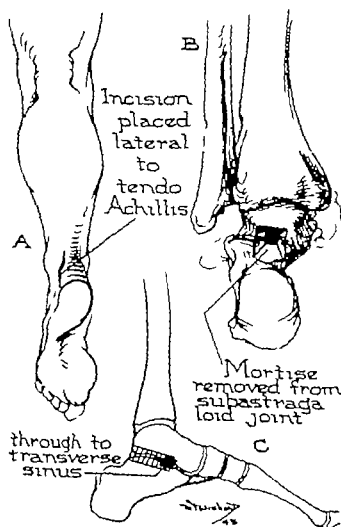

Fig. 282.—Galile subastragalar fusion for malunited fracture of os calcis. A Line of skin incision. B C, Mortise removed from subastragalar joint, extending from posterior surface to transverse sinus. (From Galile, W. E. *J. Bone & Joint Surg.* 23: 731 1912)

is removed with an osteotome. Also by means of an osteotome the surfaces of the subastragalar joint are resected, the larger portion being removed from the medial side of the joint to correct the lateral deviation or eversion of the os calcis after all raw osseous surfaces are approximated. The peroneal tendons are replaced in their sheaths and the latter are sutured.

If the midtarsal joints (calcaneocuboid and astragaloscaphoid) are involved, fusion is accomplished as described for triple arthrodesis.

After Treatment.—(See p 519)

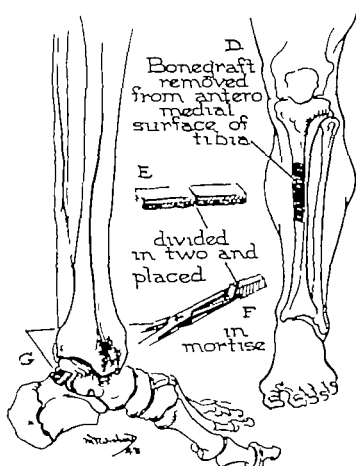

FIG. 223.—Tibial grafts inserted to fill mortise. (From Gallie, W. E.: *J. Bone & Joint Surg.* 23: 731, 1943.)

In the belief that fusion of the subastragalar joint should be accomplished by some more simple method than those usually employed, Gallie has advised an arthrodesis of the subastragalar joint from the posterior aspect. Although this procedure is relatively simple it does not incorporate any means of correcting the relationship of the astragalus to the os calcis, or any other deformity of the foot. Gallie contends that, ordinarily the mild valgus position of the heel may be disregarded. The procedure is not suitable if the primary deformity is a varus relation of the os calcis to the astragalus, as excessive weight would thus be placed upon the head of the fifth metatarsal leading to a painful callous.

Technic (Gallie)—With the patient in a prone position a longitudinal incision is made along the lateral border of the tendo achillis for two and one-half to three inches (p 139). The posterior capsule and synovial membrane of the ankle and subastragalar joints are then incised transversely. The subastragalar

FIG. 154.—A Old fracture of os calcis with fairly satisfactory reduction, though incongruity of subastragalar surface. B Pain relieved by subastragalar arthrodesis.

joint is located by medial and lateral motion of the os calcis. The subastragalar joint is probed, that one may be certain of its general direction, a mortise is then cut in the os calcis and astragalus, approximately one-half inch wide, one fourth inch deep and as far forward as the transverse sinus of the foot. With the knee flexed a tibial graft, two and one-half inches long and one-half inch wide is removed from the anteromedial aspect of the upper portion of the tibia. This graft is divided into two portions, and one end of each graft is beveled. Cancellous bone is next packed into the depth of the mortise. The two bone grafts are then driven into the mortise, their cortical surfaces being apposed. If the grafts are of proper dimensions, their cancellous surfaces will press snugly against the lateral walls of the mortise.

After Treatment.—See page 519

MALUNITED FRACTURES ABOUT THE ANKLE

In rare cases, malunion may follow the most accurate reduction of any of the following fractures of the lower end of the tibia and fibula: fractures of the fibula and of the internal malleolus (Pott's fracture) or bimalleolar fracture; fracture of the fibula with rupture of the deltoid ligament, inversion or reversed Pott's fracture; diastasis of the tibia and fibula from rupture of the interosseous ligament, with or without Pott's fracture; fracture of the internal and external malleoli, associated with fracture of the posterior portion of the articular surface, or trimalleolar (Cotton's) fracture, explosion fracture of the ankle.

The disability from malunited fractures of the ankle is usually so extreme that only surgical measures will afford relief. Varus or valgus of the joint even though of minor degree produces a faulty weight-bearing line and, eventually traumatic arthritis. This faulty alignment cannot be counteracted in the knee, which is a hinge joint.

Any defect in the articular surface of a joint predisposes roughening of the joint and traumatic arthritis. These changes tend to increase with time and use especially in closely fitting weight bearing articulations. The pathologic process is more severe at the ankle joint because of the close fit of the astragalus and the ankle mortise, further, although the ankle sustains more weight than the knee its actual weight bearing surface is smaller. All of these factors contribute to a poor prognosis in any disturbance of the articular surface or abnormality of the weight bearing line of the ankle.

The operation should be chosen according to the age and occupation of the patient and the degree and duration of malunion. Reconstructive procedures for malunited fractures of the ankle are usually undertaken to restore the normal weight bearing alignment of the joint or to combat symptoms secondary to traumatic arthritis. Frequently these two principles are combined. When correction of deformity is the chief consideration, some type of osteotomy is usually sufficient. In the presence of a definite traumatic arthritis, arthrodesis of the joint is generally indicated.

On the whole the results of conservative operations for correction of recent deformity incident to malunited fractures of the ankle have been satisfactory. If a malposition of the astragalus in relation to the ankle mortise

has been present for three months or longer, pathologic changes usually have developed in the articular cartilage to a degree which precludes a painless and functional range of motion. For this reason even after anatomic reconstruction of the joint surfaces, osteotomy is generally followed by poor function. If the deformity is of short duration, and the anatomic relationship can be restored with minimal trauma to the articular surfaces good function is the rule provided the reconstruction operation fulfills the following requirements: restoration of proper weight bearing alignment of the leg as a whole, restoration of anatomic relationships between the articular surfaces of the tibia, fibula and astragalus, restoration of a satisfactory range of painless motion in the ankle.

If advanced arthritic changes have developed from roughening of the articular surfaces, restoration of the normal weight bearing line of the ankle, and replacement of the astragalus in its anatomic relationship to the ankle mortise is not sufficient. Pain and swelling will persist on weight bearing and motion will be limited. A strong stable painless ankle without motion is preferable to a weak painful joint with limited motion.

A slight limp usually follows fusion of the ankle. In young individuals the limp is lessened by compensatory motion in the midtarsal joint. If the ankle is arthrodesed in a position of equinus, the limp tends to be more severe and the patient has difficulty in completing the terminal phase of the step from inability to dorsiflex the ankle. Difficulty also may be experienced in walking over rough ground especially following the posterior technic, wherein motion of the subastragalar joint is also obliterated. This disadvantage is not a factor after anterior fusion.

In 1935 Speed and Boyd studied fifty cases of malunited fractures of the ankle. In only eight of these was fusion performed. The result was poor in a number of the remainder following more conservative surgery, and it was concluded that arthrodesis would have provided a better result. Since that study forty additional malunited fractures of the ankle have been treated by the clinic staff, an arthrodesis having been carried out in twenty five. These data indicate, in general, our change in policy. Approximately 82 per cent of the patients with fusion obtained a satisfactory weight bearing number, the most common cause of failure being lack of fusion following the operation with subsequent pain, swelling and limp.

The operative procedures for these fractures may be enumerated as follows: (1) refracture, (2) supramalleolar osteotomy, (3) correction of diastasis of the tibia and fibula with or without refracture, (4) arthrodesis with or without supramalleolar osteotomy or refracture. Every type of malunion cannot be included though the measures subsequently described may be altered according to the demands of the individual case.

Refracture of Bimalleolar, or Pott's, Fracture

Refracture of a typical Pott's or eversion type of fracture is indicated in the presence of faulty weight bearing alignment with only slight if any persistent traumatic arthritis. The procedure is more suitable for young adults with mild deformity. In elderly individuals, conservative measures, such as a brace may suffice.

When only the external malleolus has been fractured and the deltoid ligament partially or completely ruptured osteotomy of the fibula as described below may correct the valgus deformity. Excision of scar tissue from the space between the internal malleolus and astragalus may be necessary before these bones can be properly approximated.

In bimalleolar fractures, osteotomy of both malleoli usually is required.

Technic.—A two-inch longitudinal incision is made over the line of the fibular fracture, which generally is three inches above the external malleolus. In order to elongate the bone, yet provide ends sufficiently square to permit engagement, the fibula is refractured by a Z-shaped or oblique osteotomy. If the fragments are overlapped union may be broken up and the ends of the fragments freshened and engaged.

FIG. 255.—A. Malunited Pott's eversion fracture. B Restoration of weight bearing alignment following bimalleolar osteotomy. In these cases, correction is facilitated by complete mobilization of external malleolus.

If the internal malleolus is united in malposition, a second longitudinal incision one inch in length is made just above the base of the internal malleolus. A small osteotome is inserted down to the bone and driven with a mallet from above downward and outward through four fifths the diameter of the malleolus. This osteotomy is carried out preferably through the medial portion of the tibia just above the old fracture line, as a broader osseous surface may thus be obtained. The internal malleolus is then manually refractured by forcible adduction of the foot. Engagement of the fibular fragments will be of material mechanical value in maintaining the corrected position. If the astragalus is not approximated to the internal malleolus, the ankle joint is fully exposed and the intervening scar tissue removed. The internal malleolus is usually fixed in position by a screw.

When there is an associated equinus deformity, in addition to the bimalleolar osteotomy, the tendo achillis must be lengthened by a plastic operation (Ch XVI) through a third and posterior incision.

After Treatment.—As the cast is applied with the foot in the corrected position, pressure is exerted to approximate the astragalus to the internal malleolus. The foot should be at a right angle to the leg or in slight equinus and slight inversion, rarely extreme inversion is required. Roentgenograms should be made through the cast immediately to confirm the reduction. In the anteroposterior roentgenogram the joint line of the ankle must be in a transverse plane and at a right angle to the long axis of the tibia, further, the internal articular surface of the astragalus must closely approximate the external articular surface of the internal malleolus, and the external malleolus must extend one half inch below the internal malleolus. The lateral view must show a normal relationship between the astragalus and the tibia. Should there be any divergence from these positions the cast should be removed and proper alignment again attempted. Further roentgenograms should be made at the end of one week and three weeks to insure continued alignment. Six weeks following operation the cast is removed the foot restored as nearly to the neutral position as the degree of osseous union will allow, and placed in a walking boot cast. An ankle brace with an inner T strap and arch support is fitted ten to twelve weeks postoperatively and worn for three to six months. Physical therapy will materially shorten convalescence.

This operation should be successful in properly selected cases. If pain and disability persist from traumatic arthritis which was not apparent in the roentgenogram prior to operation or if arthritis develops secondary to operative trauma, fusion of the ankle joint is always possible.

Supramalleolar Osteotomy for Pott's Eversion Fracture

Following union of a Pott's fracture with a valgus deformity but with normal relations between the articular surfaces of the tibia and astragalus, a supramalleolar osteotomy is the procedure of choice. This osteotomy is well above the joint line at the position which appears best suited to correction of the valgus deformity and which permits restoration of the normal weight bearing alignment of the foot and ankle with facility and without extensive dissection of the soft structures or invasion of the ankle joint proper. The method is ideal when, instead of the usual fracture of the internal malleolus, the line of fracture extends across the entire lower end of the tibia just above the joint surface. In these cases, the relationship between the articular surfaces of the ankle joint remains practically normal.

Supramalleolar osteotomy is not suitable, however, if the anatomic relation between the astragalus and tibia has been disturbed. Mere restoration of the general weight-bearing alignment of the leg is not sufficient, as the altered joint line of the ankle must always be restored to normal.

The procedure may be carried out through one or two incisions.

Technic.—A longitudinal incision is begun at the level of the joint line and extended upward over the fibula a distance of three inches. To elongate the fibula and engage the ends of the fragments, the bone is refractured by a Z-shaped or oblique osteotomy. Through the same incision, the lateral surface of the tibia is then exposed one half inch above the joint line, and an osteotome three-fourths inch in width is driven transversely through the bone.

The inner aspect of the leg is placed on a wedge shaped and padded block of wood which has been placed in a sterile pillow case and the foot with the lower fragment is angulated medially to correct the valgus deformity. The fragments of the fibula are then engaged and interlocked this gives excellent internal fixation and prevents recurrence of the deformity. If desired a small wedge graft from the shaft of the tibia may be inserted into the lateral aspect of the osteotomy site as described for inversion fractures.

After Treatment.—(See p 529)

Fig. 336.—A Eversion type of Pott's fracture, in which tibial fragment includes entire lower end of tibia. Union in valgus position, relation of joint surfaces undisturbed. Ideal type for supramalleolar osteotomy. B Excellent anatomic and functional result following reconstruction by supramalleolar osteotomy. Reduction of fragments of fibula particularly important in maintaining proper relationships.

Supramalleolar Osteotomy for Pott's Inversion Fracture

In fractures of the external malleolus associated with fracture of the entire lower end of the tibia just above the joint surface and consequent varus deformity, or in those rare cases of varus deformity following a Pott's fracture, the reverse of the foregoing technic is employed.

Technic.—The soft tissues over the lower end of the fibula are incised longitudinally a distance of one inch, and an osteotomy is carried out obliquely through the site of the fracture.

A two-inch longitudinal incision is then made over the medial aspect of the tibia beginning just above the joint line and extending upward. A three-fourths inch osteotome is driven transversely through the tibia one inch above

the joint surface the outer aspect of the leg is placed on a wedge shaped block, and the foot and distal fragments are angulated laterally to correct the varus deformity.

The triangular space created at the site of the osteotomy in the tibia is filled by a cortical graft three eighths to one half inch in diameter set on edge, and with small bone chips. The graft and bone chips are obtained from the upper third of the shaft of the tibia through a separate incision.

After Treatment.—The foot is immobilized in the neutral position. The treatment thereafter is similar to that described previously (p. 529).

Correction of Diastasis of the Tibia and Fibula With or Without Refracture

This is an extensive operation and should be undertaken only in young individuals when the displacement is of long duration and refracture of the internal malleolus and fibula is involved a fusion operation is preferable.

FIG. 287.—A Pott's inversion fracture. B Treated by supramalleolar osteotomy and wedge graft.

Technic.—An anterolateral incision, beginning two inches above the joint line and just medial to the fibula is carried to the level of the head of the astragalus. The extensor tendons are retracted medially and the interosseous ligament exposed. All scar tissue which has formed as a result of rupture of this ligament is completely excised. In order to appose the medial surface of the body of the astragalus and the internal malleolus, scar tissue is likewise removed from this area. The articulation between the external malleolus

and the lateral border of the astragalus usually is normal, as the astragalus follows the fibula. After these obstacles have been removed the tibia and fibula may be brought into normal relations by pressure from the lateral aspect. Should a fracture of the fibula or of the internal malleolus prevent approximation, refracture, as described for Pott's fracture may be required.

Reduction, when accomplished, cannot be maintained without some form of internal fixation (Fig 261). The lateral edge of the incision is therefore retracted outward and posteriorly, exposing the lower extremity of the fibula, and, with a $\frac{3}{16}$ or $\frac{1}{8}$ inch drill, a hole is made through the shaft of the bone, and thence through both cortices of the tibia. Since the fibula lies slightly posterior to the midline of the tibia in the region of the tibiofibular joint, the hole must be angulated anteriorly. The tibiofibular joint is stabilized by the insertion of a screw of appropriate length. As the screw is tightened, the ankle should be maintained in 90 degrees dorsiflexion. Following completion of this procedure, the astragalus should move smoothly and freely in the ankle mortise.

After Treatment.—(See p 529)

Refracture of Trimalleolar (Cotton's) Fracture

Malunion occurs more often in trimalleolar or Cotton's fracture, than in bimalleolar or Pott's fracture. This is explained by the fact that the entire posterior one-third or one-half of the articular surface of the tibia may be displaced. Since the fragment is firmly attached by ligaments to the astragalus and external malleolus, the three move together posteriorly and superiorly as well as laterally.

If malunion of the trimalleolar fracture is discovered within the first four weeks, manual reduction may be attempted, should this fail, the fragments may be replaced by a technic similar to that described for open reduction of fresh Cotton's fractures. When malunion has definitely taken place, however reconstruction operations designed to preserve motion in the ankle are always exceedingly difficult, and frequently impossible. The difficulty depends upon three factors: (1) the size of the posterior fragments, (2) the extent of scar tissue formation, and (3) the degree of osteoporosis of the bone. When the posterior fragment is small and there is practically no posterior displacement of the astragalus, the operative principles described for the treatment of Pott's fracture may be followed.

In typical trimalleolar or Cotton's fracture with malunion of long duration, satisfactory reduction usually is impossible when the posterior fragment includes one-third to one-half the articular surface of the tibia and this fragment and the astragalus are displaced posteriorly. Correction of the valgus deformity and external rotation is no more difficult than in the usual Pott's fracture; the real problem is encountered in freeing the displaced posterior fragment and bringing the astragalus forward to its normal position beneath the articular surface of the tibia. The organization of scar tissue and the contracture of the posterior capsule and tendo achillis hold the astragalus firmly in the position of posterior and upward displacement. Even though the soft tissues and ligaments about the ankle joint are extensively dissected, the usual osteotomies of the malleoli are carried out, and the tendo achillis lengthened, strenuous manual force is necessary to push the astragalus forward.

The combined dissection and force generally is damaging to the already degenerated joint surfaces and leads to traumatic arthritis and impairment of function. Under these circumstances, fusion of the ankle joint is usually preferable to an attempt to preserve ankle motion.

Arthrodesis for Malunited Fracture of the Ankle

Arthrodesis is indicated as a primary procedure in the following types of cases:

1 Pott's fractures with or without deformity, in which the roentgenogram demonstrates definite arthritic changes with roughening or distortion of the joint surface, accompanied by persistent pain and disability.

2 Malunited trimalleolar or Cotton's fractures of long duration with posterior and upward dislocation of the astragalus.

3 Cases wherein during the course of attempted conservative reconstruction, the deformity cannot be completely corrected or such extensive surgery or excessive manipulative force is required that subsequent arthritic changes in the ankle will be inevitable.

4 When the patient is financially unable to take the risk of a reconstruction operation which though correcting deformity and permitting motion, involves the possibility and even probability that pain and disability will persist.

Technic.—(See p. 534 Chapter XV.)

At the time of operation for fusion, pronounced malalignment, if present, should always be corrected by refracture or supramalleolar osteotomy, otherwise consequent foot strain may be severely disabling. This additional procedure does not materially complicate the operation nor prolong the period of recovery.

Correction of Deformities From Injury of the Lower Tibial Epiphysis

Separation of the lower tibial epiphysis may lead to some disturbance of growth even though anatomic apposition is obtained. As time passes, the entire epiphysis may cease growing while the fibular epiphysis continues to grow producing a varus deformity. Or the epiphysis may be so injured that growth will cease on one side, forming a joint line which is at an angle to the normal weight bearing alignment. Surgical interference is postponed as long as possible otherwise the following procedures may have to be repeated from subsequent recurrence of the deformity. In younger children two to three operations may be necessary before full growth is attained. The stapling procedure described by Blount (Ch. XXII) may provide a satisfactory solution to this problem.

For valgus deformity due to cessation of growth of the lateral side of the lower tibial epiphysis, supramalleolar osteotomy one inch proximal to the epiphysis is carried out, as described for a typical malunited Pott's fracture (p. 529). When growth of the medial side of the epiphysis is arrested the oblique line of the ankle joint and varus deformity are corrected by supramalleolar osteotomy as described for Pott's inversion fracture (p. 530). If growth of the entire lower tibial epiphysis is arrested and the fibula continues to grow blockage of the lower fibular epiphysis may be necessary.

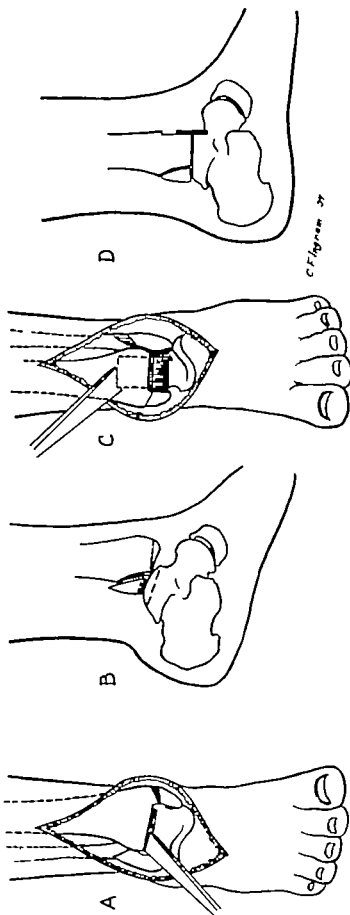

Fig. 311.—Anterior fusion for malunited fractures of ankle. *A* and *B* Exposure through anteromedial incision. Sufficient amount of articular surfaces removed to allow restoration of astragalus to proper weight bearing position beneath tibia. *C* and *D* Gliding graft removed from lower end of tibia, placed across joint, and counter-sunk into niche in astragalus.

FIG. 199.—A, Old Cotton's or trimalleolar fracture of ankle with diastasis of tibia and fibula, irregularity of articular surface of tibia, and slight backward displacement of the foot. Extremely painful on weight bearing. B, After anterior fusion of ankle joint. Patient has developed sufficient compensatory motion in subtarsal and midtarsal joints for an excellent gait without pain.

The younger the child the greater is the likelihood of excessive shortening at maturity. At an appropriate age discrepancies in length of the lower extremities may be corrected by blocking the lower femoral or upper tibial epiphysis of the normal extremity (Chapter XXII)

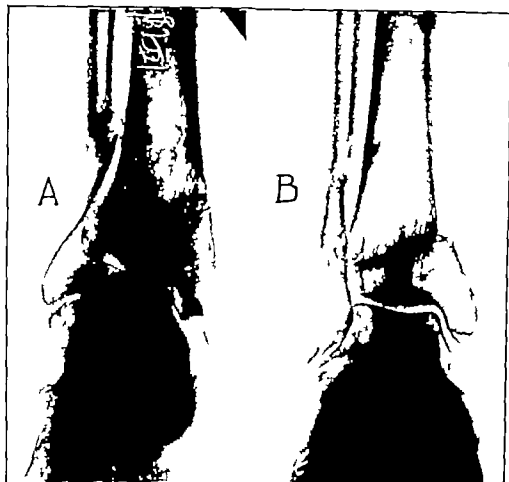

Fig. 330.—A, Old injury of lower tibial epiphysis with fracture of fibula. Valgus position. B, Excellent restoration of weight bearing alignment following supramalleolar osteotomy and reduction of fragments of fibula.

SHAFTS OF THE TIBIA AND FIBULA

Disability arises largely from rotation and lateral and posterior bowing. Often there is an associated equinus deformity of the foot from contracture of the tendo achillis. The length of the extremity is rarely decreased more than one inch in oblique or spiral fractures this amount of shortening is not sufficient to warrant refracture provided the fragments are in satisfactory alignment. The angulation usually may be corrected by simple osteotomy. Before operation, the nature and contour of the malunited fracture is examined and the line of osteotomy determined to insure the most perfect correction.

At best, satisfactory alignment is difficult to maintain. Some means of internal fixation such as a metallic plate, or preferably an onlay bone graft, should be employed the latter is particularly applicable to fractures of the middle and lower third of the tibia wherein nonunion or slow union is common.

Technic.—A longitudinal incision one inch in length is made over the crest of the bow on the inner or anterior aspect of the tibia and carried through the

periosteum. A three-fourths inch osteotome is inserted to the bone, then turned to a right angle with the shaft, or to the proper angle for severance of the bone, and driven with a mallet through three-fourths of the shaft. The remainder of the shaft is refractured by manual force. The fibula may now be easily fractured in a similar manner. The fragments of the tibia are next angulated and rotated into proper relationship. Even at the expense of shortening the ends of the fragment should be dressed so as to provide a maximum degree of contact. Prior to the application of internal fixation, the ends of the fragments should be impacted and this status maintained until fixation is secured. Minimum contact at the osteotomy site incident to defects from comminution or absorption is an indication for a bone-graft procedure in preference to metallic fixation, regardless of the location of the fracture in the shaft.

After Treatment.—Postoperative care is similar to that employed following open reduction of fresh fractures, although a more prolonged period of immobilization and support may be necessary.

CONDYLES OF THE TIBIA

A change in the relation of the weight bearing surface following fractures of the condyles of the tibia, with moderate or severe displacement, gives rise to an increase of the articular space, with relaxation of the ligaments of the knee on the affected side, and a valgus or varus weight bearing alignment, frequently with some degree of rotation. If malalignment is of a material degree and is not corrected traumatic arthritis with extreme disability will follow.

The procedure of choice varies according to the type of fracture and the exact source of the associated disability. Preoperatively, the degree of lateral stability would apparently indicate a ligamentous repair, after correction of the bony deformity; however the joint is usually stable.

Since the disability of malunion may arise chiefly from axial malalignment, disturbance of the weight-bearing surfaces of the tibia is often unnecessary. A transverse subcondylar osteotomy combined with the insertion of a graft is employed. This is particularly appropriate if the patient is middle aged, the malunion of long standing and the lateral displacement not pronounced. In other cases, an oblique osteotomy in line with the fracture is necessary. The depressed condyle is elevated and fixed in place by screws, the defect being filled by bone grafts. This procedure is applicable to young individuals with a relatively recent fracture.

In some cases deformity of the condyle and degeneration of the articular cartilage are so severe that reconstruction is impractical. If the bone is of sufficiently good quality the contour of the bony surface is satisfactory, and the other prerequisites can be met, an arthroplasty may be performed. Otherwise arthrodesis will provide a painless, stable knee.

Subcondylar Osteotomy and Wedge Graft.—An incision is made over the anterolateral aspect of the knee, beginning one inch above the joint, and extending distally parallel with the shaft for three inches. By an inverted L-shaped incision along the lateral condyle and crest of the tibia, the origin of the extensor muscles is detached, and the muscles are dissected from the bone subperiosteally. The bone is completely severed by transverse osteotomy at a point immediately distal to the tibial tubercle. A broad osteotome being used as a lever the entire upper fragment is tilted upward and the shaft angulated medially thus largely



FIG. 331.—A, Depressed fracture of medial condyle of tibia, with slight valgus deformity and instability of the knee. B, Seven years postoperatively patient has excellent functional result. C, Immediately after elevation

restoring the normal transverse plane of the tibial condyle and a normal alignment of the extremity as a whole. Elevation of only the depressed fragment produces a refracture through the articular surface. This fragment may be difficult to hold in its proper articular relationship. Further attempts to pry the segment into position usually lead only to crushing of the fragment, rather than to correction of the deformity. The wedge-shaped or cuneiform space at the site of the osteotomy is filled with bone grafts.

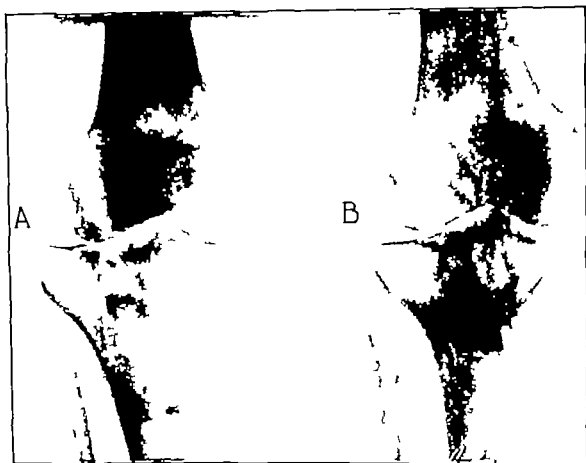

Fig. 292.—A, Old displaced and rotated fracture of medial condyle of tibia, with lateral displacement of tibia on femur. Varus deformity of knee and extreme instability. B, No attempt made to restore proper relationship of articular surfaces treated by transverse subcondylar osteotomy and insertion of wedge grafts. Excellent weight bearing alignment restored.

Through an anterior incision three inches in length and two inches below the first incision the shaft of the tibia is exposed and a free cortical transplant of the proper dimensions to serve as a wedge (usually three-fourths inch in width and approximately one and one half inches in length) is removed with the endosteum intact. The graft is set on edge and by means of an inlay, is driven tightly into the space beneath the condyle. Cancellous bone from the opening in the tibia, together with a few shavings from the surface of the tibia, is inserted about the graft. There should be no undue lateral motion after operation. Corticocancellous grafts consisting of the full thickness of the ilium provide more stability at the osteotomy site though removal of the grafts add slightly to the magnitude and length of the procedure. Prior to closure, roentgenograms should be made to demonstrate whether the normal plane of the joint surfaces has been restored.

A similar type of procedure may be used for malunited fractures of the medial condyle.

After Treatment.—The knee is held in extension and immobilized in a cast which extends from the toes to the groin. At the end of four weeks, a second roentgenogram is made although the cast is not removed unless there is considerable space between the cast and limb. In the latter event, a second snugly fitting cast is applied. Union should be perfectly solid after eight weeks; no direct weight bearing should be allowed, however, as the depression may easily recur. A Thomas caliper brace is therefore applied, with a drop ring catch at the knee to permit motion on sitting. Active and passive motion and physical therapy are instituted and walking is permitted with crutches, practically all the weight being borne by the crutches and the Thomas ring.



Fig 392.—A. Old comminuted, inverted Y fracture of condyles of tibia. B. Satisfactory weight-bearing alignment restored by osteotomy below the condyles and insertion of tibial wedge graft.

At the end of one month the patient is allowed to resume weight-bearing gradually and after an additional four weeks, or the sixteenth week following operation, to discard the crutches. Five months postoperatively the brace also may be discarded or if advisable, the Thomas ring may be removed and full motion permitted at the knee while the brace is retained for another month. During this time active movements are gradually increased to develop the musculature of the thigh and leg. In comparatively young or robust individuals, the roentgenogram and clinical examination may demonstrate a more rapid consolidation, and the after treatment may be adjusted accordingly. In some cases the brace may be removed at the end of four months. One should



A

B

C

FIG. 291.—A Malunited fracture of external condyle of tibia, eighteen months after treatment of injury elsewhere, by conservative measures. Patient had a fairly stable knee with minimum pain. B Itel injury of the knee exacerbated arthritic changes. Eight years after original injury disability is severe. C Eight months after arthrodesis valgus position has been corrected, union is solid and weight bearing is painless.

bear in mind the possibility of recurrence of the depression however and prevent weight-bearing and undue strain until fusion of the grafted area is solid.

The results of this operation are most satisfactory function being materially improved, and lateral instability being as a rule, corrected.

Refraction and Internal Fixation.—The operative field is exposed as described above, although the incision must extend proximally for a sufficient distance to expose the knee joint. The external semilunar cartilage is examined and, if fractured or displaced, the anterior two-thirds or the entire cartilage is excised. All scar tissue is dissected from between the tibia and the condylar fragment, and their surfaces are denuded. The fragment is next refractured at its base, the osteotome being passed from without in an upward and medial direction. The soft tissue attachments should be severed only at the line of fracture or as necessary to mobilize the fragment. A Knowles pin is drilled into the fragment and used as a lever to accomplish reduction. Another pin of appropriate size is next drilled into the fragment, across the fracture site and into the opposite tibial condyle. The first Knowles pin is then drilled across the fracture site to maintain efficient fixation. Any residual defects are eradicated with cancellous bone. Since there is some loss of bone substance in this type of fracture, perfect apposition and contour cannot be restored.

After Treatment.—With the knee extended, a plaster cast is applied from the toes to the groin. After four weeks the cast is removed the extremity is placed in a modified Thomas hinge splint and exercises are instituted by the patient with the aid of overhead pulleys. At this time, also walking is permitted with crutches, the limb being supported by a Thomas caliper brace. If consolidation of the bone is adequate at twelve weeks postoperatively the crutches may be discarded. The Thomas ring is removed at the end of the sixteenth week and walking with free motion in the knee is allowed.

Inverted Y Fractures of the Condyles of the Tibia

Malunioned fractures of both condyles, or malunioned Y fractures, are approached on both sides and corrected by the method described for malunion as described above. Fixation may be secured either by Knowles pins, or by a Webb bolt, according to the technic followed in fresh Y fractures of the condyles. The operation is extensive and usually should be employed only as a preliminary measure, to restore contour for a future arthroplasty. Rarely can a practical degree of function be expected unless correction is made within a few months after injury even then, osteoporosis may make replacement of the fragments difficult. In an elderly individual, fusion of the knee is far more satisfactory. In selected cases subcondylar osteotomy (p 537) with restoration of weight-bearing alignment may be sufficient.

DEFORMITIES FROM INJURY OF THE UPPER TIBIAL EPIPHYSIS

Deformities secondary to traumatic injuries of the upper tibial epiphysis are less common than those of the ankle or lower femoral epiphysis.

Correction of Genu Recurvatum

Genu recurvatum from an anterior tilt of the tibial plateau or depression of the entire anterior half of the articular surface of the tibia is seldom primarily induced by trauma. Usually the deformity follows operative inter

ference with the anterior half of the upper tibial epiphysis during removal of a graft. The posterior half of the epiphysis continues to grow, while the anterior half is fused producing an anterior tilt to the tibial plateau which is demonstrable in the roentgenogram. Clinically a genu recurvatum of some degree develops as abnormal growth ensues. We have observed three cases wherein this occurred. In one case, that of a boy thirteen years of age the anterior tilt followed removal of a graft from the upper portion of the tibia. Although the graft was well below the epiphyseal line, the epiphysis was apparently injured when a curette was employed to remove cancellous bone from the condyles of the tibia. In the second case, the deformity followed an operative arrest of epiphyseal growth wherein only the anterior half of the epiphysis was blocked. In another case the deformity was apparently the result of a fracture involving the epiphysis. More commonly, this deformity is secondary to poliomyelitis.

Brett, in 1935 independently described a technic for correction of genu recurvatum caused by anterior tilting of the articular surface of the tibia. His technic was similar to that described by Lexer in 1931.

Technic (Brett)—A transverse curved skin incision is begun just above the inner condyle of the tibia, crossed over the patellar tendon just above the tibial tuberosity and terminated on the outer condyle. The flap of skin is dissected upward and an incision is made on each side of the patellar tendon to allow exposure of the tibia immediately behind the tendon. (Sutherland and Howe have used an approach which provides excellent exposure for anteroposterior osteotomies through the metaphyseal region of the upper end of the tibia. The incision begins in the midline over the knee and extends beyond the tibial tubercle. The patellar tendon is then reflected from the tibial tubercle together with a substantial V section of bone. The V cut is extended proximally through the capsule of the knee joint on each side of the patellar tendon and patella. By turning this flap proximally the entire anterior surface of the tibia is exposed for osteotomy. After the operation is complete, the tibial tubercle is replaced, and fixed by metal nails or screws.) With a thin osteotome an osteotomy of the tibia is carried out just below the attachment of the capsule, the cortex being left intact posteriorly. The anterior surface of the tibia is then elevated, the posterior cortical surface acting as a hinge. A sufficient number of bone chips are placed in the gap to maintain the corrected position.

After Treatment.—A cast is applied from the groin to the toes, maintaining the knee in extension. Physical therapy is begun six weeks after operation.

Campbell has employed a procedure similar in principle to that of Brett. The osteotomy is carried out at a lower level and includes the entire thickness of the bone. Wedge-shaped cortical grafts maintain the corrected position. Irwin has described a somewhat similar procedure.

Technic (Campbell)—A three-inch longitudinal incision is made along the patellar tendon and over the tibia. After subperiosteal exposure an osteotome is driven completely through the bone just below the level of the tibial tubercle. The proximal fragment is then elevated to correct the anterior tilt of the tibial plateau. This creates a wedge-shaped space at the osteotomy site, with its base anteriorly. To maintain this position, two wedge-shaped grafts are removed from the anterior surface of the same tibia through a separate incision. Two longitudinal slots are cut in the anterior portion of each frac-

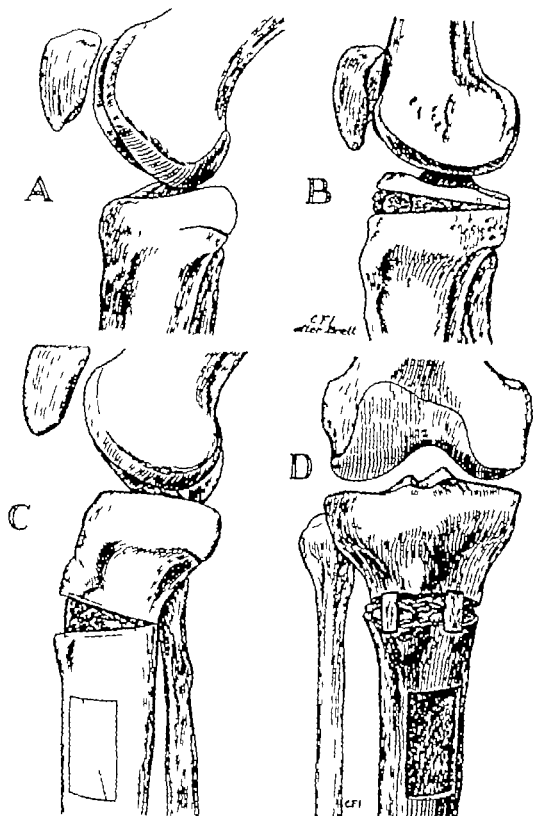

Fig. 392.—Operations for correction of genu recurvatum from arrested growth of anterior half of upper tibial epiphysis. *A* Articular surface of tibia slants forward as a result of continued growth of posterior half of epiphysis. *B* Osteotomy just below articular surface and elevation of surface fragment to normal articular plane position maintained by multiple small grafts of cancellous bone. (Redrawn from Brett, A. L. *J. Bone & Joint Surg.* 17: 934, 1935.) *C* and *D* Subcondylar osteotomy and elevation of condyles, restoring articular surface of tibia to proper relationship with femur. Position maintained by wedge-shaped tibial grafts inserted in slots intervening space filled with cancellous bone (modification of Brett procedure).

tured surface, one on the medial and one on the lateral aspect for the purpose of holding the grafts in situ. The grafts are then inserted on edge into these slots, and the surrounding space is filled with bone chips. Roentgenograms should be made before closure to determine whether correction is complete.

After Treatment.—The leg is immobilized in a cast from groin to toes, fixing the knee in an angle of 135 degrees' flexion and the cast is partially bivalved to allow for postoperative swelling. Three weeks after operation, a new, snugly fitting cast of the same dimensions is applied the knee being held in slightly less flexion. Six weeks later walking is permitted with the support of a leather lacer brace extending from the groin to the ankle. Physical therapy and exercise are instituted after one month. At this time, also the leather is removed from about the knee and active use of the knee is permitted. The brace usually is discarded at the end of another month.

Technic (Irwin) —(See Chapter XXII)

Fig. 226.—A. Genu recurvatum deformity following removal of bone graft from tibia, epiphysis probably injured with curette during process of removing cancellous bone from condyles. B. Stable knee, with no hyperextension and full range of flexion, following procedure illustrated in Fig. 225 C and D.

PATELLA

Malunited fractures of the patella produce essentially the same symptoms as an advanced chondromalacia. The degree of disability is proportionate to the amount of mechanical incongruity of the articular surface of the patella, and the scarring and marring of the contiguous surface of the femur. Even in relatively recent cases, refracture and realignment, or partial excision is not the proper treatment. Patellectomy (Ch XIII) is the procedure of choice.

CONDYLES OF THE FEMUR

Malunion of the condyles of the femur as of the tibia distorts the anatomic contour of the articular surface of the knee. Frequently the disability

is much more severe than that incident to malunited fractures of the condyles of the tibia. In fractures of the external condyle, the knee is fixed in external rotation, flexion and valgus, whereas in fractures of the internal condyle, the deformity is internal rotation, flexion and varus.

Malunion of Lateral Condyle of the Femur

Technic.—The joint is approached through a lateral incision, beginning four inches above the knee and extending downward to one inch below and slightly anterior to the head of the fibula. The iliotibial band is incised and the peroneal nerve, which passes over the head of the fibula, is avoided. The vastus lateralis muscle is incised and retracted anteriorly exposing the line of fracture. The capsule and synovial membrane are opened for visualization of the interior of the joint, that the accuracy of reduction may be determined



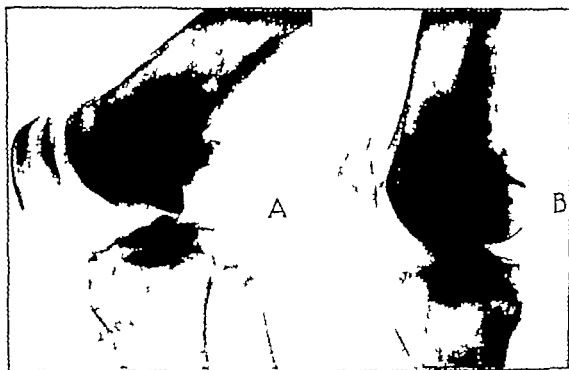

Fig. 397.—A Old malunited fracture of posterior half of lateral condyle of femur. B After osteotomy and fixation of fragment with two stainless steel nails.

by inspection. With an osteotome, the bone is refractured as near the line of union as possible, the popliteal vessels being carefully protected. The condyle is then grasped with bone-holding forceps and returned to its normal position and two Knowles pins are driven through the fragment into the internal condyle, crossing at an angle of 30 degrees. The pins should protrude through the opposite cortex. Two-view roentgenograms are made to verify the position of the pins and the fragment.

In fractures of the posterior portion of the lateral condyle the same lateral incision may be utilized although dissection is carried posteriorly. The biceps tendon and peroneal nerve are exposed and retracted outward and backward. The posterolateral portion of the capsule is incised, exposing the malunited fragment of the condyle. The fragment, which is always displaced proximally may usually be refractured from above downward. After all fibrous adhesions



Fig. 399.—A Old injury to lower femoral epiphysis, extreme valgus deformity from cessation of growth of outer half of epiphysis. B and C Excellent weight-bearing alignment restored by supracondylar osteotomy. Defect on internal table of osteotomy filled with cancellous bone from tibia and wedge cortical graft.

are freed, the fragment is brought into place with a towel clip and securely fixed with two nails driven in an anterior and medial direction a special inlay (Fig 68) facilitates the placing of the nails in the deep surfaces. If the fragment is properly reduced there will be no deformity or flexion contracture of the knee.

After Treatment.—A plaster cast is applied from the toes to just above the crest of the ilium holding the knee in extension. At the end of two weeks the cast is bivalved and active and passive movements and physical therapy are instituted if fixation is firm, exercises may be carried out with overhead pulleys. Four weeks after operation the extremity is placed in a walking caliper brace with a drop ring catch at the knee, to allow motion on sitting but hold the joint in extension on walking. An elevated shoe is fitted on the unaffected side and walking with the aid of crutches is permitted. Weight bearing should not be allowed until union is solid which usually requires eight weeks or more. Free motion of the knee joint in the brace is begun at ten or twelve weeks postoperatively although the brace should not be removed until the end of the sixteenth week or longer. Partial recurrence of the displacement is likely unless every precaution is taken.

Malunion of Medial Condyle of the Femur

Correction of malunited fractures of the internal condyle may be effected by the same procedures required for the external condyle. The exposure of this region is described on page 175.

Malunion of Lateral and Medial Condyles

Malunited fractures of both condyles with pronounced displacement are seldom corrected by open reduction as described above, unless the malunion is of relatively short duration and the patient is young. When varus or valgus deformity is present transverse osteotomies should be carried out for realignment. If the contour of the articulation is irregular impairing function and causing symptoms, an arthroplasty or fusion may be advisable (Chapters XVII and XV).

SHAFT OF THE FEMUR

Malunited fractures of the shaft of the femur are observed with comparative frequency. Operative correction is necessary in three types: (1) those wherein the fragments are apposed though associated with extreme lateral and anterior bowing; (2) those wherein the fragments overlap more than two inches yet are in excellent anatomic alignment; and (3) those wherein the fragments are excessively overlapped and are bowed laterally and anteriorly. If the malunion is of short duration union may be broken up manually and skeletal traction instituted to correct the shortening and malposition.

The question frequently arises during operations for malunited fractures of the shaft of the femur as to whether some form of internal fixation should be applied. When, in order to secure apposition, the periosteum is widely stripped from the bones circulation to the denuded area is definitely impaired and union is delayed. In this event, the onlay bone graft, as described for ununited fractures, is an excellent supplementary procedure, not only providing complete internal fixation but promoting osteogenesis. Removal of the graft of course, adds to an already extensive operation. For fractures of the



FIG. 399.—A Malunited fracture of femur with little shortening but severe anterior and lateral bowing. B Alignment restored by osteotomy and replacement of fragment.

upper third of the femur, particularly in the subtrochanteric region, the appliances utilized in fixation of intertrochanteric fractures are applicable. If indicated, the metallic fixation may be supplemented by osteogenic procedures. We have had no experience with the use of intramedullary pins in malunited fractures of the femur in certain selected instances, their use may be warranted.

Although no large vessels are encountered in this region a tourniquet is always employed and left in situ until the wound is closed and a compression bandage applied. Use of the tourniquet greatly expedites the procedure and reduces shock from hemorrhage by maintaining a dry operative field.

The roentgenogram may distinctly reveal the line of fracture, yet at operation the ends of the fragments may be found so covered with callus that, even with extensive stripping of soft tissues, the line is recognized with difficulty. To aid in identifying the fracture line, as well as in securing proper alignment of the contemplated osteotomy a Kirschner wire or a small pin may be inserted into the femur in the estimated line of fracture and the relative position of the pin and fracture site checked by roentgenograms. As an alternative, the thickened portion of the bone may be severed by a long oblique osteotomy, thus providing maximum apposition of the fragments after length has been regained.

To prevent comminution, the line of union between the fragments should be outlined with a drill. If the holes are close together, union may be broken up with ease by severance of the intervening bone with a small chisel.

All operations for malunited fractures of the femur in adults should be performed with the patient on a fracture table. The affected extremity should be draped into the sterile field, the foot piece covered with sterile drapes, and the foot of the affected side tied to the stirrup. By this procedure, the services of one assistant are eliminated, trauma to the extremity is minimized, and a means of fixed traction established. If a wide range of manipulation or motion becomes necessary the foot may be released from the stirrup without fear of contamination.

Malunion With Angulation

In malunited fractures of the shaft of the femur with end-to-end engagement, the angulation and rotation are often induced by weight bearing before consolidation is complete. If the patient is an adult and the fracture has been present no longer than eight weeks, manual force followed by skeletal traction may suffice to restore normal alignment. A few malunited fractures may be thus corrected as late as three months after injury. The patient should be prepared for operation, and if forcible measures fail, open reduction should be carried out immediately. When the fracture is observed after malunion is fully established, operation is the only recourse.

Technic.—Exposure is accomplished through an appropriate anterolateral or lateral incision (p. 173). The periosteum is incised longitudinally for a distance of three or four inches at the crest of the deformity. With a No. 19 motor drill, several holes are now made transversely through the bone. Since the femur is often exceedingly dense, this procedure saves time, avoids shock of the patient, and much effort on the part of the operator, in addition a direct transverse osteotomy is assured. The bone is completely severed in the plane of the holes, an osteotome being used to form a broad even surface of maximum impingement. The fragments may be notched by a motor saw to secure more

definite interlocking although this results in some shortening of the limb, increases operating time and usually is unnecessary. The deformity is then corrected by manual force.

In the majority of cases particularly in fractures of the upper half of the femur, reduction may be unstable and maintenance of the end-to-end engagement and proper alignment doubtful. If the bone is of good quality, metallic fixation alone may be sufficient. A strong six-hole plate which extends well proximal and distal to the fracture site is applied, one should be sure that the screws adequately engage the opposite cortex. If the bone is sclerotic, this procedure may be augmented by the use of cancellous bone grafts laid parallel and opposite to the plate. These grafts are not transfixed to the shaft of the femur but lie loosely in the periosteal envelope.

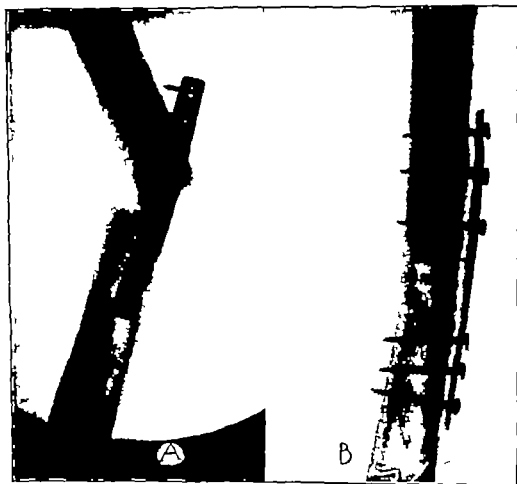

FIG. 408.—A, Malunion of shaft of femur. Fixation with Vitallium plate elsewhere; apparently screws were too short and holes for insertion of screws too large, with consequent loss of fixation. B, Anatomic reduction, fixation and osteogenesis by onlay tibial graft held in place by six Vitallium screws.

If the soft tissue parts are under excessive tension the ends of the fragments may be resected provided the total shortening of the extremity does not exceed one inch in this manner the correction is completed at one procedure. Or as a less desirable alternative anatomic alignment is not attempted at this time, being restored gradually by means of skeletal traction.

After Treatment.—With the hip and knee in 150 degrees flexion and the hip in 160 degrees' abduction a plaster cast is applied from the nipple line to the knee on the unaffected side and to the toes on the affected side.

At the end of the fourth or fifth week in adults, and the third week in children, the cast is removed and the exact contour and alignment determined by examination and the roentgenogram. Because of the atrophy of the soft tissues a more closely fitting cast is applied to insure better fixation. At the end of eight weeks the cast is removed. If union is solid, the extremity is placed in a Thomas walking caliper brace with a tight leather corset around the thigh, and a joint at the knee for motion on sitting and fixation on walking. The brace should be worn for a period of two to three months. Should union not be firm a walking cast is applied from the toes to just above the crest of the ilium or in obese individuals, to the chest.

Malunion With Excessive Overlapping in Good Alignment

Experience is required to distinguish between those fractures united in satisfactory alignment wherein surgery should and should not be employed. In general, however the following principles may be loosely applied. In young

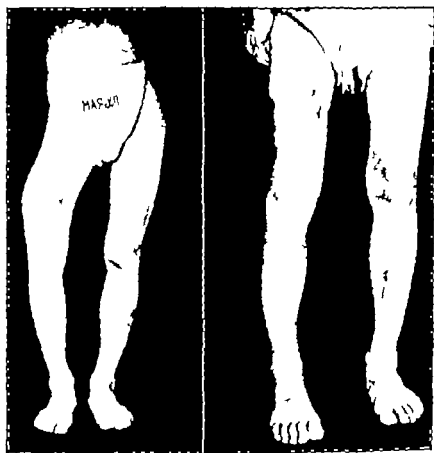

Fig. 46L.—Before and after osteotomy for extreme malunion of lower third of femur

children the stimulus of trauma may produce an overgrowth which will overcome one-half to three-fourths inch of shortening. Ordinarily this takes place within six to nine months after the fracture thereafter little or no improvement of the discrepancy in length of the extremities may be anticipated. The procedure is more often indicated in young adults when the length of the leg is diminished more than one and one-half inches. The operation is a formidable one and union may be delayed prolonging convalescence. Further there is a



FIG. 492.—A. Malunion of fracture of femur with wide overlapping of fragments. B. Replacement of fragments in satisfactory position following breaking up of malunion and resection of small amount of bone from each fragment. Three-fourths inch shortening with completion of procedure at one operation and end to-end engagement of fragments preferable to long period of hospitalization following osteotomy and use of skeletal traction, with possibility of delayed union or nonunion.

possibility of permanent impairment of function in the knee. If osteoporosis is extensive, weight bearing should be practiced prior to operation until the osseous structure has been partially restored and pain and swelling have disappeared. The prospect of success is excellent if the patient is willing and able to cooperate for a sufficient length of time.

In elderly individuals, because of the danger of surgical shock or ultimate nonunion, operation is not justifiable if union is solid rather the shortening should be compensated for by an elevation of the shoe.

The technic is essentially identical to that described below.

Malunion With Excessive Overlapping and Bowing or Rotation

In malunited fractures of the shaft of the femur of this type angulation and overlapping may be so extreme that growth cannot compensate for the severe deformity even in children under ten years of age. In this event, operation is always warranted, provided the patient is a good surgical risk. There are many cases, however wherein one might be justified in undertaking surgical correction of a deformity of only moderate degree. Here also discrimination is necessary. As a rule a procedure of such magnitude is advisable only in young adults with excessive angulation and more than one and one half inches shortening.

If the fracture is of relatively recent origin, manual refracture may be possible, length and alignment being restored by skeletal traction. If union does not take place, a bone-graft procedure is carried out.

For the more severe deformities of long standing a two-stage operation may be necessary. At the first stage, union is broken up in an oblique plane by osteotomy thereafter, length is restored by skeletal traction. Finally, union in good position and alignment is secured by a bone-grafting procedure.

Technic—The fracture site is exposed by an appropriate lateral, or an terolateral incision (p. 173). The line of fracture must be carefully inspected and compared with the roentgenogram that the osteotomy may be placed as near the original site as possible. Usually, the upper fragment is lateral and anterior to the lower and may be readily visualized if the malunion is of not more than six months' to one year's duration. The periosteum is incised and stripped from the lateral surface of the upper fragment. With a No. 19 drill union between the fragments is outlined, thus avoiding the possibility of producing a new fracture at an undesirable site. Or if union is firmly organized, a Z-shaped or oblique osteotomy may be performed, without regard to the line of fracture. In either event, holes are made, preferably with a motor drill, as this permits more effective and rapid execution. The bone is often so dense that the use of the hand drill is not only time consuming but is extremely fatiguing. One should proceed cautiously in order to prevent injury to important nerves and vessels on the medial side of the bone. An osteotome one-half inch in width is used to connect the holes and complete the separation of the fragments.

One-fourth to one half inch of bone is next resected from each fragment with a hand saw. There are several reasons for this procedure. (1) usually the ends of the fragments are sclerotic and must be excised to comparatively normal bone. (2) the surface thus formed permits a more stable and accurate

apposition (3) if malunion is of long duration, excision of the ends makes apposition less difficult and buckling or recurrence of the deformity less likely, and (4) if the fragments are approximated under tension, the bones will undergo atrophy from pressure necrosis.

In the less severe deformities, approximation and firm interlocking of the fragments may be possible. Even at the expense of one-inch shortening the reduction should be completed at one operation if feasible. Fixation and osteogenesis are provided by metallic plates and grafts (pp. 374, 610).

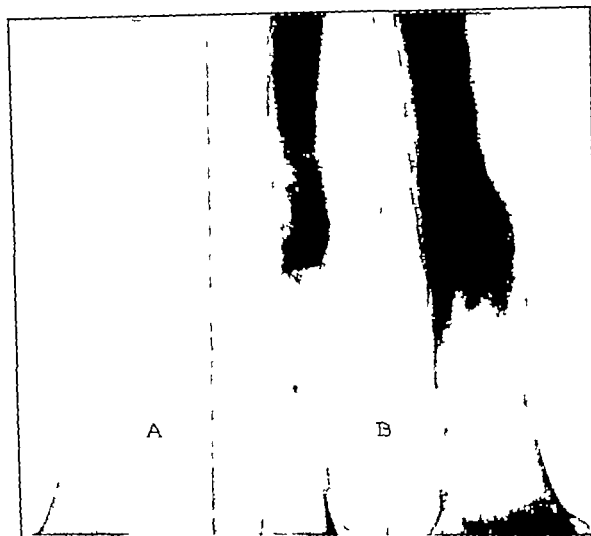

Fig. 403.—A. Malunion of fracture of femur with wide overlapping of fragments. End-to-end apposition secured following osteotomy and resection of sclerotic portion of ends of fragments. Fixation by onlay bone graft. B. Sixteen months postoperatively.

In some cases reduction may be impossible without an undesirable degree of stripping of the soft tissues and wide resection of the ends of the fragments. After severance of the union, a Kirschner wire is inserted through the condyles of the tibia or femur, depending upon the location of the fracture, and fifteen to thirty pounds of skeletal traction applied. Thus, the normal length of the limb may be almost completely restored. Care should be taken not to distract the fragments, as this will lead to nonunion. If a satisfactory reduction is obtained by skeletal traction, a cast may be applied and after treatment carried out as described previously (p. 551) or an onlay bone-graft operation may be

undertaken in adults, not only to effect a more adequate reduction, but to promote osteogenesis and insure a relatively rapid union.

After Treatment.—See p. 645

These measures are uniformly successful in children. In a large majority of cases, young adults also obtain gratifying results, although there may be some limitation of motion in the knee because of the necessarily prolonged immobilization. Nonunion ordinarily does not occur in children, but is the most serious consideration in adults; the danger of nonunion is reduced however, if the precautions just described above are observed.

UPPER THIRD OF THE FEMUR

As the upper fragment is relatively short, frequently tension of the psoas and iliacus muscles, and the abductor muscles of the hip joint causes extreme anterior displacement and outward bowing. Unless one is cognizant of this fact and takes precautionary measures, recurrence of the malunion after correction is inevitable.

Technic.—The lateral incision (p. 179) begins just above the greater trochanter and passes downward over the center of the trochanter to below the level of the fracture. The line of fracture is then covered, as described for malunited fractures of the shaft of the femur. If the upper fragment cannot be adducted into proper alignment, the attachment of the abductor muscles to the greater trochanter may be separated with a scalpel or an osteotome.

When angulated, the fragments are merely realigned. In the presence of displacement and overlapping, apposition and length are secured by manual reduction and traction. Maintenance of reduction at this stage is considerably facilitated if the feet are tied in the stirrups of a fracture table. For fractures within two inches of the lesser trochanter the appliances applicable to intertrochanteric fractures may be utilized, particularly the Blount blade plate. For fractures at the junction of the middle and upper thirds, an ordinary plate of a size and length comparable to the size of the bone, perhaps supplemented by bone grafts is appropriate.

If the soft tissues are so severely contracted that reduction cannot be accomplished the wound should be closed and length restored by skeletal traction.

After Treatment.—Immobilization is effected by means of a long spica cast, the knee and hip being held in 150 degrees flexion. For subtrochanteric fractures, internal fixation may be sufficiently strong to obviate the necessity for a cast. For other fractures, the cast should be maintained for a period of eight weeks. If union is not solid at the end of that time, the extremity may be brought gently toward the neutral position and further immobilized in a spica cast. As a rule, union is sufficiently solid to permit walking with crutches twelve to fourteen weeks postoperatively. All support may usually be discarded at the end of four or five months.

MALUNITED TROCHANTERIC FRACTURES OF THE FEMUR

Malunited fractures in the region of the trochanters may be divided, for the purpose of description into the following types: (1) those with external or internal rotation, *coxa vara*, and shortening of approximately one inch, (2)

those with external or internal rotation severe coxa vara, and decrease in length of two or more inches and (3) malunion of the lesser trochanter

In the presence of external or internal rotation coxa vara and shortening of one inch no attempt is made to reduce the shortening other than by angulation at the osteotomy site. The rotation and coxa vara deformity are corrected by subtrochanteric osteotomy.

Subtrochanteric Osteotomy for Coxa Vara and Rotation Deformity

The technic of this procedure, which is applicable to many conditions, is described in the chapter on Ankylosis and Deformity. A variation of the routine technic is described under Compensatory Trochanteric Osteotomy for Malunited Slipped Upper Femoral Epiphysis (Chapter VIII).

Intertrochanteric Osteotomy for Coxa Vara, Rotation and Shortening

The majority of patients with malunited trochanteric fractures are elderly individuals. In many of these, the disability had best be accepted without recourse to surgery. Even in the better risk patients, no attempt should be made to regain length; instead the procedure should be limited to correction of only the coxa vara and rotational deformity.

In trochanteric fractures united in external or internal rotation with severe coxa vara deformity and a decrease in length of two or more inches, correction can often be accomplished only by a two stage operation and the use of skeletal traction. If the rotation is extreme and an attempt is made to correct the rotation as well as the coxa vara deformity and the decrease in length at the same time, there will be relatively little apposition of the osseous surfaces and union may be delayed indefinitely. The first procedure should consist of correction of the shortening and coxa vara without regard to the rotation; at a second operation the rotation may be corrected by supracondylar osteotomy. A two-stage procedure of such magnitude, obviously is applicable only to young adults or to children. The correction of this type of malunion is a most difficult problem and calls for much endurance and fortitude on the part of both patient and surgeon.

Technic.—Beginning one inch above the upper extremity of the greater trochanter a lateral longitudinal incision is extended down over the shaft of the femur a distance of three or four inches. A curved lateral (Watson-Jones) incision also provides excellent exposure.

The trochanteric attachments of the gluteus medius and maximus muscles are severed and retracted, and the shaft of the femur exposed for two inches below the trochanter. An osteotome is now inserted into the upper portion of the trochanter at an angle of 30 degrees to the shaft and driven distally and medially producing an oblique fracture three or four inches in length, which either follows the line of the fracture or simulates the line of a peritrochanteric fracture. In some cases, after considerable dissection about the greater trochanter and possibly subcutaneous tenotomy of the adductor tendons, it may be possible to realign the fragments in relatively satisfactory position, and insert internal fixation as for trochanteric fractures. Thus, the procedure is completed at one operation. Otherwise, a Kirschner wire is inserted into the lower end of the femur.

After Treatment.—A well padded plaster cast is applied from the nipple line to the ankle on the affected side and to the knee on the normal side, the knee and hip being held in 150 degrees flexion. After three days, the portion of the cast from the ankle to just above the Kirschner wire is bivalved and the anterior half removed. Traction, beginning with fifteen pounds of weight and gradually increasing to thirty pounds, is maintained until the maximum length of the extremity has been restored and the coxa vara deformity corrected. Thereafter approximately fifteen pounds of traction should be continued for a period of three or four weeks. From one to one and one-half inches' increase in length may generally be secured by this method.

At the end of three to four weeks a second plaster cast is applied from the nipple line to the toes on the affected side and to the knee on the normal side. No attempt is made to correct rotation. This cast is removed at the end of the eighth week if union is not sufficiently stable at that time, the extremity is placed in another cast. If union is adequate, a Thomas caliper brace with a drop ring joint to allow motion at the knee on sitting is fitted and active and passive motion with physical therapy are begun. The brace is discarded after three months.

When consolidation is complete and active motion of the knee ranges from extension to 130 degrees' flexion, the rotation is corrected by a supracondylar rotation osteotomy at the knee (Ch. XVI). The limb is then held in a cast from the toes to the crest of the ilium for a period of three to four weeks. The treatment thereafter is identical with that described previously.

MALUNION OF CERVICOTROCHANTERIC FRACTURES OF THE FEMUR IN CHILDREN AND ADULTS

This is a fracture at the junction of the trochanter and neck of the femur. In children, fractures of the neck of the femur occur most often in this location, and are not unusual in adults. On the posterior aspect, the fracture is always extracapsular as the posterior portion of the capsule of the hip joint does not invest the extreme outer third of the neck. On the anterior aspect the fracture line may be just external to the capsule, or may extend within the capsule for a short distance. Unless properly treated, malunion is inevitable and results in a coxa vara of 90 degrees with external rotation of the distal fragment and approximately two inches loss of length. In children shortening may be slight when union first takes place but increases with growth, and may ultimately reach three inches even though the epiphyses are not involved. This decrease apparently is caused by the partial disability of the extremity which results in deficient stimulation of the epiphyses from normal stress and pressure. Correction of this deformity is notably difficult to maintain in children. In young adults the prospect of securing normal alignment and function is much more favorable. In elderly patients subtrochanteric osteotomy (Ch. XVI) alone is employed for correction of the deformity. Although only a relative increase in length is obtained by this means, function is materially improved.

Technic.—The fracture site, the trochanters, and the proximal two inches of the shaft of the femur are exposed through a curved lateral incision between the tensor fasciae femoris and gluteus medius muscles (p. 150). Because of

the internal rotation the fractured surface of the trochanter faces anteromedially thus, a wedge-shaped space with its base anteriorly is formed between the fragments. This space is ordinarily filled with fibrous tissue.

The fibrous tissue between the fragments is excised down to normal bone and the posterior osseous union is severed with an osteotome. Apposition of the surfaces and correction of the deformity is secured by abduction and rotation of the distal fragment internally while a maximum amount of traction is applied to the leg. If difficulty is encountered in abducting the distal fragment tenotomy of the adductors may be necessary (Ch XVI). To facilitate correction of the rotation deformity the gluteal attachments to the greater trochanter may be severed.

After ten minutes of traction an anteroposterior roentgenogram is made on the fracture table to demonstrate the degree of correction. If the normal angle has been restored some form of internal fixation such as the Blount blade plate, or the Jewett or Neufeld nail, is applied by a technic similar to that described for intertrochanteric fractures (p 426). In children the upper femoral epiphysis should not be violated. If some degree of shortening or coxa vara deformity remains, internal fixation is not employed rather, skeletal traction is instituted by means of a Kirschner wire through the lower extremity of the femur as described for malunited fractures of the trochanteric region or the Hoke-Martin traction apparatus is used, with or without skeletal traction. Two to three weeks later after restoration of normal alignment, the cast is removed and internal fixation is applied.

After Treatment.—If correction is not completed at operation, the post operative measures described for malunited intertrochanteric fractures with excessive shortening may be carried out. If complete correction is secured and maintained by internal fixation a cast should be applied and retained for a period of at least eight weeks. Under the most careful after treatment a decrease in the angle is not uncommon, even after union is apparently solid.

In children, the results of this operation are disappointing as only a moderate improvement may be secured. Efficient treatment of the fresh fracture, therefore, is of prime importance. In young adults, function is materially improved, although rarely if ever is the normal angle of the neck fully restored or normal length obtained.

PELVIS

With few exceptions, the only fractures of the pelvis wherein malunion occurs, warranting correction by open surgery are those involving the acetabulum. Operation may afford improvement of function with relief of pain in the following three types of malunion (1) fracture of the acetabulum with central dislocation (2) comminution of the acetabulum with traumatic arthritis and (3) fracture of the superior rim of the acetabulum with dorsal dislocation.

Malunion of the Acetabulum With Central Dislocation

Fortunately with modern methods of treatment, malunited fractures of the acetabulum with central dislocation of the hip are seldom encountered. If the fracture has become solidly fused in malposition, the advisability of any surgical procedure other than a subtrochanteric osteotomy to correct an exist-

After Treatment.—A well padded plaster cast is applied from the nipple line to the ankle on the affected side and to the knee on the normal side, the knee and hip being held in 150 degrees flexion. After three days, the portion of the cast from the ankle to just above the Kirschner wire is bivalved and the anterior half removed. Traction, beginning with fifteen pounds of weight and gradually increasing to thirty pounds, is maintained until the maximum length of the extremity has been restored and the coxa vara deformity corrected. Thereafter approximately fifteen pounds of traction should be continued for a period of three or four weeks. From one to one and one-half inches increase in length may generally be secured by this method.

At the end of three to four weeks a second plaster cast is applied from the nipple line to the toes on the affected side and to the knee on the normal side. No attempt is made to correct rotation. This cast is removed at the end of the eighth week, if union is not sufficiently stable at that time, the extremity is placed in another cast. If union is adequate, a Thomas caliper brace with a drop ring joint to allow motion at the knee on sitting is fitted and active and passive motion with physical therapy are begun. The brace is discarded after three months.

When consolidation is complete and active motion of the knee ranges from extension to 130 degrees flexion the rotation is corrected by a supracondylar rotation osteotomy at the knee (Ch. XVI). The limb is then held in a cast from the toes to the crest of the ilium for a period of three to four weeks. The treatment thereafter is identical with that described previously.

MALUNION OF CERVICOTROCHANTERIC FRACTURES OF THE FEMUR IN CHILDREN AND ADULTS

This is a fracture at the junction of the trochanter and neck of the femur. In children, fractures of the neck of the femur occur most often in this location, and are not unusual in adults. On the posterior aspect, the fracture is always extracapsular, as the posterior portion of the capsule of the hip joint does not invest the extreme outer third of the neck. On the anterior aspect the fracture line may be just external to the capsule, or may extend within the capsule for a short distance. Unless properly treated, malunion is inevitable and results in a coxa vara of 90 degrees with external rotation of the distal fragment and approximately two inches loss of length. In children shortening may be slight when union first takes place, but increases with growth, and may ultimately reach three inches, even though the epiphyses are not involved. This decrease apparently is caused by the partial disability of the extremity which results in deficient stimulation of the epiphyses from normal stress and pressure. Correction of this deformity is notably difficult to maintain in children; in young adults the prospect of securing normal alignment and function is much more favorable. In elderly patients subtrochanteric osteotomy (Ch. XVI) alone is employed for correction of the deformity. Although only a relative increase in length is obtained by this means, function is materially improved.

Technic.—The fracture site, the trochanters, and the proximal two inches of the shaft of the femur are exposed through a curved lateral incision between the tensor fasciae femoris and gluteus medius muscles (p. 150). Because of

the internal rotation, the fractured surface of the trochanter faces antero-medially thus a wedge-shaped space with its base anteriorly is formed between the fragments. This space is ordinarily filled with fibrous tissue.

The fibrous tissue between the fragments is excised down to normal bone, and the posterior osseous union is severed with an osteotome. Apposition of the surfaces and correction of the deformity is secured by abduction and rotation of the distal fragment internally while a maximum amount of traction is applied to the leg. If difficulty is encountered in abducting the distal fragment tenotomy of the adductors may be necessary (Ch. XVI). To facilitate correction of the rotation deformity the gluteal attachments to the greater trochanter may be severed.

After ten minutes of traction an anteroposterior roentgenogram is made on the fracture table to demonstrate the degree of correction. If the normal angle has been restored some form of internal fixation, such as the Blount blade plate or the Jewett or Neufeld nail, is applied by a technic similar to that described for intertrochanteric fractures (p. 426). In children, the upper femoral epiphysis should not be violated. If some degree of shortening or coxa vara deformity remains, internal fixation is not employed; rather, skeletal traction is instituted by means of a Kirschner wire through the lower extremity of the femur as described for malunited fractures of the trochanteric region, or, the Hoke-Martin traction apparatus is used with or without skeletal traction. Two to three weeks later after restoration of normal alignment the cast is removed and internal fixation is applied.

After Treatment.—If correction is not completed at operation the post-operative measures described for malunited intertrochanteric fractures with excessive shortening may be carried out. If complete correction is secured and maintained by internal fixation, a cast should be applied and retained for a period of at least eight weeks. Under the most careful after treatment a decrease in the angle is not uncommon, even after union is apparently solid.

In children, the results of this operation are disappointing as only a moderate improvement may be secured. Efficient treatment of the fresh fracture, therefore is of prime importance. In young adults, function is materially improved, although rarely if ever is the normal angle of the neck fully restored or normal length obtained.

PELVIS

With few exceptions, the only fractures of the pelvis wherein malunion occurs, warranting correction by open surgery, are those involving the acetabulum. Operation may afford improvement of function with relief of pain in the following three types of malunion: (1) fracture of the acetabulum with central dislocation, (2) comminution of the acetabulum with traumatic arthritis and (3) fracture of the superior rim of the acetabulum with dorsal dislocation.

Malunion of the Acetabulum With Central Dislocation

Fortunately with modern methods of treatment malunited fractures of the acetabulum with central dislocation of the hip are seldom encountered. If the fracture has become solidly fused in malposition, the advisability of any surgical procedure other than a subtrochanteric osteotomy to correct an exist-

ing adduction deformity is questionable. This is particularly true if the patient is engaged in a laborious occupation. If motion is desired, a modified Whitman or Colonna reconstruction operation is employed.

The following technic is similar in principle to that described by Whitman for ununited fractures of the neck of the femur differing only in the attack on the neck and the formation of a new acetabulum.

Technic.—The hip joint is exposed by an anterior iliofemoral incision (p 146) which curves distally and posteriorly to the trochanter. The neck of the femur is severed with as much of the head as possible. A gouge is driven between the neck and acetabulum and the separation is completed with a large curved wood-carver's chisel. The neck of the femur is dislocated and the medial end remodeled into a round smooth articular surface. A new acetabulum is then reconstructed as for arthroplasty (Ch. XVII) this may necessitate removal of a portion of the head of the femur which has remained undisturbed within the acetabulum. A Vitallium cup or a strip of free fascia lata is interposed to form a double lining for the new joint, and the neck of the femur is reduced into the acetabulum. The greater trochanter and upper two inches of the shaft are next exposed by subcutaneous dissection and retraction of the posterior border of the incision, and the greater trochanter is severed its gluteal attachments remaining intact. The hip is placed in extreme abduction while the severed trochanter with its muscular attachments is pulled distally by means of a tenaculum and reattached to the shaft of the femur as low as possible, the lateral surface of the femur at this point having first been denuded with an osteotome.

After Treatment.—See p 663

If the neck is too short to permit the Whitman operation, a modified Colonna reconstruction may be carried out. By this method, the entire neck is removed, the acetabulum is remodeled and the trochanter reduced into the newly formed acetabulum (p 664). The Colonna operation is advantageous in that the interposition of tissue is not required.

Malunion of Comminuted Fractures of the Acetabulum

Malunion after comminution of the acetabulum usually must be corrected by a complete arthroplasty (Ch. XVII) or arthrodesis (Ch. XV).

Malunion of Fracture of the Superior Rim of the Acetabulum With Dorsal Dislocation

The treatment for malunited fractures of the superior margin of the acetabulum with dislocation of the head is described in Chapter VII.

SPINE

Compression fractures of the vertebrae are frequently overlooked at the time of injury and, as a consequence, union takes place in malposition. Further in a small number of cases, some degree of compression of the body of a vertebra may persist despite adequate treatment and continue to cause sufficient pain and disability to warrant surgical intervention. As a rule, a fair trial of conservative treatment, such as the use of a Bradford frame with traction followed by a long Taylor spine brace, is advisable. If pain persists,

spinal fusion is the treatment of choice. Two vertebrae above and below the one affected are fused by any of the methods described in the chapter on Arthrodesis.

Occasionally, following fractures of the spine which involve the pedicles or articular facets, root pains limited to the distribution of one or two segments may warrant posterior root resection in addition to fusion. These procedures may be carried out at one operation.

CLAVICLE

Open reduction of malunited fractures of the clavicle is unnecessary unless there is extreme overlapping of the fragments with shortening of the shoulder girdle or osseous pressure on the brachial plexus. In the latter condition, excision of excess bone from the posterior and inferior surfaces may suffice. Occasionally open reduction may be indicated for cosmetic reasons. Malunited fractures which generally cause disability are those of the inner third and extreme outer third. The bones must be refractured in the line of malunion, or a plastic osteotomy must be carried out to elongate the clavicle as much as possible. The operative technic thereafter is identical to that for ununited fractures of the clavicle. In fractures of the outer third associated with rupture of the coracoclavicular ligament, a procedure similar to that required for acromioclavicular dislocations is indicated.

HUMERUS

Malunion of the Anatomic Neck of the Humerus

Malunited fractures of the anatomic neck of the humerus, if accompanied by a severe painful traumatic arthritis, should be treated by fusion of the shoulder (Ch. XV) the Jones tendoplasty procedure (p. 472), or by acromioplasty (Ch. XIII). Severe fractures of the shoulder are frequently followed by some limitation of motion particularly in elderly individuals; this alone however is rarely sufficient for operative treatment. Occasionally, manipulation of the shoulder may suffice in lieu of surgical correction.

Malunion of the Surgical Neck of the Humerus

A considerable deformity in this region may be commensurate with adequate function. In the presence of severe anterior displacement or angulation of the lower fragment, disability may be so extreme as to necessitate surgery.

Technic.—The incision is made on the anterolateral aspect of the shoulder beginning at the outer third of the clavicle and extending distally four inches in line with the anterior border of the deltoid muscle. The deltoid and pectoralis major muscles are separated. If exposure is not ample, the attachment of the deltoid to the clavicle is severed and the muscle turned outward. Excess callus is removed from the bone and the line of union is divided with an osteotome. A bone skid is then used to lever the fragments into anatomic relation. Usually the reduction is stable; otherwise, internal fixation may be employed.

After Treatment.—The shoulder is maintained in 135 degrees abduction by means of a plaster cast extending over the body and arm or a splint, such as Campbell's traction humerus splint, is applied with only an amount of

tension necessary to immobilize the extremity and fracture. After four weeks, union is usually well advanced, permitting active and passive movements and physical therapy, although protection between exercise periods is continued for an additional two to three weeks.

Malunion of the Upper Third of the Humerus

In malunited fractures of this region the deformity is usually medial bowing with some degree of anterior or posterior angulation. There may be a persistent neuritis, and motion is limited in abduction and adduction. The medial bowing prevents approximation of the elbow to the chest.

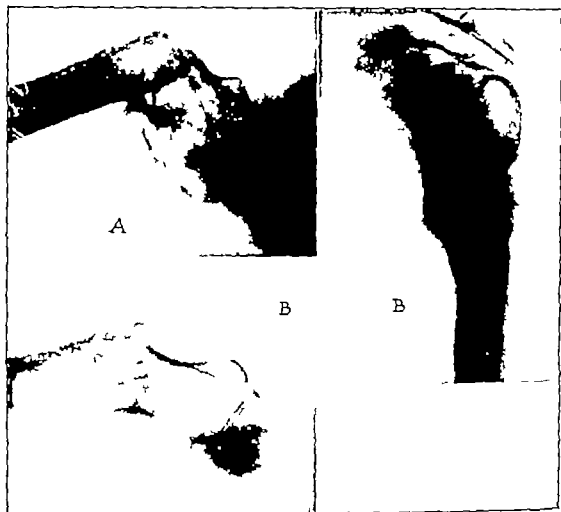

Fig. 104.—A Malunion of fracture of upper third of humerus, with extreme angulation which prevented apposition of elbow to chest. B Following osteotomy and alignment of fragments, normal range of motion restored. Recurrence of moderate angulation apparent in lateral view did not impair result.

Technic.—The fracture site is exposed through a three-inch anterolateral incision (p 181) over the apex of the deformity. Extensive stripping of the periosteum is unnecessary. Union is severed by means of an osteotomy through the highest portion of the crest of the bow and the deformity is corrected. Thereafter the humerus should easily approximate the chest.

After Treatment—A hanging cast is applied from the axilla to the palm. Until the postoperative reaction subsides, the arm is immobilized on an abduction

humerus splint thereafter, the latter is discarded and treatment carried out by the hanging cast as for a fresh fracture

Although the roentgenogram may reveal an imperfect anatomic restoration, the functional result is excellent.

Malunion of the Middle Third of the Humerus

Unless there is gross angulation malunited fractures of this region seldom require surgery, as variations in length rotation and moderate angulation do not impair function to the same extent as in a weight bearing extremity, or in the forearm

The technic of operation embodies principles similar to those followed in the correction of malunion of other long bones. Since the fragments of the shaft of the humerus often fail to unite, in the majority of cases, an onlay bone graft, or possibly a Vitallium plate should supplement the correction of deformity

LOWER EXTREMITY OF THE HUMERUS

Malunited fractures of the lower third of the humerus may be classified as follows (1) T fractures of the condyles, (2) comminuted fractures of the articular surface of the elbow joint, (3) fractures of the condyles (a) medial condyle (b) epicondyle, (c) lateral condyle (4) supracondylar fractures.

Fig. 408.—A Extensive compound comminuted fracture involving all structures of the elbow joint. Union in malposition, but no infection. B After arthroplasty re-establishment of satisfactory range of motion.

Surgical procedures for malunited fractures about the elbow can seldom be undertaken with impunity as often a persistent reaction which further increases disability is incited by any operation. This reaction may be manifested by an excessive formation of scar tissue around the joint, or an overproduction of callus. In an attempt to obviate this complication, some surgeons advocate postponing operation in recent malunited fractures until the reparative process is complete. We are, ordinarily not in accord with this opinion how

ever, any operation which involves extensive dissection of the soft tissues and correction of malunion should not be considered unless deformity and disability are extreme.

Malunion of T Fractures or Comminuted Fractures of the Articular Surface

Even though efficient treatment is carried out in fresh fractures of these types ankylosis may ensue or motion may be limited to a degree which prevents practical use. Or, because of incongruity of the articular surface, pain and disability may be extreme. Reduction and restoration of motion are, as a rule, impossible by simple refracture arthroplasty (Ch. XVII) alone will suffice. Occasionally arthroplasty must be preceded by a plastic osteotomy



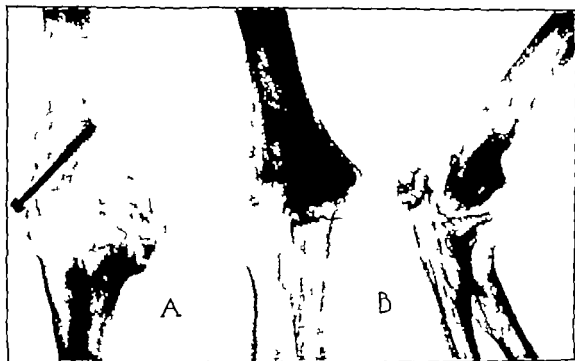

Fig. 464.—Old comminuted fracture of elbow joint. Open reduction elsewhere. Limited range of painful motion. B Excellent range of motion restored by arthroplasty. Note amount of joint space in lateral view.

Condyles of Humerus

In malunited fractures of the humeral condyles in children, one must consider not only the immediate deformity but the probability of an increase in the deformity as growth progresses. The advisability of operation depends upon the age of the patient and the duration of the malunion. If attempts to effect closed reduction have been unsuccessful or the fracture has been neglected, the rapid formation of callus and scar tissue may present a status of malunion after two or three weeks. Even the lapse of a few weeks from the time of fracture materially alters the prognosis with rare exceptions, although a perfect anatomic reduction is secured, there may be some evidence of disturbed epiphyseal growth

Malunion of Medial Condyle

Malunited fractures of the medial condyle of only a few weeks duration may be corrected by refracture. If the callus is still pliable and easily removed

from the displaced fragment and the line of fracture reduction and fixation may be effected in a manner similar to that described for fresh fractures. Malunion of several months' or years' duration can seldom be corrected by refracture and reduction. Growth is already materially disturbed, and surgical procedures which involve epiphyseal lines will add to the deformity as growth continues. After maturity if deformity and limitation of motion are extreme plastic osteotomies may restore the general alignment of the joint, or arthroplasty may be indicated.

Fig. 407.—A, Old fracture of a portion of articular surface of lateral humeral condyle union in a position which blocked flexion. B, Fragment excised. Range of motion improved.

Malunion of Medial Epicondyle

In malunited fractures of the epicondyle, surgical treatment is seldom required for correction of the bony deformity. Function approaches normal unless there is an associated ulnar neuritis. Transposition of the ulnar nerve to an anterior route (p. 773) will usually relieve symptoms.

Malunion of Lateral Condyle

Malunion of fractures of the external condyle of the humerus in children is far more disabling than malunion of a medial condylar fracture. As a rule a status of nonunion exists, with a consequent cessation of growth on the lateral side of the joint and an increase in the carrying angle of the elbow. This may lead to a tardy ulnar palsy and neuritis, with a partial or complete physiologic block of the nerve in addition to the dysfunction associated with the bony deformity of the elbow. Operative measures are discussed under nonunion of this fracture and tardy ulnar palsy (pp. 691-773).

Malunited fractures of either condyle are rarely treated by refracture and internal fixation because of the danger of a reaction about the joint and the likelihood of an increase in disability. Arthroplasty is the only procedure

Fig 402.—*A*, Malunited fracture of external condyle of eight months' duration, in child aged five years. *B*, Two years after open reduction and internal fixation, growth of the external condyle is progressing at essentially the same rate as medial condyle; no increase in carrying angle.

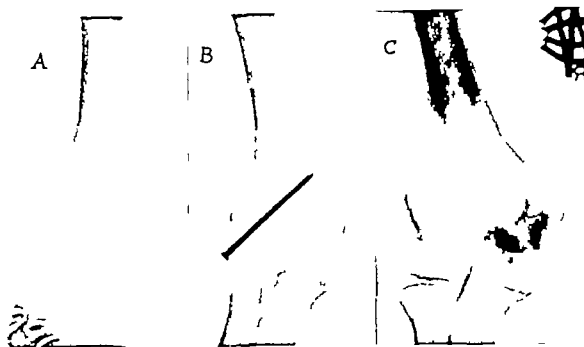

Fig. 409.—A, Malunited fracture of external condyle of humerus of six weeks' duration, in child aged eight years. B, One month after open reduction and internal fixation. C, Three years after operation, patient has obvious growth disturbance with beginning cubitus valgus deformity.

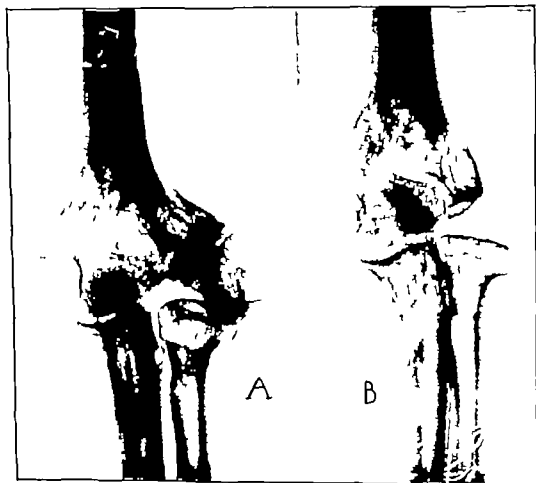

Fig. 410.—A, Old fracture of external condyle of humerus sustained in childhood. Despite maldevelopment, carrying angle and function of joint practically normal. B, Excision and remodeling of external condyle improved external appearance of elbow and in no way impaired function.

which offers a prospect of satisfactory function, but should be undertaken only when motion is excessively limited and then not until full growth is attained

Supracondylar Fractures of the Humerus

The treatment of malunion of supracondylar fractures depends upon the extent of the displacement, the amount of rotation, the degree of limitation of motion, and the age of the patient. The types of deformity may be classified as follows (a) Posterior displacement of the distal fragment, with or without

FIG. 411.—Malunited supracondylar fracture of humerus treated by open reduction and internal fixation with screws.

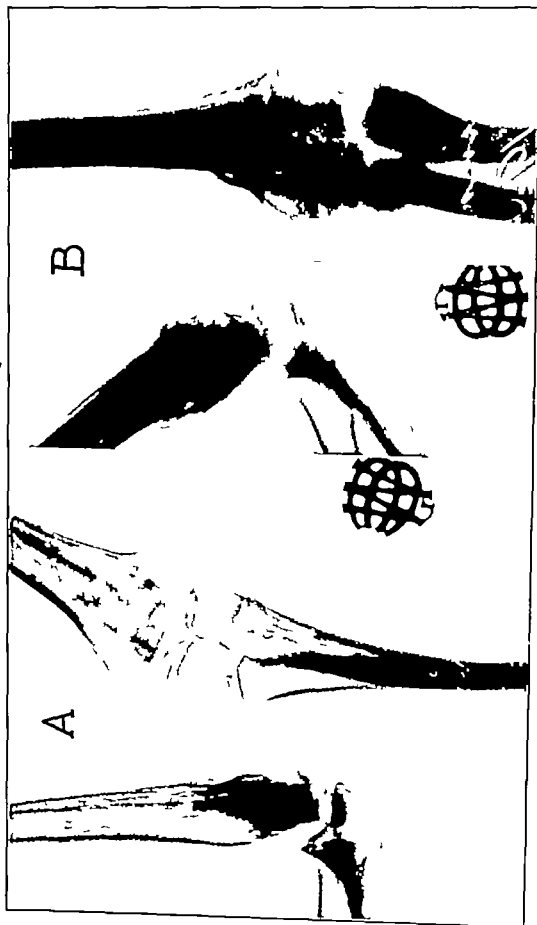

Fig. 412.—1 Old supracondylar fracture of humerus with extreme varus deformity of elbow B Normal carrying angle restored after plastic osteotomy

angulation, rotation and lateral displacement (b) loss or increase of the carrying angle, (c) anterior displacement of the distal fragment with or without angulation.

The epiphyses are not directly involved in supracondylar fractures and growth disturbances are therefore less likely than in other fractures about the elbow joint. As growth will compensate for a moderate degree of deformity in young children, operative procedures are not warranted unless displacement and angulation are extreme.

Following reduction of the original fracture, especially if the distal fragment is displaced posteriorly, function and contour of the elbow may be fairly satisfactory except for limitation of flexion by a bony mass formed by the distal fragment. Usually in children, this mass will eventually be absorbed and a satisfactory range of motion restored, as demonstrated by Sever. In adults, removal of the mass may incite even greater callus formation. For these reasons at least one year should elapse following the fracture before an attempt is made to remove the mass even then, in adults, the wisdom of the procedure may be questionable.

Malunion With Posterior Displacement

Malunited supracondylar fractures with posterior displacement and angulation of the lower fragment must be treated by surgical refracture and alignment of the fragments. Considerable dissection is required for mobilization and accurate approximation of the fragments.

Technic.—Two longitudinal incisions, one on the lateral, the other on the medial aspect, are made over the lower extremity of the humerus. By a careful study of the roentgenograms, usually the line of the old fracture can be determined. Holes are drilled in line with the fracture site and the malunion broken up with an osteotome. The ends of the fragments are denuded of excess bone or callus, forming two surfaces for satisfactory apposition. After the fragments have been properly apposed and the normal alignment and position restored, a 15 mm. rustless steel nail is inserted in an upward and medial direction through the external condyle of the humerus, across the fracture site into the shaft. A similar nail is driven through the internal condyle in an upward and outward direction. Prior to closure of the wound, a two-view roentgenogram should be made to verify the correct position of the fragments.

After Treatment.—The arm is placed in a posterior right-angle splint. As soon as union is sufficiently solid, which usually is three weeks in children and four to six weeks in adults, active and passive motion and physical therapy are begun.

Malunion With Loss or Increase of the Carrying Angle

A moderate cubitus valgus or varus deformity of the elbow following supracondylar fracture may not be inconsistent with a serviceable degree of function. If the deformity is disabling however, or if there is an associated ulnar neuritis, correction is warranted. Correction is secured as described above, by refracture and realignment. An additional amount of bone is removed from the lateral or medial supracondylar region to permit restoration of the normal carrying angle (Fig 412)

Malunion With Anterior Displacement and Angulation

Anterior displacement and angulation of the lower fragment is relatively uncommon. Motion usually is limited chiefly in extension. The operative procedure consists of refracture reduction, and maintenance of the position by internal fixation as described above.

UPPER THIRD OF THE RADIUS AND ULNA

Malunited fractures of the upper third of the bones of the forearm may be classified as follows: (1) fractures of the head of the radius, (2) fractures of the olecranon, (3) fractures of the upper third of the ulna with anterior dislocation of the head of the radius (Monteggia fracture).

Malunion of the Head of the Radius

A mild degree of malunion of this fracture may produce no disability. If a slight amount of excess bone is present resection of the excrescence may suffice to relieve symptoms. In severe deformity pronation and supination may be limited and accompanied by pain. Occasionally, flexion or extension of the elbow is likewise limited. These findings may also follow malunion of fractures in the region of the bicipital tubercle. If disability is extreme, excision of the head of the radius, as described for fresh fractures of this region (p. 404) is necessary. All loose fragments, excess bone, scar tissue and periosteum and the remains of the orbicular ligament should be meticulously resected in an endeavor to prevent formation of new bone at the fracture site. Physical therapy is begun as soon as the wound has healed.

In a small number of cases, this treatment may result in perfect function; frequently, however, the outcome is disappointing and no absolute assurance should be given the patient that function will be restored.

Malunion of the Olecranon

Function may often be materially improved following malunion of fractures of the olecranon by excision of the offending portion. It has been proved repeatedly that one can dispense with a major portion of the olecranon. Refracture and realignment should not be attempted as such a procedure is likely to be followed by an increase in disability.

Malunion of the Upper Third of the Ulna With Anterior Dislocation of the Head of the Radius (Monteggia Fracture)

In malunion of this fracture, the deformity is frequently so disabling that any measure is worthy of trial. Unfortunately, after the lapse of a year or more, the reaction in the humeroulnar articulation will have become so extensive that restoration of even an approximately normal elbow joint may be impossible.

Technic.—Exposure of both the head of the radius and the fracture of the ulna is provided by a single incision (p. 187) or two incisions may be employed as follows. Through a posterolateral incision (p. 183) two inches in length the head of the dislocated radius is dissected loose from all attachments. By means of a Gigli saw, the head, with the periosteum intact, is severed just above the level of the bicipital tuberosity and removed. A second

Fig. 413.—A. Old malunited fracture of shaft of ulna with dislocation of head of radius (Monteggia fracture). B. Malunion of ulna broken up and fragments maintained in position by Vitallium plate. Head of radius excluded. Excellent range of motion, both as to flexion of elbow and supination and pronation.

Incision three inches in length is now made over the posterior aspect of the ulna and the bone is refractured as near the original site as possible. The fragments are aligned in normal position and held by an onlay autogenous bone graft from the tibia.

After Treatment.—If union is adequate at the end of six weeks measures are instituted to induce function.

Synostosis Between the Radius and Ulna

Synostosis or osseous union between the radius and ulna at the proximal radioulnar joint may follow severely comminuted fractures in this region. The

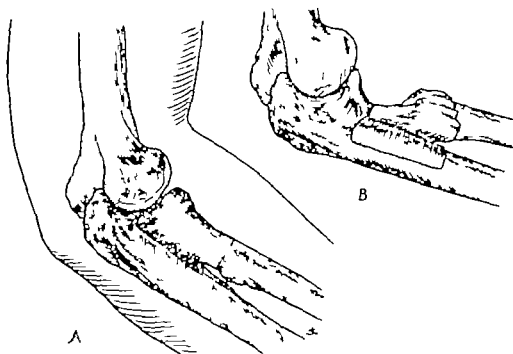

FIG. 414.—Operation for synostosis of radius and ulna. *A* Shaded area shows amount of bone to be resected. *B* Fascia lata interposed between ulna and resected radius.

FIG. 415.—*A* Malunited fracture of head of radius with synostosis, of four months duration. *B* Synostosis recurred after resection.

surgical treatment consists of resection of a substantial segment of the radius with interposition of fascia lata between the resected end of the radius and the shaft of the ulna.

Synostosis between the distal ends of the radius and ulna is treated by a Darrach's resection (p 597).

Technic.—The radioulnar joint and the proximal portion of the shaft of the radius are exposed by a posterolateral approach (p 183). With a chisel the bony union between the radius and ulna is broken up and the proximal one inch of the radius resected, i.e., that part proximal to the bicipital tubercle. A double layer of fascia lata is placed between the shaft of the ulna and the resected end of the radius.

After Treatment.—As soon as the wound has healed, physical therapy should be instituted and continued over a long period of time.

The end result is considered excellent if 50 per cent of the normal range of supination and pronation is obtained. Recurrence of synostosis is not uncommon.

SHAFTS OF THE RADIUS AND ULNA

Malunion of the Shafts of the Radius and Ulna in Children

Disability from malunion of the shafts of the ulna and radius in children may often be overcome by growth. Surgery is indicated however if deformity is severe and overlapping of the fragments excessive.

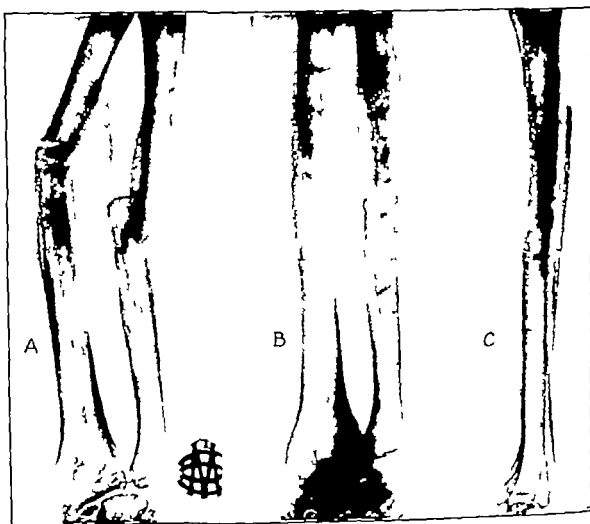

FIG. 416.—A Malunion of shaft of radius, with nonunion of fracture of shaft of ulna. B and C, Alignment restored by osteotomy of radius. Fixation and osteogenesis by onlay bone grafts.

Technic.—If the fragments are in good apposition and the deformity consists of angulation alone or lateral and a medial longitudinal incision (p 182), each two inches in length will expose the fracture site of both bones. With a one half inch osteotome the bone is severed and the angulation corrected.

Extreme overlapping and displacement of the fragments necessitates a wider exposure. The technic is similar to that described below for adults, although internal fixation is not, as a rule required.

After Treatment.—With the elbow held at a right angle and the forearm in mid position, a cast is applied from the axilla to the heads of the metacarpal bones. The cast is bivalved to allow for swelling. A roentgenogram should be made immediately to check the position of the fragments. The treatment thereafter is carried out as described for fresh fractures of the forearm precautions being taken to prevent posterior bowing.

Malunion of the Shafts of the Radius and Ulna in Adults

Under no circumstances should an extensive operation be performed for malunited fractures of both bones of the forearm in adults unless angulation and overlapping are pronounced and disability is extreme, as nonunion of one or both fractures is not uncommon. Further when overlapping is excessive, or necessity there must be considerable stripping of the periosteum and a fair measure of surgical trauma to obtain end-to-end apposition of the bones.

Seldom is an osteotomy for restoration of good alignment advisable without some form of internal fixation. An onlay bone graft is most desirable, thus, not only is fixation complete, but an osteogenic factor is added.

Technic.—Two longitudinal incisions four to six inches in length one on the lateral and the other on the medial aspect, expose the fracture sites. The periosteum is disturbed as little as possible. With a 2 mm drill, union between the overlapping and angulated fragments is outlined and the fragments severed. If malunion is of long duration and overlapping excessive resection of one fourth to one half inch of the ends of the bones may be necessary. Since shortening is less disabling than in a weight bearing extremity, sufficient bone may be resected to prevent buckling from tension of the soft structures yet permit firm apposition. The medullary cavity is reamed out and the fragments placed in normal alignment. In children or very young adults, the procedure may end here and the treatment proceed as for fresh fractures. In adults, fixation with an onlay graft or plate is desirable (p 374).

After Treatment.—A cast is applied from the axilla to the palm, immobilizing the elbow at a right angle and the forearm in mid position. The cast is bivalved to allow for swelling. After two weeks the cast is removed and the alignment examined by inspection and by roentgenograms. The arm is then placed in a new snugly fitting cast, with little padding except over bony prominences. At eight weeks postoperatively union may be sufficiently solid to permit the use of a leather lacer brace with a drop ring catch at the elbow. The joint should be held rigid for two or three weeks motion may then be allowed while fixation of the fracture site is maintained. Usually after three months union is sufficiently solid to dispense with the upper portion of the brace, and the arm may be removed from the remaining portion of the brace at intervals during the day for the purpose of exercise and physical therapy.

Fig. 417—A Malunion of fracture of radius in a child. B Normal function after osteotomy and fixation with a metal plate.

Fig. 412.—A Malunion of distal end of radius. B Open reduction and internal fixation of distal end of radius. C Malunion of distal end of radius. D Disproportion in length of bones necessitated resection of distal end of ulna.

Malunion at the Middle and Lower Thirds of the Radius

Fractures of this region often result in malunion with severe anterior bowing which produces gross irregularity at the wrist from radial shortening and a disability similar to that of malunited Colles' fracture.

Technic.—The skin and fascia are incised for a distance of three inches over the fracture site on the lateral aspect of the forearm the line of fracture is separated by osteotomy, and the angulation corrected. As maintenance of anatomic alignment is almost impossible by external fixation, internal fixation, either by an onlay bone graft three inches in length (p. 654), or a small Vitallium plate, is advisable, wire loops are of little value in preserving alignment.

After Treatment.—With the forearm and wrist in neutral position, a cast is applied from the metacarpophalangeal joints to the upper third of the arm. Postoperative measures are then carried out as for fresh fractures of this region. Protection, however, is continued for a longer period of time.

Malunion of the Shaft of the Ulna

Operation for uncomplicated malunited fractures of the shaft of the ulna alone is so seldom necessary as hardly to deserve mention. Correction may be accomplished, however, by the principles described for fractures of the shaft of the radius.

MALUNITED COLLES' FRACTURE

Malunion occurs more often following Colles' fractures than any other and is accompanied by considerable disability. The deformity is particularly unsightly in women. Malunion may be attributed to several causes:

1. Failure to secure accurate reduction.
2. Recurrence of the deformity after apparent reduction and confirmation by the roentgenogram.
3. Excessive comminution. Although accurate reduction is accomplished and after treatment is most efficient, a certain number of comminuted fractures will unite in a moderate degree of malposition. This is especially true if the articular surface of the radius is excessively comminuted.
4. Complete rupture of the radio-ulnar ligaments with undue mobility of the lower extremity of the ulna.
5. The institution of active motion and physical therapy before consolidation of the fracture is complete.
6. Excessive compression. In elderly individuals with senile osteoporosis of the bones of the wrist, the distal end of the radius may be crushed to such a degree that, even after disimpaction of the fragments, some residual radial shortening with broadening of the wrist, will persist.

Sudeck's atrophy or acute, painful osteoporosis, is a distressing complication which often follows malunion of fractures about the wrist. In the early stages, this entity is characterized by an extreme swelling of the soft tissues, exquisite tenderness on pressure, and pain on motion. With the passage of time, definite circulatory changes take place in the soft tissues and bone. The skin gradually assumes a purplish color, is cold and perspires excessively. As the pathologic process continues, the finger joints and the wrist become increas-

FIG. 419.—Malunited Colles' fracture treated by simple osteotomy and resection of distal end of ulna.

ingly stiff. Even the shoulder and elbow may be affected secondarily from voluntary immobilization of the extremity in one position. Roentgenograms reveal a mottled decalcification of the bones.

Prior to surgery, combative measures must be undertaken. No form of therapy is entirely satisfactory, minimum immobilization with active and passive exercises, and occupational and physical therapy seem to be as effective as any method. Mumford feels that roentgenotherapy is a rational form of treatment to relieve pain and muscle spasm. Until symptoms and findings are relatively static or some definite improvement is apparent surgery should be delayed.

Because of the wide variation in extent of the deformity differentiation must be made between the border line cases, in which physical therapy will give serviceable wrists, and those wherein surgery is expedient.

After the elapse of two weeks or more following the fresh fracture, the use of manipulation alone to improve the position of the fragments is not wise. This is particularly true if the patient is elderly and osteoporosis is present, in that manipulations may further comminute the fragments and fail to break up the impaction.

In 1945, Speed and Knight studied sixty cases of malunited Colles' fractures wherein surgery had been employed. This study revealed that no one type of corrective operation was applicable to all cases. The procedures vary considerably according to the type of deformity and the degree of displacement. In the majority of cases, surgery offers an excellent prospect of improving the appearance and function of the wrist.

Operative measures employed in the correction of malunited Colles' fractures are of four general types:

1. Procedures designed to restore normal anatomic relationships, i.e., re-establish the normal angle of the articular surface, correct radial shortening and reduce the prominence of the distal end of the ulna. Simple osteotomy of the radius, the Campbell or Speed reconstruction, and dual or single onlay bone grafts are examples of this group.

2. Compensatory procedures to improve function, as Darrach's resection of the ulna.

3. Arthrodesis.

4. Combinations of the above procedures, such as arthrodesis combined with Darrach's resection of the distal end of the ulna.

Prior to operation, the possible necessity for an arthrodesis should be explained to patients with severe malunion, as one cannot always determine before operation whether reconstruction should be attempted, or whether a wrist fusion is more appropriate.

Although improvement of function is the primary consideration in the treatment of malunited Colles' fractures, surgical objectives should also include an improvement in the cosmetic appearance of the wrist.

Surgical Approaches to the Distal End of the Radius and Ulna

The following exposures of the distal end of the radius and ulna are relatively common to all operations. Previously the radial or lateral approach to the distal end of the radius was employed for the Campbell reconstruction procedure. This procedure is best carried out through the dorsal approach described

below. The latter provides a more satisfactory exposure, and a more complete and direct view of the fracture.

Exposure of the Distal End of the Radius.—A longitudinal incision is made through the deep fascia beginning at Lister's tubercle (dorsal radial tubercle), and extending proximally two or three inches. The incision should be of adequate length as a short exposure, even though more satisfactory cosmetically entails more vigorous retraction during the operation and thus a greater local postoperative reaction. Dissection is carried down to the bone between the extensors carpi radialis longus and brevis and the extensor pollicis longus laterally, and the extensor digitorum communis medially. Care is taken to avoid injury to the tendons, and to expose the bone subperiosteally.

Exposure of the Distal End of the Ulna.—The incision begins at the tip of the ulnar styloid process and extends along the medial aspect of the forearm two inches. Dissection is carried down between the extensor and flexor carpi ulnaris tendons, the dorsal cutaneous branch of the ulnar nerve being avoided.

Osteotomy

Simple osteotomy is applicable to a limited group of malunited Colles' fractures, chiefly those wherein the deformity consists largely of dorsal tilting of the distal articular surface of the radius, with little or no radial shortening and with no appreciable involvement of the distal radio-ulnar joint. The technic consists of division of the bone through the line of the old fracture, and re-establishment of the normal angle of the articular surface. Internal fixation is unnecessary.

This procedure does not correct any abnormality in the relationship of the distal radio-ulnar joint, nor does it take into consideration any shortening of the radius, or broadening of the wrist. In the presence of these disturbances, the method is inadequate.

In our series of cases 23 operations of this type were performed, with satisfactory results in the majority though approximately 20 per cent of the patients had a partial recurrence of the deformity during the period of immobilization. In most cases, the recurrent deformity was not of sufficient degree to impair the final result. In a few cases, in addition to the radial osteotomy the prominence of the medial portion of the ulnar head was removed for cosmetic reasons.

The technic of this procedure requires no special description (see below).

Osteotomy and Bone Graft

Inclan, Bennett, Durman, Ghormley and others have performed an osteotomy of the radius to correct malunited Colles' fractures and have maintained correction by means of a wedge-shaped graft. Inclan and Bennett removed the graft from the tibia. Durman, from the proximal fragment of the radius. Inclan utilized a preliminary osteotomy of the ulna. The Campbell technic differs slightly from these methods in the manner of obtaining the graft, and in the correction of the undue prominence of the ulna and broadening of the wrist. Following osteotomy of the radius through the fracture site and correction of the backward angulation of the distal fragment the graft is removed from the distal end of the ulna and utilized to maintain correction of the radius. Excision of the graft from the ulna reduces the abnormal prominence of this bone and the broadening of the wrist. Improvement from a cosmetic standpoint has

been satisfactory though radial length has not always been completely restored by this procedure. The Campbell operation is applicable only to those deformities with minimal shortening.

Technic (Campbell)—A lateral incision two inches in length is made over the lower extremity of the radius and carried subcutaneously between the

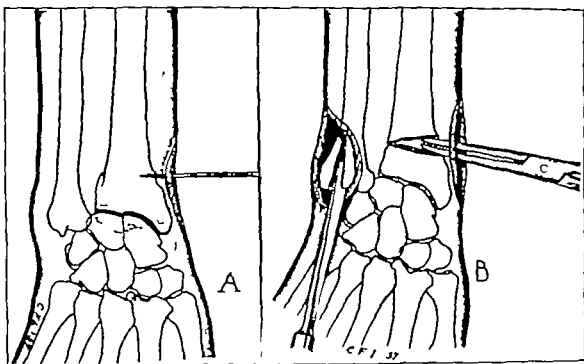

Fig. 420.—Operation for malunited Colles' fracture (Campbell). A Osteotomy through fracture site, backward angulation corrected. B Radial length restored. Graft removed from prominent distal end of ulna, through separate incision.

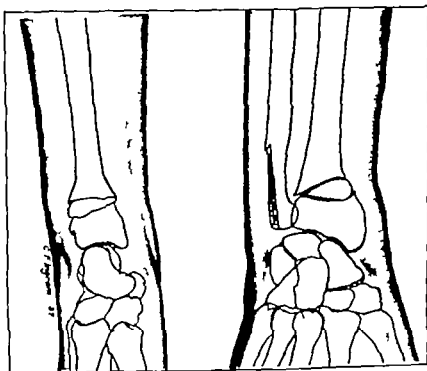

Fig. 421.—Same as Fig. 420. Restoration of normal radial length and normal angle of articular surface after insertion of two-dimensional wedge-shaped graft from ulna into osteotomy site.

Fig 422.—A Malunion Colles' fracture with marked radial shortening and backward angulation. B After Campbell plastic operation normal angulation and radial length.

brachioradialis and the abductor pollicis longus and extensor pollicis brevis muscles to the line of fracture. The radius is severed by a transverse osteotomy three fourths to one inch proximal to the articular surface. The posterior angulation of the lower fragment may then be corrected by acute flexion of the wrist joint, the lower fragment being angulated slightly downward and forward. A hemostat may be inserted between the fragments and opened with moderate force thus separating the fractured surfaces and demonstrating the amount of radial length which may be restored. This wound is closed temporarily.

The lower extremity of the ulna is approached through a medial incision two inches in length. The periosteum is incised and stripped from the inner half of the ulna from above downward exposing the articular surface and the styloid process. With a small osteotome, the inner half or third of the head and the inner portion of the shaft are severed from below upward a free graft of bone one inch in length and one half inch in thickness at one extremity and tapered at the other being thus obtained. The triangular ligament, if ruptured or detached from the ulna may be replaced by means of a suture inserted through a drill hole.

The graft is now trimmed with bone forceps into a pyramidal wedge with a base on both the dorsal and lateral aspects, and is inserted into the space between the fragments of the radius. The dorsal side maintains the normal angle, while the lateral side prevents recurrence of radial shortening. The lower fragment should be slightly over reduced by anterior angulation. On inspection, the head of the ulna may be less prominent than in the normal wrist otherwise the external contour should be approximately normal. The lateral dimension or width of the wrist joint should be normal, and on palpation the styloid process of the radius should be distal to the lower end of the ulna.

After Treatment.—A sterile Canton flannel bandage is applied from the metacarpophalangeal joints to just above the elbow, and the arm is placed in a sugar tong cast or molded plaster anterior and posterior splint. While this is consolidating the forearm is held in mid position, the wrist is slightly flexed to place the posterior capsule under tension, and pressure is exerted over the dorsum of the wrist to maintain the distal fragment of the radius in proper relation.

The roentgenogram should demonstrate practically normal alignment, the lateral view will show that the normal plane of the lower articular surface of the radius has been restored, and the anteroposterior view will show that the styloid process of the radius is one half inch distal to the lower extremity of the ulna, the styloid process of the ulna having been excised. Further roentgenograms should be made through the plaster splint at the end of one week, and again after two weeks, to check the position of the bones. Any slight recurrence of deformity is then corrected. The plaster splint is removed one month post operatively roentgenograms are made, a small anterior metal splint with straps and buckles is applied and active and passive exercises and physical therapy are begun.

Osteotomy and Intramedullary Bone Graft

The most practical means of maintaining the length of the distal fragment is by the use of an autogenous or homogenous (bone bank) intramedullary bone graft. An intact or at least a satisfactory radial articular surface is an essential

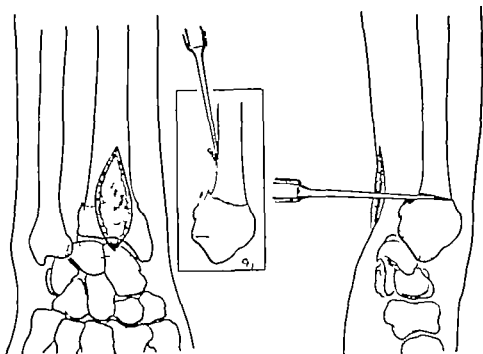

Fig. 423.—Osteotomy and intramedullary bone graft for malunited Colles fracture (J. E. Speed). Fracture exposed through dorsal incision. Exact line of fracture identified by peeling callus from dorsal surface of radius, beginning proximally and proceeding distally. Radius divided with an osteotome.

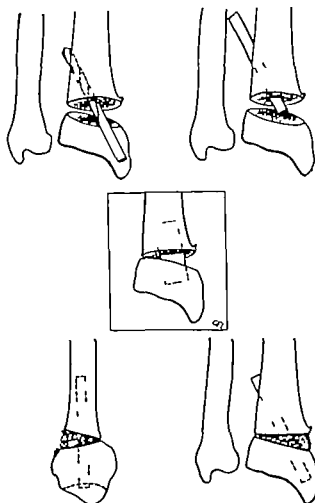

Fig. 424.—Same as Fig. 423. Hole drilled into medullary cavity of proximal fragment, and thence through ulnar aspect of radial cortex. Intramedullary bone peg inserted retrograde for sufficient distance to permit reduction of fracture. Subsequently, intramedullary graft tapped across osteotomy site and into the distal fragment. Insert shows alternate method of utilizing larger graft. Defect filled with cancellous bone.



Fig 435—A Malunited reverse Collar fracture with marked radial shortening and anterior displacement of distal fragment. B Normal length and alignment restored after insertion of intramedullary graft.

requisite. In the presence of extensive osteoporosis of the distal radial fragment, the use of the bone peg as internal fixation has proved the only practical means of maintaining the correction of the deformity. The bone peg serves as an internal strut which supports the radial aspect of the distal fragment thus maintaining length. In addition recurrence of the dorsal angulation of the radial articular surface is prevented during the period of consolidation. The cuneiform defect created by the corrected position is filled with cancellous bone. If indicated, the lower end of the ulna may be resected, and the excised portion of the ulna employed as a graft at the site of the radial osteotomy, thereby still further stabilizing the radial fixation.

This procedure is also applicable to fresh and malunited reversed Colles fractures, and to fractures of the radial styloid process with dorsal subluxation of the wrist joint.

Technic (J S Speed)—The dorsal surface of the radius is exposed as described above. Because of a thick bridge of callus, the exact line of the fracture is not easily identified. With an osteotome the callus is peeled off the dorsal surface of the radius, beginning proximally and proceeding distally until the end of the cortex at the fracture is exposed. The radius is severed by a vertical transverse osteotomy through the line of the fracture. Severance with a periosteal elevator or osteotome at this stage will succeed only in crushing and tearing up the soft, osteoporotic fragments. Considerable dissection and 'loosening up' must be first carried out. The osteotomy site is gently opened by simultaneously lifting the shaft fragment and angulating the distal fragment.

The ulnar aspect of the radius is exposed subperiosteally. With the wrist flexed, the distal end of the proximal fragment is brought up slightly out of the wound. A $\frac{3}{16}$ -inch drill is then introduced into the intramedullary cavity of the proximal radial fragment and a hole is drilled obliquely through the ulnar aspect of the radial cortex. The drill point should emerge one to one-half inch proximal to the osteotomy site. A small homogenous or autogenous bone peg (about $\frac{1}{8} \times \frac{3}{16} \times 1\frac{3}{4}$ to 2 inches) is inserted obliquely through the osteotomy site and out through the hole in the radial shaft for a sufficient distance to permit reduction of the radial fracture. With the distal fragment in proper alignment and position, the bone peg is tapped back across the osteotomy site and thence into the distal fragment. Any excess of the proximal end of the peg is removed flush with the shaft of the radius. The residual defect at the osteotomy site is filled with cancellous bone. The bone bank obviates the necessity of additional surgery to obtain the bone peg and the cancellous grafts.

After Treatment.—See above.

Single Onlay Graft—Dual Onlay Graft

These procedures are seldom applicable to ordinary malunited Colles fractures. In one case in this series, internal fixation by means of an intramedullary peg did not maintain a stable correction of the deformity. In this case the procedure was supplemented by the use of a small fragment of the ulna as a dorsal onlay graft, the graft being fixed by two Vitallium screws.

The dual graft is primarily applicable to nonunion of a Colles' fracture (p 727) with loss of bone substance. Because of the forcepslike effect of the dual graft, it is possible to grasp the distal osteoporotic fragments in a stable manner and provide a trough for the cancellous bone which fills in the defect.



Fig. 424.—A Comminuted Colles' fracture of left wrist, 1 one month's duration. B, Eight months after arthrodesis of radius to scapoid and semi-lunar bones. Intercarpal motion preserved.



FIG. 4 —A—Lateral view of comminuted fracture of right wrist (same patient as Fig. 434). B—Anterior-posterior view of radius reconstructed and held in position by fine stainless steel wire. C—Medial view of radius reconstructed and held in position by fine stainless steel wire.

Resection of the Distal End of the Ulna

Resection of the ulna does not restore the normal mechanics or contour of the wrist but is entirely compensatory, being based upon the tenet that the disability, i.e., pain, limitation of rotation, and deformity arises chiefly from the distal radio-ulnar articulation. If the reduction of the radial fracture is satisfactory and the traumatic arthritis of the radio-ulnar joint is the major source of disability resection of the distal end of the ulna (p 597) will suffice. This is a simpler procedure, the postoperative disability is slight and of short duration, and the end result definitely satisfactory. For the ordinary malunited Colles fracture, the ulna frequently is resected as a supplement to one of the methods described above and below

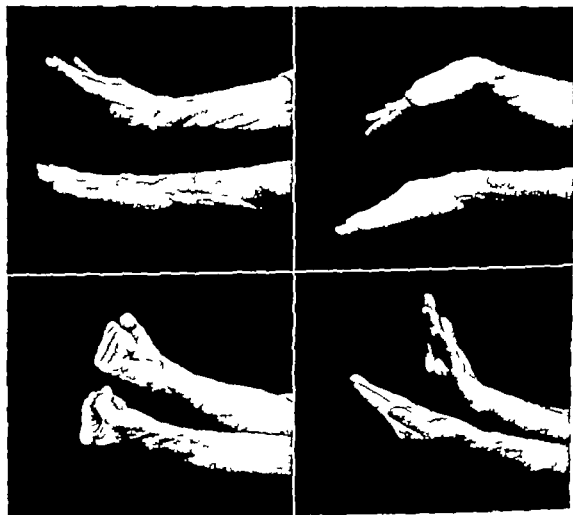

Fig. 424.—Same patient as Figs. 422 and 423. Patient has two serviceable wrists with relatively little disability considering magnitude of injuries. A little flexion and extension remain in intercarpal joints of left wrist, despite fusion of radiocarpal joint.

In 1944 Boyd and Stone studied the results of resection of the distal end of the ulna. There were 22 resections, two of which were bilateral, performed by various members of the staff at Campbell Clinic. In no case did resection of the lower end of the ulna increase the disability of the wrist. In all those wherein radial shortening was present, the cosmetic appearance of the wrist was improved. In those wherein no radial shortening was present, the absence of the head of the ulna was more noticeable, as no deformity was present before the

operation. The absence of the head of the ulna altered the appearance of the wrist, but this was of little cosmetic importance. The muscle power in the wrist and the grip in the hand were slightly diminished, though to a much less degree than one would expect. Motion in the wrist, particularly pronation, supination, ulnar deviation and in some cases, dorsiflexion, was improved.

Arthrodesis

All of the procedures described for malunited Colles' fractures are designed to preserve motion in the wrist, and pronation and supination of the forearm. If the fracture is situated close to the articular surface, and is complicated by marked osteoporosis or severe comminution of the distal radial fragment, a satisfactory movable wrist cannot be obtained, and arthrodesis or fusion is the logical solution to the problem. Because of the associated radio-ulnar disproportion in length, and the traumatic arthritis of the distal radio-ulnar joint, resection of the distal end of the ulna is usually combined with arthrodesis.

Mere intra-articular arthrodesis of the proximal row of carpal bones to the radius is inadequate. This is usually only the first step in an arthrodesis which includes a substantial graft extending from the dorsum of the carpus proximally onto the dorsal surface of the radius. The techniques of arthrodesis are described in Chapter XV.

Malunion of Reversed Colles Fracture (Smith's Fracture)

In reversed Colles' fractures, or union with the distal fragment of the radius in slight flexion, the deformity may be commensurate with good function. Surgery is indicated only when the distal fragment is united in extreme flexion and motion is materially limited. The principles of correction are similar to those employed in malunited Colles fractures, differing only in that the lower extremity must be replaced posteriorly instead of anteriorly to restore the normal plane of the wrist joint. The intramedullary bone graft procedure (p 587) is particularly appropriate.

Derangement of the Distal Radio-ulnar Joint

Many of the entities responsible for derangement of the distal radio-ulnar joint will be considered herein. Since malunited Colles fracture is the most common offender the entire discussion is placed here to avoid repetition in other sections of the text.

The distal radio-ulnar joint functions primarily to stabilize pronatory and supinatory movements of the forearm the radius rotating on the distal end of the ulna. Except for the ulnar side, the head of the ulna is completely covered with articular cartilage to coincide with the sigmoid cavity of the radius. The integrity of this articulation is maintained by the ulnar collateral ligament, which extends distally from the tip of the styloid process of the ulna, and by the triangular fibrocartilage, which attaches to the base of the styloid process and to the margin of the sigmoid cavity of the radius. Further stability is added by the anterior and posterior radio-ulnar ligaments, and by the action of the pronator quadratus muscle. Disability in this joint consists of pain, limitation of pronation and supination, weakness of grip, and, frequently deformity. The last is usually manifested by a dorsal prominence of the distal end of the ulna. In the presence of a disproportion or relative increase in length of the ulna over the radius, the hand and wrist will be maintained in a position of radial deviation.

Darrach and Milch have been particularly interested in derangement of the distal radio-ulnar joint. We have drawn heavily from their experience in the preparation of the subsequent section.

Disability at the radio-ulnar joint may be classified as follows

1 Laxity subluxation or dislocation secondary to rupture of ligamentous structures.

2 Derangement of the joint secondary to malalignment, angulation or disproportion in length of the radius and ulna.

3 Arthritis secondary to trauma, congenital abnormalities, or other causes.

The surgical treatment of derangements of the distal radio-ulnar joint will be considered in the light of the above classifications.

Repair of the Ligamentous Structures

Rupture of the ligamentous structures about the distal radio-ulnar joint or an isolated fracture of the styloid process of the ulna may allow laxity of the joint, associated with recurrent subluxation or a dislocation. Moderate laxity of this joint is not incompatible with satisfactory function, particularly if the occupation of the patient does not necessitate forceful supination and pronation of the forearm. Repair or reconstruction of the ligaments is indicated in the presence of extreme laxity of the distal radio-ulnar joint or a persistent dislocation of the joint of less than six weeks' duration. Subluxation or dislocation of longer duration is usually accompanied by well-developed arthritic changes, incident to the trauma. Operations upon the soft tissue may stabilize the joint but will not eliminate the arthritic changes. Limitation of pronation and supination may follow as a result of fibrosis and arthritis as a consequence, the ulna will not rotate smoothly in the fascial loop. Or on the other hand, soft tissue stabilization may not be adequate, allowing recurrence of the subluxation.

Repair or reconstruction of the ligaments of the radio-ulnar joint is not indicated as a primary procedure in the presence of any malalignment angulation, or discrepancy in length of the two bones. Milch has particularly stressed the fact that bony relationships must be normal or must be re-established before any soft tissue operations are undertaken.

If one adheres to these indications and contraindications, the ligaments should be reconstructed in only a small group of cases. Preservation of this joint followed by residual pain, stiffness and rigidity is worse than the slight instability and weakness which may be associated with resection of the distal end of the ulna. We may make an exception to this rule in cases of young children. Preservation of the distal ulnar epiphysis and the stability afforded by the distal end of the ulna is desirable. Further incongruity or differences in contour at the radio-ulnar joint will be better compensated for and produce fewer symptoms than in adults.

Milch in 1926 described an operation wherein a fascial strip was utilized not only to restore the action of the triangular ligament, but to reinforce either the anterior or posterior radio-ulnar ligaments.

Technic (Milch)—A one-inch incision is made along the medial border of the ulna one-half inch above the tip of the styloid process. The radius is exposed through a second longitudinal incision slightly medial to the groove for the abductor hallucis longus muscle. By blunt dissection, a tunnel is created along the anterior surface of the pronator quadratus muscle beneath

all the flexor tendons, from the ulnar to the radial side of the wrist. In a similar manner, a dorsal tunnel is also made beneath the extensor tendons to the lateral surface of the radius. Guide sutures are passed through these tunnels. An incision is then made on the ventral surface of the wrist between the tendons of the flexor carpi radialis and flexor pollicis longus muscles at the level of the previous incisions. A hole is now drilled through the radius in a posterior and lateral direction and a guide suture is drawn through this hole from the radial incision. In a similar manner a dorsal incision is made over the radius between the tendons of the extensor pollicis longus and extensor communis digitorum muscles, a second hole is drilled through the radius in an anterior and lateral direction, and a guide suture passed through this hole from the radial incision.

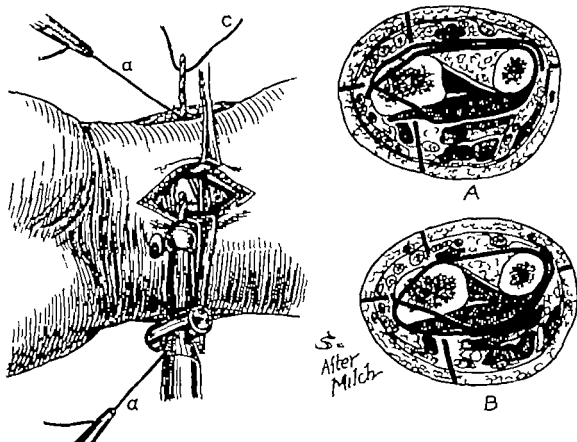

Fig. 439.—Operation for dislocation of distal radio-ulnar joint (technic, Milch). "Ventral incision showing pronator quadratus with guide suture *a* running across it and emerging at the radial and ulnar incisions. The bone drill emerging at the radial incision is being threaded with guide suture *c*. A Schematic drawing showing lines of incision and arrangement of fascial graft for posterior dislocation of ulna. B Schematic drawing showing lines of incision and arrangement of fascial graft for anterior dislocation of ulna." (Redrawn from Milch, Henry. *Am. J. Surg.* 1: 141 1926.)

A strip of fascia lata eight inches long and one inch wide is next removed from the outer aspect of the thigh and folded lengthwise on itself, the smooth gliding surface being turned outward. By means of a guide suture this strip is drawn through one of the channels in the radius, thence around the neck of the ulna, and out through the second channel at the radial incision. With the hand in mid pronation, the head of the ulna is approximated closely to the sigmoid cavity by the fascial band and the free ends of the sling are crossed and sutured.

If the dislocation of the ulna is posterior a new posterior radio-ulnar ligament is formed by passing the longer end of the fascial strip beneath the

extensor tendons to the ulnar incision. With the hand in extreme pronation, the end is sutured to the head of the ulna on a plane slightly distal to that of the newly made sling. For anterior dislocation, the end of the strip is passed beneath the flexor tendons to the ulnar incision and sutured to the anterior surface of the head of the ulna, while the hand is held in extreme supination.

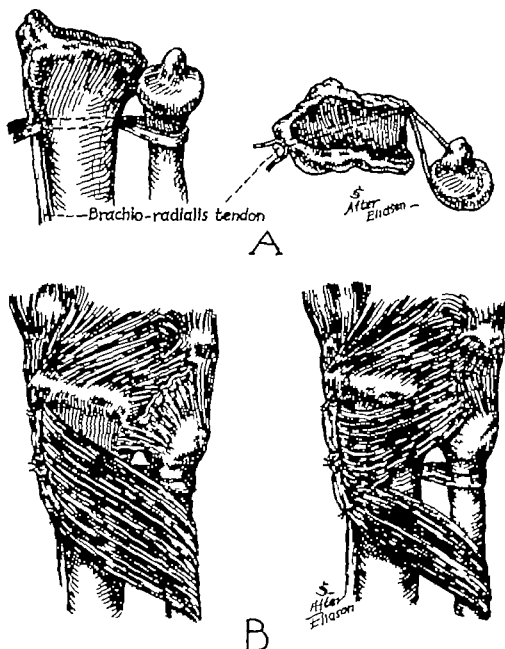

Fig. 430.—Elisson operation for dislocation of inferior radio-ulnar joint. A, Method of constructing artificial orbicular ligament to maintain distal end of ulna in close contact and proper relationship to radius. The two loose ends of fascia lata are passed through a drill hole in radius and sutured about the brachioradialis tendon. B, Plication of anterior ulnar ligament and transference of distal portion of pronator quadratus muscle. (Redrawn from Elisson, M. L. *Ann. Surg.* 96: 27, 1932.)

After Treatment.—The wrist and hand are immobilized in a cast for ten days to two weeks, or until healing is complete. Gentle passive and active exercises are then begun.

Although this is a rather extensive operation, the ligaments are restored completely.

Eliaeson influenced by the Milch technic, utilized a simple sling of fascia to simulate the attachment and action of the triangular ligament. The two ends of the sling are passed transversely through a drill hole in the radius to the lateral side of the wrist. The anterior and posterior radio-ulnar ligaments are plicated.

Technic (Eliaeson) —The lower ends of the radius and ulna are approached through a lateral and medial incision, respectively. Two loops of heavy silk are drawn around the ulna with an aneurysm needle and the ulna is dislocated forward. The radius is now drilled in an oblique direction from its posterior and ulnar aspect forward and outward, the drill penetrating the outer radial cortex one and one-half inches above the styloid process. A strip of fascia lata eight inches long and one and one-half inches wide is removed from the thigh and passed about the ulna, forming a sling. The two ends of the strip are next inserted separately through the drill hole in the radius and drawn taut, bringing the ulna in proper relation with the radius. The ends of the strip are then passed around the tandon of the brachioradialis muscle close to its insertion and fastened together with sutures. Through the ulnar incision, the anterior radio-ulnar ligament is incised and the edges are overlapped and plicated with interrupted chromic catgut sutures. To facilitate approximation between the two bones, the distal half of the ulnar attachment of the pronator quadratus muscle is detached from the ulna, shifted distally, and sutured over the joint. The posterior radio-ulnar ligament is incised and plicated with chromic catgut sutures.

Technic (Lowman) —See Madelung's Deformity Chapter XXV

Correction of Malalignment, Angulation, or Disproportion in Length of the Radius and Ulna

Disturbances of the distal radio-ulnar joint incident to malalignment or angulation of the radius or ulna ordinarily cause little disability, if the primary deformity is corrected. In cases of long standing wherein marked arthritic changes of the radio-ulnar joint are present, resection of the distal end of the ulna (p 597) may be necessary.

Protrusion of the head of the ulna beyond its normal articulation with the sigmoid cavity of the radius and consequent impingement upon the carpus may be caused by a variety of factors, three of the common ones being malunion of Colles' fracture, malunion or ununion of fractures of the radius, and cessation or abnormality of growth of the distal radial epiphysis. There are three possible modes of attack upon this problem: (1) restoration of the length of the radius, (2) shortening of the ulna and (3) resection of the distal end of the ulna.

The relative merits of the various procedures applicable to malunion of Colles' fractures, and their indications and contraindications are described above. In ununion of fractures of the radius or malunion of fractures with overlapping of the fragments, not associated with fracture of the ulna, radial shortening produces a derangement or abnormal relationship of the articular surfaces of the radio-ulnar joint. If the shortening is pronounced the distal radio-ulnar joint may become dislocated secondarily. In cases of long standing the soft tissue structures may contract to such an extent that the normal radial length cannot be restored at operation, even after thorough mobiliza-

tion of the radial fragments. Rather than attempt to bridge the defect in the radius and restore normal radial length, it is simpler to resect the distal end of the ulna and bone graft the shortened radius with the two fragments in apposition.

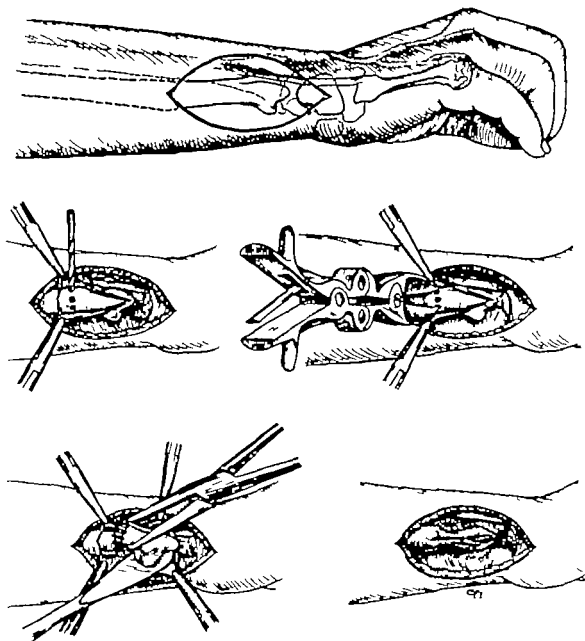

FIG. 431.—Resection of distal end of ulna. *A*, Exposure. *B*, *C*, Holes drilled through cortex of ulna to facilitate division with bone-biting forceps. This technic prevents crushing and fracturing of the bone. *D*, Fragment turned out of wound to allow division of soft tissue structures. *E*, Periosteal envelope and ligaments reefed and plicated to stabilize resected end of bone.

A similar problem arises in severe flexion contracture of the wrist, as in Volkmann's contracture, or in untreated rheumatoid arthritis. To correct the flexion deformity and arthrodese the wrist, partial resection of the carpus and the lower end of the radius is often necessary. Shortening of the radius and carpus produces a discrepancy in ulnar length which requires resection of the lower end of the ulna. Pronation and supination are possible following fusion of the radius to the carpus combined with this procedure.

Resection of the distal end of the ulna was first performed by Darrach at the suggestion of Dwight in 1910. The operation was originally employed for an old dislocation of the ulnar head, associated with a fracture of the distal end of the radius. Since that time, it has been used alone or in combination with other procedures for a variety of conditions.

Resection of the Distal End of the Ulna (Darrach).—The distal end of the ulna is exposed by a medial longitudinal incision (p 187). The periosteum is reflected from the lower portion of the ulna with care to avoid intrusion upon the adjacent spaces. The bone is severed obliquely at a point approximately one inch from its distal end. The distal fragment is then turned outside the wound to allow division of the capsule close to the articular cartilage. The styloid is divided at its base, the ulnar collateral ligament being left attached. The latter together with the periosteal envelope provides a firm attachment which prevents laxity.

FIG. 432.—A. Disproportion in length of radius and ulna secondary to injury of distal radial epiphysis. B. After resection of distal end of ulna. Unless child is approaching end of growth period, cuff resection of Mallet would be preferable.

After Treatment.—No immobilization is required. The patient is allowed to begin active exercises the day after operation.

Darrach has observed that the bone within the periosteal envelope usually regenerates in some measure varying from a mild excrecence of bone on the lower end of the ulnar fragment to an almost complete union with the styloid process. The ulnar head is never re-established. As a rule rotary movements are restored after a few weeks, and the pain and deformity are relieved.

With abnormality or cessation of growth of the distal radial epiphysis, the ulna is lengthened proportionately, perhaps impinging upon the carpus, in

growing children especially the stability afforded by the distal end of the ulna should be preserved. As an alternative to resection of the distal end of the ulna with the epiphysis Milch has described a cuff resection of the ulna, whereby the latter is shortened sufficiently to allow the head of the ulna to coincide with the sigmoid cavity of the radius. If prevention of further growth is desirable, the cuff resection may include the distal ulnar epiphysis. Ordinarily, the procedure is carried out one inch proximal to the head of the ulna, a segment of the shaft proportionate to the discrepancy in length of the two bones being resected.

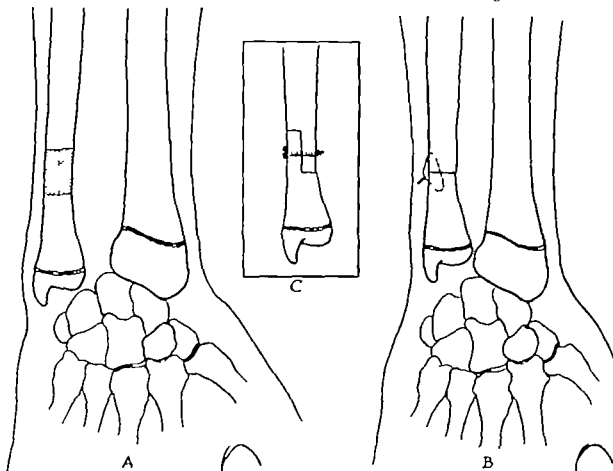

Fig. 433.—Cuff resection of ulna (Milch). A Shaded area represents bone to be resected. B, Ends of ulna apposed, correcting disproportion in length of radius and ulna. C More stable fixation secured by step-cut procedure and fixation with one screw.

Cuff Resection of the Ulna (Milch)—The distal end of the ulna is exposed by a two and one half to three inch incision on the medial aspect (p 187). With a Gigli's saw a segment of bone of appropriate length (three-fourths to one inch) is resected. The wrist is then placed in proper alignment and the ends of the fragments are apposed and fixed by a wire loop. (In adults, particularly a little better fixation can be secured by step-cutting the bone and fixing the fragments with a screw.)

After Treatment.—The forearm is immobilized in a sugar tong splint for three to four weeks at the end of that time union is usually solid, and active exercises may be instituted.

Arthritis

In arthritis of the radio-ulnar joint, pronation and supination are painful and usually restricted. These symptoms are accompanied by weakness in the grip. If the pain and limitation of motion are sufficiently severe to handicap

the patient in his work, resection of the lower end of the ulna is indicated. As the painful joint is removed, pain is relieved. Pronation and supination are usually materially improved and may return to normal. The weakness in the hand also improves.

In ankylosis of the distal radio-ulnar joint, pronation and supination are lost. In order to restore these motions, an arthroplasty of the joint or resection of the lower end of the ulna is necessary. The results of arthroplasty of this joint are usually unsatisfactory, resection is by far the simpler procedure, and the end results are better.

In the correction of Madelung's deformity, resection of the lower end of the ulna may be combined with an osteotomy of the lower end of the radius.

WRIST AND HAND

Malunion of the Carpal Bones

In malunited fractures of the carpal bones, surgery is not warranted merely for the restoration of anatomic alignment. Usually, the pathologic condition is either nonunion or dislocation (pp 696-304). In a few cases fusion of the wrist (Ch. XV) or excision of one or more carpal bones (p 698) may be required. Approximately 50 per cent of normal motion may be restored by excision of these bones.

Malunion of the Metacarpal Bones

Because of the difficulty of maintaining reduction, malunion of fractures of the metacarpal bones is comparatively common. The disability, however, is seldom so severe as to necessitate surgery.

Technic.—The fracture line is approached through a dorsal longitudinal incision and the union is separated with an osteotome. The medullary cavity of each fragment is then reamed out with a small drill. A homogenous bone peg is inserted into the medulla of one fragment and the other fragment is reduced onto the protruding portion of the graft. If the neck of the bone is fractured, a small hole is drilled into the head from the fractured surface and the head of the bone is reduced onto the graft.

After Treatment.—A malleable aluminum splint is applied from the tip of the finger well up the forearm. Immobilization is continued for a period of three or four weeks.

MALUNION OF FRACTURE-DISLOCATION OF CARPOMETACARPAL JOINT OF THE THUMB (BENNETT'S FRACTURE)

Malunited fractures through the shaft of the first metacarpal bone are seldom so disabling as to require surgical intervention. This is also true of fractures through the base of this bone which do not involve the carpometacarpal joint. Fractures of the proximal articular surface of the metacarpal bone of the thumb however may be severely disabling particularly for a manual laborer. In Bennett's fracture a small triangular segment of bone consisting of one-third to one-half of the articular surface is separated from the shaft. The posterior half of the articular surface together with the remainder of the metacarpal bone dislocates posteriorly. If the treatment of the fresh fracture has been inefficient some degree of displacement remains and the gap between the two fragments is filled with fibrous tissue and callus.

In relatively recent cases, treatment consists of open reduction, excision of the callus and fibrous tissue, replacement of the fragment and fixation by one or more wire nails.

In the older fractures, the carpometacarpal joint is unstable, allowing to-and-fro motion of the metacarpal bone on the greater multangular in these, disability may be rather pronounced, both from the instability and from the arthritic changes which follow.

In the presence of advanced arthritic changes, arthrodesis of the carpometacarpal joint is the procedure of choice. Although this does not restore a normal thumb, the symptoms are relieved and motion in the remaining joints is sufficient to provide a fairly functional member.

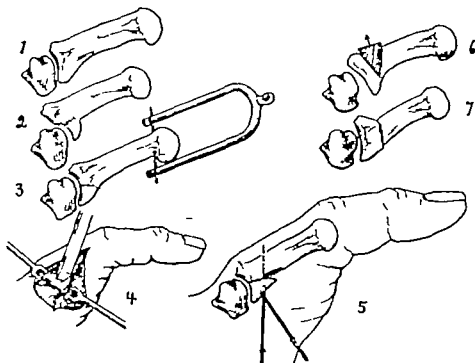

Fig. 424—Bunnell's technique for malunited Bennett's fracture (1, 2, and 3 represent technique for fresh fractures not applicable to this section). 4 and 5 In relatively recent malunions, bone exposed through L-shaped incision, malunion broken up, and fragments replaced and fixed by stainless steel pins. 6 For malunion of long standing, cuneiform wedge of bone removed as indicated by shaded area. 7 Restraining hook of metacarpal bone re-established by wedge osteotomy. (From Bunnell, G. *Surgery of the Hand*, Philadelphia, 1944 J. B. Lippincott Co.)

Bunnell suggests another approach for cases wherein instability is pronounced and arthritic changes are of slight degree. To provide better stability a cuneiform wedge of bone is removed from the dorsal aspect of the base of the metacarpal bone; the distal fragment is then tilted backward and allowed to unite in this position. By this procedure the projecting anterior edge of the base of the metacarpal bone is again in a position to hook over the front of the greater multangular bone, and thus prevent backward subluxation of the metacarpal bone on the greater multangular bone.

Malunion of the Phalanges of the Fingers

In the phalanges, following osteotomy and correction of the deformity a banno splint or other form of apparatus, with rubber band, skeletal or pulp traction to the finger is required until union is solid.



Fig. 435.—A Malunited fracture of metacarpal bone with marked dorsal bowing. B Restoration of length and alignment following insertion of intramedullary peg.

can cause disability from interference with normal action of intrinsic muscles.

FIG. 484.—A Malunited fracture of humerus. B Satisfactory result after intramedullary bone peg.

The results from operations for malunited fractures of the hand are likely to be disappointing, since there is usually some limitation of motion in adjacent joints from operative trauma and immobilization, and a consequent tenosynovitis.

In old fracture-dislocations of the proximal finger joints, function may occasionally be restored by arthroplasty. For fracture-dislocations of the middle or distal finger joints of long standing restoration of motion by reconstruction procedures is unlikely, usually, arthrodesis with the finger in a functional position is preferable.

The conscientious surgeon will often make every attempt to save a finger which is almost hopelessly mangled. We agree with this policy. In many cases despite malunion associated with extensive cicatrices and stiffness or rigidity of the joints, function is sufficient to warrant preservation of the member. On the other hand, a finger which is beyond salvation by reconstructive measures and is an impediment to ordinary activities had best be amputated preferably through the middle finger joint. The thumb is an exception to this rule. Usually any thumb is preferable to none at all.

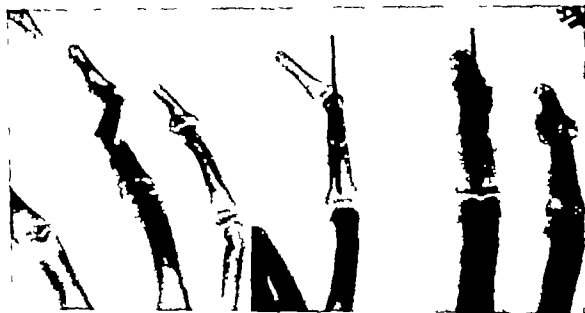

Fig. 427.—Malunited fracture of middle phalanx with ankylosis of distal phalangeal joint from soft tissue injury and infection. Motion preserved in middle finger joint. Reduction and fixation with intramedullary metallic pin. This technic not applicable if distal finger joint is normal.

References

- Barnard, L., and Strubbs, S. G. Styloidectomy of the Radius in the Surgical Treatment of Non Union of the Carpal Navicular. A Preliminary Report, *J Bone & Joint Surg* 30-A: 98, 1948.
- Bennett, George E.: Discussion of Paper of Willis G. Campbell on Malunited Colles' Fractures, *J A. M. A.* 109 1107, 1937.
- Blount, W. P. Blade-Plate Internal Fixation for High Femoral Osteotomies, *J Bone & Joint Surg* 25 319, 1943.
- Boguar: Quoted from Ellason: *Ann. Surg.* 96 28, 1932.
- Boyd, Harold B.: The Treatment of Malunited Fractures of the Ankle, *Am. Acad. Orthop. Surgeons, Lect., Reconstruction Surgery of the Extremities*, Ann Arbor Mich. 1944, J. W. Edwards.
- Boyd, H. B., and Knight, R. A. Fractures of the Astragalus; *South. M. J.* 35 160 1942.
- Boyd, Harold B., and Stone, Mario M.: Resection of the Distal End of the Ulna *J Bone & Joint Surg.* 26 313 1944.

- Brett A. L. Operative Correction of Genu Recurvatum, *J Bone & Joint Surg* 17 234, 1935.
- Bunnell, Sterling: *Surgery of the Hand*, Philadelphia, 1944 J. B. Lippincott Co.
- Campbell Willis C. *A Textbook of Orthopedic Surgery* Philadelphia, 1930, W. B. Saunders Co.
- Malunited Colles' Fractures, *J. A. M. A.* 109 110, 1937
- Malunited Fractures, *Surg. Gynec. Obst.* 68 466, 1938
- Malunited Fractures and Unreduced Dislocations About the Elbow *J. A. M. A.* 92 122, 1929
- Carnack, J. C. and Hallock Halford Tibiotarsal Arthrodesis After Astragulectomy A Report of Eight Cases, *J Bone & Joint Surg* 29 476, 1947
- Conn, Harold R. The Treatment of Fractures of the Os Calcis, *J Bone & Joint Surg* 17 392, 1935.
- Darrach, W. Anterior Dislocation of the Head of the Ulna, *Ann. Surg.* 56: 602, 1912.
- Habitual Forward Dislocation of the Head of the Ulna, *Ann. Surg.* 57 923, 1913.
- Darrach W. Colles' Fracture, *New England J Med.* 226 594, 1942.
- Darrach, W. Forward Dislocation at the Inferior Radio-Ulnar Joint, with Fracture of the Lower Third of the Shaft of the Radius, *Ann. Surg.* 58 801 1912
- Darrach, W., and Dwight, K.: Derangements of the Inferior Radioulnar Articulation, *Med. Rec.* 87: 708 1915
- Durman Donald O. Discussion of Paper of Willis C. Campbell on Malunited Colles Fractures, *J. A. M. A.* 100 1108 1937
- Eliason E. L. An Operation for Recurrent Inferior Radioulnar Dislocation *Ann. Surg.* 96 97 1932.
- Galle, W. E.: Subastragalar Arthrodesis in Fractures of the Os Calcis, *J Bone & Joint Surg* 25 731, 1943.
- Ghormley R. K., and Mox, R. J. Fractures of the Wrist. A Review of 176 Cases, *Surg. Gynec. Obst.* 56 377 1932.
- Hallock Halford Arthrodesis of the Ankle Joint for Old Painful Fractures, *J Bone & Joint Surg* 27 49 1945
- Hart, V. L. Arthrodesis of the Foot and Ankle in Military Surgery, *Am. Acad. Orthop. Surgeons*, Lect., Reconstruction Surgery of the Extremities Ann Arbor Michigan, 1944, J. W. Edwards.
- Henderson M. R. and Stuck, W. G. Fractures of the Ankle Recent and Old, *J Bone & Joint Surg* 15 882, 1933.
- Inelan A. B. A Clinical Case of Bad Union of Colles Fracture and the Significance of Its Orthopedic Repair *Cir. ortop. y traumatol.* 4 63, 1936.
- Key J. Albert and Conwell, H. Earle: *The Management of Fractures, Dislocations and Sprains*, ed. 4 St. Louis, 1940 The C. V. Mosby Co.
- Knight, Robert A. Treatment of Fractures of the Tibial Condyles, *South. M. J.* 33 46 1945
- Lexer Erich Die gesamte Wiederherstellungschirurgie zugleich 2. Aufl., Leipzig, 1931 Johann Ambrosius Barth.
- Lippmann R. K.: Laxity of the Radio-Ulnar Joint Following Colles Fracture *Arch Surg.* 35 179 1937
- Little, Norman Sudeck's Atrophy *M. J. Australia* 1 263, 1939 *Abstr., Year Book of Industrial and Orthopedic Surgery* 1940
- Mercer, Walter: *Orthopedic Surgery* Baltimore, 1936, Wm. Wood & Co., p. 79
- Meyerding Henry W. Malunion of the Radius and Ulna Preventing Closing of the Hand and Flexion of the Wrist, *S. Clin. North America* 12 874, 1932.
- Milch, Henry Cuff Resection of the Ulna for Malunited Colles Fracture, *J Bone & Joint Surg* 23: 311, 1941.
- Milch, H.: So-Called Dislocation of the Lower End of the Ulna, *Ann. Surg.* 116 252, 1912.
- Milch, Henry Dislocation of the Inferior End of the Ulna, *Am. J Surg* 1: 141 1926.
- Miller, O. L., and Baker L. D.: Fractures and Fracture Dislocations of the Astragali, *South. M. J.* 32 125 1939
- Mumford, E. B. Roentgenotherapy in Acute Osteoporosis *J Bone & Joint Surg* 20 949 1938.
- Schumm, Herman C. Malunited Fractures About the Hip, *Am. Acad. Orthop. Surgeons*, Lect., Reconstruction Surgery of the Extremities, Ann Arbor Michigan, 1944, J. W. Edwards.
- Scudder Chas. L. *The Treatment of Fractures*, Philadelphia, 1926, W. B. Saunders Co.
- Speed, J. S., and Boyd, H. B.: Treatment of Fractures of the Ulna with Dislocation of the head of the Radius (Monteggia Fracture) *J. A. M. A.* 115: 1609, 1940.
- Speed J. S., and Knight, Robert A. The Treatment of Malunited Colles Fractures, *J Bone & Joint Surg.* 27 361 1945
- Speed, J. S., and Boyd, H. B. Operative Reconstruction of Malunited Fractures About the Ankle Joint, *J Bone & Joint Surg* 18 270, 1936.
- Fractures About the Elbow *Am. J Surg* 38 727 1937

- Steindler Arthut, and Marrer John Louis: The Traumatic Deformities and Disabilities of the Upper Extremity, Springfield, Illinois, 1916 Charles C Thomas.
- Sutherland, Ross, and Rowe, M. J., Jr: Metal Block Replacement of Bone Deficiency A Preliminary Report on an Operative Correction for Genu Recurvatum, J Bone & Joint Surg 26 118, 1944.
- Sutherland, Ross, and Rowe, M. J., Jr: Tibial Epiphysiotomy for Severe Genu Recurvatum, Surgery 10 927 1941.
- Taylor G. W., and Parsons, C. L.: The Role of the Discus Articularis in Colles Fracture, J Bone & Joint Surg 20: 140, 1938.
- Thornton, Lawson A Plastic Operation for Reduction of Old Transverse Fractures of the Distal End of the Radius, Healed With Displacement and Deformity, Surg Gynec. Obst. 42 844 1926.

CHAPTER X

DELAYED UNION AND NONUNION OF FRACTURES

Although the physiologic and pathologic differences between delayed union and nonunion are those of degree only, the indications for operation and the procedures followed are entirely different. Since a number of factors are involved in the process of consolidation of a fracture, one cannot fix an arbitrary time when a given fracture should unite, nor any definite period at which a state of nonunion may be said to exist. Union is regarded as delayed when healing does not progress at the rate anticipated for the location and type of the fracture. So long as there is evidence either clinically or roentgenographically, that the process of repair has not ceased, the solidification of the fracture should be regarded as delayed.

As a rule a fracture should not be considered ununited until the process which is responsible for the condition is complete and osseous union is obviously impossible or highly improbable. The ultimate status may be one of three types: (1) a typical pseudarthrosis; (2) fibrous union, with osteoporosis of the fragments, or with atrophy of diaphysis and (3) fibrous union with sclerosis of bone.

(1) A typical pseudarthrosis is characterized by the formation of a shallow cup usually on the proximal fragment, which apparently is the result of greater functional stimulation of this fragment. Comminuted fragments are frequently fused into the periphery of the cup. Callus or new bone forms on each fragment, rather than across the line of fracture, obliterating the medullary canal. This bone is sclerosed and of an inferior quality comparable to dense scar tissue. (2) Fibrous union with osteoporosis is characterized by rapid, irregular absorption of lime salts as evidenced by mottling of the fragments. The pathologic process extends a considerable distance from the site of fracture on each fragment, and is apparently produced by a vasomotor phenomenon of the sympathetic nervous system as a reflex instigated by acute trauma. After every fracture there is more or less absorption of the ends of the fragments, with increased circulation, probably from the same cause. In other words, the extreme osteoporosis associated with nonunion may be regarded as a natural process of healing which becomes exaggerated to a pathologic degree. Bone atrophy of diaphysis is manifested by the paleness of the osseous structure and a diminution of the transverse diameter. The fragments also lose their natural contours, assuming a conical shape. The marrow is increased at the expense of the cortex, which becomes thinner than normal. At operation, excessive fatty infiltration of the marrow is observed. Bone atrophy of diaphysis progresses with the passage of time, from loss of functional stimulation to cellular activity which maintains the normal size of the bone. (3) Sclerosis of the ends of the fragments for varying distances adjacent to the fracture constitutes a most serious obstacle to the induction of union by means of bone grafts. Excessive callus of poor quality is frequently associated with increased density of the fragments. Both the bone and the adjacent excessive scar tissue are relatively avascular.

In fractures of the shafts of the long bones usually six months elapse from the time of the fresh fracture until nonunion is established. The interval varies,

Fig. 438.—A Typical pseudarthrosis of lower third of humerus, with shallow cup on proximal fragment. B Solid union after onlay bone graft dimension of bone increased.

Fig. 439.—A Nonunion of fracture of humerus with marked osteoporosis of fragments. B Solid union six months after operation.

however union has been secured after a much longer period, especially following some local complication, as infection. In contrast, a definite status of non union can exist after two months in central fractures of the neck of the femur.

Certain salient facts regarding delayed union or nonunion are worthy of consideration.

Rarely is there definite clinical evidence of a constitutional factor in non union or delayed union. In 1923, Campbell called attention to the influence of multiple fractures on these conditions. Just how the number of fractures affects union is speculative, although the explanation may be that nature is unable to meet the excessive demand for bone production.

Fig. 440.—Ununited fracture of humerus in patient aged fifty-two years, with atrophy of disease, as evidenced by cone-shaped fragments and thinning of cortex. Solid union after only bone graft.

As a rule sclerosis of bone results from a local pyogenic lesion, or other local causes, or it may be only a local manifestation of a constitutional disease, as syphilis. Again, the lesion may be of undetermined origin, resembling Albers-Schonberg's disease, or marble bones. In any event the bone is hard, dense, and deficient in circulation and osteogenetic powers.

In children differences in the structure of bones may be caused by constitutional or local disturbances. The constitutional factor cannot be explained, but the local disturbance may be due to an embryologic deficiency as found in congenital bowlegs or in so-called congenital fractures.

Fig. 441—A Nonunion with sclerotics of fragments from infection of compound fracture. B After first stage, reaction of sclerotic bone preliminary to massive sliding graft. (Case of Dr. Dana Street, Kennedy General Hospital, Memphis, Tenn.)

however, union has been secured after a much longer period, especially following some local complication, as infection. In contrast, a definite status of non union can exist after two months in central fractures of the neck of the femur.

Certain salient facts regarding delayed union or nonunion are worthy of consideration.

Rarely is there definite clinical evidence of a constitutional factor in non union or delayed union. In 1923 Campbell called attention to the influence of multiple fractures on these conditions. Just how the number of fractures affects union is speculative although the explanation may be that nature is unable to meet the excessive demand for bone production.

FIG. 440.—Ununited fracture of humerus in patient aged fifty two years, with atrophy of distal, as evidenced by cone-shaped fragments and thinning of cortex. Solid union after onlay bone graft.

As a rule, sclerosis of bone results from a local pyogenic lesion, or other local causes, or it may be only a local manifestation of a constitutional disease, as syphilis. Again, the lesion may be of undetermined origin resembling Albers-Schonberg's disease, or marble bones. In any event, the bone is hard dense, and deficient in circulation and osteogenetic powers.

In children, differences in the structure of bones may be caused by constitutional or local disturbances. The constitutional factor cannot be explained but the local disturbance may be due to an embryologic deficiency as found in congenital bowlegs or in so-called congenital fractures.

Fig. 441.—4. Nonunion with scleroses of fragments from infection of compound fracture. B. After first stage, reaction of sclerotic bone preliminary to massive sliding graft. (Case of Dr. Dana Street, Kennedy General Hospital, Memphis, Tenn.)

however union has been secured after a much longer period, especially following some local complication, as infection. In contrast, a definite status of nonunion can exist after two months in central fractures of the neck of the femur.

Certain salient facts regarding delayed union or nonunion are worthy of consideration.

Rarely is there definite clinical evidence of a constitutional factor in nonunion or delayed union. In 1923 Campbell called attention to the influence of multiple fractures on these conditions. Just how the number of fractures affects union is speculative, although the explanation may be that nature is unable to meet the excessive demand for bone production.

Fig. 440.—Ununited fracture of humerus in patient aged fifty-two years, with atrophy of diaphysis, as evidenced by cone-shaped fragments and thinning of cortex. Solid union after onlay bone graft.

As a rule sclerosis of bone results from a local pyogenic lesion, or other local causes, or it may be only a local manifestation of a constitutional disease as syphilis. Again, the lesion may be of undetermined origin resembling Albers-Schonberg's disease, or marble bones. In any event, the bone is hard, dense, and deficient in circulation and osteogenetic powers.

In children, differences in the structure of bones may be caused by constitutional or local disturbances. The constitutional factor cannot be explained, but the local disturbance may be due to an embryologic deficiency as found in congenital bowlegs or in so-called congenital fractures.

to fractures with delayed union wherein the position and alignment are comparatively normal. The prime advantages of the Phemister procedure are obvious i.e., minimal surgery, minimal vascular disturbance, the simplicity of the operation, and the normal collapsing action of the muscle tone at the fracture site. If because of malposition, dissection must be rather extensive, the routine onlay bone-graft procedure is probably more suitable. In lieu of the use of a cortical graft from the opposite tibia bone from the bone bank may be used for the cortical portion, supplemented by fresh cancellous bone or, all the grafts may be removed from the ilium. By these techniques, the jeopardy to the opposite leg is obviated and early ambulation with crutches is permissible.

Technic (Phemister).—In exposure of the bone, dissection of the periosteum and soft tissue structures from the fracture site should be restricted to a minimum. If the host bone is uneven, the protruding portions are chiseled away to create a level surface for contact with the cortical graft. The fibrous intermedialy callus is undisturbed. (Bony union takes place between the fragments and graft. The intermedialy callus, under protection from trauma, is replaced by bone or if a pseudarthrosis is present the cavity between the fragments eventually fills in with callus.) The fracture site is bridged by an ordinary whole-thickness onlay graft or by two smaller grafts. Cancellous bone is applied to the exposed fracture line on both sides of the graft. The onlay bone graft is maintained in relation with the host bone by suture of the periosteum and soft tissue structures tightly over the transplanted bone.

After Treatment.—External fixation is enforced by means of a plaster cast for two to three months, depending upon the location of the fracture, the size of the bone and the progress of the union.

Drilling of Fragments for Delayed Union

This method of inducing union is not new. Andrews, in 1919, noted that multiple drilling for nonunion or delayed union was even then an old fashioned operation. Brenard, a pioneer surgeon employed a procedure wherein six to twenty small holes were drilled obliquely through the fragments or through the fracture site. By this measure osteogenesis may be stimulated through the increased circulation to the fractured surfaces from the periphery of the bone.

The technic of drilling will be given as applied to the lower third of the leg since the operation is more often employed in this location. The same principles are appropriate however to fractures in other regions. This procedure is indicated if at eight weeks, the fracture shows little evidence of union.

Technic.—An incision three inches in length is made at the lateral border of the tibia over the fracture site. The skin is retracted medially and the subcutaneous structures are incised in a straight line down to the bone. The periosteum is stripped from the bone for a distance of one or two inches on the anterior and lateral aspects of both fragments. With a No. 30 drill, five holes are made into each fragment and across the line of fracture. Some surgeons advise dissection of the scar tissue from between the fragments; this is probably neither necessary nor advisable. The lateral surface of the tibia should be freshened and a few silver grafts of iliac bone placed across the fracture site.

In the vast majority of cases delayed union or nonunion is entirely a local problem, dependant upon the anatomy and physiology of the fractured bone, the type and degree of injury to the bone or adjacent soft tissues, and the efficiency of the treatment. Any factor, therefore, which interferes with the blood supply or the delicate process of repair contributes to delayed union or nonunion.

The treatment, also, is local. Of course, the patient should be placed in the very best physical condition, but, other than this, no constitutional treatment is of value. In a series of patients with ununited fractures Henderson, Kellogg Speed and Campbell have estimated the calcium phosphorus index and have found no abnormalities which have a bearing on nonunion. Calcium therapy is ineffectual in the treatment of either fresh fractures, or those in which a status of delayed or nonunion exists.

There is no place in surgery of the bones wherein physiologic principles are more applicable than in the management of delayed union and nonunion of fractures.

DELAYED UNION OF FRACTURES

The treatment of delayed union is largely conservative, consisting principally of efficient fixation. Function, however should be permitted to the maximum degree commensurate with fixation. In the upper extremity exercise of the fingers and of the shoulder is often the only function possible. In the lower extremity weight-bearing with the limb snugly encased in a walking cast is enforced, a definitely beneficial action on the consolidation of the fracture frequently being thus produced. This method of treatment may be continued from four to eight weeks. If the fracture is so located that motion in the knee is feasible hinges with a drop ring catch may be incorporated in the cast to allow passive motion of the knee joint.

In delayed union, open operations are of course necessary following a poor reduction to remove interposing tissue and approximate widely separated fragments. If the fracture is in an area wherein union is readily obtained, the technics described for fresh fractures may be employed.

If apposition and reduction are satisfactory and union is delayed after three months of efficient treatment, the question may arise as to the best method of procedure whether conservative measures or treatment as if nonunion were definitely established is advisable. In fractures of the upper extremity particularly of the shaft of the humerus, the social and economic status of the patient must be considered. One is often justified in undertaking more extensive and reliable procedures, rather than risk an unduly prolonged convalescence. One must bear in mind however that until at least six or eight months have elapsed there is still a possibility of securing union by continued fixation.

Only the Phemister technic of onlay bone graft without internal fixation, and the operation of drilling of the fragments will be described for delayed union. Other methods, such as friction or trauma to the ends of the fragments, are not dependable.

Onlay Bone Graft Without Internal Fixation

Phemister describes an onlay technic for the treatment of definitely established ununited fractures. His procedure we feel, is particularly applicable

to fractures with delayed union wherein the position and alignment are comparatively normal. The prime advantages of the Phemister procedure are obvious i.e., minimal surgery, minimal vascular disturbance, the simplicity of the operation, and the normal collapsing action of the muscle tone at the fracture site. If, because of malposition, dissection must be rather extensive, the routine onlay bone-graft procedure is probably more suitable. In lieu of the use of a cortical graft from the opposite tibia, bone from the bone bank may be used for the cortical portion, supplemented by fresh cancellous bone or, all the grafts may be removed from the ilium. By these techniques, the jeopardy to the opposite leg is obviated and early ambulation with crutches is permissible.

Technic (Phemister).—In exposure of the bone, dissection of the periosteum and soft tissue structures from the fracture site should be restricted to a minimum. If the host bone is uneven, the protruding portions are chiseled away to create a level surface for contact with the cortical graft. The fibrous intermediary callus is undisturbed. (Bony union takes place between the fragments and graft. The intermediary callus, under protection from trauma, is replaced by bone, or if a pseudarthrosis is present the cavity between the fragments eventually fills in with callus.) The fracture site is bridged by an ordinary whole-thickness onlay graft or by two smaller grafts. Cancellous bone is applied to the exposed fracture line on both sides of the graft. The onlay bone graft is maintained in relation with the host bone by suture of the periosteum and soft tissue structures tightly over the transplanted bone.

After Treatment.—External fixation is enforced by means of a plaster cast for two to three months, depending upon the location of the fracture, the size of the bone, and the progress of the union.

Drilling of Fragments for Delayed Union

This method of inducing union is not new. Andrews in 1919 noted that multiple drilling for nonunion or delayed union was even then an old-fashioned operation. Brenard, a pioneer surgeon, employed a procedure wherein six to twenty small holes were drilled obliquely through the fragments or through the fracture site. By this measure osteogenesis may be stimulated through the increased circulation to the fractured surfaces from the periphery of the bone.

The technic of drilling will be given as applied to the lower third of the leg, since the operation is more often employed in this location. The same principles are appropriate, however, to fractures in other regions. This procedure is indicated if, at eight weeks, the fracture shows little evidence of union.

Technic.—An incision three inches in length is made at the lateral border of the tibia over the fracture site. The skin is retracted medially and the subcutaneous structures are incised in a straight line down to the bone. The periosteum is stripped from the bone for a distance of one or two inches on the anterior and lateral aspects of both fragments. With a No. 30 drill, five holes are made into each fragment and across the line of fracture. Some surgeons advise dissection of the scar tissue from between the fragments, this is probably neither necessary nor advisable. The lateral surface of the tibia should be freshened and a few sliver grafts of iliac bone placed across the fracture site.

In the vast majority of cases, delayed union or nonunion is entirely a local problem dependent upon the anatomy and physiology of the fractured bone, the type and degree of injury to the bone or adjacent soft tissues, and the efficiency of the treatment. Any factor therefore which interferes with the blood supply or the delicate process of repair contributes to delayed union or nonunion.

The treatment, also is local. Of course, the patient should be placed in the very best physical condition, but, other than this, no constitutional treatment is of value. In a series of patients with ununited fractures Henderson, Kellogg Speed, and Campbell have estimated the calcium phosphorus index and have found no abnormalities which have a bearing on nonunion. Calcium therapy is ineffectual in the treatment of either fresh fractures, or those in which a status of delayed or nonunion exists.

There is no place in surgery of the bones wherein physiologic principles are more applicable than in the management of delayed union and nonunion of fractures.

DELAYED UNION OF FRACTURES

The treatment of delayed union is largely conservative, consisting principally of efficient fixation. Function however should be permitted to the maximum degree commensurate with fixation. In the upper extremity exercise of the fingers and of the shoulder is often the only function possible. In the lower extremity weight bearing with the limb snugly encased in a walking cast is enforced, a definitely beneficial action on the consolidation of the fracture frequently being thus produced. This method of treatment may be continued from four to eight weeks. If the fracture is so located that motion in the knee is feasible, hinges with a drop ring catch may be incorporated in the cast to allow passive motion of the knee joint.

In delayed union, open operations are, of course necessary following a poor reduction, to remove interposing tissue and approximate widely separated fragments. If the fracture is in an area wherein union is readily obtained, the technics described for fresh fractures may be employed.

If apposition and reduction are satisfactory and union is delayed after three months of efficient treatment, the question may arise as to the best method of procedure whether conservative measures or treatment as if nonunion were definitely established, is advisable. In fractures of the upper extremity particularly of the shaft of the humerus, the social and economic status of the patient must be considered. One is often justified in undertaking more extensive and reliable procedures, rather than risk an unduly prolonged convalescence. One must bear in mind, however that until at least six or eight months have elapsed there is still a possibility of securing union by continued fixation.

Only the Phemister technic of onlay bone graft without internal fixation, and the operation of drilling of the fragments will be described for delayed union. Other methods, such as friction or trauma to the ends of the fragments, are not dependable.

Onlay Bone Graft Without Internal Fixation

Phemister describes an onlay technic for the treatment of definitely established ununited fractures. His procedure we feel is particularly applicable

to fractures with delayed union wherein the position and alignment are comparatively normal. The prime advantages of the Phemister procedure are obvious, i. e., minimal surgery, minimal vascular disturbance, the simplicity of the operation, and the normal collapsing action of the muscle tone at the fracture site. If, because of malposition, dissection must be rather extensive, the routine onlay bone-graft procedure is probably more suitable. In lieu of the use of a cortical graft from the opposite tibia, bone from the bone bank may be used for the cortical portion, supplemented by fresh cancellous bone, or, all the grafts may be removed from the ilium. By these techniques, the jeopardy to the opposite leg is obviated and early ambulation with crutches is permissible.

Technic (Phemister).—In exposure of the bone, dissection of the periosteum and soft tissue structures from the fracture site should be restricted to a minimum. If the host bone is uneven, the protruding portions are chiseled away to create a level surface for contact with the cortical graft. The fibrous intermediary callus is undisturbed. (Bony union takes place between the fragments and graft. The intermediary callus, under protection from trauma, is replaced by bone or if a pseudarthrosis is present, the cavity between the fragments eventually fills in with callus.) The fracture site is bridged by an ordinary whole-thickness onlay graft, or by two smaller grafts. Cancellous bone is applied to the exposed fracture line on both sides of the graft. The onlay bone graft is maintained in relation with the host bone by suture of the periosteum and soft tissue structures tightly over the transplanted bone.

After Treatment.—External fixation is enforced by means of a plaster cast for two to three months, depending upon the location of the fracture, the size of the bone and the progress of the union.

Drilling of Fragments for Delayed Union

This method of inducing union is not new. Andrews, in 1919, noted that multiple drilling for nonunion or delayed union was even then an old fashioned operation. Brenard, a pioneer surgeon employed a procedure wherein six to twenty small holes were drilled obliquely through the fragments or through the fracture site. By this measure osteogenesis may be stimulated through the increased circulation to the fractured surfaces from the periphery of the bone.

The technic of drilling will be given as applied to the lower third of the leg since the operation is more often employed in this location. The same principles are appropriate however to fractures in other regions. This procedure is indicated if at eight weeks, the fracture shows little evidence of union.

Technic.—An incision three inches in length is made at the lateral border of the tibia over the fracture site. The skin is retracted medially, and the subcutaneous structures are incised in a straight line down to the bone. The periosteum is stripped from the bone for a distance of one or two inches on the anterior and lateral aspects of both fragments. With a No. 30 drill, five holes are made into each fragment and across the line of fracture. Some surgeons advise dissection of the scar tissue from between the fragments; this is probably neither necessary nor advisable. The lateral surface of the tibia should be freshened and a few sliver grafts of iliac bone placed across the fracture site.

In the vast majority of cases, delayed union or nonunion is entirely a local problem dependent upon the anatomy and physiology of the fractured bone, the type and degree of injury to the bone or adjacent soft tissues, and the efficiency of the treatment. Any factor, therefore, which interferes with the blood supply or the delicate process of repair contributes to delayed union or nonunion.

The treatment, also is local. Of course, the patient should be placed in the very best physical condition, but, other than this no constitutional treatment is of value. In a series of patients with ununited fractures, Henderson, Kellogg Speed and Campbell have estimated the calcium phosphorus index and have found no abnormalities which have a bearing on nonunion. Calcium therapy is ineffectual in the treatment of either fresh fractures, or those in which a status of delayed or nonunion exists.

There is no place in surgery of the bones wherein physiologic principles are more applicable than in the management of delayed union and nonunion of fractures.

DELAYED UNION OF FRACTURES

The treatment of delayed union is largely conservative, consisting principally of efficient fixation. Function however should be permitted to the maximum degree commensurate with fixation. In the upper extremity exercise of the fingers and of the shoulder is often the only function possible. In the lower extremity weight bearing with the limb snugly encased in a walking cast is enforced, a definitely beneficial action on the consolidation of the fracture frequently being thus produced. This method of treatment may be continued from four to eight weeks. If the fracture is so located that motion in the knee is feasible hinges with a drop ring catch may be incorporated in the cast to allow passive motion of the knee joint.

In delayed union open operations are of course necessary following a poor reduction to remove interposing tissue and approximate widely separated fragments. If the fracture is in an area wherein union is readily obtained, the technics described for fresh fractures may be employed.

If apposition and reduction are satisfactory and union is delayed after three months of efficient treatment, the question may arise as to the best method of procedure whether conservative measures or treatment as if nonunion were definitely established, is advisable. In fractures of the upper extremity particularly of the shaft of the humerus the social and economic status of the patient must be considered. One is often justified in undertaking more extensive and reliable procedures, rather than risk an unduly prolonged convalescence. One must bear in mind, however that until at least six or eight months have elapsed there is still a possibility of securing union by continued fixation.

Only the Phemister technic of onlay bone graft without internal fixation, and the operation of drilling of the fragments will be described for delayed union. Other methods, such as friction or trauma to the ends of the fragments, are not dependable.

Onlay Bone Graft Without Internal Fixation

Phemister describes an onlay technic for the treatment of definitely established ununited fractures. His procedure we feel, is particularly applicable

to fractures with delayed union wherein the position and alignment are comparatively normal. The prime advantages of the Phemister procedure are obvious, i.e., minimal surgery, minimal vascular disturbance, the simplicity of the operation and the normal collapsing action of the muscle tone at the fracture site. If, because of malposition, dissection must be rather extensive, the routine onlay bone-graft procedure is probably more suitable. In lieu of the use of a cortical graft from the opposite tibia, bone from the bone bank may be used for the cortical portion supplemented by fresh cancellous bone or, all the grafts may be removed from the ilium. By these techniques the jeopardy to the opposite leg is obviated and early ambulation with crutches is permissible.

Technic (Phemister).—In exposure of the bone dissection of the periosteum and soft tissue structures from the fracture site should be restricted to a minimum. If the host bone is uneven, the protruding portions are chiseled away to create a level surface for contact with the cortical graft. The fibrous intermediary callus is undisturbed. (Bony union takes place between the fragments and graft. The intermediary callus, under protection from trauma, is replaced by bone, or if a pseudarthrosis is present, the cavity between the fragments eventually fills in with callus.) The fracture site is bridged by an ordinary whole-thickness onlay graft, or by two smaller grafts. Cancellous bone is applied to the exposed fracture line on both sides of the graft. The onlay bone graft is maintained in relation with the host bone by suture of the periosteum and soft tissue structures tightly over the transplanted bone.

After Treatment.—External fixation is enforced by means of a plaster cast for two to three months, depending upon the location of the fracture, the size of the bone, and the progress of the union.

Drilling of Fragments for Delayed Union

This method of inducing union is not new. Andrews, in 1919, noted that multiple drilling for nonunion or delayed union was even then an old-fashioned operation. Brenard, a pioneer surgeon, employed a procedure wherein six to twenty small holes were drilled obliquely through the fragments or through the fracture site. By this measure osteogenesis may be stimulated through the increased circulation to the fractured surfaces from the periphery of the bone.

The technic of drilling will be given as applied to the lower third of the leg since the operation is more often employed in this location. The same principles are appropriate, however, to fractures in other regions. This procedure is indicated if at eight weeks, the fracture shows little evidence of union.

Technic.—An incision three inches in length is made at the lateral border of the tibia over the fracture site. The skin is retracted medially and the subcutaneous structures are incised in a straight line down to the bone. The pericardium is stripped from the bone for a distance of one or two inches on the anterior and lateral aspects of both fragments. With a No. 30 drill, five holes are made into each fragment and across the line of fracture. Some surgeons advise dissection of the scar tissue from between the fragments, this is probably neither necessary nor advisable. The lateral surface of the tibia should be freshened and a few sliver grafts of iliac bone placed across the fracture site.

If there is an associated fracture of the fibula in which the fragments are overlapped and union is delayed an additional small incision is made over the fibula at the fracture site and the fragments are freshened and engaged. If interlocking cannot be accomplished, as in an oblique fracture a rustless steel wire suture or a Vitallium plate is inserted to maintain apposition of the fibular fragments. This permits a firmer fixation of the tibial fragments, which is an important factor in promoting union.



Fig. 442.—A. Subcutaneous method of drilling for delayed union of tibia. Roentgenogram made in operating room, with drill in situ to ascertain relation to fracture site. B. Solid union two months postoperatively.

After Treatment.—With the knee in 160 degrees flexion the extremity is placed in a walking cast from the groin to the toes. A window need not be cut over the wounds. The acute symptoms usually subside entirely within ten days. Thereafter walking with the aid of crutches is gradually resumed. The crutches are discarded at the end of four weeks. Six weeks postoperatively if the degree of union permits a new cast is applied, to which a drop ring joint is attached at the knee; the joint may be locked, to hold the knee rigid for walking or released, to allow passive exercises of the knee. After four weeks the second cast is removed and, if union is definitely solid, a leather lacer brace

with a drop ring joint at the knee is applied. This apparatus is removed four to five months postoperatively depending upon the indications of the individual case.

In the event union does not progress the status is that of nonunion and a more radical and dependable treatment must be instituted. If motion of 45 degrees or more is present in the knee, a bone-graft operation may be performed at once. If there is only a slight range of motion and fibrous ankylosis is apparently impending a brace should be applied and exercises carried out at the knee for several months. Much depends upon the age of the patient. In young adults, the prospect of restoring function even with marked limitation of motion is always better than in older persons.

The same principles of mobilization are applied in the treatment of joints adjacent to fractures of other long bones. The joints which should receive most attention are the elbow and knee. In the majority of cases other joints unless definitely injured or involved in a pathologic process, will become movable and recover good function merely by active use.

NONUNION OF FRACTURES

In any case the treatment of an ununited fracture is a relatively extensive procedure and should not be recommended until a status of nonunion is definitely demonstrated, both clinically and by roentgenogram and union is obviously impossible or highly improbable without surgical intervention. As compared with the number of fractures, the incidence of nonunion varies in each bone being from the highest to the lowest as follows: tibia, both bones of the fore arm, humerus, and the femur.

PREOPERATIVE CONSIDERATIONS

Since bone grafts are utilized for procedures other than nonunion or the bridging of defects, the general principles of bone grafting are described in the chapter on Surgical Technique. Special considerations, however, enter into bone grafting for nonunion or the bridging of defects. No fixed rules of treatment can be formulated for all cases. Each must be carefully surveyed and all of the various factors related to the nonunion evaluated. Many of these are indefinite and are attended with such uncertainty that frequently the final decision as to treatment must be determined by that somewhat undependable quality known as surgical judgment. Paraphrasing an old quotation we may say that good surgical judgment is based upon experience; experience entails a certain amount of poor judgment.

Preoperative Reconditioning of the Extremity

In all ununited fractures, a more or less prolonged period of previous treatment entailing skeletal traction or cast immobilization has been carried out. In addition the soft tissues have been damaged to a varying degree, from the original injury from surgery or from antecedent infection secondary to operations or to an original compound fracture. These factors impair the normal physiologic activities of the extremity, reduce its ability to combat infection and interfere with the restorative and regenerative powers.

Reconditioning is especially important in infected compound fractures, wherein the presence of latent or dormant bacteria is always a possibility. Venous and lymphatic stasis and poor blood supply are the common physiologic disturbances.

Restoration of active function combined with proper physical therapy for several months prior to reconstructive surgery has proved a practical method of reducing the possibility of postoperative infection and enhances the prospects of successful rehabilitation of the extremity following reconstruction.

For a nonunion in good position, reconditioning may as a rule, be accomplished by supplying the patient with a brace which adequately supports the extremity and permits active use, mobilization of joints and weight bearing. This not only improves the tone of the extremity as a whole, but is also of immeasurable benefit in improving the patient's general debility incident to prolonged recumbency. Intensive physical therapy should supplement these measures. Since the bone ends are usually well embedded in dense fibrous tissue, weight bearing or mobilization of adjacent joints ordinarily is not painful and does not produce any harmful effects.

Nerve injuries, when present, should be carefully evaluated. If the nerve injury appears reparable, the nerve should be explored and repaired before bone grafting is undertaken. Occasionally it may be necessary to shorten the extremity to compensate for nerve defects. Obviously the desirable time for such shortening is before treatment of the nonunion is instituted.

If the nerves are damaged to such an extent that permanent loss of motor and sensory supply to the extremity is inevitable, amputation is usually the practical course.

The Relation of Active Infection and Skin Defects to Bone Grafting

A preliminary or preoperative consideration of the status of the soft parts over the defect in the bone is usually as important as that of the status of the bones themselves. Extensive cicatrices of the skin and deep tissues are usually the result of compound fracture associated with infection. Nonunion associated with draining sinuses, cavities, sequestra, foreign bodies or extensive scarring may necessitate two- or more stage procedures before rehabilitation of the extremity is complete. In the presence of an active infection or draining sinus, even though of the lowest grade any bone-grafting operation for nonunion is contraindicated.

Eradication of Cavities, Sequestra, Draining Sinuses, and Skin Defects.—During World War II, many surgeons reported on the early eradication of draining wounds and chronically infected bone cavities following traumatic osteomyelitis. Treatment was carried out in one, two, three, or even four stages. Coleman and associates operated on 52 infected bone defects or cavities, filled them with cancellous grafts after sequestrectomy and closed the wounds with a full thickness skin covering. The results were successful in 92 per cent. Knight and Wood were successful in 21 of 23 cases with a three-stage procedure: sequestrectomy, split thickness graft, and at a last stage, simultaneous filling of the cavity with bone chips, covering the chip-filled cavity with a full thickness skin graft. Kelly and associates preferred a more conservative course; they noted that the use of bone chips as fillage, concurrent with a full thickness skin

covering, was frequently followed by prolonged postoperative drainage, that the interstices between the chips were filled with infected granulation tissue. When and if these wounds healed, they presented at least as great a potential for recurrence of infection as the original lesion prior to treatment. Consequently, they preferred fat, muscle flaps, or inert acrylic molds as fillage, bone grafting being carried out only after a healed full thickness covering was provided.

For eradication of cavities alone, the shorter courses may be justified. There is no justification, however, for any short-cuts in the treatment of nonunion or for bridging defects. It is absolutely essential as a prerequisite that skin over the operative field be full thickness, stable, and of good turgor. To provide this, three preliminary stages may be necessary. The first stage consists of thorough saucerization of the soft tissue wound and bone, removing all foreign and infected material sequestra, and devitalized soft tissue, thereby eliminating all "dead space" and providing a vascular bed. The parenteral administration of penicillin is accompanied by a local pressure penicillin dressing. Four to seven days later a thin layer of granulation tissue covers the saucerized wound. At the second stage, split thickness grafts are applied to the granulating surface. Four to six weeks after healing of the free grafts, full thickness coverings replace the dermatome grafts, subcutaneous fat or muscle flaps being used for fillage. At the final stage of reconstruction bone grafting for nonunion or defects is not carried out until the skin graft is well stabilized, eight to twelve weeks postoperatively.

Prevention of Excessive Shortening and Malalignment in Infected Fractures—Many compound fractures present an open draining wound at the site of fracture with marked displacement and shortening of the bone fragments. In certain of these, it is advisable to realign the fragments through the infected wound, rather than to wait until the wound has healed and the infection has subsided before beginning the reconstruction program. Although there is some risk to such an operation, there are also definite advantages.

Metallic internal fixation may be employed without fear of serious complications, even in the presence of a low-grade infection. Usually however removal of the foreign material will be necessary before the wound will heal. This can be done after the fracture has become stabilized by fibrous tissue in a desirable alignment and position. The advantages gained are obvious. Unless bone has been previously lost excessive shortening of the extremity is prevented surgical trauma at the time of the bone-grafting procedure is reduced to a minimum as resection and wide mobilization of the fragment ends to obtain reduction is unnecessary. The less the soft tissues and bones are traumatized at the time of the bone graft the less the danger of a postoperative exacerbation of the infection. In four of our cases, fracture united during the observation period obviating the necessity for a subsequent bone-grafting procedure. Such an occurrence is, of course the exception rather than the rule.

Status of the Bones Prior to Bone Grafting

Osteoporosis—In general it may be stated that osteoporosis in the shaft of a long bone enhances the prospect of restoration of union. Although the medullary structure may be partly replaced by fat, the cortical portion is soft

viable, and has an abundant blood supply. If local inhibiting factors, such as separation of the fragments, interposition of scar tissue and sealing off the medullary canals at the ends of the fragments are corrected, the reparative process of callus production may usually be reactivated by the mechanical fixation and stimulus to osteogenesis afforded by a bone graft.

Ununited fractures of the shaft of the long bones in the aged unite equally as well as in young adults, and, in some cases, even more rapidly.

Sclerosis.—Frequently the ends of the fragments are sclerosed for varying distances adjacent to the fracture even without a previous infection. The sclerosis definitely contributes to the nonunion and constitutes the most serious obstacle to the induction of a union by means of bone grafts. An excessive amount of callus of poor vitality is often associated with the sclerosis.

In many cases, union has been obtained in the presence of sclerosis of the fragments for one to two inches adjacent to the fracture site though the process of union is extremely slow, months frequently elapsing before the fracture line is obliterated. Union takes place first between the graft and the more vascular portions of the shaft. Callus gradually wipes over the fractured area similar to the way a lead pipe is wiped and joined together.

Although the grafts aid materially in reactivating the process of bone repair, they will not maintain the stability of the fractures indefinitely and will eventually fracture unless the fragment ends unite by end-to-end endosteal and periosteal callus. Any tension or motion at the fracture site tends to weaken the grafts and to delay union across the fracture line. After removal of the casts, the extremity should be protected by means of a brace until roentgenologic evidence of union is conclusive.

The number of bony unions obtained by a single or dual massive onlay graft in the presence of varying degrees of sclerosis, is sufficiently high to warrant their use in most cases as the primary procedure.

Nonunion With Healed Infection

Subsequent discussion will be limited to that group of infected compound fractures which manifest no outward or clinical signs of active infection, and in which the soft tissue defects have been eliminated or repaired.

In considering a reconstruction program for previously infected compound fractures with nonunion, the question of major importance is as follows: When is it advisable to perform a bone graft? The term *advisable*, rather than *safe*, is used intentionally since, in many cases, there is never a safe time. It may often be advisable to proceed with the bone-grafting procedure, accepting a certain amount of known risk, rather than to wait indefinitely or to abandon the operation entirely. On the contrary as Dickson mentions, the materials at our disposal for bone grafting are not unlimited, and must be carefully husbanded; it is embarrassing to lose a graft from infection. No certain means of determining whether an infection has been completely eradicated, or is merely quiescent and dormant, is available. Considering this problem the following factors must be taken into consideration: the time elapsed, the character and duration of the previous infection and finally the general condition of the extremity.

The sulfa drugs and penicillin have made possible a much more aggressive program in the treatment of nonunion resulting from previously infected compound fractures. Massive preoperative and postoperative coverage with penicillin has materially reduced the danger of operative reactivation of old infections. Penicillin may be expected to wall off an active or inactive area of infection within the limits of the peripheral vascular zone, though it cannot be expected to sterilize an avascular field which it cannot penetrate. It is now the consensus that, in the majority of cases, reconstructive operations may be performed as early as four to six months after all signs of active infection have disappeared.

If the infection has been confined largely to the soft tissues or about sequestered fragments, the probability of a postoperative reactivation is much less than if the infection has involved the cortex and medullary canal of the major fragments. If the infection has been a prolonged destructive process one may assume that all the surrounding structures have been deeply penetrated by the bacteria and therefore a dormant infection is more likely. Bacteria walled off in a cortical pocket may be dormant for years and again become active following surgery or other trauma. Such surgical risks are inherent in the treatment of compound fractures and must be accepted.

Good turgor of the skin, pliable cicatrices, good circulation, the absence of edema and of exacerbation of infection from reconditioning activities or provocative attempts to produce a flare-up by preliminary surgery, massage or manipulation are favorable factors. The period of time which has elapsed is not alone a reliable index; however with the elapse of time, the regenerative, reparative and protective mechanisms are given an opportunity to produce the favorable situations requisite to grafting.

Technics of Bone Grafting

Various measures have been described for the treatment of ununited fractures, which may be applied successfully to delayed union but are conspicuously unsuccessful in true nonunion. These may be enumerated: (1) denudation of fractured surfaces, reduction and fixation with absorbable or nonabsorbable sutures, or a steel plate; (2) plastic step up or dovetailed wedging of the bone with or without internal fixation; (3) drilling of the fragments; and (4) the use of various types of inadequate bone grafts, as chip grafts, Delageniere grafts, pegs, and intramedullary grafts. These procedures had been carried out in approximately 25 per cent of ununited fractures observed and without doubt, have frequently been the actual causative agents of continued nonunion. In true nonunion, such methods should be abandoned, as the number of failures is entirely too large. Union is induced in some cases despite such measures, we cannot, however, be content with an occasional successful result through the processes of nature alone, but must utilize some means whereby osseous fusion may be obtained in the largest number of cases.

Three bones provide essentially all of the necessary sources for bone grafting: the ilium, the fibula and the tibia. The types of grafts, the technic of removal, and the particular advantages of each are described in the chapter on Surgical Technic.

viable, and has an abundant blood supply. If local inhibiting factors, such as separation of the fragments, interposition of scar tissue and sealing off the medullary canals at the ends of the fragments are corrected, the reparative process of callus production may usually be reactivated by the mechanical fixation and stimulus to osteogenesis afforded by a bone graft.

Ununited fractures of the shaft of the long bones in the aged unite equally as well as in young adults, and, in some cases even more rapidly.

Sclerosis.—Frequently the ends of the fragments are sclerosed for varying distances adjacent to the fracture even without a previous infection. The sclerosis definitely contributes to the nonunion and constitutes the most serious obstacle to the induction of a union by means of bone grafts. An excessive amount of callus of poor vitality is often associated with the sclerosis.

In many cases union has been obtained in the presence of sclerosis of the fragments for one to two inches adjacent to the fracture site though the process of union is extremely slow months frequently elapsing before the fracture line is obliterated. Union takes place first between the graft and the more vascular portions of the shaft. Callus gradually wipes over the fractured area similar to the way a lead pipe is wiped and joined together.

Although the grafts aid materially in reactivating the process of bone repair they will not maintain the stability of the fractures indefinitely and will eventually fracture unless the fragment ends unite by end to-end endosteal and periosteal callus. Any tension or motion at the fracture site tends to weaken the grafts and to delay union across the fracture line. After removal of the casts, the extremity should be protected by means of a brace until roentgenologic evidence of union is conclusive.

The number of bony unions obtained by a single or dual massive onlay graft, in the presence of varying degrees of sclerosis, is sufficiently high to warrant their use in most cases, as the primary procedure.

Nonunion With Healed Infection

Subsequent discussion will be limited to that group of infected compound fractures which manifest no outward or clinical signs of active infection, and in which the soft tissue defects have been eliminated or repaired.

In considering a reconstruction program for previously infected compound fractures with nonunion the question of major importance is as follows: When is it advisable to perform a bone graft? The term *advisable* rather than *safe*, is used intentionally since, in many cases, there is never a safe time. It may often be advisable to proceed with the bone-grafting procedure accepting a certain amount of known risk, rather than to wait indefinitely or to abandon the operation entirely. On the contrary as Dickson mentions the materials at our disposal for bone grafting are not unlimited, and must be carefully husbanded. It is embarrassing to lose a graft from infection. No certain means of determining whether an infection has been completely eradicated or is merely quiescent and dormant, is available. Considering this problem, the following factors must be taken into consideration: the time elapsed, the character and duration of the previous infection and finally the general condition of the extremity.

The sulfa drugs and penicillin have made possible a much more aggressive program in the treatment of nonunion resulting from previously infected compound fractures. Massive preoperative and postoperative coverage with penicillin has materially reduced the danger of operative reactivation of old infections. Penicillin may be expected to wall off an active or inactive area of infection within the limits of the peripheral vascular zone, though it cannot be expected to sterilize an avascular field which it cannot penetrate. It is now the consensus that, in the majority of cases, reconstructive operations may be performed as early as four to six months after all signs of active infection have disappeared.

If the infection has been confined largely to the soft tissues or about sequestered fragments, the probability of a postoperative reactivation is much less than if the infection has involved the cortex and medullary canal of the major fragments. If the infection has been a prolonged destructive process, one may assume that all the surrounding structures have been deeply penetrated by the bacteria and therefore a dormant infection is more likely. Bacteria walled off in a cortical pocket may lie dormant for years and again become active following surgery or other trauma. Such surgical risks are inherent in the treatment of compound fractures, and must be accepted.

Good turgor of the skin, pliable cicatrices, good circulation, the absence of edema and of exacerbation of infection from reconditioning activities, or provocative attempts to produce a flare-up by preliminary surgery, massage or manipulation, are favorable factors. The period of time which has elapsed is not alone a reliable index, however, with the elapse of time the regenerative, reparative, and protective mechanisms are given an opportunity to produce the favorable situations requisite to grafting.

Technics of Bone Grafting

Various measures have been described for the treatment of ununited fractures, which may be applied successfully to delayed union but are conspicuously unsuccessful in true nonunion. These may be enumerated: (1) denudation of fractured surfaces, reduction and fixation with absorbable or nonabsorbable sutures, or a steel plate; (2) plastic step-up or dovetailed wedging of the bone, with or without internal fixation; (3) drilling of the fragments; and (4) the use of various types of inadequate bone grafts, as chip grafts, Delageniere grafts, pegs and intramedullary grafts. These procedures had been carried out in approximately 25 per cent of ununited fractures observed, and, without doubt, have frequently been the actual causative agents of continued nonunion. In true nonunion such methods should be abandoned as the number of failures is entirely too large. Union is induced in some cases despite such measures we cannot, however, be content with an occasional successful result through the processes of nature alone, but must utilize some means whereby osseous fusion may be obtained in the largest number of cases.

Three bones provide essentially all of the necessary sources for bone grafting: the ilium, the fibula and the tibia. The types of grafts, the technic of removal, and the particular advantages of each are described in the chapter on Surgical Technic.

If refrigerated homogenous grafts prove satisfactory a modification of some of the more major bone-grafting procedures will eliminate some real dangers. Perhaps because of long usage it is the consensus that fresh autogenous bone is better tolerated and more rapidly revascularized than any other type of graft, we agree that this conclusion is biologically correct. It is however, frequently impossible or inadvisable to obtain adequate graft material from the patient for massive bone transplants. Fresh homogenous bone is ideal so far as the recipient is concerned but is not ideal from the donor's viewpoint. The removal of a massive homogenous graft is a major surgical procedure and the period of disability for the normal donor is frequently prolonged and sometimes permanent hence, the supply of homogenous bone is justifiably limited. The bone bank appears to provide a satisfactory source for graft material. Although the use of refrigerated homogenous bone is still in a stage of clinical experimentation, sufficient data has been accumulated to indicate that it is a safe and effective source of graft material, and that a broad expansion of its use is justified in reconstruction surgery. The supply is inexhaustible and apparently the bone may be kept indefinitely under proper refrigeration. After the graft has thawed it differs very little in appearance and physical characteristics from a fresh graft. Thus far clinical experience in the use of refrigerated bone indicates that it exhibits a physiologic similarity. We have used refrigerated homogenous bone grafts in twelve cases of nonunion. It is too early to form definite conclusions, yet we have not observed any definite differences, either clinically or roentgenographically from fresh homogenous bone. Perhaps, the modern hospital of the future will have to establish a 'parts department'.

Massive cortical grafts, supplemented by cancellous bone offer the best prospect of fixation and osteogenesis for nonunion of long bones. The onlay massive sliding and inlay grafts are more commonly employed. Intramedullary grafts are used in only a few locations. At one time popular on account of the ease with which they were inserted intramedullary grafts have not been uniformly successful and as a consequence, have been practically discarded. The inlay graft was first used by Albee. The term 'onlay graft' was originated by Campbell although his technic, described below is a modification of Henderson's procedure. The massive sliding graft was described by Gill. From these basic procedures, many modifications and combinations have evolved.

In the treatment of ununited fractures, regardless of the type of graft utilized certain principles must be observed

- 1 The preliminary reconditioning (see above) is carried out thoroughly and efficiently to provide a receptive host.
- 2 Excessive scar tissue at the fracture site is excised to insure a vascular and relatively normal soft tissue investment for the graft.
- 3 In so far as possible, soft tissue attachments of the host bone are preserved.
- 4 The ends of the fragments are resected to relatively normal bone, provided this does not entail too much shortening. If the shortening is extensive, procedures for bridging defects are applicable (p 703)
- 5 If the fragments are in good position, removal of scar tissue from between the fractured surfaces may be inadvisable.
- 6 The fragments of the host bone must be closely apposed.
- 7 Grafts should be placed as far from the skin surface as practicable.

8 Cortical grafts must be supplemented generously by cancellous grafts.

9 The excessive use of foreign materials is to be avoided. Although inert metals are well tolerated in nonunion we do not believe that metal plates can take the place of grafts. The use of metal plates, even as supplementary fixation, is seldom necessary or desirable.

THE ONLAY BONE GRAFT

In 1921, after average success in the treatment of ununited fractures Campbell came to the conclusion that the end results might be improved by a method which would permit *absolute fixation* and at the same time *promote osteogenesis*. He had previously employed massive intramedullary grafts inlay, and sliding grafts, motion at the fracture site could always be detected after these procedures. As a consequence, the onlay technic for ununited fractures of long bones was adopted. This method was derived from the Henderson operation and embodied the same principles, but differed in that the cortex was not removed from the fragments, autogenous bone nails were used, rather than beef bone screws, and the endosteal portion of the graft and cancellous bone from the upper extremity of the tibia were employed to promote osteogenesis.

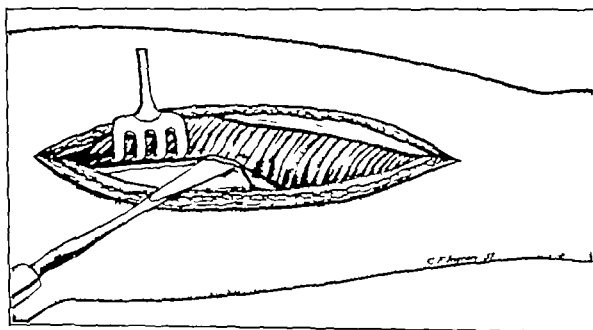

Fig. 442.—Exposure of nonunion of middle third of femur

The present Henderson and Campbell onlay technics differ only in minor details of preparation of the graft and of the host bone. In the Henderson technic, considerably more bone is removed from the cortex of the host to create a flat surface down to vascular bony tissue; a substantial portion of cancellous bone is left intact on the graft.

The onlay bone graft is applicable to nonunion of the shaft of any long bone. The technic is similar for all; only the size of the graft and the number of screws for fixation are modified to meet the requirements of the fractured bone.

To expedite this procedure, two teams work simultaneously. The first team prepares the fracture site while the second removes and prepares the graft. The

second team aids the first as the graft and the fragments are being placed in proper position and fixed by screws. The wounds are closed more or less simultaneously. By this coordination even the more difficult and lengthy bone-graft procedures, such as bone grafts to both bones of the forearm, may usually be consummated within the limits of tourniquet time.

Technic—An ample incision is made over the point of fracture, the fracture site is exposed, and all intervening scar tissue is removed. The periosteum of each fragment is incised for several inches, according to the length and size of the graft to be employed. The periosteum is stripped from the circumference from one-half to three-fourths inch, the soft parts, from which circulation is derived, being left attached so far as possible. If apposition is perfect, the ends of the fragments need not be disturbed; otherwise, the fragments are pared with a chisel or motor saw, and each medulla is reamed out to normal marrow tissue. With a chisel, shavings are removed from a portion of the circumference of the bone, forming a continuous flat surface the width of the graft and three or four inches in length on each fragment.

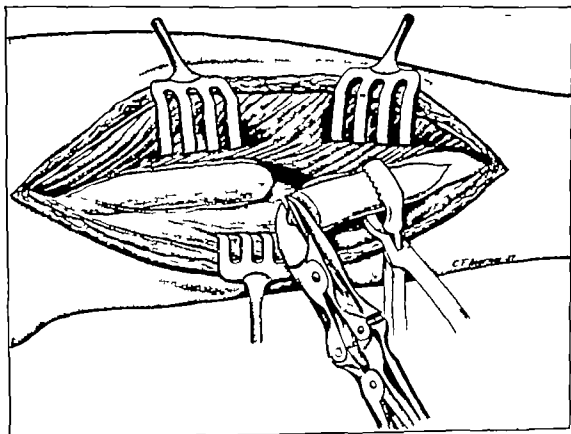

Fig. 444.—Excision of abraded bone from ends of fragments. Soft tissue attachments to bone preserved as far as possible.

At the same time, a second surgical team removes from the tibia a full thickness massive cortical graft of sufficient length and width to permit fixation. With a motor saw the graft is split longitudinally through the edge into two parts, one consisting of a strong outer plate of dense bone or cortex, devoid of periosteum the other of the endosteum. For the larger bones, as the humerus, femur and tibia, the cortical graft is left as thick as possible. The other diaphen

mons of the graft are proportionate to the size of the bone to be grafted. For the forearm, the cortical portion of the graft is purposely split to provide a bone plate only slightly thicker than the average metal plate

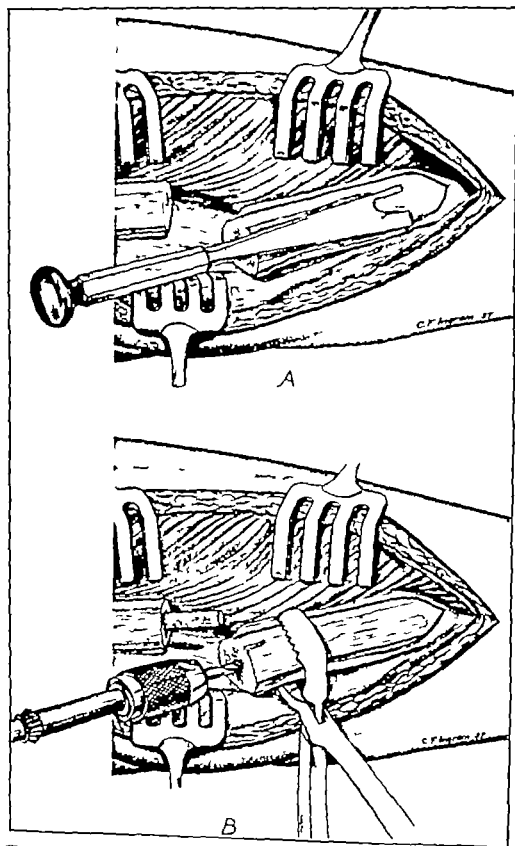

FIG. 443.—A "Bavaria" removed from small portion of circumference of shaft, forming flat surface three to four inches in length on each fragment. B Each medulla is reamed out. Graft of endosteum placed in medullary canal as fracture is reduced.

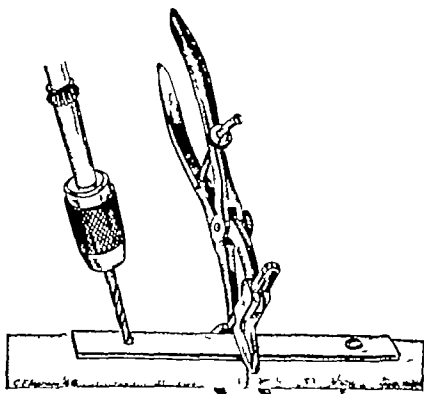

Fig. 446—Fragments and cortical graft held in position by a bone clamp fixation secured by screws which traverse the graft and both cortices.

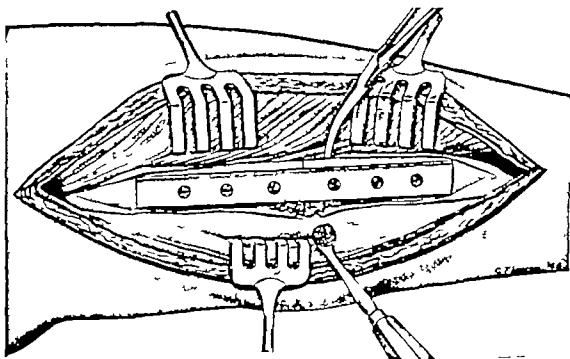

Fig. 447—Onlay bone graft completed by insertion of cancellous bone about fracture site from medullary surface of graft and from tibial condyle.

As the fragments are reduced, a strip of endosteum from the tibia is inserted into the medullary cavity across the fracture site, the normal cancellous bone thus supplied serves to promote osteogenesis. With the fragments apposed in normal alignment the strong outer plate of the bone graft is placed on the flat surface of the fragments, bridging the site of fracture and so held by a clamp. The graft must not be applied under tension, otherwise, disintegration will follow, undoubtedly this is a factor in many fractures of the graft at the original site. A $\frac{1}{8}$ inch hole is drilled through the graft and through the cortices of the host, the hole being one inch distant from the end of the fragment. A screw of appropriate size and length is then inserted though not securely seated. This allows a final impaction of the fragments and minor adjustments of the relation and alignment of the two fragments with the graft. Fixation is completed by the insertion of three or more additional screws. Ordinarily, a total of four screws is adequate for all bones except the femur. The screws in each case should be only sufficiently long to pass through the graft and the medial and lateral cortices of the bone. They should not protrude excessively into the soft tissues on the opposite side. The two mesial screws should be approximately one inch from the fracture site. Except in oblique fractures, a screw is not utilized to traverse the fracture site.

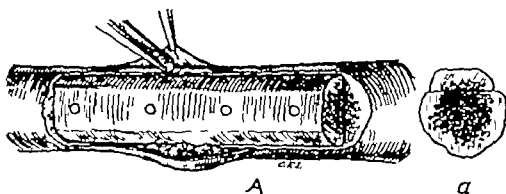

Fig. 443.—Henderson's onlay bone graft. Cancellous bone is left intact on graft. A rather substantial segment of bone is removed from host fragments in preparation of bed.

With a curette spongy or cancellous bone is removed from the condyles is still active, care must be exercised not to injure this structure with the curette, of the tibia through the defect created by removal of the graft. If the epiphysis as partial arrest of growth and deformity might be thus induced (p 542). The remainder of the endosteum and shavings, and the cancellous bone from the tibia are placed about the site of the fracture. This last step in the procedure is an excellent adjunct to the massive graft, as spongy bone is more proliferative than any other.

When the operation is complete, fixation should be sufficiently solid to prevent motion at the fracture site.

After Treatment.—Immobilization is insured by a plaster cast which is partially bivalved to allow for postoperative swelling or if preferred, the limb may be placed in an appropriate splint. After three weeks, the postoperative reaction usually will have subsided. If the arm is the extremity affected a snugly fitting cast is then applied. Eight to ten weeks postoperatively the cast is replaced by a reinforced leather corset, in which a hinge is incorporated at the adjacent joint or joints, that active and passive motion may be carried out as

soon as feasible. This brace is worn from two to four months, or until there is no doubt as to complete consolidation.

In the lower extremity, a walking cast is applied after two months and worn for a period of one month. This is followed by a leather lacer brace the joint in the brace being, as a rule, held rigid for the first month. If repair follows an average course, free motion is allowed four months after operation.

In either the lower or upper extremity some form of support is usually maintained until the lapse of six months. One of the clinic patients, in whom the onlay graft was employed for nonunion of both bones of the forearm left the hospital without permission within twenty four hours after operation. He discarded all support within a few weeks, yet the final result was solid union and perfect function. The process of bone repair however is retarded in all ununited fractures and must be carefully guarded until consolidation is complete. If the already deficient reparative process is further hampered by undue strain bone resorption may be stimulated, leading to complete dissolution and a return to the state of nonunion. Moreover a slight blow may fracture the graft and likewise destroy the efficiency of the fixation.

By this procedure, union is accomplished within a shorter period of time. No motion can be detected following operation, thus movement may be permitted earlier in adjacent joints and function is conserved. The contour of the bone is not altered, and the graft actually increases the dimensions and strength of the bone. In our experience the results have been uniformly successful in all long bones, regardless of the status or duration of the nonunion.

Despite a postoperative infection in thirty-one patients, in twenty nine of whom nonunion was associated with compound fractures, twenty four or 77.4 per cent, obtained solid union. Of a total of 251 ununited fractures, solid union was established following the use of the onlay graft in 235 or 93.6 per cent. These are statistics from our cases prior to the use of sulfa drugs and penicillin. Fixation in this series was secured by square autogenous bone pegs. In 1941 Campbell and Boyd reviewed all the single onlay bone grafts used by the clinic staff in the treatment of 511 nonunions. The end results were essentially the same as those quoted above. Henderson, in 1944 reported the end results of onlay bone grafts at the Mayo Clinic from 1912 through 1942 inclusive. Of 657 onlay grafts to the long bones, 573 were successful (87 per cent).

Delayed Onlay Graft

If previous operations have been unsuccessful, a two-stage bone-grafting procedure may be advisable. In this event a large graft is removed from the tibia and replaced in its bed, and the periosteum is sutured above it. Three to four weeks later if healing has taken place and the skin is in satisfactory condition, the graft is applied according to the method described above. By the delay osteogenesis, as evidenced by new callus on the graft is already in progress before the transfer to the site of nonunion is made.

The reported series of delayed bone grafts are not sufficiently large to permit an estimate of the value of this procedure. A small but brilliant series of delayed grafts for congenital pseudarthrosis was recently reported by Moore. This series and others suggest that, under unusual or difficult circumstances, the use of delayed grafts is worthy of consideration.

For osteosynthesis, Orell utilizes a viable immature, living bone, which he calls *os novum*. This is prepared by implanting narrow strips of nonviable homogeneous sterile bone (*os purum*) subperiosteally over the anteromedial surface of the tibia. Two to three months after implantation, a profuse growth of new soft vascular bone is found in the clefts between the periosteum, the *os purum*, and the tibia. This type of bone is appropriate when extraskeletal connective tissue separates two osseous surfaces which are to be joined through transplantation. Orell states that, because of the proliferative power of *os novum*, new bone forms rapidly after its use and more uniformly than after transplantation of normal autogenous bone. Further, *os novum* is pliable and may be prepared without injury to fit practically any area. This type of graft affords relatively little mechanical support and is therefore of no value for the purposes of fixation.

Onlay Bone Graft Without Internal Fixation

Phemister feels that the trauma incident to an ordinary onlay bone graft is proportionately too great, and the amount of dissection is likely to lead to necrosis of the tissues, including the ends of the bone that the rigidly fixed graft may become fractured, and that infections are more common following this procedure than in operations of less magnitude which entail less trauma to the soft tissues and bone. He feels that the ordinary onlay bone graft is based upon two erroneous teachings: (1) that in all cases of nonunion, the fracture site must be broken up and scar tissue and medullary callus must be removed from the fragment ends; (2) that the graft should be firmly anchored to the fragments for secure fixation. It is his contention that, if the fragments of an established nonunion are in an acceptable position, these two steps are unnecessary and that a more simplified technique is adequate (p. 610).

For delayed unions, and for a few established nonunions, we agree that such a procedure is relatively simple and satisfactory. We feel, however, that in most cases the routine onlay bone-graft procedure described above for established nonunions is necessary.

Although in some respects advantageous, in other respects onlay bone grafts without fixation present certain disadvantages, i.e., the lack of internal fixation is likely to lead to malalignment. This is particularly true of ununited fractures with overlapping of the fragments or marked angulation. Some form of internal fixation (and the onlay bone graft is the most satisfactory) must be utilized if the alignment of the limb is to be maintained. External fixation, alone, is notoriously inadequate in most cases of this type.

DUAL ONLAY GRAFT

Because of the difficulty of securing bony union in congenital pseudarthrosis, Boyd, in 1941, developed a method of treating this condition with dual bone grafts. The usefulness of this procedure has been expanded to include other types of nonunion, particularly the bridging of defects (p. 703). The single onlay bone graft is still employed in the majority of ununited fractures, for some of the more difficult and unusual nonunions, however, the dual graft would seem to be preferable. By this procedure, single onlay bone grafts are placed at opposite sides of the host bone, and are fixed by the same set of screws. The

grafts thus grip the two fragments in forceps fashion and provide firm fixation of the fracture. The indications for the grafts are described below. The technic of the procedure for bridging defects of bone and for congenital pseudarthrosis are described on p. 707 and in Chapter XXV, respectively.

Fig. 449.—Nonunion of middle and lower third of tibia treated by dual onlay bone grafts.

Nonunion of Fractures Near Joints.—Adequate fixation of ununited fractures near the joints is a difficult surgical problem. Ordinarily the fragment nearest the joint is short; thus, one cannot easily obtain secure mechanical fixation of the graft to the short fragment. This difficulty is usually increased by osteoporosis, and by the large amount of cancellous bone in the metaphyseal fragment. The thin cortex of the metaphysis does not lend itself well to ordinary

FIG. 450.—A. Dual bone graft for ununited Colles' fracture. Short osteoporotic distal fragment is difficult to hold in position by ordinary methods. Dual calay bone graft provides forcepslike action for fixation. B. Eight months after operation, grafts and cancellous bone in trough are thoroughly fused with host fragments.

means by metallic fixation. These elements all jeopardize the fixation by a single graft. With the dual graft, the short metaphyseal fragment is adequately grasped between the ends of the two grafts, the hold of the threads being maintained in the cortical bone of the two grafts, rather than in the host bone. The soft cancellous bone is thereby compressed and held quite firmly by the bone clamp."

Difficult Nonunions in the Shafts of the Long Bones.—In severe nonunions in the shaft of long bones, a single onlay bone graft may not provide sufficient fixation. As added insurance against failure of the operation, a dual graft may enhance the prospect of union. This is particularly true of nonunion of the femur.

If one fragment of a nonunion presents a conical-shaped or oblique end, rather than resect this portion and produce undue shortening or bridge an entire defect, one may approximate the conical end to the squared end of the opposite fragment, overcoming the deficiency in size and strength by two grafts.

A dual graft is a satisfactory means of re-establishing or increasing the size and circumference of a bone after previous failures of a sliding or inlay type of graft.

Osteoporotic Bone.—In elderly people with nonunion of the shaft of a long bone of long standing the host bone may present an extremely osteoporotic, eggshell cortex. The medullary portion of the bone is expanded proportionately, and is usually filled with a thin, yellow, fatty boggy material. Such a bone is not satisfactory for the insertion of screws, in fact the screws may be expected to pull out of the osteoporotic fragments with a probable loss of alignment and position. The dual graft forms a bone clamp which compresses the osteoporotic fragments, so as to insure maintenance of alignment and position until the normal reparative processes have advanced sufficiently to stabilize the fracture.

Bishop and associates in addition to the above indications for the use of the dual graft employed it in cases wherein one or both ends of the fragments were sclerotic. If the sclerosis does not extend too far from the fracture after the ends have been squared, we would agree with this indication. If sclerosis is more extensive probably the massive sliding grafts are more suitable.

Of 358 cases wherein Bishop and his co-workers performed bone grafts, dual grafts were used in 175 with only 12 failures (7 per cent). Union took place in essentially the same length of time as the single onlay graft. Many of these grafts were carried out in unfavorable or difficult cases, with marked decalcification of the host bone or sclerosis of the bone or were associated with considerable soft tissue loss and scarring from gunshot wounds, as well as bone defects from one to five inches in length.

THE INLAY BONE GRAFT

The inlay and sliding inlay autogenous bone grafts, as devised by Albee, are more adaptable to the tibia than to any other location and especially to the upper third close to the joint. Albee and other surgeons, however advocate their use for other long bones as well.

To construct a sliding inlay graft parallel cuts are made on the longer fragment and extended across the fracture site onto the shorter fragment. The

portion of bone thus removed from the longer end is slid across the fracture into the trough on the short fragment. For the inlay graft, a trough is made in the fractured bone and a graft of exact dimensions is removed from the tibia and inserted into the trough.

These procedures are advantageous in that they are simple and comparatively easy of performance, and may be completed within a short time. The disadvantage lies in the fact that a considerable portion of the circumference of the fragments, from which union must be secured, is removed. If union fails to take place and the graft sequesters, subsequent operations are rendered far more difficult by the remaining defect in the cortex of each fragment.

Sliding Inlay Graft

Technic (Albee)—After proper exposure of the fractured area, periosteal flaps are turned back from each side of a longitudinal incision over both fragments, and the ends of the bone are delivered freed of scar tissue and freshened

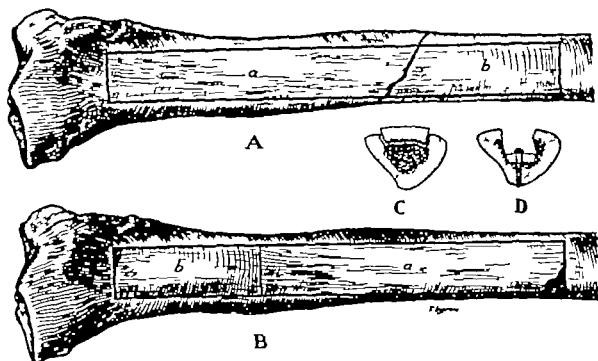

Fig. 451.—Sliding inlay graft (Albee). A, Grafts cut on each fragment. B, Grafts reversed, the longer segment placed across fracture site. C, Cross section of inlay graft. D, Massive sliding graft (Buchanan-Wagner) similar to sliding inlay method, though graft is placed in medullary canal and fixed with metal screws.

with an osteotome motor burr, or saw. The ends are then brought into normal alignment. Parallel saw cuts are next made, beginning as far proximally or distally on the longer fragment as possible, extending through the line of fracture, then a distance of three inches onto the shorter fragment. If the fracture is near the knee joint, the longer portion is taken from the distal fragment; if near the ankle, the longer portion is removed from the upper fragment. With a cross-cut saw the parallel longitudinal cuts are joined at the upper and lower ends and the two grafts are removed. The longer graft, which should be six inches in length, if possible is passed across the line of fracture to the end of the cut on the short fragment. The shorter graft is placed into the space in the longer fragment. Fixation is secured by metal screws.

Inlay Graft

If one of the smaller long bones, as the radius and ulna, is the site of fracture or if the bone is exceptionally atrophic, or a segment of bone of proper length for grafting cannot be secured because of other fractures above or below the following technic is preferable.

Technic (Albee).—The fragments are prepared as described above and placed in satisfactory alignment. With a twin bladed circular motor saw two cuts, three-eighths to three-fourths inch apart, are made completely through the cortex to the medullary canal. These cuts should extend from the fracture site onto each fragment a distance of three inches into normal bone. The cuts are connected transversely at both ends and the loose segment of bone is removed from each fragment thus creating a trough which extends three inches proximally and distally from the fracture site. The exact dimensions of the gutter are measured and a full thickness graft, wider than the gutter by one thickness of the saw blade, is removed from the tibia. By means of a mallet and bone set, the graft is firmly fitted into the gutter. Stability is best enforced by means of metallic screws.

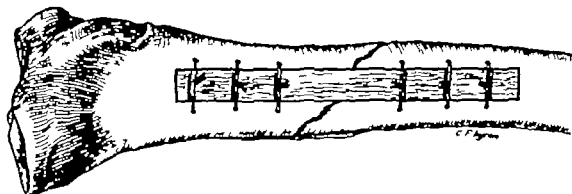

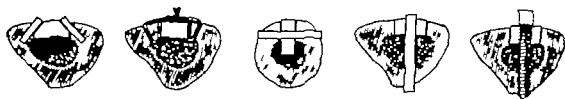

FIG. 451.—Inlay graft from opposite tibia (Albee) with various methods of fixing graft to fragments.

Diamond Inlay Graft

Technic (Gallie).—Gallie cuts a large diamond-shaped segment, four to five inches in length from both fragments, forming the wide central portion at the site of the fracture. A graft of slightly larger dimensions is taken from the tibia of the opposite leg and wedged tightly into the prepared space as the fracture is reduced.

By this procedure union may take place but absolute fixation is difficult to maintain. The method also possesses other disadvantages common to all inlay grafts.

MASSIVE SLIDING GRAFT

Gill has devised a technic which embodies the use of a sliding graft of approximately one-half the circumference of the bone and from four to six inches

of its length. Rustless steel screws are utilized for fixation. Based on this same principle, Flanagan has revised and improved this technic for use in the tibia and femur. Flanagan's procedure is particularly applicable to the bridging of bone defects (p. 710). Armstrong employs a somewhat similar procedure, based on Gill's operation, which he calls the "split bone" technic.

Fig. 433.—End result of massive sliding graft, both bones of forearm, applied elsewhere grafts sequestered. Loss of bone renders subsequent procedures difficult.

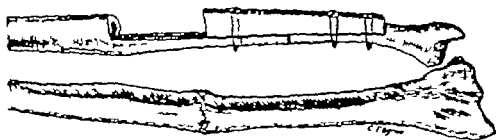

Fig. 434.—Massive sliding graft (Gill)

Technic (Gill)—Through an incision along the length of the bone the periosteum of both fragments is split longitudinally. With a motor saw, from one half to two-thirds of the thickness of each fragment is raised for a total distance of four inches, the major portion of the length being taken from the longer fragment. This long portion is placed across the fracture site in contact with both fragments and fastened with two or more metal or bone screws. If the two fragments are not in contact no effort is made to bring them into apposition entire reliance for union is placed upon the heavy bone plate.

Buchanan described a technic for ununited fractures which we have employed in several cases when bone was not available from the opposite tibia for the onlay graft. In every case, solid union was obtained. Wagner has supplemented the procedure by fixing the graft in place with steel screws.

Technic (Buchanan Wagner)—The ends of the fragments are prepared and the grafts removed as described in the technic for the sliding graft. The longer segment is placed into the open medullary canal, bridging the fracture site, and its endosteal surface is apposed to the endosteal surface of the fragments posteriorly. Fixation is secured by four to six steel or Vitallium self tapping screws (Fig 451D)

INTRAMEDULLARY BONE GRAFT

Campbell tried the intramedullary method of bone grafting in both fresh and ununited fractures. The many failures associated with this method led to the adoption of the onlay bone-graft technic. When union did take place, even in fresh fractures, consolidation was often so delayed that, generally function of the adjacent joints was permanently impaired. The undesirable effects on endosteal callus from a tight intramedullary apparatus has been previously discussed (p 367). As a rule therefore, the use of intramedullary bone pegs alone as a means of inducing union in ununited fractures of the shafts of long bones is not only to be deplored, but also condemned. The procedure was originally employed principally in the shaft of the femur. We now limit its occasional application to the metacarpal and metatarsal bones, the trochanteric region, the neck of the humerus and the distal end of the radius, i.e., chiefly in metaphyseal regions. Although the subsequent technics are given only for the shaft of the femur, the principles of the operation do not differ for other locations.

The use of metallic intramedullary pins or rods, even in the treatment of ordinary nonunion of the shaft of the long bones, is not advisable. Considerably more must be known about the end results of medullary fixation with metallic pins before its indications are expanded.

Technic.—A five inch graft, three-eighths inch in width, is taken from the tibia and shaped to fit snugly into the medulla of the lower fragment. The fractured surfaces are then approximated, as much as possible of the protruding end of the graft being inserted into the medulla of the upper fragment. At the most, this is only one and one-half inches, as the soft tissues will not stretch sufficiently to permit the insertion of a longer portion. The extremity must be held very gently that no strain will be placed upon the graft otherwise, a fracture is inevitable and the purpose of the operation defeated. Alignment is maintained, but complete fixation is practically impossible.

Technic (Hoglund)—The ends of the fragments are exposed and freshened. By means of a round burr or curette, sclerotic bone plugs are removed from the medullary canal in each fragment. A bone graft of a width which corresponds to the diameter of the medullary canal is now cut from the shaft of the longer fragment at a distance of one inch from the fracture, leaving a complete ring of bone at the fractured end. The end of the graft nearest the fracture is made into a point, while the other end is cut squarely across. With the fragments in satisfactory alignment the graft, its pointed end toward the fracture, is now forced into the medullary canal and across the line of fracture until each fragment contains one half the graft. Thus, the fracture will be held against lateral displacement by the intact ring at the fracture site. If desired, the graft may be more securely fixed by screws.

Ryerson has modified the usual technic, believing that a short intramedullary graft does not provide leverage necessary to insure the desired stability, that a long one cannot be inserted by the methods described above, and further, that in the smaller bones the medullary cavity is not sufficiently large to admit an intramedullary graft of proper length. He obviates these difficulties by combining the principles of the inlay onlay and intramedullary grafts

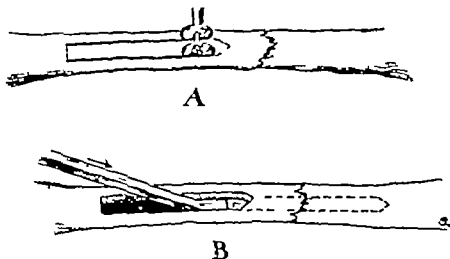

Fig. 484.—Intramedullary graft, technic of Høglund. A Graft cut from one fragment, with pointed end adjacent to fracture site. B Graft forced into intramedullary canal and across fracture site, leaving continuity of bone intact adjacent to fracture on fragment from which graft was removed. (Redrawn from Høglund, *Lancet* Surg. Gynec. Obst. 21: 242, 1917)

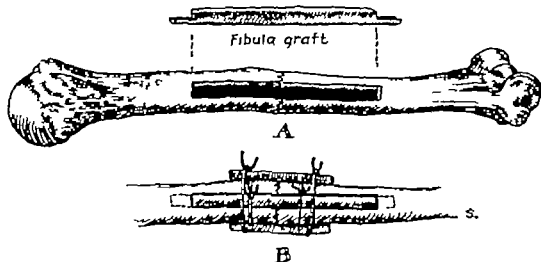

Fig. 485.—Combined intramedullary and inlay graft (Ryerson). A Graft from fibula slightly longer than trough. B Extremities of graft introduced into medulla of each fragment. Segments removed in forming trough used as supplementary grafts. (Redrawn from Ryerson, *Edwin W. South. M. J.* 29: 512, 1926)

Technic (Ryerson)—A long slot is cut in both fragments, in a manner similar to that described for the Albee inlay procedure. A hole is then drilled still farther along the shaft, beyond the slot into the medullary cavity of each fragment. A graft is removed from the fibula and fashioned to fit accurately into the slot with a one half inch prolongation of smaller size at each end. These ends are driven into the medullary canal at each end of the slot as the graft is applied. Strong chromic catgut ligatures are tied around the bones near the fracture. The pieces of bone removed in making the slots are laid on each side of the fracture site and similarly tied in place.

OBLIQUE UNUNITED FRACTURES

Oblique fractures ordinarily unite rather readily unless muscle tissue is interposed, or contact between the fragments is lacking. If the fracture surfaces are short, the routine onlay graft is utilized. If the surfaces are long efficient fixation and osteogenesis may be accomplished without the aid of a massive cortical graft.

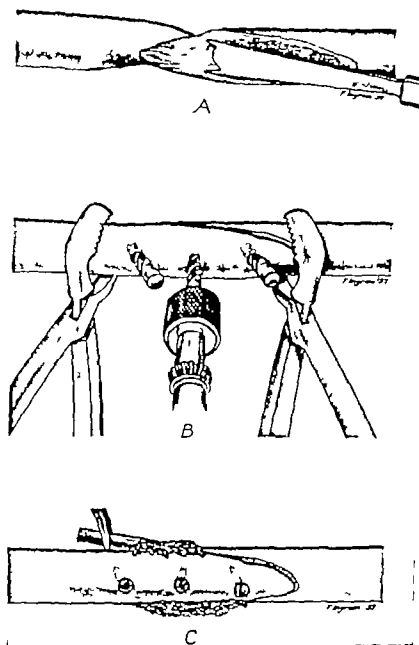

Fig. 487.—Technic for nonunion of oblique fractures. *A* Fractured surfaces trephined. *B* Fragments replaced in proper position, and traversed by drills. *C* Fixation secured by transfixion screws; endosteum and cancellous bone packed about fracture site.

Technic.—The site of fracture is exposed, the periosteum being conserved intact as far as possible, and the tissue between the fragments is removed. After denudation of the fractured surfaces to practically normal bone, and clearance of the medullary canal both fragments are restored to anatomic alignment and

held by a bone clamp. With a one-eighth inch drill point, two or three holes are then drilled across the oblique fracture surfaces at slightly divergent angles. Screws of appropriate size are used to fix the fracture. The normal osteogenic processes are facilitated by rather generous amounts of cavernous bone from the ilium packed about the line of the fracture.

UNUNITED FRACTURES OF THE LONG BONES AND SPECIAL REGIONS

To avoid repetition the foregoing techniques have been described for the treatment of ununited fractures in general. Subsequent discussions will deal with the application of these methods to specific fractures.

UNUNITED FRACTURES OF THE METATARSAL BONES

Ununited fractures of the metatarsal bones are rather rare, usually resulting from a lack of apposition and contact of the fragments or in connection with some septic process which precluded union. The nonunion is most often in the distal third.

Technic.—The fracture is exposed by a dorsal incision. After mobilization of the fragments, the ends are denuded and freshened by gentle bites with a rongeur. This process should not be sufficiently extensive to produce undue shortening. After reaming out the medullary canal the fragments are approximated and the fit checked for maximum contact. After subsequent minor re-adjustments of the fit fixation is maintained by an intramedullary bone peg or by an intramedullary wire as described for fresh fractures (p. 380). Two catgut sutures are then passed around the bone proximal and distal to the fracture. Thin, flexible osteoperiosteal grafts, or segments of cancellous bone from the ilium are tied in place about the fracture site, so as to provide a flexible osteogenic envelopment of three-fourths of the circumference of the fracture.

After Treatment.—Convalescent care follows essentially the same pattern as that described for fresh fractures of the metatarsal bones (p. 381), except that weight bearing must not be allowed until six or eight weeks have elapsed, and then only if adequate callus or union is present.

UNUNITED FRACTURES OF THE INTERNAL MALLEOLUS

Even in efficiently treated Pott's fractures, the internal malleolus occasionally fails to unite. Usually malposition with the malleolus displaced forward is associated with nonunion. There are three possibilities as to treatment. (1) Conservative therapy in the form of an ankle corset, scaphoid patch, inner heel wedge, or arch support, may be advisable if the fragment is small and the patient's occupation does not necessitate walking over rough ground. (2) If there is sclerosis of bone adjacent to the fracture site surfaces, considerable absorption of bone as to preclude an accurate fit and the proximal portion of the malleolus is sufficient to preserve the ankle mortise, resection of the distal or ununited fragment is preferable to bone grafting. (3) Briefly stated a bone-grafting procedure is indicated if neither of the above two procedures seems applicable.

Resection of the Internal Malleolus.—The skin is incised longitudinally for two inches over the internal malleolus. The fascia and ligament are divided in line with the skin incision. The distal fragment is hulled out of the



Fig. 451.—A One month after intramedullary graft for nonunion of fracture of internal malleolus. B Seven years after resection, ankle is stable though there are beginning mild arthritis changes. Internal mal-union of the internal malleolus which can be removed if stability of the ankle is to be preserved. C Failure of grafting procedure. This is the maximum amount of

ligament subperiosteally by sharp dissection, without interruption of its continuity in a transverse plane. Care should be exercised to avoid cutting the posterior tibial tendon, or adjacent structures.

After Treatment.—Weight bearing may be begun three weeks postoperatively, with the ankle in a leather corset.

Bone Graft.—An incision is made directly over the malleolus in line with its anterior border. The bone is exposed by subperiosteal dissection over the anterior one half or two-thirds, and the fractured surface of each fragment is denuded. A bone peg two inches in length and slightly larger than a No. 19 drill hole is removed from the upper third of the tibia. The fragments are then approximated. With a No. 19 drill, a hole is next made through both fragments from below in an upward and lateral direction and the graft is driven tightly into this hole a steel driver or inlay being used for the purpose. Cavernous bone from the upper third of the tibia is packed about the line of fracture on the medial aspect in a manner which prevents contact between the chips and the ankle joint.

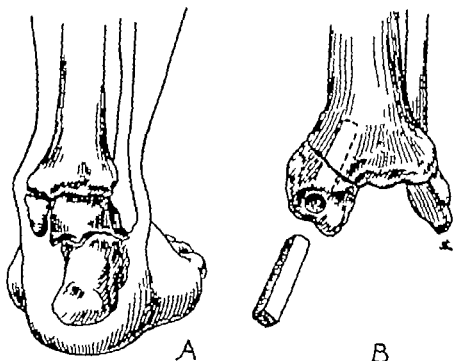

Fig. 450.—A Ununited fracture of internal malleolus. B Fractured surfaces freshened, fracture reduced, and fragments held in place by autogenous bone peg.

A rustless steel screw may be utilized for fixation, although probably an autogenous graft is preferable.

After Treatment.—The leg is placed in a walking cast from the toes to just below the knee as soon as the postoperative reaction has subsided, walking is permitted with the aid of crutches. After the fourth or fifth week the crutches may be discarded and full weight bearing begun. The cast is removed at the end of eight weeks. A leather ankle corset is then applied and a leather cork arch support is fitted in an orthopedic shoe and both are worn for a period of three months.

UNUNITED FRACTURES OF THE TIBIA

Ununited fractures of the tibia are best treated by the onlay bone graft method. The graft is placed on the lateral surface of the tibia as far posteriorly

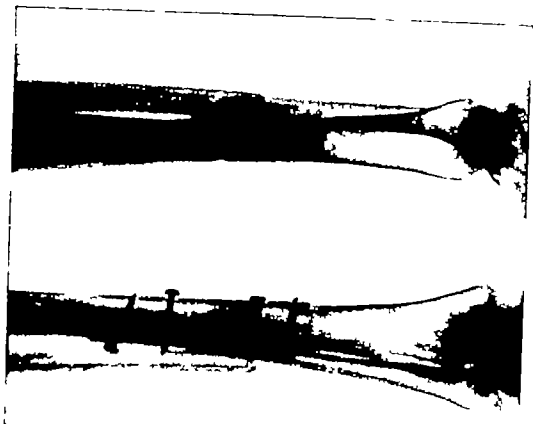

FIG. 481—Same as FIG. 480 four years after dual onlay graft.

FIG. 482—Nonunion following osteotomy failure to produce union by sliding inlay graft.



Fig. 462.—A Oblique comminuted fracture of upper third of tibia with fracture of tibial plateau. B Satisfactory restoration of fragments. C Fracture of shaft failed to unite treated by a single oblique graft.

as possible. When both tibiae are involved in an ununited fracture, an autogenous onlay bone graft on both bones is usually not practical. In this event, a homogenous graft from the bone bank, supplemented by fresh iliac bone is a satisfactory substitute. In lieu of this procedure, a sliding inlay graft, or a massive sliding graft may be utilized. The status of union or nonunion of the fibula is entirely disregarded. If malunion is present, however osteotomy through the fibula may be necessary before satisfactory alignment and apposition of the tibia are possible.

After Treatment.—With the knee partially flexed a cast is applied from the groin to the toes, and a window is cut from just above the knee to the dorsum of the foot to allow for postoperative swelling. At eight weeks, the cast is removed and roentgenograms are made to determine the degree of union. If the roentgenogram shows evidence of beginning union and clinically the fracture site is solid, the extremity is placed in a walking cast from the groin to the toes, steel joints being incorporated at the knee with a drop ring catch to permit passive motion. Weight bearing with the aid of crutches is then gradually resumed. At three months postoperatively union has usually progressed sufficiently to warrant the application of a leather lacer brace with a drop ring catch at the knee. The brace is generally discarded at six months.

UNUNITED FRACTURES OF THE PATELLA

In the future nonunion of a fracture of the patella will probably be relatively rare. In the presence of comminution, the fragments are excised, thereby eliminating the possibility of nonunion. Without comminution, internal fixation by wire sutures of the fresh fracture is eminently satisfactory so far as union is concerned.

If the fragments are closely approximated, fibrous union may be compatible with function. Subsequent arthritic changes will be more or less proportionate to the incongruity of the articular surfaces of the patella. With separation of the fragments, or with comminution and nonunion, partial or total excision of the patella, as utilized for fresh fractures, is indicated. Plastic procedures to re-establish normal tension in the quadriceps mechanism may augment the routine procedures for the fresh fractures. In some cases, it may be necessary to lay generous fascial strips longitudinally between the quadriceps and patellar tendons, in order to restore a strong continuity. If the quadriceps tendon is under undue tension and tends to distract the line of repair a Bunnell pull-out suture is inserted well proximal to the transverse incision through the quadriceps tendon. The ends of the pull-out suture are run off through the skin distally and slight traction is maintained by means of a Spanish windlass for a period of two to three weeks.

UNUNITED FRACTURES OF THE FEMUR

Ununited Supracondylar Fractures of the Femur

Fortunately ununited fractures of the lower end of the femur are exceedingly rare. When nonunion does occur in this region, union is secured with difficulty. Nonunion of a long oblique fracture through the metaphyseal region is treated as suggested on p 634.

In nonunion of transverse or short oblique fractures just above the condyle, either of two types of procedures may be carried out as follows (1) In relatively recent fractures in young individuals, a right angle blade plate may be utilized for fixation, as described for fresh fractures. The metallic fixation is supplemented by a generous number of iliac grafts placed about the fracture. (2) If the condyle is too osteoporotic for adequate fixation with a blade plate, a dual onlay bone graft applied in much the same manner as described for ununited Colles' fractures (p. 727), may be employed. In the majority of cases by the time such procedures become necessary, motion of the joint is reduced to only a few degrees by a fibrous intra articular and extra articular ankylosis. Osteoporosis of the condyles is so far advanced that only a shell of the original condyle remains.

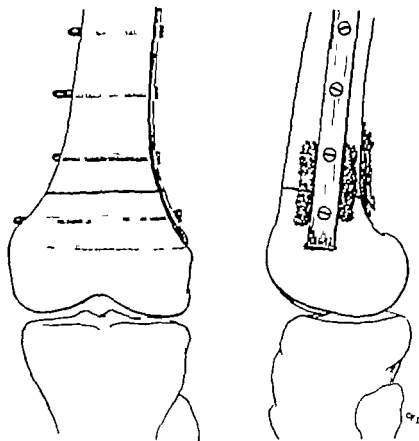

Fig. 482.—In nonunion of relatively recent origin, fracture surfaces are denuded and fixed in place by right-angle blade plate. Osteogenesis promoted by a generous number of iliac grafts placed about fracture.

Technic.—A six inch longitudinal incision of sufficient length to give access to the condyles of the femur and to the distal four inches of the shaft is made over the lateral aspect of the lower end of the femur. The fractured surfaces are denuded of scar tissue, and properly aligned. A right angle blade plate of proper dimensions to penetrate both cortices of the condyles of the femur is inserted and the stability of the fixation checked. If adequate, the longitudinal portion of the blade is fixed to the shaft of the femur with an appropriate number of screws. A generous amount of cavernous bones from the ilium is packed about the entire circumference of the fracture site. During the above procedure an attempt should be made to avoid violation of the suprapatellar pouch in many instances, however, this will not be possible.

The technic described above may be reinforced by a graft, the proximal portion being applied as an onlay the distal portion is an intra-osseous graft forced into the condyle. To minimize the amount of foreign material, the graft, blade plate and cortices of the shaft may be transfixed by the same screws, thus producing the same effect as a dual graft (p 625)

When the procedures described above have failed, or there is a probability of failure the following operation, which entails fusion of the knee offers a better prospect of solid union.

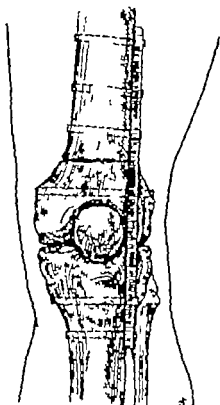

Fig. 464.—Nonunion of supracondylar fracture of femur of long duration. Agasselli replica of original condyle precludes adequate fixation. Since ankylosis is relatively well established, technic for establishing union may necessitate extension of graft across knee joint.

Technic.—The incision is begun over the lateral aspect of the tibia three inches below the knee, extended across the anterolateral aspect of the knee, and up the lateral aspect of the thigh for a distance of five inches. The vastus lateralis muscle is retracted laterally and the periosteum is incised and elevated over one-third of the lateral surface of the femur. After all scar tissue is dissected from the line of fracture, the ends of the bones are freshened. The knee joint is then opened, and the articular cartilage is excised from the surfaces of the tibia, femur and patella. With the fragments in satisfactory alignment, a groove is made in the external condyles of the femur and tibia, and a flat surface created on the anterolateral aspect of the shafts of both bones. The graft is then prepared as an onlay placed on these flat surfaces, bridging the joint, and fixed with six metallic screws of appropriate length. The fused knee joint may be reinforced by crossed Knowles pins. Cancellous grafts should be applied to promote osteogenesis at both the fracture line and the knee joint.

After Treatment.—The extremity is immobilized in a single spica cast from above the crest of the ilium to the toes, the knee and hip being held in

FIG. 481.—A. Nonunion of compound infected supracondylar fracture. B. After operation as described for oblique fractures. Four autogenous bone pegs used for fixation. C. Solid union after adding graft from tibia on same side bridging knee joint and fracture site. Stainless steel nails across fracture for supplementary fixation.

complete extension. A window is usually cut from just below the groin to the ankle, to allow for postoperative swelling. This cast is removed at the end of eight weeks and roentgenograms are made to determine the progress of union, if satisfactory the spica cast is replaced by a walking cast of similar length, and weight-bearing is gradually resumed. If union is not sufficiently solid, another single spica cast is applied and weight bearing is delayed for a month. At three months, a Thomas caliper brace, with a leather lacer corset extending from the groin to the ankle, is fitted and worn for a period of at least three additional months.

Ununited Fractures of the Shaft of the Femur

Ununited fractures of the shaft of the femur at any point below the subtrochanteric region or above the supracondylar region are best treated by an onlay bone graft (p 619). A graft one inch in width and six to eight inches



FIG. 466.—Nonunion of femur. Fragments solidly united in excellent position twenty-eight months after onlay graft. Graft incorporated in callus.

in length is applied to the lateral or anterolateral surface of the bone with six metallic screws. In the middle and upper thirds of the femur there is always a tendency to lateral and anterior bowing, with displacement of the proximal end of the graft. For added strength in this region, or in any case where a

single onlay graft does not provide sufficient stability, the dual onlay graft is applicable. Or, a plate and graft may be combined.

After Treatment—With the knee and hip in 150 degrees' flexion, a cast is applied from the nipple line to the toes and to the knee on the unaffected side. At eight weeks postoperatively, the cast is replaced by a walking splint cast extending from the nipple line to the toes, joints being incorporated at the knee to permit passive motion. After four weeks, if union is adequate a reinforced leather lacer corset which duplicates the cast, with a rigid joint at the hip and a drop ring catch at the knee is fitted. Four weeks later, free motion is allowed in these joints. The brace should not be discarded entirely until six months after operation.

Ununited Subtrochanteric Fractures

Ununited fractures of the subtrochanteric region although rather rare, warrant description in that the ordinary types of grafts will not conform to the contour of the bone and do not provide adequate fixation. There is always such a pronounced tendency toward bowing in this region that the use of a graft alone is inadequate. A blade plate or other apparatus, as utilized for intertrochanteric fractures, provides adequate fixation. The normal reparative processes are facilitated by the use of both cortical and cancellous grafts.

If deformity is excessive a period of preoperative skeletal traction to regain length and proper alignment materially reduces the magnitude of the operation. At operation the patient should be placed on a fracture table in the supine position, with the affected extremity draped into the sterile field to allow manipulation of the extremity should this become necessary.

Technic.—The upper third of the shaft of the femur and the lateral and anterior aspects of the greater trochanter are exposed through a lateral incision seven inches in length (p 179). The vastus lateralis muscle is stripped subperiosteally from the anterior aspect of the shaft of the femur and held in a medial position by means of a Blount anvil retractor. The latter is also of immeasurable benefit later in the operation in producing pressure and counter pressure on the bone. Considerable stripping and dissection is usually necessary before both fragments are thoroughly mobilized. The ends of the fragments are denuded of scar tissue and freshened and the medullary canals are reamed out. The ends of the fragments are shaped to provide maximum contact and a stable reduction. Long oblique fractures are handled as described on p 634. A Blount blade plate of appropriate length is next inserted in the manner described for fresh trochanteric fractures (p 426). With the foot of the affected extremity tied to the sterily draped foot piece traction is exerted and the fragments are manipulated into proper position and alignment with the shaft portion of the blade. Proper rotary relationships are checked, and screws of appropriate length and size are then inserted for fixation.

While this procedure is in progress, a full thickness cortical graft is excised from the opposite tibia. The cortical graft is laid on the anterior surface of the shaft without screw or tie fixation. Generous amounts of cancellous grafts are placed around the entire circumference of the fracture. Iliac bone is par-

ticularly efficacious. The grafts are maintained in situ by a careful suture of the vastus lateralis muscle.

After Treatment.—(See p 645)

Fig. 457—A As in this case, oblique fractures of femur usually fail to unite only from a total lack of contact of fragments. B Eight weeks after denudation of fracture surfaces, fixation with two transfixion screws and an onlay bone graft to anterior surface of femur.

Ununited Peritrochanteric and Intertrochanteric Fractures of the Femur

Ununited fractures of the femur in this region are usually the result of poor approximation or lack of approximation from inefficient or no treatment.

As a rule, a rather marked degree of shortening associated with coxa vara deformity is present. Since circulation is adequate the ends of the fragments are usually absorbed to only a moderate degree.

The majority of these patients being elderly, procedures of considerable magnitude are inappropriate. With proper approximation and fixation the normal osteogenic powers are with a few exceptions, adequate. Consequently, extensive bone grafting procedures are unnecessary. In the presence of a rather marked degree of coxa vara deformity, a short period of skeletal traction to regain length minimizes the surgical procedure. The patient is placed on the fracture table for the operation with the legs tied to the foot pieces in the same manner as described for the insertion of a Smith Peterson nail for a central fracture of the neck of the femur (p. 435).

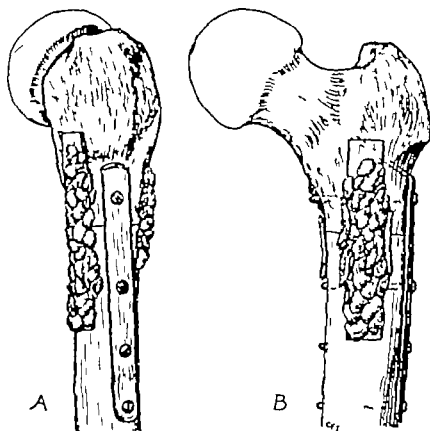

FIG. 442.—Ununited subtrochanteric fractures are best fixed by a metal plate, to counteract pronounced tendency toward bowing in this region. Cortical and cancellous grafts are adequate to reinforce normal reparative processes.

Technic.—The lateral portion of the neck of the femur, the fracture site, the trochanter and the upper four or five inches of the shaft of the femur are exposed through a curved lateral incision between the tensor fascia femoris and the gluteus medius muscles (p. 150). Fibrous tissue is excised from the fracture surfaces, the fragments are freshened and the fracture is reduced. Internal fixation is effected by the use of a blade plate or other apparatus, as for fresh intertrochanteric fractures (p. 426). Defects at the fracture site are packed with cancellous bone from the adjacent ilium. Prior to closure of the wound, final roentgenograms should be made in both the anteroposterior and lateral views, to confirm the position and approximation of the fragments.

After Treatment.—If the outer fragment or trochanter is osteoporotic and metallic fixation seems inadequate, some type of skeletal traction to the lower end of the femur, with the leg in balanced traction, should be maintained for at least three or four weeks. During this time, knee exercises and measures to preserve muscle tone may be carried out. In a few peritrochanteric fractures, a body cast incorporating a Hoke-Martin traction apparatus may be necessary. Ordinarily all immobilization and restraint is removed after eight weeks. Three months postoperatively walking is permitted with crutches. Full weight-bearing is not resumed until roentgenograms reveal sufficient union to preclude recurrence of the coxa vara deformity.

UNUNITED FRACTURES OF THE NECK OF THE FEMUR

Pathologically and physiologically, there is such a wide difference between complete central or intracapsular fractures of the neck of the femur and those of the long bones that, under no circumstances should they be considered together. Nonunion occurs more frequently in the neck of the femur than in any other part of the skeletal system. Sir Astley Cooper and a majority of the older surgeons believed this fracture united only by fibrous tissue, and even since the year 1900 one can find statements to the effect that osseous union does not take place.

A great contribution to the treatment of fractures of the neck of the femur was the abduction treatment described by Royal Whitman in 1896. This procedure was soon accepted by the majority of orthopedic surgeons, as Whitman and others produced conclusive evidence of securing osseous union in many cases. For a time, indeed, failures were believed to be of rare incidence. As the years passed, however, the measure was found to be successful in only 50 per cent of patients thus leaving a rather large number in whom the fracture failed to unite.

The end results of treatment by internal fixation would suggest that central fractures of the neck of the femur are no longer unsolved problems. It is safe to say however that the problem may be considered as only partially solved. Boyd and George, in a review of 176 fractures of the neck of the femur which were followed for one year or longer found union in 85 per cent and nonunion in 15 per cent. In 60 per cent of the nonunions, aseptic necrosis of the head of the femur was present. 32.6 of the patients who obtained union exhibited similar changes or arthritic changes. Consequently the approach in the future will place emphasis upon the prevention of aseptic necrosis rather than upon the problem of nonunion.

Even with efficient treatment, one can of course always anticipate a sufficient number of nonunions to warrant thoughtful study. Factors which may have a bearing on the high incidence of nonunion of fractures in this region are discussed briefly.

- 1 Since an adequate blood supply is the most important requisite to the production of callus, retarded or failure of reestablishment of vascularity across the fracture site must play a major role in nonunion. Wolcott has demonstrated an anastomosis between the arteries of the ligamentum teres the head and the posterior capsule. The majority of complete fractures of the neck of the femur occur through Ward's triangle, which is a weak area bounded by trabecular lines

of pressure and tension, with advancing age the bone in this triangle is gradually replaced by fat. When the femoral neck is fractured through this region, the anastomosis of the vessels is interrupted and the femoral head may be deprived of the majority of its blood supply from the nutrient and capsular arteries. The vessel in the ligamentum teres usually is incapable of maintaining the viability of the head unassisted in elderly individuals, particularly the

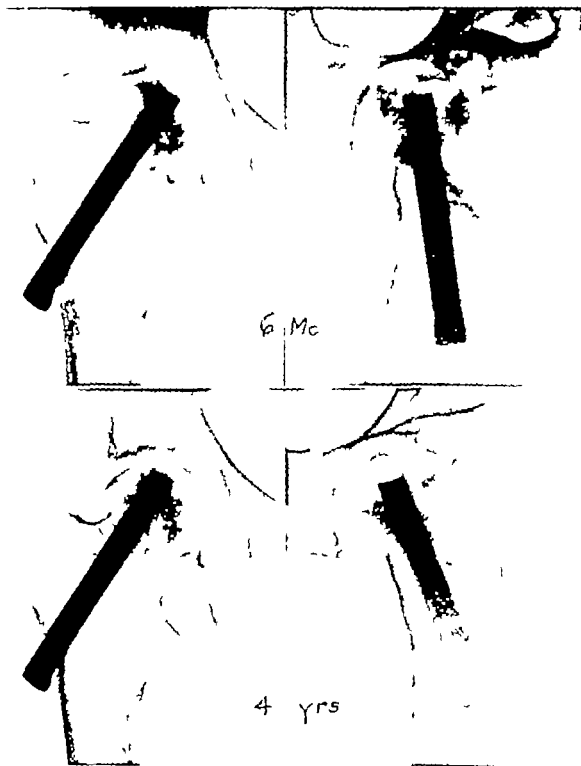

Fig 469.—At six months patient complained of pain in hip, and roentgenograms would seem to verify an impending nonunion. Premature removal of internal fixation would probably have been deciding factor between union and nonunion. At four years, patient has an excellent hip.

lumen of the vessel may be decreased in size or occluded. These conditions may be largely responsible for the slow process of healing of this particular fracture.

In our series of cases the percentage of viable heads following the old Whitman method of treatment, and the present treatment by internal fixation, is essentially the same. This would suggest that the form of therapy probably had little to do with the survival of the head. It would seem that, in most cases, the die is cast at the time of the fracture as to whether the head will or will not remain viable. Interruption of the capsular vessels posteriorly probably plays the predominant role. In a few border line cases, the head of the femur may survive from prompt and efficient treatment, due to an ingrowth of capillaries across the fracture site.

2. An inaccurate reduction or no reduction at all is undoubtedly responsible for nonunion in many cases. Callus is derived chiefly from the distal fragment, and union occurs, not from periosteal proliferation but from endosteal callus. The cambium layer is absent from the soft tissue coverings of the neck. A perusal of our cases suggests that inaccurate reduction is a less important factor than inadequate fixation. Union may be expected to take place with less than an anatomic reduction provided internal fixation holds firm.

3. Improper nailing followed by a loss of fixation is an important factor in the production of nonunion. A constant shearing action at the fracture site interrupts the normal process of repair and revascularization. With proper nailing the shearing action at the fracture site is eliminated and is probably not a factor in nonunion, even in Pauwel's type III fractures.

Pain in the hip three or four months after internal fixation, is usually due to lack of union. Except for protrusion through the head or out into the soft tissues adjacent to the trochanter the nail is not responsible for any symptoms. Premature removal of internal fixation does not relieve the pain and may be the deciding factor between union and nonunion.

4. Inefficient after treatment, wherein functional use is permitted before nature has had time to consolidate the new bone firmly may lead to impairment and perhaps disintegration of the reparative process.

5. The capsule may be torn and caught between the fragments.

Santos, Phemister, Sherman and others, have reported the pathologic and reparative processes which take place in the head. When the living head unites and function is increased, the structure of the head and neck is gradually restored to normal. When the living head fails to unite, atrophy may progress until only a small portion remains. When the dead head unites, the entire head may be gradually replaced by new bone from the distal fragment or the head may be only partially replaced, the remaining portion being a sequestrum. In the latter event, the globular contour of the head becomes incongruous. When the dead head fails to unite, its size usually is diminished by a process of erosion and absorption. Subsequently however the structures may be invaded by new bone until entirely restored and the appearance approaches that of a living head and the surrounding bone.

Theoretically it is possible to determine from the roentgenograms the status of viability of the head of the femur. If the head retains its blood supply it should undergo the same degree of atrophy of disuse as the adjacent structures. If devoid of blood supply it should retain its original density in contrast

to the osteoporosis of the surrounding structures. In cases of long standing the head may present a mottled appearance, suggesting the replacement of some of the areas of necrosis by new or viable bone, the mesial and superior portions of the head being the last to be transformed, should appear more dense than the remainder of the head. This process of creeping substitution, according to Phemister may require from one and one-half to three years. If weight bearing is begun before replacement is complete, the head will probably collapse and degenerative changes will take place on both sides of the joint.

The roentgenogram does not reveal the changes in the cartilage. In general the degenerative changes in the articular cartilage conform more or less to the areas of viable and nonviable bone in the head of the femur. In any case if the blood supply does not reach the bone adjacent to the cartilage within several months after the fracture, the articular cartilage may be expected to degenerate completely and eventually to be replaced by fibrous tissue or fibro-cartilage, or even the bare bone may remain exposed.

Although creeping substitution entirely replaces old bone with new, the anatomy is hardly normal. Replacement is rather irregular, relatively good bone being interspersed with rather poor areas and cavities filled with a fatty substance. The bone structure in association with the degenerative changes in the articular cartilage eventually leads to arthritis.

Nonunion not only takes place more often but is reached at a much earlier period in central or intraepiphyseal fractures of the neck of the femur than in any other location. Following efficient treatment with internal fixation the question as to when a fresh fracture graduates from an acute stage into a state of delayed or nonunion is primarily an academic one. We have observed fractures which united as late as one year after a nailing procedure. Frequently, however, at six months or even earlier one may be relatively safe in a prediction that a fracture will proceed to a nonunion. The converse of this statement is not necessarily true. One year is ordinarily a minimum period in which to ascertain definitely the presence of a union, and two years to determine the status of the viability of the head. In poorly treated cases one may institute measures for nonunion as early as six weeks following the fracture.

After the fresh fracture, the amount of absorption of the neck, the degenerative changes in the head of the femur and the arthritic changes ordinarily increase with the lapse of time. Thus, the prospect of securing even a fairly accurate anatomic restoration becomes less favorable as nonunion continues.

Considerations Preliminary to Surgery

Ununited fractures of the neck of the femur present a condition which renders the patient a more or less permanent invalid unless surgical treatment is undertaken. In the presence of a strong fibrous union walking with a decided limp and some degree of pain is possible though the patient's endurance is poor. The majority of patients require the use of crutches for support. Such a condition however, can no longer be described as hopeless or insurmountable by surgery. An operation for this condition should offer a 60 to 75 per cent chance that the patient will be relieved of his pain with sufficient stability for ordinary weight-bearing, and a fair range of motion. To accomplish this, a firm bony support must be provided to some portion of the upper extremity of the femur.

The selection of the proper method of treatment is often difficult. An error in judgment may not be revealed until the test of time over a period of two or three years reveals a progressive aseptic necrosis of the head of the femur associated with marked arthritic changes. If the exact status of viability or nonviability of the head of the femur could be determined early the indications for various types of procedures would be materially simplified. This difficulty is encountered, particularly, in ununited fractures that are of less than one year's duration. In cases of questionable viability it is probably preferable to utilize reconstruction methods that do not require a viable head.

Prior to operation all of the following factors must be taken into consideration, the applicability of various surgical procedures in relation to these factors will be discussed in detail.

Age and Physical Status of the Patient—Chronological age and physiologic age do not necessarily coincide. Suffice to say that the majority of these patients will be over 60 years of age and consequently a large number will present a relatively poor surgical risk. Not infrequently they exhibit manifestations of disease of the cardiovascular system and kidneys, and signs of mental deterioration. For these reasons, they are not candidates for the more shocking and lengthy surgical procedures. In patients who are poor surgical risks, we have frequently utilized the simpler surgical procedures which do not require postoperative immobilization or a long period of recumbency in preference to more extensive surgery which might produce a better mechanical hip. The improvement in preoperative and postoperative care of geriatric patients has undoubtedly extended the use of some of the more formidable procedures. The fact remains that the older the physiologic age of the patient, the more difficulties will be encountered both during and after surgery.

Status of the Head of the Femur—A study of serial roentgenograms dating from the original fracture to the time of an established nonunion are of immeasurable benefit in determining the viability or nonviability of the head. On this point alone rests many major decisions as to the proper surgical procedures. Sections of bone removed from the heads of femurs at the operating table will reveal that preoperative roentgenograms are not infallible in this regard. Consequently one should not undertake an operation with a preconceived idea as to the vascularity or avascularity of the head particularly in the questionable cases.

At operation, to prove the viability of the head, the fracture surface is denuded until a uniformly bleeding cancellous surface is presented. At the opposite extreme, nonviability a pithy hard, dense, yellow or white area of cancellous bone which does not bleed, is found.

In 176 patients with fresh fractures of the neck of the femur who were followed for one year or longer the roentgenograms revealed that of the 15 per cent who had nonunion, the head was viable in 60 per cent. Of the remaining 40 per cent in whom the head was supposedly viable, at least one-fourth may be expected to return, from one to two years following surgery for nonunion, with rather marked arthritic changes and scattered evidence of aseptic necrosis.

Other factors which enter into the surgical consideration and render the patient unsuitable for certain types of operations are (1) the presence of ar

thritic changes, (2) degeneration of the articular cartilage, (3) a lack of mobility of the head of the femur in the acetabulum, and (4) a small, atrophic, osteoporotic head

Status of the Neck of the Femur—Some degree of absorption of the neck of the femur takes place in every case of nonunion. The exact factors which vary the amount of the absorption are not too well understood. In some cases, the neck of the femur is absorbed almost completely and in a relatively rapid manner. In others, the length of the neck may be fairly well preserved and remain so for months after a nonunion is well established. Certainly, the best anatomic results are secured in patients in whom the neck has remained relatively normal and without extreme upward displacement and shortening. Excellent functional results from various operations are possible, however, even after absorption of the neck has become extensive.

In the presence of pronounced shortening of the extremity and rather advanced absorption of the neck of the femur, any of the reconstruction procedures are more difficult, and some are contraindicated. The muscles across the joint may be so contracted that it may be difficult or impossible to regain normal length, or to restore even an approximately normal anatomy. Certain operations are predicated upon the reducibility of the remnant of the neck to the head. Although extreme osteoporosis of the trochanter and neck does not necessarily contraindicate any procedure it certainly affects adversely the efficiency of those which incorporate internal fixation.

Duration of Nonunion.—The duration of a nonunion is not necessarily the exact indication or contraindication for any operation. The most favorable time to secure the highest percentage of results from any type of reconstruction is just as soon as the status of a nonunion has been determined. Many of the mechanical and physiologic factors which render a patient unsuitable for certain procedures may as a rule be expected to increase with time.

OPERATIVE TECHNIQUES

The surgical procedures applicable to ununited fractures of the neck of the femur may be grouped into four general classes: (1) osteosynthesis, (2) reconstruction, (3) osteotomy, (4) arthrodesis. In addition, the principles of two or more of these general classes might be combined.

The term "osteosynthesis" is herein used to include any operation whose prime feature is the fixation of a viable head to the neck or trochanter. The term reconstruction operation infers a procedure wherein the head of the femur is removed and a skeletal support is provided by insertion of the remnant of the neck or trochanter into the acetabulum. "Osteotomy" is that group of operations wherein the femur is divided near the lesser trochanter and shifted to provide a more direct line of weight-bearing beneath the head of the femur. The term arthrodesis is self-explanatory.

Obviously, this grouping of operations is purely for simplification of discussion. For example, in an osteotomy if the head is impaled by a pin, one can say that an osteosynthesis has been carried out, though the prime feature of the procedure is the osteotomy, not the osteosynthesis. Some Brackett operations mechanically fulfill the definition for osteotomy though the procedure is carried out quite differently from the ordinary osteotomy.

OSTEOSYNTHESIS FOR UNUNITED FRACTURES OF THE NECK OF THE FEMUR

Operations classified under this heading have much in common surgery entails the preservation of the head of the femur as an articulating unit, and an attempt is made to reconstruct normal anatomy and procure union in so far as the mechanical and physiologic status of the hip will allow. All procedures are designed to induce union between the head of the femur and a remodeled neck or trochanter.

The optimum prerequisites for this group of operations are as follows: little or no absorption of the neck of the femur; a viable, freely movable head; normal density of both fragments; and a strong fibrous union with relatively little upward displacement of the distal fragment.



Fig. 470.—If nonunion is of relatively recent origin, the head and neck of femur are likely to be well preserved and suitable for osteosynthesis. *A*, Six months postoperative. *B*, Four and one-half years postoperative.

Factors which render the patient unsuitable for these procedures are as follows: nonviable head; excessive osteoporosis of all of the structures about the hip joint; partial ankylosis of the head; extreme upward displacement of the distal fragment; a small atrophic head; and marked absorption of the neck of the femur (the exceptions for the Brackett operation are described below).

The types of osteosynthesis are as follows:

Extra-articular osteosynthesis

Metallic internal fixation

Bone-graft operation (Henderson)

Metallic internal fixation combined with iliac or other types of grafts

Intra-articular osteosynthesis

All of the procedures listed under extra-articular osteosynthesis

Technic (Dickson)

Brackett operation

Henderson has laid down some satisfactory rules to guide one in the selection of open versus closed osteosynthesis. By the closed method grafts or metallic fixations are inserted under roentgenographic control, in much the same manner as for fresh fractures of the neck of the femur. By the open procedure, the same technic is carried out though the fracture site is actually exposed, fibrous tissue is removed from between the fragments, and the ends are freshened and fitted as accurately as possible prior to the insertion of the bone graft or metallic fixation.

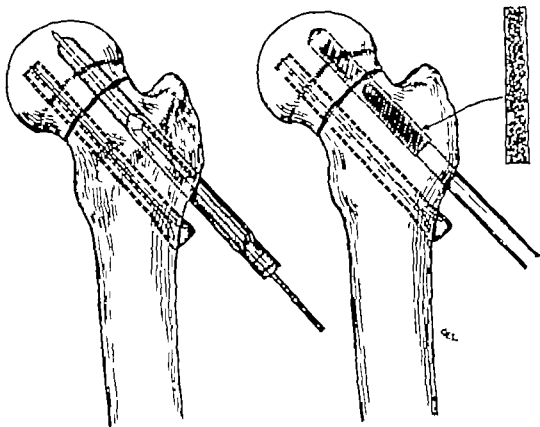

Fig. 471.—Closed osteosynthesis with metallic internal fixation and iliac graft. Nail inserted by same technic as for fresh fracture. Tunnel created for reception of iliac graft by cannulated Henderson reamer.

If the closed or extra-articular technic is to be used all shortening must be overcome prior to operation, and immediate preoperative roentgenograms must show that the femoral head and neck are in relatively normal alignment and position. Henderson points out that if the status of the nonunion is a true pseudarthrosis, i.e., no fibrous union blind insertion of the graft without freshening of the fragments will probably fail. When a graft traverses a typical pseudarthrosis, nutrition and new formation of bone across the fracture site will not be adequate and the graft will gradually disintegrate. If the neck has been extensively absorbed, a great deal of laxity at the fracture is likely and, consequently very little fibrous union. Laxity can be determined preoperatively by anteroposterior roentgenograms made while traction is exerted on the extremity.

Undoubtedly, osteosynthesis produces the most satisfactory functional result of all of the procedures utilized for ununited fractures of the neck of the femur. Unfortunately, only a relatively small group of ununited fractures present the necessary requisites for osteosynthesis.

Fig. 171.—Union after osteomyelitis result excellent at one year, function decreasing with progressive arthritis changes and necrosis of head.
 A Four months. B Seven months. C Two years.

Closed Osteosynthesis

Until the elapse of six weeks nailing of the hip by the routine measures described for fresh fractures of the neck of the femur (p 435) is permissible. After six weeks, a bone graft, preferably in combination with metallic fixation is better than the use of an inert substance alone.

Closed Osteosynthesis by a Fibular Graft (Henderson)—The patient is placed on a fracture table in the same manner as described for internal fixation of fresh fractures of the neck of the femur (p 96). Through a longitudinal lateral incision, the upper portion of the shaft and lateral aspect of the trochanter are exposed (p 179 and p 150). A Kirschner wire is then inserted through the center of the trochanter neck and head, and its position is verified by roentgenograms in two planes. If the wire has been satisfactorily placed, three cannulated reamers of different sizes are used in series to prepare a tunnel or channel for the reception of a graft from the fibula. The last reamer used is a little smaller than the diameter of the fibular graft. Since the reamers are cannulated and threaded over the guide pin there is no deviation in direction. A graft of appropriate length (three to four inches) is removed from the middle half of the fibula. To promote the infiltration of blood vessels into the graft all soft tissue is removed and, with a chisel the cortex is roughened in a fish scale manner. The medullary canal of the graft is then threaded over the guide pin, and driven into the trochanter, neck, and head.

After Treatment.—It is essential that firm adequate postoperative fixation by means of a double spica plaster cast be enforced until bony union is apparently certain. This is a minimum of three months. Subsequent fixation and treatment depends upon the progress of the union. Unsupported weight bearing is rarely permissible under six months.

Roentgenograms should be made at intervals of two months for a period of at least one year. Union should not be considered complete until new trabeculae cross the line of fracture; this must not be confused with overlapping of the old trabeculae.

Henderson reports that of 67 of 77 patients who could be traced, 69 per cent obtained union.

Closed Osteosynthesis With Metallic Internal Fixation and Iliac Grafts—The preliminary measures are carried out as described above in the Henderson technic. Two guide pins are inserted through the trochanter and neck, and into the head in a parallel direction and approximately three fourths to one inch apart. Checkup roentgenograms in the lateral view should show the two pins overlapped and in the center of the neck and head. In the anteroposterior view the distal pin should be parallel and be just above the lower border of the neck. The proximal pin should be parallel and just below the upper border of the neck. A Smith Petersen nail of appropriate length is threaded over the lower guide pin and driven into place, and the lower guide pin is removed. A cannulated Henderson reamer is then threaded over the proximal wire and a tunnel drilled through the trochanter neck, and into the upper portion of the head. The guide pin is removed. A graft is next taken from the middle third of the ilium. The graft should consist of both cortices and the intermediate cancellous bone, and should be slightly smaller than the tunnel. Even with the

two cortices intact, the graft is rather fragile and is inserted purely for osteogenic reasons. The graft is placed in the tunnel and tapped across the fracture site into the head, or if preferred, the tunnel may be packed with small segments of cancellous bone. Cancellous bone should extend throughout the entire length of the tunnel, thereby bridging the gap from the cancellous bone of the head to the cancellous bone of the trochanter.

After Treatment—Essentially the same pattern is followed as that used for fresh fractures of the neck of the femur. Full weight bearing is not allowed until union is definitely established clinically and by roentgenograms.

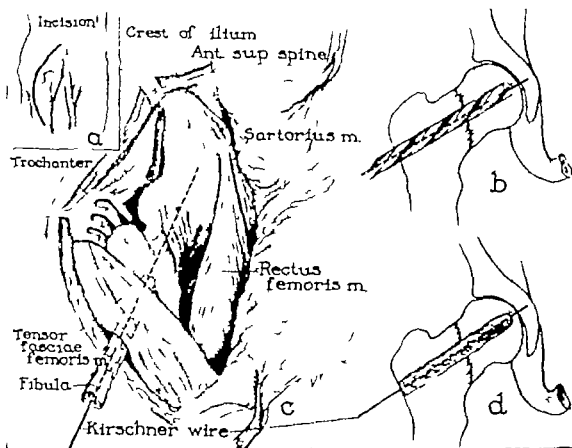

Fig. 473.—Henderson technic of open osteosynthesis. a, Joint exposed through curved lateral incision. Before osteosynthesis is performed, fracture site is exposed, fibrous tissue removed from ends of fragments, and head and neck are accurately fitted together. b, Guide pin inserted in proper position. c, cannulated reamer creates tunnel for reception of graft. c and d, Fibular graft driven into place over guide pin. (From Henderson, M. S., *J Bone & Joint Surg.* 22: 97, 1940.)

Open Osteosynthesis

If the ununited fracture is of more than three or four months duration, open or intra-articular types of osteosynthesis are usually preferable to the closed methods. The techniques described above for extra-articular osteosynthesis are applied, with the following exceptions: a curved lateral incision (p 150) between the tensor fascia femoris and gluteus medius muscles, or variations of the anterior iliofemoral incision (p 149) are utilized to expose the hip joint, the lateral aspect of the trochanter and upper portion of the shaft of the femur. Before the osteosynthesis is performed, the fracture site is exposed and the fibrous tissue removed from the ends of the fragments. One may thus gain an

accurate idea as to the viability of the head. The cancellous surface of the head of the bone should present a uniformly bleeding surface. The ends of the fragments having been freshened, the neck and head are accurately fitted together. The remainder of the technic is carried out as described above.

J. A. Dickson has described an original type of intra-articular bone grafting which is now a part of his osteotomy-osteosynthesis technic. There are occasions, however, when this technic may be utilized with metallic fixation, or in combination with other procedures.

Technic (Dickson).—The fracture is reduced and internal fixation inserted. The anterior aspect of the hip joint is then exposed and a rectangular window is removed from the anterior surface of the neck of the femur adjacent to the fracture site. With a curette fibrous tissue is excised from the fracture site and a cavity created in the cancellous portion of the head of the femur. Cancellous bone from the ilium is then packed into the excavated head across the fracture site, and into the neck of the femur. The rectangular window is replaced and held in place by suture of the capsule (Fig. 491, K).

Brackett Operation

The popularity of the Brackett operation has increased during the past few years under the impetus of articles by Henderson, Magnuson and Ghormley and Rowe. This type of operation is applicable to a large group of patients who fail to meet the rather rigid and exacting requirements for the osteosyntheses listed above. It is to be presumed that their general condition and potentialities for further usefulness warrant an attempt to restore maximum function commensurate with the residual mechanical and physiologic status of the hip joint. The indications for the Brackett operation, as we understand them are essentially those for other types of osteosynthesis, with this exception: if the neck of the femur has been absorbed sufficiently to preclude a satisfactory bone-grafting operation or other type of osteosynthesis, the Brackett operation is applicable. Henderson feels that this procedure is surgically sound, being most suitable for the younger patients with nonunions.

Technic.—The hip is exposed by an anterior iliofemoral incision, its distal limb being curved posteriorly (p. 149) or by a lateral incision through the interval between the tensor fasciae femoris and the gluteus medius muscles (p. 150). The capsule of the joint is incised in line with the neck of the femur and all of the dense scar tissue is excised from the region of the nonunion. The fractured surface of the head of the femur is freshened and excavated to form a concavity or socket for the distal fragment. After this process, the cancellous surface of the proximal fragment should present a fresh, bleeding surface. The remnants or stump of the neck of the femur are removed flush with the shaft from the distal fragment. The greater trochanter is now resected and the freshened surface of the top of the shaft, i. e., the former site of the greater trochanter is fitted into the previously prepared concavity in the head fragment. (Ghormley and Rowe point out that one of the most difficult yet most crucial steps in this operative procedure is the proper mobilization of the upper part of the femoral shaft that good mobility must be secured before the lower fragment is brought into apposition with the upper fragment.) The head should fit in a more or less upright or valgus position, and should be fixed by

some form of metallic fixation (Fig 474) Finally the trochanter with its attached muscles, is anchored to the shaft one to two inches below its original site

After Treatment.—A spica cast is applied from the toes on the affected side and the knee on the opposite side The cast is bivalved at the end of five or six weeks, to allow active and passive motion. Usually at the end of eight weeks postoperatively the patient is able to walk with crutches. Subsequent treatment depends upon the progress of the union

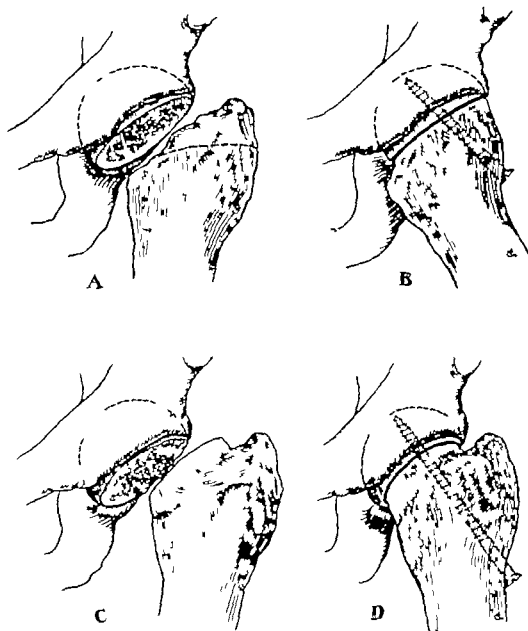

Fig. 474.—Brackett operation. A and B If neck is completely absorbed, trochanter is denuded to raw bone and placed in excavated head fixation secured by large Vitallium screw. Gluteal muscles transplanted distally on shaft. C and D If neck is well preserved, fracture surfaces are freshened and neck placed in concavity of head of femur

Technic (Luck)—The hip joint and anterior surface of the intertrochanteric region are exposed by an anterior iliofemoral incision. After incision of the capsule throughout its length the fractured surface of the head

is freshened. A transverso osteotomy is then carried out near the lower border of the remainder of the femoral neck, thus, the greater trochanter and a portion of the base of the neck lie above the osteotomy. The remaining portion of the femoral neck is resected, leaving the trochanter with the attached abductor muscles undisturbed. The femoral shaft is then placed directly beneath and approximated to the adducted head. The trochanter is placed against a denuded area on the shaft distally and maintained in position by means of a Steinmann pin, which passes upward and inward through the trochanter, shaft, and head.

After Treatment.—A double apica cast is applied incorporating the pin. Both external and internal fixation are removed at eight weeks and weight bearing is gradually instituted.

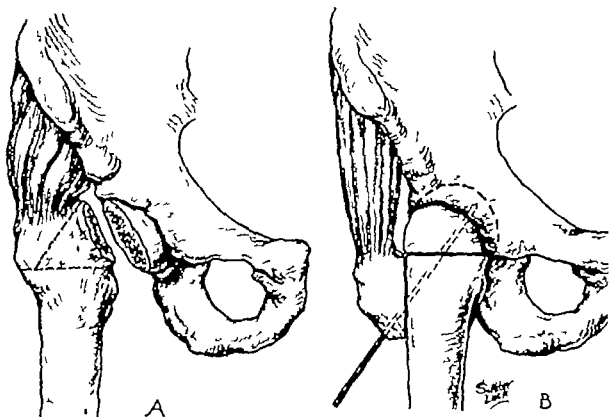

Fig. 478.—Luck reconstruction operation. A, Wedge-shaped section of bone removed, as indicated by dotted lines. B, Shaft displaced directly beneath head of femur. Trochanter attached at lower level. Relationships maintained by Steinmann pin. (Redrawn from Luck, J. V. J. Iowa M. Soc. 23: 620 1934.)

RECONSTRUCTION OPERATION

Restoration of normal anatomy is impossible following necrosis or absorption of the fragments and one cannot, therefore, hope to reestablish normal function. In the majority of cases however by well selected reconstruction operations, one can assure the patient a stable weight bearing extremity, with material improvement in function. Bony support is provided by the insertion of the proximal end of the distal fragment into the acetabulum.

In the presence of a nonviable head, if the neck is relatively well preserved, the Whitman or Albee reconstruction procedures are preferable. The Colonna operation is utilized if the neck has been absorbed.

The common causes of failure following reconstruction are displacement of the neck or trochanter from the acetabulum, gluteal weakness and a hip lump, arthritic changes, and shortening. Function is usually less satisfactory than following the average osteosynthesis or osteotomy.

Smith Petersen and his co-workers have used Vitallium-mold arthroplasty in 42 patients that presented various complications following fractures of the neck of the femur. Depending upon the extent of the degenerative changes, four general types of mold arthroplasties were used.

Routine Mold Arthroplasty—This procedure is utilized when union of the central fracture of the neck of the femur has occurred and the aseptic necrosis of the head of the femur is limited, or minimal. The depressed portion or necrotic area is excised to bleeding bone, and the larger defects obliterated by cancellous bone from the ilium. Aside from this variation, the technic is similar to the technic described in Chapter XVII.

Modified Whitman Reconstruction Operation.—A Whitman reconstruction procedure is combined with mold arthroplasty if the head of the femur is necrotic. If the neck is relatively long transplantation of the greater trochanter may not be necessary. If the neck is short, or if absorption subsequently takes place, the mold may come to rest on the trochanter thereby producing pressure changes accompanied by pain. Or a short neck may rotate out of the mold, thus, transplantation of the trochanter to a lower level is necessary producing a relative lengthening of the neck of the femur and providing the abductor muscles a more efficient leverage.

If union takes place but necrosis of the major portion of the head develops, the entire head is resected, the neck reshaped and the combined procedure, described above, is carried out.

Modified Colonna Reconstruction Operation.—The Colonna procedure is combined with mold arthroplasty in the presence of a nonunion of the neck of the femur, an aviable head and more or less complete absorption of the neck. Because of the tendency of the greater trochanter to sublunate when the hip is adducted, Smith Petersen deepens the acetabulum by one-half inch or so. This is accomplished by a shelf osteotomy making the anterior inferior ilium in a vertical plane and springing the outer cortex laterally. Bone grafts from the iliac crest are then wedged into the crest to maintain the lateral position of the outer cortex. To prevent impingement on the anterior lip of the cotyloid notch the lesser trochanter is exposed subperiosteally and excised, leaving the distal expansion of the iliopsoas muscle intact.

Intertrochanteric Mold Arthroplasty—Smith Petersen and his co-workers report two instances wherein the greater trochanter could not be utilized for a modified Colonna. In one instance after excision of the lesser trochanter the intertrochanteric region was reconstructed to fit the mold the greater trochanter being transplanted to the infratrochanteric region of the shaft. In another instance due to previous extravagant use of internal fixation, the screw had performed a partial osteotomy of the greater trochanter subsequently it was a simple matter to greenstick the greater trochanter medially and downward and counteract the tendency toward subluxation, which the normal lateral deviation of the trochanter encourages. After osteotomy the greater trochanter was fixed to the shaft by a three-flange nail.

Whitman Reconstruction Operation

Technic—The incision is begun one inch posterior to the anterior superior spine and curved distally and posteriorly to cross the femur three inches below the tip of the trochanter. The approach employed for the bone peg operation is also applicable. Dissection is carried down between the tensor fasciae femoris and gluteus medius muscles, the capsule is incised, and the head of the femur is delivered. At the point of insertion of the gluteus medius muscle, the base of the trochanter is divided obliquely to correspond to the angle of the neck; the muscular attachments to the trochanter remaining undisturbed. This flap of muscle and bone is turned upward and backward. The upper extremity of the femur is next denuded of soft tissues, remodeled, and reduced into the acetabulum at an angle of 135 degrees' abduction, with moderate internal rotation. The trochanter is then brought down as far as its muscular attachments will permit and approximated to the lateral aspect of the femur, at this point the shaft of the femur is scarified. The raw surface of the trochanteric fragment is apposed to this area and so maintained by a screw, nail, or sutures placed through drill holes in the fragment and shaft.

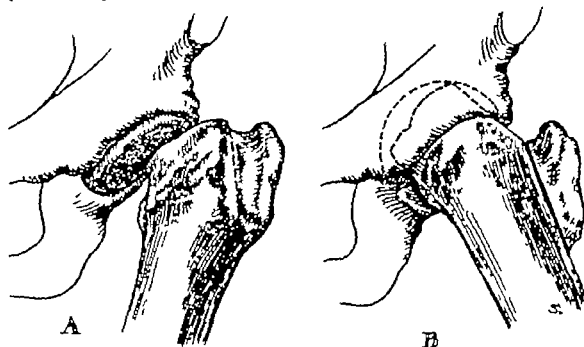

Fig. 476.—Whitman reconstruction operation. A Line of division of trochanter with attachment of abductor muscles. B Head removed, neck reduced into acetabulum, abductor muscles attached at lower level on femur. (Redrawn from Whitman, *Royal Surg. Gynec. Obst.* 56: 336 1920.)

This procedure establishes the necessary leverage for action of the abductor muscles in balancing the pelvis and prevents adduction and possible dislocation of the upper extremity of the femur from the acetabulum.

After Treatment.—Immobilization is maintained by a double spica cast with the hip in 135 degrees' abduction and moderate internal rotation. The cast is bivalved at the end of four weeks and roentgenograms are made to determine the relation of the newly constructed articulation. At this time, cultivation of motion in both hip and the knee is begun by means of an overhead pulley under control of the patient. Between exercise periods, rest in the back half of the bivalved cast is enforced for an additional two weeks,

especial care being taken to keep the hip in abduction and moderate internal rotation until a fair degree of muscle power returns. At the end of eight weeks, weight-bearing is resumed with the aid of crutches. Unsupported weight bearing should not be attempted before the lapse of four to six months.

Colonna Reconstruction

The reconstruction procedure devised by Colonna is particularly applicable to ununited fractures of the neck of the femur wherein absorption of the neck is practically complete and the head is not viable



Fig. 477—Whitman reconstruction operation in patient aged forty nine years. Excellent function.

Technic.— A curved incision is made, beginning about one inch behind the anterosuperior spine and curving downward and crossing the femur about five inches below the tip of the greater trochanter. The fascia is divided and all the muscles attached to the greater trochanter are carefully cut near their insertions, care being taken *not to remove any portion of the underlying bone* but to leave the upper extremity of the femur covered by a thin layer of muscle and fibrous tissue.

The capsule is then opened longitudinally after which it is divided transversely close to the greater trochanter in order to preserve as much of

the capsule as possible. The limb is then rotated outward and adducted, the upper extremity of the femur is freed by sectioning the piriformis, gemelli, and obturators close to their insertions. The loose head is then removed and the cervico-trochanteric region is inspected. If spicules of the fragment of the neck remain, they are chiseled off flush with the inner surface of the shaft and this raw area is covered over with adjacent tissue.

After the greater trochanter has been completely freed of all its muscle attachments, it can be easily pulled down and placed deeply within the acetabulum. In all of the patients operated on the greater trochanter has been found easy of reduction and of a size which has permitted it to be sunk deeply within the acetabulum. The thickened capsule and abductor muscles are then pulled down holding the limb in about 20 degrees of abduction.

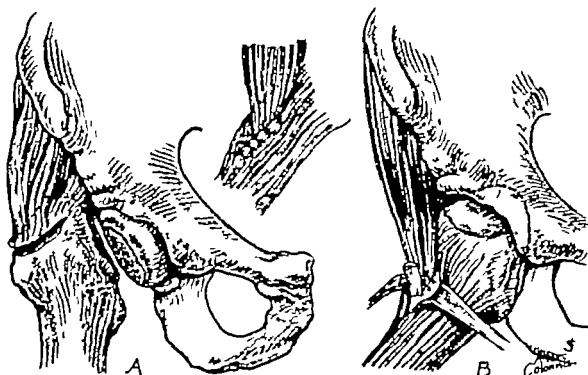

Fig. 478.—Colonna reconstruction operation. A Abductor muscles detached, leaving a soft tissue covering over trochanter. B Trochanter reduced into acetabulum, abductor muscles attached to shaft of femur. (Redrawn from Colonna, Paul J Bone & Joint Surg 17 116, 1938.)

The fibers of the vastus lateralis are then identified and separated subperiosteally, exposing the shaft of the femur. A bony trough is made on the lateral aspect as far down as the abductor muscles will reach when the limb is in about 20 degrees of abduction. Before preparing the bony flap in the shaft of the femur, care is taken to have the patella pointing upward. Two small drill holes are then made in the shaft in the anteroposterior plane, the muscles are drawn down snugly to this position and held in place by kangaroo tendon, and the bony flap is sutured over the mass. The vastus lateralis is then carefully reefed over the new insertion of the gluteus medius and gluteus minimus.

After Treatment.—See above

The foregoing operation is claimed to be advantageous in that the investiture of living fibrous tissue is conducive to a greater range of motion,

and there is practically no loss in length of the extremity. The method has been criticized on the ground that the trochanter may subluxate after the extremity is brought down parallel to the opposite one. This, however, has not been our experience in the small number of cases wherein the technic was followed.

Albee Reconstruction

To prevent dislocation of the hip following reconstruction operations Albee created a lever whereby the action of the abductor muscles is facilitated. As the extremity is adducted the outward excursion of the proximal end of the lever places tension on the trochanteric muscles and surrounding soft parts, thus holding the proximal end of the femur within the acetabulum.

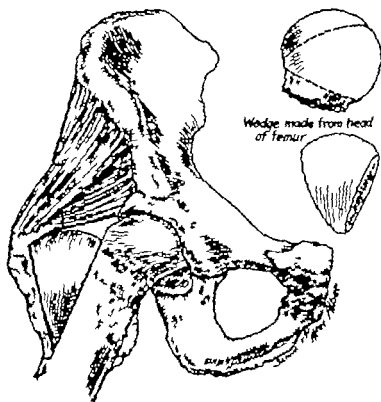

Fig. 479.—Albee reconstruction operation. L-shaped lever with insertion of abductor muscles maintained in lateral position by wedge of bone from head of femur. Neck reduced into acetabulum. (Redrawn from Albee, Fred H. *Injuries and Diseases of the Hip* New York, 1937 Paul B. Hoeber Inc.)

Technic.—The fracture site is approached through an anterior iliofemoral incision. The muscles on the wing of the ilium are stripped subperiosteally and retracted, the capsule is entered by a T-shaped incision and the head of the femur removed and preserved. With the leg rotated internally, the soft parts are severed down to the anterior surface of the trochanter in the form of an inverted L. Into the clefts thus created a one and one-half inch osteotome is placed in line with the long arm of the L, and another one-half inch in width, is placed along the short arm. The osteotomes are driven through the trochanter simultaneously separating the inverted L-shaped lever intact. The broader osteotome is driven from above downward, the circumflex artery being avoided. This fragment which should be four inches in length, is pried

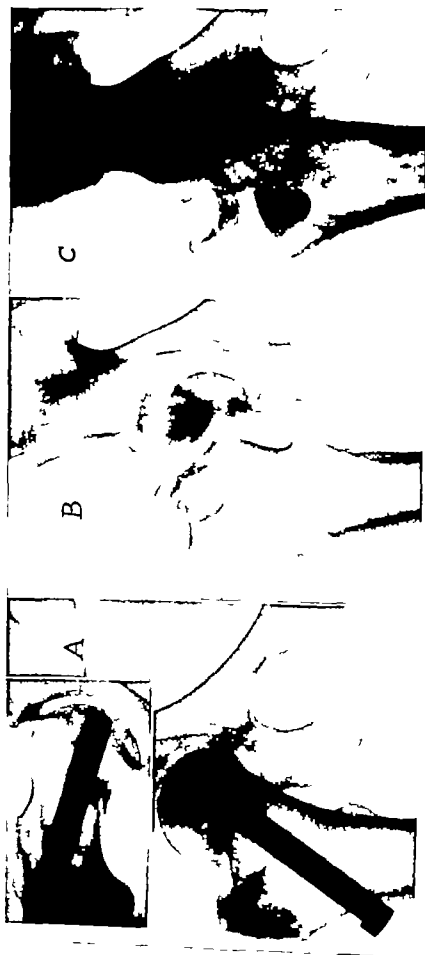

FIG. 488.—4 Fracture of neck of femur adequately nailed. *B* At eleven months, nonunion with visible head. *C* Treated by Albee reconstruction procedure. Note wedge-shaped segment of head in split trochanter

laterally, creating a greenstick fracture at its distal end. The insertion of the abductor muscles is undisturbed at the proximal end of the bone-muscle lever. To preserve the length of the extremity, the short arm of the *L* should include as little of the trochanter as possible. The stump of the femoral neck is then remodeled and reduced into the acetabulum as the extremity is brought to the limit of abduction. The gap formed by prizing the bone lever outward is filled by a wedge shaped section of bone from the excised femoral head. The upper end of the bone lever is held in position by medium kangaroo tendon sutures through the surrounding soft tissues.

After Treatment—See above

Trochanteric Arthroplasty

Philip Wilson has employed an operation, which he calls trochanteric arthroplasty, wherein the trochanteric end of the shaft of the femur is reshaped, covered with a Vitallium cup and placed in the acetabulum. The instruments for a mold arthroplasty are necessary to the proper execution of this procedure.



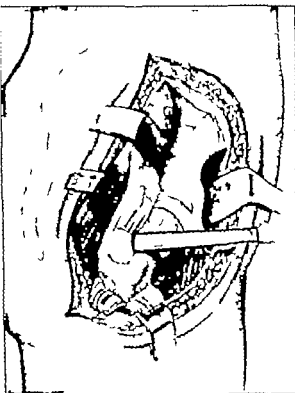

A



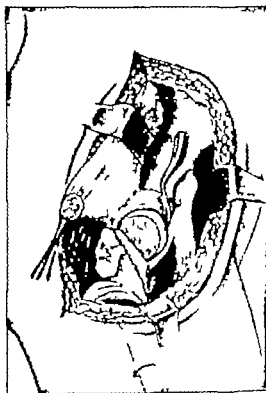

B

Fig 481—P. D. Wilson trochanteric arthroplasty. A Hip exposed through Callahan approach. Trochanter being removed together with attachments of gluteal muscles. B Head of femur being removed. (From Wilson, P. D. *J Bone & Joint Surg.* 39: 313 1947)

Technic (Wilson)—The hip joint is exposed by a modified Smith-Petersen incision, the distal end of the incision curving posteriorly over the lateral surface of the thigh. To expose the trochanteric end of the femur the tensor fasciae femoris is divided transversely in line with the skin incision. The upper portion of the femoral shaft is then exposed by subperiosteal dissection through the vastus lateralis muscle. In a sagittal plane the greater trochanter is osteotomized, the insertions of the gluteal muscle being undisturbed. In order to pre-

A

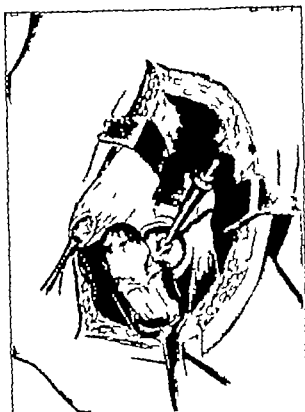

B

Fig. 482—Same as Fig. 481. A, Trochanter being shaped to fit Vitallium cup. B, Acetabulum reshaped with reamer. (From Wilson, P. D.: *J. Bone & Joint Surg.* 29: 313 1947.)



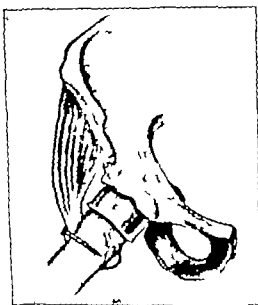

A



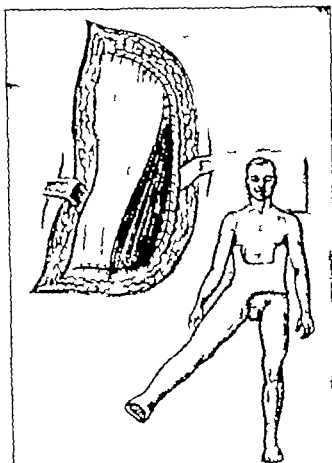

B

Fig. 483—Same as Fig. 481. A, Trochanter reduced into Vitallium cup. Gluteal muscles reattached at lower level on shaft. B, Closure of wound and postoperative fixation by a cast, with hip in abduction. (From Wilson, P. D.: *J. Bone & Joint Surg.* 29: 313 1947.)

serve a relatively substantial trochanter a minimal amount of bone should be removed. After division of the capsule the distal fragment is rotated laterally exposing the head fragments. The scar tissue is excised, the head of the femur is removed and the acetabulum reshaped. The shaft of the femur is then grasped with Lane forceps and pulled out of the wound to allow division of the short external rotator muscles. After this procedure, the distal fragment is completely mobilized, and the trochanteric end is remodeled and rounded so as to fit properly into a Vitallium cup. While the extremity is held in abduction, the trochanteric fragment is then reduced into the acetabulum. The stability of the joint is checked both with and without the cup in place. A tendency toward luxation on adduction may be due to impingement of the shaft against the inferior and medial border of the acetabulum. All ligamentous remnants which may have become interposed between the femoral shaft and the inferior border of the acetabulum are trimmed away including if necessary a part of the bony margin. The acetabulum if too small may be enlarged or deepened. Thereafter with the cup in the acetabulum, the trochanteric fragment is reduced into the cup and the extremity maintained in approximately 135 degrees abduction. The gluteal muscles together with the trochanteric fragments are reattached to the femur as far distally as possible and fixed with a Stuck nail.

After Treatment.—The hip is immobilized in a position of slight extension and 135 degrees abduction by means of a plaster cast. The cast is maintained for a period of four to six weeks, though a portion may be removed earlier to permit motion of the knee joint. Exercises and physical therapy are then begun. Usually weight-bearing is not permitted until eight to ten weeks following operation.

OSTEOTOMY

Two general types of osteotomies are employed for ununited fractures of the neck of the femur the high osteotomy (McMurray) and the low osteotomy (Schanz). The first is carried out just above the level of the lesser tubercle, and the other just below the lesser tubercle or lower if required because of the amount of shortening.

The mechanical advantages of either method of osteotomy are as follows (1) the line of weight bearing of the extremity is shifted directly beneath the head of the femur and the hip joint (2) the shearing force at the fracture site is decreased by reduction of the angle of inclination between the surfaces of the head and neck, i.e. the fracture line is more horizontal than vertical (3) the normal leverage of the trochanter is reestablished.

It should be recognized that osteotomy involves a mechanical principle which may be embodied in a rather wide variety of techniques. These operative procedures are also applicable to a rather wide group of ununited fractures. An osteotomy enthusiast may extend the limits of the indications for osteotomy from the initial fresh fracture to the ultimate in nonunions. We have never utilized this procedure for any fresh fracture, however nor in our opinion, is it suitable for old ununited fractures with absorption of the neck, excessive shortening of the extremity and a semiviable head.

FIG. 484.—Ununited fracture of neck of femur treated by McFurray osteotomy. *B*, excellent functional result one year postoperatively. *C*, two years postoperatively there are beginning arthritic changes. Range of motion in hip joint has decreased proportionately.

Briefly (1) when the structures are well preserved, as in relatively recent nonunions, metallic osteosynthesis with or without a graft is utilized in preference to an osteotomy (2) When the indications as described for the Brackett operation (p 659) are present, osteotomy in lieu of this procedure is a matter of individual preference and experience. We prefer the osteotomy. The mechanical end result of the two methods is essentially the same, though accomplished by a different technic. In young individuals, the more complicated and exacting osteotomy-synthesis (Dickson) may be employed. In elderly or debilitated patients, the simpler safer technics are indicated. This feature represents in our opinion, one of the important advantages of osteotomies. (3) If the head is viable, reconstruction operations are preferable. In some cases, after osteotomy union may take place despite an viable head, though the ravages of time and wear produce an arthritic joint with a gradual decrease in function over a period of two to five years. (4) If the head is small and atrophic, though viable, the neck absorbed, and an established pseudarthrosis with laxity (p 655) is present, the prospect of union after osteotomy is less favorable. Although the patient may have sufficient support to permit improved function, the hip is unstable unless union takes place between all three fragments. With a continuation of the nonunion, despite the improved mechanics, endurance is likely to be poor and the hip eventually becomes painful. This result, in a poor surgical risk, is preferable to noninterference. In a better risk, a reconstruction operation would be preferable.

A detailed analysis of the end results of a substantial series of osteotomies is not available. Our general impression of 74 osteotomies is as follows: the results are more or less proportionate to the mechanical and physiologic status of the nonunion prior to osteotomy if the head is viable, and union takes place, the bony structures, the more unfavorable the outcome. A disappointing percentage of excellent or good results at one year must be graded downward two to five years postoperatively because of aseptic necrosis and progressive arthritic changes.

Most of our experience has been limited to the high osteotomy when union takes place between all three fragments an ideal anatomic and mechanical status reflects as an excellent functional hip. With questionable viability of the head, the extra stability afforded by a low osteotomy if union does not occur is desirable and is a better mechanical status than nonunion following a high osteotomy.

High Osteotomy

In a high osteotomy bony support may be restored either by the induction of osseous union or by so changing the line of weight bearing that, even though nonunion persists weight will be borne in a direct line with the head of the femur. The procedure is particularly suitable for elderly and debilitated individuals who cannot withstand extensive reconstruction operations. definite improvement of an otherwise hopeless disability is thus possible.

According to McMurray's original technic, the femur was divided, the distal fragment placed directly beneath the head and the hip immobilized by a cast. In this procedure, however the distal fragment may be displaced for-

ward by the iliopsoas muscle. Further, the lateral angulation of the trochanter may be lost. The disadvantages of a cast are obvious. To circumvent these undesirable features yet simplify the surgery as much as possible two operations have evolved. (1) if the neck is well preserved and the hip reducible osteosynthesis of the fracture is obtained by two Knowles pins, and the osteotomy is fixed by a reversed Blount or Neufeld nail. (2) if the neck is short the osteosynthesis is omitted, only the osteotomy being fixed. By this rather flexible fixation of the osteotomy site (original with Neufeld), a process of readjustment and settling is allowed, which assures contact of the shaft fragment with the trochanteric and neck fragments.

The McMurray osteotomy should not be too oblique to the longitudinal axis of the femur nor should it include any part of the base of the neck; a medial projection of bone will interfere with complete displacement of the shaft beneath the head.

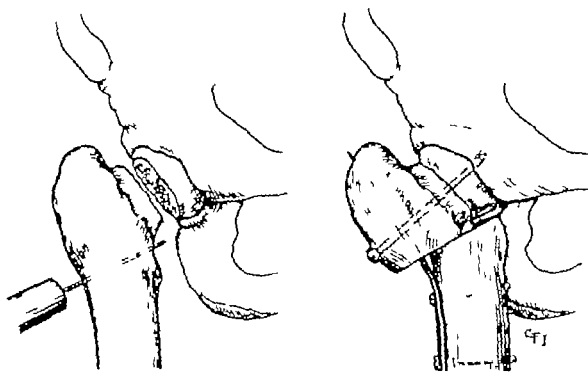

Fig. 125.—Modification of McMurray osteotomy. A. Guide pin inserted along line of contemplated division of bone. Prior to osteotomy position checked by roentgenograms. B. After division of bone, shaft of femur displaced under head, and fixed to trochanter by a reversed blade plate or Neufeld nail. If neck is short, Knowles pins are omitted.

The operation is performed with the patient on the fracture table in a manner similar to that used for fresh fractures of the neck of the femur (Fig 80). Prior to the incision two-view roentgenograms are made of the hip to determine the relationship of the head to the neck.

Technic—Beginning at the greater trochanter, an incision six inches in length is made in line with the shaft of the femur (p 179). The vastus lateralis muscle is incised in the line of incision, stripped from the anterior surface of the femur in the region of the contemplated osteotomy and maintained in the medial position by means of a Blount anvil retractor. Two guide pins are then inserted, the first along the line of the contemplated osteotomy, beginning on the lateral surface of the femur level with the lesser trochanter,

Fig. 484.—Perfect functional result following McMurray osteotomy for ununited fracture of neck of femur

and extending obliquely upward and inward to emerge on the medial surface of the femur just above the lesser trochanter. The second guide pin is inserted slightly proximal to the first, through the trochanter neck and into the head. The latter guide pin is used as a landmark for the proper insertion of Knowles pins. (This last feature is omitted if the neck of the femur is short, and osteosynthesis is not advisable.) Roentgenograms are next made in both planes to verify the position of the two guide pins. Two Knowles pins are then inserted through the trochanter, into the neck and head, at points sufficiently wide apart

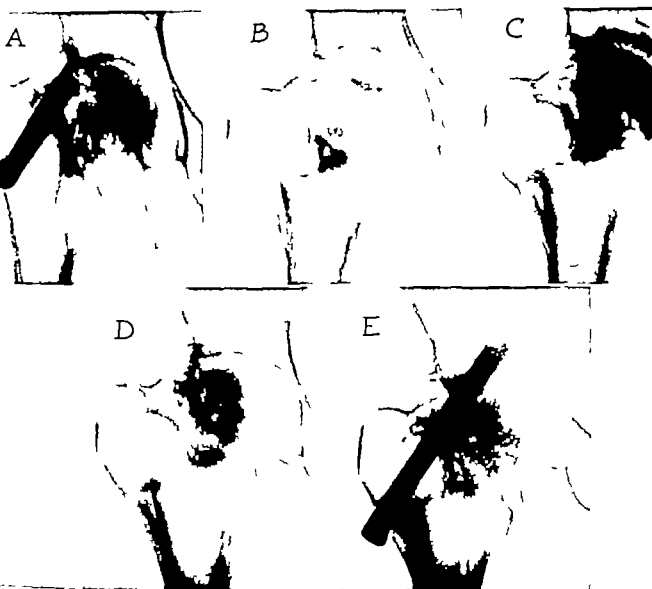

FIG. 487. Aseptic necrosis of head of femur following high McMurray osteotomy is an undesirable sequelae. *A* Ununited fracture of neck of femur with head apparently viable. *B* Excellent functional result with solid union of all three components of osteotomy at one year. *C* Two years postoperatively, there is beginning aseptic necrosis. *D* Three years post operatively patient is incapacitated. *E* After arthrodesis.

to permit the insertion of a blade plate between the pins. The femur is cleanly divided with an osteotome. Thereafter the distal fragment is abducted while pressure is exerted on the proximal portion of the lower fragment until the shaft is displaced inward beneath the head of the femur. The accurate placement of the distal fragment is verified by visualization, palpation and by roentgenograms.

The osteotomy is fixed by a blade plate (Neufeld or Blount), which is bent at an angle of 150 degrees (Fig 485). The short end of the blade is inserted into the intraosseous portion of the trochanter, and brought through the top of the trochanter. In an osteoporotic bone, this is accomplished with only slight pressure. With the shaft abducted, the blade is fixed to the shaft by means of three screws. After completion of this procedure, the shaft should be well displaced beneath the head, and the trochanter should be at an angle of not less than 150 degrees with the shaft. Final checkup roentgenograms verify this position.

After Treatment.—No immobilization is used postoperatively. Quadriceps setting exercises are begun as soon as they can be tolerated, and are supplemented by resistive exercises at approximately two weeks postoperatively. The patient is encouraged to sit up in bed, and to move around within the limits of the pain. At eight weeks, the patient is allowed up on crutches, but with only minimal weight bearing. The progress of union determines the subsequent course of treatment. As a rule, unrestricted activities are permissible at six months.

Low Osteotomy—Schanz

The Schanz femoral osteotomy at the lower level was designed to create contact between the lateral aspect of the pelvis and the femur at the osteotomy site and thus to re-establish a partial bony support and change the line of

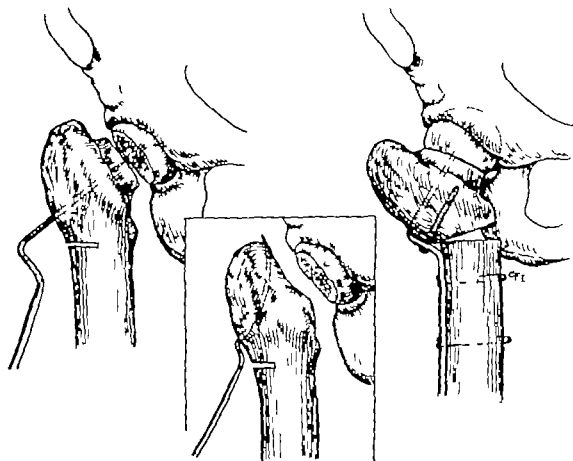

Fig 488.—Blount osteotomy. A Osteotomy of femur partially completed prior to insertion of blade. With goose-neck of nail snugly seated against trochanter long screw is inserted through hole in goose-neck. After osteotomy is completed, blade portion of nail is transfixed to shaft by screws. Inset shows technique of fixation when neck is entirely absorbed.

weight bearing to a more mesial plane. This technic was applied to ununited fractures after excision of a degenerated head, congenital dislocation of the hip and other deformities, it is still applicable, provided better skeletal support cannot be obtained by other means.

According to the present concept, the Schanz osteotomy at the lower level is not intended to provide a partial pelvic support for a continuous nonunion or loss of support above, rather, the shift in the line of weight bearing and the change in the line of inclination at the fracture site is designed to induce union.

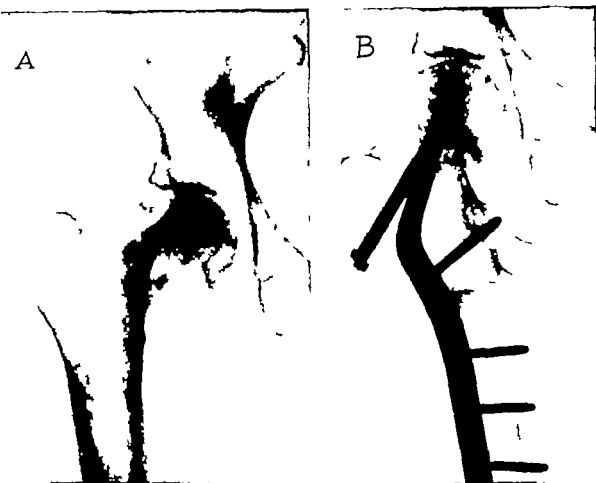

Fig. 489—A Ununited fracture of neck of femur treated by Blount osteotomy. B Fixation of head and neck reinforced by two Knowles pins. Six months after operation, patient had solid union and a good functional result.

The Schanz femoral osteotomy although based on surgically sound principles, was not popular for many years because of the difficulty in controlling the fragments. Malposition or even nonunion was a distinct possibility. Blount has eliminated this undesirable feature by developing an effective means of internal fixation, the double-angle blade plate. Fixation is sufficiently firm to maintain position and obviate the necessity for external fixation.

Blount feels that an osteotomy at the level of the lesser trochanter, as described below is preferable to the McMurray osteotomy, in that a more satisfactory degree of angulation of the trochanter is possible, thereby re-establishing the function of the abductor muscles.

The operation should be carefully planned. The preoperative roentgenograms should be placed on the view box and the outline of the hip traced on

brown paper. With scissors and paste, the operation may be outlined and the proper angulation of the osteotomy usually about 40 degrees, may be determined.

While a large variety of sizes of the gooseneck blade plate should be available at the operating table, one should closely estimate the proper length of the trochanteric neck head segment of the nail before operation. The length of this nail varies somewhat according to the changes in the bone incident to the ununited fracture. The proximal end of the blade should engage



Fig. 499—Solid union of ununited fracture of neck of femur, functional result marred by beginning aseptic necrosis of head.

the head of the femur only if a relatively satisfactory reduction is possible, the head fragment is viable, and the neck is fairly well preserved. If the fracture is comparatively recent, fixation of the head neck fragment is best accomplished by multiple pins, prior to insertion of the blade.

If the neck fragment has undergone rather marked absorption, a short blade which does not impale the head permits readjustment in a stable position, precludes the possibility of protrusion of the blade through the head into the acetabulum, and still provides quite satisfactory fixation.

If the neck has been entirely absorbed, the blade may be reversed and inserted through the trochanteric fragment, thence down the shaft, as illustrated in the insert in Fig 488. Blount points out that the screw inserted through the gooseneck into the proximal fragment is an important stabilizing feature.

Technic (Blount).—The lateral aspect of the trochanteric region and the upper portion of the shaft of the femur are exposed by a lateral incision (p. 179). The use of an anvil retractor, inserted subperiosteally from the front to the medial aspect of the femur, will assist in maintaining exposure with a minimum of effort. One-half inch below the prominence of the greater tubercle a guide pin is introduced in line with the neck of the femur. A drill is next inserted transverse to the longitudinal axis of the femur at the level of the proposed osteotomy site, i.e. lower edge of the lesser trochanter, this point is ordinarily about $\frac{3}{4}$ inch distal to the guide pin. Roentgenograms are then made in both views to verify position of the guide pin and the osteotomy site. The position having been verified, the lateral one third of the osteotomy of the femur is completed before insertion of the blade plate. The known length of the guide pin in the trochanter neck fragment further establishes the desired length of the proximal end of the blade plate. With the aid of a driver, the gooseneck nail is inserted into the trochanter and neck at the desired angle, a simple protractor aids immeasurably in the accuracy of this portion of the operation. Any discrepancy in the angle may be corrected by the use of small bending irons. With the gooseneck portion of the nail snugly seated against the trochanter, a long screw is inserted through the hole in the gooseneck and thence into the trochanter engaging if possible, the opposite cortex. Thereafter, the osteotomy is completed by means of a Gigli saw or by a drill and a thin osteotome, with care to avoid comminution of the bone. The distal fragment is then abducted until the shaft is flush with the distal portion of the blade. The procedure is completed by fixation of the blade to the shaft with screws of proper length. The final position of the blade and osteotomy are verified by roentgenograms.

After Treatment.—External fixation is unnecessary. As a rule the patient may be allowed up on crutches at the end of eight weeks, the amount of weight bearing being determined by the progress of the union.

OSTEOTOMY OSTEOSYNTHESIS

James A. Dickson has devised a technic that combines high osteotomy with osteosynthesis. The osteotomy is quite unique in that the femur is divided in such a way as to change the angle of weight-bearing by an exact 60 degrees. If nonunion is recognized early before sclerosis and absorption occur the high geometric osteotomy is employed alone. In the later cases, this procedure is combined with osteosynthesis. Dickson feels that the use of the graft not only facilitates union but may prevent further impaction at the fracture site.

Dickson emphasizes that procedures for nonunions should be carried out early before unnecessary complicating factors occur that with impending nonunion, as evidenced by absorption slipping or change in angulation at the fracture site, these cases inevitably go from bad to worse. Operations for nonunion undertaken at an early date are likely to eventuate in a higher percentage of good functional results than if operative procedures are delayed.

If internal fixation has been removed, traction may be applied for a few days prior to operation thereby, bringing the stump of the neck of the femur

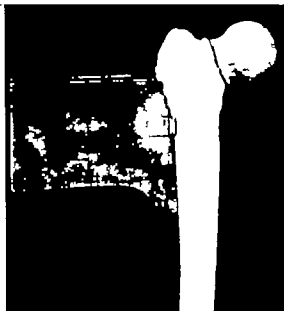

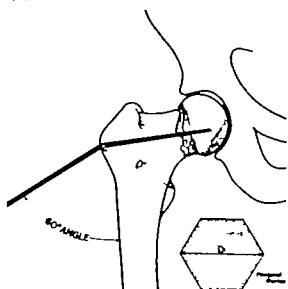

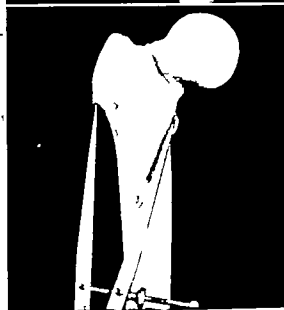

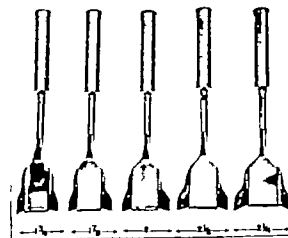

Fig. 491.—J. A. Dickson osteotomy-osteosynthesis. *A* Roentgenograms showing placement of guide wire. *B*, Special protractor. *C* Placement of Jewett nail. *D* Method of measuring for proper diameter of semihexagonal chisel. *E* Semihexagonal chisels. *F* Preliminary placement of chisel, to insure the correct diameter.

Fig. 491 (Cont'd)—G, Placement of chisel to mark osteotomy site. H Effect of a chisel of too large diameter. I Effect of a chisel of too small diameter. J Postoperative roentgenogram of A. K Roentgenogram of another case eighteen months after osteotomy-osteosyn thesia. L Removal of window W for excision of fibrous tissue and placement of bone grafts. (From Dickson, J. A.: *J Bone & Joint Surg.* 29: 1006 1947)

opposite the head of the bone. Ordinarily, if internal fixation has remained intact, the fragments are in a sufficiently satisfactory position for the procedure, even though considerable varus deformity exists from absorption of the head and neck fragments.

Preliminary to the operation the patient is arranged on the fracture table so that roentgenograms may be made of the hip in both planes. Preliminary roentgenograms are made to establish that the proper degree of traction, abduction, and rotation have secured the optimum position.

Technic (Dickson, J. A.)—The hip joint, trochanter and lateral aspect of the femur are exposed by the Callahan approach (p 149), or the Watson-Jones approach (p 150) carrying the incision distally so as to expose the upper six or seven inches of the shaft. The *vastus lateralis* is reflected medially. After removal of any previously inserted internal fixation a guide pin is passed from a point just a little above the prominence of the greater trochanter into the lower half of the head of the femur. This is accomplished with the aid of a special protractor which assures accurate placement of the pin at right angles to the longitudinal axis of the femur (Fig 491 A and B). Roentgenograms are made to verify the position of the pin and the length of the blade that will be necessary ordinarily $2\frac{1}{4}$ to $2\frac{3}{4}$ inches. A proper sized Jewett nail with an angle of 150 degrees is threaded over the wire, driven into place, and the fracture surfaces are impacted. At this stage, the Jewett nail extends from the shaft at 60 degrees (if there has been little absorption of the neck, and the head is riding high in relation to the prominence of the trochanter it may be advisable to insert the guide wire at 75 degrees to the longitudinal axis of the femur and use a Jewett nail with an angle of 165 degrees).

The lesser trochanter is now palpated the distance from the point where the blade plate enters the prominence of the greater trochanter to the upper surface of the lesser trochanter is calculated with a caliper (Fig 491D). A semi-hexagonal chisel, with a diameter of this width is chosen from the set of five chisels. The diameter of these chisels vary in width by one-eighth of an inch from one and three-fourths inches to two and one-fourth inches (Fig 491E). The proper chisel is then used to mark the site of the osteotomy. With a proper sized chisel placed vertically on the front of the femur with the diameter extending from the entrance of the blade plate to the lesser trochanter one side of the marker extends beyond the flare of the trochanter (Fig 491F). If the chisel is now rotated slightly so that one side runs parallel to the flare of the trochanter extending distally from the entrance of the blade plate, the site of the osteotomy can be marked along the other two blades. This brings the inner blade out just above the lesser trochanter thus assuring a high osteotomy (Fig 491G). If the chisel is too small, the osteotomy will extend into the neck (Fig 491H) and much of the support of the head segment will be lost. If too large the osteotomy will come out below the lesser trochanter (Fig 491I), and the impacting force of the pieces will not be procured. The measurements determining the choice of the proper marking chisel is extremely important, in order to obtain optimum results from the osteotomy.

The osteotomy is completed with a thin osteotome. A little traction is applied at this stage and the osteotomy site is thoroughly mobilized. The distal fragment is then lifted anteriorly so that the proximal segment can rotate freely

beneath it. Further traction is applied and the leg brought out into slight abduction. The two segments are then angulated slightly forward and reapposed in the new position. Traction can then be released and the plate fixed to the shaft of the femur (Fig 401J).

When the osteotomy and rotation have been completed, a window is created in the neck just distal to the fracture site. This readily allows removal of sclerotic bone and fibrous tissue from the fracture site through this window. The adjacent portion of the head of the femur is curetted, creating a cavity for reception of the grafts (Fig 401K). Numerous chips of cancellous bone from the ilium are impacted well across the fracture line and one large graft is then fixed into position to give added stability. The window is then replaced.

After Treatment.—Internal rotation is maintained in balanced traction, or with a plaster boot and bar. On the first postoperative day, the prothrombin time is checked and 300 mg. of Dicumarol are given. The prothrombin time of the blood is followed and supplementary doses of Dicumarol given as needed, to keep the prothrombin level from 30 to 50 per cent of normal and this check is continued for a ten-day period.

Six to eight weeks postoperatively the patient is allowed up with crutches. Roentgenograms are made as progress studies from time to time and protection is continued until there is evidence that the head is thoroughly revascularized and the fracture united.

ARTHRODESIS

Gill observes that the primary advantage of arthrodesis for ununited fracture of the neck of the femur lies in the freedom from pain, a stable weight bearing structure, and a relatively useful and functional extremity. He denies that this procedure should be utilized as a last resort; that if one is fairly certain that a satisfactorily functioning extremity, which includes mobility, cannot be properly consummated, arthrodesis should be performed primarily.

Gill lists the following contraindications to osteosynthesis: rapid or excessive absorption of the neck of the femur; aseptic necrosis of the head of the femur; or arthritic changes in the hip joint.

He feels that the conditions which contraindicate arthroplasty or reconstruction procedures are: marked absorption of the neck of the femur, arthritic changes in the hip joint, or a rigid and painful lumbar spine.

He is of the opinion that necrosis of the head of the femur, degenerative arthritis, complete absorption of the neck of the femur with marked upward displacement, or rigid and painful backs, are definite contraindications to osteotomy.

Arthrodesis, we believe, is rarely indicated for ununited fractures of the neck of the femur. If some degree of function cannot be restored by the procedures listed above, the patient, ordinarily, had best be left alone. In our experience, fusion under these circumstances is extremely difficult to accomplish.

Technic (Gill).—Through an Ollier incision the joint is exposed and final conclusions are drawn as to the relative merits of arthrodesis vs. operations which will permit mobility. Assuming that the former is indicated, the capsular and tendinous attachments are severed subperiosteally to a point one inch below the greater trochanter. The head of the femur is removed from

the acetabulum, and the latter is denuded of its articular cartilage and enlarged upward into a dome shape. The raw denuded end of the trochanter is then placed into the acetabulum. In some cases, the intra-articular arthrodesis may be reinforced by a graft from the greater trochanter. This is driven into a cleft in the acetabulum so as to contact the femur.

After Treatment.—Fixation in a plaster cast is maintained for at least twelve weeks.

UNUNITED FRACTURES OF THE MANDIBLE

Occasionally nonunion of the mandible follows either clean or infected fractures, necessitating surgical repair. The execution of the procedure is relatively simple but success may be doubtful if the area about the fracture site is surrounded by a preponderance of avascular scar tissue or if a dormant infection is relighted.

For the larger defects of the mandible, viz., those of more than three centimeters in length, curved, free iliac or rib grafts must be utilized to fill the defect. The graft is instituted in much the same manner as for defects elsewhere. For nonunion with minimal defects, the technic described below is adequate.

Sliding Graft

The following operation is advantageous in that an additional incision for removal of a graft is not required. Further, the soft tissue attachments to the graft are preserved so far as possible, thus maintaining its blood supply. No originality is claimed for this procedure.

Technic.—An incision is made along the lower border of the mandible and the soft structures are stripped sufficiently to expose the ends of the fragments. The soft tissue attachments to the inferior margin of the body of the mandible are maintained intact. The fractured surfaces are denuded of scar tissue and freshened. Fixation is maintained by a wire loop passed through drill holes in the outer table of each fragment adjacent to the fracture site. With a motor saw, the inferior border of the body of the mandible is removed, one inch being taken from the shorter fragment and two inches from the longer. The shorter segment is preserved in a sterile towel. The two inch segment with the soft tissues intact is transplanted so as to bridge the fracture site inferiorly and held in place by one Vitallium screw inserted vertically through the graft into the body of the mandible. Cancellous bone from the ilium may be utilized to fill any defects between the ends of the bone. A cigarette drain should be left in place for twenty four hours.

After Treatment.—A dental splint is inserted to hold the mandible in proper position until postoperative nausea has ceased. The teeth are then wired together as for a fresh fracture of the mandible. Immobilization is continued for four weeks.

Inlay Graft

Technic (Albee).—After proper exposure the fractured surfaces of the mandible are denuded of scar tissue and freshened. A bed is next prepared for the graft by removal of a rectangular section from the outer cortex of each

fragment. A straight or slightly curved tibial graft of appropriate size is then mortised into the bed and held in place by chromic catgut sutures. (In the light of present knowledge a rib graft or curved ilio graft would be preferable.)

After Treatment.—See above

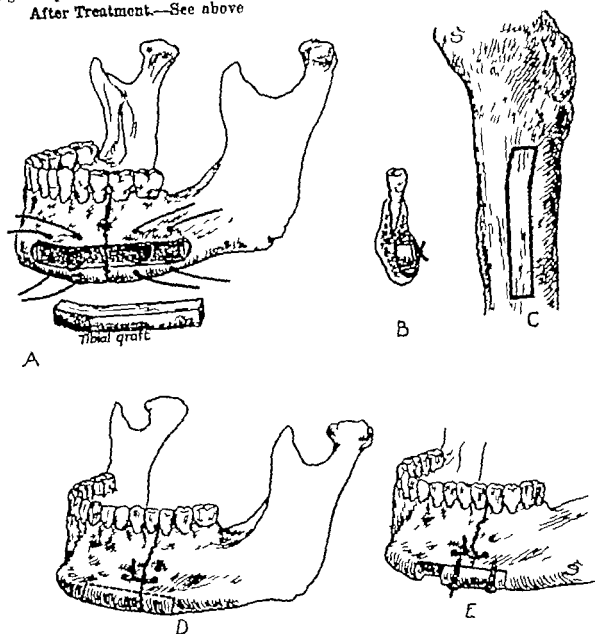

Fig. 492.—Nonunion of mandible. A, B, and C Inlay graft (technic, Albee). D and E Massive sliding graft. Soft tissues left attached to preserve circulation to transplant.

UNUNITED FRACTURES OF THE CLAVICLE

Nonunion of fractures of the clavicle usually result from considerable loss of continuity of the bone, particularly following compound or comminuted fractures. Only fractures of the medial three fourths of the clavicle require bone grafting; those of the outer two inches being treated by resection of the lateral fragment, as described for dislocations of the acromioclavicular joint (p. 349). If the ends of the fragments can be apposed, a single onlay bone graft supplemented by cancellous bone is adequate.

For bridging defects in the clavicle Basom and associates suggest dual onlay grafts: one on the superior surface and one on the inferior surface. The

defect is adequately bridged by tibial grafts one-half inch wide and four to five inches long. A trough is provided for cancellous fragments and fixation is adequate. This procedure may also be used if the fragments of the clavicle are excessively osteoporotic, even though the ends may be opposed; the forceps-like action of the onlay grafts provides a firm grip and stable fixation. The technic of the dual onlay bone graft of the clavicle is essentially the same as that employed in the long bones (p. 625).

Technic.—An incision six inches in length is made just below the clavicle. The periosteum is incised and stripped from the anterior half of the bone, and a small portion of the cortex is freshened with a chisel. A curved graft from the tibia four to six inches in length and three-fourths inch in width, is prepared as an onlay graft and applied to the denuded upper or under surface. Fixation is secured by four metallic screws. Cancellous bone from the tibia or ilium is packed in and around the fracture site.

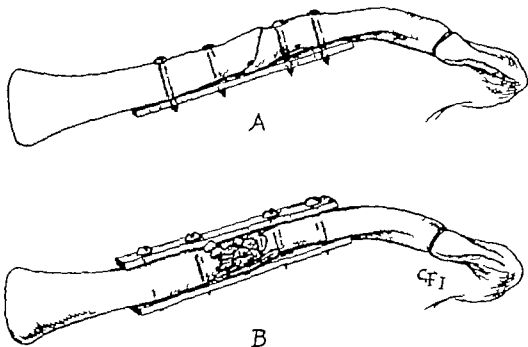

Fig. 492.—A Onlay bone graft for ununited fracture of clavicle. B Dual onlay bone graft for bridging defect, or for fixation of osteoporotic fragments.

After Treatment.—A Velpeau dressing is applied. The patient is then kept on a Bradford frame for a period of six weeks, a small pad being inserted between the shoulders to produce slight hyperextension of the shoulder girdle. At the end of six weeks, the dressing is removed and active and passive motion are begun in the shoulder and elbow, the extremity however is carried in a sling for one month thereafter.

UNUNITED FRACTURES OF THE HUMERUS

Ununited Fractures of the Upper Third of the Humerus

For ununited fractures of the surgical neck of the humerus, a combined intraosseous and intramedullary graft is employed.

Technic.—The head and upper three inches of the shaft of the humerus are approached through a Henry or anterior incision (p. 181). The fragments

are freshened and placed in satisfactory alignment. With a three-eighths inch drill, a hole is made from above downward adjacent to the greater tubercle into the medullary cavity of the lower fragment. A graft from the tibia slightly larger than the drill, is passed through this hole and into the medulla of the lower fragment a distance of three inches. The fragments are then closely approximated.

After Treatment—The shoulder is immobilized on an abduction humerus splint for four to six weeks. Thereafter hanger exercises and physical therapy are begun, and activity is increased and protection decreased proportionate to the progress of union.

Fig 194.—A Unsuccessful onlay graft with beef bone screws applied elsewhere. B Solid union two years after onlay graft.

Ununited fractures just below the surgical neck of the humerus are best treated by a combined onlay and intramedullary graft.

Technic—The upper extremity of the humerus is exposed by the Henry or anterior approach (p 181) and the fractured ends are freshened and apposed. A flat surface is created on both fragments, the major portion being on the lower because of the contour of the head. Above the flat surface of the

upper fragment a tunnel one-half inch in diameter and two inches in length is made into the head on a plane with the shaft. A massive graft with a pointed end is prepared as for an onlay graft. The pointed end is then driven through the tunnel in the head and the remainder is fixed to the flat area on the proximal and distal fragments by screws. Cancellous bone from the tibia is packed about the fracture site.

After Treatment.—See above

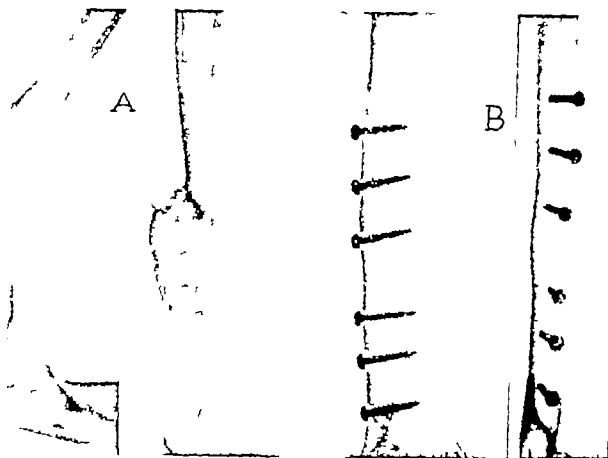

Fig. 491.—A single onlay bone graft provides adequate fixation for shaft of humerus. Typical pseudarthrosis, middle and lower third of shaft. B Ten months postoperatively shaft is thoroughly reorganized and amalgamated with bone fragment.

Ununited Fractures of the Shaft of the Humerus

Nonunion of fractures in this region is observed in a fairly large number of cases. Union has been obtained in 93 per cent of our cases by the use of the onlay graft regardless of the duration of the nonunion and the pathologic and physiologic status of the fragments. In the humerus, it is less often necessary to bridge a defect than in the other long bones. Preferably the fragments should be apposed and grafted even at the expense of one and one-half to two inches shortening. Shortening of one and one-half inches is associated with little or no disability, the cosmetic effect being the only consideration and this is of no consequence in comparison with the bridging of a bone defect. The technique of the operation is described on p. 619. Aside from fractures in the region of the condyles and metaphyseal portion of the lower end of the humerus, the Henry approach (p. 181) provides an excellent exposure.



FIG 498.—A. Old fracture of external condyle of humerus in childhood; marked cubitus valgus, and nonunion. B. Immediately after reconstruction operation. C. Twelve months postoperatively normal range of flexion and extension restored, with normal carrying angle, fifty per cent supination and pronation, and fair stability.

FIG. 497.—A Typical deformity following fracture of external condyle of humerus in childhood, with nonunion. Fifty per cent motion and normal carrying angle. B Thirteen months after reconstruction operation. Fifty per cent motion and normal carrying angle, no pain.

Ununited Fractures of the Condyles of the Humerus

Nonunion of the internal epicondyle of the humerus may be observed following inefficient treatment (p 486) of the fresh fracture. Even though the epiphyseal surfaces are widely separated however, and fibrous union joins the loose fragment to the internal condyle, function is practically normal unless there is an associated ulnar neuritis. No attempt is made to secure bony union between the epicondyle and the humerus. Neurolysis and transposition of the ulnar nerve anteriorly (p 773) is usually sufficient treatment. The bony fragment may be excised from the common origin of the flexor muscles.

Disability from nonunion is practically limited to fractures of the external condyles in children. If the fragments are not perfectly apposed and immobilized when fresh union usually not only fails to take place but is accompanied by an extreme cubitus valgus deformity and undue laxity of the elbow from abnormal growth. An asymptomatic joint had best be left alone. Transplantation of the ulnar nerve anteriorly provides in most instances, adequate relief from an ulnar nerve palsy. If the joint is painful and unstable, surgical interference is justifiable. The following procedure is applicable to adults. Stability and strength may be restored but the range of motion is ordinarily decreased.

Technic.—The incision is begun over the lateral aspect of the lower third of the humerus and extended downward a distance of four inches, to end just below the elbow joint above the head of the radius. By subperiosteal dissection, the anterior and posterior aspects of the fracture site are exposed and the surrounding adhesions and soft tissues are dissected free only the muscular attachments to the external epicondyle being conserved. This fragment is quite large and must be remodeled. Both fractured surfaces are freshened, closely approximated and held together by two screws of appropriate length and size. The space above the restored external condyle is filled in with bone shavings and grafts from the ilium.

For a persistent ulnar neuritis, the nerve is transferred forward on the anteromedial aspect of the forearm through a separate incision (p 773).

After Treatment.—The elbow is immobilized in a posterior elbow splint. Passive and active exercises and physical therapy are begun at the end of six weeks.

UNUNITED FRACTURES OF THE UPPER THIRD OF THE ULNA WITH DISLOCATION OF THE HEAD OF THE RADIUS (MONTEGGIA FRACTURE)

Ununited fractures of the upper third of the ulna are often associated with dislocation of the head of the radius. No attempt is made to reduce the head of the radius. Instead, one inch of the proximal portion is resected (p 494). An onlay graft is applied to the lateral surface of the ulna (p 619).

UNUNITED FRACTURES OF ONE OR BOTH BONES OF THE FOREARM

In the presence of a nonunion of both bones of the forearm the problem is usually relatively simple. Resection of the fragment ends well within the permissible amount of shortening (one and one half inches) usually equalizes

the length of the bones and at the same time eradicates available bone. Single or dual onlay grafts have produced union in over 90 per cent of our cases. The approaches to these bones are described in Chapter IV. To minimize the increase of the cubic contents of the forearm and thereby facilitate closure the grafts are usually only slightly thicker and wider than an ordinary metallic

Fig. 488.—A. Ununited Monteggia fracture of twelve years' duration. Patient previously had an open reduction and resection of head radius elsewhere. B. Six months after onlay bone graft and resection of proximal end of radius. range of motion in elbow 48-170 degrees.

plate. Care must be exercised to restore the bones to their exact anatomic relations, not only as to alignment and apposition but as to rotation; otherwise, pronation, or supination will be materially limited. The same untoward result, together with pain at the distal radio-ulnar joint will follow if there is a material disproportion in length of the two bones.

The grafting of both bones of the forearm at one operation constitutes a major surgical procedure and should not be undertaken without previous experience in grafting in other less difficult areas. If two surgical teams are available, the procedure may often be carried out within the limits of tourniquet time.

Fig. 199.—Patient observed nine weeks after conservative treatment elsewhere. Head of radius partially luxated, but apparent beginning union of ulna. Orbicular ligament reconstructed. A. Roentgenogram eight months after injury showing incomplete union. B. Rather than resect head of radius, sclerotic area and defect in ulna bridged by dual onlay bone graft. Note groove in neck of radius cut by tight reconstructed orbicular ligament. Motion in elbow from complete flexion to 165 degrees, supination 75 per cent, pronation normal. Patient resumed occupation as structural steel worker.

Sliding grafts or inlay grafts are not satisfactory for the radius or the ulna, for the following reasons: (1) the small caliber of these bones makes the operation technically difficult; (2) resection of at least one-third of the circumference of the bone is necessary for a graft of adequate size. This unnecessarily weakens or damages the shaft adjacent to the fracture site and, if the original procedure fails, interferes with the execution of subsequent operations.

If one of the bones of the forearm fails to unite without shortening of the other, grafting is difficult unless the opposite bone is shortened. Usually this is

permissible only if the intact bone is united in a severe degree of malposition precluding function. In the latter event, sufficient bone is resected from the malunited area to produce equality in length. Onlay bone grafts are then applied to both bones to insure union. The use of a metallic plate for the malunited fracture subjects this bone to the possibility of a nonunion.

When shortening of the normal bone is undesirable and a defect exists in the ununited bone the residual space cannot be closed because of splinting of the normal bone. It is preferable to span this defect with a fibular graft, rather than shorten the normal bone and risk the possibility of a nonunion (p. 703).

The bridging of the shorter defects may be satisfactorily accomplished with a little less technical detail by the dual onlay graft (p. 625) the intervening trough being filled with cancellous bone from the ilium. As Boyd has previously pointed out, single onlay bone grafts are not advisable for defects, regardless of the length, because of the tendency to the formation of an hourglass constriction at the defect, subsequent refracture through this area is likely.

Variations in or combinations of the two fundamental methods, onlay grafts, or techniques for bridging defects, may be adapted to unusual types of forearm fractures. For example, short defects in one bone may be filled with a portion resected from an overlap of the other and thereafter reinforced by a single onlay graft (p. 619).

If a flare-up of an old infection in one bone is anticipated, a two-stage operation may be advisable. The uninfected bone is operated upon first. After union is complete in this fracture, the more hazardous procedure may be undertaken on the second bone without fear of jeopardizing the result in the first. This plan is also advantageous in that the trauma is reduced to a minimum.

Ununited Fractures of Proximal End of Ulna

Ununited fractures of the olecranon, i.e., those fractures proximal to the trochlea, present little difficulty. A strong fibrous union may be only slightly disabling. In middle-aged or elderly individuals, surgical intervention may not be justified. In others, treatment consists of excision of the ununited fragment and reattachment of the distal fibrous expansion of the triceps tendon to the ulna. The technic is similar to that described for fresh fractures (p. 492).

The difficult member of this group is the comminuted fracture which extends well distal to the trochlear process, with anterior dislocation of the distal fragment of the ulna and the head of the radius into the anterior compartment of the elbow joint. Frequently these are the result of side-swipe fractures, and are associated with other disabling injuries. Many have been compound infected and, in general neglected. The following technic is not warranted unless the injury is more or less isolated. In the presence of an associated malunion from gross comminution of the condyles of the humerus, a modified arthroplasty, or resection (Chs. XVII and XIV) may be preferable.

Technic—Under a tourniquet with the arm across the chest the posterior aspect of the elbow joint is exposed by a Boyd incision (p. 187). If necessary the medial aspect of the posterior capsule may be split to allow further retraction of the olecranon process. Thereafter the head of the radius and the proximal end of the distal fragment must be mobilized sufficiently to permit correction of the anteriorly displaced position. This phase of the procedure may be long

tedious, and difficult. The radius is osteotomized through the neck, and the head resected. This provides considerably more working space and facilitates subperiosteal dissection of the coronoid process. All dissections should be subperiosteal on both sides of the ulnar shaft, proceeding cautiously with regard for the important structures which pass across the front of the elbow joint. Dissection must continue until the ulna can be restored to its proper position and realigned with the olecranon process. Even though this defect is slight, no attempt should be made to approximate the olecranon process to the shaft of the ulna. This



B

C

Fig. 500.—A Ununited fracture of olecranon, with forward displacement of head of radius and distal fragment of ulna. The inadequacy of a wire loop for fixation of this fracture is obvious. Intramedullary fixation, or an obliquely placed transfixion screw would have been preferable. B and C After dual onlay bone graft.

will result only in a pinching of the condyles of the humerus. In fact, the fit of the olecranon and coronoid to the trochlea and the olecranon fossa should be rather loose. The defect in the ulna is bridged by a dual onlay graft, the trough being filled with iliac bone.

After Treatment.—The elbow is immobilized at a right angle and the forearm in midposition by means of a plaster cast from the axilla to the palm. The cast is bivalved to allow for swelling. Immobilization is continued for a mini

imum period of six to eight weeks. Ordinarily, grafts in this region 'take' rather rapidly. Thereafter routine exercises and physical therapy are carried out.

A reconstruction of the elbow joint along these lines cannot be expected to produce a normal elbow joint. In many cases, motion will be materially restricted. The anatomy is restored, however, to provide a satisfactory foundation for a subsequent arthroplasty.

Ununited Fractures of the Distal End of the Ulna

Ununited fractures of the distal two or three inches of the ulna are best treated by a Darrach's resection (p. 597). Fractures proximal to this area should be treated by a routine onlay bone-graft procedure.

Fig. 581.—A, Nonunion of fracture of both bones of forearm. Vitallium plate and screws. B, Three months after onlay bone graft.

UNUNITED COLLES' FRACTURE

(See Malunited Colles' Fractures see Difficult and Unusual)

UNUNITED FRACTURES OF THE CARPAL SCAPHOID

There is a marked similarity both anatomically and pathologically between fractures of the carpal scaphoid and central fractures of the femur. The blood supply to the proximal fragment is severely by fracture and in neglected cases, a permanent status of nonunion

reached. Although to the uninformed a fracture of this bone appears to be a minor ailment inefficient treatment leads rapidly to a serious disability of the wrist.

A perusal of the results of treatment of ununited fractures of the scaphoid bone during World War II impresses one with the importance of prophylaxis. Almost unanimously, it is reported that from 85 to 90 per cent of fractures of the scaphoid bones, if recognized early and properly treated, will unite within four to five months. We agree with Soto-Hall and Murray that if union has not taken place within this period further immobilization is definitely unjustified. Even though union may be possible (and in our experience it is by no means certain) the side effects of immobilization over a long period of time are likely to be more than the aftermath of properly indicated and properly executed surgery. Other than arthrodesis, the success of surgery is predicated on intervention prior to the development of arthritic changes.

During World War II the results of treatment of ununited fractures of the scaphoid bones in military services were unsatisfactory. Here again, the results must be interpreted in the light of such factors as improper indications, inadequate surgery and psychic disturbances. From a review of these results, however, considerable negative information is obtained which, interpreted inversely, may be incorporated into the indications for the various surgical procedures described below.

Soto-Hall who with Haldeman manifested a great deal of interest in this lesion prior to the war and added to his experience during World War II, has provided us with some rather definite indications for various procedures, and some rather definite ideas as to what can be expected in the way of function. With only a few minor changes, we subscribe to Soto-Hall's tenets and acknowledge our indebtedness to him for much of the information below.

The following surgical procedures have, in the past, been applied to non-union of the fractures of the scaphoid bone:

- 1 The drilling operation.
- 2 Excision of one or both fragments of the scaphoid bone, excision of the proximal row of carpal bones.
- 3 Bone graft operation.
- 4 Arthrodesis of the wrist.

Before undertaking any of the above procedures, the advisability of withholding treatment should be considered. As stated by Clarke 'some wrists do very well with nine bones instead of eight'. We have followed such a policy in middle aged or elderly individuals with nonunion of long standing who engaged in sedentary occupations. Some of these patients were not exactly sure when the fracture occurred and symptoms had become particularly troublesome only after recent trauma. In the decision between interference and noninterference one should be governed by his own experience with the surgical treatment of nonunion of the scaphoid bone.

Drilling Operation

Drilling of the scaphoid bone may be dismissed quickly. The high percentage of failures of union following this relatively simple procedure is sufficient to condemn it in favor of more definitive operations.

num period of six to eight weeks. Ordinarily grafts in this region "take" rather rapidly. Thereafter routine exercises and physical therapy are carried out.

A reconstruction of the elbow joint along these lines cannot be expected to produce a normal elbow joint. In many cases, motion will be materially restricted. The anatomy is restored however to provide a satisfactory foundation for a subsequent arthroplasty.

Ununited Fractures of the Distal End of the Ulna

Ununited fractures of the distal two or three inches of the ulna are best treated by a Darrach's resection (p. 597). Fractures proximal to this area should be treated by a routine onlay bone graft procedure.

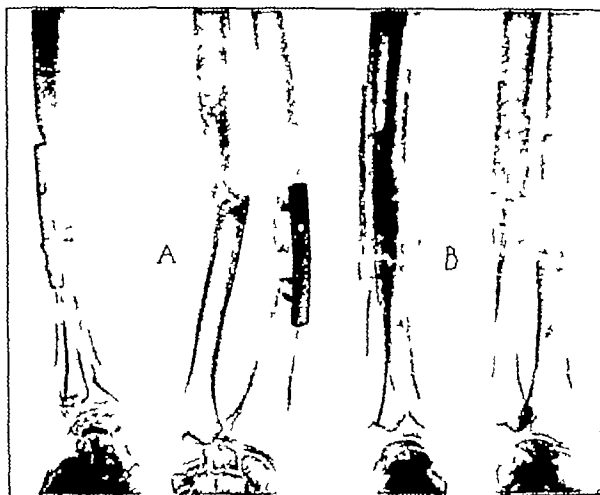

Fig. 581.—A, Nonunion of fracture of both bones of forearm. Vitallium plate applied elsewhere. B, Three months after onlay bone graft.

UNUNITED COLLES FRACTURE

(See Malunited Colles Fractures, see Difficult and Unusual Nonunions.)

UNUNITED FRACTURES OF THE CARPAL SCAPHOID

There is a marked similarity both anatomically and pathologically between fractures of the carpal scaphoid and central fractures of the neck of the femur. The blood supply to the proximal fragment is severely impaired by fracture and, in neglected cases, a permanent status of nonunion is soon

reached. Although to the untreated a fracture of this bone appears to be a minor ailment inefficient treatment leads rapidly to a serious disability of the wrist.

A perusal of the results of treatment of ununited fractures of the scaphoid bone during World War II impresses one with the importance of prophylaxis. Almost unanimously it is reported that from 85 to 90 per cent of fractures of the scaphoid bones, if recognized early and properly treated will unite within four to five months. We agree with Soto-Hall and Murray that if union has not taken place within this period, further immobilization is definitely unjustified. Even though union may be possible (and in our experience it is by no means certain) the side effects of immobilization over a long period of time are likely to be more than the aftermath of properly indicated and properly executed surgery. Other than arthrodesis, the success of surgery is predicated on intervention prior to the development of arthritic changes.

During World War II the results of treatment of ununited fractures of the scaphoid bones in military services were unsatisfactory. Here again the results must be interpreted in the light of such factors as improper indications, inadequate surgery and psychic disturbances. From a review of these results, however, considerable negative information is obtained which interpreted inversely may be incorporated into the indications for the various surgical procedures described below.

Soto-Hall who with Haldeman manifested a great deal of interest in this lesion prior to the war and added to his experience during World War II, has provided us with some rather definite indications for various procedures, and some rather definite ideas as to what can be expected in the way of function. With only a few minor changes, we subscribe to Soto-Hall's tenets and acknowledge our indebtedness to him for much of the information below.

The following surgical procedures have, in the past, been applied to non-union of the fractures of the scaphoid bone:

- 1 The drilling operation.
- 2 Excision of one or both fragments of the scaphoid bone excision of the proximal row of carpal bones.
- 3 Bone-graft operation.
- 4 Arthrodesis of the wrist.

Before undertaking any of the above procedures, the advisability of withholding treatment should be considered. As stated by Clarke some wrists do very well with nine bones instead of eight. We have followed such a policy in middle aged or elderly individuals with nonunion of long standing who engaged in sedentary occupations. Some of these patients were not exactly sure when the fracture occurred and symptoms had become particularly troublesome only after recent trauma. In the decision between interference and noninterference one should be governed by his own experience with the surgical treatment of nonunion of the scaphoid bone.

Drilling Operation

Drilling of the scaphoid bone may be dismissed quickly the high percentage of failures of union following this relatively simple procedure is sufficient to condemn it in favor of more definitive operations.

Excision of One or Both Fragments

Excision of Proximal Row of Carpal Bones

Two of these three possibilities should be eliminated from the armamentarium of surgical treatment of nonunion of the scaphoid bone. Excision of both the radial and ulnar fragment of the scaphoid may produce an immediately satisfactory result. Soto-Hall, however reports that in their cases and in others they have observed, the os magnum protrudes into the space which was occupied by the scaphoid bone. Five to seven years may elapse before the shifting of the distal carpal row allows sufficient protrusion to cause symptoms and deformity. It seems unquestionable that the loss of the entire scaphoid bone is likely to produce a mechanical derangement of the wrist, and should be abandoned in favor of arthrodesis. Much the same objections may be raised to excision of the entire proximal row of carpal bones. This is an excessively radical procedure which is likely to result in an unstable and painful wrist, with a far less desirable result than an arthrodesis.

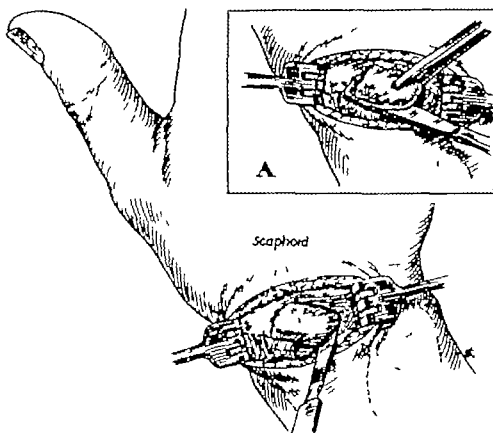

Fig. 561.—Excision of scaphoid. One or both fragments may be removed.

In our experience the result of excision of the ulnar fragment of the scaphoid bone, when indicated, is likely to be satisfactory. The loss of a relatively small fragment *i.e.*, one-fifth to one-seventh of the bone, impairs motion in the wrist less than any of the operative procedures. Further postoperative immobilization is minimal and return of function is fairly rapid. Most of these patients report some loss of strength in the wrist, though actual disability in the wrist may be difficult to ascertain on clinical examination.

The indications for excision of the ulnar fragment of the scaphoid bone are as follows

(1) When the ulnar fragment consists of one-fifth to one-seventh of the carpal scaphoid bone, regardless of its viability, attempts at bone grafting of such small fragments are likely to fail

(2) When the ulnar fragment consists of one third or less of the size of the scaphoid bone and the fragment is necrotic or comminuted

(3) When bone grafting procedures have failed, though the status of the fragments is still within the specifications listed in (1) and (2)

(4) The indication for excision is questionable if the available ulnar fragment represents more than one-third of the scaphoid bone. When a major portion of the scaphoid is excised, the result may be expected to approach those of total extirpation of the bone

(5) Even in relatively fresh fractures, excessive comminution of the fragments may be an indication for early excision, as a precaution against late arthritic changes in the wrist

Technic.—The skin and deep fascia on the radial aspect of the dorsum of the wrist are incised transversely for two inches, the incision is level with the styloid process of the radius. The abductor muscles of the thumb are retracted anteriorly and the extensor pollicis longus muscle toward the midline. The capsule is opened exposing the scaphoid. To avoid excision of a normal carpal bone a skin clip is placed on the bone identified as the scaphoid, and an anterior posterior roentgenogram is made for confirmation. Towel clips are placed on the fragment or fragments to be excised traction is exerted while the soft tissues are detached and the bone is removed.

After Treatment.—The wrist is maintained in a cock up splint for a period of two weeks. Active and passive motion and physical therapy are then rigidly enforced until function is restored

Bone Graft Operation

Soto-Hall attributes a high percentage of failures of the bone-grafting procedure to the use of this method in scaphoid fractures of long standing with the usual group of pathologic findings, viz. large and sharp pointed radial styloid, hypertrophic changes in the scaphoid and adjacent carpal bones, and narrowing of the involved articular surfaces. In the presence of advanced osteoarthritic changes from a long standing nonunion any procedure which preserves motion in the wrist is likely to be followed by poor function. Other factors which entered into the poor results of bone-grafting procedures in the military service were the use of a single matchstick graft, blind bone-grafting procedures without excision of the interposed fibrous tissue, and inaccurate placement of the grafts. Inadequate postoperative immobilization also contributed its share to the disintegration of the grafts, and the unsuccessful end results.

Bone grafts to the carpal scaphoid are indicated (1) when the ulnar fragment represents more than one-third of the carpal bone and the ulnar fragment is viable (2) when roentgenograms of the wrist reveal no arthritic changes. Murray and others will not agree with the first indication contending that

aseptic necrosis is an absolute essential for grafting thus providing both for union and for eventual revascularization.

Arthritic changes in the wrist joint are largely predicated upon wear and tear, and the elapse of time since the original fracture. Bone-grafting operations are perfectly justified if six months has elapsed from the time of the fracture without union. Of the cases reported by Murray 65 were of six months duration, or less. After one year arthritic changes may be sufficiently advanced to preclude bone-grafting procedures.

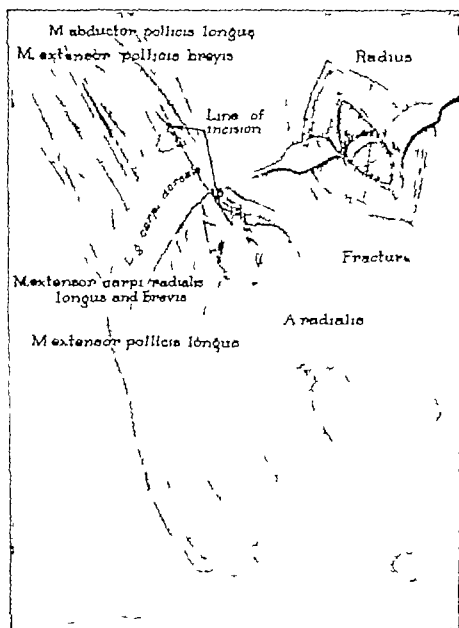

Fig. 502.—Technic of Soto-Hall and Haldeman for grafting ununited fracture of scaphoid bone. Approach exposing operative field. (From Soto-Hall R. and Haldeman, K. O. *J Bone & Joint Surg.* 23 241 1941.)

Many types of bone grafting operations were developed during World War II. That utilized by Soto-Hall and Haldeman has several advantages. The procedure consists of complete exposure of the fracture site, removal of fibrous tissue, and the introduction of two rather substantial bone grafts. The existence

of a so-called "cyst" at the fracture site does not contraindicate the bone graft operation. The so-called cyst is composed of an area of fibrous tissue in the central part of the scaphoid which may be easily removed. By proper freshening of the fracture surfaces and elimination of this fibrous tissue, the prospect of a successful outcome is definitely enhanced.

Murray, who reported the technique described below in 1934, has recently (1946) surveyed 100 of his own cases. Ninety-six obtained bony union, of these the vast majority had good function of the wrist. These results cannot be passed over lightly. A summary of his opinions are as follows: (1) the graft must be large and so placed as to extend across the fracture well into the ulnar fragment; (2) the hole must not be drilled so as to violate articulations; (3) the fragments must be impacted in position by a tightly fitting peg; (4) adequate immobilization must be maintained until roentgenograms demonstrate union of the graft to both fragments, and trabeculations form across the fracture line. The minimum period of splinting is 10 weeks.

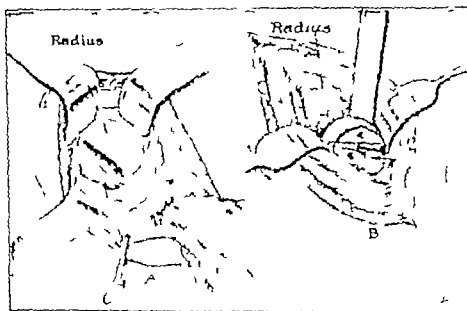

FIG. 104.—Same as FIG. 103. After excision of scar tissue, two holes are drilled into scaphoid bone. Position of drill checked by roentgenograms. Grafts removed from distal end of radius, tapped into holes. (From Soto-Hall, R., and Haldeman, H. O. *J. Bone & Joint Surg.* 23: 422, 1941.)

Technic (Soto-Hall, Haldeman)—The scaphoid bone is exposed through an incision three inches in length, beginning at the distal end of the anatomic snuff box and continuing proximally above the carpal ligament. The bone is exposed by dissecting the capsule for a distance of about three-fourths inch from its radial attachment. The fibrous union is largely excised with a small bladed knife. With a $\frac{1}{8}$ inch or $\frac{3}{16}$ inch drill two holes are created, the entrances of the drills being as close to or in the extra articular portion of the scaphoid as possible, i.e. the distal part. These holes can be placed closely together, in some instances a single point of entry is created distally the drills being fanned in a V-shape at about 15 degrees. Position of these drills should be verified by roentgenograms, to be certain that they are in proper position and do not penetrate the semilunar bone.

Subsequently the incision is carried down lateral to the extensor pollicis brevis and the extensor carpi radialis tendons. From this area of the radius, with a sharp gouge or a V-shaped gouge, grafts are removed of a size commensurate with the holes in the scaphoid. The drills are then removed one at a time and the grafts tapped into place.

Technic (Murray).—With the hand in full adduction, a curved incision two and one-half inches in length is made on the radial aspect of the wrist joint, the center of the incision being over the radial facet of the scaphoid. The convexity of the curve should reach the abductor pollicis longus tendon. The radial nerve and vessels and abductor tendons of the thumb are retracted anteriorly and the extensor pollicis longus tendon is retracted posteriorly. A small transverse incision is then made through the dorsal capsule of the wrist joint to the fracture line. If the other bones of the carpus have not been injured, the fragments of the scaphoid will not be displaced and curettage will be unnecessary.

After exposure of the most prominent point on the tuberosity of the scaphoid a small nick is made in the bone at this point to permit countersinking of the graft. Beginning at the nick a $\frac{5}{16}$ inch drill is passed through the proximal fragment, across the fracture line, and into the distal fragment. The drill should not come in contact with the semilunar facet of the scaphoid. A bone peg slightly larger than the drill hole is removed from the tibia and driven into the hole and the protruding portion is severed.

After Treatment.—Proper immobilization of the fracture following bone grafting procedures for nonunion is no less important than that for fresh fracture. The technic of plaster immobilization as advocated by Soto-Hall is as follows. An anterior plaster splint is applied directly to the skin and fixed in place by a circular flannel bandage. A circular cast is then applied extending well proximally on the forearm and incorporating the thumb to the middle of the nail. The wrist is immobilized in full radial deviation, 160 to 150 degrees dorsiflexion and with the base of the thumb in full abduction, but with the metacarpophalangeal joint and the interphalangeal joints relaxed in slight flexion. This latter position is obtained by pressure with the heel of the hand against the thenar eminence rather than by extension or abduction of the thumb with pressure against the tip or end of the thumb. A new cast should be applied and the procedure repeated as required to maintain thorough immobilization of the fracture until union is solid.

Soto-Hall sums up the end results of bone-graft procedures as follows, "Some amount of stiffness persists after any bone grafting operation but the strength of the hand grip and other factors make the operation worth while in the properly chosen cases."

Arthrodesis of the Wrist

Obviously treatment which necessitates a stiff wrist must be advised reservedly. Arthrodesis is primarily indicated for nonunion of rather long standing associated with a commensurate degree of arthritic change in the wrist joint. This procedure is to be particularly recommended for heavy duty wrists. Certainly by this means a stable and painless wrist joint may be insured. The technic of arthrodesis is described in Chapter XV.

DIFFICULT AND UNUSUAL NONUNIONS BRIDGING OF BONE DEFECTS

The vast majority of ununited fractures may be treated by the methods previously described, for those which present a more difficult or those wherein primary efforts to induce union by the simpler method failed a more radical approach is indicated.

The procedures subsequently described are suitable chiefly for those of defects of the long bones, secondary to trauma, with or without infection. Techniques for repair of defects following resection of the ends of the humerus will be found in the chapter on that subject and for congenital or congenital pseudarthrosis of the long bones in the chapter on Congenital Anomalies.

The majority of difficult or unusual nonunions may be classified in three groups:

Partial or Complete Bone Defects.—The procedures utilized for defects are technically difficult, healing is slower and the percentage of union is usually more than following routine methods of treatment for simple union. For this reason, when shortening will cause relatively little disability in the upper extremity or if the defect is small the ends of the bone are approximated and the usual technique for nonunion employed. If this is not possible, the prospect of union is excellent under otherwise favorable conditions. Shortening of one and one-half inches of both bones of the forearm humerus is not incompatible with good function. In the lower extremity shortening of one and one-half to two inches is a definite handicap, and more is not permissible if it can be avoided. The muscles and soft tissues of the thigh, forearm and arm are capable of contraction to a degree which will serve relatively normal muscular function within these limits of shortening.

Simpler measures are also frequently applicable to partial bone defects as much as one third of the circumference of the cortex can be approximated, a residual defect is bridged by a single onlay bone graft, the intervening space being filled with cancellous bone.

Defects which do not fulfill the above requisites must be treated by more difficult procedures subsequently described. Further, if one bone of the forearm is normal, it is preferable to bridge the gap in the affected bone rather than shorten the normal bone.

Nonunion Associated With Devitalized Sclerotic Fragments.—The pathologic process develops most often in compound fractures with a previous bone infection. Most of these patients have already had an onlay type of graft which has failed to induce union between the sclerotic fragments. Frequently the old infection has been exacerbated with each operation. The quality of the bone is so poor and the probability of a further reaction to the infection so great that resection of the devitalized bone either in whole or in part is more practicable. Resection and bridging of the defect may be accomplished as a single or a two-stage operation. The two-stage plan may be preferable if a reactivation of the infection is likely or if any plastic work on the soft tissues is required. After such a resection, these cases fall into the class listed above, wherein the reconstruction problem is the bridging of complete bony defects.

Nonunion With a Short Osteoporotic Fragment.—Fortunately nonunion through the metaphyseal portion of a long bone is relatively uncommon, the large amount of cancellous bone in these regions tends to promote repair and regeneration. Nonunions or defects in these regions present several reconstruction problems, since many are the result of massive injuries such as shot gun wounds or follow sequestration of large segments of bone incident to in-

Fig. 505.—Bridging of bone defect with whole fibular transplant. *A*, Defect in radius secondary to shotgun wound. *B*, Ten months after defect was spanned by whole fibular transplant, patient had 25 per cent range of motion in wrist, 50 per cent pronation and supination, 80 per cent of use of fingers, and could perform his usual duties as a farm hand.

fection. Scar tissue is frequently so extensive as to necessitate plastic procedures prior to any operation on the bone structure. Some degree of ankylosis is present in the adjacent joint. Preliminary reconditioning measures to improve the atrophic muscle and to mobilize the joint may be impossible. Finally, the fragment nearest the joint is short, and it is difficult to obtain firm mechani-

cal fixation of the graft to this fragment. This difficulty is increased by the osteoporosis usually present in the short fragment. The normally thin cancellous portion of the short fragment may be reduced to a thin eggshell cortex; the cancellous portion of the end of the bone may be partially absorbed and replaced by fat. Since screws cannot be expected to hold in this soft bone, the ordinary measures are likely to be unsuccessful in securing adequate mechanical fixation.

To the above classification could be added another group—the loss of the entire extremity of a bone. With a few exceptions (Fig. 443), the reproduction of the end of the bone by a structure which even approaches the normal anatomy is impossible. In some cases, it is unnecessary (Fig. 431). Certain segments of the skeleton are dispensable or partially dispensable. In many cases, reconstruction procedures will improve function following the loss of an extremity of a bone.

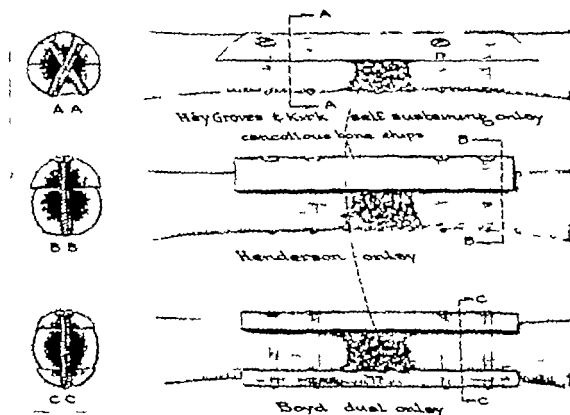

Fig. 306—A. Hay Groves and Kirk technique. B. Henderson onlay graft. C. Boyd dual onlay graft. (From Moore, J. H. *J. Bone & Joint Surg.* 26: 455, 1944.)

BONE-GRAFTING TECHNIQUES FOR DEFECTS OR DIFFICULT NONUNIONS

A description of all of the techniques which might be employed for difficult nonunions is obviously impracticable. The three basic procedures to be described, viz. whole fibular transplants, dual onlay tibial grafts, and massive hemicylindrical grafts may be modified or combined with other routine bone grafting techniques to cover almost any contingency.

Whole Fibular Transplants

Whole fibular grafts provide an ideal means of bridging defects in the radius or ulna. The normal tubular structure of the fibula provides a graft

Nonunion With a Short Osteoporotic Fragment—Fortunately, nonunion through the metaphyseal portion of a long bone is relatively uncommon the large amount of cancellous bone in these regions tends to promote repair and regeneration. Nonunions or defects in these regions present several reconstruction problems, since many are the result of massive injuries such as shot gun wounds or follow sequestration of large segments of bone incident to in

FIG. 605.—Bridging of bone defect with whole fibular transplant. *A*, Defect in radius secondary to shotgun wound. *B*, Ten months after defect was bridged by whole fibular transplant, patient had 25 per cent range of motion in wrist, 80 per cent pronation and supination, 80 per cent of use of fingers, and could perform his usual duties as a farm hand.

fection. Scar tissue is frequently so extensive as to necessitate plastic procedures prior to any operation on the bone structure. Some degree of ankylosis is present in the adjacent joint. Preliminary reconditioning measures to improve the atrophic muscle and to mobilize the joint may be impossible. Finally the fragment nearest the joint is short, and it is difficult to obtain firm mechani-

cal fixation of the graft to this fragment. This difficulty is increased by the osteoporosis usually present in the short fragment. The normally thin cancellous portion of the short fragment may be reduced to a thin eggshell cortex, the cancellous portion of the end of the bone may be partially absorbed and replaced by fat. Since screws cannot be expected to hold in this soft bone, the ordinary measures are likely to be unsuccessful in securing adequate mechanical fixation.

To the above classification could be added another group—the loss of the entire extremity of a bone. With a few exceptions (Fig. 843), the reproduction of the end of the bone by a structure which even approaches the normal anatomy is impossible. In some cases, it is unnecessary (Fig. 431). Certain segments of the skeleton are dispensable or partially dispensable. In many cases, reconstruction procedures will improve function following the loss of an extremity of a bone.

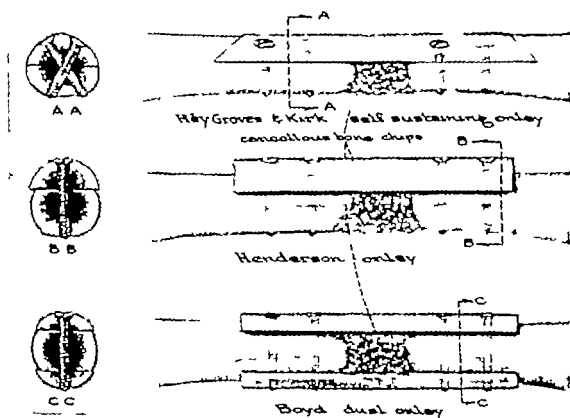

Fig. 568.—A Hey Groves and Kirk technic. B Henderson onlay graft. C Boyd dual onlay graft. (From Moore, J. R. *J. Bone & Joint Surg.* 28: 45, 1944.)

BONE-GRAFTING TECHNIQUES FOR DEFECTS OR DIFFICULT NONUNIONS

A description of all of the techniques which might be employed for difficult nonunions is obviously impracticable. The three basic procedures to be described, viz., whole fibular transplants, dual onlay tibial grafts, and massive hemicylindrical grafts may be modified or combined with other routine bone grafting techniques to cover almost any contingency.

Whole Fibular Transplants

Whole fibular grafts provide an ideal means of bridging defects in the radius or ulna. The normal tubular structure of the fibula provides a graft

Nonunion With a Short Osteoporotic Fragment.—Fortunately nonunion through the metaphyseal portion of a long bone is relatively uncommon, the large amount of cancellous bone in these regions tends to promote repair and regeneration. Nonunions or defects in these regions present several reconstruction problems, since many are the result of massive injuries such as shot gun wounds or follow sequestration of large segments of bone incident to in-

Fig. 695.—Bridging of bone defect with whole fibular transplant. *A*, Defect in radius secondary to shotgun wound. *B*, Ten months after defect was spanned by whole fibular transplant, patient had 25 per cent range of motion in wrist, 0 per cent pronation and supination, 80 per cent of use of fingers, and could perform his usual duties as a farm hand.

fection. Scar tissue is frequently so extensive as to necessitate plastic procedures prior to any operation on the bone structure. Some degree of ankylosis is present in the adjacent joint. Preliminary reconditioning measures to improve the atrophic muscle and to mobilize the joint may be impossible. Finally the fragment nearest the joint is short, and it is difficult to obtain firm mechani-

cal fixation of the graft to this fragment. This difficulty is increased by the osteoporosis usually present in the short fragment. The normally thin cancellous portion of the short fragment may be reduced to a thin eggshell cortex. The cancellous portion of the end of the bone may be partially absorbed and replaced by fat. Since screws cannot be expected to hold in this soft bone, the ordinary measures are likely to be unsuccessful in securing adequate mechanical fixation.

To the above classification could be added another group—the loss of the entire extremity of a bone. With a few exceptions (Fig. 843) the reproduction of the end of the bone by a structure which even approaches the normal anatomy is impossible. In some cases, it is unnecessary (Fig. 431). Certain segments of the skeleton are dispensable or partially dispensable. In many cases, reconstruction procedures will improve function following the loss of an extremity of a bone.

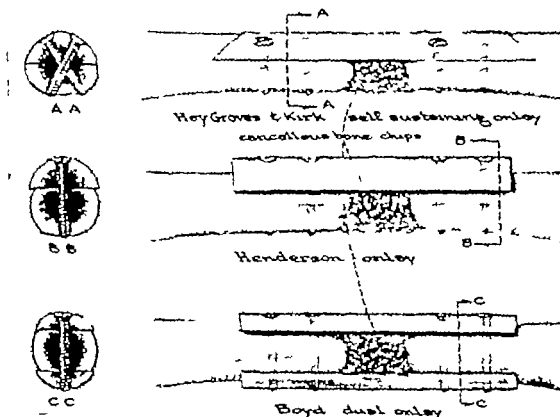

Fig. 508—A, Hoy Groves and Kirk technique; B, Henderson onlay graft; C, Boyd dual onlay graft. (From Moore, J. H., J. Bone & Joint Surg., 25: 455, 1944.)

BONE-GRAFTING TECHNIQUES FOR DEFECTS OR DIFFICULT NONUNIONS

A description of all of the techniques which might be employed for difficult nonunions is obviously impracticable. The three basic procedures to be described, viz., whole fibular transplants, dual onlay tibial grafts, and mass hemicylindrical grafts, may be modified or combined with other routine bone-grafting techniques to cover almost any contingency.

Whole Fibular Transplants

Whole fibular grafts provide an ideal means of bridging defects in the radius or ulna. The normal tubular structure of the fibula is well adapted for

Nonunion With a Short Osteoporotic Fragment.—Fortunately nonunion through the metaphyseal portion of a long bone is relatively uncommon the large amount of cancellous bone in these regions tends to promote repair and regeneration. Nonunions or defects in these regions present several reconstruction problems since many are the result of massive injuries such as shot gun wounds, or follow sequestration of large segments of bone incident to m

Fig. 505.—Bridging of bone defect with whole fibular transplant. A, Defect in radius secondary to shotgun wound. B, Ten months after defect was spanned by whole fibular transplant, patient had 25 per cent range of motion in wrist, 50 per cent pronation and supination, 80 per cent of use of fingers, and could perform his usual duties as a farm hand.

fection. Scar tissue is frequently so extensive as to necessitate plastic procedures prior to any operation on the bone structure. Some degree of ankylosis is present in the adjacent joint. Preliminary reconditioning measures to improve the atrophic muscle and to mobilize the joint may be impossible. Finally the fragment nearest the joint is short, and it is difficult to obtain firm mechani

cal fixation of the graft to this fragment. This difficulty is increased by the osteoporosis usually present in the short fragment. The normally thin cancellous portion of the short fragment may be reduced to a thin eggshell cortex; the cancellous portion of the end of the bone may be partially absorbed and replaced by fat. Since screws cannot be expected to hold in this soft bone, the ordinary measures are likely to be unsuccessful in securing adequate mechanical fixation.

To the above classification could be added another group—the loss of the entire extremity of a bone. With a few exceptions (Fig. 843), the reproduction of the end of the bone by a structure which even approaches the normal anatomy is impossible. In some cases it is unnecessary (Fig. 471). Certain segments of the skeleton are dispensable or partially dispensable. In many cases, reconstruction procedures will improve function following the loss of an extremity of a bone.

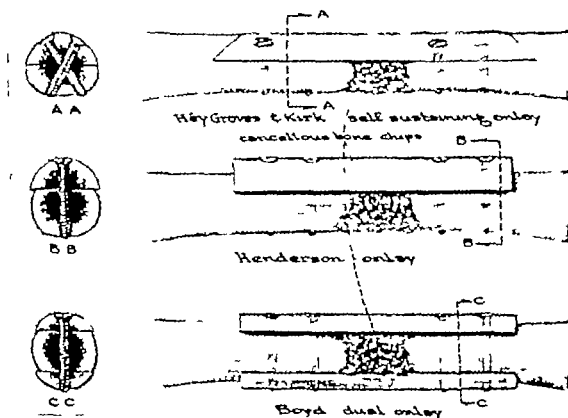

Fig. 846—A Hey Groves and Kirk technique. B Henderson onlay graft. C Boyd dual onlay graft. (From Moore, J. R. *J. Bone & Joint Surg.* 28: 453, 1944.)

BONE-GRAFTING TECHNIQUES FOR DEFECTS OR DIFFICULT NONUNIONS

A description of all of the techniques which might be employed for difficult nonunions is obviously impracticable. The three basic procedures to be described, viz. whole fibular transplants, dual onlay tibial grafts, and massive hemicylindrical grafts, may be modified or combined with other routine bone grafting techniques to cover almost any contingency.

Whole Fibular Transplants

Whole fibular grafts provide an ideal means of bridging defects in the radius or ulna. The normal tubular structure of the fibula provides a graft

Nonunion With a Short Osteoporotic Fragment.—Fortunately, nonunion through the metaphyseal portion of a long bone is relatively uncommon, the large amount of cancellous bone in these regions tends to promote repair and regeneration. Nonunions or defects in these regions present several reconstruction problems, since many are the result of massive injuries such as shot gun wounds, or follow sequestration of large segments of bone incident to in-

Fig. 50L.—Bridging of bone defect with whole fibular transplant. A Defect in radius secondary to shotgun wound. B Ten months after defect was spanned by whole fibular transplant, patient had 25 per cent range of motion in wrist, 50 per cent pronation and supination, 50 per cent of use of fingers, and could perform his usual duties as a farm hand.

fection. Scar tissue is frequently so extensive as to necessitate plastic procedures prior to any operation on the bone structure. Some degree of ankylosis is present in the adjacent joint. Preliminary reconditioning measures to improve the atrophic muscle and to mobilize the joint may be impossible. Finally, the fragment nearest the joint is short and it is difficult to obtain firm mechani-

cal fixation of the graft to this fragment. This difficulty is increased by the osteoporosis usually present in the short fragment. The normally thin cancellous portion of the short fragment may be reduced to a thin eggshell cortex, the cancellous portion of the end of the bone may be partially absorbed and replaced by fat. Since screws cannot be expected to hold in this soft bone, the ordinary measures are likely to be unsuccessful in securing adequate mechanical fixation.

To the above classification could be added another group—the loss of the entire extremity of a bone. With a few exceptions (Fig. 843) the reproduction of the end of the bone by a structure which even approaches the normal anatomy is impossible. In some cases it is unnecessary (Fig. 431). Certain segments of the skeleton are dispensable or partially dispensable. In many cases, reconstruction procedures will improve function following the loss of an extremity of a bone.

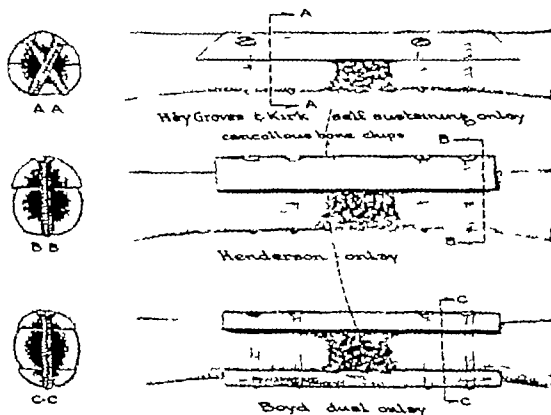

Fig. 504.—A, Hey Groves and Kirk technic. B, Henderson onlay graft. C, Boyd dual onlay graft. (From Moore, J. R. *J. Bone & Joint Surg.* 28: 455, 1946.)

BONE-GRAFTING TECHNIQUE FOR DEFECTS OR DIFFICULT NONUNIONS

A description of all of the techniques which might be employed for difficult nonunions is obviously impracticable. The three basic procedures to be described, viz. whole fibular transplants, dual onlay tibial grafts, and massive hemicylindrical grafts, may be modified or combined with other routine bone-grafting techniques to cover almost any contingency.

Whole Fibular Transplants

Whole fibular grafts provide an ideal means of bridging defects in the radius or ulna. The normal tubular structure of the fibula provides a graft

Nonunion With a Short Osteoporotic Fragment—Fortunately nonunion through the metaphyseal portion of a long bone is relatively uncommon, the large amount of cancellous bone in these regions tends to promote repair and regeneration. Nonunions or defects in these regions present several reconstruction problems, since many are the result of massive injuries such as shot gun wounds, or follow sequestration of large segments of bone incident to in

FIG. 508.—Bridging of bone defect with whole fibular transplant. *A* Defect in radius secondary to shotgun wound. *B* Ten months after defect was spanned by whole fibular transplant, patient had 25 per cent range of motion in wrist, 50 per cent pronation and supination, 80 per cent of use of fingers, and could perform his usual duties as a farm hand.

fection. Scar tissue is frequently so extensive as to necessitate plastic procedures prior to any operation on the bone structure. Some degree of ankylosis is present in the adjacent joint. Preliminary reconditioning measures to improve the atrophic muscle and to mobilize the joint may be impossible. Finally the fragment nearest the joint is short, and it is difficult to obtain firm mechani

the entire graft has been completely revascularized and replaced by living bone. As a consequence, some form of protection must be maintained for an indefinite time to prevent fractures of the graft. Preferably, this apparatus should be removable, or should contain joints which will permit active and passive motion and the routine physical therapeutic measures.

Dual Onlay Bone Graft

The advantages of dual grafts have been previously enumerated (p. 125). In the bridging of bone defects, the dual graft is especially applicable to complete defects of the shaft of the humerus and to fractures with a short osteo-

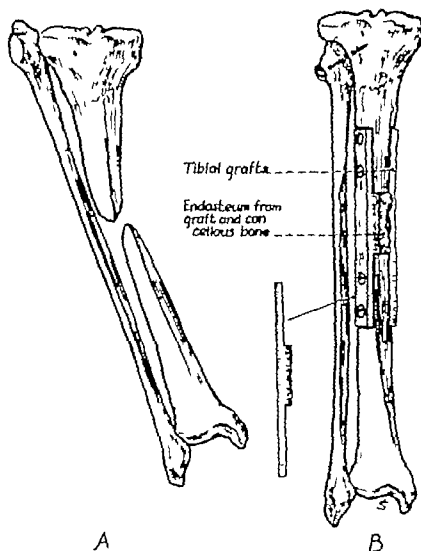

Fig. 807.—Boyd dual onlay bone graft. *A*, Defect of tibia with subluxation of fibula. *B*, After application of dual onlay bone graft and synostosis of proximal tibiofibular joint.

porotic fragment. In a femur with partial defects, the dual onlay graft is particularly efficient, providing sufficient strength during the period of revascularization, minimizing hourglass constriction, and increasing the diameter of the grafted bone. The partial absorption of one graft does not necessarily result in failure, as the second graft may maintain the internal fixation and permit adequate union.

Technic.—The defect in the bone is exposed and the bed and the bone fragments are prepared as described above. The most favorable location of

which is stronger than tibial grafts, with an equal amount of cortical bone. Since the cubic contents of the forearm are not materially increased, wounds may be closed with less difficulty. This type of procedure is used routinely in the forearm unless the defect is near a joint, is relatively small, or is incomplete. The relative values of fibula and dual grafts are described in more detail in the chapter on Surgical Technic.

The size of the fibula limits its usefulness. Fibular grafts have been employed to replace defects in the shaft of the humerus and have taken satisfactorily. As a rule, however the fibula cannot be expected to hypertrophy in an adult to the size of the shaft of the humerus. Since fractures through the graft are likely, we feel the procedure is contraindicated. The fibular graft is used in the lower third of the humerus, though always in association with a substantial amount of iliac bone to recreate the broad expansion of the metaphysis.

In adults, fibular grafts should not be utilized to span defects in the tibia; the fibula rarely hypertrophies sufficiently to withstand the normal stress and strain of weight bearing. In children fibular grafts may be expected to hypertrophy until they approach the normal size and strength of the tibia. The degree of hypertrophy is more or less in proportion to the number of years of growth following the grafting procedure.

Technic.—Through an appropriate incision (Chapter IV) scar tissue is excised from the defect and the ends of the fragments are exposed. An adequate vascular bed of surrounding soft tissues must be provided by this dissection. The ends of the host bone are squared with a saw, the resection being sufficiently extensive to eliminate sclerotic or aviable bone. With a drill or curette, the medullary canals of the two fragments are reamed out. While traction is placed on the extremity, the maximum amount of length that can be restored is accurately estimated.

A fibular graft of proper dimension is next removed from the leg (Fig 111). The graft should be of sufficient length to span the defect and overlap the fragments of the grafted bone for a distance which will permit firm fixation. This graft is step-cut at both ends, approximately half its circumference is thus preserved to be used as onlay grafts to the host bone. The intact central portion of the graft should be the exact size of the defect, so as to fit snugly when normal or maximum length has been obtained. Before insertion of the graft into the defect, the fragments of the grafted bone are flattened to receive the step-cut portions of the fibular graft. The fibular graft is then fitted into the defect and secured to both fragments of the host bone with metallic screws. The residual segments of bone from the step-cut are divided into multiple slivers and placed around the junctions of the fibular graft with the host bone. In lieu of or in addition to these fragments, iliac bone may be used.

In some cases it may not be possible to step-cut the fibular graft and insert one end as an onlay to a short fragment. Instead the intact fibular graft may be used as an intracortical or intramedullary graft at one end, and as an onlay to the other.

After Treatment.—After treatment is carried out as for routine non-unions. One must realize however that considerable time is necessary for complete revascularization of a whole bone transplant. Although the ends of the fragments may be united, stability and strength are not restored until

the entire graft has been completely revascularized and replaced by living bone. As a consequence some form of protection must be maintained for an indefinite time to prevent fractures of the graft. Preferably this apparatus should be removable, or should contain joints which will permit active and passive motion and the routine physical therapeutic measures.

Dual Onlay Bone Graft

The advantages of dual grafts have been previously enumerated (p. 125). In the bridging of bone defects, the dual graft is especially applicable to complete defects of the shaft of the humerus and to fractures with a short osteo-

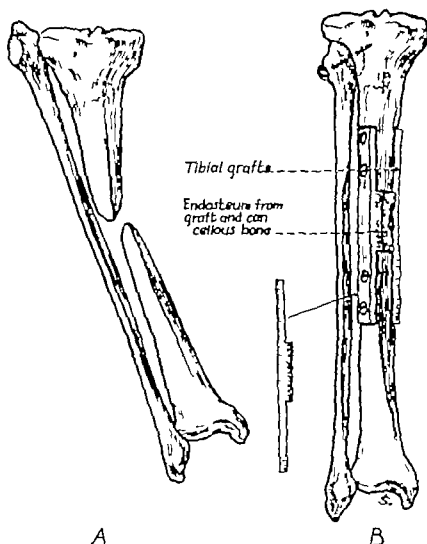

Fig. 507.—Boyd dual onlay bone graft. A, Defect of tibia with subluxation of distal. B, After application of dual onlay bone graft and arthrodesis of proximal tibiofibular joint.

porotic fragment. In a femur with partial defects, the dual onlay graft is particularly efficient, providing sufficient strength during the period of revascularization, minimizing hourglass constriction and increasing the diameter of the grafted bone. The partial absorption of one graft does not necessarily result in failure, as the second graft may maintain the internal fixation and permit adequate union.

Technic—The defect in the bone is exposed and the bed and the bone fragments are prepared as described above. The most favorable location of

the graft is one which insures the least strain and the maximum bony contact with the host. One must consider the location of the grafts in relation to the optimum position for the mechanical insertion of the screws. In determining the size and length of the grafts the final soft tissue closure must be kept in mind. Two large cortical grafts materially increase the cubic contents of an extremity.

The graft beds are prepared with a chisel by flattening out opposite sides of the fragments. No effort is made to inlay or countersink the graft, or to expose the medullary portion of the host fragments. Sufficient bone must be removed however to insure application of the graft to the fragments without angulation and without tension.

While the defect is being prepared, a second operative team removes a full thickness graft of the proper size from the tibia (p 127). Additional cancellous bone is removed from the upper end of the tibia with a curette. With a motor saw the cancellous surface of the graft is removed and preserved for future use. The two grafts are then placed on opposite sides of the grafted bone and held in place by a bone clamp. Minor adjustments may be made in alignment of the graft in relation to the host bone, and length of the extremity restored to the maximum degree. The application of the grafts may be facilitated by fixation of one at a time. The first graft is held by two short, temporary screws; the second is then held in position by two screws which pass through both grafts and the intervening cortices of the fragments. The short, temporary screws from the first graft are then removed and replaced by screws of sufficient length to transfix completely both grafts and the host bone. The residual defect between the fragments and the trough between the grafts is now filled with the cancellous bone and the residual cancellous portion of the grafts. If necessary additional iliac bone may be used.

In bridging long defects, the cancellous bone attached to the portion of the tibial graft which spans the defect should be left intact (Fig 507) only the cancellous bone from the portion of the graft which overlaps the host fragment, being removed.

After Treatment.—See above

It should be emphasized again that, in weight-bearing bones, dual grafts must be protected for an indefinite period of time. These grafts revascularize slowly. One of our failures occurred in a patient whose roentgenograms showed union and amalgamation of the grafts to the host fragment. After the patient had been walking without support for five weeks, the grafts fractured. Unprotected weight bearing should not be allowed until bony trabeculations bridge the defect. A properly constructed leather lacer brace will provide this protection and will allow the patient almost unrestricted activity during this long period of rehabilitation.

Hemicylindrical Apposing Massive Grafts

The massive apposing hemicylindrical grafts are based on principles outlined by Hey Groves and by Gill. The present technic is that developed by Flanagan and Buren. By apposing massive cylindrical grafts, the tubular architecture of the bone at the site of the defect is reconstructed, thereby maintaining the continuity of the medullary canal and re-establishing tubular

strength. In nonweight bearing bones because of their small size and their intended function these points are not particularly important. In the tibia and femur however especially in adults eradication of the defect by a strong tubular structure is a prime advantage. The two apposing half cylinder grafts become firmly fixed to each other and to the host bone. In essence this is a massive sliding type of graft, and thereby possesses some of the inherent weaknesses and advantages of all sliding grafts.

The advantages are as follows

1. Complications associated with the removal of grafts from the opposite extremity are avoided, thus permitting early ambulation on a sound extremity. This is not a major consideration in the lesser bone grafting operations, in bridging defects however, the removal of a massive homogenous graft, particularly for dual bone grafting procedures for the larger bones, is a major surgical procedure and the period of disability in the donor extremity is frequently prolonged and sometimes permanent.

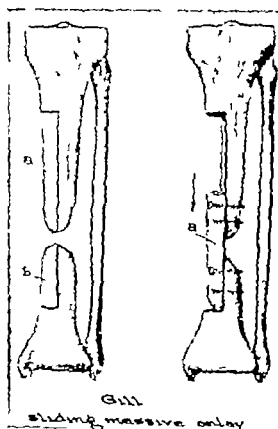

FIG. 505.—Gull massive sliding graft. (From Moore, J. H. J Bone & Joint Surg 28: 485, 1944.)

2. In proportion to its size, the strength provided by the tubular structure is considerably more than that of a comparable amount of bone utilized as a dual graft.

3. The cubic contents of the extremity are not increased, and closure is thus accomplished with less tension.

4. Restoration of the tubular structure of the bone at the defect minimizes the possibility of hourglass constriction.

5 An excessively long defect may be bridged with bone of substantial dimensions. To remove the same amount of bone from the opposite tibia would impose too great a burden of repair on the normal extremity.

The disadvantages of this procedure are as follows:

1. The technic particularly for the femur is an undertaking of considerable magnitude. A maximum amount of surgical trauma is imposed upon one locale. Obviously the patient must be in proper condition to withstand a prolonged procedure and one attended by hemorrhage, trauma and shock.
2. Since one-half the continuity of the bone is utilized as a graft, interruption of the tranquil process of healing by infection or other causes assumes catastrophic significance. After extrusion of the grafts, little is left for any subsequent reconstruction procedures, and failure may mean amputation.

For the above reasons, this technic should never be utilized if less hazardous methods can accomplish the same result.

We have utilized the Flanagan and Burem technic for bridging the larger defects in the tibia and femur and have found it most satisfactory. If the defect is less than two and one-half inches in length, massive apposing hemicylindrical grafts are employed. For defects larger than two and one-half inches, a single hemicylindrical sliding graft is sufficient, the residual half being filled with supplemental grafts from the ilium.

In our experience, the procedure is also suitable for nonunions with relatively small defects but associated with extensive sclerosis of both fragments. The creation of a large defect by resection of the devitalized bone followed by the Flanagan-Burem technic has been more successful than measures previously employed at the clinic. If there is a grave probability of relighting the infection, the operation is best performed in two stages.

All of the preliminary considerations prior to bone grafting are particularly applicable to this procedure (p. 613). The dimensions and locations for the grafts and the architecture of the procedure should be well planned from preoperative roentgenograms.

Massive Apposing Hemicylindrical Grafts for Defects of the Tibia

Technic (Flanagan and Burem)—The entire length of the shaft of the tibia is exposed by a routine incision (p. 171). The periosteum is elevated well above and below the defect. All scar tissue is excised at the fracture site and the ends of the bone are freed and mobilized. The ends of the fragments are resected proximally and distally all poorly nourished or avascular bone being eradicated, and the ends are squared with a hand saw at a right angle to the longitudinal axis of the bone. Thereafter, longitudinal traction is applied to the extremity and the pattern and length of the bone grafts are planned to conform to the size and location of the defect. For a tibia of relatively normal length with a defect of two and one-half inches or less, the grafts are cut as illustrated in Fig. 509A for defects of the middle third, for defects of the junctions of the middle and adjacent thirds as in Fig. 509B, and for defects in the proximal or distal thirds as in Fig. 510A. If the tibia or femur is short or the defect of more than two and one-half inches, apposing half-cylinder grafts can

not be used. In these cases, a single half-cylinder sliding graft may be used to bridge the defect, the opposite half of the defect being filled with a block of iliac bone or with iliac chips.

Extreme care and patience must be exercised in all Z-plastic or step-cut procedures, first, to preserve the blood supply to the intact portions of the tibia, and second to avoid breaking the sound portion of the bone at the level of the cross-cut, or producing longitudinal splits of the shaft of the bone into adjacent joints. The actual execution of these steps are most difficult, particularly the division of the posterior cortex. The grafts are removed in the following manner: the graft sites are exposed subperiosteally, the periosteum and muscle attachments on the sound portion of the shaft being carefully preserved. Longitudinal cuts of the anterior cortex are made with a motor saw. Holes are then drilled in the line of the crosscut at each end and joined with a narrow thin osteotome. The crosscuts must be completed before longitudinal division of the posterior cortex is attempted. Multiple holes are next drilled through the posterior cortex in the line of the anterior cut and the posterior cortex is divided with an osteotome and a mallet. During this procedure no attempt should be made to pry the graft away from the sound segment of the bone, else the bone may split or fracture in an undesirable location, despite the preliminary precaution of completing the transverse cuts.

The grafts are rebedded according to the plan outlined in the accompanying illustrations, and firmly fixed by means of transversely placed screws. Defects at the donor site are filled with iliac blocks or chips, thus facilitating osteogenesis in these areas.

After Treatment.—A plaster cast is applied from the iliac crest to the toes on the affected side and immobilization is maintained for a period of ten weeks. Thereafter a long leg walking plaster is applied. A long leg brace may be substituted for the walking plaster at the end of four and one half to five months, depending upon the progress of healing. The routine measures to mobilize the joint and recondition the musculature of the extremity are instituted at this time.

Massive Apposing Cylindrical Grafts for Defects of the Femur

The carpentry of the procedure for the femur follows essentially the same pattern as that described above for the tibia. The exposure of the femur is in itself an extensive operation and attended by considerable hemorrhage. Superimpose upon this the exact carpentry of the technic on the bone and one indeed has a procedure of maximum magnitude. General preparatory measures (Chapter I) must be carried out meticulously and thoroughly and the affected extremity must be reconditioned (p. 613) by every possible means.

In the femur particular caution is necessary in lining up the fragments after removal of the grafts, and in the process of rebedding and realigning the grafts with the sound fragments. Since the distal end of the extremity is under the control of an assistant and the extremity is heavy a fracture of one limb of the crosscut is much more easily produced than in the tibia.

In the experience of Flanagan and Burem the use of iliac bone to fill in the residual donor site of the reconstructed femur is far less necessary than in the

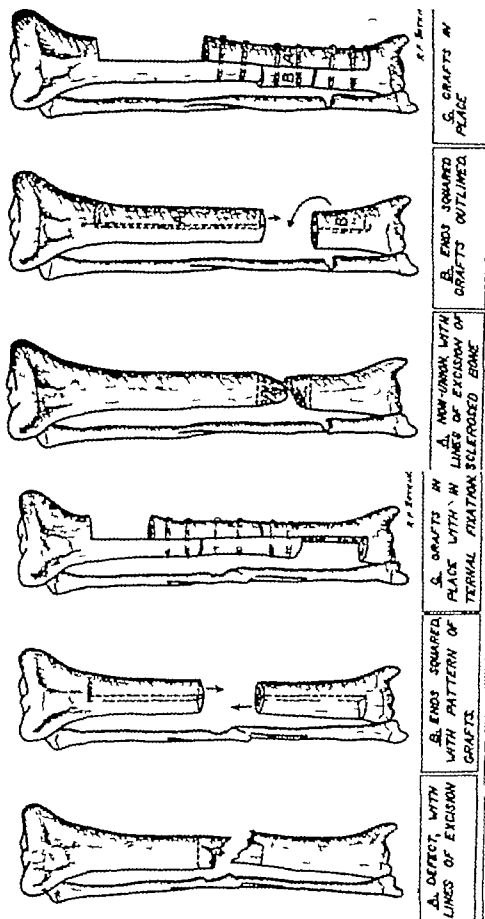

Fig. 399.—Massive apposing hemispherical grafts (Mason and Burm). A. Technique applicable to defects in middle third of tibia. B. Procedure for defects at junction of middle and adjacent tibia. (From Mangan 2 J., and Burm, IL M.; J. Bone & Joint Surg. 28 1917)

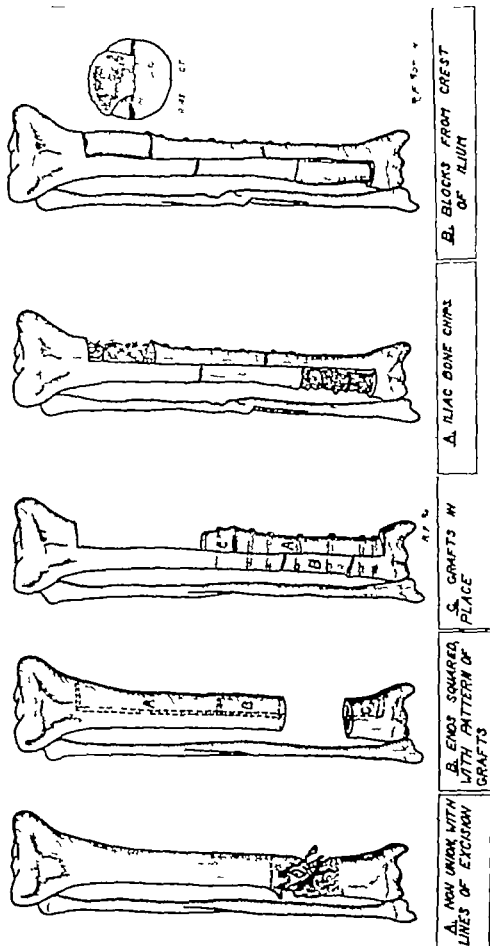

Fig. 510.—Same as Fig. 509. A, Massive cylindrical grafts as applied to defects in upper or lower third of tibia. In iliac bone used to fill residual defects. (From Flanagan, J. J., and Huron, H. J. Bone & Joint Surg. 29: 557, 1947.)

B

A

Fig. 311.—Defect of middle and lower third of tibia. B, Solid union after massive hemiorthoplasty graft. (Courtesy of Dr. J. J. Parnass.)

tibia The abundant blood supply of this bone promotes regeneration more rapidly. The use of iliac bone for the femur is primarily indicated when only a single half cylindrical graft is used. In such cases, supplemental iliac bone bridges the opposite half of the defect.

After Treatment.—A double spica cast is applied from the nipple line to the toes on the affected side and to the knee on the opposite side and maintained for a period of twelve weeks. Thereafter, the plaster is removed and the affected extremity is placed in balanced traction to facilitate mobilization of the joint and reconditioning of the muscles. Walking in a brace is permitted only after regeneration and union is practically complete.



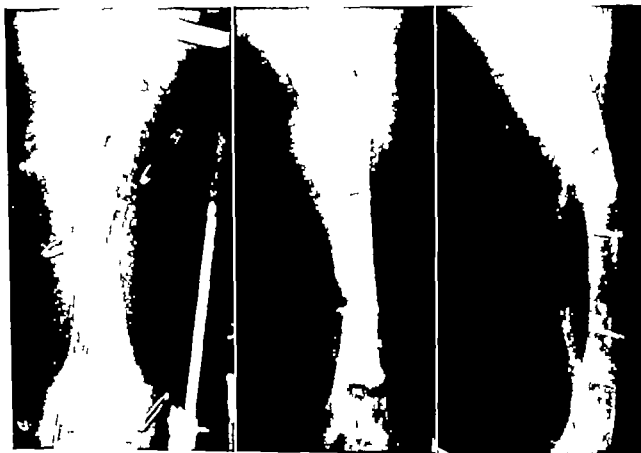

Fig. 512.—Comminuted fracture of middle third of femur with large defect, treated by massive cylindrical graft. (From Flanagan, J. J., and Buren, H. B. *J Bone & Joint Surg* 29: 587 1947)

DEFECTS OF THE FIBULA

Since defects in the shaft of the fibula are intentionally created by the removal of fibular grafts a nonunion, or traumatic defect of the fibula is of little practical importance. All of the fibula except the lower three inches may be dispensed with and little or no disability will follow consequently no repair is required.

The lower three inches of the fibula however is an important structure necessary to the normal function of the ankle. We have never had an occasion to replace the lower end of the fibula because of defects from traumatic injuries.

or infections. A modification of the Carroll technic, whereby the upper third of the fibula is used to replace the lower third, has been utilized when resection of the lower end was necessitated by a benign tumor (Ch XIX)

DIFFICULT NONUNIONS OR DEFECTS OF THE TIBIA

In many nonunions of the tibia with no actual bone defects, the fragments are sclerotic for some distance on each side of the fracture site. Experience has shown that, in a high percentage of these cases, union may be obtained by resection of the minimal amount of bone necessary to freshen the ends, followed by the application of a single or dual onlay bone graft. After osteotomy of the fibula defects of less than one and one-half inches may be closed by approximation of fragment ends.

FIG. 513.—A Defect of tibia following osteomyelitis, in child four years of age. B Fibula has been transplanted and fixed to proximal fragment of tibia. Note callus bridging defect between fragments of fibula. C One year and nine months, respectively, after first and second stages of transplantation of fibula to tibia. Graft has hypertrophied, defects proximally and distally between fibular graft and fragments of fibula bridged by new bone.

Partial defects of the tibia, wherein the cortex can be approximated on one side, may be bridged by a single graft or by dual grafts, the intervening space being filled with cancellous bone from the ilium. Union of the fracture and complete filling in of the defect in this type of reconstruction is a rather slow process; nevertheless, the procedure is preferable to the more complicated operations for bridging of large bone defects.

In the presence of defects of more than one half inch, or of sclerosis so extensive that the simpler procedures are not feasible, dual onlay bone grafts (p 625), or massive hemicylindrical sliding grafts (p 710) may be employed

Defects of the tibia in children, secondary to osteomyelitis or trauma, are treated in a different manner. The fibula of the affected extremity is utilized in preference to a graft from the opposite tibia, the operation being carried out in two stages. Thus, the blood supply at one end of the transferred bone is always active, and the prospect of success commensurately better. The technics to be described are not applicable to congenital pseudarthrosis or nonunion following operations for congenital bowing of the tibia (Chapter XXV)

Transference of the fibula to replace the tibia was originally conceived by Hahn in 1884 and subsequently perfected by Codivilla. Hahn transferred only the distal fragment of the fibula into the proximal end of the tibia. In order to eliminate the resulting valgus deformity of the foot, Codivilla also transplanted the lower end of the fibula into the distal fragment of the tibia, thus restoring the osseous continuity in the longitudinal axis of the leg.

Huntington, in 1905 reported a case wherein a five-inch gap in the shaft of the tibia occurred following osteomyelitis. Repair was accomplished by a two stage procedure.

Technic (Huntington)—First Stage.—The fibula is exposed on a level with the lower end of the upper tibial fragment and denuded. The proximal fragment of the tibia is approached through a separate incision, the end freshened, and a cup-shaped depression formed therein. The fibula is then transplanted beneath the anterior flexor group of muscles into this depression. The fragment should be stabilized by some form of internal fixation.

After Treatment.—With the knee in slight flexion a cast is applied from the groin to the toes, then bivalved to allow for swelling. Three weeks later this cast is replaced by one similar but more closely fitting which is retained for eight to ten weeks. If union is solid at the end of that time, the second part of the procedure may be carried out otherwise immobilization is continued in a third cast.

Second Stage.—The skin should be prepared (p 4) two or three days prior to operation to reduce the danger of infection of the wound.

The lower portion of the fibula is exposed on a level with the upper portion of the distal tibial fragment and denuded. The lower tibial fragment is reached through a separate incision the end freshened, and a depression made in the end of the bone for reception of the fibular fragment. The distal end of the fibular fragment is then transplanted beneath the flexor group of muscles into the end of the tibial fragment and stabilized by some form of fixation.

After Treatment.—The after treatment is identical with that described above until union is solid. At that time the knee is placed in extension and a leather lacer brace is applied from the groin to the ankle. A rigid joint is attached at both the knee and ankle and weight bearing is begun. After one month free motion is permitted at the knee and ankle and active exercises and physical therapy particularly of the knee are instituted.

In 1907 Stone reported a technic of transplantation of the fibula for a defect which extended from just proximal to the lower tibial epiphysis to the

junction of the middle and upper thirds. This was also performed in two stages. The second stage was carried out five and one half months after the first.

Technic (Stone) —First Stage.—A three-inch longitudinal incision is made over the lower end of the upper fragment of the tibia and the muscles are separated along the interosseous membrane until the fibula is exposed. The lateral side of the fibula is approached through a separate incision and the bone is divided with a Gigli saw, in order to gain length if possible, the division should be made at a level slightly proximal to the end of the upper tibial fragment. A mortise is next cut into the tibia and the fibula is inserted into this groove. The reflected periosteum of the tibia and fibula are then sutured together to maintain close apposition.

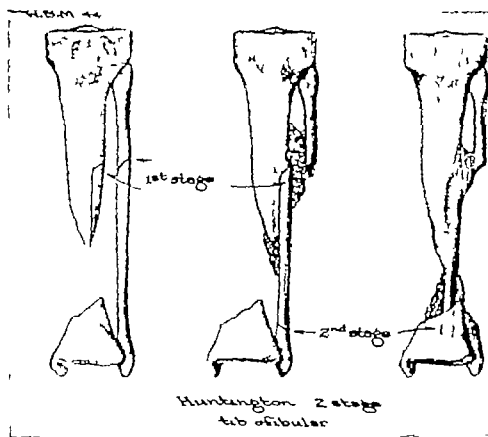

Fig. 514.—Transplantation of fibula to replace defect of tibia (technic Huntington). A, Defect of tibia. B, Upper end of fibula grafted to proximal fragment of tibia. C, After solid union proximally distal end of fibula transplanted. (From Moore, J. R. *J. Bone & Joint Surg.* 36: 455, 1944.)

After Treatment.—(See p. 717)

Second Stage—An anterolateral incision is made over the upper end of the lower fragment of the tibia and by careful dissection, the lower end of the fibula is exposed through the same incision. With a chisel, the fibula is split horizontally a distance of four inches, separation of the periosteum from either half of the bone being avoided. At the lower end, the inner half of the bone is cut transversely at the level of the upper part of the remaining lower tibial epiphysis and the outer half divided at the proximal end of the cut. A depression is then formed in the tibial fragment and the inner half of the

fibula transplanted into this cup. The outer half of the lower fragment of the fibula is held in place by the periosteum, thus the fibula continues to perform its function in relation to the ankle joint.

After Treatment.—Immobilization is maintained for a period of four months. At that time union should be sufficiently solid to permit resumption of unrestrained active use of the extremity.

Since the distal portion of the extremity tends to rotate inward, varus deformity is frequently associated with defects of the tibia. This levers the upper tibio-fibular joint apart, causing subluxation and marked prominence of the head of the fibula. Correction of this deformity suggested the following procedure to Campbell in 1919.

Technic (Campbell)—An incision three inches in length is made over the lateral aspect of the fibula. After identification and retraction of the peroneal nerve the head of the fibula is freed by severance of its ligamentous and capsular attachments, and all cartilage and soft tissues are removed. A cavity is then created on the external condyle of the tibia for reception of the denuded head of the fibula. By traction and angulation, the fibula is reduced within this cavity under tension, to insure maintenance of its position. The periosteum of the fibula and tibia are then sutured together. At the same operation or at a later date a massive inlay or onlay graft is employed to bridge the defect between the fragments. (We would now employ a homogenous dual onlay graft from a relative or from the bone bank.)

By this procedure the normal contour of the leg is restored and the defect of the tibia repaired without interrupting the continuity of the fibula. If the defect is large or the tibial fragments sclerosed however the Huntington technic is preferable.

DIFFICULT NONUNIONS OR DEFECTS OF THE FEMUR

In the first edition, Campbell made the following statement regarding the femur: 'The technic is dependent entirely upon the size of the defect. If this is less than two and one-half inches in length, the fragments should be approximated and an onlay bone graft operation carried out. Although two and one-half inches' shortening is sufficient to produce material disability the prospect of success by this method is far better than by an attempt to preserve the length and bridge the defect with a graft.' With improved techniques of grafting and internal fixation we feel that under ordinary circumstances, not more than one and one-half to two inches of shortening is permissible. If more than this amount is present, procedures for bridging of defects are applicable. For partial defects the dual onlay bone graft is utilized. For bridging of complete defects, the massive hemicylindrical sliding graft is preferred (p. 711).

DIFFICULT NONUNIONS OR DEFECTS OF THE HUMERUS

Defects of the shaft of the humerus are more easily repaired, as a rule than those of any other long bone. Since a considerable amount of shortening is commensurate with function, treatment may usually be carried out by the onlay bone-graft technic, the ends of the bones being brought into contact. Should preservation of the length of the humerus be desired the defect may be bridged by a dual onlay bone graft (p. 625).

OPERATIVE ORTHOPEDICS



C



B



A

Fig. 818.—A. Defect of femur with conical-shaped and eradicated weight-bearing too early. B. Defect of femur with dual graft. C. Defect of femur with dual graft.

and by application of a dual graft. B. Fracture non-union took place. C. Three years after.

DELAYED UNION AND NON-UNION OF FRACTURES



Fig. 518—4. Defect of upper third of humerus following compound infected fracture with sequestration. Inset shows appearance six weeks after application of dual grafts. In At three months, there is beginning sequestration of medial graft, secondary to infection. C Despite loss of one graft, defect is satisfactorily bridged at seven-month months.

The dual onlay bone graft is also applicable to defects of the upper third of the humerus wherein the short proximal fragment is extremely osteoporotic (Fig 516). The technic for this region is essentially the same as that used for ununited Colles' fractures (p 727).

Defects of the metaphyseal portion of the humerus, if less than two inches in length, are best overcome by apposition of the condyles to the shaft and bridging of the fracture by a cortical graft extending from the shaft of the humerus onto the posterior aspect of the external condyle. If the defect is too large to permit apposition of the fragments, a whole fibular transplant is utilized in much



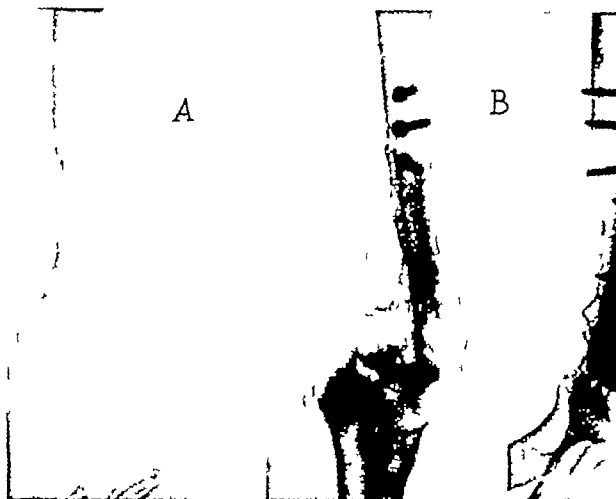

FIG. 517.—A. Large defect in metaphyseal portion of humerus, following compound fracture with sequestration of a large segment of bone. B. Twenty months after bridging of defect by a whole fibular transplant. Cancellous bone utilized to bridge expanded portion of metaphysis and shaft.

the same manner as for the forearm bone defects. The distal end of the graft is applied to the condyle with the longest metaphyseal portion though preferably the external condyle. The distal fragment must be sufficiently large to allow engagement by two screws. A generous amount of iliac bone is utilized to restore the normal metaphyseal expansion. This operation is carried out through a Campbell posterior approach (p 162). During the entire procedure the elbow must be maintained in a more or less constant position, until final immobilization is secured with a plaster cast and an abduction humerus splint.

DIFFICULT NONUNIONS OR DEFECTS OF THE RADIUS AND ULNA

Defects of the proximal third of the radius, or the distal two to three inches of the ulna are treated by excision of the small fragments. These segments of bone are not indispensable, and their removal is far simpler than procedures for restoration of the continuity of the bone. The treatment of ununited fractures of the proximal end of the ulna have been previously described (p. 694)

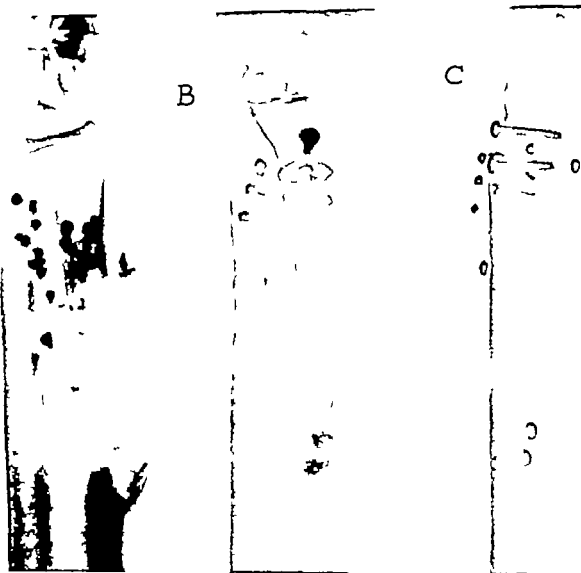

FIG. 818.—A Defect in radius secondary to shotgun wound. B Ten months after bridging of defect by whole fibular transplant. Distal end of ulna resected to compensate for disproportion in length.

Measures described for congenital absence of the radius (Ch. XXV) may be modified to apply to large defects of the distal two-thirds of the shaft. Hey Groves and Watson-Jones have reported an operation for such a lesion wherein the distal end of the ulna was transferred into the remains of the distal fragment of the radius. The ulna should be sufficiently short to allow correction of the radial deviation of the hand. This procedure of course limits pronation and supination but both appearance and function are materially improved (See also 'Resection of the Distal End of the Radius With Repair by Fibular Graft,' Ch. XIX.)

Defect in Both Bones—Usually length may be equalized or aviable bone may be eradicated by resection of the fragment ends well within a permissible limit of shortening. Under these circumstances, single or dual onlay bone grafts are adequate. If excessive shortening would be produced by this procedure, each bone must be attacked separately. Following a previous infection in one or the other, the uninfected bone should be operated upon first and the reconstruction carried out as a two-stage procedure. Whole fibular transplants (p 705) may be employed.

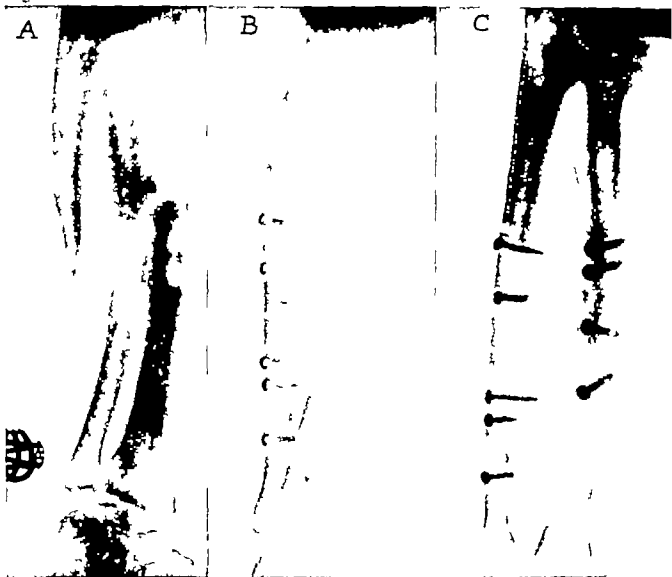

Fig. 519.—A. Old compound fracture with defect of ulna and nonunion of radius. Forearm to obtain union elsewhere, exacerbation of infection with each operation. Forearm grafted in two stages. B. After bridging of defect in ulna. C. After onlay graft to radius.

Defect in One Without Shortening or Malalignment of the Other—A defect from a previous loss of bone, or from resection of eburnated bone cannot be closed because of the splinting of the normal bone. Only under rare circumstances should the continuity of the normal bone be jeopardized by osteotomy in order to permit apposition of the affected bone fragments. Rather than shorten the normal bone and subject the latter to the danger of nonunion, large

Fig. 520—Defect in ulna with overlapping of radius.

Fig. 521—Same as Fig. 520. Overlapping segment of radius resected and used to fill defect in ulna. Single onlay bone graft holds free segment of radius between fragments of ulna.

defects should be spanned by fibular grafts (Fig 518) Shorter defects may be spanned by dual onlay grafts.

Defect in One With Overlapping or Malunion of the Other—The maximum length which may be restored to the forearm by reasonable traction is determined. The fragments of the overlapping bone are cut to permit end-to-end apposition and the excess portion is used to fill the defect in the opposite bone. The section of the overlapping bone must be carefully cut so as to insure a proper fit into the gap in the opposite one after the ends of the latter have



Fig. 522.—Failure elsewhere to obtain union by use of metal plate. Attempt to compensate for defect in ulna by resection of head of radius.

been resected and squared to receive the transplant. Thereafter single onlay cortical grafts are applied to both bones. Obviously the carpentry of this procedure must be exact for accurate fit and alignment of all of the parts involved. The fact that three fracture sites, rather than the usual two, remain to unite is a disadvantage. On the other hand, undue shortening of the forearm would produce relaxation of the soft parts, thus preventing satisfactory action of the forearm muscles. Following the above procedure the transplant would certainly fare badly in the presence of an exacerbation of infection or a

postoperative infection and is justifiable only if the soft tissue investment and the physiologic status of the fragments is most favorable

In the presence of a disabling malunion of one bone associated with a defect of the other the malunited bone may be justifiably divided the ends resected, and a bone graft applied. If shortening is not excessive sufficient bone may be removed to permit approximation of the defect in the opposite bone otherwise the technic may be carried out as described above, or the defect may be bridged by a whole fibular graft



Fig. 521.—Same as Fig. 522. Resected segment of radius used to span gap in ulna. Onlay bone graft spans the two fractures and holds whole bone transplant in proper position. Beginning union at nine weeks.

UNUNITED COLLES FRACTURE

If the distal fragment is fairly well preserved the technic for malunited Colles fractures (p 578) may be applicable. As a rule the distal fragment is short and osteoporotic, in this event the dual onlay bone graft is particularly advantageous. The procedure is carried out as follows: Through an appropriate dorsal incision, the distal end of the shaft of the radius, the fracture site and the distal fragment are exposed. Fibrous tissue is removed from the ends of the fragments, and the ends are freshened. In this process, meticulous care must be exercised else the distal fragment may be crushed, this fragment is too fragile to permit scarification or flattening of its thin, cortical walls to a

material degree. Dual, thin, cortical grafts are applied on each side of the distal fragment, and are transfixed to the fragment by one screw. If the fragment is too small to allow the insertion of even one screw, the clamp-like action of the dual grafts provides adequate fixation. The distal screw should not be tightened until it crushes the fragment. The proximal ends of the graft are then transfixed to the proximal fragment by two additional screws. Any intervening space between the distal and proximal fragments and the dual graft is filled with cancellous bone (Fig 450).

The after treatment is carried out as for Colles' fracture, though immobilization is continued for at least six to eight weeks.

DEFECTS OF THE METACARPAL BONES

Morris utilizes a mortise and tenon type of graft from the tibia to fill defects between the head and base of a metacarpal bone.

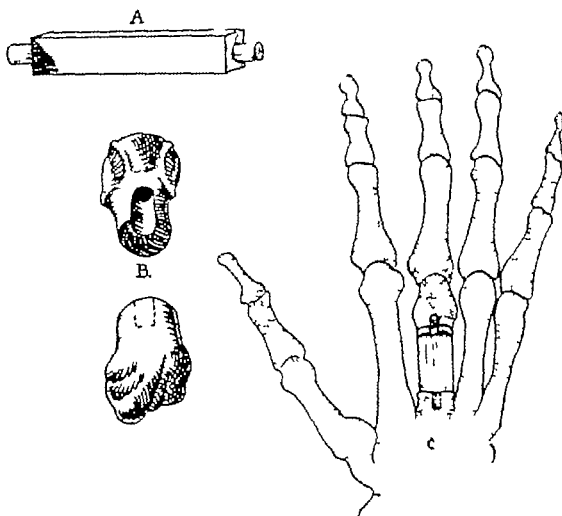

Fig 324.—Morris technic of spanning defect in metacarpal bone with tibial graft. Tenons cut in ends of graft to fit into mortise in distal and proximal metacarpal fragments. (From Morris, H. D. *Surgery* 29: 244 1946.)

Technic (Morris)—The involved metacarpal bone is exposed by a dorso-longitudinal incision and the scar tissue is excised from about the fragments. The fractured surfaces of the proximal and distal fragments are then resected

to form a transverse surface. The medullary canal of each is reamed with a drill and a curette for a distance of approximately 1.5 cm. Traction is exerted on the digit at the distal end of the ray, and the proper length of the tibial graft is determined. This graft is of sufficient length to bridge the defect and to present a tenon 1.5 cm. in length on each end. The tenon ends of the graft when rounded should be approximately the same diameter as the cavity created in the fragments of the metacarpal bone. Rather than exert excessive traction for the placement of the tenons in the mortises, a slot is cut on the dorsal aspect of the distal fragment. The proximal end of the graft is inserted into the medullary canal of the proximal fragment and the distal end of the graft is inlaid in the slot of the distal fragment. The graft is held in the slotted distal fragment by means of a stainless steel wire suture.

After Treatment.—See p. 599



Fig. 525.—Defect of mandible. A. Repair by tibia graft from tibia.

DEFECTS OF THE MANDIBLE

The repair of residual defects from sequestration of large segments of the mandible is exceedingly difficult. Because of the preponderance of avascular scar tissue and, frequently, recurrence of a dormant infection, even the most skillfully executed bone-grafting technic may be followed by sequestration or absorption of the graft and a consequent return to the former status. Large defects of the ramus and angle or body of the mandible are bridged by rib

grafts (see Congenital Anomalies of the Mandible, Ch. XXV) or curved grafts removed from the wing of the ilium. Smaller defects are treated by bone grafts, as described for nonunion of the mandible (p 684)

References

- Abbott, L. C.: The Use of Iliac Bone in the Treatment of Ununited Fractures, *Am. Acad. Orthop. Surgeons, Lect., Reconstruction Surgery of the Extremities*, Ann Arbor Mich., 1944 J W Edwards.
- Adams, J. D., and Leonard R. D. Fracture of the Carpal Scaphoid: New Method of Treatment, With a Report of One Case, *New England J Med.* 198 401 1928.
- Albee, Fred H. Bone-Graft Surgery Philadelphia, 1915 W B Saunders Co.
- Treatment of Ununited Fracture of the Neck of the Femur *Surg. Gynec. Obst.* 46 810 1929.
- Principles of the Treatment of Non Union of Fracture, *Surg. Gynec. Obst.* 51 289 1930.
- The Various Uses of the Bone Graft, *Proc. Roy Soc. Med.* 23 855 1930.
- The Fundamental Principles Involved in the Use of the Bone Graft in Surgery *Am. J M Sc.* 149 313 1915.
- Injuries and Diseases of the Hip, New York, 1937 Paul B. Hoeber Inc.
- Andrews, E. W. Multiple Drilling of Fractures An Old Fashioned Operation Revised, *Surg. Clin. Chicago* 3 248, 1919.
- Armstrong, J. R. Bone-Grafting in the Treatment of Fractures Baltimore 1943 The Williams & Wilkins Co.
- Barnard L., and Stubbins, S. G. Styloidectomy of the Radius in the Surgical Treatment of Non Union of the Carpal Navicular A Preliminary Report, *J Bone & Joint Surg.* 30-A: 98 1948.
- Bassom, W. C., Breck, L. W. and Herz, J. R. Dual Grafts for Non Union of the Clavicle *South. M. J.* 40 898 1947.
- Beck A. Zur Behandlung der verworrenen Konsolidation bei Unterschenkelbruechen, *Zentralbl. f. Chir.* 56 2090 1899.
- Bennett, G. E. Fractures of the Humerus With Particular Reference to Nonunion and Its Treatment, *Ann Surg.* 103 904, 1936.
- Blahop, W. A., Jr., Stauffer R. C. and Swenson, A. L.: Bone Grafts. An End Result Study of the Healing Time, *J Bone & Joint Surg* 29 901 1947.
- Blount, W. P. Blade-Plate Internal Fixation for High Femoral Osteotomies *J Bone & Joint Surg.* 25 319 1943.
- Blumenfeld I. Pseudarthrosis of the Long Bones, *J Bone & Joint Surg* 29 97, 1947.
- Boyd H. B. The Bridging of Bone Defects, *Am. Acad. Orthop. Surgeons, Lect., Reconstruction Surgery of the Extremities*, Ann Arbor Mich., 1944, J W Edwards.
- Boyd H. B. The Treatment of Ununited Fractures, *M. News* 215 116 1945.
- Boyd H. B., and George I. L. Complications of Fractures of the Neck of the Femur *J Bone & Joint Surg* 29 635, 1943.
- Boyd H. B. and George, I. L. 13 1947.
- Brackett E. G. Fractures of the Neck of the Femur J to Trochanter Boston M & S. J 192 1118 1923.
- Reconstruction Operations for Old Ununited Fractures of the Neck of the Femur *J Bone & Joint Surg* 20 93 1938.
- Brackett, E. G.: Reconstruction Operations for Old Ununited Fractures of the Neck of the Femur *J Bone & Joint Surg* 20 93 1938.
- Brackett, E. G., and New M. S.: Treatment of Old Ununited Fracture of the Neck of the Femur by Transplantation of the Head of the Femur to the Trochanter Boston Med. & Surg J 177 851, 1917.
- Brown, J. R.: Surface Repair of Compound Injuries, *J Bone & Joint Surg* 28 448, 1946.
- Buchanan, J. J.: A New Method of Bone Transplantation for Ununited Fractures, *Internat. J Surg* 25 309 1912.
- Burnett, J. H.: Fractures of the (Navicular) Carpal Scaphoid, *New England J Med.* 211: 56 1934.
- Further Observations on Treatment of Fracture of the Carpal Scaphoid (Navicular) *J Bone & Joint Surg* 19 1069 1937.
- Calladwell, G. A. Repair of Bony Defects Associated with Osteomyelitis, *Ann Surg.* 123 698, 1946.
- Callahan, J. J. Cabbins, W. R., Senderf, C. S., and Hamilton, E. Revascularization of the Carpal Bones, *Radiology* 44 171, 1945.
- Campbell, W. C. The Autogenous Bone Graft, *J Bone & Joint Surg* 21 694 1939.
- Fractures of the Neck of the Femur *Ann. Surg* 70 600 1910.

- The Fate of the Bone Graft: A Clinical Study, South. M J 12 540, 1919
- Transference of the Fibula as an Adjunct to Free Bone Graft in the Tibial Deficiency J Orthop. Surg 1 62, 1919
- Ununited Fractures of the Neck of the Femur South. M J 13 54, 1920
- The Onlay Graft in the Treatment of Ununited Fractures of the Long Bones South M J 20 10, 1927
- The Treatment of Ununited Fractures Am. J Surg 37 1, 1923
- Ununited Fractures, Arch. Surg 24 990 1932.
- Ununited Fractures of the Shaft of the Humerus Ann. Surg 105 135 192
- Ununited Fracture of the Neck of the Femur Surgery 1: 499 1931
- Onlay Bone Graft for Ununited Fractures Arch Surg 38: 313, 1929
- Ununited Fractures of the Neck of the Femur Surg Gynec Ol 89: 997 1939
- Campbell W C., and Boyd, H B.: Fixation of Onlay Bone Grafts by Means of Vitallium Screws in the Treatment of Ununited Fractures Am J Surg 51 48 1941
- Campbell, W C., and Smith Hugh Treatment of Ununited Fractures of the Neck of the Femur Southwestern Med 25 70 1941
- Carrell, W R. Transplantation of the Fibula in the Same Leg, J Bone & Joint Surg 20 62, 1938.
- Carter Ralph M.: A New Treatment for Delayed Union or Nonunion in Fractures, J Bone & Joint Surg. 18 925 1934
- Cave E. F.: The Carpus with Reference to the Fractured Navicular Bone, Arch. Surg 40 54 1910.
- Cober M. C., and White R. K. An Operation for Non Union of Fractures of the Carpal Navicular J Bone & Joint Surg 28 37 1946.
- Cole P P.: Ununited Fractures of the Mandible Their Incidence Curation, and Treatment Brit. J Surg 6 57 1919
- Coleman, H. M., Bateman, J E., Dale, G M., and Starr, D E. Cancellous Bone Grafts for Infected Bone Defects Single Stage Procedure Surg., Gynec. & Obst. 83 392 1916.
- Colonna, Paul C.: A New Type of Reconstruction Operation for Old Ununited Fracture of the Neck of the Femur J Bone & Joint Surg 17 110 1933
- Compere, E. L., and Wallace G. Etiology of Aseptic Necrosis of the Head of the Femur After Transcervical Fracture, J Bone & Joint Surg 24 831 1942.
- Converse, J. M.: Plastic Repair of the Extremities by Non Tubulated Pedicle Skin Flaps, J Bone & Joint Surg 30 1 103, 1948
- Dickson, F D.: Influence of Infection Past or Present on the Selection of Cases Am. Acad. Orthop. Surgeons, Lect., Reconstruction Surgery of the Extremities, Ann Arbor Michigan, 1944 J W Edwards.
- Dickson, J A. The High Geometric Osteotomy with Rotation and Bone Graft, for Ununited Fractures of the Neck of the Femur A Preliminary Report, J Bone & Joint Surg 29 1003 1947
- Dickson, J A. Treatment of Ununited Fractures of the Neck of the Femur by Means of Bone Graft and Smith Petersen Nail, S Clin. North America 19 123, 1939
- Dickson, J A.: Personal communication, 1948
- Elkenbary C. F. Transplantation of the Entire Fibula to Replace the Tibia Northwest Med. 27 254 1928.
- Eltorre M. Risultati a distanza della cura delle fratture recenti del collo femorale con la osteotomia sottotrocanterica, Troisième Congrès Internat. de Chir. Orthop., 1936, p. 571.
- Flanagan, J J., and Burem, H. S.: Reconstruction of Defects of the Tibia and Femur with Apposing Massive Grafts from the Affected Bone J Bone & Joint Surg 29 58, 1947
- Gaenslen, F J. The Schanz Subtrochanteric Osteotomy for Irreducible Dislocation of the Hip J Bone & Joint Surg 17 76 1935
- Galland, Walter L.: Ununited Fractures of the Neck of the Femur Treatment by the Bl fixation Operation, Am. J Surg 30 410 1935
- Galle, W E., and Le Mesurier A. B. The Late Repair of Fractures of the Patella and of Rupture of the Ligamentum Patellae and Quadriceps Tendon J Bone & Joint Surg. 9 47 1927
- Ghormley R. K. Preparation of Patients for Bone Grafting in Cases of Nonunion, Am. Acad. Orthop. Surgeons, Lect., Reconstruction Surgery of the Extremities Ann Arbor Mich., 1944 J W Edwards.
- Ghormley R. K., and Lipscomb P R. The Use of Untubed Pedicle Grafts in the Repair of Deep Defects of the Foot and Ankle. Technique and Results, J Bone & Joint Surg. 28 483, 1944
- Gill, A. B. Arthrodesis for Ununited Fracture of the Neck of the Femur J Bone & Joint Surg 21 710 1939
- Gill, A. B. Arthrodesis of the Hip for Ununited Fractures, J Bone & Joint Surg 29 305 1947
- Gill, A. Bruce Treatment of Ununited Fracture of the Bones of the Forearm Surg Clin. North America 12 1535 1932.

- Harkins, H. N., and Phemister D. B.: Simplified Technique of Onlay Grafts, *J. A. M. A.* 109 1501 1937
- Henderson, M. S.: The Treatment of Ununited Fractures of the Tibia by the Transplantation of Bone. *Ann. Surg.* 69 486 1914.
- : Nonunion in Fractures: The Massive Bone Graft, *J. A. M. A.* 81: 463, 1923.
- Henderson M. S. Massive Bone Graft Applied for Nonunion of the Humerus, *Surg., Gynec. & Obst.* 46 597 1928.
- The Massive Bone Graft in Ununited Fractures, *J. A. M. A.* 107 1104 1936.
- Henderson, M. S. Present Day Treatment of Ununited Fractures of the Neck of the Femur. *Minnesota Med.* 23 539 1940
- Henderson M. S.: Bone Graft in Ununited Fractures, *J. Bone & Joint Surg.* 20 635 1938
- Henderson, M. S.: Ununited Fracture of the Neck of the Femur Treated by the Aid of a Bone Graft, *J. Bone & Joint Surg.* 22 97, 1940
- Henderson M. S. Treatment of Nonunion in Fractures. *Am. Acad. Orthop. Surgeons, Lect., Reconstruction Surgery of the Extremities* Ann Arbor Michigan, 1944 J. W. Edwards.
- Henderson, M. S. Treatment of Ununited Fractures of the Hip. *B. Clin. North American* 24 751, 1944
- Henderson, M. S., Noble, T. P., and Sandiford K. Ununited Fractures With Special Reference to the Chemistry of the Blood. *J. Bone & Joint Surg.* 8 607 1926.
- Hermann, O. J.: The McMurray Osteotomy for Nonunited Hip Fractures, *New England J. Med.* 232 186, 1945
- Hermann, O. J.: Reconstructions in Nonunited Femoral Neck Fractures, *Surg., Gynec. & Obst.* 70 403 1940
- Hermann, O. J. Ununited Hip Fractures, *New England J. Med.* 226 601 1942.
- Hoglund Emil J. New Method of Applying Autogenous Intramedullary Bone Transplants and of Making Autogenous Bone Screws, *Surg. Gynec. Obst.* 34 243 1917
- Huntington T. W. Case of Bone Transference. *Ann. Surg.* 41 240 1903
- Innis, J. C., and Ghormley R. K. Brackett Operation for Ununited Fracture of the Neck of the Femur. *Bull. Hosp. Joint Dis.* 9 143 1941
- Jahes, S. A., and Mints, B. J. Transverse Osteotomy in Ununited Fracture of the Neck of the Femur. *J. Bone & Joint Surg.* 14 259 1932.
- Jones, Ellis Trochanteric Transplantation in the Treatment of Fractures of the Femoral Neck. *J. Bone & Joint Surg.* 16 259 1934.
- Kelly R. P., Rosati, L. M., and Murray R. A. Traumatic Osteomyelitis; The Use of Skin Grafts. *Technic and Results*, *Ann. Surg.* 122 1 1943
- Kelly R. P., Rosati, L. M., and Murray, R. A. Traumatic Osteomyelitis. The Use of Skin Grafts, *Subsequent Treatment*. *Ann. Surg.* 123 698, 1946
- Key J. Albert Treatment of Nonunion of Fractures, *Surgery* 1 730 1937
- Knight, M. P. and Wood, G. O. Surgical Obliteration of Bone Cavities Following Traumatic Osteomyelitis, *J. Bone & Joint Surg.* 27 54~ 1945
- Krida, A. The Whitman Reconstruction Operation for Complications of Fracture of the Neck of the Femur. *J. Bone & Joint Surg.* 29 310 1947
- Leadbetter G. W. Cervical Axial Osteotomy of the Femur. A Preliminary Report. *J. Bone & Joint Surg.* 28 713, 1944
- Littler J. W. Metacarpal Reconstruction, *J. Bone & Joint Surg.* 29 713, 1947
- Lorenz, Adolf: Ueber die Behandlung der irrepariblen angeborenen Hüftluxationen und murenden) Wien. klin. Wchnschr. 32 997 1919
- Magnusson, P. B. Reconstruction Operation for Pseudoarthrosis (Bifurcation des osseus) of the Femur. *J. Iowa M. Soc.* 28 620 1938.
- Magnusson, P. B. The Repair of Ununited Fracture of the Neck of the Femur. *J. A. M. A.* 98 1791 1932.
- Magnusson, P. B. Report of 59 Consecutive Cases of Ununited Fracture of the Neck of the Femur. *J. Bone & Joint Surg.* 7 763 1940
- Matti Hermann Technique and Results of My Operation for Pseudoarthrosis, *Zentralbl. f. Chir.* 63 1442 1930. *J. Bone & Joint Surg.* 19 870 1937
- McKeever F. M., and Duck, R. M. Fracture of the Olecranon Process of the Ulna, Treatment by Excision of Fragment and Repair of Triceps Tendon, *J. A. M. A.* 135 1, 1947
- McMurray T. P. Ununited Fractures of the Neck of the Femur. *J. Bone & Joint Surg.* 18 310 1936.
- Fracture of the Neck of the Femur Treated by Oblique Osteotomy. *Brit. M. J.* 1 330 1938
- Miller O. L. Massive Bone Graft. Report of Cases, *South. M. J.* 25 211, 1932.
- Miller R. C., and Phalen, G. S. The Repair of Defects of the Radius with Fibular Bone Grafts, *J. Bone & Joint Surg.* 29 629 1947
- Moore, J. R. Bridging of Bone Defects in Compound Wounds, *J. Bone & Joint Surg.* 26 456 1944.

- orris, H. D.: Tendon and Mortise Grafts for Bridging Metacarpal Defects Due to Gunshot Wounds *Surgery* 20 351 1916.
- urray C. R.: Delayed and Nonunion in Fractures in the Adult, *Ann. Surg.* 93 961, 1931.
- urray Gordon: Bone-Graft for Non Union of the Carpal Scaphoid, *Brit. J. Surg.* 22 63, 1934.
- : Bone Graft for Non Union of the Carpal Scaphoid *Surg. Gynec. & Obst.* 60 510 1935.
- urray, G.: End Result for Bone-Grafting for Non Union of the Carpal Navicular, *J. Bone & Joint Surg.* 23 749, 1910.
- utter J. A.: On Delayed Union and Non Union of Fractures, *J. Bone & Joint Surg.* 20 104 1922.
- rell, Brant: Surgical Bone Grafting With "Os Parum," "Os Novum," and "Boned Bone" *J. Bone & Joint Surg.* 19: 877 1937.
- iamond-Clarke H.: Fractures of the Carpal Scaphoid, Paper Read Before The American Academy of Orthopedic Surgeons, 1918.
- hemister D. B.: Treatment of Ununited Fractures by Onlay Bone Grafts Without Screw or Tie Fixation and Without Breaking Down of the Fibrous Union, *J. Bone & Joint Surg.* 29 940 1917.
- hemister, D. B.: Splint Grafts in the Treatment of Delayed and Non Union of Fractures *Surg. Gynec. Obst.* 53 370 1931.
- utti V.: L'osteotomie intertrochantérienne dans le traitement des pseudarthroses du col du femur *Presse méd.* 45 1811 1933.
- leich, R. S.: Ununited Fracture of the Neck of the Femur Treated by High Oblique Osteotomy *J. Bone & Joint Surg.* 23 141 1941.
- iedel, Gustav: Halteleuchplatte für Schanz'sche Schrauben *Zentralbl. f. Chir.* 57 84 1930.
- ovle N. D.: The Treatment of Ununited Fractures, *M. J. Australia* 1 409 1934.
- owe, M. L., and Ghormley R. K.: Brackett Operations for Ununited Fractures of the Neck of the Femur *J. Bone & Joint Surg.* 26 240 1944.
- erson, Edwin W.: The Treatment of Ununited Fractures, *Milwaukee Proc. Inter-State Post-Grad. Med. Assem.* N. A., 1931 p. 413.
- : Ununited Fractures, *South. M. J.* 29 612, 1936.
- antos, J. V.: Changes in the Head of the Femur After Complete Intracapsular Fracture of the Neck, *Arch. Surg.* 21 470, 1930.
- aglietti, Oscar: Il perone in posto della tibia. Boll. e mem. Soc. Emiliano-Romagnola di Chir. 2 No. 2, 1936.
- chanz, A.: Ueber die nach Schenkelhalsbrüchen zurückbleibenden Gehstörungen, *Deutsche med. Wchnschr.* 51 730 1925.
- chmek, Fritz: Die Behandlung der versorgten Callusbildung des Os naviculare manus mit der Bock'schen Borung *Zentralbl. f. Chir.*, 57 2600 1930.
- : Die Verletzungen der Handwurzel, *Ergebn. d. Chir. u. Orthop.* 23 1 1930.
- chumm, Herman C.: The Schanz Osteotomy for Fractures of the Neck of the Femur *J. Bone & Joint Surg.* 19 935 1937.
- ever J. W.: Nonunion in Fracture of the Shaft of the Humerus *J. A. M. A.* 104 332, 1935.
- Raw D. T., and Payne R. L.: Repair of Surface Defects of the Upper Extremity *Ann. Surg.* 123 705, 1940.
- herman, M. S., and Phemister D. B.: The Pathology of Ununited Fractures of the Neck of the Femur *J. Bone & Joint Surg.* 29 19 1947.
- Smith Petersen, M. N., Larson, C. B., Aufrant, O. E. and Law W. A.: Complications of Old Fractures of the Neck of the Femur Results of Treatment by Vitallium Mould Arthroplasty *J. Bone & Joint Surg.* 29 41, 1947.
- oto-Hall, Ralph: Recent Fractures of the Carpal Scaphoid *J. A. M. A.* 129 325 1945.
- oto-Hall, Ralph: Personal communication 1948.
- oto-Hall, R., and Haldeman, K. O.: The Conservative and Operative Treatment of Fractures of the Carpal Scaphoid (Navicular) *J. Bone & Joint Surg.* 23 841 1941.
- oto-Hall, Ralph, and Haldeman, K. O.: Treatment of Fractures of the Carpal Scaphoid *J. Bone & Joint Surg.* 18 822, 1934.
- Speed, K.: Subtrochanteric Osteotomy for Ununited Fractures of the Neck of the Femur *Ann. Surg.* 124 576, 1940.
- Speed, J. S.: Reconstruction Operation on the Hip *J. A. M. A.* 87: 1631 1926.
- : Bone Grafts in Ununited Fractures, *South. M. J.* 23: 19 1930.
- Speed J. S., and Smith, Hugh: Trochanteric Osteotomy for Ununited Fractures of the Neck of the Femur *South. M. J.* 34 793, 1941.
- Speed Kellogg: Fractures of the Carpus, *J. Bone & Joint Surg.* 17 935, 1935.
- : Blood Serum Calcium in Relation to the Healing of Fractures, *J. Bone & Joint Surg.* 13 58, 1931.
- Steindler A.: Fracture Disabilities of the Wrist, *Surg. Gynec. Obst.* 53 487 1934.
- Stone, J. S.: Partial Loss of the Tibia Replaced by Transfer of Fibula, *Ann. Surg.* 46 628, 1907.
- Stock W. G., and Hinchey J. J.: Experimentally Increased Blood Supply to the Head and Neck of the Femur, *Surg., Gynec. & Obst.* 78: 160 1944.

- Thibodeau, A. The Bridging of Defects by Autogenous Grafts and Bone Chips, *Am. Acad. Orthop. Surgeons, Lect., Reconstruction Surgery of the Extremities*, Ann Arbor Michigan, 1944 J W Edwards.
- Thornton, Lawson: Old Dislocations of Os Magnum—Open Reduction and Stabilization, *South M. J.* 17 430 1924.
- Wagner J Huber Personal communication.
- Watson-Jones, R. Reconstruction of the Forearm After Loss of the Radius, *Brit. J. Surg.* 22 23, 1934-35
- West, W K. Choice of Bone Grafts in Fracture Surgery, *South. M. J.* 30: 655 1937
- Whitman, Armitage End Results of Reconstruction Operation for Ununited Fracture of Neck of the Femur *J. A. M. A.* 77 818, 1921
- Whitman, Royal Reconstruction Operation for Ununited Fracture of the Neck of the Femur, *Surg. Gynec. Obst.* 32 479 1921
- : Operative Treatment of Ununited Fracture of the Neck of the Femur *Surg. Gynec. Obst.* 50 883, 1930
- Wilson, P D Trochanteric Arthroplasty in the Treatment of Ununited Fractures of the Neck of the Femur *J. Bone & Joint Surg.* 29 313, 1947

CHAPTER VI

PERIPHERAL NERVE INJURIES

By

FRANCIS MURPHY, M D

During World War I, injuries of the peripheral nerves for a time received wide attention. Following the war, however interest in the subject was quickly lost and critical follow up studies largely were abandoned. Consequently, little information was gained and, until World War II, peripheral nerve surgery was generally neglected and of poor quality. The vast number of peripheral nerve injuries sustained by military personnel during World War II however, renewed interest in this field. A wealth of material has been accumulated, and analyses of these cases may provide answers to some fundamental problems among them the following: (1) What may one reasonably expect as to return of motor sensory, and autonomic function after suture of each major peripheral nerve? (2) What is the effect of associated vascular bony and soft tissue damage? (3) What is the effect of extensive mobilization with or without transplantation of a nerve? (4) How long may neurotomy be delayed? (5) What is the effect of nerve stretching before, at the time of and after suture? (6) What is the effect of tension on the suture line? (7) What is the best suture material? (8) What is the effect of tension sutures? (9) What is the effect of the use of cuffs?

Diagnosis of peripheral nerve injuries according to most textbooks is far too complicated for the understanding of any but the most experienced neurologist. Adherence to the time honored 'analysis of movement' as a method of determining paralysis of various muscles, and attempts to memorize various types of deformities, complete details of the sensory innervation of each nerve, and complicated electrical formulas have served not only to confuse, but also to discourage thoroughly the most enthusiastic student. Further far too little emphasis has been placed upon the technical details of the surgery and postoperative care. Most standard works afford little information regarding the details of nerve exposure exact methods of overcoming large gaps between nerve ends, postoperative immobilization and other practical problems.

In the subsequent section, the diagnosis and treatment of peripheral nerve injuries will be described as simply and practically as possible. This discussion is based largely upon observations of 3,276 major peripheral nerve injuries in 2,849 patients, casualties of World War II. The author acknowledges the assistance of Dr John W. Kirklin and other members of the neurosurgical service at O'Reilly General Hospital in the accumulation of this information.

For details of embryology microscopic anatomy physiology, and the regeneration of peripheral nerves, the reader is referred to other works. The majority of operations for irreparable nerve lesions is described in Chapter XXII. A few tendon transference procedures which are particularly applicable to peripheral nerve lesions will be described in this section.

Effects of Peripheral Nerve Injuries

Motor—When a peripheral nerve is severed at a given point, all motor function of the nerve below that point is abolished. All muscles supplied by branches of the nerve given off below the level of the lesion are paralyzed and rapidly atrophy. Fibrosis develops most rapidly in the smaller muscles, such as the intrinsic muscles of the hands and feet. The muscles affected are fairly constant. Anomalous innervation of various muscles, however particularly those in the hand, may confuse the most expert examiner. This cannot be determined by muscle examination alone, one must resort to stimulation of the nerve in situ, nerve block or actual exploration of the nerve to establish this fact.

Substitution and trick movements also present some difficulty. For example, opposition of the thumb can be accomplished by many patients, even though the nerve supply to the opponens pollicis is completely severed. Also the wrist may be partially extended in the presence of a complete radial nerve paralysis, by simple flexion of the fingers. Errors which result from trick movements may be avoided if one tests only those muscles whose tendons or bellies or both can be seen or palpated.

Sensory—Sensory loss generally follows a definite anatomic pattern though the factor of overlap from adjacent nerves may confuse the uninitiated. After severance of a peripheral nerve, only a small area of complete sensory loss is found. This represents the area supplied exclusively by the severed nerve and is called the autonomous zone, or isolated zone of supply of that nerve. There is a larger area, corresponding to the gross anatomic distribution of the nerve wherein sensitivity is reduced and can be determined by ordinary methods of examination; this is known as the intermediate zone. When the nerve is left intact and the adjacent nerves are blocked out, there is an area of sensibility which exceeds the gross anatomic distribution of the nerve; this is known as the maximal zone.

It has long been recognized that the intermediate zone becomes smaller as the time passes when actual regeneration is known to be possible. The cause of this is not known though Livingston believes it to be due to ingrowth of adjacent nerves. Needless to say, shrinkage of the intermediate zone suggests regeneration to the inexperienced surgeon and is responsible for as many delayed explorations as trick movements. One need only know the minimum autonomous zone of each nerve to avoid such errors.

Reflex—Complete severance of a peripheral nerve abolishes all reflex activity. This is true of severance of either the afferent or efferent arc. Frequently however reflex activity is abolished in partial nerve injuries when neither arc is completely interrupted and it is thus not a reliable guide to the severity of the injury.

Autonomic—Interruption of a peripheral nerve is followed by abolition of sweating in its field of distribution. The area affected usually corresponds to but may be slightly larger than the sensory deficit, and is easily outlined by either the starch iodine test or instruments for determining skin resistance (Richter dermatometer). If the injury is incomplete and especially if associated with causalgia, sweating may be excessive and may involve areas beyond the intermediate zone of the nerve.

ities of sensation should be tested and abnormalities mapped out, analgesia to pin prick in the autonomous zone is usually sufficient to indicate a complete sensory loss. If pain to pin prick is present in this zone it may be definitely stated that the nerve is not completely severed. Pain from deep pressure (for example, by squeezing the tip of the index finger) is often found when the nerve is completely severed and is therefore of little diagnostic value. It is significant only if no pain is elicited. The starch iodine test and measurement of the skin resistance are both satisfactory methods of determining loss or reduction in sweating. This area usually corresponds to the sensory loss. It is usually of confirmatory value only but may assume more importance in recognizing functional disturbances. Lesions of the nerve root proximal to the point of junction with sympathetic fibers will not show any disturbance of sweating.

The Tinel sign is the tingling in the area of distribution of the affected nerve, induced by gentle percussion over the nerve distal to the level of the injury. It may be indicative of regenerating nerve fibers which have not yet obtained their myelin sheath or evidence of incomplete division of the nerve. In general, however it may be said that if the Tinel sign is present, there are at least a few regenerating or intact nerve fibers below the level of the lesion. If the sign cannot be elicited within two months after the injury the lesion may be regarded as complete, provided, of course motor and sensory loss are complete. The sign is most useful in charting the progress of the regenerating axones. Percussion along the course of a nerve to the point of most pronounced tingling may also be of value in localizing the lesion in multiple wounds.

Electrical stimulation through the intact skin is often more confusing than helpful. Faradic stimulation is at times of little value because many normal, innervated muscles fail to respond to this current. On the other hand, if response to Faradic stimulation is still present after three weeks, the muscles which respond are usually capable of voluntary contraction and one may thus conclude that the lesion is not complete. Further if response to galvanic stimulation is fairly normal after three weeks, function will return spontaneously. Neither of these tests is reliable however since a completely severed nerve may respond in a manner which indicates only partial severance and a slightly injured nerve may respond not at all.

Direct stimulation of the nerves *in situ*, though still in the stage of investigation has proved satisfactory in the author's hands, in a small series of cases. This is accomplished by the simple procedure of introducing two ordinary hypodermic needles through the skin to a point near the nerve, and connecting these needles to two 1½ volt dry cell batteries with a polarity reversal switch. This test is of value only after Wallerian degeneration has progressed to the point where conductivity of the distal portion of the nerve has been abolished—usually two to four days after the injury.

General Considerations of Treatment

Indications for Operation.—If a peripheral nerve is known to be severed, neurorrhaphy is of course indicated. If the condition of the nerve is not known, and examination reveals a complete, physiologic lesion exploration is

likewise indicated. One is justified in delaying operation an appreciable length of time, only if progressive improvement in both sensation and power is manifested.

Time of Operation—It has been the time-honored policy to advise primary suture when possible. This is logical when one considers what happens, not only to the distal end of the nerve but to the motor end plates, sensory nerve endings, muscles, joints, and other tissues of the denervated extremity. It has never been proved however that such a lesion is a *surgical emergency* and that delay of two or three weeks compromises an optimum result. In fact it is probable that, if one has a choice a delay of two or three weeks is advisable, with the possible exception of those lesions which are produced by clean cuts with a knife. In regard to war wounds, Seddon has stated "The delayed operation converts the suture from a procedure carried out under restriction into one in which the surgeon is free to do as he wishes. At Oxford (England) all the primary sutures compare unfavorably with early secondary suture and if I had the misfortune to suffer a nerve injury myself I would prefer the secondary operation." There are two reasons for this. First immediately after the injury other than by a knife or other very sharp instruments, one cannot determine the extent of damage to the nerve proximal and distal to the site of the injury. Thus, it is not possible to determine the amount of the nerve ends which must be sacrificed. Second, the Schwann cells which grow out from the distal ends to meet the regenerating axones from the proximal ends do not attain maximum activity for some time. In addition as Spurling and Woodhall have pointed out, (1) primary suture at the time of débridement is not feasible by any technical standards, nor is it compatible with the surgical principles of preservation of life or extremity (2) mobilization and transplantation procedures essential for overcoming nerve gaps and obviating suture line tension are surgically unsound because of danger of infection and (3) the epineurium of a freshly divided nerve is thin and friable and lacks the tensile strength to hold sutures.

Regardless of one's opinion concerning the advisability of primary or secondary suture, one thing must be made clear. Delay of operation in expectation of possible spontaneous regeneration is inexcusable. There are few exceptions to this rule. Only if the patient's life or limb is seriously endangered should the operation be postponed. A fractured bone is not a contraindication to operation. In fact, operation before the fracture is united is definitely advantageous for two reasons (1) If bone shortening is necessary resection of an ununited or partially united fracture is a much less formidable procedure than resection of a fully united bone. (2) Restriction of joint motion is minimal if the nerve is repaired soon after the injury whereas later motion will be materially limited, perhaps preventing flexion of the joint to a degree necessary to overcome gaps between the nerve ends.

In a series of 957 neurorrhaphies of major peripheral nerves, Kirklin and Murphey have found that other factors being equal, function is better when secondary suture is not too long delayed. Reasonably satisfactory motor function may be obtained, however after suture is delayed as long as six months, and an interval of nine months is not an insurmountable barrier to good function. In a few cases, some degree of motor function returned after a delay of fifteen months. It was observed that the interval between the severance of the

nerve and the suture had more bearing upon sensory return. Although sensory return is never perfect, discriminative sensation returned in a considerable number of nerves sutured within three months, but returned with rapidly decreasing frequency after this period and rarely after nine months. Sensory return in the median and ulnar nerves was fair but disappointing in the sciatic, peroneal, and posterior tibial nerves. Thus, it is apparent that early suture is even more essential in nerves with large or important sensory components, such as the median nerve and the tibial component of the sciatic, than those with a large motor function, such as the radial.

Instruments and Equipment.—Operation on peripheral nerves should never be undertaken without some type of stimulator such as a simple inductorium with an output of 0 to 5 volts. It is indispensable in the investigation of partially severed nerves, neuromas in continuity and in locating and thus enabling one to preserve branches given off above or at the lesion which are still functioning but are encased in scar tissue. Instruments for handling and dissecting delicate tissues are always essential. Suction apparatus and an electrosurgical unit facilitate the procedure. Gel foam and thrombin are useful for controlling the bleeding from the cut ends of the nerve. Fine waxed silk (6-0) or tantalum (003) on small atraumatic needles are probably equally satisfactory for suture material. Although there is no doubt that silk causes more tissue reaction than tantalum the latter is much more difficult to use is practically invisible and cuts through tissue more readily than silk. These disadvantages probably balance each other. There is no reason to believe that tantalum interferes with the anastomosis. Tantalum however is opaque in the roentgenogram and thus permits one to determine postoperatively by repeated roentgenograms, whether the suture line is intact. If tantalum is not used in the anastomosis it is always wise to insert two tantalum marker sutures one in the epineurium of both the proximal and distal ends of the nerves.

Preparation and Draping.—Since the proper length of an incision can seldom be determined in advance, it is mandatory that the entire extremity be prepared (Chapter III). For operations on the upper extremity, the axilla, shoulder neck, and chest should be included in the field of preparation and for those on the lower extremity the buttocks and low back.

After preparation of the field, the proposed incision is marked on the extremity and cross hatched with a knife before the land marks are covered. The extremity is then encased in sterile stockinet. If it is desirable to watch the movements of the muscles in the hand when the nerve is stimulated, the hand should be encased in a large rubber glove instead of stockinet.

SURGICAL TECHNIC

In no type of surgery is the incision more important. Every incision should extend well above and below the lesion and, when possible, should follow the course of the nerve, though no incision should cross a joint at a right angle, and the flexor creases of the skin should be avoided. Curvilinear incisions are better than straight ones. Short incisions are, no doubt the cause of more futile nerve operations than any other single factor except the surgeon's in-

experience. As an example if necessary one should never hesitate to extend an incision from the axilla to the wrist in order to overcome a large defect in the ulnar or median nerve.

It is axiomatic that the injured nerve should be exposed first above and then below the lesion before approaching the site of the injury. The nerve should then be stimulated above and below the lesion and the response recorded. In the dissection of the nerve from scar tissue it should be repeatedly stimulated in order to locate any branches which might still be functioning. Before the nerve ends are mobilized, orientation sutures of black silk are placed in the epineurium of the proximal and distal ends so that neurorrhaphy if necessary may be accomplished without undue rotation of the ends.

Handling of the nerve during mobilization may be facilitated by the use of moist tapes or pieces of rubber tissue. The portion of the nerve not being operated upon at the moment should be covered with moist sponges.

If the nerve has not been completely severed or a neuroma in continuity is present it is often difficult to determine whether a neurolysis, partial neurorrhaphy or neurorrhaphy will afford the best prospect of a good result. The surgeon may need to use all the experience at his command to arrive at the correct solution. Stimulation above the injury for motor response below is a *sine qua non*. If a local anesthetic is used stimulation below the lesion will give some idea of whether a significant number of sensory fibers have escaped injury or regenerated. Examination of the site of injury may assist one in determining what course to pursue. The neuroma may be injected with saline, and if the solution passes up and down the nerve trunk with little difficulty, the neuroma should probably be left alone. This, however, can be misleading and unless the response to stimulation is positive, i.e., good motor or sensory response endoneural neurolysis is advisable.

Endoneural Neurolysis

When an endoneural neurolysis is undertaken, it should be borne in mind that a partial or complete neurorrhaphy may be necessary and one should preserve intact as much of the epineurium and normal nerve as possible.

The epineurium is incised longitudinally above the lesion, beginning not more than one-half centimeter above the level of the gross changes in the nerve as determined by palpation. The incision should not be extended above this point, since the epineurium may become frayed and, in the event a complete neurorrhaphy is necessary, an additional amount of nerve will not have to be sacrificed. For the same reason the lower end of the incision should be similarly limited. The flaps of epineurium are retracted laterally by small hemostats and undermined widely. With a bayonet pointed knife, the funiculi are separated, if possible, by both sharp and blunt dissection. If a fair number of intact funiculi can be traced through the neuroma, it should be left alone. On the other hand, if stimulation fails to elicit a response and few if any, intact funiculi can be found, neurorrhaphy is indicated. After all this has been done if one is still in doubt resection of the neuroma is best delayed about six weeks, in the hope of recovery. If necessary, a resection and neurorrhaphy may then be performed. Another alternative is partial neurorrhaphy.

Partial Neurorrhaphy

Partial severance, particularly of the larger nerves, as the sciatic, and cords and trunks of the brachial plexus, is not uncommon. In such injuries of these nerves, partial neurorrhaphies are most often performed and can be accomplished fairly satisfactorily. At best, however, a partial neurorrhaphy is never quite as satisfactory from a purely technical point of view as a complete one, and often in the smaller nerves is impracticable.

The decision to perform a partial neurorrhaphy is likewise often difficult and made only after the most careful investigation of the lesion. If one half of the nerve (particularly a larger nerve) is disrupted, a partial neurorrhaphy is advisable. However if a good motor response to stimulation has been obtained, it would obviously be unwise in some nerves, such as the ulnar nerve to risk injury of good motor funiculi to attempt restoration of sensation in the little finger.

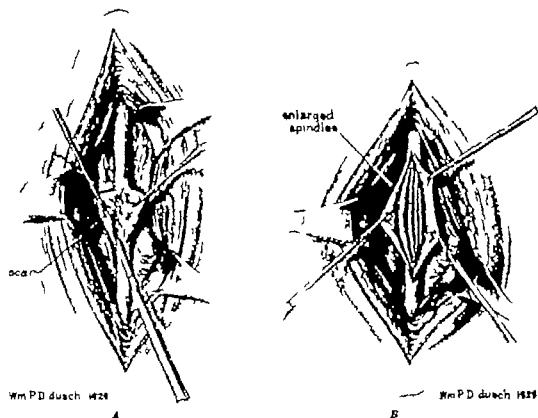

Fig. 114.—Neurolysis and endoneurolysis. A Scar tissue dissected from nerve until epineurium is exposed. B If scar tissue is endoneurial, epineurium is opened and funiculi are freed from scar tissue. (From Dean Lewis' *Fractures of Surgery* Hagerstown, Md., 1933, W F Prior Co.)

On the other hand if a large majority of funiculi in smaller nerves is severed and one cannot demonstrate important function in the few remaining by stimulation, a complete neurorrhaphy is probably better. Suture of a few funiculi is usually impracticable here, plasma clot suture may be of real value.

Once one is committed to a partial neurorrhaphy it is then permissible to extend the incision longitudinally in the epineurium proximally and distally several centimeters beyond the lesion. The intact funiculi are then dissected out for a similar distance. The ends of the injured portion are resected back

to good funiculi and the longitudinal incision in the epineurium is closed with No. 6-0 silk after the intact funiculi have been excluded. The injured portion is thus again enclosed in epineurium except at the cut ends and an end-to-end anastomosis is accomplished, as in a complete neurorrhaphy. In some cases, reconstruction of the epineurium so that it completely surrounds the severed portion is impossible. In this event, the sutures must be placed through endoneurial connective tissue which is unsatisfactory at best. Such a procedure leaves the intact part of the nerve in a loop. Needless to say the endoneurial dissection should be long enough to prevent this portion from sharply kinking."



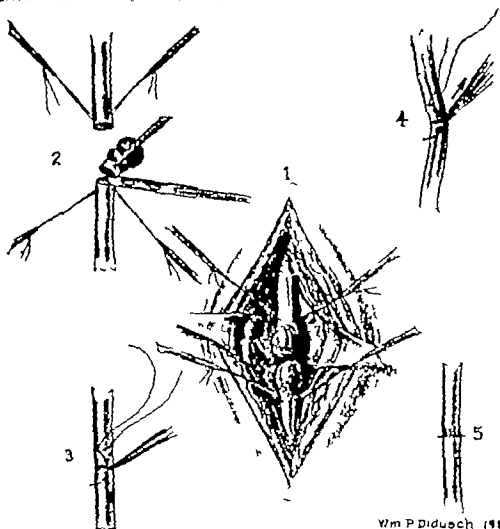

Wm P. Diduch 1929

Fig 517.—Neurorrhaphy. 1. Divided nerve exposed. 2. Sutures are inserted on each side to prevent rotation, and to be used for traction. Successive pieces of bulbous end of proximal and distal segments removed to normal funiculi. Sutures of fine silk are passed through epineurium. 3. Ends of funiculi should not be retracted. Long sutures inserted, that nerve may be rotated to permit suture posteriorly. 4. Epineurium must be closed, otherwise, regenerating nerve fibers will pass into surrounding tissue and produce a dense scar about nerve. 5. Suture completed. If silk technic is used throughout, two tantalum marker sutures enable one to determine disruption of suture line by roentgenograms. (From Dean Lewis' *Practice of Surgery* Hagerstown, Md., 1939 W. P. Prior Co.)

Neurorrhaphy

When the nerve is completely severed, the only surgical recourse is resection of the neuroma and glioma to normal tissue and an end-to-end anastomosis. Before resection of the ends, however one should determine the extent of the gap to be overcome, and then proceed to overcome the gap. This is where experience and persistence count the most.

Nerve Crossing—Nerve crossing operations in the extremities are practically never wise nor possible. Rarely, in the presence of a combined median and ulnar lesion of such magnitude that the gap cannot be overcome in either nerve, the ulnar nerve may be sectioned again in the upper arm a length of nerve sufficient to bridge the gap being left between the two ends of the median. The proximal end of the median is then sutured to the proximal end of the free segment of the ulnar nerve. At a second operation six weeks later the distal end of the free segment of the ulnar nerve is sutured to the distal end of the median.

Technic of Neurorrhaphy

After one is sure the gap has been overcome, the nerve ends are placed on a sterile wooden tongue blade and the neuroma and glioma are sectioned serially with a razor blade until normal funiculi are observed. Even though one uses a hand lens, one occasionally finds nerve ends which appear and feel normal, yet actually contain considerable neuroma, glioma, or scar tissue. To determine whether the ends are satisfactory microscopic sections of the mirror images of the ends sewed together should always be made. If the distal end contains any glioma, or if more than one-third of the proximal end consists of neuroma, resection of additional nerve ends at the second operation is mandatory (Kirklin and Murphey). Bleeding from the nerve ends should be controlled with moist cotton pledgets or Gel foam though this is probably not as important as was once believed.

During the process of suture, the extremity is immobilized in an optimum position by an assistant. The orientation sutures are brought into line and the first suture of silk or tantalum is passed through the epineurium of the proximal and distal segments, 1 mm. from the ends and in line with the orientation sutures. Other sutures are similarly placed at the opposite, medial, and lateral sides of the nerve. If the nerve is to be brought together without tension, these four sutures may be tied, additional intermediate sutures are then placed, to close the epineurium completely. If the nerve is brought together under tension, all sutures should be placed, then pulled simultaneously to bring the ends together. Thereafter the sutures are tied one by one. Using this technique, a tension suture is rarely necessary.

If tantalum has been used, no marker sutures are necessary. If not, one metal marker suture should be placed in the epineurium at a given distance above and below the suture line that one may determine by postoperative roentgenograms whether or not the suture line is intact. Closure, as will be seen later may at times be quite difficult because of the position of the extremity. It is wise in such cases to close most of the wound except at the actual site of the neurorrhaphy before end-to-end suture is carried out.

After Treatment.—The extremity is immobilized in plaster splints or casts. As a rule, posterior molded plaster splints are satisfactory for the arm unless the shoulder or the shoulder girdle must be immobilized in the latter event, a Velpeau dressing reinforced with plaster bandage is essential. Following neurorrhaphy in the leg full hip spica casts are mandatory. The use of long leg casts frequently results in separation of the suture line and, for this reason, are unsuitable.

The wound should not be dressed until the seventh to the tenth day, when the sutures are removed. In removal of the splints or casts, one should be extremely careful to avoid tension on the suture line.

There is considerable divergence of opinion as to when extension of the joints may safely be begun. Preferably, in the upper extremity, plaster splints are retained for four weeks, then replaced with metal splints which can be gradually straightened. Straightening of the extremity should cover a period of two or three weeks.

In lower extremities, especially when the peroneal nerve has been sutured it is well to keep the patient in the spica for a minimum of six weeks, then apply a long leg brace with controlled extension of the knee. One should allow four weeks or more, depending on the tension on the suture line, for complete extension of the knee. Roentgenograms of the suture line should be made at monthly intervals for the first three months to determine the integrity of the suture line. Physical therapy is essential to recovery of function of the extremity.

SCIATIC NERVE

The sciatic nerve is composed of fibers from L4 and 5 and S1, 2 and 3. Injuries of this nerve usually are produced by gunshot wounds to the thigh or buttocks. Less often this nerve is injured by posterior dislocations or fracture-dislocations of the hip. In the latter type of injury, however, the peroneal half of the nerve is injured far more often than the whole nerve. The semi-membranous and semitendinous muscles are seldom paralyzed, in even the highest sciatic lesions, though the biceps femoris muscle is not infrequently paralyzed from complete division of the upper one-third of the sciatic nerve as a result of a gunshot wound, and rarely from dislocation of the hip.

Examination.—The hamstrings (tibial component of sciatic nerve), the gastrocnemius group (tibial nerve), tibialis anticus and long extensors of toes (deep peroneal nerve), peroneus longus and brevis (superficial peroneal nerve) posterior tibial and long flexors of toes (posterior tibial nerve) are the muscles supplied by the sciatic nerve which may be accurately tested. In this author's experience accurate testing of the intrinsic muscles of the foot is impractical. Stimulation of the sciatic nerve in situ may be of value, though the author has had no real experience with this test, nor has any been reported in the literature.

The autonomous zone of the sciatic nerve includes the area over the heads of the metatarsals, over the heel, the lateral and posterior aspects of the sole of the foot, and the dorsum of the foot as far medially as the second metatarsal as well as a narrow strip up the lateral aspect of the leg. The autonomous zones of the branches of the sciatic, namely the posterior tibial (lateral and medial plantar), the common peroneal (superficial and deep peroneal) and the sural, are far smaller in proportion, and will be described later.

As in other nerves, the skin resistance test or starch iodine test is confirmatory.

In multiple wounds, percussion along the course of the nerve to the point of most pronounced tingling is a fairly accurate method of localizing the injury. In addition, an exact knowledge of the point of emergence of the various nerve

branches is of benefit if one goes by the latter, however one is more liable to err than by percussion since a branch may be injured after it comes off the nerve

Approach.—The sciatic nerve may easily be exposed from its emergence from the sciatic notch to the point of its division into the tibial and peroneal nerves in the popliteal fossa. For injuries near the sciatic notch, the incision

Fig. 522—Autonomous zone of sciatic nerve.

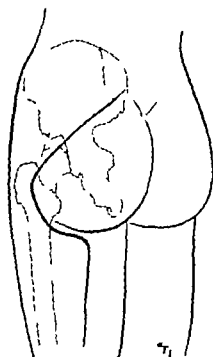

Fig. 523—Line of skin incision for approach to upper portion of sciatic nerve extends from posterior superior iliac spine to trochanter and thence is curved distally along posterior surface of thigh.

is begun at the posterior superior iliac spine and carried diagonally downward and laterally in the direction of the fibers of the gluteus maximus, to a point about one inch medial to the greater trochanter of the femur. Thence, it is curved medially beneath the gluteal fold to its midpoint, and finally downward along the posterior aspect of the thigh in the usual curvilinear fashion, to a point 10 cm. above the skin folds of the popliteal fossa. The upper part of the incision is carried through the gluteal fascia and the fibers of the gluteus maxi-

mus are separated out to the trochanter. It is then wise to incise the fascia of the thigh vertically to the gluteal fold and detach the insertion of the lower fibers of the gluteus maximus from the iliotibial band. Thereafter the muscle, with its nerve and blood supply may be reflected medially exposing the nerve up to the piriformis muscle. The latter structure is sacrificed to expose the nerve as it emerges from the sciatic notch. If better exposure of the nerve within the sciatic notch is necessary a portion of the sacrum may be removed by a rongeur.

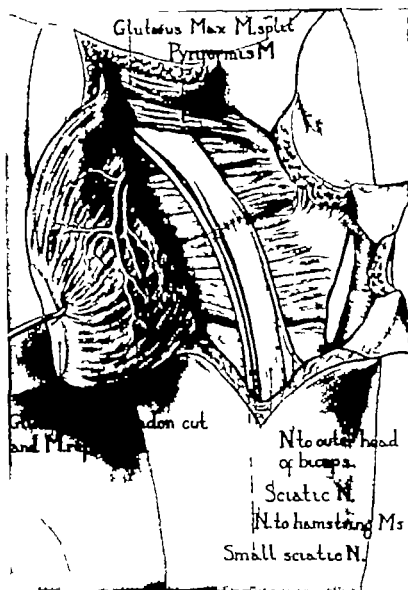

Fig. 830.—Sciatic nerve exposed by separation of fibers of gluteus maximus and division of lower insertion of muscle. Muscle retracted medially together with large gluteal vessels. Suture of nerve and branches. (From Mooker Byron Surgical and Mechanical Treatment of Peripheral Nerves, Philadelphia, 1922, W. B. Saunders Co.)

If the injury is somewhat lower the incision over the buttocks may likewise be placed lower. If the injury is in the thigh the incision is begun at the gluteal fold and continued downward to a point 10 cm above the knee. The fascia is opened vertically along the posterior aspect in line with the skin incision. The posterior cutaneous nerve which is just below the deep fascia should be protected. In the upper thigh the biceps femoris muscle is identi-

fied and retracted medially and the sciatic nerve is identified in the depths of the wound. Distally the nerve is traced beneath the biceps to its point of bifurcation. For additional exposure (Mayfield) the end of the incision is curved to the lateral aspect of the knee if the peroneal is injured, the incision passes down along its course as the nerve crosses the head of the fibula or if the tibial nerve is injured, medially and thence a few centimeters down the medial aspect of the leg. These incisions have two material advantages they do not cross the skin folds of the popliteal fossa consequently, contractures and ulcerating scars do not develop. Further closure is easily accomplished with the knee flexed.

Methods of Overcoming Defects.—The usual use of extensive mobilization of the nerve including its divisions, flexion of the knee and hyperextension of the thigh will allow one to overcome a gap of as much as 15 cm. In the presence of a fractured femur and division of the sciatic nerve, it is highly important, even in the face of draining sinuses, that one operate upon the nerve before the femur has united. Aside from the effect of time on the nerve ends and muscle, the knee may become stiff, and cannot be flexed sufficiently to allow one to overcome large defects. Further resection of part of the femur may be necessary to overcome a defect between the nerve ends. In the presence of a fracture, this is justifiable and easily accomplished, but is a questionable procedure if the femur is intact.

After Treatment—Following every neurorrhaphy of the sciatic nerve the extremity should be immobilized in a double plaster hip spica cast extending from the nipple line to the toes on the affected side and to the knee on the opposite side. On the affected side, the knee is flexed and the hip extended. The cast is windowed to permit removal of the sutures after about ten days, and at selected points for stimulation of the paralyzed muscles by the galvanic current. At the end of six weeks, the cast is removed and a long leg brace with a turnbuckle at the knee is applied, so the knee may be extended gradually over an additional six weeks. Physical therapy and exercises are utilized to restore function to the joints and soft parts. After the knee has been extended, an appropriate brace is applied to compensate for the lower leg paralysis.

PERONEAL NERVE

The peroneal nerve is a division of the sciatic and is composed of fibers from L4 and 5 and S1 and 2. It is more commonly injured than the tibial even in the sciatic nerve, and is affected by injuries around the knee, fractures of the head of the fibula, and improperly applied casts in this region.

Examination.—The muscles supplied by this nerve which can be accurately tested have been listed above. Typically, injury of the peroneal nerve results in a foot drop which, incidentally cannot be overcome by any supplementary or trick movement. The nerve may be easily stimulated in situ at the head of the fibula. The autonomous zone of this nerve is extremely variable and for this reason is only of value when present.

Approach.—The exposure of the peroneal nerve in the lower thigh and popliteal space is described above. If the nerve is injured at the head of the fibula or below the incision may be begun at any point above the injury as

required at the head of the fibula it is curved anteriorly across the neck of fibula and down the anterolateral aspect of the leg. The incision is then carried through the fascia and the nerve is identified above on the medial side of the biceps femoris tendon. The nerve may then be traced distally as it crosses



Fig. 531.—Autonomous zone of peroneal nerve.

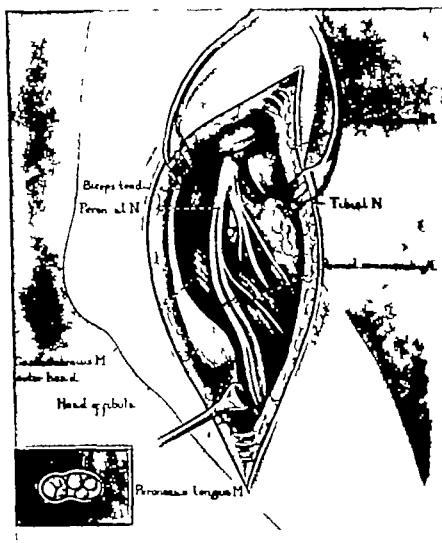

Fig. 532.—Exposure of peroneal nerve in popliteal space, with two branches. Insert shows arrangement of funiculi at level of suture. Nerve does not divide into distinct deep and superficial branches until the fibula. (From Stookey, Byron, *Surgical and Mechanical Treatment of Nerve Injuries*, Philadelphia, 1922, W. B. Saunders Co.)

around the neck of the fibula between the origin of the peroneus longus and the bone just distal to its point, it divides into the deep and superficial nerves. The superficial nerve continues down the leg between the peroneus longus muscle and the extensor digitorum longus in the intermuscular septum. The deep peroneal passes obliquely downward beneath the extensor digitorum longus; the origin of the latter muscle must be disconnected to expose completely this portion of the nerve, where numerous muscular branches are given off. The nerve may then be traced downward under the tibialis anterior muscle, just lateral to the anterior tibial artery.

Methods of Overcoming Defects.—Extensive mobilization and flexion of the knee allows one to make up as much as 10 to 12 cm. in the popliteal space. Below the neck of the fibula, length is obtained with much difficulty. Even here mobilization in the thigh and in the leg, stripping up of branches in the leg and flexion of the knee will allow one to overcome a considerable defect in either of the divisions of the common peroneal nerve.



FIG. 533.—A Mayfield incision for exposure of nerves in popliteal space; note cicatrix from wound of entrance. B Ulceration and contracture are likely from incisions across skin folds.

Even though one is able to overcome a (the peroneal nerve are five to ten times as lik peripheral nerves combined. This is even tri division of the sciatic nerve, and is apparent nerve is particular rable to the line namely the fibul without any so sion on the nerve gston and amo of the fibula and the nerve as disruption in the e especially ure line i the fibula and if some ure line i meters in length m and th

ble defect suture lin urate as those in all rraphy of the p e fact that the i ween two bon veen to brea resection o venting s s at or ne o o

the two bony points removed. This author has had no experience with the procedure but believes it is worth a trial. In most cases however, it is probable that immobilization in a plaster hip spica for six weeks, and gradual extension of the knee over a period of an additional six weeks, will prevent such catastrophes.

After Treatment.—(See Sciatic Nerve)

THE TIBIAL NERVE

The tibial nerve composed of fibers of L4 and 5 and S1, 2 and 3 is the larger and more important of the two divisions of the sciatic nerve. Injuries to this nerve are most disabling, because of the large sensory deficit on the sole of the foot, further, a considerable number of such injuries are associated with causalgia.

Examination.—(See sciatic nerve above for muscles supplied by this nerve which may be accurately examined.) The autonomous zone of the tibial nerve (including the medial sural cutaneous branch) is variable but generally includes the sole of the foot except on the medial border of the instep the lateral surface of the heel and the plantar surface of the toes. Because of its depth in the popliteal space, stimulation of the nerve *in situ* is not yet dependable.

Approach.—The tibial nerve may be exposed in the popliteal space by the incision and approach described for the sciatic nerve above. As usual, one must avoid crossing the skin folds of the popliteal space and, if extension of the incision down the leg is contemplated, the skin incision should extend along the medial side of the hamstring tendons, then down the leg just posterior to the medial border of the tibia.

Methods for overcoming defects in the tibial nerve immobilization and postoperative care are identical to those employed in operations upon the sciatic nerve.

POSTERIOR TIBIAL NERVE

The tibial nerve passes beneath the arch of the soleus muscle and continues down the leg as the posterior tibial nerve. Injuries of this nerve are frequently associated with penetrating wounds of the leg fortunately they are uncommon in civilian life. Until World War II suture of this nerve was considered most difficult. Suture of the posterior tibial nerve below the origin of the muscular branches is as important as that of any peripheral nerve because of the constant threat of trophic lesions on the anesthetic plantar surface of the foot.

Examination.—The tibialis posterior, flexor digitorum longus, and flexor hallucis longus are supplied by branches of the posterior tibial nerve shortly after its origin, the last two muscles are at times difficult to test, though the tendon of the flexor hallucis longus may usually be felt just behind the medial malleolus and as it crosses the medial side of the plantar arch. Unless atrophy of the intrinsic muscles of the foot is well advanced, the tendon of the flexor digitorum longus may be palpated less distinctly thus, one cannot always test this muscle.

The isolated zone of supply of the posterior tibial is considerably less than that of the tibial because of the overlap from the sural nerve. Electrical stimulation of this nerve *in situ* may be easily accomplished where the nerve is superficial just medial to the internal malleolus.

Approach.—One may explore the posterior tibial nerve beneath the soleus muscle or in the lower third of the leg through a vertical incision, beginning just posterior to the subcutaneous portion on the medial side of the tibia, and continuing downward parallel to the tibia, to the ankle. This incision is carried through the superficial fascia, and the Achilles tendon identified and retracted laterally thus exposes the deep fascial plane, through which the nerve and the artery may easily be palpated. This layer of fascia is opened vertically and the nerve is identified lateral to the artery. This portion of the nerve may be easily mobilized distally to the ankle but as one traces the nerve proximally, it comes to be quite deep beneath the soleus muscle on the tibialis posterior, between the flexor hallucis longus laterally and the flexor digitorum

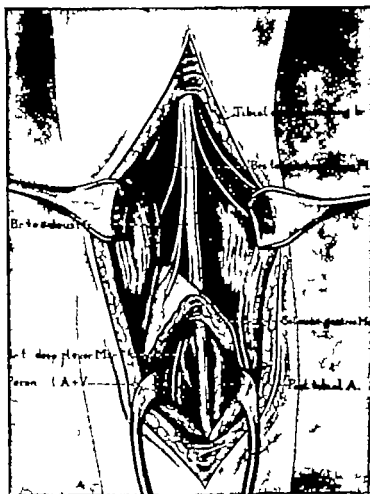

Fig. 534.—Anatomy of sciatic, peroneal, tibial and posterior tibial nerves in popliteal space and upper third of leg. See text for exposure. (From Stookey, Byron: *Surgical and Mechanical Treatment of Peripheral Nerves*, Philadelphia, 1922, W. B. Saunders Co.)

longus medially. At about the middle of the leg the tibia interferes with exposure and is sectioned laterally exposing the tibial nerve as it comes to continue downward for tibial nerve. Mobilization of the nerve should be done with great care. It is important to note that the nerve is a large and small vessel and is very susceptible of severe bleeding. Exposure of the nerve in the lower third of the leg

of the soleus from muscle is reflected arch of the soleus is exposed and mobilized. The nerve is then exposed. The nerve is then exposed.

Methods of Overcoming Defects—Even though the lesion is fully exposed by this approach one can rarely overcome a significant gap by mobilization of the nerve alone. Extension of the ankle to obtain length is not only of little practical value, but is also dangerous and to be condemned. It is therefore almost always necessary to expose and mobilize the tibial nerve in the popliteal fossa or above (p 747). The two incisions are thus connected and the nerve is then mobilized from the thigh to the ankle. In addition all muscular branches must be gently stripped back intraneurally for several inches, by careful dissection. By flexion of the knee to 90 degrees one may then overcome a gap of 10 to 12 cm. Occasionally additional length may be obtained by transplantation of the nerve between the soleus and gastrocnemius or superficial to both of these muscles. This is particularly applicable when the lower muscular branches to the flexor hallucis and digitorum longus have been destroyed, though it may be carried out with these branches intact if they are dissected up to the popliteal space. After one is certain that the defect can be overcome, but before neurorrhaphy is performed particularly if tension on the suture line is likely the incision in the popliteal space should be closed, because closure of the fascia may reduce the regained length slightly.

If the nerve is transplanted between the soleus and the gastrocnemius or superficial to both the soleus should also be sutured to its origin before neurorrhaphy is performed. If transplantation is unnecessary the soleus is, of course, sutured after the neurorrhaphy.

After Treatment.—(See Sciatic Nerve p 750.)

BRACHIAL PLEXUS

The brachial plexus is formed by the union of the anterior rami of C5, 6, 7, 8, and T1. The fifth cervical nerve usually receives some fibers from C4 and the first thoracic from T2. These unite above the clavicle to form the *trunks* which are three in number the upper, middle, and lower trunks. The upper trunk contains fibers from C4, 5 and 6 the middle those from C7 and the lower the fibers from C8, T1, and 2.

Each trunk divides into anterior and posterior divisions, which in turn form the cords. The anterior divisions supply the ventral aspect of the arm and the posterior divisions the dorsal aspect. Specifically the anterior divisions of the upper and middle trunk unite to form the lateral cord of the plexus, the anterior division of the lower trunk forms the medial cord, while the posterior divisions of all three trunks form the posterior cord.

The following surgically important nerves are given off from the brachial plexus. The long thoracic (to the serratus anterior) arises from the fifth, sixth and seventh cervical nerves shortly after they emerge from the intervertebral foramina. The dorsal scapular (to the rhomboid and levator scapulae) arises from the fifth cervical nerve a little more lateral than the long thoracic, though still between the scaleni muscles. The suprascapular nerve (to the supra and infraspinatus) arises from the lateral side of the upper trunk, well above the clavicle and is the first important branch one sees when the plexus is explored above the clavicle. There are no branches from the divisions of the trunks. The lateral anterior thoracic arises from the lateral cord and the medial anterior

thoracic from the medial cord. These unite to innervate the pectoral muscles. The musculocutaneous nerve arises from the lateral side of the lateral cord the medial brachial cutaneous, medial antebrachial cutaneous, and ulnar nerves from the medial side of the medial cord. The median nerve is formed by the union of the medial and lateral cords. The upper subscapular the thoracodorsal (to the latissimus dorsi) and the lower subscapular nerves arise from the medial side, and the axillary from the lateral side of the posterior cord the posterior cord continues down the arm as the radial nerve.



Fig. 636.—Pantopaque myelogram showing pseudomeningocele produced by avulsion of roots of C5 and C6. C5 and C6 which were also a ulsed, did not fill. T1 still functions.

Examination.—Avulsing injuries of the brachial plexus are far more common in civilian life than penetrating wounds. Such injuries are usually the result of birth trauma or traction on the plexus, with or without dislocation or fracture-dislocation of the shoulder. These injuries produce relatively constant symptoms and may be easily classified. On the other hand penetrating wounds result in such complex injuries that classification is often difficult. One may find a combination of ramus trunks, divisions, and nerves above the clavicle, or nerves, cords and divisions below the clavicle. Avulsing injuries result in injuries to the cervical nerve roots or trunks and are generally divided into upper (Erb) and lower (Klumpke) arm paralysis.

The diagnosis of avulsing injuries to the nerve roots from the cord or within the intervertebral foramina from traction injuries about the neck and shoulder

usually presents no difficulty. Such a diagnosis is made in upper brachial plexus injuries on the basis of segmental motor and sensory deficit of the fifth, sixth and sometimes seventh cervical spinal nerves, and paralysis of the serratus anterior, levator scapulae, and the rhomboids, which indicates that the lesion in the nerve roots is medial to the emergence of the nerve supply (long thoracic and dorsal scapular nerves) of these muscles. In the lower brachial plexus injuries, the diagnosis is made on the basis of segmental sensory and motor deficit of the eighth cervical first thoracic and sometimes the seventh cervical spinal nerves, together with a Horner's syndrome.

Since it is sometimes impossible to test accurately the function of the levator scapulae, rhomboids, and serratus anterior myelography has recently been employed to determine whether the nerve roots have been avulsed (Murphy Hartung Kirklin). If the injury is medial to the emergence of the nerves which supply the above muscles, surgical repair is impossible. However if the lesion is distal to these nerves exploration is warranted and repair is sometimes possible. Such a diagnosis would be based upon a negative myelogram and apparently normal functioning of the above muscles. Penetrating injuries of these nerves rarely produce similar neurologic findings.

Injuries to the trunks produce the same segmental sensory and motor deficit as injuries to the roots without involvement of the long thoracic and dorsal scapular nerves. Isolated injuries to the divisions of the trunks are extremely rare and are usually associated with or mistaken for injuries to the cords or trunks.

Injuries to the cords produce fairly regular patterns of loss of function. Lateral cord injuries result in a motor and sensory deficit in the distribution of the musculocutaneous nerve (paralysis of biceps) and of the lateral head of the median nerve (paralysis of the flexor carpi radialis and pronator teres). Severance of the posterior cord results in motor and sensory deficit in the following nerves: subscapular (paralysis of the subscapularis and teres major), thoracodorsal (paralysis of the latissimus dorsi), axillary (paralysis of the deltoid and teres minor) and the radial nerve (see below). Paralysis of the medial cord produces the motor deficit of a combined ulnar and median nerve lesion (except for the flexor carpi radialis and pronator teres) and extensive sensory loss along the medial side of the arm and hand.

Indications for Operation.—The indications for operation on the brachial plexus are the same as for any other nerve. Unwarranted delay is even less excusable especially when the lesion is on the lower side of the plexus, since it has been shown that the more proximal the injury the more important is the interval between injury and neurorrhaphy in the result.

In any circumstance the results of surgical treatment of extensive brachial plexus injuries are usually disappointing in that even though the nerves regenerate, distortion of function may result. Nevertheless unless the defect is too large, single or multiple neurorrhaphies may be carried out if the lesion including the neuroma, is distal to the intervertebral foramen. If at exploration a neuroma in continuity is found, one should be more conservative in its resection than in a more distal nerve and neurolysis is often advisable.

Approach.—The brachial plexus may be approached above or below the clavicle depending on the point of injury though if neurorrhaphy is to be

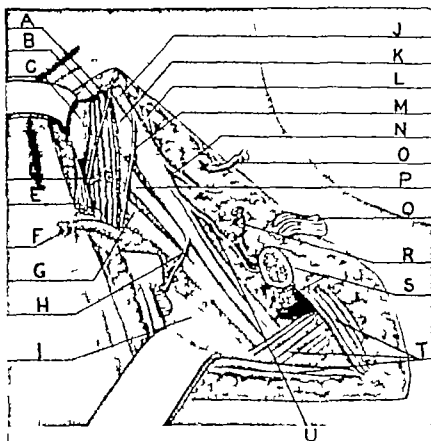

Fig. 536.—Exposure of brachial plexus with section of clavicle. A, Phrenic nerve. B, Scalene anticus muscle. C, Internal jugular vein. D, Transversalis coli artery. E, Omohyoid muscle. F, Suprascapular artery. G, Eighth cervical and first dorsal roots. H, Muscular branch. I, Subclavian vein. J, Fifth root. K, Sixth root. L, Scalene medius muscle. M, Nerve to subclavian muscle. N, Suprascapular nerve. O, Transversalis coli artery omohyoid muscle. R, Suprascapular artery. S, Clavicle and subclavian muscle. T, Pectoralis major, pectoralis minor and deltoid muscles. U, Anterior thoracic nerve. (From Stooker, Byron: *Surgical and Mechanical Treatment of Peripheral Nerves*, Philadelphia, 1922, W. B. Saunders Co.)

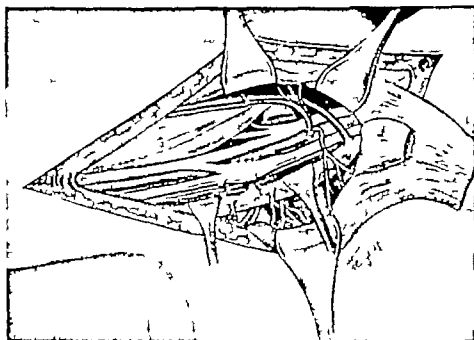

Fig. 537.—Exposure of cords and nerves from brachial plexus, showing lesion in medial cord. (From Stooker, Byron: *Surgical and Mechanical Treatment of Peripheral Nerves*, Philadelphia, 1922, W. B. Saunders Co.)

carried out near or above the clavicle, division of the clavicle and exposure of the entire brachial plexus is usually necessary. The following technique includes the incision used in the exposure of the entire brachial plexus. Any part of the incision may be employed for exposure of the underlying segment of this structure.

The incision is begun over the anterior border of the sternocleidomastoid muscle about 4 cm. above the clavicle, and carried laterally over the sternocleidomastoid muscle and parallel to the clavicle, to a point above the junction of its distal and middle thirds. It is next curved downward across the clavicle along the anterior border of the deltoid muscle until the anterior pectoral fold is reached; thence, the incision is curved posteriorly in the natural skin folds of the axilla to the midpoint of the medial aspect of the arm, where it is again curved distally in line with the neurovascular bundle. Above the clavicle, the incision is carried through the subcutaneous layer and platysma. The external jugular vein is ligated, the omohyoid muscle retracted or divided, and the deep fascia exposed. The subclavian vein is several centimeters inferior and is seldom visualized. The deep fascia is opened transversely; the considerable amount of areolar tissue that is encountered is cleared away. The scalenus anticus muscle is exposed medially by retraction or division of the clavicular head of the sternocleidomastoid muscle. The phrenic nerve is identified as it crosses the scalenus anticus muscle from the lateral to the medial side, and retracted medially. Division and ligation of the transverse cervical artery are usually necessary at this point, as it crosses the same muscle superficial to the nerve. The rami which form the brachial plexus may then be visualized as they emerge from beneath the edge of this muscle to form the upper, middle and lower trunks. If better visualization of the rami is needed, the scalenus anticus muscle is sectioned exposing the subclavian artery below and the brachial plexus just above.

If visualization or mobilization of the plexus beneath or below the clavicle is desirable, the incision is carried through the fascia over the junction of the outer and middle thirds of the clavicle. Distal to this structure, the incision is continued downward in the cleft between the pectoralis major and the deltoid muscles, this line of cleavage being identified by the cephalic vein. The tendon of the pectoralis major muscle is severed about 1 cm. proximal to its insertion into the humerus. The pectoralis major having been retracted medially, the clavipectoral fascia is identified and incised vertically. The tendon of the pectoralis minor is cut, retracted and marked. After exposure from above and below, the clavicle is divided with a Gigli saw, if necessary, a portion of the clavicle may be removed later. The ends of the clavicle are separated, the subclavius muscle severed, and the cephalic vein ligated and divided.

The deep fascia of the upper arm is then incised exposing the neurovascular bundle. The fascia encasing this structure is opened and both layers of fascia are divided vertically until the entire plexus is brought into view.

The relationships of the various parts of the brachial plexus to each other and the vessels have been dealt with adequately in standard anatomy texts and need not be discussed at length here. Certain features, however, are worth repeating.

Proceeding downward along the upper part of the arm one usually finds first the medial antebrachial cutaneous nerve crossing the large axillary vein.

This nerve is frequently mistaken for the ulnar nerve the latter however is easily exposed by mobilizing and retracting the vein laterally. By medial retraction of the vein the axillary artery is brought into view, retraction of the artery medially exposes the median nerve well on the lateral aspect of the bundle. By lateral retraction of the artery vein and ulnar nerve, one can easily identify the radial nerve, which lies well posterior to all other structures in the bundle. As the artery is followed upward it comes to lie posterior to the point where the median nerve is formed by divisions from the medial and lateral cords. Above this point, posterior to the pectoralis minor tendon the artery separates the medial and lateral cords and is directly anterior to the posterior cord. The point of emergence of the musculocutaneous nerve from the lateral cord is variable, usually being beneath the tendon of the pectoralis minor though it may be much lower. Occasionally, several branches may emerge from the lateral cord to form this nerve. The axillary nerve usually comes off the posterior cord a little higher then winds posteriorly through the quadrilateral space.

Methods of Overcoming Defects.—Extensive defects high in the brachial plexus and on its lateral sides present a difficult problem because of the limitation of mobilization imposed on the surgeon by the collateral nerves, such as the suprascapular lateral thoracic, subscapular and axillary nerves, which are given off by the plexus. In this region one may overcome a gap of 5 to 6 cm. by fully mobilizing the brachial plexus and these branches by resecting one inch of the clavicle, thus collapsing the shoulder toward the body by bending the neck sharply to the side of the lesion, elevating the shoulder girdle and by adducting the arm flexing the elbow and bringing the arm sharply across the chest. Frequently all the sutures in the nerve ends must be inserted, the clavicle plated and the wound closed, except at the actual point of neurotomy before the extremity is positioned and the neurotomy is carried out.

When positioning of the extremity and head has been necessary to overcome a large gap between the nerve ends, nothing less than a cast from the head to iliac crests will prevent disruption of the suture line.

In the region of the cords length is much more easily gained. Rarely does one have to go above, or sacrifice part of the clavicle. By mobilizing the nerves to the elbow or below if necessary by elevation of the shoulder girdle and bringing the arm forward and across, and keeping it elevated from the chest, an amazing amount of length may be gained as a rule, defects of 10 cm. except in the posterior cord (see Radial Nerve) may be readily repaired in this manner. Postoperative immobilization is maintained with a Velpeau dressing reinforced with plaster bandages.

After Treatment.—The skin sutures are removed through a window in the cast on the tenth postoperative day. At this time a roentgenogram should be made to determine the integrity of the suture line. Additional windows are placed in the cast to permit the application of galvanic stimulation to the paralyzed muscles this should be carried out daily. The cast is removed after six to eight weeks depending on the tension on the suture line, and another roentgenogram of the suture line is made. An abduction humerus splint is applied and gradually lowered and the elbow gradually extended over a period of two to three weeks at the end of this time, active physical therapy and movement

of the shoulder and arm may be instituted. Subsequently braces should not be worn during the day, except to prevent too rapid extension of a joint. Rigorous occupational therapy is indispensable as soon as active motion is possible. Actually, even though regeneration fails to take place a patient may learn various substitutional movements which permit fairly normal use of the extremity.

Operation for Paralysis of the Serratus Magnus Muscle

Isolated paralysis of the serratus magnus muscle is occasionally observed as a result of stretching of the long thoracic nerve, or severance of the nerve at operation. The patient cannot raise his arm above the level of the shoulder anteriorly, when this is attempted, winging of the scapula results, the vertebral and inferior angle becoming unduly prominent. The patient is also unable to exert forward pushing movements of the shoulder or to cross the arms anteriorly.

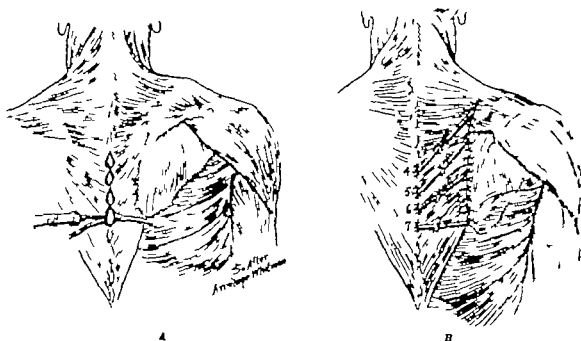

Fig 528.—Operation for paralysis of serratus magnus muscle (Armitage Whitman). A. Exposure of displaced scapula and of spinous processes. Holes drilled through vertebral border of scapula and spinous processes of fourth, fifth, sixth, and seventh dorsal vertebrae. B. Operation completed. Strips of fascia lata have been passed through corresponding holes in scapula and spinous processes with scapula drawn downward and medially, strips secured under tension. (Redrawn from Whitman, Armitage, J. A. M. A. 96: 1332, 1931.)

As a rule immobilization of the shoulder girdle in the horizontal position with the arm approximated to the chest or with the shoulder abducted and rotated externally until function returns is sufficient. Should this persist, repair may be accomplished by the following procedure (see technic of Dickson, Chapter XXII).

Technic (Whitman)—The superior and vertebral borders of the scapula are exposed through an incision extending from the acromion process along the superior border thence down the vertebral border. Four holes are drilled through the scapula one at each of the following points: the superior angle, the junction of the spine and vertebral border, the middle of the vertebral border and the inferior angle. The spinous processes of the fourth, fifth, sixth, and seventh dorsal vertebrae are exposed through an incision extending from the acromion process along the superior border thence down the vertebral border. Holes are drilled through the spinous processes of the fourth, fifth, sixth, and seventh dorsal vertebrae. Strips of fascia lata are passed through the holes in the scapula and spinous processes, drawn downward and medially, and secured under tension.

sixth and seventh dorsal vertebrae are also pierced with holes. Strips of fascia lata are passed through these corresponding holes and sutured under tension as the scapula is retracted downward and backward.

After Treatment.—A shoulder spica cast is applied holding the arm abducted 35 degrees beyond a right angle. After four weeks, the cast is removed and motion permitted.

RADIAL NERVE

The radial nerve, which is a continuation of the posterior cord of the brachial plexus, consists of fibers of C6, C7, and C8 and sometimes T1 segments. It is primarily a motor nerve and innervates the triceps, the supinators of the forearm and the extensors of the wrist, fingers and the thumb. Lesions of this nerve are most often associated with fractures of the shaft of the humerus, and gunshot wounds or lacerations of the arm and upper forearm. Following suture, regeneration of the radial nerve is by far more satisfactory than that of any of the major nerves of the upper extremity chiefly because it is largely a motor nerve and secondarily because the innervated muscles are not primarily concerned with the finer movements of the fingers and hands.

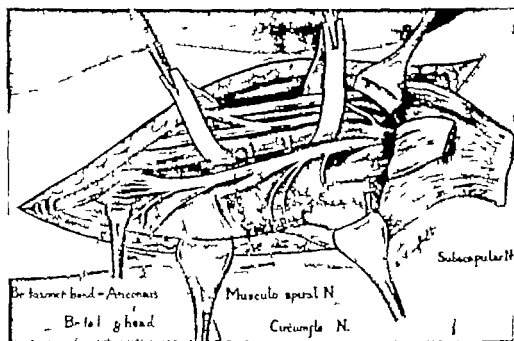

Fig. 229.—Exposure of radial nerve (musculospiral) and axillary nerve (circumflex) in axilla and upper arm. (From Stoeckel Byron: *Surgical and Mechanical Treatment of Peripheral Nerves*, Philadelphia, 1922, W. B. Saunders Co.)

Examination.—The following muscles supplied by this nerve can be tested accurately since the muscle bellies or tendons, or both, can be palpated: the triceps brachii, brachioradialis, extensor carpi radialis longus, extensor digitorum communis, extensor carpi ulnaris, abductor pollicis longus, and extensor pollicis longus. Such an injury results in inability to extend the elbow, supinate the forearm, and in a typical wrist drop. The inexperienced examiner, however, may often be misled by a patient's ability to extend the wrist merely by flexion of the fingers, again confirming the contention that analysis of movements, as

often as not, results in an error in the evaluation of the function of a nerve. The triceps is not seriously affected by injuries of the nerve at the level of the midpoint of the humerus, or below. In injuries of the nerve at its bifurcation into the deep and superficial radial nerves the brachioradialis and extensor carpi radialis longus remain intact, thus the arm can be supinated and the wrist extended. The nerve is particularly susceptible to electrical stimulation in situ just above the elbow; elsewhere, this is difficult and the results uncertain.

Sensory examination is relatively unimportant, since there is, as a rule, no autonomous zone, even when the nerve is severed in the axilla. When an autonomous zone does exist, it is usually over the first dorsal interosseous muscle between the first and second metacarpal bones. It is not, however, sufficiently consistent to afford more than confirmatory evidence of complete interruption of the nerve provided of course the lesion is above the bifurcation of the nerve at the elbow.

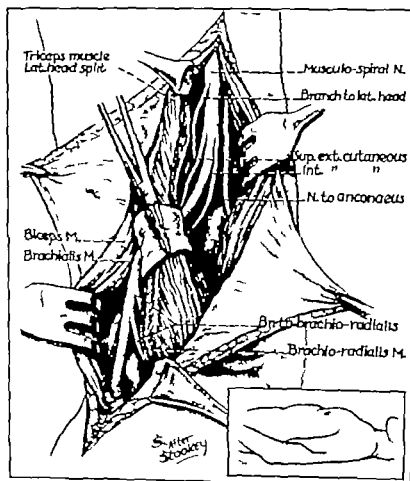

Fig. 548.—Exposure of lower two-thirds of radial nerve. Insert shows line of skin incision. (Redrawn from Strocky, Byron: *Surgical and Mechanical Treatment of Peripheral Nerves*, Philadelphia, 1922, W. B. Saunders Co., p. 255.)

Approach.—The radial nerve may be exposed in the axilla and upper third of the arm by the usual low brachial plexus incision and by extension of this incision down the arm a little more posteriorly than is necessary for exposure of the ulnar and median nerves. The fascia over the neurovascular bundle is incised, and the bundle is exposed between the triceps posteriorly and the biceps, brachialis, and coracobrachialis anteriorly. The more superficial

structures of the bundle, namely the ulnar nerve, vein and artery and the median nerve are exposed and retracted laterally, bringing into view the radial nerve and one or two of its branches, first to the long head, and then to the medial head of the triceps. The nerve may easily be traced to the point where it winds around the humerus.

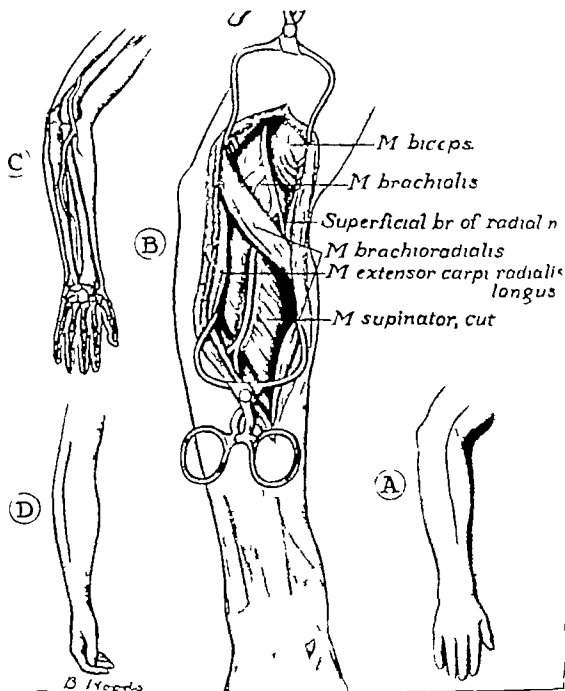

Fig. 141.—Exposure of posterior interosseous branch of radial nerve. A Line of incision, forearm prone, elbow flexed. D Line of incision, elbow extended. C Diagram of course of nerve with arm in position A. B Nerve exposed. (From Mayer J H., Jr and Mayfield, F H. Surg., Gynec. & Obst. 21 379 1947)

On the posterior and lateral aspects of the humerus, the nerve may be exposed by an incision which begins along the posterior border of the lower third of the deltoid, between the latter and the long head of the triceps. Thence, it

is extended downward in a curvilinear fashion along the lateral aspect of the arm curving at first medially along the medial aspect of the brachioradialis and then if necessary, laterally at the elbow, across the belly of this muscle and the extensor carpi radialis longus. Finally, if the deep radial nerve is to be explored the incision is carried down the dorsum of the forearm along the radial side of the extensor digitorum communis muscle.

In the incision above the elbow, it is wise to expose the nerve at its most superficial position by incision of the fascia between the brachialis and brachioradialis, and to identify the nerve at this point by retraction of the brachioradialis laterally. The nerve may then be easily traced upward by incision of the fascia and retraction of the lateral head of the triceps laterally to the point where the nerve winds around the humerus.

Distally the nerve is traced downward to the elbow. Five or six centimeters above the elbow, the branches to the brachioradialis, and then a little lower to the extensor carpi radialis longus and brevis are given off at the elbow the nerve divides into the superficial and deep radial (dorsal interosseous) nerves. The superficial radial nerve is entirely sensory and has little surgical significance. Injuries to the deep radial nerve are fairly common and quite disabling. It may be exposed through the lower part of the incision described above beginning eight to ten centimeters above the elbow and continuing to the midpoint of the dorsum of the forearm. The nerve is followed beneath the brachioradialis into two planes of fibers of the supinator. If the injury is at this point or below it is then best to expose the nerve below the supinator by incision of the fascia between the extensor carpi radialis longus and the extensor digitorum communis and development of this line of cleavage. After exposure, the nerve is followed upward to the lower border of the supinator. Here numerous branches are given off. After these are identified the superficial plane of the supinator is incised at a right angle to the direction of its fibers, thus completing the exposure of the entire deep radial nerve.

Methods of Overcoming Defects.—Defects in the radial nerve are less easily overcome than those in the ulnar and median nerves. In general, however the same extensive mobilization and positioning of the extremity enable one to overcome the majority of gaps. In the axilla and high in the arm on its medial side i.e., above the point of emergence of branches to the triceps, it is extremely difficult to make up a gap of more than 6 to 7 cm. without sacrificing the branches to the triceps; this is hardly justifiable. Even resection of the humerus is rarely feasible at this level. Defects here are best overcome by mobilization of the nerve and posterior cord of the plexus to the clavicle and distally well to the lateral side of the arm. Defects of 10 to 12 cm. in the middle third of the arm may be overcome by mobilization of the nerve from the elbow to the clavicle and wide stripping of the branches by flexion of the elbow, external rotation and strong adduction of the arm across and a little above the chest and finally if necessary sacrifice the branch to the brachioradialis (if the biceps is functioning). Transplantation of the nerve under the biceps anterior to the humerus although advocated by most authors on this subject actually adds little length and is seldom worth while. In the presence of an ununited fracture three to four cm. of the humerus may be resected. However

if the above procedures are used, resection of a normal humerus should practically never be necessary to accomplish a repair of the radial nerve.

In the lower part of the arm at the elbow and in the forearm the procedures mentioned above will permit one to overcome almost any defect up to a length of 10 to 12 cm.

After Treatment.—If adduction of the arm across the chest is necessary immobilization is maintained by a Velpau dressing reinforced with plaster bandages. Otherwise as in repair of the ulnar and median nerves a posterior molded plaster splint will suffice, after-care proceeds as for the ulnar nerve (p 773)

Tendon Transplantation for Paralysis of Muscles Supplied by the Radial Nerve

This procedure is employed when suture of the severed radial nerve is impossible, or when function does not return after repair. In the presence of injury to the median and ulnar nerves, or fixed contractures of the fingers or wrist, tendon transplantation is contraindicated. By the original technic of Jones, the tendons are transplanted as follows:

In injury of the radial nerve above the level of the origin of the posterior interosseous branch, the flexor carpi radialis muscle is inserted into the three extensors of the thumb and into an extensor of the index finger. The flexor carpi ulnaris is transplanted into the extensors of the remaining three fingers, and the pronator radii teres is transplanted into the tendons of the extensor carpi radialis longus and brevis muscles. The Billington modification of the Jones technic has, in our experience, been entirely satisfactory.

When the lesion of the radial nerve is at the bifurcation or involves only the posterior interosseous nerve the problem is simplified, as the brachioradialis and radial extensors of the wrist are active. Transference of the pronator radii teres is, of course, unnecessary. Bunnell transfers the extensor carpi radialis brevis to the finger extensors and the long extensor of the thumb either a slip from the extensor carpi radialis longus or the palmaris longus is attached to the abductor pollicis longus.

In some instances, after neurorrhaphy of the radial nerve transference of the pronator radii teres to the radial wrist extensors may be worth while. Thereby the patient has some use of his wrist during a prolonged convalescent period.

In lieu of the rather extensive skin incisions described below the technic may be performed as suggested by Altman and Trott: the motor tendons are mobilized through four small transverse incisions on the flexor surface of the forearm and wrist, then passed subcutaneously to a single transverse incision on the dorsum of the wrist. According to these authors the incisions heal more rapidly with a minimal postoperative edema.

Technic (Billington)—An incision one and one-half inches long is made over the radial border of the forearm opposite the insertion of the pronator radii teres muscle, and a second incision, three-fourths inch in length, exposes the tendon of the flexor carpi radialis muscle three to four inches proximal to the wrist. A third incision is extended along the ulnar border of the forearm from four inches above the pisiform bone down to the level of this

bone thence across the dorsum of the wrist at a right angle to a point upon the abductor pollicis longus tendon just proximal to the base of the first metacarpal bone. This triangular skin flap is dissected up, bringing into view the extensors of the fingers proximal to the annular ligament and the extensors of the thumb at the "snuff box."

Through the first incision, the pronator radii teres muscle is detached from its insertion into the radius and passed through buttonhole openings in the tendons of the extensor carpi radialis longus and brevis muscles as far distally as possible. The tendons should be sutured to provide slight equal tension with the wrist in full hyperextension.

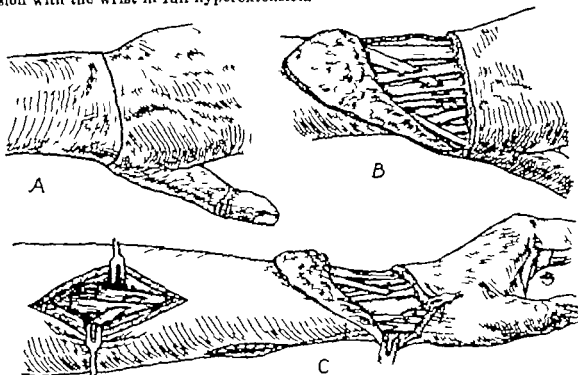

Fig. 542.—Tendon transfer for paralysis of muscles supplied by radial nerve (Billington). A L-shaped incision over dorsum of wrist. B Flexor carpi ulnaris tendon inserted into extensor digiti quinti proprius and extensor digitorum communis tendons. C Pronator radii teres muscle inserted into tendons of extensor carpi radialis longus and brevis muscles. Flexor carpi radialis tendon delivered subcutaneously into L-shaped incision and inserted into abductor pollicis longus and extensor pollicis tendons. Extensor pollicis longus tendon severed and its distal portion sutured beside extensor pollicis brevis tendons and to end of flexor carpi radialis tendon. (Redrawn from Billington, R. W. *J Bone & Joint Surg.* 20: 633 1922.)

The flexor carpi ulnaris tendon is divided at its insertion and the muscle fibers are sheared from the tendon up to a point two and one half inches above the wrist. Through a subcutaneous tunnel, the end of this tendon is passed across the posterior surface of the ulna to the dorsum of the wrist. The tendons of the extensor digiti quinti proprius and extensor digitorum communis muscles are carefully incised to preserve the overlying fascia, and are then buttonholed obliquely from within outward. The transferred tendon of the flexor carpi ulnaris muscle is drawn through the holes and sutured to these four tendons. Billington states that it is unnecessary to include the extensor indicis proprius tendon. After suture all tendons should be under slight and equal tension with the wrist and fingers hyperextended. To prevent adhesions to the skin, the fascia is sutured over the tendons with fine catgut.

The radial end of the third incision is retracted and the tendon of the flexor carpi radialis muscle divided at its insertion. The tendon is identified

and delivered through the second incision, then rerouted through a subcutaneous tunnel to the dorsum of the wrist at the styloid process of the radius. The three extensor tendons of the thumb are next exposed opposite the carpus. A buttonhole incision is made in the tendons of the abductor pollicis longus and the extensor pollicis brevis muscles, and the transferred tendon is drawn through these tunnels. The extensor pollicis longus tendon is severed, and its distal portion is placed beside the extensor pollicis brevis tendon and sutured to the end of the flexor carpi radialis tendon. Again, the structures must be sutured under proper tension.



Fig. 543.—End result of tendon transference for radial nerve paralysis according to technique of Billington.



Fig. 544.—End result of transference of tendons for partial radial nerve paralysis, i.e., paralysis of extensors of fingers and extensor and long abductor muscles of the thumb.

After Treatment.—A special cock up splint is applied which holds the wrist hyperextended, the fingers partially extended and the thumb in full extension and abduction midway between dorsal and palmar rotation. Two weeks later the splint is removed and the same position is maintained while the patient is instructed in light voluntary contraction of the transplanted muscles. When light contracture can be detected, the splint is replaced. This procedure is repeated daily the number and strength of the contractures being gradually increased. At the end of the fourth week, physical therapy is instituted and exercises are carried out by the patient, the splint being worn between exercise periods.

Zachary reports results of 53 cases of tendon transplantation for paralysis of the radial nerve. In 24 patients, both wrist flexors were utilized to provide extension of the fingers. In the latter group if the palmaris longus tendon

was absent the results were rather poor in that the patients could not actively flex their wrists nor could they completely extend the metacarpophalangeal joints of the fingers or the thumb unless the wrist was passively maintained in a neutral position. If the palmaris longus was present, the result was somewhat better. A fairly large number of the patients still had a defective range of extension of the metacarpophalangeal joints and of the thumb.

In twenty nine patients, the flexor carpi radialis was left intact. The flexor carpi ulnaris was utilized routinely to provide extension of the fingers. For extension of the thumb, the brachioradialis was transplanted in five patients, an active wrist extensor in two, the palmaris longus in twelve and in nine patients who did not have a palmaris longus the flexor carpi ulnaris was transplanted to the extensors of all five fingers. In this group twenty seven patients could extend the fingers to the neutral position, eighteen could extend the thumb completely and all the patients could strongly flex the wrist to at least the neutral position. From these results they contend that the absence of the wrist flexors leads to excessive dorsiflexion of the wrist when the patient attempts to extend the metacarpophalangeal joints. If the flexor carpi ulnaris is retained the wrist is controlled sufficiently to permit better extension of the metacarpophalangeal joints as well as to preserve strong active wrist flexion to the neutral position or more.

They also contend that if the palmaris longus is absent only the flexor carpi ulnaris should be transplanted unless the wrist is controlled by arthrodesis. If the radial nerve is only partially paralyzed (posterior interosseous paralysis) the flexor carpi ulnaris may be transplanted together with one of the active wrist extensors. It is their feeling that in complete radial nerve paralysis, the only alternative to arthrodesis is the utilization of the flexor carpi ulnaris to all of the digits. They have found this procedure fairly satisfactory.

In the presence of a palmaris longus, the latter was utilized in preference to the flexor carpi radialis and was combined with a flexor carpi ulnaris transplant.

It was their conclusion that unless active strong flexion of the wrist is maintained extension of the fingers will be incomplete and the power of wrist flexion will be unnecessarily weakened.

ULNAR NERVE

The ulnar nerve is composed of fibers from C8 and T1 from the medial cord of the brachial plexus. In civilian life, it is lacerated most often at the wrist like any other nerve however it may be divided at any point by a knife or gunshot wound. (See also delayed ulnar nerve palsy.) Occasionally, in an individual with a shallow olecranon groove, the ulnar nerve will dislocate spontaneously when the elbow is flexed and will become subject to repeated trauma which leads ultimately to paralysis.

Examination.—Interruption of the ulnar nerve above the elbow is followed by paralysis of the flexor carpi ulnaris, the flexor profundus to the little and ring fingers, the lumbricales to the same fingers, all the interossei, the adductor to the thumb and all of the short muscles of the little finger. Occasionally when the nerve is completely divided at this level the intrinsic muscles of the hand

function normally because of anomalous innervation of these muscles by the median nerve. Actually in such cases, the fibers which supply these muscles are incorporated in the median nerve to approximately midway of the forearm, where they leave this nerve to join the ulnar nerve just above the wrist. Complete lacerations of the nerve at the wrist always lead to paralysis of all the intrinsic muscles in the hand except the opponens pollicis, the abductor pollicis brevis, the lateral or superficial head of the flexor pollicis brevis, and the lateral two lumbricales.

In actual practice, however only three muscles, the flexor carpi ulnaris, the abductor minimi digiti and the first dorsal interosseous, can be tested accurately. The muscle bellies or tendons (or both) may be easily palpated or seen. One may be tempted to test other muscles by their well known functions, but will be misled by the occasional patient who can, by substitution of the other muscles, perform perfectly those of paralyzed muscles.

Atrophy of the muscles supplied by the ulnar nerve and the claw finger deformity of the little and ring fingers are confirmatory evidence of paralysis of the muscles supplied by this nerve. Stimulation of the nerve *in situ* is easily accomplished at the elbow and wrist.

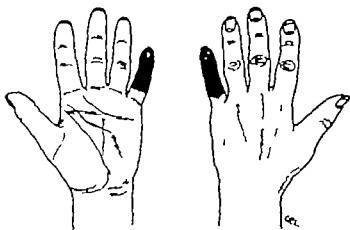

Fig. 544.—Autonomous zone of ulnar nerve.

The sensory examination is even less difficult. One need examine only the middle and distal phalanges of the little finger which is the autonomous zone of the ulnar nerve. Complete anesthesia to pin prick in this area strongly suggests total severance of the nerve. If one is in doubt about the sensory examination skin resistance studies or a starch iodine test will be useful.

Approach.—In the axilla, the ulnar nerve is exposed through the usual brachial plexus incision. For exposure of the nerve in the upper arm, the incision begins over the tendon of the pectoralis major curves into the natural folds of the axilla, thence downward along the medial aspect of the upper arm. At a point 6 or 8 cm above the elbow the incision curves posteriorly slightly behind the medial epicondyle. For exposure of the nerve in the forearm, the incision is continued downward along the ulnar side of the volar aspect of the forearm to the first flexor crease of the wrist.

In the axilla and upper arm the nerve lies just medial to the brachial artery usually beneath the brachial vein. At approximately the middle of the



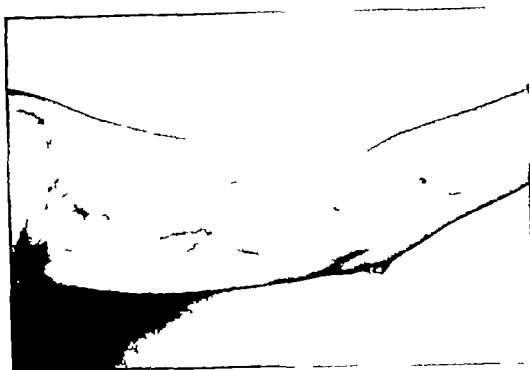

Fig. 546.—Skin incision for exploration of median and ulnar nerves in upper arm.

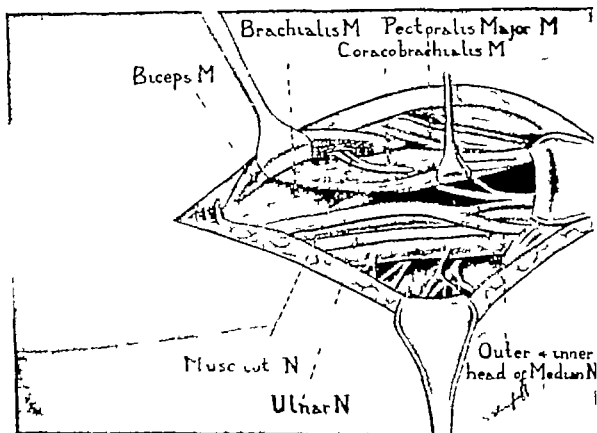

Fig. 547.—Exposure of ulnar and median nerves in upper arm. (From Stookey, Byron, *Surgical and Mechanical Treatment of Peripheral Nerves*, Philadelphia, 1922, W. B. Saunders Co.)

upper arm, the nerve leaves the neurovascular bundle and courses somewhat posteriorly through the intramuscular septum over the medial head of the triceps muscle, and enters the olecranon groove behind the medial epicondyle of the humerus. There are no important branches of the nerve above the olecranon groove. In this groove, the nerve gives off articular branches to the elbow joint and one or two branches to the flexor carpi ulnaris. Muscular branches to the medial half of the flexor digitorum profundus and additional branches to the flexor carpi ulnaris are given off below the groove.

The nerve is followed into the forearm by disconnecting the flexor carpi ulnaris at its origin from the condyle of the humerus. The nerve passes down the arm on the radial side of the belly of the flexor carpi ulnaris upon the flexor profundus. At the middle and upper third, the ulna artery approaches the nerve from its lateral side and accompanies it into the hand. The dorsal cutaneous branch is given off approximately 8 to 5 cm. above the pisiform bone, and winds deep to the tendon of the flexor carpi ulnaris to reach the dorsum of the wrist and hand. The main trunk of the ulnar nerve passes down lateral to the tendon of the flexor carpi ulnaris to enter the hand, where it divides into the superficial and deep branches.



Fig. 542.—By bending bar simple brace provides gradual and controlled extension of elbow

Methods of Overcoming Defects.—The ulnar nerve may be sutured at any point along its course. It is probably more easily sutured than any other nerve, primarily because it may be transplanted into the antecubital fossa, thereby regaining length. If the lesion is below the muscular branches in the forearm, defects of 12 to 15 cm. can be overcome by mobilization, transplantation and flexion of the wrist and elbow and by stripping of the motor branches up the nerve, sacrificing the articular branches. In the upper arm, gaps of 8 to 10 cm. may be overcome by the same methods without sacrificing motor branches of the long flexors. Sacrifice of these branches is seldom justifiable, since recovery of a motor function will probably be limited to those muscles after suture of the ulnar nerve in the upper arm.

The nerve is transplanted only after the most painstaking stripping of the branches to the flexor profundus and flexor carpi ulnaris. In this author's experience the nerve is best placed on the surface of the fascia of the flexor pronator group beneath the thick, fatty layer in this region, the fat is then tacked to the fascia medial to the nerve to keep the latter from slipping back behind the epicondyle. Or an incision may be made across the fascia of the flexor pronator group the nerve placed in the groove made by the incision and the fascia is closed over the nerve. By another method, the common origin of the flexor muscles is detached from the medial epicondyle the nerve placed beneath it and the common flexors sutured to the humerus.

After Treatment.—If transplantation and flexion of the wrist and elbow have been necessary a molded posterior plaster splint extending from the axilla to the metacarpophalangeal joints is required. If the lesion is in the forearm and the deficit has been overcome by flexion of the wrist alone, the wrist is immobilized in a posterior molded plaster splint from a point just below the elbow to the metacarpophalangeal joints.

The sutures are removed ten days postoperatively and if possible daily galvanic stimulation is applied to the paralyzed muscles. The cast is removed after four weeks, and the elbow and the wrist or both are gradually straightened by means of metal splints over a period of two to three weeks depending on the extent of the defect and tension on the suture line. During the entire period of immobilization and extension roentgenograms are made at frequent intervals to determine the integrity of the suture line.

After the arm is straight the patient is given a splint (Fig. 548) for night use only to prevent development of deformities.

Transference of the Ulnar Nerve for Tardy Ulnar Nerve Palsy

Delayed or tardy paralysis of the ulnar nerve frequently follows improperly treated fractures of the external condyle of the humerus in childhood. Because of the increase in the carrying angle and consequent cubitus valgus deformity the ulnar nerve is gradually stretched in its groove on the internal condyle of the humerus. This produces an irritative syndrome or incomplete lesion of the nerve. A traumatic lesion of a similar nature may be induced by simple contusion of the nerve, fractures of the internal epicondyle, or dislocations of the elbow joint. Symptoms arise from compression or impingement of scar tissue or callus.

Treatment consists of removal of the ulnar nerve from its groove transplantation of the nerve to the flexor surface of the elbow and neurolysis if necessary.

Technic—With the arm abducted and rotated externally an incision is made over the posteromedial surface of the elbow beginning two inches above the epicondyle extending across this bony prominence and proceeding distally in line with the course of the nerve. The anterior skin flap is dissected upward to expose the common origin of the flexor muscles. The nerve is identified above the groove in the internal epicondyle and freed of soft tissues. Distally the nerve passes beneath a tendinous arch between the humeral and ulnar heads of the flexor carpi ulnaris muscle this arch is severed and the heads of the muscle separated further exposing the nerve. The muscular branches of

the nerve should be identified and preserved. Fibrous tissue or callus is dissected from the area adjacent to the groove that the nerve may be removed, and a neurolysis or endoneurolysis is carried out, as indicated. The trunk of the nerve is then drawn over the condyle to the anterior surface of the elbow and rerouted subcutaneously. The nerve is maintained in a forward position by a few interrupted sutures through the fascia and subcutaneous fat.

After Treatment.—The elbow is immobilized at a right angle for a period of two weeks. Physical therapy is then instituted to combat secondary changes in the muscles of the hand.

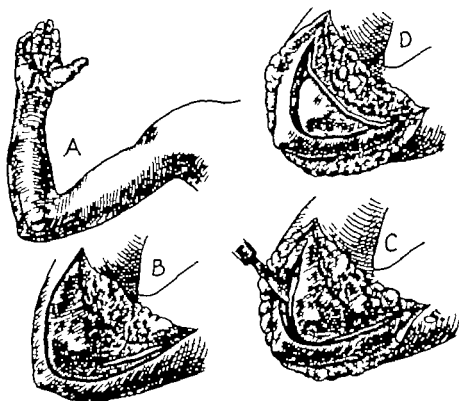

Fig. 549.—Transference of ulnar nerve for tardy ulnar nerve palsy. A Line of skin incision. B and C Exposure of ulnar nerve. Nerve freed of soft tissue and scar behind epicondyle and from beneath tendinous arch between humeral and ulnar heads of flexor carpi ulnaris muscle. D Ulnar nerve re-routed anteriorly.

MEDIAN NERVE

The median nerve is formed by the junction of the lateral and medial cords of the brachial plexus in the axilla, and is composed of fibers from C6, C7, C8, and T1. In peace, the median nerve, like the ulnar is usually injured in lacerations of the volar aspect of the wrist or forearm, but unlike the latter injuries of the median frequently result in painful neuromas and causalgia. Furthermore, median injuries are more disabling because of the sensory loss.

Examination.—The muscles of the forearm supplied by the median nerve which can be tested with fair accuracy are the pronator teres, flexor carpi radialis, palmaris longus, flexor digitorum sublimis and flexor pollicis longus. The flexor profundus to the index finger is subject to overlap from the ulnar nerve, thus, tests of this nerve are not reliable. One should also keep in mind the fact that it is frequently impossible to test separately the flexor digitorum sublimis and the flexor profundus. In the hand, the opponens pollicis may be

satisfactorily tested in most individuals, though it should not be tested by mere observance of rotation and opposition of the thumb. By substitution of the flexor pollicis brevis, many individuals can perform these motions quite well. At times, the abductor pollicis brevis is difficult to test separately from the opponens, this is of no real significance, however, as both are supplied by the median nerve. The lumbricals cannot be tested, since they cannot be palpated and their function may be reproduced by a combination of contraction of the interossei and extensors of the fingers. Atrophy of the thenar eminence and forearm is usually obvious in median injuries. In addition, the median is particularly susceptible to stimulation *in situ* because of its superficial position in the lower forearm.

The smallest autonomous zone of supply of the median nerve is the dorsal and volar aspect of the distal phalanx of the index and middle fingers. Thus, it is only necessary to examine carefully these areas for anesthesia. Frequently, even though the nerve is known to be divided, squeezing the tip of the index finger will produce pain, hence, so far as deep pressure is concerned an isolated zone is not always present. If one is in doubt about the sensory examination skin resistance or the starch iodine test, as in the case of the ulnar nerve will be useful.

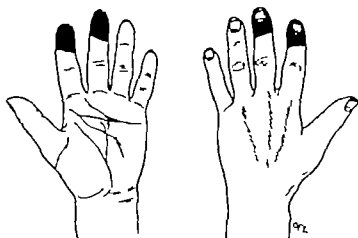

Fig. 850.—Autonomous zone of median nerve.

Approach.—The incision for exposure of the median nerve is the same as that for the ulnar nerve in the upper arm and at the elbow. Thereby, an incision directly across the folds of the antecubital fossa is avoided.

For exposure of the median nerve in the forearm, the incision continues from the median epicondyle onto the volar aspect of the forearm, then downward in a curvilinear fashion over the course of the nerve. In approaching the wrist it curves radially (or if a combination median ulnar exploration is indicated toward the ulnar side). As the flexor creases of the wrist are reached, the incision continues back along these creases to the midpoint of the wrist. If the nerve is to be explored below the wrist the incision should extend down the life line of the palm.

The incision is carried down through the fascia along the course of the nerve. At the elbow to accomplish this, the skin flap must be undermined widely. In the upper arm, medial retraction of the brachial artery and vein

will bring the nerve into view on the lateral aspect of the neurovascular bundle. At the junction of the middle and lower thirds of the arm the nerve crosses to the medial side of the artery usually passing behind, though occasionally in front of the artery. The nerve enters the forearm beneath the lacertus fibrosus medial to the artery then passes between the two heads of the pronator teres, and continues down the forearm beneath the flexor sublimis lying on the flexor profundus. Approaching the wrist the nerve becomes more superficial lying beneath the tendon of the flexor carpi radialis and is easily found if approached between the latter tendon and that of the palmaris longus.



Fig. 551.—Skin incision for approach to median nerve avoiding skin folds of flexor surface of elbow. Same incision used for combined approach to median and ulnar nerves.

At the elbow the nerve is exposed by incision across the fibers of the lacertus fibrosus at its attachment to the fascia over the pronator flexor group. The fascia is dissected from this group of muscles radially and incised downward along the upper border of the pronator thence again downward across the latter muscle and along the medial side of the flexor carpi radialis. Thus, the pronator teres may be widely mobilized and separated from the flexor carpi radialis permitting easy exposure of the nerve and facilitating subsequent closure. It is then wise to expose the nerve where it emerges from beneath the fibers of the flexor digitorum sublimis. The nerve is traced upward by retraction of the flexor carpi radialis laterally the pronator upward and by separation of the fibers of the flexor digitorum sublimis. In this way the nerve may be exposed over its entire course.

The median nerve gives off no branches in the upper arm. The branches to the pronator teres and flexor carpi radialis are given off as the nerve passes

under the lacertus. There are usually two branches to the pronator, one to the superficial and one to the deep head. In addition, there are several branches to the flexor carpi radialis and palmaris longus, one to the flexor sublimis and one to the profundus. The volar interosseous nerve comes off from the medial and posterior side of the nerve supplying the flexor pollicis longus, half of the flexor profundus muscles and the pronator quadratus. Distal to this point, several additional branches are given off to the flexor digitorum sublimis. No other branches of significance are given off until the nerve enters the hand.

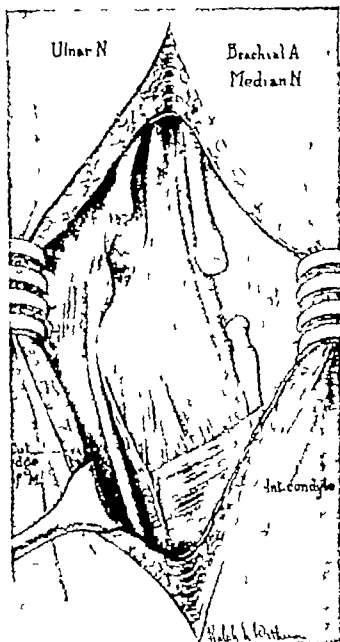

FIG. 352.—Exposure of median and ulnar nerves at elbow. (From Stoeckert, Byron, *Surgical and Mechanical Treatment of Peripheral Nerves*, Philadelphia, 1922, W. B. Saunders Co.)

Methods of Overcoming Defects—By extensive mobilization stripping back of branches in the main trunk and flexion of the wrist and elbow one may overcome a deficit of 8 to 10 cm. above the elbow and 12 to 15 cm. below the elbow. Transplantation of the nerve anterior to the pronator teres allows one to

make up additional length if the lesion is below this muscle. Transplantation may not be easily accomplished however this depends upon the level at which the branches to the pronator flexor groups are given off. If these branches are given off distally transplantation is much more difficult than if they are given off at a higher point.

As a rule, transplants are necessary in large destructive wounds of the mid forearm. In these cases most of the branches to the flexor sublimis are usually destroyed and therefore need not be considered.

Transplantation is accomplished by stripping back the branches to the pronator teres, flexor carpi radialis, palmaris longus, and the volar interosseous nerve from the main trunk, well up in the upper arm by mobilizing the distal end of the nerve all the way to the wrist and under the transverse carpal ligament then after flexion of both the wrist and the elbow, by suture of the nerve over the flexor pronator group. Two or three cm additional length may be gained by transplantation thus permitting a neuroorrhaphy which could not otherwise be accomplished. If too much tension is placed on the nerve, the fascia and lacertus must be closed beneath it the nerve being left subcutaneously all the way to the wrist.

After Treatment.—See Ulnar Nerve

Tendon Transference for Paralysis of Muscles Supplied by the Median and Ulnar Nerves

In complete paralysis of the median and ulnar nerves, a satisfactory hand cannot be reconstructed by tendon transference as all the flexors to the fingers and thumb and the intrinsic muscles of the hand are functionless, accompanied by a substantial sensory deficit.

John B. Murphy utilizes the extensor carpi radialis longus and brevis or the brachioradialis tendons to produce active flexion of the fingers and thumb. No attempt is made to replace the power of flexion of the wrist, as this is secured by gravity and secondarily by contracture of the new flexors to the fingers.

Another method suggested by Bunnell, is a two-stage procedure. The wrist is fused in slight dorsiflexion and at a later operation, the extensors carpi radialis longus and brevis are attached respectively to the profundus tendons and the long flexor of the thumb. To provide opposition of the thumb the brachioradialis is used as a motor with a section of sublimis tendon as a graft, connecting the motor to the base of the proximal phalanx of the thumb (Fig 553).

Tendon Transference for Paralysis of Muscles Supplied by the Median Nerve

In paralysis of the muscles supplied by the median nerve Bunnell utilizes the extensor carpi radialis brevis, the flexor carpi ulnaris and the ulnar half of the flexor digitorum profundus tendons. The profundus tendons to the fourth and fifth fingers and the flexor carpi ulnaris are supplied by the ulnar nerve and therefore remain active.

Technic (Bunnell).—Through appropriate exposure, the extensor carpi radialis brevis is transplanted from the extensor surface of the wrist into the flexor pollicis longus tendon. The profundus tendons to the index and middle fingers are detached proximally and reinserted into the flexor profundus tendons.

of the ring and little fingers. Thus, the ulnar side of the flexor profundus will flex the second to the fifth fingers, inclusive. The flexor carpi ulnaris may be either inserted into the flexor sublimis tendons to increase the strength of the flexors of the fingers and produce a more central pull on flexion of the wrist, or preferably used as the motor power to produce opposition of the thumb in the latter event the brachioradialis can be used to provide additional strength to the long finger flexors.

Tendon Transference to Restore Opposition

Restoration of active opposition of the thumb is the most vital point in the reconstruction of the hand as lack of this action is more disabling than any other single movement of the thumb and fingers. If the range of passive motion of the thumb is relatively normal tendon transference may restore excellent opposition.

Steindler replaces the lost opponens action by utilizing the flexor pollicis longus muscle, provided this structure is active and strong. The technique of the procedure is relatively simple.

Technic (Steindler)—An incision is made along the radial side of the thumb beginning at the level of the interphalangeal joint and extending proximally to a point one half inch beyond the metacarpophalangeal joint. The lateral cutaneous nerve of the thumb should be isolated and protected. The flexor pollicis longus tendon is followed to its insertion into the distal phalanx and proximally to its emergence from beneath the short thenar muscles. In dissecting the tendon proximally one should avoid injury to the branches of the median nerve which supply the thenar group in the event that part of this group has escaped paralysis.

The sheath of the flexor pollicis longus is incised the full length of the incision, the tendon is split longitudinally into two equal parts, and the radial half is freed at the distal end and displaced from the sheath. With interrupted sutures of fine silk or catgut, the sheath is then closed over the remaining half of the tendon. The radial portion of the tendon is attached to the periosteum of the proximal phalanx, as follows:

With the thumb adducted to the maximum degree and both phalanges fully flexed, a subcutaneous tunnel is created around the dorsal aspect of the proximal phalanx by means of a curved forceps, and a short longitudinal incision is made over the point of the forceps. The free radial flap of the long flexor tendon is scarified, carried through this subcutaneous tunnel, passed through the second dorsal incision, and attached under tension at the base of the proximal phalanx just distal to the metacarpophalangeal joint. The tendon may be sutured to the soft tissues or through a hole drilled in the phalanx.

After Treatment.—The thumb is maintained in full adduction and flexion for a period of three weeks. Muscle exercises and active and passive motion are then instituted.

Bunnell states that, to secure satisfactory results, two principles must be observed. (1) The tendon must be passed from its insertion into the thumb subcutaneously in a direct line to the pisiform bone, that the thumb may be angulated forward and toward the ulna. (2) the tendon must be inserted into

the dorsoulnar aspect of the base of the proximal phalanx of the thumb to restore pronatory movement. To provide this action a tendon pulley is constructed at the pisiform bone, or the tendon is looped around the distal part of the flexor carpi ulnaris. Quoting Bunnell: "If the two main essential principles mentioned are adhered to one has quite a varied choice in the selection of muscle and tendon and in the construction of the pulley, depending on which are available or advantageous in the particular case of reconstruction. Each hand is a problem in itself, and as the parts injured differ so we must adapt our procedure to the available material, providing we adhere to these two simple principles, namely direction of pull and correct insertion to give pronation."

1 For motor power any of the following tendons may be employed: flexor carpi ulnaris, palmaris longus, flexor digitorum sublimis of the ring finger or any available long flexor muscle. Extensor muscles are not suitable for this purpose, as they are weak and their courses are long presenting opportunities for the formation of adhesions.

2 For transmitting the motor power of the above muscles to the proper insertion on the base of the proximal phalanx the extensor pollicis brevis tendon is ideal having already the correct insertion and will retain its original function. The palmaris longus tendon may be prolonged sufficiently by utilizing the palmar fascia, or a free tendon graft may be inserted between the motor tendon and the attachment of the thumb.

For construction of a pulley at the pisiform bone, a free tendon graft may be looped through the short muscle and tendon attachment to the pisiform bone and sutured to itself forming a circle 2 cm. in diameter. The sutured junction is slipped around and placed within the tendon. Possibly splitting the flexor carpi ulnaris tendon in half severing the radial half proximally and leaving the distal portion intact on the pisiform bone would be a simpler method. The free end of the tendon is then sutured at the pisiform bone to complete the loop. Or the palmaris longus tendon may be severed 4 cm. proximal to its insertion and sutured into the pisiform ligamentous tissue, thus acting as a loop. One may also pass the tendon used for the motor power around the flexor carpi ulnaris tendon, thence onward to its insertion in the phalanx of the thumb. In the latter event, the flexor carpi ulnaris aids the motor tendon in securing opposition.

The following combination appears to be the most simple and effective provided the flexor carpi ulnaris muscle is active. For motor power the flexor carpi ulnaris; for the tendon the extensor pollicis brevis; and for the pulley one half the thickness of the distal two inches of the flexor carpi ulnaris tendon.

Technic (Bunnell)—An L-shaped incision is begun at the midline on the volar aspect of the wrist, extended along the distal flexor crease to the pisiform bone, thence continued three inches proximally in line with the flexor carpi ulnaris tendon. Beginning at the pisiform bone, the flexor carpi ulnaris is split in half proximally for two inches; the radial half of the tendon is divided proximally and the ulnar half divided at the pisiform bone. The loop is formed by suture of the radial half of the tendon to itself or to the soft structures at the pisiform bone.

A second incision, one inch in length, is made over the radial side of the thumb at the level of the metacarpophalangeal joint, exposing the end of the

extensor pollicis brevis tendon. A third incision, two and one half inches in length, is made over the dorsoradial aspect of the forearm just proximal to the wrist joint, and the tendon of the extensor pollicis brevis muscle is divided at its musculocutaneous junction. The tendon of the extensor pollicis brevis muscle is then withdrawn from the second incision, a silk suture is placed through its end and the tendon is passed subcutaneously across the thenar eminence toward the pisiform bone to emerge in the first incision. The free end of the ex

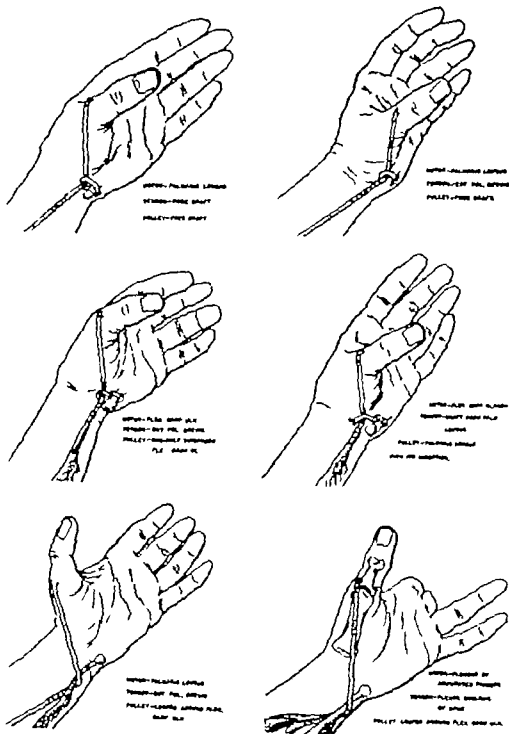

Fig. 6-2.—Tendon transfers for restoration of opposition of the thumb (Bunnell). Drawings illustrate various combinations of motor power tendon, and pulley construction. The thumb should pull diagonally across the thenar eminence toward the pisiform bone, to angulate into the dorsoradial aspect of the base of the proximal phalanx. (From Bunnell, *Sterling J Bone & Joint Surg.* 20: 289 1938.)

tensor pollicis brevis tendon is drawn through the loop and, with the thumb in opposition, is sutured to the distal end of the flexor carpi ulnaris tendon under adequate tension (see Fig 553)

After Treatment.—(See p 779)

Restoration of function is more complete by this procedure than by the Steindler technic.

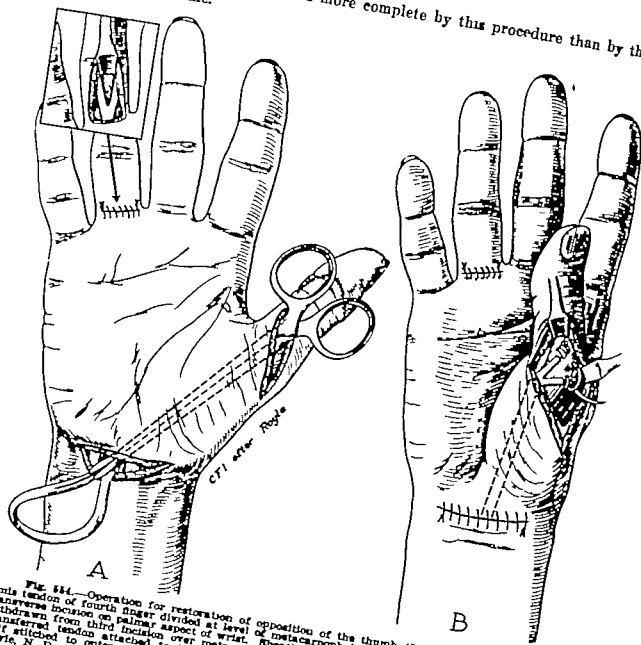

FIG. 554.—Operation for restoration of opposition of the thumb (Royle). A, Flexor sublimis tendon of fourth finger divided at level of metacarpophalangeal joint and withdrawn from transverse incision on palmar aspect of wrist. Sheath of flexor pollicis longus opened and tendon withdrawn from third incision over metacarpophalangeal joint of the thumb. B, Split end of transferred tendon attached to insertion of short flexor with the phalanx in flexion; other half stitched to outer edge of opponens pollicis with thumb in opposition. (Redrawn from Royle, N. D. J. A. M. A. 111: 512, 1932.)

For paralysis of the intrinsic thenar muscles, namely the opponens, short flexor and short abductor muscles, Royle employs a tendon transplantation, utilizing the flexor sublimis tendon of the ring finger. The principal advantage of this operation according to Royle is the ease with which reeducation is accomplished. When the patient attempts to flex the ring finger the thumb is drawn into opposition.

Technic (Royle).—A transverse incision is made over the metacarpophalangeal joint of the ring finger the distal edge of the incision is retracted

and the insertion of the bifurcated sublimis tendon incised. The sheath of the flexor pollicis longus muscle is then exposed by a curved incision just proximal to the metacarpophalangeal joint of the thumb. A third incision is made transversely across the volar aspect of the wrist and the sublimis tendon is withdrawn, passed up the sheath of the flexor pollicis longus tendon and brought out at the incision over the metacarpophalangeal joint of the thumb. By dissection of the edge of the incision distally, the insertions of the short flexor and opponens tendons are exposed. With the first phalanx in flexion one portion of the bifurcated sublimis tendon is attached to the insertion of the short flexor tendon while the other portion is sutured to the outer edge of the opponens pollicis, the thumb being held in opposition.

After Treatment.—Immobilization of the thumb in opposition and the first phalanx in flexion is maintained for a period of ten days. Active movements are then permitted.

Tendon Transference for Paralysis of the Ulnar Nerve

Restoration of function to the intrinsic muscles of the hand following paralysis of the ulnar nerve is a complicated technic that requires considerable experience in hand surgery. The paralysis of the flexor profundus to the little and ring fingers is disregarded. Attention is directed to loss of action of the hypothenar two lumbricales, interossei and thumb adductor muscles. Rehabilitation is even more complicated with a superimposed radial nerve paralysis or in mixed lesions secondary to injury of the lower brachial plexus.

For an authoritative dissertation on this subject, the reader is referred to Bunnell's excellent book, *Surgery of the Hand*.

CAUSALGIA

Causalgia was first described by Mitchell, Morehouse and Keen, in 1864. This description is quite specific and, if followed, will avoid considerable confusion. Causalgia is a clinical syndrome associated with a lesion of a peripheral nerve which contains sensory fibers, and is characterized by pain in the affected extremity usually the hand or foot. The cause of this syndrome is not known. The sympathetic nervous system seems in some way involved, as suggested by many authors, though the evidence that this is true is not complete. Two possibilities exist either the sympathetic system plays some role in the production of the pain or merely serves as the pathway for its conduction.

The pain is described by the patient in the following terms or combinations, in order of frequency: burning, throbbing, aching, pressure, knife-like, stabbing, twisting and crushing. In most cases, the pain begins immediately after the injury but in perhaps one fourth may be delayed in its onset. The median and tibial nerves are far more commonly affected than all other nerves combined.

The pain is usually located in an area corresponding to the cutaneous distribution of the nerve, but is not necessarily limited to this distribution. Another important characteristic of the pain, and one generally necessary for a positive diagnosis, is its accentuation by emotional stimuli such as surprise and anger and other disturbing features in the patient's environment. Some of the factors which aggravate or relieve the pain are so fantastic, they are hardly credible and may lead the patient to unwarranted psychiatric consultation. For

example certain patients keep their injured extremity wrapped in a wet towel because moisture gives relief, others keep their normal hand moist, since to touch an object with a normal dry hand causes severe pain in the injured extremity. It is impossible to examine some patients unless the examiner also moistens his hands. Numerous patients put water in their shoes to avoid increasing the pain when they walk, even though the lesion is in the upper extremity. Some cannot sleep on sheets or pillow cases preferring instead to sleep on a rough blanket. To touch, feel or even hear the name of a slick object, such as a paper or sheet will cause some patients to experience a severe exacerbation of the symptoms. The sight or thought of a tall building will in some patients increase the pain. Further, the pain is less severe on cool, damp days and at night, and is more readily relieved by a drink of whisky than by morphine.

Once one sees a patient with severe causalgia, he is not likely to forget the picture of a pain racked individual, guarding the affected extremity with extreme care. The skin of the affected part is often cold and moist or it may be dark red, dry, atrophied, and glossy. The skin may be devoid of hair or on the contrary, may have an abnormal growth of hair. It is usually stated that causalgia is present only in incomplete lesions of peripheral nerves. Actually, there is some doubt about this, though the fact remains that the vast majority of patients have incomplete lesions, as paralysis or sensory loss is rarely complete. An accurate evaluation of the condition of the injured nerve, however is almost impossible because of the extreme pain which is induced by handling the part.

It should be stated that there are, no doubt, other painful states associated with injuries of the peripheral nerves or extremities, which Homans calls 'minor causalgia' and deTakats "reflex dystrophy of the extremities" or *causalgic states*. These might be included under the term 'causalgia,' and will in some cases, respond to the same treatment. For this reason, one may at times be confused as to the real diagnosis. In the severe case, the diagnosis is usually clear and is easily confirmed by procaine block of the second and third thoracic sympathetic ganglia if the pain is in the hand or block of the second or third lumbar sympathetic ganglia if the pain is in the foot. Rarely will other conditions such as ruptured lumbar or cervical discs present any diagnostic difficulty.

Many cases of mild or moderate severity subside spontaneously in a few months. Occasionally especially in the early stages of the disease, a series of several sympathetic blocks with procaine will relieve the pain either completely or to a degree which will be tolerable. If however the pain returns to the pre-injection level sympathectomy is necessary.

Preganglionic sympathectomy consisting of section of the sympathetic chain below the third thoracic ganglia and division of the ramus between the second and third ganglia and their respective intercostal nerves, will usually relieve the pain in the upper extremity.

If the lower extremity is affected, removal of the second and third sympathetic lumbar ganglia and chain through a high transverse abdominal incision is usually adequate. A more extensive sympathectomy may occasionally be necessary (Mayfield).

References

- Abbott L. C. Injuries of the Median Nerve in Fractures of the Lower End of the Radius. *Surg. Gynec. Obst.* 57: 50, 1933.
- Albritten F. F., Jr. The Surgical Repair of the Deep Branch of the Radial Nerve. *Surg., Gynec. & Obst.* 52: 505 1910.
- Albritten, F. F., Jr. Method for Repair of Posterior Tibial Nerve. *Am. J. Surg.* 73: 588 1914.
- Altman, H., and Trott, R. H. Muscle Transplantation for Paralysis of the Radial Nerve. *J. Bone & Joint Surg.* 28: 410, 1916.
- Berkheiser, L. J., and Shapiro, Fred. Alar Scapula. *J. A. M. A.* 108: 1,000 1931.
- Billington R. W. Tendon Transplantation for Musculospiral (Radial) Nerve Injury. *J. Bone & Joint Surg.* 20: 538 1922.
- Bristow W. R. Injuries of Peripheral Nerves in Two World Wars. *Brit. J. Surg.* 34: 335 1943.
- Bunnell S. Surgery of the Hand Philadelphia, 1944 J. B. Lippincott Co.
- Bunnell, Sterling. Surgery of the Nerves of the Hand. *Surg. Gynec. Obst.* 44: 145, 1927.
- Opposition of the Thumb. *J. Bone & Joint Surg.* 20: 260 1938.
- Coleman, C. C. Surgical Lesions of Peripheral Nerves, in Bancroft, F. W., and Meyer C. Surgical Treatment of the Nervous System Philadelphia 1940, J. B. Lippincott Co.
- Conway, L. M. Traumatic Ulnar Neuritis. *Ann. Surg.* 87: 423, 1933.
- Davidson, A. J., and Horwitz, M. T. Late or Tardy Ulnar Nerve Paralysis. *J. Bone & Joint Surg.* 17: 844 1935.
- DeAngelis A. M. Surgical Approach to the Tibial Nerve Below the Popliteal Fossa. *Am. J. Surg.* 73: 563 1941.
- de Takats, G. Reflex Dystrophy of the Extremities. *Arch. Surg.* 34: 939, 1931.
- de Takats, G. Causalgia States in Peace and War. *J. A. M. A.* 128: 699 1943.
- Fitch Ralph R. An Operation to Improve the Condition of Hands Disabled by Paralysis of the Opponens Pollicis. *J. Bone & Joint Surg.* 12: 190 1930.
- Gay J. R., and Love, J. G. Diagnosis and Treatment of Tardy Paralysis of the Ulnar Nerve, Based on a Study of 100 Cases. *J. Bone & Joint Surg.* 29: 1087 1947.
- Haymaker, Webb and Woodhall, Barnes. Peripheral Nerve Injuries, Philadelphia, 1943 W. B. Saunders Co.
- Jones, Sir Robert. Tendon Transplantation in Cases of Musculospiral Injuries Not Amenable to Suture. *Am. J. Surg.* 35: 353 1921.
- Kirklin, J. W., and Murphey F. Unpublished data.
- Kirklin, J. W., Chenoweth, A. L., and Murphey F. Causalgia. A Review of Its Character, Aetiology, Diagnosis and Treatment. *Surgery* 21: 321 1947.
- Lewis, D. Peripheral Nerves. Dean Lewis' Practice of Surgery Vol. III Chap. 6, Hagerstown Md., 1939 W. F. Prior Co. Inc.
- Lewis, D., and Miller E. M. Peripheral Nerve Injuries Associated with Fractures. *Ann. Surg.* 76: 628 1922.
- Livingston, W. K. Evidence of Active Invasion of Denervated Areas by Sensory Fibers from Neighboring Nerves in Man. *J. Neurosurg.* 4: 140 1947.
- Livingston, K. E. A Simple Method of Rapid Identification of Major Peripheral Nerve Injuries. *Lahey Clin. Bull.* 6: 118 1947.
- Livingston, K. E., Livingston, W. K., and Andrus, D. Nerve End Separation Following Suture Resection of the Neck of the Fibula in Suture of the Peroneal Nerve. *J. Neurosurg.* 4: 10, 1947.
- Mayer J. H., Jr., and Mayfield F. H. Surgery of the Posterior Interosseous Branch of the Radial Nerve; Analysis of 58 Cases. *Surg., Gynec. & Obst.* 84: 9,9 1947.
- Mayer Leo. Loop Operation for Paralysis of the Adductors of the Thumb. *Am. J. Surg.* 2: 456 1927.
- Mayfield, F. H. Incision for Exposure of Peroneal Nerve at Knee. *Bull. U. S. Army M. Dept.* 4: 167, 1945.
- Mayfield, F. H., and Divine, J. W. Causalgia. *Surg., Gynec. & Obst.* 80: 631 1945.
- Medical Research Council War Memorandum No. 7. Aids to the Investigation of Peripheral Nerve Injuries. ed. 2 London, 1943 His Majesty's Stationary Office.
- Murphey F., Hartung, W., and Kirklin, J. W. Myelographic Demonstration of Avulsing Injury of the Brachial Plexus. *Am. J. Roentgenol.* 58: 102, 1947.
- Murphey F., Kirklin, J. W., and Finlayson, A. L. Anomalous Innervation of the Intrinsic Muscles of the Hand. *Surg., Gynec. & Obst.* 83: 15 1946.
- Murphy John B. Infantile Palsy of Flexors of Hand and Fingers—Tenoplasty. *Surg. Clin. John B. Murphy* 4: 603 1915.
- Naffziger, H. C. Methods to Secure End-to-End Suture of Peripheral Nerves. *Surg. Gynec. Obst.* 32: 193 1921.
- Ney K. Winfield. A Tendon Transplant for Intrinsic Hand Muscle Paralysis. *Surg. Gynec. Obst.* 33: 342, 1921.
- Platt, Harry. The Pathogenesis and Treatment of Traumatic Neuritis of the Ulnar Nerve in the Post-Condylar Groove. *Brit. J. Surg.* 13: 400 1926.

OPERATIVE ORTHOPEDICS

- On the Peripheral Nerve Complications of Certain Fractures, J Bone & Joint Surg. 10 403 1923
- The Operative Treatment of Traumatic Ulnar Neuritis at the Elbow Surg. Gynec. Obst. 47 822, 1923.
- On the Peripheral Nerve Complications of Fractures and Dislocations of the Elbow The Robert Jones Birthday Volume London 1928 Oxford University Press, p. 193.
- Pollock L. J., and Davis L.: Peripheral Nerve Injuries, New York, 1933, Paul R. Hoeber Inc.
- Richter C. P.: Instructions for Using Cutaneous Resistance Recorder or Dermometer on Peripheral Nerve Injuries, Sympathectomies and Paravertebral Block, J Neurosurg 3 181 1946.
- Royle N. D.: An Operation for Paralysis of the Intrinsic Muscles of the Thumb, J A. M. A. 111 612, 1938.
- Seddon, H. J. The Use of Autogenous Grafts for the Repair of Large Gaps in Peripheral Nerves, Brit. J. Surg. 35 151 1947
- Spurling R. G., Lyons, W. R., Whitcomb, B. B., and Woodhall, B.: The Failure of Whole Fresh Homogenous Nerve Grafts in Man, J Neurosurg. 2 79, 1945.
- Spurling R. G., and Woodhall, B.: Experiences with Early Nerve Surgery in Peripheral Nerve Injuries, Ann. Surg. 123 731, 1946.
- Steindler, Arthur: Flexor Plasty of the Thumb in Thenar Paralysis, Surg. Gynec. Obst. 50 1005, 1930
- Stiles, Sir Harold J. Operative Treatment of Nerve Injuries Am. J. Orthop. Surg. 16 351, 1918
- Stookey Byron: Surgical and Mechanical Treatment of Peripheral Nerves, Philadelphia, 1922, W. B. Saunders Co.
- Thompson, T. C.: Orthopedic Measures for Use in Irreparable Nerve Injury J Internat. Coll. Surgeons 9 116, 1946.
- Watson Jones, R.: Primary Nerve Lesions in Injuries of the Elbow and Wrist, J Bone & Joint Surg. 12 121 1930
- Whitcomb B. B.: Separation at Suture Sites as Cause of Failure in Regeneration of Peripheral Nerves, J Neurosurg 3 309 1946.
- Whitman, Armitage: Congenital Elevation of Scapula and Paralysis of Serratus Magnus Muscle J A. M. A. 99 1332, 1932.
- Zachary R. B.: Tendon Transplantation for Radial Paralysis, Brit. J. Surg. 33 358 1946.

CHAPTER XII AMPUTATIONS

By

DONALD B. SLOCUM M.D.

In the proper sense, amputation is the removal of an extremity through the continuity of the bone and should be distinguished from disarticulation which is resection through a joint. For the purpose of simplicity both will be termed amputation in the general discussions which follow. It is the surgical amputation, rather than the congenital, with which the present text is concerned.

There are two main types of amputations—open and closed. *The open type* is a temporary amputation for the control of actual or potential infection. The surface of the wound is not covered with skin but is left open to facilitate drainage. This type must always be followed by a final surgical repair. *The closed type* is a final amputation performed for the purpose of creating a stump which may be used effectively with a prosthesis.

The object of the surgical amputation is to save the life or preserve the health of an individual by severing from the body a harmful extremity to improve function by removing all or part of a deformed or useless limb and substituting for it an artificial member which will be more satisfactory from the functional standpoint and occasionally to remove an unsightly part for purely cosmetic reasons. Only one condition absolutely demands amputation regardless of all other circumstances, and that is a loss of blood supply of the extremity. After nutrition is lost, the limb cannot survive being not only useless, but also a positive menace to life through the toxic products of tissue destruction which it will disseminate throughout the body. It must be removed. In the presence of a harmful extremity one must first ascertain that such a procedure will completely eradicate the source of trouble. Specific indications for removal on this basis are (1) The presence of a malignant tumor which cannot be eliminated by other means, or which, as a necrotic, infected, fungating mass, is a menace to health. (2) The presence of an uncontrolled infection or one which profoundly affects the general health. In the presence of an awkward deformed or useless extremity the surgeon must use his judgment in determining that such a procedure is advisable in preference to orthopedic reconstruction. Specific indications for amputation under these conditions are (1) congenital deformity (2) tissue destruction from trauma or infection, which is so extensive that function is limited or completely lost and (3) the presence of a benign tumor whose removal would create a defect which would destroy function. If, under these circumstances, there is some hope of partial restoration of function by protracted reconstructive measures, it is well to take into account the patient's economic status and mental stability as well. Frequently repeated surgery and prolonged hospitalization and convalescence will impose a financial

burden out of all proportion to the advantage gained, and all too often the treatment which must be carried out over a period of months or years will permanently affect the patient's mental balance. On the other hand amputation involves a mental hazard which some individuals are not able to surmount in this event other orthopedic measures would be preferable. It behooves the surgeon to consider these psychological aspects and to prepare the patient mentally and emotionally for amputation for here readjustment after surgery is more difficult than that following any other orthopedic operation. If an open amputation is to be performed it is especially important that the patient realize this is a temporary measure and further surgery must follow. He should be told that the involved part alone is affected that there are no hereditary effects, and that his family relationship will remain perfectly normal.

Much can be done in the way of occupational therapy to aid the amputee's rehabilitation, not the least of which is instruction in the use of an artificial limb. Though such appliances cannot functionally or aesthetically take the place of a lost extremity those for the lower extremity and forearm are good substitutes, and can be comfortably fitted if the amputation stump is well planned and created by careful, thoughtful surgery.

All amputations may be divided into two groups: minor and major. Minor amputations are those carried out through the metatarsals or at any level distal thereto in the foot, and those performed through the metacarpals, or at any site distal thereto in the hand. At these levels an artificial limb will not be worn and the stump should be so planned that as much of its original function as possible may be retained or recreated. Following a minor amputation of the foot the weight bearing surface should be capable of withstanding the trauma of stance and gait, and its shape should not cause discomfort by reason of bony prominences within the shoe. The hand, following minor amputation should be so reconstructed as not to be aesthetically offensive, so that its investing skin will not break down under the pressure of grasp and so its function will not be hampered by a painful scar.

Major amputations are those wherein a part or all of an extremity proximal to the metatarsals or the metacarpals is removed. Primarily they are designed for the use of an artificial limb. For this reason the surgeon must provide a stump which will be capable of activating a prosthesis and of withstanding the trauma of constant use year after year. Experience has shown that the stump at each level must conform to certain standards with regard to bone length, scar position, and general shape if the best results are to be obtained. Wound healing alone in a severed limb is not enough, and only too often a misconception on this point has led to the formation of stumps which are difficult or impossible to fit properly. So dependent is amputation surgery upon prosthetic requirements that a rudimentary knowledge of these appliances is necessary.

In the upper extremity the prosthesis and the stump bear no weight. The artificial arm is no substitute for the complicated neuromuscular functions of the normal arm but must be propelled in the desired position for gripping, lifting and pushing by the stump which acts as a lever arm. The artificial hand is of little functional value although the split hook mounted at the end of the

artificial limb provides a satisfactory grasp and hook action, its efficiency is also dependent upon the length of the stump and the power transmitted to it from the opposite shoulder or chest by means of a pull cord.

In the lower extremity the artificial limbs must carry the weight of the body in stance and gait. These are of two types (1) those which bear the body weight on the bottom of the socket, thus bringing the pressure against the end of the stump, and (2) those which bear weight on the upper regions of the socket, causing the pressure to fall upon a bony support, such as the metaphyseal flare of the upper tibia or the ischial tuberosity in the thigh stump.

It is readily apparent that the requirements of the amputation stump are dependent largely upon whether function is to be achieved with or without a prosthesis, and upon the level at which amputation is performed. The ideal levels of amputation are those which have been proved most functional without a prosthesis in the case of the minor amputations and with a prosthesis in the case of the major ones.

LEVELS OF AMPUTATION IN THE UPPER EXTREMITY

The Fingers

In amputations through the fingers, it is essential that as much of their length, mobility and muscle strength as possible be retained. If a fingertip is lost the bone end must be covered with a well-cushioned, tactile pad, by means of a full thickness skin graft or flap. A fingertip covered with thin or poorly nourished skin will heal by scar which will almost always be associated with pain, tenderness, and tissue breakdown. If amputation is carried out through the distal phalanx, the fingernails should be preserved if possible since they afford protection to the nail bed and facilitate the picking up of small objects, such as pins and coins. If amputation must be performed at a higher level in the fingers, the function of the affected digit and of the hand as a whole is the prime consideration. It should be remembered that the thumb being the chief participant in grasp and pinch, is the most important single digit. Of the fingers, the index and middle are the most important because of their strength, stability and relative proximity to the thumb. The ring and little fingers, with their wide range of motion at the carpometacarpal articulations, provide the mobility of the metacarpal arch. Proximal to the distal phalanx the site of amputation must be chosen with the idea of providing a satisfactory covering of skin over the end of the stump. Although interphalangeal disarticulation has often been viewed with disfavor it may be perfectly satisfactory when bulk and length are reduced through removal of articular cartilage to a point which prevents the stump from being unsightly, and from protruding beyond the neighboring fingers as they are flexed. In short stumps of the index and little fingers, removal at a higher level may be indicated when the remaining segment is awkward.

The index finger occupies a unique position in the hand. Because of its position, strength, and mobility in such varied actions as grip, wide grasp (such as picking up a basketball), and pinch, wherein it is apposed to the thumb, it is of greater functional importance than any other finger. Here especially length should be conserved. With even minor loss of length, the functions of the finger

are impaired if amputation is performed above the proximal interphalangeal joint, pinch and grasp are lost and only the stabilizing effect on the breadth of the hand remains. The middle finger substitutes for the shortened index finger in a measure, though the stump is then frequently in the way and subject to bruising. In laborers, this is unimportant as grasp and hook are the principal functions of the hand breadth and stability of the palm however are important.

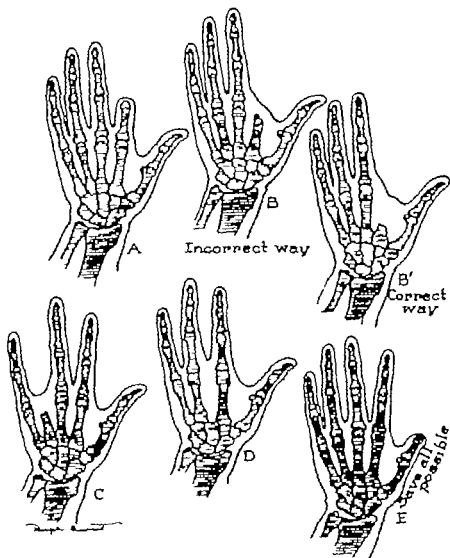

FIG. 555.—Amputations of hand. A Amputation proximal to middle finger joint of index finger eliminates pinch and hook. Increasing breadth of hand aids grasp but may form an impediment in web. B Amputation at this level of metacarpal presents obstacle in web and does not add to grasp because of instability accompanying loss of transverse metacarpal ligament. B' Correct method of amputation through index metacarpal. C Amputation proximal to third or fourth metacarpal head allows marked rotation of adjacent fingers. D Resection of third or fourth metacarpal with entire ray allows collapse of metacarpal head and prevents excessive rotation, although it narrows palm. E All possible length should be preserved in thumb. (From Stocum, D. B., and Pratt, D. R. *J Bone & Joint Surg.* 28: 534, 1946.)

For those whose occupation demands fine skill, the breadth of the palm is not a major consideration the maximum of agility and fine movement may be obtained by clearing the web space between the middle finger and thumb through amputation of the index finger at its base or disarticulation. The cosmetic result of this procedure is excellent. Amputation should never be performed distal to the base of the index metacarpal as the projecting end of the metacarpal bone is painful during grasp

Occasionally, both the index and middle fingers must be amputated through the metacarpals. In this event, the metacarpals should be resected at their bases to insure a satisfactory web between the remaining fingers and the thumb, and the suture line should be zigzagged to prevent secondary contracture. In amputation of the index, middle and ring fingers together the web space drops in a gradual arc from the fifth finger to the metacarpal head of the thumb. Any protruding ends of bone in this arc should be resected.

Amputation through the third or fourth metacarpal is seriously disabling. The stabilizing effect of the transverse metacarpal ligament on the palmar arch being lost, the neighboring fingers may rotate either toward or away from the amputated metacarpal during flexion, instead of pointing toward the tubercle of the navicular bone as they normally do. In this situation, excision of the entire metacarpal bone with collapse of the adjacent metacarpal heads, transplantation of an adjacent metacarpal bone to that of the amputated one, or a reconstructive bone graft is indicated.

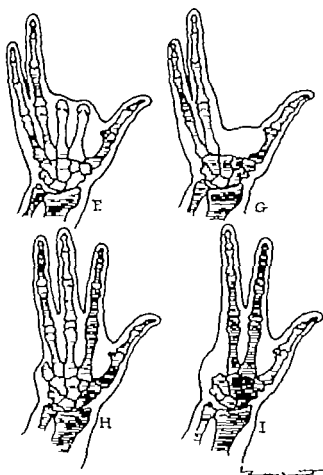

Fig. 486—Amputations of hand, continued. F, In amputations of index and middle fingers at or distal to proximal finger joints, all possible length should be saved to maintain breadth of palm for grasp. G, In amputation of index and middle metacarpals proximal to their heads, section of bone should be carried out through metacarpal bases, thereby providing ideal web between thumb and ring finger. Occasionally amputation will be necessary at level of carpometacarpal joint to effect skin closure. H, In amputation of fifth metacarpal, preserve as much length as possible. I, In amputation of 4th and 5th metacarpals, preserve maximum length. (From Bloccus, D. R., and Pratt, D. R. *J Bone & Joint Surg.* 26: 525, 1944.)

On the ulnar side of the hand, if the fifth metacarpal alone is to be resected, its length should be preserved in so far as possible in order to better stabilize the palm of the hand and leave a base for the attachment of the adjacent in

trinsic muscles. If the cosmetic effect alone is considered, resection at a higher level will afford a smoother contour. If the fourth and fifth metacarpals are amputated together the fifth should be left slightly shorter than the fourth to provide a more even contour.

In amputation of the thumb especially, all possible length must be conserved. The thumb should never be amputated if it can be preserved by orthopedic reconstruction. An adequate covering may be provided by a skin graft or transplant. In performing plastic operations, anesthetic skin should not be allowed to remain in the tactile and pressure areas. Following amputation above the head of the proximal phalanx, function may be improved by deepening the web between the thumb and index finger to a point which permits effective consummation of the grasp. Amputation proximal to the metacarpal head makes the hand useless save for hook or push action. In rare cases, transplant of the index finger to the thumb may be indicated. The reconstruction of a new thumb from a tube graft containing a piece of tibial bone is seldom desirable or successful.

Multiple amputation of all digits at the metacarpophalangeal joints results in a so-called 'mitten hand.' Such a hand serves only for pushing and for a limited amount of hook action afforded by flexion of the wrist. Here, phalangization may be accomplished by removal of the second and third metacarpals, together with the capitate bone, and by plastic closure of the defect. This creates a bifid stump which although unsightly, permits a limited amount of pincher action and is valuable in those cases where prehension is absolutely essential.

The Wrist

Disarticulation of the wrist and amputation through the carpus have two definite advantages over forearm amputation. First there is no elbow joint in the prosthesis, such as is found in the one adaptable to the forearm, and no cuff above the elbow to limit flexion or to cause discomfort in the antecubital space. Second, the arm retains pronation and supination, which materially facilitates the use of the prosthesis. To be satisfactory the stump must be covered with palmar skin, must have no protruding bony prominences, the radioulnar joint must be intact, and the vascularity and sensation of the stump must be unimpaired. If these criteria cannot be fulfilled, amputation should be performed at the ideal level in the forearm. The prosthesis for amputation at this level is difficult to fit. It consists of a molded leather cuff reinforced by a U-shaped steel and mounted by an attachment to receive the artificial hook or hand.

The Forearm

Amputations within the lower third of the forearm are usually unsatisfactory as the circulation is poor, the underlying soft tissue is largely tendinous and fascial, and the skin is thin and poorly padded. Frequently, therefore, the stumps become cold, tender and cyanotic and thus are not readily adaptable to the prosthesis.

The ideal level for amputation in the forearm is the junction of the middle and lower thirds. The end of the stump is smoothly tapered, and the scar is terminal. Pronation and supination should be preserved in order to propel these movements in the newly developed forearm prostheses which contain a rotation

mechanism. At this level the length of the stump is adequate for powerful activation of the artificial limb, and the cuff is sufficiently low to preclude impingement upon the anterior aspect of the elbow joint. All possible length should be saved above this level, short forearm stumps are less effective in activating the prosthesis and are difficult to fit. Fortunately, improved fitting methods and the surgical excision of the distal one inch of the biceps tendon have made possible the fitting of stumps only one and one half inches in length.

As to the prosthesis, the majority of existing commercial models consist of a rigid shell which fits directly over the amputated forearm and produces no pressure over the end of the stump. The sides of the shell are mounted by steels which pass upward through elbow joints to be fixed to a cuff about the upper arm. Distally they pass over the end of the socket where the hook or artificial hand is mounted.

The Elbow

Disarticulation of the elbow is a poor operation in that the long, bulbous stump is difficult to fit with a prosthesis and allows no room for the mechanism of the artificial elbow unless the upper arm piece of the prosthesis extends below its normal level. The advocates of amputation at this level point out the fact that the expanded distal end of the humerus affords a better grip for the socket of the artificial limb.

Upper Arm

The supracondylar region is the ideal site for amputation above the elbow, since it may be fitted best with the standard prostheses. Above this level the stump should be as long as possible. A stump which does not extend more than two inches below the axillary fold is of no functional use. Even above this level however, the length of the stump should be conserved in order that the contour of the shoulder may be maintained. The prosthesis for the arm amputated above the elbow consists of an upper arm piece and a forearm piece connected by an elbow joint which may be fixed in several positions. The socket of the upper arm piece is a rigid cylinder, somewhat triangular in shape, extending to the axilla on the inside and several inches higher laterally, over the deltoid region. It is powered by a single control cord.

Shoulder Disarticulation

Disarticulation of the shoulder should be carried out only when removal of the head of the humerus is indicated.

Forequarter Amputation

Forequarter amputation is a mutilating procedure, and is performed solely for malignant growths. Prostheses are not practical at these levels, although a light shell is often worn in forequarter amputation to disguise the sloping contour of the thorax.

Amputations of the upper extremity tend to produce a deformity of the spine in proportion to the height of amputation. The reasons for this are first, loss of the weight of the limb; second atrophy of the muscles incident to loss of function; and third the overdevelopment of the opposite limb. Since the swing of the arm is lost, the normal rhythm of gait is also disturbed.

LEVELS OF AMPUTATION IN THE LOWER EXTREMITY

The functions of the lower extremity stump and prosthesis are walking and static weight bearing. The type of skin covering, the placement of the scar and the bony base of the weight-bearing area are chosen with consideration for these functions. The surgeon must try to simulate the ideal broad weight-bearing surface on the plantar aspect of the foot. As mentioned above, the lower extremity stumps bear weight either on the end of the stump on the metaphyseal flare of the tibia or on the *achil*l tuberosity depending upon the level at which amputation is carried out. In any case, the skin overlying the weight bearing surface should be capable of withstanding pressure. Rogers has pointed out that the only tissues which are normally subjected to pressure are (1) finely trabeculated cancellous bone surrounded by a thin cortex and covered by hyaline cartilage or adherent periosteum (2) tendinous origins or insertions of muscles and (3) the secretory pouches such as joints and bursa. These must be covered by areolar tissue and skin of a congenitally specialized variety so arranged that the suture line and subsequent scar will fall well away from the pressure area. It is evident that the larger the weight bearing area, the wider the distribution of the load and the better the tolerance of the overlying skin. The bony base of the bearing surface must be broad and smooth, with rounded margins. These requirements limit the use of the end-bearing stump to the distal end of the femur the distal end of the tibia, and the calcaneus. The latter has certain prosthetic objections which restrict its use to the exceptional case.

The Foot

In amputations of the forefoot length should be conserved, in so far as possible, to the bases of the metatarsal bones. Amputation of the great toe does not materially affect standing or walking at a normal pace. If the patient walks rapidly or runs, however a limp appears because of the loss of 'take-off' from the great toe. Amputation of the second toe invariably is followed by a severe hallux valgus, from the tendency of this digit to drift toward the third in order to fill the gap left by amputation. Amputation of any of the other toes causes little disturbance. Of these the fifth is most frequently removed the usual indication being overriding upon the fourth toe. Here, amputation may be performed with impunity and is usually preferred to reconstructive procedures because of its simplicity and finality. Amputation of all toes causes little disturbance in ordinary slow walking but becomes manifest during more rapid gait and when spring and resilience of the foot is required. It also interferes with the actions of squatting and tiptoeing. Usually no prosthesis is required at this level although the shoe may be stuffed at the points normally occupied by the toes.

Amputation through the metatarsal bones is disabling in proportion to the height of the amputation. The loss of 'take-off' in the absence of a positive fulcrum in the ball of the foot is chiefly responsible for this impediment in gait. As a rule, patients use either a stuffed shoe with a spring steel band running longitudinally in the sole or simply a thick soled shoe. The prosthetic insole which some prefer is chiefly valuable in keeping the leather about the vamp of the shoe from rubbing on the dorsal skin.

Amputation at the tarsometatarsal joints (Lisfranc's amputation) is the highest which allows any function of the foot. Even here, the awkwardness in walking, from the loss of support and push-off, is so disabling that amputation at a higher level may be required.

Amputation at the level of the mid tarsal joint (Chopart's amputation) has long been in disrepute because of the development of a severe equinovalgus deformity which is incompatible with walking and standing. This arises from loss of the anterior supporting surface of the forefoot, and the unopposed action of the gastrocnemius-soleus muscle. With the exception of those which incorporate arthrodesis of the calcaneus to the tibia, the remainder of the amputations through the tarsus are equally unsatisfactory.

The Ankle

Amputations about the ankle joint must not only fulfill the requirements of an end bearing stump but leave adequate space between the end of the stump and the ground for the construction of the ankle joint mechanism of the artificial foot.

The Syme procedure meets these requirements better than any other amputation in this region. The bone level is at the distal end of the tibia one fourth inch above the ankle joint and the tough durable skin of the heel flap provides normal weight bearing skin. When a Syme amputation is good, it is the most satisfactory functional level in the lower extremity though there apparently is no middle ground for evaluation. The stump is either good or bad, and if bad, the extremity must be amputated at a higher level. The principal objection to this level is its appearance. The prosthesis must pass around the flare of the distal tibial metaphysis, which is covered with heavy plantar skin, and thus is rather large and bulky. For this reason, it is not recommended in women. The prosthesis itself consists of a molded leather socket with supporting steel on each side which passes to the bottom of the socket and is fixed to a foot piece. The bulbous end of the Syme stump provides sufficient fixation and no harness is required above the knee.

The Boyd amputation is the method of choice when a prosthesis is not to be used. This is carried out on the principle of talectomy forward shift of the calcaneus, and calcaneotibial arthrodesis. This procedure affords a little more length than the Syme amputation and a broader weight bearing surface. An elephant boot type of prosthesis, rather than the conventional type with a foot piece is used. Attempts have been made to fit these stumps with a conventional artificial limb. The most successful results are obtained by the insertion of a wooden block beneath the socket of the artificial limb and increasing the break in the mid tarsal joint of the prosthetic foot until flexion is satisfactory. The artificial foot is then similar to the human foot following arthrodesis of the ankle joint with compensatory motion in the mid tarsal joint.

Vasconcelos has described an amputation which involves an arthrodesis between the tibiotalar and tibiocalcaneal joint, with resection of the inferior portion of the calcaneus. The weight is borne on the heel pad through the arthrodesed segments.

The Pirogoff amputation involves arthrodesis between the calcaneus and tibia following the vertical section and removal of the anterior part of the

calcaneus. The heel flap is rotated forward and upward 90 degrees until the raw surface of the calcaneus meets the denuded distal end of the tibia. The two latter types of amputations have no advantage over the Boyd method, and technically are somewhat more difficult.

The Leg

The ideal amputation below the knee is carried out at a point six inches below the medial tibial condyle. The length of the bone may be varied between five and seven inches, depending upon whether the individual is tall or short. Stumps of this length afford an excellent lever arm, good skin, and adequate circulation. They also fit well in a prosthesis. Stumps extending into the lower third of the leg are poorly adapted to a prosthesis, and frequently break down because of poor circulation. In the prosthesis, the weight is carried on the flare of the upper end of the tibia. If the amputation stump is not ideal a part of this weight may be transferred to the ischial tuberosity by extension of the thigh corset.

If the bone length of the below-knee amputation stump is less than five inches, it becomes progressively inefficient. In stumps shorter than three and one-half inches, the fibula, together with any additional muscle bulk should always be removed, that the stump may fit better within the socket of the artificial limb. In short below knee amputations (two to three inches of bone length) section of the medial hamstrings will allow the stump to fall within the socket for an additional inch or more.

If the short below knee stump cannot be fitted satisfactorily by the conventional methods the stump may be flexed to 90 degrees and fitted by a prosthesis which incorporates end-bearing. The prosthesis itself consists of a large molded leather cuff extending from the end of the stump to the upper part of the thigh with steels extending downward to hinge at the level of the knee joint and connecting the thigh corset with the hinge piece of the artificial limb. This is the modern equivalent of the peg leg prosthesis which has been used since the earliest times. This bent-knee stump is one of the most durable in the lower extremity and permits satisfactory walking.

Disarticulation of the Knee

Although the knee joint is not considered a favorable site for amputation, Rogers and Alldredge have demonstrated that it may occasionally give excellent results. To be satisfactory the skin cover must be excellent, and no undue bony prominences must remain. The artificial limb must be extremely well fitted otherwise, a breakdown will ensue.

The Thigh

The end bearing amputation at the distal end of the femur is satisfactory if the end of the stump is covered by suitable weight bearing integument overlying a broad, smooth bony base. This level provides a long lever arm and a direct end bearing surface, and eliminates pressure from the prosthesis on the perineum. For these reasons, it is preferable to amputation at a higher level. Its only disadvantage is that the knee joint is somewhat bulky and the hinges

of the prosthesis do not incorporate friction to control the rapid swing of the shin during gait. These amputations may be divided into two categories: the tendoplastie, wherein weight is transmitted to the distal end of the femur through a layer of tendinous tissue, and the osteoplastie wherein pressure is transmitted through a bone (patella) which is arthrodesed to the distal end of the femur.

The ischial bearing above the knee amputation should be at least four or five inches above the joint line of the knee. This affords the minimum of clearance required in the sitting of the artificial joint and provides a lever arm measuring ten to twelve inches below the tip of the greater trochanter, depending upon the height of the individual. Thus, the patient has excellent control of the stump in all directions. The adductor muscles of the hip which insert throughout the length of the femur shaft are sufficiently powerful to counterbalance the effect of the strong abductor. In longer stumps the circulation is often poor and the skin overlying the end may rub against the knee block thus becoming bruised and abraded. This irritation can be avoided only by dropping the knee mechanism of the limb to a lower level, where it will protrude beyond the normal knee in the sitting position. In shorter stumps, muscle balance is lost and control of the stump is less efficient. An extremely short stump is difficult to contain within the socket of the prosthesis. It should be tailored as thin as possible since any redundant soft tissue will further complicate fitting. Any thigh stump extending less than two inches below the perineum cannot be fitted.

The Hip

Amputations about the hip are those wherein the limb is lost through the thigh above the level of the lesser trochanter. The length of the bone should be conserved so far as possible. The socket of the artificial limb which is shaped somewhat like a quarter hemisphere, is fitted with the remaining stump flexed to a right angle. The weight is thus carried on the ischial tuberosity. If bone remains within the stump it will form a protrusion which is grasped by the contours of the socket, and will aid in retaining and controlling the limb. A disarticulation which presents a smooth rather than an irregular contour is never indicated except for the removal of a tumor or disease process.

Hindquarter disarticulation is carried out by division of the pelvis through the symphysis pubis anteriorly and through either the ilium or sacrum adjacent to the sacroiliac joint posteriorly. A long posterolateral flap is used. Such a severe, shocking procedure is justified only in the presence of a malignancy and then only if one may reasonably expect to eradicate the disease. The use of an artificial limb is seldom practicable although they have been constructed in a few cases, being similar in type to the tilting table prosthesis.

CLOSED AMPUTATION

The Principles of Amputation Technic.—The trend in amputation surgery within recent years has been toward simplification of technic and better shaping of the amputation stump to fit within the socket of the artificial limb. Progress has been manifested in the application of sound surgical principles rather than in the development of new operations and technics. An appreciation of the importance of meticulous attention to detail and the gentle handling of tissues

is incumbent upon the surgeon who is actuated by the desire for perfection. The following suggestions will serve as a guide to the principles of final amputation

1 A clean operative field is essential. The skin must be free of foreign material, crusts, and blemishes. If a fresh open wound is to be closed, the requirements for closure of wounds in general must be fulfilled, namely every effort must be made to prevent contamination and destruction of tissue. Old open wounds must present a clean, firm, cherry red granulating surface. The latter are usually prepared by debridement and elimination of all deep infections, followed by dakinization, whirlpool baths, and saline packs. These open granulating surfaces need not be covered with temporary skin grafts. Through out the operation itself, a strict aseptic technic must be followed.

2. A tourniquet is applied routinely, except in peripheral vascular disease. This insures a clean operative field and minimizes blood loss. Prior to the application of the tourniquet, an elastic bandage may be used to express the blood from the extremity, provided spread of infection or a malignant growth will not be affected by its use.

3 The most important feature of amputation is the provision of a good skin covering over the end of the stump. The skin must have normal sensation and mobility and an adequate amount of subcutaneous fat. The healed surgical scar should be flat thin and nonadherent. It should always be placed where least subject to pressure or tension. Skin flaps should be sewn under normal tension. Tight flaps tend to break down because of avascularity and tension while loose redundant folds of skin fit poorly in a prosthesis. The flaps should be cut so that their combined length is equal to the diameter of the limb at the point of amputation. The incision should start at the bone level or slightly above it. The following general rules regarding the length of the flap may be laid down.

a In the upper extremity all amputations above the level of the wrist should be performed with anterior and posterior flaps of equal length. This allows the operative scar to fall in the terminal position, where it will not be affected by pressure from the prosthesis on the sides of the stump. In amputations distal to the wrist, a long anterior and short posterior flap should be provided in order that the thick tough palmar skin may be utilized as a covering for the end of the stump.

b Amputations about the hip are performed through racquet incisions so placed that the scar falls to the anterior or lateral aspects of the stump. This keeps the scar well away from the weight bearing ischial tuberosity and reduces the danger of fecal contamination in the immediate postoperative period.

c In thigh amputation, the length of the flaps will vary according to the technic employed. Flaps of equal length are used by those who prefer the position of the scar immediately behind the bone end, while others prefer an anterior flap one inch longer than the posterior that the scar may be one inch above the bone end. I prefer the latter method.

d. The end bearing amputations of the distal end of the femur necessitate a long anterior or short posterior flap so the suture line may lie posteriorly and immediately above the weight-bearing end of the stump.

e In the below the-knee amputations, anterior and posterior flaps of equal length allow the scar to lie transversely immediately behind the tibia. The

anterior flap should be about one half inch longer than the posterior, adhesions to the bone end are better avoided by this slight additional length. All scars on the sides of the stump should be avoided whenever possible.

f In the Syme amputation, a long posterior heel flap is used in order to place the scar anteriorly above the weight bearing area. It should be emphasized that the foregoing flap lengths and suture line positions, although ideal, should not be employed at the sacrifice of valuable bone length. A plastic rearrangement of the skin will usually permit closure in a manner which will reduce the effect of pressure to a minimum degree.

4 The muscles are divided just distal to the saw line in order that after retraction they will remain at this level. When a flap of tendon or muscle is to be cut in the same configuration as a skin flap, no effort is made to separate the two. Examples of this are found in the tendoplastic amputations about the knee, and the large deltoid flap in amputations about the shoulder. Fascial flaps are valuable in grouping the cut muscles about the sides of the bone. Large bulky muscle masses should never be placed over the bone end.

5 The periosteum is divided by sharp dissection at the bone level. No attempt is made to remove a one-fourth inch periosteal cuff above that site. The bone is divided transversely to its longitudinal axis in all but the end bearing amputations. In the latter the bone is divided so the end lies parallel to the ground if the patient is assumed to be in the standing position. Following division of the bone all sharp or projecting bony prominences should be removed, and the end smoothed with a file. Finally bone dust is irrigated from the wound with normal saline.

6 Nerves are isolated pulled down gently, and sectioned cleanly with a knife, then allowed to retract above the end of the bone. Strong tugging and pulling upon the nerves are strictly avoided. Painful neuromata and phantom pain in the limb are less likely when the nerves are treated in this manner than when they are injected or closed by a special plastic technic, or when the ends are buried within the bone.

7 The major vessels are isolated and doubly ligated with plain catgut, and the minor vessels are ligated with a single strand of fine catgut. Thereafter the tourniquet is removed, and hemostasis completed.

8 The skin flaps are approximated with interrupted skin sutures. No tension sutures are used otherwise ischemia of the skin near the suture line may follow.

9 Following operation, a drain should be placed in the wound when muscle has been extensively cross-sectioned to minimize the formation of hematoma. The wound is now covered with a dry dressing and the latter is held in position by an elastic compression bandage wrapped over sheet wadding to distribute the pressure. Bony prominences, such as the crest of the tibia are always padded well to prevent localized sloughing of the skin from pressure. Smooth even compression serves to minimize the postoperative edema, eliminate dead space and mold the stump. The patient is placed at absolute bed rest with the limb elevated until healing takes place. Plaster splints are used in below knee amputations to insure tissue rest and prevent flexion contractures of the knee. The dressings are removed after forty-eight to seventy two hours, and the drain is withdrawn. The wound is not again disturbed until the twelfth or fourteenth

day at that time the skin sutures are removed. If the wound is well healed stump and general body exercises are instituted to prepare the patient for the artificial limb. Elastic bandaging of the stump is continued until maximum shrinkage has taken place. An artificial limb is fitted when the stump is free from edema, pain and tenderness, and the skin is soft and pliable. This requires a minimum of eight to twelve weeks.

TECHNICS OF CLOSED AMPUTATION

Fingertip Amputations

The sliding flap maintains sensation and is thus preferable to free skin grafts for covering.

The involved finger or fingers should be thoroughly cleansed, including the area from which the sliding flap is to be taken. The wound is then debrided, all loose skin tags being severed and the bone being smoothed and leveled to the surface of the wound. The skin flap is transferred to the denuded area and fixed with several fine interrupted sutures. If a sliding flap cannot be used the free full thickness graft is the preferred alternate, in that sensation is frequently re-established within the graft, and it provides far better padding than the split thickness type. The free graft is more desirable than the flap graft which originates usually from the thenar eminence or the abdomen. If the finger is tied to the donor site, the patient may inadvertently pull the digit away with a disastrous result.

Amputation Through the Finger

Removal of a portion of the finger distal to the upper portion of the proximal phalanx is carried out through a long palmar and a short dorsal incision. Above that level a short dorsal racquet incision is used.

Amputation of the Fingers Distal to the Proximal Portion of the Proximal Phalanx in the Clean Field—The incision is begun at the bone level. The palmar flap should be equal in length to the transverse diameter of the finger while the dorsal flap is approximately half this length. This prevents undue tension at the scar line, and a consequent breakdown of the wound or limitation of motion after healing. If 'dog ears' are present at the lateral borders of the suture line at the time of closure, they may be removed by V plastic incision. The finger is held in extension when the palmar flap is cut, and flexion when the dorsal flap is cut. The extensor tendons are next sectioned to retract to the bone level. The flexor tendons are sectioned to retract above the level of the transverse carpal ligament of the wrist to prevent adhesions to adjacent tendons. Section is accomplished while the wrist and finger are held in acute flexion and strong traction is applied to the tendon. The distal phalanx is extended by intrinsic muscles and flexed by the flexor profundus, the middle phalanx is extended by the intrinsic muscles and flexed by the flexor sublimis and the proximal phalanx is extended by the common extensors and flexed by the lumbricals. Thus, each section of the finger has its own motor supply, and suture of the tendons over the stump end is unnecessary; in fact, this is poor policy in that flexion or extension contracture may follow. The bone is next sectioned at the desired level, preferably with a saw. The nutcracker action of

a rongeur or bone biting forceps will frequently produce a fracture. The significant digital nerves which lie at each side of the finger are isolated, drawn down, sectioned, then tucked upward within the nerve bed. The skin flaps are approximated and fixed with interrupted sutures.

Amputation Through the Proximal Portion of the Proximal Phalanx.—A short, dorsal racquet incision is employed beginning at the level of the joint line and proceeding downward to swing around the finger at the level of the proximal flexor crease and joins the dorsal incision. The extensor tendon is sectioned, the flexor tendons are drawn strongly downward and sectioned to fall above the transverse carpal ligament, and the nerves are isolated, sectioned and tucked up within the lumbrical canal away from the end of the wound. Following bone section the racquet incision is closed by interrupted suture.

Disarticulation of the Fingers.—When disarticulation rather than amputation through the continuity of the bone is performed, the technic is essentially the same, except for the bone section. Here the capsule is divided first over the dorsum while the finger is held in acute flexion. The line of capsular incision then follows circumferentially around the joint. Removal of the articular cartilage from the end of the phalanx is usually desirable to insure better healing and to reduce the size of the stump.

Amputation in the Freshly Injured Hand.—In the freshly injured hand the technic is somewhat different. The skin flaps are fashioned according to their availability. The tendons are sectioned so as to prevent retraction above the level of the wound and ascending infection in the tendon sheaths.

AMPUTATION THROUGH THE METACARPAL BONE

Amputation through the metacarpal bone is performed through a long dorsal, racquet incision beginning at the base of the bone and continuing downward and around the base of the finger at the level of the proximal flexor crease. When the index metacarpal is to be sectioned the queue or longitudinal portion of the incision passes along the ulnar side of the bone. To expose the third and fourth metacarpals, the incision is placed over the mid portion of these bones. The approach to the fifth metacarpal passes along its radial side. The extensor tendon to the involved finger is then cut. The metacarpal bone is sectioned extra-periosteally at the desired level and removed. The incision is deepened to the flexor tendon, the latter is drawn down, and with the wrist in flexion is sectioned so it will retract above the transverse carpal ligament. The remaining soft tissues are collapsed into the defect created and the metacarpal heads of the two adjacent fingers are approximated and fixed with a catgut suture. In the middle and ring fingers, the defect created may be filled by transplantation of the adjacent index or ring finger with its metacarpal, or the defect may be filled by a bone graft from the fifth metatarsal bone of the foot. If the latter method is used the entire metacarpal shaft is not removed.

AMPUTATION THROUGH THE CARPUS

In amputation through the carpus a long palmar and a short, dorsal flap in the ratio of 2:1 is necessary. The skin flap is dissected upward to expose the soft tissues to the proper bone level. The extensors and flexors of the fingers

are drawn down and sectioned so they will retract upward into the forearm while the flexors and extensors of the wrist are reflected upward above the bone level and later reattached to the end of the bone at the most distal convenient point in line with their normal insertions. The large median and ulnar nerves and the fine filaments of the radial nerve are drawn downward and sectioned to retract above the carpus. Division of soft tissues to the bone level is now completed. The bone is then divided with a saw and fashioned to form a smooth rounded contour with no projecting bony eminences. Under normal tension, the skin flaps are approximated over the bone end by interrupted sutures.

DISARTICULATION OF THE WRIST

The skin incision is begun at a level one-half inch below the styloid processes, and is carried down over the palm and dorsum of the hand to form a long anterior flap of palmar skin and a short dorsal flap. These flaps are reflected upward to expose the radiocarpal joint. The radial and ulnar arteries are identified, sectioned, and doubly ligated. The median, ulnar and radial nerves are drawn down gently and sectioned so as to fall above the level of the wrist joint. The remainder of the soft tissues are divided starting at the radial side of the wrist and progressing toward the ulna until the wrist and hand are freed. The cartilage overlying the end of the radius and the radio-ulnar joint are not disturbed. The prominences of the styloid processes may be removed if they project unduly. The skin flaps are approximated by interrupted sutures.

AMPUTATION THROUGH THE FOREARM

At the Ideal Level.—The forearm is placed upon an arm board by the side of the operating table, in a position midway between supination and pronation. Anterior and posterior skin flaps of equal length are cut beginning at the bone level. The underlying muscle fascia is exposed, cut in a pattern similar to the skin flap, and reflected upward. The radial, ulnar and median nerves are identified and sectioned to fall above the bone level. The muscles are sectioned transversely to fall at the intended bone level. The two fascial flaps are now approximated with fine catgut sutures, and the wound is closed by approximating the two equal skin flaps with interrupted suture.

Some surgeons prefer not to use formal fascial flaps, simply sectioning the fascia and muscle immediately distal to the bone end following its division. Still others prefer to cover the bone end by muscle and fascia. This is done by the use of a long anterior flap consisting of the flexor sublimis and its investing fascia. The remainder of the soft tissues are divided transversely at the bone level. Following bone section, the muscle flap is sutured to the dorsal muscle fascia. Because of the excessive bulk, the entire anterior muscle mass should never be placed over the end of the bone. The periosteum is now sectioned in a circular dissection, and the bone divided immediately below the periosteal incision. The median, ulnar and radial nerves are isolated, drawn down gently and sectioned at a point which will permit them to fall above the bone end. The major vessels are carefully isolated and ligated. The skin is approximated with skin sutures under normal skin tension.

Through the Upper Third of the Forearm.—An anterior and posterior skin flap is preferred if this is not convenient, however any available skin may be

utilized. A fascial flap from the investing muscle fascia of sufficient length to cover the end of the stump, is desirable. The bones are sectioned transversely in the usual manner. All excess muscle bulk is removed by careful trimming so that the stump will taper after closure. If the end of the stump is not one and one half inches below the insertion of the biceps tendon it cannot be retained in a prosthesis. Under these circumstances, the distal one inch of the biceps tendon is resected as advised by Blair and Morris.

AMPUTATION THROUGH THE HUMERUS

Through the Supracondylar Area.—Anterior and posterior flaps of equal length are employed starting at the point where the shaft of the humerus begins to merge into the humeral condyles. The muscles in the anterior aspect of the arm are sectioned one half inch distal to the saw line to retract to this point after

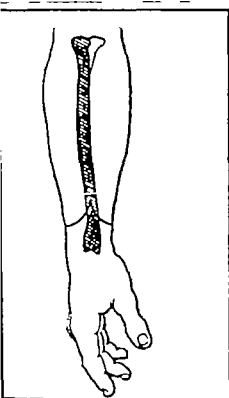

1 INCISION AND BONE LEVEL



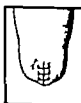

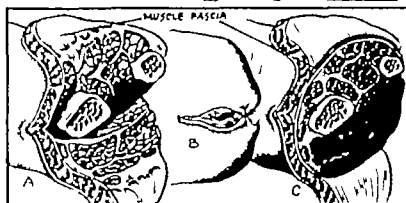

2 (A) FASCIAL CLOSURE

(C) SKIN CLOSURE ONLY



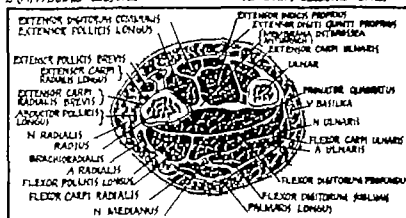

3 CROSS SECTION

4 COMPLETED AMPUTATION

Fig 567—Amputation through forearm at ideal level.

being divided. The flat expansion of the triceps tendon is cut at the level of the insertion of the olecranon. The soft tissues are reflected upward the periosteum is incised circumferentially just proximal to the intended bone level and the bone is divided transversely. The brachial artery is isolated and doubly ligated and the median ulnar and radial nerves are sectioned to fall above the bone end. The triceps tendon is brought forward and sutured to the brachialis and biceps. Skin flaps are approximated with interrupted sutures.

Between the Supracondylar Area and the Surgical Neck.—Anterior and posterior flaps of equal length are formed beginning at the intended bone level. The flaps may be modified in any manner necessary to effect a plastic closure, if it will afford additional length. The anterior muscles are sectioned more than the other level of the bone. Here the biceps muscle will contract more than the other muscles, and thus must be cut at a lower level. Posteriorly the triceps and its overlying fascia are sectioned about one and one half inches below the bone level, and beveled to form a thin myofascial flap. If the triceps is not available muscle fascia alone may be used. The nerves are isolated and sectioned to retract above the end of the stump. The major vessels are occluded by double ligature. The skin is then approximated by interrupted sutures.

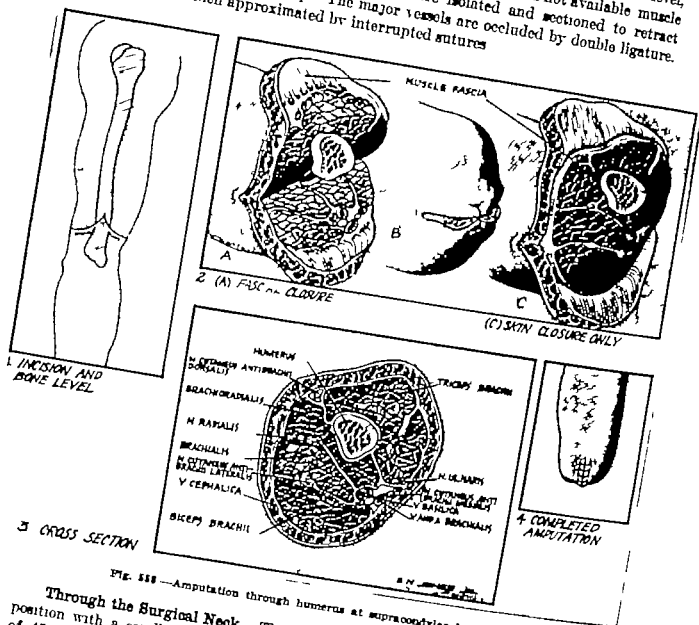

FIG. 588.—Amputation through humerus at supracondylar level.

Through the Surgical Neck.—The patient is placed in the dorsal decubitus position with a sandbag well beneath the shoulder so the back is at an angle of 45 degrees with the table. The skin incision is begun at the level of the coracoid process continued along the anterior border of the deltoid muscle downward to its insertion thence along the posterior aspect of the deltoid to the axillary fold. The two ends of the incision are connected by a second incision

passing through the axilla. The pectoralis major muscle is sectioned at its insertion and reflected medially. The interval between the pectoralis minor and coracobrachialis muscle is developed to expose the neurovascular bundle. The axillary artery and vein are sectioned immediately below the pectoralis minor muscle. The median, ulnar, radial, and subcutaneous nerves are next isolated, drawn down, and sectioned so that they fall above the pectoralis minor muscle. The deltoid muscle is then sectioned at its insertion and reflected upward together with its attached lateral skin flap; the teres major and latissimus dorsi muscles are sectioned near their insertions at the bicipital groove, and the humerus, biceps, triceps and coracobrachialis are cut at a point three-fourths of an inch distal to the saw line. The bone is now transected at the level of the humeral neck. The long head of the biceps and coracobrachialis is sutured over the cut end of the humerus while the pectoralis major is swung laterally and sutured to the inferior pole of the bone to be covered by the deltoid muscle. The skin flap with its underlying deltoid muscle is now tailored to accurate approximation, and fixed with interrupted skin sutures.

DISARTICULATION OF THE SHOULDER

The patient is placed in the dorsal decubitus position with a sandbag under the shoulder so the back is at a 45 degree angle to the table. The skin incision follows the deltoid border from the coracoid process downward to its insertion thence upward to the axillary fold. A second incision joins the two ends of the first incision at the level of the axillary fold. The interval between the coracobrachialis and the short head of the biceps is deepened to expose the neurovascular bundle. The axillary artery and vein are sectioned and doubly ligated as is the thoracoacromial artery if found within the field. The vessels are allowed to retract upward beneath the pectoralis minor. The median, ulnar and musculocutaneous nerves are then drawn down gently, injected with Novocain, and sectioned so they will fall at the same level. The coracobrachialis and short head of the biceps are next sectioned near their coracoid insertion and the deltoid muscle is detached from its insertion on the humerus and reflected upward to expose the capsule of the shoulder joint. The arm is now placed in internal rotation for section of the short rotator muscles and the posterior capsule then in extreme external rotation for incision of the anterior aspect of the capsule. The teres major and triceps muscles are sectioned near their insertions, and the inferior capsule is divided to complete the severance of the limb. All cut ends of the muscle are now reflected into the glenoid cavity and sutured in this position. The deltoid flap is brought downward and fixed just below the glenoid with several interrupted sutures. The skin is trimmed for accurate approximation, and the wound closed with interrupted sutures. A drain may be placed in the posterior inferior angle of the wound (Fig. 559).

FOREQUARTER AMPUTATION

The incision starts at the lateral border of the sternocleidomastoid muscle, follows the anterior aspect of the clavicle over the acromioclavicular joint, passes over the top of the shoulder to the spine of the scapula, and thence along its vertebral border to its angle. The lower limb of the incision begins in the middle third of the clavicle, passes downward in the groove between the deltoid



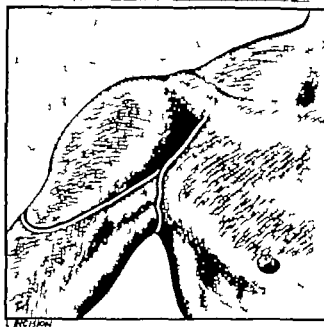

1 INCISION



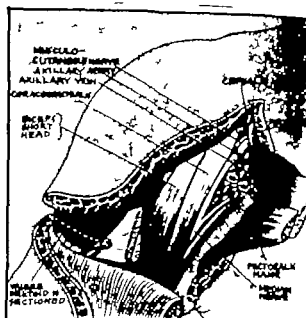

2 EXPOSURE AND SECTION OF NEURO-MUSCULAR BUNDLE



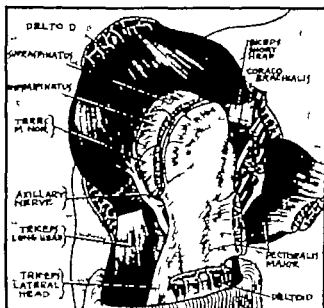

3 (A) SECTION OF DELTOID. (B) THE ARM IS PLACED IN INTERNAL ROTATION. (C) SECTION OF SUPRACAPITULUS, INFRACAPITULUS, TRICEPS (MAJOR), AND POSTERIOR CAPSULE. (D) SECTION OF CORACO-BRACHIALIS AND BICEPS AT CORACOID



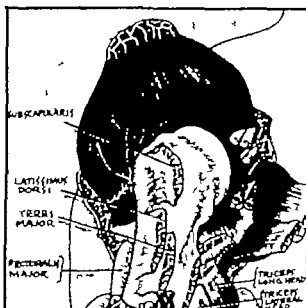

4 ARM PLACED IN EXTERNAL ROTATION THE SUBSCAPULARIS AND ANTERIOR CAPSULE SECTIONED



5 SUTURE OF ARTICLES IN GLENOID CAVITY



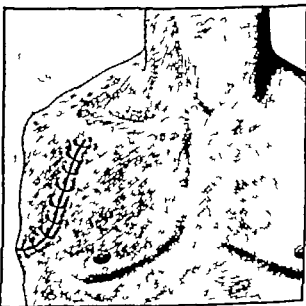

6 COMPLETED AMPUTATION



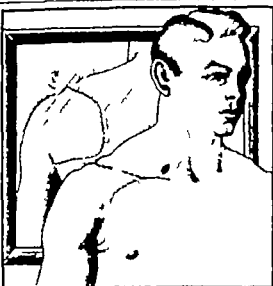

1 INCISION



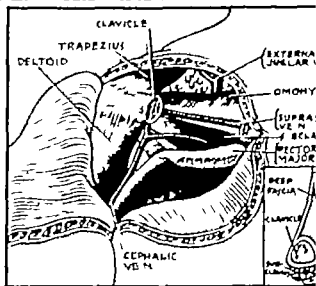

2 RESECTION OF CLAVICLE



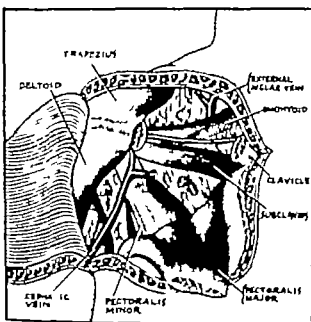

3 LIFTING THE PECTORAL LID



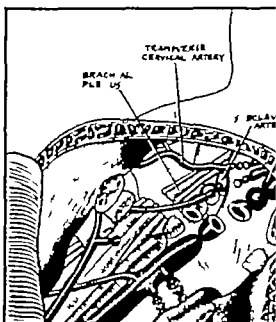

4 SECTION OF VESSELS AND NERVE AFTER INCISION AXILLARY FASCIA, AVULSION OF PECTORALIS & TORSION OF MEDIAL AND SUBCLAVICULAR



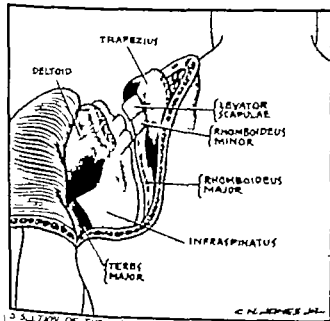

5 SECTION OF THE SUPPORTING MUSCLES OF THE SCAPULA



6 COMPLETED AMPUTATION

and pectoral muscles, to cross the axilla and join the upper incision at the angle of the scapula. The clavicular limb of the incision is now deepened to bone. The pectoralis major is resected from its clavicular origin and turned downward. The deep fascia overlying the upper border of the clavicle is divided close to the bone. The deep aspect of the clavicle is next freed by finger dissection and the use of a blunt curved dissector. The external jugular vein is retracted from the field, or, if in the way is sectioned. The bone is then divided at the outer border of the sternocleidomastoid muscle by means of a Gigli saw. The clavicle is lifted upward and removed by division of the acromioclavicular joint. The pectoralis major muscle is cut at its humeral insertion and the pectoralis minor at the coracoid to complete the exposure of the neurovascular bundle. The subclavian artery and vein are isolated and doubly ligated, and the brachial plexus is injected with Novocain and sectioned and allowed to retract upward. The latissimus dorsi and remaining soft tissues binding the shoulder girdle to the anterior chest wall are next sectioned to allow the limb to fall freely backward. The arm is now placed across the chest and held with gentle downward traction, while the remaining muscles fixing the shoulder to the scapula are divided as they are encountered, from above downward. The muscles still holding the scapula to the thorax are divided, starting with the trapezius muscle and continuing through the omohyoid levator anguli scapuli rhomboideus major and minor and serratus magnus. The extremity then falls free to be removed. To form additional padding the pectoralis major trapezius, and any other remaining muscular structures are sutured over the lateral chest wall. Flaps are brought together retrimmed and approximated with skin sutures. A drain is inserted into the wound and allowed to remain for forty-eight to seventy-two hours. Dry dressings are applied.

CINEPLASTIC AMPUTATION

A cineplastic amputation is one in which the stump is so formed that the patient may activate the prosthesis by a muscle motor within the muscles of the stump itself rather than by remote control from the opposite shoulder or thorax. The so-called motor is composed of (1) an inverted tube flap which has been drawn transversely through a muscle canal and affixed to the skin on the other side and (2) an ivory peg which is placed within the tube to transmit muscle power to the prosthesis by means of pull cords fastened to each side, thereby regulating the mechanism of the artificial hand. Although many types of cineplastic amputations have been devised, only those wherein the motor is placed within the muscle belly have proved satisfactory. This limits the location of the motors to the middle third of the anterior and posterior aspects of the arm or forearm or to the pectoral region. The surgical procedure necessary to form the motor is occasionally performed at the time of the final type amputation, though the writer feels that in order to avoid possible circulatory disturbances in the integument of the stump end, it is best carried out as a second stage after the wound has healed. On the same basis, only one motor should be placed on an arm or forearm stump at one operation. Before operation is undertaken the surgeon should be sure the stump is long enough to provide adequate excursion

Fig. 561.—Cineplastic amputation, whereby stump is so formed that patient may activate prosthesis by a muscle motor within muscles of stump, rather than by remote control from opposite shoulder.



ON



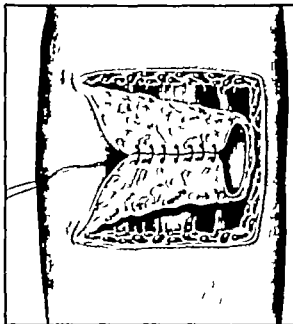

2 TUBE FORMATION



3 MUSCLE CANAL



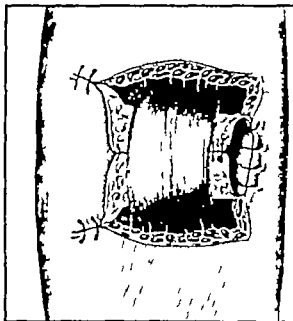

4 TUBE PASSED THRU THE CANAL AND SUTURED



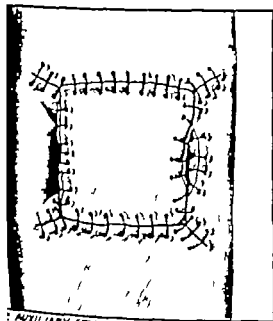

5 AUXILIARY SPLIT SKIN GRAFT



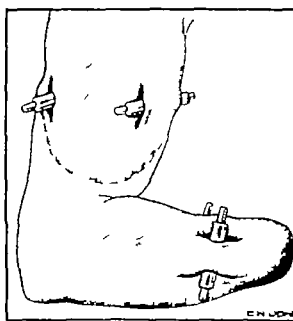

6 COMPLETED AMPUTATION ABOVE AND BELOW ELBOW WITH PEGS IN PLACE

ENJOY

of the muscle, that the muscle is sound, and that the overlying skin is normal and healthy. Further he should determine the course and location of the muscles to be utilized.

Technic.—A square skin flap is created on both the anterior and posterior aspects of the forearm or arm. (If in the pectoral region, only one flap is formed, over the pectoralis major.) The three cut edges of the flap and its attached base should be of equal length, each measuring not less than two inches. The incision is carried to the deep fascia and reflected backward over its base. The two free corners of the flap are approximated by a silk suture, permitting the subcutaneous fat to lie on the outside of the tube to be formed. A second suture is placed near the base of the flap. Tension is now exerted upon the silk sutures at each end of the tube, and the edges of the flap thus approximated are fixed by No. 000 plain catgut subcuticular sutures. Nonabsorbable sutures are not desirable, being difficult to remove after the tube is placed in the muscle canal. The muscle is grasped by the thumb and index finger and pierced transversely to form a tunnel or canal. By finger dissection or by the use of a special conical dilator the canal is expanded until one and one-fourth inches in diameter. The tube is then inserted into the canal and its unattached end is fixed to the skin on the other side of the defect by interrupted silk sutures. The angles at each end of the base of the flap are closed by several sutures, while the remaining defect is closed by the application of a split thickness free skin graft. The completed tube should be large enough to admit the little finger. A dry petrolatum jelly gauze and a dry dressing are applied. A plaster splint is preferably used to immobilize the extremity during the healing period. The stitches are removed between the eighth and twelfth day. After healing is complete, a peg is passed through the canal and exercises are instituted to strengthen the muscles and condition the skin of the canal to the peg.

THE LOWER EXTREMITY AMPUTATION THROUGH THE TOES

A long plantar and short dorsal skin flap are formed. The incision is begun at the intended bone level on the mid point of the medial side of the toe, and curved over the dorsal aspect, to end at a similar point on the lateral aspect. The plantar flap is slightly longer than the dorsoplantar diameter of the toe at the bone level, and is composed entirely of plantar skin. The skin flaps are dissected upward to the saw line. The flexor and extensor tendons are now sectioned and allowed to retract. The digital nerves are isolated, and sectioned to fall just above the bone end. A circumferential periosteal incision is then made the bone divided immediately below it, and the toe removed. The digital blood vessels are sectioned and tied with No. 000 catgut. A test fit of the skin flap is next made, and the excess tissue trimmed away. The wound is closed with interrupted sutures.

AMPUTATION AT THE BASE OF THE PROXIMAL PHALANX

The skin incision varies with the toe involved. In the great toe, a single long posterior-medial flap is formed. Beginning at the base of the dorsal aspect of the toe in the midline the incision is curved distally over the medial

and posterior medial aspects a distance slightly greater than the anteroposterior diameter of the digit. Thence, it courses proximally across the plantar surface to the web space. Upon closure, this flap is reflected laterally and sutured to the medial edge of the skin in the web space. In the second, third, and fourth toes, amputation is performed through a short, dorsal, racquet incision. The queue of the incision starts one centimeter above the metatarsophalangeal joint and passes downward to the level of the base of the proximal phalanx, where it divides to pass around the toe and cross the plantar surface at the level of the flexor crease. Following removal of the toe, this wound is closed by side-to-side approximation. In the fifth toe, a long lateral flap is formed, of sufficient length to cover the defect left by removal of the toe. Closure is effected by medial approximation of the flap to the skin in the web space. In each instance, after the incision is made, the flaps are reflected upward to the bone level. In the great toe, the tendons are sectioned, and the flexor and extensor tendons approximated to maintain the position of the sesamoid bones underlying the head of the first metatarsal. In the remainder of the toes, the tendons are simply drawn down, sectioned, and allowed to retract. The nerves are then identified and sectioned above the bone end, and the major blood vessels are ligated. The bone is sectioned at the desired level and the wound is closed by interrupted skin sutures.

DISARTICULATION AT THE METATARSOPHALANGEAL JOINT

Disarticulation of this joint is performed in the same manner as amputation through the base of the proximal phalanx, differing only in the level of the bone and the manner of its resection. The capsule of the metatarsophalangeal joint is identified with the toe in acute flexion, its dorsal side is sectioned first, the toe is then straightened and the remainder of the capsule is exposed and incised.

AMPUTATION OF A SINGLE METATARSAL

A dorsal, racquet incision is begun at the anticipated bone level, passed downward over the metatarsal shaft, thence through the web space across the flexor crease of the toes, and upward to join the point of origin. The soft tissues are divided to the bone. The tendons are pulled down and severed so as to retract above the bone level. The nerves are next divided in a manner to conserve sensation in the adjacent toes. The bone is then divided, bleeding controlled and the skin approximated with interrupted sutures.

TRANSMETATARSAL AMPUTATION

A long plantar and short, dorsal flap are used. The dorsal incision is begun at the level of the saw line on the anteromedial aspect and curved slightly below the level of intended section, to reach the mid point of the lateral side of the foot. The plantar incision is begun at a similar point and carried downward below the metatarsal heads. Because of the greater cross-sectional diameter to be covered with skin the incision is slightly longer on the medial than on the lateral side. Further the plantar flap should include the subcutaneous fat and a thin beveled layer of plantar muscles. After the flap is reflected upward to the saw line, the metatarsals are sectioned transversely the nerves are

sectioned to fall above the level of the bone and the tendons are divided and allowed to retract. The long plantar flap is now over the wound and is approximated to the dorsal flap. To prevent drop-foot, a posterior plaster splint is advisable following operation.

OBSOLETE AMPUTATIONS THROUGH THE FOOT

These operations include tarsometatarsal disarticulation, which has been discarded because of the equinus deformity which usually develops the Chopart's amputation, which is followed by a severe equinovalgus deformity and the Pirogoff amputation wherein the calcaneus is rotated forward to be fused to the tibia after vertical section in its mid portion.

SYME AMPUTATION

In the Syme amputation, a single, long posterior heel flap is utilized. Beginning at the most distal tip of the lateral malleolus, the incision passes across the front of the ankle joint at the level of the distal end of the tibia to a point one fingerbreadth below the tip of the medial malleolus. It then passes vertically downward at right angles to the bottom of the foot and crosses the sole to the lateral aspect, ending at the starting point. All structures are divided to the bone. The tarsus is next excised the foot is placed in strong plantar flexion, and the anterior capsule of the ankle joint divided. The supporting ligaments on each side of the ankle are divided by inserting a knife in the joint space between the malleoli and talus, and drawing the knife downward to section first the deltoid ligament on the medial side, and then the calcaneo-fibular ligament on the lateral side. To provide further equinus, a bone hook is now placed in the posterior aspect of the talus, and dissection proceeds posteriorly through division of the posterior capsule of the ankle joint. Dissection is carried back close to the bone along the superior surface of the calcaneus to the insertion of the tendo Achilles. The tendon is divided at its insertion in the posterior aspect of the calcaneus. The bone hook is now placed in the posterior aspect of the heel and the calcaneus is pulled into still further plantar flexion, as dissection continues on the undersurface of the calcaneus until the distal end of the plantar skin flap is reached. The entire foot, with the exception of the heel flap is removed. The heel flap is retracted backward and the soft tissue dissected away from the tibia and malleoli. The periosteum is incised circumferentially one-fourth inch above the joint line, and the bone is divided at this level so that the cut surface will be parallel to the ground if the patient is in a standing position. All sharp corners of the bone end are now rounded and smoothed. All visible tendons are then pulled down and sectioned to fall above the bone level. The medial and lateral plantar nerves are next dissected upward and divided above the bone end. The posterior tibial artery and vein are isolated and ligated just above the cut distal edge of the heel flap while the anterior tibial artery is ligated as it lies in the anterior flap. The heel flap is debrided of all remaining muscle and fascia, any excess subcutaneous fat is removed, and the flap is approximated to the anterior flap with interrupted sutures. Large, protruding tags of skin (dog ears) will be found at each end of the suture line. These should never be removed since they supply a large share of the blood

supply to the heel flap and disappear later under bandaging. A drain is placed in the angle of the wound to be left for forty-eight hours. The heel flap is now fixed with adhesive tape strips to prevent its drifting toward the posterior medial aspect of the stump. The sutures are removed at the end of fourteen days. Ace bandaging is continued for three to four weeks thereafter a walking cast is applied and maintained until shrinkage is complete.

BOYD AMPUTATION

A long plantar and short, dorsal flap are utilized. The incision is begun at the tip of the internal malleolus, passed over the dorsum of the foot at the level of the talonavicular joint and ended one fingerbreadth below the medial malleolus. From this point, the plantar incision is curved downward to cross

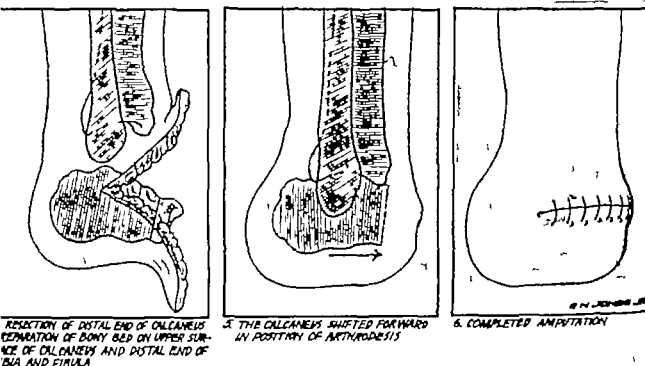

Fig. 562.—Boyd amputation with calcaneotibial fusion.

the sole of the foot at the level of the metatarsal bases, thence upward to the tip of the lateral malleolus. The ligamentous attachments of the calcaneus and tibia are divided by sharp dissection close to bone. The talus is then removed according to the Whitman technic. The anterior portion of the calcaneus is divided in the anteroposterior plane just distal to the peroneal tubercle, and the superior tibial and fibular articular surfaces of this bone are denuded of cartilage. These are then adapted for arthrodesis. Any tendons which present themselves in the wound are drawn down and sectioned. The medial and lateral plantar nerves are sectioned to prevent their being subject to pressure. The calcaneus is then shifted forward in its relationship with the ankle joint and mortised into position for arthrodesis, its undersurface being parallel with the ground. A Steinman pin may be passed upward through the heel to transfix the calcaneus to the tibia in this position. The skin flaps are approximated with

interrupted sutures. A drain is inserted, to be removed in forty-eight to seventy two hours. The stitches are removed on the fourteenth day. The internal fixation may be removed at the end of four weeks. The patient should not be allowed to bear weight upon the stump until the eighth week. A walking cast is then applied and maintained until arthrodesis is complete.

AMPUTATION THROUGH THE MIDDLE THIRD OF THE LEG

Technic (Carnes)—This amputation is performed with the patient in the supine position. An anterior skin flap slightly longer than the posterior is used. The principal feature of this amputation is that it can be carried out step by step with full vision from above. The desired bone length is measured from the anteromedial aspect of the tibial plateau adjacent to the patellar tendon. The length of the skin flap is determined by taking one-half of the anteroposterior diameter of the leg at this point, adding one-half centimeter to the anterior flap, and subtracting one-half centimeter from the posterior flap. This additional length for the anterior flap allows the scar line to fall transversely behind the posterior aspect of the tibia at the desired level. The skin incision begins at the intended level of the bone section, swings convexly downward, to end at a similar point on the opposite side of the leg. In crossing the tibial crest the incision is carried deeply marking the periosteum in order to establish a point for future measurement. The posterior flap incision is also convexed downward to the point previously measured. The incisions are carried to muscle fascia, then reflected upward to the level of bone division by sharp dissection. Because of its retraction, the skin flap cannot be used as a satisfactory measuring stick to determine the saw level. The original length of the flap is measured on the bone from the niche made in the anterior surface of the tibial periosteum at the time of the original incision and the bone level is thus re-established. The periosteum and the fascia over the anterior aspect of the leg are incised at this level. A curved hemostat is slipped in the natural cleavage plane at the lateral aspect of the tibia, and allowed to follow along the interosseous membrane, passing over the anterior aspect of the fibula to emerge just anterior to the peroneus brevis muscle. The superficial peroneal nerve is identified in the interval between the extensor digitorum longus and peroneus brevis, drawn down gently sectioned, and allowed to retract. The muscles in the anterior compartment are then divided at a point one-fourth inch distal to the saw level, to lie flush with the end of the sectioned bone after retraction. As the muscle section nears completion special care is taken that the anterior tibial vessels and nerves are identified. These structures are isolated, sectioned and doubly ligated before they have an opportunity to retract upward within the muscle substance. Before the transverse section of the bone, the crest of the tibia is beveled by placing the saw three-fourths inch above the bone level, and carrying it obliquely distalward to cross the bone level $\frac{3}{16}$ inch anterior to the marrow cavity. The tibia and fibula are divided transversely at the same level, grasped by bone-holding forceps just below the saw line, and pulled anteriorly and distally to expose the posterior muscles of the calf from above. The posterior muscles are sectioned with a large amputation knife, beginning at a point one-fourth inch below the cut section of the bone, and passing posteriorly and slightly upward until the gastrocnemius aponeurosis is reached. The knife is then

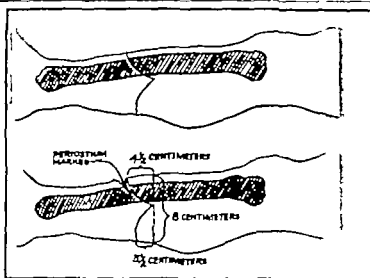

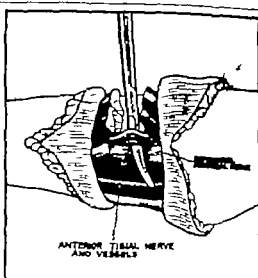

- 1 INCISION { INCISION STARTS AT MID-DIAMETER
ANTERIOR FLAP IS 1.0M LONGER THAN POSTERIOR
MEASUREMENT { ANTERIOR FLAP = 1/2 DIAMETER + 1/2 CM
POSTERIOR FLAP = 1/2 DIAMETER + 1/2 CM

- 2 SECTION OF ANTERIOR TIBIAL GROUP OF MUSCLES VESSELS AND NERVES



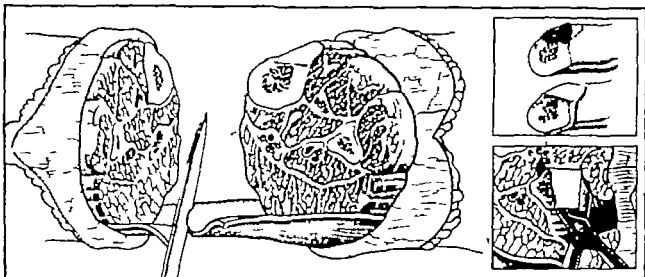

- 3 COMPLETED SECTION OF THE LEG SHOWING FASCIAL FLAP FROM GASTROCNEMIUS APONEUROSIS
(A) BEVELING OF TIBIAL CREST 3/4 FROM SAW LINE & PERIOSTEAL CURF REMOVED
(B) SECTION OF FIBULA 1/4 ABOVE TIBIAL SAW LINE



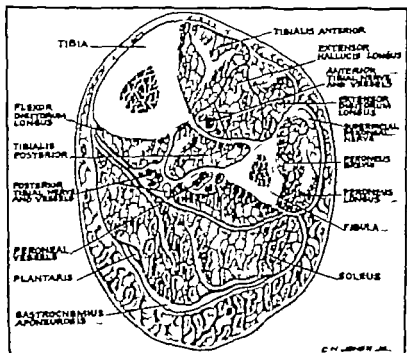

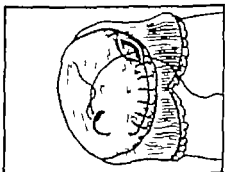

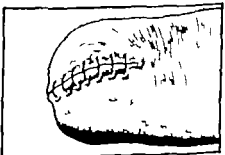

A CROSS SECTION

turned and drawn downward parallel to the fibers of this structure until fascia of sufficient length is obtained to cover the end of the stump. The gastrocnemius aponeurosis is next divided transversely at that point. During the process of muscle section dissection should be carried out slowly, that the tibial nerve may be identified and sectioned. The posterior tibial vessels and nerves are similarly identified and doubly ligated as they are encountered. Severance of the distal portion of the limb is now complete. The cut end of the fibula is identified, and this bone is exposed subperiosteally from below to a point one and one fourth inches above the end of the tibia here, it is divided by a Gigli saw or bone-biting forceps. The distal end of the fibula is removed to give wide exposure of its investing periosteum, the latter is dissected free under vision, that the troublesome bleeding which is usually encountered at this point may be controlled more readily. The flap of gastrocnemius fascia is brought forward over the end of the stump and fixed to the anterior muscle fascia and periosteum with plain catgut sutures. If the muscle is bulky at the sides of the stump, a wedge of muscle is removed at the desired point. The skin flaps are approximated and fixed with interrupted sutures.

If one does not wish to cover the end of the bone with a fascial flap the step involving the preparation of the gastrocnemius aponeurosis for this purpose is omitted.

Tendoplastic Method (Kirk)—In this amputation a long anterior and short, posterior flap in the ratio of 3 2 is utilized. Kirk points out that the stump should be measured from the insertion of the internal hamstrings, since only the portion distal thereto can be contained within the socket of the prosthesis. The anterior incision begins halfway between the anterior and posterior aspects of the leg on the medial side just above the intended saw line, passes distally and laterally thence proximally to end at the mid portion of the lateral aspect of the leg opposite the point of origin. The posterior flap is cut in a similar manner. The anterior flap is now dissected to a point just above the saw line, while the posterior flap is dissected upward about one-half inch. The posterior skin distal to the incision is stripped downward for a distance of two to three inches in preparation for the creation of a partial flap of gastrocnemius aponeurosis at a later point in the operation. The anterior tibial muscle group with its covering fascia, is cut transversely about one-half inch below the intended saw level, to permit its retraction upward to the saw line after section. A long bladed amputation knife is inserted through the posterior muscles just behind the fibula and tibia at the saw level. The knife is then drawn posteriorly and distally through the calf muscles to form a triangular flap of muscle, tendon, and fascia, of sufficient length to cover the end of the stump. The periosteum is now cut circumferentially at a point one-fourth inch above the intended saw line over the tibial crest, however the knife is carried upward for an additional one-half to three-fourths inch, to allow for beveling. The periosteum is then stripped downward. The soft tissues about the fibula are next dissected free for a distance of one inch. The tibial crest is now beveled, starting one-half inch above its intended line of section and the tibia is sectioned at a right angle to the long axis of the leg. The fibula is now divided by a Gigli saw at a level one inch above the cut surface of the tibia. The periosteal fringes are removed and the bone dust is washed away with normal saline solution. The

posterior flap of muscle, previously formed is now thinned by excision of the muscle substance until it is not more than one-half inch thick in its base, and one-eighth inch thick at its apex. A test fit is made by approximation of this flap to the anterior muscle fascia and the periosteum on the medial aspect of the tibia. Any excess tissue is trimmed away. Following section of the nerves above the level of the bone end and complete hemostasis, the flap is sutured to the anterior periosteum and muscle fascia by interrupted catgut sutures. The skin is approximated by interrupted sutures, and a drain inserted.

AMPUTATION THROUGH THE UPPER ONE-THIRD OF THE LEG

Amputation through the upper one-third of the leg is carried out upon the same principles as the below knee amputation of normal length. Certain variations in technic are necessary however, because of the need to conserve all tissues to provide as much length as possible, and to shape the stump so that it will have no redundancy. Since each case presents an individual problem, no definite technic can be followed. The surgeon should, however be guided by the following general principles: the skin flaps may be fashioned from any available skin, allowing the suture line to fall where it may preferably avoiding the anterior aspect of the tibia and the area around the metaphyseal flare. If a sufficient amount of gastrocnemius fascia is not available, the fascial flap covering of the end of the stump may be provided from the anterior or lateral aspects of the leg. The periosteum and bone are treated in the usual manner though the fibula is always excised to give a more conical shape to the stump and to afford better fitting of the prosthesis.

Section of the hamstring tendons allows the stump to fit down farther within the limb and thus affords greater functional length. To accomplish this, the hamstrings are sectioned through the open wound at the time of plastic repair. The *biceps femoris*, *semimembranosus*, and *gracilis tendons* are severed at their insertions and allowed to retract (Blair and Morris)

DISARTICULATION OF THE KNEE (ROGERS)

The surgeon stands on the opposite side of the table from the extremity to be removed. No tourniquet is used. A long anterior flap extending one inch below the tibial tubercle, and a broad, posterior flap extending one inch below the flexor crease of the knee are employed. The deep dissection begins with the section of the four inner hamstrings at their tendinous insertions, exposing the popliteal space. The popliteal artery is severed and ligated just below its superior geniculate branches, and the tibial and common peroneal nerves are sectioned. The dissection then proceeds across the anterior aspect, through the soft tissues. These are reflected en masse and the patellar tendon is freed as close to the tibial tubercle as possible. The anterior flap now consists of skin, fascia, patellar tendon, and synovial membrane. The tendon of the biceps femoris and the iliotibial band are next identified and divided near the tibia. The posterior flap is reflected upward, and the deep dissection is completed by cutting the collateral and cruciate ligaments close to their femoral attachments. The muscles of the thigh are attached to the end of the stump under normal tension. The patella is either mortised into a groove on the anterior aspects

of the femur, or its apposing cartilaginous surfaces are denuded and the bone is fixed to the femur with a nail. The patellar tendon is now drawn posteriorly within the intercondylar groove and fixed to the ends of the hamstring tendons. The sartorius muscle and the iliotibial band are sutured to the fascial portion of the extensor mechanism. The skin flaps are then approximated with interrupted skin sutures.

END BEARING AMPUTATIONS THROUGH THE THIGH

Aperiosteal Supracondylar Tendoplastic Amputation (Kirk)—In this amputation, the osteotomy site is one and one-fourth inches above the articular surface of the anterior aspect of the femur. A long anterior and short, posterior flap are necessary. Dissection of the anterior flap is begun just above the osteotomy site in the mid portion of the medial aspect of the leg, passed downward just below the upper margin of the patella, and thence continued upward to the mid lateral aspect of the thigh. The posterior flap has a slight downward convexity, and is only one-fourth the length of the anterior flap. The anterior incision is deepened to the bone at the level of the retracted skin. The quadriceps tendon is next severed at its patellar insertion. The entire flap consisting of skin and musculotendinous tissue, is reflected upward, and the underlying synovium is resected. The posterior fascia is cut at a point one-fourth inch distal to the skin incision and the soft tissues are sectioned to bone. A circular incision is made through the periosteum, the bone sectioned, and a one-fourth inch periosteal cuff removed. Major vessels are isolated and doubly ligated with catgut. The sciatic nerve is isolated, gently drawn down, sectioned, and ligated with a single strand of fine catgut. Other nerves are divided and allowed to retract. The tourniquet is removed, and bleeding controlled. The flaps are now approximated, the fascia of the anterior flap first being sutured to that of the posterior flap, and the skin then approximated with interrupted sutures. A drain is inserted in the wound (Fig. 565).

The Rounded Epicondylar Tendoplastic Amputation (Slocum)—Using a long anterior and a short, posterior flap, the bone is divided at the level of the epicondyles, shaping and rounding the end of the bone (Fig. 566).

The skin incision is begun at the adductor tubercle of the medial epicondyle, passed distally and laterally to cross in front of the knee at the level of the insertion of the patellar tendon to the tibial tubercle, and thence carried proximally along the lateral border of the knee to end at the upper border of the lateral epicondyle of the femur. The posterior incision which is approximately three-fourths inch in length, forms a gentle arc between the two ends of the incision. The anterior incision is now deepened through the tendon and fascia, exposing the anterior aspect of the knee joint. The flap is reflected upward, and separated from the patella by sharp dissection. Any excessive fat is trimmed away. The synovium is removed, the periosteum is incised and the bone sectioned so the cut surface will be parallel to the ground when the patient is standing. The entire end of the bone is then beveled and smoothed, beginning one-half inch from the periphery and beveling its entire circumference at a 45-degree angle. The shape of the head should be roughly hemispherical except for the broad, flattened end. The severed femoral condyles are now drawn downward to expose the posterior soft tissues, and the latter are sectioned in an

anteroposterior direction. The major vessels are isolated clamped and sectioned. The nerves are sectioned cleanly and tied with a single strand of catgut. The amputation having been completed, the major vessels are then ligated and the clamps are released. The tourniquet is freed and bleeding controlled. The anterior flap of tendon fascia and skin is approximated to the posterior flap and the fascia of the two flaps fixed with plain catgut. The skin is closed with interrupted silk sutures. A drain is inserted and dry dressings and elastic bandage compression over sheet wadding are applied.

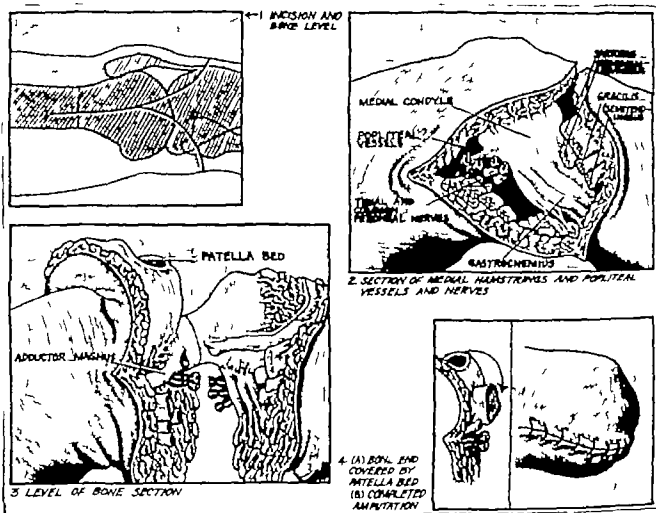

Fig 557—Callander end-bearing amputation.

Technic (Callander)—In amputation above the level of the foot for peripheral vascular disease the Callander procedure is preferable. The bone is divided at the supracondylar level. Exceptionally long anterior and posterior skin flaps are employed to facilitate free drainage, and all muscles are sectioned through their tendinous insertions. Deep sutures are unnecessary.

The patient is placed on his back on the operating table with the knee flexed to 150 degrees by means of a sandbag beneath the popliteal space. The surgeon stands on the opposite side of the operating table from the leg to be amputated. Beginning on the inside of the thigh at a point three fingerbreadths above the femoral condyle the incision is carried distally in the groove between the vastus

medialis and sartorius muscles to the level of the insertion of the patellar tendon at the tibial tuberosity. The thigh is internally rotated, and a second incision is made, beginning three fingerbreadths above the lateral femoral condyle and following the groove between the fascia lata and biceps femoris tendon to the tibial tuberosity where it joins the first incision. The posterior incisions start from the original incisions at the level of the femoral epicondyles and swing downward to meet at a mid point on the posterior aspect, forming a flap equal in length to that on the anterior aspect. The thigh is now externally rotated

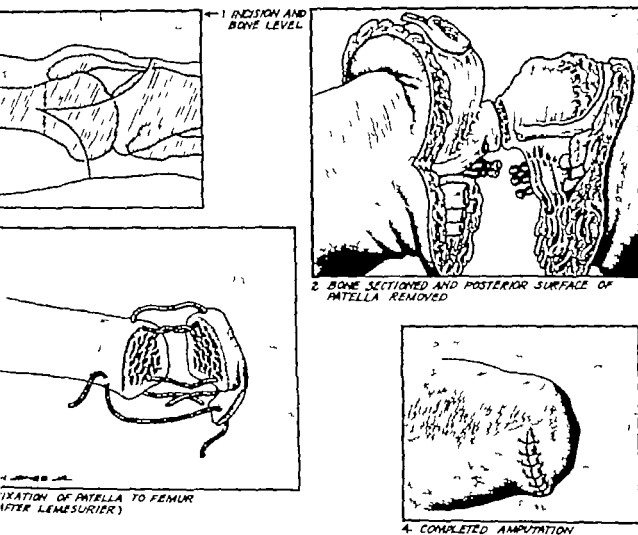

Fig. 555.—Stokes-Gritti end bearing amputation (Lemesurier)

and the medial fascia sectioned. The internal hamstring tendons are sectioned at their tibial insertions and allowed to retract. The insertion of the adductor magnus is identified and divided at the adductor tubercle. The popliteal artery and vein are identified, clamped, and doubly ligated at the most distal point possible in the popliteal space. The sciatic nerve or its branches are then cleanly sectioned. The knee is now rotated internally the lateral deep fascia is divided, and the biceps tendon and fascia lata are sectioned near their tibial attachments. The knee is next placed in extension, the anterior flap is deepened into the knee joint and reflected upward, and the patella is removed from its

bed by sharp dissection. No attempt is made to excise the synovial membrane. The femur is divided transversely at the level of the adductor tubercle, and the bone smoothed. The anterior and posterior flaps are then allowed to fall together loosely and are approximated by four to six interrupted sutures. The flaps are quite loose and may often extend an inch or more beyond the end of the bone. Retraction takes place rapidly by the end of a week or so there is no excess skin length and the suture line has been drawn upward on the posterior aspect.

Stokes-Gritti Amputation (LeMesurier)—This procedure embodies the use of a short posterior and a long anterior flap which contains the patella. The latter is rotated upward 90 degrees, and then arthrodesed to the femur in the supracondylar region (Fig 568).

The anterior flap is formed by an incision which starts in the midlateral aspect of the thigh one inch above the upper border of the patella and swings downward to a point one-half inch below the lower pole of the patella, thence upward to a point one inch above the patella on the mid point of the medial side. The posterior incision connects the two ends of the first incision and forms a flap approximately one half inch in length. The anterior flap is deepened into the joint by section of the capsule and patellar tendon, the flap is reflected upward, the suprapatellar bursa resected and the posterior one half of the patella, including the articular cartilage, is removed. The posterior flap is retracted upward, and the muscles divided by a slightly oblique section which reaches the femur just above the condyle. The vessels are isolated and ligated, and the nerves sectioned and allowed to retract above the bone level. The femur is severed parallel to the ground, assuming the patient to be in the standing position. The cut surface of the patella is rotated 90 degrees, and approximated to the cut surface of the femur; the patella is maintained in this position by two stout catgut sutures passed through holes drilled in both bones, one anteriorly and one posteriorly. The patellar tendon is sutured to the periosteum on the posterior aspect of the femur. The skin is closed with interrupted sutures, and a drain inserted into the wound.

ISCHIAL-BEARING AMPUTATIONS

A long anterior and short, posterior flap are used. The fascia overlying the quadriceps muscle is divided in a line with the anterior incision and the underlying muscle is beveled proximally to the osteotomy site. The muscles should not exceed one-half inch in thickness. The posterior fascia is divided at the incision line and reflected upward. The posterior thigh muscles are sectioned transversely to retract to the saw line. The periosteum is incised circumferentially and the bone divided. The femoral and deep femoral artery and veins are isolated and doubly ligated. The sciatic nerve is identified, injected with Novocain and ligated. The tourniquet is removed and hemostasis completed. The anterior myofascial flap is now fixed to the posterior fascia and the skin closed with interrupted sutures.

DISARTICULATION OF THE HIP

Technic (Boyd)—An anterior racquet type of incision is begun at the anterior-superior spine and curved downward and medially almost parallel with Poupart's ligament, to a point on the inner aspect of the thigh five centimeters



ION AND BONE LEVEL



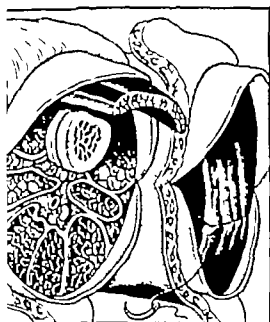

NIQUE, WITH MYOFASCIAL BONE
ERING



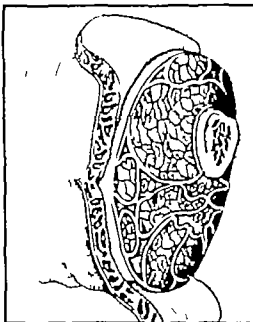

3 TECHNIQUE WITH BONE COVERED L
AND SUBCUTANEOUS TISSUE ONLY



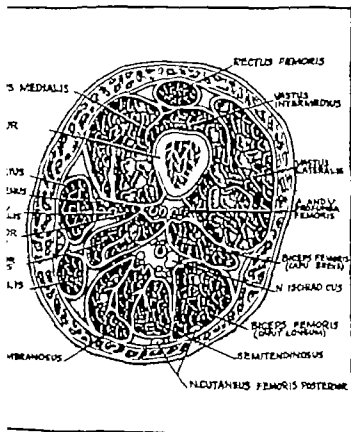

33 SECTION



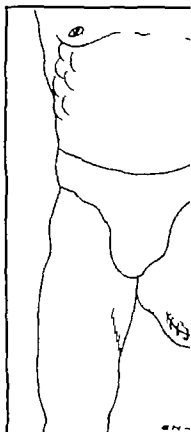

5 COMPLETED AMPUTATION

FIG. 300—Ichial bearing amputation through middle third of thigh.

below the origin of the adductor muscles. The femoral artery and vein are isolated and ligated and the femoral nerve is injected with Novocain and divided. The incision is then continued around the posterior aspect of the thigh approximately 5 cm. distal to the ischial tuberosity, thence along the lateral aspect of the thigh about 8 cm. distal to the base of the greater trochanter. From this point, it curves upward, joining the original incision below the anterior-superior iliac spine. The sartorius muscle is detached from the anterior-superior iliac spine and reflected distally. The rectus femoris is detached from the anterior inferior iliac spine and also reflected distally and the pectineus is divided approximately

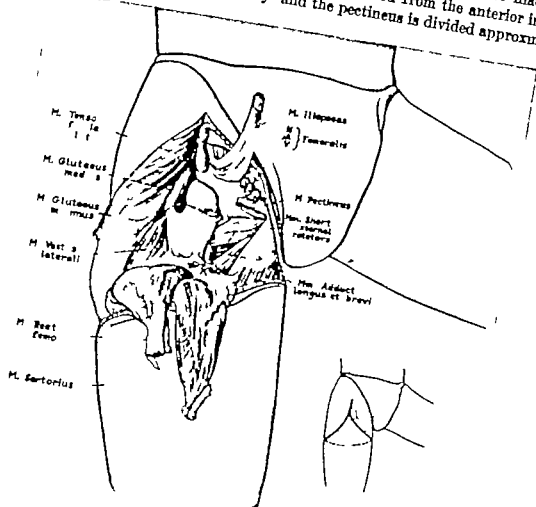

FIG. 570.—Boyd anatomic disarticulation of hip. At this stage, femoral vessels and nerves have been ligated, and sartorius, rectus femoris, pectineus, and iliopsoas muscles have been detached. Insert shows line of skin incision. (From Boyd, H. B. *Surg., Gynec. & Obst.* 64: 246 1947)

one-fourth inch from the pubis. The thigh is rotated externally to bring into view the lesser trochanter and iliopsoas tendon. The latter is covered at its insertion and reflected upward. The adductor and gracilis muscles are next detached from the pubis and that portion of the adductor magnus which arises from the ischium is covered at its origin. The plane between the pectineus and the obturator externus and short rotators is delineated and the branches of the obturator artery are ligated. The obturator externus muscle is later detached from its insertion into the femur if the muscle is divided at its origin, the

obturator artery may be severed and may retract into the pelvis, leading to hemorrhage which is difficult to control

The thigh is rotated internally and the gluteus medius and minimus muscles are detached from their insertions into the greater trochanter, and retracted upward. The fascia lata is divided below the insertion of the tensor fasciae lata muscle in the line of the skin incision, together with the lowermost fibers of the gluteus maximus muscle and the tendon of the gluteus maximus is separated from its insertion into the linea aspera and retracted upward. The sciatic nerve is injected with Novocain and divided. The short rotators of the hip, i.e., the piriformis, gemelli, obturator internus, obturator externus and quadratus

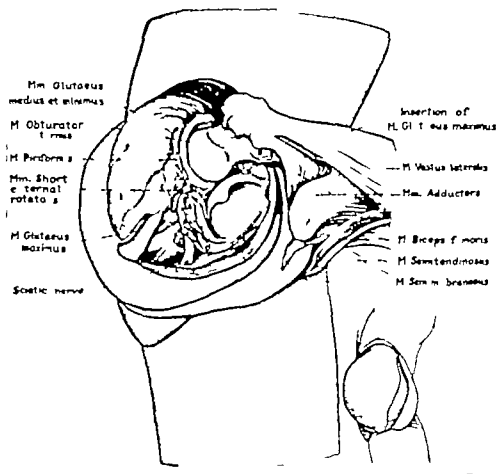

Fig. 57L.—Same as Fig. 57O.—Glutei separated from insertions, sciatic nerve divided, short rotators severed, and hamstring muscles detached from ischial tuberosity. Inset shows final closure of stump. (From Boyd H. B. *Surg., Gynec. & Obst.* 31: 346, 1947)

femoris, are divided at their insertions into the femur and the hamstring muscles are then severed from the ischial tuberosity. The disarticulation is now complete except for incision of the capsule of the hip joint near the acetabulum and division of the ligamentum teres.

The disarticulation having been completed the gluteal flap is brought forward, and the distal portion of the gluteal muscles is sutured to the origin of the pectineus and adductor muscles. The skin is closed in the routine manner. The gluteal flap is sufficiently large to permit closure without tension. A drain is placed in the inferior portion of the incision to be removed twenty-four to thirty-six hours later.

Posterior Flap Technic.—Beginning at the level of the inguinal ligament, the incision is carried distally over the femoral artery a distance of four inches, thence to the inside of the thigh to form a long posterior internal flap of sufficient length to cover the end of the stump. It is continued laterally and proximally over the greater trochanter, and finally anteriorly to the starting point of the racquet incision. The femoral vessels are isolated and ligated. In making the queue of the incision, the femoral nerve is sectioned to fall above the inguinal ligament. The thigh is placed in wide abduction and the adductor muscles are divided at their pubic insertions. The two branches of the obturator nerve are sectioned to fall away from pressure areas. The sartorius and rectus femoris are severed at their insertions to the anterior superior spine. The thigh is now placed in moderate adduction and internal rotation, and the tensor fasciae lata and muscles attached to the upper end of the greater trochanter are divided close to the bone at that level. The thigh is next placed in extreme abduction, and the gluteus maximus is divided at the distal end of the posterior skin flap. The sciatic nerve is injected with Novocain and sectioned. The joint capsule is then divided completing the disarticulation. Finally the long posterior flap containing gluteus maximus and skin is swung forward and sutured to the anterior margin of the incision.

HINDQUARTER AMPUTATION

Before the operation is undertaken the surgeon should assure himself that the lower bowel has been thoroughly cleansed on the morning of surgery and that the bladder has been emptied by catheterization in the operating room. Ample quantities of blood and plasma should be available. The patient is then placed in the full lateral position and the blood expressed from the leg by elevation and the application of a tight compression bandage.

The operation, according to the technic of King and Steelquist, falls naturally into three parts: anterior perineal, and posterior.

The Anterior Portion.—The incision begins at the pubic tubercle, extends upward and outward along the inguinal ligament to the anterior-superior iliac spine, and posteriorly along the iliac crest. The abdominal muscles and inguinal ligament are detached from the iliac crest, and the iliac fossa is opened between the peritoneum and iliacus. At the pubis the inguinal ligament and the rectus abdominis tendon are severed; the cord is retracted medially; the space of Retzius is opened and the bladder is retracted into the pelvis. The external iliac artery, vein, and femoral nerves are now located, tied, and cut. This anterior wound is now tightly packed with dry gauze.

The Perineal Portion.—The extremity is widely abducted and the incision carried downward and outward from the pubic tubercle, along the pubic and ischial rami to the ischial tuberosity. The subcutaneous rami are exposed and the ischio-cavernosus and transversus perinei are elevated subperiosteally from their inferior surfaces. An osteotome is used to divide the ligaments and fibrocartilage of the symphyseal synchondrosis.

Posterior Portion.—The incision over the iliac crest is carried posteriorly to the posterior-superior iliac spine; at this point, it is turned abruptly outward to the greater trochanter, then continued posteriorly and distally following the gluteal crease into the perineum to join the perineal portion of the incision.



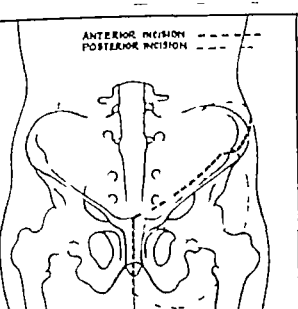

1 INCISION



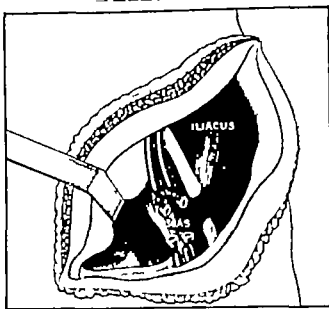

2 ANTERIOR INCISION (BLADDER RETRACTED)
SECTION OF FEMORAL VESSELS AND NERVES



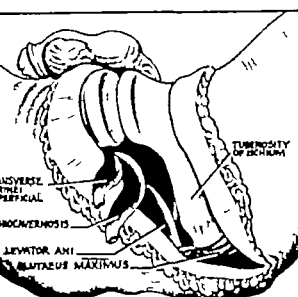

3 PERINEAL VIEW DIVISION OF SYMPHYSIS
PUBIS AND SECTION OF PERINEAL MUSCLES



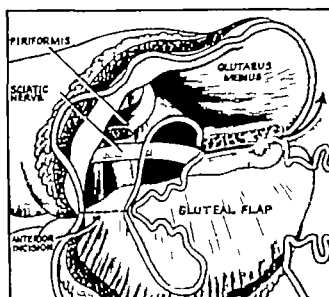

4 A POSTERIOR VIEW SHOWING SECTION OF ILIUM
(WHITE LINE INDICATES PELVIS)



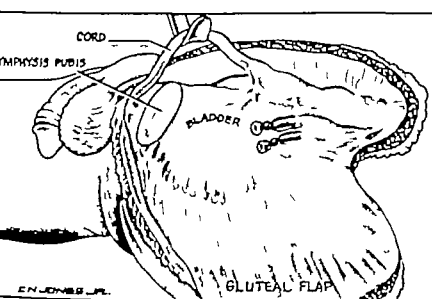

5 LATERAL VIEW AFTER REMOVAL OF EXTREMITY



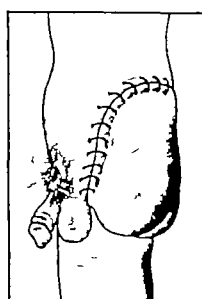

6 COMPLETED AMPUTATION

The posterior and inferior edges of the gluteus maximus are exposed and its aponeurosis is divided in line with the skin incision, the muscle is then elevated, forming a large flap of skin, fat and gluteus maximus muscle. On retracting this flap the gluteus medius and rotator muscles of the hip, and the sciatic nerve are brought into full view. The piriformis is severed, and the sciatic nerve is ligated and divided. A wire saw is now passed into the pelvis through the greater sciatic notch and is brought out over the iliac crest just in front of the sacroiliac joint. The saw is carried down through the ilium, and finally the sacrotuberous and sacrospinous ligaments are severed. The innominate bone is now quite movable, it is rotated externally with the extremity to give a wide intrapelvic exposure. After ligation and division of the obturator vessels and nerve the psoas muscle is cut at the level of the sacroiliac joint. The elevator ani is then severed close to its origin on the pelvic surface of the pubic bone, thus completely freeing the innominate bone and the entire lower extremity. To effect closure, the gluteus maximus flap is drawn forward and sutured to the rectus abdominus, the lateral abdominal, the quadratus lumborum, and the psoas muscles. The skin sutures are loosely placed over three or four soft rubber drains, the latter to remain in situ for forty-eight to seventy-two hours.

After Treatment.—Early movement and turning in bed is encouraged following operation. Catheterization is usually necessary for two or three days. Morphine sulphate is given in sufficient quantities to relieve pain and allay the patient's marked apprehension. To obviate the necessity for bowel movement the patient is allowed only a liquid diet for one week.

OPEN AMPUTATION

Open amputation as the name implies, is one wherein the skin is not sutured over the end of the wound. The operation is a temporary one and must always be followed by a second amputation to effect final repair of the stump. Its purpose is the control and elimination of infection, that final amputation may be carried out without danger of breakdown of the wound. The open type should be employed in the presence of a traumatic wound with extensive tissue destruction (1) if unavoidable delay has made infection probable (2) if actual sepsis, controlled or uncontrolled, is present and (3) in traumatic amputations near the site of election, wherein every inch of stump length must be conserved. In this last type of case, the use of open amputation is a precautionary measure if sepsis should develop important length would probably be lost.

Principles of Open Amputation

Open amputation should be carried out at the lowest possible level consistent with the control of infection even though this should fall well below the site of election. Thus, the maximum amount of tissue will be available for the final repair.

There are two general types of open amputation (1) the circular open amputation and (2) open amputation with skin flaps. Except in special cases, the circular open amputation is the method of choice. Technically it meets all the requirements in that it affords wide open drainage, eliminates dead space, removes necrotic tissue, precludes osteomyelitis and soft tissue infection, and

preserves valuable bone length. Further, the operation is rapidly and easily executed, and does not require extensive technical knowledge.

In performing an open amputation with flaps, the skin is cut in the pattern of the formal flap of the ideal amputation at that level, although somewhat longer. This type of skin treatment is employed on the premise that secondary closure will be carried out early to avoid an open granulating wound and minimize subsequent dressings. It affords no better drainage than a circular open amputation and often sacrifices valuable skin which may be used at future repair.

Regardless of the method used, any viable skin which extends to the end of the bone or slightly beyond should be preserved.

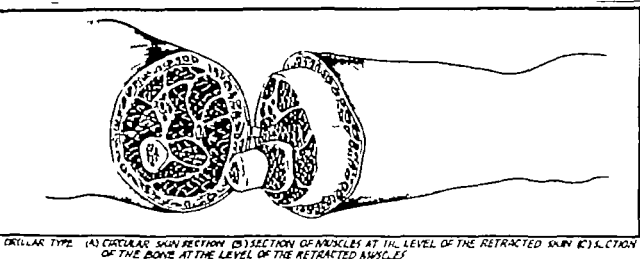

Fig 573.—Open amputation.

CIRCULAR OPEN AMPUTATION

A tourniquet should always be used if possible. The bone should be severed at the most distal site which will eliminate the danger of actual or potential sepsis.

Technic.—The skin is incised in a circular manner to the level of the deep fascia, and allowed to retract. The muscles are then divided at the level of the retracted skin; this should be done slowly; that unequal retraction in different muscle groups will not result in an uneven wound surface. The bone is then sectioned at the level of the retracted muscle. No attempt is made to form a periosteal cuff; otherwise, necrosis of the bone end may follow. All vessels which can be identified are ligated; the major vessels require double ligature. The nerves are identified and sectioned to fall just above the open surface of the wound; if divided at a higher level, the nerves will be difficult to find at the final operation. Tendons are sectioned so as not to fall above the wound level. Occasionally, an infection will extend above the level of amputation, being confined to a single fascial space. If the infection is not endangering the life of the patient, the infected areas should be drained through auxiliary longitudinal incisions in preference to reamputation at a higher level. These extra incisions are best placed on the medial or lateral aspect of the stump, since scars in this area are least likely to cause trouble in a prosthesis. When the amputation

is completed, the wound is dressed with petrolatum gauze followed by dry gauze dressing skin traction, and elastic bandage compression

After Treatment.—Skin traction should always be applied at the time of operation or as soon afterward as possible. Of the several methods of applying traction, the use of stockinet is by far the most satisfactory. The leg is first thoroughly cleansed, then painted with a heavy coating of skin glue sufficient to penetrate the stockinet well. After the glue becomes tacky sterile stockinet of an appropriate size is rolled up over the entire length of the stump about six to eight inches extending beyond the end. The stockinet is split on the medial and lateral sides to the level of the wound and the dressings previously applied are tucked down to fit its inner contours. The free end of the stockinet, which is now in two pieces, is drawn down with moderate tension and tied firmly over the wound in a single, simple knot, holding the dressings snugly. An elastic bandage is then molded well about the end of the stump. This not only molds the terminal portion of the stump but also ensures fixation of the stockinet and minimizes edema. A traction rope is next fastened about the knot in the stockinet, and three to five pounds of traction is applied. This amount may be increased later to between five and ten pounds, depending upon the tolerance of the patient.

After several weeks, the granulations will become firm and a dry dressing alone may be used. The original dressing should not be changed during the first week unless drainage is excessive or infection is present. When the dressings are changed the traction is removed and the stockinet folded back to the level of the wound. The skin is cleansed about the granulating area, and new dressings are applied. Local chemotherapy has no particular effect on the healing of the wound and is not necessary. Traction is continued until the granulating area is fixed by cleatrix or healed by scar.

Open Amputation With Skin Flaps

This technic is essentially the same as that used in the circular type of amputation, with the exception of the treatment of the skin. The incision is begun at the bone level, and the flaps, preferably posterior and anterior are cut long. Traction is somewhat more difficult to apply but is not less important than in the circular type.

SPECIAL CONSIDERATIONS IN OPEN AMPUTATION OF THE FOREFOOT IN THE PRESENCE OF VASCULAR DISEASE

The minor amputations of the foot for peripheral vascular disease differ from open amputations in other regions. Here, minor trauma or minimal infection may be followed by such disastrous results that the foot and, indeed, the life of the patient may be seriously jeopardized. If sepsis becomes established within the forefoot amputation above the knee is usually imperative. If infection or gangrene is restricted to the toes, open amputation is the procedure of choice, provided certain requirements are observed. The skin temperature, color and pulse must be normal. The general nutrition of the foot must be good and there must be no ischemic pain. If these conditions are satisfied, open amputation may be carried out according to the following general principles.

portion of the sides of the femoral condyle are removed so the flare of the femoral metaphysis will not be a barrier to skin traction. The tourniquet is removed, hemostasis completed and traction applied.

OPEN DISARTICULATION AT THE HIP JOINT

This procedure is carried out through an anterior racquet incision made in the following manner. The femoral artery is palpated beneath Poupart's ligament, and the queue of the racquet is begun at this point and carried longitudinally downward a distance of three and one-half inches. The wound is deepened to expose the femoral artery and vein and these are isolated, doubly ligated and sectioned and allowed to fall within their bed. The incision is now carried across the medial aspect of the leg at a point three inches below the inferior ramus of the pubis, crossed over the back of the thigh and passed over the inferior portion of the greater trochanter then continued upward around the leg to join the longitudinal limb of the incision. The leg is placed in adduction and the muscles attached to the greater trochanter are sectioned at their tendinous insertions. The anterior thigh muscles are sectioned at the level of the skin as far as Poupart's ligament. The leg is now placed in marked abduction and the adductor muscles are divided near the bone. The capsule of the hip joint is next exposed and divided circumferentially and the head of the femur is dislocated from the acetabulum by abduction external rotation and extension. The ligamentum teres is divided. A large amputation knife is then placed between the femur and gluteus maximus, drawn downward and outward to the end of the skin flap and carried posteriorly to section the posterior thigh muscles transversely. The extremity is removed and any necrotic tissue or excess muscle bulk trimmed away. The wound is dressed with petrolatum jelly gauze followed by a dry dressing and an elastic bandage hip spica applied.

SKIN GRAFTS

In the foot and hand, and in those areas alone, the open amputation may be closed temporarily. In any other part of the extremities, such a procedure would make ineffective the skin traction which is so important in achieving length. Unless more than the usual skin length is available beyond the level of the wound, closure is accomplished by means of a free skin graft. Early closure is performed in order to avoid a deep eicatrix, to maintain the cleanliness of the wound, and to obviate a painful dressing. The graft may be applied as soon as is compatible with a take. Occasionally such a graft may be allowed to remain if further reconstruction is not necessary and if not situated in an area which is subject to pressure.

Preparation of the Open Amputation Stump for Final Closure.—The final repair of the open amputation wound is an elective procedure. It should be performed in a clean field, the general condition of the patient being at its best in order to insure the maximal resistance to infection. As soon as traction is removed, steps should be taken to prepare the stump itself for final closure, since the stump must meet certain specifications before this final procedure is undertaken. It must be completely free from edema, for the reason that edema is an indication of circulatory deficiency in the presence of infection. The most effective measures for the elimination of edema are bed rest, and elevation of the

extremity, accompanied by bandaging and physical therapy. The skin must be normal in character and free from all crusts, desquamation, fat, and dermatitis. The terminal granulating area must be relatively free from infection and must present firm, cherry red granulations. This is best accomplished by thorough debridement, dakinization, saline packs, whirlpool baths, and physical therapy. All deep infection must be destroyed by deep incision and drainage. If skin grafts have been erroneously applied, they must be excised and traction instituted. In addition during this period, muscle training should be instituted and great care taken to prevent contractures. It should be emphasized at this point that skin grafts for other areas should never be removed from the amputation stump since such defective areas may cause trouble when the artificial member is worn.

Final Repair of the Open Amputation Stump—The final repair of an open amputation stump is carried out in order to provide a well healed, well-shaped stump which is capable of bearing weight within the prosthesis and withstand subsequent pressure and strain. Either of three types of procedure may be employed: (1) reamputation and final closure at a higher level; (2) plastic repair of the amputation stump; (3) revision of the stump. Reamputation needs no comment here since the technique is identical to that followed in final definitive amputation elsewhere. The techniques of plastic repair and revision however, require some elaboration.

Plastic repair includes the remodeling of the soft tissues, and the provision of an adequate covering of skin without disturbing the bone. The scar and granulating area are resected from the end of the stump by sharp dissection. The skin incision is made through normal healthy tissue which contains a good layer of subcutaneous fat, and is placed to form flaps, the distal edges of which are as close as possible to the thick heavy scar bounding the terminal granulating wound. The flaps are then undermined in the cleavage plane between the superficial and deep fascia and reflected upward for a distance of one to three inches, depending upon the mobility of the skin to be used to cover the bone end. The dense layer of scar overlying the end of the bone and muscle is excised to a well vascularized tissue. Muscle tissue is excised as necessary to eliminate any large, bulky, redundant masses which would interfere with the proper shaping of the stump. Since the muscle is firmly bound to the sides and end of the bone by scar tissue retraction need not be feared, and fascial flaps are unnecessary. The bone is left undisturbed or may be rounded slightly and beveled to meet the needs of the local situation. Any major vessels within the field are isolated and ligated; this should not be a serious problem, since the larger vessels have usually been thrombosed following the primary amputation. The nerves are isolated, drawn down and sectioned. The tourniquet is removed and hemostasis completed. The skin is drawn down over the end of the stump and trimmed to permit approximation of the edges of the wound under normal tension. No general rule governs the position of these flaps; covering must be effected in any way possible. It is usually desirable to place the scars as nearly as possible in the position recommended for ideal amputation of the area. Following the closure of the wound, a drain is inserted and a dry gauze dressing and elastic bandage are applied. The use of skin traction following final repair of an open amputation is not recommended. The skin should never be approximated under sufficient tension to require traction.

The term revision applies to removal of the terminal granulating area of scar and a moderate amount of bone, in an effort to create a stump as nearly ideal as possible. The surgical technic is essentially the same as that for plastic repair differing only in the fact that bone is removed. The terminal granulating area and scar are excised through good skin near the scar tissue border and the soft tissues and stump are remodeled. The bone is next excised so as not to protrude beyond the lateral protective muscle surface. It is then beveled and smoothed, and washed with normal saline to remove all bone dust. The blood vessels and nerves are cared for as previously described. After plastic rearrangement of the skin, closure is effected by interrupted skin sutures. Dry dressings and an Ace bandage are applied. Traction is omitted.

References

- Aldredge, R. H.: Symposium on Surgical Diagnosis. Indications for the Syme Amputation, *S. Clin. North America* 26 422, 1946.
- Aldredge, R. H., and Thompson, T. C.: The Technique of the Syme Amputation, *J. Bone & Joint Surg.* 28 415, 1946.
- Aldredge, R. H.: Major Amputations, *Surg., Gynec. & Obst.* 84 59 1947.
- American Medical Association: Handbook on Amputations, Chicago, Amer. Med. Assoc., 1942.
- Blair, Harry C., and Morris, H. D.: Conservation of Short Amputation Stumps by Tendon Section, *J. Bone & Joint Surg.* 28 427 1946.
- Boyd, H. B.: Amputation of the Foot, With Calcaneotibial Arthrodesis, *J. Bone & Joint Surg.* 21 997 1939.
- Boyd, H. B.: Anatomic Disarticulation of the Hip, *Surg., Gynec. & Obst.* 81 346 1947.
- Callander, C. L.: Tendinoplastic Amputation Through Femur at Knee. Further Studies, *J. A. M. A.* 110 113 1935.
- Carnes, J.: Below Knee Amputation, Personal communications 1947.
- Ghormley, R. K., Henderson, M. S., and Lipcomb, P. R.: Interinomino-Abdominal Amputation for Chondrosarcoma and Extensive Chondroma; Report of Two Cases, *Proc. Staff Meet., Mayo Clin.* 19 193 1944.
- Great Britain Ministry of Pensions: Artificial Limbs and their Relation to Amputations, London, H. M. S. O., 1939.
- Harris, R. L.: Amputations, *J. Bone & Joint Surg.* 26 676, 1944.
- Kessler, H. H.: Cineplastic Amputation, *Surg., Gynec. & Obst.* 68 554 1939.
- Kling, D., and Steelquist, J.: Transiliac Amputation, *J. Bone & Joint Surg.* 25 351 1943.
- Kirk, N. T.: Amputations, Dean Lewis: Practice of Surgery Hagerstown, Md., W. F. Prior & Co., 1942.
- Langdale-Kelham, R. D., and Perkins, G.: Amputations and Artificial Limbs, London, 1942, Oxford Univ. Press.
- Le Mesurier, A. B.: Memorandum on Amputations, Nat. Res. Council of Canada, *Bull. War Med.* 5 350, 1945 (Abstract).
- McCarroll, H. R.: Immediate Application of Free Full Thickness Skin Graft for Traumatic Amputation of the Finger, *J. Bone & Joint Surg.* 26 489 1944.
- McKeever, F. M.: Upper Extremity Amputations and Prostheses, *J. Bone & Joint Surg.* 26 660, 1944.
- McKitttrick, L. S.: Indications for Amputation in Progressive Arterial Obliteration of the Lower Extremities, *Ann. Surg.* 102 342, 1935.
- Nissen, Rudolph, and Bergmann, Ernst: Cineplastic Operations on Stumps of the Upper Extremity. New York, 1942 Grune & Stratton.
- Orr, Thomas G.: Amputations. Christopher Frederick, A Textbook of Surgery Philadelphia, 1935, W. B. Saunders Co.
- Perkins, G.: Amputations, *Brit. J. Surg.* 31 377 1944.
- Rogers, S. P.: Amputation at the Knee Joint, *J. Bone & Joint Surg.* 22 973 1940.
- Slocum, D. B.: Amputations, St. Louis, To be published The C. V. Mosby Co.
- Slocum, D. B., and Pratt, D. R.: The Principles of Amputations of the Fingers and Hand, *J. Bone & Joint Surg.* 26 535 1944.
- Thomas, A.: Anatomical and Physiological Considerations in the Alignment and Fitting of Amputation Prostheses for the Lower Extremity, *J. Bone & Joint Surg.* 26 645, 1944.
- Thompson, T. C.: Amputations: A Comparison of End Bearing and Ordinary Stumps, *S. Clin. North America* 24 1433, 1944.
- Thompson, T. C., and Aldredge, R. H.: Amputations. Surgery and Plastic Repair, *J. Bone & Joint Surg.* 26 639 1944.
- Vasconcelos, Edmundo: Modern Methods of Amputation, Philosophical Library of New York, 1945.

AUTHORS' INDEX*

A

- Abbott, L. C., anatomy of knee, 31
 apparatus for leg lengthening, 1429
 approach, epiphyseal cartilages of knee and ankle, 1443
 arthrodesis of wrist, 925
 calculation of growth of an epiphysis, 1441
 cortical versus cancellous grafts, 121
 diagnosis, acute injuries, ligaments of knee, 33
 gluteo-rotatoric fusion, 98
 leg lengthening operation, 1433
 on displacement of biceps tendon from bicipital groove, 146
 on leg lengthening, 14
 on supraspinatus syndrome, 1, 30
 repair acute rupture posterior cruciate ligament, 65
 traction prior to open reduction, congenital dislocation of hip, 1603
 Adams, A. W., dislocation of lumbar spine, 463
 Adams, J. C., on recurrent dislocation of shoulder, 318
 Adams, J. D., anterior approach, knee, 141
 Adson, A. W., treatment of spasmodic torticollis, 1511
 Aiken, A., fracture of medial epicondyle with displacement into elbow, 486
 Albee, F. H., arthrodesis, hip, extra-articular, 947
 arthrodesis, knee with patellar graft, 940
 spine, 948
 arthrodesis, knee, 1077
 onlay graft, 630
 for nonunion, mandible, 684
 sliding graft, 69
 laminectomy and fusion of spine for tuberculous paraplegia, 921
 operation for congenital absence of radius, 1578
 reconstruction operation, hip, 666
 saw, 88
 shelf operation, congenital dislocation of hip, 1610
 stabilization, foot, 1215
 Albert, R., stabilization of foot, 1214
 Allan, F. G., fusion, first and second metacarpals for spastic deformity of thumb, 1504
 Alldredge, H. H., disarticulation, knee, 796
 Allen, A. W., operation for dislocation sternoclavicular joint, 348
 Allison, N., two stage open reduction, congenital dislocation of hip, 1603
 Allmeyer, W. A., gas gangrene, 346
 Altenberg, A. R., congenital torticollis, 1627
 fracture, humeral condyles in children, 463
 Altman, H., tendon transplantation for radial nerve paralysis, 766
 Anderson, C. E., anatomy of knee, 331
 diagnosis, acute injuries, ligaments of knee, 237
 repair acute rupture, posterior cruciate ligament, 265
 Anderson, M., tables, growth increment, lower extremities, 1441
 Anderson, R. L., dislocation of knee, 291
 Andrews, E. W., drilling of fragments for nonunion, 611
 Apley, A. G., sign for diagnosis, injury of semilunar cartilage, 43
 Arkin movable traction carrier, 77
 Arica, L. J., arthrodesis, knee, 997
 Armstrong, J. R., on supraspinatus syndrome, 1230

B

- Badgley, C. E., arthrodesis, hip, 957
 excision of ilium for chronic osteomyelitis, 1146
 slipped upper femoral epiphysis, 291
 Barr, W. R., on arthroplasty, 1053 1066 1068

- Baeyer, H. von, operation for recurrent dislocation of shoulder, 323
 tendon transference, paralysis of tibialis posterior, 1214
 weakness of triceps surae, 1213
 Baker, L. D., fracture of astragalus, 383
 internal fixation after spine fusion, 977
 Baker, W. M., cyst of popliteal space, 1273
 Blankart, A. R., operation, dislocation of sternoclavicular joint, 316
 operation, recurrent dislocation of shoulder, 319
 pathology recurrent dislocation of shoulder, 316
 Hardenhuysen, H., approach, hip, 146
 operation, absence of radius, 1576
 Barr, J. R., arthrodesis of ankle following poliomyelitis, 1345
 fractures of tibial condyles, 401
 indications for arthrodesis of hip in children, 916
 ruptured intervertebral disc, 862
 end results following removal, with or without fusion, 861
 tendon transference, paralysis triceps brachii muscle, 1421
 tensor fascia femoris in cerebral palsy, 1485
 Barron, J. N., cancellous grafts, 131
 Bartoo, J. R., on arthroplasty, 1053
 Basom, W. C., dual graft for nonunion of clavicle, 685
 on paralysis, muscles of abdomen and trunk, 1460
 tuberculosis of shafts of long bones, 1151
 Bayumi, M., dislocation of hip with fracture of femur, 298
 Bazmoechl, G., resection of semilunar cartilage, 281
 Beever's sign, 1402
 Bennett, G. E., approach to shoulder posterior, 159
 baseball pitcher's shoulder, 280
 fracture, malunion of, 599
 lengthening of quadriceps tendon, 1023
 malunited Colles' fracture, 581
 on hemangioma of joints, 1204
 plaster splint, 4
 Denton, on cavus deformity, 1296
 Bernard, arthrodesis of hip, 582
 Berkheiser, L. J., patellectomy, 849
 Bertrand, P., arthrodesis of shoulder, 1007
 Bertwistle, A. P., on ossifying hematomas, 1223 1225
 Betts, L. O., neuroma of plantar nerve, 1535
 Bickel, W. H., tendon transference for weak neck triceps surae, 1213
 Bickham, W. S., technic, costotransversectomy, 926
 Blesalski, R., operation, spastic adduction of thumb, 1504
 Billington, R. W., tendon transference, radial nerve paralysis, 766
 Binnie, J. E., on snapping hip, 1268
 Blagard, J. D., fractures in children, 374
 Bishop, W. A., Jr., end results of dual onlay grafts, 628
 Blair, H. C., amputation, upper third of forearm with resection of biceps tendon, 802
 fractures of astragalus, 383
 Blount, W. P., blade plate, 95
 clothespin graft in spinal fusion, 975
 internal fixation after fusion of hip, 1003
 Milwaukee brace for scoliosis, 1550
 osteoclasts for supination contracture of forearm, 1049 1426
 osteotomy, congenital dislocation of hip, 1618
 nonunion, neck of femur, 679
 shortening of femur by resection, 1488
 stapling operation for epiphyseal arrest, 1481
 tibia vara, 1164
 Blumensfeld, I., nonoperative treatment of congenital equinovarus, 1566

*To facilitate finding the correct volume referred to the page numbers of each volume are printed at the top of each page of the index.

- Böhler L., fractures of os calcis, 290
 intramedullary fixation of fractures, 368
 Monteggia fracture, 498
 skin tight plaster casts, 20
 walking casts, 22
- Boldero, J. L., pneumoroentgenography 133
 Bonnet, G. dislocation, first cervical vertebra, 463
 Bonnin, J. G. pneumoroentgenography 133
 Boott, P. C., anatomy of knee, 231
 arthrodesis of wrist, 889
 cortical versus cancellous grafts, 131
 diagnosis, acute injuries, ligaments of knee, 217
 leg lengthening, 1427
 femur 1427
 pathology recurrent dislocation of shoulder 217
 repair, acute rupture, posterior cruciate ligament, 266
- Bosworth, D. M., approach, femur posterior 176
 approach, knee, 146
 arthrodesis of knee, internal fixation following, 892
 classification of shoulder lesions, 1234
 clothsprin graft for arthrodesis of spine, 875
 dislocation, acromioclavicular joint, fixation for 350
 exostectomy of humerus, 1241
 femoro-ischial fusion, 962
 fixation, transplanted tibial tubercle 313
 1425
 on leg lengthening, 1427
 pegging of tibial tubercle for epiphysitis, 884
 supraspinatus tendon, incomplete tears of, 1240
- Boyd, H. B., amputation, foot with calcaneo-tibial fusion, 814
 approach, ulna and proximal fourth of radius, 187
 aseptic necrosis, head of femur following fractures of neck, 648
 disarticulation of hip, 224
 dislocation, first cervical vertebra, 464
 hip, with trochanteric fracture, 299
 dual onlay grafts, 826
 for congenital pseudoarthrosis, 1586
 end results internal fixation, fractures, neck of femur 427
 trochanteric fractures, 426
 end results onlay grafts, 824
 fractures, astragali, 324
 humeral condyles in children, 422
 malunited fractures of ankle, 627
 Monteggia fractures, 498
 on amputations of foot, 795
 peteclotomy technic of, 551
 pneumatic tourniquet, 81
 posterior bone block, elbow 1422
 resection, distal end of ulna, 590
- Bowen, E. J., drilling for cocke plane, 955
- Brackett, E. G. flexion, posterior knee, 199
 operation for nonunion, fracture, neck of femur 659
 posterior approach, knee, 146
 split patellar approach, 148
 trochanteric, ball and socket osteotomy of femur 1044
- Bradford, E. H., closed reduction, congenital dislocation of hip, 1898
 frame, 59
- Bradford, F. K., removal of intervertebral disc, 871
- Brantigan, O. C., anatomy of knee, 228
 internal derangement of joints, 217
 tibial collateral ligament burraria, 1273
- Breck, L. W. cartilage knife, 21
 clothsprin graft in spinal fusion, 975
 dual graft for nonunion, clavicle, 635
- Brett, A. L., arthrodesis of shoulder 1007
 operation for traumatic genu recurvatum, 843
- Brewster, A. H., stabilization of foot, technic, 1228
- Bristow, W. R., arthrodesis of hip, 952
 on snapping shoulder 1269
- Brittain, H. A., arthrodesis, elbow 884
 arthrodesis, hip, extra-articular 951
 knee with tibial graft, 643
 shoulder, 861
 wrist, 933
- Brockman, E. P. congenital equinovarus 1646
 operation on soft structures, 1667
- Brockway, A., on leg lengthening, 1427
- Brooks, H., neurofibromatosis, 1266
- Brooks, H., patellectomy 497
- Bruee, J. function of semilunar cartilages, 225
 regeneration of semilunar cartilages, 252
- Buchanan, J. J., sliding graft, 632
- Buck, R. M., excision, fractured olecranon, 492
 on burraria, 1266
- Bunnell, S., active splinting of hand, 71, 72
 arthroplasty of finger joints, 1122
 operation, dislocation of acromioclavicular joint, 244
 sternoclavicular joint, 247
 Dupuytren's contracture, 1266
 suture, rupture, extensor digitorum communis tendon, 1253
 technic, for malunion of Bennett's fracture, 660
 tendon suture, methods of, 107
 transference, paralysis of median nerve, 773
 radial nerve, 768
 to restore opposition, 729
 trigger finger, 1260
 Volkmann's contracture, lengthening of contracted soft tissues, 1218
- Burdick, W. J., approach to temporomandibular joint, 122
- Burem, H. S., hemicyclindrical apposing mass, "live grafts, femur 711
- Ubia, 710
- Burem, M. S., neurectomy lateral plantar nerve, 1480
 operation for persistent spastic opposition of thumb, 1502
 adduction contracture of thumb, 1462
- Burns, B. H., anterior fusion for spondylolisthesis, 1622
 arthrodesis of hip, 1801
 on wounds of joints, 220
- Burns, H. L., arrest of epiphyseal growth with staples, 1480
 internal fixation after fusion of shoulder 979
- Bush, L. F., bone bank, 123
- Butler, C. B., on osteomyelitis, 1181
- Butler, H. W., Pott's paraplegia, 927
- Butte, F. L., scoliosis, 1643

C

- Caldwell, J. A., hanging cast, 65
- Callahan, J. J., approach, hip, 149
 approach, shoulder, 153
 open reduction, old unreduced dislocation, shoulder 324
 repair chronic rupture, anterior and posterior cruciate ligaments, 267
- Callander, C. L., amputation thru thigh, 822
- Calot, F. closed reduction congenital dislocation of hip, 1696
 after treatment, 1698
 technic, 1600
 fusion of spine, 968
 jacket, 52
- Campbell, W. C., anterior bone block for genu recurvatum, 1264
 approach, elbow, medial, 166
 posterolateral, 162
 arthrodesis, ankle, 226
 sacroiliac joint, 864
 arthroplasty 1053
 biopsy of, 1067
 elbow 1114
 hip, 1022
 knee, 1079
 splint, knee, 75
 temporomandibular joint, 1110
 corrective splint, knee, 37
 end results of onlay grafts, 824
 onlay bone grafts, 819
 open reduction, old unreduced dislocation of elbow 326
 operation, defect tibia, 719
 genu recurvatum, 1263
 recurrent dislocation of patella, 211
 osteotomy and bone graft for malunited Colles' fracture, 823
 perineal dislocation of hip, 223
 pneumatic tourniquet, 81
 posterior bone block, ankle, 1228
 relation of calcium-phosphorus index to nonunion, 518

- Campbell, W. C.—Cont'd
 shelf operation for paralytic dislocation of hip, 1291
 stabilization of foot, 1215
 synostectomy for tuberculosis, knee, 914
 traction humerus split, 65
 transference, crest of ilium, 1039
 Camurati, congenital pseudarthrosis of Ubia, 1880
 Carlson, L., cerebral palsy 1496
 Carnack, J. C., on astragaloctomy 1233
 Carnes, J. amputation thru middle third of leg, 815
 Carranza, C. N. double-flap operating gown, 82
 Carrell, D. fracture, neck of femur in child, 450
 Carrell, W. H., and results of bone blocks, fractures, neck of femur in children, 450
 snapping hip, 1241
 resection, distal third of fibula with sub-Caro, L. P. approach 1158
 Bankart operation, knee 146
 open reduction, 315
 with or without fracture of os magnum, bone, 307
 operation for unreduced dislocation of os magnum with or without fracture
 Chambers, E. P. R., operation for pes planus, 145
 Chandler, P. A., arthrodesis of hip 956
 congenital torticollis 1677 1233
 intrapelvic neurectomy 1491
 patellar advancement 1491
 contracture for spastic flexion
 Chang, C. P., tuberculosis of knee, 1483 1485
 Chaterton, C. C., on leg lengthening, 1151
 Childress, H. M., fracture medial epicondyle elbow 486
 Chopart's amputation, 795
 Clark, W. A., operation for pes planus, 1574
 Cleveland, M., fusion of Charcot knee, 821
 Cobb, J. R., fractures of hip 437
 determination of fusion area, 1546
 Cobey, M. C., on hemangioma of joints, 1204
 Codivilla, A. C., development of tendon transference, 1228
 Codman, E. A., sub-cut approach, shoulder on suprapatellar syndrome, 1230
 Cole, W. H., anterior tarsal wedge for osseous fixation of tendon to bone, 111
 Coleman, H. M., eradication of cavities and skin defects prior to bone grafting, 614
 Coley D. L., conservative surgery for malignant bone tumors, 1197
 Colonna, P. C., arthrodesis of hip 887
 congenital dislocation of hip arthroplastic procedure, 1408
 reconstruction operation, 1410
 traction prior to open reduction, congenital dislocation of hip, 1403
 Compere, E. L., congenital dislocation of hip leg lengthening operation, 1613
 reaction of dis injury to osteophytes, 873
 Vulpius procedure for lengthening tendo achillis, 1478
 Cone, W., dislocation of first cervical vertebra, 464
 Conn, H. R., fracture of os calcia, 320
 malunited fractures of os calcia, 322
 operation for congenital dislocation of patella, 1293
 osseous tourniquet, 82
 Conwell, H. E., anterior dislocation of knee, 487
 dislocation of cervical spine, 487
 Cooper, K. D., anterior approach, knee, 141
 Cooper A., ununited fractures, neck of femur 848
 Cooperman, M. B., on subgluteal bursitis 1276
 Copeland, M. M., bone tumors, 1169 1170, 1177
 Costello fibrous cyst, 1155
 Cotton, F. J., fractures of os calcia, 320
 irrigation of joint for pyogenic infection, 200
 Croco C. H., Jr., apparatus for leg lengthening, 1429
 congenital anterior dislocation of hip 1595
 stabilization of foot, 1218
 traction prior to open reduction, congenital dislocation hip, 1603
 transference hamstring muscles for paralytic quadriceps, 1254
 Crutchfield, W. G., reduction, fracture or fracture-dislocation cervical spine, 166
 longer, for skeletal traction, cervical spine, 450
 Cubbins W. R., approach to shoulder 155
 fractures of neck of femur 425
 open reduction, of unreduced dislocation of shoulder 324
 repair chronic rupture, anterior and posterior cruciate ligaments, 267
 Cummins, L. J., anatomy of Achilles tendon, 1019
 Cyriax, J. H., on radiohumeral bursitis, 1258
 manipulation tennis elbow 1258
- D
- Danforth, M. S., coxa plana, conservative treatment, 485
 Darrach, W., derangement of distal radio-ulnar joint, 597
 resection distal end of ulna, 597
 Davis, S. D., drainage of ankle, 195
 Davidson, A. J., ankylosis of elbow for tuber culosis, 815
 Davies, E. R., complications following patellectomy 407
 Davis, G. G., closed reduction, congenital dislocation of hip, 1596 1600
 midtarsal resection for varus deformity of foot, 1588
 on astragaloctomy 1232
 stabilization of foot, 1214, 1219
 Davis, J. R., operating mask, 82
 Dawson, L. G. W., on congenital synostosis of radius and ulna, 1634
 DeLorimier, A. A., calcification of trochanteric bursa, 1277
 Denno, closed reduction, congenital dislocation of hip 1596, 1599
 DeSanto D. A., on xanthomatous tumors of joints, 1204
 deTakats, G., on causalgia, 734
 Dick, A. W., stenosis of abductor and extensor tendons of thumb 1266
 asymmetric influence of thumb 1266
 Dickson, P. D., arch support, 28
 correction of clawing of paralytic, 1401
 congenital dislocation of hip 1293
 facial transplantation for paralytic scoliosis, 1407
 quadratus lumborum paralysis, 1406
 serratus anterior paralysis, 1406
 unopposed serratus anterior 1409
 nonunion with healed infection, 616
 on osteomyelitis, 1121
 tendon domes, 1400
 transference for paralytic gluteus maximus, 1367
 track bandage, knee support, 40
 Dickson, J. A., arthrodesis of hip 887
 intra-articular bone graft for nonunion neck of femur 889
 osteotomy-osteosynthesis for nonunion neck of femur 889
 resection of radius with substitution of fibular graft, 1194
 Dittich, R. J., treatment of tennis elbow 1258
 Dively, R. L., arch support, 28
 correction of clawing, 1293
 Dobbs, R. P., avulsion distal tendon of biceps brachii, 1251
 Duchenne, G. R. A., on obstetrical paralysis, 1805
 Duncan, G. A., congenital coxa vara, subtrochanteric osteotomy for 1220
 Dunlop, J., supracondylar fractures of humerus, 483

- Dunn, N., stabilization of foot, 1315 1322
technic, 1322
Durham, H. A., on leg lengthening, 1428
operation, spastic internal rotation deformity,
hip, 1431
Durman, D. C., malunited Colles' fracture,
581
Dwight, K., resection distal end of ulna, 597

E

- Eastwood, W. J., dislocation cervical spine, 457
Eaton, G. O., fascial transplantation for para-
lytic scoliosis, 1407
on paralysis of muscles, trunk, and ab-
domen, 1406
Edwards, A. H., repair chronic rupture, ex-
ternal lateral ligament, knee, 381
Eggers, G. W. N., bone plate, 95, 355
Ekenbary, C. F., arthrodesis of hip, 952
Ekman, E. L., reconstruction of ligaments,
distal radio-ulnar joint, 595
Engel May, directing device for fractures,
neck of femur, 456
Erp, W. H., palsy, 786
Erp-Duchenne paralysis, 1506
Ericher tuberculois of bones, 302
Esmerich, F., on arthroplasty, 1053
Evans, E. L., on astraglectomy, 1223 1235
Ewing, J., biopsy of malignant bone tumors,
1198
endothelial myeloma, 1202

F

- Fang H. C., tuberculosis bones of foot, 309
Farr J., tuberculous peritrochanteric bursitis,
1277
Fassett, F. J., shortening of femur by resec-
tion, 1456
Ferguson, A. B., drilling, for coxa plana, 326
scoliosis, 1643
two-stage osteotomy, 1017
Ferguson, L. K., on bursitis, 1270
Finkelstein, H., decalcification prior to correc-
tion of rachitic deformity, 1180
Fisher, A. G., anterior approach, knee, 145
Fisher, F. J., medial "U" approach, 145
Fisher, F. J., iliotrochanteric fusion, 552
transference, hamstring muscles for paraly-
sis of quadriceps, 1254
Fitchett, B. M., division of iliotibial band,
1032
Fitzgerald, F. P., on Lambertiudi operation,
1243
Flanagan, J. J., hemicylindrical apposing mas-
sive grafts, femur, 711
tibia, 710
Forbes, A. M., deforming influence of iliotibial
band, 372
tendon transference for clawtoes and cavus,
1295
Forster O., fusion, first and second metacar-
pal for spastic deformity of thumb,
1504
posterior root resection for cerebral palsy,
1474
Forrester Brown, M. F., correction of claw
toe deformity great toe, 1295
Fowler G. R., on hallux valgus, 1826
Fowler S. B., arthroplasty of metacarpophal-
angeal joints, 1121
capsulotomy of metacarpophalangeal joints,
1030
on leg lengthening, 1427
Fredenhagen, H., on intramedullary fixation,
347
Frisberg, A. H., fracture, metatarsal bone,
323
Frisberg, J. A., Charcot hip, Brittain fusion
of, 550
drainage of pelvic abscess, 209
impactor, 53
Friedman M. B., xanthoma of tendo achillis,
1207
Funsten, R. V., supination splint, 62
Furste, W. L., gas gangrene, 380

G

- Gaenslen, F. J., approach and procedure for
chronic osteomyelitis, os calcis, 1138
Sohans osteotomy for congenital dislocation
of hip, 1317

- Gaenslen, F. J.—Cont'd
split heel approach, os calcis, 171
tuberculosis of os calcis, 513
Galle, W. P., diamond inlay graft, 630
fracture-dislocation of cervical spine, 460
reconstruction of patellar tendon, 1227
repair chronic rupture, posterior cruciate
ligament, 267
subastragular fusion for malunited fracture,
os calcis, 524
tenodesis for paralytic calcaneus deformity,
1347
Galloway H. P. H., arthrodesis of knees with
patellar graft, 541
congenital dislocation of hip, open reduc-
tion of, 1604
Gant, F. J., osteotomy femur, 1043
Garceau, G. J., anterior tibial tendon trans-
position for recurrent clubfoot, 1563
Geist, E. B., arthrodesis of spine, 973
Gellman, M., arthrodesis of elbow, 955
Gentile, R., avulsion, distal tendon, biceps
brachii, 1251
George, L. L., aseptic necrosis, head of femur
following fractures of neck, 448
end results of fractures, neck of femur, 437
Geschickter, C. V., bone tumors, 1189 1176,
1177
on osteitis fibrosa cystica, 1155
Ghormley, R. K., congenital dislocation of
hip, shelf operation, 1614
malunited Colles' fractures, 531
on Brackett operation, 559
on bursitis, 1269
osteochondroma of pelvis, 1172
"para-articular" arthrodesis of hip, 952, 955
treatment of spasmodic torticollis, 1611
Gibson, A., clothespin graft in spinal fusion,
975
on congenital synostosis of radius and ulna,
1634
Gifford, E. L., on "bicipital syndrome", 1256
rupture of biceps brachii muscle, 1249
tendon, 1249
Gillilan, C., coccioidial osteomyelitis, 1184
Gillilan-Townsend plate, 55
Gill, A. B., arthrodesis, nonunion neck of
femur, 823
arthrodesis of shoulder, 923
wrist, 923
check-ligament operation for genu recur-
vatum, 1268
congenital dislocation of hip, shelf opera-
tion, 1601 1610
indications for arthrodesis, tuberculous hip
in children, 946
massive sliding graft, 620, 703
posterior bone block, ankle, 1341
Gill, G. G., approach to epiphyseal cartilages,
knee and ankle, 1445
calculation of growth of an epiphysis, 1441
Girdleston G. R., costotransversectomy, 329
laminectomy and fusion for tuberculous
paraplegia, 921
on hallux valgus, 1826
Pott's paraplegia, 328
resection of hip, 211
Goldthwait, J. L., development of tendon
transference, 1288
frame, 54
operation for recurrent dislocation of patella,
311
stabilization of foot, 1314
Goodwin, F. C., operation for congenital sub-
luxation of fifth toe, 1562
Gorman, J. A., operation for recurrent dis-
location of elbow, 328
Gray H. T., arthrodesis of knee, 997
Green, W., T., correction of deformity of knee
in cerebral palsy, 1481
surgical arrest of growth, epiphyses, 1449
tables, growth increment, lower extremities,
1441
transference, flexor carpi ulnaris in cerebral
palsy, 1601
Griffith-Stokes amputation, 324
Groves, L. W. H., congenital dislocation of
hip, correction of anteversion by
osteotomy, 1603
congenital dislocation of hip resection and
open reduction, 1619
arthroplastic procedure for, 1607
open reduction, 1606 703
massive sliding graft, 703
repair chronic rupture, anterior cruciate
ligament, 266

Groves, E. W. II.—Cont'd
transference for paralysis of gluteal muscles,
1321 1325
Guthrie, J. rupture of distal tendon of biceps
brachii, 1 51
Gurd, F. H. excision of outer end of clavicle,
265

II

Haagenesen, C. D., on synoviotomy, 1303
Haas, E. L. congenital dislocation of hip,
osteotomy for 1416
congenital dislocation of hip, shelf operation,
1469
osteotomy for torsion or angulation of fo-
mur 1373
retardation of bone growth with a wire
loop 1480
transference trapezius muscle for paraly-
sis of deltoid, 1413
Habler C., intramedullary fixation of frac-
tures, 389
Hadda, D. B., internal fixation of spine, 968
Haldeman, H. O. bone graft to scaphoid, 701
nonunion, carpal scaphoid, 697
Hailgrimson, R., on cava deformity 1396
stabilization of foot, 1318
Hailock, H., on astralactomy 1323
on congenital pseudarthrosis of tibia, 1880
operation for 1893
Hammond, G.
1352 arthrodesis for dorsal hump,
Hampton, J. P., Jr on wounds of joints, 231,
treatment of compound fractures, 278
Hansen, H. H., intramedullary pin for femur
fracture, 373
Harrison, F. H., approach to shoulder 189
reconstruction of hip, 215
transplantation, deltoid muscle for partial
paralysis, 1416
Harris, C. T. resection of tendo achillis for
sarcoma reconstruction with fascia,
1307
Harris, R. L. arthrodesis of hip 1004
fractures of os calcis, 389
lumber sympathectomy for inequality in leg
length, 1426
Hart, D. operating room technic, 80
Hart, V. L. dislocation of hip with fracture
stabilization of foot, 1315
supercoracoid fracture of humerus, 483
Hartung, W. myelography to determine avul-
sion of nerve roots, cervical spine,
767
Haas, J. arthrodesis of hip, 952
arthroplasty of knee, 1070
Hatcher, C. H., calculation, expected growth
of given epiphysis, 1441
Hatt, R. N. arthrodesis of ankle, 396
arthrodesis of knee, 1090
transference of tibial position, 1309
Hauzer, E. D. V. lengthening of tendo achillis,
1019
operation for recurrent dislocation of pa-
tella, 313
Haxton, H. A. anatomy and function of
patella, 407
Heath, R. D., indications for arthrodesis of
hip in children, 948
Heidenheim, tuberculous abscess of spine 924
Heifetz, C. J. operation for ingrown toenail,
1539
Heiferich, H., development of tendon trans-
ference, 1285
Henderson, M. R., arthrodesis of hip 955
arthrodesis of knee with patellar graft, 943
arthroplasty 1093
closed osteosynthesis for nonunion, neck of
femur 837
drainage of knee, 198
end results of onlay grafts, 624
removal semilunar cartilages 250
humeral splint, 68
lag screw for fractures of neck of femur
434
on Brackett operation, 659
on congenital pseudarthrosis of tibia, 1680
onlay bone graft, 618
open versus closed osteosynthesis, neck of
femur 618

Henderson, M. R.—Cont'd
operation for recurrent dislocation of shoul-
der 323
posterolateral and posteromedial approaches,
knee, 144
remner 856
relation of calcium phosphorus index to
nonunion, 610
Henry A. H., approach to femur 1 5 178
approach to fibula, 172
humerus, 181
shoulder, 181
facial trans plantation for paralytic scolio-
sis, 1409
Henry M. O. arthrodesis of spine, 973
dislocation of hip with fracture of femur
lag screw 434
operation for fracture of neck of femur
joint, 353
Herr, J. K., dual graft for nonunion of clavicle,
operation for dislocation of acromioclavicular
joint, 353
Heyman, C. H. check ligament operation for
genu recurvatum, 1385 1387
operation for spastic adduction of thumb,
1503 1504
tendon transference for clawtoes and cavaus,
1299
wrist, in cerebral palsy 1501
Hibbs, H. A., approach to spine 182
arthrodesis of hip, 952
knee with patellar graft, 940, 941
closed reduction, congenital dislocation of
hip 1896
fusion of spine, 971
scoliosis, 1443
tendon transference for clawtoes and cavaus,
1301
Hicks, E. O., nonoperative treatment of con-
genital equinovarus, 1566
Hinchey J. J. muscle flap transplant for
aseptic necrosis, head of femur 309
Hobart, M. H., on recurrent dislocation of
shoulder 313
Hodges, J. T., splint, 41
Hodges, F. C., tuberculous of shafts of long
bones 1381
Hoen, T. L., bulb suture (two stage) pe-
ripheral nerve, 744
Hoffa, A., congenital dislocation of hip open
reduction, 1403
Hoffman, P., operation for clawtoes, 341
Hoglund, E. J., intramedullary bone graft,
632
Hohmann, treatment of tennis elbow I.—
Hole, M., operation for pes planus 1523
plaster traction apparatus 49
rotation osteotomy of femur 1270
stabilization of foot, 1315 1316, 1326
technic, 1283
Hohmann, J. operation for clawtoes, 784
Hofmann, M., excision of elbow for tubercu-
le, 316
Howorth, M. B., correction of anteversion of
femur by manual osteoclasis 161
drilling, for cava plana, 886
Hibbs' fusion of spine, 971
internal fixation after spine fusion
open reduction of congenital dislocation
hip 1895
hip 1895
Hale, C. K., tuberculous of long bone
operation for congenital
Huntington, T. W. operation for
tibia, 717
Hyman, O. W. histology of femur 18

I

Iljin, A., operation for calcaneal
Ilcin, A. H., malunited Colles' J.
posterior bone block, ankle
resection and bone
Inge, G. A., humerus 1357
Inglis, L., indications for
treatment of chronic synovitis
Inman, V. T., on supratro-
pathology of recurrent dis-
der 317

- Irwin, C. B., deforming influence of iliotibial band, 1272
 on paralysis of muscles, abdomen and trunk, 1400
 on paralytic genu recurvatum, 1269
 on pelvic obliquity 1281 1288
 osteotomy to genu recurvatum, 1260
 Irwin, C. G. dislocation of lumbar spine, 483

J

- Jaffe, H. L., on osteoid osteoma, 1175
 Jahes, B. A. operation for torticollis, 1620
 Jeffrey, J. B., gas gangrene, 279
 Jenkins, J. A., anterior fusion for spondylitis thesals, 1623
 Jewett, E. L., nail for fixation of trochanteric fractures, 95 437
 Johansson, modification of Smith Petersen nail, 438
 Jones, E., operation for displacement of peroneal tendons, 1255
 Jones, F. W. on snapping hip, 1268
 Jones, H. T. irrigation and closure for pyogenic arthritis, 200
 Jones, L., anatomy of shoulder 1220 1245
 comminuted fracture or fracture-dislocation, shoulder 469
 diagnosis of tears, supraspinatus tendon, 1222
 multipurpose plastic repair shoulder 1247
 tendoplasty procedure, shoulder 472
 Jones, R., approach, knee, 144
 arm splint, 67
 manipulation, pes planus, 1819
 operation, calcaneovalgus, 1227
 operation, claw toe, great toe, 1294
 hammer toe, 1627
 split patellar approach, 143
 stabilization of foot, 1215
 tendon transference for claw toes and cavus, 1200
 for radial nerve paralysis, 768

K

- Kahn, E. A., dislocation of first cervical vertebra, 464
 Kaplan, L., on buritis, 1270
 Kaplan, N., nonoperative treatment of congenital equinovarus, 1566
 Kappis, on snapping shoulder 1269
 Keller W. L., bunion operation, 1532
 Kelly R. P., eradication of cavities and skin defects prior to bone grafting, 614
 Key J. A., arthrodesis of knee, 940
 Charcot joints, 830
 fractures of head and neck of radius, 494
 on osteomyelitis, 1220
 on pyogenic arthritis, 181
 Keyes, D. C., relation of disc injury to osteophytes, 273
 Kildner F. C., congenital dislocation of hip, technic, open reduction, 1805
 operation for pes planus, 1819
 King, A. C., internal fixation, fractures, neck of femur 435
 King, B. B., pellastraxial arthrodesis, 1229
 two stage osteotomy 1017
 King, D. dislocation of hip with fracture of femur 283
 hindquarter amputation, 225
 internal fixation after spine fusion, 977
 open reduction, dislocation, hip with fracture of acetabulum, 294
 regeneration of semilunar cartilage, 251
 King, T., results of osteotomy for hypertrophic arthritis of hip, 856
 Kirby F. J. baseball pitcher's elbow, 281
 Kirk, N. T. amputation thru middle third of leg, 817
 apertosteal supracondylar tendoplasty amputation thru thigh, 818
 Kirkin, J. W. mobilization of nerve, 744
 myelography to determine avulsion of nerve roots, cervical spine, 787
 optimum time for operation on peripheral nerve injuries, 28
 peripheral nerve injuries, 735
 technic of neurography 746
 Kirschbaum, J. D., resection of metacarpal bone with substitution of a graft, 1194
 Kite, J. K., brace for congenital pseudarthrosis, 1889

- Kite, J. K.—Cont'd
 correction of deformities of foot, in cerebral palsy 1479
 indications for arthrodesis in tuberculosis, children, 228
 modification of Hoke stabilization of foot, 1224
 nonoperative treatment of congenital equinovarus, 1566
 Kleinberg, S., on Ballux valgus, 1822
 on tennis elbow 1258
 operation for posterior torsion, head of humerus in obstetrical palsy 1509
 treatment of tennis elbow, 1258
 Klumpke paralysis, 785, 1566
 Knight, J., back brace, 58
 Knight, A. P., eradication of cavities and skin defects prior to bone grafting, 614
 osteomyelitis following gunshot wounds and compound fractures, 1147
 Knight, R. A., end results, arthroplasty of hip, 1026
 fractures of astragali, 284
 tibial condyles, 400
 malunited Colles' fracture, 580
 Knowles, F. L., pin for internal fixation, 95, 436
 Kocher T. approach to ankle and tarsus, 122
 approach to elbow 188
 to hip, posterior 149
 to knee, anterolateral, 141
 "U 143
 to os calcis, 171
 to shoulder, 189
 technic, costotransversectomy 929
 Koenig, P., approach to ankle, 140
 Kondeison's operation for elephantalasia, 1279
 Kronscher P. H., transference, erector spinae muscles for paralysis of gluteal muscles, 1223
 Krida, A., correction of anteversion of hip by manual osteoclasis, 1801
 Kuhns, J. G., low back pain, 864
 on buritis, 1269
 Kulowald, J. drainage, tuberculous retropharyngeal abscess, 925
 on Pellegrini-Stieda's disease, 277
 Kuntzsch, G. intramedullary fixation of fractures, 263
 Kustner on obstetrical paralysis, 1508

L

- Lacey H. B., internal derangement of joints, 227
 Lambotte, A., intramedullary fixation of fractures, 265
 Lambrinudi, C., operation for paralytic equinus, 1242, 1243
 on cavus deformity, 1298
 operation for pes calcaneus, 1227
 stabilization of foot, 1215
 Lange, P., closed reduction of congenital dislocation of hip, 1596
 after-treatment, 1598
 technic, 1600
 development of tendon transference, 1228
 internal fixation of spine, 945
 osteotomy for internal rotation deformity of shoulder, 1508
 transference, erector spinae muscles for paralysis of gluteal muscles, 1223
 Langenbech, H., anteromedial approach to knee, 140
 internal fixation of fractures, neck of femur 435
 posterior approach to hip, 149
 Lantsovina, L., operation for congenital subluxation of fifth toe, 1882
 Landius, P. W. bunion operation, 1532
 etiology of spastic flat foot, 1816
 operation for congenital amputation of fifth toe, 1561
 tendon transference for dorsal bunion, 1251
 Largh, approach to hip, 146
 LeCocq, B., arthrodesis of hip, 952
 Lee, H. G., open reduction, avulsion fractures, tibial attachment of cruciate ligaments, 264
 Legg A. T. transference tensor fasciae femoris muscle, paralysis of gluteal muscles, 1223
 Lehmann, E. P. neurofibromatosis, 1209
 Lehmann, O. calcification of trochanteric bursa, 1277

- LeMessurier, A. B. reconstruction, patellar tendon, 122
 repair chronic, 287
 technique, 287
 Lenhard, H. E., results, removal of intervertebral discs without fusion, 861
 Lesser, L., stabilization of foot, 1314
 Leventhal, D. H., resection of metatarsal bone with substitution by metatarsal, 1194
 Leveuf, J., arthrodesis of shoulder 1007
 Levine, M. A., open reduction of central dislocation of hip, 293
 Lewin, P., arthrodesis of spine, 973
 Lezer, L., on arthroplasty 1032
 operation for traumatic genu recurvatum, 418
 Liebolt, F. L., arthrodesis of wrist, 990
 Linton, R. L., removal of fatty deposits, 878
 Lippman, fractures, neck of femur, 124
 Lipcomb, I. H., results, removal of semilunar cartilage, 250
 Lister's amputation, 295
 Livingston, A. L., rerouting of peroneal nerve, 45
 sensory effect of nerve injury 736
 Lorenz, A., closed reduction, congenital dislocation of hip, 1596, 1597
 congenital dislocation of hip, bifurcation operation, 1616
 Lortholier, stabilization of foot, 1318
 Love, J. G., results, removal intervertebral disc, 861
 Lowe, P., cartilage knife, 91
 Lowman, C. L., asymmetrical influence of faulty knee, 1401
 congenital dislocation of hip, shelf operation, 1614
 fascial transplants for paralysis of abdominal muscles, 1403
 on paralysis of muscles of abdomen and trunk, 1490
 operation for dislocation of sternoclavicular joint, 346
 for Madelon's deformity 1636
 Lock, J. A., classification, lesions of patella, 278
 etiology of Dupuytren's contracture, 1265
 internal derangement of joints, 277
 reconstruction of hip, 660
 saw 83
 Ludloff, medial incision, drainage hip or pelvic abscess, 204
- M
- Maa, fat emboli in intramedullary fixation of fracture, 370
 MacAusland, A. R., approach to elbow 167
 arthroplasty 1053
 biopsy of 1067
 elbow 1111
 knee, 1076
 MacAusland, W. R., arthroplasty elbow 1111
 arthroplasty, knee, 1076
 open reduction, anterior dislocation of semilunar bone, 304
 MacFarlane, M. O., gas gangrene, 379
 Macey, H. R., operation for elephantiasis, 1283
 tendon carrier 82
 Magnuson, P. D., on Brackett operation, 659
 reconstruction, knee for hypertrophic arthritis, 848
 wiring of patella for fracture, 410
 Maiborner, H. R., open reduction, anterior dislocation of semilunar bone, 305
 Markello, A., operation for calcaneal spurs, 1840
 Martin, T., treatment of tennis elbow 1258
 Martin, L. D., cartilage clamp, 91
 circumferential wire loop for fractures of internal patella, 408
 internal fixation, fractures, neck of femur 42
 Martin, P. H., slipped upper femoral epiphysis, 891
 Massart, R., congenital dislocation of hip, osteotomy and shelf periton, 1616
- Mauck, H. P., repair, internal lateral ligament, knee 260
 May, H., operation for recurrent dislocation of shoulder 325
 Mayor, J. H., exposure posterior interosseous branch of radial nerve, 764
 Mayer, L., development of tendon transfer on paralysis of muscles of abdomen and trunk, 1100
 on snapping hip, 1269
 operation for paralytic pelvic obliquity 1404
 for recurrent dislocation of temporomandibular joint, 214
 tendon transference for paralysis, gastrocnemius muscle, 1210
 test, weakness, lateral abdominal muscles, 1401
 transference for paralysis supinator muscles, trapezius muscle for paralysis, deltoid, 1411
 Mayfield, P. H., approach to lower end of exposure sciatic nerve, 760
 posterior interosseous branch, radial nerve, 764
 Mayo, C. H., bunion operation, 1520
 McBride, E. D., bunion operation, 1527
 McCarroll, H. L., congenital dislocation of hip, indications for arthrodesis of hip in children, 948
 operation for congenital dislocation of patella, 1594
 rotational palsy 1487, 1488
 stabilization of foot, 1318
 tendon transference, knee, in cerebral palsy 1481
 transference of peroneal tendons, 1206
 McDonald, J. L., lumbar sympathectomy for inequality in leg length, 1426
 McElvenny, R. T., neuroma of plantar nerve (Morton's toe) 1535
 operation for congenital hallux varus, 1563
 McFarland, H., on congenital pseudarthrosis of tibia, 1620
 McKeever, D. C., intramedullary fixation of clavicle, 456
 McKeever, W. L., blood supply to astragalus, excision, fractured olecranon, 493
 indications for arthrodesis in tuberculosis, 935
 McKinnon, arthrodesis of spine, 973
 McLaughlin, H. L., approach to shoulder 157
 classification, complete ruptures, musculotendinous cuff, shoulder 1242
 etiology of tears of supraspinatus tendon, 1246
 repair incomplete tears, supraspinatus tendon, 1240
 massive tears musculotendinous cuff, 1244
 McMaisters, P. E., coccygoid osteomyelitis, 1154
 McMurray, T. P., osteotomy for hypertrophic arthritis, hip, 458
 osteotomy for nonunion, neck of femur 870
 sign for diagnosis, injury of semilunar cartilage, 142
 McWhorter, G. L., approach to shoulder 159
 Mead, W. H., open reduction, anterior dislocation, semilunar bone, 305
 Menard, tuberculous abscess of spine 824
 Mercer, W., anterior fusion for spondylolisthesis, 1626
 costotransversectomy, 929
 Meyerding, H. W., mallet, 98
 removal of Baker's cyst, 1374
 Milch, H., approach to lachrym, 1186
 correction of genu valgum, 1164
 cuff-resection, ulna, 598
 derangement of distal radio-ulnar joint, 355
 operation for pronation contracture, 1048
 for recurrent dislocation of elbow 325
 for recurrent dislocation, metacarpophalangeal joint, thumb 237
 reconstruction of ligaments, distal radio-ulnar joint, 352

- Milch, H.—Cont'd
 resection of ischium, 1188
 of radius with substitution of fibular graft, 1194
- Milgram, J. E., arthrodesis of knee, 1000
- Mingos, J. E., tangential fracture of patella, 412
- Miller A., pseudarthrosis, 1209
- Miller E. M., arthroplasty animal experiments, 1060
- Miller O. L., fractures of astragalus, 322
 operation for pes planus, 1222
 stabilization of foot, 1217, 1227
- Milliken, development of tendon transference, 1223
- Mills, G. P., treatment of tennis elbow 1258
- Millroy's disease, 1279
- Miltner L. J., resection of os calcis and reconstruction, 1130
- tuberculosis, bones of foot, 309
- of long bones, 1151
- Mitchell, W. D. R., amputation for tuberculous, 322
- Mitchner, J. M., corrective knee splint, 37
- Mixter S. J., fixation, following dislocation of first cervical vertebra, 462
- Mixter W. J., ruptured intervertebral disc, 582
- Moe, J. H., on paralysis of muscles, abdomen and trunk, 1400
- tendon transference for weakness, triceps surae, 1212
- Molesworth, W. H. L., approach to elbow 168
- Mondor H., intramedullary fixation of fractures, 282
- Moore, A. T., blade plate for fixation of trochanteric fractures, 38, 427
 internal fixation of hip after fusion, 1002
 lateral position for spine fusion, 975
 pin, for internal fixation, 436
 prop graft in spinal fusion, 975
- Moore, R. H., on leg lengthening, 1427
- Moore, J. H., delayed (two stage) bone graft, 624
 osteotomy-osteoclasis, 1014
 posterior glenoid abutment for posterior subluxation, humeral head, 1210
- Moore, R. D., shortening of femur by resection, 1437
- Moriera, G., on snapping hip 1263
- Morris, H. D., amputation, upper third of forearm, with resection of biceps tendon, 802
 bone graft for defect of metacarpal bone, 728
- Mueller F., closed reduction, congenital dislocation of hip, after treatment, 1598
- Mueller G. M., on wounds of joints, 220
- Mumford, E. B., congenital dislocation of patella, 1593
 excision, outer end of clavicle, 388
 on Sudeck's atrophy 850
- Munro, A. H. G., dislocation of lumbar spine, 453
- Murphy P., dislocation of first cervical vertebra, 484
 mobilization of nerve, 744
 myelography to determine avulsion of nerve roots, 747
 optimum time for operation on peripheral nerve injuries, 739
 peripheral nerve injuries, 735
 rupture, cervical discs, 371
 lumbar discs, 587
 technic, neuroorthopaedic 746
- Murphy J. R., arthroplasty 1052
 arthroplasty animal experiments, 1060
 jaw 1110, 1112
 approach, temporomandibular joint, 182
 chelotomy, 332
 lateral U approach to hip, 148
 retractor 55
 tendon transference for paralysis median and upper nerves, 778
- Murray C. H., fixation of fractures with plate and screws, 364
- Murray G., bone graft to carpal scaphoid, 702
 nonunion, carpal scaphoid, 697
 fixation, dislocation of acromioclavicular joint, 380
- Nachlas, L., congenital dislocation of hip, bucket-handle acetabuloplasty 1614
- Nardi, C., intramedullary fixation of fractures, 388
- Neff, arthroplasty animal experiments, 1060
- Neufeld, A. J., nail for fixation of trochanteric fractures, 38, 427
- Nicholson, T., dislocation, first cervical vertebra, 462
- Nicola, T., operation for recurrent dislocation of shoulder 324
- Nicoladoni, development of tendon transference, 1223
- Nicolayson, I. J., internal fixation, fractures, neck of femur, 458
- Nieny stabilization of foot, 1214
- O
- Ober P. R., forward transference, tibialis posterior tendon, 1208
 operation, paralysis, deltoid muscle, 1418
 operation, paralysis, quadriceps muscle, 1237
 posterior approach, hip, 149
 posterior drainage of hip, 302
 tendon transference, paralysis gastrocnemius muscle, 1208
 tendon transference, paralysis triceps surae, 1421
 erector spinae and tensor fasciae latae for paralysis of gluteal muscles, 1255
- Obletz, R. E., drilling, aseptic necrosis, head of femur 302
- O'Donoghue, A. F., jack, hyperextension, spine, 68
- O'Donoghue, D. H., intramedullary fixation, following arthrodesis of toe, 1294
 osteotomy for torsion of tibia, 1269
 transference, hamstring muscles for paralysis quadriceps, 1244
 transference, tibialis anticus and extensor hallucis longus tendons, 1294
- Oller P., approach to tarsus, 129
- Orthoplasty 1052
- Orell, S., chemically preserved, homogeneous bone, 684
 on novum, 635
- Orri, J. A., arthrodesis ankle, following poliomyelitis, 1245
- Osborne, R. P., posterior approach to hip, 149
- Osmond, R. B., fixation, following dislocation of first cervical vertebra, 462
 knee, posterior approach, 144, 199
 supracondylar osteotomy of femur 1025
 treatment of tennis elbow 1258
- Osmond-Clarke, H., nonunion of carpal scaphoid, 697
- Putti-Platt operation, 222
- Outland, T. A., on supraspinatus syndrome, 1220
- P
- Paci, closed reduction, congenital dislocation of hip, 1598
- Palmer I., anatomy of knee, 213
- Parrish, development of tendon transference, 1255
- Patterson, F., classification, fracture, neck of femur 428
- Payr E., on arthroplasty 1052
- Peabody C. W., anterior tibial transference for recurrent clubfoot, 1662
 congenital club foot, osteotomy for, 1620
 on congenital metatarsus varus, 1585
 study tendon transposition of lower extremity 1229
 tendon transference, paralysis, muscles of foot, 1202
 tendon transference, paralysis (triceps surae, 1212
 transference of peroneal tendons, 1206
- Pearson, attachment for Thomas splint, 42
- Poise, C. N., obturator neurotomy following arthrodesis of hip in children, 945
- Pemberton, R., on chronic synovitis, 327
- Perleman, R., drainage of pelvic abscess, 208
- Petter C. K., arthrodesis of spine, 372
- Phalen, G. R., on leg lengthening, 1427
- Phelps, W. M., cerebral palsy 1455, 1466, 1469, 1487
 neurotomy, tibial nerve, 1477
 resection of scapula, 1189
 test for gracile contracture, 1423
- Plemister D. B., arthroplasty animal experiments, 1060
 congenital dislocation of hip, shelf operation, 1613
 conservative surgery for malignant bone tumors, 1187
- N

Thiemister D. H.—Cont'd
fixation, dislocation of acromioclavicular joint, 350
onlay bone graft without internal fixation, 610 623
pathology of aseptic necrosis, head of femur, 639
reaction of lower end of femur and knee reconstruction with tibial graft, 1185
surgical arrest of epiphyseal growth, 1440
Proffitt, H. L., operation for recurrent dislocation of shoulder, 322
Platt, H. L., surgery for congenital lateral ligament, knee, 261
Ponsell, J. L., bunion operation, 1532
Porter, J. L., drilling for aseptic necrosis, head of femur, 639
Potts, F. N., tuberculosis of os calcis, 912
Poutz, J. C., on snapping hip, 1263
Putt, V., anterior bone block for paralytic arthrodesis, knee with tibial graft, 944
arthrodesis, knee with tibial graft, 944
arthroplasty, 320 1097
Knee, 1074
birth trauma to shoulder, 1505
closed reduction, congenital dislocation of hip, 1896
after-treatment, 1598
knee, capsulectomy, 1030
posterior approach, 144 199
on leg lengthening, 1428
open reduction, congenital dislocation of hip, operation for absence of tibia, 1871
for recurrent dislocation of shoulder, 223
osteotomy for anterior torsion, head of humerus in obstetrical palsy, 1509
partial absence of tibia, 1874
posterior bone block, elbow to limit extension, 1422

Q

Queckenstedt (test), 481

R

Record, E. E., arthrodesis of ankle following poliomyelitis, 1345
Regan, E. M., prop. graft in spinal fusion, 978
Regan, J. M., patellectomy, 249
Reichenheim, J., operation for recurrent dislocation of elbow, 226
Richards, J., dislocation of hip with fracture open reduction of hip, 294
Ridlon, J., closed reduction, congenital dislocation of hip, 1598
closed reduction, congenital dislocation of hip after treatment, 1599
Risser, J. C., jacket, 1547
determination, cessation of growth of spine, 1446
Rizzo, P. C., transference, anterior thigh musculature, for paralysis of gluteal muscles, operation for recurrent dislocation of shoulder, 325
Robert, J. W., arch support, 30
Robert, J. W., approach to acromioclavicular joint, 167
Robertson, I. M., cancellous grafts, 321
Rodger, B. I., osteotomy for internal rotation of femur, 1506
Rogers, M. H., dislocation of knee, 786, 818
Rogers, S. P., diarthrosis of lower extremity, 791
Rogers, W. A., dislocation of first cervical vertebra, 464
dislocation of lumbar spine, 483
open reduction and fusion, fracture-dislocation, cervical spine, 463
Roeren, L., arthrodesis, knee, 1000

Roofe P. G., sensory innervation of annulus, 268
Rountree, C. H., arthrodesis of shoulder with excision of tubercle, 1144
Rowe, C. H., approach to shoulder, 153
Rowe, M. J., Jr., approach for osteotomies, upper end of tibia, 843
Rowe, M. J., on Brackett operation, 639
Ryloie, D., sympathetic ramification for cerebral palsy, 1474
tendon transference to restore opposition, 722
Rush, bone holding forceps, 88
Rush, H. L., intramedullary fixation of fractures, 368
Rush, L., intramedullary fixation of fractures, 368
Ryerson, L. W., arthrodesis of spine, 976
intramedullary bone graft, 633
operation for congenital absence of radius, 156
resection of scapula, 1189
stabilization of foot, 1318
triple arthrodesis, 1320

S

Salvia, development of tendon transference, 1233
Santon, J. V., pathology of aseptic necrosis, head of femur, 630
Saunders, J. B. de C. M., anatomy of knee, 231
arthrodesis of wrist, 939
cortical versus cancellous grafts, 121
diagnosis, acute injuries, ligaments of knee, 57
leg lengthening operation, 1427 1432
on dislocation of biceps tendon from bicipital groove, 1256
on supraspinatus syndrome, 1230
repair acute rupture, posterior cruciate ligament, 265
Sayre suspension, 80
Scaglietti, O., osteotomy, humerus for posterior torsion of head in obstetrical palsy, 1509
posterior bone block of elbow to limit extension, 1422
Schaefer, F., approach, ankle, 140
Schanz, osteotomy for congenital dislocation of hip, 1617
osteotomy for nonunion neck of femur, 670
Schein, A. J., calcification of trochanteric bursa, 1277
open reduction, dislocation of finger joints, stabilization of foot, 1318
Schmidt, A. C., Milwaukee brace for scoliosis, 1880
Schmidt, J. E., resection of os calcis with substitution by iliac graft, 118
Schottstaedt, E. R., cortical versus cancellous grafts, 121
Schrock, H. D., operation for congenital elevation of scapula, 1030
Schumm, H. C., arthrodesis of hip, extra articular, 918
Schwartz, R. P., stabilization of foot, 1318
Schwartzmann, J. R., operation for congenital dislocation of patella, 1894
tendon transference, knee, in cerebral palsy, 1481
Scoville, W. H., neck compression test, 372
Scouder, C. R., approach to shoulder, 155
open reduction, old unreduced dislocation of repair chronic rupture, anterior and posterior cruciate ligaments, 287
Seddon, H. J., bridging gaps in peripheral nerves with autogenous grafts, 745
on Lamberton operation, 1242
summary of operation on peripheral nerve injuries, 739
summary of diagnosis, prevention, treatment, and prognosis, Pott's paraplegia, 925 926
Belig, S., open reduction, dislocation of finger joints, 309
Belig-Chandler, intrapelvic neurotomy, 1488
Bell, L. S., correction of tibial torsion, panying congenital

- Bever, J. W., operation for internal rotation and adduction contracture, shoulder 1604
 supracondylar fracture of humerus, 570
 Shanda, A. R., internal derangement of joints, 237
 Shepherd, V. F., on supraspinatus syndrome, 1230
 Sherman, H. M., congenital dislocation of hip, open reduction of, 1463
 tendon transference for claw toe and cavus deformity, 1293
 Sherman, M. S., pathology aseptic necrosis, head of femur, 650
 Shorbe, H. B., open reduction, old unreduced carpometacarpal dislocation, 340
 Simpson "sugar tong" splint, 70
 Sloane, D., operation for congenital hallux varus, 1664
 Stocum, D. B., amputations, 787
 operation for recurrent dislocation, carpo-metacarpal joint, thumb, 226
 rounded epicondylar tendoplasty amputation thru thigh, 219
 Smille, I. B., excision of semilunar cartilage, 250
 internal derangement of knee, 237
 mechanism of tears, semilunar cartilage, 23
 regeneration of semilunar cartilage, 253
 Smith's fracture, 561
 Smith, A. Dely., removal of hemivertebra, 1622
 scoliosis, 1543
 Smith, A. R., congenital dislocation of hip, shell operation, 1609
 operation for calcaneal spurs, 1541
 Smith, P. M., Monteggia fracture, 406
 Smith, H. W., correction of anteversion, hip, by manual osteoclasis, 1800
 Smith, Hugh, conservative treatment of chronic infectious synovitis, 539
 excision ununited tibial tubercle, 884
 internal derangement of joints, 237
 Smith-Petersen, M. N., acetabuloplasty 853
 acetabuloplasty 854
 approach hip, 146
 for arthroplasty 1000
 wrist for arthrodesis, 847
 arthrodesis of sacroiliac joint, 1006
 wrist, 903
 arthroplasty hip mold, 1068
 for complications following fractures, neck of femur 813
 atrophic arthritis, elbow 845
 upper extremity 845
 instruments, 89
 internal fixation, fractures, neck of femur 425
 nail, 90
 fixation following arthrodesis of hip 1002
 Vitallium as interposition material in arthroplasty 1037
 Soeur, R., calculation of length of intra medullary pins, 372
 intramedullary fixation of fractures, 369
 Sorrel, E., arthrodesis of hip, 923
 congenital coxa vara, cuneiform osteotomy 1619
 Soto-Hall, R., bone graft to carpal scaphoid, 701
 chondromalacia of patella, 901
 fusion of Charcot joint, 831
 nonunion, carpal scaphoid 697
 patellectomy 925
 Souther, R., stripping operation for flexion contracture of hip, 1041
 Spanger, dislocation, thoracic spine, 453
 Speed, J. B., and results of arthroplasty of hip 1066
 and results, arthroplasty of knee, 1073
 internal fixation, trochanteric fractures, 426
 fracture of os calcis, 300
 indication for synovectomy 839
 malunited fractures of ankle, 637
 Colles' fracture, 590
 operation, for congenital defect of mandible, 1378
 for dislocation of sternoclavicular joint, 847
 osteotomy and intramedullary graft, mal united Colles fractures, 587
 technic to Monteggia fractures, 463
 Speed, K., anterior fusion for spondylolisthesis, 1625
 arthrodesis of hip 664
 Speed, K.—Cont'd
 infections, following internal fixation, fractures neck of femur 449
 relation, calcium-phosphorus index to non union, 510
 Sprengel, O. G., approach hip 146
 Spurling, R. G. neck compression test, 572
 optimum time for operation on peripheral nerve injuries, 729
 removal intervertebral disc, 571
 Starr, G. L., on osteomyelitis, 1130
 Stauffer, R., intramedullary fixation, following arthrodesis of toe, 1204
 Steekquist, J., hindquarter amputation, 828
 Steindler, A., arthrodesis, elbow 964
 arthrodesis, shoulder, 1007
 wrist, following poliomyelitis, 1425
 back brace, 66
 coccygodynia, 290
 end results of bone blocks, ankle, 1541
 flexorplasty elbow 1420
 modification, Bever operation, 1306
 on astraglectomy 1335
 on costotransversectomy 839
 operation for calcaneal spurs, 1541
 panstragular arthrodesis, 1236
 stabilization of foot, 1315
 stripping operation for pes cavus, 1295
 surgery for cerebral palsy 1472
 tendon transference for spastic pronation contracture, and flexion contracture of wrist, 1380
 to restore opposition, 779
 weakness, tibialis anticus muscle, 1306
 test, 855
 Volkmann's contracture, lengthening soft tissues, 1218
 Stewart, M. J., fractures of os calcis, 300
 Stiefel, A., neurotomy for cerebral palsy 1474
 neurotomy median and ulnar nerves, 1626
 Stokes-Griffith amputation, 824
 Stone, J. B., operation for defect, tibia, 718
 Stone, M. M., resection distal end of ulna, 590
 Stookay, B., exposure, brachial plexus, 758
 exposure median and ulnar nerves, 771, 777
 peroneal nerve, 751
 radial nerve, 762, 763
 tibial nerve, 754
 Stout, A. P., on synovitis, 1203
 Street, D. M., pin for intramedullary fixation of femur 372
 Stryker, H., turning frame, 61
 walking cast, 25
 Stuck, W. G. muscle flap transplant for aseptic necrosis, head of femur 302
 Sudeck's atrophy 571
 Rodhoff, W., arthroplasty biopsy of, 1063
 Sutherland, R., approach for osteotomies, upper end of tibia, 543
 Swett, P. P., congenital dislocation of hip, osteotomy and open reduction, 1615
 indications for synovectomy 839 842
 Syme amputation, 793, 811
- T
- deTakats, G., on caudalgia, 784
 Talbot, J. H., removal of gouty deposits, 878
 Taylor, A. S., manipulation for dislocation of cervical spine, 437
 on obstetrical paralysis, 1505
 Taylor, C. F. back brace, 57
 Textor, K., on arthroplasty 1063
 Thibodeau, A. A., astraglectomy for calcaneus ? bowing lengthening of tendo achillis, 1679
 Thomas, H. O., splint, lower extremity 25
 Thomas, T. T. internal fixation, fractures neck of femur 425
 on obstetrical paralysis, 1503
 Thompson, C. P., fusion, first and second metacarpals for spastic deformity of thumb 1504
 Thompson, F. A., two-stage osteotomy 1017
 Thompson, F. R., fixation, transplanted tibial tubercle, 313, 1453
 Thompson, J. E., approach to shoulder 164
 approach to femur 173
 to humerus, 181
 to radius, 182
 Thompson, T. C., astraglectomy 1331, 1335
 calcaneal growth of an epiphysis, 1441
 leg lengthening 1457
 quadricepsplasty, 1624
 stabilization of foot, 1318

- Thompson, V. P., "V" osteotomy 1031
 Thomson, J. E. M., comminuted fractures of patella, 410
 fractures, neck of femur 436
 Thomson, A., gas gangrene, 379
 Thornton, L., nail for fixation of trochanteric fractures, 477
 Tinel sign, 75
 Todd, T. W., atlas of skeletal maturation, 1441
 Toumey, J. W., internal fixation after spine fusion 9
 Toupet, posterior bone block, ankle 1339
 Townsend-Gillilan plate 93
 Trommald, J. P., stenosis of abductor and extensor tendons, thumb 1236
 Troot, R. H., tendon transplantation for radial nerve paralysis 788
 Trout, P. C., end results of arthroplasty of knee, 1078
 Trumble, H. C., arthrodesis, hip, extra-articular 919
 Truslow, W., on hallux valgus, 1633
 Tubby, A. H., transference, paralysis of supinator, forearm, 14 4
 Turner, W. G., dislocation of first cervical vertebra, 464

U

- Urist, M. R., on dislocation of acromioclavicular joint, 349

V

- Valla, J., fractures, neck of femur 436
 Van Demark, R. E., removal of Baker's cyst, 12 4
 Van Gorder, G. W., open reduction, comminuted fractures of elbow 476
 Van Otterloo, J. dell., fusion of spine, 907
 Vascconcelos, amputation, 793
 Velpau, development of tendon transference, 1288
 Vere-Hodge, fixation, dislocation, acromioclavicular joint, 350
 Verrall, P. J., on snapping shoulder 1269
 Vinke, T. H., skull tongs, 62
 Volkmann, R., synovectomy for tuberculosis, knee, 914
 Vom Saal, P. H., on paralytic scoliosis, 1410
 scoliosis, 1843
 correction of, prior to fusion, 1847
 measurement of curves, 1844
 Von Lachum, H. L., removal of hemivertebra, 16 3
 scoliosis, 1843
 Voishil, A. F., anatomy of knee, 228
 indications, repair cruciate ligament, 263
 internal derangement of joints, 217
 repair ligaments, knee, 259
 tibial collateral ligament bursitis, 1273
 Vulpius, O., development of tendon transfer ence, 1288
 lengthening of tendo achillis, 1478
 osteotomy internal rotation deformity of shoulder 1608

W

- Wagner J. H., sliding graft, 632
 Wagner L. C., correction, clawtoe, great toe, 1294
 transference, anterior thigh muscles, paralytic gruteal muscles, 1289
 Wagoner, O., approach to spine, 182
 Walmaley, R., function of semilunar cartilages, 215
 regeneration of semilunar cartilages, 233
 Walton, G. L., manipulation for dislocation of cervical spine, 487
 Wan, P. E., resection of os calcis and reconstruction, 1180
 Waza, S. H., complications following patellectomy 467
 Watkins, J. T., tendon transference, claw toes and cava, 1240
 Watson Jones, R., approach to hip, 150
 arthrodesis of hip, 1003
 for hypertrophic arthritis, 856
 avulsion, proximal end of fibula, 406
 dislocation, hip with fracture of femur 299
 knee, 291

- Watson-Jones, R.—Cont'd
 Monteggia fracture, 493
 operation for recurrent dislocation of ankle, 310
 optimum position for arthrodesis, wrist, 927
 two table, postural reduction, fractures of spine, 58
 Weber F. P., neurofibromatosis, 1209
 West, P., apparatus for leg lengthening 1429
 Westerborn, A., intramedullary fixation of fractures, 265
 White, J. R. A., congenital dislocation of head of radius, 1635
 White, J. W., calculation of growth of an epiphysis 1441
 carpectomy for intractable flexion deformity wrist, 1049
 internal fixation after fusion of hip, 1002
 lengthening tendo achillis, 1013
 on leg lengthening, 1428
 shortening of femur 1454 1456
 surgical arrest of epiphyseal growth, 1450
 transference of tibiaalis anterior, 1304
 Whitman, A., fascial transplant for paralysis, serratus magnus muscle, 761
 modified loop operation for paralytic equinovagis, 1216
 Whitman, R., arch support, 29
 astraglectomy 1222
 loop operation for paralytic equinovagis, 1346
 reconstruction operation, 663
 stabilization of foot, 1314
 trochanteric cubeliform osteotomy femur 1044
 ununited fractures, neck of femur 448
 Wilkie, D. P. D., on congenital synostosis, radius and ulna, 1632
 Willard, D. F., dislocation, first cervical vertebra, 463
 Willems, C., treatment, wounds of joints, 220
 Williams, P. C., back brace, 55
 treatment, back pain, 160
 Williamson, G. A., on paralysis of muscles, abdomen and trunk, 1460
 Willen, L. J., arthrodesis of hip, 856
 Wilson, E. H., on osteomyelitis, 1120
 Wilson, J. C., arthrodesis of hip, 953
 fracture, neck of femur in children, 449
 Wilson, P. D., anterior capsulotomy for flexion contracture, elbow 1048
 calculation of growth of an epiphysis, 1441
 on congenital pseudarthrosis of tibia, 1880
 on leg lengthening, 1427
 on xanthomatous tumors of joints, 1204
 posterior capsulotomy of knee, 1031
 repair transverse rupture, supraspinatus tendon, 1212
 slipped upper femoral epiphysis, 891
 trochanteric arthroplasty 663
 Wolcott, circulation, head of femur 648
 Wood, G. O., eradication of cavities and skin defects prior to bone-grafting, 614
 osteomyelitis following gunshot wounds and compound fractures, 1147
 Woodhall, R., optimum time for operation on peripheral nerve injuries, 59

Y

- Yee, L. H. K., approach to shoulder 159
 Yglesias, L., dislocation, first cervical vertebra, 464
 Young, C. R., operation for hammer toe, 1539
 Young, P., resection of tendo achillis for xanthoma reconstruction with fascia, 1207
 Young, H. H., patellectomy 449
 treatment of spasmodic torticollis, 1811
 Young, J. K., on hallux valgus, 1633
 Young, R. H., on wounds of joints, 20
 Yount, C. C., deforming influence of iliofibular band, 1372
 division, iliofibular band, 1032
 tendon transference, paralysis, quadriceps muscle, 1858

Z

- Zachary R. B., end results of tendon transplantation for radial nerve paralysis, 788
 Zadek, I., congenital coxa vara, 1619
 operation for achillobursitis, 1271
 for pes planus, 1624

SUBJECT INDEX*

A

Abduction contracture, hip, 1039 1372
 humerus splint, 83
 Abacosa, Brodie's 1136
 pelvic, 703
 tuberculous, 919
 cervical spine, 924
 costotransversectomy for 9 9
 dorsal spine 9 4
 hip 9 9
 aspiration, 9 0
 incision and drainage, 9 0
 lumbar spine 9 0
 paravertebral, 9 1
 posterior triangle of neck, 925
 Pott's paraplegia and, 925
 proxa, 9 2
 retropharyngeal, 9 4
 Absence, femur 15 6
 Absula, 15 6
 radius, 1576
 tibia, 1571, 1574
 Acetabuloplasty bucket handle, for congenital
 dislocation hip, 1614
 Smith-Petersen, 833
 Acetabulum, fractures fresh, 93
 malunited, 939
 intrapelvic protrusion, 993
 Achillia, bursa, 1270
 tendon, lengthening, 1018
 ossification, 1223
 rupture, 1443
 Achondroplasia, 1165
 Acromegaly 1166
 Acromioclavicular joint, arthritis, acute infec-
 tious, 215
 dislocation, 249
 excision outer end of clavicle, 355
 surgical approach, 162
 Acromioplasty 244
 supraspinatus syndrome, 1 41
 Actinomycosis of bone, 1153
 Acute affections, bones, pyogenic osteomyelitis,
 chronic stage, 1132
 operative treatment, 1130
 subacute stage, 1132
 infectious arthritis, 191
 traumatic arthritis, 227
 Adduction contracture, hip, spastic, 1487
 subcutaneous tenotomy 1043
 subtrochanteric osteotomy 1043
 shoulder 1046
 Adhesions, intra-articular 1012
 arthroplasty 1052
 shoulder excision and manipulation, 1240
 Adolescent coxa vara, 888 (see slipped upper
 femoral epiphysis)
 Advancing skin flap, 1263
 Affections, bone, miscellaneous, 1127
 bursae, 1269
 fascia, 1265
 shoulder 1269
 lymphatic system, 1279
 muscles 1212
 nervous system, 1287 1485
 postural, 1616
 skin, fascia, bursae, and lymphatic system,
 1283
 static, 1516
 tendon sheaths, 1212 1246, 1259
 tendons, 1212, 1234
 Albers-Schönberg disease, 1185
 Amputations, 787
 cuneiplastic, 808
 closed, 787
 ankle, Boyd, 814
 Syme, 812
 carpus, 801
 fingers, 800
 disarticulation, 801

Amputations closed, fingers—Cont'd
 distal to proximal portion of proximal
 phalanx, 800
 proximal portion of proximal phalanx,
 801
 finger tip, 800
 foot, Boyd, 814
 Syme, 812
 forearm, ideal level, 802
 upper third, 802
 forequarter 803
 hand, 801
 hindquarter 828
 hip, disarticulation, 824
 posterior flap technic, 823
 humerus between supracondylar area and
 surgical neck, 804
 supracondylar 803
 surgical neck, 804
 knee, disarticulation, 818
 leg, middle third, 815 817
 upper third, 818
 metatarsal bone, single, 811
 metatarsophalangeal, 811
 principles of technic, 797
 shoulder disarticulation, 805
 thigh, end bearing, 819-824
 ischial-bearing, 824
 through humerus, 803
 through metacarpal bone, 801
 toes, 810
 base of proximal phalanx, 810
 transmetatarsal, 811
 foot, obsolete, 812
 for coccydiodal osteomyelitis, 1184
 plant cell tumor of bone, 1195
 Levels of, ankle, 795
 arm, 793
 elbow 793
 fingers, 799
 foot, 794
 forearm, 92
 forequarter 793
 hip, 797
 knee, 796
 leg, 796
 lower extremity 794
 shoulder 793
 thigh, 796
 upper extremity 799
 wrist, 792
 Lower extremity 789 794
 Open, 830
 circular technic, 822
 final repair of stump, 825
 forefoot, for vascular disease, 822
 hip 824
 knee, 823
 preparation of stump for final closure,
 824
 principles, 820
 skin flap technic, 822
 skin grafts, 824
 osteogenic sarcoma, 1197
 tuberculous bones and joints, 933
 upper extremity, 788 789 800
 Anatomy and function, knee, 228
 congenital dislocation of hip, 1594
 shoulder 1230 1246
 Anemia, treatment, 13
 Angioma, bone, 1195
 Angulation, toes or fingers, congenital, 1561
 Ankle (see also Tarsus, foot)
 amputation, levels of, 795
 closed, Boyd, 814
 Syme, 812
 ankylosis, extra-articular in equinus, 1018
 intra-articular osteotomy 1024
 apparatus for inducing motion, 73
 arthritis, acute infectious, 195
 atrophic, 842
 hypertrophic, 847

*To facilitate finding the correct volume referred to, the page numbers of each volume are printed at the top of each page of the index.

- Ankle—Cont'd
 arthrodesis, anterior method, 394
 following poliomyelitis, 1345
 Hatt, 396
 panastagular, 1329
 posterior method, 396
 aspiration, 195
 astraglectomy, 1332
 braces, 32
 bursitis, 1270
 casts, 31
 Charcot's, 381
 deformities, 1018 1290 (see also Foot)
 dislocation, fresh, 390
 recurrent, 399
 drainage anterolateral incision, 195
 anteromedial incision, 195
 anteromedian incision, 196
 posterolateral incision, 195
 posteromedial incision, 195
 draping, 100
 equinus deformity, lengthening of tendo
 achillis and posterior capsulotomy
 1018
 osteotomy, 1022
 exposure, epiphyseal cartilage, 1443
 fracture, fresh, 391
 anterior margin of tibia, 394
 bimalleolar (Pott's), 391
 explosion, 395
 lateral malleolus, internal fixation, 391
 medial malleolus, internal fixation, 391
 posterior malleolus, internal fixation, 391
 trimalleolar (Cotton's), 393
 malunited, 328
 arthrodesis, 333
 bimalleolar (Pott's), 327
 diastasis, tibia and fibula, 321
 supramalleolar osteotomy, 333 330
 trimalleolar (Cotton's) refracture, 332
 ununited, internal malleolus, 335
 incision and drainage, 195
 paralysis, muscles of, tendon transference,
 1382
 plaster pattern cast, 33
 splints, 32
 stabilization operations, 1314
 tenodesis, 1346
 surgical approaches, 137
 T-strap, 34
 Ankylosing arthritis, 341 (see Arthritis,
 atrophic)
 Ankylosis, 1012
 ankle, 1023
 extra-articular, 1047
 arthroplasty, 1043
 brisement forod, 1013
 carpometacarpal joint of thumb, intra
 articular, 1120
 correction of deformity, 1018
 elbow extra-articular, 1047
 intra-articular, 1112
 extra-articular ankle, lengthening of tendo
 achillis, 1018
 elbow extension contracture, 1047
 flexion contracture, 1047
 pronation contracture, 1048
 supination contracture, 1049
 finger, capsulotomy, 1040
 hip, Bouter operation, 1043
 subcutaneous tenotomy, 1043
 transference, crest of ilium, 1039
 jaw, 1041
 knee, in flexion, 1029
 lengthening of quadriceps tendon, 1023
 posterior capsulotomy, 1020
 shoulder, 1046
 wrist, 1049
 femur and patella, 1077
 tibia, 1077
 fingers, extra-articular, 1030
 hip extra-articular, 1028
 intra-articular, 1028
 intra-articular carpometacarpal joint of
 thumb, arthroplasty, 1120
 elbow arthroplasty, 1113
 hip arthroplasty, 1021
 subtrocantero osteotomy, 1043
 jaw arthroplasty, 1109
 knee arthroplasty, 1069
 osteotomy, 1023
 metacarpophalangeal joints, arthroplasty
 1120
 osteotomy, 1023
 patella and femur arthroplasty, 1077
 phalangeal joints, arthroplasty, 1121
- Ankylosis, intra articular—Cont'd
 temporomandibular joint, arthroplasty
 1109
 tibia and femur with freely movable pa
 tella, arthroplasty, 1077
 wrist, arthroplasty, 1118
 extra-articular, 1109 1045
 knee, division iliotibial band, 1023
 extra-articular, 1029
 intra-articular, 1043 1023
 metacarpophalangeal joints, 1120
 multiple, 1122
 patella and femur, 1077
 phalangeal joints, 1121
 radio-ulnar joint, distal, 599
 proximal, 675
 shoulder extra-articular, 1046
 temporomandibular joint, extra-articular
 1048
 intra-articular, 1109
 tibia and femur, 1077
 wrist, intra-articular, 1118
 Abnormalities, congenital, 1556 (see Congenital
 anomalies)
 Anterior bone block, ankle, for paralytic pes
 calcaneus, 1336
 bowlegs, 1164
 cruciate ligament rupture, 364
 poliomyelitis, 1336 (see Poliomyelitis)
 Anteversion, neck of femur manual osteo
 clasis, 1600
 osteotomy, 1401
 Antibiotic therapy, 16
 Apophyseal supracondylar tendoplastic ampu
 tation thigh, Kirk, 819
 Apparatus, 18
 ankle, 13
 braces, 32
 casts, 31
 splints, 32
 T-strap, 34
 braces, 25
 casts, 18
 routine plaster, 18
 skin tight, 20
 technic of application, 19
 walking, 22
 cellulose acetate mixture, 25
 elbow, 37
 braces, 39
 casts, 37
 splints, 37
 traction, 38
 fingers, 39
 splints, 71
 foot, 37
 arch supports, 22
 casts, 27
 metatarsal pads, 30
 shoes, 30
 splints, 37
 toe board, 31
 fracture tables, 26
 hip, 40
 braces, 45
 casts, 41
 to prevent external rotation, 41
 splints, 41
 to prevent external rotation, 41
 traction, fixed, 43
 skeletal, 43
 skin, 46
 knee, 34
 bandages, 40
 braces, 38
 for congenital pseudarthrosis, 1039
 casts, 34
 splints, 35
 corrective, 37
 traction, 40
 materials for internal fixation, bone, 33
 mobilization, 73
 ankle, 73
 elbow, 79
 hip, 77
 knee, 73
 plaster pattern technic, 21
 splints, 21
 plastic casts and splints, 23
 shoulder, 64
 braces, 47
 casts, 44
 splints, 45
 traction, 67
 spine, 49

- Apparatus spine—Cont'd
 braces, 88
 Milwaukee brace, 1550
 Bradford frame, 89
 Carroll attachment, 60 62
 casts, 49
 turn buckle jacket cast, 1847
 sacroiliac belts, 49
 traction, 62
 splints, 23
 convalescent plaster 23
 plaster 21
 upper extremity 64
 wrist, 69
 braces, 2
 casts, 0
 splints, 70
 Approaches, surgical (see Surgical approaches, 135-190)
 Arch supports, 28
 Dickson and Diveler 28
 leather cork, 29
 Roberts, 20
 sponge rubber 8
 Whitman, 29
 Arm, amputations, levels of, 793
 elephantiasis, 1270
 plaster pattern cast, 22
 Arrest of epiphyseal growth, technic, 1448
 Arterial obstruction, treatment, 8
 Arthritis, acute infectious, 191
 atrophic, 842
 ankle, 842
 elbow 845
 arthroplasty 846
 synovectomy 845
 hip, 842
 Jones pseudarthrosis, 843
 knee, 842
 arthrodesis, 843
 arthroplasty and reconstruction, 842
 synovectomy 842
 shoulder, 844
 spine, 842
 toes, 841
 upper extremity 842
 wrist and fingers, 847
 hypertrophic, 847
 ankle, 847
 elbow, 858
 foot, 847
 hip, 851
 acetabuloplasty, 853
 arthrodesis, 858
 arthroplasty 853
 chondrolysis 852
 osteotomy subtrochanteric, 855
 reconstruction, 852
 knee, 847
 arthrodesis, 849
 arthroplasty 849
 excision of osteophytes, 848
 patellectomy 849
 reconstruction, 848
 removal of loose bodies, 848
 synovectomy 848
 patella, 279
 shoulder, 1220
 spine, 842
 conservative treatment, 860
 surgical treatment, 861
 types, 847
 infectious, acromioclavicular joint, 218
 acute stage, conservative treatment, 191
 indications for incision and drainage, 192
 ankle, 195
 elbow 217
 foot, 194
 hip, 201
 arthroplasty, 212
 correction of deformity, 212
 discrepancy in length of leg, corrective procedures, 215
 following internal fixation of fracture, 449
 procedures, residual stage, 212
 stabilization, 214
 knee, 198
 aspiration, 198
 drainage, 198
 incision, irrigation and closure, 200
 irrigation, 200
 residual stage, surgical treatment, 194 212
 sacroiliac joint, 215
 shoulder, 216
 spine, 215
 Arthritis, infectious—Cont'd
 sternoclavicular joint, 216
 subacute stage, conservative treatment, 192
 tarsal joints, 194
 wrist, 219
 low back pain, 858
 osteoarthritis, 847
 pyogenic, 191
 rheumatoid, 841
 syphilitic, 878
 traumatic, acute, 227
 ankle, 822, 826
 elbow 281
 knee, 227
 radio-ulnar joint, distal, 598
 shoulder, 240
 spine, 279
 wrist, 281
 tuberculous, 803
 Arthrodesis, 324
 and rhizotomy cervical spine, 1511
 ankle, following poliomyelitis, 1246
 for malunited fracture, 1232
 Blatt, 596
 cervical spine for spasmodic torticollis, 1511
 elbow *Brittain*, 954
 Gellman, 955
 Steindler 954
 extra-articular 925
 foot, Davis, 1219
 for pes planus, 1521
 for dorsal bunion, 1352
 hip, Daddsley 957
 Howarth, 962
 Chandler, 956
 Dickson-Wullen, 957
 difficult cases, 958
 following infectious arthritis, 214
 for hypertrophic arthritis, 856, 857
 for ununited fracture, neck of femur 822
 Ghormley, 955
 Harris, 1004
 Henderson, 955
 Hibbs, 952
 neurectomy after, 945
 Speed, Kellogg, 953
 Watson-Jones, 856 1001
 Histocharteric, 958
 Intra and extra-articular 925
 articular 924
 knee, Brittain, 942
 for Charcot's joint, 881
 for Hall knee, 1568
 Galloway, 942
 Gray 937
 Hatt, 1000
 Henderson, 942
 Hibbs, 941
 Milgram, 1000
 Putti, 944
 midtarsal joints, epiphyseal, 882
 nontuberculous joints, 994 (see also Tuberculous joints)
 ankle, anterior method, 522 994
 elbow 982
 foot and ankle, 1229
 hip, 1001
 knee 997
 lumbosacral, 947
 anterior 1625
 panastragal, 1229
 sacroiliac, 964 1006
 shoulder, 979 1006
 tarsus, Brewster 1225
 Dunn, 1222
 Hoke, 1222
 Jones, 1227
 triple arthrodesis, 1220
 wrist, 98 1219
 occupit to cervical spine, 464
 panastragal 1229
 sacroiliac joint, Smith-Petersen, 1006
 shoulder *Brittain*, 951
 for Hall joint, 1416
 GHL, 952
 intra-articular and extra-articular 981
 opidum position, 1427
 Putti, 950 1007
 Steindler 1007
 Watson Jones, 979
 spine, Albee, 858
 Bosworth, 975

Arthrodesis, spine—cont'd
 cervical, fracture-dislocation, 462
 to occiput, 464
 clothespin graft, 375
 for scoliosis, 1880
 Henry, 373
 internal fixation of, 377
 King, 377
 modified Albee-Hibbs, 375
 subacromial joint, for malunited fractures
 of os calcis, 523
 thumb in cerebral palsy, 1804
 tuberculous joints, 334
 ankle, posterior method, 336
 elbow, 323
 hip, 344
 Abbott, 355
 Albee, 347
 Brittain, 351
 difficult cases, 352
 extra-articular, 347
 intra-articular, 346
 para-articular, 353
 Schumm, 348
 Trumble, 349
 Wilson, John, 352
 indications and contraindications, 336
 knee, intra-articular, 337
 patellar graft, 346
 tibial graft, 343
 sacroiliac, extra-articular, 364
 shoulder, 379
 extra-articular, 379
 spine, 367
 Albee, 388
 Hibbs, 371
 treatment of associated deformities, 336
 wrist, 327
 Abbott, 359
 Brittain, 352
 following poliomyelitis, 1425
 for malunited Colles' fracture, 331
 Gill, 352
 Liebolt, 350
 Smith-Petersen, 347, 352
 Arthrogyposis multiplex congenita, 1637
 Arthrogryposis, 363
 Arthropathy, parasyphilitic, 380
 Arthroplasty, 1063
 after treatment, 1038
 animal experiments, 1080
 carpometacarpal joint of thumb, 1120
 elbow, 1113
 for atrophic arthritis, 348
 technic, Campbell, 1114
 MacAusland, 1118
 hemiarthroplasty, 1059
 hip, 1081
 fascial, 1033
 end results, 1036
 for aseptic necrosis, 362
 for hypertrophic arthritis, 353
 mold, for congenital dislocation, 1106
 for Coxa plana, 1108
 for ununited fracture, 663
 spontaneous, microscopic sections, 1061
 technic, Campbell, 1032
 Smith-Petersen, 1038
 trochanteric, for ununited fracture, neck of
 femur, 668
 Vitalium mold, 1038
 end results, 1100
 principles, 1089
 histologic and physiologic evolution, 1060
 study joint surfaces, 1049, 1088, 1067
 indications and contraindications, 1084
 interposition, metal, 1057
 tibia, 1057
 free autogenous transplants of fascia
 lata, 1058
 transplants of free fat, 1058
 knee, 1069
 ankylosis of patella and femur, 107
 end results, 1078
 exercise splint, 73
 for hypertrophic arthritis, 349
 indications and contraindications, 1069
 pan-ankylosis, in acute flexion, 1077
 in extension or slight flexion, 1070
 technic, Albee, 1077
 Campbell, 1079
 MacAusland, 1076
 Pitt, 1076

Arthroplasty, knee—Cont'd
 fibulofemoral ankylosis with freely mov-
 able patella, 1077
 Vitallium mold, 1057
 metacarpophalangeal joints, 1120
 microscopic sections, 1067
 mold, for atrophic arthritis, 1003
 for malum coxae senilis, 1100
 multiple ankylosis, 1123
 partial or hemiarthroplasty, 1059
 phalangeal joints, 1121
 physiology of, biopsies and autopsies, 1055
 clinical or functional results, 1040
 roentgenograms, 1034
 spontaneous arthroplasties, 1061
 plastic adjustment of soft structures, 1056
 radio-ulnar joint, proximal, 573
 reconstruction of bone, 1056
 surgical technique, 1049
 temporomandibular joint, 1109
 wrist, 1123
 Arthroscopy, 136, 134 (see Acute infectious
 arthritis and Surgical approaches)
 Aseptic necrosis, head of femur, 399, 645, 850,
 642, 335
 mold arthroplasty, 1004
 muscle flap transplant, 302
 technic, 38
 draping, 100
 local preparation of patient, 99
 preparation of hands, 99
 Aspiration and needling, peritrochanteric
 bursa, 1277
 ankle, 193
 calcification, supraspinatus tendon, 1238
 elbow, 217
 ganglion, 1259
 hip, 201
 knee, 198
 shoulder, 216
 tuberculous abscess, hip, 329
 wrist, 219
 Astragalectomy, 1322
 for tuberculosis, 913
 Astragalus, excision, for tuberculosis, 913
 fracture, fresh, 323
 hair fusion, 322
 body, 326
 calcaneotibial fusion, 327
 open reduction, 354
 reduction and subacromial fusion, 385
 malunited, 328, 323
 Asymmetrical development, 1556
 Atlas, dislocation, 483
 Atlas anomalies, congenital, 1556
 arthritis, 341 (see Arthritis, atrophic)
 Atrophy, wrist (Budeck's), 578
 Autogenous bone grafts, 122
 Avulsion, biceps brachii tendon, 1251 (see
 Rupture)
 extensor digitorum communis tendon (mallet
 finger), 1233
 fracture, olecranon, proximal end of, 404
 tibial attachment of crucial ligaments, 384
 tendons, 1224

B

Back pain, 858 (see also Low back pain)
 Baker's cyst, 1272
 Ball peen splint, 71
 Bandages, knee, 40
 Baseball finger, 1263
 pitcher's elbow, 221
 shoulder, 220
 Bells, sacroiliac, 49
 Benign, tumors, bone, 1183
 joints, 1203
 soft tissues, 1204
 Bennett's fracture, malunited, 599
 Biopsy, brachii, muscle, rupture, 1349
 tendon, displacement of, from bicipital
 groove, 1255
 rupture, distal, 1251
 proximal, 1246
 Bifurcation osteotomy, Lorenz, for irreducible
 congenital dislocation, hip, 1616
 Bimalleolar (Pott's) fracture, fresh, 331
 malunited, 327
 Bipartite patella, 279
 Birth injuries, brachial plexus, 1508
 cerebrum, 1455
 shoulder, 1504
 Blastomycosis, 1183

Bodies, loose in joint, 270
 Bolts, metal, internal fixation of bone, 118
 Bone (see also under name of bone) abcesses,
 Brodie's, 1136
 aseptic necrosis, 650 652
 head of femur 525
 bank, 123
 block, ankle anterior 1236
 posterior, 1237
 elbow 1422
 cavity eradication of 1147
 congenital absence 1571
 deficiency 116
 cyst, 1154
 dual graft, 1155
 defects, congenital, 1578
 grafting 705
 dual onlay graft, 07
 hemicylindrical massive grafts, 708
 whole fibular transplants, 705
 traumatic, 03
 endocrine disturbances, 1186
 epiphysitis, 52 (see Epiphysitis)
 external fixation, 114
 fungus or yeast infections 1183
 graft, clothespin, 975
 curved tibial, 9 8
 "IT" graft, 975
 osteoperiosteal, 971
 grafting, 119
 bone bank, 1-3
 bridging of defects, 703
 carpal scaphoid for ununited fractures, 699
 dual onlay 425
 for cyst, 1158
 fate of grafts, 170
 favorable conditions, 127
 femur lower end, following resection, 1183
 fibula, lower third, following resection,
 1182
 for bone defects, 705
 giant cell tumor 1177
 hemicylindrical grafts, 710
 humerus, upper end, following resection,
 1181
 indication, 119
 cancellous grafts, 126, 130
 dual onlay graft, 125
 hemicylindrical grafts, 126
 inlay graft, 125
 intramedullary graft, 125
 multiple chip grafts, 126
 osteoperiosteal grafts, 125
 peg grafts, 123
 single onlay graft, 124
 various techniques, 124
 whole bone transplant, 126
 inlay graft, 628
 intramedullary 622
 massive sliding, 620
 metacarpal following resection, 1194
 os calcis, following resection, 1179
 osteomyelitic cavity, 1148
 preparation of grafts, 127
 principles, 119
 radius, distal end, following resection, 1193
 removal of cancellous grafts, 130
 tibular grafts, 129
 tibial grafts, 127
 single onlay 619
 sources of grafts 122
 status of bones prior to operation, 618
 straight tibial graft, technique for obtaining,
 970
 structure of grafts, 119
 ununited fractures, compound with healed
 infection, 616
 technic, 617
 homogeneous, 94
 internal fixation, 118
 lengthening, 1427
 materials for internal fixation, 91
 miscellaneous affections, 1127
 osteitis fibrosa cystica, 1154
 osteomyelitis, 1127
 coccioidalis, 1154
 sclerosing (Garre's) 1148
 osteotomy-osteoclasis, 1013
 Paget's disease, 1168
 peg grafts, indications for 126
 operation, tibial tubercle, 854
 preparation, 116
 resectable portions of skeleton, 1181
 rickets, 1159

Bone—Cont d
 shortening operation, 1440
 arrest epiphyseal growth 1440
 resection, femur 1454
 tibia, 1453
 Volkmann's contracture 1218
 surgical approaches, 170
 syphilis 1184
 tibia vara 1164
 transplant, indications for 126
 tuberculosis, 903 1150
 tumors, benign, 1183
 malignant, 1195
 Bone-holding instruments, 88
 Bowlegs, 1181
 anterior, 1164
 Braces, 35
 ankle, 32
 free motion, 33
 limited motion, 33
 stop-joint, 33
 elbow 69
 hip 45
 knee, 32
 cage, 40
 control dial, 39
 drop ring 39
 leather lacer, 39
 stop joint, 39
 Thomas caliper 38
 shoulder, 67
 spine, 65
 celluloid jacket, 55
 cervical 57 59 60
 knight, 58
 leather lacer corset, 56
 lumbar 57
 Steindler 56
 Taylor 55 57
 Thomas collar 60
 Williams, 57
 wrist, 73
 Brachial plexus, approach, 757
 birth injury 1465
 injury 785
 from cervical rib, 1424
 methods of overcoming defects, 760
 paralysis, serratus magnus muscle, opera-
 tion for 761
 Bradford frame, 59
 Carrell attachment, 60 62
 Bridging of bone defects, 703
 Brissament force, 1013
 shoulder, 1016
 Brodie's abscess, 1136
 Bucket-handle acetabuloplasty for congenital
 dislocation, hip, 1614
 tear acromiolar cartilage, 249
 Buck's extension, knee, 40
 hip, 48
 Bunion, 1626 (see Hallux valgus)
 Germal, 1248
 Bunkbettes, 1634
 Bunnell splints for hand, 71
 Burns, 1269
 elbow, olecranon, 1279
 radiohumeral, 1218
 foot and ankle, 1270
 hip, 1276
 iliopectineal, 1278
 ischiofemoral (weaver's bottom) 1277
 peritrochanteric, 1276
 subgluteal, 1276
 trochanteric, 1277
 knee, intrapatellar 1273
 medial gastrocnemius, 1273, 1274
 prepatellar 1273
 semimembranous, 1273 1275
 tibial collateral ligament, 1273
 shoulder, subdeltoid or subacromial, 1274
 (see Supraspinatus syndrome)
 subscapularis, 1278
 spine, 1278

C

Cage knee brace, 40
 Calcaneal bursitis, 1270
 spurs, 1540
 Calcaneotibial fusion, 287
 Calcaneus (see Os calcis)
 Calcareous deposits, spinal ligaments 2 3
 Calcification, internal lateral ligament 2 3
 277

- Calcification—Cont'd
 peritrochanteric bursa, 1277
 supraspinatus tendon, 1237
 Calot dissection of, 1240
 Cancellous bone, grafts, indications for 128
 removal of, 120
 Caposulotomy, 1021
 elbow 1043
 Wilson, P. D. 1048
 knee 1030
 Wilson, P. D. 1031
 metacarpophalangeal joints, 1030
 Carpal bones, metatarsal, of bone, 1203
 malunited fractures, 507
 ununited fractures, 509
 Carpectomy, 1049
 Volkmann's contracture, 1218
 with arthrodesis, 1219
 Carpometacarpal joint, dislocation of, unre-
 deed, 340
 thumb fracture-dislocation, 1120
 recurrent dislocation, 529
 Carpus, amputation, closed, 301
 dislocations, fresh, 304
 excision of, 1049
 fresh fractures, 50-
 malunited fractures, 509
 operation for Volkmann's contracture, 1218
 ununited fractures, 506
 bone graft, 509 702
 excision, one or both fragments, 508
 proximal row 508
 Carrying angle of elbow, loss or increase 543
 Cartilage, semilunar (see Semilunar car-
 tilage) 23
 cysts 253
 temporomandibular joint, excision, 254
 Casts, 18
 ankle, 31
 elbow, 37
 foot, 37
 hip 41
 knee, 34
 corrective, 37
 plaster pattern for ankle, 32
 arm 22
 foot, 22
 wrist, 22
 plastic, 22
 routine plaster 18
 shoulder 64
 hanging, 65
 skin tight, 20
 spine, 49
 technic of application, 19
 walking, 22
 wrist, 0
 Castalgia, 783
 Cavity bone, eradication of, 114
 congenital, 1293
 wedges osteotomy 1231
 Celluloid spine brace, 55
 Cellulose acetate, mixture, 25
 Cerebral palsy 1465
 elbow wrist fingers, 1496
 elbow, 1466
 finger 1496
 foot 1496
 conservative treatment, 1475
 lengthening tendo achillis, 1472
 neurotomy motor branch, lateral plan
 tar nerve, 1480
 general discussion, 1465
 Internal rotation contracture, Durham
 operation, 1491
 osteotomy 1494
 neurotomy 1490
 knee, 1480
 neurotomy 1481
 patellar advancement, 1482, 1483
 tendon transference, 1487
 mental status 1469
 neurotomy median and ulnar nerves, 1496
 motor branch, lateral planar nerve, 1480
 tibial nerve, 1476
 shoulder 1496
 surgery in, 1472
 neurotomy of peripheral nerves, 1474
 posterior root resection, 1474
 sympathetic ramification, 1474
 Cerebral palsy—Cont'd
 thumb, arthrodesis, 1504
 persistent adduction, 1502
 opposition, 1502
 training program, 1470
 types, 1467
 upper extremity 1494
 wrist, 1496
 Cervical disc, removal of, 278
 ribs, 1628
 spine, arthrodesis, for spasmodic torticollis,
 1511
 brace, 57
 dislocation, 456
 fracture-dislocation, 460
 myelography, 274
 rupture of disc, 271
 Cervicotrochanteric fractures, femur
 united, 558
 Charcot's joint, 229
 ankle, 221
 hip, 221
 knee, 221
 spine, 222
 Check ligament operation, Gallie suspen-
 sion, 1247
 GH for recurvatum, 1265
 Heyman, for recurvatum, 1261, 1267
 Whitman loop, 1246
 Chelotomy for hypertrophic arthritis of
 hip, 252
 Chip grafts, indications for 126
 Chisel, 54
 Smith Petersen, for arthroplasty hip, 85
 Chondroblastic osteogenic sarcoma, 1201
 Chondrodysplasia, 1165
 Chondroma, 1173
 Chondromalacia, patella, 278, 301
 Chondromyxosarcoma, 1199
 Chronic synovitis, 227
 Cicatrix, fibia, advancing skin flap 1263
 Cineplastic amputation, 408
 Circulation, impairment from apparatus, symp-
 toms, 6
 Circumferential wire loop fixation, symp-
 toms, 490
 Classification, bone tumors, 1468
 Clavicle, excision, medial end for dislocation,
 sternoclavicular joint, 248
 outer end for dislocation, acromioclavicular
 joint, 255
 fracture, fresh, 466
 lat. framedullary fixation, 468
 malunited, 561
 ununited, 565
 Claw foot, 1245
 toe, 1290
 Great toe, 1292
 Clock-spring operation for 243
 Closed amputation, 72
 principles of technic, 797
 Clotheshpin graft, lumbosacral joint, 275
 Clubfoot, congenital, 1556
 Coccydial osteomyelitis, 1154
 Coccyrodynia, 280
 Coccyx, excision, 280
 Cock-up wrist splint, 71
 Collateral ligaments of knee rupture, 255
 Collier fracture, fresh, 507
 malunited, 578
 arthrodesis, 581
 Campbell operation, 532
 d. fragment, distal radio-ulnar joint, 591
 Elision operation, 585
 Milch operation, 593
 dual only bone graft, 587
 intramedullary bone graft, 584
 osteotomy 581
 resection, distal end of ulna, 590
 single only bone graft, 587
 ununited, 721
 Combined repair anterior cruciate, and in-
 teral lateral ligaments, 245
 and posterior cruciate ligaments, 267
 Complications, tuberculosis of joints, 919
 Compound fracture 31
 osteomyelitis following, 1147
 ununited, with healed infection, 610
 Condyle, femur fractures, fresh, 412
 malunited, 545
 ununited, 640

Condyles—Cont'd
 humerus, fractures, fresh 476
 malunited, 561
 ununited 581
 tibia, fractures, fresh, 400, 406
 malunited 537
 subcondylar osteotomy and wedge graft
 for malunion, 537
 Congenital anomalies, 1336
 absence femur 1576
 fibula, 1575
 long bone 1571
 radius, 1576
 tibia, 1571 1574
 arthrogryposis multiplex 1637
 asymmetrical development 1536
 atrophic, 1536
 cavia, 1506
 cervical ribs, 1626
 constriction of leg 1634
 contracture or angulation, toes or fingers,
 1591
 coxa vara, 1619
 defects, long bones, 1578
 mandible, 1578
 deficiencies of bone 1163
 dislocation, head of radius, 1634
 hip, 1561
 acetabuloplasty 1614
 anatomy, 1591
 anteversion, osteotomy 1008
 arthroplastic procedures, 1606, 1607
 Blount osteotomy 1615
 closed reduction, 1506
 Hias osteotomy 1610
 Lorenz bifurcation osteotomy 1616
 manual osteoclasis for anteversion
 1600
 mold arthroplasty, 1106
 open reduction, 1601
 osteotomy and open reduction 1616
 preoperative traction, 1003
 Scheu's osteotomy, 1617
 shelf operations, 1603
 knee, 1563
 patella, 1593
 elevation of scapula (Sprengel's deforma-
 tion) 1630
 equinovarus, 1560
 neglected, 1561
 soft tissue operations, 1507
 tendon transference for 1563
 tibial torsion 1567
 fingers and toes, 1560
 foot, 1563
 genu recurvatum, 1562
 hallux varus 1563
 McIlvenny operation, 1563
 Sloane operation, 1564
 hemivertebra, 1621
 hypertrophic, 1566
 macrodactylism, 1561
 Madelung's deformity 1633
 metatarsus varus, 1563
 polydactylism, 1560
 pseudarthrosis, tibia, 1578
 spondylolisthesis, 1622
 syndactylism, 1561
 synostosis radius and ulna, 1633
 torticollis, 1627
 Contractures of leg congenital, 1534
 Contracture Dupuytren's, 1265
 foot, 1267
 fingers, congenital, 1561
 flexion-abduction, hip, 1039 1372
 forearm pronation, 1045
 supination, 1045
 toes, congenital, 1561
 Volkmann's, 1213
 Control dial knee brace 30
 Convalescent hip splint, 43
 Corrective casts, knee 37
 hip splint, 43
 knee splint, 37
 Costotransversectomy 1239
 Cotton fracture (trimalleolar) fresh, 393
 malunited 392
 Coxa magna, 851
 malum, 851
 plana, 853
 drilling upper femoral epiphysis, 853

Coxa plana—Cont'd
 residual stage 859
 mold arthroplasty 1166
 treatment, by bed rest, 853
 vara adolescent, 854
 congenital, 1610
 epiphyseal 854
 from rickets, 1161
 intertrochanteric osteotomy 857
 subtrochanteric osteotomy 57
 Cruciate ligaments, rupture 203
 Cubitus valgus, or varus, after supracondylar
 fracture, 568
 Cuboid bone excision of for tuberculosis, 811
 Cuff resection of ulna for discrepancy in
 length, radius and ulna 508
 Cuneiform osteotomy neck of femur 893
 1177
 Curettage, and bone graft, giant cell tumor
 Cyst, Baker's, 1273
 bone 1164
 reinforcement with grafts, 1154
 ganglion, 1269
 semilunar cartilage, 253
 Cystitis postoperative, prevention 15

D

Dactylitis, tuberculous, 1530
 Decubitus, prevention and treatment, 16
 Defects, bone, bone-grafting, 76
 dual onlay graft, 707
 hemicylindrical massive graft, 709
 whole fibular transplants 703
 bridging 703
 congenital long bone 1571
 femur lower end substitution by tibial
 graft, 1163
 shaft, 711 719
 massive apposing cylindrical bone graft,
 711
 fibula, lower third, substitution by fibular
 graft, 1162
 shaft, 715
 humerus, 719
 upper end, substitution by fibular graft,
 1191
 long bones, congenital, 1578
 mandible, 729
 congenital, 1578
 metacarpal bones, 729
 Morris operation, 729
 substitution by graft, 1184
 radius, 723
 distal end substitution by fibular graft,
 1193
 tibia, in children fibular graft, 717
 shaft, 710, 716
 Campbell operation, 719
 Huntington operation 717
 massive apposing hemicylindrical bone
 graft, 710
 Stone operation, 718
 ulna, 723
 Deficiencies of bone, congenital, 1163
 Deformity 1012
 abduction, hip, 1039 1372
 transference crest of ilium, 1039
 adduction, hip, spastic, neurectomy of ob-
 turator nerves, 1490
 subcutaneous tenotomy 1012
 subtrochanteric osteotomy 1012
 ankle, following poliomyelitis, arthrodesis,
 1343
 anterior bow legs, 1164
 brisement forced in correction of 1012
 calcaneocavus, triple arthrodesis and recon-
 struction, 1323
 calcaneovalgus, arthrodesis, 1322
 reconstruction and fusion 1327
 calcaneus, anterior bone block, 1326
 tenodesis, 1347
 carrying angle, loss or increase, 508
 cavia, 1293
 Cole operation, 1331
 Steindler operation, 1294
 tendon transference 1298
 tenotomy and fasciotomy 1297
 claw foot, 1293
 toe, 1290
 great toe, 1292
 tendon transference, 1298

Deformity—Cont'd

- congenital absence, femur 1576
- fibula, 1575
- long bone, 1571
- radius, 1576
- tibia, 1571, 1574
- arthrogryposis multiplex, 1537
- asymmetrical development, 1534
- cavus, 1506
- cervical ribs, 1625
- constrictions of leg 1505
- contracture or angulation, toes or fingers, 1501
- coxa vara, 1619
- defects, long bones, 1575
- mandible, 1575
- dislocation, hip, 1594
- knee, 1593
- patella, 1593
- elbow dislocation head of radius, 1633
- elevation of scapula (Sprengel's) 1630
- equinovarus, 1646
- genu recurvatum, 1592
- hallux varus, 1563
- hemivertebra, 1621
- macroductylism, 1501
- Madelung's, 1635
- metatarsus varus, 1565
- polydactylism, 1500
- pseudarthrosis, tibia, 1578
- spondylolisthesis, 1622
- Sprengel's, 1630
- synostosis, radius and ulna, 1632
- torticollis, 1627
- correction, 1015
- coxa vara, 888
- and rotation, subtrochanteric osteotomy 507
- congenital, 1619
- epiphyseal, 588
- from rickets, 1164
- rotation and shortening Intertrachantalic osteotomy 507
- digitus minimus varus (bumionectes) 1534
- droop shoulder paralytic, 1407
- Dupuytren's contracture, 1265
- elbow 1046
- equinovarus, Whitman loop operation, 1346
- equinus, 1018
- lengthening of tendo achillis and posterior capsulotomy 1018
- osteotomy 1022
- paralytic, posterior bone block, 1237
- spastic, neurotomy, 1475
- extension, elbow 1047
- knee, lengthening of quadriceps tendon, 1022
- femur, bowing, with malunited fracture, 564
- rotation, with malunited fracture, 564
- fingers, 1050
- hall, elbow posterior bone block to limit extension 1422
- foot, reconstruction and fusion, 1214, 1225, 1237
- knee, arthrodesis, 1368
- shoulder arthrodesis, 1416
- flexion contracture, elbow 1047
- hip, Bottler operation, 1043
- subtrochanteric osteotomy 1043
- transference, crest of ilium 1020
- knee, cuneiform supracondylar osteotomy 1034
- Intra-articular osteotomy 1038
- neurotomy 1481
- patellar advancement, 1482, 1485
- posterior capsulotomy 1030
- spastic 1496
- transverse supracondylar osteotomy 1033
- "V" osteotomy 1034
- wrist, 1049
- arthrodesis, 1425
- neurotomy of median and ulnar nerves, 1496
- spastic, 1496
- Volkmann's, 1213
- following poliomyelitis, 1257
- foot, and ankle, panastagular arthrodesis, 1220
- calcaneocavus, tenotomy and fasciotomy 1297
- cavus wedge osteotomy 1231
- spastic, correction of equinus, 1478

Deformity—Cont'd

- forearm, supination osteoclasia, 1426
- genu recurvatum, anterior bone block, 1220
- check-ligament operations, 1364
- congenital, 1502
- from injury, upper tibial epiphysis, 542
- osteotomy 1230
- genu valgum, 1163
- varum, from rickets, 1161
- hallux valgus, 1529
- varus, 1534
- hammertoe, 1538
- hip, influence of iliotibial band, 1372
- Internal rotation and adduction, Durham operation, 1491
- Inequality in length of extremities, 1428
- Internal rotation and adduction, hip Durham operation, 1491
- shoulder osteotomy of humerus, 1508
- Sever operation, 1506
- knee, division iliotibial band, 1032
- Madelung's, 1635
- opposition of thumb 1502
- osteoclasia, 1013
- osteotomy two stage, 1017
- pelvic obliquity fascial transplantation 1391, 1400
- pes planus, 1516
- posterior torsion, humerus, 1508
- prominence, distal end of ulna, 561
- pronation contracture, forearm, 1043
- spastic, 1430
- tendon transplantation, 1490
- scolliosis, 1541
- paralytic, fascial transplantation, 1400
- shoulder Internal rotation and adduction, osteotomy of humerus, 1508
- Sever operation, 1506
- slipped upper femoral epiphysis, 883
- supination contracture, forearm, 1049
- synostosis, radius and ulna, 573
- congenital 1633
- thumb opposition, 1502
- tibia vara, 1164
- toe, dorsal bunion, 1343
- torion, femur osteotomy 1370
- tibia, osteotomy, 1300
- torticollis, congenital, 1627
- spasmodic, 1611
- trigger finger 1230
- valgus, ankle, from epiphyseal injury 543
- foot, triple arthrodesis and reconstruction, 1220
- varus, ankle, from epiphyseal injury, 533
- foot, triple arthrodesis and reconstruction, 1220 1222
- wrist, carpectomy, 1049
- cuff resection of ulna, Milch, 503
- resection, distal end of ulna, 507
- Delayed ulnar nerve palsy 773
- union of fractures, 810
- drilling of fragments, 811
- Deltoid paralysis, arthrodesis, 1416
- Harmon operation, 1415
- Mayer operation, 1411
- Ober operation, 1415
- Deposits, calcareous, interapophyseal ligaments, 878
- gouty 878
- Derangement, internal, of joints, 237 (see Internal derangements)
- Diagnosis, peripheral nerve injuries, 737
- Diastasis of tibia and fibula, 343, 345, 531
- Difficult nonunions of fractures, 703
- Digitus minimus varus (bumionectes) 1534
- Disarticulation, fingers, 801
- hip, Boyd technic, 824
- posterior flap technic, 829
- knee, Rogers technic, 815
- metatarsophalangeal joint, 811
- open, hip, 834
- knee, 833
- shoulder 800
- Disc, intervertebral (see Intervertebral disc)
- Discolid, external semilunar cartilage, 243
- Discrepancy in leg length, 1428
- radius and ulna, cuff resection of ulna, Milch, 508
- resection distal end of ulna, Darrach, 507
- Disease, Freiberg's, 1539
- Klenboch's, 231

Disease—Cont d

- Köhler's, metatarsal bone, 892, 1039
- scaphoid bone, 863
- Künemund's, 779
- Legg's, 880
- Osgood-Schlatter's, 883
- Pellegrini-Stieda's, 777
- Perthes's, 883
- Potts's, abscess, 970
- arthrosis for 967
- Prelser's, 231
- von Recklinghausen's, nerve 1208
- Dislocation, cervical spine, open reduction 458
 - reduction by manipulation, 457
 - skeletal traction, 437
- congenital, head of radius, 1613
- hip, 1291
 - acetabuloplasty 1614
 - anatomy, 1501
 - antversion, osteotomy for, 1009
 - arthroplastic procedures, 1606, 1607
 - Blount operation, 1618
 - closed reduction, 1506
 - Lorens bifurcation osteotomy 1616
 - manual osteoclasis for antversion, 1600
 - open reduction, 1601, 1618
 - osteotomy and open reduction 1616, 1618
 - preoperative traction, 1603
 - Schanz osteotomy, 1617
 - shelf operation, 1606
 - Vitalium mold arthroplasty 1106
- knee, 1563
- patella, 1503
- fract. 237
- ankle, 230
- first cervical vertebra, open reduction and fusion, 463
- foot, 236
- head of humerus, with epiphyseal separation, 467
 - radius, with fracture of ulna (Monteggia fracture) 466
- hip 291
 - anterior 293
 - aseptic necrosis head of femur 299
 - central, 297
 - posterior 291
 - with acetabular fracture 293
 - with fracture of neck, trochanter or shaft, 295
- knee, 290
- metacarpophalangeal joint, thumb, 307
- metatarsophalangeal joint, first, 248
- midtarsal joints, 296
- os maxillum 307
 - with fracture scaphoid, 307
- radio-ulnar joint, proximal, 303, 496
- radius in children, 600
- semilunar bone, anterior 304
- shoulder with fracture of humerus 496
- spine, 433, 435
 - cervical, 456
 - lumbar open reduction, 453
 - subastragular joint, 250
- tarso-metatarsal joints, 236
- wrist, 304
- habitual, 300 (see Dislocations, recurrent)
- paralytic, hip arthrosis, 1291
 - Schanz osteotomy 1301
- pathologic, 206
 - hip 207
- recurrent, 300
 - ankle, 300
 - carpometacarpal joint of thumb 325
 - elbow 325
 - metacarpophalangeal joint, thumb, 327
 - patella, 279, 310
 - shoulder, 316
 - posterior 323
 - temporomandibular joint, 314
- relaxed, 313
 - acromioclavicular joint, 319
 - excision outer end of clavicle, 356
 - radio-ulnar joint, distal 353, 561
 - sternoclavicular joint, 318
 - excision medial end of clavicle, 319
 - tibiofibular joint, distal 313
 - proximal, 313
- semilunar cartilages, 237
- tendons, 1254
 - biceps brachii, 1253
 - peroneal, 1254
- types, 287

Dislocation—Cont d

- unreduced, 327
 - carpometacarpal joints, 310
 - thumb, 569
 - elbow 328
 - head of radius, 323
 - with malunited or ununited fracture ulna, 571 601
 - hip, 329
 - with fracture of acetabulum, 331
 - knee 328
 - os magnum, 310
 - patella, 329
 - radio-carpal joint, 339
 - radio-ulnar joint, proximal, 571
 - with non union of ulna, 601
 - semilunar bone 310
 - shoulder 332
 - temporomandibular joint, 331.
 - wrist, 330
 - upper femoral epiphysis, 899
- Displacement, biceps brachii tendons from bicipital groove, 1253
- peroneal tendons, 1254
- semilunar cartilages, 237
- tendons, 1254
- Division iliofibular band Young, 1032
- Dorsal union 1315
- spine, fresh fracture, 451
- Drainage (see incision and drainage)
 - bone, eradication of 1147
 - joints, 194-226
 - peritrochanteric bursa, 1277
 - peons abscess, 922
 - tuberculous abscess, cervical spine, 924
 - dorsal spine, 921 929
 - hip, 920
 - lumbar spine, 920
 - neck, 925
 - retropharyngeal, 924
- Draping, edges of incision, 105
- elbow 105
- foot and ankle 100
- hand, 105
- hip, 103
- knee, 102
- shoulder, 105
- spine, 106
- upper extremity 103
- Drill holders 86
- Drilling delayed union of fractures, 611
- upper femoral epiphysis, coxa plana, 853
- Drills 86
 - electric, 88, 90, 91
- Droop shoulder paralytic, 1407
- Drop, finger 1253
 - foot, bone block operations, 1237
 - ring knee brace, 39
 - wrist, tendon transference, 766
- Dual onlay graft, following resection, femur 1163
 - for bone cyst, 1168
 - for bone defects, 707
 - for ununited fractures, 625
 - indications for 125
- Dual plates, 306
- Dupuytren's contracture 1263
 - feet, 1267
- Dwarfism, 1166
- Dyschondroplasia, 1163

E

- Elbow amputation, level of 783
- ankylosis, extra-articular 1048
- intra-articular 1113
- apparatus, braces, 69
 - casts, 67
 - for inducing motion, 79
 - splints, 67
 - traction, 68
- arthritis, acute infectious, 217
- atrophic, 845
 - arthroplasty, 846
- hypertrophic, 808
- traumatic (baseball pitcher's elbow) 261
- arthrodesis, 923
 - Brittain, 934
 - Gellman, 933
 - Steindler 934
- arthroplasty, 1113
- aspiration, 217

Fracture, united—Cont d
 tibia, 710 718
 ulna, 723
 whole fibular transplants, 708
 delayed onlay graft, 624
 difficult, 703
 dual onlay grafts, 628
 nonunion of fractures near joints, 636
 osteoporotic bones, 638
 shafts of long bones, 638
 elbow 661
 femur 640
 defects, 711, 719
 massive apposing cylindrical grafts, 711
 neck, 648-684 (see also Ununited fractures, hip)
 shaft, 644
 subtrochanteric, 648
 supracondylar, 640
 trochanteric, 646
 fibula, defects, 715
 forearm, both bones, 691
 defects, 723
 hip, age and physical status of patient, 682
 Albee reconstruction operation, 686
 arthrodesis, 683
 Brackett operation, 689
 closed osteosynthesis, 687
 Colonna reconstruction operation, 663
 considerations prior to surgery 681
 Dickson operation, 669
 duration of nonunion, 683
 fibular grafts, 687
 head of femur status of, 683
 high osteotomy, 672
 iliac grafts, 687
 internal fixation, metallic, 657
 low osteotomy 678, 679
 Luck operation, 686
 mold arthroplasty 682, 1104
 neck of femur, status of, 683
 open osteosynthesis, 683
 operative technique, 683
 osteosynthesis, 684, 679
 osteotomy 670 679
 reconstruction operations, 681
 trochanteric arthroplasty 688
 Whitman reconstruction operation, 682, 683
 humerus, 688
 condyles, 681
 defects, 719
 shaft, 683
 upper third, 688
 inlay bone graft, 628
 internal malunion, 626
 bone graft, 637
 resection, 638
 intramedullary bone graft, 638
 Hoglund operation, 633
 Ryerson operation, 633
 malunion, internal 636
 mandible, 684
 defects, 729
 inlay bone graft, Albee, 684
 sliding bone graft, 684
 massive sliding graft, 630
 Buchanan (Wagner) operation, 633
 Gill operation, 631
 metacarpal bone, defect, 728
 Morris operation, 728
 metatarsal bones, 638
 near joints, 636
 oblique, 634
 onlay bone graft, 616 619
 Phenister operation, 611
 without internal fixation, 626
 patella, 640
 preoperative considerations, 618
 compound fractures with healed infection, 618
 eradication of cavities, sequestra, draining abscess, skin defects, 614
 osteoporosis of fragments, 615
 prevention, excessive shortening and malalignment in infected fractures, 615
 reconditioning of extremity 613
 relation, active infection and skin defects to bone grafting, 614
 sclerosis of fragments, 616
 status, bone prior to grafting, 618
 pseudarthrosis, tibia, congenital, 1878

Fracture, ununited—Cont d
 radius, 691
 defects, 723
 scaphoid bone, with unreduced dislocation of os magnum, 340
 shaft of long bones, defects, 703
 shoulder 686
 sliding inlay graft, 629
 tibia, 627
 Campbell operation, 719
 defects, 716, 718
 difficult, 716 718
 Huntington operation, 717
 in children, 717
 Stone operation, 718
 ulna, 691
 defects, 723
 distal end, 696
 proximal end, 694
 upper third, with dislocation, head of radius (Monteggia) 691
 unusual, 703
 wrist, carpal scaphoid, 698
 Fracture-dislocations, fresh, cervical spine, fusion for 462
 hip, 193
 followed by aseptic necrosis, head of femur 295
 humeral head, 467
 lumbar spine, open reduction, 483
 shoulder 467
 comminuted, 469
 tendoplastic repair 472
 unreduced, ankle, 627
 hip, 659
 Freiberg's infraction, 623
 Fresh dislocations, 187 (see Dislocations, fresh)
 fractures, 361 (see Fractures, fresh)
 frozen shoulder, 1246
 Fungus or yeast infections of bone, 1153
 Fusion, atlas and occiput in torticollis, 1627
 (see also Arthrodesis)
 cervical spine for spasmodic torticollis, 1611
 joints, 634
 lower femoral epiphysis, 1448
 midtarsal joints, 633
 spine, 665
 subastragalar joint for malunited fractures, of calcia, 633
 upper tibial and fibular epiphyses, 1448

G

Ganglion, 1259
 excision, 1269
 manual rupture, 1259
 Gangrene forefoot, amputation for 839
 gas, 378
 Gas, osteomyelitis of 1148
 Gas gangrene, 379
 Gastrocnemius medial burrula, 1273, 1274
 Generalized osteitis fibrosa cystica, 1154
 Genu recurvatum, anterior bone block, 1323
 1364
 check ligament operation, 1264
 congenital, 1263
 following fractures, osteotomy for 643
 from injury to upper tibial epiphysis, 643
 from poliomyelitis, 1268
 osteotomy for, 643 1366
 valgum, from rickets, 1163
 varum, from rickets, 1161
 Giant cell tumors, 1176
 amputation, 1176
 curettage and bone graft, 1177
 recurrent, 1198
 resection and bone graft, 1178
 femur lower end, with substitution, tibial grafts, 1183
 fibula, lower third with substitution, fibular graft, 1182
 humerus, upper end, with substitution, fibular graft, 1191
 indications for 1179
 ischium, 1188
 metacarpal, with substitution by graft, 1194
 of calcia with tendon transplantation or bone graft, 1179
 radius, distal end, with substitution by fibular graft, 1193
 roentgen therapy 1177
 scapula, 1188
 Gligantum, 1146

- Glenoid fractures, fresh, 487
posterior abutment for posterior subluxation, humeral head, 1510
- Gluteal muscles, tendon transference for paralysis of, 1319
- Goldthwait frame, 55
- Gougeon, 84
- Gout, 3
- Grafts, bone, 119 (see Bone grafting)
bridging of defects, 703
cancellous, removal of, 19
carpal scaphoid, for ununited fractures, 639
clothespin, 973
curved tibial technique for obtaining, 970
delayed onlay, 84
dual onlay, 145
malunited Colles' fracture, 587
nonunion near joints, 626
osteoporotic bone, 628
shafts of long bones, 628
femur, 610
fibular removal of, 119
for ununited fractures, neck of femur, 657
flexible, 94
for bone defects, 95
dual onlay graft, 707
hemicylindrical grafts, 708
whole fibular transplants, 95
for internal fixation, 119
for ununited fractures internal malleolus, 637
"H" graft, 95
iliac for ununited fractures, neck of femur, 658, 679
inlay, 628, 630
for ununited fracture, mandible, 684
intramedullary, 622
for malunited Colles' fracture, 584
Hoglund operation, 622
Hutchinson operation, 622
massive aliding, 620
Huchanan-Wagner operation, 622
Gill operation, 621
onlay, 610, 619
without internal fixation, 625
osteopariosteal, technic for obtaining, 971
patellar for arthrodesis of knee, 940
single onlay for malunited Colles' fracture, 587
aliding for ununited fracture, mandible, 684
inlay, 629
status of bones prior to operation, 615
straight tibial, technic for obtaining, 970
technic, 617
tibial for arthrodesis of knee, 942
removal, 127
nerve, for repair peripheral nerve injuries, 745
skin, 1262
advancing flaps, 1263
bone cavity, 1247
cleaving over tibia, 1262
in open amputation, 834
final repair of stump, 835
preparation of stump for final closure, 834
wedge subcondylar tibia, 537
Growth, surgical arrest, 1440
Gunshot wounds, joints, Hampton treatment, 231, 232
types of wounds, 231
Willerns treatment, 230
osteomyelitis following, 1147

H

- Habitual dislocations, 209 (see Dislocations, recurrent)
- Hallux rigidus, 1536
algus, 1528
Keller operation, 1532
Lapides operation, 1533
Mayo operation, 1530
McBride operation, 1527
Porter operation, 1532
varus, 1534
congenital, 1563
Hammer toe, 1528 (see also Clawtoe)
Jones operation, 1537
Hamstring muscles, transference of for paralysis of quadriceps, 1283
Hand, amputation closed, 201 (see also Finger wrist)

Hand—Cont 1

- approach to, pernicious, 187
club, 1578
drooping, 19
Dupuytren's contracture, 126
incl ions, correct, 122, 129
mobilization, metacarpophalangeal joints, 1050
stenosis, tendon sheaths, 1236
tendon transference, repl n of, 1422
for cerebral palsy, 1499
to restore opposition, 779, 782
Volkmann's paralysis, 1213
- Hanging cast, 65
- Head of femur, aseptic necrosis following dislocation or fracture—dislocation, hip, 299
- Head traction, 82
- Hemangioma, 1203, 1204
- Hematoma, ossifying, 1222
- Hemiatrophy, congenital, 1556
- Hemicylindrical bone grafts, indications for, 126
massive apposing grafts for bone defects, 708
- Hemihypertrophy, congenital, 1556
- Hemivertebra, 1821
- Hemostatic, 21
- Hernia, muscle, 1247
- Heterogenous bone grafts, 122
- Hibbards amputation, 223
- Hip, abducted and flexion contracture, 1023, 122
adduction and flexion contracture, 1042
contracture, spastic, 1487
amputation, 84, 88
levels of, 797
ankylosis, extra-articular, 1038
intra-articular, 1042
arthroplasty, 1081
apparatus, 40
for inducing motion, 77
approach, Smith-Petersen for arthroplasty, 1080
arthritis, atrophic, 845
Jones, percutaneous, 842
hypertrophic, 821
acetabuloplasty, 842
arthrodesis, 886
arthroplasty, 852
chellotomy, 822
osteotomy, subtrochanteric, 856
reconstruction, 852
infectious, 201
complications, 207
procedures for residual stage, 212
radical resection, 209, 211
- arthrodesis, 944
Abbott, 928
Albee, 947
Badgley, 957
Bosworth, 962
Brittain, 951
Chandler, 956
Dickson-Willern, 857
extra-articular, 847
for ununited fractures, neck of femur, 822
Ghormley, 955
Harris, 1004
Henderson, 956
Hibbs, 952
intra-articular, 946
and extra-articular, 952
para-articular, 952
Bachmann, 948
Speed, H., 962
Trumble, 949
unusual cases, 95
Watson-Jones, 1001
Willern, J., 952
with internal fixation, 1001
arthroplasty, 1081
facial, 1082
and results, 1086
technic, Campbell, 1082
Smith-Petersen, 1088
Vitalium, 1088
and results, 1100
principle, 1082
aseptic necrosis, head of femur mold arthroplasty for, 1104
aspiration, 201
braces, 45
burstitis, 1276
calcification, peritrochanteric, 127
ischogluteal, 1277

Hip—Cont'd

- Charcot, 881
congenital dislocation, mold arthroplasty 1186
coxa plana, 888
 mold arthroplasty, residual stage, 1106
 vara, congenital, 1619
deformity, 1032, 1372
 congenital, 1819
 influence of iliotibial band, 1372
 spastic, 1487
disarticulation, Boyd technic, 824
 posterior flap technic, 828
dislocation, congenital, 1694
 acetabuloplasty, 1414
 anatomy of, 1894
 antversion, osteotomy for 1605
 arthroplastic procedures, 1604-1607
 Blount osteotomy 1612
 closed reduction, 1596
 Hass osteotomy 1616
 Lorenz bifurcation osteotomy 1616
 manual osteoclasis for antversion, 1600
 open reduction, 1601
 osteotomy and open reduction, 1612
 preoperative traction, 1603
 Schanz osteotomy 1617
 shelf, or bone plastic operation, 1608
fresh, 391
 anterior 393
 central, 397
 posterior 391, 393, 398
paralytic, arthrodesis, 1391
 Schanz osteotomy, 1391
 shelf operation, 1389
pathologic, 391
unreduced, 323
 with fracture of acetabulum, 331
drainage, 301, 304
draping, 182
excision for tuberculosis, 915
flexion contracture, Bouter operation, 1042
 microthoracic osteotomy 1048
 tensor fasciae femoris, division of, 1372
 transference, crest of ilium, 1022
fracture-dislocation, fresh, 393
fractures, fresh, 425-480
 malunited, 558-561
 ununited, 648-654
 high osteotomy 672
 low osteotomy 676, 679
 mold arthroplasty 662
 osteosynthesia, 654
 reconstruction, 661
infection, following internal fixation of fracture, 449
 persistent, 309
internal rotation deformity spastic, Durham operation, 1491
mold arthroplasty for complications following fractures, neck of femur 892
neurectomy for spastic adduction contracture, 1490
open disarticulation, 824
osteochondroma in region of, 1179
osteochondromatosis, 176
paralysis, muscles of tendon transference, 1379
pelvic abscess, 308
persistent infection, 309
radical resection, 311
reconstruction, Brackett, 889
 slipped upper femoral epiphysis, 888
 snapping, 1248
 splints, 41
 stabilization operations, 1388
 surgical approaches, 146
 tenotomy of abductor tendons, 1043
 traction, fixed, 48
 skeletal, 48
 skin, 46
 tuberculous abscesses, 320
Histology, arthroplasty 1680 1068, 1667
 fascia lata, 1068
Hodge splint, 41
Hoke-Martin traction apparatus, 48
homogeneous bone grafts, 122
 pasta, preparation, 94
Humerus, amputation, closed, 893
 between supracondylar area and surgical neck, 804
 supracondylar 803
 surgical neck, 804
defects, 719
epiphyseal separation, upper 467
exostectomy 1241

Humerus—Cont'd

- fractures, fresh, anatomic neck with dislocation of head, 467
 articular surface, distal, 480
 both condyles, 478
 condylar in adults, 488
 condyles in children, 481
 epicondyle, 486
 head with comminution, 469
 intramedullary fixation, 475
 lateral condyle in children, 487
 medial condyle in children, 485
 separation, upper epiphysis, 467
 shaft, 472
 supracondylar 483
 surgical neck with dislocation of head, 467
malunited, 556, 558, 561
 anatomic neck, 561
 condyles, 564
 epicondyle, 565
 lateral condyle, 565
 lower end, 562
 medial condyle, 564
 middle third, 562
 supracondylar 571
 surgical neck, 561
 upper third, 562
ununited, 656
 condyles, 691
 shaft, 688
 upper third, 686
osteochondroma, upper end, excision, 1172
resection, upper end with substitution by fibular graft, 1191
surgical approaches, 181
 tendoplastic procedure for comminuted fractures and fracture-dislocations, 472
Hyperextension frame, 55
 spine casts, 80-85
Hyperparathyroidism (diffuse osteitis fibrosa cystica) 1166
Hypertrophic anomalies, congenital, 1558
 arthritis, 847 (see Arthritis, hypertrophic)
Hypertrophy infrapatellar fat pad, 270
synovial membrane of knee, 837
Hypostasia, postoperative, prevention, 16
- I
- Idiopathic scoliosis, 1541
ileus, postoperative, prevention and treatment, 13
Iliac grafts for ununited fracture, neck of femur 688
Ilipectineal bursitis, 1278
Iliotibial band, deforming influence of, 1372
 division of, 1022
Iliotrochanteric arthrodesis, 938
Ilium, excision, wing of, for osteomyelitis, 1145
 osteomyelitis, acute stage, 1138
 chronic stage, 1140
 surgical approach, 140
 transference of crest, 1029
Impairment of circulation from apparatus, symptoms, 6
Incision (see surgical approaches 136-190)
 and drainage, abscess, cervical spine, tuberculous, 324
 dorsal spine, tuberculous, 324, 329
 lumbar spine, tuberculous, 320
 muscle, 1213
 paravertebral, tuberculous, 321
 pelvic, 203
 posterior triangle, neck, tuberculous, 325
 pectus, tuberculous, 323
 retropharyngeal, tuberculous, 324
ankle, 185
costotransversectomy 329
elbow, 218
hip, 201
 for tuberculous abscess, 320
knee, 198
osteomyelitis, 1120
peritrochanteric bursa, 1277
shoulder 317
tarsal joints, 194
through Petit's triangle, for tuberculous abscess, 322
wrist, 219
edges, draping, 108
irrigation, and closure, knee, 308
Indications for various technics of bone grafting, 124

- inequality in length, legs, 1426
 shortening operations, 1446
 infantile paralysis, 1287 (see Poliomyelitis)
 infection, following internal fixation, fracture
 neck of femur, 449
 progenia, antibiotic therapy, 16
 bones, 1127
 joints, 181, 226 (see Arthritis, infectious)
 muscle, 1123
 infection, Freiberg's, 832
 infrapatellar bursa, 1272
 fat pad, hypertrophy, 270
 ingrown toenails, 1539
 injury, birth, 1485, 1505
 old, lower tibial epiphysis, 822
 upper tibial epiphysis, 822
 peripheral nerves, 725
 inlay bone graft, for ununited fractures, 428
 mandible, 484
 indications for, 126
 instrumental technic, 106
 instruments, surgical, 84 (see also Surgical
 technic, instruments)
 internal derangement, distal radio-ulnar joint,
 355
 elbow, 281
 hip, osteochondromatosis, 276
 joints, 227
 knee, 227
 anatomy and function, 228
 avulsion fracture of tibial attachment,
 cruciate ligaments, 264
 bursitis, 1272
 cruciate ligaments, rupture, 262, 264, 267
 cysts of semilunar cartilage, 253
 detached osteophytes, 277
 discoid semilunar cartilage, 253
 external lateral ligament, rupture, 261
 hypertrophy, infrapatellar fat pad, 270
 incidence, 229
 internal lateral ligament, rupture, 265
 259
 lateral ligaments, rupture, 267
 loose bodies, 270
 mechanism of injury ligaments, 222
 osteochondritis desiccans, 273
 osteochondromatosis, 274
 Pellegri-Stieda's disease, 27
 pneumoencephalography, 132
 postoperative complication, 251
 rupture ligaments, 255
 semilunar cartilage, 227, 265
 snapping, 253
 stability, 225
 traumatic synovitis, 225
 radio-ulnar joint, distal resection ulna
 255, 591, 597
 shoulder, 280
 temporomandibular joint, 264
 wrist, 281
 fixation, apparatus, 92
 bone, 115
 autogenous bone grafts, 122
 Blount blade plate, 118
 bolts, 116
 bone grafts, 119
 bone pegs, 116
 homogenous bone grafts, 122
 indications for various technics of bone
 grafting, 124
 intramedullary, 118
 metal pins, 118
 Moore blade plate, 118
 nails, 118
 plates, 117, 118
 refrigerated grafts, 122
 screws, 117
 sutures, 116
 transfixion screws, 116
 wire pins, 118
 fractures, 264
 ankle, explosion, 395
 cervical spine, wiring and fusion, 462
 clavicle, 466
 condyles, femur, 413
 dual plates, 286
 forearm, 505
 humerus, 449-450
 intramedullary pins, 267
 malleolus, internal, 391
 Monteggia, 495
 neck of femur, 429
 olecranon, circumferential wire loop, 480
 patella, 407
 plates and screws, 264
 radius, head of, 495
 internal fixation, fractures—Cont'd
 shaft of tibia, 392, 397, 399
 tibial condyles, 406
 transfixion screws, 267
 trochanteric, 426
 materials, metallic, 85
 slipped upper femoral epiphysis, 891
 spine, 462, 464, 977
 trochanteric fractures, 428
 rotation contracture, hip, Durham operation,
 1491
 shoulder, 1046, 1506
 torsion, tibia and femur, 1369
 interstitial ossification, 1223
 intertrochanteric fractures, fresh, 426
 malunited, 448
 ununited, 448
 intervertebral discs, rupture of cervical spine,
 871
 myelography, 874
 removal, 876
 lumbar spine, 862, 867
 conservative treatment, 864
 indications for removal, 865
 orthopedic treatment, 864
 surgical treatment, 865
 intra-articular arthrodesis, hip, 948
 intramedullary, bone graft, indications for, 125
 malunited, Colles' fracture, Speed opera-
 tion, 534
 ununited fractures, 822
 fixation, bone, 118
 fractures, 267
 advantages and disadvantages, 268, 369
 clavicle, 466
 forearm, bones of, 502
 humerus, 478
 metatarsal bones, 320
 olecranon, 492
 principles, 21
 shaft of femur, 421
 intrapelve, obturator neurectomy, 1491
 protrusion of acetabulum, 803
 intraspinal lesions, 862, 867, 871
 intravenous morphine for surgical shock, 10
 inverted "Y" fractures of tibial condyles, 406
 irrigation of knee, 200
 ischemic myositis (Volkmann's paralysis)
 1213
 ischial bearing amputations, 824
 ischiogluteal bursitis (weaver's bottom), 1277
 ischium, resection, 1186
 surgical approach, 1186
 J
 Jacket, Calot, 52
 celluloid, 55
 Hibbs-Blasser, 1547
 leather, 55
 plaster application, 50-55
 turnbuckle, 1547
 Jaw (see also Mandible, Temporomandibular
 joint)
 ankylosis, extra-articular, 1045
 arthroplasty, 1109
 dislocation, recurrent, 214
 unreduced, 221
 snapping, 254
 Joint (see also name of joint)
 ankylosis, 1012
 arthritis, acute infectious, 191
 atrophic, 841
 hypertrophic, 847
 traumatic, 227
 tuberculous, 908
 arthrodesis, 924
 nontuberculous, 994
 arthroplasty, 1052
 surgical technic, 1049
 atrophic arthritis, 841
 Charcot's, 880
 chondromalacia, patella, 901
 coxa plana, 825
 deformity of, 1012
 derangement, distal radio-ulnar, 591
 dislocation, fresh, 227
 habitual, 309
 recurrent, 309
 unreduced, 227
 epiphysitis, 223
 excision for tuberculosis, 914
 fusion, 924
 gout, 872
 histologic and physiologic evolution of fol-
 lowing arthroplasty, 1040

Hip—Cont'd

- Charcot, 881
congenital dislocation, mold arthroplasty 1108
coxa plana, 885
mold arthroplasty, residual stage, 1108
vara, congenital, 1619
deformity, 1928, 1972
congenital, 1619
influence of iliofemoral band, 1372
spastic, 1427
disarticulation, Boyd technic, 824
posterior flap technic, 825
dislocation, congenital, 1894
acetabuloplasty, 1614
anatomy of, 1694
anterolateral osteotomy for, 1608
arthroplastic procedures, 1604, 1607
Blount osteotomy, 1618
closed reduction, 1696
Hass osteotomy, 1616
Lorenz bifurcation osteotomy, 1616
manual osteostasis for anterolateral, 1600
open reduction, 1601
osteotomy and open reduction, 1618
preoperative traction, 1603
Schanz osteotomy, 1617
shelf, or bone plastic operation, 1608
fresh, 231
anterior, 293
central, 297
posterior, 291, 292, 298
paralytic, arthrodesis, 1391
Schanz osteotomy, 1391
shelf operation, 1389
pathologic, 207
unreduced, 229
with fracture of acetabulum, 231
drainage, 201, 204
draping, 102
excision for tuberculosis, 916
flexion contracture, Boudier operation, 1042
subtrochanteric osteotomy, 1042
tensor fasciae latae, division of, 1272
transference, crest of ilium, 1038
fracture-dislocation, fresh, 293
fractures, fresh, 428-450
malunited, 556-561
ununited, 548-554
high osteotomy, 472
low osteotomy, 474, 479
mold arthroplasty, 462
osteosyntheses, 464
reconstruction, 461
infection, following internal fixation of fracture, 449
persistent, 209
internal rotation deformity spastic, Durham operation, 1491
mold arthroplasty for complications following fractures, neck of femur, 442
neurectomy for spastic adduction contracture, 1490
open disarticulation, 824
osteochondroma in region of, 1170
osteochondromatosis, 376
paralysis, muscles of, tendon transference, 1379
pelvic abscess, 298
persistent infection, 209
radical resection, 211
reconstruction, Brackett, 556
slipped upper femoral epiphysis, 888
snapping, 1388
spina, 41
stabilization operations, 1389
surgical approach, 146
tenotomy of abductor tendons, 1043
traction, fixed, 48
skeletal, 48
skin, 46
tuberculous abscesses, 290
Histology, arthroplasty 1060 1065, 1067
fascia lata, 1058
Hodgen splint, 41
Hoke-Martin traction apparatus, 48
Homogenous bone grafts, 132
poor, preparation, 94
Humerus, amputation, closed, 803
between supracondylar area and surgical neck, 804
supracondylar, 803
surgical neck, 804
defects, 719
epiphyseal separation, upper, 467
excision, 1341

Humerus—Cont'd

- fractures, fresh, anatomic neck with dislocation of head, 467
articular surface, distal, 480
both condyles, 478
condylar in adults, 488
condyles in children, 481
epicondyle, 488
head with comminution, 469
intramedullary fixation, 478
lateral condyle in children, 467
medial condyle in children, 488
separation, upper epiphysis, 467
shaft, 472
supracondylar, 493
surgical neck with dislocation of head, 467
malunited, 556 558, 561
anatomic neck, 561
condyles, 564
epicondyle, 566
lateral condyle, 566
lower end, 562
medial condyle, 564
middle third, 563
supracondylar, 571
surgical neck, 561
upper third, 562
ununited, 556
condyles, 561
shaft, 562
upper third, 566
osteochondroma, upper end, excision, 1172
resection, upper end with substitution by fibular graft, 1191
surgical approaches, 181
tendoplasty procedure for comminuted fractures and fracture-dislocations, 472
Hyperextension frame, 86
spine cast, 60-65
Hypertrophic osteitis (diffuse osteitis fibrosa cystica), 1160
Hypertrophic anomalies, congenital, 1688
arthritis, 247 (see Arthritis, Hypertrophic)
Hypertrophy infrapatellar fat pad, 270
synovial membrane of knee, 237
Hypostasis, postoperative, prevention, 16
- 1
- Idiopathic scoliosis, 1541
Ileus, postoperative, prevention and treatment, 12
Iliac grafts for ununited fracture, neck of femur, 555
Iliopsoas bursa, 1278
Iliofemoral band, deforming influence of, 1372
division of, 1032
Iliotrochanteric arthrodesis, 553
Ilium, excision, wing of, for osteomyelitis, 1145
osteomyelitis, acute stage, 1122
chronic stage, 1140
surgical approach, 180
transference of crest, 1029
Impairment of circulation from apparatus, symptoms, 8
Incision (see surgical approaches 126-180)
and drainage, abscess, cervical spine, tuberculous, 224
dorsal spine, tuberculous, 224, 229
lumbar spine, tuberculous, 229
muscle, 1212
paravertebral, tuberculous, 221
pelvic, 208
posterior triangle, neck, tuberculous, 226
pectus, tuberculous, 222
retropharyngeal, tuberculous, 224
ankle, 193
costotransversectomy, 229
elbow, 218
hip, 201
for tuberculous abscess, 220
knee, 198
osteomyelitis, 1120
peritrochanteric bursa, 1277
shoulder, 217
tarsal, 204
through Petit's triangle, for tuberculous abscess, 222
wrist, 219
edges, draping, 106
irrigation, and closure, knee, 200
Indications for various techniques of bone grafting, 124

- inequality in length, legs, 1426
 shortening operations, 1440
 infantile paralysis, 1237 (see Poliomyelitis)
 infection, following internal fixation, fracture
 neck of femur 449
 pyogenic, antibiotic therapy 18
 bones, 1127
 joints, 191, 240 (see Arthritis, infectious)
 muscle 1212
 Infracture, Kreiberg's, 822
 Infrapatellar bursitis, 1273
 fat pad, hypertrophy 270
 Ingrown toenails, 1439
 Injury birth, 1445, 1448
 old, lower tibial epiphysis 822
 upper tibial epiphysis, 842
 peripheral nerves 735
 Inlay bone graft, for ununited fractures, 628
 mandible, 444
 indications for 125
 Instrumental technique, 105
 Instruments, surgical, 84 (see also Surgical
 technique, instruments)
 Internal derangement, distal radio-ulnar joint,
 255
 elbow 81
 hip, osteochondromatosis, 276
 joints, 227
 knee, 227
 anatomy and function, 228
 avulsion fracture of tibial attachment,
 cruciate ligaments, 264
 bursitis, 172
 cruciate ligaments, rupture, 6-, 264 267
 cysts of semilunar cartilages, 253
 detached osteophytes, 277
 discoid semilunar cartilage 262
 external lateral ligament, rupture, 261
 hypertrophy infrapatellar fat pad, 270
 incidence, 259
 internal lateral ligament, rupture, 258
 259
 lateral ligaments, rupture, 267
 loose bodies, 270
 mechanism of injury ligaments, 222
 osteochondritis desiccans, 272
 osteochondromatosis, 274
 Pellegrini-Stekla's disease, 277
 pneumoroentgenography 123
 postoperative complication, 251
 rupture ligaments, 265
 semilunar cartilage, 227 255
 snapping, 253
 stability, 228
 traumatic synovitis, 228
 radio-ulnar joint, distal, resection ulna
 355 591, 597
 shoulder 280
 temporomandibular joint, 284
 wrist, 281
 Fixation, apparatus, 32
 bone, 118
 autogenous bone grafts, 122
 Blount blade plate, 118
 bolts, 118
 bone grafts, 118
 bone pegs, 116
 homogenous bone grafts, 122
 indications for various techniques of bone
 grafting, 124
 intramedullary, 118
 metal pins, 118
 Moore blade plate, 118
 nails, 118
 plates, 117, 118
 refrigerated grafts, 123
 screws, 117
 sutures, 116
 transfixion screws, 116
 wire pins, 116
 Fractures, 364
 ankle, explosion, 395
 cervical spine, wiring and fusion, 462
 clavicle, 468
 condyles, femur 413
 dual plates, 366
 forearm, 803
 humerus, 489-489
 intramedullary pins, 267
 malunion, internal, 361
 Monteggia, 488
 neck of femur 429
 olecranon, circumferential wire loop, 490
 patella, 407
 plates and screws, 364
 radius, head of, 495
 internal fixation, fractures—Cont'd
 shaft of tibia, 292, 397 399
 tibial condyles, 400
 transfixion screws, 367
 trochanteric, 428
 material, metallic, 95
 slipped upper femoral epiphysis, 891
 spine, 462, 464 877
 trochanteric fractures, 428
 rotation contracture, hip, Durham operation,
 1492
 shoulder 1046, 1506
 torsion, tibia and femur, 1369
 interstitial ossification, 1223
 intertrochanteric fractures, fresh, 426
 malunited, 556
 ununited, 446
 Intervertebral discs, rupture of, cervical spine,
 871
 myelography 874
 removal, 875
 lumbar spine, 862, 867
 conservative treatment, 864
 indications for removal, 865
 orthopedic treatment, 862
 surgical treatment, 865
 Intra-articular arthrodesis, hip, 846
 Intramedullary bone graft, indications for 125
 malunited Colles' fracture, Speed opera-
 tion, 884
 ununited fractures, 622
 Fixation, bone, 118
 fractures, 367
 advantages and disadvantages, 365, 369
 clavicle, 466
 forearm, bones of, 502
 humerus, 476
 metatarsal bones, 380
 olecranon, 482
 principles, 371
 shaft of femur 421
 Intrapelvic, obturator neurectomy 1491
 protrusion of acetabulum, 903
 Intraspinous lesions, 862, 867 871
 Intravenous morphine for surgical shock, 10
 Inverted "Y" fractures of tibial condyles, 406
 Irrigation of knee, 200
 Ischemic myositis (Volkmann's paralysis)
 1313
 Ischial-bearing amputations, 824
 Ischiogluteal bursitis (weaver's bottom) 1277
 Ischium, resection, 1186
 surgical approach, 1186
 Jacket, Calot, 52 J
 celluloid, 53
 Hibbs-Risser 1547
 leather 56
 plaster application, 50-53
 turnbuckle, 1847
 Jaw (see also Mandible, Temporomandibular
 joint)
 ankylosis, extra-articular 1045
 arthroplasty 1109
 dislocation, recurrent, 314
 unreduced, 221
 snapping, 264
 Joint (see also name of joint)
 ankylosis, 1012
 arthritis, acute infectious, 191
 atrophic, 841
 hypertrophic, 347
 traumatic, 227
 tuberculous, 908
 arthrodesis, 824
 osteotuberculous, 894
 arthroplasty 1052
 surgical technic 1069
 atrophic arthritis, 841
 Charcot's, 890
 chondromalacia, patella, 901
 coxa plana, 885
 deformity of, 1012
 derangement, distal radio-ulnar 591
 dislocation, fresh, 287
 habitual, 309
 recurrent, 309
 unreduced, 227
 epiphysitis, 882
 excision for tuberculosis, 914
 fusion, 824
 gout, 378
 histologic and physiologic evolution of, fol-
 lowing arthroplasty 1060

Joint—Cont'd

- hypertrophic arthritis, 847
- infectious, acute, 191
- internal derangements, 191
- intra-articular, 237
- miscellaneous protrusions of acetabulum, 903
- osteochondritis, 822
- osteogenic infections, 903
- proliferation, 191
- rheumatoid arthritis, 841
- rupture, cervical disc, 371
- slipped upper femoral epiphysis, 883
- surgical approaches, 124
- synovitis, 827
- syphilis, 479
- traumatic effects, 237
- arthritis, 237
- tuberculosis, 903
- complications, 919
- tumors, 1203
- wounds, 220

K

- Kienbock's disease, 281
- klumpke spine, 271
- Klumpke type of obstetrical paralysis, 1806
- knee, amputations, level of 798
- technic, 818
- anatomy and function, 238
- in flexion, 1023
- intra-articular, arthroplasty 1069
- ostectomy, 1023
- supracondylar osteotomy 1032
- braces for congenital pseudarthrosis, 73
- hinged Thomas splint, 73
- inducing motion, 73
- portable, 74
- arthritic, acute infectious, 198
- arthritic, 843
- arthrodesis, 843
- arthroplasty and reconstruction, 843
- synovectomy, 842
- hypertrophic, 847
- arthrodesis, 849
- arthroplasty, 849
- excision of osteophytes, 848
- patellofemoral, 848
- reconstruction, 848
- removal of loose bodies, 848
- synovectomy, 848
- low-grade, infectious, 837
- arthrodesis, 927 997
- Brittain, 943
- Galloway, 943
- Gray, 947
- Hall, 1060
- Hemmerlein, 943
- H. B. B., 941
- Milgram, 1906
- patellar graft, 940
- Patt, 944
- tibial graft, 943
- arthroplasty, 943
- ankylosis of patella and femur 1077
- end results, 978
- indications and contraindications, 1089
- pan-ankylosis acute flexion, 1077
- extension or slight flexion, 1070
- technic, Albee, 1077
- Campbell, 1070
- Patt, 1076
- MacAnisland, 1076
- Ulnaroclavicular ankylosis with freely movable patella, 1077
- Vitallium, 1957
- aspiration, 188
- avulsion
- fracture
- tibial attachment
- anterior cruciate ligament of an-
bandages, 40
- braces
- bursitis, infrapatellar 1973
- medial cystoform na, 1273 1274
- prepatellar 1973
- tibial collateral ligament, 1973
- calcification of internal lateral ligament, 277
- cysts, 34
- corrective, 37
- Charcot's, 881
- chronic synovitis, 827
- deformities, 1023

Knee—Cont'd

- disarticulation, Rogers technic, 818
- dislocations, congenital, 1593
- patella, 1593
- fresh, 230
- unreduced, 236
- drainage, 191
- anterior incision, 193
- lateral incision, 193
- posterior midline incision, 199
- posterolateral and posteromedial incisions, 199
- draping, 192
- exposure, 192
- extension contracture, lengthening of qua-
driceps tendon, 1023
- flexion contracture, capsulotomy posterior
osteotomy, 1030
- osteotomy, capsulotomy posterior
intra-articular 1025
- supracondylar "V" osteotomy 1034
- transverse supracondylar 1034
- spastic, 1480
- fracture, avulsion, tibial attachment, an-
terior cruciate ligament, 264
- fresh, region of 480-482
- malunited, region of, 440
- ununited, region of, 440
- fusion for Charcot's joint, 881
- hypertrophy of villi and infrapatellar fat
pad, 270
- incision, irrigation and closure, 300
- internal derangement, 227
- irrigation, 200
- ligaments, mechanism of injury 232
- rupture, 255
- loose bodies, 270
- detached osteophytes, 277
- fracture fragments, 277
- osteochondritis dissecans, 272
- osteochondromatosis, 274
- open disarticulation, 274
- osteochondroma, in region of, 1170
- paralysis, muscles of, tendon transference,
1333
- patella, advancement, for spastic flexion con-
tracture, 1422 1425
- fresh fractures, 407-412
- recurrent dislocation, 310
- unreduced dislocation, 310
- ununited dislocation, 310
- Pellegrini Stodas disease, 277
- posturocentricography, 132
- posterior capsulotomy, 132
- quadricepsplasty 1074 Wilson, P. D. 1031
- recurvature deformity, 842, 1358, 1364
- congenital, 1892
- rupture ligaments, 255
- anterior cruciate, 264 265
- and posterior cruciate, 267
- cruciate, 263
- external lateral, 261
- internal lateral, 258 259
- posterior cruciate, 261 267
- semilunar cartilages, anatomy and function,
223
- bucket handle tear excision, 249
- cysts, 253
- derangements, 237
- conservative treatment, 243
- diagnosis, 240
- factors predisposing to injury 237
- incidence, 239
- mechanism and classification, tears 232
- diacoid external cartilage, 233
- excision, 246
- lateral cartilage, 250
- medial cartilage, 249 250
- postoperative complications, 251
- regeneration after excision, 251
- whole versus partial excision, 246
- skin traction, 40
- spinal, 35
- stability, 235
- stabilization operations, 1359 1364
- surgical approaches, 140
- synovectomy of, 329
- traumatic synovitis, acute, 235
- wounds, infected, 221 223

Knock knee, from rickets, 1163
 Knots, instrumental tie, 105, 106
 Knuckle bender splint, 71
 Koblner's disease, metatarsal bones, 882
 tarsal scaphoid, 883
 Kummell's disease, 279

L

Laminectomy and fusion of spine, 821
 for fracture of spine with physiologic block
 of cord, 482
 Pott's paraplegia, 820
 Lateral curvature of spine, 1841
 Ligaments, knee, calcification of, 277
 rupture, 258
 Laxity distal radio-ulnar joint, 591
 Leather lacer brace, knee, 39
 spine, 56
 Leg, amputation, closed, upper third, 818
 levels of, 786
 middle third, Carnos technic, 815
 Kutz tendoplastic method, 817
 constrictures, congenital, 1558
 elephantiasis, 1279
 lengthening, 147
 femur, 1437
 tibia and fibula, 1479
 shortening, 1440
 epiphyseal arrest, 1440 1450
 resection, femur, 1484
 tibia, 1483
 Legg-Calve-Perthes's disease, 885
 Lengthening, lower extremity, 1427 (see Leg
 lengthening)
 quadriceps tendon, 1028
 quadricepsplasty, 1024
 tendo achillis, 1018
 spastic equinus, 1478
 tendons, for Volkmann's contracture, 1218
 triceps aponeurosis, 1047
 Ligaments, knee, avulsion fracture, tibial at
 tachment, anterior cruciate, 264
 calcification of, 277
 external lateral, acute rupture, repair, 261
 chronic rupture, reconstruction, 261
 internal lateral, acute rupture, repair, 268
 chronic rupture, reconstruction, 269
 mechanism of injury, 223
 rupture, 258
 anterior cruciate, 264, 267
 lateral, 267
 posterior cruciate, 265 267
 patellae, fresh rupture, 1228
 neglected rupture, 1228
 wrist, rupture, Ellman operation, 886
 Allie operation, 893
 Ligatures, 83
 Local preoperative preparation, 4
 Long-arm cast, plaster pattern, 22
 thoracic palsy, paralysis of, operation for,
 761
 Loose bodies, 270
 detached osteophytes, 277
 fracture fragments, 277
 osteochondritis dissecans, 273
 osteochondromatosis, 274
 Low back pain, 888
 arthrodia, 888
 calcareous deposits in spinous ligaments,
 878
 conservative treatment, 888
 elongated spinous process, 877
 kissing spines, 877
 rupture, lumbar discs, 887
 conservative treatment, 884
 indications for removal, 885
 surgical treatment, 885
 spinous processes or ligaments, lesions, 877
 surgical treatment, 881
 Lower extremity amputations, 789 794
 levels of, 794
 elephantiasis, 1279
 Low-grade and acute affections of bone, 117
 Lumbar abscess, tuberculous, 820
 discs, removal of, 870
 rupture of, 882
 conservative treatment, 884
 myelography, 882
 neurosurgical treatment, 887
 orthopedic treatment, 882
 spine, brace, 87
 fractures, fresh, 881
 open reduction, 882
 sympathectomy for inequality in leg length,
 1438

Lumbosacral fusion, 867
 Albee for spondylolisthesis, 1622
 clothespin graft, 976
 joint, anormal in region of, 1622
 anterior fusion, 1626
 arthrodesis, 888
 Lymphatic system, elephantiasis, 1279

M

Macroactylism, 1861
 Madelung's deformity, 1636
 Magma, coxa, 881
 Malformation, congenital, 1558 (see Congenital
 anomalies)
 Malignant tumors, bone, metastatic, 1203
 primary nonosteogenic, 1201
 osteogenic, 1195
 joints, 1203
 soft tissues, 1204
 Malolius, internal, fresh fracture, 391
 malunited fracture, 816
 ununited fracture, 635
 bone graft, 837
 resection, 825
 Mallet, 88
 finger, 1263
 Mallet, coxa, 881 1100
 Malunited fractures, 816 (see Fractures mal
 united)
 slipped upper femoral epiphysis, 896
 Mandible, defects, 729 1678
 fractures, ununited, 644
 inlay bone graft, Albee, 684
 sliding bone graft, 684
 osteomyelitis, 1140
 Manipulation and excision of adhesions, shoul
 der, 1240
 cervical spine for dislocation, 487
 congenital dislocation, hip, 1596
 displaced semilunar cartilage, 244
 acromioclavicular, 1866
 pes planus, 1819
 joints, 1018
 shoulder, 1046
 Manual osteoclasis for anteversion, neck of
 femur, 1600
 Marble bones, 1168
 Marbles, 84
 Massive sliding graft for ununited fractures,
 839
 Material for internal fixation of bones, 93
 Median nerve, and ulnar nerve paralysis,
 tendon transference, 778
 approach, 775
 injuries, 774
 methods of overcoming defects, 777
 neurotomy, 1496
 paralysis, tendon transference, 778
 tendon transference to restore opposition,
 779 782
 Membrane, synovial, excision, 827
 Metacarpal bone, amputation, closed, 801
 bones, defects, 728
 Morris operation, 728
 fractures, fresh, 607
 malunited, 599
 resection with substitution by graft, 1194
 Metacarpophalangeal joint, arthroplasty, 1120
 mobilization of, 1080
 thumb, dislocation, fresh, 307
 recurrent, 327
 Metallic internal fixation for ununited frac
 ture, neck of femur, 867
 Metastatic tumors, bone, 1263
 Metatarsal bone, amputation, 811
 epiphysitis, 882
 excision, 811
 for osteomyelitis, 1142
 for tuberculous, 899
 head of, 883
 fractures, fresh, 380
 malunited, 817
 ununited, 826
 infraction, heads, 1839
 resection, 811
 pads, 30
 Metatarsalgia, anterior, 1526
 Metatarsophalangeal joint, amputation, closed,
 811
 disarticulation, 811
 great toe, arthroplasty, 1536
 congenital deformity, 1562
 fresh dislocation, 288
 valgus deformity, 1526

Joint—Cont'd
 hypertrophic arthritis, 847
 infectious, acute, 191
 internal derangements, 227
 intrapelvic protrusion, 227
 miscellaneous protrusions of acetabulum, 803
 osteochondritis, 821
 osteochondritis, 821
 pyogenic infections, 191
 reaction, 183
 rheumatoid arthritis, 841
 rupture cervical discs, 841
 lumbar discs, 841, 847
 slipped upper femoral epiphysis, 841
 surgical approaches, 136
 synovitis, 847
 syphilis, 279
 traumatic affections, 27
 arthritis, 227
 tuberculosis, 803
 complications, 819
 tumors, 1203
 wounds, 220

h

Kienbock's disease, 281
 human, spine, 27
 Klumpke's type of obstetrical paralysis, 1606
 knee amputations level of, 798
 technique, 818
 anatomy and function, 228
 in flexion, 1039
 intra-articular arthroplasty, 1069
 osteotomy, 1038
 supracondylar osteotomy, 1033
 apparatus, arthroplasty exercise, 73
 brace to congenital pseudoarthrosis, 1588
 hinged Thomas splint, 73
 inducing motion, 3
 portals, 74
 arthritis, acute infectious, 193
 atrophic, 843
 arthrodesis, 843
 arthroplasty and reconstruction, 843
 synovectomy, 843
 hyperostosis, 847
 arthrod, 849
 arthroplasty, 849
 excision of osteophytes, 848
 resection, 848
 reconstruction, 843
 removal of loose bodies, 848
 synovectomy, 848
 low-grade, infectious, 837
 arthrodesis, 837
 Brittain, 937
 Calloway, 942
 Gray, 942
 Hatt, 1000
 Henderson, 943
 Hibbs, 941
 Kilgus, 1000
 patellar graft, 940
 Pott, 944
 tibial
 arthroplasty, 943
 ankylosis, 1069
 end result, 1078
 indications, 1078
 non-ankylosis and contraindications, 1069
 extension or slight flexion, 1077
 technique, Albee, 1077
 Campbell, 1070
 Pott, 1078
 McAnanlad, 1078
 tibiofemoral ankylosis with freely movable
 patella, 1077
 Vitellium, 1067
 aspiration, 193
 avulsion fracture, (tibial attachment of anterior cruciate ligament of an-
 Baker's cyst, 153
 bandages, 46
 brace, 23
 burr, 23
 medial, intrapatellar, 1273
 medial gastrocnemius, 1273, 1274
 prepatellar, 1273
 tibial collateral ligament, 1273
 calcification of internal lateral ligament, 277
 cyst, 24
 corrective, 27
 Charcot's, 281
 chronic synovitis, 81
 deformities, 1023

Knee—Cont'd
 disarticulation, Rogers technic, 818
 dislocations, congenital, 1593
 patella, 1593
 fresh, 290
 unreduced, 228
 drainage, 198
 anterior incision, 198
 lateral incision, 193
 posterior midline incision, 199
 posterolateral and posteromedial incisions, 199
 draping, 102
 exposure, epiphyseal cartilages, 1443
 extension contracture, lengthening of qua-
 drill joint, 1389
 flexion contracture, capsuleotomy posterior
 osteotomy, cuneiform supracondylar 1634
 intra articular 1028
 supracondylar "Y" osteotomy, 1634
 transverse supracondylar 1633
 fracture, avulsion, tibial attachment, an-
 terior cruciate ligament, 264
 fresh, region of, 408-412
 ununited, region of, 827
 fusion for Charcot's joint, 881
 hypertrophy of villi and infrapatellar fat
 pad, 270
 incision, irrigation and closure, 200
 int. mal derangement, 227
 irrigation, 200
 ligaments mechanism of injury, 233
 rupture, 264
 loose bodies, 270
 detached osteophytes, 277
 fracture fragments, 27
 osteochondritis dissecans, 272
 open disarticulation, 274
 osteochondroma in region of, 1170
 paralysis, muscles of, tendon transection,
 patella, 1282
 patella, advancement, for spastic flexion con-
 tracture, 1481
 fresh fracture, 407-412
 recurrent dislocation, 210
 unreduced dislocation, 229
 ununited fractures, 240
 Pellegrini Stieda's disease, 277
 pneumorecentography, 123
 posterior capsuleotomy, Wilson, P. D., 1087
 quadricepsplasty, 1024
 recurvatum deformity, 84-1283, 1364
 congenital, 1593
 rupture ligaments, 265
 anterior cruciate, 264, 266
 and posterior cruciate, 267
 cruciate, 263
 external lateral, 261
 internal lateral, 255, 259
 posterior cruciate, 263, 267
 semilunar cartilages, anatomy and function,
 cysts, 283
 bucket-handle tear excision, 249
 derangements, 227
 conservative treatment, 243
 diagnosis, 240
 factors predisposing to injury, 227
 incidence, 228
 manual reduction, 244
 mechanism and classification, tears, 228
 discolored external cartilages, 223
 excision, 245
 lateral cartilage, 250
 medial cartilage, 257, 250
 posterior segment, 249
 indications for excision, 251
 regeneration after excision, 251
 whole versus partial excision, 246
 skeletal traction, 40
 skin traction, 40
 splints, 25
 stability, 228
 stabilization operations, 1289, 1364
 surgical approaches, 140
 synovectomy of, 239
 traumatic synovitis, acute, 223
 wounds, infected, 221, 222

knock knee, from pickets, 1163
 knots, in trapezium tie, 105, 106
 knockle, hender splint, 71
 Köhler's disease, metatarsal bones, 822
 tarsal scaphoid, 823
 Kummell's disease, 278

L

Laminectomy and fusion of spine, 931
 for fracture of spine with physiologic block
 of cord, 462
 Pott's paraplegia, 930
 lateral curvature of spine, 1841
 ligaments, knee calcification of, 277
 rupture, 46
 Laxity, distal radio-ulnar joint, 691
 Leather lacer brace knee, 39
 spine, 66
 Leg, amputation, closed, upper third, 818
 level of, 794
 middle third, Carnes technic, 815
 Kirk tendoplastic method, 817
 constrictures, congenital, 1638
 elephantiasis, 1279
 lengthening, 1427
 femur, 1427
 tibia and fibula, 1429
 shortening, 1430
 epiphyseal arrest, 1430, 1430
 resection, femur, 1434
 tibia, 1433
 Legg-Calve-Perthes disease, 825
 Lengthening, lower extremity, 1427 (see Leg
 lengthening)
 quadriceps tendon, 1028
 quadricepsplasty, 1024
 tendo achillis, 1018
 spastic equinus, 148
 tendons, for Volkmann's contracture, 1218
 triceps aponeurosis, 1047
 Ligaments, knee avulsion fracture, tibial at
 tachment, anterior cruciate, 264
 calcification of, 277
 external lateral, acute rupture, repair, 261
 chronic rupture, reconstruction, 261
 internal lateral, acute rupture, repair, 259
 chronic rupture, reconstruction, 259
 mechanism of injury, 223
 rupture, 258
 anterior cruciate, 264, 267
 lateral, 257
 posterior cruciate, 265, 267
 patellae, fresh rupture, 1226
 neglected rupture, 1226
 wrist, rupture, Ellason operation, 893
 Ellich operation, 892
 Ligatures, 92
 Local preoperative preparation, 4
 Long-arm cast, plaster pattern, 22
 thoracic nerve, paralysis of operation for, 761
 Loose bodies, 270
 detached osteophytes, 277
 fracture fragments, 277
 osteochondritis dissecans, 272
 osteochondromatosis, 274
 Low back pain, 828
 arthrodesis, 828
 calcareous deposits in spinous ligaments, 828
 conservative treatment, 866
 elongated spinous process, 877
 kissing spines, 877
 rupture, lumbar discs, 867
 conservative treatment, 864
 indications for removal, 866
 surgical treatment, 865
 spinous processes or ligaments, lesions, 877
 surgical treatment, 861
 Lower extremity, amputations, 789-794
 levels of, 794
 elephantiasis, 1279
 Low-grade and acute affections of bone, 1237
 Lumbar abscess, tuberculous, 929
 discs, removal of, 870
 rupture of, 862
 conservative treatment, 866
 myelography, 865
 neurosurgical treatment, 867
 orthopedic treatment, 863
 spine, brace, 87
 fractures, fresh, 461
 open reduction, 463
 sympathectomy for inequality in leg length, 1428

Lumbosacral fusion, 967
 Albee for spondylolisthesis, 1622
 clothespin graft, 978
 joint, anomalies, in region of, 1622
 anterior fusion, 1622
 arthrodesis, 962
 Lymphatic system, elephantiasis, 1279

M

Macroactylism, 1861
 Madelung's deformity, 163
 Maligna, coxa, 881
 Malformation, congenital, 1556 (see Congenital anomalies)
 Malignant tumors, bone, metastatic, 1203
 primary, nonosteogenic, 1201
 osteogenic, 1195
 joints, 1202
 soft tissues, 1204
 Maliculus, internal, fresh fracture, 291
 malunited fracture, 220
 ununited fracture, 626
 bone graft, 637
 resection, 626
 Mallet, 84
 finger, 1253
 Malum, coxa, 881, 1100
 Malunited fractures, 516 (see Fractures, malunited)
 slipped upper femoral epiphysis, 296
 Mandible, defects, 725, 1578
 fractures, ununited, 684
 inlay bone graft, Albee, 684
 sliding bone graft, 684
 osteomyelitis, 1140
 Manipulation and excision of adhesions about
 der, 1240
 cervical spine for dislocation, 487
 congenital dislocation, hip, 1596
 displaced semilunar cartilage, 244
 equinovarus, 1566
 pes planus, 1519
 joints, 1013
 shoulder, 1046
 Manual osteoclasis for anteversion, neck of
 femur, 1600
 Marble bones, 1166
 Masks, 84
 Massive sliding graft for ununited fractures, 629
 Material for internal fixation of bones, 92
 Median nerve, and ulnar nerve paralysis,
 tendon transference, 778
 approach, 775
 injuries, 774
 methods of overcoming defects, 777
 neurotomy, 1486
 paralysis tendon transference, 778
 tendon transference to restore opposition,
 779, 782
 Membrane, synovial, excision, 837
 Metacarpal bone, amputation, closed, 801
 bones, defects, 728
 Morris operation, 728
 fractures, fresh, 807
 malunited, 809
 resection with substitution by graft, 1194
 Metacarpophalangeal joint, arthroplasty, 1120
 mobilization of, 1059
 thumb, dislocation, fresh, 397
 recurrent, 32
 Metallic internal fixation for ununited frac-
 ture, neck of femur, 687
 Metastatic tumors, bone, 1203
 Metatarsal, bone, amputation, 811
 epiphyseal, 832
 excision, 811
 for osteomyelitis, 1142
 for tuberculosis, 909
 head of, 823
 fractures, fresh, 820
 malunited, 817
 ununited, 821
 infraction, heads, 1539
 resection, 811
 Peds, 20
 Metatarsalgia, anterior, 1535
 Metatarsophalangeal joint, amputation, closed,
 811
 disarticulation, 811
 great toe, arthroplasty, 1526
 congenital deformity, 1643
 fresh dislocation, 221
 valgus deformity, 1526

Joint—Cont'd

hypertrophic arthritis, 847
infectious, acute, 181
internal derangement, 127
intra-articular protrusion of acetabulum, 893
miscellaneous affections of, 837
osteochondritis, 853
osteomyelitis, 191
prognosis, 182
reaction, 182
rheumatoid arthritis, 841
rupture, central disc, 871
lumbar disc, 862
slipped upper femoral epiphysis, 859
surface approaches, 126
synovitis, 857
syphilis, 879
traumatic affections, 227
arthritis, 237
tuberculosis, 808
complications, 819
tumors, 1263
wounds, 220

k

Kienbock's disease, 221
Kissing spine, 877
Klippel's type of obstetrical paralysis, 1504
knee
amputation, level of, 156
anatomy and function, 228
ankylosis
extra-articular in extension, 1023
in flexion, 1023
intra-articular, arthroplasty 1029
osteotomy 1028
supracondylar osteotomy 1033
apparatus, arthroplasty exercises, 72
brace for congenital pseudarthrosis, 1585
hinged Thomas' splint, 72
inducing motion, 72
portable, 72
arthritic, acute infectious, 198
atrophy, 843
arthrodial, 843
arthroplasty
synovectomy, 843
synovectomy and reconstruction, 843
hyperthrophic, 847
arthrodial, 849
arthroplasty, 849
excision of osteophytes, 848
osteotomy, 848
reconstruction, 848
removal of loose bodies, 848
synovectomy, 848
low-grade infectious, 827
arthrodial, 827
Brittain, 843
Gall way, 843
Gray, 847
Halt, 1000
Henderson, 843
Hibbs, 841
Miles, 1000
Miles, 1000
patellar graft, 840
Putti, 840
tibial graft, 843
arthroplasty 1029
ankylosis 1029
end result of patella and femur 1077
indications, 1078
pain-ankylosis and contraindications, 1069
extension or light flexion, 1077
technic, Albee, 1077
Campbell, 1077
Putti, 1078
MacCauley, 1074
tibiofemoral ankylosis with freely movable
patella, 1077
Vitalium, 1077
arthritis, 191
arthritis fracture
posterior cruciate ligament of an-
kylosis, 1273
braces, 29
buritis, 1273
medial gastrocnemius, 1273 1274
prepatellar, 1273
tibial collateral ligament, 1273
calcification of internal lateral ligament, 277
corrective, 37
Charcot's, 837
chronic synovitis, 837
deformities, 1023

Knee—Cont'd

disarticulation, Rogers technic, 818
dislocations, congenital, 1593
patella, 1593
fresh, 220
unreduced, 228
drainage, 126
anterior incision, 198
lateral incision, 198
posterior midline incision, 198
posterolateral and posteromedial incisions,
199
drainage, 102
exposure, epiphyseal cartilages, 1443
extension contracture, lengthening of qua-
driceps tendon, 1023
flexion contracture, capsulotomy posterior
osteotomy, 1033
intra-articular, 1033
supracondylar "Y" osteotomy, 1034
transverse supracondylar, 1033
fracture, 1480
osteotomy, avulsion, tibial attachment, an-
terior cruciate ligament, 264
posterior cruciate ligament, 264
fresh, region of, 400 412
united, region of, 427
fusion for Charcot's joint, 851
hyperthrophy of villi and infrapatellar fat
pad, 278
incision irrigation and closure, 200
internal derangement, 27
irrigation, 200
ligaments, mechanism of injury 223
rupture, 255
loose bodies, 270
detached osteophytes, 277
fracture fragments, 277
osteochondritis dissecans, 273
open disarthromatosis, 274
osteochondritis, 273
osteochondrosis in region of, 1170
paralysis, muscles of tendon transference,
1170
patella, advancement for spastic flexion con-
tracture, 1482 1483
fresh fractures, 407-412
recurrent dislocation, 310
unreduced dislocation, 310
united fractures, 410
Pellegrini Stieda's disease, 277
perumortoneurography, 128
posterior capsulotomy, Wilson, P. D. 1041
quadricapsulotomy, 1034
recurrent deformity, 442, 1359 1364
congenital, 1593
rupture ligaments, 255
anterior cruciate, 264, 265
and posterior cruciate, 267
cruciate, 263
external, 263
internal lateral, 261
posterior lateral, 258 259
semilunar cartilages, anatomy and function,
223
bucket-handle tear excision, 249
crysta, 263
derangements, 217
conservative treatment, 243
diagnosis, 240
factors predisposing to injury 227
incidence, 229
manual reduction, 244
mechanism and classification, tears, 228
disoid external cartilage, 253
excision, 248
lateral cartilage, 250
medial cartilage, 247 250
medial segment, 249
indications for excision, 251
regeneration after excision, 251
whole versus partial excision, 251
skeletal traction, 40
skin traction, 40
splints, 35
stability, 228
stabilization operations, 1359 1364
surgical approaches, 140
synovectomy of, 839
traumatic synovitis, acute, 223
wounds, infected, 221 223

knock-knee, from rickets, 1162
 knots, in trummental tie, 105 106
 knuckle, tender splint, 71
 Köhler's disease, metatarsal bones, 882
 tarsal epiphysis, 882
 Kummell's disease, 279

L

Laminectomy and fusion of spine, 921
 for fracture of spine with physical block
 of cord, 452
 Pott's paraplegia, 920
 Latent curvature of spine, 1541
 Ligaments, knee calcification of, 277
 rupture, 28
 Laxity, distal radio-ulnar joint, 891
 Leather lacer brace knee, 29
 spine, 58
 Leg, amputation, closed, upper third, 818
 1. of 794
 middle third, Carnes technic, 815
 Kirk tendoplasty method, 817
 constrictures, congenital, 1558
 elephantiasis, 1279
 lengthening, 1427
 femur, 1437
 tibia and fibula, 1439
 shortening, 1440
 epiphyseal arrest, 1440 14 0
 resection, femur, 1444
 tibia, 1453
 Legg-Calve-Perthes disease, 825
 Lengthening, lower extremity, 1427 (see Leg
 lengthening)
 quadriceps tend n., 1028
 quadricepsplasty, 1034
 tendo achillis, 1018
 passive equinus, 1478
 tendons, for Volkmann's contracture, 1218
 triceps aponeurosis, 1047
 Ligaments, knee, avulsion fracture, tibial at
 tachment, anterior cruciate, 264
 calcification of, 277
 external lateral, acute rupture, repair, 61
 chronic rupture, reconstruction, 261
 internal lateral, acute rupture, repair, 265
 chronic rupture, reconstruction, 259
 mechanism of injury, 22
 rupture, 255
 anterior cruciate, 264 267
 lateral, 267
 posterior cruciate, 265 267
 patellar, fresh rupture, 1226
 neglected rupture, 1226
 wrist, rupture, Dikson operation, 895
 Blitch operation, 892
 Ligatures, 92
 Local preoperative preparation, 4
 Long-arm cast, plaster pattern, 22
 thoracic nerve, paralysis of operation for, 761
 Loose bodies, 270
 detached osteophytes, 277
 fracture fragments, 277
 osteochondritis dissecans, 273
 osteochondromatosis, 274
 Low back pain, 882
 arthrodiasis, 882
 calcareous deposits in spinous ligaments, 878
 conservative treatment, 880
 elongated spinous process, 877
 kissing spines, 877
 rupture, lumbar discs, 867
 conservative treatment, 864
 indications for removal, 865
 surgical treatment, 861
 spinous processes or ligaments, lesions, 877
 surgical treatment, 861
 Lower extremity, amputations, 789 794
 levels of, 794
 elephantiasis, 1279
 Low-grade and acute affections of bone, 11 7
 Lumbar abscess, tuberculous, 920
 discs, removal of, 878
 rupture of, 862
 conservative treatment, 864
 myelography, 868
 neurosurgical treatment, 867
 orthopedic treatment, 862
 spine, brace, 87
 fractures, fresh, 451
 open reduction, 452
 sympathectomy for inequality in leg length, 1426

Lumbosacral fusion, 867
 Albee for spondylolisthesis, 1622
 clotheopin graft, 975
 joint, anomalies, in region of, 1622
 anterior fusion, 1625
 arthrodesis, 968
 Lymphatic system, elephantiasis, 1279

M

Macroactylism, 1561
 Madelung's deformity, 1626
 Malum, coxa, 851
 Malformation, congenital, 1556 (see Congenital anomalies)
 Malignant tumors, bone, metastatic, 1203
 primary, neoplastic, 1201
 osteogenic, 119
 joints, 1202
 soft tissues, 1204
 Malileolus, internal, fresh fracture, 291
 malunited fracture, 826
 ununited fracture, 625
 bone graft, 637
 resection, 635
 Mallet, 86
 finger, 1282
 Malum, coxa, 851 1100
 Malunited fractures, 516 (see Fractures, malunited)
 slipped upper femoral epiphysis, 896
 Mandible defects, 729 1578
 fractures, ununited, 684
 inlay bone graft, Albee, 684
 sliding bone graft, 684
 osteomyelitis, 1140
 Manipulation and excision of adhesions, shoulder, 1240
 cervical spine for dislocation, 487
 congenital dislocation, hip, 1596
 displaced semilunar cartilage, 244
 equinovarus, 1566
 pes planus, 1519
 joints, 1013
 shoulder, 1046
 Manual osteoclasis for anteversion, neck of femur, 1600
 Marble bones, 1165
 Marfan, 84
 Massive sliding graft for ununited fractures, 820
 Material for internal fixation of bones, 92
 Median nerve, and ulnar nerve paralysis, tendon, transference, 778
 approach, 775
 injuries, 774
 methods of overcoming defects, 777
 neurotomy, 1486
 paralysis, tendon transference, 778
 tendon transference to restore opposition, 779 782
 Membrane, synovial, excision, 837
 Metacarpal bone, amputation, closed, 801
 bones, defects, 728
 Morris operation, 728
 fractures, fresh, 807
 malunited, 809
 resection with substitution by graft, 1194
 Metacarpophalangeal joint, arthroplasty, 1120
 mobilization of, 1040
 thumb, dislocation, fresh, 207
 recurrent, 327
 Metallic internal fixation for ununited fracture, neck of femur, 857
 Metastatic tumors, bone, 1203
 Metatarsal, bone, amputation, 811
 epiphysitis, 882
 excision, 811
 for osteomyelitis, 1142
 for tuberculosis, 909
 head of, 882
 fractures, fresh, 880
 malunited, 817
 ununited, 838
 infraction, heads, 1529
 resection, 811
 pads, 30
 Metatarsalgia, anterior, 1535
 Metatarsophalangeal joint, amputation, closed, 811
 disarticulation, 811
 great toe, arthroplasty, 1526
 congenital deformity, 1563
 fresh dislocation, 288
 valgus deformity, 1526

Joint—Cont'd

- hypertrophic arthritis 847
- infectious, acute, 181
- internal derangements 227
- intrapelvic protrusion of acetabulum, 863
- miscellaneous affections of, 837
- osteochondritis 882
- prostatic infections 191
- reaction, 1182
- rheumatoid arthritis 841
- rupture cervical disc, 871
- lumber discs 86—167
- slipped upper femoral epiphysis, 888
- surgical approaches 126
- synovitis 126
- syphilis 837
- traumatic affections 227
- arthritis 227
- tuberculosis 808
- complications 819
- tumors 1 82
- wounds 229

K

- Klenbäck's disease 81
- klipping spines 81
- Klumpke type of obstetrical paralysis, 1506
- knee amputation level of 96
- technic, 118
- anatomy and function, 28
- in flexion, 10—9
- intra-articular, arthroplasty 1069
- osteotomy 1038
- supracondylar osteotomy 1038
- apparatus arthroplasty exercise, 2
- hinged Thomas splint, 2
- inducing motion, 2
- portable 74

- arthritis acute infections 192
- atrophic, 842
- arthrodia 842
- arthroplasty and reconstruction, 842
- synovectomy 84
- hypertrophic, 847
- arthrodia 849
- arthroplasty 849
- excision of osteophytes 848
- patellofemoral 849
- reconstruction, 848
- removal of loose bodies, 848
- synovectomy 848
- low grade infections, 837
- arthrodesis 837
- Brittain, 842
- (1 down) 84
- (1 up) 84
- Hatt, 1000
- Henderson, 842
- Hilke, 847
- Milgram, 1000
- Patellar graft, 840
- Patell, 844
- tibial graft, 842
- arthroplasty 1069
- ankylosis of patella and femur 1077
- end results 108
- indications and contraindications, 1069
- extension or slight flexion, 1077
- technic, Albee 10
- Campbell, 100
- Patell, 100
- Patell, 100
- MacAusland, 100
- tibiofemoral ankylosis with freely movable patella, 107
- Patell, 107

- aspiration, 108
- anterior cruciate tibial attachment of an
- Baker's cyst, 1 3
- bandages, 40
- braces 22
- bursitis, infrapatellar 1 73
- medial gastrocnemius 1 3 1 4
- prepatellar 1 7
- tibial collateral ligament, 1 73
- calcification of internal lateral ligament, 777
- casts, 24
- corrective 2
- Charcot's, 881
- chronic synovitis 837
- deformities, 10—1

Knee—Cont'd

- disarticulation, Rogers technic, 818
- dislocations, congenital, 1593
- patella, 1593
- fresh, 280
- unreduced, 328
- drainage 198
- anterior incision, 198
- lateral incision, 198
- posterior midline incision, 199
- posterolateral and posteromedial incisions, 199
- draping, 10
- exposure, epiphyseal cartilages, 1442
- extension contracture, lengthening of equ
- hall joint, 1388
- flexion 1036
- contracture capsuleotomy posterior
- osteotomy
- cuneiform supracondylar 1031
- intra-articular 1038
- supracondylar "Y" osteotomy 1031
- transverse supracondylar 1031
- spastic, 1450
- fracture, avulsion, tibial attachment, an-
- terior cruciate ligament, 264
- posterior cruciate ligament, 265
- fresh, region of 400-112
- malunited, region of, 827
- fusion for Charcot's joint, 881
- hypertrophy of villi and infrapatellar fat
- pad 280
- incision, irrigation and closure, 260
- int. rot. derangement, 260
- irrigation, 260
- ligaments, 260
- rupture 260
- lower bodies, 70
- detached osteophytes, 77
- fracture fragments, 477
- osteochondritis dissecans, 372
- osteochondritis dissecans, 374
- open disarticulation, 374
- osteochondroma, 372
- osteochondroma, in region of 11 0
- paralysis, muscles of tendon transference, 1333

- patella, disarrangement for spastic flexion con-
- tracture 1452, 145
- fresh fractures, 40—412
- recurrent dislocation, 310
- unreduced dislocation, 310
- ununited fractures, 440
- Pellegrini-Stieda's disease 77
- pneumocentriography, 133
- posterior capsulotomy, Wilson, P. D., 1031
- quadricepsplasty, 1031
- recurrent deformity 84—1359, 1381
- congenital 1593
- rupture ligaments, 268
- anterior cruciate 64, 65
- and posterior cruciate, 67
- cruciate 6
- external lateral, 61
- internal lateral, 268, 269
- posterior cruciate 265, 267
- semilunar cartilages, anatomy and function, 13
- bucket handle tear excision, 249
- cysts, 42
- derangements, 227
- conservative treatment, 212
- diagnosis, 10
- factors predisposing to injury 77
- incidence 73
- manual reduction, 44
- mechanism and classification, tears, 228
- disoid external cartilage, 228
- excision, 45
- lateral cartilage 80
- medial cartilage, 247 250
- medial segment, 249
- postoperative complications, 251
- indications for excision, 245
- regeneration after excision, 246
- whole versus partial excision, 246
- skeletal traction, 40
- skin traction, 40
- spinal, 33
- stabilization, 2-8
- stabilization operations, 1959 1964
- surgical approaches 140
- synovectomy of, 489
- traumatic synovitis, acute, 228
- wounds, infected, 221, 223

Neuroma, Morton's toe, 1635
 Neuromuscular dystrophies 1611
 Neuroorthaphy 742 743
 Nonosteogenic tumors of bone primary malignant, 1261
 Nonunion, difficult, fractures, 703
 femur 719
 forearm, both bones, 724
 humerus, 719
 radius, 724
 tibia, 714
 ulna, 723
 of fractures, 696 724 (see Fractures, un-
 united)
 O
 Oblique ununited fractures, 834
 Obsolete amputations, 812
 Obstructive paralytic, 1505
 etiology, 1506
 Kleinberg operation for deformity follow-
 ing, 1509
 osteotomy internal rotation deformity
 1508
 posterior torsion, head of humerus, with
 luxation, 1509
 posterior glenoid abutment, 1510
 Beyer operation, internal rotation and ad-
 duction contracture 1506
 types, 1506
 Obturator nerves, neurectomy 1486
 Occiput, arthrodesis to cervical spine 461
 Oclecranon, burrhole, 1279
 Oclecranon, fresh, 489
 circumferential wire loop fixation, 490
 excision oclecranon, 49
 intramedullary fixation, 492
 malunited, 471
 united, 484
 Ollier's disease, 11,1
 Onlay bone graft, delayed union of fractures-
 610
 two-stage, for ununited fractures, 624
 ununited fractures, 610, 619
 cortical graft, single, indications for 124
 Open amputation, circular 831
 principles 830
 skin flap technique, 832
 disarticulation, knee, 832
 reduction (see Fractures, dislocations)
 slipped upper femoral epiphysis, 892, 901
 Operating rooms, 80
 tables, 81
 Operation (see name of operation, originator
 region, joint, bone, affection, or dis-
 ease)
 Operative technique, 107
 special 107
 Opposition deformity thumb, spastic, 1602
 thumb, restoration by tendon transference,
 779-782
 Optimum position for arthrodesis, shoulder
 1417
 Os calcis, excision for tuberculosis, 912
 fracture, fresh, 885
 malunited, 822
 malunited, subastragalar arthrodesis,
 823
 osteomyelitis, 1128
 resection, with tendon transplantation or
 replacement by bone graft, 1179
 spurs, 1840
 surgical approaches, 170
 Os maxillum, dislocation, fresh, 307
 unproduced, 340
 Osseous-Eichler's disease, 883
 Ossification, interstitial 1222
 muscles, 1222
 Ossifying hematomata, 1222
 Osteitis fibrosa cystica, diffuse and local, 1164
 resection, humerus, upper end, with sub-
 stitution by graft, 1167
 Osteoarthritis, 847 (see Arthritis, hyper-
 trophic)
 Osteoblastic osteogenic sarcoma, 1200
 Osteochondral fractures of knee, 411
 Osteochondritis, 882 (see Epiphyseitis)
 distal, femur 272
 patella, 279
 Osteochondroma, 1169
 femur excision, 1170
 humerus excision, 1172
 pelvis, 1172
 Osteochondromatosis, 274

Osteochondroma, coxa plana, 885
 Madelung's deformity 1828
 tibia vara, 1164
 Osteocla, for forearm, 1049
 for supination deformity 1426
 manual, for anteversion, neck of femur 1600
 Osteoclastoma, 1176
 Osteogenesis imperfecta, 1165
 Osteogenic sarcoma, 1195
 Osteoid osteoma, 117
 Osteolytic osteogenic sarcoma, 1201
 Osteoma, 1169
 Osteomyelitis, 1127
 acute 1120
 Brodie's abscess, 1126
 chronic, 1122
 sequestrectomy 1123
 excision, 1142
 fibula, 1144
 ilium, wing of 1145
 metatarsal bones, 1122
 ribs, 1146
 tarsal bones, 1144
 femur, lower third, 1122
 following gunshot wounds and compound
 fractures, 1147
 fungus infection, 1153
 Garré, 1148
 ilium, acute stage 1128
 chronic stage 1140
 mandible 1140
 os calcis, 1126
 pathologic fractures, 1146
 penicillin therapy 18
 residual stage, 1126
 sclerosing type, 1148
 spine, 1140
 subacute, 1122
 tuberculous 1150
 with acute infectious arthritis, hip, 207
 Osteoperforated grafts indications for 126
 technic of obtaining, 871
 Osteophytes, detached, 277
 excision, 848
 Osteosclerosis, 1165
 Osteosynthesis for ununited fractures, neck
 of femur Dickson operation, 834
 837
 Osteotomes, 84
 Osteotomy, cuneiform, ankle, 1022
 anterior bowlegs, 1164
 congenital dislocation of hip, 1616 1618
 femur Brackett, 1044
 Gant, 1042
 malunited fractures with angulation, 556
 supracondylar cuneiform, 1034
 Osgood, 1026
 "V" osteotomy 1024
 Thompson, V. P., 1024
 valgus, knee, 1162
 varus, knee, 1162
 Whitman, 1044
 foot, carus deformity 1221
 forearm, pronation contractures, 1049
 sterni valgum, 1163
 varum, 1161
 humerus internal rotation deformity shoul-
 der, 1502
 hypertrophic arthritis, McMurray technic,
 866
 intertrochanteric, coxa vara, rotation and
 shortening of femur 857
 intra-articular knee, 1028
 Lorenz bifurcation, irreducible congenital
 dislocation, hip, 1616
 malunited bimalleolar fracture, 829 830
 neck of femur, for ununited fractures, 670
 Mount, 879
 McMurray, 872
 osteoclasts, 1012
 osteosynthesis for ununited fractures, neck
 of femur 879
 rotation, femur for torsion, 1370
 tibia, for torsion, 1369
 Schanz, irreducible congenital dislocation of
 hip, 1617
 ununited fractures, neck of femur 876
 slipped upper femoral epiphysis, neck of
 femur, 893
 trochanteric, 888
 subcondylar tibia, and wedge graft for mal-
 united fracture, tibial condyles, 837
 subtrochanteric, coxa vara and rotation de-
 formity, 857
 flexion or adduction deformity hip, 1643
 hypertrophic arthritis, 886

Metatarsus varus, congenital, 1585
 Methods of tendon suture, 107
 Microscopic sections, arthroplasty 1087
 pseudarthrosis of humerus, 1080
 spontaneous arthroplasty of hip 1081
 Midtarmal joints, dislocation, 339
 fusion to epiphysis, 333
 Milwaukee brace for scoliosis, 1680
 Miscellaneous affections, bone, 1127
 joints, 337
 Mobilization, joints, 1684
 metacarpophalangeal joints, 1050
 apparatus, 73
 ankle, 72
 elbow, 79
 hip, 77
 Arkin movable traction carrier 77
 rolls-skate exerciser 78
 knee, 73
 Mold arthroplasty 1088
 for complications, fractures, neck of femur
 662
 Monteggia fracture, fresh, 496 500
 united, 571
 ununited, 491
 Morphine intravenous, for surgical shock, 10
 Morton's toe, 1535
 Multiple chip grafts, indications for 126
 Muscle flap transplant for aseptic necrosis,
 head of femur 301
 Muscles, 1213 (see also Tendons)
 hernia, 1257
 interstitial ossification, 1222
 ischemic paralysis, 1213
 bone shortening operations, 1218
 conservative treatment, 1216
 excision of carpus, with or without ar-
 throdesis of wrist, 1218
 impending, fasciotomy 1314
 lengthening of contracted tendons, 1218
 lower extremity, 1220
 nerve complications, 1220
 X-plastic resection, both bones of fore-
 arm, 1219
 myositis ossificans, 1222
 types, 1222
 ossifying hematoma, 1223
 pyogenic infection, 1212
 rupture, 1224
 biceps brachii, 1243
 scalenus anticus, resection, 1626
 serratus magnus paralysis, Whitman, opera-
 tion, 761
 Volkmann's paralysis, 1213
 Muscular dystrophies 1511
 Musculoskeletal bone, approach, 763 (see Radial
 nerve)
 Musculotendinous cuff, shoulder lesions of,
 1220 (see Shoulder)
 repair incomplete rotator, 1240
 Myelography cervical spine, 374
 lumbar spine, 363
 Myelomeningocele, 1510
 Myositis, impending ischemic, 1214
 ossificans, progressive, 1222
 traumatic, 1223
 pyogenic, 1212
 Myotomy (see Tenotomy Fasciotomy)
 sternocleidomastoid, 1627

N

Nails metal, internal fixation of bone, 118
 Navicular bone, carpal, Freiberg's disease, 231
 ununited fracture 426
 tarsal, epiphysis, 323
 excision of, for tuberculosis, 318
 Neck, astragalus, fresh fracture, 353
 femur fresh fracture, 425
 ununited fracture 648-654
 rupture of cervical disc, 371
 tuberculous abscess, 324
 wry spasmodic, 1511
 Necrosis, aseptic, head of femur 299 648
 mold arthroplasty 663
 muscle flap transplant, 303
 of bone aseptic, 350, 352 355
 Needling, calcification, supraspinatus tendon,
 1533
 peritrochanteric bursae, 1277
 Neoplasms, 1160 (see Tumors)
 Nephrolithiasis, postoperative prevention, 15
 Nerve, 725 (see also Polynomyelitis)
 brachial plexus, approach, 757
 indications for operation, 757

Nerve, brachial plexus—Cont'd
 injury 755
 methods of overcoming defects, 759
 paralysis, serratus magnus muscle,
 operation, 761
 causalgia, 723
 complications of ischemic myositis, 1220
 effects of injury 725
 autonomic, 726
 motor, 726
 reflex, 726
 sensory 726
 graft for overcoming defect in nerve, 745
 injuries, 723
 diagnosis, 721
 indications for operation, 723
 methods of overcoming gaps between
 nerve ends, 744
 bone resection, 745
 mobilization, 744
 nerve crossing, 745
 nerve grafts, 745
 nerve stretching and bulb suture, 745
 positioning of extremity 744
 transplantation, 744
 neuroorthaphy 743
 partial, 742
 technic, 746
 pathology, 737
 surgical draping, 740
 instruments and equipment, 740
 preparation, 740
 technic, 740
 time of operation, 729
 treatment, general considerations, 728
 long thoracic, paralysis of serratus magnus
 muscle, operation, 761
 median and ulnar approach, 775
 injury 774
 methods of overcoming defects, 777
 neurotomy 1496
 paralysis, tendon transference, 778
 tendon transference to restore opposi-
 tion, 779-783
 neurotomy in cerebral palsy 1474
 neurolysis, endoneural, 741
 neuroorthaphy partial, 742
 obturator neurotomy, 1499
 peroneal, approach, 750
 injury 750
 methods of overcoming defects, 752
 plantar neurotomy, of, 1535
 posterior root resection in ununited frac-
 tures of spine, 561
 tibial approach, 754
 injury 753
 methods of overcoming defects, 755
 radial, approach, 753
 injury 752
 methods of overcoming defects, 753
 paralysis, tendon transference, 766
 sciatic, approach, 748
 injury 747
 methods of overcoming defects, 759
 neurotomy 1481
 tibial, approach, 753
 injury 752
 neurotomy 1476
 tumors, 1206
 ulnar approach, 770
 injury 769
 methods of overcoming defects, 773
 neurotomy 1496
 tardy palsy 773
 tendon transference for paralysis, 773
 transference for tardy ulnar nerve palsy
 773
 von Recklinghausen's disease, 1208
 Nervous system, affections, 1257
 brachial plexus palsy, 1505
 cerebral palsy 1465
 neuromuscular dystrophies, 1511
 obstetrical paralysis, 1505
 peripheral nerve injuries, 725
 polynomyelitis, 1287
 spine bifida, 1510
 torticollis spasmodic, 1511
 Veurectomy after arthrodesis of hip, 945
 in cerebral palsy 1474
 median and ulnar nerves, 1496
 motor branch, lateral plantar nerve, 1496
 obturator nerves, 1499
 sciatic nerve, 1441
 tibial nerve, 1475
 Neurofibromatosis, 1208
 Neurolysis, endoneural 741

Poliomyelitis deformity—Cont'd
 cast 1295 1231
 reconstruction of tarsus 1326
 Rietveld operation, 1298
 tendon transection 1298
 tenotomy and fasciotomy 1 97
 claw foot, 1798
 toe tendon transection 1290 1 3... 1298
 correction, 1 87
 elbow fall, 1419
 equinus bone block, 1237
 foot, calcaneonavicular, 1226
 calcaneovalgus, 12 7
 calcaneus, anterior bone block, 1238
 cast 1 85 1231
 forearm, osteoclasis, 14 6
 hip, deforming influence of iliotibial band, 1272
 knee, 1252
 nail, 1268
 genu recurvatum, 1259 1364
 pelvic obliquity 1291
 pronation of forearm, 1422
 shoulder 1411
 spine, scoliosis, 1400 1410
 toe dorsiflexion, 1248
 torsion, femur 1270
 tibia, 1269
 valgus, foot, 12 0
 varus, foot, 12 2
 wrist, 14 5
 fascial transplantation, abdomen, trunk, and shoulder girdle 1400
 inequality of leg length, 14 6
 leg lengthening operations 1427
 shortening operation 1440
 re-establishment of muscle power 1 88
 stabilization operations, 1290
 elbow 14
 foot and ankle 1214
 tendons, 1246
 hip, 1289
 knee, 1259, 1264
 shoulder, 1410
 wrist, 14 5
 study of tendon transections about foot, 1288
 surgical arrest of growth, technic, 1448
 tendon transection 1288
 elbow 1210
 foot and ankle, 1292, 1301
 hip, 1279
 knee, 1252
 shoulder, 1411
 study of, 1 89
 tendons foot and ankle, 1246 1247
 tendon deformities, femur 1270
 tibia, 1269
 wrist, arthrodesis 1425
 Polydactylism, 1560
 Popliteal bursitis, 1273
 Portable knee exercise splint, 74
 Posterior capsulotomy ankle, 1018
 knee, 1020
 cruciate ligament, rupture, 265
 elbow splint, 47
 tibial nerve, approach, 764
 injury 753
 methods of overcoming defects, 755
 Postoperative care, 1 5
 antibiotic therapy 16
 arterial obstruction, 2
 complications, prevention and treatment, 10
 decubitus 16
 general, 5
 hypostasia, 16
 impairment of circulation, 6
 local, 6
 sulfonamide therapy 16
 wound healing, 2
 complications anemia, 12
 genitourinary 16
 pleura, 12
 incident to prolonged recumbency 12
 phlebotomiasis, 12
 prevention and treatment, 10
 sepsis, 11
 surgical shock, 10
 thrombophlebitis, 12
 vomiting, 12
 Postural affections, 1518
 Pott's disease 867 (see also Tuberculosis)
 tuberculous abscess, 920
 fracture, fresh, 391

Pott's disease fracture—Cont'd
 malunited supramalleolar osteotomy 529
 520
 paraplegia, 925
 costotransversectomy 929
 laminectomy 920
 and fusion of spine, 921
 Prehn's operation for 1410
 Preiser's disease, 291
 Preoperative and postoperative care 1
 Preparation of bone grafts 127
 Prepatellar bursitis, 1272
 Prevention and treatment, postoperative complications, 10
 Pronation contracture, forearm, 1048
 osteotomy for 1049
 spastic, 1495
 Pseudarthrosis hip, Jones' 842
 humerus microscopic section, 1060
 tibia, congenital, 1678
 Psoas abscess, tuberculous, 920
 drainage 9 2
 Purulent arthritis, 191
 Pyelitis, postoperative, prevention, 15
 Pyogenic infection antibiotic therapy 16
 bones, 1127 (see also Osteomyelitis)
 hand, 188
 joints 191 200 (see also Arthritis acute infectious)
 muscles 1212

Q

Quadriceps femoris muscle paralysis 1252
 tendon, lengthening, 1023
 rupture 1228
 Quadricepsplasty 1024

R

Rachischisis, upper spine, 1610
 Radial nerve approach, 43
 injury, 742
 methods of overcoming defects, 765
 tendon transplantation for paralysis, 766
 Radiohumeral bursitis, 12 8
 Radio-ulnar joint, distal, ankylosis, 599
 derangement, resection ulna, 590
 dislocation, 586
 laxity, 591
 stabilization, 592
 traumatic arthritis, 598
 proximal, dislocation, fresh, 302
 Radius, absence, congenital, 1676
 defects, 723
 dislocation, head, congenital, 1635
 fresh, 302
 unreduced, 365
 with malunited fracture, ulna (Monteggia fracture) 571
 with ununited fracture, ulna (Monteggia fracture) 591
 excision of head for fracture, 494
 exposure, distal end, 521
 proximal end, 182 187
 fractures, fresh, 489
 head, 494
 intramedullary fixation, 506
 neck, 494, 496
 shaft, 506
 malunited, 571
 Colles' 578
 cuff resection of ulna, 599
 head, 571
 resection, distal end of ulna, 597
 reversed Colles' (Smith's) fracture, 591
 shaft, 574 578
 ununited, 591
 resection, distal end, with substitution by fibular graft, 1193
 surgical approaches, 182, 183
 distal end, 520
 synostosis to ulna, 572
 congenital, 1623
 X-plasty resection, 1219
 Reconstruction following resection, bones, 1181
 hip, 1182
 Colon, 662
 following infectious arthritis, 314
 for hypertrophic arthritis, 523
 Lock, 660
 Whitman, 662 663
 with Vitallium mold, 1104

Osteotomy—Cont'd
 supracondylar anteversion, neck of femur 1698
 humerus, for malunion, 689
 supracondylar, malunited Pott's fracture, 539 539
 tibia, for genu recurvatum, 1360
 for varus deformity, knee, 1161
 transverse supracondylar femur 1033
 trochanteric, for slipped upper femoral epiphysis, 895
 two-stage, 1017
 wedge, of tarsus, 1326
 for congenital equinovarus, 1868
 with open reduction, irreducible congenital dislocation, hip, 1618
 X-plastic, femur 554, 1437 1454
 radius and ulna, 1219
 tibia and fibula, 1429 1433
 Otto, pelvis, 903
 Overlapping of toes, congenital, 1861

P

Paget's disease, 1166
 Pain, low back, 568
 sciatic, 853
 surgical treatment, 861
 Painful coccyx, 350
 Palmar, fascia, contracture, 1265
 Palsy (see Nerve)
 birth, 1605 (see Obstetrical paralysis)
 cerebral, 1465 (see Cerebral palsy)
 Pareschizom, knee, 1009 1077
 Parastragular arthrodesis, 1329
 Paralysis (see also Nerve)
 associated with Pott's disease, 925
 biceps muscle, 1419
 deltoid muscle, 1411, 1415
 Erb-Duchenne type of obstetrical paralysis, 1405
 gluteal muscle, tendon transference for 1352, 1388, 1387
 infantile, 1287 (see Poliomyelitis)
 ischemic, 1213
 Kumpke type of obstetrical paralysis, 1506
 long thoracic nerve, operation, 1469
 median and ulnar nerves, tendon transfer
 ence, 775
 obstetrical, 1465 (see Obstetrical palsy)
 opponens, 775-782
 peroneal muscles, tendon transference for 1393
 quadriceps femoris muscle, tendon transfer
 ence for 1354
 radial nerve, tendon transference, 785
 serratus magnus muscle, Whitman opera-
 tion, 781
 spastic cerebral, 1465 (see Cerebral palsy)
 supinator muscles, tendon transference for 1424
 tibialis, anticus muscle, 1303
 posticus muscle, tendon transference for 1387
 triceps, muscle, 1419
 sural, translocation peroneus longus for 1313
 ulnar nerve, tendon transference, 783
 Volkmann's, 1213
 whole arm type of obstetrical, 1404
 Paralytic deformities, obstetrical paralysis, 1504
 poliomyelitis, 1287
 foot and ankle, 1390, 1314
 hip, 1373
 knee, 1352, 1359 1368
 spine, 1361
 torsion, tibia and femur 1369
 spastic, fingers, 1498
 foot and ankle, 1476
 hip, 1437
 knee, 1480
 shoulder, 1406
 wrist, 1490
 dislocation, hip 1289
 pelvic obliquity 1391
 scoliosis, 1480, 1418
 Paraplegia, Pott's, 925
 classification, 926
 costovertebrostomy 929
 laminectomy 930
 and fusion of spine, 931
 spastic, 1465 (see Cerebral palsy)
 Parasympathetic arthropathies, 820
 Paravertebral abscess, drainage, 921

Patella, advancement of, for spastic flexion
 contracture, knee, 1482, 1485
 bipartite, 279
 chondromalacia, 278 901
 dislocation, congenital, 1593
 recurrent, 279, 310
 unreduced, 329
 excision, 851
 fracture, 279
 fresh, 407 412
 approach and technic, 408
 circumferential wire loop fixation, 408
 comminuted fractures, distal half, 410
 complete excision of fragments, 411
 tangential, 411
 transverse, wire loop through both frag-
 ments, 410
 malunited, 545
 united, 540
 hypertrophic arthritis 279
 osteochondritis desiccans, 279
 tendon, rupture, 1226
 traumatic affection, 278
 Patellectomy 903
 Boyd technic, 551
 fresh fracture, 411
 hypertrophic arthritis, 269
 Pathologic dislocations, 297
 fractures in osteomyelitis, 1146
 Pathology peripheral nerve injuries, 737
 Pearson leg piece with Thomas splint, 42
 Peg grafts for internal fixation of bone, 125
 Pellegrini Steida's disease, 277
 Pelvic abscess, 268
 obliquity 1391
 Pelvis, fracture, fresh, 450
 malunited, 519
 hindquarter amputation, 328
 osteochondroma of, 1172
 Otto, 903
 Penicillin therapy, 16
 prophylactic, 10
 reaction, 17
 Periarthritis, shoulder 1220
 Peripheral nerve, causalgia, 783
 injuries, 35 (see Nerve)
 neurectomy in cerebral palsy 1476
 Peritrochanteric, bursitis, 1276
 fractures, 426
 united, 545
 Peroneal nerve, approach, 750
 injury 750
 methods of overcoming defects, 752
 tendons, displacement, 1254
 Persistent infection, hip, 309
 Pertussis disease, 855
 Pes plants, 1818
 Chamberlain operation, 1825
 Clark operation, 1824
 Hoke operation, 1823
 Jones operation, 1819
 Kidner operation, 1819
 Lowman operation, 1822
 Miller operation, 1821
 Zadek operation, 1824
 Pettit's triangle, drainage for tuberculous ab-
 scess, 922
 Phalangeal joints, arthroplasty 1121
 Phalanges, fingers, fractures, malunited, 890
 toes, fractures, malunited, 817
 Phlebotomy, postoperative, 13
 Phymosis and pathology, ununited fractures,
 neck of femur 848
 arthroplasty 1040
 Pinching of infrapatellar fat pad, 270
 Pins, metal, internal fixation of bone, 116
 Plantar fascia, Dupuytren's contracture, 1267
 nerve, neuroma of, 1535
 Plaster pattern technic, 21
 splints, 21
 Plastic casts and splints, 23
 surgery 1263
 elephantiasis, 1270
 tendon procedure, shoulder 1247
 Plates, metal, internal fixation of bone, 117
 118
 Pneumocentography 123
 Poliomyelitis, 1287 (see also Tendon trans-
 ference, Deformity Stabilization,
 Paralysis)
 arrest of epiphyseal growth, 1440
 deforming influence of iliotibial band, 187
 deformity ankle, arthrodesis, 1445
 and foot, parastragular arthrodesis,
 1329

Semilunar—Cont'd
 cartilage anatomy and function 233
 cysts, 233
 derangements, 237
 conservative treatment, 43
 diagnosis, 40
 factors pre-disposing to injury 237
 incidence 230
 indication for excision 45
 musical reduction, 244
 mechanism and classification of tears 235
 whole versus partial excision 44
 discolli 232
 excision lateral cartilage 230
 medial cartilage 47 230
 medial segment, 49
 postoperative complication, 231
 regeneration after excision 231
Seminomembranous bursa 1772-1773
Separation—lower femoral epiphysis, 418
 tibial epiphysis correction of deformity after 423
 small epicondyle humerus, 449
 upper femoral epiphysis, 449
 humeral epiphysis, 447
Sepid, physical and clinical signs 11
 treatment, 11
Septicemia, 11
Requetrectomy and curettage for chronic osteomyelitis, 1133
 and sacralization, bone cavity 114
Serratus anterior muscle, paralyzed 61 1400
 unopposed fascial transplantation 1400
Severed tendons, suture, 107 1254
Shelf operations, hip, for congenital dislocation, 1006
 infectious arthritis 14
 paralytic dislocation, 13-0
Shock, surgical, treatment, 10
Shoes, 30
Shortening, lower extremity 1440 (see Leg shortening)
Shoulder acromioplasty 844
 for supraspinatus syndrome, 1241
 amputation level of 703
 anatomy 1230, 1716
 ankylosis, extra-articular 1016
 apparatus, braces, 07
 traction, 07
 arthritis, acute infectious, 716
 atrophic, 844
 traumatic (baseball pitcher's shoulder) 840
arthrodesis 979 1000
 Brittain, 951
 for ball joint, 1416
 for paralytic dislocation 1416
 Gill 952
 intra-articular and extra-articular 831
 Putti, 850, 1007
 Steindler, 1007
 Watson-Jones, 979
 aspiration, 210
 birth injury 1503
 breakers force, 1044
 burr, subacromial, 1278
 subacromial, 816
 casts 61
 bagging, 65
 classification of lesions, 1234
 deformities, 1016
 obstetrical, 1505
 spastic, 1480
 deltoid paralysis, tendon transference, 1411
 disarticulation 805
 dislocations, recurrent, 318
 unreduced, 332
 drainage, 317
 anterior incision 217
 posterior incision, 217
 draping 105
 droop, paralytic with cervicodorsal scoliosis, 1407
 elevation of scapula, congenital (Sprengel's deformity), 1030
 excision, abnormal calcification, 1240
 extirpation 1241
 exploration, 1230
 fracture, dislocation, fresh, 467
 comminuted, 460
 fresh, 467-473

Fracture—Cont'd
 malunited, 951
 ununited, 956
 frozen 110
 knife amputation 805
 fascial tran plantation 1400
 glenoid abutment for posterior subluxation humeral head 110
 internal rotation and adduction deformity 1016, 1401
 manipulation, 1016
 optimum position for arthrodesis 1417
 osteotomy humerus, internal rotation deformity 1506
 posterior torsion with luxation of head 1400
 paralysis oblique 1405
 tendon tran section 1411
 recurrent dislocation, 315
 posterior, 235
 Sever operation for internal rotation and adduction contracture 1804
 snapping 1772
 Sprengel's deformity 1030
 supraspinatus syndrome, 1230
 exploration for 1230
 surgical treatment, 1230
 tendon, complete rupture, 1212
 incomplete rupture, 1210
 surgical approaches 154
 tend plastic repair 117
 for comminuted fractures 472
Side-swing, fractures, elbow 479
Side-to-side, interweaving suture of tendons, 112
Sigm. Receptor's, 1402
Single onlay, cortical graft, indications for 34
 technic 619
Skeletal traction, cervical spine, 455
 instrumental, 92
Skeleton, resectable portions, 1181
Skin, cicatrix over tibia, 1263
 grafts amputation 834
 bone cavity 1147
 elephantiasis 1279
Skull, traction, 455
Sliding, bone graft for ununited fracture mandible, 664
Slipped, upper femoral epiphysis, 838
 acute, traumatic, 900
 classification of, 850
 early gradual slipping, 801
 extensive displacement, 802
 internal fixation, 681
 malunited, 806
 open reduction 803, 901
 residual stage, 801
 trochanteric osteotomy biplane 806
 cuneiform, 805
 rotation 808
Snapping, finger 1250
 hip 1268
 jaw 234
 knee, 233
 shoulder 1269
Spastic, opposition of thumb 1502
 paralysis, 1465 (see Cerebral palsy)
 neurotomy, 1474
 psoas plexus, 1516
 torticollis, 1511
 fusion and rhizotomy 1511
Special, operative technic, 107
Spina, bida, 1510
Spinal, fusion by refrigerated bone grafts 124
 Spino apparatus, 49
 Goldthwait frame hyperextension, 51
 hammock hyperextension, 53
 Milwaukee brace, 1500
 O'Donoghue Jack hyperextension, 53
 turn-backle jacket cast, 1547
 arthritis, acute infectious, 216
 atrophic, 845
 hypertrophic, 838
 traumatic, 279
arthrodesis, 957
 Albee, 803
 anterior, for spondylolisthesis, 1625
 Bosworth, 975
 clothespin graft, 975
 Henry 973
 Hibbs, 971
 internal fixation of 977

Reconstruction—Cont'd

- knee, 348
 - for hypertrophic arthritis, 348
- ligaments, knee, cruciate, 352
 - anterior cruciate, 356
 - external lateral, 361
 - internal lateral, 359
 - patellar tendon, 1226
 - posterior cruciate ligament, 367
- quadriceps tendon, 1229
- tendo achillis, 1207
- Recurrent clubfoot, tendon transference for, 1568
 - dislocation, 309 (see Dislocations, recurrent)
- Reduction, dislocations, 337
 - congenital, hip, 1598, 1601
 - fractures, open, 361
 - semilunar cartilages, 244
- Refrigerated grafts, 133
- Relaxed dislocations, 342 (see Dislocations, relaxed)
- Removable running wire suture for side-to-side union of tendons, 113
- Removal, acromion, 1241
 - calcaneal spur, 1641
 - cartilage temporomandibular joint, 254
 - cervical disc, 278
 - ganglion, 1259
 - gouty tophus, 278
 - lumbar disc, 270
 - neuroma, plantar nerve, 1635
 - patella, 202
 - semilunar cartilage, 246, 253
 - tibial tubercle, 354
- Repair anterior cruciate ligament, knee, 364, 365
 - external lateral ligament, knee, 361
 - internal lateral ligament, knee, 359
 - posterior cruciate ligament, 363, 367
- Resectable portions of skeleton, 1181
- Resection (see also Excision)
 - and bone graft for giant cell tumors, 1179
 - both bones, forearm, X-plastic method, 1219
 - cervical ribs, 1626
 - femur for shortening lower extremity, 1484
 - substitution by tibial graft, 1183
 - tibia, substitution by fibular graft, 1182
 - giant cell tumors, 1179
 - hip, 211
 - humerus, upper end, with substitution by graft, 1187, 1191
 - internal malleolus for nonunion, 635
 - ischium, 1186
 - joint, 1182
 - malignant tumors of bone, 1197
 - metatarsal bone, with substitution by graft, 1194
 - metatarsal bone, 311
 - os calcis, with tendon transplantation or replacement by bone graft, 1179
 - radius, distal end, with substitution by fibular graft, 1193
 - scalene anticus muscle, 1626
 - scapula, 1182
 - table of resectable portions of skeleton, 1181
 - tendo achillis, 1207
 - tibia, for shortening lower extremity, 1483
 - ulna, distal end, 896, 895, 897
- Retrocalcaneal bursitis, 1276
- Retropharyngeal abscess, tuberculous, 224
- Rheumatoid arthritis, 341 (see Arthritis, atrophic)
- Rhinotomy and fusion, cervical spine, 1611
- Ribs, cervical, resection, 1624
 - excision, osteomyelitis, 1146
- Rickets, 1189
 - anterior bowlegs, 1164
 - coxa vara, 1164
 - genu valgum, 1163
 - varum, 1161
- Rigid pes planus, 1616
- Röntgenograms in operating room, 86
- Röntgen-ray therapy giant cell tumors, 1177
- Roller-skate exerciser for hip, 79
- Rongyure, 88
- Rotation deformity femur intertrochanteric osteotomy, 557
 - subtrochanteric osteotomy, 557
 - supracondylar osteotomy, 1170
- tibia, osteotomy, 1269
- Rounded epicondylar tendoplasty amputation, Blooom, 819
- Rupture, biceps brachii muscle tendon, distal, 1231
 - proximal, 1249

Rupture—Cont'd

- cervical disc, 271
 - myelography, 274
 - removal, 275
 - ganglion, 1259
 - Intervertebral disc, conservative treatment, 260
 - indications for removal, 265
 - removal and fusion, 266
 - surgical treatment, 265
 - ligaments, knee, cruciate ligaments, 262
 - lateral ligaments, 257
 - wrist, 592
 - lumbar disc, 262
 - conservative treatment, 264
 - myelography, 262
 - neurosurgical treatment, 267
 - orthopedic treatment, 262
 - removal of, 270
 - muscle, 1224
 - semilunar cartilages, 237
 - tendon, 1224
 - achillis, 1225
 - extensor pollicis longus, 1252
 - patellar, 1226
 - quadriceps femoris, 1226
 - supraspinatus, complete, 1242
 - incomplete, 1240
- 8
- Saber cut approach, 158
 - tibia, 1164
 - Sacroiliac belt, 49
 - joint, arthritis, acute infectious, 215
 - arthrodesis, extra-articular, 244
 - intra-articular, 1066
 - Smith-Petersen, 1066
 - surgical approaches, 161
 - Safety-pin suture, finger, 72
 - Sarcoma, bone, classification, 1168
 - Ewing's, 1201
 - primary nonosteogenic, 1201
 - osteogenic, 1198
 - Sartorius muscle, transference, quadriceps paralysis, 1256
 - Saucerization, bone cavity, 1147
 - Saw, electric, 88
 - Sayre halter, 63
 - suspension, 50
 - Scalenus anticus syndrome, 1626
 - Scapula, 84
 - Scapulothoracic bone, epiphyseal, tarsal, 382
 - excision, tuberculosis, tarsus, 919
 - fracture, with dislocation of os magnum, 307
 - unreduced dislocation of os magnum, 246
 - Preiser's disease, 221
 - ununion, 636
 - arthrodesis, 702
 - bone graft, 690-702
 - carpectomy proximal row, 608
 - excision, one or both fragments, 603
 - Scapula, congenital elevation, 1620
 - fracture, fresh, neck, 467
 - resection, 1188, 1189
 - winging, 761
 - Schanz osteotomy irreducible dislocation, hip, 1617
 - ununion fracture, neck of femur, 676
 - Sciatic nerve, approach, 746
 - injury, 747
 - methods of overcoming defects, 730
 - neuratomy, 1641
 - pain, 256
 - lumbar disc, rupture, 267
 - surgical treatment, 261, 262
 - Sclerosing osteomyelitis, 1143
 - Scolioosis, 1541
 - determination of fusion area, 1546
 - fusion of spine, 1550
 - Hibbs-Risser cast, 1547
 - identification of primary curve, 1544
 - indications for surgery, 1546
 - measurement of curves, 1544
 - Milwaukee brace, 1550
 - paralysis, 1400, 1410
 - Screws, metal internal fixation of bone, 116, 117
 - Semilunar bone, dislocation, anterior fresh, 504
 - unreduced, 340

Static affections—Cont'd

- see PLANT 1519
 Chambers operation 1523
 Clark operation, 15.1
 Hoke operation, 1523
 Jones operation 1519
 Kidner operation, 1519
 Lowman operation 1523
 Miller operation, 15.1
 types 15.1
 Zillk operation 15.1
 scoliosis, 1511
 determination of fulcrum area 1519
 factors in treatment, 1515
 fusion of spine 15.0
 identification of primary curve 1511
 indications for surgery 1514
 measurement of curves 1511
 Milwaukee brace 15.0
 turnbuckle cast, 1517
 types of curves 1515
 for M. triceps, 1523
 Flexion of tendon sheaths 1520, 1520
 Grip-cut reaction both bones of forearm, 1519
 femur 1531
 Ulna and fibula, 1523
 Sternoclavicular joint, arthritis acute infectious, 153
 dislocation, 315
 excision medial end of clavicle 315
 surgical approach, 151
 Sternum fractures, fresh, 403
 Stokes-Crittall amputation of thigh, 421
 Stop-joint knee brace 30
 Streptomycin therapy 17
 Stripping operation for flexion contracture of hip 1009 1012
 see carus, 1524
 Subacromial bursitis 1524
 Subacromial joint, arthrodesis for malunited fractures of os calcis 523
 dislocation, 520
 Subcondylar osteotomy ulna, for varus deformity of knee 1161
 Subdeltoid bursitis 1574
 Sublateral bursitis 1575
 Subluxation, radio-ulnar joint, distal 601
 Subscapularis bursitis 1575
 Subtrochanteric fractures, femur fresh 470
 malunited 637
 ununited 615
 osteotomy for coxa vara and rotation deformity 637
 flexion or adduction deformity hip, 1013
 hypertrophic arthritis, 833
 hip, following infection arthritis, 414
 Sudeck's atrophy wrist, 678
 Sugar tong splint, 70
 Sulfonamide therapy 16
 Supernumerary fingers, 1500
 toes, 1500
 Supination contractures, osteoclasis, forearm, 1019
 Suppurative arthritis, 191
 Supracondylar amputation closed, humerus, 603
 fracture femur, fresh, 412
 malunited, 615
 ununited 610
 humerus, fresh, 482
 malunited 609-671
 osteotomy femur anteversion of neck, 1008
 flexion deformity of knee, 1033
 torsion deformity 1370
 valgus deformity knee, 1162
 varus deformity knee, 1163
 humerus for malunited fracture, 609
 Supraspinatus, surgical treatment, 1219
 syndrome, 1219
 acromioplasty 1241
 conservative treatment, 1236
 excision, adhesions and manipulation, 1210
 calcification 1240
 exostectomy, 1241
 exploration for 1230
 tendon, aspiration and needling, 1238
 calcification of 1237
 excision calcifications, 1240
 rupture, complete, 1242
 incomplete, 1240

Surgical approaches 136-109

- acromioclavicular joint 163
 ankle 177
 anterolateral incl. lon. 127
 Kocher incl. lon 135
 medial incl. lon 149
 Ollier incision, 179
 posterior incision 152
 bones 170
 brachial plexus 757
 elbow 182
 lat. incl. incision 165
 medial incl. lon with severance of internal epicondyl 166
 posterior U incl. lon 167
 posterolateral incl. incision 163
 epiphyseal cartilages knee and ankle 1113
 exploration for supraspinatus syndrome 1239
 femur 173
 anterolateral incl. lon, 173
 lateral incision 174
 popliteal space 173, 176
 posterior incl. lon 175
 posterolateral incl. incision 174
 trochanteric region lateral incision 179
 upper portion, lateral approach, 179
 fibula, posterolateral incl. lon, 172
 fingers and hand 148, 189
 foot, 127
 os calcis, 1176
 fracture patella 409
 hand and fingers 183, 189
 hip, 148
 anterior iliofemoral incision, 148
 lateral incision, 117 145
 posterior incision, 149 205
 Smith-Petersen for arthroplasty 1000
 humerus 181
 ilium, 180
 ischium, 1190
 joints, 136
 knee 140
 anterior incision, 141
 anterolateral incision, 141
 anteromedial incision, 140
 Cave incision, 146
 Maher anterior incision, 143
 inverted U incision, 143
 Jones incision, 144
 Kocher anterior U incision 143
 posterior incision, 144
 posterolateral and posteromedial incisions, 143
 split patella incision, 143
 U incision, 143 143
 median nerve 773
 os calcis, 170
 Kocher approach, 171
 lateral incision, 170
 medial incision, 170
 split heel, 171, 1136
 U incision, 171
 peroneal nerve 750
 radial nerve 763
 radius, 182, 183
 and ulna, upper third, 187
 distal end, 680
 head, posterolateral incision, 183
 upper and middle thirds, posterior surface, 182, 183
 sacroiliac joint, 151
 scapula, 1163, 1169
 sciatic nerve, 743
 shoulder 154
 acromioclavicular joint, 162
 anterior incision through deltoid muscle, 156
 anteromedial incision, 154
 posterior incision 150
 saber-cut incision, 158
 transacromial, 157 1239
 spine, 152
 sternoclavicular joint, 154
 tarsus, 127
 temporomandibular joint, 153
 tibia, 171
 tibial nerve for neurotomy 1478
 toes, 156
 interphalangeal joints 136
 metatarsophalangeal joint, great toe, 154

Spine, arthrodesis—Cont'd

- King 977
- malunited fracture, 500
- modified Albee-Hibbs, 879
- osteolysis, 1550
- braces, 55
- Bradford frame, 59
- burial, 1378
- casts, 49
- Bayre suspension, 50
- cervical arthrodesis, to occiput for fracture-dislocation, 464
- congenital fusion in torticollis, 1627
- dislocations, 456
 - closed reduction, 457
 - open reduction, 458
 - skelatal traction, 457
- fracture-dislocation, 460
- fusion, 463
- open reduction and fusion, 460
- myelography 874
- removal of disc, 873
- ribs, 1626
- Charcot's, 883
- coccygodynia, 890
- corrective jackets, 53
- deformities, 1361, 1410, 1541
- congenital, 1631
- dislocations fresh, 453, 455
- draping, 103
- fracture, dislocation, cervical, 460
- fractures, fresh cervical, 455
- dorsal, 451
- laminectomy 452
- lumber, 453
- physiologic block of cord, 451
- skelatal traction, 455
- malunited, 500
- open reduction, lumber 463
- hemivertebra, 1621
- McConnell's disease, 270
- laminectomy and fusion for Pott's paraplegia, 930-931
- lateral curvature, 1391, 1410, 1541
- low back pain, arthrodesis, 888
- fusion and removal of disc, 893
- lesions of spinous processes or spinous ligaments, 877
- osteomyelitis, 1140
- rupture, cervical discs, 871
- lumber discs, 863
 - conservative treatment, 864
 - myelography 869
 - surgical treatment, 865
- macrolase belts, 49
- Bayre suspension, 50
- osteolysis, 1541
- fusion, 1550
 - paralytic, 1400, 1410
- spondylolisthesis, 1422
- Stryker turning device, 91-93
- surgical approaches, 153
- Thomas collar, 60
- tuberculous abscess, 820
 - cervical region, 824
 - dorsal region, 824
 - lumber region, 920
- paraplegia, 825
- Watson-Jones two-table reduction 50
- spinous ligaments lesions, 877
- process, elongated 877

Spine, cont'd

Spine—Cont'd

- knee, 35
- corrective, 37
- posterior 35
- Thomas, 35
- mobilization, 73
- ankle 73
- elbow, 79
- hip 77
- knee, 73
- arthroplasty exercises, 73
- hinged Thomas, 73
- portable exerciser 74
- plaster 71
- plastic, 33
- shoulder, 65
- abduction humerus, 65
- Campbell traction humerus, 65
- Jones, 67
- Stclair, 63
- Thomas, 65
- wrist, ballpeen, 71
- Bunnell, 71
- cock-up, 71
- Collie, 70
- Alpenen sugar tong 70
- Thomas suspension for radial palsy 72
- Split-bone approach to os calcis 171, 1124
- Split-patella approach, 143
- Spondylolisthesis, 1422
- Sprengel's deformity, 1030
- Spurs on os calcis, 1540
- Stabilization operations, ankle, 1314
- arthrodesis, 1325, 1361, 1345
- tenodesis, 1345
- elbow, posterior bone block, 1422
- foot, 1314
- and ankle, pennastragular arthrodesis, 1329
- anterior bone block for paralytic calcaneus, 1336
- astraglectomy 1332
- Brewster 1333
- calcaneocubus deformity 1326
- Davis, 1310
- Dunn, 1322
- Hoke, 1323
- posterior bone block for paralytic equinus, 1337
- reconstruction for calcaneocubus deformity 1327
- tenodesis for paralytic calcaneus, 1347
- triple arthrodesis, 1330
- Whitman loop, 1346
- great toe dorsal bunion, 1348
- hip, arthrodesis, 1391
- following infectious arthritis, 214
- Schank osteotomy 1391
- shelf operations, 1390-1399
- knee, anterior bone block for genu recurvatum, 1330-1334
- arthrodesis for flail knee, 1328
- check-ligament operations for genu recurvatum, 1334
- osteotomy Irwin, 1360
- poliomyelitis, 1290
- radio-ulnar joint, distal, 962
- shoulder arthrodesis, 1416
- wrist, arthrodesis, 1423
- Stainless steel nails, 65
- pins, 65
- plates, 61
- screws, 95
- wire 93
- Staping, epiphyseal arrest, 1419
- Static affections, 1518
- calcaneal spur, 1540
- digitus minimus varus (bunionettes) 1631
- hallux rigidus, 1536
- valgus, Halle operation, 1532
- Lapides operation, 1533
- Mayo operation, 1530
- McBride operation, 1527
- Porter operation, 1533
- varus, 1534
- hammertoe, 1536
- Jones operation, 1537
- Young operation, 1530
- infracture metatarsal heads (Prieberg's disease, Kohler's disease) 1539
- ingrown toenails, 1530
- metatarsalgia (Morton's toe) 1535
- Morton's toe, 1535

- Tendon, sheath, at neck—Cont'd
 flexor pollicis longus 1277
 trigger finger 1720
 snapping shoulder 1700
 spike 11
 supraplating calcification 1234
 complete tear 14
 incomplete tear 14
 syndrome 1730
 surgical treatment 1229
 suture 107
 end-to-end pull-out wire suture at a distance 111
 Dunnell technique 107
 one tendon to another 111
 side-to-side suture 111
 to bone 11
 tenon elbow 1254
 transference, biceps brachii and triceps for
 paralysis of deltoid 1413
 femoral 1254, 1254
 brachioradialis 1470
 claw foot, 1284
 toe 1280
 congenital equinovarus deformity 1454
 deltoid 1413
 dorsal bunion, 1241
 erector spinae 1247
 and tensor fasciae femoris 1247
 extensor hallucis longus 1702, 1204
 flexor hallucis longus for claw toe 1294
 muscle of forearm, 1413
 flexorpraxia elbow 140
 following resection of os calcis 1170
 foot, indication for in poliomyelitis 1301
 forearm, 04
 in poliomyelitis 1204
 paralysis gastrocnemius 1370 1313
 median nerve, 74
 radial nerve, 70
 thenar muscles 770-73
 tibial posticus, 1314
 ulnar nerve 74
 peroneus longus, 1205
 and extensor hallucis longus 1307
 to os calcis 1313
 pronator radii teres and flexor carpi
 radialis 144
 in cerebral palsy, 1400
 resection, elbow, 1419 1400
 foot and ankle 1207
 forearm, wrist, and hand, 783, 774 1423
 hip, 1270
 knee, 1233
 shoulder, 147 1411
 articular 1246
 rectus femoris and tensor fasciae
 femoris 1246
 semitendinosus, 1251
 study 140
 tensor fasciae femoris 1247
 tibialis anterior 1303, 1311
 posticus f rward 1204
 trapezius muscle 1411
 trigger finger 1250
 xanthoma, tendo achillis, 1207
 Tenodesis amputation middle third of leg
 Kirk, 817
 repair shoulder, 147
 Tenodesis trigger finger 1250
 Tennis elbow, 1254
 conservative treatment, 1254
 division of conjoined tendon 1254
 excision, radioulnar bursa 1254
 Tenodesis, paralytic calcaneus deformity 1247
 Whitman loop operation paralytic equino-
 valgus, 1316
 Tenosynovitis, elbow, 1254
 stenosing 1250, 1250
 trigger finger 1250
 Tenotomy adductor tendons, hip, 1013
 and fasciotomy for carus deformity 1207
 tendo achillis, 1018
 Tensor fasciae femoris, transference 1357
 lata, deforming influence of 1374
 Test, Beever 1402
 Lowman, 1401
 Mayer 1401
 T fractures, fresh femur 412
 humerus, 476
 tibial condyles, 406
 T fracture fresh—Cont'd
 malunited femur 549
 humerus 551
 tibial condyle 737
 Thick amputation end bearing 810-821
 apertostyl supracondylar tendoplasty
 amputation Kirk 810
 Callanier technique 822
 rounded epicondylar tendoplasty ampu-
 tion Bloom, 810
 Stokes-Griffith amputation LeMoxurier
 technique 844
 I chial bearing 821
 I x l of 794
 Thomas collar 60
 splint 41
 hinged 73
 shoulder 85
 with I aron I x piece 42
 Thoracic nerve long paralysis of serratus
 muscle from injury of 761
 Thrombophili bitl postoperative 13
 Thumb arthrodesis in cerebral palsy 1404
 carpometacarpal joint, fracture-dislocation
 malunited 520
 recurrent dislocation 320
 metacarpophalangeal joint, dislocation,
 free h, 207
 recurrent, 327
 opposition of 5th metacarpal, 1402
 Union transference paralysis thenar mus-
 cles 770-73
 Tibia, absence of congenital, 1771 1374
 and fibula, 1454 I distal end, 531
 dislocation distal end 313
 proximal end 315
 arrest of growth, surgical upper epiphysis,
 1413
 cleatrix over skin graft 1203
 defects, in children, fibular graft, 717
 shaft, 710 716
 Campbell operation 713
 Huntington operation 717
 massive apposing hemicylindrical bone
 grafts Hanagan and Burem, 710
 Stone operation 15
 epiphysis lower oil injury 533
 upper oil injury 51
 epiphysis of tubercle 853
 fractures fresh, anterior margin at ankle
 joint, 301
 both condyles 406
 condyles, 460 496
 Cotton's, 303
 lateral condyle, 401
 long oblique 307
 medial condyle 404
 Pott's, 301
 shaft, 304, 300
 short oblique 308
 spiral 307
 third fragment, 300
 transverse 308
 malunited condyles, 537
 lower third 526-536
 shaft, 334
 ununited 337
 lengthening 1420
 pseudarthrosis, congenital, 1373
 resection shortening lower extremity 1453
 surgical approaches, 171
 torsion deformity 1360
 vara, 1164
 Tibial collateral ligament, bursitis, 1273
 graft, curved, 970
 removal, 127
 straight, 970
 nerve approach, 703
 injury 703
 neurectomy 1476
 torsion and congenital equinovarus deform-
 ity 1367
 tubercle, epiphysis, 853
 bone peg operation 844
 transplantation in cerebral palsy 1432
 ununited removal, 854
 Tibiofibular joint, dislocation, 343, 345
 Toe, abnormalities, 1500
 amputation base of proximal phalanx, 810
 closed, 810
 arthritis, atrophic, 841
 board 31

Surgical approaches, toes—Cont'd
second, third fourth, and fifth planter
incision, 127

ulna, 187
and radius, upper third 187
distal end, 500
ulnar nerve, 770
wrist, 163

floral incisions, 106
lateral incision, 100
medial incision, 170
volar incision, 100
neck, humerus, amputation 804
block, intravenous morphine 10
treatment, 10
technic, 80

aseptic, 98
bone bank, 123
grafting
preparation conditions favorable for 127
internal fixation, 127
closure of wound, 9
drainage 100
edges of incision, 101
foot and ankle, 100
hip, 102
knee, 102
spine, 100
upper extremity 100

dressings, 9
equipment, 81
external skeletal fixation, 114
fixation of tendon to bone 112
hemostasis, 9
immobilization of joints, 9
instruments, 81
internal fixation, bone, 115
ligatures, 83
local preparation of patient, 90
material for internal fixation of bones, 90
operating rooms, 80
tables, 81
time, 9

operative, 103
peripheral nerve injuries, 740
neuroangiography, 133
reparation of hands, 90
rephylactic penicillin, 10
removal, cancellous grafts, 130
fibular grafts, 129
tibial grafts, 127
roentgenograms in operating room, 90
special, 107
suture materials, 83
tendon fixation, 107
tourniquets, 81
trauma, 8
visitors, 83

Suture instrumental tie, 103, 106
materials, 83
severed tendons, 107, 1234
incomplete tendons, 1242
tendo achillis, 1235
tendon amputation, 813
Symptomatic
length, 1420
Symptoms of impairment of circulation from
apparatus, 9
supraspinatus, 1230
Synostosis, radius and ulna, 573
congenital, 1833
Synovectomy, elbow 845
Synovial osteochondromata, hip 278
knee, 820, 842
knee, 74
Synovitis, 1203
traumatic, acute 235
Synphysis of bones, 1154
of joints, 879
Syringomyelocela, 1510

Table fracture, 28
operating 81
resectable portions of skeleton, 1181
Tailpex (see also Clawfoot)
calcaneocavus, 1325

Tailpex—Cont'd

calcaneocavus, 1327
callosus, 1336
cavus, 1290, 1325
congenital, 1506
equinovarus, congenital, 1506
equinus, 1013, 1337
paralytic, 1200, 1347
spastic, 1405
Talus (see Scaphoid)
Tarsal fracture, patella, 411
Tarsal bones, fracture, 773
Tarsometatarsal for cava deformity 1331
Tarsometatarsal joint, fresh dislocation, 239
Tarsus (see also Foot, Ankle)
arthrodesis, 1372
Dumas, 1372
Hoke, 1323
Jones, 1327
panastragal 1329
triple, 1320
dislocations, fresh, 239
drainage 194
excision, osteomyelitis, 1144
tuberculosis, 910
fractures, fresh, 333
malunited, 519
fungus infections, 1153
stable affections, 1516
surgical approaches, 137
tuberculosis, 910-914
wedge osteotomy for cava, 1331
Taylor spine braces, 83, 97
Technic, aseptic, 90
instrumental, 100
operative (see Surgical technic)
surgical, 86-118 (see Surgical technic)
bone bank, 123
grafting, 119
external skeletal fixation, 114
internal fixation of bone, 115
operative, special, 107
periphera) nerve injuries, 740
removal of fibular grafts, 129
tibia) grafts, 130
tendon fixation and suture, 107
Temporomandibular joint, ankylosis,
dislocation, 1045
arthroplasty 1109
dislocation, recurrent, 214
unreduced, 231
extra-articular contracture, 1045
internal disengagement, 254
surgical approaches 183
Tendos achillis, resection and reanastomosis
1257
affections of 1212
avulsion, extensor digitorum communis
carrier 82
displacement, 1254
biceps brachii from bicipital groove, 1
fixation, 107
Cole technic, 113
stainless steel pull-out suture, 113
to bone, 112
gout, 875
lengthening achillis, 1018
for ischemic paralysis, 1218
quadriceps femoris, 1025
triceps, 1047
ossification, 1223
plastic repair shoulder 1247
rupture, 1224
achillis, fresh, 1225
dislocated, 1253
biceps brachii, distal, 1251
proximal, 1249
extensor pollicis longus, 1203
patellar, fresh, 1226
neglected, 1224
quadriceps femoris, fresh 1225
neglected, 1225
severance suture 107, 1254
sheath, 1213
ganglion, 1200
stenosis, 1220, 1230
abductor pollicis longus and extensor
pollicis brevis, 1206

- Toe—Cont'd
 claw 841 1200, 1206
 correction, great toe, 1202
 contracture or angulation, congenital, 1501
 digitus minimus varus (bumilomettes) 1534
 dislocation, 283
 dorsal bunion, 1248
 fracture, malunited, 517
 great, 878
 hallux rigidus, 1530
 valgus, 1528
 varus, 1534
 congenital, 1563
 hammer 1536
 ingrown nails, 1538
 Morton's, 1535
 overlapping 1561
 polydactylism, 1500
 surgical approaches, 130
 Tophus, gouty 578
 Torsion deformity femur 1370 1800 1808
 humerus, 1506
 ulna, 1389
 and congenital equinovarus deformity 1807
 Torticollis, congenital, 1627
 fusion and rhizotomy 1511
 spasmodic, 1511
 Tournaquet, 81
 Campbell Boyd 83
 Conn, 83
 Traction, elbow 63
 fixed, 48
 head, 63
 hip skin, 48
 knee, skeletal, 40
 skin, 40
 shoulder 67
 skeletal, 48
 instruments, 92
 spine, 82
 Crutchfield tongas, 456
 Sayre halter 42
 Vinke tongas, 42
 Transacromial approach, shoulder 151, 1239
 Transference (see Transplantation, Tendon transfer, Fascial transplantation)
 Transmetatarsal amputation, 811
 Transplantation, fibula, following resection, humerus, 1101
 to replace fibula, 1182
 radius, 1192
 tibial tubercle in cerebral palsy 1432
 Trauma, surgical, prevention, 8
 Traumatic affections, arthritis, acute, 227
 coccygodynia, 250
 cysts, semilunar cartilages, 263
 detached osteophytes, 277
 dislocations, semilunar cartilages, 237
 hypertrophy of infrapatellar fat pad, 270
 internal derangement, 227
 ligaments of knee, 225
 loose bodies, 270
 osteocondritis dissecans, 272
 osteocondromatosis, 274
 patella, 278
 Pellegrini-Stieda's disease, 277
 semilunar cartilages, 237
 snapping knee, 262
 jaw 254
 arthritis, elbow (baseball pitcher's elbow) 281
 radio-ulnar joint, distal, 538
 shoulder (baseball pitcher's shoulder) 239
 spine, 279
 wrist, 261
 slipped upper femoral epiphysis, 940
 Triceps aponeurosis, lengthening, 1047
 Trigger finger 1359
 Trimalleolar (Colton) fracture, fresh, 392
 malunited, 682
 Triple arthrodesis, tarsus, 1320, 1326
 Trochanteric arthroplasty for ununited fracture, neck of femur 666
 burdett, 1271
 fractures, fresh, 426
 malunited, 556
 ununited, 646
 osteotomy 1043
 biplane, 598
 cupeliform, 699
 Trophic affections of joints, 280 (see Charcot's joint)
 Trunk, paralysis, muscles of, fascial transplantation, 1499
 T-straps, ankle, 34
 Tuberculosis, astragalus, 912
 bones, 908, 1160
 excision, 908
 elbow, excision, 916
 foot, bone of, 920 914
 hip, abscess, 920
 excision, 916
 joints, 908
 amputation, 922
 arthrodesis, 924
 ankle, 926
 extra-articular 926
 hip, 944
 indications and contraindications, 923
 intra-articular 926
 knee, 927
 scroliac, 964
 shoulder, 929
 spine, 967
 treatment of deformities, 926
 wrist, 927
 complications, 919
 abscess, 919
 paraplegia, 928
 excision, 914
 paraplegia, Seddon's summary 928
 metatarsal bone, 909
 on calcis, 912
 spine, abscess, 920, 924
 costotransversectomy dorsal, 929
 laminectomy, 930
 paraplegia, 925
 Seddon's summary 926
 tarsus, 908, 914
 wrist, excision, 918
 Tuberculosis, abscess, 919
 Tumors, bone, 1165
 angioma, 1196
 benign, 1168
 chondroblastic osteogenic sarcoma, 1201
 chondroma, 1172
 chondromyxosarcoma, 1199
 endothelial myeloma, 1201
 giant cell, 1176
 curettage and bone graft, 1177
 recurrent, 1195
 resection, 1179
 roentgen-ray therapy 1177
 malignant, 1195
 nonosteogenic, 1201
 metastatic, 1203
 osteoblastic osteogenic sarcoma, 1209
 osteochondroma, 1169
 femur excision, 1179
 humerus, excision, 1173
 osteochondroma, 1176 (see Giant cell)
 osteoid osteoma, 1175
 osteolytic osteogenic sarcoma, 1201
 osteoma, 1168
 types, 1168
 xanthoma, 1176
 joints, 1203
 nerve, neurofibromatosis, 1208
 soft tissues, 1204
 Tornbuckle jacket cast for scoliosis, 1547
 Turning device, Stryker 61, 62
 Two-stage osteotomy 1917
 Tyrothrydin therapy 17
 U
 Ulna defects, 722
 exposure, distal end, 581
 fractures, fresh, 489
 intra-medullary fixation, 564
 shaft, 589
 upper third, with dislocation, head of radius 490, 500
 malunited, 571
 cuff resection, 598
 in adults, 575
 in children, 574
 resection, distal end of ulna, 597
 shaft, 574 578
 upper third, with dislocation, head of radius, 571
 ununited, 591
 distal end, 596

